### Epidemiology and management of interstitial lung disease in ANCA-associated vasculitis

M. Sebastiani<sup>1</sup>, A. Manfredi<sup>1</sup>, C. Vacchi<sup>1,2</sup>, G. Cassone<sup>2,3</sup>, P. Faverio<sup>4</sup>, A. Cavazza<sup>5</sup>, N. Sverzellati<sup>6</sup>, C. Salvarani<sup>1,3</sup>, F. Luppi<sup>4</sup>

<sup>1</sup>Rheumatology Unit, University of Modena and Reggio Emilia, Azienda Ospedaliero-Universitaria Policlinico di Modena, Modena; <sup>2</sup>PhD program in Clinical and Experimental Medicine, University of Modena and Reggio Emilia; <sup>3</sup>Rheumatology Unit, Santa Maria Hospital, IRCCS, Reggio Emilia; <sup>4</sup>Department of Medicine and Surgery, University of Milan Bicocca, Respiratory Unit, San Gerardo Hospital, ASST Monza; <sup>5</sup>Pathology Unit, AUSL/IRCCS, Reggio Emilia; 6Section of Radiology, Unit of Surgical Sciences, Department of Medicine and Surgery (DiMeC), University of Parma, Italy.

Marco Sebastiani, MD Andreina Manfredi, MD Caterina Vacchi, PhD Giulia Cassone, PhD Paola Faverio, MD Alberto Cavazza, MD Nicola Sverzellati, Prof Carlo Salvarani, Prof Fabrizio Luppi, Prof

Please address correspondence to: Marco Sebastiani Dipartimento di Reumatologia, Università degli Studi di Modena e Reggio Emilia, Via del Pozzo, 71, 41121 Modena, Italy. E-mail: marco.sebastiani@unimore.it

Received on March 8, 2020; accepted in revised form on April 16, 2020. Clin Exp Rheumatol 2020; 38 (Suppl. 124):

S221-S231.

© Copyright CLINICAL AND EXPERIMENTAL RHEUMATOLOGY 2020.

Key words: interstitial lung disease, ANCA-associated vasculitis, microscopic polyangiitis, alveolar haemorrhage, usual interstitial pneumonia

Competing interests: none declared.

#### ABSTRACT

Antineutrophil cytoplasmic antibodies (ANCA)-associated vasculitis (AAV) is a group of systemic vasculitides that predominantly affect small vessels, including granulomatosis with polyangiitis (GPA), microscopic polyangiitis (MPA), and eosinophilic granulomatosis with polyangiitis (EGPA).

Pulmonary involvement is frequently observed in AAV patients, with various possible phenotypes in the different diseases. In the last years, among the possible types of lung involvement, a growing interest has been addressed to the interstitial lung disease (ILD).

Prevalence of ILD is higher in MPA than in GPA; in fact, ILD has been reported in up to 45% of MPA patients and in 23% of GPA. Anti-MPO antibodies are the main ANCA subtype associated to ILD, in about 46-71% of cases, while anti-PR3 antibodies are reported in 0-29% of patients.

High resolution computed tomography (HRCT) frequently detects interstitial lung abnormalities in AAV, up to 66% of patients with MPA, even if with an unclear clinical relevance, specifically in asymptomatic patients. Ground glass opacities, mainly consistent with diffuse alveolar haemorrhage (DAH), are the most frequent finding in MPA patients, but reticulations, interlobular septal thickening and honeycombing are also reported.

ILD significantly affects quality of life and survival, with mortality increased 2 to 4 times, particularly higher in MPA patients with pulmonary fibrosis.

Currently, immunosuppressive therapy is considered also as a possible treatment of ILD. However, a careful evaluation of progression and severity of lung involvement, should guide the treatment decision in the single patient. In this review, we discuss the available evidence on clinical features, diagnostic work-up, prognosis and management of AAV-ILD.

#### ANCA-associated vasculitis: introduction and classification criteria

Antineutrophil cytoplasmic antibodies (ANCA)-associated vasculitis (AAV) is a heterogeneous group of systemic vasculitides that predominantly affect small vessels, including granulomatosis with polyangiitis (GPA), microscopic polyangiitis (MPA), together with renal-limited vasculitis, and eosinophilic granulomatosis with polyangiitis (EGPA) (1). AAV is associated with myeloperoxidase (MPO) or proteinase 3 (PR3) ANCA. However, cases of AN-CA-negative AAV can occur, especially in EGPA but also in GPA (2). Although many classification criteria are available for AAV, a differential diagnosis between GPA and MPA is sometimes unreliable, and a diagnosis of unclassified form is occasionally made (3).

The different types of ANCA have been associated to different disease extent and severity, with regard to relapse risk, response to therapy, and patient outcome; therefore, some authors proposed to classify AAV on the basis of the "autoantibody profile", as "PR3-ANCA", "MPO-ANCA", or "seronegative" disease. Nevertheless, none of the ANCA specificities is pathognomonic for any clinical feature (2, 4).

A careful clinical assessment of patients, a screening for all potentially affected organs and a categorisation of disease severity remain the best approach to predict disease prognosis and to tailor the treatment, considering the complementary role of ANCA specificities and clinical phenotypes (3, 5). Pulmonary involvement is frequently observed in AAV patients, and in the last years a growing number of evidence has been published on the interstitial lung involvement in these conditions.

In this paper, we review clinical features, diagnostic work-up, prognosis and management of interstitial lung disease (ILD) associated to AAV. The role of ANCA in patients with idiopathic interstitial pneumonias (IIPs) without an AAV will be also evaluated.

## Pulmonary features of granulomatosis with polyangiitis

GPA is a systemic vasculitis characterised by granulomatous lesions and necrotising vasculitis with an incidence estimated as 4 to 21 cases/million. The peak incidence is in the fourth through seventh decades of life, without gender predominance (6, 7). Although any organs may be affected, the upper and lower respiratory tract, along with kidney, are the most frequently organs involved in GPA. Moreover, GPA represents the most common pulmonary vasculitis (8,9). About 90% of patients affected by GPA presents heterogeneous pulmonary manifestations at high resolution computed tomography (HRCT), including lung nodules, segmental bronchial wall thickening, septal lines, consolidations, lobar bronchial wall thickening, and bronchiectasis (10).

Non-cavitated nodules, consolidations, pulmonary infiltrates, and ground glass opacities (GGO) are usually considered as features of mild parenchymal disease, while other lung complications, such as alveolar haemorrhage or cavitated nodules can be life-threatening and require an early diagnosis and prompt therapeutic approach (11).

Nodules are the most frequent pulmonary finding in GPA; they are bilateral, without regional predisposition, with different amount of granulomatous inflammation and necrotic tissue at histology. Nodules usually show a good response to treatment; however, they can be complicated by cavitation, especially in case of nodules larger than 2 cm with irregular margins, that can sometimes become infected (12).

Bilateral irregular consolidations can

also be detected and generally represent granulomatous inflammation with necrosis and organising pneumonia. They are more frequently detected in wedge-shaped areas of peripheral consolidation abutting the pleura and mimicking pulmonary infarction (13).

Alveolar haemorrhage, with or without capillaritis, rarely represents the clinical onset of GPA, but it is recognised to be another cause of GGO or consolidation in this type of vasculitis. Globally, GGO are described in about 25% of patients (6, 14).

Besides pulmonary parenchymal manifestations, both upper and lower respiratory tracts can be involved in the course of GPA (15, 16). airway involvement is described in 95% of GPA. Many studies report tracheobronchial involvement, namely bronchial wall thickening, bronchiectasis of the small airways, but also segmental and subsegmental bronchial stenoses, expression of inflammatory damage (16). Finally, pleural effusion is considered the most common pleural manifestation in GPA patients; pleuritis, pleural nodules, and pneumothorax have also been described (15) (Table I; 6, 10-18).

## Pulmonary features of eosinophilic granulomatosis with polyangiitis

EGPA is the least common among AAV with an estimated incidence of 0.5 to 6.8 cases/million (19). EGPA usually shows a prodromal phase, including rhinosinusitis and asthma; an eosinophilic phase with blood and tissue eosinophilia, is usually followed by the vasculitic phase (20). Sometimes, the different stages of disease overlap among them and are not distinguishable.

Asthma is the most common manifestation in EGPA; it can precede the onset of vasculitis by 3–9 years and often fulfils the criteria for severe asthma (21-23).

Eosinophilic pneumonia is relatively frequent in patients with EGPA, but may be underdiagnosed because of the mild clinical manifestations and transient pulmonary infiltrates responsive to corticosteroid therapy (24-26). Hypereosinophilic bronchiolitis may also be observed, and it is characterised by bronchiectasis and airway abnormali**Table I.** Airway and pulmonary manifesta-tions in granulomatosis with polyangiitis.

| Upper airway manifestations        |           |
|------------------------------------|-----------|
| Sinusitis                          | 61%       |
| Nasal mucosa ulcers/crusting       | up to 70% |
| Saddle nose                        | 20-50%    |
| Nasal mass                         | rare      |
| Other (bone deformity)             |           |
| Lower airway manifestations        |           |
| Strictures and stenosis (usually   | 15%       |
| subglottic)                        |           |
| Bronchiectasis                     | 13-20%    |
| Other (ulcers, inflamed mucosa)    |           |
| Pulmonary manifestations           |           |
| Cavitated and noncavitated nodules | 40-89%    |
| Consolidations                     | 30%       |
| Ground glass opacities             | 25-50%    |
| Diffuse alveolar haemorrhage       | 5-10%     |
| Pleural manifestations             |           |
| Pleural nodules                    | rare      |
| Pneumothorax                       | rare      |
| Pleural effusion                   | 12-20%    |
|                                    | 12-20%    |

**Table II.** Airway and pulmonary manifestations in eosinophilic granulomatosis with polyangiitis.

| Upper airway manifestations      | %       |
|----------------------------------|---------|
| Nasal polyposis                  | 50-76%  |
| Eosinophilic rhinitis            |         |
| Chronic/recurrent rhinosinusitis | 14-73%  |
| Lower airway manifestations      | %       |
| Asthma                           | 95-100% |
| Stenosis                         |         |
| Bronchiectasis                   | 15-20%  |
| Hypereosinophilic bronchiolitis  |         |
| Pulmonary manifestations         | %       |
| Eosinophilic pneumonia           | 38-75%  |
| Consolidations/Nodules           | 11-89%  |
| Ground glass opacities           | 39-99%  |
| diffuse alveolar haemorrhage     | 3-8%    |
| Pulmonary manifestations         | %       |
| Pleural effusion                 | 12-22%  |

ties, such as centrilobular nodules and bronchial wall thickening (27).

Both vascular inflammation and eosinophilic infiltration contribute to organ damage, but the clinical presentation is heterogeneous and it is commonly characterised by non-specific systemic symptoms, including fever, fatigue, arthralgia and weight loss. Frequently, in patients with a previous history of asthma, EGPA is suspected only after the onset of eosinophilia and vasculitic manifestations (*i.e.* multiple mononeuritis or purpura). Less frequently, asthma can be concurrent to vasculitis or can be absent (28). (Table II; 17-31).

## Pulmonary features of microscopic polyangiitis

MPA mainly affects pulmonary and renal small-size vessels, and it is characterised by necrotising inflammation of blood vessels, circulating ANCA and absence of necrotising parenchymal inflammation on histopathology (32).

The prevalence of MPA varies between countries, with an annual incidence estimated as 18.2 cases/million in Japan and 6.5 cases/million in Europe. The mean age at diagnosis is 69 years in Japan and 60 years in the UK, without gender predominance (33, 34).

Although MPA shares several clinical features with GPA, systemic signs, such as weight loss, fever, and arthralgias are less frequent or mild (35). Moreover, differently by GPA, granulomas are always lacking (8).

Diffuse alveolar haemorrhage (DAH) secondary to pulmonary capillaritis is the main lung manifestation of MPA, ranging from incidental finding by imaging or bronchoalveolar lavage (BAL) to life-threatening acute respiratory failure (Fig. 1).

A variable degree of DAH may represent the only lung manifestation of MPA in many patients, with acute or subacute onset; occasionally, a chronic occult DAH at imaging is observed, with siderophages found at BAL (17, 18) (Fig. 2).

Most patients with DAH show dyspnoea progressing over a few days and nonspecific symptoms, such as cough and/or chest pain (18). Haemoptysis is a typical feature when present, but it is lacking in about one-third of cases (36, 37).

Chest-X-ray and HRCT are usually nonspecific, but the appearance of lung opacities at chest-X-ray and a reduction of haemoglobin or haematocrit over a few days are highly suggestive of DAH, even without haemoptysis (18).

Chest X-Ray may be normal or show patchy or diffuse bilateral airspace opacities and consolidation, usually widespread, sometimes prevalent in the peri-hilar areas and in the mid and lower lung zones (18, 38, 39).

GGO are the key feature at HRCT, without a characteristic distribution, and with patchy or uniform opacities. The presence of dense consolidations

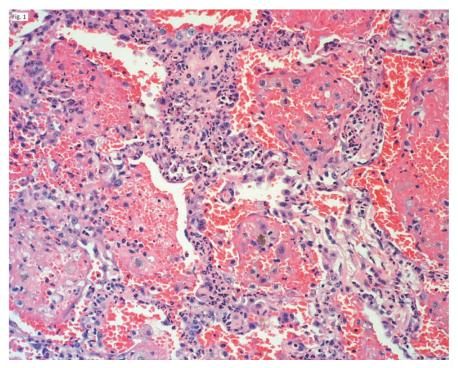

**Fig. 1.** Acute pulmonary haemorrhage in a patient with microscopic polyangiitis, consisting in the intra-alveolar accumulation of fresh blood and fibrin with a few haemosiderin-filled macrophages. Notice the neutrophils in the alveolar septa (capillaritis). Haematoxylin-eosin, 100X.

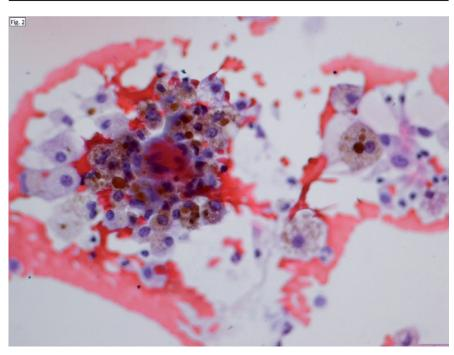

**Fig. 2.** Broncho-alveolar lavage fluid in a patient with ANCA-associated vasculitis presenting with alveolar haemorrhage, showing macrophages with coarse haemosiderin granules. Papanicolaou staining, 400X.

represents complete filling of the alveoli with blood (Fig. 3) (40, 41). Diagnosis of DAH is usually confirmed

by BAL fluid examination, showing erythrocytes, siderophages and excluding a concomitant infection (Fig. 2). An increasingly haemorrhagic BAL after sequential sampling is specific for DAH and it is the best diagnostic test; when DAH began more than 2 days before, the presence of haemosiderin-laden alveolar macrophages (siderophages)

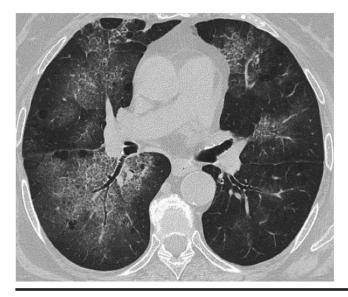

Fig. 3. Microscopic polyangiitis on HRCT. Large patchy area of ground glass opacity in patient predominantly distributed in the right lung. HRCT features are indeed not specific and diagnosis of pulmonary haemorrhage secondary to microscopic polyangiitis can be obtained only with corroboration from clinico-laboratory findings.

**Table III.** Airway and pulmonary manifes-tations in microscopic polyangiitis.

| Upper airway manifestations<br>Sinusitis and nasal mucosa ulcers | %<br>rare |
|--|-----------|
| Lower airway manifestations                                      | %         |
| Bronchiectasis   | 32%       |
| Hypereosinophilic bronchiolitis                                  | 55%       |
| Pulmonary manifestations   | %         |
| Diffuse alveolar haemorrhage                                     | 10-55%    |
| Uni- or bilateral pulmonary infiltrates                          | 26-92%    |
| Lung fibrosis/interstitial abnormalities                         | 32-90%    |

 $\geq$ 20% confirms the diagnosis of DAH (17); the Golde score allows to quantify siderophages and a score >100 is pathognomonic for DAH (42). Transbronchial biopsy is not mandatory for diagnosis, but, when performed, it shows a variable combination of blood, acute lung injury (*i.e.* fibrin, organising pneumonia), haemosiderin deposition and capillaritis. Finally, surgical lung biopsy is no longer used for its relative high risk and because it rarely helps to find the cause of bleeding (43).

DAH should be always categorised as a severe complication of MPA because of the risk of a rapid progression to a lifethreatening condition with a high mortality rate of 10% to 25% (37, 44, 45). An oxygen saturation measured by pulse oximetry (SpO2) to fraction of inspired oxygen (FiO2) ratio of less than 450 at the disease onset, a C-reactive protein >25 mg/L, and a neutrophils count > 30% on the BAL fluid have been identified as independent risk factors for the progression to respiratory failure (44, 45). Therefore, the SpO2:FiO2 ratio should be evaluated in any MPA patient presenting with dyspnoea or with a pulmonary infiltrate, even if haemoptysis is absent (45). (Table III; 17, 18, 41, 46-48).

# Interstitial lung disease in ANCA-associated vasculitis

Epidemiology of interstitial lung disease in ANCA-associated vasculitis

In 1990 Nada *et al.* reported for the first time the presence of ILD in 2 patients with ANCA-associated MPA (49). Subsequently, in 1994, the association between ILD and AAV was confirmed by Arinuma *et al.* in a Japanese study, showing that 43% of 46 MPO-ANCApositive patients with connective tissue disease or glomerulonephritis showed ILD (50).

Geographic differences have also been described: ILD has been reported more frequently in Japanese cohorts with AAV compared to Western patients (46, 51-55). An increased frequency of alveolar haemorrhage and a higher prevalence of MPO-ANCA antibodies in Japanese patients have been proposed as possible explanation for these differences (56-58). However, considering only MPA patients the prevalence of ILD seems to be similar worldwide (46, 51, 52).

Prevalence of ILD is higher in MPA than in GPA (52, 59, 60); in fact, ILD has been reported in 23% of GPA patients (61) and up to 45% of MPA patients. Anti-MPO antibodies are the

main ANCA subtype associated to ILD, in about 46-71% of cases, while anti-PR3 antibodies are reported in 0-29% of patients (53, 54, 61, 62, 63, 64). Patients with MPA-ILD show an age at onset similar to idiopathic pulmonary fibrosis (IPF), while MPA patients without ILD are generally younger (66 vs. 55 years, for MPA patients with and without ILD, respectively). There are no conclusive data about gender predominance, even if some series have reported a slight male predominance (60-65%) (46, 49, 51, 52, 59, 62, 63, 65-71). In contrast to other AAV, lung fibrosis is very rare in EGPA, and only one case has been described in 2006 (72).

#### Pathogenesis of interstitial lung disease in ANCA-associated vasculitis

Several hypotheses have been proposed as possible pathogenetic pathways for lung fibrosis in AAV.

Repeated episodes of intra-alveolar haemorrhage have been suggested as a possible trigger for an exuberant reparative mechanism (73-75). Although this hypothesis has not yet been confirmed, markers of chronic alveolar bleeding have been found to be increased in BAL fluid and histologic specimens of AAV-ILD subjects (76-77), unlike patients with ILD related to other autoimmune diseases (75).

Furthermore, MPO-ANCA may play a direct role in the pathogenesis of lung fibrosis (78-80), while PR3-ANCA seems not to be associated to ILD.

MPO-ANCA may contribute to pulmonary tissue injury through the production of major oxidant products, resulting from the activation of MPO (80). Furthermore, ANCA-activated neutrophils locally release proteloytic enzymes, such as elastase (78), or neutrophil extracellular traps (NETs), produced during a distinct form of cell death, named NETosis (81). NETs are able to activate lung fibroblasts and promote their differentiation into myofibroblasts (82).

Pulmonary damage could also be induced by eosinophils, as proven by the report of extensive eosinophilia in specimens of ANCA-IPF (83-85). Moreover, lung fibroblasts might influence function and survival of eosinophils (84).

On the other side, ILD itself could induce MPO-ANCA production, potentially explaining the appearance of ANCA after the onset of ILD. Tobacco toxicity and chronic lung parenchymal ischaemia could be other relevant factors, stimulating MPO expression in epithelial cells (62, 86-88), while proinflammatory cytokines could trigger an autoimmune response against MPO normally expressed by activated neutrophils (87). In predisposed subjects, the consequent production of MPO-ANCA could lead to AAV.

Finally, a Japanese study has recently proposed an association between usual interstitial pneumonia (UIP) pattern in AAV and the single nucleotide polymorphism rs35705950(G/T) in the promotor region of MUC5B, encoding mucin 5B (89). An association between this polymorphism and UIP has been already described in IPF (90) and UIP related to rheumatoid arthritis (91), suggesting a similar pathogenetic pathway for UIP, independently by the associated condition.

#### Clinical manifestations of interstitial lung disease in ANCA-associated vasculitis

Progressive dyspnoea and non-productive cough are the main symptoms of ILD-related to AAV (63, 65, 92, 93), such as in IIPs.

Other possible manifestations are associated with the specific type of vasculitis, particularly alveolar haemorrhage and haemoptysis or constitutional symptoms, such as fever and weight loss (63, 86, 92).

Vasculitic involvement is common in skin (8-31%), peripheral nervous system (8-53%), joints and muscles (23-31%) and kidney (57–100%) in patients with MPA or GPA (Fig. 5) (51, 52, 60, 62, 94).

Interestingly, some authors described less severe systemic involvement in patients with MPA-ILD compared to patients without, namely lower erythrosedimentation rate, higher haemoglobin levels, a lower frequency of diffuse alveolar haemorrhage, peripheral nerve and kidney involvement (46, 66).

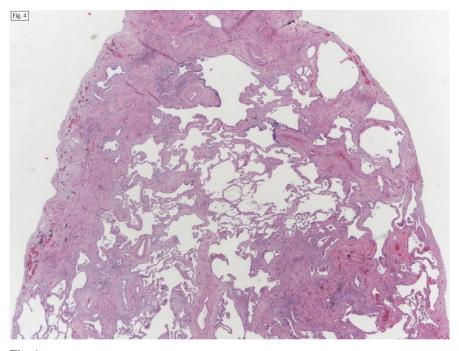

**Fig. 4.** Surgical lung biopsy in a patient with IPF and p-ANCA positivity, developing a vasculitis with features of microscopic polyangiitis. The biopsy shows a classical UIP, consisting in the combination of patchy fibrosis and fibroblastic foci (barely visible at this magnification). This sort of histology is identical to UIP in patients with IPF and no clinical features of vasculitis. Haematoxylin-eosin, 40X.

Fig. 5. Surgical lung biopsy in a patient with the combination of IPF granulomatosis and with polyangiitis. Part of the biopsy shows a fibrosing ILD with UIP pattern, consisting in patchy scarring and fibroblastic foci (A). Focally an inflammatory nodule was present, with scattered suppurative foci with palisading histiocytes (B). *p*-ANCA were positive and no microorganisms were found.

A: haematoxylin-eosin, 20x.

**B**: haematoxylin-eosin, 100x.

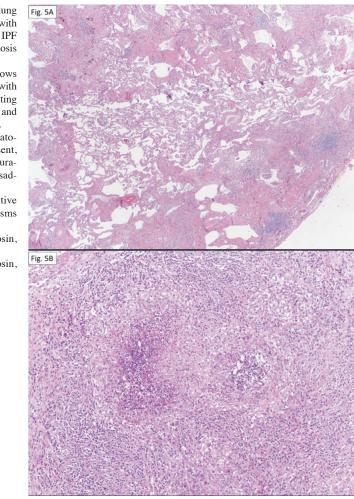

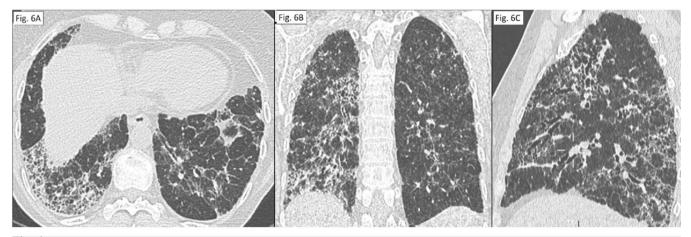

Fig. 6. Pulmonary fibrosis in ANCA-associated vasculits. Axial CT image (A) shows reticular abnormalities with traction bronchiectasis predominantly distributed in the right lower lobe. Both coronal (B) and sagittal (C) reformatted images more clearly depict the traction bronchiectasis and the widespread distribution of the reticular abnormalities throughout the lung (courtesy of Valentini A, IRRCS Fondazione Policlinico San Matteo, Pavia, Italy).

Among 33 MPA ANCA-positive patients, Tzelepis *et al.* detected ILD in 12 (36%) at disease onset, while only one other developed it later (51, 95). All had renal involvement (necrotising, segmental glomerulonephritis) and, more importantly, patients with ILD had a worse prognosis (51, 95).

#### Imaging of interstitial lung disease in ANCA-associated vasculitis

HRCT frequently detects interstitial lung abnormalities (ILAs) in AAV, in particular in MPA patients (96), even if the clinical meaning of ILAs occurring in asymptomatic patients is nowadays difficult to be established (97).

In 150 unselected, untreated MPA cases, HRCT showed at least one lung abnormality in 97% of patients, including ILAs in 66% (98). Interestingly, similar results have been reported in 62 MPO-ANCA positive patients with or without MPA. Among them, 77% showed HRCT abnormalities suggestive for interstitial involvement (99).

GGO are the most frequent findings in MPA patients (up to 90% of patients), but reticulations, interlobular septal thickening and honeycombing are also frequently reported (51, 52, 94, 98, 99). Moreover, airway abnormalities have been reported in 32-55% of cases, mainly bronchiolitis, bronchial wall thickening or bronchiectasis (Fig. 3) (51, 98). In particular, UIP pattern is described in almost half of patients, while nonspecific interstitial pneumonia (NSIP) is described in less of a third of cases and desquamative interstitial pneumonia in about 15% (46, 51, 52, 59, 60). In a recent French cohort of AAV and ILD, 38/62 patients (61%) showed an UIP pattern, while the other 24 (39%) a NSIP pattern at HRCT (Fig. 6) (100). Lung disease is usually symmetrical, predominantly involving the lower lobes and the peripheral areas of parenchyma (52, 59, 94, 99).

Combined pulmonary fibrosis with emphysema has also been reported in a few cases of MPA (60, 98, 101, 102). Finally, up to 40% of cases cannot be classified in any specific CT-pattern (46, 51, 52, 59, 60), also because of the coexistence of different patterns in the same patient.

#### Prognosis of interstitial lung disease

Many studies comparing MPA patients with and without ILD, reported a reduced survival for patients with ILD (51, 59, 62, 65, 103), with a mortality 2 to 4 times higher in MPA patients with pulmonary fibrosis (66,104) compared to AAV patients without ILD. Primary causes of death include infections, progressive respiratory failure, and ILD-acute exacerbation (51, 52, 59, 60, 86). In a study by Fernandez Casares *et al.*, respiratory failure was the main cause of death in all MPA-

## ANCA-positive idiopathic interstitial pneumonias

ILD patients (46).

In 1999, Becker-Merok *et al.* described a case of IPF that developed in the fol-

lowing year a segmental pauci-immune glomerulonephritis and necrotising vasculitis of the peripheral nerves, including the presence of p-ANCA antibodies, which allowed to make a final diagnosis of MPA (105). In the next years, many other cases have been described (51, 52, 59, 62, 63, 65, 86, 93, 106-108), suggesting the possible association among IPF and MPO-ANCA with or without clinical manifestations for MPA (96). Patients positive for MPO-ANCA with idiopathic interstitial pneumonia (IIP) include individuals in whom ILD precedes MPA (51, 52, 59, 62, 63, 65, 86, 93, 106-108), but, also MPO-ANCA-positive patients that apparently never developed an AAV (64). ANCA can be frequently found in patients with IIPs; MPO-ANCA have been reported in 4-36% of patients with IPF or other IIP, while PR3-AN-CA are rarer, being found only in 2–4% of cases (62-64, 86, 93, 94, 106-108). Patients with IPF can develop ANCA antibodies in 5-10% of patients negative at diagnosis (62, 63, 86, 106, 107). In various studies including IPF patients, MPA appeared ranging from 1.7 to 25.7% of patients during the followup (63, 86, 109).

ILD occurs concurrently or before the onset of vasculitis in a large proportion of patients. In particular, ILD precedes vasculitis in 14–85% of patients, and appears simultaneously with other organ involvement in 36–67%. Onset of ANCA-associated vasculitis precedes the diagnosis of ILD only in 8–21% of

cases (46, 49, 50, 52, 59, 62, 63, 66, 92, 94, 106, 107, 110-113). The interval between ILD and vasculitis, mainly MPA, may be very broad, ranging from a few months to 12 years.

In 2018, Hozumi et al. retrospectively reviewed 305 consecutive patients initially diagnosed as IIPs, identifying at baseline 16 ANCA-MPO-positive subjects, while other 10 patients developed MPO-ANCA in a mean follow-up of 3.9 years, for an overall prevalence of 8.5% (114). Among the 26 MPO positive patients, only 9 developed MPA, with a 5-year cumulative incidence for MPA of 24.3%. Of interest, MPA was more frequent in patients previously diagnosed as IPF (6.2%) rather than other IIPs (1%) (114). Considering only patients with an initial diagnosis of IPF, 11.3% were MPO-ANCA-positive and 40% of these subsequently developed MPA (Fig. 4) (114).

In another retrospective study, 12 patients with MPO-ANCA/UIP were compared with 108 IPF/UIP patients (93). Although this study was limited, by the low number of patients in MPO-ANCA/UIP group, the authors observed no differences in clinical, laboratory, radiological and lung function features at baseline, except a higher percentage of BAL neutrophils in MPO/UIP group (p=0.02). Also, survival and frequency of acute exacerbations were the same between the 2 groups (93).

In two different North-American cohorts of IPF, ANCA were positive in 4% and 5.1% of cases, respectively. The 2 groups differed for the prevalence of PR3 antibodies; in the first, they were 57% (8/14 patients), while PR3 were recorded only in 2/20 patients (10%) in the other group. The comparison of clinical features between ANCA-positive and negative IPF patients showed only a prevalence of female sex in AN-CA-positive group, but no differences in severity of lung disease at enrolment. However, compared with ANCA-negative IPF, ANCA-positive patients were significantly more likely to have GGO and moderate/severe honeycombing (115).

Finally, patients with pulmonary fibrosis developing MPA had higher ANCA titres than those without vasculitis, suggesting a predictive value of ANCA on the appearance of vasculitis in IPF patients (63).

Conflicting data have been reported about the possible influence of ANCA on the survival of IPF patients. In fact, many authors described similar survival rates for patients positive or negative for ANCA (53, 62-64, 86, 93, 107). In particular, Zhao et al. observed no differences in survival rates at 1, 3 and 5 years between 73 MPA-UIP and 68 IPF patients (116). On the other hand, 5- and 10-year survival was significant lower in ANCA-positive patients in a large cohort of 504 patients with isolated pulmonary fibrosis (105). In this study, the main factors associated with increased mortality were PR3-ANCA, age >65 years and baseline DLCO <70% (105). Moreover, a correlation between ANCA titre and mortality has been reported by various authors (86). Nuzo showed a better survival in the low-titre (<50 EU) than high-titres (>50 EU) group in AN-CA-positive lung fibrosis (63).

Finally, an age >65 years at AAV diagnosis, an alveolar haemorrhage at the time of AAV diagnosis and an UIP pattern (compared to NSIP) were independent factors associated with shorter survival in AAV-ILD patients (100).

## Therapeutic approach to interstitial lung disease

Currently, only retrospective case series and a few case reports have been published and no controlled clinical trials have been performed for the treatment of ILD in patients with AAV-ILD or with IIP and isolated ANCA positivity (52, 59, 60, 65, 86, 93, 100, 105). Despite conflicting data, standard therapy for AAV is considered also as a possible treatment in patients with ILD and includes mainly systemic glucocorticoids, cyclophosphamide, rituximab, mycophenolate mofetil, methotrexate and azathioprine (5). A study on 49 AAV-ILD patients suggested a longer survival for patients treated with glucocorticoids in combination with cyclophosphamide or rituximab compared to glucocorticoids alone (60). On the other hand, immunosuppressants did not improve the prognosis of AAV-ILD in a recent study on 62 patients and also other reports confirmed the lack of effectiveness of immunosuppressants (52, 59, 65, 100)

In patients with ANCA-positive ILD without vasculitis, the therapeutic approach should not differ by IIP (117), although some authors suggest the use of immunosuppressive drugs in these patients for a supposed autoimmune aetiology of the disease. Of interest, despite some conflicting data, immunosuppressive therapy administered for ILD does not seem to reduce the risk of subsequent development of AAV (86, 93, 105).

Moreover, in patients with an UIP pattern, the histologic and radiologic similarities with IPF (41,96), as well as some common aetiopathogenetic background (90), may suggest the use of antifibrotic therapies, namely pirfenidone and nintedanib (118). Furthermore, given both the fibrotic and inflammatory aspects of AAV-ILD, a combination of immunosuppressive and antifibrotic drugs might be an opportunity for possible future therapeutic approaches (118).

A number of trials are currently evaluating the use of nintedanib and pirfenidone in patients with autoimmune fibrosing ILD other than IPF (119-124). Among them, the open-label study PIRFENI-VAS is ongoing (NCT03385668) (123) with the aims to evaluate the safety and the effectiveness of pirfenidone in patients with MPO-ANCA-positive pulmonary fibrosis with or without AAV. An empiric clinical management approach, proposed by the Mayo Clinic, consists in immunosuppressive therapy, according to therapeutic guideline for AAV, for patients with systemic vasculitis, as well as for patients with a NSIP pattern without vasculitis. In patients with a UIP pattern, but without vasculitis, immunosuppressive therapy is avoided and antifibrotic therapy may be considered (125).

In conclusion, a multidisciplinary approach including rheumatologist, pulmonologist, pathologist and radiologist and a careful evaluation of progression and severity of lung involvement, should guide the treatment decision; a "wait and see" approach can be proposed for non-symptomatic, non-progressive ILD patients.

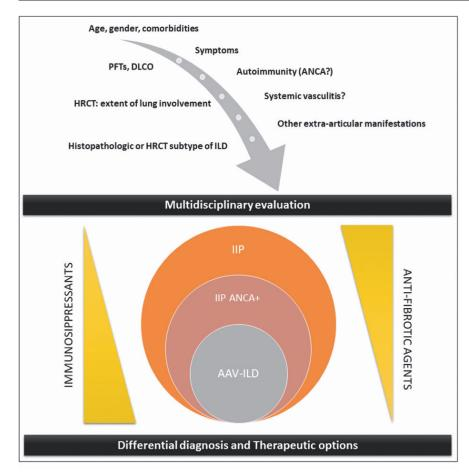

**Fig. 7.** Proposed framework for the management and treatment of ANCA-associated vasculits patients complicated by ILD. Therapeutic choice should derive by a multidisciplinary approach including rheumatologist, pulmonologist and radiologist. Use of immunosuppressants or, in selected patients, antifibrotic should be evaluated according to the activity and severity of vasculitic manifestations and ILD.

#### Proposal for patient management and treatment

The treatment of AAV-ILD should be tailored for each patient and multidisciplinary approach, including at least rheumatologist, pulmonologist and radiologist, is mandatory to optimise therapy and follow-up strategies. Early diagnosis, functional and radiologic follow-up of the lung involvement are necessary to identify patients with progressive disease (126, 127). In fact, the progression and the severity of ILD are the two main factors to be considered when a decision-making on treatment is requested. Patient's age, radiologic or histo-pathologic pattern of ILD and subjective symptoms should also be carefully evaluated (128, 129). Moreover, when considering therapeutic options for patients with vasculitis, both pulmonary and extra-thoracic disease manifestations need to be assessed

and taken into account (Fig. 7). Comorbidities should be also considered for their possible influence on the short and long-term safety of the treatment (diabetes mellitus, osteoporosis, etc.) (130). In such challenging condition, given the heterogeneity in disease presentation, the multiple manifestations that may be present, and the broad range of disease severity, coordinated care is essential.

In AAV-ILD patients, immunosuppressive drugs are usually the first choice. In particular, cyclophosphamide, mycophenolate mofetil, rituximab or azathioprine have been demonstrated efficacy on AAV and have also showed some evidence in ILD associated to rheumatic diseases (5, 131, 132).

According to the results of INBUILD study, in patients with fibrotic pattern of ILD and without significant activity of vasculitis, it is reasonable to propose the therapeutic strategies for IPF, namely antifibrotic agents such as pirfenidone and nintedanib (117, 119, 133). In patients with fibrotic, progressive ILD and active vasculitis, the results of INBUILD study and some previous observations suggest the possibility of a combination therapy with both immunosuppressants and anti-fibrotic agents (119, 134-136).

Finally, in asymptomatic patients with mild, non-progressive ILD, a "wait and see" approach is usually adopted (137).

#### Conclusions

The association between AAV and ILD is well-known, but not always investigated in these patients. Moreover, even if ILD significantly influence the prognosis and the quality of life of patients with AAV, ILD is not included in any activity or severity disease score proposed for AAV (namely BVAS, etc.), suggesting the need to review these scores in the light of the new knowledge on AAV-ILD (138).

On the other hand, a search for ANCA is not usually included in the diagnostic work-up of IIP. Interestingly, ANCA have not been included in the research criteria for interstitial pneumonia with autoimmune features (IPAF), because its association with vasculitis rather than connective tissue diseases (139), and the current criteria do not allow to exclude an IPF in ANCA-positive patients with pulmonary fibrosis (139). For all these reasons, ANCA should be investigated in all patients with IIP due to the possible significant prognostic implications, both on survival and on the risk of developing an AAV (46, 49, 51, 52, 59, 62, 63, 66, 92, 94, 104, 105, 108-111).

Waiting for the results of ongoing trials, the treatment of AAV-ILD remains an unmet clinical need. The evaluation of the single patient with a multidisciplinary approach including rheumatologist, pulmonologist, pathologist and radiologist is mandatory for a correct classification of these patients.

Finally, prospective *ad hoc* study should clarify the natural history of AAV-ILD and the role of ANCA positivity in patients with IIP, other than the better therapeutic approach for the different groups of patients.

#### References

- NAKAZAWA D, MASUDA S, TOMARU U, ISHIZU A: Pathogenesis and therapeutic interventions for ANCA-associated vasculitis. *Nat Rev Rheumatol* 2019; 15: 91-101.
- KALLENBERG CG: Key advances in the clinical approach to ANCA-associated vasculitis. *Nat Rev Rheumatol* 2014; 10: 484-93.
- CORRAL-GUDINO L, GONZÁLEZ-VÁZQUEZ E, CALERO-PANIAGUA I et al.: The complexity of classifying ANCA-associated small-vessel vasculitis in actual clinical practice: data from a multicenter retrospective survey. Rheumatol Int 2020; 40: 303-11.
- 4. LIONAKI S, BLYTH ER, HOGAN SL et al.: Classification of antineutrophil cytoplasmic autoantibody vasculitides: the role of antineutrophil cytoplasmic autoantibody specificity for myeloperoxidase or proteinase 3 in disease recognition and prognosis. Arthritis Rheum 2012; 64: 3452-62.
- YATES M, WATTS RA, BAJEMA IM et al.: EULAR/ERA-EDTA recommendations for the management of ANCA-associated vasculitis. Ann Rheum Dis 2016; 75: 1583-94.
- HOFFMAN GS, KERR GS, LEAVITT RY et al.: Wegener granulomatosis: an analysis of 158 patients. Ann Intern Med 1992; 116: 488-98.
- WATTS RA, LANE SE, BENTHAM G et al.: Epidemiology of systemic vasculitis: a tenyear study in the United Kingdom. Arthritis Rheum 2000; 43, 414-9.
- FRIES JF, HUNDER GG, BLOCH DA *et al.*: The American College of Rheumatology 1990 criteria for the classification of vasculitis: summary. *Arthritis Rheum* 1990; 33: 1135-6.
- LYNCH JP: Granulomatosis with polyangiitis (Wegener's Granulomatosis): evolving concepts in treatment. *Semin Respir Crit Care Med* 2018; 39: 434-58.
- ANANTHAKRISHNAN L, SHARMA N, KANNE JP: Wegener's granulomatosis in the chest: high-resolution CT findings. *AJR Am J Roentgenol* 2009; 192: 676-82.
- THICKETT DR, RICHTER AG, NATHANI N et al.: Pulmonary manifestations of antineutrophil cytoplasmic antibody (ANCA)positive vasculitis. *Rheumatology* (Oxford) 2006; 45: 261-8.
- LEE K, KIM T, FUJIMOTO K et al.: Thoracic manifestation of Wegener's granulomatosis: CT findings in 30 patients. *Eur Radiol* 2003; 13: 43-51.
- SEO J, IM JG, CHUNG J *et al.*: Pulmonary vasculitis: the spectrum of radiological findings. *Br J Radiol* 2000; 73: 1224-31.
- CORDIER JF, VALEYRE D, GUILLEVIN L et al.: Pulmonary Wegener's granulomatosis: a clinical and imaging study of 77 cases. Chest 1990; 97: 906-13.
- SHEEHAN RE, FLINT JD, MÜLLER NL: Computed tomography features of the thoracic manifestations of Wegener granulomatosis. *J Thorac Imaging* 2003; 18: 34-41.
- 16. FAUCI AS, HAYNES BF, KATZ P et al.: Wegener's granulomatosis: prospective clinical and therapeutic experience with 85 patients for 21 years. Ann Intern Med 1983; 98: 76-85.
- 17. NASSER M, COTTIN V: The respiratory system in autoimmune vascular diseases.

Respiration 2018; 96: 12-28.

- NASSER M, COTTIN V: Alveolar hemorrhage in vasculitis (primary and secondary). Semin Respir Crit Care Med 2018; 39: 482-93.
- WU EY, HERNANDEZ ML, JENNETTE JC et al.: Eosinophilic Granulomatosis with Polyangiitis: Clinical Pathology Conference and Review. J Allergy Clin Immunol Pract 2018; 6: 1496-504.
- ABRIL A: Churg-strauss syndrome: an update. Curr Rheumatol Rep 2011; 13: 489-95.
- COTTIN V, BEL E, BOTTERO P et al.: Respiratory manifestations of eosinophilic granulomatosis with polyangiitis (Churg-Strauss). Eur Respir J 2016; 48: 1429-41.
- REID AJ, HARRISON BD, WATTS RA *et al.*: Churg-Strauss syndrome in a district hospital. *QJM* 1998; 91: 219-29.
- CHUMBLEY LC, HARRISON EG JR, DERE-MEE RA: Allergic granulomatosis and angiitis (Churg-Strauss syndrome). Report and analysis of 30 cases. *Mayo Clin Proc* 1977; 52: 477-84.
- 24. LANHAM JG, ELKON KB, PUSEY CD et al.: Systemic vasculitis with asthma and eosinophilia: a clinical approach to the Churg-Strauss syndrome. *Medicine* (Baltimore) 1984; 63: 65-81.
- SIMON HU, ROTHENBERG ME, BOCHNER BS *et al.*: Refining the definition of hypereosinophilic syndrome. *J Allergy Clin Immunol* 2010; 126: 45-9.
- CHOI YH, IM JG, HAN BK *et al.*: Thoracic manifestation of Churg-Strauss syndrome: radiologic and clinical findings. *Chest* 2000; 117: 117-24.
- CORDIER JF, COTTIN V, KHOUATRA C et al.: Hypereosinophilic obliterative bronchiolitis: a distinct, unrecognised syndrome. Eur Respir J 2013; 41: 1126-34.
- VALENT P, KLION AD, HORNY HP et al.: Contemporary consensus proposal on criteria and classification of eosinophilic disorders and related syndromes. J Allergy Clin Immunol 2012; 130: 607-12.e9.
- 29. COTTIN V: Eosinophilic Lung Diseases. Clin Chest Med 2016; 37: 535-56.
- WU EY, HERNANDEZ ML, JENNETTE JC et al.: Eosinophilic Granulomatosis with Polyangiitis: Clinical Pathology Conference and Review. J Allergy Clin Immunol Pract 2018; 6: 1496-504.
- NGUYEN Y, GUILLEVIN L: Eosinophilic Granulomatosis with Polyangiitis (Churg-Strauss). Semin Respir Crit Care Med 2018; 39: 471-81.
- 32. JENNETTE JC, FALK RJ, BACON PA et al.: 2012 revised International Chapel Hill Consensus Conference Nomenclature of Vasculitides. Arthritis Rheum 2013; 65: 1-11.
- 33. FUJIMOTO S, WATTS RA, KOBAYASHI S et al.: Comparison of the epidemiology of antineutrophil cytoplasmic antibody-associated vasculitis between Japan and the U.K. Rheumatology (Oxford) 2011; 50: 1916-20.
- 34. NILSEN AT, KARLSEN C, BAKLAND G et al.: Increasing incidence and prevalence of ANCA-associated vasculitis in Northern Norway. *Rheumatology* (Oxford) 2019; 20: pii: kez597.
- 35. KARRAS A: Microscopic polyangiitis: new insights into pathogenesis, clinical features

and therapy. Semin Respir Crit Care Med 2018; 39: 459-64.

- VILLIGER PM, GUILLEVIN L: Microscopic polyangiitis: clinical presentation. *Autoimmun Rev* 2010; 9: 812-9.
- 37. DE PROST N, PARROT A, PICARD C et al.: Diffuse alveolar haemorrhage: factors associated with in-hospital and long-term mortality. *Eur Respir J* 2010; 35: 1303-11.
- CASTAÑER E, ALGUERSUARI A, GALLAR-DO X *et al.*: When to suspect pulmonary vasculitis: radiologic and clinical clues. *Radiographics* 2010; 30: 33-53.
- PRIMACK SL, MILLER RR, MÜLLER NL: Diffuse pulmonary hemorrhage: clinical, pathologic, and imaging features. AJR Am J Roentgenol 1995; 164: 295-300.
- FERAGALLI B, MANTINI C, SPERANDEO M et al.: The lung in systemic vasculitis: radiological patterns and differential diagnosis. Br J Radiol 2016; 89: 20150992.
- 41. SUZUKI A, SAKAMOTO S, KUROSAKI A et al.: for Japan Research Committee of the Ministry of Health, Labour, and Welfare for Intractable Vasculitis and Research Committee of Intractable Renal Disease of the Ministry of Health, Labour, and Welfare of Japan: Chest High-Resolution CT Findings of Microscopic Polyangiitis: A Japanese First Nationwide Prospective Cohort Study. AJR Am J Roentgenol 2019; 11: 1-11.
- 42. DE LASSENCE A, FLEURY-FEITH J, ESCUDI-ER E et al.: Alveolar hemorrhage. Diagnostic criteria and results in 194 immunocompromised hosts. Am J Respir Crit Care Med 1995; 151: 157-63.
- 43. CORDIER JF: A lung biopsy is unnecessary in the management of ANCA-positive patients with chest-roentgenographic abnormalities. *Sarcoidosis Vasc Diffuse Lung Dis* 1999; 13: 235-7.
- 44. CARTIN-CEBA R, DIAZ-CABALLERO L, AL-QADI MO et al.: Diffuse alveolar hemorrhage secondary to antineutrophil cytoplasmic antibody-associated vasculitis: predictors of respiratory failure and clinical outcomes. Arthritis Rheumatol 2016; 68: 1467-76.
- 45. THOMPSON GE, SPECKS U: Update on the management of respiratory manifestations of the antineutrophil cytoplasmic antibodies-associated vasculitides. *Clin Chest Med* 2019; 40: 573-82.
- 46. FERNANDEZ CASARES M, GONZALEZ A, FIELLI M et al.: Microscopic polyangiitis associated with pulmonary fibrosis. Clin Rheumatol 2015; 34: 1273-7.
- 47. MOHAMMAD AJ, MORTENSEN KH, BABAR J et al.: Pulmonary involvement in antineutrophil cytoplasmic antibodies (ANCA)-associated vasculitis: the influence of ANCA subtype. J Rheumatol 2017; 44: 1458-67.
- 48. HRUSKOVA Z, CASIAN AL, KONOPASEK P et al.: Long-term outcome of severe alveolar haemorrhage in ANCA-associated vasculitis: a retrospective cohort study. Scand J Rheumatol 2013; 42: 211-4.
- 49. NADA AK, TORRES VE, RYU JH et al.: Pulmonary fibrosis as an unusual clinical manifestation of a pulmonary-renal vasculitis in elderly patients. *Mayo Clin Proc* 1990; 65: 847-56.
- 50. ARIMURA Y, MINOSHIMA S, TANAKA U et

*al.*: Pulmonary involvement in patients with myeloperoxidase specific-antineutrophil cytoplasmic antibody. *Ryumachi* 1995; 35: 46-55.

- TZELEPIS GE, KOKOSI M, TZIOUFAS A et al.: Prevalence and outcome of pulmonary fibrosis in microscopic polyangiitis. Eur Respir J 2010; 36: 116-21.
- 52. ARULKUMARAN N, PERISELNERIS N, GASKIN G et al.: Interstitial lung disease and ANCA-associated vasculitis: a retrospective observational cohort study. *Rheumatology* (Oxford) 2011; 50: 2035-43.
- 53. KATSUMATA Y, KAWAGUCHI Y, YAMANAKA H: Interstitial lung disease with ANCA-associated Vasculitis. *Clin Med Insights Circ Respir Pulm Med* 2015; 9: 51-6.
- 54. HIRAYAMA K, KOBAYASHI M, USUI J et al.: Pulmonary involvements of anti-neutrophil cytoplasmic autoantibody-associated renal vasculitis in Japan. *Nephrol Dial Transplant* 2015; 30: i83-93.
- KATSUYAMA T, SADA KE, MAKINO H: Current concept and epidemiology of systemic vasculitides. *Allergol Int* 2014; 63: 505-13.
- 56. FURUTA S, CHAUDHRY AN, HAMANO Y et al.: Comparison of phenotype and outcome in microscopic polyangiitis between Europe and Japan. J Rheumatol 2014; 41: 325-33.
- AZUMAA, HAGIWARAK, KUDOH S: Basis of acute exacerbation of idiopathic pulmonary fibrosis in Japanese patients. *Am J Respir Crit Care Med* 2008; 177: 1397-8.
- WATTS RA, SCOTT DG, JAYNE DR *et al.*: Renal vasculitis in Japan and the UK - are there differences in epidemiology and clinical phenotype? *Nephrol Dial Transplant* 2008; 23: 3928-31.
- 59. HERVIER B, PAGNOUX C, AGARD C et al.: Vasculitis study, pulmonary fibrosis associated with ANCA-positive vasculitides. Retrospective study of 12 cases and review of the literature. Ann Rheum Dis 2009; 68: 404-7.
- 60. COMARMOND C, CRESTANI B, TAZI A *et al.*: Pulmonary fibrosis in antineutrophil cytoplasmic antibodies (ANCA)-associated vasculitis: a series of 49 patients and review of the literature. *Medicine* (Baltimore) 2014; 93: 340-9.
- CHEN M, YU F, ZHANG Y, ZHAO MH: Antineutrophil cytoplasmic autoantibody-associated vasculitis in older patients. *Medicine* (Baltimore) 2008; 87: 203-9.
- FOULON G, DELAVAL P, VALEYRE D et al.: ANCA-associated lung fibrosis: analysis of 17 patients. *Respir Med* 2008; 102: 1392-8.
- 63. NOZU T, KONDO M, SUZUKI K, TAMAOKI J, NAGAI A: A comparison of the clinical features of ANCA-positive and ANCA-negative idiopathic pulmonary fibrosis patients. *Respiration* 2009; 77: 407-15.
- 64. HOZUMI H, ENOMOTO N, OYAMA Y *et al.*: Clinical implication of proteinase-3-antineutrophil cytoplasmic antibody in patients with idiopathic interstitial pneumonias. *Lung* 2016; 194: 235-42.
- 65. HOMMA S, MATSUSHITA H, NAKATA K: Pulmonary fibrosis in myeloperoxidase antineutrophil cytoplasmic antibody-associated vasculitides. *Respirology* 2004; 9: 190-6.
- 66. FLORES-SUÁREZ LF, RUIZ N, SALDAR-RIAGA RIVERA LM, PENSADO L: Reduced survival in microscopic polyangiitis patients

with pulmonary fibrosis in a respiratory referral centre. *Clin Rheumatol* 2015; 34: 1653-4.

- ESCHUN GM, MINK SN, SHARMA S: Pulmonary interstitial fibrosis as a presenting manifestation in perinuclear antineutrophilic cytoplasmic antibody microscopic polyangiitis. *Chest* 2003; 123: 297-301.
- HIROMURA K, NOJIMA Y, KITAHARA T *et al.*: Four cases of anti-myeloperoxidase antibody-related rapidly progressive glomerulonephritis during the course of idiopathic pulmonary fibrosis. *Clin Nephrol* 2000; 53: 384-9.
- 69. NAKABAYASHI K, ARIMURA Y, YOSHIHARA K et al.: Classification of clinical subtypes, patient survival, kidney prognosis, and relapse in patients with MPO-ANCA-associated vasculitis: a single-center experience. *Mod Rheumatol* 2009; 19: 420-6.
- NAKABAYASHI K, FUJIOKA Y, NAGASAWA T et al.: Dual myeloperoxidase-antineutrophil cytoplasmic antibody- and antiglomerular base-ment membrane antibody-positive cases associated with prior pulmonary fibrosis: a report of four cases. *Clin Exp Nephrol* 2011; 15: 226-34.
- 71. SHIRAKI A, ANDO M, SHINDOH J et al.: Prevalence of myeloperoxidase-anti-neutrophil cytoplasmic antibody (MPO-ANCA) in patients with interstitial pneumonia. *Nihon Kokyuki Gakkai Zasshi* 2007; 45: 921-6.
- 72. STREHO M, SABLE-FOURTASSOU R, BRION MC et al.: Churg-Strauss syndrome and pulmonary fibrosis: an unusual association. Presse Med 2006; 35: 1259-62.
- 73. BIRNBAUM J, DANOFF S, ASKIN FB, STONE JH: Microscopic polyangiitis presenting as a "pulmonary-muscle" syndrome: is subclinical alveolar hemorrhage the mechanism of pulmonary fibrosis? *Arthritis Rheum* 2007; 56: 2065-71.
- 74. PINETON DE CHAMBRUN M, NUNES H, BROCHERIOU I, HERTIG A: Idiopathic lung fibrosis and antimyeloperoxidase glomerulonephritis: the tree that hides the forest. BMC Pulm Med 2015; 15: 130.
- 75. SCHNABEL A, REUTER M, CSERNOK E, RICHTER C, GROSS WL: Subclinical alveolar bleeding in pulmonary vasculitides: correlation with indices of disease activity. *Eur Respir J* 1999; 14: 118-24.
- BUSCHMAN DL, BALLARD R: Progressive massive fibrosis associated with idiopathic pulmonary hemosiderosis. *Chest* 1993; 104: 293-5.
- 77. CORRIN B, JAGUSCH M, DEWAR A et al.: Fine structural changes in idiopathic pulmonary haemosiderosis. J Pathol 1987; 153: 249-56.
- FOUCHER P, HEERINGA P, PETERSEN AH et al.: Antimyeloperoxidase-associated lung disease. An experimental model. Am J Respir Crit Care Med 1999; 160: 987-94.
- 79. GUILPAIN P, CHEREAU C, GOULVESTRE C *et al.*: The oxidation induced by antimyeloperoxidase antibodies triggers fibrosis in microscopic polyangiitis. *Eur Respir J* 2011; 37: 1503-13.
- FLAHERTY KR, THWAITE EL, KAZEROONI EA *et al.*: Radiological versus histological diagnosis in UIP and NSIP: survival implications. *Thorax* 2003; 58: 143-8.

- CHRYSANTHOPOULOU A, MITROULIS I, AP-OSTOLIDOU E *et al.*: Neutrophil extracellular traps promote differentiation and function of fibroblasts. *J Pathol* 2014; 233: 294-307.
- 82. YOSHIDA M, YAMADA M, SUDO Y et al.: Myeloperoxidase anti-neutrophil cytoplasmic antibody affinity is associated with the formation of neutrophil extracellular traps in the kidney and vasculitis activity in myeloperoxidase anti-neutrophil cytoplasmic antibody-associated microscopic polyangiitis. Nephrology (Carlton) 2016; 21: 624-9.
- 83. TRAVIS WD, HOFFMAN GS, LEAVITT RY, PASS HI, FAUCI AS: Surgical pathology of the lung in Wegener's granulomatosis. Review of 87 open lung biopsies from 67 patients. Am J Surg Pathol 1991; 15: 315-33.
- VANCHERI C, GAULDIE J, BIENENSTOCK J et al.: Human lung fibroblast-derived granulocyte-macrophage colony stimulating factor (GM- CSF) mediates eosinophil survival in vitro. Am J Respir Cell Mol Biol 1989; 1: 289-95.
- PETERSON MW, MONICK M, HUNNING-HAKE GW: Prognostic role of eosinophils in pulmonary fibrosis. *Chest* 1987; 92: 51-6.
- 86. ANDO M, MIYAZAKI E, ISHII T et al.: Incidence of myeloperoxidase anti-neutrophil cytoplasmic antibody positivity and microscopic polyangitis in the course of idiopathic pulmonary fibrosis. *Respir Med* 2013; 107: 608-15.
- BORIE R, CRESTANI B: Antineutrophil cytoplasmic antibody-associated lung fibrosis. *Semin Respir Crit Care Med* 2018; 39: 465-470.
- 88. CHURG A, ZAY K, SHAY S *et al.*: Acute cigarette smoke- induced connective tissue breakdown requires both neutrophils and macrophage metalloelastase in mice. *Am J Respir Cell Mol Biol* 2002; 27: 368-74.
- 89. NAMBA N, KAWASAKI A, SADA KE et al.: Association of MUC5B promoter polymorphism with interstitial lung disease in myeloperoxidase-antineutrophil cytoplasmic antibody-associated vasculitis. Ann Rheum Dis 2019; 78: 1144-6.
- 90. LEE MG, LEE YH: A meta-analysis examining the association between the MUC-5Brs35705950 T/G polymorphism and susceptibility to idiopathic pulmonary fibrosis. *Inflamm Res* 2015; 64: 463-70.
- 91. JUGE PA, LEE JS, EBSTEIN E *et al.*: MUC5B promoter variant and rheumatoid arthritis with interstitial lung disease. *N Engl J Med* 2018; 379: 2209-19.
- 92. YU AP, CHANG JX, LIU YJ, QU QR: Computed tomography image analysis before and after treatment of anti-neutrophil cytoplasmic antibody-associated pulmonary interstitial fibrosis in 8 patients. *Clin Ther* 2014; 36: 2064-71.
- 93. HOSODA C, BABA T, HAGIWARA E et al.: Clinical features of usual interstitial pneumonia with anti-neutrophil cytoplasmic antibody in comparison with idiopathic pulmonary fibrosis. *Respirology* 2016; 21: 920-6.
- 94. HUANG H, WANG YX, JIANG CG et al.: A retrospective study of microscopic polyangiitis patients presenting with pulmonary fibrosis in China. BMC Pulm Med 2014; 14: 8.
- 95. HOMMA S, SUZUKI A, SATO K: Pulmonary involvement in ANCA-associated vasculitis

from the view of the pulmonologist. *Clin Exp Nephrol* 2013; 17: 667-71.

- 96. ALBA MA, FLORES-SUÁREZ LF, HENDER-SON AG et al.: Interstital lung disease in ANCA vasculitis. Autoimmun Rev 2017; 16: 722-9.
- HUNNINGHAKE GM: Interstitial lung abnormalities: erecting fences in the path towards advanced pulmonary fibrosis. *Thorax* 2019; 74: 506-11.
- 98. YAMAGATA M, IKEDA K, TSUSHIMA K et al.: Prevalence and responsiveness to treatment of lung abnormalities on chest computed tomography in patients with microscopic polyangiitis: a multicenter, longitudinal, retrospective study of one hundred fifty consecutive hospital-based Japanese patients. *Arthritis Rheum* 2016; 68: 713-23.
- 99. ANDO Y, OKADA F, MATSUMOTO S, MORI H: Thoracic manifestation of myeloperoxidaseantineutrophil cytoplasmic antibody (MPO-ANCA)-related disease. CT findings in 51 patients. J Comput Assist Tomogr 2004; 28: 710-6.
- 100. MAILLET T, GOLETTO T, BELTRAMO G et al.: French Vasculitis Study Group (FVSG): Usual interstitial pneumonia in ANCA-associated vasculitis: A poor prognostic factor. J Autoimmun 2020; 106: 102338.
- 101. TZOUVELEKIS A, ZACHARIS G, OIKONO-MOU A et al.: Combined pulmonary fibrosis and emphysema associated with microscopic polyangiitis. Eur Respir J 2012; 40: 505-7.
- 102. GOCHO K, SUGINO K, SATO K, HASEGAWA C, UEKUSA T, HOMMA S: Microscopic polyangiitis preceded by combined pulmonary fibrosis and emphysema. *Respir Med Case Rep* 2015; 15: 128-32.
- 103. BOOTH AD, ALMOND MK, BURNS A *et al.*: Outcome of ANCA-associated renal vasculitis: a 5-year retrospective study. *Am J Kidney Dis* 2003; 41: 776-84.
- 104. SCHIRMER JH, WRIGHT MN, VONTHEIN R et al.: Clinical presentation and long-term outcome of 144 patients with microscopic polyangiitis in a monocentric German cohort. *Rheumatology* (Oxford) 2016; 55: 71-9.
- 105. BECKER-MEROK A, NOSSENT JC, RITLAND N: Fibrosing alveolitis predating microscopic polyangiitis. *Scand J Rheumatol* 1999; 28: 254-6.
- 106. KONO M, NAKAMURA Y, ENOMOTO N et al.: Usual interstitial pneumonia preceding collagen vascular disease: a retrospective case control study of patients initially diagnosed with idiopathic pulmonary fibrosis. PLoS One 2014; 9: e94775.
- 107. KAGIYAMA N, TAKAYANAGI N, KANAUCHI T, ISHIGURO T, YANAGISAWA T, SUGITA Y: Antineutrophil cytoplasmic antibody-positive conversion and microscopic polyangiitis development in patients with idiopathic pulmonary fibrosis. *BMJ Open Respir Res* 2015; 2: e000058.
- 108. TANAKA T, OTANI K, EGASHIRA R et al.: Interstitial pneumonia associated with MPO-ANCA: clinicopathological features of nine patients. *Respir Med* 2012; 106: 1765-70.
- 109. KANG BH, PARK JK, ROH JH et al.: Clinical significance of serum autoantibodies in idiopathic interstitial pneumonia. J Korean Med Sci 2013; 28: 731-7.
- 110. SOUID M, TERKI NH, NOCHY D, HILLION D:

Myeloperoxidase anti-neutrophil cytoplasmic autoantibodies (MPO-ANCA)-related rapidly progressive glomerulonephritis (RPGN) and pulmonary fibrosis (PF) with dissociated evolution. *Clin Nephrol* 2001; 55: 337-8.

- 111. ELEFTHERIOU D, KATSENOS S, ZORBAS S, GRIVEAS I, PSATHAKIS K: Pulmonary fibrosis presenting as an early manifestation of microscopic polyangiitis. *Monaldi Arch Chest Dis* 2012; 77: 141-4.
- 112. GAUDIN PB, ASKIN FB, FALK RJ, JENNETTE JC: The pathologic spectrum of pulmonary lesions in patients with anti-neutrophil cytoplasmic autoantibodies specific for antiproteinase 3 and anti-myeloperoxidase. Am J Clin Pathol 1995; 104: 7-16.
- 113. FLORES-SUAREZ LF: Limited pulmonary MPA, a new MPA entity? A rheumatologist's perspective. *Clin Exp Nephrol* 2013; 17: 672-5.
- 114. HOZUMI H, OYAMA Y, YASUI H et al.: Clinical significance of myeloperoxidase-antineutrophil cytoplasmic antibody in idiopathic interstitial pneumonias. PLoS One 2018; 21: e0199659.
- 115. LIU GY, VENTURA IB, ACHTAR-ZADEH N et al.: Prevalence and clinical significance of antineutrophil cytoplasmic antibodies in north american patients with idiopathic pulmonary fibrosis. Chest 2019; 156: 715-23.
- 116. ZHAO W, DAI H, LIU Y et al.: Clinical features and prognosis of microscopic polyangiitis with usual interstitial pneumonia compared with idiopathic pulmonary fibrosis. Clin Respir J 2019; 13: 460-6.
- 117. RAGHU G, ROCHWERG B, ZHANG Y et al.: An Official ATS/ERS/JRS/ALAT Clinical Practice Guideline: Treatment of Idiopathic Pulmonary Fibrosis. An Update of the 2011 Clinical Practice Guideline. Am J Respir Crit Care Med 2015; 192: e3-19.
- 118. MORISSET J, LEE JS: New trajectories in the treatment of interstitial lung disease: treat the disease or treat the underlying pattern? *Curr Opin Pulm Med* 2019; 25: 442-9.
- 119. FLAHERTY KR, WELLS AU, COTTIN V et al.: Nintedanib in progressive fibrosing interstitial lung diseases. N Engl J Med 2019; 381: 1718-27.
- 120. BEHR J, NEUSER P, PRASSE A et al.: Exploring efficacy and safety of oral Pirfenidone for progressive, non-IPF lung fibrosis (RE-LIEF) - a randomized, double blind, placebo-controlled, parallel group, multi-center, phase II trial. BMC Pulm Med 2017; 17: 122.
- 121. SOLOMON JJ, DANOFF SK, GOLDBERG HJ et al.: Trail Network. The design and rationale of the Trail1 trial: a randomized doubleblind phase 2 clinical trial of pirfenidone in rheumatoid arthritis-associated interstitial lung disease. Adv Ther 2019; 36: 3279-87.
- 122. MAHER TM, CORTE TJ, FISCHER A *et al.*: Pirfenidone in patients with unclassifiable progressive fibrosing interstitial lung disease: design of a double-blind, randomised, placebo-controlled phase II trial. *BMJ Open Resp Res* 2018; 5: e000289.
- 123. LONDON J, AIT EL GHAZ S: Pilot study of pirfenidone in pulmonary fibrosis with antimyeloperoxydase antibodies (PIRFENI-VAS). https://clinicaltrials.gov/ct2/show/ NCT03385668 Date last updated: March 19, 2018. Date last accessed: May 21, 2018.

- 124. BAUGHMAN RP, REEVES R: Pirfenidone for Progressive Fibrotic Sarcoidosis (PirFS). https://clinicaltrials.gov/ct2/show/ NCT03260556.
- 125. THOMPSON GE, SPECKS U: Update on the management of respiratory manifestations of the antineutrophil cytoplasmic antibodies-associated vasculitides. *Clin Chest Med* 2019; 40: 573-82.
- 126. KOLB M, VAŠÁKOVÁ M: The natural history of progressive fibrosing interstitial lung Diseases. *Respir Res* 2019; 20: 57.
- 127. COTTIN V, HIRANI NA, HOTCHKIN DL et al.: Presentation, diagnosis and clinical course of the spectrum of progressive-fibrosing interstitial lung diseases. Eur Respir Rev 2018; 27: 180076.
- 128. WONG AW, RYERSON CJ, GULER SA: Progression of fibrosing interstitial lung disease. *Respir Res* 2020; 21: 32.
- 129. WUYTS WA, WIJSENBEEK M, BONDUE B *et al.*: Idiopathic pulmonary fibrosis: best practice in monitoring and managing a relentless fibrotic disease. *Respiration* 2020; 99: 73-82.
- 130. MARGARITOPOULOS GA, ANTONIOU KM, WELLS AU: Comorbidities in interstitial lung diseases. *Eur Respir Rev* 2017; 26: 160027.
- 131. VACCHI C, SEBASTIANI M, CASSONE G et al.: Therapeutic options for the treatment of interstitial lung disease related to connective tissue diseases. A narrative review. J Clin Med 2020; 9: E407.
- 132. CASSONE G, MANFREDI A, VACCHI C et al.: Treatment of rheumatoid arthritis-associated interstitial lung disease: lights and shadows. *J Clin Med* 2020; 9: E1082.
- 133. COLLINS BF, RAGHU G: Antifibrotic therapy for fibrotic lung disease beyond idiopathic pulmonary fibrosis. *Eur Respir Rev* 2019; 28: 190022.
- 134. VACCHI C, MANFREDI A, CASSONE G et al.: Combination therapy with nintedanib and sarilumab for the management of rheumatoid arthritis related interstitial lung disease. *Case Rep Med* 2020; 2020: 6390749.
- 135. Scleroderma Lung Study III Combining Pirfenidone With Mycophenolate (SLSIII). ClinicalTrials.gov Identifier: NCT03221257. Available online: https://clinicaltrials.gov/ ct2/show/NCT03221257 (accessed on 22 February 2020)
- 136. MONTANTE A, LE BRAS A, PAGNOUX C et al.: Cost-effectiveness of rituximab versus azathioprine for maintenance treatment in antineutrophil cytoplasmic antibody-associated vasculitis. *Clin Exp Rheumatol* 2019; 37 (Suppl. 117): S137-43.
- 137. ANTONELOU M, PEREA ORTEGA L, HARVEY J, SALAMA AD: Anti-myeloperoxidase antibody positivity in patients without primary systemic vasculitis. *Clin Exp Rheumatol* 2019; 37 (Suppl. 117): S86-9.
- 138. LUQMANI RA, BACON PA, MOOTS RJ et al.: Birmingham Vasculitis Activity Score (BVAS) in systemic necrotizing vasculitis. QJM 1994; 87: 671-8.
- 139. FISCHER A, ANTONIOU KM, BROWN KK et al.: An official European Respiratory Society/American Thoracic Society research statement: interstitial pneumonia with autoimmune features. Eur Respir J 2015; 46: 976-87.