



Innovative Molecular Imaging for Clinical Research, Therapeutic Stratification, and Nosography in Neuroscience

Marie Beaurain^{1,2*}, Anne-Sophie Salabert^{1,2}, Maria Joao Ribeiro^{3,4,5}, Nicolas Arlicot^{3,4,5}, Philippe Damier⁶, Florence Le Jeune⁷, Jean-François Demonet⁸ and Pierre Payoux^{1,2}

¹ CHU de Toulouse, Toulouse, France, ² ToNIC, Toulouse NeuroImaging Center, Inserm U1214, Toulouse, France, ³ UMR 1253, iBrain, Université de Tours, Inserm, Tours, France, ⁴ Inserm CIC 1415, University Hospital, Tours, France, ⁶ CHRU Tours, Tours, France, ⁶ Inserm U913, Neurology Department, University Hospital, Nantes, France, ⁷ Centre Eugène Marquis, Rennes, France, ⁸ Leenards Memory Centre, Department of Clinical Neuroscience, Centre Hospitalier Universitaire Vaudois, Lausanne, Switzerland

OPEN ACCESS

Edited by:

Samer Ezziddin, Saarland University, Germany

Reviewed by:

Puja Panwar Hazari, Institute of Nuclear Medicine & Allied Sciences (DRDO), India Anupama Datta, Defence Research and Development Organisation (DRDO), India

> *Correspondence: Marie Beaurain marie.beaurain@inserm.fr

Specialty section:

This article was submitted to Nuclear Medicine, a section of the journal Frontiers in Medicine

Received: 26 February 2019 Accepted: 01 November 2019 Published: 27 November 2019

Citation:

Beaurain M, Salabert A-S, Ribeiro MJ, Arlicot N, Damier P, Le Jeune F, Demonet J-F and Payoux P (2019) Innovative Molecular Imaging for Clinical Research, Therapeutic Stratification, and Nosography in Neuroscience. Front. Med. 6:268. doi: 10.3389/fmed.2019.00268 Over the past few decades, several radiotracers have been developed for neuroimaging applications, especially in PET. Because of their low steric hindrance, PET radionuclides can be used to label molecules that are small enough to cross the blood brain barrier, without modifying their biological properties. As the use of 11C is limited by its short physical half-life (20 min), there has been an increasing focus on developing tracers labeled with 18F for clinical use. The first such tracers allowed cerebral blood flow and glucose metabolism to be measured, and the development of molecular imaging has since enabled to focus more closely on specific targets such as receptors, neurotransmitter transporters, and other proteins. Hence, PET and SPECT biomarkers have become indispensable for innovative clinical research. Currently, the treatment options for a number of pathologies, notably neurodegenerative diseases, remain only supportive and symptomatic. Treatments that slow down or reverse disease progression are therefore the subject of numerous studies, in which molecular imaging is proving to be a powerful tool. PET and SPECT biomarkers already make it possible to diagnose several neurological diseases in vivo and at preclinical stages, yielding topographic, and quantitative data about the target. As a result, they can be used for assessing patients' eligibility for new treatments, or for treatment follow-up. The aim of the present review was to map major innovative radiotracers used in neuroscience, and explain their contribution to clinical research. We categorized them according to their target: dopaminergic, cholinergic or serotoninergic systems, β-amyloid plaques, tau protein, neuroinflammation, glutamate or GABA receptors, or α-synuclein. Most neurological disorders, and indeed mental disorders, involve the dysfunction of one or more of these targets. Combinations of molecular imaging biomarkers can afford us a better understanding of the mechanisms underlying disease development over time, and contribute to early detection/screening, diagnosis, therapy delivery/monitoring, and treatment follow-up in both research and clinical settings.

Keywords: molecular imaging, clinical research, neurology, psychiatry, PET, SPECT

INTRODUCTION

Molecular imaging is the visualization, characterization, and measurement of biological processes at the molecular and cellular levels in humans and other living systems (1). Over the past few years, rapid improvement in molecular imaging has led to gain in specificity and quantification helpful for early diagnosis and disease follow-up, particularly within the field of neurology. A key advantage of *in vivo* molecular imaging is its ability to identify pathological processes without the need for invasive biopsies or surgical procedures (2).

This imaging technique is currently performed with positron emission tomography (PET) and single-photon emission tomography (SPECT). Several PET and SPECT radiotracers have been developed for neuroimaging applications. The first ones, namely 123I-labeled amines, 99mTchexamethylpropyleneamine-oxime (99mTc-HMPAO), and 99mTc-ethyl cysteinate dimer (99mTc-ECD), were developed in the 1990s to measure regional cerebral blood flow in the presurgical evaluation of patients with refractory partial epilepsy (3). The 2000s saw the advent of PET with the use of fluorine-18 fluorodeoxyglucose ([18F]FDG) in clinical routine, for the assessment of cerebral glucose metabolism. As such, it has also been used in the preoperative evaluation of partial epilepsy, but its indications equally include the early diagnosis and differential diagnosis of dementing disorders, differential diagnosis of cerebral space-occupying lesions, detection of viable tumor tissue (recurrence), non-invasive grading, and differentiation between Parkinson's disease and atypical Parkinsonian syndromes (4).

During the past decade, advances in molecular imaging have enabled scientists to focus on specific brain targets, such as receptors, neurotransmitter transporters, or abnormal protein deposits. There are a growing number of radiotracers, which are regarded as valuable tools for many medical imaging applications, including early detection, diagnosis, and treatment follow-up (2). New imaging biomarkers (e.g., amyloid peptide) allow for the diagnosis of neurological diseases at an early stage, thus contributing to the emergence of the concept of preclinical disease (5, 6). Several PET and SPECT radiotracers are used for both routine clinical applications and research that aim to improve the prevention, diagnosis and treatment of brain diseases. For instance, molecular imaging biomarkers can be used for treatment follow-up, or for selecting patients to be included in clinical trials, or for exploring the neurobiological underpinnings of disease progression.

The aim of the present review was to map out the main innovative radiotracers used in neurology, and explain their role in clinical research. We did not explore 11C-labeled tracers in any depth, as they are not widely used for clinical purposes, owing to their short half-life (20 min). We classified the radiotracers according to their target.

DOPAMINERGIC SYSTEM

Today, the main class of radiotracers targeting neurotransmission is the one that enables the dopaminergic pathways to be explored (7). These molecules allow for the

imaging of nigrostriatal neurons and dopamine receptors. They are used as PET or SPECT radiotracers and assist with the diagnosis of Parkinson's disease (PD), other Parkinsonian syndromes, and Lewy body dementia (LBD) (8).

The first radiotracer to be introduced for the non-invasive assessment of nigrostriatal terminals was [18F]-DOPA in 1983 (9). This radiotracer reflects the activity of aromatic amino acid decarboxylase (AADC), an enzyme that converts L-DOPA to dopamine, through its subsequent accumulation in the dopamine neurons (10). Striatal F-DOPA uptake has been found to be closely related to the nigral cell count (11), except at the beginning of the disease as a consequence of functional compensation (F-DOPA uptake is preserved while motor symptoms can be already presents) (12). This molecule has a history of more than 30 years in clinical research and for the diagnosis of PD. However, in the past decade, the clinical practice led to prefer instead tracers targeting the plasma membrane dopamine transporter (DAT). The latter is easier to use and has a high sensitivity for detecting presynaptic dopaminergic degeneration at early-stage of PD. F-DOPA has recently regained interest in the context of regenerative therapy for PD such as the implantation of dopamine cells or the infusion of drugs with regenerating effects into the striatum (13, 14). The purpose of this therapy is to regenerate the dopaminergic presynaptic function by converting L-DOPA to dopamine. In that cases, DAT tracers are considered to be less relevant for measuring therapeutic response than F-DOPA.

As mentioned above, the second presynaptic dopaminergic target is the DAT, located on dopamine nerve cell terminals. In contrast to the AADC, the DAT is only expressed within dopamine neurons. However, the ligands used for its imaging may also bind to related transporters, such as the serotonine reuptake transporter (SERT) or the norepinephrine reuptake transporter (10). In SPECT imaging, several radiotracers have been developed. The most commonly used are the two cocaine derivatives: [123I]-BCIT and [123I]-FPCIT (8). Compared with [123I]-BCIT, [123I]-FPCIT has better selectivity for DAT vs. SERT, and due to its lower DAT affinity, it has better kinetic properties, with a striatal peak time at 148 min after intravenous injection (15). Although direct comparison of FP-CIT SPECT and F-DOPA PET has shown that both FP-CIT SPECT scans and F-DOPA PET scans are able to distinguish patients with PD from healthy controls with high levels of sensitivity and specificity, the decrease in [123I]-BCIT binding more closely mirrors the reduction in dopaminergic neurons than the decrease in F-DOPA uptake does, suggesting that β -CIT binding is a better index of dopaminergic neuron loss (16). These different sensitivity of the two tracers to a reduction in dopamine transmission is linked to differing degrees of decrease in the striatal uptake of the two tracers, with less striatal FP-CIT uptake than F-DOPA uptake at the early phase of disease (17). [123I]-FPCIT was licensed as DaTSCAN (Amersham Health) in Europe in 2000, and is now a frequently used SPECT radioligand in clinical routine, particularly as an ancillary tool for diagnosing patients with movement disorders, but also in clinical research (15). In the latter context, [123I]-FPCIT has been used in numerous studies seeking to determine the sensitivity and specificity of this tracer

in the differentiation of several causes of dementia (18), as well as to study variations in DAT density after different treatments, such as antipsychotics in patients with schizophrenia (19), or psychotherapy in individuals with depression (20).

Tropane derivatives have also been labeled with 99mTc: TRODAT-1 has been compared with F-DOPA in patients with PD (21), and may represent a reliable alternative. 99mTc-labeled ligands are less expensive, and may therefore be more easily accessible, and more suitable for routine use (22–24).

Another tracer has been developed to image the DAT: PE2I. Like FP-CIT and β -CIT, this molecule is a cocaine derivative, which can be labeled with iodine-123 or-125, carbon-11, or tritium (25). This ligand has about a 30-fold higher affinity for DAT than for SERT, and its lower affinity for DAT makes [123I]-PE2I kinetics better than that of [123I]-FPCIT, with a striatal peak time of 30-60 min. However, despite its favorable properties, [123I]-PE2I is not currently licensed as a SPECT radioligand for clinical use (15).

The excellent properties of PE2I mentioned above recently were exploited to develop a new DAT tracer: LBT-999, exploited by Zionexa, which could be used in future PET explorations using fluorine-18 (26–28). Because of its higher resolution, PET imaging is more useful than SPECT for accurate *in vivo* quantification of DAT density. LBT-999 is a phenyltropane derivative that has demonstrated its suitability for *in vivo* quantification of DAT in non-human primates (29). An *in vivo* kinetic study in baboons confirmed that LBT-999 brain uptake is fast, high, and mainly located in the putamen and caudate, with peak uptake in these regions at 30 min postinjection.

A third way of investigating the function of dopamine terminals is to measure the density of vesicular monoamine transporter (VMAT2), which is responsible for taking up neurotransmitters into presynaptic secretory vesicles. Although a majority of VMAT2 are expressed in dopaminergic terminals, this transporter is also located in various monoaminergic neurons, and is involved in the vesicular trapping of a wide variety of neurotransmitters including dopamine, serotonin, norepinephrine, and epinephrine. This target can be investigated with [11C]-DTBZ, or more recently with fluorinated analog [18F]-AV-133, by PET (30). This presynaptic marker follows very typical patterns in several neurodegenerative diseases affecting dopaminergic function, such as PD, LBD, multiple system atrophy (MSA), progressive supranuclear palsy (PSP), and corticobasal syndrome (CBS). Their uptake/binding is altered in several brain areas, depending on the disease and its stage (31). In contrast to AADC activity or DAT binding, it has been suggested that VMAT2 activity is less inclined to changes induced by medication or compensatory mechanisms. However, VMAT2 activity can be impacted by the amount of vesicular dopamine, competing at the recognition site. Hence, the level of VMAT2 binding may decrease with levodopa administration (32). These tracers have a future in early detection/screening, diagnosis, and neuroprotective treatment follow-up of these neurodegenerative diseases, as well as in the monitoring of neural grafted cells after transplantation (8).

Dopaminergic neurotransmission can also be explored by visualizing postsynaptic D2 receptors. The binding potential of

these receptors can be assessed using SPECT with the ligands [123I-IBZM and 123I]-IBF, as well as PET with [11C]-raclopride and [18F]-fallypride as radiotracers (**Figure 1**) (8, 31). The concomitant study of DAT and D2 receptors may improve the diagnostic value of molecular imaging in differentiating between PD and other parkinsonian syndromes (33, 34). Nowadays, however, the measurement of cardiac [123I]-MIBG uptake remains the most frequently used technique to differentiate PD and MSA (35). Molecular imaging of dopamine D2 receptors has also been used to study dopamine's role in drug abuse and addiction (36), and to evaluate several neuropsychiatric disorders (37).

Key features of all these tracers are summarized in Figure 2 and Table 1.

AMYLOID IMAGING

 β -amyloid (A β) plaques in the brain are one of the key histopathologic lesions of Alzheimer's disease (AD) (80). Advances in the understanding of the physiopathology of AD suggest that progressive amyloid accumulation begins during the presymptomatic phase, followed by synaptic dysfunction, taumediated neuronal injury, a reduction in brain volume, and finally the emergence of cognitive symptoms, followed by a clinical syndrome of overt dementia (81). This suggest that A β imaging is a critical step for the early diagnosis of AD.

These deposits were first imaged in PET in 2002, using a thioflavin-T derivative: 11C-Pittsburgh compound B ([11C]-PIB) (82). Although this is the best known compound, its use is restricted to the research field, owing to the short half-life of 11C. Numerous studies have showed that [11C]-PIB binds to A β plaques in several cortical regions in patients with AD (82–84). [11C]-PIB binding is correlated with a reduction in cerebrospinal fluid A β 42 (85), cerebral atrophy (86), and episodic memory impairment in apparently healthy elderly individuals and those with mild cognitive impairment (MCI) (87). These studies have paved the way for the development of several A β plaque PET tracers labeled with 18F. To date, three radiopharmaceuticals with equivalent diagnostic performances have been authorized by the European Medicines Agency and the US Food and

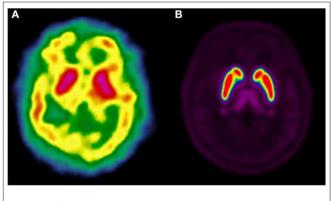

FIGURE 1 | Comparison of [123I]-IBZM image **(A)** and [18F]-fallypride image **(B)** within the same individual.

TABLE 1 | Main SPECT and PET dopaminergic tracers, molecular strucures, pharmacological properties, and examples of clinical studies.

Compounds	Imaging modality	Target/ measure	Affinity (nM)	Clinical studies	Compounds	Imaging modality	Target/ measure	Affinity (nM)	Clinical studies
HO HO 18F -DOPA	PET	AADC activity	Uptake	PD (10, 13, 14) LBD (38, 39) MSA (40) PSP (41)	¹¹ C ⁻ O O O H O H O H	PET	VMAT2 density	K _i = 2 (42)	PD (43, 44) LBD (44, 45) MSA (46, 47)
о [¹²³]]-βСІТ	SPECT	DAT density	$\begin{array}{l} {\sf K}_i = 27{\pm}2 \; (\text{DAT}) \\ {\sf K}_i = 3{\pm}0.2 \; (\text{SERT}) \\ {\sf K}_i = 80{\pm}28 \\ (\text{NET}) \; (48) \end{array}$	PD (49–52) LBD (53) MSA (34)	¹⁸ F, 0, , , , , , , , , , , , , , , , , ,	PET	VMAT2 density	$\begin{split} K_d &= 0.19 \text{ (striatum)} \\ K_d &= 0.25 \\ \text{(hypothalamus)(54)} \end{split}$	PD (55) LBD (56)
[¹²³]]-FPCIT	SPECT	DAT density	$\begin{array}{l} {\sf K}_i = 3.5 \; ({\sf DAT}) \\ {\sf K}_i = 9.7 \; ({\sf SERT}) \\ (48) \end{array}$	PD (57–59) LBD (60) MSA (61) PSP (58)		SPECT	D2 receptors density	$\begin{split} K_d &= 3.1 {\pm} 0.62 \\ K_i &= 0.32 \; (\text{D2}) \\ K_i &= 4143 \; (\text{D1}) \; (\text{62}) \end{split}$	MSA (63, 64) PSP (63, 65)
HN CI HN CI (^{99m} Tc]-TRODAT-1	SPECT	DAT density	$\begin{array}{l} K_i = 14.1 {\pm} 2.1 \\ (DAT) \\ K_i = 360 {\pm} 44 \\ (SERT) \ (23) \end{array}$	PD (21, 66)	CONHCH2 ^W N [¹²³ I]-IBF	SPECT	D2 receptors density	$\begin{split} K_d &= 0.106 {\pm} 0.015 \\ K_i &= 0.015 {\pm} 0.002 \text{ (D2)} \\ K_i &= 820 {\pm} 164 \text{ (D1) (67)} \end{split}$	MSA (68) PSP (68, 69)
123 [123]]-PE2I	SPECT	DAT density	$\begin{array}{l} {\sf K}_i = 17{\pm}7 \; (\text{DAT}) \\ {\sf K}_i = 500{\pm}30 \\ (\text{SERT}) \\ {\sf K}_i > 1000 \; (\text{NET}) \\ (25) \end{array}$	PD (70, 71) LBD (72) PSP (73)	CI OH CI OH IICOO	PET	D2 receptors density	K _i = 7.5 (74)	MSA (75, 76)
Г (¹⁸ F]-LBT-999	PET	DAT density	$Kd = 9.15\pm2.8$ (DAT) $IC_{50} > 1000$ (SERT and NET) (26)	PD (77)*	¹⁸ F]-fallypride	PET	D2 receptors density	$IC_{50} = 0.6$ (78)	Epilepsy (79)

[¹⁸F]-LBT-999 Kd, dissociation constant; Ki, inhibition constant; IC50, half maximal inhibitory concentration. *Preclinical study. Beaurain et al.

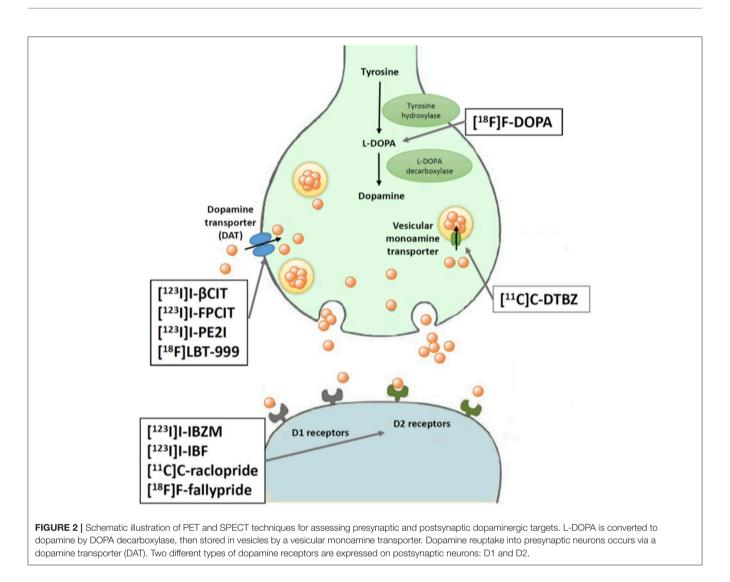

Drug Administration: 18F-florbetapir, 18F-florbetaben, and 18F-flutemetamol (88) (**Table 2**).

The clinical criteria that are currently used for AD diagnosis have variable specificity and sensitivity, with pooled averages of 70 and 81% (100). A recent review assessing studies published from January 1980 to March 2014 on the diagnostic utility of these three radiotracers demonstrated a pooled weighted sensitivity and specificity of 89.6% and 87.2% for florbetapir, and 89.3 and 87.6% for florbetaben in differentiating patients with AD from age-matched normal controls (101). These results suggest that 18F-labeled tracers have better sensitivity and specificity than clinical diagnosis and other biomarkers commonly used in practice (89), and are comparable to 11C-PiB. They have also been shown to have good patient tolerability (96). However, the extent and distribution of AB plaques and amyloid PET tracer binding in patients are only moderately correlated with patterns of neurodegeneration and cognitive deficits (102–104). This suggests that $A\beta$ deposition, which is a prerequisite for diagnosing AD, is just the starting-point of a cascade of other neuropathological events, rather than the actual driver of neurodegeneration and clinical disease progression (105).

In this respect, these tracers are chiefly useful for their good negative predictive value. A negative scan (i.e., amyloid burden undetectable or extremely low) is considered to be incompatible with a diagnosis of AD. Although a moderate-to-high amyloid plaque density may point to AD, a positive test is not sufficient to diagnose this disorder, especially in elderly participants. It was in this context that the Society of Nuclear Medicine and Molecular Imaging and the Alzheimer's Association delineated "appropriate use criteria" in 2013, identifying three clinical circumstances in which amyloid PET imaging is recommended to clarify the diagnosis: "Patients with persistent or progressive unexplained mild cognitive impairment", "Patients satisfying core clinical criteria for possible (as opposed to probable) Alzheimer's disease (i.e., atypical clinical course or etiologically mixed presentation)", and "Patients with atypically young-onset dementia" (106).

In spite of its excellent diagnostic capacity, the use of amyloid PET imaging in clinical practice is still limited. However, this technique has proved extremely useful in clinical TABLE 2 | Main amyloid PET tracer, molecular structures, pharmacological properties, and examples of clinical trials in AD.

Compounds	Target/ measure	Affinity (nM)(88)	Clinical studies in AD
	Aβ plaques (fibrillar oligomer)	$K_{i} = 0.9$	(82–84)
	Aβ plaques (aggregated form)	K _i = 2.2	(89–92)
HO B_{BF}^{N} B_{F}^{N}	Aβ plaques (soluble form)	$K_{i} = 0.7$	(93–95)
	Aβ plaques (aggregated form)	K _i = 2.4	(96–99)

trials. Currently, the treatment options for AD are limited to symptomatic drugs, with no attenuation of the ultimate prognosis (107). Numerous studies are being conducted to find new treatments, as well as to better understand the physiopathology of AD. One of the research approaches to develop new treatments involves targeting the two pathological features associated with AD, namely senile plaques $(A\beta)$ and neurofibrillary tangles (NFTs) composed of aggregates of hyperphosphorylated tau protein in paired helicoid filaments (PHF). According to the amyloid cascade hypothesis, toxic plaques are the earliest manifestation of the disease, a notion supported by evidence of $A\beta$ up to 20 years prior to the onset of symptoms (107). Two main classes of medication are under development as a result: monoclonal anti-amyloid antibodies, and inhibitors of pathogenic cleavage of the amyloid precursor protein (APP). PET amyloid radiotracers in clinical trials evaluating the therapeutic potential of these medications are used for selecting and including patients with significant A β , or monitoring disease progression under treatment (108). For example, in an amyloid-based immunotherapy study, PET imaging used for treatment follow-up suggested that antiamyloid antibodies were more effective in the early stages of amyloid accumulation (108). Soon after this discovery, another study was therefore conducted to study the effect of this class of medication in patients with few or no symptoms (MMSE 20-26) but positive amyloid PET imaging (109). This study failed to show a significant difference in cognitive outcomes between the study group and asymptomatic controls; however other drug studies with similar design using amyloid tracer PET imaging in asymptomatic patients with AD are ongoing.

TAU IMAGING

As previously indicated, several studies have reported that $A\beta$ burden is only moderately correlated with glucose

hypometabolism, disease severity, progression, and clinical presentation. Furthermore, clinical trials assessing monoclonal anti-amyloid antibodies have mostly failed to show a clinical benefit in AD. The other main histopathological figure of AD, abnormal tau protein aggregates, has therefore be considered with much interest. Several PET radiopharmaceuticals have therefore been developed to accurately target abnormal tau protein conformations. NFTs composed of aggregated hyperphosphorylated tau in paired helicoid filaments are one of the two key neuropathological substrates of AD, along with A β plaques (110). Whereas, A β levels stabilize at an early stage, the presence and extent of NFTs and neuronal injury increase in parallel with disease duration and severity of symptoms (111). Moreover, tau has been found to be more closely related to memory decline in post mortem studies of AD than amyloid pathology (112). Abnormal aggregation of tau protein has also been observed in the pathophysiology of other neurodegenerative diseases, including frontotemporal dementia (FTD), CBS, PSP and, to a smaller extent, LBD; the abnormal conformation of tau in these diseases are distinct from that observed in AD which involves paired helicoid filaments (PHF). These pathologies are collectively known as tauopathies. These tauopathies differ by the isomeric form and ultrastructural morphology of aggregated tau, affected brain regions, and spatial patterns of tau accumulation (110).

Over the past few years, six promising tau imaging agents have been developed: [11C]-PBB3, [18F]-AV-1451 (or flortaucipir, previously known as T807), [18F]-T808, and the THK family [18F]-THK523, [18F]-THK5105, and [18F]-THK5351. These radiotracers have been synthesized, using structure-activity relationship software, from N-benzylidene-benzohydrazide compounds used for the detection of tau-paired helical filament (PHF) (88).

One of the first radiotracers developed for tau imaging was [18F]-FDDNP. This tracer is rapidly metabolized in hydrophilic

compounds that cross the blood brain barrier (BBB), resulting in non-specific binding and therefore significant background noise. Furthermore, this tracer is not specific to NFTs, but also has an affinity for A β plaques, meaning that it is not the best choice for tau assessment (88, 113, 114).

The first tau-selective radioligand, [18F]-THK523 was synthesized by Okamura et al. (115), and its selectivity for phosphorylated tau was confirmed in post mortem studies, as well as in several *in vitro*, *ex vivo*, and *in vivo* experiments (116). However, this tracer is not able to bind to tau aggregates in non-AD tauopathies such as PSP and CBD, and is characterized by high retention in white matter (117, 118). New THK compounds have since been developed: [18F]-THK5105, [18F]-THK5117, and [18F]-THK5351. The latter has better kinetics, less white matter binding, and a higher affinity for tau than [18F]-THK523 (119). However, it also binds to MAO-B sites, and has a lower binding level in AD than AV-1451 does (110).

[11C]-PBB3 is another tau radiotracer with a high affinity for NFTs, a low level of white matter binding, good BBB penetration and rapid washout. The peculiarity of [11C]-PBB3 is its affinity for the tau isoforms of several non-AD tauopathies. However, it metabolizes to a radiolabeled compound that can cross the BBB, thus limiting its quantification (110).

[18F]-T807 ([18F]-AV1451 developed by Lilly Research Laboratories) and [18F]-T808 belong to the benzimidazole pyrimidine family. They have a nanomolar affinity for the tau PHF found in AD, and are 25 times more selective for tau PHF than for A β (120, 121). Today, [18F]-AV-1451 is the most widely used tau radioligand. Like [11C]-PBB3, it has low retention in white matter. Several clinical studies have shown a close correlation between [18F]-AV1451 binding and the neuropathological stages of tau (122), cognitive decline and tau levels in cerebrospinal fluid (123, 124). However, a recent autoradiographic evaluation of AV1451 reported a lower level of binding in non-AD tauopathies, as well as off-target binding in the basal ganglia and substantia nigra in the absence of tau pathology (125).

Recently, another radioligand ([18F]MK-6240, developed by Merck laboratories) was administered to patients with AD with promising results. This tracer showed a high specificity and selectivity for NFTs, good pharmacokinetic properties, and no apparent off-target binding, in contrast to [18F]-AV-1451 (110, 126–128).

As a link has been demonstrated between NFTs and AD symptoms, tau PET tracers are increasingly being used in AD clinical trials, especially those investigating drugs to reduce the tau or A β burden (129), such as A β monoclonal antibodies. The indirect effect of reducing A β on the rate of PHF deposition downstream further supports the amyloid hypothesis, and tau PET imaging may highlight the presumptive disease-modifying impact of these drugs. Furthermore, as tau monoclonal antibodies are designed and investigated, tau PET imaging will be helpful in demonstrating and quantifying the engagement of the molecular target. Many trials currently use cerebrospinal fluid (CSF) biomarkers of tau and phosphorylated tau to detect target engagement, but there are few data on how CSF biomarkers and tau PET imaging correlate. Tau PET imaging

may also help to confirm that changes in tau deposition are correlated with clinical disease progression (130). Several tau vaccines have shown efficacity and safety in animal models (131). In a recent study, an anti-tau drug exhibited a good safety profile and even stimulated a positive immune response in human patients (132). Several other early-phase trials of drugs that target tau protein are currently underway, although the results are yet to be published (133).

In this context, like amyloid tracers, tau radioligands (summarized in **Table 3**) have an important role to play in clinical studies assessing new treatments and measuring disease progression.

NEUROINFLAMMATION

Neuroinflammation is an inflammatory and adaptive response within the central nervous system, and depends on several processes mediated by neuronal cells such as astrocytes, as well as by non-neuronal cells such as the brain's resident macrophages and microglia.

Although initiation of an inflammatory response may be beneficial in response to injury of the nervous system, chronic or maladaptive neuroinflammation can have harmful outcomes in many neurological diseases. During inflammatory processes, cytokines, chemokines and reactive oxygen species (ROS) are produced by glial cells, and all these molecules can be targeted by molecular imaging (146).

The main target for imaging neuroinflammation is currently translocator protein (TSPO) overexpression in activated microglia. TSPO is a highly hydrophobic protein that is mainly situated in the outer mitochondrial membrane. Classically not present in healthy brain parenchyma, TSPO has been widely identified in microglial cells in dementia neuropathology, which involves neuroinflammatory processes and microglial activation. The most widely used TSPO PET radiopharmaceutical tracer used to be [11C]-(R)-PK11195. A new generation of fluorinated tracers has been developed in the past decade (147, 148), with different compound families such as phenoxyarylacetamides derivatives ([18F]-FEDAA1106, [18F]-FEPPA, [18F]-PBR06), imidazopyridine derivatives ([18F]-PBR111), and pyrazolopyrimidine derivatives ([18F]-DPA-714) (Figure 3). However, while these fluorinated compounds have turned out to be more sensitive and specific, with a clear improvement in the signal-to-noise ratio, a major additional problem has been identified, in the shape of a polymorphism in the TSPO gene (rs6971) that affects TSPO binding, with a significant impact on its visualization and its quantification. To circumvent this drawback, a new generation of rs6971-insensitive TSPO radioligands have been developed, such as flutriciclamide ([18F]-GE180) (149), and this latest generation of tracers is currently under evaluation (150).

Other PET tracers of gliosis have been tested, such as [11C]-DED, which binds to MAO-B, and some results in transgenic animals (151) seem to indicate that gliosis occurs early in AD and precedes the deposition of A β senile plaque. Cyclooxygenase was also investigated by Shukuri et al. (152), who showed that TABLE 3 | Main tau PET tracers, molecular structures, pharmacological properties, and examples of clinical studies.

Compounds	Target/measure	Affinity (nM)	Comments	Clinical studies
N H H [¹⁸ F]-flortaucipir (AV1451, T807)	PHF-tau	K _d = 14.6 (88)	25 time more selective for tau PHF than for Aβ. Low retention in white matter. Off-target binding has been reported in the basal ganglia and substantia nigra in the absence of tau pathology.	AD (134–137)
N N 18 F	PHF-tau	K _d = 22 (138)	Slow metabolic defluorination (139)	AD (120)
	PHF-tau	K _d = 86 (88)	12-fold selectivity for tau over Aβ. High retention in white matter.	AD (118)
[¹⁸ F]-THK523				
¹⁸ F	PHF-tau	K _d = 5.19 (88)	High binding selectivity to tau over Aβ. Substantial white matter binding.	AD (140)
[¹⁸ F]-THK5117				
	PHF-tau	K _d = 2,63 (88)	Higher binding affinity to tau fibrils than to $A\beta 1-42$ fibrils (K _d = 35.9 nM) (141) Substantial white matter binding.	AD (115, 142)
Сн ₃ [¹⁸ F]-ТНК5105				
¹⁸ F	PHF-tau	K _d = 2.9 (88)	Low binding affinity for white matter, and rapid pharmacokinetics. It also bind to MAO-B sites (110)	AD (119)
с́н ₃ [¹⁸ F]-ТНК5351				
HO N H	PHF and non-PHF tau	K _d = 100 (88)	40–50 fold higher affinityfor NFTs than for $A\beta$, rapid washout, minimal white matter binding, but it metabolizes to a radiolabeled compound that cross the BBB	AD (143), PSP (144), Amyotrophic lateral sclerosis/parkinsonism dementia complex [ALS/PDC (145)]
[¹¹ C]-PBB3			(110)	
	PHF-tau	K _i = 0.36±0.8 (88)	Poor affinity for A β plaques (K = 10 μ M) (127) No apparent off-target binding.	AD (128)
[¹⁸ F]-MK6240				

[11C]-ketoprofen methyl ester, a specific tracer of COX1, is useful for imaging cerebral inflammation in injured rats, with very different kinetics from TSPO tracers. However, a study in humans with this ketoprofen derivative in 2016 (153) failed to yield positive results, suggesting that COX1 expression is more specific for acute inflammation than for chronic inflammation.

Recently, researchers have shown increasing interest in the ROS system. In cardiology, [18F]-DHMT makes it possible

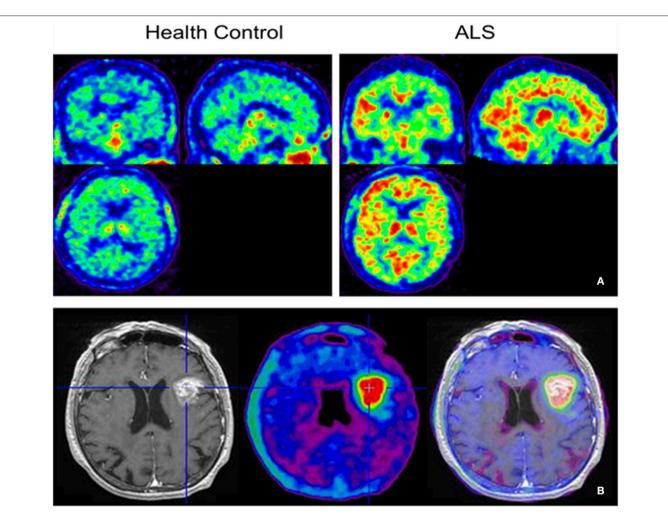

FIGURE 3 | [18F]-DPA-714 images obtained from two clinical studies: (A) Comparison between Amyotrophic Lateral Sclerosis (ALS) patients and healthy individuals, and (B) stroke patient.

to visualize early ROS activation prior to ventricular function deterioration induced by doxorubicin toxicity (154). In neurology, [18F]-ROStrace, a tracer trapped in the brain when it is metabolized by ROS is currently being assessed in models of AD, PD and other neurodegenerative diseases (155).

These tracers are summarized in Table 4.

GLUTAMATE RECEPTORS

Glutamate is the most abundant excitatory neurotransmitter, and glutamate receptors (GluRs) are implicated in plenty of neurological functions within the central nervous system (CNS). GluRs are classified into two groups: ionotropic receptors (iGluRs) and metabotropic receptors (mGluRs). iGluRs form ligand-gated ion channels and are divided into three subtypes based on their pharmacological properties: NMDA (N-methyl-D-aspartate receptors, NMDARs), AMPA (α -amino-3-hydroxy-5-methylisoxazole-4-proprionic acid) receptors, and kainate receptors. mGluRs are G-protein coupled receptors and include eight receptor subtypes, classified into three groups according to their sequence homology, signal transduction, and pharmacological profiles. Group I is comprised of mGluR1 and mGluR5, group II includes mGluR2 and mGluR3, and group III contains mGluR4, mGluR6, mGluR7, and mGluR8 (171). A dysfunction of these receptors may be involved in the pathophysiology of numerous brain disorders. Several PET and SPECT probes have been developed for GluRs imaging (**Table 5**).

NMDARs

Linked to ligand- and voltage-gated ion channels, NMDARs play an important role in many biological functions, including neurotransmission, neuroprotection, neurodegeneration, longterm potentiation, memory, and neurogenesis (188). These receptors are heteromeric multimers composed of one GluN1 (NR1 subunit) and combinations of GluN2 (NR2 subunits) (189) and GluN3 (NR3 subunits) (190). NR2 subunits come in four subtypes (A D) that determine the type of receptor, with A and B being the most widespread. NR2B subunits, preferentially



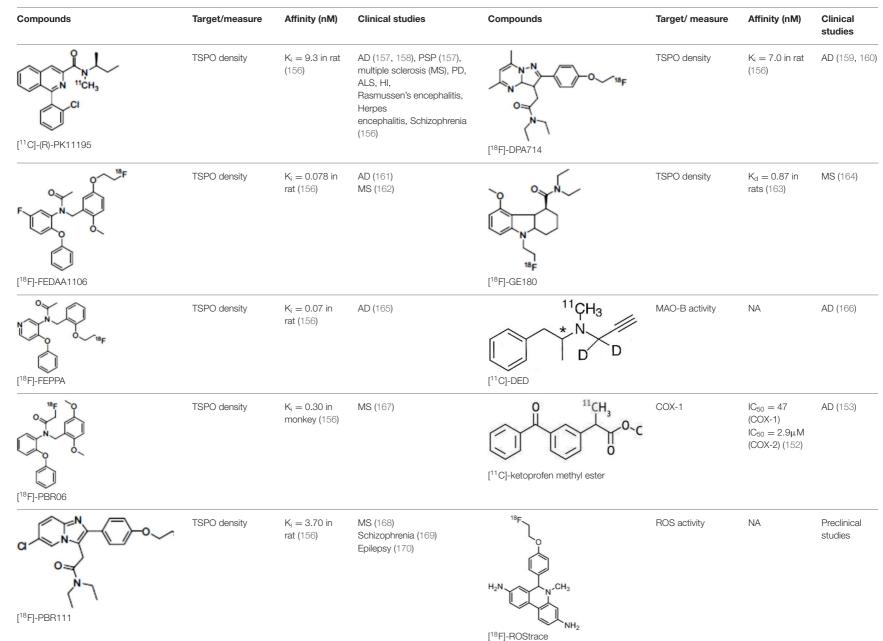

TABLE 5 | Main SPECT and PET glutamatergic tracers, molecular structures, pharmacological properties, and examples of clinical studies.

Compounds	Imaging modality	Target/ measure	Affinity (nM)	Clinical studies	Compounds	Imaging modality	Target/ measure	Affinity (nM)	Clinical studies
H N N [123/1251]-CNS-1261	SPECT	NMDARs density	$K_i = 4.2 (171)$	Schizophrenia (172, 173)	NH N N N N N N N N N N N N N N N N N N	PET	mGlu1Rs density	IC ₅₀ = 1.8 (171)	(174)
CI H NH SCH ₃ NH SCH ₃ SCH ₃ NH	PET	NMDARs density	$K_i = 2.4 (171)$	-	I ¹⁸ FJ-FPEB	PET	mGlu5Rs density	$K_i = 0.2 (171)$	PD (175), alcohol dependence (176), depression (177), autism (178)
[¹⁸ F]-FNM	PET	NMDARs density	K _i = 3500 (179)	Tourette's syndrome (GlutaTour project, ToNIC TMBI)	(E)-[¹¹ C-]ABP688	PET	mGlu5Rs density	K _d = 5.7 (171)	Cocaine addiction (180), depression (181), FTD (182), alcohol dependence (183)
	PET	mGlu1Rs density	$K_i = 12.6$ ([¹¹ C]-ITMM) (171)	(184)	[¹⁸ F]-PSS232	PET	mGlu5Rs density	K _i = 1 (E-isomer) (185)	(186)
$[^{11}C]-ITMM: R = O^{11}CH3$ $[^{11}C]-ITDM: R = ^{11}CH3$			K _i = 13.6 ((¹¹ C]-ITDM) (171)	Preclinical studies	F Cl H ₃ ^{II} C - O N N [¹¹ C]-JNJ42491293	PET	mGlu2Rs density	IC ₅₀ = 9.2 (171)	(187)

expressed on primary afferent fibers (PAFs), play a particular role in the transmission of pain messages (191). NMDARs activation requires several types of agonists interacting in cooperation and the simultaneous presence of strong membrane depolarization. Furthermore, NMDARs activation is modulated by extracellular Mg2+, which exerts a voltage-dependent blockade of the open ion channel (192). First, two co-agonists, glutamate and glycine, have to simultaneously bind to their respective sites. Membrane depolarization then causes the release of Mg²⁺ from the channel to allow for the intraneuronal entry of calcium, the starting point for the synthesis of second and third messengers [e.g., prostaglandins and nitric oxide (NO)] (193). Under physiological conditions of synaptic transmission, NMDARs are activated for only brief periods of time. However, in pathological circumstances, their overactivation causes excessive Ca^{2+} influx into nerve cells, and can lead to cell death (194). This abnormal mechanism mediates excitotoxic neuronal injury after acute brain damage (195) and is thought to contribute to disorders of neuronal hyperexcitability (e.g., epilepsy) and chronic neurodegenerative (e.g., AD, Huntington's) (196) and psychotic (197) disorders. Several tracers have been synthesized in order to better understand the physiopathology of these diseases. Most of them are phencyclidine site ligands (PCP) that selectively bind to ion channels in the open and active state. These tracers thus make it possible to visualize only activated NMDARs. Several 123I-, 125I-, 11C-, or 18F-labeled SPECT/PET radiotracers have been developed, based on phencyclidine (PCP), thienylcyclohexyl piperidine (TCP) (198, 199), ketamine (200), memantine (201, 202) or MK-801 (203, 204), as these ligands are known to inhibit the intrachannel PCP sites of NMDARs. Although most of these radiotracers have been found to cross the BBB, none of them have detectable specific binding in vivo, owing to high non-specific binding, poor brain retention, or insufficient affinity for the small number of specific binding sites (205, 206). To our knowledge, only few NMDARs radiotracers have been used in human studies. The diarylguanidine analog, [123I]-CNS-1261 exhibited limited success in a clinical study of patients with schizophrenia (207). In PET imaging, despite encouraging results (208), a recent preclinical study using [18F]GE-179 was unable to demonstrate displaceable *in vivo* binding that would have been evidence of an *in vivo* activity-dependent NMDA signal in rats and primates (209–211). Recently, a new [18F]-labeled derivative of memantine, [18F]-fluoroethylnormemantine ([18F]-FNM), was synthesized. *In vivo* evaluation of this novel PET tracer has yielded encouraging results (179, 212), and it had been injected for the first time into humans, in a pilot study to explore the glutamatergic system in patients with Tourette syndrome (GlutaTour project, ToNIC TMBI) (**Figure 4**).

Other NMDAR binding sites, such as the glycine and NR2B sites located on the receptor's extracellular domain, have been the subject of various studies aimed at developing new tracers. However, radiotracer development for these targets has so far been unsuccessful, owing to the ligands' suboptimum physiochemical and pharmacological characteristics, such as affinity, lipophilicity, stability, BBB penetration and pharmacokinetics (171, 205, 206, 213–215).

mGluR

Group I

Group I mGluRs, predominantly expressed postsynaptically, are involved in modulation of synaptic plasticity, and their activation leads to increased neuronal excitability. They are implicated in the physiopathology of several neurological and psychiatric disorder, such as PD, motor dysfunction, multiple sclerosis, epilepsy and stroke, and are the target of recently developed PET probes (171).

mGluR1

mGluR1 are found extensively throughout the brain, but are highly expressed in the cerebellar cortex, hippocampus and thalamus. mGluR1 antagonists have shown promising anxiolytic and antidepressant effects, whereas positive modulators of mGluR1 have been reported to be useful for the treatment of schizophrenia (171). Among all developed molecules to image them, only two radioligands have been injected into humans. The first is [11C]-ITMM. *In vitro* and preclinical studies found that this ligand had high affinity and selectivity for mGluR1,

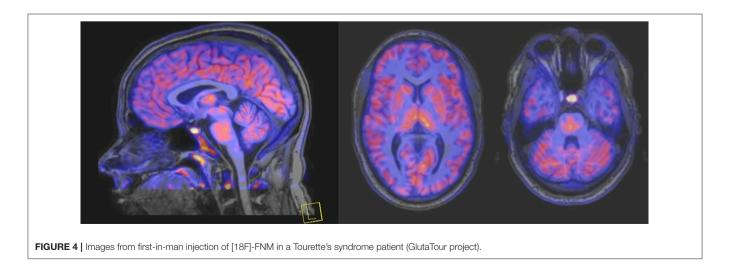

and displayed high brain uptake, with highest uptake in the cerebellum (richest mGluR1 area). This cerebellar uptake has also been observed in human PET studies, however, [11C]-ITMM showed relatively low uptake in the brain regions with modest expression of mGluR1, such as thalamus, hippocampus, and cerebral cortex, making it difficult to examine target density in these regions (184). Nevertheless, [11C]-ITMM could be used to evaluate alterations in cerebellar mGluR1 under pathological conditions, and further clinical studies may be needed to assess the usefulness of this radioligand as a PET probe for mGluR1 quantification. [11C]-ITDM, an analog of ITMM, was considered superior to [11C]-ITMM after in vivo studies in monkeys because of its higher regional distribution volume in the mGluR1-rich region (216). To our knowledge, clinical PET studies with this radiotracer have not been published.

Finally, [18F]-FIMX, is the second high affinity mGluR1 radioligand injected into humans. The rank order of this tracer uptake correlated well with mGluR1 expression levels in the human brain, with a highest uptake in the cerebellum (174).

mGluR5

mGluR5 are found in the cerebral cortex, hippocampus, accessory olfactory bulbs, and nucleus accumbens (171). In physiological conditions, mGluR5 activates an intracellular cascade by second messenger processes and modulates functions as diverse as memory, anxiety, or learning. It has been demonstrated that the disruption of brain homeostasis in pathological conditions causes hyperactivation of mGluR5, which then contributes to excitotoxicity. mGluR5 dysregulation is therefore implicated in a broad variety of neuropsychiatric disorders and mGluR5 is recognized as a relevant molecular biomarker of glutamate pathology in these diseases. PET imaging of mGluR5 has expanded in recent years and has contributed to go deeper in the pathophysiology of brain diseases and to better evaluate new treatment strategies. Several PET radioligands targeting mGluR5 have been synthetized (205, 217) and the most promising candidates are currently being investigated in several preclinical and clinical studies.

[18F]-FPEB has been developed by Merck Research Laboratories and, regarding its high specificity and selectivity for mGluR5, together with a suitable brain kinetics (218, 219), has been extensively used to investigate mGluR5 density in neurological disorders. In neurology, [18F]-FPEB has shown mGluR5 upregulation in Parkinson's Disease (220), but recent main contributions of [18F]-FPEB imaging are about psychiatry and addictions. Thus, Leurquin-Sterk et al. studied the effects of acute alcohol intake on the glutamatergic system (221), and demonstrated that mGluR5 availability was lower in limbic regions of alcohol-dependent subjects than in healthy controls, suggesting that limbic mGluR5 was involved in a compensatory mechanism helping to reduce craving during abstinence (176). The alteration of mGluR5 availability was also demonstrated in posttraumatic stress disorder, with a higher cortical [18F]-FPEB in vivo binding that was positively correlated with avoidance symptoms (222). Besides, [18F]-FPEB PET imaging did not find any mGluR5 contribution in Major Depressive Disorder (177), whereas, considering neurodevelopmental diseases, an increased [18F]-FPEB binding was observed in postcentral gyrus and cerebellum of male individuals with autism Specter disorder (178).

[11C]ABP688 is a selective, high-affinity mGluR5 antagonist widely used in mGluR5 clinical PET imaging (223, 224). Recently, [11C]ABP688 revealed in vivo evidence of reduced availability of mGluR5 in behavioral variant frontotemporal dementia (182) and in focal cortical dysplasia, in tissue resected from epilepsy patients (225). Whereas, Akkus et al. reported no significance difference in [11C]ABP688 binding in individuals with schizophrenia compared with healthy controls (226), a multi-modal imaging approach, combining mGluR5 PET imaging with [11C]ABP688 together with fMRI reported a lower mGluR5 availability and related functional connectivity alterations in drug-naïve young adults with major depression (227). Esterlis et al. confirmed this hypothesis and objectified an antidepressant response of ketamine through a change in [11C]ABP688 binding that was associated with a significant reduction in depressive symptoms following ketamine administration (228). In alcohol consumption abuse, [11C]ABP688 evidenced altered mGluR5 signaling in the amygdala, that was correlated with the temptation to drink (183).

Regarding the limitations in clinical availability of [11C]ABP688, due to the short physical half-life of carbon-11, fluorinated ABP688 derivatives have been proposed, including the promising radioligand [18F]PSS232. After a preclinical validation evidencing specific and selective *in vitro* and *in vivo* properties (185), Warnock et al. reported recently the first-in-human evaluation of this tracer, highlighting in healthy volunteers a favorable brain uptake pattern and kinetics of [18F]PSS232 (186).

These clinical studies, with sometimes ambiguous or even discordant results, must be put in perspective with regard to the influence of the intrasynaptic concentration in endogenous glutamate on the binding of radioligands. For that purpose, pharmacological challenges have been performed in both preclinical and clinical settings, using several glutamate modulators, including ceftriaxone, a potent GLT-1 activator that decreases extracellular levels of glutamate, N-acetylcysteine (NAC), a promoter of the cysteine-glutamate antiporter that increases extrasynaptic glutamate release, and ketamine, an NMDA glutamate receptor antagonist, that increases glutamate release when administered at subanesthetic doses. To date, these pharmacological explorations remain equivocal according to: 1the pharmacological compound used; 2- the tested radioligand; 3- the studied species (rodents, non-human primates, or human subjects). Thus, whereas ketamine administration decreases [11C]ABP688 binding in vivo in human subjects (229), this result has not been confirmed in rats (230). On the other hand, [18F]PSS232 binding appears to be not impacted to neither acute glutamate shifts after stimulation with N-acetylcysteine (NAC) in human (231) nor ketamine and ceftriaxone infusions in the rat brain (232). This parameter has to be considered carefully to accurately quantify mGluR5 expression in vivo using PET.

Group II and III

Group II and III mGluRs are mostly located within presynaptic regions and involved in the inhibition of neurotransmitter release. Of all the subtypes, only an mGluR2 tracer has been the subject of a human PET study. [11C]JNJ42491293 is a selective, high-affinity radioligand for the positive allosteric modulator (PAM) site of mGluR2. This site is a potential target for treating anxiety, schizophrenia or addiction. In the first human study, its *in vivo* distribution was consistent with known mGluR2 expression patterns (highest uptake in the striatum and cerebellum) (187). Unfortunately, recent experiments showed an off-target binding *in vivo* and [11C]JNJ42491293 was considered unsuitable for *in vivo* imaging of mGluR2 (233).

CHOLINERGIC SYSTEM

The cholinergic system is well known to be involved in cognitive function, and cholinergic dysfunction has been shown to play a key role in the physiopathology of dementia. Targets have been identified by post mortem studies, which have highlighted alterations in functional components of the cholinergic system (234). These include both presynaptic dysfunction [e.g., in acetylcholinesterase (AChE) or vesicular acetylcholine transporters (VAChTs)] and postsynaptic dysfunction [e.g., in nicotinic acetylcholine receptors (nAChR) or muscarinic acetylcholine receptors (mAChR)] (235, 236). Several radiotracers (summarized in **Figure 2**) have been developed for each of these targets.

There are two PET tracer substrates for AChE: [11C]-PMP and [11C]-MP4A. These have been used in several clinical studies over the past two decades to highlight modifications in AChE activity in patients with AD, PD, PSP or LBD (237-242). [11C]MP4A has a high specificity for AChE, but also a high rate of hydrolysis by this enzyme, and radioligand uptake in regions with high AChE activity is therefore strongly dependent on the rate of transport into the brain (243). By contrast, [11C]PMP exhibits a hydrolysis rate that is three to four times slower than that of [11C]MP4A, allowing for more precise estimates of AChE activity in regions of moderate-to-high AChE concentration (244). Presynaptic cholinergic terminal density can also be assessed with selective radioligands for presynaptic VAChTs. This has been done in clinical studies with [123I]-IBVM (237, 245) and, more recently, in PET imaging with [18F]FEOBV (246). [18F]FEOBV exhibits lower binding in the mesopontine junction and medulla than [123I]IBVM, providing a robust index of VAChT binding (247).

Postsynaptic cholinergic dysfunction has been assessed in patients with AD, using (S)-[11C]nicotine (248–250). However, these [11C]nicotine studies were hindered by high levels of non-specific binding, rapid metabolism, and washout from the brain, as well as a strong dependence on cerebral blood flow (234). New PET and SPECT radioligands have recently been developed to target α 4 β 2 nAChR, which is the most severely affected receptor subtype in AD, with reductions of up to 50% in the neocortex, entorhinal cortex and hippocampus (251). Some clinical studies using either the SPECT tracer [123I]-5IA, or the PET tracer [18F]-2FA, in patients with AD have highlighted significant reductions in $\alpha 4\beta 2$ nAChR in several brain areas, correlated with cognitive impairment (252, 253). Furthermore, another study found a negative correlation between $\alpha 4\beta 2$ nAChR availability and A β load (measured by [11C]-PIB), suggesting that $A\beta$ deposition induces the degeneration of cholinergic neurons (254). It was suggested 10 years ago that the α 7 nAChR subtype plays a neuroprotective role, by modulating the neurotrophic system that is needed to maintain cholinergic neuron integrity, and by stimulating signal transduction pathways that support neuron survival. In AD, a7 nAChR is implicated in AB toxicity and tau phosphorylation (255). Moreover, deletion of the a7 nAChR gene has been shown to reduce cognitive impairment in animal models of AD (256). Further PET studies using radioligands specific to the a7 nAChR, such as [18F]ASEM, are needed to determine the relationship between a7 nAChR and AD pathology (234).

In PD, LBD or PSP, mAChR has also been imaged with [123I]QNB and [11C]NMPB (257, 258), which are highaffinity mAChR antagonists with similar chemical structures and regional brain distributions. These radiotracers are able to penetrate the BBB efficiently, but non-specifically in relation to the mAChR subtype (234).

All these cholinergic tracers are resumed in Figure 5 and Table 6.

GABA_A RECEPTORS

 γ -Amino butyric acid (GABA), is the predominant inhibitory neurotransmitter in the central nervous system. This neurotransmitter is able to bind to two types of receptor: ionotropic GABAA/C and metabotropic GABAB. GABAA receptors, also known as the central benzodiazepine receptor, are found on most neurons in the brain, and are part of a superfamily of ligand-gated ion channels. They have a primary binding site for GABA, as well as multiple allosteric modulatory sites. When benzodiazepines, or other allosteric modulators such as barbiturates, bind to GABAA receptors, conformational changes increase the permeability of the central pore to chloride ions, resulting in a chloride flux that hyperpolarizes the neuron (271). GABAA receptors can be composed of several subunit isoforms (272), but only pentamers containing $\alpha 1$, $\alpha 2$, $\alpha 3$, $\alpha 4$, or $\alpha 5$ subunits are benzodiazepine sensitive. These various subunits have a regionspecific distribution in the brain, and are believed to subserve different functional and physiological roles and mediate a variety of pharmacological effects. Impairment of GABAA receptor function is increasingly recognized to play a major role in the pathophysiology of several neuropsychiatric diseases such as AD, epilepsy, panic disorders, major depression, cortical brain damage following an acute stroke, anxiety disorders, and chronic alcohol dependency (273). Radiotracers that bind to benzodiazepine sites on GABAA receptors (GABAA-BZ sites) have been shown to be useful for investigating these

disorders (274). The first molecules developed for GABAA receptor imaging was carbon-11 labeled benzodiazepines such as [11C]flunitrazepam, [11C]diazepam, or [11C]fludiazepam, but the lack of specificity and in vivo affinity of these ligands $(Kd \ge 10 nM)$ did not allow accurate determination of GABAA receptor density (275). The triazolobenzodiazepine [11C]alprazolam have also been investigated. Despite an increased affinity (Kd = 3.4 nM), PET studies in six healthy volunteers showed a low extraction into brain (<1% of injected dose), and a substantial depot effect probably into the lungs (276). Finally, the imidazobenzodiazepine flumazenil (Ro 15-1788 or N-methyl-11C]flumazenil), became the most commonly used radioligand for GABAA receptor imagingand is still extensively used to quantify benzodiazepine binding in the human brain (277-279). It was used to measure changes in GABA levels (280), as well as to quantify BZ receptors density in the epileptic foci of patients with partial epilepsy (281-283), in schizophrenic patients (284), neuronal loss in stroke (285), and more recently as a tool in clinical research to evaluate GABAA receptor occupancy using molecules with potential anxiolytic properties (286). [123I]iomazenil, a iodo-analog of flumazenil with very similar binding profile, has also been widely used in clinical studies (287-289).

[11C]Ro15-4513 is a partial inverse agonist at the GABAA-BZ site, preferentially targeting α 5 subunits (290, 291). Like the previous ones, this tracer has also been used in clinical studies to understand the precise involvement of GABAA receptors in different neuropsychiatric diseases and the relationship between GABAA receptor density and clinical symptoms (292, 293).

Several attempts of fluorine-18 labeling of flumazenil were performed. Thus, [18F]-FEF, [18F]-FFMZ, and [18F]-flumazenil have been tested. Studies have demonstrated the superiority of [18F]-flumazenil because of a higher affinity and lower levels of radiometabolites in brain (275, 294). Because of the longer halflife of the isotope, this tracer could become the "gold standard" in benzodiazepine PET studies.

The development of GABAA radioligands (summarized in **Table** 7) need several improvements. Several improvements are needed. First, is to develop receptor subtype specific radioligands such as [11C]Ro15-4513. Radioligands specific for all the GABAA receptor subtypes would be of great importance to PET imaging. The second important enhancement is to develop and apply

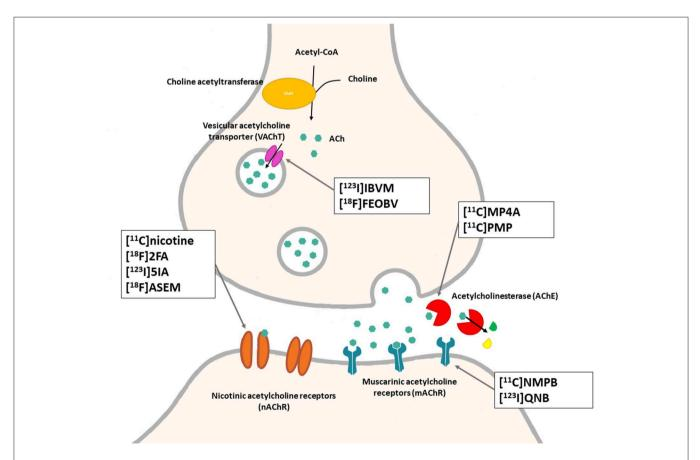

FIGURE 5 | Schematic illustration of the main cholinergic PET and SPECT radioligands, and their presynaptic or postsynaptic targets. Acetylcholine (ACh) is synthesized by choline acetyltransferase from choline and acetylCoA. ACh is released into the synaptic cleft, where it can bind to two types of receptors expressed on postsynaptic neurons: nicotinic receptors (nAChR) and muscarinic receptors (mAChR). ACh is degraded to choline and acetylcholinesterase (AChE). The reuptake of choline into presynaptic neurons occurs via a choline transporter. Choline is recycled within presynaptic neurons to form ACh, and stored in vesicles by a presynaptic vesicular ACh transporter (VAChT).

TABLE 6 | Main SPECT and PET cholinergic tracers, molecular structures, pharmacological properties, and examples of clinical studies.

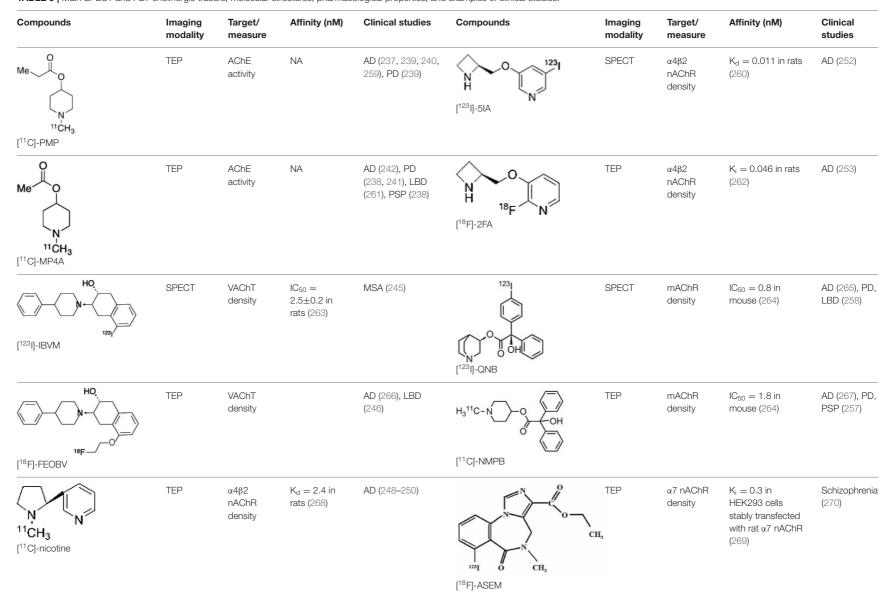

Beaurain et al

Compounds	Imaging modality	Target/ measure	Affinity (nM)	Clinical trials
F [¹¹ C]-FMZ	PET	GABA _A -BZ sites (α1, α2, α3, and α5 subunits)	$\begin{array}{l} K_{i} \approx 1.3 (\text{BZRs containing} \\ \alpha 1, \alpha 2, \alpha 3, \text{or} \alpha 5 \text{subunits}) \\ K_{i} \approx 150 (\text{BZRs containing} \\ \alpha 4, \text{or} \alpha 6 \text{subunits}) (295) \end{array}$	Epilepsy (281–283) Stroke (285) Schizophrenia (284)
	SPECT	GABA _A -BZ sites	K _i = 0.47 (in primates) (296)	Stroke (287) Epilepsy (288) Anorexia nervosa (289)
N3 0 11 CH3 [¹¹ C]Ro15-4513	PET	GABA _A -BZ sites α5 subtype	$K_i = 0.3$ (BZRs containing $\alpha 5$ subunits) (290)	Alcohol dependence (292) Schizophrenia (293) Autism (297)
18 _F -flumazenil	PET	GABA _A -BZ sites	-	Epilepsy (298, 299)

TABLE 7 | Main radioligands for GABAA receptors imaging, molecular structures, pharmacological properties, and examples of clinical studies.

full agonist radioligands sensitive to changes in endogenous neurotransmitter levels. Finally, development of radiotracers specific to other sites than the BZ binding site will be important in order to further investigate GABAA pharmacology as well as to investigate the role of GABAA receptors in various disease staFinally, development of radiotracers specific to other sites than the BZ binding site will be important in order to further investigate GABAA pharmacology as well as to investigate the role of GABAA receptors in various disease states (275).

SEROTONINERGIC SYSTEM

The serotonergic system plays an important modulatory role in many central nervous system functions. It is the target of many drugs commonly used to treat brain disorders, either through reuptake blockade or via interactions with serotonin (5-HT) receptors. Serotonergic dysfunction has been involved in the etiology of many psychiatric disorders, including depression, anxiety and schizophrenia, as well as neurological diseases such as AD and epilepsy. Currently available radiotracers for *in vivo* brain imaging of the 5-HT system in humans include radioligands for the 5-HT1A, 5-HT1B, 5-HT2A and 5-HT4 receptors, and for the 5-HT transporter (SERT) (300).

The 5-HT1A receptor is one of the most extensively studied receptors in the serotonergic family. Like most 5-HT receptors, it is a G protein-coupled receptor (GPCR) with seven membranespanning domains. It serves as an inhibitory autoreceptor in the raphe nuclei, and is targeted by serotonin reuptake inhibitors. It also plays a role with 5-HT4 and 5-HT6 receptors in learning and memory (301, 302). Several radioligands have been synthesized up to now, but only three are in frequent use in clinical studies. The two most widely used are [carbonyl-11C]WAY-100635 and [18F]MPPF (300). These two radioligands are selective and high-affinity 5-HT1A receptor antagonists with a high targetto-background ratio. These tracers have been used in numerous studies of patients with psychiatric disorders such as panic disorder (303), bipolar depression (218) and anorexia nervosa (304), as well as in neurological disorders such as epilepsy, cognitive impairment, AD and migraine (305-311). The third 5-HT1A antagonist radioligand used in clinical studies is [18F]-FCWAY (312), a fluorinated analog of WAY-100635, which also has high 5-HT1A affinity and a high hippocampal-to-cerebellar binding ratio (313-317). However, this compound undergoes

high defluorination *in vivo*, leading to high bone radioactivity uptake. Although this radiodefluorination has been prevented in humans by preadministering disulfiram, this drawback may explain why its use has not been expanded beyond a single PET center (300). A novel and promising 18F-labeled radiotracer, [18F]MefWAY, that is thought to be resistant to defluorination *in vivo* was recently administered to healthy humans, but no clinical study has yet been published (318). There has been recent interest in the use of 5-HT1A agonists to study variations in endogenous 5-HT levels. [11C]CUMI-101 shows high affinity, but its sensitivity to endogenous 5-HT variations *in vivo* has not yet been reported (319).

Because they are involved in the etiology and treatment of many psychiatric disorders, 5-HT2A receptors have also been imaged. Five specific radioligands of this receptor have successfully been used in clinical studies: [123I]-R91150, and the PET radioligands [18F]setoperone, [18F]altanserin, [18F]deuteroaltanserin, and [11C]MDL 100, 907. Despite its low signal-to-noise ratio, [123I]-R91150 has often been used in drug occupancy studies, on account of the widespread availability of SPECT (320, 321). It has also been used to study changes in 5-HT2A receptor density that are implicated in various diseases, including cognitive decline (322), suicidal behavior (323), and anorexia nervosa (324). [18F]altanserin is the most frequently used PET tracer. Although it is metabolized to lipophilic radiometabolites, which contribute to non-specific binding, like the previous one, this tracer has been used to determine 5-HT2A receptor density in relation to several psychiatric diseases, such as depression (325), cognitive decline (326), Tourette's syndrome (327), schizophrenia (328) and other neuropsychiatric disorders (329, 330).

Another target allowing for serotoninergic system imaging is the SERT. Interest in SERT imaging has been stimulated by the success of serotonin reuptake inhibitors. The three most widely used belong to the diarylsulfide family: [11C]-DASB, [11C]-MADAM, [123I]-ADAM (300). These radiotracers have been successfully used to estimate SERT occupancy by selective serotonin reuptake inhibitors (331–337), in order to demonstrate changes in SERT density in several neuropsychiatric disorders and throughout their treatment (338–344), as well as in healthy individuals to investigate physiological variations such as personality traits (345) or seasonal changes (346). Other specific radiotracers for this target are still being developed: 4-[18F]ADAM has yielded promising results (347, 348).

All these serotoninergic tracers are summarized in Table 8.

α-SYNUCLEIN

 α -synuclein (α -Syn) is a phosphoprotein found in Lewy bodies (LBs), pathological inclusions that are the hallmark of PD and LBD, as well as in the glial cytoplasmic inclusions (GCIs) that are typical of MSA. All these diseases fall now under the heading of synucleinopathies (363). α -Syn aggregates might induce mitochondrial and proteasomal dysfunction, and interfere with vesicular trafficking within dopamine neurons, leading to their degeneration (364). These protein aggregates

have been shown to spread from cell to cell via the extracellular space, and the presence of α -Syn has been demonstrated in extracellular matrices such as plasma, conditioned cell media, and cerebrospinal fluid (365, 366). It is thought that occult a-Syn deposition may occur years before the onset of motor symptoms. Hence, accurate and early detection of premotor synucleinopathies may benefit more from α-Syn imaging, rather than from evidence of dopaminergic changes (367, 368). Although several molecules are able to bind to aggregated α -Syn, a selective imaging biomarker has not been found yet. A sensitive and specific a-Syn radiotracer would have to fulfill several criteria. First, α -Syn exist in different forms, including soluble and insoluble oligomers. An imbalance between these two species led to the formation of pathologic aggregates (369, 370), which have to be recognized by the tracer. Secondly, α -Syn aggregates have distinct cellular localization patterns according to the synucleinopathy, with intraneuronal aggregates (e.g., LBs) in PD, and oligodendrocytic aggregates (e.g., GCIs) in MSA. The ideal α-Syn radiotracer would be able to detect and differentiate these different locations, thereby providing a potential tool for differential diagnosis. Third, colocalization between α -Syn aggregates and other aggregating proteins, such as tau and $A\beta$ (371), has frequently been reported. The optimum tracer would have to be able to specifically detect α -Syn with regard to other deposits, despite their small size and low density. Finally, a-Syn undergoes various posttranslational modifications, such as oxidative modification (372), phosphorylation (373, 374), and Nterminal acetylation, all of which the tracer should be able to detect (363).

As explained above, several molecules are able to cross the BBB and bind to aggregated α -Syn. Unfortunately, these molecules also tend to bind to other aggregated proteins, including AB plaques. In this context, diverse AB-binding compounds have been investigated for potential affinity for α -Syn, such as [11C]-PIB (375), and more especially [18F]-BF227. In vitro binding studies indicate that [18F]-BF227 binds with high affinity to two binding sites on AB1-42 fibrils, and to one class of binding site on α-Syn fibrils. [18F]-BF227 has been found to bind to Aβ-containing AD brain, but failed to bind to Aβ-free LBD or age-matched control homogenates. Furthermore, [18F]-BF227 labeled both Aß plaques and LBs in an immunohistochemical/fluorescence analysis of human AD and PD brain sections (376). [18F]-BF227 has also been reported to stain GCIs in post mortem tissues, and [11C]-BF227 PET was used to measure the aggregated α -Syn load in eight cases of probable MSA (377). This study demonstrated high signals in GCI-rich brain regions, including subcortical white matter and the putamen, globus pallidus, primary motor cortex, and anterior and posterior cingulate cortex. However, a very recent autoradiography study failed to support binding of [18F]BF-227 to CGI at concentrations typically achieved in PET experiments (378). The lack of specificity and affinity of [18F]-BF227 means that it cannot be used to diagnose synucleinopathies, although it could, theoretically, still be used to monitor changes in α-Syn aggregate load after interventions such as immunotherapy. Levels of other aggregated proteins, such as AB, would first have to be independently determined (368).



Compounds	Imaging modality	Target/ measure	Affinity (nM)	Clinical studies	Compounds	Imaging modality	Target/ measure	Affinity (nM)	Clinical studies
осн _а	PET	5-HT _{1A} density (antagonist)	K _d = 0.2-0.4 (300)	PD (306), depression (349), panic disorder (303), social anxiety disorder (302), anorexia nervosa (304)	$(1^8 F) altanserin$	PET	5-HT _{2A} density	K _i = 0.13 (300)	AD (326), depression (325), schizophrenia (328), Tourette's syndrome (327), anorexia nervosa (329) obsessive compulsive disorder (330)
	PET	5-HT _{1A} density (antagonist)	K _d = 0.3 (300)	AD (308), epilepsy (282, 307, 311), migraine (309, 310)	$ (\overset{H}{\underset{0}{}} \overset{S}{\underset{D}{}} \overset{p}{\underset{D}{}} \underset{N}{\overset{N}} \overset{m_{F}}{\underset{O}{}} \overset{M_{F}}{\underset{D}{}} $	PET	5-HT _{2A} density	-	AD (350)
	PET	5-HT _{1A} density (antagonist)	K _i = 0.25 (300)	Epilepsy (313–315), panic disorder (316)	H ₅ CO H	PET	5-HT _{2A} density	K _d = 0.14-0.19 (300)	Depression (351), obsessive compulsive disorder (352)
	PET	5-HT _{1A} density (antagonist)	IC ₅₀ = 26 in rats (353)	-	N=	PET	SERT density	Ki = 0.97±0.07(354)	Depression (340), schizophrenia (341), alcohol dependence (343), obsessive compulsive disorder (342), bipolar disorder (344)
о ^{птен,}	PET	5-HT _{1A} density (partial agonist)	K _i = 0.15 (300)	Measure of endogenous changes in serotonergic neurotransmission (355)	H ₅ C H ₅ C H ₁ C]MADAM	PET	SERT density	Kd = 0.02 (356)*	-
H ₄ N ¹²³ IJR91150	SPECT	5-HT _{2A} density	K _d = 0.11 (300)	AD (322), anorexia nervosa (324), suicidal behavior (323)	NH2 NH2 123 S S S S S S S S S S S S S S S S S S S	SPECT	SERT density	Kd = 0.03 (356)	Depression (338), migraine (339)
	PET	5-HT _{2A} density	K _d = 0.7 in rats (357)	AD (358), migraine (359), stroke (360), depression (361)	NH ₂ S	PET	SERT density	$K_i = 0.081 (362)$	Depression (348)
[¹⁸ F]setoperone					4-[¹⁸ F]ADAM				

Compounds	Imaging modality	Affinity for α -Syn fibrils (nM)	Affinity for $A\beta$ fibrils (nM)	Clinical trials
OH S S S S S S S S S S S S S S S S S S S	PET	K _d = 4.16* (381)	$\begin{split} K_{d1} &= 0.71^{*} \\ K_{d2} &= 19.80^{*} \left(A\beta_{1-42} \text{ fibrils} \right) \\ (382) \end{split}$	Not used in clinical trials for α -Syn imaging
[¹¹ C]-PIB				
	PET	$K_{\rm d} = 14.03 \pm 43.52 \ (380)$	$\begin{array}{l} K_{d1} = 0.82 {\pm} 1.08 \\ K_{d2} = 125.2 {\pm} 29.05 \; (A\beta_{42} \\ \text{fibrils}) \; (380) \end{array}$	MSA (377)
[¹⁸ F]-BF227				
1251 0 S NO2 [¹²⁵ 1]-SIL23	SPECT	K _d = 148 (379)	K _d = 635 (379)	-

TABLE 9 | Main PET and SPECT radiotracers relevant to α-Syn imaging, molecular structures, pharmacological properties, and examples of clinical trials. *determined for [3H]-PIB.

The last reported α -Syn radioligand is [125I]-SIL23 (379). This tracer has been found to bind to α -Syn fibrils in post mortem brain tissue from patients with PD, as well as to α -Syn in a transgenic mouse model for PD. However, the affinity of SIL23 for α -Syn vs. A β and tau fibrils is not optimum for imaging fibrillar α -Syn *in vivo*. Moreover, high non-specific binding, including non-specific binding in white matter liable to be secondary to lipophilic interactions, also appeared to limit autoradiography with SIL23 in preliminary experiments.

To conclude, the development of an α -Syn PET radiotracer is particularly challenging, and although several studies have tried to develop suitable PET α -Syn radiotracers (380), the ideal candidate remains elusive. These three radiotracers and their main properties are resumed in **Table 9**.

DISCUSSION

Molecular imaging agents have evolved from non-specific agents to ligands with very high selectivity for specific brain targets such as receptors, neurotransmitter transporters, or abnormal protein deposits over the last decades. Through the nine targets mentioned above, we have seen that the specificity of the ligands for their target is of paramount importance. Indeed, cross binding affinities of several radioligands could reduce the specificity of the results and may interfere with diagnosis.

More and more the diagnosis of dopaminergic disorders is sustained by molecular imaging combined with clinical examination and have been included in guidelines (383, 384). Thus, molecular imaging is used as an ancillary tool when clinical symptoms are insufficient to confirm a diagnosis. Dopaminergic imaging rests on F-DOPA, but mostly on DAT imaging (especially [1231]-FPCIT), which is considered more relevant to evaluate dopaminergic neuron loss. Thus, LBT-999 could be of great interest in the future because of its better sensitivity, and the higher resolution of PET imaging. In parallel, the increase in attempted to graft dopaminergic neurons may drive up F-DOPA imaging to monitor cell survival. An interesting target remain particularly challenging: indeed, to date, α -Syn cannot be specifically detected with existing radiotracers. This target constituting the hallmark of PD, LBD and MSA, its early visualization could be considerably helpful for diagnosis.

In regards to AD imaging, the first investigations was the assessment of cerebral perfusion. Then, [18F]FDG has allowed to assess cerebral glucose metabolism, and remains a widely prescribed exam at present. Within the last decades, amyloid imaging became the most specific examination because of its excellent negative predictive value, and allow therapeutic stratification in clinical trials. In 2007 (later updated in 2010), Dubois and al. published revised criteria for AD that for the first time included AD biomarkers (amyloid PET and CSF Aβ42) as a supportive criteria. However, Aβ plaques are not correlated with cognitive decline, therefore, clinical research is increasingly turning to tau and neuroinflammation imaging to assess new treatments and follow-up disease progression. Further radiotracers targeting other mechanisms, such as [18F]FNM or [18F]-2FA, could be used in AD studies to improve understanding of the cascades of events leading to neurodegeneration.

Psychiatric diseases diagnosis does not call for molecular imaging in clinical routine. However, in psychiatry, physiopathological modifications behind the symptoms remain not well known and understood. Hence, PET and SPECT radioligands such as, serotonergic, GABAergic or glutamatergic tracers, are a powerful tool to improve psychiatric nosography. Nowadays, it is possible to quantify receptors and transporters imbalances in numerous psychiatric diseases including depression, anxiety and schizophrenia, and explore different treatments options. Moreover, several hypothesis suggest a potential link between excitotoxicity and psychiatrics disorders especially schizophrenia. The hypothesis suggest that progressive excitotoxic neural cell death in hippocampal and cortical areas occurs via "disinhibition" of glutamatergic projection to these areas. Disinhibited glutamatergic activity could result from inhibition of glutamate-mediated neurotransmission and a consequent failure to stimulate inhibitory GABAergic neurons, and/or degeneration of inhibitory GABAergic interneurons (385). Unfortunately, too few studies have been performed yet to highlight this hypothesis. Today, more tracers are be needed to explore glutamatergic and GABAergic systems.

CONCLUSION

After several decades of research, some radiotracers targeting a hallmark of a disease are valuable diagnostic tools in clinical routine and research, and are used on a large scale. Recently, numerous radiotracers have been developed in order to detect primary changes in brain tissue, and improve our understanding of physiopathological mechanisms of neuropsychiatric diseases. These radioligands provide quantitative and topographical information on the evolution of their target during the course of the disease. More than diagnostic tools, they are one of the only ways to better understand the functioning of the brain in the healthy man and in pathological conditions. Their future usefulness is more focused on therapy monitoring than on the diagnosis itself. As in oncology, molecular neuroimaging

REFERENCES

- Mankoff DA. A definition of molecular imaging. J Nucl Med Off Publ Soc Nucl Med. (2007) 48:18N, 21N.
- Pysz MA, Gambhir SS, Willmann JK. Molecular imaging: current status and emerging strategies. *Clin Radiol.* (2010) 65:500–16. doi: 10.1016/j.crad.2010.03.011
- O'Brien TJ, So EL, Mullan BP, Hauser MF, Brinkmann BH, Bohnen NI, et al. Subtraction ictal SPECT co-registered to MRI improves clinical usefulness of SPECT in localizing the surgical seizure focus. *Neurology*. (1998) 50:445– 54. doi: 10.1212/WNL.50.2.445
- Varrone A, Asenbaum S, Vander Borght T, Booij J, Nobili F, Någren K, et al. EANM procedure guidelines for PET brain imaging using [18F]FDG, version 2. Eur J Nucl Med Mol Imaging. (2009) 36:2103– 10. doi: 10.1007/s00259-009-1264-0
- Goldman JG, Holden SK, Litvan I, McKeith I, Stebbins GT, Taylor J-P. Evolution of diagnostic criteria and assessments for Parkinson's disease mild cognitive impairment. *Mov Disord Off J Mov Disord Soc.* (2018) 33:503– 10. doi: 10.1002/mds.27323
- Dubois B, Hampel H, Feldman HH, Scheltens P, Aisen P, Andrieu S, et al. Preclinical Alzheimer's disease: definition, natural history, and diagnostic criteria. *Alzheimers Dement*. (2016) 12:292–323. doi: 10.1016/j.jalz.2016.02.002
- Finnema SJ, Scheinin M, Shahid M, Lehto J, Borroni E, Bang-Andersen B, et al. Application of cross-species PET imaging to assess neurotransmitter release in brain. *Psychopharmacology*. (2015) 232:4129–57. doi: 10.1007/s00213-015-3938-6
- Baulieu J-L, Le-Pogam A, Leborgne A, Guilloteau D, Prunier-Aesch C. Imagerie moléculaire de la maladie de Parkinson : données actuelles. *Médecine Nucl.* (2008) 32:236–41. doi: 10.1016/j.mednuc.2008. 02.001
- 9. Garnett ES, Firnau G, Nahmias C. Dopamine visualized in the basal ganglia of living man. *Nature*. (1983) 305:137–8. doi: 10.1038/305137a0
- Becker G, Müller A, Braune S, Büttner T, Benecke R, Greulich W, et al. Early diagnosis of Parkinson's disease. J Neurol. (2002) 249:iii40– 8. doi: 10.1007/s00415-002-1309-9
- 11. Snow BJ, Tooyama I, McGeer EG, Yamada T, Calne DB, Takahashi H, et al. Human positron emission tomographic [18F]fluorodopa studies

is now becoming a therapeutic assistance tool, for screening patient's eligibility for drugs and monitoring the proper functioning of therapy. These new companion drugs are a new challenge for molecular imaging, and quantitative and kinetic analyzes seem to be increasingly relevant for image interpretation. Further development in understanding radiotracer metabolization, binding characteristics, BBB crossing, and clinicopathologic correlations of all these imaging probes will assert their clinical utility, and will lead to the development of more neuroimaging probes in the future.

AUTHOR CONTRIBUTIONS

This review was written by MB, A-SS and NA. Correction was made by MR, PD, FL, J-FD, and PP. PP was also involved in the plan development.

FUNDING

This work was supported by Labex IRON (ANR-11-LABX-18-01).

correlate with dopamine cell counts and levels. *Ann Neurol.* (1993) 34:324–30. doi: 10.1002/ana.410340304

- Ribeiro MJ, Remy P, Bendriem B, Almeida P, Brulon V, Samson Y, et al. Comparison of clinical data sets acquired on different tomographs using 6-18F-L-dopa. *Eur J Nucl Med.* (2000) 27:707–12. doi: 10.1007/s002590050566
- Ma Y, Tang C, Chaly T, Greene P, Breeze R, Fahn S, et al. Dopamine cell implantation in Parkinson's disease: long-term clinical and (18)F-FDOPA PET outcomes. J Nucl Med Off Publ Soc Nucl Med. (2010) 51:7– 15. doi: 10.2967/jnumed.109.066811
- Akamatsu G, Ohnishi A, Aita K, Nishida H, Ikari Y, Sasaki M, et al. A revisit to quantitative PET with 18F-FDOPA of high specific activity using a highresolution condition in view of application to regenerative therapy. *Ann Nucl Med.* (2017) 31:163–71. doi: 10.1007/s12149-016-1143-2
- Ziebell M, Holm-Hansen S, Thomsen G, Wagner A, Jensen P, Pinborg LH, et al. Serotonin transporters in dopamine transporter imaging: a head-tohead comparison of dopamine transporter SPECT radioligands 123I-FP-CIT and 123I-PE2I. J Nucl Med Off Publ Soc Nucl Med. (2010) 51:1885– 91. doi: 10.2967/jnumed.110.078337
- 16. Ito Y, Fujita M, Shimada S, Watanabe Y, Okada T, Kusuoka H, et al. Comparison between the decrease of dopamine transporter and that of L-DOPA uptake for detection of early to advanced stage of Parkinson's disease in animal models. *Synap N Y N*. (1999) 31:178–85. doi: 10.1002/(SICI)1098-2396(19990301)31:3<178::AID-SYN2>3.0.CO;2-M
- Eshuis SA, Maguire RP, Leenders KL, Jonkman S, Jager PL. Comparison of FP-CIT SPECT with F-DOPA PET in patients with *de novo* and advanced Parkinson's disease. *Eur J Nucl Med Mol Imaging*. (2006) 33:200– 9. doi: 10.1007/s00259-005-1904-y
- McKeith I, O'Brien J, Walker Z, Tatsch K, Booij J, Darcourt J, et al. Sensitivity and specificity of dopamine transporter imaging with 123I-FP-CIT SPECT in dementia with Lewy bodies: a phase III, multicentre study. *Lancet Neurol.* (2007) 6:305–13. doi: 10.1016/S1474-4422(07)70057-1
- Mateos JJ, Lomeña F, Parellada E, Mireia F, Fernandez-Egea E, Pavia J, et al. Lower striatal dopamine transporter binding in neurolepticnaive schizophrenic patients is not related to antipsychotic treatment but it suggests an illness trait. *Psychopharmacology*. (2007) 191:805– 11. doi: 10.1007/s00213-006-0570-5
- 20. Lehto SM, Tolmunen T, Joensuu M, Saarinen PI, Valkonen-Korhonen M, Vanninen R, et al. Changes in midbrain serotonin

transporter availability in atypically depressed subjects after one year of psychotherapy. *Prog Neuropsychopharmacol Biol Psychiatry*. (2008) 32:229–37. doi: 10.1016/j.pnpbp.2007.08.013

- Huang W-S, Chiang Y-H, Lin J-C, Chou Y-H, Cheng C-Y, Liu R-S. Crossover study of (99m)Tc-TRODAT-1 SPECT and (18)F-FDOPA PET in Parkinson's disease patients. J Nucl Med Off Publ Soc Nucl Med. (2003) 44:999–1005.
- Mozley PD, Schneider JS, Acton PD, Plössl K, Stern MB, Siderowf A, et al. Binding of [99mTc]TRODAT-1 to dopamine transporters in patients with Parkinson's disease and in healthy volunteers. J Nucl Med Off Publ Soc Nucl Med. (2000) 41:584–9.
- Kung MP, Stevenson DA, Plössl K, Meegalla SK, Beckwith A, Essman WD, et al. [99mTc]TRODAT-1: a novel technetium-99m complex as a dopamine transporter imaging agent. *Eur J Nucl Med.* (1997) 24:372– 80. doi: 10.1007/BF00881808
- Huang WS, Lin SZ, Lin JC, Wey SP, Ting G, Liu RS. Evaluation of early-stage Parkinson's disease with 99mTc-TRODAT-1 imaging. J Nucl Med Off Publ Soc Nucl Med. (2001) 42:1303–8.
- Emond P, Guilloteau D, Chalon S. PE2I: a radiopharmaceutical for *in vivo* exploration of the dopamine transporter. *CNS Neurosci Ther.* (2008) 14:47–64. doi: 10.1111/j.1755-5949.2007.00033.x
- Chalon S, Hall H, Saba W, Garreau L, Dollé F, Halldin C, et al. Pharmacological characterization of (E)-N-(4-fluorobut-2-enyl)-2betacarbomethoxy-3beta-(4'-tolyl)nortropane (LBT-999) as a highly promising fluorinated ligand for the dopamine transporter. *J Pharmacol Exp Ther.* (2006) 317:147–52. doi: 10.1124/jpet.105.096792
- Dollé F, Emond P, Mavel S, Demphel S, Hinnen F, Mincheva Z, et al. Synthesis, radiosynthesis and *in vivo* preliminary evaluation of [11C]LBT-999, a selective radioligand for the visualisation of the dopamine transporter with PET. *Bioorg Med Chem.* (2006) 14:1115– 25. doi: 10.1016/j.bmc.2005.09.035
- Saba W, Valette H, Schöllhorn-Peyronneau M-A, Coulon C, Ottaviani M, Chalon S, et al. [11C]LBT-999: a suitable radioligand for investigation of extra-striatal dopamine transporter with PET. Synap N Y N. (2007) 61:17– 23. doi: 10.1002/syn.20337
- 29. Varrone A, Stepanov V, Nakao R, Tóth M, Gulyás B, Emond P, et al. Imaging of the striatal and extrastriatal dopamine transporter with (18)F-LBT-999: quantification, biodistribution, and radiation dosimetry in nonhuman primates. J Nucl Med Off Publ Soc Nucl Med. (2011) 52:1313– 21. doi: 10.2967/jnumed.111.089953
- Brooks DJ. Technology insight: imaging neurodegeneration in Parkinson's disease. Nat Clin Pract Neurol. (2008) 4:267–77. doi: 10.1038/ncpneuro0773
- Ghadery C, Strafella AP. New imaging markers for movement disorders. Curr Neurol Neurosci Rep. (2018) 18:22. doi: 10.1007/s11910-018-0830-x
- Fuente-Fernández R de la, Sossi V, McCormick S, Schulzer M, Ruth TJ, Stoessl AJ. Visualizing vesicular dopamine dynamics in Parkinson's disease. *Synapse*. (2009) 63:713–6. doi: 10.1002/syn.20653
- Plotkin M, Amthauer H, Klaffke S, Kühn A, Lüdemann L, Arnold G, et al. Combined 123I-FP-CIT and 123I-IBZM SPECT for the diagnosis of parkinsonian syndromes: study on 72 patients. J Neural Transm. (2005) 112:677–92. doi: 10.1007/s00702-004-0208-x
- 34. Knudsen GM, Karlsborg M, Thomsen G, Krabbe K, Regeur L, Nygaard T, et al. Imaging of dopamine transporters and D2 receptors in patients with Parkinson's disease and multiple system atrophy. *Eur J Nucl Med Mol Imaging*. (2004) 31:1631–8. doi: 10.1007/s00259-004-1578-x
- 35. Orimo S, Suzuki M, Inaba A, Mizusawa H. 123I-MIBG myocardial scintigraphy for differentiating Parkinson's disease from other neurodegenerative parkinsonism: a systematic review and meta-analysis. *Parkinsonism Relat Disord.* (2012) 18:494–500. doi: 10.1016/j.parkreldis.2012.01.009
- Volkow ND, Fowler JS, Wang GJ, Baler R, Telang F. Imaging dopamine's role in drug abuse and addiction. *Neuropharmacology*. (2009) 56(Suppl. 1):3–8. doi: 10.1016/j.neuropharm.2008. 05.022
- Shen L-H, Liao M-H, Tseng Y-C. Recent advances in imaging of dopaminergic neurons for evaluation of neuropsychiatric disorders. *J Biomed Biotechnol.* (2012) 2012:259349. doi: 10.1155/2012/259349
- Klein JC, Eggers C, Kalbe E, Weisenbach S, Hohmann C, Vollmar S, et al. Neurotransmitter changes in dementia with Lewy bodies

and Parkinson disease dementia *in vivo. Neurology.* (2010) 74:885–92. doi: 10.1212/WNL.0b013e3181d55f61

- Hu XS, Okamura N, Arai H, Higuchi M, Matsui T, Tashiro M, et al. 18F-fluorodopa PET study of striatal dopamine uptake in the diagnosis of dementia with Lewy bodies. *Neurology.* (2000) 55:1575– 7. doi: 10.1212/WNL.55.10.1575
- Lewis SJ, Pavese N, Rivero-Bosch M, Eggert K, Oertel W, Mathias CJ, et al. Brain monoamine systems in multiple system atrophy: a positron emission tomography study. *Neurobiol Dis.* (2012) 46:130– 6. doi: 10.1016/j.nbd.2011.12.053
- Tai YF, Ahsan RL, de Yébenes JG, Pavese N, Brooks DJ, Piccini P. Characterization of dopaminergic dysfunction in familial progressive supranuclear palsy: an 18F-dopa PET study. J Neural Transm. (2007) 114:337–40. doi: 10.1007/s00702-006-0536-0
- Kilbourn MR. In vivo radiotracers for vesicular neurotransmitter transporters. Nucl Med Biol. (1997) 24:615– 9. doi: 10.1016/S0969-8051(97)00101-7
- Martin WRW, Wieler M, Stoessl AJ, Schulzer M. Dihydrotetrabenazine positron emission tomography imaging in early, untreated Parkinson's disease. *Ann Neurol.* (2008) 63:388–94. doi: 10.1002/ana.21320
- Koeppe RA, Gilman S, Junck L, Wernette K, Frey KA. Differentiating Alzheimer's disease from dementia with Lewy bodies and Parkinson's disease with (+)-[11C]dihydrotetrabenazine positron emission tomography. *Alzheimers Dement J Alzheimers Assoc.* (2008) 4(1 Suppl. 1):S67– 76. doi: 10.1016/j.jalz.2007.11.016
- Gilman S, Koeppe RA, Little R, An H, Junck L, Giordani B, et al. Striatal monoamine terminals in Lewy body dementia and Alzheimer's disease. *Ann Neurol.* (2004) 55:774–80. doi: 10.1002/ana.20088
- Gilman S, Chervin RD, Koeppe RA, Consens FB, Little R, An H, et al. Obstructive sleep apnea is related to a thalamic cholinergic deficit in MSA. *Neurology*. (2003) 61:35–9. doi: 10.1212/01.WNL.0000073624.13436.32
- Gilman S, Koeppe RA, Chervin RD, Consens FB, Little R, An H, et al. REM sleep behavior disorder is related to striatal monoaminergic deficit in MSA. *Neurology*. (2003) 61:29–34. doi: 10.1212/01.WNL.0000073745.68744.94
- Emond P, Garreau L, Chalon S, Boazi M, Caillet M, Bricard J, et al. Synthesis and ligand binding of nortropane derivatives: N-substituted 2betacarbomethoxy-3beta-(4'-iodophenyl)nortropane and N-(3-iodoprop-(2E)enyl)-2beta-carbomethoxy-3beta-(3',4'-disubstituted phenyl)nortropane. New high-affinity and selective compounds for the dopamine transporter. J Med Chem. (1997) 40:1366–72. doi: 10.1021/jm960795d
- Jennings D, Siderowf A, Stern M, Seibyl J, Eberly S, Oakes D, et al. Imaging prodromal Parkinson disease: the Parkinson Associated Risk Syndrome Study. *Neurology*. (2014) 83:1739–46. doi: 10.1212/WNL.0000000000000060
- Olanow CW, Jenner P, Brooks D. Dopamine agonists and neuroprotection in Parkinson's disease. Ann Neurol. (1998) 44(3 Suppl. 1):S167–174. doi: 10.1002/ana.410440725
- Parkinson Study Group. Dopamine transporter brain imaging to assess the effects of pramipexole vs levodopa on Parkinson disease progression. *JAMA*. (2002) 287:1653–61. doi: 10.1001/jama.287.13.1653
- Fahn S, Oakes D, Shoulson I, Kieburtz K, Rudolph A, Lang A, et al. Levodopa and the progression of Parkinson's disease. N Engl J Med. (2004) 351:2498–508. doi: 10.1056/NEJMoa033447
- Lim SM, Katsifis A, Villemagne VL, Best R, Jones G, Saling M, et al. The 18F-FDG PET cingulate island sign and comparison to 123I-beta-CIT SPECT for diagnosis of dementia with Lewy bodies. J Nucl Med Off Publ Soc Nucl Med. (2009) 50:1638–45. doi: 10.2967/jnumed.109.065870
- Tsao H-H, Lin K-J, Juang J-H, Skovronsky DM, Yen T-C, Wey S-P, et al. Binding characteristics of 9-fluoropropyl-(+)-dihydrotetrabenzazine (AV-133) to the vesicular monoamine transporter type 2 in rats. *Nucl Med Biol.* (2010) 37:413–9. doi: 10.1016/j.nucmedbio.2010.01.002
- Hsiao I-T, Weng Y-H, Hsieh C-J, Lin W-Y, Wey S-P, Kung M-P, et al. Correlation of Parkinson disease severity and 18F-DTBZ positron emission tomography. *JAMA Neurol.* (2014) 71:758–66. doi: 10.1001/jamaneurol.2014.290
- 56. Villemagne VL, Okamura N, Pejoska S, Drago J, Mulligan RS, Chételat G, et al. *In vivo* assessment of vesicular monoamine transporter type 2 in dementia with lewy bodies and Alzheimer disease. *Arch Neurol.* (2011) 68:905–12. doi: 10.1001/archneurol.2011.142

- Moccia M, Erro R, Picillo M, Santangelo G, Spina E, Allocca R, et al. A fouryear longitudinal study on restless legs syndrome in Parkinson Disease. *Sleep*. (2016) 39:405–12. doi: 10.5665/sleep.5452
- Filippi L, Manni C, Pierantozzi M, Brusa L, Danieli R, Stanzione P, et al. 123I-FP-CIT in progressive supranuclear palsy and in Parkinson's disease: a SPECT semiquantitative study. *Nucl Med Commun.* (2006) 27:381– 6. doi: 10.1097/01.mnm.0000202858.45522.df
- Booij J, Tissingh G, Boer GJ, Speelman JD, Stoof JC, Janssen AG, et al. [1231]FP-CIT SPECT shows a pronounced decline of striatal dopamine transporter labelling in early and advanced Parkinson's disease. J Neurol Neurosurg Psychiatry. (1997) 62:133–40. doi: 10.1136/jnnp.62.2.133
- Walker Z, Moreno E, Thomas A, Inglis F, Tabet N, Rainer M, et al. Clinical usefulness of dopamine transporter SPECT imaging with 123I-FP-CIT in patients with possible dementia with Lewy bodies: randomised study. *Br J Psychiatry J Ment Sci.* (2015) 206:145–52. doi: 10.1192/bjp.bp.114.148643
- El Fakhri G, Habert M-O, Maksud P, Kas A, Malek Z, Kijewski MF, et al. Quantitative simultaneous (99m)Tc-ECD/123I-FP-CIT SPECT in Parkinson's disease and multiple system atrophy. *Eur J Nucl Med Mol Imaging*. (2006) 33:87–92. doi: 10.1007/s00259-005-1920-y
- Brücke T, Yuan Feen Tsai, McLellan C, Singhanyom W, Kung HF, Cohen RM, et al. *In vitro* binding properties and autoradiographic imaging of 3-iodobenzamide ([1251]-IBZM): A potential imaging ligand for D-2 dopamine receptors in spect. *Life Sci.* (1988) 42:2097–104. doi: 10.1016/0024-3205(88)90123-3
- van Royen E, Verhoeff NF, Speelman JD, Wolters EC, Kuiper MA, Janssen AG. Multiple system atrophy and progressive supranuclear palsy. Diminished striatal D2 dopamine receptor activity demonstrated by 123I-IBZM single photon emission computed tomography. *Arch Neurol.* (1993) 50:513–6. doi: 10.1001/archneur.1993.00540050063017
- 64. Seppi K, Schocke MFH, Donnemiller E, Esterhammer R, Kremser C, Scherfler C, et al. Comparison of diffusion-weighted imaging and [1231]IBZM-SPECT for the differentiation of patients with the Parkinson variant of multiple system atrophy from those with Parkinson's disease. Mov Disord Off J Mov Disord Soc. (2004) 19:1438–45. doi: 10.1002/mds.20229
- Arnold G, Tatsch K, Oertel WH, Vogl T, Schwarz J, Kraft E, et al. Clinical progressive supranuclear palsy: differential diagnosis by IBZM-SPECT and MRI. J Neural Transm Suppl. (1994) 42:111–8. doi: 10.1007/978-3-7091-6641-3_9
- 66. Van Laere K, De Ceuninck L, Dom R, Van den Eynden J, Vanbilloen H, Cleynhens J, et al. Dopamine transporter SPECT using fast kinetic ligands: 123I-FP-beta-CIT versus 99mTc-TRODAT-1. Eur J Nucl Med Mol Imaging. (2004) 31:1119–27. doi: 10.1007/s00259-004-1480-6
- 67. Kung MP, Kung HF, Billings J, Yang Y, Murphy RA, Alavi A. The characterization of IBF as a new selective dopamine D-2 receptor imaging agent. *J Nucl Med Off Publ Soc Nucl Med*. (1990) 31:648–54.
- Kim YJ, Ichise M, Ballinger JR, Vines D, Erami SS, Tatschida T, et al. Combination of dopamine transporter and D2 receptor SPECT in the diagnostic evaluation of PD, MSA, and PSP. *Mov Disord Off J Mov Disord Soc.* (2002) 17:303–12. doi: 10.1002/mds.10042
- 69. Oyanagi C, Katsumi Y, Hanakawa T, Hayashi T, Thuy D ha D, Hashikawa K, et al. Comparison of striatal dopamine D2 receptors in Parkinson's disease and progressive supranuclear palsy patients using [1231] iodobenzofuran single-photon emission computed tomography. *J Neuroimaging Off J Am Soc Neuroimaging*. (2002) 12:316–24. doi: 10.1111/j.1552-6569.2002.tb0 0139.x
- Sonni I, Fazio P, Schain M, Halldin C, Svenningsson P, Farde L, et al. Optimal acquisition time window and simplified quantification of dopamine transporter availability using 18F-FE-PE2I in healthy controls and Parkinson disease patients. J Nucl Med Off Publ Soc Nucl Med. (2016) 57:1529– 34. doi: 10.2967/jnumed.115.171231
- Prunier C, Payoux P, Guilloteau D, Chalon S, Giraudeau B, Majorel C, et al. Quantification of dopamine transporter by 123I-PE2I SPECT and the noninvasive Logan graphical method in Parkinson's disease. *J Nucl Med Off Publ Soc Nucl Med.* (2003) 44:663–70.
- Ziebell M, Andersen BB, Pinborg LH, Knudsen GM, Stokholm J, Thomsen G, et al. Striatal dopamine transporter binding does not correlate with clinical severity in dementia with Lewy bodies. J Nucl Med Off Publ Soc Nucl Med. (2013) 54:1072–6. doi: 10.2967/jnumed.112.114025

- Warren NM, Piggott MA, Greally E, Lake M, Lees AJ, Burn DJ. Basal ganglia cholinergic and dopaminergic function in progressive supranuclear palsy. *Mov Disord Off J Mov Disord Soc.* (2007) 22:1594– 600. doi: 10.1002/mds.21573
- Hall H, Ogren SO, Köhler C, Magnusson O. Animal pharmacology of raclopride, a selective dopamine D2 antagonist. *Psychopharmacol Ser.* (1989) 7:123–30. doi: 10.1007/978-3-642-74430-3_13
- Antonini A, Leenders KL, Vontobel P, Maguire RP, Missimer J, Psylla M, et al. Complementary PET studies of striatal neuronal function in the differential diagnosis between multiple system atrophy and Parkinson's disease. *Brain J Neurol.* (1997) 120 (Pt 12):2187–95. doi: 10.1093/brain/120.12.2187
- 76. Van Laere K, Clerinx K, D'Hondt E, de Groot T, Vandenberghe W. Combined striatal binding and cerebral influx analysis of dynamic 11C-raclopride PET improves early differentiation between multiple-system atrophy and Parkinson disease. J Nucl Med Off Publ Soc Nucl Med. (2010) 51:588– 95. doi: 10.2967/jnumed.109.070144
- 77. Sérrière S, Tauber C, Vercouillie J, Guilloteau D, Deloye J-B, Garreau L, et al. *In vivo* PET quantification of the dopamine transporter in rat brain with [¹⁸F]LBT-999. *Nucl Med Biol.* (2014) 41:106–13. doi: 10.1016/j.nucmedbio.2013.09.007
- Mukherjee J, Yang Z-Y, Brown T, Roemer J, Cooper M. 18Fdesmethoxyfallypride: A fluorine-18 labeled radiotracer with properties similar to carbon-11 raclopride for pet imaging studies of dopamine D2 receptors. *Life Sci.* (1996) 59:669–78. doi: 10.1016/0024-3205(96)00348-7
- Werhahn KJ, Landvogt C, Klimpe S, Buchholz H-G, Yakushev I, Siessmeier T, et al. Decreased dopamine D2/D3-receptor binding in temporal lobe epilepsy: an [18F]fallypride PET study. *Epilepsia*. (2006) 47:1392– 6. doi: 10.1111/j.1528-1167.2006.00561.x
- Mathis CA, Mason NS, Lopresti BJ, Klunk WE. Development of positron emission tomography β-amyloid plaque imaging agents. *Semin Nucl Med.* (2012) 42:423–32. doi: 10.1053/j.semnuclmed.2012.07.001
- Jack CR, Knopman DS, Jagust WJ, Shaw LM, Aisen PS, Weiner MW, et al. Hypothetical model of dynamic biomarkers of the Alzheimer's pathological cascade. *Lancet Neurol.* (2010) 9:119–28. doi: 10.1016/S1474-4422(09)70299-6
- Klunk WE, Engler H, Nordberg A, Wang Y, Blomqvist G, Holt DP, et al. Imaging brain amyloid in Alzheimer's disease with Pittsburgh Compound-B. Ann Neurol. (2004) 55:306–19. doi: 10.1002/ana.20009
- Bacskai BJ, Frosch MP, Freeman SH, Raymond SB, Augustinack JC, Johnson KA, et al. Molecular imaging with Pittsburgh Compound B confirmed at autopsy: a case report. *Arch Neurol.* (2007) 64:431– 4. doi: 10.1001/archneur.64.3.431
- Hatashita S, Yamasaki H. Clinically different stages of Alzheimer's disease associated by amyloid deposition with [11C]-PIB PET imaging. J Alzheimers Dis JAD. (2010) 21:995–1003. doi: 10.3233/JAD-2010-100222
- Fagan AM, Mintun MA, Mach RH, Lee S-Y, Dence CS, Shah AR, et al. Inverse relation between *in vivo* amyloid imaging load and cerebrospinal fluid Abeta42 in humans. *Ann Neurol.* (2006) 59:512–9. doi: 10.1002/ana.20730
- Chételat G, Villemagne VL, Bourgeat P, Pike KE, Jones G, Ames D, et al. Relationship between atrophy and beta-amyloid deposition in Alzheimer disease. *Ann Neurol.* (2010) 67:317–24. doi: 10.1002/ana.21955
- Pike KE, Savage G, Villemagne VL, Ng S, Moss SA, Maruff P, et al. Betaamyloid imaging and memory in non-demented individuals: evidence for preclinical Alzheimer's disease. *Brain J Neurol.* (2007) 130(Pt 11):2837– 44. doi: 10.1093/brain/awm238
- Payoux P, Salabert AS. New PET markers for the diagnosis of dementia. *Curr* Opin Neurol. (2017) 30:608–16. doi: 10.1097/WCO.00000000000489
- Newberg AB, Arnold SE, Wintering N, Rovner BW, Alavi A. Initial clinical comparison of 18F-florbetapir and 18F-FDG PET in patients with Alzheimer disease and controls. J Nucl Med Off Publ Soc Nucl Med. (2012) 53:902– 7. doi: 10.2967/jnumed.111.099606
- 90. Del Campo N, Payoux P, Djilali A, Delrieu J, Hoogendijk EO, Rolland Y, et al. Relationship of regional brain β -amyloid to gait speed. *Neurology.* (2016) 86:36–43. doi: 10.1212/WNL.0000000002235
- Bailly M, Ribeiro MJS, Vercouillie J, Hommet C, Gissot V, Camus V, et al. 18F-FDG and 18F-florbetapir PET in clinical practice: regional analysis in mild cognitive impairment and Alzheimer disease. *Clin Nucl Med.* (2015) 40:e111–6. doi: 10.1097/RLU.000000000000666

- Kobylecki C, Langheinrich T, Hinz R, Vardy ERLC, Brown G, Martino M-E, et al. 18F-florbetapir PET in patients with frontotemporal dementia and Alzheimer disease. J Nucl Med Off Publ Soc Nucl Med. (2015) 56:386– 91. doi: 10.2967/jnumed.114.147454
- de Lartigue J. Flutemetamol (18F): a β-amyloid positron emission tomography tracer for Alzheimer's and dementia diagnosis. *Drugs Today*. (2014) 50:219–29. doi: 10.1358/dot.2014.050.03.2116672
- 94. Duara R, Loewenstein DA, Shen Q, Barker W, Potter E, Varon D, et al. Amyloid positron emission tomography with (18)F-flutemetamol and structural magnetic resonance imaging in the classification of mild cognitive impairment and Alzheimer's disease. *Alzheimers Dement J Alzheimers Assoc*. (2013) 9:295–301. doi: 10.1016/j.jalz.2012.01.006
- 95. Morris E, Chalkidou A, Hammers A, Peacock J, Summers J, Keevil S. Diagnostic accuracy of (18)F amyloid PET tracers for the diagnosis of Alzheimer's disease: a systematic review and meta-analysis. *Eur J Nucl Med Mol Imaging*. (2016) 43:374–85. doi: 10.1007/s00259-015-3228-x
- 96. Barthel H, Luthardt J, Becker G, Patt M, Hammerstein E, Hartwig K, et al. Individualized quantification of brain β-amyloid burden: results of a proof of mechanism phase 0 florbetaben PET trial in patients with Alzheimer's disease and healthy controls. *Eur J Nucl Med Mol Imaging*. (2011) 38:1702– 14. doi: 10.1007/s00259-011-1821-1
- Chiaravalloti A, Danieli R, Lacanfora A, Palumbo B, Caltagirone C, Schillaci O. Usefulness of 18F florbetaben in diagnosis of Alzheimer's disease and other types of dementia. *Curr Alzheimer Res.* (2017) 14:154– 60. doi: 10.2174/1567205013666160620114309
- Sabri O, Sabbagh MN, Seibyl J, Barthel H, Akatsu H, Ouchi Y, et al. Florbetaben PET imaging to detect amyloid beta plaques in Alzheimer's disease: phase 3 study. *Alzheimers Dement J Alzheimers Assoc.* (2015) 11:964– 74. doi: 10.1016/j.jalz.2015.02.004
- Ong KT, Villemagne VL, Bahar-Fuchs A, Lamb F, Langdon N, Catafau AM, et al. Aβ imaging with 18F-florbetaben in prodromal Alzheimer's disease: a prospective outcome study. J Neurol Neurosurg Psychiatry. (2015) 86:431– 6. doi: 10.1136/jnnp-2014-308094
- Knopman DS, DeKosky ST, Cummings JL, Chui H, Corey-Bloom J, Relkin N, et al. Practice parameter: diagnosis of dementia (an evidence-based review). Report of the Quality Standards Subcommittee of the American Academy of Neurology. *Neurology*. (2001) 56:1143–53. doi: 10.1212/WNL.56. 9.1143
- 101. Yeo JM, Waddell B, Khan Z, Pal S. A systematic review and meta-analysis of (18)F-labeled amyloid imaging in Alzheimer's disease. *Alzheimers Dement Amst Neth.* (2015) 1:5–13. doi: 10.1016/j.dadm.2014.11.004
- 102. Rabinovici GD, Furst AJ, Alkalay A, Racine CA, O'Neil JP, Janabi M, et al. Increased metabolic vulnerability in early-onset Alzheimer's disease is not related to amyloid burden. *Brain J Neurol.* (2010) 133(Pt 2):512– 28. doi: 10.1093/brain/awp326
- 103. Lehmann M, Ghosh PM, Madison C, Laforce R, Corbetta-Rastelli C, Weiner MW, et al. Diverging patterns of amyloid deposition and hypometabolism in clinical variants of probable Alzheimer's disease. *Brain J Neurol.* (2013) 136(Pt 3):844–58. doi: 10.1093/brain/aws327
- 104. Jung Y, Whitwell JL, Duffy JR, Strand EA, Machulda MM, Senjem ML, et al. Regional β -amyloid burden does not correlate with cognitive or language deficits in Alzheimer's disease presenting as aphasia. *Eur J Neurol.* (2016) 23:313–9. doi: 10.1111/ene.12761
- 105. Laforce R, Soucy J-P, Sellami L, Dallaire-Théroux C, Brunet F, Bergeron D, et al. Molecular imaging in dementia: Past, present, and future. Alzheimers Dement. (2018) 14:1522–52. doi: 10.1016/j.jalz.2018. 06.2855
- 106. Johnson KA, Minoshima S, Bohnen NI, Donohoe KJ, Foster NL, Herscovitch P, et al. Appropriate use criteria for amyloid PET: a report of the Amyloid Imaging Task Force, the Society of Nuclear Medicine and Molecular Imaging, and the Alzheimer's Association. *Alzheimers Dement*. (2013) 9:e-1-16. doi: 10.1016/j.jalz.2013.01.002
- 107. Weller J, Budson A. Current understanding of Alzheimer's disease diagnosis and treatment. *F1000Res.* (2018) 7:F1000 Faculty Rev-1161. doi: 10.12688/f1000research.14506.1
- Delrieu J, Ousset PJ, Voisin T, Vellas B. Amyloid beta peptide immunotherapy in Alzheimer disease. *Rev Neurol.* (2014) 170:739–48. doi: 10.1016/j.neurol.2014.10.003

- Honig LS, Vellas B, Woodward M, Boada M, Bullock R, Borrie M, et al. Trial of solanezumab for mild dementia due to Alzheimer's disease. N Engl J Med. (2018) 378:321–30. doi: 10.1056/NEJMoa1705971
- 110. Hall B, Mak E, Cervenka S, Aigbirhio FI, Rowe JB, O'Brien JT. In vivo tau PET imaging in dementia: pathophysiology, radiotracer quantification, and a systematic review of clinical findings. Ageing Res Rev. (2017) 36:50– 63. doi: 10.1016/j.arr.2017.03.002
- 111. Gómez-Isla T, Hollister R, West H, Mui S, Growdon JH, Petersen RC, et al. Neuronal loss correlates with but exceeds neurofibrillary tangles in Alzheimer's disease. Ann Neurol. (1997) 41:17–24. doi: 10.1002/ana.410410106
- 112. van Rossum IA, Visser PJ, Knol DL, van der Flier WM, Teunissen CE, Barkhof F, et al. Injury markers but not amyloid markers are associated with rapid progression from mild cognitive impairment to dementia in Alzheimer's disease. *J Alzheimers Dis JAD*. (2012) 29:319–27. doi: 10.3233/JAD-2011-111694
- 113. Agdeppa ED, Kepe V, Liu J, Flores-Torres S, Satyamurthy N, Petric A, et al. Binding characteristics of radiofluorinated 6-dialkylamino-2-naphthylethylidene derivatives as positron emission tomography imaging probes for beta-amyloid plaques in Alzheimer's disease. J Neurosci Off J Soc Neurosci. (2001) 21:RC189. doi: 10.1523/JNEUROSCI.21-24-j0004.2001
- 114. Luurtsema G, Schuit RC, Takkenkamp K, Lubberink M, Hendrikse NH, Windhorst AD, et al. Peripheral metabolism of [(18)F]FDDNP and cerebral uptake of its labelled metabolites. *Nucl Med Biol.* (2008) 35:869– 74. doi: 10.1016/j.nucmedbio.2008.09.002
- 115. Okamura N, Suemoto T, Furumoto S, Suzuki M, Shimadzu H, Akatsu H, et al. Quinoline and benzimidazole derivatives: candidate probes for *in vivo* imaging of tau pathology in Alzheimer's disease. *J Neurosci Off J Soc Neurosci.* (2005) 25:10857–62. doi: 10.1523/JNEUROSCI.1738-05.2005
- 116. Fodero-Tavoletti MT, Okamura N, Furumoto S, Mulligan RS, Connor AR, McLean CA, et al. 18F-THK523: a novel *in vivo* tau imaging ligand for Alzheimer's disease. *Brain J Neurol.* (2011) 134(Pt 4):1089– 100. doi: 10.1093/brain/awr038
- 117. Fodero-Tavoletti MT, Furumoto S, Taylor L, McLean CA, Mulligan RS, Birchall I, et al. Assessing THK523 selectivity for tau deposits in Alzheimer's disease and non-Alzheimer's disease tauopathies. *Alzheimers Res Ther.* (2014) 6:11. doi: 10.1186/alzrt240
- 118. Villemagne VL, Furumoto S, Fodero-Tavoletti MT, Mulligan RS, Hodges J, Harada R, et al. *In vivo* evaluation of a novel tau imaging tracer for Alzheimer's disease. *Eur J Nucl Med Mol Imaging*. (2014) 41:816–26. doi: 10.1007/s00259-013-2681-7
- 119. Harada R, Okamura N, Furumoto S, Furukawa K, Ishiki A, Tomita N, et al. 18F-THK5351: a novel PET radiotracer for imaging neurofibrillary pathology in Alzheimer disease. J Nucl Med Off Publ Soc Nucl Med. (2016) 57:208–14. doi: 10.2967/jnumed.115.164848
- 120. Chien DT, Bahri S, Szardenings AK, Walsh JC, Mu F, Su M-Y, et al. Early clinical PET imaging results with the novel PHF-tau radioligand [F-18]-T807. J Alzheimers Dis JAD. (2013) 34:457–68. doi: 10.3233/JAD-122059
- 121. Chien DT, Szardenings AK, Bahri S, Walsh JC, Mu F, Xia C, et al. Early clinical PET imaging results with the novel PHF-tau radioligand [F18]-T808. *J Alzheimers Dis JAD*. (2014) 38:171–84. doi: 10.3233/JAD-130098
- 122. Johnson KA, Schultz A, Betensky RA, Becker JA, Sepulcre J, Rentz D, et al. Tau positron emission tomographic imaging in aging and early Alzheimer disease. Ann Neurol. (2016) 79:110–9. doi: 10.1002/ana. 24546
- 123. Brier MR, Gordon B, Friedrichsen K, McCarthy J, Stern A, Christensen J, et al. Tau and Aβ imaging, CSF measures, and cognition in Alzheimer's disease. *Sci Transl Med.* (2016) 8:338ra66. doi: 10.1126/scitranslmed.aaf2362
- 124. Chhatwal JP, Schultz AP, Marshall GA, Boot B, Gomez-Isla T, Dumurgier J, et al. Temporal T807 binding correlates with CSF tau and phospho-tau in normal elderly. *Neurology.* (2016) 87:920–6. doi: 10.1212/WNL.000000000003050
- 125. Lowe VJ, Curran G, Fang P, Liesinger AM, Josephs KA, Parisi JE, et al. An autoradiographic evaluation of AV-1451 Tau PET in dementia. Acta Neuropathol Commun. (2016) 4:58. doi: 10.1186/s40478-016-0315-6
- 126. Walji AM, Hostetler ED, Selnick H, Zeng Z, Miller P, Bennacef I, et al. Discovery of 6-(Fluoro-(18)F)-3-(1H-pyrrolo[2,3c]pyridin-1-yl)isoquinolin-5-amine ([(18)F]-MK-6240): a Positron

Molecular Imaging in Neuropsychiatry

Emission Tomography (PET) Imaging Agent for Quantification of Neurofibrillary Tangles (NFTs). *J Med Chem.* (2016) 59:4778–89. doi: 10.1021/acs.jmedchem.6b00166

- 127. Hostetler ED, Walji AM, Zeng Z, Miller P, Bennacef I, Salinas C, et al. Preclinical characterization of 18F-MK-6240, a promising PET tracer for *in vivo* quantification of human neurofibrillary tangles. J Nucl Med Off Publ Soc Nucl Med. (2016) 57:1599–606. doi: 10.2967/jnumed.115.171678
- 128. Lohith TG, Bennacef I, Vandenberghe R, Vandenbulcke M, Salinas-Valenzuela C, Declercq R, et al. First-in-human brain imaging of Alzheimer dementia patients and elderly controls with 18F-MK-6240, a PET tracer targeting neurofibrillary tangle pathology. J Nucl Med Off Publ Soc Nucl Med. (2019) 60:107–14. doi: 10.2967/jnumed.118.208215
- 129. Pedersen SF, Sandholt BV, Keller SH, Hansen AE, Clemmensen AE, Sillesen H, et al. 64Cu-DOTATATE PET/MRI for detection of activated macrophages in carotid atherosclerotic plaques. *Arterioscler Thromb Vasc Biol.* (2015) 35:1696–703. doi: 10.1161/ATVBAHA.114.305067
- Brosch JR, Farlow MR, Risacher SL, Apostolova LG. Tau imaging in alzheimer's disease diagnosis and clinical trials. *Neurotherapeutics*. (2017) 14:62–8. doi: 10.1007/s13311-016-0490-y
- Rosenmann H. Immunotherapy for targeting tau pathology in Alzheimer's disease and tauopathies. *Curr Alzheimer Res.* (2013) 10:217–28. doi: 10.2174/1567205011310030001
- 132. Novak P, Schmidt R, Kontsekova E, Zilka N, Kovacech B, Skrabana R, et al. Safety and immunogenicity of the tau vaccine AADvac1 in patients with Alzheimer's disease: a randomised, double-blind, placebo-controlled, phase 1 trial. *Lancet Neurol.* (2017) 16:123–34. doi: 10.1016/S1474-4422(16)30331-3
- 133. Panza F, Solfrizzi V, Seripa D, Imbimbo BP, Lozupone M, Santamato A, et al. Tau-based therapeutics for Alzheimer's disease: active and passive immunotherapy. *Immunotherapy*. (2016) 8:1119–34. doi: 10.2217/imt-2016-0019
- 134. Barret O, Alagille D, Sanabria S, Comley RA, Weimer RM, Borroni E, et al. Kinetic modeling of the Tau PET tracer 18F-AV-1451 in human healthy volunteers and Alzheimer disease subjects. J Nucl Med Off Publ Soc Nucl Med. (2017) 58:1124–31. doi: 10.2967/jnumed.116.182881
- 135. Maass A, Landau S, Baker SL, Horng A, Lockhart SN, La Joie R, et al. Comparison of multiple tau-PET measures as biomarkers in aging and Alzheimer's disease. *NeuroImage*. (2017) 157:448–63. doi: 10.1016/j.neuroimage.2017.05.058
- 136. Bejanin A, Schonhaut DR, La Joie R, Kramer JH, Baker SL, Sosa N, et al. Tau pathology and neurodegeneration contribute to cognitive impairment in Alzheimer's disease. *Brain J Neurol.* (2017) 140:3286–300. doi: 10.1093/brain/awx243
- Ossenkoppele R, Rabinovici GD, Smith R, Cho H, Schöll M, Strandberg O, et al. Discriminative accuracy of [18F]flortaucipir positron emission tomography for alzheimer disease vs other neurodegenerative disorders. *JAMA*. (2018) 320:1151–62. doi: 10.1001/jama.2018. 12917
- 138. Zhang W, Arteaga J, Cashion DK, Chen G, Gangadharmath U, Gomez LF, et al. A highly selective and specific PET tracer for imaging of tau pathologies. *J Alzheimers Dis JAD*. (2012) 31:601–12. doi: 10.3233/JAD-2012-120712
- Choe YS, Lee K-H. PET radioligands for imaging of tau pathology: current status. Nucl Med Mol Imaging. (2015) 49:251–7. doi: 10.1007/s13139-015-0374-9
- 140. Harada R, Okamura N, Furumoto S, Furukawa K, Ishiki A, Tomita N, et al. [(18)F]THK-5117 PET for assessing neurofibrillary pathology in Alzheimer's disease. Eur J Nucl Med Mol Imaging. (2015) 42:1052–61. doi: 10.1007/s00259-015-3035-4
- 141. Okamura N, Furumoto S, Harada R, Tago T, Yoshikawa T, Fodero-Tavoletti M, et al. Novel 18F-labeled arylquinoline derivatives for noninvasive imaging of tau pathology in Alzheimer disease. *J Nucl Med Off Publ Soc Nucl Med.* (2013) 54:1420–7. doi: 10.2967/jnumed.112.117341
- 142. Okamura N, Furumoto S, Fodero-Tavoletti MT, Mulligan RS, Harada R, Yates P, et al. Non-invasive assessment of Alzheimer's disease neurofibrillary pathology using 18F-THK5105 PET. *Brain J Neurol.* (2014) 137(Pt 6):1762– 71. doi: 10.1093/brain/awu064
- 143. Shimada H, Kitamura S, Shinotoh H, Endo H, Niwa F, Hirano S, et al. Association between A β and tau accumulations and their influence on clinical features in aging and Alzheimer's disease spectrum brains:

A [11C]PBB3-PET study. Alzheimers Dement Amst Neth. (2017) 6:11-20. doi: 10.1016/j.jalz.2016.06.998

- 144. Perez-Soriano A, Arena JE, Dinelle K, Miao Q, McKenzie J, Neilson N, et al. PBB3 imaging in Parkinsonian disorders: evidence for binding to tau and other proteins. *Mov Disord Off J Mov Disord Soc.* (2017) 32:1016– 24. doi: 10.1002/mds.27029
- 145. Shinotoh H, Shimada H, Kokubo Y, Tagai K, Niwa F, Kitamura S, et al. Tau imaging detects distinctive distribution of tau pathology in ALS/PDC on the Kii Peninsula. *Neurology*. (2019) 92:e136–47. doi: 10.1212/WNL.000000000006736
- 146. Narayanaswami V, Dahl K, Bernard-Gauthier V, Josephson L, Cumming P, Vasdev N. Emerging PET radiotracers and targets for imaging of neuroinflammation in neurodegenerative diseases: outlook beyond TSPO. *Mol Imaging*. (2018) 17:1536012118792317. doi: 10.1177/1536012118792317
- 147. Vivash L, O'Brien TJ. Imaging microglial activation with TSPO PET: lighting up neurologic diseases? J Nucl Med Off Publ Soc Nucl Med. (2016) 57:165– 8. doi: 10.2967/jnumed.114.141713
- Dupont A-C, Largeau B, Santiago Ribeiro MJ, Guilloteau D, Tronel C, Arlicot N. Translocator Protein-18 kDa (TSPO) Positron Emission Tomography (PET) imaging and its clinical impact in neurodegenerative diseases. *Int J Mol Sci.* (2017) 18:E785. doi: 10.3390/ijms18040785
- 149. Fan Z, Calsolaro V, Atkinson RA, Femminella GD, Waldman A, Buckley C, et al. Flutriciclamide (18F-GE180) PET: first-in-human PET study of novel third-generation *in vivo* marker of human translocator protein. *J Nucl Med Off Publ Soc Nucl Med.* (2016) 57:1753–9. doi: 10.2967/jnumed.115. 169078
- 150. Ikawa M, Lohith TG, Shrestha S, Telu S, Zoghbi SS, Castellano S, et al. 11C-ER176, a radioligand for 18-kDa translocator protein, has adequate sensitivity to robustly image all three affinity genotypes in human brain. J Nucl Med Off Publ Soc Nucl Med. (2017) 58:320–5. doi: 10.2967/jnumed.116.178996
- 151. Rodriguez-Vieitez E, Ni R, Gulyás B, Tóth M, Häggkvist J, Halldin C, et al. Astrocytosis precedes amyloid plaque deposition in Alzheimer APPswe transgenic mouse brain: a correlative positron emission tomography and *in vitro* imaging study. *Eur J Nucl Med Mol Imaging*. (2015) 42:1119– 32. doi: 10.1007/s00259-015-3047-0
- 152. Shukuri M, Takashima-Hirano M, Tokuda K, Takashima T, Matsumura K, Inoue O, et al. *In vivo* expression of cyclooxygenase-1 in activated microglia and macrophages during neuroinflammation visualized by PET with 11Cketoprofen methyl ester. *J Nucl Med Off Publ Soc Nucl Med.* (2011) 52:1094– 101. doi: 10.2967/jnumed.110.084046
- 153. Ohnishi A, Senda M, Yamane T, Mikami T, Nishida H, Nishio T, et al. Exploratory human PET study of the effectiveness of (11)C-ketoprofen methyl ester, a potential biomarker of neuroinflammatory processes in Alzheimer's disease. *Nucl Med Biol.* (2016) 43:438–44. doi: 10.1016/j.nucmedbio.2016.04.005
- 154. Boutagy NE, Wu J, Cai Z, Zhang W, Booth CJ, Kyriakides TC, et al. *In vivo* reactive oxygen species detection with a novel positron emission tomography tracer, 18F-DHMT, allows for early detection of anthracyclineinduced cardiotoxicity in rodents. *JACC Basic Transl Sci.* (2018) 3:378– 90. doi: 10.1016/j.jacbts.2018.02.003
- 155. Hou C, Hsieh C-J, Li S, Lee H, Graham TJ, Xu K, et al. Development of a positron emission tomography radiotracer for imaging elevated levels of superoxide in neuroinflammation. ACS Chem Neurosci. (2018) 9:578– 86. doi: 10.1021/acschemneuro.7b00385
- 156. Alam MM, Lee J, Lee S-Y. Recent progress in the development of TSPO PET ligands for neuroinflammation imaging in neurological diseases. *Nucl Med Mol Imaging*. (2017) 51:283–96. doi: 10.1007/s13139-017-0475-8
- 157. Passamonti L, Rodríguez PV, Hong YT, Allinson KSJ, Bevan-Jones WR, Williamson D, et al. [11C]PK11195 binding in Alzheimer disease and progressive supranuclear palsy. *Neurology.* (2018) 90:e1989–96. doi: 10.1212/WNL.00000000005610
- 158. Edison P, Archer HA, Gerhard A, Hinz R, Pavese N, Turkheimer FE, et al. Microglia, amyloid, and cognition in Alzheimer's disease: An [11C](R)PK11195-PET and [11C]PIB-PET study. *Neurobiol Dis.* (2008) 32:412–9. doi: 10.1016/j.nbd.2008.08.001
- 159. Hamelin L, Lagarde J, Dorothée G, Leroy C, Labit M, Comley RA, et al. Early and protective microglial activation in Alzheimer's disease: a prospective

study using 18F-DPA-714 PET imaging. Brain J Neurol. (2016) 139(Pt 4):1252-64. doi: 10.1093/brain/aww017

- 160. Golla SSV, Boellaard R, Oikonen V, Hoffmann A, van Berckel BNM, Windhorst AD, et al. Quantification of [18F]DPA-714 binding in the human brain: initial studies in healthy controls and Alzheimer's disease patients. *J Cereb Blood Flow Metab Off J Int Soc Cereb Blood Flow Metab.* (2015) 35:766–72. doi: 10.1038/jcbfm.2014.261
- 161. Varrone A, Mattsson P, Forsberg A, Takano A, Nag S, Gulyás B, et al. *In vivo* imaging of the 18-kDa translocator protein (TSPO) with [18F]FEDAA1106 and PET does not show increased binding in Alzheimer's disease patients. *Eur J Nucl Med Mol Imaging.* (2013) 40:921–31. doi: 10.1007/s00259-013-2359-1
- 162. Takano A, Piehl F, Hillert J, Varrone A, Nag S, Gulyás B, et al. *In vivo* TSPO imaging in patients with multiple sclerosis: a brain PET study with [18F]FEDAA1106. *EJNMMI Res.* (2013) 3:30. doi: 10.1186/2191-219X-3-30
- 163. Wadsworth H, Jones PA, Chau W-F, Durrant C, Fouladi N, Passmore J, et al. [¹⁸F]GE-180: a novel fluorine-18 labelled PET tracer for imaging Translocator protein 18 kDa (TSPO). *Bioorg Med Chem Lett.* (2012) 22:1308– 13. doi: 10.1016/j.bmcl.2011.12.084
- 164. Vomacka L, Albert NL, Lindner S, Unterrainer M, Mahler C, Brendel M, et al. TSPO imaging using the novel PET ligand [18F]GE-180: quantification approaches in patients with multiple sclerosis. *EJNMMI Res.* (2017) 7:89. doi: 10.1186/s13550-017-0340-x
- 165. Suridjan I, Pollock BG, Verhoeff NPLG, Voineskos AN, Chow T, Rusjan PM, et al. *In-vivo* imaging of grey and white matter neuroinflammation in Alzheimer's disease: a positron emission tomography study with a novel radioligand, [18F]-FEPPA. *Mol Psychiatry.* (2015) 20:1579–87. doi: 10.1038/mp.2015.1
- 166. Rodriguez-Vieitez E, Saint-Aubert L, Carter SF, Almkvist O, Farid K, Schöll M, et al. Diverging longitudinal changes in astrocytosis and amyloid PET in autosomal dominant Alzheimer's disease. *Brain J Neurol.* (2016) 139(Pt 3):922–36. doi: 10.1093/brain/awv404
- 167. Singhal T, O'Connor K, Dubey S, Belanger AP, Hurwitz S, Chu R, et al. 18F-PBR06 versus 11C-PBR28 PET for assessing white matter translocator protein binding in multiple sclerosis. *Clin Nucl Med.* (2018) 43:e289– 95. doi: 10.1097/RLU.00000000002179
- Colasanti A, Guo Q, Muhlert N, Giannetti P, Onega M, Newbould RD, et al. *In vivo* assessment of brain white matter inflammation in multiple sclerosis with (18)F-PBR111 PET. *J Nucl Med Off Publ Soc Nucl Med.* (2014) 55:1112–8. doi: 10.2967/jnumed.113.135129
- 169. Ottoy J, De Picker L, Verhaeghe J, Deleye S, Wyffels L, Kosten L, et al. 18F-PBR111 PET imaging in healthy controls and schizophrenia: test-retest reproducibility and quantification of neuroinflammation. J Nucl Med Off Publ Soc Nucl Med. (2018) 59:1267–74. doi: 10.2967/jnumed.117.203315
- 170. Amhaoul H, Hamaide J, Bertoglio D, Reichel SN, Verhaeghe J, Geerts E, et al. Brain inflammation in a chronic epilepsy model: Evolving pattern of the translocator protein during epileptogenesis. *Neurobiol Dis.* (2015) 82:526–39. doi: 10.1016/j.nbd.2015.09.004
- 171. Fuchigami T, Nakayama M, Yoshida S. Development of PET and SPECT probes for glutamate receptors. *ScientificWorldJournal*. (2015) 2015:716514. doi: 10.1155/2015/716514
- 172. Bressan RA, Erlandsson K, Mulligan RS, Gunn RN, Cunningham VJ, Owens J, et al. Evaluation of NMDA receptors *in vivo* in schizophrenic patients with [123I]CNS 1261 and SPET: preliminary findings. *Ann N Y Acad Sci.* (2003) 1003:364–7. doi: 10.1196/annals.1300.027
- Bressan RA, Erlandsson K, Stone JM, Mulligan RS, Krystal JH, Ell PJ, et al. Impact of schizophrenia and chronic antipsychotic treatment on [1231]CNS-1261 binding to N-methyl-D-aspartate receptors *in vivo. Biol Psychiatry*. (2005) 58:41–6. doi: 10.1016/j.biopsych.2005.03.016
- 174. Zanotti-Fregonara P, Xu R, Zogibbi SS, Liow J-S, Fujita M, Veronese M, et al. The PET radioligand 18F-FIMX images and quantifies metabotropic glutamate receptor 1 in proportion to the regional density of its gene transcript in human brain. J Nucl Med Off Publ Soc Nucl Med. (2016) 57:242–7. doi: 10.2967/jnumed.115.162461
- 175. Barret O, Tamagnan G, Batis J, Jennings D, Zubal G, Russell D, et al. Quantitation of glutamate mGluR5 receptor with 18F-FPEB PET in humans. *J Nucl Med.* (2010) 51(Suppl. 2):215. doi: 10.1016/j.neuroimage.2010.04.164

- 176. Leurquin-Sterk G, Ceccarini J, Crunelle CL, de Laat B, Verbeek J, Deman S, et al. Lower limbic metabotropic glutamate receptor 5 availability in alcohol dependence. J Nucl Med Off Publ Soc Nucl Med. (2018) 59:682–90. doi: 10.2967/jnumed.117.199422
- 177. Abdallah CG, Hannestad J, Mason GF, Holmes SE, DellaGioia N, Sanacora G, et al. Metabotropic glutamate receptor 5 and glutamate involvement in major depressive disorder: a multimodal imaging study. *Biol Psychiatry Cogn Neurosci Neuroimaging*. (2017) 2:449–56. doi: 10.1016/j.bpsc.2017.03.019
- 178. Fatemi SH, Wong DF, Brašić JR, Kuwabara H, Mathur A, Folsom TD, et al. Metabotropic glutamate receptor 5 tracer [18F]-FPEB displays increased binding potential in postcentral gyrus and cerebellum of male individuals with autism: a pilot PET study. *Cerebellum Ataxias*. (2018) 5:3. doi: 10.1186/s40673-018-0082-1
- 179. Salabert A-S, Fonta C, Fontan C, Adel D, Alonso M, Pestourie C, et al. Radiolabeling of [18F]-fluoroethylnormemantine and initial *in vivo* evaluation of this innovative PET tracer for imaging the PCP sites of NMDA receptors. *Nucl Med Biol.* (2015) 42:643–53. doi: 10.1016/j.nucmedbio.2015.04.001
- 180. Martinez D, Slifstein M, Nabulsi N, Grassetti A, Urban NBL, Perez A, et al. Imaging glutamate homeostasis in cocaine addiction with the metabotropic glutamate receptor 5 positron emission tomography radiotracer [(11)C]ABP688 and magnetic resonance spectroscopy. *Biol Psychiatry.* (2014) 75:165–71. doi: 10.1016/j.biopsych.2013.06.026
- 181. Deschwanden A, Karolewicz B, Feyissa AM, Treyer V, Ametamey SM, Johayem A, et al. Reduced metabotropic glutamate receptor 5 density in major depression determined by [(11)C]ABP688 PET and postmortem study. Am J Psychiatry. (2011) 168:727–34. doi: 10.1176/appi.ajp.2011.09111607
- 182. Leuzy A, Zimmer ER, Dubois J, Pruessner J, Cooperman C, Soucy J-P, et al. *In vivo* characterization of metabotropic glutamate receptor type 5 abnormalities in behavioral variant FTD. *Brain Struct Funct.* (2016) 221:1387–402. doi: 10.1007/s00429-014-0978-3
- 183. Akkus F, Mihov Y, Treyer V, Ametamey SM, Johayem A, Senn S, et al. Metabotropic glutamate receptor 5 binding in male patients with alcohol use disorder. *Transl Psychiatry.* (2018) 8:17. doi: 10.1038/s41398-017-0066-6
- 184. Toyohara J, Sakata M, Oda K, Ishii K, Ito K, Hiura M, et al. Initial human PET studies of metabotropic glutamate receptor type 1 ligand 11C-ITMM. J Nucl Med Off Publ Soc Nucl Med. (2013) 54:1302– 7. doi: 10.2967/jnumed.113.119891
- 185. Sephton SM, Herde AM, Mu L, Keller C, Rüdisühli S, Auberson Y, et al. Preclinical evaluation and test-retest studies of [(18)F]PSS232, a novel radioligand for targeting metabotropic glutamate receptor 5 (mGlu5). *Eur J Nucl Med Mol Imaging*. (2015) 42:128–37. doi: 10.1007/s00259-014-2883-7
- 186. Warnock G, Sommerauer M, Mu L, Pla Gonzalez G, Geistlich S, Treyer V, et al. A first-in-man PET study of [18F]PSS232, a fluorinated ABP688 derivative for imaging metabotropic glutamate receptor subtype 5. *Eur J Nucl Med Mol Imaging*. (2018) 45:1041–51. doi: 10.1007/s00259-017-3879-x
- 187. Laere KV, Koole M, Hoon J de, Hecken AV, Langlois X, Andres JI, et al. Biodistribution, dosimetry and kinetic modeling of [11C]JNJ-42491293, a PET tracer for the mGluR2 receptor in the human brain. *J Nucl Med.* (2012) 53(Suppl. 1):355.
- 188. Sahai S. Glutamate in the mammalian CNS. Eur Arch Psychiatry Clin Neurosci. (1990) 240:121–33. doi: 10.1007/BF02189982
- 189. Villmann C, Strutz N, Morth T, Hollmann M. Investigation by ion channel domain transplantation of rat glutamate receptor subunits, orphan receptors and a putative NMDA receptor subunit. *Eur J Neurosci.* (1999) 11:1765– 78. doi: 10.1046/j.1460-9568.1999.00594.x
- 190. Paarmann I, Frermann D, Keller BU, Villmann C, Breitinger HG, Hollmann M. Kinetics and subunit composition of NMDA receptors in respiratory-related neurons. J Neurochem. (2005) 93:812–24. doi: 10.1111/j.1471-4159.2005.03027.x
- Petrenko AB, Yamakura T, Baba H, Shimoji K. The role of N-methyl-D-aspartate (NMDA) receptors in pain: a review. *Anesth Analg.* (2003) 97:1108–16. doi: 10.1213/01.ANE.0000081061.12235.55
- 192. Dingledine R, Borges K, Bowie D, Traynelis SF. The glutamate receptor ion channels. *Pharmacol Rev.* (1999) 51:7–61.

- 193. Song XJ, Zhao ZQ. Cooperative interaction among the various regulatory sites within the NMDA receptor-channel complex in modulating the evoked responses to noxious thermal stimuli of spinal dorsal horn neurons in the cat. *Exp Brain Res.* (1998) 120:257–62. doi: 10.1007/s002210050399
- 194. Sattler R, Xiong Z, Lu WY, Hafner M, MacDonald JF, Tymianski M. Specific coupling of NMDA receptor activation to nitric oxide neurotoxicity by PSD-95 protein. *Science*. (1999) 284:1845–8. doi: 10.1126/science.284.5421.1845
- Leker RR, Shohami E. Cerebral ischemia and trauma-different etiologies yet similar mechanisms: neuroprotective opportunities. *Brain Res Brain Res Rev.* (2002) 39:55–73. doi: 10.1016/S0165-0173(02)00157-1
- 196. Kalia LV, Kalia SK, Salter MW. NMDA receptors in clinical neurology: excitatory times ahead. *Lancet Neurol.* (2008) 7:742–55. doi: 10.1016/S1474-4422(08)70165-0
- 197. Lau CG, Zukin RS. NMDA receptor trafficking in synaptic plasticity and neuropsychiatric disorders. *Nat Rev Neurosci.* (2007) 8:413–26. doi: 10.1038/nrn2153
- Ponchant M, Kamenkaj M, Crouzel C. Synthesis of 3-[18F]-fluoromethyl-TCP1, A potential tool for pet study of the nmda receptor channel complex. *J Label Compd Radiopharm.* (1992) 31:955–60. doi: 10.1002/jlcr.2580311115
- Ponchant M, Crouzel C, Kamenka JM, Pappata S. Synthesis of a new analog of PCP Fluorine-18 3-fluoromethyl-TCP, a potent ligand for the NMDA glutamatergic receptor. J Label Compd Radiopharm. (1993) 32:352–3.
- 200. Shiue C-Y, Vallabhahosula S, Wolf AP, Dewey SL, Fowler JS, Schlyer DJ, et al. Carbon-11 labelled ketamine—Synthesis, distribution in mice and PET studies in baboons. *Nucl Med Biol.* (1997) 24:145–50. doi: 10.1016/S0969-8051(96)00186-2
- Ametamey SM, Bruehlmeier M, Kneifel S, Kokic M, Honer M, Arigoni M, et al. PET studies of 18F-memantine in healthy volunteers. *Nucl Med Biol.* (2002) 29:227–31. doi: 10.1016/S0969-8051(01)00293-1
- 202. Ametamey SM, Samnick S, Leenders KL, Vontobel P, Quack G, Parsons CG, et al. Fluorine-18 radiolabelling, biodistribution studies and preliminary pet evaluation of a new memantine derivative for imaging the NMDA receptor. J Recept Signal Transduct. (1999) 19:129–41. doi: 10.3109/10799899909036640
- Kiesewetter DO, Finn RD, Rice KC, Monn JA. Synthesis of 11Clabeled (±)-5-methyl-10, 11-dihydro-5H-dibenzo[a,d]cyclohepten-5, 10imine [(±)-[11C]MK801]. Int J Rad Appl Instrum. (1990) 41:139– 42. doi: 10.1016/0883-2889(90)90098-2
- 204. Brown DR, Wyper DJ, Owens J, Patterson J, Kelly RC, Hunter R, et al. 123Iodo-MK-801: a spect agent for imaging the pattern and extent of glutamate (NMDA) receptor activation in Alzheimer's disease. J Psychiatr Res. (1997) 31:605–19. doi: 10.1016/S0022-3956(97)00031-9
- Majo VJ, Prabhakaran J, Mann JJ, Kumar JSD. PET and SPECT tracers for glutamate receptors. *Drug Discov Today*. (2013) 18:173– 84. doi: 10.1016/j.drudis.2012.10.004
- 206. Sobrio F, Gilbert G, Perrio C, Barré L, Debruyne D. PET and SPECT imaging of the NMDA receptor system: an overview of radiotracer development. *Mini Rev Med Chem.* (2010) 10:870–86. doi: 10.2174/138955710791608299
- 207. Stone JM. Imaging the glutamate system in humans: relevance to drug discovery for schizophrenia. *Curr Pharm Des.* (2009) 15:2594– 602. doi: 10.2174/138161209788957438
- McGinnity CJ, Hammers A, Riaño Barros DA, Luthra SK, Jones PA, Trigg W, et al. Initial evaluation of 18F-GE-179, a putative PET Tracer for activated N-methyl D-aspartate receptors. J Nucl Med Off Publ Soc Nucl Med. (2014) 55:423–30. doi: 10.2967/jnumed.113.130641
- 209. López-Picón F, Snellman A, Shatillo O, Lehtiniemi P, Grönroos TJ, Marjamäki P, et al. *Ex vivo* tracing of NMDA and GABA-A receptors in rat brain after traumatic brain injury using 18F-GE-179 and 18F-GE-194 autoradiography. *J Nucl Med Off Publ Soc Nucl Med.* (2016) 57:1442– 7. doi: 10.2967/jnumed.115.167403
- 210. Zhou W, Bao W, Jiang D, Kong Y, Hua F, Lu X, et al. [18F]-GE-179 positron emission tomography (PET) tracer for N-methyl-d-aspartate receptors: One-pot synthesis and preliminary micro-PET study in a rat model of MCAO. *Nucl Med Biol.* (2018) 61:45–55. doi: 10.1016/j.nucmedbio.2018. 04.002
- 211. Schoenberger M, Schroeder FA, Placzek MS, Carter RL, Rosen BR, Hooker JM, et al. *In vivo* [18F]GE-179 brain signal does not show NMDA-specific modulation with drug challenges in rodents and nonhuman primates. ACS Chem Neurosci. (2018) 9:298–305. doi: 10.1021/acschemneuro.7b00327

- 212. Salabert A-S, Mora-Ramirez E, Beaurain M, Alonso M, Fontan C, Tahar HB, et al. Evaluation of [18F]FNM biodistribution and dosimetry based on whole-body PET imaging of rats. *Nucl Med Biol.* (2018) 59:1– 8. doi: 10.1016/j.nucmedbio.2017.12.003
- 213. van der Aart J, Golla SSV, van der Pluijm M, Schwarte LA, Schuit RC, Klein PJ, et al. First in human evaluation of [18F]PK-209, a PET ligand for the ion channel binding site of NMDA receptors. *EJNMMI Res.* (2018) 8:69. doi: 10.1186/s13550-018-0424-2
- 214. Roger G, Dollé F, De Bruin B, Liu X, Besret L, Bramoullé Y, et al. Radiosynthesis and pharmacological evaluation of [11C]EMD-95885: a high affinity ligand for NR2B-containing NMDA receptors. *Bioorg Med Chem.* (2004) 12:3229–37. doi: 10.1016/j.bmc.2004.03.065
- 215. Labas R, Gilbert G, Nicole O, Dhilly M, Abbas A, Tirel O, et al. Synthesis, evaluation and metabolic studies of radiotracers containing a 4-(4-[18F]-fluorobenzyl)piperidin-1-yl moiety for the PET imaging of NR2B NMDA receptors. Eur J Med Chem. (2011) 46:2295–309. doi: 10.1016/j.ejmech.2011.03.013
- 216. Yamasaki T, Maeda J, Fujinaga M, Nagai Y, Hatori A, Yui J, et al. PET brain kinetics studies of (11)C-ITDM and (11)C-ITDM, radioprobes for metabotropic glutamate receptor type 1, in a nonhuman primate. *Am J Nucl Med Mol Imaging*, (2014) 4:260–9.
- Pillai RLI, Tipre DN. Metabotropic glutamate receptor 5 a promising target in drug development and neuroimaging. *Eur J Nucl Med Mol Imaging*. (2016) 43:1151–70. doi: 10.1007/s00259-015-3301-5
- Sullivan EV, Adalsteinsson E, Sood R, Mayer D, Bell R, McBride W, et al. Longitudinal brain magnetic resonance imaging study of the alcoholpreferring rat. Part I: adult brain growth. *Alcohol Clin Exp Res.* (2006) 30:1234–47. doi: 10.1111/j.1530-0277.2006.00145.x
- 219. Sullivan JM, Lim K, Labaree D, Lin S, McCarthy TJ, Seibyl JP, et al. Kinetic analysis of the metabotropic glutamate subtype 5 tracer [18F]FPEB in bolus and bolus-plus-constant-infusion studies in humans. J Cereb Blood Flow Metab. (2013) 33:532. doi: 10.1038/jcbfm.2012.195
- 220. Kang Y, Henchcliffe C, Verma A, Vallabhajosula S, He B, Kothari PJ, et al. 18F-FPEB PET/CT shows mGluR5 upregulation in Parkinson's disease. J Neuroimaging Off J Am Soc Neuroimaging. (2019) 29:97–103. doi: 10.1111/jon.12563
- 221. de Laat B, Weerasekera A, Leurquin-Sterk G, Gsell W, Bormans G, Himmelreich U, et al. Effects of alcohol exposure on the glutamatergic system: a combined longitudinal 18 F-FPEB and 1 H-MRS study in rats. *Addict Biol.* (2018) 24:696–706. doi: 10.1111/adb.12635
- 222. Holmes SE, Girgenti MJ, Davis MT, Pietrzak RH, DellaGioia N, Nabulsi N, et al. Altered metabotropic glutamate receptor 5 markers in PTSD: *in vivo* and postmortem evidence. *Proc Natl Acad Sci USA*. (2017) 114:8390–5. doi: 10.1073/pnas.1701749114
- 223. Ametamey SM, Treyer V, Streffer J, Wyss MT, Schmidt M, Blagoev M, et al. Human PET studies of metabotropic glutamate receptor subtype 5 with 11C-ABP688. J Nucl Med Off Publ Soc Nucl Med. (2007) 48:247–52.
- 224. Burger C, Deschwanden A, Ametamey S, Johayem A, Mancosu B, Wyss M, et al. Evaluation of a bolus/infusion protocol for 11C-ABP688, a PET tracer for mGluR5. *Nucl Med Biol.* (2010) 37:845– 51. doi: 10.1016/j.nucmedbio.2010.04.107
- 225. DuBois JM, Rousset OG, Guiot M-C, Hall JA, Reader AJ, Soucy J-P, et al. Metabotropic Glutamate Receptor Type 5 (mGluR5) cortical abnormalities in focal cortical dysplasia identified *in vivo* with [11C]ABP688 Positron-Emission Tomography (PET) imaging. *Cereb Cortex N Y N.* (2016) 26:4170– 9. doi: 10.1093/cercor/bhw249
- 226. Akkus F, Treyer V, Ametamey SM, Johayem A, Buck A, Hasler G. Metabotropic glutamate receptor 5 neuroimaging in schizophrenia. *Schizophr Res.* (2017) 183:95–101. doi: 10.1016/j.schres.2016.11.008
- 227. Kim J-H, Joo Y-H, Son Y-D, Kim J-H, Kim Y-K, Kim H-K, et al. *In vivo* metabotropic glutamate receptor 5 availabilityassociated functional connectivity alterations in drug-naïve young adults with major depression. *Eur Neuropsychopharmacol.* (2018) 29:278–90. doi: 10.1016/j.euroneuro.2018.12.001
- 228. Esterlis I, DellaGioia N, Pietrzak RH, Matuskey D, Nabulsi N, Abdallah CG, et al. Ketamine-induced reduction in mGluR5 availability is associated with an antidepressant response: an [11C]ABP688 and PET imaging study in depression. *Mol Psychiatry*. (2018) 23:824–32. doi: 10.1038/mp.2017.58

- 229. DeLorenzo C, DellaGioia N, Bloch M, Sanacora G, Nabulsi N, Abdallah C, et al. *In vivo* ketamine-induced changes in [¹¹C]ABP688 binding to metabotropic glutamate receptor subtype 5. *Biol Psychiatry.* (2015) 77:266–75. doi: 10.1016/j.biopsych.2014.06.024
- 230. Kosten L, Verhaeghe J, Wyffels L, Stroobants S, Staelens S. Acute ketamine infusion in rat does not affect *in vivo* [11C]ABP688 binding to metabotropic glutamate receptor subtype 5. *Mol Imaging.* (2018) 17:1536012118788636. doi: 10.1177/1536012118788636
- 231. O'Gorman Tuura R, Warnock G, Ametamey S, Treyer V, Noeske R, Buck A, et al. Imaging glutamate redistribution after acute N-acetylcysteine administration: a simultaneous PET/MR study. *NeuroImage*. (2019) 184:826–33. doi: 10.1016/j.neuroimage.2018.10.017
- 232. Müller Herde A, Boss SD, He Y, Schibli R, Mu L, Ametamey SM. Ketamine and ceftriaxone-induced alterations in glutamate levels do not impact the specific binding of metabotropic glutamate receptor subtype 5 radioligand [18F]PSS232 in the rat brain. *Pharm Basel Switz.* (2018) 11:E83. doi: 10.3390/ph11030083
- 233. Leurquin-Sterk G, Celen S, Laere KV, Koole M, Bormans G, Langlois X, et al. What we observe *in vivo* is not always what we see *in vitro*: development and validation of 11C-JNJ-42491293, a novel radioligand for mGluR2. *J Nucl Med.* (2017) 58:110–6. doi: 10.2967/jnumed.116.176628
- Roy R, Niccolini F, Pagano G, Politis M. Cholinergic imaging in dementia spectrum disorders. *Eur J Nucl Med Mol Imaging*. (2016) 43:1376– 86. doi: 10.1007/s00259-016-3349-x
- Perry EK, Gibson PH, Blessed G, Perry RH, Tomlinson BE. Neurotransmitter enzyme abnormalities in senile dementia: choline acetyltransferase and glutamic acid decarboxylase activities in necropsy brain tissue. J Neurol Sci. (1977) 34:247–65. doi: 10.1016/0022-510X(77)90073-9
- Davis KL, Mohs RC, Marin D, Purohit DP, Perl DP, Lantz M, et al. Cholinergic markers in elderly patients with early signs of Alzheimer disease. *JAMA*. (1999) 281:1401–6. doi: 10.1001/jama.281.15.1401
- 237. Kuhl DE, Koeppe RA, Minoshima S, Snyder SE, Ficaro EP, Foster NL, et al. *In vivo* mapping of cerebral acetylcholinesterase activity in aging and Alzheimer's disease. *Neurology*. (1999) 52:691–9. doi: 10.1212/WNL.52.4.691
- 238. Shinotoh H, Namba H, Yamaguchi M, Fukushi K, Nagatsuka S, Iyo M, et al. Positron emission tomographic measurement of acetylcholinesterase activity reveals differential loss of ascending cholinergic systems in Parkinson's disease and progressive supranuclear palsy. Ann Neurol. (1999) 46:62–9.
- 239. Bohnen NI, Kaufer DI, Ivanco LS, Lopresti B, Koeppe RA, Davis JG, et al. Cortical cholinergic function is more severely affected in parkinsonian dementia than in Alzheimer disease: an *in vivo* positron emission tomographic study. *Arch Neurol.* (2003) 60:1745–8. doi: 10.1001/archneur.60.12.1745
- 240. Bohnen NI, Kaufer DI, Hendrickson R, Ivanco LS, Lopresti B, Davis JG, et al. Cognitive correlates of alterations in acetylcholinesterase in Alzheimer's disease. *Neurosci Lett.* (2005) 380:127–32. doi: 10.1016/j.neulet.2005.01.031
- 241. Hilker R, Thomas AV, Klein JC, Weisenbach S, Kalbe E, Burghaus L, et al. Dementia in Parkinson disease: functional imaging of cholinergic and dopaminergic pathways. *Neurology.* (2005) 65:1716–22. doi: 10.1212/01.wnl.0000191154.78131.f6
- Eggers C, Herholz K, Kalbe E, Heiss W-D. Cortical acetylcholine esterase activity and ApoE4-genotype in Alzheimer disease. *Neurosci Lett.* (2006) 408:46–50. doi: 10.1016/j.neulet.2006.08.061
- 243. Irie T, Fukushi K, Akimoto Y, Tamagami H, Nozaki T. Design and evaluation of radioactive acetylcholine analogs for mapping brain acetylcholinesterase (AchE) *in vivo. Nucl Med Biol.* (1994) 21:801– 8. doi: 10.1016/0969-8051(94)90159-7
- 244. Koeppe RA, Frey KA, Snyder SE, Meyer P, Kilbourn MR, Kuhl DE. Kinetic modeling of N-[11C]Methylpiperidin-4-yl propionate: alternatives for analysis of an irreversible positron emission tomography tracer for measurement of acetylcholinesterase activity in human brain. *J Cereb Blood Flow Metab.* (1999) 19:1150–63. doi: 10.1097/00004647-199910000-00012
- 245. Mazere J, Meissner WG, Sibon I, Lamare F, Tison F, Allard M, et al. [(123)I]-IBVM SPECT imaging of cholinergic systems in multiple system atrophy: a specific alteration of the ponto-thalamic cholinergic pathways (Ch5-Ch6). *NeuroImage Clin.* (2013) 3:212–7. doi: 10.1016/j.nicl.2013.07.012
- 246. Nejad-Davarani S, Koeppe RA, Albin RL, Frey KA, Müller MLTM, Bohnen NI. Quantification of brain cholinergic denervation in dementia with Lewy

bodies using PET imaging with [18F]-FEOBV. *Mol Psychiatry*. (2018) 24:322-7. doi: 10.1038/s41380-018-0130-5

- 247. Petrou M, Frey KA, Kilbourn MR, Scott PJH, Raffel DM, Bohnen NI, et al. *In vivo* imaging of human cholinergic nerve terminals with (-)-5-(18)F-fluoroethoxybenzovesamicol: biodistribution, dosimetry, and tracer kinetic analyses. *J Nucl Med Off Publ Soc Nucl Med.* (2014) 55:396– 404. doi: 10.2967/jnumed.113.124792
- 248. Nordberg A, Hartvig P, Lilja A, Viitanen M, Amberla K, Lundqvist H, et al. Decreased uptake and binding of 11C-nicotine in brain of Alzheimer patients as visualized by positron emission tomography. *J Neural Transm Park Dis Dement Sect.* (1990) 2:215–24. doi: 10.1007/BF02257652
- Nordberg A, Lundqvist H, Hartvig P, Lilja A, Långström B. Kinetic analysis of regional (S)(-)11C-nicotine binding in normal and Alzheimer brains-*in* vivo assessment using positron emission tomography. Alzheimer Dis Assoc Disord. (1995) 9:21–7. doi: 10.1097/0002093-199505000-00006
- 250. Kadir A, Almkvist O, Wall A, Långström B, Nordberg A. PET imaging of cortical 11C-nicotine binding correlates with the cognitive function of attention in Alzheimer's disease. *Psychopharmacology*. (2006) 188:509– 20. doi: 10.1007/s00213-006-0447-7
- 251. Sabbagh MN, Shah F, Reid RT, Sue L, Connor DJ, Peterson LKN, et al. Pathologic and nicotinic receptor binding differences between mild cognitive impairment, Alzheimer disease, and normal aging. *Arch Neurol.* (2006) 63:1771–6. doi: 10.1001/archneur.63.12.1771
- 252. O'Brien JT, Colloby SJ, Pakrasi S, Perry EK, Pimlott SL, Wyper DJ, et al. Alpha4beta2 nicotinic receptor status in Alzheimer's disease using 123I-5IA-85380 single-photon-emission computed tomography. J Neurol Neurosurg Psychiatry. (2007) 78:356–62. doi: 10.1136/jnnp.2006.108209
- Sabri O, Kendziorra K, Wolf H, Gertz H-J, Brust P. Acetylcholine receptors in dementia and mild cognitive impairment. *Eur J Nucl Med Mol Imaging*. (2008) 35 (Suppl. 1):S30–45. doi: 10.1007/s00259-007-0701-1
- 254. Okada H, Ouchi Y, Ogawa M, Futatsubashi M, Saito Y, Yoshikawa E, et al. Alterations in $\alpha 4\beta 2$ nicotinic receptors in cognitive decline in Alzheimer's aetiopathology. *Brain J Neurol.* (2013) 136(Pt 10):3004–17. doi: 10.1093/brain/awt195
- 255. Hu M, Waring JF, Gopalakrishnan M, Li J. Role of GSK-3beta activation and alpha7 nAChRs in Abeta(1-42)-induced tau phosphorylation in PC12 cells. J Neurochem. (2008) 106:1371–7. doi: 10.1111/j.1471-4159.2008.05483.x
- 256. Dziewczapolski G, Glogowski CM, Masliah E, Heinemann SF. Deletion of the alpha 7 nicotinic acetylcholine receptor gene improves cognitive deficits and synaptic pathology in a mouse model of Alzheimer's disease. J Neurosci Off J Soc Neurosci. (2009) 29:8805–15. doi: 10.1523/JNEUROSCI.6159-08.2009
- 257. Asahina M, Suhara T, Shinotoh H, Inoue O, Suzuki K, Hattori T. Brain muscarinic receptors in progressive supranuclear palsy and Parkinson's disease: a positron emission tomographic study. *J Neurol Neurosurg Psychiatry.* (1998) 65:155–63. doi: 10.1136/jnnp.65.2.155
- 258. Colloby SJ, Pakrasi S, Firbank MJ, Perry EK, Piggott MA, Owens J, et al. In vivo SPECT imaging of muscarinic acetylcholine receptors using (R,R) 123I-QNB in dementia with Lewy bodies and Parkinson's disease dementia. NeuroImage. (2006) 33:423–9. doi: 10.1016/j.neuroimage.2006.07.026
- 259. Kadir A, Darreh-Shori T, Almkvist O, Wall A, Grut M, Strandberg B, et al. PET imaging of the *in vivo* brain acetylcholinesterase activity and nicotine binding in galantamine-treated patients with AD. *Neurobiol Aging.* (2008) 29:1204–17. doi: 10.1016/j.neurobiolaging.2007.02.020
- 260. Otto CA, Mulholland GK, Perry SE, Combs R, Sherman PS, Fisher SJ. *In vitro* and *ex vivo* evaluation of cyclic aminoalkyl benzilates as potential emission tomography ligands for the muscarinic receptor. *Int J Rad Appl Instrum B*. (1989) 16:51–5. doi: 10.1016/0883-2897(89)90215-8
- 261. Horti AG, Koren AO, Lee KS, Mukhin AG, Vaupel DB, Kimes AS, et al. Radiosynthesis and preliminary evaluation of 5-[123/125I]iodo-3-(2(S)-azetidinylmethoxy)pyridine: a radioligand for nicotinic acetylcholine receptors. Nucl Med Biol. (1999) 26:175–82. doi: 10.1016/S0969-8051(98)00086-9
- 262. Pakrasi S, Colloby SJ, Firbank MJ, Perry EK, Wyper DJ, Owens J, et al. Muscarinic acetylcholine receptor status in Alzheimer's disease assessed using (R, R) 123I-QNB SPECT. J Neurol. (2007) 254:907– 13. doi: 10.1007/s00415-006-0473-8
- 263. Shimada H, Hirano S, Shinotoh H, Aotsuka A, Sato K, Tanaka N, et al. Mapping of brain acetylcholinesterase alterations in Lewy body

disease by PET. *Neurology*. (2009) 73:273–8. doi: 10.1212/WNL.0b013e3181 ab2b58

- 264. Aghourian M, Legault-Denis C, Soucy J-P, Rosa-Neto P, Gauthier S, Kostikov A, et al. Quantification of brain cholinergic denervation in Alzheimer's disease using PET imaging with [18F]-FEOBV. *Mol Psychiatry*. (2017) 22:1531–8. doi: 10.1038/mp.2017.183
- 265. Yoshida T, Kuwabara Y, Ichiya Y, Sasaki M, Fukumura T, Ichimiya A, et al. Cerebral muscarinic acetylcholinergic receptor measurement in Alzheimer's disease patients on 11C-N-methyl-4-piperidyl benzilate–comparison with cerebral blood flow and cerebral glucose metabolism. *Ann Nucl Med.* (1998) 12:35–42. doi: 10.1007/BF03165414
- 266. Koren AO, Horti AG, Mukhin AG, Gündisch D, Kimes AS, Dannals RF, et al. 2-, 5-, and 6-Halo-3-(2(S)-azetidinylmethoxy)pyridines: synthesis, affinity for nicotinic acetylcholine receptors, and molecular modeling. *J Med Chem.* (1998) 41:3690–8. doi: 10.1021/jm980170a
- 267. Sihver W, Fasth KJ, Ogren M, Bivehed H, Bergström M, Nordberg A, et al. *In vitro* evaluation of 11C-labeled (S)-nicotine, (S)-3-methyl-5-(1-methyl-2-pyrrolidinyl)isoxazole, and (R,S)-1-methyl-2-(3-pyridyl)azetidine as nicotinic receptor ligands for positron emission tomography studies. *J Neurochem.* (1998) 71:1750–60. doi: 10.1046/j.1471-4159.1998.71041750.x
- Jung YW, Frey KA, Mulholland GK, del Rosario R, Sherman PS, Raffel DM, et al. Vesamicol receptor mapping of brain cholinergic neurons with radioiodine-labeled positional isomers of benzovesamicol. J Med Chem. (1996) 39:3331–42. doi: 10.1021/jm9507486
- 269. Horti AG, Gao Y, Kuwabara H, Wang Y, Abazyan S, Yasuda RP, et al. 18F-ASEM, a radiolabeled antagonist for imaging the α 7-nicotinic acetylcholine receptor with PET. J Nucl Med. (2014) 55:672–7. doi: 10.2967/jnumed.113.132068
- 270. Wong DF, Kuwabara H, Horti AG, Roberts JM, Nandi A, Cascella N, et al. Brain PET imaging of α7-nAChR with [18F]ASEM: reproducibility, occupancy, receptor density, and changes in schizophrenia. Int J Neuropsychopharmacol. (2018) 21:656–67. doi: 10.1101/245118
- 271. Lin S-F, Bois F, Holden D, Nabulsi N, Pracitto R, Gao H, et al. The search for a subtype-selective PET imaging agent for the GABAA receptor complex: evaluation of the radiotracer [11C]ADO in nonhuman primates. *Mol Imaging*. (2017) 16:1536012117731258. doi: 10.1177/1536012117731258
- 272. Stephens DN, King SL, Lambert JJ, Belelli D, Duka T. GABAA receptor subtype involvement in addictive behaviour. *Genes Brain Behav.* (2017) 16:149–84. doi: 10.1111/gbb.12321
- 273. Rodnick ME, Hockley BG, Sherman P, Quesada C, Battle MR, Jackson A, et al. Novel fluorine-18 PET radiotracers based on flumazenil for GABAA imaging in the brain. *Nucl Med Biol.* (2013) 40:901–5. doi: 10.1016/j.nucmedbio.2013.06.004
- 274. Baldwin RM, Horti AG, Bremner JD, Stratton MD, Dannals RF, Ravert HT, et al. Synthesis and PET imaging of the benzodiazepine receptor tracer [N-methyl-11C]iomazenil. Nucl Med Biol. (1995) 22:659– 65. doi: 10.1016/0969-8051(94)00139-B
- Andersson JD, Halldin C. PET radioligands targeting the brain GABAA /benzodiazepine receptor complex. J Label Compd Radiopharm. (2013) 56:196–206. doi: 10.1002/jlcr.3008
- 276. Dobbs FR, Banks W, Fleishaker JC, Valentine AD, Kinsey BM, Franceschini MP, et al. Studies with [11C]alprazolam: an agonist for the benzodiazepine receptor. *Nucl Med Biol.* (1995) 22:459–66. doi: 10.1016/0969-8051(94)00131-3
- 277. Persson A, Ehrin E, Eriksson L, Farde L, Hedström CG, Litton JE, et al. Imaging of [11C]-labelled Ro 15-1788 binding to benzodiazepine receptors in the human brain by positron emission tomography. *J Psychiatr Res.* (1985) 19:609–22. doi: 10.1016/0022-3956(85)90080-9
- 278. Pike VW, Halldin C, Crouzel C, Barré L, Nutt DJ, Osman S, et al. Radioligands for PET studies of central benzodiazepine receptors and PK (peripheral benzodiazepine) binding sites-current status. *Nucl Med Biol.* (1993) 20:503–25. doi: 10.1016/0969-8051(93)90082-6
- 279. Abadie P, Rioux P, Scatton B, Zarifian E, Barré L, Patat A, et al. Central benzodiazepine receptor occupancy by zolpidem in the human brain as assessed by positron emission tomography. *Eur J Pharmacol.* (1996) 295:35–44. doi: 10.1016/0014-2999(95)00633-8
- 280. Frankle WG, Cho RY, Narendran R, Mason NS, Vora S, Litschge M, et al. Tiagabine increases $[^{11}C]$ flumazenil binding in cortical brain regions

in healthy control subjects. *Neuropsychopharmacology.* (2009) 34:624–33. doi: 10.1038/npp.2008.104

- Savic I, Pauli S, Thorell JO, Blomqvist G. In vivo demonstration of altered benzodiazepine receptor density in patients with generalised epilepsy. J Neurol Neurosurg Psychiatry. (1994) 57:797–804. doi: 10.1136/jnnp.57.7.797
- la Fougère C, Rominger A, Förster S, Geisler J, Bartenstein P. PET and SPECT in epilepsy: a critical review. *Epilepsy Behav.* (2009) 15:50– 5. doi: 10.1016/j.yebeh.2009.02.025
- 283. Savic I, Roland P, Sedvall G, Persson A, Pauli S, Widen L. In-vivo demonstration of reduced benzodiazepine receptor binding in human epileptic FOCI. Lancet. (1988) 332:863– 6. doi: 10.1016/S0140-6736(88)92468-3
- Egerton A, Modinos G, Ferrera D, McGuire P. Neuroimaging studies of GABA in schizophrenia: a systematic review with meta-analysis. *Transl Psychiatry*. (2017) 7:e1147. doi: 10.1038/tp.2017.124
- 285. Heiss WD, Sobesky J, Smekal UV, Kracht LW, Lehnhardt FG, Thiel A, et al. Probability of cortical infarction predicted by flumazenil binding and diffusion-weighted imaging signal intensity. *Stroke.* (2004) 35:1892– 8. doi: 10.1161/01.STR.0000134746.93535.9b
- 286. Jucaite A, Cselényi Z, Lappalainen J, McCarthy DJ, Lee C-M, Nyberg S, et al. GABAA receptor occupancy by subtype selective GABAAα2,3 modulators: PET studies in humans. *Psychopharmacology*. (2017) 234:707– 16. doi: 10.1007/s00213-016-4506-4
- 287. Taguchi Y, Takashima S, Noguchi K, Tanaka K. Findings of 123I-iomazenil SPECT during and after stroke-like episodes in a patient with MELAS. *Clin Nucl Med.* (2014) 39:e334–5. doi: 10.1097/RLU.0b013e318299610f
- 288. Fujitani S, Matsuda K, Nakamura F, Baba K, Usui N, Tottori T, et al. Statistical parametric mapping of interictal 123I-iomazenil SPECT in temporal lobe epilepsy surgery. *Epilepsy Res.* (2013) 106:173–80. doi: 10.1016/j.eplepsyres.2013.03.008
- Nagamitsu S, Sakurai R, Matsuoka M, Chiba H, Ozono S, Tanigawa H, et al. Altered SPECT (123)I-iomazenil binding in the cingulate cortex of children with anorexia nervosa. *Front Psychiatry.* (2016) 7:16. doi: 10.3389/fpsyt.2016.00016
- 290. Lingford-Hughes A, Hume SP, Feeney A, Hirani E, Osman S, Cunningham VJ, et al. Imaging the GABA-benzodiazepine receptor subtype containing the alpha5-subunit *in vivo* with [11C]Ro15 4513 positron emission tomography. J Cereb Blood Flow Metab Off J Int Soc Cereb Blood Flow Metab. (2002) 22:878–89. doi: 10.1097/00004647-200207000-00013
- 291. Maeda J, Suhara T, Kawabe K, Okauchi T, Obayashi S, Hojo J, et al. Visualization of alpha5 subunit of GABAA/benzodiazepine receptor by 11C Ro15-4513 using positron emission tomography. *Synap N Y N.* (2003) 47:200–8. doi: 10.1002/syn.10169
- 292. Lingford-Hughes A, Reid AG, Myers J, Feeney A, Hammers A, Taylor LG, et al. A [11C]Ro15 4513 PET study suggests that alcohol dependence in man is associated with reduced α5 benzodiazepine receptors in limbic regions. J Psychopharmacol Oxf Engl. (2012) 26:273–81. doi: 10.1177/0269881110379509
- 293. Asai Y, Takano A, Ito H, Okubo Y, Matsuura M, Otsuka A, et al. GABAA/Benzodiazepine receptor binding in patients with schizophrenia using [11C]Ro15-4513, a radioligand with relatively high affinity for alpha5 subunit. *Schizophr Res.* (2008) 99:333–40. doi: 10.1016/j.schres.2007.10.014
- 294. Dedeurwaerdere S, Gregoire M-C, Vivash L, Roselt P, Binns D, Fookes C, et al. *In-vivo* imaging characteristics of two fluorinated flumazenil radiotracers in the rat. *Eur J Nucl Med Mol Imaging*. (2009) 36:958–65. doi: 10.1007/s00259-009-1066-4
- 295. Sieghart W. Structure and pharmacology of gamma-aminobutyric acidA receptor subtypes. *Pharmacol Rev.* (1995) 47:181–234.
- 296. Laruelle M, Abi-Dargham A, al-Tikriti MS, Baldwin RM, Zea-Ponce Y, Zoghbi SS, et al. SPECT quantification of [123I]iomazenil binding to benzodiazepine receptors in nonhuman primates: II. Equilibrium analysis of constant infusion experiments and correlation with *in vitro* parameters. *J Cereb Blood Flow Metab Off J Int Soc Cereb Blood Flow Metab.* (1994) 14:453–65. doi: 10.1038/jcbfm.1994.56
- 297. Mendez MA, Horder J, Myers J, Coghlan S, Stokes P, Erritzoe D, et al. The brain GABA-benzodiazepine receptor alpha-5 subtype in autism spectrum disorder: a pilot [11C]Ro15-4513

positron emission tomography study. *Neuropharmacology.* (2013) 68:195–201. doi: 10.1016/j.neuropharm.2012.04.008

- 298. Vivash L, Gregoire M-C, Lau EW, Ware RE, Binns D, Roselt P, et al. 18F-flumazenil: a γ-aminobutyric acid A-specific PET radiotracer for the localization of drug-resistant temporal lobe epilepsy. J Nucl Med Off Publ Soc Nucl Med. (2013) 54:1270–7. doi: 10.2967/jnumed.112.107359
- 299. Hodolic M, Topakian R, Pichler R. (18)F-fluorodeoxyglucose and (18)Fflumazenil positron emission tomography in patients with refractory epilepsy. *Radiol Oncol.* (2016) 50:247–53. doi: 10.1515/raon-2016-0032
- 300. Paterson LM, Kornum BR, Nutt DJ, Pike VW, Knudsen GM. 5-HT radioligands for human brain imaging with PET and SPECT. *Med Res Rev.* (2013) 33:54–111. doi: 10.1002/med.20245
- 301. King MV, Marsden CA, Fone KCF. A role for the 5-HT(1A), 5-HT4 and 5-HT6 receptors in learning and memory. *Trends Pharmacol Sci.* (2008) 29:482–92. doi: 10.1016/j.tips.2008.07.001
- 302. Akimova E, Lanzenberger R, Kasper S. The serotonin-1A receptor in anxiety disorders. *Biol Psychiatry*. (2009) 66:627– 35. doi: 10.1016/j.biopsych.2009.03.012
- 303. Nash JR, Sargent PA, Rabiner EA, Hood SD, Argyropoulos SV, Potokar JP, et al. Serotonin 5-HT1A receptor binding in people with panic disorder: positron emission tomography study. Br J Psychiatry J Ment Sci. (2008) 193:229–34. doi: 10.1192/bjp.bp.107.041186
- 304. Bailer UF, Frank GK, Henry SE, Price JC, Meltzer CC, Mathis CA, et al. Exaggerated 5-HT1A but normal 5-HT2A receptor activity in individuals ill with anorexia nervosa. *Biol Psychiatry*. (2007) 61:1090– 9. doi: 10.1016/j.biopsych.2006.07.018
- Kumar JSD, Mann JJ. PET tracers for 5-HT(1A) receptors and uses thereof. Drug Discov Today. (2007) 12:748–56. doi: 10.1016/j.drudis.2007.07.008
- 306. Doder M, Rabiner EA, Turjanski N, Lees AJ, Brooks DJ, 11C-WAY 100635 PET study. Tremor in Parkinson's disease and serotonergic dysfunction: an 11C-WAY 100635 PET study. *Neurology.* (2003) 60:601– 5. doi: 10.1212/01.WNL.0000031424.51127.2B
- 307. Merlet I, Ostrowsky K, Costes N, Ryvlin P, Isnard J, Faillenot I, et al. 5-HT1A receptor binding and intracerebral activity in temporal lobe epilepsy: an [18F]MPPF-PET study. *Brain J Neurol.* (2004) 127(Pt 4):900– 13. doi: 10.1093/brain/awh109
- 308. Truchot L, Costes SN, Zimmer L, Laurent B, Le Bars D, Thomas-Antérion C, et al. Up-regulation of hippocampal serotonin metabolism in mild cognitive impairment. *Neurology*. (2007) 69:1012–7. doi: 10.1212/01.wnl.0000271377.52421.4a
- 309. Lothe A, Merlet I, Demarquay G, Costes N, Ryvlin P, Mauguière F. Interictal Brain 5-HT1A receptors binding in migraine without Aura: a 18F-MPPF-PET study. *Cephalalgia*. (2008) 28:1282–91. doi: 10.1111/j.1468-2982.2008.01677.x
- 310. Demarquay G, Lothe A, Royet J, Costes N, Mick G, Mauguière F, et al. Brainstem changes in 5-HT1A receptor availability during migraine attack. *Cephalalgia*. (2011) 31:84–94. doi: 10.1177/0333102410385581
- 311. Lothe A, Didelot A, Hammers A, Costes N, Saoud M, Gilliam F, et al. Comorbidity between temporal lobe epilepsy and depression: a [18F]MPPF PET study. *Brain J Neurol.* (2008) 131(Pt 10):2765– 82. doi: 10.1093/brain/awn194
- 312. Carson RE, Lang L, Watabe H, Der MG, Adams HR, Jagoda E, et al. PET evaluation of [(18)F]FCWAY, an analog of the 5-HT(1A) receptor antagonist, WAY-100635. Nucl Med Biol. (2000) 27:493–7. doi: 10.1016/S0969-8051(00)00118-9
- 313. Toczek MT, Carson RE, Lang L, Ma Y, Spanaki MV, Der MG, et al. PET imaging of 5-HT1A receptor binding in patients with temporal lobe epilepsy. *Neurology*. (2003) 60:749–56. doi: 10.1212/01.WNL.0000049930.93113.20
- 314. Giovacchini G, Toczek MT, Bonwetsch R, Bagic A, Lang L, Fraser C, et al. 5-HT 1A receptors are reduced in temporal lobe epilepsy after partial-volume correction. J Nucl Med Off Publ Soc Nucl Med. (2005) 46:1128–35.
- 315. Hasler G, Bonwetsch R, Giovacchini G, Toczek MT, Bagic A, Luckenbaugh DA, et al. 5-HT1A receptor binding in temporal lobe epilepsy patients with and without major depression. *Biol Psychiatry*. (2007) 62:1258– 64. doi: 10.1016/j.biopsych.2007.02.015
- 316. Neumeister A, Bain E, Nugent AC, Carson RE, Bonne O, Luckenbaugh DA, et al. Reduced serotonin type 1A receptor

binding in panic disorder. J Neurosci Off J Soc Neurosci. (2004) 24:589-91. doi: 10.1523/JNEUROSCI.4921-03.2004

- 317. Bonne O, Bain E, Neumeister A, Nugent AC, Vythilingam M, Carson RE, et al. No change in serotonin type 1A receptor binding in patients with posttraumatic stress disorder. Am J Psychiatry. (2005) 162:383–5. doi: 10.1176/appi.ajp.162.2.383
- 318. Choi JY, Lyoo CH, Kim JS, Kim KM, Kang JH, Choi S-H, et al. 18F-Mefway PET imaging of serotonin 1A receptors in humans: a comparison with 18F-FCWAY. PLoS ONE. (2015) 10:e0121342. doi: 10.1371/journal.pone.0121342
- 319. Milak MS, DeLorenzo C, Zanderigo F, Prabhakaran J, Kumar JSD, Majo VJ, et al. *In vivo* quantification of human serotonin 1A receptor using 11C-CUMI-101, an agonist PET radiotracer. *J Nucl Med Off Publ Soc Nucl Med*. (2010) 51:1892–900. doi: 10.2967/jnumed.110.076257
- 320. Travis MJ, Busatto GF, Pilowsky LS, Mulligan R, Acton PD, Gacinovic S, et al. 5-HT2A receptor blockade in patients with schizophrenia treated with risperidone or clozapine. A SPET study using the novel 5-HT2A ligand 123I-5-I-R-91150. Br J Psychiatry J Ment Sci. (1998) 173:236–41. doi: 10.1192/bjp.173.3.236
- 321. Jones HM, Travis MJ, Mulligan R, Bressan RA, Visvikis D, Gacinovic S, et al. *In vivo* 5-HT2A receptor blockade by quetiapine: an R91150 single photon emission tomography study. *Psychopharmacology*. (2001) 157:60– 6. doi: 10.1007/s002130100761
- 322. Versijpt J, Van Laere KJ, Dumont F, Decoo D, Vandecapelle M, Santens P, et al. Imaging of the 5-HT2A system: age-, gender-, and Alzheimer's disease-related findings. *Neurobiol Aging*. (2003) 24:553– 61. doi: 10.1016/S0197-4580(02)00137-9
- 323. van Heeringen C, Audenaert K, Van Laere K, Dumont F, Slegers G, Mertens J, et al. Prefrontal 5-HT2a receptor binding index, hopelessness and personality characteristics in attempted suicide. J Affect Disord. (2003) 74:149–58. doi: 10.1016/S0165-0327(01)00482-7
- 324. Goethals I, Vervaet M, Audenaert K, Jacobs F, Ham H, Van de Wiele C, et al. Differences of cortical 5-HT2A receptor binding index with SPECT in subtypes of anorexia nervosa: relationship with personality traits? *J Psychiatr Res.* (2007) 41:455–8. doi: 10.1016/j.jpsychires.2005.04.002
- 325. Sheline YI, Mintun MA, Barch DM, Wilkins C, Snyder AZ, Moerlein SM. Decreased hippocampal 5-HT(2A) receptor binding in older depressed patients using [18F]altanserin positron emission tomography. Neuropsychopharmacol Off Publ Am Coll Neuropsychopharmacol. (2004) 29:2235–41. doi: 10.1038/sj.npp.1300555
- 326. Meltzer CC, Price JC, Mathis CA, Greer PJ, Cantwell MN, Houck PR, et al. PET imaging of serotonin type 2A receptors in late-life neuropsychiatric disorders. *Am J Psychiatry*. (1999) 156:1871–8.
- 327. Haugbøl S, Pinborg LH, Regeur L, Hansen ES, Bolwig TG, Nielsen FA, et al. Cerebral 5-HT2A receptor binding is increased in patients with Tourette's syndrome. *Int J Neuropsychopharmacol.* (2007) 10:245–52. doi: 10.1017/S1461145706006559
- 328. Erritzoe D, Rasmussen H, Kristiansen KT, Frokjaer VG, Haugbol S, Pinborg L, et al. Cortical and subcortical 5-HT2A receptor binding in neuroleptic-naive first-episode schizophrenic patients. Neuropsychopharmacol Off Publ Am Coll Neuropsychopharmacol. (2008) 33:2435-41. doi: 10.1038/sj.npp.1301656
- 329. Frank GK, Kaye WH, Meltzer CC, Price JC, Greer P, McConaha C, et al. Reduced 5-HT2A receptor binding after recovery from anorexia nervosa. *Biol Psychiatry*. (2002) 52:896–906. doi: 10.1016/S0006-3223(02)01 378-1
- 330. Adams KH, Hansen ES, Pinborg LH, Hasselbalch SG, Svarer C, Holm S, et al. Patients with obsessive-compulsive disorder have increased 5-HT2A receptor binding in the caudate nuclei. Int J Neuropsychopharmacol. (2005) 8:391–401. doi: 10.1017/S14611457050 05055
- 331. Erlandsson K, Sivananthan T, Lui D, Spezzi A, Townsend CE, Mu S, et al. Measuring SSRI occupancy of SERT using the novel tracer [123I]ADAM: a SPECT validation study. *Eur J Nucl Med Mol Imaging*. (2005) 32:1329– 36. doi: 10.1007/s00259-005-1912-y
- 332. Klein N, Sacher J, Geiss-Granadia T, Attarbaschi T, Mossaheb N, Lanzenberger R, et al. *In vivo* imaging of serotonin transporter occupancy by means of SPECT and [123I]ADAM in healthy subjects administered

different doses of escitalopram or citalopram. *Psychopharmacology*. (2006) 188:263–72. doi: 10.1007/s00213-006-0486-0

- 333. Herold N, Uebelhack K, Franke L, Amthauer H, Luedemann L, Bruhn H, et al. Imaging of serotonin transporters and its blockade by citalopram in patients with major depression using a novel SPECT ligand [1231]-ADAM. J Neural Transm. (2006) 113:659–70. doi: 10.1007/s00702-005-0429-7
- 334. Meyer JH, Wilson AA, Ginovart N, Goulding V, Hussey D, Hood K, et al. Occupancy of serotonin transporters by paroxetine and citalopram during treatment of depression: a [(11)C]DASB PET imaging study. *Am J Psychiatry*. (2001) 158:1843–9. doi: 10.1176/appi.ajp.158.11.1843
- 335. Parsey RV, Kent JM, Oquendo MA, Richards MC, Pratap M, Cooper TB, et al. Acute occupancy of brain serotonin transporter by sertraline as measured by [11C]DASB and positron emission tomography. *Biol Psychiatry.* (2006) 59:821–8. doi: 10.1016/j.biopsych.2005.08.010
- 336. Voineskos AN, Wilson AA, Boovariwala A, Sagrati S, Houle S, Rusjan P, et al. Serotonin transporter occupancy of high-dose selective serotonin reuptake inhibitors during major depressive disorder measured with [11C]DASB positron emission tomography. *Psychopharmacology*. (2007) 193:539–45. doi: 10.1007/s00213-007-0806-z
- 337. Lundberg J, Christophersen JS, Petersen KB, Loft H, Halldin C, Farde L. PET measurement of serotonin transporter occupancy: a comparison of escitalopram and citalopram. *Int J Neuropsychopharmacol.* (2007) 10:777– 85. doi: 10.1017/S1461145706007486
- 338. Newberg AB, Amsterdam JD, Wintering N, Ploessl K, Swanson RL, Shults J, et al. 123I-ADAM binding to serotonin transporters in patients with major depression and healthy controls: a preliminary study. J Nucl Med Off Publ Soc Nucl Med. (2005) 46:973–7.
- 339. Schuh-Hofer S, Richter M, Geworski L, Villringer A, Israel H, Wenzel R, et al. Increased serotonin transporter availability in the brainstem of migraineurs. *J Neurol.* (2007) 254:789–96. doi: 10.1007/s00415-006-0444-0
- 340. Bhagwagar Z, Murthy N, Selvaraj S, Hinz R, Taylor M, Fancy S, et al. 5-HTT binding in recovered depressed patients and healthy volunteers: a positron emission tomography study with [11C]DASB. Am J Psychiatry. (2007) 164:1858–65. doi: 10.1176/appi.ajp.2007.06111933
- 341. Frankle WG, Narendran R, Huang Y, Hwang D-R, Lombardo I, Cangiano C, et al. Serotonin transporter availability in patients with schizophrenia: a positron emission tomography imaging study with [11C]DASB. *Biol Psychiatry.* (2005) 57:1510–6. doi: 10.1016/j.biopsych.2005.02.028
- 342. Reimold M, Smolka MN, Zimmer A, Batra A, Knobel A, Solbach C, et al. Reduced availability of serotonin transporters in obsessive-compulsive disorder correlates with symptom severity – a [11C]DASB PET study. J Neural Transm. (2007) 114:1603–9. doi: 10.1007/s00702-007-0785-6
- 343. Brown AK, George DT, Fujita M, Liow J-S, Ichise M, Hibbeln J, et al. PET [11C]DASB imaging of serotonin transporters in patients with alcoholism. *Alcohol Clin Exp Res.* (2007) 31:28–32. doi: 10.1111/j.1530-0277.2006.00261.x
- 344. Cannon DM, Ichise M, Fromm SJ, Nugent AC, Rollis D, Gandhi SK, et al. Serotonin transporter binding in bipolar disorder assessed using [11C]DASB and positron emission tomography. *Biol Psychiatry*. (2006) 60:207–17. doi: 10.1016/j.biopsych.2006.05.005
- 345. Kalbitzer J, Frokjaer VG, Erritzoe D, Svarer C, Cumming P, Nielsen FÅ, et al. The personality trait openness is related to cerebral 5-HTT levels. *NeuroImage*. (2009) 45:280–5. doi: 10.1016/j.neuroimage.2008.12.001
- 346. Kalbitzer J, Erritzoe D, Holst KK, Nielsen FA, Marner L, Lehel S, et al. Seasonal changes in brain serotonin transporter binding in short serotonin transporter linked polymorphic region-allele carriers but not in long-allele homozygotes. *Biol Psychiatry*. (2010) 67:1033–9. doi: 10.1016/j.biopsych.2009.11.027
- 347. Huang Y-Y, Huang W-S, Ma K-H, Chou T-K, Kuo Y-Y, Cheng C-Y, et al. Synthesis and comparison of 4-[18F]F-ADAM, 2-[18F]F-ADAM, N-Desmethyl-4-[18F]F-ADAM and [18F]F-AFM as serotonin transporter imaging agents. *Appl Radiat Isot.* (2012) 70:2298–307. doi: 10.1016/j.apradiso.2012.06.005
- 348. Yeh Y-W, Ho P-S, Kuo S-C, Chen C-Y, Liang C-S, Yen C-H, et al. Disproportionate reduction of serotonin transporter may predict the response and adherence to antidepressants in patients with major depressive disorder: a positron emission tomography study with 4-[18F]-ADAM. Int J Neuropsychopharmacol. (2015) 18:pyu120. doi: 10.1093/ijnp/pyu120

- 349. Sullivan GM, Oquendo MA, Simpson N, Van Heertum RL, Mann JJ, Parsey RV. Brain serotonin1A receptor binding in major depression is related to psychic and somatic anxiety. *Biol Psychiatry*. (2005) 58:947– 54. doi: 10.1016/j.biopsych.2005.05.006
- 350. Santhosh L, Estok KM, Vogel RS, Tamagnan GD, Baldwin RM, Mitsis EM, et al. Regional distribution and behavioral correlates of 5-HT2A receptors in Alzheimer's disease with [18F]deuteroaltanserin and PET. *Psychiatry Res Neuroimaging*. (2009) 173:212–7. doi: 10.1016/j.pscychresns.2009.03.007
- 351. Bhagwagar Z, Hinz R, Taylor M, Fancy S, Cowen P, Grasby P. Increased 5-HT(2A) receptor binding in euthymic, medication-free patients recovered from depression: a positron emission study with [(11)C]MDL 100,907. Am J Psychiatry. (2006) 163:1580–7. doi: 10.1176/ajp.2006.163.9.1580
- 352. Perani D, Garibotto V, Gorini A, Moresco RM, Henin M, Panzacchi A, et al. In vivo PET study of 5HT(2A) serotonin and D(2) dopamine dysfunction in drug-naive obsessive-compulsive disorder. NeuroImage. (2008) 42:306– 14. doi: 10.1016/j.neuroimage.2008.04.233
- 353. Saigal N, Pichika R, Easwaramoorthy B, Collins D, Christian BT, Shi B, et al. Synthesis and biologic evaluation of a novel serotonin 5-HT1A receptor radioligand, 18F-labeled mefway, in rodents and imaging by PET in a nonhuman primate. J Nucl Med Off Publ Soc Nucl Med. (2006) 47:1697-706.
- 354. Wilson AA, Ginovart N, Hussey D, Meyer J, Houle S. In vitro and in vivo characterisation of [11C]-DASB: a probe for in vivo measurements of the serotonin transporter by positron emission tomography. Nucl Med Biol. (2002) 29:509–15. doi: 10.1016/S0969-8051(02)00316-5
- 355. Selvaraj S, Turkheimer F, Rosso L, Faulkner P, Mouchlianitis E, Roiser JP, et al. Measuring endogenous changes in serotonergic neurotransmission in humans: a [¹¹C]CUMI-101 PET challenge study. *Mol Psychiatry*. (2012) 17:1254–60. doi: 10.1038/mp.2012.78
- Elfving B, Madsen J, Knudsen GM. Neuroimaging of the serotonin reuptake site requires high-affinity ligands. Synapse. (2007) 61:882– 8. doi: 10.1002/syn.20443
- 357. Maziere B, Crouzel C, Venet M, Stulzaft O, Sanz G, Ottaviani M, et al. Synthesis, affinity and specificity of 18F-setoperone, a potential ligand for *invivo* imaging of cortical serotonin receptors. *Int J Rad Appl Instrum B*. (1988) 15:463–8. doi: 10.1016/0883-2897(88)90018-9
- 358. Blin J, Baron JC, Dubois B, Crouzel C, Fiorelli M, Attar-Lévy D, et al. Loss of brain 5-HT2 receptors in Alzheimer's disease. *In vivo* assessment with positron emission tomography and [18F]setoperone. *Brain J Neurol.* (1993) 116 (Pt 3):497–510. doi: 10.1093/brain/116.3.497
- 359. Chabriat H, Tehindrazanarivelo A, Vera P, Samson Y, Pappata S, Boullais N, et al. 5HT2 receptors in cerebral cortex of migraineurs studied using PET and 18F-fluorosetoperone. *Cephalalgia Int J Headache*. (1995) 15:104–8; discussion 77. doi: 10.1046/j.1468-2982.1995.015002104.x
- Véra P, Zilbovicius M, Chabriat H, Amarenco P, Kerdraon J, Ménard JF, et al. Post-stroke changes in cortical 5-HT2 serotonergic receptors. J Nucl Med Off Publ Soc Nucl Med. (1996) 37:1976–81.
- 361. Massou JM, Trichard C, Attar-Levy D, Feline A, Corruble E, Beaufils B, et al. Frontal 5-HT2A receptors studied in depressive patients during chronic treatment by selective serotonin reuptake inhibitors. *Psychopharmacology*. (1997) 133:99–101. doi: 10.1007/s002130050377
- 362. Shiue GG, Choi S-R, Fang P, Hou C, Acton PD, Cardi C, et al. N,N-Dimethyl-2-(2-Amino-4-18F-Fluorophenylthio)-Benzylamine (4-18F-ADAM): an improved PET radioligand for serotonin transporters. J Nucl Med. (2003) 44:1890–7.
- 363. Shah M, Seibyl J, Cartier A, Bhatt R, Catafau AM. Molecular imaging insights into neurodegeneration: focus on α-synuclein radiotracers. J Nucl Med Off Publ Soc Nucl Med. (2014) 55:1397–400. doi: 10.2967/jnumed.113. 136515
- 364. Burré J, Sharma M, Tsetsenis T, Buchman V, Etherton MR, Südhof TC. Alpha-synuclein promotes SNARE-complex assembly in vivo and in vitro. Science. (2010) 329:1663–7. doi: 10.1126/science.1195227
- 365. El-Agnaf OMA, Salem SA, Paleologou KE, Cooper LJ, Fullwood NJ, Gibson MJ, et al. Alpha-synuclein implicated in Parkinson's disease is present in extracellular biological fluids, including human plasma. FASEB J Off Publ Fed Am Soc Exp Biol. (2003) 17:1945–7. doi: 10.1096/fj.03-0098fje
- Lee H-J, Patel S, Lee S-J. Intravesicular localization and exocytosis of alphasynuclein and its aggregates. J Neurosci Off J Soc Neurosci. (2005) 25:6016– 24. doi: 10.1523/JNEUROSCI.0692-05.2005

- 367. Dickson DW, Braak H, Duda JE, Duyckaerts C, Gasser T, Halliday GM, et al. Neuropathological assessment of Parkinson's disease: refining the diagnostic criteria. *Lancet Neurol.* (2009) 8:1150–7. doi: 10.1016/S1474-4422(09)70238-8
- Brooks DJ, Tambasco N. Imaging synucleinopathies. Mov Disord Off J Mov Disord Soc. (2016) 31:814–29. doi: 10.1002/mds.26547
- 369. Paleologou KE, Kragh CL, Mann DMA, Salem SA, Al-Shami R, Allsop D, et al. Detection of elevated levels of soluble alpha-synuclein oligomers in post-mortem brain extracts from patients with dementia with Lewy bodies. *Brain J Neurol.* (2009) 132(Pt 4):1093–101. doi: 10.1093/brain/awn349
- 370. Choi JH, Stubblefield B, Cookson MR, Goldin E, Velayati A, Tayebi N, et al. Aggregation of α -synuclein in brain samples from subjects with glucocerebrosidase mutations. *Mol Genet Metab.* (2011) 104:185–8. doi: 10.1016/j.ymgme.2011.06.008
- 371. Kotzbauer PT, Cairns NJ, Campbell MC, Willis AW, Racette BA, Tabbal SD, et al. Pathologic accumulation of α -synuclein and A β in parkinson disease patients with dementia. *Arch Neurol.* (2012) 69:1326–31. doi: 10.1001/archneurol.2012.1608
- 372. Schildknecht S, Gerding HR, Karreman C, Drescher M, Lashuel HA, Outeiro TF, et al. Oxidative and nitrative alpha-synuclein modifications and proteostatic stress: implications for disease mechanisms and interventions in synucleinopathies. J Neurochem. (2013) 125:491–511. doi: 10.1111/jnc. 12226
- 373. Uchihara T, Nakamura A, Mochizuki Y, Hayashi M, Orimo S, Isozaki E, et al. Silver stainings distinguish Lewy bodies and glial cytoplasmic inclusions: comparison between Gallyas-Braak and Campbell-Switzer methods. Acta Neuropathol. (2005) 110:255–60. doi: 10.1007/s00401-005-1044-2
- 374. Anderson JP, Walker DE, Goldstein JM, de Laat R, Banducci K, Caccavello RJ, et al. Phosphorylation of Ser-129 is the dominant pathological modification of alpha-synuclein in familial and sporadic Lewy body disease. J Biol Chem. (2006) 281:29739–52. doi: 10.1074/jbc.M6009 33200
- 375. Maetzler W, Reimold M, Liepelt I, Solbach C, Leyhe T, Schweitzer K, et al. [11C]PIB binding in Parkinson's disease dementia. *NeuroImage*. (2008) 39:1027–33. doi: 10.1016/j.neuroimage.2007.09.072
- 376. Fodero-Tavoletti MT, Mulligan RS, Okamura N, Furumoto S, Rowe CC, Kudo Y, et al. *In vitro* characterisation of BF227 binding to alpha-synuclein/Lewy bodies. *Eur J Pharmacol.* (2009) 617:54–8. doi: 10.1016/j.ejphar.2009.06.042
- 377. Kikuchi A, Takeda A, Okamura N, Tashiro M, Hasegawa T, Furumoto S, et al. *In vivo* visualization of alpha-synuclein deposition by carbon-11-labelled 2-[2-(2-dimethylaminothiazol-5-yl)ethenyl]-6-[2-(fluoro)ethoxy]benzoxazole positron emission tomography in multiple system atrophy. *Brain J Neurol.* (2010) 133(Pt 6):1772–8. doi: 10.1093/brain/awq091

- 378. Verdurand M, Levigoureux E, Lancelot S, Zeinyeh W, Billard T, Quadrio I, et al. Amyloid-beta radiotracer [18F]BF-227 does not bind to cytoplasmic glial inclusions of postmortem multiple system atrophy brain tissue. *Contrast Media Mol Imaging.* (2018) 2018:9165458. doi: 10.1155/2018/ 9165458
- 379. Bagchi DP, Yu L, Perlmutter JS, Xu J, Mach RH, Tu Z, et al. Binding of the radioligand SIL23 to α -synuclein fibrils in Parkinson disease brain tissue establishes feasibility and screening approaches for developing a Parkinson disease imaging agent. *PLoS ONE.* (2013) 8:e55031. doi: 10.1371/journal.pone.0055031
- 380. Verdurand M, Levigoureux E, Zeinyeh W, Berthier L, Mendjel-Herda M, Cadarossanesaib F, et al. *In silico, in vitro,* and *in vivo* evaluation of new candidates for α-synuclein PET imaging. *Mol Pharm.* (2018) 15:3153– 66. doi: 10.1021/acs.molpharmaceut.8b00229
- 381. Ye L, Velasco A, Fraser G, Beach TG, Sue L, Osredkar T, et al. *In vitro* high affinity alpha-synuclein binding sites for the amyloid imaging agent PIB are not matched by binding to Lewy bodies in postmortem human brain. *J Neurochem.* (2008) 105:1428–37. doi: 10.1111/j.1471-4159.2008. 05245.x
- 382. Fodero-Tavoletti MT, Smith DP, McLean CA, Adlard PA, Barnham KJ, Foster LE, et al. *In vitro* characterization of pittsburgh compound-B binding to lewy bodies. *J Neurosci.* (2007) 27:10365–71. doi: 10.1523/JNEUROSCI.0630-0 7.2007
- 383. McKeith IG. Consensus guidelines for the clinical and pathologic diagnosis of dementia with Lewy bodies (DLB): report of the Consortium on DLB International Workshop. J Alzheimers Dis JAD. (2006) 9(Suppl. 3):417– 23. doi: 10.3233/JAD-2006-9S347
- Gilman S, Low PA, Quinn N, Albanese A, Ben-Shlomo Y, Fowler CJ, et al. Consensus statement on the diagnosis of multiple system atrophy. *J Neurol Sci.* (1999) 163:94–8. doi: 10.1016/S0022-510X(98)00304-9
- Deutsch SI, Rosse RB, Schwartz BL, Mastropaolo J. A revised excitotoxic hypothesis of schizophrenia: therapeutic implications. *Clin Neuropharmacol.* (2001) 24:43. doi: 10.1097/00002826-200101000-00008

Conflict of Interest: The authors declare that the research was conducted in the absence of any commercial or financial relationships that could be construed as a potential conflict of interest.

Copyright © 2019 Beaurain, Salabert, Ribeiro, Arlicot, Damier, Le Jeune, Demonet and Payoux. This is an open-access article distributed under the terms of the Creative Commons Attribution License (CC BY). The use, distribution or reproduction in other forums is permitted, provided the original author(s) and the copyright owner(s) are credited and that the original publication in this journal is cited, in accordance with accepted academic practice. No use, distribution or reproduction is permitted which does not comply with these terms.