#### MUSCULOSKELETAL



# Deep learning for the rapid automatic quantification and characterization of rotator cuff muscle degeneration from shoulder CT datasets

Elham Taghizadeh<sup>1</sup> · Oskar Truffer<sup>1</sup> · Fabio Becce<sup>2</sup> · Sylvain Eminian<sup>2</sup> · Stacey Gidoin<sup>2</sup> · Alexandre Terrier<sup>3</sup> · Alain Farron<sup>4</sup> · Philippe Büchler<sup>1</sup>

Received: 6 January 2020 / Revised: 26 May 2020 / Accepted: 3 July 2020 / Published online: 22 July 2020 © The Author(s) 2020

#### Abstract

**Objectives** This study aimed at developing a convolutional neural network (CNN) able to automatically quantify and characterize the level of degeneration of rotator cuff (RC) muscles from shoulder CT images including muscle atrophy and fatty infiltration. **Methods** One hundred three shoulder CT scans from 95 patients with primary glenohumeral osteoarthritis undergoing anatomical total shoulder arthroplasty were retrospectively retrieved. Three independent radiologists manually segmented the premorbid boundaries of all four RC muscles on standardized sagittal-oblique CT sections. This premorbid muscle segmentation was further automatically predicted using a CNN. Automatically predicted premorbid segmentations were then used to quantify the ratio of muscle atrophy, fatty infiltration, secondary bone formation, and overall muscle degeneration. These muscle parameters were compared with measures obtained manually by human raters.

Results Average Dice similarity coefficients for muscle segmentations obtained automatically with the CNN (88%  $\pm$  9%) and manually by human raters (89%  $\pm$  6%) were comparable. No significant differences were observed for the subscapularis, supraspinatus, and teres minor muscles (p > 0.120), whereas Dice coefficients of the automatic segmentation were significantly higher for the infraspinatus (p < 0.012). The automatic approach was able to provide good–very good estimates of muscle atrophy ( $R^2 = 0.87$ ), fatty infiltration ( $R^2 = 0.91$ ), and overall muscle degeneration ( $R^2 = 0.91$ ). However, CNN-derived segmentations showed a higher variability in quantifying secondary bone formation ( $R^2 = 0.61$ ) than human raters ( $R^2 = 0.87$ ).

**Conclusions** Deep learning provides a rapid and reliable automatic quantification of RC muscle atrophy, fatty infiltration, and overall muscle degeneration directly from preoperative shoulder CT scans of osteoarthritic patients, with an accuracy comparable with that of human raters.

#### **Key Points**

- Deep learning can not only segment RC muscles currently available in CT images but also learn their pre-existing locations and shapes from invariant anatomical structures visible on CT sections.
- Our automatic method is able to provide a rapid and reliable quantification of RC muscle atrophy and fatty infiltration from conventional shoulder CT scans.
- The accuracy of our automatic quantitative technique is comparable with that of human raters.

**Keywords** Computed tomography · Deep learning · Muscle atrophy · Rotator cuff · Sarcopenia

- Philippe Büchler philippe.buechler@artorg.unibe.ch
- ARTORG Center for Biomedical Engineering Research, University of Bern, Freiburgstrasse 3, CH-3010 Bern, Switzerland
- Department of Diagnostic and Interventional Radiology, Lausanne University Hospital and University of Lausanne, Lausanne, Switzerland
- Laboratory of Biomechanical Orthopedics, Ecole Polytechnique Fédérale de Lausanne, Lausanne, Switzerland
- Service of Orthopedics and Traumatology, Lausanne University Hospital and University of Lausanne, Lausanne, Switzerland



#### **Abbreviations**

BMI Body mass index

CNN Convolutional neural network

CT Computed tomography HU Hounsfield unit

HU Hounsfield un IS Infraspinatus

MRI Magnetic resonance imaging

RC Rotator cuff SC Subscapularis SS Supraspinatus

STAPLE Simultaneous truth and performance

level estimation

TM Teres minor

## Introduction

Knowledge of the status of rotator cuff (RC) muscles is key in various shoulder disorders, not only RC tendon tears [1] but also glenohumeral osteoarthritis [2, 3]. In particular, muscle degeneration parameters such as fatty infiltration and atrophy influence surgical decision-making and overall patient management [4, 5]. Although magnetic resonance imaging (MRI) offers higher contrast resolution for the evaluation of soft tissues, computed tomography (CT) still allows for the detailed quantitative analysis of muscles, distinguishing between muscle, fat, and bone tissues using specific Hounsfield unit (HU) thresholds [6–8]. Furthermore, CT is widely available, fast, and well accepted by patients, and this examination is increasingly being used in the imaging evaluation of glenohumeral osteoarthritis and preoperative planning of shoulder arthroplasty [9–11].

In clinical practice, the status of RC muscles is currently assessed using qualitative and/or semi-quantitative methods, most notably Thomazeau's occupation ratio [12] or Zanetti's tangent sign [13] for supraspinatus muscle atrophy and the Goutallier classification for fatty infiltration [1], which are all fast and easy to use but also only moderately accurate and/or reliable [14, 15]. More robust and accurate quantitative CT techniques have been developed but have not yet established themselves in increasingly busy clinical workflows, mainly because of time constraints [6, 7]. Automation of such techniques would make them clinically viable and could further promote the use of CT as the onestop-shop imaging prior to shoulder replacement surgery. In recent years, deep learning has emerged as a very effective classification technique, which has been applied with great success to medical image segmentation, including muscle segmentation in CT datasets [16-19], and detection of large rotator cuff tears from conventional shoulder radiographs [20]. However, to the best of our knowledge, this technique has yet to be evaluated for the prediction of the premorbid muscle boundaries, which are not distinctly and readily identifiable in the images.

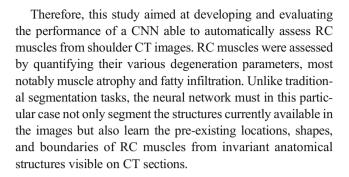

## Materials and methods

#### **Dataset**

Our dataset consisted of all consecutive preoperative shoulder CT scans of patients treated with anatomical total shoulder arthroplasty for primary glenohumeral osteoarthritis between January 2002 and December 2014 (n = 172). Patients with CT arthrography and/or metal artifacts (n = 43) were excluded, as well as patients with non-overlapping CT sections and/or reconstructed axial CT images thicker than 1.25 mm and/or using sharp kernels only (n = 26). The resulting study population consisted of 103 shoulder CT scans from 95 different patients (62 females and 33 males; mean age, 70.5 years; age range, 36-89 years; mean body mass index (BMI), 27.1; BMI range, 17.7–39.4; 62 right and 41 left shoulders). The most relevant raw shoulder anatomical characteristics from this dataset are provided in Table 1. Furthermore, 12 (12%) shoulders had secondary bone formations (glenoid osteophytes, secondary osteochondromas, and/or heterotopic ossifications), while 37 (36%) cases showed glenohumeral joint effusion with or without synovitis, and 5 (5%) cases exhibited subacromial bursitis. No patient had soft tissue masses in the shoulder such as lipomas. This study was approved by the institutional ethics committee (CER-VD protocol 505/15).

Shoulder CT scans were part of the routine preoperative planning for these patients and performed on several multidetector row (from 4 to 64, all from GE Healthcare) CT scanners using standardized data acquisition settings. Relevant image reconstruction parameters were as follows: display field of view,  $15 \times 15-25 \times 25$  cm (pixel size,  $0.29 \times 0.29-0.49 \times 0.49$  mm); section thickness, 0.63-1.25 mm; section interval, 0.3-1 mm; and smooth convolution kernel.

The identification of the premorbid shape of all four RC muscles was performed on a standardized sagittal-oblique CT image (Fig. 1) [7]. This reconstructed CT section was defined as the plane perpendicular to the scapular axis and passing through the spinoglenoid notch. The best-fitting line along the supraspinatus groove was used to determine the scapular axis [21, 22]. All four RC muscles (supraspinatus (SS), subscapularis (SC), infraspinatus (IS), and teres minor (TM))



**Table 1** Relevant raw shoulder anatomical characteristics of the CT dataset used in this study

Supraspinatus	s muscle with s	substantial atrophy	Supraspinatus muscle with substantial fatty infiltration	Glenoids with substantial retroversion		
Occupation ratio < 50%	Negative tangent sign	Both occupation ratio < 50% & negative tangent sign	Goutallier 3 & 4	Walch B2 & B3	Walch C	
n = 8 (8%)	n = 5 (5%)	n = 8 (8%)	$n = 0 \ (0\%)$	n = 27 (26%)	n = 5 (5%)	

from each case were manually segmented by three independent musculoskeletal radiologists with varying levels of training (from 2 to 13 years of experience).

## **Deep learning**

The variability in the training dataset was augmented by introducing on all images with varying degrees of scaling and rotation. This was also deemed useful to make the method applicable to differently formatted images. Images were scaled by a random factor comprised between +20 and -20% and combined with a rotation by a random angle between  $+90^{\circ}$  and  $-90^{\circ}$ . This data augmentation resulted in a tenfold increase in sample size for a total of 3090 segmented CT images per RC muscle (103 cases × tenfold augmentation × 3 raters). All images were resampled to a resolution of  $512 \times 512$  pixels prior to deep learning.

A CNN following a traditional U-Net architecture was used in this study [23]. The neural network consisted of a repetition of alternating convolution layers followed by maximum pooling layers. After four repetitions of the combined convolution and downsampling layers, the  $512 \times 512$  pixels input image resulted in a  $32 \times 32$  data representation with 512 channels (Fig. 2). We modified the original U-Net architecture by

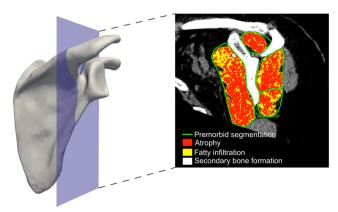

**Fig. 1** The segmentation of RC muscles was performed on a standardized sagittal-oblique CT section (left). First, the premorbid boundaries of all four RC muscles were identified on this section, manually by human raters and automatically by the deep learning algorithm (right, green delineation). Then, automatic threshold-based image processing was used to quantify and characterize the cross-sectional area of each remaining/atrophied RC muscle (right, red), with its amount of fatty infiltration (right, yellow) and secondary bone formation (right, white)

including a single convolution layer after each up-/downsampling layer. In addition, our network included a batch normalization for each convolution layer [24] (Fig. 2).

A fivefold cross-validation was used to iteratively train and test the neural network. The training dataset was divided into five subsamples of equal sizes, each containing 618 segmentations per muscle. One subsample was iteratively selected for testing, while the remaining four subsamples were used to train the CNN. This approach resulted in training 20 different networks (4 muscles × fivefold cross-validations) to provide a fully automatic segmentation of the entire CT dataset. The random separation of data performed for the cross-validation step ensured that the network was agnostic to the validation set. During the training phase, a validation split of 1% of samples was used to determine the best-performing network configuration.

After segmentation of premorbid RC muscles by the CNN, all CT images were upscaled from  $512 \times 512$  pixels to their original resolution of  $1024 \times 1024$  pixels. Segmented images were then further processed by identifying each current muscle as the largest connected component in the CNN-segmented image output, and by filling any holes in the segmentation.

## **Analysis**

Automatic segmentations were evaluated against a reference segmentation that was generated for each RC muscle by aggregating the three manual segmentations using the simultaneous truth and performance level estimation (STAPLE) expectation-maximization algorithm [25]. STAPLE computes a probabilistic estimate of the true segmentation from a collection of delineations executed by trained human raters. Automatic segmentations were compared with the corresponding STAPLE reference segmentations using two metrics: Dice coefficients and Hausdorff distances. The Dice similarity coefficient quantifies the similarity of two samples using an index ranging between 0 (no segmentation overlap) and 1 (perfect segmentation overlap). The Hausdorff distance is the greatest distance between a point on the surface of a segmentation and the closest point on the corresponding one. Similarly, inter-rater reliability was assessed by calculating Dice coefficients and Hausdorff distances between each of the three different pairs of human raters. Paired Student t tests



Fig. 2 Architecture of the convolutional neural network used in this study. The main difference compared with the original U-Net proposed by Ronneberger et al [23] is that only one convolution layer is used after each max pooling. In addition, batch normalization was applied after each convolution layer

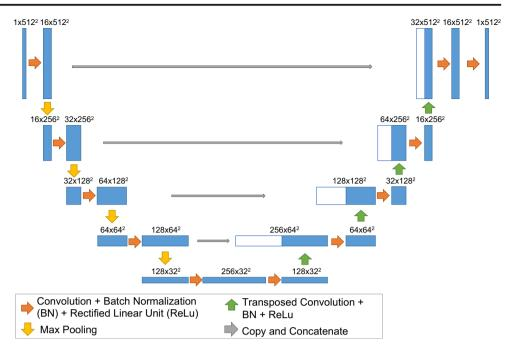

were used to compare automatic segmentation with inter-rater variability. Results were considered statistically significant at p < 0.05.

Furthermore, manually and automatically predicted premorbid RC muscle segmentations were both used to determine the ratio of muscle atrophy, fatty infiltration, secondary bone formation (including osteophytes, secondary osteochondromas, and heterotopic ossifications), and overall muscle degeneration, according to the method proposed by Terrier et al [7]. Briefly, CT numbers in each pixel were used to determine the type of tissue (muscle, fat, or bone). First, a lower threshold of – 29 HU was applied within the premorbid segmentation (S) of each muscle. Holes of the resulting segmentation were filled and islands removed to determine the outer boundary of the residual/atrophied muscle (Sa). Within this surface Sa, fatty infiltration (Si) was quantified as the surface below -29 HU and secondary bone formation (So) as the surface above 166 HU. Based on these measurements, we determined atrophy (Ra = Sa/S), fatty infiltration (Ri = Si/S) S), secondary bone formation (Ro = So/S), and overall muscle degeneration (Rd = (Sa + Si + So)/S). The overall muscle degeneration ratio has a value of 0 when the muscle is fully healthy, and 1 when completely degenerated.

Linear regressions were used to quantify the relationship between the muscle degeneration parameters obtained using manual and automatic segmentations. Regression analysis was further used to evaluate the variability of muscle degeneration quantification between human raters, and impact of patient BMI on the quality of the automatic segmentation (together with Pearson correlation coefficients). The *R*-squared values and the slope of the regressions were used as a measure of performance.

## Results

Manual premorbid RC muscle segmentations showed a high inter-rater reliability with an average Dice coefficient of 89%  $\pm$  6% when considering all muscles together (Table 2 and Fig. 3). The TM muscle had the lowest Dice coefficient between human raters (85%  $\pm$  8%), while the SS and SC muscles showed the highest inter-rater reliability with a Dice coefficient of 92%  $\pm$  3% (Fig. 3).

Similar results were obtained with the automatic segmentation approach; overall, the average Dice coefficient was  $88\% \pm 9\%$  when comparing the outcome of the CNN with the corresponding STAPLE reference segmentations (Fig. 4). No significant differences were found between Dice coefficients for segmentations obtained with the CNN and human raters for the following three muscles: SC (p = 0.120), SS (p = 0.341), and TM (p = 0.398). However, the neural network yielded a significantly higher Dice coefficient for the IS muscle (p = 0.012). Nevertheless, even for this muscle, the difference in the Dice coefficient between the automatic and manual segmentations remained less than 2% (Table 2 and Fig. 3).

The Hausdorff distance between the CNN (automatic) and STAPLE (manual) reference segmentations was smaller than the distance between human raters (Table 2 and Fig. 3). CNN segmentations yielded significantly lower Hausdorff distances for the SS (p = 0.004) and IS (p < 0.001) muscles. No significant differences were found for the other two muscles (SC, p = 0.96; TM, p = 0.06).

The automatic approach was able to provide good–very good estimates of muscle atrophy ( $R^2 = 0.87$ ), fatty infiltration ( $R^2 = 0.91$ ), and overall muscle degeneration ( $R^2 = 0.91$ ), with



**Table 2** Overview of the results obtained automatically with the deep learning algorithm and manually by human raters for the segmentation of the premorbid boundaries of all four RC muscles, and for the subsequent quantification of the degeneration of each individual muscle. "DL-STAPLE" stands for the correlation between results obtained by deep learning (DL) and the simultaneous truth and performance level estimation (STAPLE) true segmentation, while "Inter-rater" reports results obtained by human segmentations. Means and standard

deviations are reported for Dice coefficients and Hausdorff distances. Slopes and  $R^2$  of linear correlations between DL predictions and the STAPLE reference model, as well as between different human raters, are also reported for muscle atrophy, fatty infiltration, secondary bone formation, and overall muscle degeneration for each RC muscle. For Dice coefficients and Hausdorff distances, statistical differences are indicated by one star (\*) if p < 0.05, two stars (\*\*) if p < 0.01, and three stars (\*\*\*) for p < 0.001

				Atrophy		Fatty infiltration		2nd bone formation		Overall degeneration	
		Dice	Hausdorff	Slope	$R^2$	Slope	$R^2$	Slope	$R^2$	Slope	$R^2$
SS	DL-STAPLE	$0.91 \pm 0.03$	10.7 ± 7.2**	0.96	0.95	0.93	0.97	0.89	0.77	0.96	0.96
	Inter-rater	$0.92 \pm 0.03$	$13.0 \pm 5.3**$	0.97	0.90	0.95	0.92	0.95	0.78	0.97	0.93
SC	DL-STAPLE	$0.91 \pm 0.09$	$28.5 \pm 34.4$	0.73	0.82	0.96	0.86	0.26	0.18	0.87	0.92
	Inter-rater	$0.92 \pm 0.04$	$28.3 \pm 22.6$	0.91	0.82	0.98	0.89	1.07	0.83	0.96	0.91
IS	DL-STAPLE	$0.89\pm0.06*$	$19.4 \pm 17.4***$	0.94	0.93	0.96	0.93	0.47	0.45	0.96	0.97
	Inter-rater	$0.87\pm0.05*$	$26.5 \pm 13.3***$	0.93	0.93	1.00	0.93	0.88	0.64	0.97	0.97
TM	DL-STAPLE	$0.86 \pm 0.10$	$18.6\pm15.6$	0.86	0.71	0.91	0.84	0.35	0.10	0.89	0.77
	Inter-rater	$0.85 \pm 0.08$	$21.9 \pm 14.1$	0.94	0.73	0.94	0.84	0.32	0.11	0.95	0.78

an average regression slope of  $0.95 \pm 0.05$  (range, 0.86-1.02) (Fig. 5). These relationships were comparable with the results achieved by human raters. However, segmentations by the CNN showed a higher variability in the quantification of secondary bone formation ( $R^2 = 0.61$ ) than human raters ( $R^2 = 0.87$ ). In fact, some of the automatic segmentations incorrectly included small parts of the scapular bone adjacent to RC muscles, or failed to delineate the boundaries of RC muscles when large secondary bone formations were located in close

proximity to the scapula (Fig. 6). Again, the TM muscle was more difficult to predict both for the CNN and human raters, with coefficients of determination  $R^2$  as low as 0.7 for muscle atrophy (Table 2).

Patient BMI, and related CT image quality, had no impact on the quality of the automatic segmentation. The regression slopes between BMI and Dice coefficient and BMI and Hausdorff distance were both not significantly different from 0 (Fig. 7). In addition, for each of

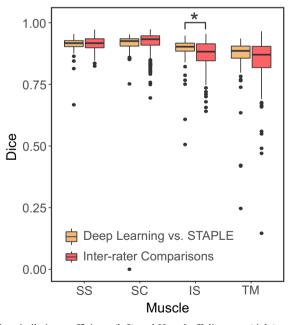

Fig. 3 Dice similarity coefficients (left) and Hausdorff distances (right) between the automatic deep learning and STAPLE reference manual segmentations, and compared to Dice coefficients between manual segmentations from different human raters. Note that inter-rater evaluations contain three times more data points (309 evaluations) than

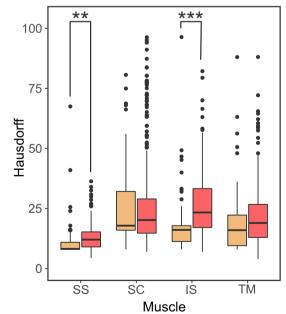

the evaluation of the deep learning segmentation (103 evaluations). This difference results from the multiple evaluations necessary to evaluate the different possible combinations of human raters. Statistical differences are indicated by one star (\*) if p < 0.05, two stars (\*\*) if p < 0.01, and three stars (\*\*\*) for p < 0.001



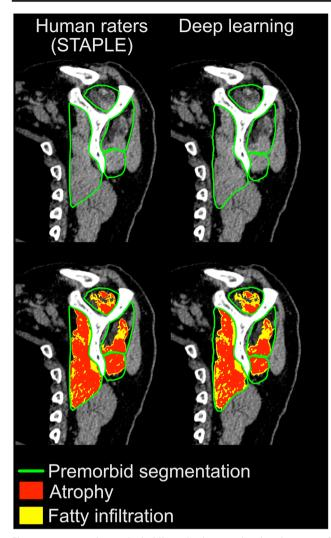

**Fig. 4** Representative sagittal-oblique CT images showing the steps of muscle segmentation (top) and quantification and characterization of RC muscle degeneration (bottom) in a selected osteoarthritic patient. Results obtained manually by human raters (STAPLE reference) for each individual RC muscle are shown on the left, compared with deep learning quantification on the right

the four RC muscles, Pearson correlation coefficients were very weak for both the Dice coefficient ( $|r| \le 0.15$ ) and Hausdorff distance ( $|r| \le 0.11$ ).

On average, human raters delineated a single case consisting of four RC muscles in about 2–3 min. While the training of the CNN took approximately 100 h of calculation, the delineation of the four muscles took less than 1 s per case.

## Discussion

This study aimed to assess whether deep learning could rapidly and automatically predict RC muscle degeneration from shoulder CT scans with acceptable accuracy and reliability, particularly for the diagnosis and planning prior to total shoulder arthroplasty. We developed and validated a new method to

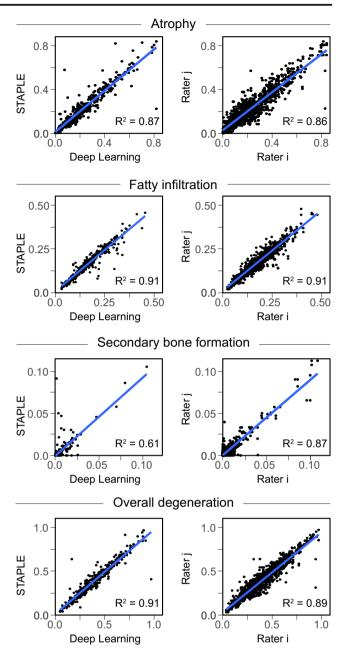

**Fig. 5** Linear correlations for muscle atrophy, fatty infiltration, secondary bone formation, and overall muscle degeneration between automatic deep learning predictions and manual STAPLE reference model (left), as well as between different human raters (right). Except for secondary bone formation, the  $\mathbb{R}^2$  values are equal or higher for the deep learning approach

quantify the degeneration of RC muscles from shoulder CT images and compared its performance against three human raters with varying levels of experience. Convolutional neural networks were used to delineate the premorbid boundaries of each of the four RC muscles on a standardized sagittal-oblique CT section, and muscle degeneration was subsequently quantified and characterized in terms of muscle atrophy, fatty infiltration, and secondary bone formation.



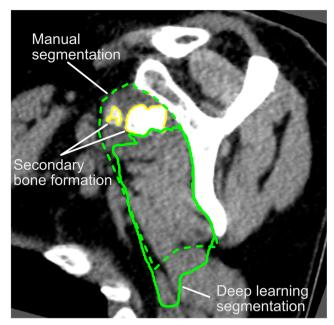

**Fig. 6** Representative sagittal-oblique CT image showing a rare case of severe secondary bone formation in a patient with secondary osteochondromatosis of the glenohumeral joint. In this setting, the deep learning algorithm failed to capture the premorbid boundaries of the SC muscle

Our automatic method was able to determine the premorbid locations, shapes, and boundaries of all four RC muscles with an accuracy comparable with manual segmentations. In addition, the quantitative parameters describing muscle degeneration derived from this automatic premorbid delineation were highly correlated with the results obtained by three different human raters for muscle atrophy, fatty infiltration, and overall muscle degeneration. These results indicate that this automatic quantitative technique reached a level of accuracy equivalent to human raters and provides accurate and reliable predictions, almost instantly and without fatigue.

An exception to the successful quantification of RC muscle degeneration is the assessment of the level of secondary bone formation, where the automatic quantification method failed

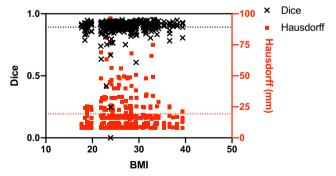

Fig. 7 Scatter plot of Dice coefficients and Hausdorff distances as a function of patient BMI showing that the quality of the automatic segmentation was not significantly affected by patient BMI and its related CT image quality

to reproduce the results of human raters. This moderate accuracy mainly results from the difficulty in segmenting the interface between the scapula and the various RC muscles. In the case of localized bone outgrowth "inside" the muscle, the deep learning algorithm tended to follow the bone contours, while human raters realized that this "heterotopic" bone protrusion was caused by the degeneration process and should thus be included in the premorbid boundaries of the involved RC muscle. However, these few localized mis-segmentations had only a marginal impact on the overall quality of the segmentations, and no effect on the other markers of muscle degeneration, but strongly affected the quantification of secondary bone formation (also considering that it is the smallest muscle parameter in terms of cross-sectional area). Overall, our dataset included only a few (12/103, 12%) cases with secondary bone formation, which was mainly encountered in patients with advanced glenohumeral osteoarthritis. Increasing the number of cases with substantial secondary bone formation would certainly enable the CNN to improve its segmentation performance in this setting.

Automatic segmentation of the IS and SS muscles presented lower Dice coefficients and/or Hausdorff distances than human segmentations. Although this result might look counter-intuitive, two aspects can explain this behavior. First, the segmentation performance of machine learning was evaluated against STAPLE, which calculates a probabilistic estimate of the true segmentation. Therefore, if one of the human raters provides a segmentation that is very different from the other raters, his segmentation will have a lower contribution to the STAPLE estimate of the true segmentation. On the contrary, the human rater with a "poor" segmentation will have a more important effect on the inter-rater evaluation. The second explanation concerns the anatomical location and boundaries of these muscles, both of them being contained in a bony/muscular fossa (the SC muscle has a relatively wide fatty boundary anteriorly). The strong signal intensity of bone in the image can easily be detected by the neuron network, providing highly repeatable segmentations. Nevertheless, it is important to note that the differences (although statistically significant) remained numerically small.

Other methods have been proposed to evaluate RC muscle degeneration. In particular, quantifying muscle atrophy from shoulder MR images was initially proposed by Thomazeau et al [12]. This measurement technique determines the muscle occupation ratio, which is defined by the ratio between the muscle and its fossa cross-sectional areas on a sagittal-oblique section. However, this method is limited to the SS muscle and does not take into account other markers of muscle degeneration such as fatty infiltration. Goutallier et al [1] first developed a semi-quantitative grading system to assess fatty infiltration from axial CT images. This method became an accepted standard and was later transposed to the sagittal-oblique plane and adapted to MRI [8]. However, this classification remains of limited precision (when transposed



numerically, stage 2 comprises fatty infiltration ranging from around 10 to 45%) and reliability, as shown by substantial intra- and inter-rater variability [14, 15, 26]. To address these issues, more robust semi-automated quantitative CT methods have been proposed [6, 7]. While such algorithms have effectively improved the reliability of image-based muscle assessment, they still require human raters to manually delineate the assumed premorbid shapes and boundaries of each RC muscle on CT or MR images, which is time-consuming and thus greatly limits the clinical applicability and spread of these approaches.

More recently, deep learning and CNN techniques have been used to provide an automatic quantification of muscle fatty infiltration in neck muscles from MR images [17] or abdominal muscles from CT datasets [27, 28]. Both studies reported good agreement between the automatic approach and human raters. However, these studies were limited to the segmentation of the current morbid muscle shape visible in the images but did not account for any degeneration processes by predicting the premorbid muscle anatomy. Therefore, such studies were unable to quantify and characterize muscle atrophy or overall degeneration.

The major limitation of our study concerns the selection of the oblique CT section used to determine the premorbid boundaries of RC muscles. This image was obtained semiautomatedly by selecting a series of well-identifiable landmarks on the surface of the scapula [21, 22]. As such, the overall assessment of RC muscle degeneration is not yet fully automatic. However, several studies have shown that automatic identification of bone landmarks is feasible, either relying on registration algorithms [29–31] or deep learning [32–34]. Moreover, the 2D automatic evaluation developed in our study could be further extended in 3D to quantify muscle degeneration in the entire CT dataset. However, the automatic identification of the oblique CT section was beyond the scope of this study, where we aimed at determining if deep neural networks were able to determine the premorbid locations, shapes, and boundaries of all four RC muscles.

Second, the dataset used in our study was limited to patients scheduled for anatomical total shoulder arthroplasty and did not include patients requiring reversed prostheses. The latter cases would exhibit higher muscle atrophy and fatty infiltration. Although the methodology developed here to predict the premorbid shape of the RC muscles is applicable to more severe cases of muscle degeneration, the model required proper training and validation for the latter patients. In addition, although some patients had glenohumeral joint effusion with/without synovitis (37/103, 36%) and/or subacromial bursitis (5/103, 5%), our initial dataset did not include any soft tissue masses such as lipomas. While joint or bursal effusion did not affect the performance of automatic segmentation, the presence of soft tissue masses would certainly have led to CNN segmentation failure, as in the case of secondary bone formations.

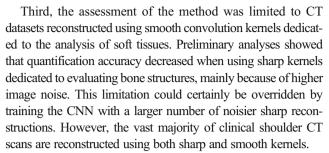

Nevertheless, our study showed that it is now possible to provide an accurate and reliable characterization of RC muscle degeneration with a robust quantitative technique that might replace the standard-of-care qualitative or semi-quantitative methods currently being used in daily clinical practice [1, 12, 13]. In addition, the segmentation and quantification processes are automatic and can be performed almost instantly by a computer, which is significantly less than the 2–3 min required for a human observer to perform the same task manually on a dedicated workstation in an increasingly busy clinical workflow.

The novel method presented here for shoulder CT scans has the potential to be incorporated into routine diagnostic algorithms and preoperative planning to further personalize the therapeutic approach, and help select the optimal surgical technique and implant design in shoulder arthroplasty. However, further clinical validation, with a more heterogeneous and complete dataset including many comorbidities, is required to determine the clinical accuracy of this technique, and its potential impact on clinical management and outcome. With such a tool, we expect to improve the imaging assessment and classification of the patient's shoulder morphology prior to surgery, which would impact surgical decision-making and overall patient management. This method can further be used for the rapid analysis of large patient cohorts/series in order to investigate potential associations between RC muscle degeneration and the occurrence of specific shoulder disorders, or the clinical outcome of related treatments.

**Funding information** Open access funding provided by University of Bern. This study was partly funded by the Lausanne Orthopedic Research Foundation.

## Compliance with ethical standards

**Guarantor** The scientific guarantor of this publication is Philippe Büchler, PhD.

**Conflict of interest** The authors of this manuscript declare no relationships with any companies whose products or services may be related to the subject matter of the article.

**Statistics and biometry** No complex statistical methods were necessary for this paper.

**Informed consent** Written informed consent was waived by the Institutional Review Board.



Ethical approval Institutional Review Board approval was obtained.

#### Methodology

- · retrospective
- · experimental
- performed at one institution

Open Access This article is licensed under a Creative Commons Attribution 4.0 International License, which permits use, sharing, adaptation, distribution and reproduction in any medium or format, as long as you give appropriate credit to the original author(s) and the source, provide a link to the Creative Commons licence, and indicate if changes were made. The images or other third party material in this article are included in the article's Creative Commons licence, unless indicated otherwise in a credit line to the material. If material is not included in the article's Creative Commons licence and your intended use is not permitted by statutory regulation or exceeds the permitted use, you will need to obtain permission directly from the copyright holder. To view a copy of this licence, visit http://creativecommons.org/licenses/by/4.0/.

### References

- Goutallier D, Postel JM, Bernageau J, Lavau L, Voisin MC (1994) Fatty muscle degeneration in cuff ruptures. Pre- and postoperative evaluation by CT scan. Clin Orthop Relat Res:78–83. https://doi. org/10.1097/00003086-199407000-00014
- Lapner PLC, Jiang L, Zhang T, Athwal GS (2015) Rotator cuff fatty infiltration and atrophy are associated with functional outcomes in anatomic shoulder arthroplasty. Clin Orthop Relat Res 473:674–682. https://doi.org/10.1007/s11999-014-3963-5
- Donohue KW, Ricchetti ET, Ho JC, Iannotti JP (2018) The association between rotator cuff muscle fatty infiltration and glenoid morphology in glenohumeral osteoarthritis. J Bone Joint Surg Am 100: 381–387. https://doi.org/10.2106/JBJS.17.00232
- McElvany MD, McGoldrick E, Gee AO, Neradilek MB, Matsen 3rd FA (2015) Rotator cuff repair: published evidence on factors associated with repair integrity and clinical outcome. Am J Sports Med 43:491–500. https://doi.org/10.1177/0363546514529644
- Gladstone JN, Bishop JY, Lo IKY, Flatow EL (2007) Fatty infiltration and atrophy of the rotator cuff do not improve after rotator cuff repair and correlate with poor functional outcome. Am J Sports Med 35:719–728. https://doi.org/10.1177/0363546506297539
- van de Sande MAJ, Stoel BC, Obermann WR, Tjong a Lieng JGS, Rozing PM (2005) Quantitative assessment of fatty degeneration in rotator cuff muscles determined with computed tomography. Invest Radiol 40:313–319. https://doi.org/10.1097/01.rli.0000160014. 16577.86
- Terrier A, Ston J, Dewarrat A, Becce F, Farron A (2017) A semiautomated quantitative CT method for measuring rotator cuff muscle degeneration in shoulders with primary osteoarthritis. Orthop Traumatol Surg Res 103:151–157. https://doi.org/10.1016/j.otsr. 2016.12.006
- Fuchs B, Weishaupt D, Zanetti M, Hodler J, Gerber C (1999) Fatty degeneration of the muscles of the rotator cuff: assessment by computed tomography versus magnetic resonance imaging. J Shoulder Elb Surg 8:599–605
- Lin DJ, Wong TT, Kazam JK (1994) Shoulder arthroplasty, from indications to complications: what the radiologist needs to know. Radiographics 36:192–208. https://doi.org/10.1148/rg. 2016150055
- Dekker TJ, Steele JR, Vinson EV, Garrigues GE (2019) Current peri-operative imaging concepts surrounding shoulder arthroplasty.

- Skeletal Radiol 48:1485–1497. https://doi.org/10.1007/s00256-019-03183-3
- Buck FM, Jost B, Hodler J (2008) Shoulder arthroplasty. Eur Radiol 18:2937–2948. https://doi.org/10.1007/s00330-008-1093-8
- Thomazeau H, Rolland Y, Lucas C, Duval JM, Langlais F (1996) Atrophy of the supraspinatus belly: assessment by MRI in 55 patients with rotator cuff pathology. Acta Orthop Scand 67:264–268. https://doi.org/10.3109/17453679608994685
- Zanetti M, Gerber C, Hodler J (1998) Quantitative assessment of the muscles of the rotator cuff with magnetic resonance imaging. Invest Radiol 33:163–170
- Oh JH, Kim SH, Choi JA, Kim Y, Oh CH (2010) Reliability of the grading system for fatty degeneration of rotator cuff muscles. Clin Orthop Relat Res 468:1558–1564. https://doi.org/10.1007/s11999-009-0818-6
- Slabaugh MA, Friel NA, Karas V, Romeo AA, Verma NN, Brian J Cole BJ (2012) Interobserver and intraobserver reliability of the goutallier classification using magnetic resonance imaging: proposal of a simplified classification system to increase reliability. Am J Sports Med 40:1728–1734. https://doi.org/10.1177/ 0363546512452714
- Hashimoto F, Kakimoto A, Ota N, Ito S, Nishizawa S (2019) Automated segmentation of 2D low-dose CT images of the psoas-major muscle using deep convolutional neural networks. Radiol Phys Technol 12:210–215. https://doi.org/10.1007/ s12194-019-00512-y
- Weber KA, Smith AC, Wasielewski M et al (2019) Deep learning convolutional neural networks for the automatic quantification of muscle fat infiltration following whiplash injury. Sci Rep 9:7973. https://doi.org/10.1038/s41598-019-44416-8
- Burns JE, Yao J, Chalhoub D, Chen JJ, Summers RM (2019) A machine learning algorithm to estimate sarcopenia on abdominal CT. Acad Radiol:1–10. https://doi.org/10.1016/j.acra.2019.03.011
- Graffy PM, Liu J, Pickhardt PJ, Burns JE, Yao J, Summers RM (2019) Deep learning-based muscle segmentation and quantification at abdominal CT: application to a longitudinal adult screening cohort for sarcopenia assessment. Br J Radiol:20190327. https:// doi.org/10.1259/bjr.20190327
- Kim Y, Choi D, Lee KJ et al (2020) Ruling out rotator cuff tear in shoulder radiograph series using deep learning: redefining the role of conventional radiograph. Eur Radiol 30:2843–2852. https://doi. org/10.1007/s00330-019-06639-1
- Terrier A, Ston J, Larrea X, Farron A (2014) Measurements of three-dimensional glenoid erosion when planning the prosthetic replacement of osteoarthritic shoulders. Bone Joint J 96-B:513– 518. https://doi.org/10.1302/0301-620X.96B4.32641
- Terrier A, Ston J, Farron A (2015) Importance of a three-dimensional measure of humeral head subluxation in osteoarthritic shoulders. J Shoulder Elbow Surg 24:295–301. https://doi.org/10.1016/j.jse.2014.05.027
- Ronneberger O, Fischer P, Brox T (2015) U-net: convolutional networks for biomedical image segmentation. Lect Notes Comput Sci (including Subser Lect Notes Artif Intell Lect Notes Bioinformatics) 9351:234–241. https://doi.org/10.1007/978-3-319-24574-4 28
- Ioffe S, Szegedy C (2015) Batch normalization: accelerating deep network training by reducing internal covariate shift. J Can Dent Assoc 70:156–157
- Warfield SK, Zou KH, Wells WM (2004) Simultaneous truth and performance level estimation (STAPLE): an algorithm for the validation of image segmentation. IEEE Trans Med Imaging 23:903– 921. https://doi.org/10.1109/TMI.2004.828354
- Williams MD, Lädermann A, Melis B, Barthelemy R, Walch G (2009) Fatty infiltration of the supraspinatus: a reliability study. J Shoulder Elbow Surg 18:581–587. https://doi.org/10.1016/j.jse. 2008.12.014



 Hemke R, Buckless CG, Tsao A, Wang B, Torriani M (2019) Deep learning for automated segmentation of pelvic muscles, fat, and bone from CT studies for body composition assessment. Skeletal Radiol. https://doi.org/10.1007/s00256-019-03289-8

- Kim S, Lee D, Park S, Oh K-S, Chung SW, Kim Y (2017) Automatic segmentation of supraspinatus from MRI by internal shape fitting and autocorrection. Comput Methods Programs Biomed 140:165–174. https://doi.org/10.1016/j.cmpb.2016.12.008
- Ascani D, Mazzà C, De Lollis A, Bernardoni M, Viceconti M (2015) A procedure to estimate the origins and the insertions of the knee ligaments from computed tomography images. J Biomech 48:233–237. https://doi.org/10.1016/j.jbiomech.2014.11. 041
- de Oliveira ME, Netto LMG, Kistler M, Brandenberger D, Büchler P, Hasler C-C (2014) An image-based method to automatically propagate bony landmarks: application to computational spine biomechanics. Comput Methods Biomech Biomed Eng:1–8. https://doi.org/10.1080/10255842.2014.927445
- Taghizadeh E, Terrier A, Becce F, Farron A, Büchler P (2019) Automated CT bone segmentation using statistical shape modelling and local template matching. Comput

- Methods Biomech Biomed Engin 22:1303–1310. https://doi.org/10.1080/10255842.2019.1661391
- Damopoulos D, Glocker B, Zheng G (2018) Automatic localization of the lumbar vertebral landmarks in CT images with context features. In: Computational Methods and Clinical Applications in Musculoskeletal Imaging. Springer Cham, pp 59–71
- Forsberg D, Sjöblom E, Sunshine JL (2017) Detection and labeling of vertebrae in MR images using deep learning with clinical annotations as training data. J Digit Imaging 30:406–412. https://doi.org/ 10.1007/s10278-017-9945-x
- Payer C, Štern D, Bischof H, Urschler M (2016) Regressing heatmaps for multiple landmark localization using CNNs. In: Ourselin S, Joskowicz L, Sabuncu MR et al (eds) Medical image computing and computer-assisted intervention – MICCAI 2016. Springer International Publishing, Cham, pp 230–238

**Publisher's note** Springer Nature remains neutral with regard to jurisdictional claims in published maps and institutional affiliations.

