

# Characteristics of Bone Mass Loss During Medical Castration in Prostate Cancer Patients

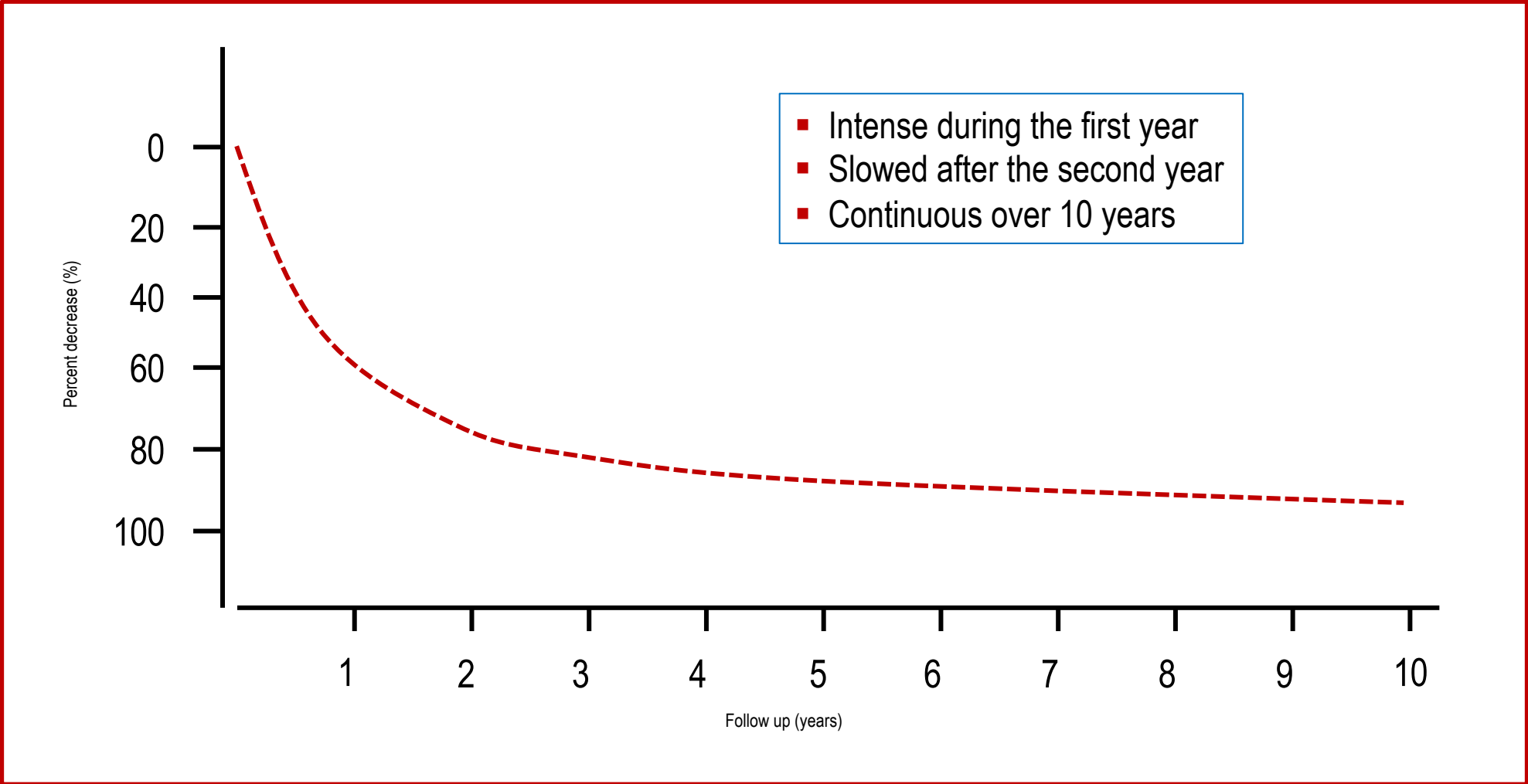

Image provided by Morote, J. Universitat Autònoma de Barcelona, Spain.



Morote et al. J Urol 2006; Morote et al. Urology 2007.