

See discussions, stats, and author profiles for this publication at: <https://www.researchgate.net/publication/259171004>

# Chromoblastomycosis caused by *Rhinocladiella aquaspersa*

Article in *Medical Mycology Case Reports* · December 2013

DOI: 10.1016/j.mmcr.2013.08.001

CITATIONS

8

READS

62

5 authors, including:



[Gloria M. González](#)

Autonomous University of Nuevo León

106 PUBLICATIONS 1,564 CITATIONS

[SEE PROFILE](#)



[O. C Rojas García](#)

Universidad de Monterrey

14 PUBLICATIONS 23 CITATIONS

[SEE PROFILE](#)



[Sybren de Hoog](#)

Koninklijke Nederlandse Akademie van Wete...

1,403 PUBLICATIONS 17,790 CITATIONS

[SEE PROFILE](#)

Some of the authors of this publication are also working on these related projects:



Working on mycetoma diagnosis, treatment and epidemiology [View project](#)



Chromoblastomycosis [View project](#)

All content following this page was uploaded by [Gloria M. González](#) on 10 January 2014.

The user has requested enhancement of the downloaded file. All in-text references [underlined in blue](#) are added to the original document and are linked to publications on ResearchGate, letting you access and read them immediately.



# Chromoblastomycosis caused by *Rhinocladiella aquaspersa*☆



Gloria M. González<sup>a</sup>, O. Carolina Rojas<sup>a</sup>, José G. González<sup>b</sup>, Yingqian Kang<sup>c,d</sup>,  
G.S. de Hoog<sup>d,e,f,g,h,i,j,\*</sup>

<sup>a</sup> Departamento de Microbiología, Facultad de Medicina, Universidad Autónoma de Nuevo León, Monterrey, Nuevo León, México

<sup>b</sup> Hospital Universitario Dr. José Eleuterio González, Facultad de Medicina, Universidad Autónoma de Nuevo León, Monterrey, Nuevo León, México

<sup>c</sup> CBS-KNAW Fungal Biodiversity Centre, Utrecht, The Netherlands

<sup>d</sup> Department of Microbiology, Guiyang Medical College, Guiyang, China

<sup>e</sup> Institute for Biodiversity and Ecosystem Dynamics, University of Amsterdam, The Netherlands

<sup>f</sup> Peking University Health Science Center, Research Center for Medical Mycology, Beijing, China

<sup>g</sup> Sun Yat-Sen Memorial Hospital, Sun Yat-Sen University, Guangzhou, China

<sup>h</sup> Shanghai Institute of Medical Mycology, Changzheng Hospital, Second Military Medical University, Shanghai, China

<sup>i</sup> Basic Pathology Department, Federal University of Paraná State, Curitiba, Paraná, Brazil

<sup>j</sup> King Abdulaziz University, Jeddah, Saudi Arabia

## ARTICLE INFO

### Article history:

Received 3 June 2013

Received in revised form

15 August 2013

Accepted 21 August 2013

### Keywords:

Chromoblastomycosis

*Rhinocladiella aquaspersa*

Itraconazole

## ABSTRACT

A case of chromoblastomycosis of the hand caused by *Rhinocladiella aquaspersa* is described. The case was acquired locally in tropical Venezuela and was successfully treated with oral itraconazole.

© 2013 The Authors. Published by Elsevier B.V. on behalf of International Society for Human and Animal Mycology All rights reserved.

## 1. Introduction

Chromoblastomycosis is a chronic granulomatous fungal infection that causes hyperproliferation of cutaneous and subcutaneous tissues and is histologically characterized by the presence of muriform cells. Infection originates after the etiologic agent gains entrance via percutaneous trauma [1]. Main agents responsible for its etiology are *Fonsecaea pedrosoi*, *Fonsecaea monophora*, *Cladophialophora carrionii*, *Phialophora verrucosa*, and *Rhinocladiella aquaspersa*. The disease is found in tropical and subtropical areas [2–4], with the vicarious agents [5] of *Fonsecaea* and *Phialophora* occurring under hot and humid conditions [6], and *Cladophialophora* being restricted to arid climates [7–10]. *R. aquaspersa* is an uncommon cause of chromoblastomycosis, with most cases having been reported from the American continent [11–14]. The present paper presents a further case from Venezuela and summarizes the climatic conditions of the areas where *R. aquaspersa* is endemic.

☆This is an open-access article distributed under the terms of the Creative Commons Attribution-NonCommercial-No Derivative Works License, which permits non-commercial use, distribution, and reproduction in any medium, provided the original author and source are credited.

\* Corresponding author at: CBS-KNAW Fungal Biodiversity Centre, Utrecht, The Netherlands. Tel.: +31 30 2122663.

E-mail address: [de.hoog@cbs.knaw.nl](mailto:de.hoog@cbs.knaw.nl) (G.S. de Hoog).

## 2. Case report

A 63-year-old male construction worker, native and resident of a rural area in Siquisique (Caserío La Unión), Lara State, Venezuela, presented with an asymptomatic, localized lesion affecting the dorsal surface of the left hand, involving the knuckles and proximal interphalangeal joints of the third and fourth fingers. The dermatosis produced retraction of the fifth finger. Examination of the skin disclosed a scaly, crusted, dull-red plaque, friable with hemorrhagic dots. The lesion was almost flat and eroded. According to the patient, the lesion had developed over an 18-month period and trauma or inoculation was not recalled. There were no lymphatic commitments. He has never been outside Siquisique city. The patient denied other problems but was in poor health and nutritional conditions. To recover the etiologic agent, the area was soaked with alcohol and scrapings from the lesions were collected into a Petri dish using a sterile scalpel blade. Direct KOH examination of the crusts of the lesions revealed numerous thick-walled, globose or ovoidal, dark-brown muriform cells approximately 6–8 µm in diameter, either singly or arranged in groups.

Microscopic examination of a biopsy specimen from the lesion stained with periodic acid Schiff showed pseudoepitheliomatous hyperplasia and a mixed cell granulomatous infiltrate consisted of lymphocytes, histiocytes, giant cells, and neutrophils. Muriform cells were observed in the granulomatous tissue. These results



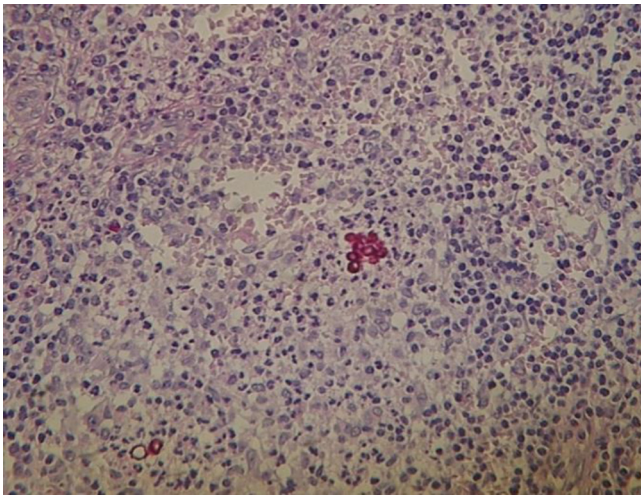

**Fig. 1.** Histopathology examination showing cluster of muriform cells stained with periodic acid Schiff.

confirmed the clinical diagnosis of chromoblastomycosis (Fig. 1). There were no budding cells, hyphal elements, swollen cells, pseudohyphal elements, or moniliform hyphae.

Cultures of skin scrapings were performed on Sabouraud's glucose agar (SGA) with chloramphenicol (0.5 mg/ml). After incubation at 30 °C a slow-growing dark mold was recovered. Microscopically scarce conidia were observed which did not allow identification of the fungus. The isolate was submitted to the Departamento de Microbiología, Facultad de Medicina, Universidad Autónoma de Nuevo León, Monterrey, Mexico, for morphological and molecular identification. The patient was treated with oral itraconazole (100 mg/day). The lesions improved after 2 months, with significant healing, desquamations having disappeared, and culture became negative. No side effects were noted by the patient during the course of treatment. Unfortunately, the patient could not be contacted for further follow-up.

### 2.1. Mycology

The mold was subcultured on SGA and on potato dextrose agar (PDA) on culture plates (20 mm diam.) incubated at 30 °C. After 2 weeks velvety colonies developed which were dark olive with an olivaceous black reverses. Slide cultures were performed on PDA blocks. After 2 weeks slides were stained with lactophenol cotton blue and evaluated in a Nikon Eclipse 50i microscope fitted with a Nikon digital sight DS-2Mv camera. Microscopically brown, septate hyphae were observed. Conidiophores were erect, 70–90 µm long, unbranched, thick-walled and darkly pigmented, bearing conidia at their distal portions. Scars were noticed on the conidiophores at the sites where conidia had been implanted. Conidia were single-celled, smooth, ellipsoidal to clavate, 4.0–6.6 µm long, light brown. The mold was tentatively identified by morphology as a *Rhinocladiella* species.

Carbohydrate assimilation was tested using API 20C AUX galleries (bioMérieux, Mexico) [15]. Hydrolysis of urea was tested using Christensen's urea agar. Inoculated tubes were incubated at 30 °C for 10 days. Cycloheximide tolerance was investigated on commercial Mycosel agar. Plates were incubated at 30 °C for 10 days. Proteolytic activity was evaluated in gelatin agar slants after 20 days at 30 °C [16]. Thermotolerance was explored with strains incubated on PDA and Mycosel agar for 2 weeks at 30, 37, and 40 °C [17]. Salt tolerance was investigated in 2% malt extract agar with 5%, 10%, 17%, and 20% sodium chloride [18]. Plates were incubated at 30 °C for 20 days.

The isolate assimilated D-glucose, glycerol, 2-k-D-gluconate, L-arabinose, D-xylose, adonitol, D-galactose, inositol, D-sorbitol, methyl-D-glucopyranoside, N-acetyl-glucosamine, D-cellobiose, D-maltose, D-saccharose, D-trehalose, D-melezitose, D-raffinose. In contrast, D-lactose and xylitol were not assimilated. Urea hydrolysis was positive, growth on Mycosel agar was not inhibited by cycloheximide, and liquefaction of gelatin was absent. The isolate grew at 30 °C, had limited growth at 37 °C, and failed to grow at 40 °C. Growth in malt extract agar with all sodium chloride concentrations tested was negative.

For molecular identification, approximately 1 cm<sup>2</sup> mycelium from 2-week-old cultures was transferred to 2 ml Eppendorf tubes containing 200 µl of enzymatic lyses buffer [20 mM Tris-HCl (pH 8), 2 mM EDTA, 1.2% Triton X-100, 20 mg/ml lysozyme], which were then incubated at 37 °C for 2 h with agitation. Afterwards, 390 µl TE 1 × with 1% SDS and 4 µl (10 mg/ml) proteinase K were added and cells were incubated for 1 h at 55 °C. After, 100 µl 5 M NaCl and 80 µl of 10% CTAB/4.1% NaCl were added and the mixture was vortexed and incubated for 10 min at 65 °C. DNA was extracted twice with 1 vol of phenol–chloroform–isoamyl alcohol (25:24:1), precipitated with absolute ethanol, washed with 70% ethanol, air dried, and resuspended in 200 µl of Tris-EDTA buffer [19]. Ribosomal DNA ITS domains were amplified using primers ITS-4 (5'-TCCTCCGCTTATTGATATGC-3') and ITS-5 (5'-GGAAGTAA AAGTCGTAACAAGG-3') [20]. Amplifications were performed in a final volume of 25 µl containing 1 × PCR buffer, 2 mM MgCl<sub>2</sub>, 0.2 mM of each dNTP, 200 nM of each primer, 1 U of AmpliTaq polymerase (Bioline, Randolph, MA, U.S.A.) and 100 ng DNA. The thermocycling conditions were: 94 °C for 4 min, followed by 30 cycles of 94 °C for 60 s, 55 °C for 90 s, and 72 °C for 90 s, with final extension at 72 °C for 5 min. The final products were electrophoresed in 1.5% agarose gel and stained with ethidium bromide. Hyper Ladder I (Bioline) was used as a molecular weight marker for size determinations. The pattern of amplified bands was photographed and analyzed with the UVP Bioimaging System, EpiChemi III Darkroom. PCR products were purified using the commercial Wizard PCR Preps DNA purification system (Promega, Madison, WI, U.S.A.). Sequencing was performed in both directions at the Instituto de Biotecnología, Universidad Nacional Autónoma de México. DNA sequence fragments were compared to NCBI GenBank sequence entries using the BLAST algorithm and to a research database on black fungi at CBS-KNAW Fungal Biodiversity Centre, Utrecht, The Netherlands. The sequence was deposited in GenBank with accession number GU177853 as species of order Chaetothyriales. Later, the isolate was identified at CBS as *R. aquaspersa*. The culture was deposited in the CBS reference collection as CBS 132913.

### 2.2. Antifungal susceptibility

Amphotericin B (AMB) (Bristol-Myers Squibb, Princeton, NJ, U.S.A.), itraconazole (ITZ) (Janssen Pharmaceutica, Beerse, Belgium), voriconazole (VRZ) (Pfizer, Inc., New York, NY, U.S.A.), posaconazole (PSZ) (Schering-Plough, Kenilworth, NJ, U.S.A.), and terbinafine (TBF) (Novartis, Mexico) were obtained in reagent-grade powder form from their respective manufacturers. Isolates were evaluated by using Clinical and Laboratory Standard Institute broth macrodilution approved standard reference method M38-A2 [21]. After adequate sporulation occurred on PDA, the mycelium was overlaid with sterile distilled water, and suspensions were made by softly scraping the colonies with wooden applicators. Heavy fragments were allowed to settle, and the upper, homogeneous supernatant was transferred to sterile tubes. Inocula suspension of 10<sup>6</sup> CFU/ml were prepared by hemacytometer counts and then diluted in RPMI 1640 medium with glutamine and morpholinopropanesulphonic acid buffer at a concentration of 0.165 M (Angus, Niagara Falls, NY, U.S.A.) to obtain a final organism

**Table 1**  
Published cases of *Rhinocladia aquaspersa*.

Case	Strain	Patient, age	Site, duration	Geography	Therapy	Reference
1	CBS 313.73	No data		Mexico		[24]
2	CBS 122635	Male 56	Hand, 15 yr	Alpuyeca, Morelos, Mexico, 1000 m alt, arid	Terbinafin 6 mo (500 mg/d), cured	[14]
3	FMR 7699	Female 62	Foot, cactus puncture, 20 yr	Solanea, Paraiba, Brazil, 600 m alt, tropical dry	Electrocauterization, itraconazole (200 mg/d), cured	[14]
4		Male 60	Ear, 5 yr	Medellin, Colombia, 1400 m alt, temperate dry	Itraconazole 7 mo (200 mg/d), cured	[11]
5		Female 52	Abdomen	South Korea	Itraconazole 4 mo (200 mg/d), surgery; cured	[25]
6		Male 52	Arm, leg, forehead, 2 y, insect bite	Maranhão, Brazil, 300 m alt, tropical	Ketoconazole; failure	[13]
7		Male 5	Upper limb, 2 yr	Santa Cruz de Bucaral, Falcon state, Venezuela, 800 m, arid	Itraconazole; failure	[12]
8		No data		Minas Gerais, Brazil, 300 m alt, tropical		[26]
9		No data		Costa Rica, tropical		[12]
10	CBS 132913	Male 63	Hand, 18 mo	Siquisique, Lara State, Venezuela, 600 m alt, tropical	Itraconazole 2 mo (100 mg/day); cured	Present case

concentration of  $0.4-5 \times 10^4$  CFU/ml. The inoculum size for all tests was verified by plating 10  $\mu$ l onto PDA, incubating the plates at 35 °C, and counting the number of colonies. Serial dilution of the drugs was made following the CLSI guidelines in order to obtain final concentrations of the drugs ranging from 0.015 to 8 mg/L for all antifungal compounds. *Candida krusei* ATCC 6258 and *Paecilomyces variotii* ATCC MYA3630 were used for quality control.

Results of susceptibility testing were: AMB=2  $\mu$ g/ml, TBF=0.06  $\mu$ g/ml, ITZ=0.125  $\mu$ g/ml, VRZ=1  $\mu$ g/ml, and PSZ=0.25  $\mu$ g/ml, respectively.

### 3. Discussion

*R. aquaspersa* is a rare agent of human chromoblastomycosis. An overview of clinical cases is presented in Table 1; several reports provided only very scant information. The majority of historical cases have not been verified by sequence data, but the morphology of *R. aquaspersa* is unmistakable. Most cases report the presence of muriform cells in tissue, but in Case 3 these were absent. The clinical appearance of the disease is highly diverse [23]. The main agents of the disease are classified in *Cladophialophora* and *Fonsecaea* and are restricted to arid and tropical climates, respectively [5,9], but environmental data of cases of *R. aquaspersa* do not show any consistency (Table 1). Caserio La Unión of the present case is located in the northernmost part of the state, between 600 and 700 m above mean sea level. This area presents temperatures between 23 and 28 °C, its annual precipitation varies between 950 and 1400 mm, and its annual evaporation rates range from 1400 to 2400 mm. The predominance of semi-deciduous vegetation is associated to the aforementioned climatic conditions. The global distribution of *R. aquaspersa* is (sub)tropical. The species has thus far not been recovered from the environment, but Badali et al. [14] mentioned a case acquired by from a cactus thorn suggesting a natural habitat on living or dead plants. Marques et al. [13] reported a case secondary to an insect bite.

The species is susceptible to commonly used azoles, and in our case treatment of the infection with itraconazole led to healing within two months.

### Conflict of interest statement

We declare that we have no conflict of interest.

### Acknowledgments

Please acknowledge anyone who contributed towards the study by making substantial contributions to conception, design, acquisition of data, or analysis and interpretation of data, or who was involved in drafting the manuscript or revising it critically for important intellectual content, but who does not meet the criteria for authorship.

### References

- [1] Rubin HA, Bruce S, Rosen T, McBride ME. Evidence for percutaneous inoculation as the mode of transmission for chromoblastomycosis. *Journal of the American Academy of Dermatology* 1991;25:951–4.
- [2] Esterre P, Andriantsimahavandy A, Ramarcel ER, Pecarrere JL. Forty years of chromoblastomycosis in Madagascar: a review. *American Journal of Tropical Medicine and Hygiene* 1996;55:45–7.
- [3] Silva JP, de Souza W, Rozental S. Chromoblastomycosis: a retrospective study of 325 cases on amazonic region (Brazil). *Mycopathologia* 1998;143:171–5.
- [4] Bonifaz A, Carrasco-Gerard E, Saul A. Chromoblastomycosis: clinical and mycologic experience of 51 cases. *Mycoses* 2001;44:1–7.
- [5] Najafzadeh MJ, Sun J, Gerrits van den Ende AHG, Vicente VA, Menken SBJ, de Hoog GS. Dispersal and evolution of pathogenicity in *Fonsecaea*, agent of human chromoblastomycosis. *Emerging Infectious Diseases* 2010;17:464–9.
- [6] Badali H, Fernández González M, Mousavi B, Illnait-Zaragozi MT, González Rodríguez JC, de Hoog GS, et al. Chromoblastomycosis due to *Fonsecaea pedrosoi* and *F. monophora* in Cuba. *Mycopathologia* 2013;175:439–44.
- [7] Yegres F, Richard-Yegres N. *Cladophialophora carrionii*: aportes al conocimiento de la endemia en Venezuela durante el siglo XX. *Revista de la Sociedad Venezolana de Microbiología* 2002;2:153–7.
- [8] Pérez-Blanco M, Hernández Valles R, García-Humbria L, Yegres F. Chromoblastomycosis in children and adolescents in the endemic area of the Falcón State, Venezuela. *Medical Mycology* 2006;44:467–71.
- [9] Deng S, Gerrits van den Ende AHG, Yang L, Badali H, Najafzadeh MJ, Li RY, et al. Global distribution pattern of *Cladophialophora carrionii*, agent of human chromoblastomycosis. *Emerging Infectious Diseases*, submitted for publication.
- [10] González GM, Carolina RO, Bocanegra-García V, González JC, Garza-González E. Molecular diversity of *Cladophialophora carrionii* in patients with chromoblastomycosis in Venezuela. *Medical Mycology* 2012;51:170–7.
- [11] Arango M, Jaramillo C, Cortés A, Restrepo A. Auricular chromoblastomycosis caused by *Rhinocladia aquaspersa*. *Medical Mycology* 1998;36:43–5.
- [12] Pérez-Blanco M, Fernández-Zeppenfeldt G, Hernández R, Yegres F, Borelli D. Chromomycosis by *Rhinocladia aquaspersa*: the first case in Venezuela. *Revista iberoamericana de Micología: Órgano de la Asociación Española de Especialistas en Micología* 1998;15:51–4.
- [13] Marques SG, Pedrozo Silva CM, Resende MA, Andreato LS, Costa JML. Chromoblastomycosis caused by *Rhinocladia aquaspersa*. *Medical Mycology* 2004;42:261–5.
- [14] Badali H, Bonifaz A, Barrón-Tapia T, Vázquez-González D, Estrada-Aguilar L, Cavalcante Oliveira NM, et al. *Rhinocladia aquaspersa*, proven agent of verrucous skin infection and a novel type of chromoblastomycosis. *Medical Mycology* 2010;48:696–703.

- [15] Espinel-Ingroff A, McGinnis MR, Pincus DH, Goldson PR, Kerkering TM. Evaluation of the API 20C yeast identification system for the differentiation of some dematiaceous fungi. *Journal of Clinical Microbiology* 1989;27:2565–9.
- [16] Espinel-Ingroff A, Goldson PR, McGinnis MR, Kerkering TM. Evaluation of proteolytic activity to differentiate some dematiaceous fungi. *Journal of Clinical Microbiology* 1988;26:301–7.
- [17] de Hoog GS, Attili-Angelis D, Vicente VA, Gerrits van den Ende AHG, Queiroz-Telles F. Molecular ecology and pathogenic potential of *Fonsecaea* species. *Medical Mycology* 2004;42:405–16.
- [18] Zalar P, de Hoog GS, Schroers HJ, Crous PW, Groenewald JZ, Gunde Cimerman N. Phylogeny and ecology of the ubiquitous saprobe *Cladosporium sphaerospermum*, with description of seven new species from hypersaline environments. *Studies in Mycology* 2007;58:157–83.
- [19] Ausubel FM. Preparation of genomic DNA from bacteria. In: Ausubel FM, Brent R, Kingston RE, More DD, Seidman JG, Smith JA, Struhl K, editors. *Short protocols in molecular biology*. 4th ed.. New York, NY: John Wiley and Sons Inc.; 1999.
- [20] White TJ, Bruns T, Lee S, Taylor J. Amplification and direct sequencing of fungal ribosomal RNA genes for phylogenies. In: Innis MA, Gelfand DH, Sninsky JJ, White TJ, editors. *PCR protocols: a guide to methods and applications*. San Diego, CA, USA: Academic Press; 1990. p. 315–22.
- [21] Clinical and Laboratory Standards Institute. Reference method for broth dilution antifungal susceptibility testing of conidium-forming filamentous fungi. Approved standard, 2nd ed. NCCLS document M38-A2. Wayne, PA: Clinical and Laboratory Standards Institute; 2008.
- [22] Queiroz-Telles F, Wagner de Santos D. Challenges in the therapy of chromoblastomycosis. *Mycopathologia* 2013;175:477–88.
- [23] Borelli D. *Acrotheca aquaspersa* nova species agente de cromomicosis. *Acta Científica Venezolana* 1972;23:193–6.
- [24] Jun JB, Park JY, Kim DW, Suh SB. Chromoblastomycosis caused by *Rhinocladiella aquaspersa*. *Korean Journal of Medical Mycology* 2004;9:117–22.
- [25] Silva Lacaz C. da. *Micologia Médica*. São Paulo: Sarvier; 1984.