



This document is a postprint version of an article published in Journal of Veterinary Diagnostic Investigation after peer review. To access the final edited and published work see <https://doi.org/10.1177/1040638719894553>.

Information for Users of the Institutional Repository

Users who receive access to an article through a repository are reminded that the article is protected by copyright. Users may download and save a local copy of an article accessed in an institutional repository for the user's personal reference. For permission to reuse an article, please follow our [Process for Requesting Permission](#)

Document downloaded from:



Cutaneous apocrine cystomatosis in three slaughter-aged pigs

Carlos López-Figueroa, Mariano Domingo, Bernat Martí, Enric Vidal, Joaquim Segalés¹

Servei de Diagnòstic de Patologia Veterinària (SDPV), Departament de Sanitat i d'Anatomia Animals (López, Domingo, Martí, Segalés), and Centre de Recerca en Sanitat Animal (CReSA, IRTA-UAB), Universitat Autònoma de Barcelona (López, Domingo, Vidal, Segalés), Barcelona, Spain.

¹Corresponding author: Joaquim Segalés, Servei de Diagnòstic de Patologia Veterinària (SDPV), Departament de Sanitat i d'Anatomia Animals, Universitat Autònoma de Barcelona, 08193 Bellaterra, Barcelona, Spain. joaquim.segales@uab.cat

Running head: Cutaneous apocrine cystomatosis in three pigs

Abstract. Apocrine cystomatosis is a rare condition characterized by clusters of cystically dilated sweat glands or other specialized apocrine glands. Cystic dilation of cutaneous sweat glands is an unusual condition that has been described in humans, dogs, and cats, but not in pigs, to our knowledge. We describe herein linear, brown, colloid-filled cavities <1 cm diameter within the subcutaneous fat of the entire dorsal region of carcasses of three 6-mo-old pigs. These incidental findings were detected during meat inspection in 3 different slaughterhouses in Catalonia, Spain. Histopathology revealed multiple cystic cavities lined by flattened glandular epithelium, filled with proteinaceous material, and corresponding to cystic hyperplasia of sweat glands.

Key words: apocrine cystomatosis; swine.

Skin diseases in pigs, which are relatively common, may manifest only in the skin or may be signs of a generalized infection.^{2,12} Skin diseases in a swineherd can result in economic losses through decreased feed efficiency and growth rate, and increased mortality. Additionally, because the skin of pig carcasses has economic value, lesions in this organ can be a cause of partial carcass condemnation.⁵ However, this economic impact is far less important than complete carcass condemnation that occurs because of respiratory, digestive, or reproductive diseases.

The origin of skin diseases can be divided into congenital, infectious, nutritional, environmental, neoplastic, and miscellaneous disorders.² Additionally, there are skin diseases with unknown causes.^{2,12}

Hyperplastic lesions are unusual in pig skin, and grossly they may appear to be neoplasms. However, neoplasms are infrequent in swine given that most pigs are slaughtered before reaching maturity, when tumors most often develop.⁴ The most commonly reported swine tumors affect young pigs, and include lymphosarcoma, nephroblastoma, and melanoma.^{3,4} Porcine neoplasms and hyperplastic lesions do not frequently cause clinical signs and are typically diagnosed as incidental lesions in diagnostic specimens or in carcasses at slaughter.^{6,8}

Apocrine cystomatosis, also known as cystic hyperplasia of apocrine sweat glands, is a rare non-neoplastic condition characterized by clusters of cystically dilated sweat glands.⁷ This condition has been described in humans, dogs, and less frequently, in cats, but not in pigs or any other livestock, to our knowledge.

We describe herein generalized apocrine cystomatosis in three 6-mo-old pigs, which were unrelated (from different farms), slaughtered during the period 2018–2019 in 3 different inspected abattoirs in Catalonia, Spain. Veterinary inspectors reported no antemortem alterations

in any of the 3 cases. During postmortem inspection, linear, brown, colloid-filled punctate and non-prominent nodules or vesicles <1 cm diameter were noticed within the subcutaneous fat of the entire dorsal region in all 3 animals (Figs. 1, 2). The carcasses were rejected, and no internal organs were inspected. A sample of the skin of each animal was collected, refrigerated, and submitted to the Slaughterhouse Support Network (Servei de Suport a Escorxadors [SESC])¹⁰ for diagnosis. After fixation in 10% neutral-buffered formalin, tissues were processed routinely and stained with hematoxylin and eosin. Immunohistochemical staining with antibodies against Ki67, a marker for cell proliferation, was performed.

The skin samples evaluated from the 3 animals had the same histologic alteration, namely clusters of distended apocrine glands forming tortuous cystic cavities and, occasionally, tubular structures of variable size within the subcutaneous fat. Adipocytes of the adjacent parenchyma were atrophic and compressed, and the dilated glands were surrounded by a thin rim of fibrous connective tissue (Fig. 3). Some cysts lost their fluid content during the processing of samples, but most contained dense eosinophilic colloid within their lumina (Fig. 3) admixed with occasional sloughed epithelial cells. Generally, the cysts were lined by a single layer of flattened epithelial cells without evidence of mitosis, multiple layers of epithelium, or tubulopapillary projections. A layer of flat myoepithelial cells surrounded the epithelium (Fig. 4). The adjacent dermis was free of inflammatory infiltrates. The epidermis could not be evaluated as a result of the coagulation artifacts caused by the scalding of the carcasses. Ki67 immunohistochemistry revealed a few glands with occasional cells of the apocrine epithelium labeling positive (1–6 per dilated gland; Fig. 5).

To our knowledge, apocrine cystomatosis has not been reported previously in pigs or any other livestock species. The location of these hyperplastic glands is different in dogs and cats. In

dogs, the cysts can be solitary (referred to as apocrine cysts) or numerous and are mainly distributed over the head and neck.^{7,11} In cats, cystomatosis of the ceruminous glands is the most common presentation. The cysts develop from the ceruminous glands of the lining of the concave pinna and can involve the external auditory canal opening, and occasionally the auditory canal.⁷

There is a lack of agreement about the etiology and nature of apocrine cystomatosis in veterinary medicine.¹¹ Many hypotheses have been suggested. It was initially proposed that cyst formation might be attributed to the occlusion of excretory ducts. Later, it was suggested that apocrine cysts are the result of episodes of glandular hyperplasia followed by an involution phase and the inability to reabsorb the content of dilated glands.¹² More recently, single or multiple apocrine cysts have been described either as benign sweat gland tumors, or simply as an idiopathic, non-neoplastic, senile degenerative change or, in some cases, a congenital condition.¹¹ In our cases, an age-related cause is not considered likely given that the pigs were slaughtered before reaching maturity. A congenital origin cannot be ruled out, but cannot be confirmed, given that the condition was not clinically observable. However, the absence of normal apocrine glands in the sections evaluated; lack of evident dilation or obstruction of glandular ducts; and/or inflammation or other alterations in the surrounding subcutaneous tissue, may be elements pointing toward a congenital origin.

The differential diagnosis of apocrine gland hyperplasia, of both sweat and special apocrine glands (mammary or ceruminous gland), must include adenomas. A diagnosis of adenoma requires histologic identification of cellular proliferation characterized by multiple layers of lining cells and acinar or papillary aggregates of cells projecting into cyst lumens.^{9,11} The proliferative activity of the epithelial cells can be further characterized by assessing the

expression of Ki67 protein.¹ In our cases, Ki67 immunohistochemistry indicated a lack of cell proliferation, given that very few cells were labeled within affected glands. The expression of epidermal growth factor receptor (EGFr) in the apocrine epithelium, as well as the intracystic cation content (Na⁺/K⁺ ratio) and pH, have been shown to be helpful in determining malignancy in studies regarding human apocrine breast cysts.¹¹

Authors' note

One of the cases of this study is included in the website of the Slaughterhouse Support Network (Servei de Suport a Escorxadors [SESC], which can be accessed at <http://www.cresa.cat/blogs/sesc/cistomatosi-apocrina-en-una-canal-de-porc/?lang=en>.

Acknowledgments

We thank Blanca Pérez and Ghizlane El Korchi (Servei de Diagnòstic de Patologia Veterinària, Veterinary School of Universitat Autònoma de Barcelona, Spain) for their technical support.

Declaration of conflicting interests

The authors declared no potential conflicts of interest with respect to the research, authorship, and/or publication of this article.

Funding

The authors received no financial support for the research, authorship, and/or publication of this article.

References

1. Cantaloube B, et al. Multiple eyelid apocrine hidrocystomas in two Persian cats. *Vet Ophthalmol* 2004;7:121–125.
2. Cameron R. Integumentary system: skin, hoof and claw. In: Zimmerman J, et al., eds. *Diseases of Swine*. 10th ed. West Sussex, UK: Wiley-Blackwell, 2012:251–269.

3. Doria-Torra G, et al. Liposarcoma in animals: literature review and case report in a domestic pig (*Sus scrofa*). J Vet Diagn Invest 2015;27:196–202.
4. Drolet R. Urinary system. In: Zimmerman J, et al., eds. Diseases of Swine. 10th ed. West Sussex, UK: Wiley-Blackwell, 2012:363–379.
5. European Commission. Commission implementing regulation (EU) 2019/627 of 15 March 2019 laying down uniform practical arrangements for the performance of official controls on products of animal origin intended for human consumption in accordance with Regulation (EU) 2017/625 of the European Parliament and of the Council and amending Commission Regulation (EC) No 2074/2005 as regards official controls. Off J Eur Commun 2019;L131:78.
6. Fisher LF, Olander HJ. Spontaneous neoplasms in pigs—a study of 31 cases. J Comp Pathol 1978;88:505–517.
7. Gross T, et al. Sweat gland tumors. In: Gross T, et al., eds. Skin Diseases of the Dog and Cat: Clinical and Histopathologic Diagnosis. 2nd ed. Oxford, UK: Wiley-Blackwell, 2005:666–674.
8. Loynachan AT. Cardiovascular and hematopoietic systems. In: Zimmerman J, et al., eds. Diseases of Swine. 10th ed. West Sussex, UK: Wiley-Blackwell, 2012:189–198.
9. Page DL, et al. Papillary apocrine change of the breast: associations with atypical hyperplasia and risk of breast cancer. Cancer Epidemiol Biomarkers Prev 1996;5:29–32.
10. Vidal E, et al. Six-year follow-up of slaughterhouse surveillance (2008–2013): the Catalan Slaughterhouse Support Network (SESC). Vet Pathol 2016;53:532–544.
11. Vilafranca M, et al. Generalized apocrine cystomatosis in an Old English Sheepdog. Vet Dermatol 1994;5:83–87.

12. Von Altrock A, Hölting D. Hautkrankheiten des Schweines [Skin diseases of swine]. Tierarztl
Prax Ausg G Grosstiere Nutztiere 2013;41:396–406. German.

For Peer Review

Figures 1–5. Apocrine cystomatosis in a 6-mo-old domestic pig. **Figure 1.** Numerous, brown, colloid-filled cavities <1 cm diameter located within the subcutaneous fat. **Figure 2.** Same skin sample as Fig. 1 at higher magnification with the same macroscopic alteration. **Figure 3.** Clusters of distended apocrine glands forming variably sized cystic cavities and tubules with stasis of proteinaceous material (asterisk). Note the surrounding compressed adipose tissue (arrow) and the presence of mature connective tissue surrounding the distended glands (arrowhead). **Figure 4.** Higher magnification of apocrine glands showing a single layer of flattened and compressed epithelium lining the distended cysts (arrow). Inset: higher magnification of Fig. 4 showing flattened myoepithelial cells (arrowhead) surrounding the epithelium. **Figure 5.** Ki-67 immunostaining of dilated glands with variable numbers (1–6) of positive cells (arrowheads), indicating a very low proliferation rate.



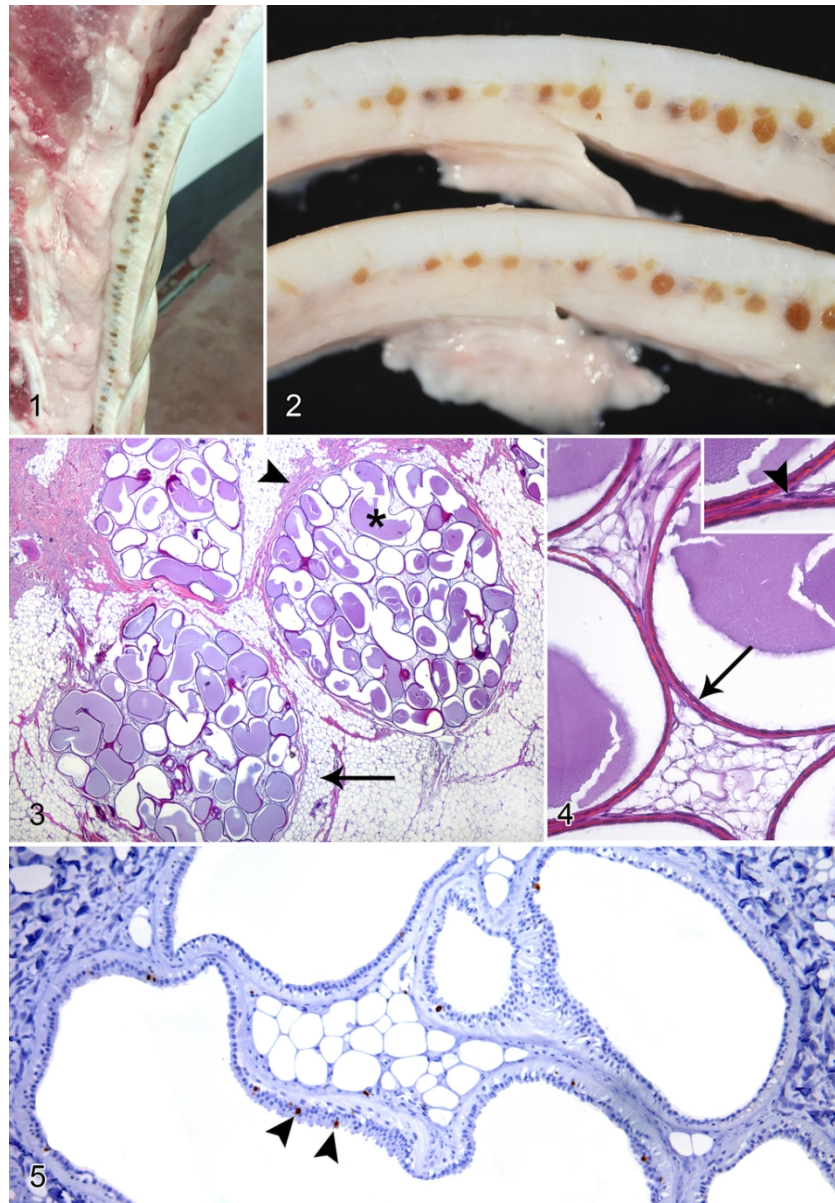

Figures 1–5. Apocrine cystomatosis in a 6-mo-old domestic pig. **Figure 1.** Numerous, brown, colloid-filled cavities <1 cm diameter located within the subcutaneous fat. **Figure 2.** Same skin sample as Fig. 1 at higher magnification with the same macroscopic alteration. **Figure 3.** Clusters of distended apocrine glands forming variably sized cystic cavities and tubules with stasis of proteinaceous material (asterisk). Note the surrounding compressed adipose tissue (arrow) and the presence of mature connective tissue surrounding the distended glands (arrowhead). **Figure 4.** Higher magnification of apocrine glands showing a single layer of flattened and compressed epithelium lining the distended cysts (arrow). Inset: higher magnification of Fig. 4 showing flattened myoepithelial cells (arrowhead) surrounding the epithelium. **Figure 5.** Ki-67 immunostaining of dilated glands with variable numbers (1–6) of positive cells (arrowheads), indicating a very low proliferation rate.

172x248mm (150 x 150 DPI)