

Acta Med. Okayama, 2014  
Vol. 68, No. 6, pp. 363-368

Copyright©2014 by Okayama University Medical School.

Acta Medica  
Okayama

<http://escholarship.lib.okayama-u.ac.jp/amo/>

## Case Report

# Severe Case of Peripheral Leukocytosis Initially Diagnosed as Myelodysplastic Syndrome/Myeloproliferative Neoplasm, Unclassifiable, but Possibly Prefibrotic Primary Myelofibrosis

Seisuke Ota<sup>a\*</sup>, Yasushi Hiramatsu<sup>b</sup>, Eisei Kondo<sup>c</sup>, Akinori Kasahara<sup>a</sup>,  
Saimon Takada<sup>a</sup>, Sachio Umena<sup>a</sup>, Toshio Noguchi<sup>a</sup>, Mitsune Tanimoto<sup>c</sup>, and Tadashi Matsumura<sup>a</sup>

<sup>a</sup>Department of Internal Medicine, Himeji St. Mary's Hospital, Himeji, Hyogo 670-0801, Japan,

<sup>b</sup>Department of Hematologic Internal Medicine, Himeji Red Cross Hospital, Himeji, Hyogo 670-8540, Japan,

and <sup>c</sup>Department of Hematology and Oncology, Okayama University Hospital, Okayama 700-8558, Japan

Leukocytosis is occasionally seen in patients with presumptive but undiagnosed myeloproliferative disorders (MPD). A 74-year-old woman was admitted to our hospital for tarry stools, anemia, and marked peripheral leukocytosis of  $1.4 \times 10^5/\mu\text{L}$ . Gastroenteroscopy revealed an acute gastric and duodenal mucosal lesion that was treated successfully via endoscopic hemoclippping. Bone marrow aspiration revealed marked megakaryocyte proliferation with atypia of naked nuclei and marrow hypercellularity (90% cellularity). A fluorescence *in situ* hybridization test could not detect the BCR-ABL fusion gene. Bone marrow aspiration later revealed further abnormalities of megakaryocytes. The patient died from cerebral bleeding. The present case fulfilled 2 of the 3 major criteria of primary myelofibrosis according to the World Health Organization 2008 classification: namely, megakaryocytic hyperplasia with hypercellular marrow and granulocytic hyperplasia. However, the megakaryocytic abnormality was not strictly compatible with the criteria. Instead, we considered prefibrotic primary myelofibrosis as a possibility, although myelodysplastic syndrome/myeloproliferative neoplasm, unclassifiable (MDS/MPN-U) was technically the correct diagnosis. The present case shows that MPN diagnosis remains difficult and suggests that other cases of peripheral leukocytosis with diagnosed MDS/MPN-U might include similar findings.

**Key words:** prefibrotic primary myelofibrosis, leukocytosis, anemia, acute gastric mucosal lesion, multiple cerebral hemorrhages

Leukocytosis in excess of 50,000 cells/ $\mu\text{L}$  can be caused by acute leukemia, chronic myeloproliferative neoplasms (MPN) including chronic myeloid leukemia (CML), essential thrombocythemia (ET), primary myelofibrosis (PMF), or polycythemia vera

(PV) [1-4]. Other causes of leukocytosis include leukemoid reactions consequent to tuberculosis and other severe infections, adverse drug effects or, on rare occasion, granulocyte colony-stimulating factor (G-CSF)-producing tumors [5].

MPN diagnosis [6-10] occasionally proves to be

Received April 25, 2014; accepted July 17, 2014.

\*Corresponding author. Phone: +81-86-482-1121; Fax: +81-86-482-3883

E-mail: [seisukeota@yahoo.co.jp](mailto:seisukeota@yahoo.co.jp) (S. Ota)

Conflict of Interest Disclosures: No potential conflict of interest relevant to this article was reported.

difficult and has remained a matter of debate since William Dameshek first classified PV, ET, and PMF as pathogenetically related myeloproliferative disorders (MPD) in 1951 [11]. Leukocytosis is occasionally observed in patients with presumptive but undiagnosed MPN [12].

We report herein a case of a patient admitted with severe peripheral leukocytosis ( $140,000 \text{ cells}/\mu\text{L}$ ); this case appeared to fulfill the criteria of prefibrotic PMF and could have been considered PMF, although myelodysplastic syndrome/myeloproliferative neoplasm, unclassifiable (MDS/MPN-U) was technically the correct diagnosis.

### Case Presentation

A 74-year-old woman was referred to the office of a physician of internal medicine because of tarry stools in December, 2009. Complete blood count (CBC) revealed anemia and a markedly elevated white blood cell (WBC) count of  $1.4 \times 10^5/\mu\text{L}$ . The patient was referred to us for consultation and was admitted the following day to Himeji St. Mary hospital. Since October 2009, she had been using a Chinese medical agent synthesized primarily from aged garlic extract to improve her health, but stopped taking this supplement three days prior to her admission. She also had a history of hypertension and hyperlipidemia but no history of smoking. Her CBC results were almost normal in June, 2009, which was 6 months before her admission (WBC count,  $8,900/\mu\text{L}$ ; red blood cell [RBC] count,  $4.24 \times 10^6/\mu\text{L}$ ; hemoglobin [Hb] level,  $11.0 \text{ g/dL}$ ; and platelet [Plt] count,  $1.77 \times 10^5/\mu\text{L}$ ).

At admission, her WBC count was  $124,000/\mu\text{L}$ , comprising 2% promyelocytes, 5% myelocytes, 1% metamyelocytes, 83.5% polymorphonuclear neutrophils, 4% lymphocytes, 0% eosinophils, and 1.5% basophils. The following values were also recorded: RBC count,  $1.64 \times 10^6/\mu\text{L}$ ; Hb,  $4.3 \text{ g/dL}$ ; mean corpuscular volume,  $84.1 \text{ fL}$ ; mean corpuscular Hb,  $26.2 \text{ pg}$ ; mean corpuscular Hb concentration,  $31.2\%$ ; and Plt,  $1.46 \times 10^5/\mu\text{L}$ . Her serum lactate dehydrogenase (LDH) level was  $299 \text{ IU/L}$  (normal range,  $105\text{--}210 \text{ IU/L}$ ). A physical examination revealed conjunctival anemia and a non-palpable spleen; moreover, no lymphadenopathy or skin eruptions were observed. Gastroenteroscopy revealed an acute gastric mucosal lesion (AGML) and an acute duodenal

mucosal lesion (ADML; Fig. 1). The patient received a blood transfusion, and her gastric ulcer was treated successfully by endoscopic hemocclipping.

Bone marrow (BM) aspiration stained according to the May-Grunwald-Giemsa (Fig. 2A) and hematoxylin-eosin protocols (Fig. 2B) revealed a nucleated cell count of  $611 \times 10^3/\mu\text{L}$  (normal range,  $50\text{--}200 \times 10^3/\mu\text{L}$ ), a megakaryocyte count of  $712/\mu\text{L}$  (normal range,  $50\text{--}150/\mu\text{L}$ ), and a myeloid to erythroid cell ratio of 9.5 (normal range,  $1.5\text{--}3.3$ ), indicating marked myeloid cell proliferation. However, there were no findings compatible with acute leukemia (Table 1). A silver-stained BM biopsy specimen revealed no BM fibrosis (Fig. 2C). The megakaryocytes displayed

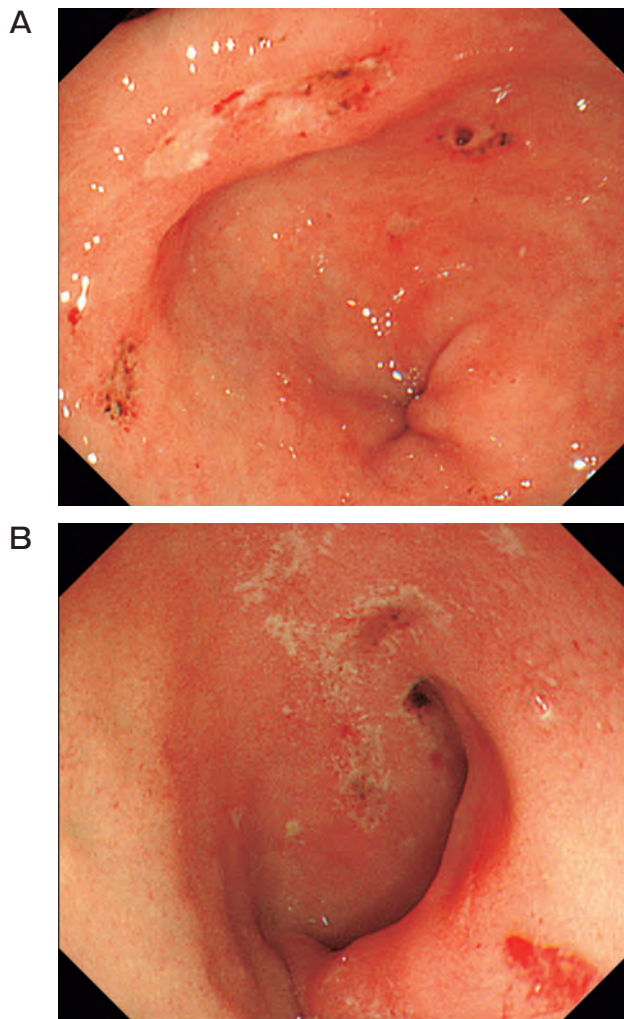

Fig. 1 Gastrointestinal scope showing an acute gastric mucosal lesion (A) and acute duodenal mucosal lesion (B).





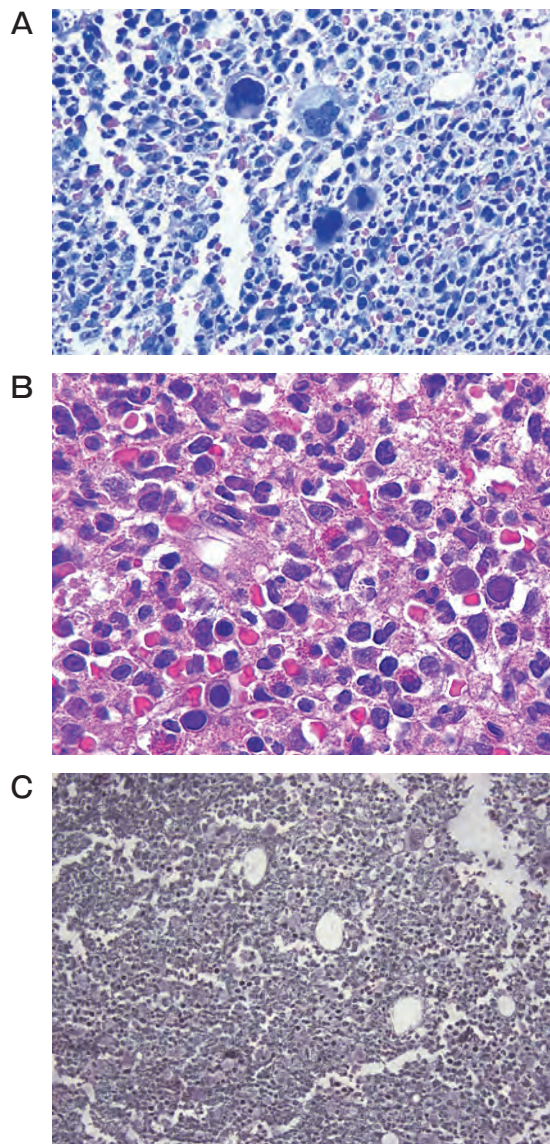

**Fig. 2** **A**, Light microscopic findings of a bone marrow (BM) smear stained by May-Grunwald-Giemsa. Low-power field; **B**, HE. Bone marrow aspiration showed marked proliferation of myeloid cells. High-power field; **C**, Silver stain of BM biopsy specimen showing no fibrosis of BM. Low-power field.

atypia (Fig. 3A and B). A BM biopsy revealed marked marrow hypercellularity (90% cellularity). No obvious fibrosis was observed. Moreover, fluorescence *in situ* hybridization (FISH) did not indicate the presence of the BCR-ABL fusion gene. In addition, an elevated neutrophil alkaline phosphatase (NAP) score of 426 was observed (normal range, 188–367). The lack of

the BCR-ABL fusion gene and the elevated NAP score were inconsistent with the chronic phase of chronic myeloid leukemia, during which the NAP score would normally decrease. A cytogenetic analysis of 20 cells revealed a normal karyotype (46, XY) in 18 cells and a 46, XX, del (20) (q1?) in 2 cells. These findings did not support a diagnosis of PV or CML, and the presence of BM megakaryocytic hyperplasia and hypercellular marrow with granulocytic hyperplasia suggested prefibrotic PMF.

The Chinese drugs that the patient had used previously were synthesized mostly from aged garlic extract. A drug-induced lymphocyte stimulation test (DLST) was conducted because we suspected that these drugs might have induced the marked leukocytosis. Following the incubation, the numbers of lymphocytes treated with and without (control) the Chinese drug were 104 and 152 counts per minute, respectively, suggesting that the drug did not stimulate lymphocyte proliferation and presumably had not caused the leukocytosis.

Following admission, the patient's WBC count remained markedly high at 30,000–60,000/ $\mu$ L. Her serum G-CSF level was 19.5 pg/mL (normal, <39 pg/mL), which excluded the possibility of a G-CSF-producing tumor. Chest and abdominal computed tomography (CT) revealed no abnormalities indicative of a severe infection, tumor, or bone metastasis. The splenic size was within the upper limit of the normal size range. The patient was discharged from the hospital on day 27 and received no specific treatment for her leukocytosis. Her final visit to our hospital was in February, 2010. On that date, the CBC revealed a WBC count of 58,000/ $\mu$ L, RBC count of  $4.15 \times 10^6$ / $\mu$ L, Hb level of 10.9 g/dL, Plt count of  $1.04 \times 10^5$ / $\mu$ L, and LDH level of 299 IU/L. The patient was followed-up at an outpatient clinic of the Himeji Red Cross hospital. The BM aspirations (Fig. 3C and E) and HE clots (Fig. 3D, F) performed in February 2010 (Fig. 3C, D) and April 2011 (Fig. 3E, F) revealed megakaryocytic atypia. A BM aspiration revealed a nucleated cell count of  $1.72 \times 10^6$ / $\mu$ L (normal range,  $50\text{--}200 \times 10^3$ / $\mu$ L), and a myeloid to erythroid cell ratio of 15.8 (normal range, 1.5–3.3) in February 2010 (Table 1). No JAK2 gene mutation was found, contrary to usual findings in PV. The MPL mutation (W515K/L) was not examined. The patient was prescribed a daily hydroxycarbamide dose

**Table 1** Marrow differential cell count

Date		2009 Dec	2010 Feb	
Group	Cell type	Fraction	Fraction	Reference range (%)
Cells of myelopoiesis	Myeloblasts	3.0%	2.4%	0.2–2.9
	Promyelocytes	7.6%	1.5%	1.5–8.4
	Myelocytes	16.8%	32.5%	1.0–9.7
	Metamyelocytes	14.4%	32.5%	3.6–14.6
	Band cells	16.8%	8.5%	10.6–24.6
	Segmented neutrophils	26.2%	28.2%	8.5–33.2
	Eosinophils	2.6%	2.7%	1.2–5.3
	Basophils	1.6%	0.0%	0–0.8
	Total	89.0%	91.9%	50.4–70.5
Cells of erythropoiesis	Proerythroblasts	0.2%	0.3%	0.2–1.3
	Basophilic erythroblasts	1.2%	0.9%	0.8–6.7
	Polychromatic erythroblasts	6.8%	3.2%	4.1–29.1
	Orthochromatic erythroblast	1.2%	1.4%	0.1–5.7
	Total	9.4%	5.8%	18.4–33.8
Other cell types	Megakaryocytes	0.4%	0.0%	0–0.1
	Plasma cells	0.2%	0.1%	0.2–1.7
	Lymphocytes	1.0%	1.9%	5.0–32.6
	Monocytes	0%	0.6%	0.7–6.0

of 500 mg because her peripheral WBC count was recorded as  $> 100,000/\mu\text{L}$  in June, 2011. The WBC count subsequently increased to  $210,000/\mu\text{L}$  in August, 2011. The patient died the following day from multiple cerebral hemorrhages; this occurred precisely 1 year and 10 months after the first admission.

## Discussion

For decades, the classification of BCR-ABL-negative MPN has remained a matter of debate. The World Health Organization (WHO) 2008 classification discriminated between ET, PMF, and PV [13–15]. Histopathology is the key component of such diagnoses and is defined by megakaryocyte proliferation atypia even in the absence of overt fibrosis; this technique also facilitates the differential diagnosis of MPN disorders and myelodysplastic syndromes [16].

In some percentage of PMF cases, fibrosis might exhibit a non-fibrotic cellular phase. This proliferation is clonal in nature [17, 18]. The present case fulfilled 2 of the 3 major criteria of PMF, specifically the presence of hypercellular marrow with

granulocytic hyperplasia; however, these findings did not meet the criteria of PV, CML, MDS, or other myeloid neoplasms and secondary causes of fibrosis were excluded. The present case exhibited abnormal megakaryocytic hyperplasia, but the findings were not strictly compatible with prefibrotic MF, which would include small- to large-sized megakaryocytes with an aberrant nuclear/cytoplasmic ratio, hyperchromatic, bulbous, or irregularly folded nuclei, dense clustering, an increased nucleo-cytoplasmic ratio, and the presence of cloudlike nuclei, hyperchromatic-dysplastic nuclei, paratrabecular megakaryocytes, or tight clusters [19, 20]. The present case fulfilled 2 of the 4 minor criteria required for diagnosis, specifically the presence of anemia and increased serum LDH. Anemia on admission might be influenced by alimentary tract bleeding; however, 3 months after admission, Hb was 10.9 g/dl, which can be considered to be anemic. Two minor criteria, namely splenomegaly and leukoerythroblastosis, were not observed. Based on these findings, we could not confirm a diagnosis of prefibrotic PMF. In addition, thrombocythemia, which is usually present in PMF, was not observed in the





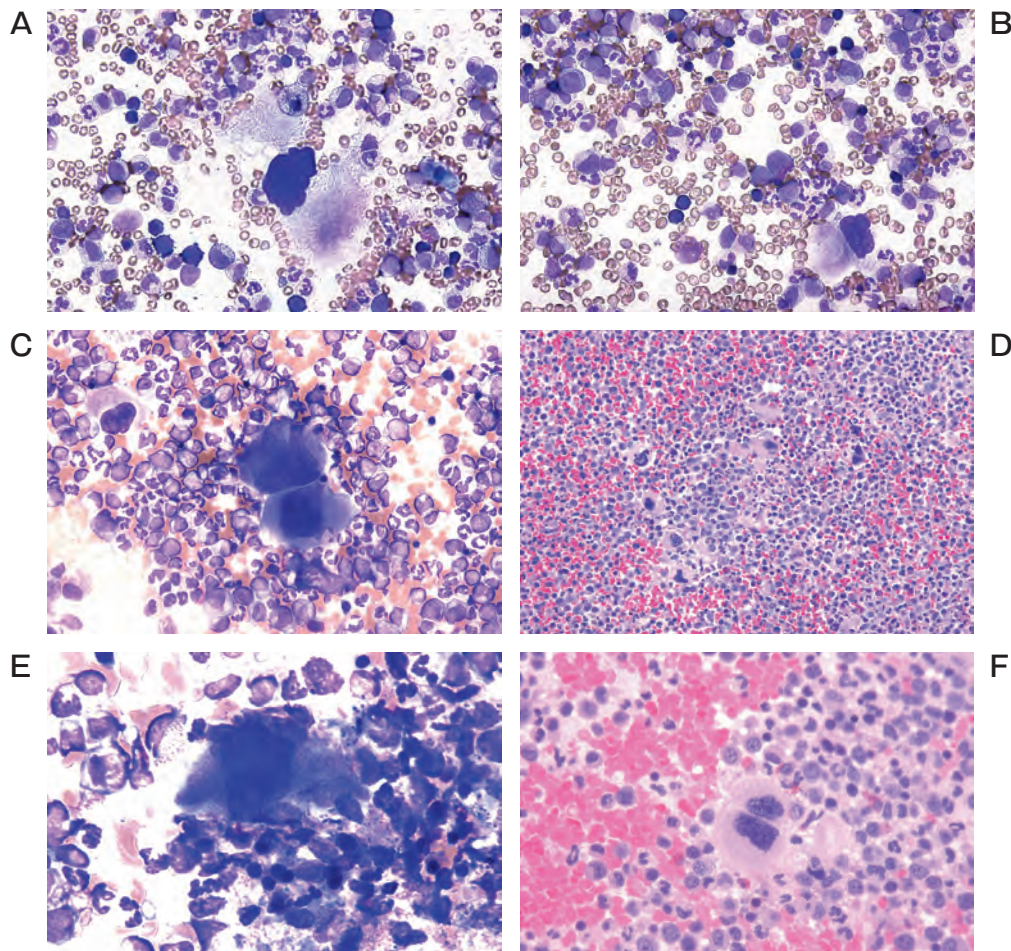

**Fig. 3** Megakaryocytes showed atypia. **A, B**, Megakaryocytes showed atypia of naked nuclei on admission in Dec 2009; **C, D**, The BM aspiration and HE clot in February 2010 showed atypia of megakaryocytes; **E, F**, The BM aspiration and HE clot in April 2011 showed atypia of megakaryocytes. **A, B, C, E, and F** are high-power fields. **D** is a low-power field.

present case. The patient was diagnosed with myelodysplastic syndrome/myeloproliferative neoplasm, unclassifiable (MDS/MPN-U) [21]; however, the case could be made for a diagnosis of prefibrotic PMF.

The AGML, ADML, and gastric ulcer present at admission occurred when the patient had a peripheral WBC count of  $140,000/\mu\text{L}$ , and the fatal cerebral hemorrhages occurred when the WBC count was  $210,000/\mu\text{L}$ . Both of these conditions were assumed consequent to a bleeding tendency that is sometimes observed in patients with MPN. An elevated leukocyte count is correlated with an increased risk of total thrombosis and, in particular, an increased risk of arterial thrombosis [22]. If prefibrotic PMF cases could be diagnosed early among MDS/MPN-U cases,

it would help to reveal characteristics of relatively rare prefibrotic PMF.

Initially, our putative diagnosis was prefibrotic PMF, but the present case did not exhibit a megakaryocytic abnormality that would have been strictly compatible with prefibrotic PMF. The present case demonstrated that MPN diagnoses remain difficult and that several cases of severe peripheral leukocytosis and anemia [23], in which the patients died following diagnoses of MDS/MPN-U, might have included similar findings.

**Acknowledgments.** We thank Ms. Mika Nakamoto for her technical assistance and Dr. Makoto Takeuchi and Dr. Zensuke Ota for their invaluable suggestions.

## References

- Abramson N and Melton B: Leukocytosis: basics of clinical assessment. *Am Fam Physician* (2000) 62: 2053–2060.
- Kroschinsky F, Schäkel U and Ehninger G: Leucocytosis: etiology and diagnostic approach. *Internist (Berl)* (2007) 48: 1239–1251 (in German).
- Cerny J and Rosmarin AG: Why does my patient have leukocytosis? *Hematol Oncol Clin North Am* (2012) 26: 303–319.
- Reding MT, Hibbs JR, Morrison VA, Swaim WR and Filice GA: Diagnosis and outcome of 100 consecutive patients with extreme granulocytic leukocytosis. *Am J Med* (1998) 104: 12–16.
- Fukuhara H, Tamura K, Yamasaki I, Kamada M, Nishikawa H, Matumoto M, Inoue K and Shuin T: Granulocyte-colony stimulating factor producing squamous cell carcinoma of the renal pelvis: a case report. *Hinyokika Kiyo* (2010) 56: 505–508 (in Japanese).
- Kim J, Haddad RY and Atallah E: Myeloproliferative neoplasms. *Dis Mon* (2012) 58: 177–194.
- Malcovati L and Cazzola M: Myelodysplastic/myeloproliferative disorders. *Haematologica* (2008) 93: 4–6.
- Hall J and Foucar K: Diagnosing myelodysplastic/myeloproliferative neoplasms: laboratory testing strategies to exclude other disorders. *Int J Lab Hematol* (2010) 32: 559–571.
- Hyjek E and Vardiman JW: Myelodysplastic/myeloproliferative neoplasms. *Semin Diagn Pathol* (2011) 28: 283–297.
- Macdonald D and Cross NC: Chronic myeloproliferative disorders: the role of tyrosine kinases in pathogenesis, diagnosis and therapy. *Pathobiology* (2007) 74: 81–88.
- Levine RL and Gilliland DG: Myeloproliferative disorders. *Blood* (2008) 112: 2190–2198.
- Oo TH: Leukocytosis may be seen in patients with undiagnosed myeloproliferative disorders, factitious leukocytosis and venous thromboembolism. *Thromb Res* (2011) 127: 487.
- Cannella L, Breccia M, Latagliata R, Frustaci A and Alimena G: Clinical and prognostic features of patients with myelodysplastic/myeloproliferative syndrome categorized as unclassified (MDS/MPD-U) by WHO classification. *Leuk Res* (2008) 32: 514–516.
- Tefferi A, Thiele J, Orazi A, Kvasnicka HM, Barbui T, Hanson CA, Barosi G, Verstovsek S, Birgegard G, Mesa R, Reilly JT, Gisslinger H, Vannucchi AM, Cervantes F, Finazzi G, Hoffman R, Gilliland DG, Bloomfield CD and Vardiman JW: Proposals and rationale for revision of the World Health Organization diagnostic criteria for polycythemia vera, essential thrombocythemia, and primary myelofibrosis: recommendations from an ad hoc international expert panel. *Blood* (2007) 110: 1092–1097.
- Teofili L, Giona F, Martini M, Cenci T, Guidi F, Torti L, Palumbo G, Amendola A, Leone G, Foà R and Larocca LM: The revised WHO diagnostic criteria for Ph-negative myeloproliferative diseases are not appropriate for the diagnostic screening of childhood polycythemia vera and essential thrombocythemia. *Blood* (2007) 110: 3384–3386.
- Vannucchi AM: Management of myelofibrosis. *Hematology Am Soc Hematol Educ Program* (2011) 2011: 222–230.
- Kreipe H, Jaquet K, Felgner J, Radzun HJ and Parwaresch MR: Clonal granulocytes and bone marrow cells in the cellular phase of agnogenic myeloid metaplasia. *Blood* (1991) 78: 1814–1817.
- Barbui T, Thiele J, Passamonti F, Rumi E, Boveri E, Ruggeri M, Rodeghiero F, d'Amore ES, Randi ML, Bertozzi I, Marino F, Vannucchi AM, Antonioli E, Carrai V, Gisslinger H, Buxhofer-Ausch V, Müllauer L, Carobbio A, Gianatti A, Gangat N, Hanson CA and Tefferi A: Survival and risk of leukemic transformation in essential thrombocythemia are significantly influenced by accurate morphologic diagnosis: an international study of 1,104 patients. *J Clin Oncol* (2011) 29: 3179–3184.
- Buhr T, Hebeda K, Kaloutsis V, Porwit A, Van der Walt J and Kreipe H: European Bone Marrow Working Group trial on reproducibility of World Health Organization criteria to discriminate essential thrombocythemia from prefibrotic primary myelofibrosis. *Haematologica* (2012) 97: 360–365.
- Koopmans SM, van Marion AM and Schouten HC: Myeloproliferative neoplasia: a review of clinical criteria and treatment. *Neth J Med* (2012) 70: 159–167.
- Hyjek E and Vardiman JW: Myelodysplastic/myeloproliferative neoplasms. *Semin Diagn Pathol* (2011) 28: 283–297.
- Buxhofer-Ausch V, Gisslinger H, Thiele J, Gisslinger B, Kvasnicka HM, Müllauer L, Frantal S, Carobbio A, Passamonti F, Rumi E, Ruggeri M, Rodeghiero F, Randi ML, Bertozzi I, Vannucchi AM, Antonioli E, Finazzi G, Gangat N, Tefferi A and Barbui T: Leukocytosis as an important risk factor for arterial thrombosis in WHO-defined early/prefibrotic myelofibrosis: an international study of 264 patients. *Am J Hematol* (2012) 87: 669–672.
- Ota S, Kasahara A, Mizuno S, Uchikoga O, Kuroda M, Miyoshi H, Shiomi K, Umena S, Noguchi T, Kishimoto N and Matsumura T: Two cases of acute erythroid leukemia presenting with marked macrocytic anemia, reticulocytosis and hemolysis. *Intern Med* (2013) 52: 1509–1512.