



THE AGA KHAN UNIVERSITY

eCommons@AKU

---

Section of Internal Medicine

Department of Medicine

---

3-9-2020

## Bullous striae distensae with prolonged steroid use: An unusual clinical presentation

Sadia Masood

*Aga Khan University*, [sadia.masood@aku.edu](mailto:sadia.masood@aku.edu)

Palwasha Jalil

*Aga Khan University*, [palwasha.jalil@aku.edu](mailto:palwasha.jalil@aku.edu)

Shaheen Naveed

*Liaquat National Hospital, Karachi, Pakistan*

Samra Kanwal

*Aga Khan University*

Follow this and additional works at: [https://ecommons.aku.edu/pakistan\\_fhs\\_mc\\_med\\_intern\\_med](https://ecommons.aku.edu/pakistan_fhs_mc_med_intern_med)



Part of the [Dermatology Commons](#), and the [Internal Medicine Commons](#)

---

### Recommended Citation

Masood, S., Jalil, P., Naveed, S., Kanwal, S. (2020). Bullous striae distensae with prolonged steroid use: An unusual clinical presentation. *Indian Dermatology Online Journal*, 11(2), 280-281.

Available at: [https://ecommons.aku.edu/pakistan\\_fhs\\_mc\\_med\\_intern\\_med/150](https://ecommons.aku.edu/pakistan_fhs_mc_med_intern_med/150)

## Bullous Striae Distensae with Prolonged Steroid Use: An Unusual Clinical Presentation

Sir,

A 28-year-old female patient, 21 weeks pregnant, with a known diagnosis of systemic lupus erythematosus (SLE), presented in the emergency department with the complain of acute gastroenteritis, and fluid filled blisters on abdomen, for which dermatology consultation was taken on board.

The patient was diagnosed with SLE six years back with symptoms of photo sensitivity and joint pain. On investigations she had positive antinuclear antibodies (ANA) and anti-ds DNA. Patient was being treated with prednisolone, hydroxychloroquine and azathioprine in different dosages and for different time periods in past six years. At the time of admission, she was on prednisolone 10 mg daily for the last two months, after developing a flare of SLE evidenced by increasing photosensitive malar rash, arthralgia, oral ulcers and generalized body edema. According to the patient, she developed striae two months ago, but she noticed fluid in them about a week ago. They were associated with mild pain but no itching.

On careful examination, the lesions were noted on abdomen and breasts bilaterally. Few of them were oozing with clear fluid [Figures 1-4]. There was grade 3+ pitting edema in lower limbs. The fluid was aspirated and sent for culture and sensitivity examination, which showed clear fluid and no growth of micro-organisms. Other laboratory investigations showed normal complete blood count, liver function test, blood glucose, electrolytes and renal function tests, but there was marked hypoalbuminemia (1.6 g/dl), proteinuria (3+) on dipstick and 2.4 g protein per 24 hours urine collection with raised ESR (108 mm/1<sup>st</sup> hour). Fetal anomaly scan showed no abnormality. She was effectively treated for acute gastroenteritis and after the aspiration of major bullae, tight dressing was applied on them to stop refilling. Treatment of SLE was rectified with addition of 400 mg hydroxychloroquine and continuation of steroids. Follow-up after 2 weeks showed the persistence edematous lesions, similar treatment was repeated and she was referred to nephrology and obstetric team for further continued care.

Striae distensae (SD) or stretch marks are common dermatological lesions which are primarily a form of dermal scarring.<sup>[1]</sup> It has both physiological and pathological etiologies like pregnancy, rapid weight loss or gain, adolescence, Cushing syndrome and Marfan's Syndrome. However, the pathophysiology is not yet fully understood.<sup>[2]</sup> It commonly presents as erythematous plaques known as striae rubra or silvery atrophic plaques known as striae alba.<sup>[3]</sup> However, few uncommon



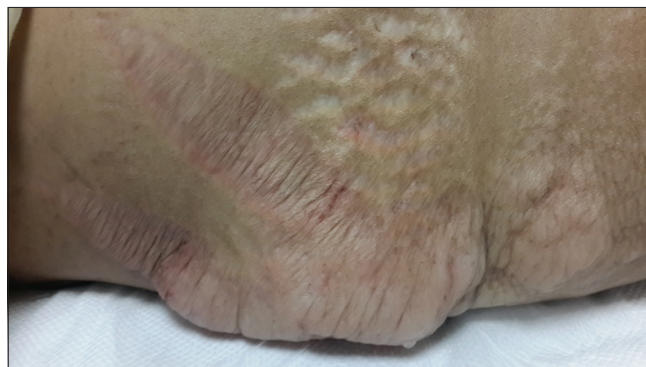

Figure 1: Slightly erythematous, and edematous plaques with oozing clear fluid on flanks



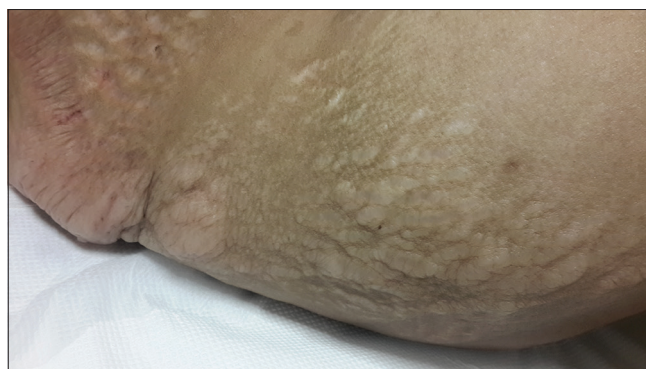

Figure 2: Multiple edematous plaques on flank



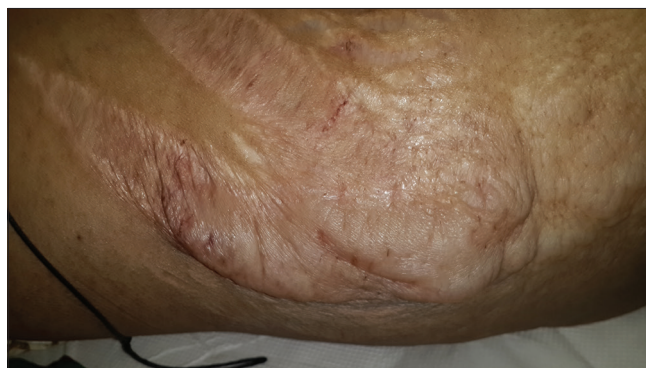

Figure 3: Erythematous bullous plaques of striae distensae on lower abdomen and flank

presentations of the striae; like ulcerative, edematous, urticated and emphysematous forms have been reported previously.<sup>[2]</sup> Among all these presentations, fluid-filled or bullous SD have been rarely reported previously.<sup>[4,5]</sup> On literature review, it was noted that even in very few reported cases of bullous SD, except one patient, almost all the other patients were on long-term oral steroids and had hypoalbuminemia.<sup>[4,5]</sup> Our patient was



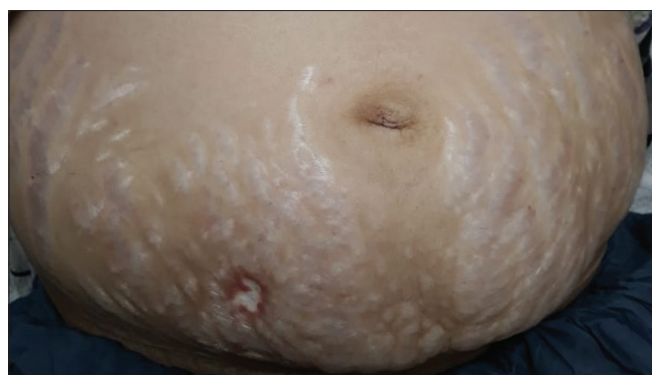

**Figure 4:** Multiple edematous shiny plaques of striae distensae on abdomen and flanks

also treated with oral prednisolone for SLE, had severe proteinuria and hypoalbuminemia after which she developed the striae. This suggests that in patients who are on oral steroids with generalized body edema, there may be preferential fluid buildup in the striae, which might happen due to the combined effect of both steroid and anasarca; as the glucocorticoids cause enhanced collagen breakup leading to decreased tensile strength, leading to preferential build-up of anasarcal fluid in striae spaces forming fluid filled sacs. Fluid filled SD albeit seemingly benign; their dramatic appearance may alarm the physician due to a lack of familiarity with this uncommon phenomenon. Awareness of this unusual clinical presentation can lead to prevention of unnecessary and excessive interventions whether investigatory or therapeutic.

### Financial support and sponsorship

Nil.

### Conflicts of interest

There are no conflicts of interest.

**Sadia Masood, Palwasha Jalil,  
Shaheen Naveed<sup>1</sup>, Samra Kanwal**

Department of Dermatology, Aga Khan University Hospital,

<sup>1</sup>Department of Dermatology, Liaquat National Hospital, Karachi, Pakistan

**Address for correspondence:**

Dr. Palwasha Jalil,

Resident Dermatology, Aga Khan University Hospital,

Karachi, Pakistan.

E-mail: Drhilmand@gmail.com

### References

1. Cho C, Cho E, Kim N, Shin J, Woo S, Lee J, *et al.* Biophysical properties of striae rubra and striae alba in human skin: Comparison with normal skin. *Skin Res Technol* 2019;25:283-8.
2. Ross NA, Ho D, Fisher J, Mamalis A, Heilman E, Saedi N, *et al.* Striae distensae: Preventative and therapeutic modalities to improve aesthetic appearance. *Dermatol Surg* 2017;43:635-48.
3. Yamaguchi K, Suganuma N, Ohashi K. Quality of life evaluation in Japanese pregnant women with striae gravidarum: A cross-sectional study. *BMC Res Notes* 2012;5:450.
4. Gupta V, Yadav S. Bullous striae distensae. *Postgrad Med J* 2017;93:108.
5. Jogova M, Hwang SW. Fluid-filled striae in a patient with hypoalbuminemia. *CMAJ* 2017;189:E942.

This is an open access journal, and articles are distributed under the terms of the Creative Commons Attribution-NonCommercial-ShareAlike 4.0 License, which allows others to remix, tweak, and build upon the work non-commercially, as long as appropriate credit is given and the new creations are licensed under the identical terms.

Access this article online	
<b>Website:</b> <a href="http://www.idoj.in">www.idoj.in</a>	<b>Quick Response Code</b> 
<b>DOI:</b> 10.4103/idoj.IDOJ_239_19	

**How to cite this article:** Masood S, Jalil P, Naveed S, Kanwal S. Bullous striae distensae with prolonged steroid use: An unusual clinical presentation. *Indian Dermatol Online J* 2020;11:280-1.

**Received:** June, 2019. **Accepted:** October, 2019.

© 2020 Indian Dermatology Online Journal | Published by Wolters Kluwer - Medknow