

CASE REPORT

Small bowel obstruction due to intraluminal metastasis from malignant melanoma

Filomena Soares*, Pedro Brandão, Raquel da Inez Correia, and Vítor Valente

Surgery Department, Centro Hospitalar Universitário do Porto, 4099-001 Porto, Portugal

*Correspondence address. Surgery Department, Centro Hospitalar Universitário do Porto, 4099-001 Porto, Portugal. Tel: +351222077500; E-mail: filomenasoaresmoreira@gmail.com

Abstract

The most common form of presentation of malignant melanoma is cutaneous. However, it is important to notice that it can occur in any part of the body, mostly from metastatic route. Gastrointestinal forms of symptomatic metastasis are rare, making it sometimes difficult to diagnose. We present a rare case of an 84-year-old female with a small bowel obstruction due to melanoma metastasis. She was treated with an enterectomy, with no surgical or post-operative complications. Although surgery should be reserved from symptomatic patients, some authors refer to it as a palliative treatment with improvement in long-term survival.

INTRODUCTION

Malignant melanoma accounts for 1–3% of the malignant cancers and can be found in cutaneous and noncutaneous sites. The noncutaneous presentation is relatively rare, both occurring in ocular and various mucosal sites, such as anorectal, vaginal, nasal and gastrointestinal (GI) tract [1].

The GI presentation of melanoma is most common in the small bowel, being more often a form of presentation of metastatic disease. Although some authors describe few cases of primary GI melanomas, a primary lesion in the usual sites should always be extensively searched [2].

CASE REPORT

We present the case of an 84-year-old female with a previous history of malignant melanoma of the right inferior limb, submitted to a wide excision 5 years earlier and two other surgeries of resection of in-transit metastasis.

She presented to the emergency room (ER) with clinical features of intestinal obstruction—nausea, vomiting, abdominal pain and no passing of faeces or gas in the previous 2 days. At physical examination, she was hemodynamically stable, presenting tenderness on palpation of the lower abdominal quadrants, with no signs of peritoneal irritation. Rectal examination was normal. The laboratory tests had no significant changes.

Abdominal X-ray revealed small bowel distension with multiple hydroaeric levels. Abdominal computed tomography (CT) scan (Figs 1 and 2) demonstrated distension of the small bowel due to an intraluminal mural mass with 4 cm in diameter, being the intestine collapsed distal to it. There was no evidence of other metastatic disease, including the liver.

The patient underwent small bowel resection, in which we confirmed the presence of many polypoid intraluminal amelanotic masses responsible for the obstruction, located approximately 20 cm before the ileocecal valve (Fig. 3). The histological examination was consistent with metastasis of malignant melanoma with no tumoral cells on the draining lymph nodes.

Received: January 11, 2019. Accepted: January 28, 2019

Published by Oxford University Press and JSCR Publishing Ltd. All rights reserved. © The Author(s) 2019.

This is an Open Access article distributed under the terms of the Creative Commons Attribution Non-Commercial License (<http://creativecommons.org/licenses/by-nc/4.0/>), which permits non-commercial re-use, distribution, and reproduction in any medium, provided the original work is properly cited. For commercial re-use, please contact journals.permissions@oup.com

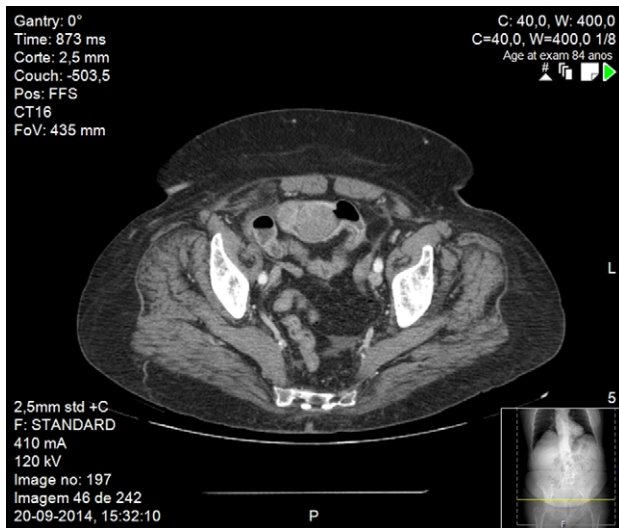

Figure 1: CT scan image showing small bowel obstruction due to polypoid intraluminal masses.



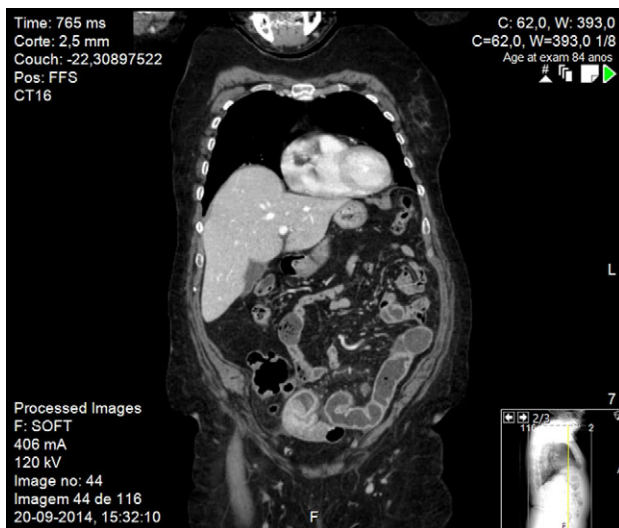

Figure 2: CT scan image showing small bowel obstruction due to polypoid intraluminal masses.

The post-operative recovery was uneventful but the patient died two months later due to disseminated disease.

DISCUSSION

Malignant melanoma is a relatively aggressive neoplasm that may metastasize virtually to any organ of the body, either by lymphatic or haematological route [3, 4]. According to post-mortem studies, gastrointestinal metastases are usually present in more than 25% of melanoma cases [5], with the most common sites being the small bowel, colon and stomach [6]. However, the clinical presentation of symptomatic GI metastases is rare.

The diagnosis should be suspected when a patient with previous history of malignant melanoma has clinical features of



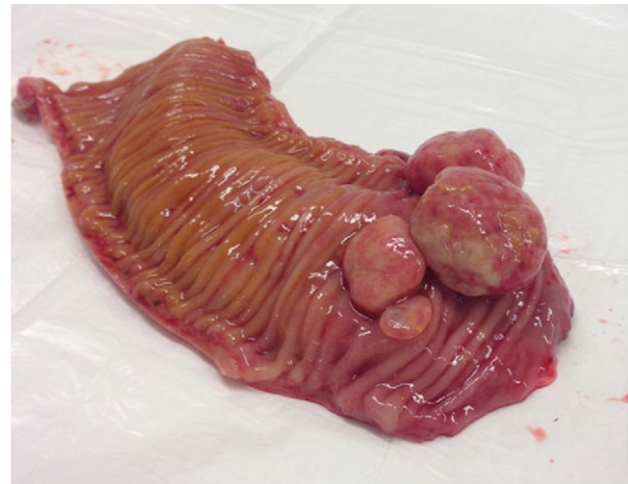

Figure 3: Surgical specimen: opened small bowel with several polypoid masses arising from the lumen.

abdominal pain, intestinal obstruction or gastrointestinal bleeding.

The main prognostic factor in patients with stage IV disease is the site of distant metastases, with a poorer prognosis for visceral metastases (e.g. lung, liver, and gastrointestinal tract lymph node).

On this group of patients, surgery is normally reserved for symptomatic patients in need of urgent palliation (e.g. bleeding or obstructing gastrointestinal lesions), like our patient was.

Some studies suggest that resection may not only solve the symptoms but also increase long-term survival [6].

CONFLICT OF INTEREST STATEMENT

None declared.

REFERENCES

1. Kim HS, Kim EK, Jun HJ, Oh SY, Park KW, Lim DH, et al. Noncutaneous malignant melanoma: a prognostic model from a retrospective multicenter study. *BMC Cancer* 2010;**10**: 167.
2. Hadjinicolaou AV, Hadjittofi C, Athanasopoulos PG, Shah R, Ala AA. Primary small bowel melanomas: fact or myth? *Ann Transl Med* 2016;**4**:113.
3. Garbe C, Peris K, Hauschild A, Saiag P, Middleton M, Bastholt L, et al. Diagnosis and treatment of melanoma. European consensus-based interdisciplinary guideline—update 2016. *Eur J Cancer* 2016;**63**:201–17.
4. Marcoval J, Ferreres JR, Martín C, Gúmez S, Penín RM, Ochoa de Olza M, et al. Patterns of visceral metastasis in cutaneous melanoma: a descriptive study. *Actas Dermosifiliogr* 2013;**104**: 593–7.
5. Akslen LA, Hove LM, Hartveit F. Metastatic distribution in malignant melanoma. A 30-year autopsy study. *Invasion Metastasis* 1987;**7**:253–63.
6. Reintgen DS, Thompson W, Garbutt J, Seigler HF. Radiologic, endoscopic, and surgical considerations of melanoma metastatic to the gastrointestinal tract. *Surgery* 1984;**95**:635–9.