




1995

## Histological and Immunohistochemical Analyses of the Pulmonary Pathology That Occurs as a Direct Result of Acute Lethal Graft-Vs.-Host Disease

Diane L. Workman  
*Loyola University Chicago*

Follow this and additional works at: [https://ecommons.luc.edu/luc\\_diss](https://ecommons.luc.edu/luc_diss)

 Part of the [Cell Biology Commons](#)

---

### Recommended Citation

Workman, Diane L., "Histological and Immunohistochemical Analyses of the Pulmonary Pathology That Occurs as a Direct Result of Acute Lethal Graft-Vs.-Host Disease" (1995). *Dissertations*. 3395.  
[https://ecommons.luc.edu/luc\\_diss/3395](https://ecommons.luc.edu/luc_diss/3395)

This Dissertation is brought to you for free and open access by the Theses and Dissertations at Loyola eCommons. It has been accepted for inclusion in Dissertations by an authorized administrator of Loyola eCommons. For more information, please contact [ecommons@luc.edu](mailto:ecommons@luc.edu).



This work is licensed under a [Creative Commons Attribution-Noncommercial-No Derivative Works 3.0 License](#).  
Copyright © 1995 Diane L. Workman

LOYOLA UNIVERSITY CHICAGO

HISTOLOGICAL AND IMMUNOHISTOCHEMICAL ANALYSES  
OF THE PULMONARY PATHOLOGY THAT OCCURS AS  
A DIRECT RESULT OF ACUTE LETHAL  
GRAFT-VS.-HOST DISEASE

A DISSERTATION SUBMITTED TO  
THE FACULTY OF THE GRADUATE SCHOOL  
IN CANDIDACY FOR THE DEGREE OF  
DOCTOR OF PHILOSOPHY

DEPARTMENT OF CELL BIOLOGY, NEUROBIOLOGY AND ANATOMY

BY

DIANE L. WORKMAN

MAYWOOD, ILLINOIS

MAY 1995

Copyright by Diane L. Workman, 1995  
All rights reserved.

## ACKNOWLEDGMENTS

Throughout the years a wide variety of wonderful people have enriched my life and helped me to achieve my educational goals. Dr. John Clancy, Jr., Chairman of the Department of Cell Biology, Neurobiology and Anatomy as well as my dissertation advisor, introduced me to Graft-vs.-Host Disease and supplied me with the necessary tools to produce two world-class studies. His friendship and guidance, especially in the early years, will always be fondly remembered.

Dr. Daniel F. Barnes, Dean of Counseling and Developmental services at the Lake Shore Campus has not only been a professional treasure but the guidepost to a much happier life.

Dr.'s Robert Handa, Aliya Husain, Robert McGivern, John McNulty and Linda Piccinini are considered nothing less than earthly angels. The guidance, insights, friendship and unswerving support of each has comforted me through the darkest journey of my life.

Linda Fox was very simply the answer to many desperate prayers. When my educational life was at its lowest ebb, she became a brilliant spot of sunshine at the end of my tunnel. Always ready with a kind word and a patient listening ear, she has helped me to enhance my scientific work with a professional eye for perfectionism and creative thought. She makes the best tomato roses, writes the most beautiful cards and participates in the most glorious schemes - all with joy!

Mary Kay Olson, Shih-yen Tsai, and Dr. Hisham Moustafa have bestowed me with an endless amount of smiling assistance. Mary Kay taught me the art of histology. Shih-yen protected me from self-induced calamities at the microscope. Hisham gave me a safe haven when the entire universe seemed hostile. I am deeply indebted to each of them.

Dee Miller from the Graduate School, the staff of the Medical Center Library, and Mary Kroeger and Dr. Carolyn Kalina from Student Health have all come to my assistance at a moments notice. Dee has often blazed a trail through the bureaucratic nightmare of graduate education to ease my headaches, and the library staff has patiently helped me to fulfill all my literary requests. I would have succumbed long ago though had it not been for the emotional and medical support from the ladies of student health. Always ready to pick up the pieces - they have exemplified what medical care was meant to be. Each of these women has not only aided me along the way, but shown me the true value of women working together as sisters.

Stratis Bahaveolos and Bonnie Cunneen have unendingly supported my attempt to juggle the duties of Client Services with my educational demands. Stratis has patiently watched me turn the user area into my private office and actually read each new manuscript. I truly could not have accomplished my goals or met graduate school deadlines without his help. Bonnie has become another treasured woman in the circle of my life. She has been there for me throughout a multitude of adventures and lunches with a kind word or thoughtful gesture. I am truly grateful that each of these colleagues has believed in me, helped to support me along the way, and become trusted friends.

Rick Ornberg, Ron Sheldon, Leslie Nystrom, and Dr. Elaine Winkel have been my closest friends for over 14 years. Each has participated in the key moments of my life without hesitation to either join in the laughter or wipe away my tears. Most of all, each of them has

unselfishly cheered me on through personal and professional accomplishments. There are not enough words to say what each of them mean me to me - so I will just thank you all from the bottom of my heart! I love each of you so very much.

J. Rafael Tovar, lovingly known as Chuy, and my brother Dave have cared for me and supported me as only family can. I could not have achieved my dreams without each of them. Again, words just can not describe what vital roles they have played in my life - I will always love you both.

Last, but certainly not least, I want to thank James Kalemis. I can not count the number of times he has patiently guided me through self-induced hysteria over school and life in general. I have truly been blessed to have this man in my life. Thank you for showing me that life does not always have to be a struggle and that even in the midst of despair there is hope - Σε Αγαπώ.

## TABLE OF CONTENTS

ACKNOWLEDGMENTS .....	iii
LIST OF ILLUSTRATIONS .....	viii
LIST OF TABLES .....	ix
LIST OF ABBREVIATIONS .....	xi
GLOSSARY .....	xiii
Chapter	
I. INTRODUCTION .....	1
II. REVIEW OF RELATED LITERATURE .....	6
Historical Overview	
Bone Marrow Transplantation	
Irradiation	
Major Histocompatibility Complex	
Cytoreductive Therapy	
Graft-vs.-Host Reaction, Secondary Disease, Runt Disease	
Graft-vs.-Host Disease	
Immunosuppression	
Summary	
Acute Graft-vs.-Host Disease	
Experimental Models	
Onset and Clinical Grading of Graft-vs.-Host Disease	
Target Organs	
Interstitial Pneumonitis and Lymphocytic Bronchiolitis/bronchitis	
III. FLOW CYTOMETRIC ANALYSIS OF PULMONARY BRONCHOALVEOLAR LAVAGE AND COLLAGENASE-DIGESTED CELL SUSPENSIONS THROUGHOUT ACUTE LETHAL GRAFT-VS.-HOST DISEASE .....	35

Introduction	
Materials and Methods	
Results	
Discussion	
IV. INTERSTITIAL PNEUMONITIS AND LYMPHOCYTIC BRONCHIOLITIS/BRONCHITIS AS A DIRECT RESULT OF ACUTE LETHAL GRAFT-VS.-HOST DISEASE DUPLICATE THE HISTOPATHOLOGY OF ALLOGRAFT LUNG REJECTION .....	63
Abstract	
Introduction	
Materials and Methods	
Results	
Discussion	
V. PHENOTYPIC ANALYSIS OF PERIVASCULAR MONONUCLEAR INFILTRATES THAT CHARACTERIZE INTERSTITIAL PNEUMONITIS AND OCCUR AS A DIRECT RESULT OF ACUTE LETHAL GRAFT-VS.-HOST DISEASE .....	92
Abstract	
Introduction	
Materials and Methods	
Results	
Discussion	
VI. DISCUSSION .....	124
VII. SUMMARY .....	129
LITERATURE CITED .....	130
VITA .....	152



## LIST OF ILLUSTRATIONS

Figure	Page
1. Photomicrographs Representative of Control Lung Tissue . . . . .	79
2. Photomicrographs Representative of Day 7 GVHD . . . . .	81
3. Photomicrograph Representative of Day 10 GVHD . . . . .	83
4. Photomicrograph Representative of Day 14 GVHD . . . . .	85
5. Photomicrographs Representative of Late-stage GVHD . . . . .	87
6. Photomicrograph Representative of End-stage GVHD . . . . .	89
7. Alveolar Septal Width and Perivascular Infiltrate Volume Density . . . . .	91
8. Photomicrographs Representative of OX6, ED1 and OX41 Immunohistochemical Labeling . . . . .	113
9. Photomicrographs Representative of OX8, W3/13, W3/25 and OX19/52 Immunohistochemical Labeling . . . . .	115
10. OX6 Perivascular Infiltrate Volume Density . . . . .	117
11. ED1 and OX41 Perivascular Infiltrate Volume Density . . . . .	119
12. OX8 and W3/13 Perivascular Infiltrate Volume Density . . . . .	121
13. W3/25 and OX19/52 Perivascular Infiltrate Volume Density . . . . .	123

## LIST OF TABLES

Table	Page
1. Efficacy of Homogenization vs. Collagenase Digestion as Determined by Using Different Lots of Secondary Antibody .....	44
2. Efficacy of Homogenization vs. Collagenase Digestion in Combination with Propidium Iodide .....	45
3. Efficacy of Homogenization vs. Collagenase Digestion as Determined by Preliminary Flow Cytometric Analysis .....	46
4. Efficacy of Homogenization vs. Collagenase Digestion as Determined by Percent Gated Difference and Mean Fluorescence Intensity .....	47
5. Flow Cytometric Analysis of Control and Day 7 GVHD Collagenase-digested Cell Suspensions .....	48
6. Body Weight, Lung Weight and Lung Index of Control and Day 7 GVHD F <sub>1</sub> Hybrid Rats .....	49
7. Body Weight, Lung Weight and Lung Index of Control and Day 10 GVHD F <sub>1</sub> Hybrid Rats .....	50
8. Body Weight, Lung Weight and Lung Index of Control and Day 14 GVHD F <sub>1</sub> Hybrid Rats .....	51
9. Cell Yields of Control and Day 7 GVHD Collagenase-digested Cell Suspensions .....	52
10. Cell Yields of Control and Day 7 GVHD Bronchoalveolar Lavage Cell Suspensions .....	53
11. Cell Yields of Control and Day 10 GVHD Collagenase-digested Cell Suspensions .....	54
12. Cell Yields of Control and Day 10 GVHD Bronchoalveolar Lavage Cell Suspensions .....	55
13. Cell Yields of Control and Day 14 GVHD Collagenase-digested Cell Suspension .....	56

14. Cell Yields of Control and Day 14 GVHD Bronchoalveolar Lavage Cell Suspensions ..... 57

15. Flow Cytometric Analysis of Control and Day 7 GVHD Bronchoalveolar Lavage Cell Suspensions ..... 58

16. Flow Cytometric Analysis of Control and Day 10 GVHD Collagenase-digested Cell Suspensions ..... 59

17. Flow Cytometric Analysis of Control and Day 10 GVHD Bronchoalveolar Lavage Cell Suspensions ..... 60

18. Flow Cytometric Analysis of Control and Day 14 GVHD Collagenase-digested Cell Suspensions ..... 61

19. Flow Cytometric Analysis of Control and Day 14 GVHD Bronchoalveolar Lavage Cell Suspensions ..... 62

20. Monoclonal Mouse Anti-rat Antibodies, Dilutions, Target Cells and LUT (Look-up Table) Lower Limit Values Used For Immunohistochemical Image Analysis of Lung Perivascular Mononuclear Infiltrates Throughout Acute GVHD ..... 111

## LIST OF ABBREVIATIONS

BAL	Bronchoalveolar Lavage
BMT	Bone Marrow Transplantation
BU	Busulphan
CMV	Cytomegalovirus
CsA	Cyclosporine A
CY	Cyclophosphamide
ELAM-1	Endothelial Leucocyte Adhesion Molecule
FACS	Flow Cytometric Analysis
GVHD	Graft-versus-Host Disease
GVHR	Graft-versus-Host Reaction
HLA	Human Leucocyte Antigen
ICAM-1	Intercellular Adhesion Molecule
IFN- $\gamma$	Interferon-Gamma
IP	Interstitial Pneumonitis
LB	Lymphocytic Bronchiolitis/Bronchitis
LFA-1	Lymphocyte Function Related Antigen
LUT	Look-Up Table
MHC	Major Histocompatibility Complex
MTX	Methotrexate
TBI	Total Body Irradiation
TNF- $\alpha$	Tumor Necrosis Factor - Alpha
VCAM-1	Vascular Cell Adhesion Molecule



## GLOSSARY

ED1:	Macrophages, monocytes, and dendritic cell intracellular antigen
ED2:	Macrophage surface differentiation antigen
MOM/3F12/F2:	Granulocytes
MOPC 21:	IgG <sub>1</sub>
OX6:	Ia antigen
OX8:	Cytotoxic T cells and NK cells
OX12:	Kappa chain
OX19/52:	Pan T cells
OX39:	Interleukin-2 receptor
OX41:	Alveolar and activated macrophages
OX42:	Pulmonary interstitial macrophages
UPC 10:	IgG <sub>2a</sub>
W3/13:	T cells and NK cells
W3/25:	Helper T cells and macrophages

## DEDICATION

To others who find themselves in a foreign land

endlessly, relentlessly swimming upstream

to accomplish the impossible -

isolated from others

with the same

visions -

others who are capable of achieving greatness

inspite of all the obstacles

imposed by themselves and others...

do not give in -

keep believing

listen to your inner voice

even when its lonely whisper

conflicts with those around you -

you can rise above it all...

you can do it

## EPIGRAPH

Imagination is more important than knowledge  
Albert Einstein



## CHAPTER I

### INTRODUCTION

Bone marrow transplantation (BMT) is a complex therapeutic regimen used to treat hematologic and oncologic disorders. Autologous, syngeneic and allogeneic bone marrow transplants are performed routinely, although allogeneic transplantation is most prevalent due to the current sophistication of major histocompatibility complex (MHC) matching and the unavailability of syngeneic donors. Graft-vs.-Host Disease (GVHD) is the most frequent complication of allogeneic BMT and results in high rates of morbidity as well as mortality. GVHD develops when immunocompetent donor lymphoid cells are transplanted into an immunocompromised host where alloreactive donor T cells initiate an immune response to disparate host major and multiple minor histocompatibility antigens. The knowledge that donor T cells initiate GVHD, has prompted many researchers and clinicians to deplete T cell populations from the donor inoculum. Although T cell depletion reduces the incidence of GVHD, it often abrogates engraftment, promotes leukemic relapse, and exacerbates the occurrence of infection. The induction of GVHD may produce a number of deleterious clinical complications, yet undefined advantageous components of the disease appear essential to the long-term success and increased application of allogeneic BMT.

This dissertation is focused on the acute form of GVHD that develops within 100 days post transplant and is characterized by the presence of complex clinical symptoms and high mortality rates. Although the development of well-defined skin, liver and G.I. tract histopathologies are considered diagnostic of acute GVHD, mortality is most often associated with pulmonary complications. GVHD-induced pulmonary complications have been considered to be a consequence of viral, fungal and bacterial infection resulting from the deterioration of

other organ systems and systemic immune suppression. Previous research has implicated interstitial pneumonitis and lymphocytic bronchiolitis/bronchitis as prevalent components of acute pulmonary GVHD, but no direct evidence has shown a correlation between the onset of these histopathologies or determined whether their presence marks the development of a pulmonary syndrome that occurs as a direct result of acute GVHD. The characterization of acute GVHD-induced pulmonary histopathology has been difficult due to the compounding influence of chemotherapeutic agents, immunosuppressive drugs, irradiation and/or overt infection.

The prevalence and severity of pulmonary complications following allogeneic BMT combined with the inconclusive findings of previous studies have led to the fundamental question is the lung a target organ of acute GVHD. The hypothesis is that interstitial pneumonitis and lymphocytic bronchiolitis/bronchitis occur as a direct result of acute GVHD. The primary objectives are to determine the time course, anatomical location, histological progression and phenotypic components of acute GVHD-induced pulmonary histopathology. The results of these objectives were produced using the adult nonirradiated (DA  $\times$  LEW)  $F_1$  hybrid rat in the absence of chemotherapeutic agents, immunosuppressive drugs, and overt infection.  $F_1$  hybrid rats were injected with  $1 \times 10^6$  DA parental lymphoid cells/gram body weight which produced 100% morbidity and mortality by day 21. Neither syngeneically ( $F_1 \rightarrow F_1$ ) injected nor noninjected  $F_1$  control animals contained any observable or measurable histopathology. Consequently, noninjected  $F_1$  animals were used as controls throughout my studies. In addition, acute GVHD and control pulmonary tissues did not exhibit evidence of bacterial, fungal or viral contamination as determined by light microscopic analysis in conjunction with specific tissue and immunohistochemical staining. All GVHD-induced animals were killed by ether overdose on days 3, 7, 10, 14 and between 15 - 21 following injection.

Prior to the development of flow cytometric analysis (FACS), variations within cell populations of histologically and immunohistochemically analyzed tissues were reported in a qualitative manner. However, the development and availability of FACS analysis provided a way to produce precise quantitative measurements of phenotypic variability. Subsequently, FACS analysis remains a widely used method for assessing the immunopathological processes occurring within a variety of diseased tissues.

Chapter III details the results provided by FACS analysis of antibody-labeled bronchoalveolar lavage (BAL) and collagenase-digested mononuclear cell suspensions obtained throughout acute GVHD. A wide panel of mouse anti-rat monoclonal antibodies was used to label BAL and collagenase-digested cell suspensions in preparation for FACS analysis. Variations within lung weights and cell yields were also determined to assess evidence of pulmonary pathogenesis. Although lung weights averaged 2.7g throughout acute GVHD, collagenase-digested cell yields increased from  $7.5 \times 10^6$  (controls) to  $28.2 \times 10^6$  (day 14 GVHD) which corroborated the significant infiltration of mononuclear cells observed in subsequent histological studies. BAL cell yields ranged from  $2.0 - 11.7 \times 10^6$  (controls) to  $2.2 - 51.1 \times 10^6$  (day 14 GVHD). FACS analysis conducted using 10 monoclonal antibodies and two isotype controls provided reliable labeling, but no consistent trends could be extrapolated from the results produced by any two sets of animals. Constraints concerning the time required to ensure cell viability and equipment availability made it impossible to assay more than one control and one acute GVHD-induced animal at any given time. Overall, FACS analysis of BAL and collagenase-digested cell suspensions was incapable of producing results that clearly delineated the histopathology induced by acute GVHD. Recently, clinical studies comparing the efficacy of BAL to transbronchial biopsies from lungs undergoing GVHD or allograft rejection have corroborated my findings.

The development and availability of computer-assisted image analysis have made it possible to quantify the results obtained from histologic and immunohistochemical studies. Consequently, FACS analysis was abandoned in order to conduct histological and immunohistochemical analysis on pulmonary tissues. In Chapter IV, H&E-stained paraffin sections (4  $\mu$ m) of whole lobe lung tissues were used to assess the time course, anatomical location, and histological progression of the pulmonary histopathology that occurs as a direct result of acute GVHD. This study revealed that interstitial pneumonitis and lymphocytic bronchiolitis/bronchitis are integral components of acute pulmonary GVHD. The onset of interstitial pneumonitis (IP) was characterized by the coalescence of infiltrated perivascular and alveolar mononuclear cells after dissolution of the adventitial limiting plate. Lymphocytic bronchiolitis/bronchitis (LB) developed just prior to the dissemination of perivascular infiltrates. Furthermore, the sequential development of acute GVHD-induced IP and LB duplicated the histopathology of lung allograft rejection. This study defined the lung as an important target organ of acute GVHD.

The perivascular infiltrates of IP are the most prominent and easily quantified histological feature of acute GVHD. Therefore, Chapter V describes the phenotypic components of perivascular mononuclear infiltrates throughout acute GVHD. A streptavidin-biotin method of immunohistochemical analysis was employed using 10 mouse anti-rat monoclonal antibodies on frozen whole lobe lung sections (4  $\mu$ m). The density of antibody labeling (volume density) was quantified using computer-assisted image analysis. Results determined that the process of perivascular infiltration was a biphasic response characterized first by the influx of ED1<sup>+</sup>, OX8<sup>+</sup>, and W3/25<sup>+</sup> populations by day 7, and then OX41<sup>+</sup>, W3/13<sup>+</sup>, and OX19/52<sup>+</sup> populations by day 14. OX6<sup>+</sup> mononuclear cells were present within the perivascular spaces of control and GVHD animals at all time points tested. OX12, OX39 and

MOM/3F12/F2 were not quantifiable within perivascular spaces at any time point tested.

This dissertation has determined that the lung is an important target organ of acute GVHD. Data have been produced to demonstrate that: (1) FACS analysis of BAL cell suspensions may be able to suggest an ongoing immune process, but in the absence of transbronchial biopsy this method is incapable of determining the onset or progression of acute pulmonary GVHD prior to clinical symptoms occurring from the significant deterioration of normal pulmonary structure, (2) IP and LB occur as a direct result of acute GVHD, (3) IP develops prior to LB and is produced by the coalescence of perivascular and alveolar mononuclear cell infiltrates, (4) acute GVHD-induced IP and LB duplicate the histopathology of lung allograft rejection, and (5) the process of perivascular infiltration is characterized by a biphasic influx of class II<sup>+</sup>, T cell and macrophage populations.

## CHAPTER II

### REVIEW OF RELATED LITERATURE

#### Historical Overview

##### Bone Marrow Transplantation

In 1891, Brown-Sequard and d'Arsonval (quoted by Quine 1896) orally administered bone marrow to patients with leukemia-induced anemia in the first recorded attempts to use marrow as a therapeutic measure. The oral administration of bone marrow proved unsuccessful and clinical attempts were curtailed until 1937 when Schretzenmayr prepared fresh intramuscular injections of autologous or allogeneic bone marrow to treat anemic patients with malaria or helminthic infections (Schretzenmayr 1937). However, by 1939 intramuscular injections were known to be as unsuccessful as oral administration. These findings led Rasjek (according to Migdalska 1958) to inject marrow directly within the intramedullary cavity as treatment for patients with lymphatic leukemia and pernicious anemia (Migdalska 1958). Although Rasjek's attempts were not reported to be successful, Morrison and Samwick effectively treated a patient with aplastic anemia by modifying Rasjek's intramedullary protocol to administer three infusions of bone marrow that had been aspirated from the patient's brother (Morrison and Samwick 1940). While the intramedullary protocol appeared promising, Osgood, Riddle and Mathews refined the procedure by intravenously injecting fresh bone marrow into patient's with aplastic anemia (Osgood, Riddle, Mathews 1939). Subsequently, the intravenous protocol for administration of bone marrow was accepted as the optimal method for undertaking hematopoietic reconstitution and currently remains standard practice for allogeneic bone marrow transplantation (BMT).

## Irradiation

The ability to produce hematopoietic chimerism following lethal doses of total body irradiation (TBI) was discovered between 1945 - 1949 as a result of government research on the effects of atomic warfare, and became the foundation of modern bone marrow transplantation. In 1951, Lorenz et al. discovered that lethally irradiated mice and guinea pigs were protected from certain death by the parenteral administration of syngeneic marrow (Lorenz et al. 1951). Subsequent research determined that allogeneic and xenogeneic bone marrow cell injections were also therapeutically effective in prolonging survival from 20 - 30 days (Lorenz, Congdon and Uphoff 1952, Lorenz and Congdon 1954). By 1956, several other studies used a variety of genetic markers to demonstrate that the colonization of host marrow by donor cells provided a protective effect against lethal irradiation (Lindsley, Odel and Tausche 1955, Ford et al. 1956, Mitchison 1956, Nowell et al. 1956). As a result of host marrow reconstitution by donor cells, Ford et al. introduced the term "radiation chimera" to describe an animal that carries a foreign hematopoietic system as a result of lethal irradiation followed by the transplantation of hematopoietic cells from another animal (Ford et al. 1956). The most effective means of producing the chimeric state was acknowledged to be the intravenous administration of bone marrow cells following irradiation. The number of allogeneic cells required to produce optimal hematopoietic chimerism was reported to be 10 - 80 times the number of syngeneic cells required (van Bekkum and Vos 1957).

Chimeric studies demonstrating that hematopoietic reconstitution could be achieved in an irradiated host following the intravenous administration of bone marrow cells were instrumental to the incorporation of irradiation as a pre-transplant regimen in contemporary allogeneic BMT. In 1957, Thomas et al. were the first to describe transient engraftment in humans by intravenously infusing large amounts of marrow following irradiation and

chemotherapy (Thomas et al. 1957). By 1959, Mathé et al. attempted to rescue six human victims of an irradiation accident using allogeneic marrow, and in 1963 reported the first long-term survival of a 26-year-old leukemic patient that displayed evidence of complete engraftment (Mathé et al. 1959, 1963). This patient suffered from acute as well as chronic GVHD, but eventually died without any evidence of leukemia 20 months post transplant from varicella encephalitis (Mathé 1963). Although these early recorded efforts at allogeneic BMT following irradiation became the foundation for modern clinical protocols, attempts at engraftment were usually unsuccessful because they occurred prior to the concepts of histocompatibility and immunosuppression.

### Major Histocompatibility Complex

Immunological identity of self versus foreign tissues is based on the expression of cell-surface proteins known as major histocompatibility complex (MHC) antigens. Disparate major and minor histocompatibility antigens expressed on cells or tissues transferred from one patient to another are normally recognized by the recipient, leading to rejection in a host-vs.-graft reaction. However, immunologically competent cells within the graft can also produce an immune response in the opposite direction, producing a Graft-vs.-Host Reaction (GVHR). MHC major and minor antigenic disparity between recipient and donor are the most important risk factors for the induction of graft failure and Graft-vs.-Host Disease (GVHD) (Reviewed in Ferrara and Deeg 1991).

Dausset discovered the human MHC, termed human leukocyte antigen (HLA) in the mid-1950's (Dausset 1958). Delineation of the MHC complex between the late 1960's and early 1970's, provided the knowledge required to immunologically select a bone marrow donor and facilitate the future success of allogeneic BMT. During the early 1970's, MHC class I



molecules, constitutively expressed by most tissues, became known as the major transplantation antigens. In contrast, MHC class II molecules were not recognized as the critical components of antigen recognition and alloreactive responses because contemporary serological assays had not been refined (Reviewed in Krensky et al. 1990). Consequently, it was not until 1974, when Zinkernagel and Doherty discovered that T cell recognition required both foreign antigen and the body's own MHC complex (Zinkernagel and Doherty, 1974). The de novo and upregulated expression of MHC class II antigens within host cutaneous, intestinal and hepatic compartments is considered to be a diagnostic component of acute GVHD (see Target Organs, p. 24). MHC compatibility between donor and host remains essential to the long-term survival of patients following allogeneic BMT, and the continued implementation of BMT as a therapeutic option.

### Cytoreductive Therapy

Pre-transplant conditioning is used to: (1) promote graft survival by inducing immunosuppression through the elimination of host immunocompetent cells, (2) provide an anti-cancer effect, and (3) induce myeloablation to provide "room" for grafted cells. These goals are most often achieved by irradiation and the administration of chemotherapeutic agents (summarized up to 1963 by van Bekkum and de Vries 1967). In 1960, Beilby et al. provided the first evidence that chemotherapy could be used to perform allogeneic transplants (Beilby et al. 1960). A patient with Hodgkin's disease developed severe marrow hypoplasia after receiving aminochlorambucil, but an infusion of bone marrow from the patient's sister resulted in a 24% increase of donor erythrocytes 6 months post transplant.

By 1970, a series of animal and clinical studies developed a rationale for using cyclophosphamide (CY) as a preparative regimen for human allogeneic BMT (Santos, Owens

and Sensenbrenner 1964; Santos et al. 1970). Further murine and rat studies demonstrated the combined efficacy of busulphan (BU) and CY during human allogeneic BMT (Santos 1966a, b; Santos and Hagshenass 1968; Sensenbrenner et al. 1968; Santos and Tutschka 1974a, b; Tutschka and Santos 1975a, b; Tutschka and Santos 1977). Cyclophosphamide appeared to be an excellent immunosuppressive agent with anti-tumor properties, but did not appear capable of removing enough host cells to make "room" for the graft. In contrast, BU was lacking immunosuppressive capabilities but had excellent anti-tumor properties and appeared to remove enough cells to provide "room" for engraftment. The concept of "room" referred to the physical space required for the accommodation of transplanted cells and the non-immunological factors necessary to promote engraftment (Santos 1974). The use of cytoreductive chemotherapeutic drugs, such as BU and CY, remains a crucial part of the allogeneic BMT protocol.

#### Graft-vs.-Host Reaction, Secondary Disease, Runt Disease

The Graft-vs.-Host reaction was first described by James B. Murphy in 1916, fifteen years after Brown-Sequard and d'Arsonval attempted to use bone marrow to cure leukemia-induced anemia (Murphy 1916, Quine 1896). Murphy inoculated the chorioallantoic membranes of 7-day-old chicken embryos with fragments of spleen and bone marrow obtained from adult chicken donors. The inoculation induced a marked host splenomegaly as well as the development of varying sized whitish nodules on spleen and chorioallantoic membranes. Murphy attributed this immunologic process to stimulation of the host's spleen and the subsequent proliferation of host leukocytic elements in additional tissue sites (Murphy 1916). Murphy's preliminary observations were confirmed and extended by Danchakoff through an extensive histological analysis of the effects produced by grafting adult spleen cells to chorioallantoic membrane (Danchakoff 1918, 1920). She observed that the capacity to stimulate host mesenchymal tissues was confined to spleen, liver and marrow cells obtained

from a donor of the same species. Danchakoff favored the belief that proliferation of the host's spleen was induced by the blood-borne products of metabolism produced from viable transplanted cells. The observations by Murphy and Danchakoff formulated the definition of GVHR.

In 1955, Barnes and Loutit were first to report the development of an immunologic syndrome with lethal consequences that appeared unrelated to the primary cause of disease, termed "secondary disease" (Barnes and Loutit 1955). Lethally irradiated CBA mice given syngeneic spleen cells survived radiation injury. However, 9 out of 16 lethally irradiated CBA mice injected with A strain spleen cells died between 30 - 100 days post transplantation. Although the mice were recovering from radiation injury and marrow aplasia, an injection of allogeneic marrow induced mortality from a secondary disease that was characterized by severe diarrhea, weight loss, skin lesions and liver abnormalities (Barnes and Loutit 1955, Cohen, Vos and van Bekkum 1957). Trentin also demonstrated that mice given syngeneic bone marrow after TBI were provided with long-lasting protection and a minimum of complications (Trentin 1956). While the injection of allogeneic marrow into lethally irradiated mice resulted in weight loss, diarrhea, skin lesions and significant mortality between 20 - 100 days. Subsequently, the induction of this "secondary disease" syndrome was confirmed in rats, dogs, primates and man (studies compiled by van Bekkum and de Vries 1967). The severity and accelerated development of secondary disease was induced by increasing the number of lymphoid cells injected with bone marrow (Santos and Cole 1958). These observations provided evidence to support future acknowledgements of a GVHD mechanism.

In 1956, Billingham and Brent described a similar "secondary disease" as "runt disease" after conducting studies on the induction of tolerance using murine skin homografts

(Billingham and Brent 1957,1959). Newborn host CBA mice were intravenously injected with a spleen cell suspension obtained from an A strain murine donor. Mortality was low in the neonatally inoculated hosts and most recipients developed into normal adults tolerant of A skin. Yet, post-mortem examination revealed hypoplasia in most lymphoid organs. In other murine strain combinations, recipient mice stopped growing, became emaciated and frequently suffered from diarrhea. Although most of the affected mice died within a few days, some survived for a month or two in a chronically ill state. These mice were characterized by retarded growth and development, sparse abnormal-looking fur, varying degrees of lymphatic hypoplasia, erythematous desquamating dermatitis that produced a mincing gait, and focal necrosis of hepatic cells (Billingham and Brent 1957, 1959).

Three specific lines of evidence suggested that the "runt disease" described by Billingham and Brent resulted from a graft-vs.-host reaction: (1) the severity of the disease was directly proportional to the genetic disparity between donor and host strains, (2) the severity of the disease was heightened and accelerated if the spleen cells used in the donor inoculum were previously sensitized against the antigens of the intended recipient, and (3) the disease did not develop if spleen cells from an F<sub>1</sub> hybrid donor were injected into parental strain newborn mice (Billingham and Brent 1957,1959). Both secondary disease and runt disease appeared to be the result of immunologically competent cells within the donor inoculum reacting against foreign transplantation (MHC) antigens of the immunologically immature or immunocompromised host (Billingham and Brent 1957, 1959). Subsequent studies confirmed that secondary disease was immunologically equivalent to runt disease and both were eventually shown to be GVHD.

### Graft-vs.-Host Disease

The most life-threatening complication of allogeneic BMT is Graft-vs.-Host Disease (GVHD), which occurs in more than 80% of unrelated HLA-matched transplants with a 50% mortality rate. By 1966, several reports documenting the development of GVHD led Billingham to formulate the requirements for induction of GVHD: (1) the graft must contain immunologically competent cells, (2) the host must express tissue antigens that are absent in the graft donor, appear foreign to the donor, and are capable of antigenic stimulation, and (3) the host must be incapable of mounting an effective immunologic response against the donor graft (Billingham 1966-67).

By the early 1960's, Medawar had postulated that small lymphocytes were the immunologically competent donor cells necessary to induce GVHD, and Gowans was the first to prove this hypothesis (Medawar 1963, Gowans 1962). Gowans demonstrated that a suspension of thoracic duct lymphocytes, depleted of large lymphocytes by incubation overnight at 37° C, retained GVHD reactivity when injected into adult F<sub>1</sub> hybrid rats (Gowans 1962). McGregor expounded on Gowan's data by showing that bone marrow could generate the immunologically competent small lymphocytes capable of initiating a lethal graft-vs.-host reaction (McGregor 1968). In addition, McGregor was able to show that although bone marrow cells were incapable of directly producing GVHD, some bone marrow stem cells can become GVHD-inducing T cells after thymic influence. Subsequently, Owens and Santos provided quantitative data to show that various tissues displayed a greater ability to produce lethal GVHD in the cyclophosphamide mouse than others: peripheral blood > lymph node > spleen > marrow (Owens and Santos 1968). Cells isolated from the thymus were relatively inactive. These data extended and confirmed the earlier observations of Billingham and Silvers (Billingham and Silvers 1962).

A consistent manifestation of GVHD in all tested species was shown to be splenomegaly, which peaked 6 - 10 days after the injection of immunocompetent donor cells, and provided a quantitative assay to assess the severity of GVHD (Simonsen 1962). In 1962, Simonsen developed the spleen index assay to determine the degree of splenomegaly. Absolute spleen weights of recipient animals were compared to uninjected littermate controls, and relative spleen weights were determined by comparing spleen/body weight ratios. Spleen index was calculated for each recipient animal by dividing its relative spleen weight by the relative spleen weight for control littermates. An index of 1.0 indicated no change in spleen weight, whereas an index of 2.0 determined a doubling of spleen weight. The spleen index assay remains the most commonly used parameter to assess the development of GVHD in experimental models.

The most severe form of acute GVHD occurs when genetic disparity exists between donor and host, and a large number of mature T lymphoid cells are included in the donor inoculum. Evidence that GVHD is directly proportional to the presence of donor Thy 1<sup>+</sup> T cells was demonstrated by pretreating parental strain lymphoid cells with anti-Thy 1<sup>+</sup> antibody plus complement in H-2 different neonatal F<sub>1</sub> mice or adult irradiated F<sub>1</sub> mice (Cantor 1972, Sprent, von Boehmer and Nabholz 1975). Subsequently, many laboratories demonstrated that GVHD produced across MHC disparity was caused by mature T cells (Tyan 1973, Trentin and Judd 1973, Rodt, Thierfelder and Eulitz 1974, Muller-Ruchholtz, Wottge and Muller-Hermelink 1976, Onoe, Fernandes and Good 1980, Vallera et al. 1981).

Additional studies have indicated that lethal GVHD in irradiated adult mice can be elicited by multiple minor histocompatibility antigen differences as well as full MHC disparity (Korngold and Sprent 1978, Halle-Pannenko et al. 1978, Hamilton, Bevan and Parkman 1981,

O'kunewick et al. 1982). Korngold and Sprent treated marrow cells with anti-Thy 1.2 antibody and complement to deplete mature T cell populations while leaving pre-T cells intact. The transplantation of T-cell-depleted B10.BR marrow into allogeneic irradiated recipients across only minor histocompatibility differences failed to cause GVHD. Consequently, this study demonstrated that GVHD to minor antigens is produced by mature T cells contaminating donor marrow (Korngold and Sprent 1978).

The subset of mature T cell required to produce GVHD was determined by adding separate T-cell populations to the donor bone marrow. The first study to determine the role of T cell subsets in producing lethal GVHD across a full MHC barrier was conducted in rats (Mason 1981). Depletion of OX8<sup>+</sup> (Lyt-2<sup>+</sup>) (cytotoxic T) donor cells produced a population of W3/25<sup>+</sup> (helper T) cells that were very potent inducers of lethal GVHD. Although the transfer of purified OX8<sup>+</sup> cells produced a weaker but eventually lethal GVHD.

In a murine model, highly purified L3T4<sup>+</sup> and Lyt-2<sup>+</sup> T cell populations were produced using antibody combined with complement depletion and positive panning on antibody-coated plates. These purified populations indicated that both subsets were active during the induction of GVHD (Sprent and Schaefer 1985). Purified Lyt-2<sup>+</sup> T cells were fully capable of producing GVHD in murine models of allelic or mutant MHC class I differences (Korngold and Sprent 1985, Sprent et al. 1986). Additional studies using different strain combinations showed that Ly-2<sup>+</sup> cells consistently produced GVHD to minor histocompatibility antigens, while L3T4<sup>+</sup> were able to induce GVHD in only a minority of the same strain combinations. Consequently, Ly-2<sup>+</sup> T cells were characterized as the only mediators of anti-class I GVHD, and L3T4<sup>+</sup> T cells were characterized as the initiators of anti-class II GVHD. Both populations were capable of inducing GVHD in murine strain combinations with full H-2

genetic disparity (Korngold and Sprent 1983, 1987).

Further murine and human studies using MHC-matched marrow demonstrated that cytotoxic T cells directed against minor histocompatibility antigens were the initiators of GVHD. The identification of disparate minor histocompatibility antigens required MHC (H-2) priming and were shown to be MHC-restricted (Bevan 1975, Hamilton et al. 1981). Cytotoxic T cells directed at minor histocompatibility antigens were also detected in patients with acute GVHD following BMT (Goulmy et al. 1984). These T cells were cloned and used as typing reagents to identify 4 minor histocompatibility antigens. Data compiled from rat, murine and human studies have established that specific T cell subsets initiate the development of acute GVHD in response to disparate major and/or minor histocompatibility antigens.

### Immunosuppression

Immunosuppression is required to reduce the occurrence and severity of acute GVHD in all patients undergoing allogeneic BMT. Common methods of immunosuppression include the use of cyclosporine A (CsA) and methotrexate (MTX), as well as T cell depletion of the donor inoculum. Since donor T lymphocytes are acknowledged to initiate GVHD, immunosuppression is designed to block the activation of T cells or eliminate them.

Cyclosporine A. Cyclosporine A, a fungal metabolite, was introduced as an immunosuppressive drug in the 1970's. Initial reports suggested that established acute GVHD was lessened after the administration of CsA, but additional studies demonstrated that symptomatic acute GVHD did not respond to CsA administration (Powles et al. 1980, Tutschka et al. 1983). In contrast, CsA prevented the development of acute GVHD after allogeneic BMT in rats prepared with TBI or CY, and acute GVHD did not appear when the drug was



discontinued (Tutschka et al. 1979). In addition, acute GVHD may appear after the withdrawal of immunosuppressive drugs, such as CsA (Powles et al. 1980).

The mechanism of CsA is still not completely understood, but the drug appears to inhibit T cell activation. CsA has inhibited the proliferative response to: (1) concanavalin A in murine, rat and human studies (Leoni, Garcia and Allison 1978, Burckhardt and Guggenheim 1979, White et al. 1979, Larsson 1980), (2) to phytohemagglutinin in porcine, rat and human models (Leoni, Garcia and Allison 1978, Burckhardt and Guggenheim 1979, White et al. 1979,) and (3) pokeweed mitogen in humans (Leoni, Garcia and Allison 1978). Several studies have indicated that CsA inhibits the synthesis of interleukin-2, interleukin-2r, interleukin-3, interleukin-4, interferon-gamma, tumor necrosis factor-alpha, and potentially interleukin-1 mRNA at the transcriptional level (Elliot et al. 1984, Granelli-Piperno, Inaba and Steinman 1984, Granelli-Piperno, Andrus and Steinman 1986, Granelli-Piperno, Keane and Steinman 1988, Goldfeld et al. 1993). In addition to remarkable immunosuppressive effects, CsA appeared to promote a faster rate of engraftment and decreased the occurrence of mucositis (Atkinson et al 1983). Although the use of CsA is limited by the induction of severe nephrotoxicity (Barrett et al. 1982).

**Methotrexate.** Methotrexate is a folic acid antagonist with immunosuppressive and anti-neoplastic activity that may prevents the division and clonal expansion of activated T cells by deactivating activated macrophages or affecting the function of adenosine receptors. In 1970, Storb observed that the administration of MTX to irradiated dogs following syngeneic marrow 90% induced survival without the production of acute GVHD (Storb et al. 1970). In contrast, dogs that did not receive MTX post-transplant developed a 55% incidence of acute GVHD and underwent a 45% decrease in survival rate. As a result of these studies, clinical.

trials were conducted to determine the efficacy of MTX administration following BMT (Sullivan et al. 1986). Patients that did not receive MTX developed hyperacute GVHD with exacerbated infectious complications and poor graft function.

In 1983, Deeg et al. reported that there was no statistical difference between the immunosuppressive capabilities of CsA and MTX as compared to the development of GVHD or prolonged survival (Deeg et al. 1983). However, the survival rate in dogs following allogeneic BMT was increased from 6% with either CsA or MTX to 35% when the drugs were combined (Deeg et al. 1982). Subsequently, Storb et al. conducted a prospective randomized study in 48 patients with severe aplastic anemia to compare the single or combined use of CsA and MTX (Storb et al. 1986 a). Results showed that a combination of CsA/MTX significantly reduced the incidence of severe acute GVHD to 18% as compared to 53% for CsA or MTX alone. Similar results were obtained in patients with acute lymphoblastic leukemia, acute nonlymphoblastic leukemia, chronic myelocytic leukemia, or chronic granulocytic leukemia (Storb et al. 1986 b, 1988, 1989). Consequently, the combination of CsA and short-course MTX is considered standard protocol for acute GVHD prophylaxis following allogeneic BMT.

T cell depletion. In addition to post- transplant immunosuppression, the pre-transplant depletion of T cells from the donor inoculum has also been shown to prevent the development of acute GVHD. This concept worked well in murine studies conducted by Korngold and Sprent, and as a result several clinical transplantation centers incorporated a variety of techniques to eliminate T cells throughout the 1980's (Korngold and Sprent 1978). The techniques developed for T cell depletion included using anti-T-cell antibodies alone, in combination with heterologous or homologous complement, conjugated to immunotoxins, or combined with immunomagnetic beads (Vallera et al. 1981, Prentice et al. 1984, Martin et al.

1985, Apperley et al. 1986, Mitsuyasu et al. 1986, Atkinson et al. 1987, Filipovich et al. 1987, Vartdal et al. 1987). In addition, counterflow centrifugal elutriation, density fractionation, and differential agglutination with soybean lectin followed by rosetting with sheep erythrocytes were all T cell depleting methods that did not rely on the use of antibodies (Reisner et al 1981, O'Reilly et al. 1985, DeWitte et al. 1986, Lowenberg et al. 1986, Wagner et al. 1988).

The data compiled from clinical centers confirmed that the occurrence and severity of GVHD were significantly reduced using T-cell depleted allogeneic bone marrow transplants. However, these T-cell depleted transplants produced an increase in graft failure as well as leukemic relapse, and delayed immune reconstitution ( Prentice et al. 1982, Filipovich et al. 1984, Martin et al. 1985, 1988, O'Reilly et al. 1985, Trigg et al. 1985, Henslee et al. 1987, Maraninchi et al. 1987). The primary disadvantage of T-cell depleted marrow transplants in patients preconditioned with TBI was the severe prolonged immunoincompetence that resulted in a heightened susceptibility to opportunistic infection (Weiner and Dicke 1987). Eventually, it became apparent that the development of acute GVHD had a positive impact on the rate of engraftment and the elimination of malignant cells. These findings have compounded the necessity for defining the complex immunologic phenomenon of acute GVHD.

### Historical Summary

The number of allogeneic BMT's performed worldwide increased exponentially during the 1980's. In 1990 alone, over 4000 allogeneic transplants were estimated to have been completed. The standard contemporary protocol for conducting allogeneic BMT, requires the use of supralethal chemotherapeutic drugs and radiation in an attempt to "cure" the tumor-bearing host, which is followed by "immunologic rescue" from clinically-induced hematopoietic failure through the adoptive transfer of marrow stem cells from a healthy MHC-matched donor.

Bone marrow transplantation is now considered to be an accepted therapeutic option for patients with chronic myelogenous leukemia, aplastic anemia, severe combined immunodeficiency and oncologic disorders that are resistant to previous therapies. Patients under 40 who have an HLA-identical sibling donor and are transplanted for chronic myelogenous leukemia while in the chronic phase of disease, or those with acute lymphoblastic leukemia in remission are the most likely to enjoy disease-free survival. The establishment of an International Bone Marrow-Donor Registry has increased the availability of HLA-matched marrow from unrelated donors. However, the increased use of MHC-matched unrelated allogeneic BMT has focused attention on the immunobiologic complexities and consequences of GVHD, which remains the primary immunologic complication and leading cause of death following allogeneic BMT.

### Acute Graft-versus-Host Disease

#### Experimental Models

Murine vs. rat. The use of animal models has been critical to defining and understanding the pathogenesis as well as pathogenetics of GVHD. Although canine, porcine, rabbit, hamster, guinea pig, monkey, murine, rat and human models have been used to study the immunopathogenesis of GVHD, murine and rat models are the most extensively used. Proponents of the murine model rely on the availability of numerous inbred strains that allow for control over genetic variables. In addition, there is a wide variety of cellular and molecular probes readily available. In contrast, proponents of the rat model believe that the rat's intermediate size provides technical advantages over the murine model (Gill et al. 1989). Although there are fewer inbred strains available, the rat can provide large amounts of cells as well as serum, and relatively large internal organs can easily be assessed for histological and immunohistochemical studies.

Lewis/BN and Lewis/DA rat strain combinations are considered to be optimal rodent models for GVHD experimentation. In 1966, Elkins and Palm demonstrated that only rats with antigenic variability at the *Ag-B* locus of the major histocompatibility complex can elicit graft-versus-host reactions using spleen cells from unsensitized donors (Elkins and Palm 1966). Lewis, BN and DA rat strains all contain variant alleles of the *Ag-B* locus, and have at least one locus closely linked to the *Ag-B* site that codes for minor alloantigens (Marshak et al. 1977). In 1975, Atkins and Ford estimated the proportion of rat lymphocytes responsive to *Ag-B* antigens in the GVH reaction (Atkins and Ford 1975). Radioactively labeled parental and  $F_1$  thoracic duct lymphocytes were intravenously injected into  $F_1$  rats. The amount of labeled cells retained within recipient spleens allowed Atkins and Ford to calculate that approximately 12% of parental lymphocytes reacted to the products of one *Ag-B* haplotype. It was also estimated that 4.5-6.0% of donor T cells were specifically responsive to the recipient's *Ag-B* antigens. Additional studies using anti-idiotypic serum in Lewis and DA rats confirmed major and minor histocompatibility antigen disparity at the *Ag-B* locus (Binz and Wigzell 1975). Consequently, the Lewis/DA strain combination was used throughout this dissertation to investigate the immunohistopathology of acute GVHD.

Irradiated vs. parental  $\rightarrow F_1$  hybrid. The two most common experimental models used to induce GVHD incorporate total body irradiation and the intravenous injection of parental lymphoid cells into  $F_1$  ( $P \rightarrow F_1$ ) mice or rats. The irradiated protocol produces the classic radiation chimera by destroying the recipient's marrow stem cells and immune system prior to the intravenous injection of donor lymphoid cells. In the radiation chimera, weight loss and mortality are the primary assays used to determine the onset and severity of GVHD. Although, the development of well-defined histopathologies within lymphoid and nonlymphoid organs are also used to assess the severity of GVHD (Rappaport et al. 1979). The irradiated model is

used extensively because it is believed to duplicate the clinical setting.

In the  $P \rightarrow F_1$  model, the  $F_1$  host is tolerant of parental donor antigens and can not reject the injected donor cells. In contrast, the donor cells are stimulated by alloantigens expressed on  $F_1$  host cells which induces GVHD. The injection of more than  $100 \times 10^6$  donor lymphoid cells into  $F_1$  animals produces a GVHD that strongly resembles the disease induced in irradiated animals. The injection of fewer than  $20 - 60 \times 10^6$  donor lymphoid cells into  $F_1$  animals induces a weak GVHD that does not produce wasting or skin lesions. In the ( $P \rightarrow F_1$ ) model, the primary assays used to determine the onset and severity of GVHD are: (1) spleen index to determine the degree of splenomegaly (Simonsen 1962), (2) developing histopathology within GVHD target organs (see Target Organs p. 24), and (3) immunosuppression (Shearer and Pollisson 1980). Spleen index is used and reflects the donor-cell induced recruitment of host cells (Howard, Michie and Simonsen 1961, Fox 1962, Elie and Lapp 1977). Immunosuppressive assays are used often because the  $F_1$  immune system is intact prior to the injection of parental lymphocytes. The  $P \rightarrow F_1$  model makes it possible to study ongoing immunopathogenesis in direct relationship to the development of acute GVHD.

In either the irradiated or  $P \rightarrow F_1$  modes, it is disparity between major and minor histocompatibility antigens that determines the severity of graft-versus-host immune dysfunction (Rolink, Pals and Gleichmann 1983, Shearer and Levy 1983, Moser, Sharrow and Shearer 1988, Moser et al. 1987). Acute GVHD produced across disparate class I and II MHC antigens is characterized by the severe immune deficiency of T- and B-cell functions, the direct attack of donor cells on lymphohematopoietic tissues, and a reconstitution of the lymphohematopoietic system with donor-derived cells (van Eleven et al. 1981, Rolink et al. 1982, Via, Sharrow and Shearer 1987, Knobloch and Dennert 1988, Moser, Sharrow and Shearer 1988). Class II

disparity is characterized by the limited engraftment of donor cells, limited T-cell functional deficiency, polyclonal B-cell activation and production of autoantibodies (van Eleven et al. 1981, Rolink et al. 1982, van Rappard-van der Veen, Rolink and Gleichmann 1982, Rolink, Pals and Gleichmann 1983, Via, Sharrow and Shearer 1987, Knobloch and Dennert 1988). Neither class I nor minor histocompatibility disparity can produce an acute GVHD in the  $P \rightarrow F_1$  model (Rolink, Pals and Gleichmann 1983, Moser, Sharrow and Shearer 1988, Shearer and Levy 1983).

### Onset and Clinical Grading of GVHD

In both animal and human models, GVHD exists in acute and chronic forms. Acute GVHD usually develops within the first 100 days post transplantation and often precedes the onset of chronic GVHD in the following ways: (1) acute phase disease is not followed by the chronic form, (2) acute disease may gradually progress into the chronic phase (progressive GVHD), (3) acute disease may appear in remission for a length of time followed by the sudden onset of chronic disease (quiescent GVHD), or (4) chronic GVHD may appear in the absence of acute phase disease (de novo GVHD) (Sullivan 1981). The onset of GVHD is usually preceded by signs of engraftment, but occasionally GVHD may appear in the complete absence of engraftment (empty marrow, low peripheral blood cell counts). Consequently, clinical and histological characteristics are more definitive parameters of hematopoietic reconstitution than the onset of acute GVHD.

In 1974, Glucksberg et al. established a clinical grading system to assess the development of acute GVHD based on pathological and clinical parameters (Glucksberg et al. 1974). This grading system remains instrumental to the clinical management of allogeneic BMT patients, and classifies the severity of clinical symptoms from grades I - IV. Grade I consists of only skin pathology. The onset of extensive skin pathology, liver or intestinal tract symptoms,

and impairment of clinical performance, either alone or in any combination, advances the grade of acute GVHD from II - IV. Overall, the grade of acute GVHD profoundly affects a patient's prognosis following allogeneic BMT.

### Target Organs

Cutaneous GVHD. Skin, intestinal tract, and liver are the main target organs of acute GVHD. Cutaneous symptoms signal the onset of acute GVHD, and include itching, pain upon pressure, and retroauricular as well as palmoplantar erythema. More is known about the cutaneous histopathology of acute GVHD than any other target organ pathology because frequent biopsies can be taken to assess temporal changes throughout the disease without producing serious morbidity.

The clinical and histological grading of acute cutaneous GVHD have been classified as: (1) Grade I - Macularpapular rash on less than 25% of total body surfaces with basal cell vacuolization, (2) Grade II - Macularpapular rash on more than 25% of total body surfaces with basal cell vacuolization, and single necrotic keratinocytes that appear as mummified cells adjacent to satellite lymphocytes, (3) Grade III - Erythroderma with subepidermal clefts and numerous keratinocytes, and (4) Grade IV - Toxic epidermal necrolysis with necrosis of the entire epidermis and complete desquamation (Glucksberg et al. 1974). Consequently, epithelial necrosis is considered to be diagnostic of acute GVHD (Sale et al. 1977). In spite of the well-defined grading system, signs of acute cutaneous GVHD are difficult to distinguish from viral infections, and cytoreductive drugs, immunosuppressive therapy, allergic antibiotic reactions, or radiation damage (Sale et al. 1977).

Throughout the 1980's, several studies observed that class II MHC antigens,



normally found only on dendritic Langerhans cells, were expressed on keratinocytes throughout acute GVHD (Breathnach and Katz 1983, Volc-Platzer et al. 1988). In 1982, Lampert et al. were among the first to assess the expression of class II MHC antigens and determine the phenotype of lymphoid cells present within epidermal infiltrates (Lampert et al. 1982). Immunohistochemical analysis of skin biopsies taken from acute GVHD patients provided evidence that class II expression was observed on keratinocytes and dermal macrophages, while the population of dendritic Langerhans cells was significantly reduced. OKT8<sup>+</sup> (cytotoxic T) cells were the predominant phenotype within lymphoid infiltrates. These observations were later confirmed by Lever et al. during immunohistochemical studies on skin biopsies taken from acute GVHD patients (Lever et al. 1986). Furthermore, the class II antigen expressed on keratinocytes was shown to be synthesized by the keratinocytes themselves and not derived from donor lymphocytes or absorbed from host Langerhans cells (Breathnach and Katz 1983).

By 1986, several studies attempted to define the role of T cells observed within cutaneous lesions and establish their proximity to class II<sup>+</sup> keratinocytes. The expression of class II on keratinocytes appeared directly related to the presence of lymphocytic infiltrates containing activated T cells (Auböck et al. 1986). Both Ly-2<sup>+</sup> and L3T4<sup>+</sup> T cells were shown to be capable of initiating epidermal cell necrosis, while predominately L3T4<sup>+</sup> produced the lichenoid hyperplastic reaction common to acute GVHD (Piguet et al. 1987a).

In 1988, studies documented that interferon-gamma (IFN- $\gamma$ ) produced by activated donor T cells induced the de novo expression of class II on human epidermal keratinocytes (Dustin et al. 1988, Niederwieser et al. 1988). Subsequent immunohistochemical staining of human biopsies confirmed that IFN- $\gamma$  also upregulated the expression of intercellular adhesion molecule (ICAM-1), vascular cell adhesion molecule-1 (VCAM-1), and endothelial leucocyte

adhesion molecule-1 (ELAM-1) on epidermal keratinocytes (Dustin et al. 1988, Norton et al. 1991, Norton and Sloane 1991). In addition to upregulating class II and adhesion molecule expression, IFN- $\gamma$  also upregulated tumor necrosis factor-  $\alpha$  (TNF- $\alpha$ ) production by local macrophages (Collart et al. 1986). Piguet et al. have demonstrated that mice undergoing acute GVHD did not develop cutaneous lesions and had significantly reduced mortality rates after being treated with recombinant murine anti-TNF- $\alpha$  (Piguet et al. 1987b).

Intestinal GVHD. Diarrhea is a characteristic sign of acute GVHD in experimental animals and humans. In moderate GVHD, diarrhea is absent unless food is ingested, and anorexia becomes a prominent symptom. The most severe form of acute GVHD produces profuse watery diarrhea, protein loss, intestinal bleeding, mucosal denudation, edema of the intestinal wall, increasing pain and sepsis. Diarrheal fluid contains high concentrations of protein, cellular debris, and occult blood, resulting in a decrease of serum protein as diarrhea persists (Weisdorf et al. 1983). Acute GVHD most often affects the ileum and cecum, and viral infections may produce radiologic findings that mimic those produced by acute GVHD (Epstein et al. 1980, Snover et al. 1985, Jones et al. 1988).

The clinical grading of intestinal GVHD is defined as: (1) Grade I - no gut involvement, (2) Grade II - diarrhea 500-1000 mL/day and a mild decrease in clinical performance, (3) Grade III - diarrhea 1000-1500 mL/day and a marked decrease in clinical performance, and (4) Grade IV - diarrhea exceeding 1500 mL/day and an extreme decrease in clinical performance (Glucksberg 1974). In experimental animals early pathologic features include increased crypt cell mitotic activity, crypt lengthening and increased counts of intraepithelial lymphocytes as well as mucosal mast cells (Wall, Rosenberg and Reilly 1971, Elson, Reilly and Rosenberg 1977). Late pathological features include villus atrophy, increased

crypt cell turnover, crypt cell necrosis and the loss of mucosal lymphoid cells (Elson, Reilly and Rosenberg 1977, Mowat and Ferguson 1982, Snover et al. 1985).

Murine and rat studies have also determined that an upregulation of class II MHC antigens by enterocytes is another characteristic of acute GVHD (Mason, Dallman and Barclay 1981, Barclay and Mason 1982, Guy-Grand and Vassalli 1986). In control animals, class II MHC antigens were constitutively expressed at low levels on enterocytes although class II expression was absent on normal crypt cells. However, the development of acute GVHD upregulated class II expression on villus enterocytes and induced the de novo expression of class II on crypt cells (Barclay and Mason 1982, Dilly and Sloane 1987).

Three (C3H × DBA/2) F<sub>1</sub> murine models of acute GVHD were used to determine if T cell subsets induced enteropathy and upregulated class II MHC antigens throughout the development of acute intestinal GVHD (Guy-Grand and Vassalli 1986). CD4<sup>+</sup> T cells induced crypt hyperplasia and class II expression in irradiated recipients, while CD8<sup>+</sup> T cells induced histopathology in unirradiated adult and neonatal recipients. CD8<sup>+</sup> T cells infiltrated the mucosa more efficiently, while CD4<sup>+</sup> T cells were markedly increased within intraepithelial lymphocyte populations and induced hyperplasia of mucosal mast cells. Immunohistochemical studies of human rectal GVHD tissues following allogeneic BMT determined that the number of CD8<sup>+</sup> T cells increased in both lamina propria as well as epithelium, and class II MHC antigen expression increased on epithelial cells in 7 out of 8 GVHD patients (Dilly and Sloane 1987). In contrast to the increased number of CD8<sup>+</sup> T cells within human rectal tissues, the number of CD4<sup>+</sup> T cells remained the same.

The induction of class II MHC antigens on villus enterocytes and crypt cells,

appeared to be determined by the presence of activated donor T cells and the production of IFN- $\gamma$  (Mowat 1989). Although the number of intraepithelial lymphocytes was increased in (CBA  $\times$  BALB/c) F<sub>1</sub> mice with acute GVHD, the administration of anti-IFN- $\gamma$  reduced crypt hyperplasia. These results suggested that IFN- $\gamma$  production was required to produce GVHD-induced enteropathy. In addition to the corresponding effects of IFN- $\gamma$  in cutaneous and intestinal GVHD, TNF- $\alpha$  has also been implicated as an effector mechanism of GVHD-induced enteropathy (Piguet et al. 1987b). None of the GVHD-induced (B10  $\times$  CBA) F<sub>1</sub> mice injected with recombinant murine anti-TNF- $\alpha$  developed enteropathic lesions characteristic of acute GVHD.

Adhesion molecules also appear to play important roles in the induction of acute GVHD enteropathy. Rectal biopsies from GVHD patients showed de novo ICAM-1 staining on the luminal surface of glandular epithelium (Norton et al. 1992). Although this staining was sometimes focal and variable in intensity it was present in all GVHD biopsies. In contrast, ELAM-1 staining was observed only on vascular endothelial cells within the most affected areas of the mucosa. Similar to ELAM-1, VCAM-1 staining was significantly positive on mucosal vascular endothelium and staining increased in proportion to the severity of GVHD. The de novo and upregulated expression of class II MHC antigens, the presence of IFN- $\gamma$  and TNF- $\alpha$  induced histopathologies, the upregulation of adhesion molecules, and the extent of epithelial damage within cutaneous as well as intestinal organ compartments has suggested a common immunopathological pattern to acute GVHD.

Hepatic GVHD. Signs of cutaneous and intestinal GVHD precede the onset of hepatic involvement. Although over 80% of all patients develop hepatic dysfunction following allogeneic BMT, only half of hepatic disease is a direct result of acute GVHD (Reviewed by

McDonald et al. 1987). Chemotherapy, viral infections, drug-induced liver injury, bacteremia, and hypotension are all significant sources of hepatic damage post-transplant. GVHD-induced hepatic histopathology includes cholestasis, scattered hepatocellular necrosis and jaundice. Serum levels of alkaline phosphatase and total bilirubin are increased 20 times over normal limits, although serum hepatocellular enzymes are less elevated.

Clinical grading of hepatic GVHD is classified as: (1) Grade I - no liver involvement, (2) Grade II - bilirubin levels of 2 - 3 with a mild decrease in clinical performance, (3) Grade III - bilirubin levels of 3 - 15 with a marked decrease in clinical performance, and (4) Grade IV - bilirubin levels greater than 15 with an extreme decrease in clinical performance (Glucksberg 1974). Several studies have documented the progression of acute GVHD-induced liver histopathology. Clinical findings included mild nonspecific lobular hepatitis similar to viral or drug-induced hepatitis, and bile duct lesions were observed by light microscopy after 1-2 weeks of GVHD (Snover et al. 1984, Shulman et al. 1988). Bile duct lesions affected small septal as well as interlobular bile ducts, and were characterized by segmental destruction of the duct wall, irregular nuclear enlargement, and cytoplasmic swelling. As GVHD progressed, cholestatic changes of the acinus became more obvious and endothelial cells were destroyed.

Immunohistochemical studies have also been conducted to define the role of T cells, class II MHC antigen expression, and the presence of adhesion molecules throughout hepatic GVHD. Immediately post transplant the numbers of T8<sup>+</sup> and T4<sup>+</sup> cells were markedly reduced in portal areas. However, the development of acute GVHD caused an increase in T8<sup>+</sup> cells within portal tracts that did not exceed normal values, but were greater than post-transplant values (Dilly and Sloane 1985). Additional immunohistochemical studies have determined that class II MHC antigen expression was expressed on epithelial cells in 4 out of 5

patients (Norton, Al-Saffar, and Sloane 1992). Whereas no observable increase in ICAM-1, ELAM-1, or VCAM-1 staining occurred during hepatic GVHD.

Histopathologically, the 3 primary target organs of acute GVHD are characterized by the infiltration of lymphoid cells and epithelial destruction of cutaneous and mucosal barriers that facilitates the onset of lethal infections. Each of these organ systems demonstrates an increase in class II antigen expression and the numbers of CD8<sup>+</sup> or T8<sup>+</sup> cytotoxic T cells. In addition, cutaneous and intestinal GVHD depict elevated levels of IFN- $\gamma$  and TNF- $\alpha$  as well as ICAM-1, VCAM-1 and ELAM-1 adhesion molecules. These common histopathologic and immunologic features of acute GVHD have established criteria for assessing the role of other potential GVHD-affected target organs.

#### Interstitial Pneumonitis and Lymphocytic Bronchiolitis/bronchitis

Interstitial pneumonitis. Interstitial pneumonitis (IP) has been recognized as a major cause of morbidity and mortality following BMT since the 1970's (Neiman et al. 1973, Meyers et al. 1975). A larger proportion of patients receiving allogeneic HLA-matched nonidentical bone marrow develop interstitial pneumonitis than the collective populations of autologous or syngeneic transplant patients (46% vs. 27%) (Crawford and Hackman 1993). Interstitial pneumonitis occurs with an incidence of 30-80% and results in a fatality rate of 50-60%. Although 60% of all interstitial pneumonitis occurs in conjunction with cytomegalovirus (CMV), 30-45% can not be attributed to bacterial or viral infection and is considered to be idiopathic (Meyers, Flournoy and Thomas 1982). Overall, interstitial pneumonitis represents the second leading cause of death in 100-day survivors other than the recurrence of leukemia (Wingard, Santos and Saral 1985). Clinically, the symptoms of interstitial pneumonitis include diffuse radiographic infiltrates, fever, dyspnea, non-productive cough, and hypoxemia (Meyers, Flournoy

and Thomas 1982, Wingard et al. 1988, Weiner et al. 1986). Histologically, IP is characterized as widespread perivascular mononuclear cell cuffing extending into the alveolar septa (Yousem et al. 1990).

Clinical data have defined the main predictive factors of IP following allogeneic BMT to be: (1) prior cytomegalovirus infection of either the donor or recipient, (2) dose or dose-rate of lung irradiation, (3) sex-matching of the donor and recipient, (4) pre-transplant conditioning chemotherapy, (5) dose of bone marrow cells, (6) number of transfusions prior to transplant, (7) granulocyte transfusions post transplant, (8) immunosuppressive therapy, and (9) age of recipient (Appelbaum et al. 1982, Bortin et al. 1982, Meyers, Flournoy and Thomas 1982, Sloane et al. 1983, Weiner et al. 1986, Neiman et al. 1977, Weiner and Dicke 1987, Breuer et al. 1988). Although clinical and experimental studies have failed to determine if IP occurs as a direct result of acute GVHD, compiled data has suggested that three types of IP exist following allogeneic BMT: (1) radiation-induced IP, (2) CMV-induced IP, and (3) idiopathic IP.

The effects of radiation on the lung have been documented since the early 1970's (Van Den Brenk 1971). The primary effects of radiation-induced lung injury occurs within the replicative mechanisms of pulmonary cells and reflects the proportion of cells irreparably damaged or killed resulting in depopulation. Cell damage and depopulation are responsible for the exudative, vascular and cicatricial changes known as radiation pneumonitis. The turnover rate of alveolar cells shows a direct correlation to the latent period that precedes the onset of radiation pneumonitis. Depopulation of alveolar cells reduces the production of alveolar surfactant and inhibits phagocytic capabilities. The loss of surfactant incurs osmotic collapse between the alveolar-capillary interface allowing the passage of blood transudates and hemorrhage into the alveolar lumen with excessive desquamation of damaged alveolar cells.

Consequently, instantaneous epithelial and endothelial damage occurs after irradiation that is not clinically apparent until after a "latent" period of 2 - 3 months (Rubin et al. 1980). In addition, the early decrease of type II lamellar bodies, increased cell turnover rates, pulmonary hemorrhage, and the presence of hyaline membrane disease often confuse the diagnosis of radiation pneumonitis with acute GVHD (Piguet et al. 1989, Wojno et al. 1994).

There is also a direct relationship between the onset of interstitial pneumonitis and dose as well as dose-rate of irradiation used for pre-transplant conditioning (Keane et al. 1981, Barrett, Depledge and Powles 1983, Ringdén et al. 1983). Both LA F<sub>1</sub> and CBA murine models have shown that IP was produced from the synergistic effects of irradiation and acute GVHD (Lehnert, Rybka and Seemayer 1986, Down et al. 1992). These experimental studies have shown that radiation alone produced a "pneumonitis" which may occur concurrently with GVHD-induced IP. Consequently, irradiation was not incorporated into the experimental protocols of this dissertation.

Cytomegalovirus infection remains an serious risk factor to the long-term survival and success of allogeneic BMT patients. It is most often detected when acute GVHD is present in grades II - IV, and incurs a high rate of mortality because no effective treatment is available. Seropositivity of either donor or host is one of the primary risk factors in developing CMV-induced IP (reviewed in Meyers et al. 1975, reviewed in Paulin et al. 1986).

The vast clinical and experimental literature on CMV is outside the scope of this dissertation. However, several studies have shown that an interdependence exists between the onset of CMV, acute GVHD and interstitial pneumonitis. Grundy et al. injected adult nonirradiated (B10 × B10.A) F<sub>1</sub> mice with murine CMV and a low dose of parental cells



(Grundy et al. 1985). The severity of acute GVHD was significantly increased despite the dose of parental lymphoid cells and IP was the prominent histopathological lesion observed within lung tissues. Clinical data have also shown that the simultaneous presence of acute GVHD and CMV significantly increased the incidence and mortality of IP (Neiman et al. 1973, 1976, 1977, Meyers, Flournoy and Thomas 1980, 1982, Miller et al. 1986, Cordonnier et al. 1986).

Further research has shown that acute murine CMV augments the ability of parental spleen cells to induce GVHD (Via et al. 1988). Nonirradiated (B10 × B10.A) F<sub>1</sub> mice were used to determine whether murine CMV infection produces a synergistic effect with GVHD through donor or host components. Donor mice inoculated with murine CMV 3 days prior to transplantation showed a reduced capacity to induce a GVHD-CMV associated IP, while murine CMV infection of the recipients 3 days prior to injection of parental cells exacerbated the development of IP. In addition, (B10 × B10.BR) F<sub>1</sub> mice injected with  $20 \times 10^6$  B10.BR spleen cells and murine CMV developed a severe diffuse pneumonitis that was not observed with either spleen cells or CMV alone (Shanley et al. 1987). More than 80% of the cells obtained by BAL and characterized using multiparameter flow cytometric analysis were determined to be donor Thy 1.2<sup>+</sup> lymphocytes. In addition, 43% of BAL cells were L3T4<sup>+</sup> and 38% were Lyt 2<sup>+</sup>. Consequently, an influx of donor T lymphocytes was observed during the development of IP as a result of GVHD and CMV.

Lymphocytic bronchiolitis/bronchitis. Lymphocytic bronchitis (LB) may also be a consequence of acute GVHD (Beschoner et al. 1978). Lymphocytic bronchitis was characterized by the moderate to marked homogenous infiltration of small, darkly stained lymphocytes within the bronchial mucosa and submucosa. The basement membrane often appeared vacuolated, and the mucosa showed single-cell necrosis, a loss of ciliated cells, and a

decrease in the number of goblet cells. Hyperplastic regenerative mucosa with large basophilic irregular nuclei are often present within the upper respiratory tract, and squamous metaplasia may be evident (Beschoner et al. 1978, Yousem et al. 1990). Clinically, LB becomes evident as bronchopneumonia during acute GVHD of grades II -IV. Although LB is a serious complication of acute GVHD, it is not associated with CMV infection or a high rate of mortality. Pulmonary LB appears similar to the lymphocytic infiltration that occurs in the lamina propria causing mucosal necrosis during intestinal GVHD.

The exacerbation of IP by acute GVHD and CMV infection, has confirmed the need to eliminate all traces of CMV from any protocol designed to assess pulmonary histopathology as a direct result of acute GVHD. Furthermore, clinical and experimental studies incorporating irradiation and/or CMV infection have failed to determine the immunopathology of acute GVHD-induced "idiopathic" IP. Consequently, the characterization of acute GVHD-induced idiopathic IP and the development of a successful treatment to alleviate or control its onset remain critical to the future success of allogeneic BMT.

## CHAPTER III

### FLOW CYTOMETRIC ANALYSIS OF PULMONARY BRONCHOALVEOLAR LAVAGE AND COLLAGENASE-DIGESTED CELL SUSPENSIONS THROUGHOUT ACUTE LETHAL GRAFT-VS.-HOST DISEASE

#### Introduction

Graft-vs.-Host Disease (GVHD), a frequent and often lethal complication of allogeneic bone marrow transplantation (BMT), develops when donor T lymphocytes initiate an immune response to disparate host major and minor histocompatibility antigens (Korngold and Sprent 1990). However, depletion of T lymphocytes from the donor inoculum often abrogates engraftment and increases the rate of leukemic relapse (Weiden et al. 1981, Tutschka et al. 1987, Korngold and Sprent 1990). The acute form of GVHD incurs a high incidence of mortality and diagnosis remains difficult due to the complicating effects of pre-transplant conditioning regimens. Therefore, defining the immunopathologic consequences of acute GVHD remains fundamental to the clinical management of allogeneic BMT patients.

Pulmonary complications are a significant cause of mortality during acute GVHD. Many studies have implicated interstitial pneumonitis and lymphocytic bronchitis as the prevalent histopathologic elements of acute GVHD (Neiman et al. 1977, Beschorner et al. 1978, Sloane et al. 1983, Sullivan et al. 1986, Atkinson et al. 1991, Sloane and Norton 1993), but research has not determined a correlation between the onset of these histopathologies or their involvement throughout the development of a pulmonary syndrome that may be the direct result of acute GVHD. Previous studies have had difficulties discerning the initial cause of these complications due to the use of chemotherapeutic agents, irradiation, immunosuppressive drugs and overt infection. As a result, idiopathic interstitial pneumonitis has been implicated as a

direct consequence of acute GVHD but conclusive data has not been documented.

Bronchoalveolar lavage (BAL) is an invasive procedure commonly used to access the cells and non-cellular components present on the epithelial surface of alveoli that are representative of ongoing inflammatory and immunological responses within the lower respiratory tract (Hunninghake et al. 1979, Reviewed by Reynolds 1987). Prior to the availability of monoclonal antibodies, differential counts of Wright-Giemsa-stained cytocentrifuge preparations provided the only means available to determine the phenotypes of cells within BAL samples. Today, BAL is routinely used in an attempt to diagnosis pulmonary infection, pathogenesis, allograft rejection and following bone marrow transplantation. Consequently, BAL and collagenase-digestion were used to determine if any variations in alveolar or parenchymal populations occurred throughout acute GVHD. Experimentally, BAL is used in conjunction with collagenase-digestion to produce mononuclear cell suspensions from pulmonary tissues.

In the present study, BAL and collagenase-digestion were conducted according to standardized methods outlined for obtaining the optimal number of viable mononuclear cells from normal rat lung tissues (Holt 1979, Holt et al. 1985). BAL procedures were conducted prior to collagenase-digestion on adult nonirradiated (DA × LEW) F<sub>1</sub> hybrid rats in the absence of chemotherapy, irradiation, immunosuppression and overt infection to detect phenotypic changes within alveolar and parenchymal compartments throughout acute lethal GVHD. BAL samples and collagenase-digests from control and GVHD-induced rats were incubated with a wide panel of mouse anti-rat monoclonal antibodies.

Although previous studies quantified the results of immunoperoxidase staining by manually counting 300 - 500 labeled BAL and collagenase-digested cells (Holt and Schon-

Hegrad 1987), the use of flow cytometric analysis (FACS) analysis has provided a quantitative method to measure phenotypic variations. Consequently, FACS analysis was used to determine if phenotypic variations occurred within BAL and collagenase-digests throughout acute GVHD.

## Materials and Methods

### Animals

Lewis (LEW:RT<sup>1</sup>), DA (RT1<sup>a</sup>) and (DA×LEW) F<sub>1</sub> hybrid rats were bred in the animal care facility at Loyola University Stritch School of Medicine. Acute, lethal GVHD was induced in 8 - 12 week old nonirradiated (DA × LEW) F<sub>1</sub> rats by the intravenous injection of 1×10<sup>6</sup> DA lymphoid (spleen and lymph node) cells/gram body weight as previously described (Clancy and Mauser 1981). All F<sub>1</sub> animals injected with parental DA lymphoid cells developed classic signs of acute systemic GVHD by day 14, and 100% morbidity as well as mortality by day 21.

To establish a control group, the lungs were excised on days 3 and 7 from 4 (2 animals per time point) noninjected F<sub>1</sub> rats, 4 GVHD-induced F<sub>1</sub> rats, and 4 F<sub>1</sub> animals intravenously injected with 1×10<sup>6</sup> F<sub>1</sub> lymphoid cells/gram body weight. All F<sub>1</sub> animals were matched to litter and sex. Histological and quantitative data confirmed that there were no differences between noninjected and syngeneically-injected F<sub>1</sub> animals compared on days 3 and 7. In addition, the pulmonary histopathology present by day 7 in GVHD-induced F<sub>1</sub> animals was absent in both noninjected and syngeneically-injected F<sub>1</sub> groups. Therefore, noninjected adult, nonirradiated F<sub>1</sub> hybrid rats were used as controls throughout this study.

Noninjected F<sub>1</sub> control and GVHD-induced animals were killed by ether overdose. GVHD animals were killed on days 3, 7, 10, 14, and 15 - 21 (5 animals per time point)

following injection. GVHD animals were matched to each other and corresponding controls by litter and sex when possible. All animal manipulations were approved by the Institutional Animal Care and Use Committee of Loyola University Chicago.

### Lung Preparation

One control and one GVHD-induced  $F_1$  rat were killed for BAL and collagenase digestion per surgical session. The rats were placed ventral side up on a small metal rack tilted at a  $45^\circ$  angle within an  $8 \times 10$  pyrex container. Suture (3.0) was tied around each front limb at the distal joint and then to the metal rack. An incision was made horizontally along the distal edge of the diaphragm, then from the diaphragmatic border through the rib cage to the clavicle on each side, and horizontally from clavicle to clavicle. The frontal chest plate consisting of ribs and sternum was carefully removed so as not to disturb any thoracic organs. The descending aorta was severed above the diaphragm and a 50 cc syringe filled with PBS chilled to  $4^\circ\text{C}$  was attached to a 22 gauge butterfly needle placed within the right atrium. PBS was injected until the pulmonary vasculature was flushed and the lung tissue turned white.

### Bronchoalveolar Lavage

After perfusion with PBS, the lungs with heart and trachea attached were removed from the rat by the distal end of the trachea. A 16 gauge needle was inserted approximately 2" into one end of a 3" length of 3 mm dialysis tubing. The other end of the tubing was cut on a  $45^\circ$  angle. This tubing-needle apparatus provided an endotracheal device that was inserted within the trachea until the beveled end of the plastic tubing was just above the tracheal bifurcation. The endotracheal device was tied in place using 3.0 cuticle suture. The lungs, heart, and inserted endotracheal device were placed within a small clear plastic specimen bag with a ziploc edge. The ziploc edge was sealed around the protruding endotracheal device, and

the ziploc bag, containing the lungs, was placed within the circular depression of a poached egg tray and angled at 45° within the 8 × 10 pyrex container. The lung-filled ziploc bag was anchored to the plastic poached egg tray using hemostats. A 10 cc syringe was filled with Hanks Balanced Salt Solution (HBSS) warmed to 37° C containing 0.4% Lidocaine as previously described (Rabinovitch and DeStefano 1976, Holt 1979). The syringe was attached to the endotracheal device and 10 cc of HBSS/Lidocaine was slowly injected until the lungs were fully expanded but without any surface leakage. The HBSS/Lidocaine was kept within the lung for 2 minute increments before the syringe was detached and the fluid allowed to drain by gravitational force into 50 cc conical tubes. The lungs were not manipulated by hand at any time. This process was repeated until 100 cc of HBSS/Lidocaine had been injected and the subsequent BAL fluid was collected.

After BAL procedures were completed, the lungs were removed from the ziploc bags and the heart as well as bronchi were discarded. The BAL fluid was layered over Lymphocyte Separation Medium ® and centrifuged for 30 minutes at 1800 RPM. The buffy coat was removed after centrifugation and washed 3 times in HBSS.

#### Homogenization vs. Collagenase Digestion

To ensure that collagenase-digestion provided optimal cell yields, experiments were conducted to determine the difference between homogenization and collagenase-digestion to obtain viable cell suspensions from spleens of F<sub>1</sub> rats. Another preliminary experiment used various lots of secondary mouse anti-rat IgG Fab<sup>2</sup> fragments conjugated to FITC on homogenized as well as collagenase-digested spleen, collagenase-digested lung, and BAL cell suspensions to assess the number of cells obtained as well as mean fluorescence intensity (MFI) (Table 1). An additional experiment was conducted using propidium iodide to remove

dead cells during FACS analysis (Table 2). Further preliminary studies labeled collagenase-digested spleen and homogenized spleen tissues with 5 monoclonal mouse anti-rat antibodies to demonstrate that collagenase-digestion was an optimal technique for obtaining parenchymal lung cell suspensions for FACS analysis (Tables 3 and 4). The data provided from these 4 assays determined that collagenase-digestion in conjunction with propidium iodide assured an optimal number of viable cells as well as receptors, and appeared more effective than homogenization.

#### Collagenase digestion

The whole lung lobes were blotted dry, weighed and separated into .9 g increments that were sliced into 1mm thick sections using a razor blade on dental wax. The sectioned lungs were placed into small glass mixing flasks and plastic coated stirring rods that had previously been cleaned with an ammonium hydroxide/ethanol solution for 24 hours prior to coating each flask and stirring rod with liquid Silicone (Sigma). The .9 grams of sliced lung tissue was placed into a siliconized flask with 32.43 mg of Type I Collagenase (150 U/ml), 43  $\mu$ l of DNase (50 U/ml), and 30 ml of PBS. The flasks were placed on stir plates within an incubator at 37° C for 90 minutes. After collagenase digestion was completed the mixture was layered over Lymphocyte Separation Medium ® and centrifuged at 1800 RPM for 30 minutes. The buffy coat was removed and washed 3 times in HBSS. The BAL and collagenase-digested cell suspensions were counted using Trypan Blue Exclusion, resuspended at a concentration of  $1 \times 10^6$  cells/ml chilled to 4° C. Each flask and stirring rod was cleaned overnight with an ammonium hydroxide/ethanol mixture and re-siliconized the next day.

#### Antibody Labeling for Flow Cytometric Analysis

All the antibodies used for labeling (Table 5) were diluted in PBS with 5% fetal calf



serum (FCS) to a final concentration of 1:100. One hundred microliters of BAL and collagenase-digested cell suspensions were added to individual wells of a microtiter plate. One hundred microliters of each antibody were added to corresponding rows of cell suspensions. One row received only 100  $\mu$ l of PBS to serve as a control for nonspecific staining. The mononuclear cell/antibody suspensions were incubated for one hour at 4° C. After incubation, the plate was washed 3 times in PBS to prepare for addition of 2° antibody. Fab<sup>2</sup> fragments of mouse anti-rat IgG conjugated to fluorescein (Cappel, Organo Technic Corp., Westchester, PA) noted as heavy and light chain specific was used as 2° antibody. One hundred microliters of 2° antibody diluted in PBS to a final concentration of 1:450 were added to each well and incubated for one hour at 4° C. After incubation, the plate was washed 3 times in PBS, and 100  $\mu$ l propidium iodide diluted in PBS to a final concentration of 1:100 were added to each well of the plate just prior to FACS analysis.

## Results

### Body Weight, Lung Weight, Lung Index

Body weights, lung weights and lung indices were calculated for all control and GVHD animals (Tables 6 - 8). All animals were matched to sex and age when possible. Lung indices were calculated using the formula for spleen index (Simonsen 1962). The average lung index for day 7 (N = 3) was 1.47, for day 10 (N = 1) was 1.5, and for day 14 (N = 3) was 1.81. The percent difference between averaged day 7 and day 14 lung indices demonstrated an increase of 23.13 % which reflected a decrease in body weight. Lung weights averaged 2.7 g regardless of sex or weight differences.

### Cell Yields From Parenchymal Collagenase Digests and BAL Fluid

Although lung weights remained similar regardless of sex or weight differences, large fluctuations occurred within the cell yields obtained from day 7 collagenase digests.

Control male rats consistently produced more viable mononuclear cells from collagenase-digested tissues as well as BAL samples on days 7 and 10 than corresponding female GVHD animals (Tables 9 - 12). However, cell yields obtained from the collagenase-digestion of female GVHD animals on day 14 were higher than control values regardless of sex (Table 13). BAL samples from the same animals did not show a consistent trend (Table 14). There may be a direct correlation between relative increases or decreases within BAL and collagenase-digested cell yields. An increased number of harvested BAL cells appear to accompany decreased parenchymal yields, while decreased BAL yields correspond to an increased number of parenchymal cells.

#### FACS Analysis of Parenchymal and BAL Cells

The initial testing of collagenase-digests and BAL cells was conducted using a final concentration of 2° antibody at 1:150. However, this dilution provided an excess of non-specific staining and was retested to determine an optimal concentration of 1:450. Although each monoclonal antibody labeled pulmonary BAL or collagenase-digested cell suspensions, at no time were the values obtained from FACS analysis consistent among control or GVHD animals (Tables 5, 15 - 19).

#### Discussion

FACS analysis was used to assess the phenotypic variations within BAL and collagenase-digested cell suspensions taken from adult nonirradiated (DA × LEW) F<sub>1</sub> hybrid rats throughout acute GVHD. Although the number of viable gated cells present within GVHD populations differed from those present in control cell suspensions, data were inconsistent for all animals and time points tested. However, there appeared to be a direct relationship between the number of cells obtained via BAL and collagenase-digestion. This correlation suggested that the process of BAL did not only recover mononuclear cells from the alveolar space, but

also harvested mononuclear cells from parenchymal tissues. Consequently, our results demonstrated that neither antibody-labeled BAL fluid nor collagenase-digested cell suspensions were capable of defining the onset, time course, anatomical location or severity of GVHD-induced pulmonary histopathology. Therefore, the present study was extended to include histological and immunohistochemical analysis.

Other reports comparing immunohistochemical analysis of transbronchial biopsies to FACS analyzed BAL fluid support our conclusions. These studies indicate that BAL alone may be used to detect non-specific pathology or infection, although a combination of BAL and transbronchial biopsy provided more accurate results (Reviewed by Heurlin et al. 1989). In addition, BAL can not be relied upon to diagnose grades of allograft rejection or acute GVHD (Milburn et al. 1988, Leskinen et al. 1990, Reviewed by Shennib and Nguyen 1991).

TABLE 1

EFFICACY OF HOMOGENIZATION VS. COLLAGENASE  
DIGESTION AS DETERMINED BY USING DIFFERENT  
LOTS OF SECONDARY ANTIBODY

Cell Suspensions	Percent Gated Cells	Mean Fluorescence Intensity
Homogenized Spleen (O)	2.1	92.44
Homogenized Spleen (M)	3.7	118.68
Homogenized Spleen (N)	6.9	485.34
Collagenized Spleen (N)	9.4	261.99
Collagenized Lung (N)	12.6	214.73
BAL (N)	7.0	412.36

Old Secondary Antibody Staining with High Background (O)

Secondary Antibody Obtained from Dr. Schneider (M)

Replacement Secondary Antibody from Cappel (N)

TABLE 2

EFFICACY OF HOMOGENIZATION VS. COLLAGENASE DIGESTION  
IN COMBINATION WITH PROPIDIUM IODIDE

Cell Suspensions	Percent Gated Cells	Mean Fluorescence Intensity	Propidium Iodide Average for 5 Antibodies
Homogenized Spleen (O)	12.6	835.46	15.1
Homogenized Spleen (M)	13.6	828.52	15.2
Homogenized Spleen (N)	14.0	823.37	12.5
Collagenized Spleen (N)	15.1	781.63	17.0
Collagenized Lung (N)	30.2	835.22	32.2
BAL (N)	35.3	817.89	36.6

Old Secondary Antibody Staining with High Background (O)

Secondary Antibody Obtained from Dr. Schneider (M)

Replacement Secondary Antibody from Cappel (N)

TABLE 3

EFFICACY OF HOMOGENIZATION VS. COLLAGENASE DIGESTION AS DETERMINED BY PRELIMINARY FLOW CYTOMETRIC ANALYSIS

Cell Suspensions	OX8		OX12		OX19		W3/25		ED1	
	% Gated	MFI	% Gated	MFI	% Gated	MFI	% Gated	MFI	% Gated	MFI
Homogenized Spleen	26.2	198.48	37.4	232.11	62.3	152.89	43.8	120.91	11.6	220.67
Collagenized Spleen	36.0	176.26	44.8	191.61	70.0	127.84	53.3	101.55	53.9	114.03
Collagenized Lung	47.2	159.02	30.4	164.46	59.5	130.32	53.9	114.03	23.9	157.60
BAL	12.4	412.36	33.5	183.64	14.8	314.29	13.9	271.78	18.9	294.29

% Gated = Percent Gated Viable Cell

MFI = Mean Fluorescence Intensity

TABLE 4

EFFICACY OF HOMOGENIZATION VS. COLLAGENASE DIGESTION  
AS DETERMINED BY PERCENT GATED DIFFERENCE AND  
MEAN FLUORESCENCE INTENSITY

Antibody-Labeled Spleen Cells	Percent Gated Increase	Mean Fluorescence Intensity Decrease
IgG only	27	46
OX8	28	12
OX12	17	18
OX19	11	17
W3/25	18	16
ED1	21	52

TABLE 5

FLOW CYTOMETRIC ANALYSIS OF CONTROL AND DAY 7 GVHD  
COLLAGENASE-DIGESTED CELL SUSPENSIONS

Antibody	5/16/91	7/9/91		8/6/91		8/27/91	
	C	C	G	C	G	C	G
Dilution 1:150				Dilution 1:450			
IgG	12.6	28.4	41.3	1.0	2.2	4.8	5.9
Dilution 1:100							
MOPC10				5.9	1.3	5.2	7.3
UPC21				5.1	1.5	5.0	7.1
OX6		62.0	75.6	30.1	29.8	39.8	44.1
OX8	47.2	60.0	66.0	51.2	23.2	39.6	32.4
OX12	30.4	47.5	53.6	24.8	21.7	27.6	34.0
OX19/52	59.5	29.3	73.9	54.0	38.9	40.9	48.9
OX39		44.8	55.0	11.6	6.2	14.2	21.1
OX41						36.3	44.7
OX42		60.0	69.2	36.5	31.8	36.9	46.9
W3/25	53.9	58.1	72.7	44.7	36.5	40.4	58.8
ED1	23.9	38.4	65.6	37.2	24.3	33.0	27.2
ED2			43.7	7.9	3.7	6.2	11.8

C = Control Rats

G = GVHD-Induced Rats



TABLE 6

BODY WEIGHT, LUNG WEIGHT AND LUNG INDEX OF CONTROL AND  
DAY 7 GVHD F<sub>1</sub> HYBRID RATS

	7/9/91		8/6/91		8/27/91	
	C (Female)	G (Female)	C (Male)	G (Female)	C (Male)	G (Female)
Body Weight (g)	238.7	233.6	368.8	224.5	378.0	203.0
Lung Weight (g)	2.8	2.5	2.7	2.8	2.9	2.9
Lung Index	0.92		1.64		1.84	
Date of Birth	2/19/91		4/9/91		6/2/91	

C = Control Rats

G = GVHD-Induced Rats

TABLE 7  
 BODY WEIGHT, LUNG WEIGHT AND LUNG INDEX  
 OF CONTROL AND DAY 10 GVHD  
 F<sub>1</sub> HYBRID RATS

	8/8/91	
	C (Male)	G (Female)
Body Weight (g)	359.0	204.0
Lung Weight (g)	2.9	2.4
Lung Index	1.5	
Date of Birth	5/13/91	

C = Control Rats

G = GVHD-Induced Rats

TABLE 8

BODY WEIGHT, LUNG WEIGHT AND LUNG INDEX OF CONTROL AND  
DAY 14 GVHD F<sub>1</sub> HYBRID RATS

	7/16/91		8/13/91		9/3/91	
	C (Male)	G (Female)	C (Male)	G (Female)	C (Male)	G (Female)
Body Weight (g)	235.0	188.0	361.0	193.5	360.0	163.7
Lung Weight (g)	2.1	2.7	3.0	2.9	2.8	2.7
Lung Index	1.55		1.88		2.00	
Date of Birth	2/19/91		5/13/91		6/2/91	

C = Control Rats

G = GVHD-Induced Rats

TABLE 9

CELL YIELDS OF CONTROL AND DAY 7 GVHD COLLAGENASE-DIGESTED  
CELL SUSPENSIONS

	7/9/91		8/6/91		8/27/91	
	C (Female)	G (Female)	C (Male)	G (Female)	C (Male)	G (Female)
Cell Yields (Millions)	4.0	8.0	27.6	16.5	17.8	16.0

C = Control Rats

G = GVHD-Induced Rats

TABLE 10

CELL YIELDS OF CONTROL AND DAY 7 GVHD BRONCHOALVEOLAR LAVAGE  
CELL SUSPENSIONS

	7/9/91		8/6/91		8/27/91	
	C (Female)	G (Female)	C (Male)	G (Female)	C (Male)	G (Female)
Cell Yields (Millions)	2.0	2.8	3.6	2.8	11.7	2.2

C = Control Rats

G = GVHD-Induced Rats

TABLE 11  
CELL YIELDS OF CONTROL AND DAY 10 GVHD  
COLLAGENASE-DIGESTED  
CELL SUSPENSIONS

	8/8/91	
	C (Male)	G (Female)
Cell Yields (Millions)	11.6	8.6

C = Control Rats

G = GVHD-Induced Rats

TABLE 12  
CELL YIELDS OF CONTROL AND DAY 10 GVHD  
BRONCHOALVEOLAR LAVAGE  
CELL SUSPENSIONS

	8/8/91	
	C (Male)	G (Female)
Cell Yields (Millions)	6.8	2.9

C = Control Rats

G = GVHD-Induced Rats

TABLE 13

CELL YIELDS OF CONTROL AND DAY 14 GVHD COLLAGENASE-DIGESTED  
CELL SUSPENSIONS

	7/16/91		8/13/91		9/3/91	
	C (Female)	G (Female)	C (Male)	G (Female)	C (Male)	G (Female)
Cell Yields (Millions)	7.5	28.2	30.8	51.1	45.3	50.4

C = Control Rats

G = GVHD-Induced Rats



TABLE 14

CELL YIELDS OF CONTROL AND DAY 14 GVHD BRONCHOALVEOLAR LAVAGE  
CELL SUSPENSIONS

	7/16/91		8/13/91		9/3/91	
	C (Female)	G (Female)	C (Male)	G (Female)	C (Male)	G (Female)
Cell Yields (Millions)	2.4	2.7	9.2	5.1	1.7	5.4

C = Control Rats

G = GVHD-Induced Rats

TABLE 15

FLOW CYTOMETRIC ANALYSIS OF CONTROL AND DAY 7 GVHD  
BRONCHOALVEOLAR LAVAGE CELL SUSPENSIONS

Antibody	5/16/91	7/9/91		8/6/91		8/27/91	
	C	C	G	C	G	C	G
Dilution 1:150				Dilution 1:450			
IgG	7.0	19.5	19.7	7.3	7.1	12.5	9.8
Dilution 1:100							
MOPC10				6.4	7.7	12.1	
UPC21				6.7	11.9	11.3	
OX6		34.6	47.3	11.8	24.1	32.9	20.9
OX8	12.4	25.2	31.1	13.1	26.8	18.3	16.8
OX12	33.5	49.6	50.1	15.6	31.9	40.4	29.4
OX19/52	14.8	28.5	38.6	17.9	20.3	25.5	5.0
OX39		19.2	23.7	11.0	12.2	16.3	2.6
OX41						63.9	67.0
OX42			37.1	22.0	32.5	35.2	28.6
W3/25	13.9		32.0	17.1	19.3	29.6	8.0
ED1	18.9		39.3	16.5	25.8	23.7	18.4
ED2				6.9	9.5	12.1	8.6

C = Control Rats

G = GVHD-Induced Rats

TABLE 16  
FLOW CYTOMETRIC ANALYSIS OF  
CONTROL AND DAY 10 GVHD  
COLLAGENASE-DIGESTED  
CELL SUSPENSIONS

Antibody	8/9/91	
	C	G
Dilution 1:450		
IgG	15.3	9.7
Dilution 1:100		
MOPC10	16.6	8.9
UPC21	15.8	12.1
OX6	46.6	50.8
OX8	52.4	40.5
OX12	34.7	41.8
OX19/52	57.7	55.4
OX39	28.3	29.4
OX41		
OX42	53.4	58.3
W3/25	58.0	63.0
ED1	49.1	43.9
ED2	20.2	17.8

C = Control Rats

G = GVHD-Induced Rats

TABLE 17

FLOW CYTOMETRIC ANALYSIS OF  
CONTROL AND DAY 10 GVHD  
BRONCHOALVEOLAR LAVAGE  
CELL SUSPENSIONS

Antibody	8/9/91	
	C	G
Dilution 1:450		
IgG	21.5	7.4
Dilution 1:100		
MOPC10	23.9	11.3
UPC21	23.5	17.7
OX6	45.3	26.1
OX8	34.3	34.3
OX12	51.2	28.4
OX19/52	50.3	59.1
OX39	30.7	20.7
OX41		
OX42	54.2	30.1
W3/25	49.4	48.7
ED1	42.6	43.7
ED2	23.1	14.0

C = Control Rats

G = GVHD-Induced Rats

TABLE 18

FLOW CYTOMETRIC ANALYSIS OF CONTROL AND DAY 14 GVHD  
COLLAGENASE-DIGESTED CELL SUSPENSIONS

Antibody	7/16/91		8/13/91		9/4/91	
	C	G	C	G	C	G
Dilution 1:150			Dilution 1:450			
IgG	18.9	23.5	3.7	2.4	12.7	6.6
Dilution 1:100						
MOPC10			3.6	3.0	13.6	6.6
UPC21			2.9	2.2	13.0	7.9
OX6	39.3	86.0	30.3	58.8	45.3	77.1
OX8	59.7	44.4	33.2	34.5	46.0	31.0
OX12	35.3	36.8	26.2	23.9	39.7	24.0
OX19/52	60.6	86.1	34.0	58.5	50.1	78.5
OX39		49.5	9.9	9.7	23.9	29.0
OX41					48.4	28.2
OX42		45.9	25.4	30.1	46.2	32.8
W3/25	53.9	84.7	30.9	58.9	47.6	80.7
ED1	23.9	82.2	18.5	33.8	40.7	63.4
ED2		55.7	5.9	9.5		

C = Control Rats

G = GVHD-Induced Rats

TABLE 19

FLOW CYTOMETRIC ANALYSIS OF CONTROL AND DAY 14 GVHD  
BRONCHOALVEOLAR LAVAGE CELL SUSPENSIONS

Antibody	7/16/91		8/13/91		9/4/91	
	C	G	C	G	C	G
Dilution 1:150			Dilution 1:450			
IgG	10.4	8.5	6.0	3.9	7.4	17.1
Dilution 1:100						
MOPC10			6.5	4.5	7.0	17.2
UPC21			5.8	3.7	7.5	16.2
OX6	21.3	27.6	26.1	27.8	23.8	53.6
OX8	14.5	12.4	11.1	13.4	13.7	28.3
OX12	21.4	45.5	26.3	30.3	28.5	38.2
OX19/52	23.3	16.3	14.2	25.0	20.9	53.7
OX39		9.6	16.6	6.2	9.1	24.4
OX41					67.6	41.3
OX42	29.1	39.6	26.3	32.6	31.7	46.8
W3/25	20.4	16.0	13.7	32.0	22.9	57.8
ED1	25.6	23.0	14.6	29.6	18.4	44.2
ED2			6.0	7.9		

C = Control Rats

G = GVHD-Induced Rats

## CHAPTER IV

### INTERSTITIAL PNEUMONITIS AND LYMPHOCYTIC BRONCHIOLITIS/BRONCHITIS AS A DIRECT RESULT OF ACUTE LETHAL GRAFT-VS.-HOST DISEASE DUPLICATE THE HISTOPATHOLOGY OF LUNG ALLOGRAFT REJECTION

#### Abstract

Pulmonary complications are often lethal components of acute Graft-vs.-Host Disease (GVHD). Although interstitial pneumonitis and lymphocytic bronchitis have been implicated as elements of acute GVHD, previous studies have not determined a correlation between the onset of these histopathologies or their contribution to a pulmonary syndrome that may occur as a direct result of acute GVHD. The present study used the adult, nonirradiated (DA × LEW) F<sub>1</sub> hybrid rat in the absence of chemotherapy, immunosuppressive drugs or overt infection to study these aspects of pulmonary pathology during acute GVHD. F<sub>1</sub> animals were intravenously injected with  $1 \times 10^6$  DA parental lymphoid cells/gram body weight which produced 100% morbidity and mortality by day 21. Neither syngeneically injected nor noninjected F<sub>1</sub> control animals contained any observable or measurable histopathology. In addition, GVHD and control tissues did not contain bacterial, fungal, or CMV contamination as determined by specific tissue and immunohistochemical staining. GVHD animals were killed on days 3, 7, 10, 14, and 15 - 21 following injection. Four micron, whole lobe tissue sections were stained with H&E, and histologic alterations within predetermined tissue sites were quantified using light-microscopic Image Analysis. Alveolar septal widths and perivascular infiltrate volume densities were increased significantly above controls by day 7, and reached 2.4 and 2.6 fold increases respectively by day 21. This data corroborated the development of an interstitial pneumonitis and lymphocytic bronchiolitis/bronchitis that duplicated the histopathology of lung allograft rejection. The discovery of pulmonary pathology corresponding to lung allograft rejection during

acute GVHD in the adult F<sub>1</sub> rat implicates the lung as a potential target organ.

### Introduction

Graft-vs-Host Disease (GVHD), a frequent consequence of allogeneic bone marrow transplantation (BMT), develops when donor T lymphocytes initiate an immune response to disparate host major and minor histocompatibility antigens (Korngold and Sprent 1990). However, the depletion of T lymphocytes from the donor inoculum often abrogates engraftment (Korngold and Sprent 1990). Therefore, defining the immunopathologic consequences of acute GVHD is fundamental to the clinical management of allogeneic BMT patients.

The pulmonary complications of GVHD are consistently associated with an increase in morbidity and mortality. However, the initiation, progression and components of acute GVHD within the lung remain ill-defined and controversial. Many studies have implicated interstitial pneumonitis and lymphocytic bronchitis as prevalent elements during acute GVHD (Atkinson et al. 1991, Sloane and Norton 1993, Sloane et al. 1983, Beschorner et al. 1978, Neiman et al. 1977, Sullivan et al. 1986, Stein-Streilein et al. 1981), but these studies have not determined a correlation between the onset of these histopathologies or their involvement throughout the development of a pulmonary syndrome that may be the direct result of acute GVHD. In contrast, several well-defined respiratory disorders are considered clinical manifestations of chronic GVHD (Stein-Streilein et al. 1981, Bradstock et al. 1984, Holland et al. 1988, Roca et al. 1982, Ralph et al. 1982, Atkinson et al. 1984, Atkinson et al. 1989, Wyatt et al. 1984, Raschko et al. 1989). Some studies suggest that interstitial pneumonitis is characteristic of chronic GVHD (Sullivan et al. 1986, Piguet et al. 1989, Perreault et al. 1985, Wingard, Santos and Saral 1985). However, interstitial pneumonitis associated with chronic pulmonary disease is accompanied by fibrotic changes that are absent throughout the acute phase of GVHD.



We have used the adult, nonirradiated (DA  $\times$  LEW)  $F_1$  hybrid rat (Clancy and Mauser 1981) to investigate the possibilities that: (1) a pulmonary syndrome which duplicates the histopathology of lung allograft rejection develops as a direct result of acute GVHD, (2) interstitial pneumonitis and lymphocytic bronchiolitis/bronchitis are integral components of this syndrome, and (3) the lung is an important target organ of acute GVHD. This animal model, based on the injection of parental lymphoid cells into  $F_1$  adults, consistently produced a systemic GVHD that paralleled the sequential organ involvement observed in allogeneic BMT patients. In addition, this model ruled out the influence of irradiation, chemotherapy, immunosuppression, and overt infection. Although irradiation has been incorporated into the majority of animal studies investigating GVHD, the present nonirradiated model omitted the primary lesions of epithelial and endothelial damage that accompany irradiation prior to experimentation (Rubin et al. 1980, Law, Ahier and Coultas 1986, Gross 1977, Travis 1980, Phillips 1966, Down 1986, Keane, Van Dyk and Rider 1981, Barrett, Depledge and Powles 1983, Kurohara and Casarett 1972, Van Den Brenk 1971), as well as the exacerbation of GVHD following irradiation (Down et al. 1992, Lehnert, Rybka and Seemayer 1986, Meyers, Flournoy and Thomas 1982).

### Materials and Methods

#### Animals

Lewis (LEW:RT<sup>1</sup>), DA (RT1<sup>a</sup>) and (DA $\times$ LEW)  $F_1$  hybrid rats were bred in the animal care facility at Loyola University Stritch School of Medicine. Acute, lethal GVHD was induced in 8 - 12 week old nonirradiated (DA  $\times$  LEW)  $F_1$  rats by the intravenous injection of  $1 \times 10^6$  DA lymphoid (spleen and lymph node) cells/gram body weight as previously described (Clancy and Mauser 1981). All  $F_1$  animals injected with parental DA lymphoid cells developed classic signs of acute systemic GVHD by day 14, and 100% morbidity as well as mortality by day 21.

To establish a control group, the lungs were excised on days 3 and 7 from 4 (2 animals per time point) noninjected  $F_1$  rats, 4 GVHD-induced  $F_1$  rats, and 4  $F_1$  animals intravenously injected with  $1 \times 10^6$   $F_1$  lymphoid cells/gram body weight. All  $F_1$  animals were matched to litter and sex. Histological and quantitative data confirmed that there were no differences between noninjected and syngeneically-injected  $F_1$  animals compared on days 3 and 7. In addition, the pulmonary histopathology present by day 7 in GVHD-induced  $F_1$  animals was absent in both noninjected and syngeneically-injected  $F_1$  groups. Therefore, noninjected adult, nonirradiated  $F_1$  hybrid rats were used as controls throughout this study.

Noninjected  $F_1$  control and GVHD-induced animals were killed by ether overdose. GVHD animals were killed on days 3, 7, 10, 14, and 15 - 21 (6 animals per time point) following injection. GVHD animals were matched to each other and corresponding controls by litter and sex when possible. All animal manipulations were approved by the Institutional Animal Care and Use Committee of Loyola University Chicago.

### Histology

The heart, lungs and trachea were removed intact and individual lobes were severed from the right mainstem bronchi. The left lung lobe was used for immunohistochemical analysis. Each right lung lobe was placed in 10% buffered formalin. Whole spleens and kidneys were dissected as controls for histological preparation and staining.

All tissues were prepared for routine paraffin sectioning. Each lobe was sectioned at 4  $\mu\text{m}$  along an anterior-posterior frontal plane at three differing tissue layers. A minimum of 20 floating sections per tissue block were mounted on Superfrost Plus slides (Fisher, Pittsburgh, PA). Four micron, frontal anterior-posterior sections of spleens and kidneys were also

prepared.

In addition to H&E staining, all tissues were tested with Brown-Brenn Gram and Grocott's Methenamine Silver stains to detect the presence of bacteria and fungi, respectively. Immunohistochemical staining for cytomegalovirus was conducted using a combination of two monoclonal mouse anti-human antibodies, DDG9 and CCH2 (Dako, Carpinteria, CA) (Wirgart et al. 1990, Niedobitek et al. 1988). Tissues were randomly selected from animals killed on days 0 (control), as well as 7, 14, and 18 days following injection to rule out the presence of infection. All tissues were devoid of viral, fungal or bacterial contamination.

#### Grading of Histopathology

The grading system used throughout this study followed previously published guidelines used to classify the severity and progression of lung allograft rejection (Yousem et al. 1990).

#### Image Analysis

Image analysis was accomplished using NIH Image installed on an Apple IICx computer interfaced to a Leitz (Optische Werke; Wetzlar, Germany) microscope using a Scion Image Capture Board (Scion Corp.; Frederick, MD) and a MOS Javelin Solid State video camera (Javelin Electronics; Torrance, CA). All images were digitized at a magnification of 25X. Prior to each session, the microscope lamp was turned on for 30 minutes to stabilize the illumination source. Uniformity of the optical system was enhanced by automatically subtracting a blank field from a part of the slide not containing tissue with the illumination adjusted to an average pixel value of 127 on the Look-Up-Table (LUT). The optical density corresponding to specific tissue components was 148 - 238 on the LUT as determined by preliminary analyses of

random sections.

A grid was designed to provide random, systematically reproducible tissue sites for quantification by image analysis. The grid pattern was superimposed on the center of each H&E-stained lung section. Points along the grid pattern were 80  $\mu\text{m}$  apart and covered the entire tissue section without producing points outside the borders of the section. If a grid site did not contain measurable tissue it was not used.

A total of 36 animals (6 animals per time point) was used in this study. Five random, systematically reproducible tissue sites were measured per tissue section, using the grid and selection criteria described above. To quantitate alveolar septal width, 6 equidistant length measurements perpendicular to the long axis were taken along the entire selected alveolar septae. To quantitate the volume density of perivascular infiltrates, circumferential and area measurements were obtained for the lumen, intima, and adventitial limiting plate of selected pulmonary vessels. The final volume density of the adventitial space was based on the optical density of perivascular infiltration as calculated by the LUT values described above.

Mean values of the measurements obtained for alveolar septal width and perivascular infiltrate volume density were calculated for each tissue section. The final means from each animal were grouped according to the parameter measured and time point tested. Differences between the overall, cumulative means derived from each parameter and time point were tested for statistical significance using a one-way Analysis of Variance and Tukey post-hoc analysis (Spatz and Johnston 1984).

## Results

### Histology

Neither syngeneically-injected F<sub>1</sub> nor noninjected F<sub>1</sub> control tissues contained any observable or measurable histopathology. Day 3 GVHD lung sections were also normal (data not shown). Therefore, all control and day 3 GVHD animals corresponded to Grade 0 lung allograft rejection criteria (Yousem et al. 1990). The alveolar septae at both time points were normal in width and cellularity. Alveoli were free of hemorrhage, cellular debris and elevated numbers of macrophages. The perivascular adventitial space was delineated by an intact limiting plate (Yousem et al. 1992), and filled with loose connective tissue that contained minimal cellularity. Bronchiolar smooth muscle and epithelium were normal, and were not surrounded or infiltrated by lymphocytes. Figure 1A represents a venule characteristic of control lung tissues. Figure 1B represents alveolar septae characteristic of control lung tissues, and contains examples of alveolar septae chosen for quantification by image analysis.

Day 7 GVHD tissue sections were characterized by the presence of infrequent perivascular mononuclear infiltrates that duplicated Grade 1 (Minimal acute rejection) (Yousem et al. 1990) allograft rejection criteria. Sites of perivascular infiltration were peripherally located throughout approximately 60% of each whole lung lobe tissue section, but were not obvious at low magnification. Both venules and arterioles were infiltrated with mononuclear cells, although the majority of affected vessels at day 7 were venules. Affected vascular adventitial spaces were infiltrated by small, round mononuclear cells layered 2-3 cells thick that appeared to migrate toward the adventitial limiting plate (Yousem et al. 1992). By day 7, the majority of intra-luminal mononuclear cells demonstrated an apparent affinity for, and adherence to, the vascular endothelium. Figure 2A is representative of a day 7 vessel. Figure 2B depicts the presence of mononuclear cell adhesion and the variability of adventitial infiltration along a

transverse section of pulmonary venule. In contrast to perivascular infiltration, peribronchiolar tissues remained normal at this time point.

Day 10 GVHD tissue sections exhibited a transitional phase of histopathology.

Thirty percent of affected vessels within a tissue section demonstrated perivascular infiltration that duplicated Grade 1 criteria. However, 10% of affected vessels corresponded to Grade 2 (Mild acute rejection) (Yousem et al. 1990) guidelines. The remaining 60% of affected vessels were in transition between Grades 1 and 2 as represented by Figure 3. The escalation of perivascular infiltration and alveolar septal thickening to Grade 2 began in peripheral vessels with a progressive escalation into the center of each lung lobe. Alveolar septae were significantly widened due to an increased cellularity and edema. In addition, by day 10, 20% of the terminal and respiratory bronchioles within a whole lung tissue section were surrounded by mononuclear infiltrates 2-3 cells thick (data not shown).

The histopathology of day 14 GVHD tissue sections duplicated the parameters defined by Grade 2 (Mild acute rejection) criteria (Yousem et al. 1990). Perivascular mononuclear infiltrates, that were easily recognizable at low magnification, surrounded more than 75% of all affected venules and arterioles. Adventitial spaces were densely infiltrated by mononuclear cells. Degenerative endothelialitis and decreased luminal area were also components of Grade 2 affected vessels. Intra-luminal lymphocytes demonstrated a strong affinity for the deteriorating vascular endothelium. Figure 4 is representative of Grade 2 vessels. In addition, by day 14, lymphocytic infiltrates up to 5 cells thick were observed around 60% of the bronchioles within a whole lobe tissue section, and small areas of peribronchiolar infiltrates had begun to invade the mucosa.

F<sub>1</sub> rats injected with parental cells developed a late-stage of acute GVHD between days 15 and 21. The late-stage included a subset of animals killed within an estimated 24 hours of death that were classified as having end-stage disease. Imminent death was determined by the presence of severe physiologic parameters such as cachexia, diarrhea, skin lesions, deteriorated coat and kyphosis.

Tissue sections from late-stage animals demonstrated a histopathology that corresponded to Grade 3 (Moderate acute rejection) (Yousem et al. 1990) allograft rejection guidelines. Extensive perivascular infiltrates were no longer contained by intact, limiting plates and had extended into the alveolar septae producing an interstitial pneumonitis as represented in Figure 5A. Greater than 80% of affected vessels within a whole lobe section were classified as Grade 3. Late-stage pathology also included a distinct lymphocytic bronchiolitis that affected 75% of the terminal and respiratory bronchioles within a whole lung tissue section. Peribronchiolar mononuclear cells had begun to invade the mucosa, submucosa and bronchiolar epithelium. Figure 5B is representative of the lymphocytic bronchiolitis present during late-stage GVHD.

Tissue sections from end-stage GVHD animals exhibited extensive histopathology that corresponded to the criteria established for Grade 4 (Severe acute rejection) (Yousem et al 1990) rejection guidelines. Grade 4 pulmonary disease affected 70% of each tissue section, while the remaining 30% exhibited histopathology that corresponded to Grades 1 through 3 of lung allograft rejection. The presence of Grade 4 histopathology was independent of individual lung lobes. Diffuse perivascular, interstitial and peribronchiolar infiltrates of mononuclear cells were characteristic of Grade 4 disease, and permeated whole lobe tissue sections. Endothelialitis was severe and all tissues were edematous. Parenchymal tissues were

hemorrhagic with an increased number of alveolar macrophages. Densely stained pyknotic nuclei were observed within lymphatic vessels, parenchymal tissues, and peribronchiolar infiltrates. By the end-stage of acute pulmonary GVHD, lymphocytic bronchiolitis had advanced to include the larger airways resulting in lymphocytic bronchitis. Figure 6 is representative of Grade 4 histopathology during end-stage acute GVHD.

#### Interstitial Width and Volume Density Measurements

Figures 7A and 7B represent data obtained from the quantification of variations in alveolar septal width and perivascular infiltrate volume density respectively. Alveolar septal width and perivascular infiltrate volume density measurements were significantly greater ( $p \leq 0.05$ ) than control values by day 7. Both measured parameters reached a significance level of  $p \leq 0.001$  compared to control values by day 10, and remained at that level of significance through day 21. Overall, alveolar septal width increased 2.4 times and perivascular infiltrate volume density increased 2.6 times as compared to control values by day 21. Similarities between the onset of statistical significance, the level of significance, and the overall trends of both graphs suggested that a similar mechanism(s) was present at the capillary and vessel level throughout acute GVHD. This mechanism(s) appeared to induce the quantifiable, concurrent increase in cellularity observed within alveolar septal and perivascular adventitial compartments.

#### Discussion

This study was designed to examine the pulmonary histopathology of acute lethal GVHD in the adult (DA×LEW) F<sub>1</sub> hybrid rat without the influence of irradiation, chemotherapy, immunosuppressive drugs or overt infection. The results describe the initiation, progression and components of a sequential pulmonary pathology that occurred as a direct result of acute



GVHD, and duplicated the histopathology of lung allograft rejection (Yousem et al. 1990).

A critical aspect of this study was the exclusion of irradiation prior to the induction of acute lethal GVHD. Most studies have incorporated irradiation into experimental GVHD protocols, or compiled data from irradiated BMT patients. However, both total-body irradiation and partial upper-body irradiation are known to cause immediate alveolar epithelial damage as well as capillary endothelial damage in the absence of disease (Gross 1977, Van Den Brenk 1971). Irradiation also initiates the development of radiation pneumonitis, and exacerbates the pulmonary histopathology of GVHD (Down et al. 1992, Lehnert, Rybka and Seemayer 1986, Meyers, Flournoy and Thomas 1982). The early histopathology of irradiation damage is often overlooked during the examination of tissue by light or electron microscopy because initial alveolar epithelial and capillary endothelial changes are not widespread (Phillips 1966). In addition, radiation pneumonitis has been diagnosed routinely by pulmonary function assays that can not assess the cell damage or depopulation which initiate the latent period that precedes radiation pneumonitis (Van Den Brenk 1971).

In contrast to previous murine (Piguet et al. 1989) and human (Atkinson et al. 1991) studies, the present nonirradiated model of acute lethal GVHD produced sequential pulmonary pathology between days 7 and 21 without similar epithelial or endothelial damage. Alveolar epithelium appeared normal throughout our study as suggested by the absence of hyaline membrane disease and a lack of mitotic figures within alveolar septae.

Obvious capillary endothelial damage was also absent. Unlike a previous study (Piguet et al. 1989), we did not conduct electron microscopic studies to examine the presence of endothelial blebbing and basement membrane separation, but it is unlikely that the

nonirradiated capillary endothelium was damaged when more manifest signs of endothelial alterations, such as intra-alveolar hemorrhage and an increased number of intra-alveolar macrophages, were not observed. Ninety-eight percent of our tissue remained free from intra-alveolar hemorrhage, high levels of intra-alveolar macrophages and debris throughout the course of acute GVHD. However, hemorrhage was widespread within alveolar septae during the late-stage of disease. Furthermore, alveolar capillaries were not filled with PMN's, alveolar septae did not contain eosinophils, and alveolar septal edema was not present until after day 10.

In the present nonirradiated model, alveolar septal and perivascular infiltrates began simultaneously but remained discrete until the late-stage of GVHD. Subsequently, dense perivascular infiltrates dispersed from adjacent adventitial limiting plates and coalesced with alveolar septal infiltrates to produce interstitial pneumonitis. In addition, peribronchiolar infiltrates developed while dense perivascular infiltrates were contained within intact adventitial limiting plates.

We believe that the affinity/adherence of intra-vascular mononuclear cells to the vascular endothelium marks the onset of perivascular infiltration as a direct result of acute GVHD, and is critical to the eventual development of interstitial pneumonitis. We hypothesize that the affinity/adherence of mononuclear cells to the vascular endothelium is induced by the presence of activated intra-vascular host or donor cells. These activated cells may produce increased levels of cytokines which upgrade endothelial adhesion molecules such as ICAM-1. Cytokines such as  $\text{TNF-}\alpha$ , IL-4 and  $\text{IFN-}\gamma$  have been implicated in the upregulation of adhesion molecules (Thornhill et al. 1991, Huchet et al. 1993) and the development of GVHD (Piguet et al. 1989, Clancy, Goral and Kovacs 1990). Furthermore, the upregulation of adhesion

molecules, such as ICAM-1, coincide with the mononuclear cell infiltration of other GVHD affected organs (Dustin et al. 1988, Norton et al. 1991, Norton and Sloane 1991). In addition, the reduced flow rate of activated intra-vascular mononuclear cells within small peripheral pulmonary vessels may optimize the ability of initial cytokine levels to upregulate endothelial adhesion molecules. Higher levels of cytokines produced throughout the progression of acute GVHD may increase the density of endothelial adhesion molecules within successively larger vessels and subsequently recruit larger vessels to exhibit intra-vascular mononuclear cell affinity/adherence and infiltration. In our model, perivascular infiltration began around peripheral venules and arterioles. Larger vessels were not affected until later in the disease process. Therefore, larger vessels may have been affected earlier in a previous study (Piguet et al. 1989) due to the exacerbating effects of irradiation on GVHD (Down et al. 1992, Lehnert, Rybka and Seemayer 1986).

Previous murine (Piguet et al. 1989) and human (Atkinson et al. 1991) investigations attempted to alleviate the pulmonary histopathology of acute, lethal GVHD using anti-cytokine administration and immunosuppressive therapy, respectively. Anti-TNF- $\alpha$  reduced only alveolar hemorrhage, while methylprednisolone and cyclosporine protocols reduced only peribronchial, perivascular and alveolar infiltrates. Neither method was able to abrogate irradiation-induced pathologies. These results reiterate our belief that the pulmonary consequences of GVHD can not accurately be assessed in an irradiated model.

The present model of acute GVHD has previously been used to document cellular changes within other organs. A significant increase in T cells occurred within spleen and lymph nodes during the first 7 days after GVHD induction (Clancy and Mauser 1981). Subsequent to the increase, T cell populations decreased significantly from day 7 to day 21 (Clancy and

Mauser 1981). Middle and later stages of this disease model also produced a significant infiltration of lymphoid cells into the periductal connective tissue of submandibular glands (Clancy, Klein and Weddle 1981) and periportal areas of the liver (Klein, Clancy and Stuart 1982). Further studies are required to determine whether the infiltration of mononuclear cells observed within the lung, submandibular gland and liver represents specific donor anti-host interactions as a result of parental lymphoid administration.

The simultaneous development of pulmonary histopathologies due to irradiation and GVHD within acute GVHD studies incorporating irradiation, prompted us to compare our observations with those that occur during lung allograft rejection. The lung allograft rejection criteria established by Yousem et al. (Yousem et al. 1990) are the most comprehensive rejection guidelines available. According to Yousem et al. (Yousem et al. 1990), acute rejection is characterized by the presence of perivascular mononuclear infiltration and lymphocytic bronchiolitis/bronchitis. Data obtained from using the present model of acute GVHD corresponded to this grading system so well that we used the guidelines of Yousem et al. (Yousem et al. 1990) to assess our histologic results. The only apparent differences between our results and the allograft rejection criteria were a lack of eosinophils and fewer neutrophils within the mononuclear infiltrates of acute GVHD. These variations may be a result of comparing human to rat tissues, or may reflect the subtle immunological differences between lung allograft rejection and GVHD pathology.

The detection of TNF- $\alpha$  within lung allografts (DeMeester et al. 1993) and GVHD lungs (Piguet et al. 1989, Clancy, Goral and Kovacs 1990) underscores the similarities between these transplant models. In a recent study, TNF antiserum attenuates the loss of alveolar architecture, alveolar hemorrhage, mononuclear and PMN infiltration, and intra-alveolar

proteinaceous exudates of lung allografts (DeMeester et al. 1993). However, the histopathologic equivalent to the pathogenesis present in our day 10 animals (Grades 1-2) remains. The inability of TNF antiserum to fully abrogate pulmonary pathology during lung allograft rejection and GVHD suggests that additional pathogenic mechanisms may be present in both transplant models. Furthermore, the strong correlation between the histopathology observed during lung allograft rejection and GVHD implies that similar mechanisms may be involved.

The histological and quantitative evidence obtained from this study have shown that a pulmonary syndrome characterized by the sequential development of interstitial pneumonitis and lymphocytic bronchiolitis/bronchitis occurred as a direct result of acute GVHD. Furthermore, the histopathology produced throughout acute GVHD duplicated the pathogenesis of lung allograft rejection (Yousem et al. 1990). These findings strongly suggest that the lung is a target organ of acute lethal GVHD. Further studies will be necessary to elucidate the cellular components and mechanism(s) of pulmonary pathology throughout acute GVHD, and determine the reason why acute GVHD induces significant morphologic correlations to allograft rejection.

FIGURE 1. Photomicrographs representative of Control (Grade 0) lung tissue.

(A) Adventitial space (a) and adventitial limiting plate (b) of a pulmonary venule. (B) Lung parenchyma containing alveolar septae suitable for quantification by Image Analysis (a). (H&E); Horizontal bars indicate 50  $\mu\text{m}$  scale.



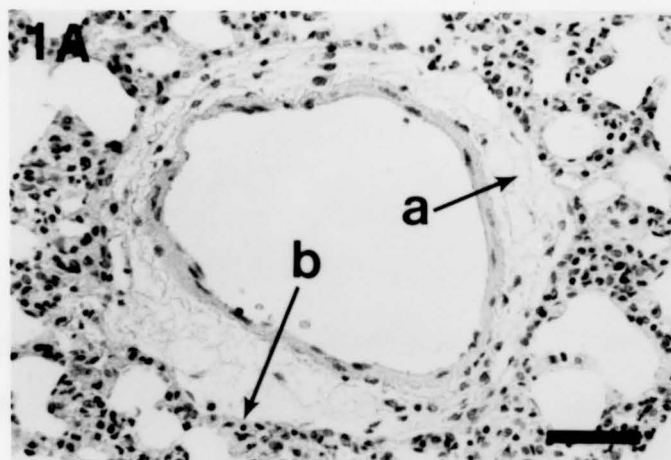

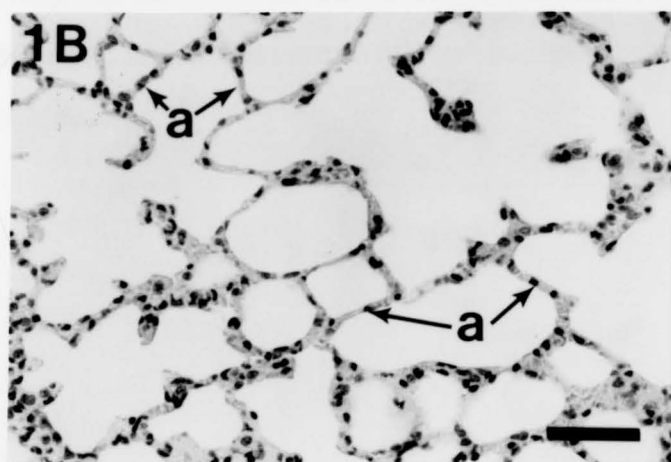

**FIGURE 2.** Photomicrographs representative of Day 7 GVHD (Grade 1) lung tissue.

(A) Venular adventitial space with early perivascular infiltrate (a), intact limiting plate (b), and intraluminal mononuclear cell adherence (c). (B) Transverse section of a venule with perivascular infiltrate (a) and intraluminal mononuclear cell adherence (b). (H&E); Horizontal bars indicate 50  $\mu\text{m}$  scale.





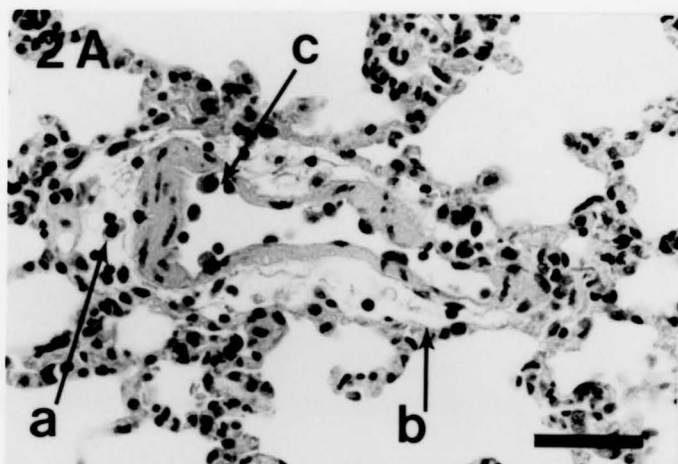

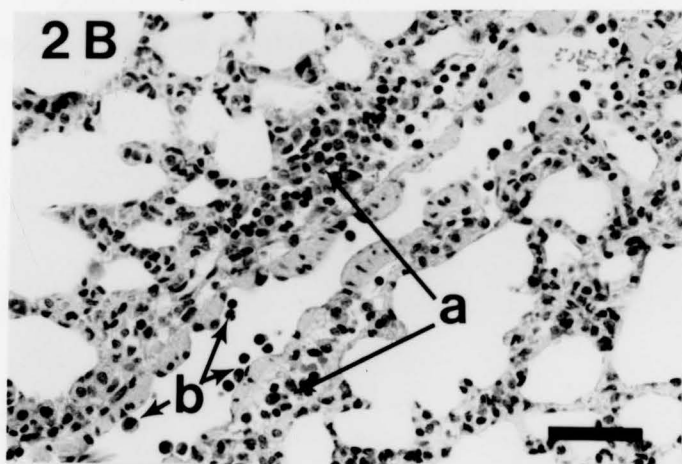

**FIGURE 3.** Photomicrograph representative of Day 10 GVHD (Grades 1-2) lung tissue. Increased perivascular infiltrate (a), intact limiting plate (b), and alveolar septa suitable for quantification by Image Analysis (c). (H&E); Horizontal bar indicates 50  $\mu$ m scale.

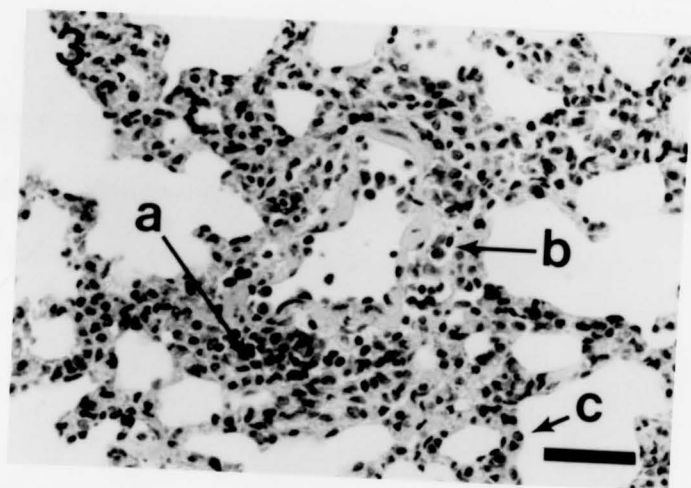

FIGURE 4. Photomicrograph representative of Day 14 GVHD (Grade 2) lung tissue. Perivascular infiltrate (a), degenerative endothelialitis (b), decreased vascular lumen (c), and intact limiting plate (d). (H&E); Horizontal bar indicates 50  $\mu$ m scale.

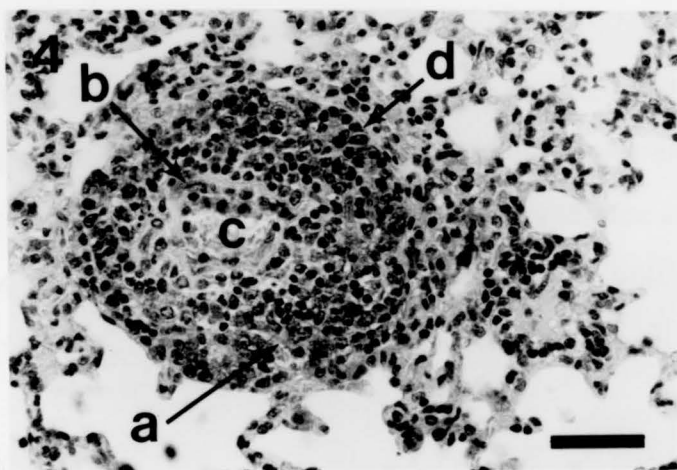

FIGURE 5. Photomicrographs representative of Late-stage GVHD (Grade 3) lung tissue. (A) Perivascular infiltrates extending into adjacent alveolar septae producing interstitial pneumonitis (a). (B) Mucosal (a), submucosal (b) and epithelial infiltration of peribronchiolar tissue by mononuclear cells producing a lymphocytic bronchiolitis (c). (H&E); Horizontal bars indicate 50  $\mu$ m scale.

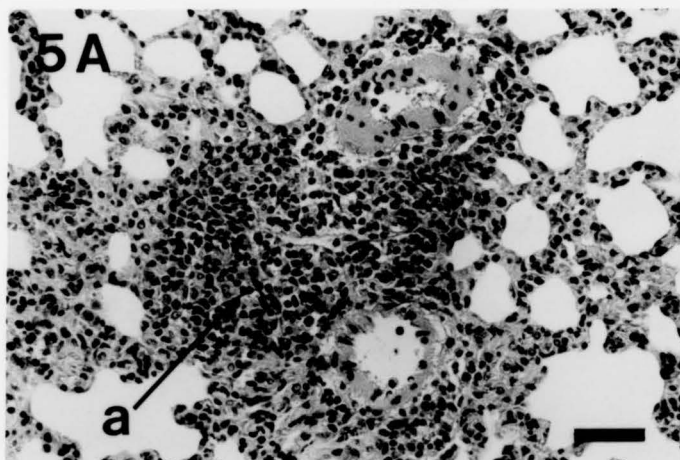

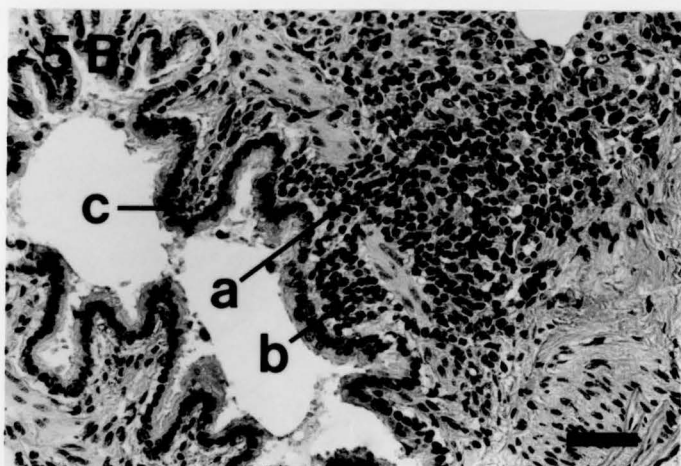

FIGURE 6. Photomicrograph representative of End-stage GVHD (Grade 4) lung tissue. Prominent interstitial pneumonitis (a). (H&E); Horizontal bar indicates 50  $\mu$ m scale.



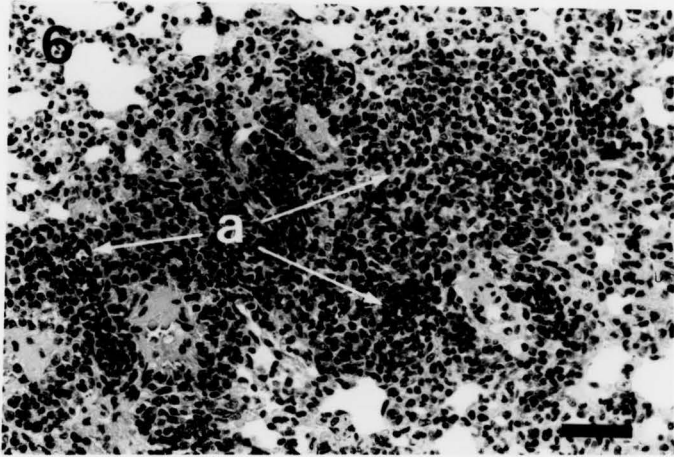

FIGURE 7. Alveolar septal width and perivascular infiltrate volume density in noninjected (DA  $\times$  LEW) F<sub>1</sub> controls (day 0), and DA/F<sub>1</sub> GVHD-induced, nonirradiated adult rats 3, 7, 10, 14, and 15-21 days following injection. Data were obtained using quantitative Image Analysis. Error bars represent means  $\pm$  SEM. Statistical analyses were conducted using a one-way ANOVA and Tukey post-hoc testing. (■) =  $p \leq 0.05$  and (■ ■) =  $p \leq 0.001$  as compared to control values. (A) N = 6 animals per time point and 750 alveolar septal width measurements per animal. (B) N = 6 animals per time point and 500 perivascular infiltrate volume density measurements per animal.

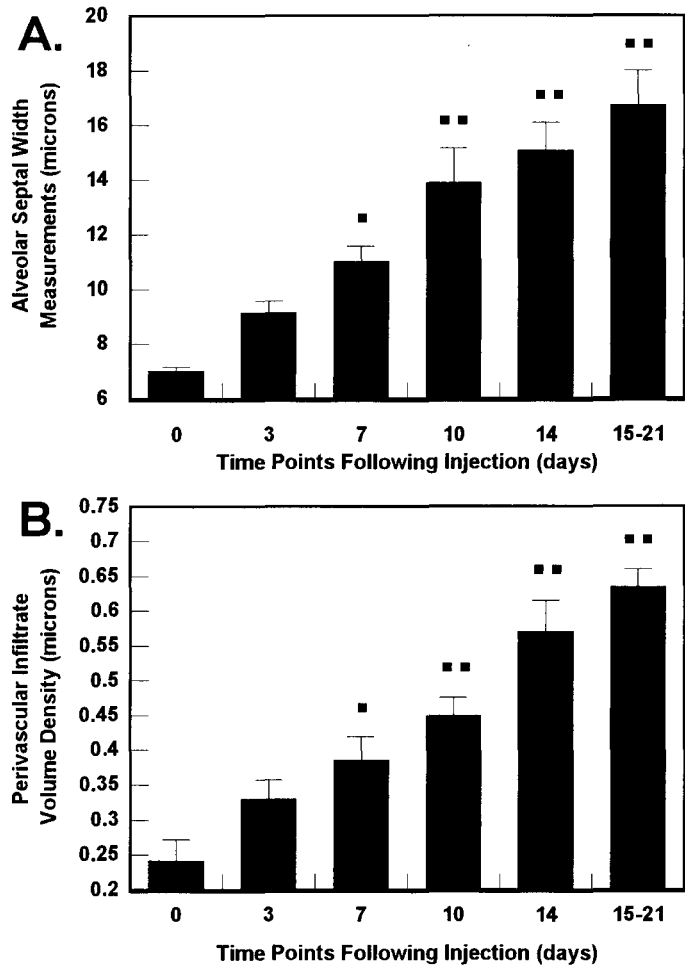

Figure 7

## CHAPTER V

### PHENOTYPIC ANALYSIS OF PULMONARY PERIVASCULAR MONONUCLEAR INFILTRATES THAT OCCUR AS A DIRECT RESULT OF ACUTE LETHAL GRAFT-VS.-HOST DISEASE DESCRIBES THE ONSET OF INTERSTITIAL PNEUMONITIS

#### Abstract

We recently determined that the sequential development of interstitial pneumonitis and lymphocytic bronchiolitis/bronchitis occurs as a direct result of acute lethal GVHD. Interstitial pneumonitis develops prior to lymphocytic bronchiolitis/bronchitis primarily from the dissemination of perivascular mononuclear infiltrates. We have used the adult, nonirradiated (DA  $\times$  LEW) F<sub>1</sub> hybrid rat in the absence of chemotherapy, immunosuppression, or overt infection to determine the phenotype of infiltrating perivascular mononuclear cells throughout acute lethal GVHD. F<sub>1</sub> animals were intravenously injected with  $1 \times 10^6$  DA parental lymphoid cells/g body weight which produced 100% morbidity and mortality by day 21. GVHD animals were killed on days 3, 7, 10, 14, and 15 - 21 following injection. Whole left lungs were frozen, serially sectioned (4 $\mu$ m) and incubated with a panel of mouse anti-rat monoclonal antibodies. Labeled antibody density was determined by computerized Image analysis. A biphasic pattern of infiltration was observed first for ED1<sup>+</sup>, OX8<sup>+</sup> and W3/25<sup>+</sup> cells then OX41<sup>+</sup>, W3/13<sup>+</sup> and OX19/52<sup>+</sup> populations. OX6 was expressed in control tissues and all time points. OX12<sup>+</sup>, OX39<sup>+</sup> and MOM/3F12/F2<sup>+</sup> cells were not quantifiable. These class II<sup>+</sup>, T-cell and macrophage populations initiated interstitial pneumonitis and indirectly pointed to an activated T-cell, cytokine-induced upregulation of adhesion molecules that may facilitate transportation of CMV.

### Introduction

Graft-vs.-Host Disease (GVHD), a frequent and often lethal complication of allogeneic bone marrow transplantation (BMT), develops when donor T lymphocytes initiate an immune response to disparate host major and minor histocompatibility antigens (Korngold and Sprent 1990). However, depletion of T lymphocytes from the donor inoculum often abrogates engraftment and increases the rate of leukemic relapse (Korngold and Sprent 1990, Tutschka et al. 1987, Weiden et al. 1981). The acute form of GVHD incurs a high incidence of mortality and diagnosis remains difficult due to the complicating effects of pre-transplant conditioning regimens. Therefore, defining the immunopathologic consequences of acute GVHD remains fundamental to the clinical management of allogeneic BMT patients.

Pulmonary complications are a significant cause of mortality during acute GVHD. Many studies have implicated interstitial pneumonitis and lymphocytic bronchitis as the prevalent histopathologic elements of acute GVHD (Atkinson et al. 1991, Sloane and Norton 1993, Sloane et al. 1983, Beschorner et al. 1978, Neiman et al. 1977, Sullivan et al. 1986). However, these studies have not determined a correlation between the onset of interstitial pneumonitis and lymphocytic bronchiolitis/bronchitis or the development of GVHD-induced pulmonary symptoms. In a recent study, we determined that a pulmonary syndrome characterized by the sequential development of interstitial pneumonitis and lymphocytic bronchiolitis/bronchitis occurs as a direct result of acute lethal GVHD (Workman and Clancy 1994). In the absence of irradiation, chemotherapeutic agents, immunosuppressive drugs or overt infection, we demonstrated that acute GVHD-induced interstitial pneumonitis develops prior to lymphocytic bronchiolitis/bronchitis through the coalescence of perivascular and alveolar septal mononuclear cell infiltrates. In addition, the histopathology produced through the development of interstitial pneumonitis and lymphocytic bronchiolitis/bronchitis duplicates the

pathogenesis of lung allograft rejection. Consequently, our previous study established that the lung is an important target organ of acute lethal GVHD.

Perivascular mononuclear cell infiltration appears to be the most prominent, quantifiable and reliable parameter of developing acute pulmonary GVHD (Workman and Clancy 1994). Consequently, in the present study we have used the adult, nonirradiated (DA × LEW) F<sub>1</sub> hybrid rat and a comprehensive panel of mouse anti-rat monoclonal antibodies to:

(1) determine the phenotype of perivascular mononuclear cell infiltrates throughout the course of acute GVHD, (2) assess the "position" of labeled mononuclear cells within the perivascular adventitial space relative to the adventitial limiting plate (Workman and Clancy 1994, Yousem et al. 1992), and (3) quantify the density of antibody-labeled perivascular mononuclear cell populations throughout the course of acute lethal GVHD.

### Materials and Methods

#### Animals

Lewis (LEW:RT1<sup>b</sup>), DA (RT1<sup>a</sup>) and (DA×LEW) F<sub>1</sub> hybrid rats were bred in the animal care facility at Loyola University, Stritch School of Medicine. Acute, lethal GVHD was induced in 8 - 12 week old nonirradiated (DA×LEW) F<sub>1</sub> rats by the intravenous injection of  $1 \times 10^6$  DA lymphoid (spleen and lymph node) cells/gram body weight as previously described (Clancy and Mauser 1981). All F<sub>1</sub> animals injected with parental DA lymphoid cells developed classic signs of acute systemic GVHD by day 14, and 100% morbidity as well as mortality by day 21.

To establish a control group, the lungs were excised on days 3 and 7 from 4 (2 animals per time point) noninjected F<sub>1</sub> rats, 4 GVHD-induced F<sub>1</sub> rats, and 4 F<sub>1</sub> animals intravenously injected with  $1 \times 10^6$  F<sub>1</sub> lymphoid cells/gram body weight. All F<sub>1</sub> animals were

matched to litter and sex. Histological and quantitative data confirmed that there were no differences between noninjected and syngeneically-injected  $F_1$  animals compared on days 3 and 7. In addition, the pulmonary histopathology present by day 7 in GVHD-induced  $F_1$  animals was absent in both noninjected and syngeneically-injected  $F_1$  groups. Therefore, noninjected adult, nonirradiated  $F_1$  hybrid rats were used as controls throughout this study.

Noninjected  $F_1$  control and GVHD-induced animals were killed by ether overdose. GVHD animals were killed on days 3, 7, 10, 14, and 15 - 21 (5 animals per time point) following injection. GVHD animals were matched to each other and corresponding controls by litter and sex when possible. All animal manipulations were approved by the Institutional Animal Care and Use Committee of Loyola University Chicago.

### Immunohistochemistry

The heart, lungs and trachea were removed intact, and all four right lung lobes were prepared for histological analysis as previously described (Workman and Clancy 1994). A 1 mm segment of distal left lung was removed to allow for drainage of fixation materials. The left lung was intra-tracheally injected with 50 cc of 4% paraformaldehyde (PFA) chilled to 4° C until the lung lobe was completely distended for at least 30 seconds. After PFA injection, 20 cc of Ames OCT Compound (Miles Lab, Inc., Elkhart, Ind.) was intra-tracheally injected until the OCT flowed from the distal lobe incision. The left lung was dissected from the left mainstem bronchi and divided in half horizontally. Each lung half was placed in 4% PFA for 2 - 4 hours at 4° C. After PFA submersion, each lung half was placed in 20% sucrose at 4° C for 12 - 48 hours. Following sucrose immersion, all tissues were submersed in OCT compound, frozen in liquid nitrogen and stored at -70° C. Whole spleens (positive control) and kidneys (negative control) were also dissected, fixed and frozen according to the above immunohistochemical

protocol.

Serial sections (4  $\mu\text{m}$ ) were cut from each lung, spleen and kidney tissue specimen along an anterior-posterior frontal plane on a Leitz 1720 Digital Cryostat at  $-20^{\circ}\text{C}$ . Sections were arranged two per slide providing serial sections on successive slides that enabled immunostaining of separate antibodies on serial sections. Each slide contained two whole lobe lung, kidney or spleen serial sections from differing tissue layers. The slides were mounted on Superfrost/Plus slides (Fisher Scientific, Pittsburgh, PA), air-dried and stored at  $-20^{\circ}\text{C}$ .

Immunohistochemical analysis was conducted using an avidin-biotin staining method. All tissue sections were initially blocked with 10% fetal calf serum (FCS) in 0.1 M Tris buffer (pH 7.2) for 30 minutes at  $22^{\circ}$ . Each primary mouse anti-rat monoclonal antibody (Bioproducts for Science, Inc., Serotec, Indianapolis, In) (Table 20) was individually titrated on sections of lung, spleen (positive control) and kidney (negative control) to achieve optimal dilutions in 10% FCS in Tris buffer and incubated for 1 hour at  $22^{\circ}$ . Sections were subsequently washed in Tris buffer with 1% Triton-X ( $2 \times 10$  min) followed by Tris buffer without Triton-X ( $2 \times 10$  min). The secondary antibody, biotinylated sheep anti-mouse Ig (1:200) (Amersham, Arlington Hts, IL), was diluted in 10% FCS in Tris buffer and incubated 1 hour at  $22^{\circ}$ . Endogenous peroxidase was blocked by treatment with hydrogen peroxide (0.3%) in 100% methanol (30 min). Standard peroxidase-conjugated streptavidin (1:200) (Dako, Carpinteria, CA) and DAB (Sigma Chemical Co, St. Louis, Mo) protocols were used to visualize the chromagen. All DAB-stained tissues were intensified with Osmium Tetroxide (Electron Microscopy Sciences, Fort Washington, PA), dehydrated, counter-stained with hematoxylin, and mounted in Permount. Controls consisted of adjacent sections incubated either with normal mouse serum (matched for protein concentrations) or isotype-matched antibodies (UPC10, IgG<sub>2a</sub>



and MOPC 21, IgG<sub>1</sub>) (Sigma) in place of the respective antibodies. Each of these controls was negative.

In addition to immunohistochemical staining, all tissues were tested with Brown-Brenn Gram and Grocott's Methenamine Silver stains to detect the presence of bacteria and fungi, respectively. CMV inclusion bodies were absent within all lung tissues tested according to light microscopic examination. Immunohistochemical staining for cytomegalovirus (CMV) was conducted using a combination of two monoclonal mouse anti-human antibodies, DDG9 as well as CCH2 (Dako, Carpinteria, CA) (Wirgart et al. 1990, Niedobitek et al. 1988) to confirm the absence of CMV. Mouse anti-human antibodies were used because mouse anti-rat monoclonal antibodies to CMV were not available. Tissues were randomly selected from animals killed on days 0 (control), as well as 7, 14, and 18 days following injection to rule out the presence of infection. All tissues were devoid of viral, fungal or bacterial contamination.

### Image Analysis

Image analysis was accomplished using NIH Image installed on an Apple Macintosh IIcx computer interfaced to a Leitz (Optische Werke; Wetzlar, Germany) microscope using a Scion Image Capture Board (Scion Corp.; Frederick, MD) and a MOS Javelin Solid State video camera (Javelin Electronics; Torrance, CA). All images were digitized at a magnification of 40X. Prior to each session, the microscope lamp was turned on for 30 minutes to stabilize the illumination source. Uniformity of the optical system was enhanced by automatically subtracting a blank field from a part of the slide not containing tissue with the illumination adjusted to an average pixel value of 127 on the Look-Up Table (LUT). The optical density corresponding to specific tissue components was calculated on the LUT as determined by preliminary analyses of random sections (Table 20).

A grid was designed to provide random, systematically reproducible tissue sites for quantification by Image Analysis. The grid pattern was superimposed on the center of each immunohistochemically-stained lung section. Points along the grid pattern were 80  $\mu\text{m}$  apart and covered the entire tissue section without producing points outside the borders of the section. If a grid site did not contain measurable tissue it was not used.

Thirty animals (5 animals per time point) were used in this study. Ten random, systematically reproducible tissue sites were measured per tissue section, using the grid and selection criteria described above. To quantitate the density of antibody-labeled mononuclear cells (volume density) within perivascular infiltrates, circumferential and area measurements were obtained for the lumen and adventitial limiting plate of selected pulmonary vessels. The final volume density of the adventitial space was based on the optical density of perivascular infiltration as calculated by the LUT values described above.

### Statistics

Mean values of the measurements obtained for perivascular infiltrate volume density were calculated for each tissue section. The final means from each animal were grouped according to the time point tested. Differences between the overall, cumulative means derived from each time point were tested for statistical significance. Each antibody-labeled cell population was assessed for statistical significance by comparing the volume density measurements obtained from the first time point that yielded quantifiable results to subsequent time points. One-way Analysis of Variance and Tukey post-hoc analysis (Spatz and Johnson 1984) were used to provide continuity with standards employed to assess the histopathology of acute pulmonary GVHD as previously described (Workman and Clancy 1994).

## Results

### Volume Density

Of the ten monoclonal antibodies selected for immunohistochemical analysis, seven provided staining within whole lobe lung tissues (Table 20). However, OX12 (Mason et al. 1983), OX39 (Paterson et al. 1987) and MOM/3F12/F2 (Billett, Gunn and Mayer 1984) antibodies did not exhibit staining within the perivascular adventitial space at any time point tested. Peak volume density measurements for OX6-, ED1-, OX8-, W3/13-, W3/25- and OX19/52-labeled mononuclear cells were obtained on day 14. Only volume density measurements of OX41-labeled mononuclear cells were maximal between days 15 - 21. The slight drop in volume density measurements within OX6-, OX8- and W3/25-labeled mononuclear cell populations between days 15-21 resulted from dissolution of the perivascular adventitial limiting plate and a subsequent increase within the total area measured. Decreased volume density measurements from ED1-, W3/13- and OX19/52-labeled mononuclear cell populations resulted from both a decrease in labeled perivascular cells and dissolution of the perivascular adventitial limiting plate.

### OX6

Figure 8 A is representative of OX6 (McMaster and Williams 1979, Mason, Dallman and Barclay 1981) staining within the perivascular adventitial spaces of control tissues. One to three OX6-labeled mononuclear cells were found consistently within the narrow perivascular space. The small perivascular volumes combined with the presence of OX6-labeled cells produced exaggerated volume density values for day 0 (control) (Figure 10). Day 3 volume density measurements were substantially reduced from control values and became more representative of histological data as previously described (Workman and Clancy 1994). Day 3 volume density measurements were reduced because the number of OX6-labeled mononuclear

cells within day 3 perivascular spaces remained consistent with the number of labeled cells in the perivascular spaces of control tissues, yet the perivascular spaces in day 3 tissues were increased. As a consequence of this finding, OX6 data from days 7, 10, 14 and 15 - 21 were statistically compared to day 3 volume density measurements. Day 10 OX6 volume density measurements increased 2.8 times ( $P \leq 0.05$ ) as compared to day 3 values. Days 14 and 15-21 increased 3.7 - 3.6 times respectively ( $P \leq 0.01$ ) as compared to day 3 measurements (Figure 10).

Figure 8 B is representative of OX6 labeling obtained in the advanced stages of day 14 perivascular mononuclear cell infiltration. During initial perivascular infiltration on day 7, OX6-labeled mononuclear cells were adjacent to the perivascular limiting plate (data not shown). By day 14, OX6-labeled cells appeared to be uniformly distributed within the perivascular space (Figure 8 B).

#### ED1

Figure 8 C is representative of ED1(Dijkstra et al. 1985) labeling in the early stages of day 14 perivascular mononuclear cell infiltration. Day 14 volume density measurements were increased 2.4 times ( $P \leq 0.01$ ) as compared to day 7 values (Figure 11 A). Volume density measurements obtained between days 15 - 21 returned to the same overall value calculated for ED1-labeling on day 10. During early infiltration of the perivascular space on day 7, ED1-labeled cells were positioned midway between the endothelium and perivascular limiting plate (data not shown). By day 14, ED1-labeled mononuclear cells were observed dispersed throughout the perivascular space (Figure 8 C).

#### OX41

Figure 8 D is representative of OX41(Robinson, White and Mason 1986) labeling in

the early stages of perivascular mononuclear cell infiltration between days 15 - 21. Although volume density measurements from days 15 - 21 increased 1.7 times over day 14 values, the increase was not calculated to be significant (Figure 11 B). However, OX41 was the only monoclonal antibody used in the present study that showed increased labeling between days 15 - 21. During early infiltration of the perivascular space on day 14, OX41-labeled mononuclear cells were adjacent to the adventitial limiting plate (data not shown). Between days 15 - 21, OX41-labeled mononuclear cells were dispersed throughout the adventitial space (Figure 8 D).

### OX8

Figure 9 A is representative of OX8 (Mason et al. 1983, Barclay 1981, Dallman, Mason and Webb 1982) staining in the early stages of day 14 perivascular mononuclear cell infiltration. Although day 14 volume density measurements increased 1.8 times over day 7 values, the increase was not calculated to be significant (Figure 12 A). During early infiltration of the perivascular space on day 7, OX8-labeled mononuclear cells were located within the perivascular adventitial space midway between the endothelium and adventitial limiting plate (data not shown). By days 15 - 21, OX8 labeled mononuclear cells were dispersed throughout the perivascular space (Figure 9 A).

### W3/13

Figure 9 B is representative of W3/13 (Brown et al. 1981, Dyer and Hunt 1981) staining within the perivascular mononuclear cell infiltration characteristic of day 14. Although day 14 volume density measurements increased 2.0 times over values obtained between days 15 - 21, the increase was not calculated to be significant (Figure 12 B). During initial infiltration on day 14, W3/13-labeled mononuclear cells were positioned midway between the endothelium

and adventitial limiting plate. Although volume density measurements from days 15 - 21 were decreased, W3/13-labeled cells were dispersed throughout the perivascular space (Figure 9 B).

### W3/25

Figure 9 C is representative of W3/25 (Mason et al. 1983, Barclay 1981, Brideau et al. 1980) staining within the perivascular mononuclear cell infiltration characteristic of day 14. Days 14 and 15 - 21 were increased 3.8 - 3.4 times respectively ( $P \leq 0.01$ ) over day 7 volume density measurements (Figure 13 A). During the early infiltration of mononuclear cells on day 7, W3/25-labeled cells were observed midway between the endothelium and adventitial limiting plate (data not shown). By day 14 W3/25-labeled cells were dispersed throughout the perivascular space (Figure 9 C).

### OX19/52

OX52 (Robinson, Puklavec and Mason 1986) has been shown to augment OX19 (Dallman, Thomas and Green 1984) staining on cryostat sections (Robinson, Puklavec and Mason 1986). Preliminary data for the present study also determined that neither OX19 nor OX52 alone exhibited the intensity of immunohistochemical staining that was obtained when both antibodies were combined. Consequently, an equal mixture of OX19 and OX52 was used to indicate pan T-cell phenotyping throughout this study.

Figure 9 D is representative of OX19/52 staining in the early stages of day 14 perivascular mononuclear cell infiltration. Although day 14 volume density measurements increased 2.2 times over values obtained between days 15 - 21, the increase was not calculated to be significant (Figure 13 B). During early infiltration of mononuclear cells on day 14, OX19/52-labeled cells were positioned midway between the endothelium and adventitial

limiting plate. Although volume density measurements from days 15 - 21 were decreased, OX19/52-labeled cells were dispersed throughout the perivascular space (Figure 9 D).

### Summary

Immunohistochemical analysis and subsequent computerized image analysis of antibody-labeled pulmonary perivascular mononuclear cell infiltrates quantified volume density fluctuations within 7 out of 10 selected mouse anti-rat monoclonal antibodies. Volume density measurements indicated a biphasic class II<sup>+</sup>, T cell and macrophage mediated response. OX6-, OX8-, ED1- and W3/25-labeled mononuclear cells appeared to be adherent to the vascular endothelium and were detected during initial perivascular infiltration by day 7. Whereas, OX41-, W3/13- and OX19/52-labeled mononuclear cells appeared to be adherent to the vascular endothelium on day 10, but were not observed within the perivascular space until day 14.

### Discussion

The present study is the first to determine a phenotypic profile of mononuclear cells present within the pulmonary perivascular infiltrates that characterize interstitial pneumonitis and occur as a direct result of acute GVHD. We employed immunohistochemical analysis to define the phenotypic components of pulmonary perivascular infiltrates within the adult (DA × LEW) F<sub>1</sub> hybrid rat in the absence of chemotherapy, irradiation, immunosuppressive drugs or overt infection. Our data determined that the process of perivascular infiltration was produced through a biphasic influx of OX6<sup>+</sup>, T-cell and macrophage populations. These results have also provided indirect evidence that the early infiltration of T-cell subsets may facilitate a route for CMV infection.

The primary target organs of acute GVHD, such as spleen, lymph nodes, skin, G.I. tract, and liver exhibit increases in both MHC class I and class II antigen expression (Korngold and Sprent 1990, Lampert et al. 1982, Lever et al. 1986, Breathnach and Katz 1983, McDonald 1988). As a result of MHC expression, these GVHD-target organs become the primary sites of T-cell infiltration. Class II expression is routinely found on cells within the perivascular and subpleural spaces of normal murine lung (Skoskiewicz et al. 1985), but does not appear on normal rat epithelial or endothelial cells (Romaniuk et al. 1987). In our present study, the concurrent perivascular infiltration of cytotoxic and helper T-cell subsets appeared to correlate with the presence of MHC class I and class II expression. Furthermore, OX6-labeled mononuclear cells within control perivascular spaces appeared to be macrophages which increased throughout acute GVHD and preceded T-cell infiltration. In contrast to perivascular labeling, OX6 did not label pulmonary endothelium at any time point following GVHD induction. A similar absence of class II expression is noted on murine vascular endothelial cells throughout rat lung allograft rejection (Romaniuk et al. 1987). The present OX6-labeled immunohistochemical data were consistent with this previous study and corroborated our prior conclusions that pulmonary histopathology throughout acute GVHD duplicates lung allograft rejection and characterizes the lung as an important target organ following allogeneic BMT (Workman and Clancy 1994).

ED1 and OX41 were used to assess the presence of macrophage subsets within perivascular infiltrates. Both ED1<sup>+</sup> and OX41<sup>+</sup> cells appeared to display a preferential affinity for the adventitial limiting plate which is composed primarily of Type IV collagen (Yousem et al. 1992). During lung allograft rejection, Type IV collagenase staining is observed on perivascular mononuclear cells adjacent to the limiting plate (Yousem et al. 1992). There was a striking coincidence between the increased volume density of OX41-labeled cells between days 15 - 21,



the position of OX41-labeled cells adjacent to the limiting plate, and subsequent dissolution of the limiting plate to produce interstitial pneumonitis. It is possible that ED1-labeled cells may release cytokines or collagenase to weaken the extracellular matrix and limiting plate, while OX41-labeled mononuclear cells may produce the type IV collagenase required to initiate dissolution. Further study is needed to determine why the volume density measurements of ED1-labeled cells obtained between days 15 - 21 dropped to day 10 values while volume density measurements for OX41-labeled mononuclear cells increased 2-fold over day 14 values. The presence of OX41-labeled cells during peak volume density values for ED1-labeled cells suggested that two different macrophage populations were being labeled by ED1 and OX41 antibodies.

OX8, W3/13, W3/25 and OX19/52 antibodies were used to assess the presence of T-cell subsets within perivascular infiltrates. OX8<sup>+</sup> and W3/25<sup>+</sup> cells were both observed within perivascular infiltrates on day 7. Volume density measurements exhibited similar rates of increase within OX8 and W3/25 antibody-labeled populations between days 7 and 10, as well as similar rates of volume density decrease between days 14 and 15 - 21. However, OX8 volume density measurements on days 7 and 10 comprised a higher portion of overall OX8-staining than W3/25 volume density measurements for the same time points. W3/25 volume density measurements produce a similar staining trend to ED1-labeled cells except for high values between days 15 - 21. High volume density values for W3/25-labeled cells between days 15 - 21 may indicate that a different epitope of OX41-labeled macrophages was incorporated into W3/25 labeling.

Both W3/13 and OX19/52 antibodies labeled intravascular mononuclear cells on day 10 but neither antibody was observed within perivascular infiltrates until day 14. Similar rates of

increase and decrease occurred for volume density measurements obtained from W3/13- as well as OX19/52-labeled perivascular mononuclear cell populations on days 14 and 15 - 21. Relative to the volume density measurements within each population, both W3/13 and OX19/52 values were reduced by half between days 15 - 21. Although OX19/52-labeling provided appropriate pan T-cell staining within spleen tissues, it did not represent the total of perivascular T-cell subset labeling in acute GVHD lungs. We believe that either the OX19 and OX52 receptors may be altered traversing the endothelium, or the strength of OX19/52 staining may be organ specific and naturally low within the pulmonary environment.

OX41-, W3/13- and OX19/52-labeling were observed only on intravascular mononuclear cells within day 10 lung tissues. This data suggested that OX41-, W3/13- and OX19/52-labeled cell populations were not present in peripheral blood immediately following the induction of acute GVHD. Previous acute GVHD studies using this model showed similar fluctuations within the lymphoid populations of other GVHD target organs. A significant increase in W3/13-labeled T cells occurred within spleen and lymph nodes during the first 7 days after GVHD induction (Clancy 1984). Subsequently, W3/13-labeled spleen populations showed a significant decrease between days 7 and 21 while a significant increase of W3/13-labeled cells occurred within the submandibular glands and periportal areas of the liver (Clancy 1984, Klein, Clancy and Stuart 1982, Clancy, Klein and Weddle 1981). Consequently, we believe that W3/13-, OX41-, and OX19/52-labeled cells were not apparent within the perivascular space until day 14 because prior to infiltration they were localized within the lymphoid compartments of spleen and lymph nodes. In contrast, ED1-, OX8- and W3/25-labeled mononuclear cells may have remained within the circulating pool of peripheral blood where they were available for initiation of perivascular infiltration on day 7.

MOM/3F12/F2-, OX12- and OX39-labeling were not found within the perivascular space at any time point throughout acute GVHD. However, all three antibodies demonstrated appropriate labeling patterns within positive and negative control tissues as well as minimal staining within the lung parenchyma. Immunohistochemical analysis conducted with the MOM/3F12/F2 antibody confirmed the absence of neutrophils observed within perivascular infiltrates during histological examination (Workman and Clancy 1994). B cells were not present within perivascular infiltrates and none were observed after OX12-labeling. One to three OX39-labeled cells were found within each whole lobe lung section, but OX39-labeled cells were not observed within perivascular infiltrates at any time point following injection. It is possible that the affinity of OX39 for the IL-2 $\alpha$  may be altered within the pulmonary environment for unknown reasons, or IL-2 may not play a role in the pulmonary histopathology of acute GVHD. A noticeable lack of cellular proliferation as determined by the absence of mitotic figures also suggested that IL-2 may not act locally during the pathogenesis of acute pulmonary GVHD.

The affinity/adherence of intravascular mononuclear cells to the vascular endothelium marks the onset of perivascular infiltration as a direct result of acute GVHD and is critical to the eventual development of interstitial pneumonitis. We believe that the affinity/adherence of mononuclear cells to the vascular endothelium is induced by the presence of activated intravascular donor cells. These activated cells produce increased levels of cytokines such as IFN- $\gamma$ , TNF- $\alpha$ , IL-1 (Springer 1990, Duquesnoy, Trager and Zeevi 1991) and IL-4 that induce class II expression, upregulate endothelial adhesion molecules and augment the development of GVHD (Thornhill et al. 1991, Huchet et al. 1993, Piguet et al. 1989, Clancy, Goral and Kovacs 1990, Poher et al. 1986). Activated T<sub>H</sub>1 cells are known to release IFN- $\gamma$  which increases class II expression, TNF- $\alpha$  production by macrophages, and the upregulation of

ICAM-1 (Duquesnoy, Trager and Zeevi 1991).  $\text{TNF-}\alpha$  in combination with  $\text{IFN-}\gamma$  and IL-4 plays a principal role in the recruitment of a predominantly mononuclear infiltrate across the vascular endothelium through LFA-1/ICAM-1 mechanisms (Thornhill et al. 1991). Immunohistochemical studies on frozen sections from rejecting lung allografts reveal an intense staining pattern of  $\text{TNF-}\alpha$  within pulmonary interstitial mononuclear cells during a period of rejection that duplicates the histopathology observed on day 14 of our GVHD model (DeMeester et al. 1993, Workman and Clancy 1994). In addition,  $\text{IFN-}\gamma$  and  $\text{TNF-}\alpha$  induce upregulation of adhesion molecules such as ICAM-1 which also coincides with the mononuclear cell infiltration of other GVHD affected organs (Dustin et al. 1988, Norton et al. 1991, Norton and Sloane 1991). Previous studies have documented that antibodies to  $\text{IFN-}\gamma$  and  $\text{TNF-}\alpha$  significantly abrogate the histopathology of GVHD-induced skin and intestinal lesions (Piguet et al. 1987, Mowat 1989) as well as the perivascular mononuclear infiltration of rejecting lung allografts (DeMeester et al. 1993).

In addition to the expression of LFA-1, activated T cells also express VLA adhesion molecules which mediate the interaction between lymphocytes that have crossed the endothelium and components of the extracellular matrix (Springer 1990). VLA antigens may have played a role in positioning early OX8-, W325-, W3/13- and OX19/52-labeled T cells midway between the endothelium and adventitial limiting plate, while early ED1- and OX41-labeled macrophage subsets were found adjacent to the limiting plate.

In the present study we have been careful to avoid contamination by CMV which is symptomatic in 50 - 80% of allogeneic BMT patients and incurs a mortality rate of 80 - 90% as a result of interstitial pneumonitis (Meyers, Flournoy and Thomas 1980, Paulin et al. 1986, Neiman et al. 1977, Bortin et al. 1982). Yet, after comparing our results to the data obtained in

other acute GVHD studies, a strong correlation emerged between the OX8<sup>+</sup>, W3/25<sup>+</sup> T-cell subsets integral to the development of GVHD-induced interstitial pneumonitis and the donor Lyt 2<sup>+</sup> and L3T4<sup>+</sup> T-cell subsets required to produce a CMV-induced pneumonitis (Shanley et al. 1987).

It is possible that the upregulation of LFA-1/ICAM-1 and VLA adhesion pathways on activated T cells which are required to produce a GVHD-induced interstitial pneumonitis may also facilitate a route of CMV infection. ICAM-1 acts as a ligand for several viruses such as rhinovirus and some strains of coxsackie virus (Greve et al. 1989, Martin et al. 1990). Although rhinoviruses have evolved into more than 100 non-crossreactive antigenic variants, 90% bind to ICAM-1 (Springer 1990). LFA-1 molecules on activated T cells and rhinoviruses both bind to overlapping yet distinct regions of the first immunoglobulin-like domain of ICAM-1 (Greve et al. 1989, Martin et al. 1990, Staunton et al. 1990, Staunton et al. 1989). Therefore, we hypothesize that the release of cytokines by activated donor T cells and the subsequent upregulation of adhesion molecules may attract latent CMV particles to form a CMV/T-cell/ICAM-1 complex (studies in progress). The ensuing perivascular infiltration of CMV and activated donor T cells may explain the difficulty in distinguishing between the onset of acute GVHD and CMV pneumonitis.

The present study has shown that the perivascular infiltration characteristic of interstitial pneumonitis occurs as a biphasic influx of OX6<sup>+</sup>, ED1<sup>+</sup>, OX8<sup>+</sup> and W3/25<sup>+</sup> mononuclear cells on day 7, as well as OX41<sup>+</sup>, W313<sup>+</sup>, and OX19/52<sup>+</sup> populations on day 14. The release of cytokines and collagenase by these perivascular mononuclear cells may help to weaken the adventitial matrix and facilitate dissolution of the perivascular limiting plate. Early immunohistochemical analysis of transbronchial biopsies may help to diagnosis the onset of

GVHD prior to the development of clinical symptoms.

Table 20. -- Monoclonal mouse anti-rat antibodies, dilutions, target cells and LUT (Look-up Table) lower limit values used for immunohistochemical Image Analysis of lung perivascular mononuclear infiltrates throughout acute GVHD

mAbs	Dilution	Target Cells	LUT Value
MRC OX-6	1:150	MHC class II (Ia)	163
MRC OX-8	1:150	Cytotoxic/Suppressor T cells	182
MRC OX-12	1:110,000	IgG Kappa Chain	N.Q*
MRC OX-19/52	1:150	Pan T cells	190
MRC OX-39	1:150	IL-2r on activated T cells	N.Q*
MRC OX-41	1: 5,000	Alveolar/activated macrophages	190
ED1	1:150	Macrophages/monocytes	179
W3/25	1:150	T helper/macrophages	169
W3/13	1: 2,500	T cells/NK cells	194
MOM/3F12/F2	1:10,000	Granulocytes	N.Q*

\*N.Q - No quantifiable antibody labeling occurred within the perivascular space

FIGURE 8. Photomicrographs representative of immunohistochemical labeling within the perivascular adventitial spaces of lung tissues throughout acute GVHD. (A) OX6-labeled mononuclear cell within control tissues (bar indicates 20  $\mu\text{m}$  scale); (B) OX6-labeled mononuclear cells within the advanced stages of day 14 perivascular infiltration (bar indicates 30  $\mu\text{m}$  scale); (C) ED1-labeled mononuclear cells within the early stages of day 14 perivascular infiltration (bar indicates 20  $\mu\text{m}$  scale); (D) OX41-labeled mononuclear cells within the early stages of perivascular infiltration between days 15-21 (bar indicates 20  $\mu\text{m}$  scale).



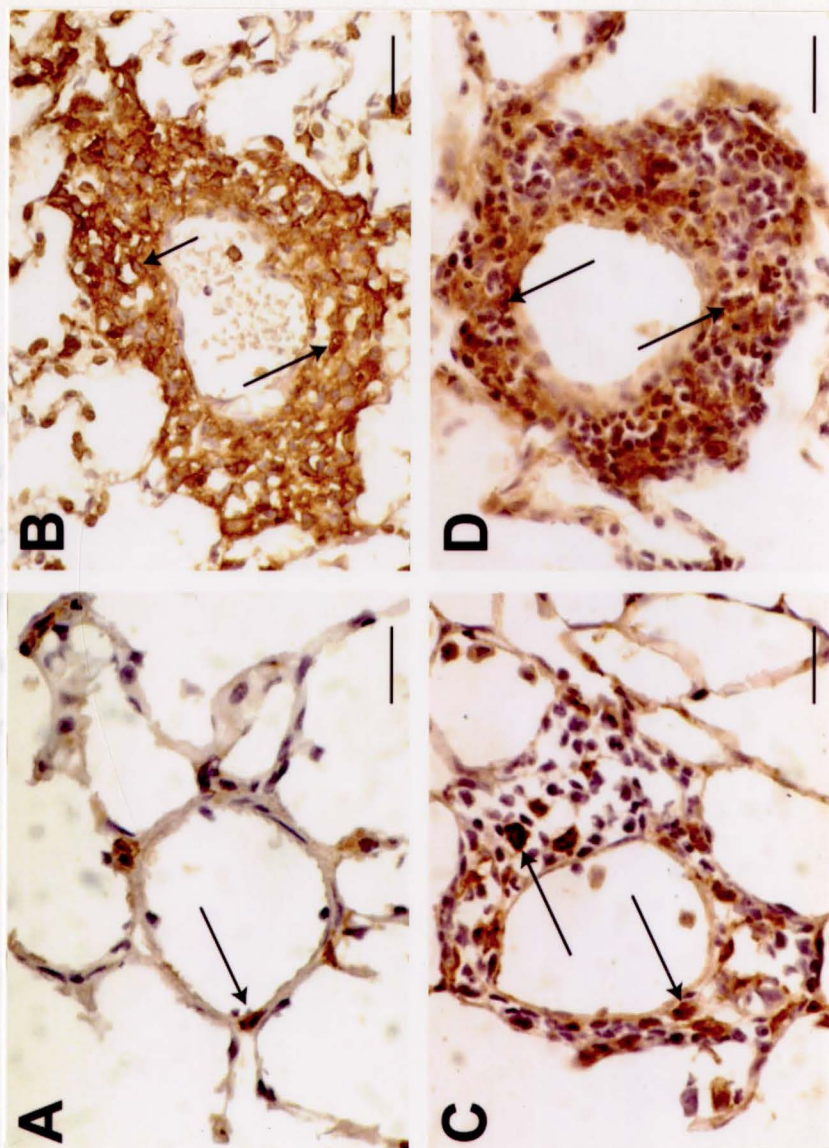

FIGURE 9. Photomicrographs representative of immunohistochemical labeling within the perivascular adventitial spaces of lung tissues throughout acute GVHD. (A) OX8-labeled mononuclear cell within the early stages of day 14 perivascular infiltration (bar indicates 30  $\mu\text{m}$  scale); (B) W3/13-labeled mononuclear cells within the perivascular infiltration characteristic of day 14 (bar indicates 20  $\mu\text{m}$  scale); (C) W3/25-labeled mononuclear cells within the perivascular infiltration characteristic of day 14 (bar indicates 20  $\mu\text{m}$  scale); (D) OX19/52-labeled mononuclear cells within the early stages of day 14 perivascular infiltration (bar indicates 20  $\mu\text{m}$  scale).

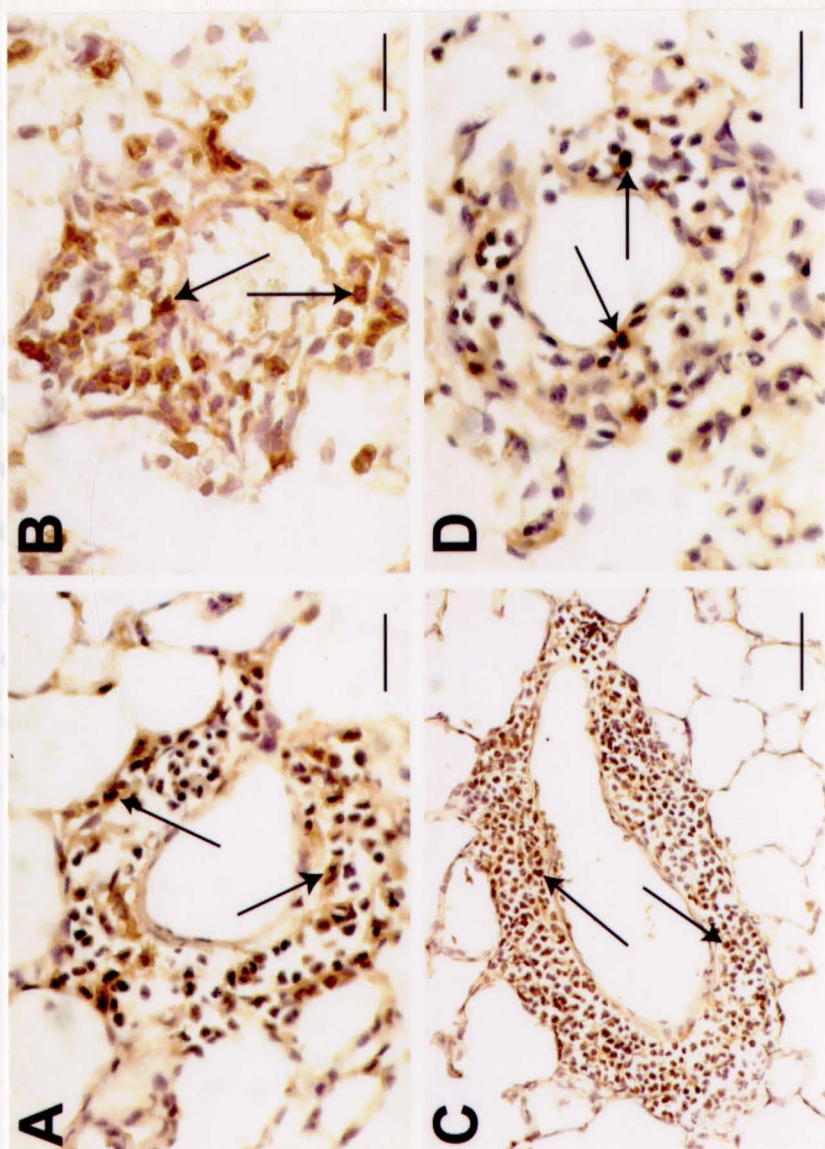

FIGURE 10. (A) Perivascular infiltrate volume density of OX-6-labeled mononuclear cells in noninjected (DA×LEW) F<sub>1</sub> controls (day 0), and DA/F<sub>1</sub> GVHD-induced, nonirradiated adult rats 3, 7, 10, 14, and 15-21 days following injection. Data were obtained using quantitative image analysis. Error bars represent means ± SEM. Statistical analyses were conducted using one-way ANOVA and Tukey post-hoc testing. (\*) Control volume density measurements were increased over day 3 values because minimal control perivascular spaces contained 1-3 OX6-stained cells. Day 3 values were lower than control volume density measurements because the number of OX6-labeled cells remained at control values, but there was an overall increase in perivascular volume (■)= $P \leq 0.05$  and (■ ■)= $P \leq 0.01$  as compared to control values. N=4 animals per time point. 480 tissue sites were assessed for quantitation.

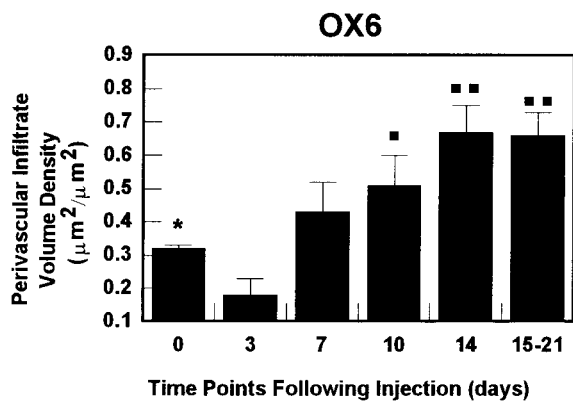

Figure 10

FIGURE 11. Perivascular infiltrate volume density of (A) ED1- and (B) OX41-stained mononuclear cells in noninjected (DA×LEW) F<sub>1</sub> controls (day 0), and DA/F<sub>1</sub> GVHD-induced, nonirradiated adult rats 3, 7, 10, 14, and 15-21 days following injection. Data were obtained using quantitative image analysis. Error bars represent means ± SEM. Statistical analyses were conducted using a one-way ANOVA and Tukey post-hoc testing. (A) ED1-labeled cells were not observed within the perivascular spaces of control or day 3 tissues (■)= $P \leq 0.01$  as compared to day 7 values. (B) OX41-labeled cells were not observed within the perivascular spaces of control, 3, 7, and 10 day tissues N=4 animals per time point. 480 tissue sites were assessed for quantitation.

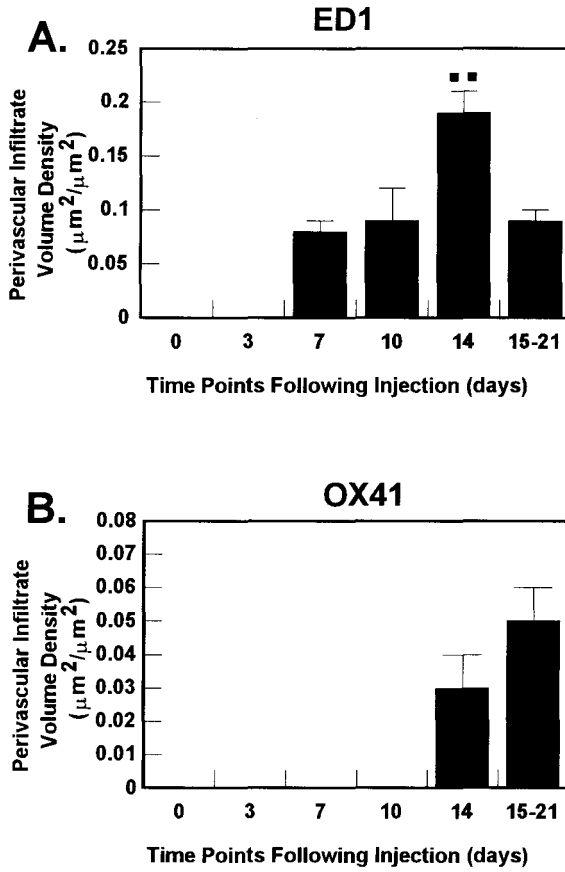

Figure 11

FIGURE 12. Perivascular infiltrate volume density of (A) OX8- and (B) W3/13-stained mononuclear cells in noninjected (DA×LEW) F<sub>1</sub> controls (day 0), and DA/F<sub>1</sub> GVHD-induced, nonirradiated adult rats 3, 7, 10, 14, and 15-21 days following injection. Data were obtained using quantitative image analysis. Error bars represent means ± SEM. Statistical analyses were conducted using a one-way ANOVA and Tukey post-hoc testing. (A) OX8-labeled cells were not observed within the perivascular spaces of control or day 3 tissues. (■)= $P \leq 0.05$  and (■ ■)= $P \leq 0.01$  as compared to day 7 values. (B) W3/13-labeled cells were not observed within the perivascular spaces of control, 3, 7, and 10 day tissues (■)= $P \leq 0.05$  and (■ ■)= $P \leq 0.01$  as compared to day 14 values. N=4 animals per time point. 480 tissue sites were assessed for quantitation.



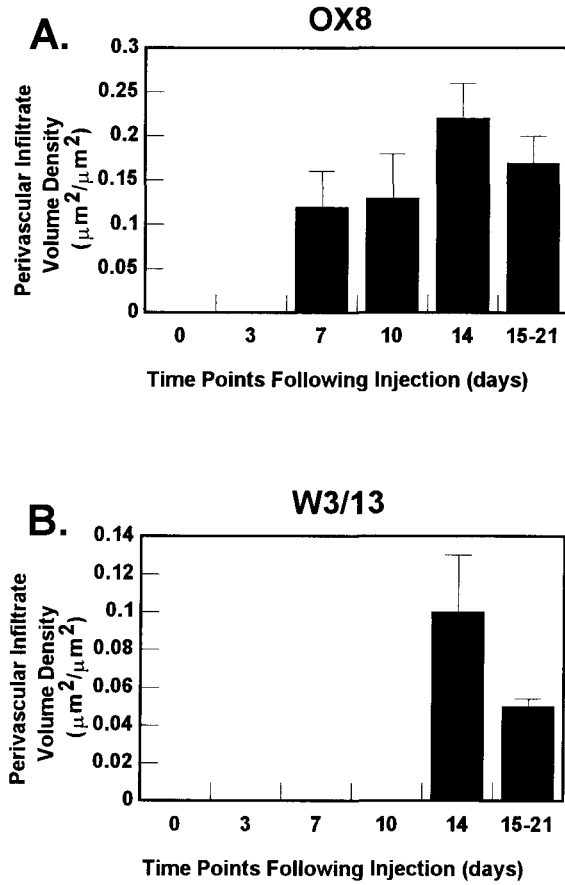

Figure 12

FIGURE 13. Perivascular infiltrate volume density of (A) W3/25- and (B) OX19/52-stained mononuclear cells in noninjected (DA×LEW) F<sub>1</sub> controls (day 0), and DA/F<sub>1</sub> GVHD-induced, nonirradiated adult rats 3, 7, 10, 14, and 15-21 days following injection. Data were obtained using quantitative image analysis. Error bars represent means ± SEM. Statistical analyses were conducted using a one-way ANOVA and Tukey post-hoc testing. (A) W3/25-labeled cells were not observed within the perivascular spaces of control or day 3 tissues (■)= $P \leq 0.05$  and (■■)= $P \leq 0.01$  as compared to day 7 values. (B) OX19/52-labeled cells were not observed within the perivascular spaces of control, 3, 7, and 10 day tissues (■)= $P \leq 0.05$  and (■■)= $P \leq 0.01$  as compared to day 14 values. N=4 animals per time point. 480 tissue sites were assessed for quantitation

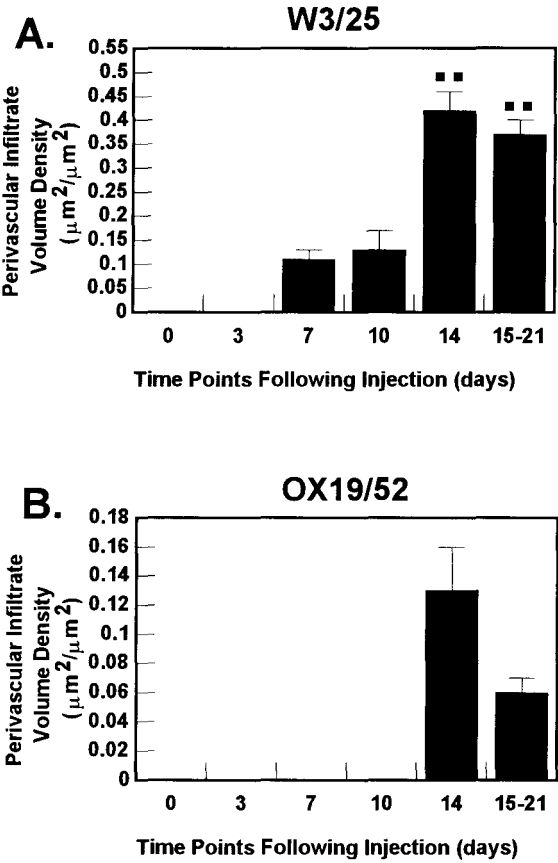

Figure 13

## CHAPTER VI

### DISCUSSION

The studies described within this dissertation have confirmed the original hypothesis that the lung is an important target organ of acute lethal GVHD. The experimental designs of Chapter's III, IV and V were based on a parental  $\rightarrow$   $F_1$  model of acute GVHD that omitted the influence of irradiation, chemotherapy, immunosuppressive drugs or overt infection. Adult (DA  $\times$  LEW)  $F_1$  hybrid rats were injected with  $1 \times 10^6$  DA parental lymphoid cells/gram body weight which produced 100% morbidity and mortality by day 21.

The data described in Chapter IV has confirmed the hypothesis that interstitial pneumonitis and lymphocytic bronchiolitis/bronchitis occur as direct result of acute GVHD. Studies were based on the histological analysis of whole lobe lung sections (4  $\mu$ m) stained with H&E, and the subsequent quantification of variations within alveolar septal width as well as perivascular volume density using light microscopic Image Analysis. Alveolar septal width and perivascular infiltrate volume density values were significantly increased above controls by day 7, and reached 2.4 and 2.6 fold increases respectively by day 21. Between days 15 - 21, the consolidation of perivascular mononuclear cell and alveolar infiltrates marked the onset of interstitial pneumonitis. The bronchiolar mononuclear cell infiltrates that characterize lymphocytic bronchiolitis/bronchitis were observed around terminal and respiratory bronchioles by day 10, fully developed between days 15 - 21, and occurred independently of interstitial pneumonitis. Furthermore, the onset of an acute GVHD-induced interstitial pneumonitis appeared to describe the "idiopathic pneumonitis" of previously undefined origin.

Consequently, Chapter IV produced data that fulfilled several primary objectives of this dissertation (see Chapter I, Introduction p. 2). Time course - The pulmonary histopathology of acute GVHD was observed by day 7 and became progressively more severe until day 21. Anatomical location - The first signs of pathogenesis began in the lung periphery around venules as well as arterioles, and advanced to include increasingly larger vessels as well as bronchioles between days 15 - 21. Histological progression - Alveolar septal thickening and perivascular mononuclear cell infiltration began by day 7, and preceded the onset of lymphocytic bronchiolitis during late-stage GVHD. The degree of pulmonary mononuclear infiltration and edema observed in Chapter IV was corroborated by an increase in lung cell yields as described in Chapter III.

Chapter IV also provided two important insights into the development of acute GVHD-induced histopathology. Histological analysis of the data obtained from Chapter IV revealed that intravascular mononuclear cells displayed an affinity/adherence for the vascular endothelium by day 7. This phenomenon of intravascular adherence occurred prior to perivascular infiltration and was most pronounced on days 7 and 10. In addition, the pulmonary histopathology produced as a direct result of acute GVHD conformed to the grading system applied during the assessment of lung allograft rejection. Consequently, the development of interstitial pneumonitis and lymphocytic bronchiolitis/bronchitis that duplicated the histopathology of lung allograft rejection provided the first evidence to implicate the lung as a target organ of acute GVHD in the adult F<sub>1</sub> hybrid rat.

Further evidence to implicate the lung as a target organ was supplied by the data obtained in Chapter V. This study was based on the immunohistochemical analysis of perivascular mononuclear cell infiltrates that characterize interstitial pneumonitis. The

phenotypic analysis of perivascular infiltrates conducted in Chapter V fulfilled the last stated objective of this dissertation (see Chapter I, Introduction p. 2). Whole left lungs were frozen, serially sectioned (4  $\mu\text{m}$ ) and incubated with a wide panel of mouse anti-rat monoclonal antibodies. The density of labeled antibodies within the perivascular space was quantified by light microscopy using Image Analysis software. The data determined that perivascular infiltration occurred in a biphasic pattern of first ED1<sup>+</sup>, OX8<sup>+</sup>, and W3/25<sup>+</sup> cells, then OX41<sup>+</sup>, W3/13<sup>+</sup>, and OX19/52<sup>+</sup> populations. OX6 was expressed in control tissues and during all time points throughout acute GVHD. OX12<sup>+</sup>, OX39<sup>+</sup>, and MOM/3F12/F2<sup>+</sup> cells were not quantifiable within perivascular infiltrates at any time point tested. Overall, volume density fluctuations occurred within 7 out of the 10 antibodies used. These results indicated that acute GVHD-induced pulmonary histopathology was a class II<sup>+</sup>, T cell and macrophage mediated response.

Chapter V also determined that OX6, OX8, ED1 and W3/25 antibodies labeled the adherent intravascular mononuclear cells observed on day 7 as described in Chapter IV. OX41<sup>+</sup>, W3/13<sup>+</sup> and OX19/52<sup>+</sup> - labeled mononuclear cells did not display an affinity/adherence for the vascular endothelium until day 10, and were not observed within the perivascular space until day 14. The results of Chapter V also showed that OX6<sup>+</sup>, ED1<sup>+</sup>, and OX41<sup>+</sup> populations have a preferential affinity for the perivascular limiting plate which contains a high concentration of Type IV collagen. The affinity of mononuclear cells containing Type IV collagenase for the limiting plate has suggested a mechanism for dissolution of the limiting plate and onset of interstitial pneumonitis.

Chapters IV and V have also provided indirect evidence to suggest that the intravascular affinity/adherence of mononuclear cells is induced by the presence of activated intravascular donor T cells that release cytokines which upregulate adhesion molecules. These

activated donor cells may be the source of cytokines such as IFN- $\gamma$ , TNF- $\alpha$ , IL-1 and IL-4 that induce class II antigen expression, upregulate endothelial adhesion molecules and promote perivascular infiltration. The potential upregulation of LFA-1/ICAM-1, ELAM-1, VCAM-1 and VLA adhesion molecules may explain the affinity/adherence of intravascular mononuclear cells and may be a factor in guiding infiltrated cells to the perivascular limiting plate.

The compiled data of Chapter's IV and V correlate well to the cutaneous, intestinal and hepatic immunopathology of acute GVHD. Each of the 3 primary target organs undergoes an increase in class II expression that is accompanied by a mononuclear infiltrate with a high proportion of CD8<sup>+</sup> T cells. Skin and intestinal tract are also influenced by an increase in IFN- $\gamma$  as well as TNF- $\alpha$ , and show an upregulation of ICAM-1, ELAM-1 and VCAM-1. The augmentation of pulmonary class II<sup>+</sup> labeling, the early infiltration of OX8<sup>+</sup> T cells, the potential upregulation of cytokine production, and the observed affinity/adherence of intravascular mononuclear cells all appear analogous to the immunopathology that characterizes target organs of acute GVHD. Consequently, comparisons between the immunopathology produced within lungs and other established target organs also appeared to confirm that the lung is a target organ of acute GVHD.

Future studies should be directed toward: (1) identifying the individual cytokines that may be produced by activated intravascular donor T cells, (2) identifying the adhesion molecules produced by those cytokines, (3) defining the synergistic relationship between CMV-induced and GVHD-induced interstitial pneumonitis, and (4) developing a method to detect the onset of acute pulmonary GVHD. In situ hybridization would be useful for identifying individual cytokines and adhesion molecules. While studies combining the administration of anti-ICAM-1 and active CMV may determine if a donor T cell/ICAM-1 complex facilitates the transportation of

CMV into the privileged perivascular space. In addition, a method needs to be developed that can access the lung periphery at multiple tissue sites early after allogeneic BMT. Data from Chapter III has demonstrated that FACS analysis of BAL cell suspensions can not detect the onset or predict the severity of acute GVHD-induced histopathology.



## CHAPTER VII

### SUMMARY

This dissertation has determined that the lung is an important target organ of acute GVHD. Data has been produced to demonstrate that: (1) FACS analysis of BAL cell suspensions may be able to suggest an ongoing immune process, but in the absence of transbronchial biopsy this method is incapable of determining the onset or progression of acute pulmonary GVHD prior to clinical symptoms occurring from the significant deterioration of normal pulmonary structure, (2) IP and LB occur as a direct result of acute GVHD, (3) IP develops prior to LB and is produced by the coalescence of perivascular and alveolar mononuclear cell infiltrates, (4) acute GVHD-induced IP and LB duplicate the histopathology of lung allograft rejection, and (5) the process of perivascular infiltration is characterized by a biphasic influx of class II<sup>+</sup>, T cell and macrophage populations.

## LITERATURE CITED

- Appelbaum, F. R., Meyers, J. D., Fefer, A., Flournoy, N., Cheever, M. A., Greenberg, P. D., Hackman, R., and Thomas, E. D. 1982. Nonbacterial nonfungal pneumonia following marrow transplantation in 100 identical twins. *Transplantation* 33: 265-68.
- Apperley, J. F., Jones, L., Hale, G., Waldmann, H., Hows, J., Rombos, Y., Tsatalas, C., Marcus, R. E., Golden, A. W. G., Gordon-Smith, E. C., Catovsky, D., Galton, D. A. G., and Goldman, J. M. 1986. Bone marrow transplantation for patients with chronic myeloid leukaemia: T-cell depletion with Campath-1 reduces the incidence of graft-versus-host disease but may increase the risk of leukaemic relapse. *Bone Marrow Transplantation* 1: 53-66.
- Atkins, R. C., and W. L. Ford. 1975. Early cellular events in a systemic graft-versus-host reaction I. The migration of responding and nonresponding donor lymphocytes. *Journal of Experimental Medicine* 141: 664-80.
- Atkinson, K., Biggs, J. C., Ting, A., Concannon, A. J., Dodds, A. J. and Pun, A. 1983. Cyclosporine A is associated with faster engraftment and less mucositis than methotrexate after allogeneic bone marrow transplantation. *British Journal of Haematology* 53: 265-70.
- Atkinson, K., Bryant, D., Delprado, W., and Biggs, J. 1989. Widespread pulmonary fibrosis as a major clinical manifestation of chronic graft-versus-host disease. *Bone Marrow Transplantation* 4: 129-32.
- Atkinson, K., Turner, J., Biggs, J. C., Dodds, A., and Concannon, A. 1991. An acute pulmonary syndrome possibly representing acute graft-versus-host disease involving the lung interstitium. *Bone Marrow Transplantation* 8: 231-34.
- Atkinson, K., Biggs, J., Cooley, M., Farrelly, H., O'Flaherty, E., and Raphael, H. 1987. A comparative study of T-cell depleted and non-depleted marrow transplantation for hematological malignancy. *Australian and New Zealand Journal of Medicine* 17: 16-23.
- Atkinson, K., Bryant, D., Biggs, J., Concannon, A., and Dodds, A. 1984. Obstructive airways disease: a rare but serious manifestation of chronic graft-versus-host disease after allogeneic marrow transplantation in humans. *Transplantation Proceedings* 16: 1030-33.
- Auböck, J., Romani, N., Grubauer, G., and Fritsch, P. 1986. HLA-DR expression on keratinocytes is a common feature of diseased skin. *British Journal of Dermatology* 114: 465-72.

- Barclay, A. N., and D. W. Mason. 1982. Induction of Ia antigen in rat epidermal cells and gut epithelium by immunological stimuli. *Journal of Experimental Medicine* 156: 1665-76.
- Barclay, A. N. 1981. The localization of populations of lymphocytes defined by monoclonal antibodies in rat lymphoid tissues. *Immunology* 42: 593-600.
- Barnes, D. W. H., and J. F. Loutit. 1955. Spleen protection: the cellular hypothesis. In *Radiobiology Symposium Liege*, ed. Z. M. Bacq, 134-35. London: Butterworths.
- Barrett, A., Depledge, M. H., and Powles, R. L. 1983. Interstitial pneumonitis following bone marrow transplantation after low dose rate total body irradiation. *International Journal of Radiation Oncology Biology and Physics* 9: 1029-33.
- Barrett, A. J., Kendra, J. R., Lucas, C. F., Joss, D. V., Joshi, R., Pendharkar, P., and Hugh-Jones, K. 1982. Cyclosporine A as prophylaxis against graft-versus-host disease in 36 patients. *British Medical Journal* 285: 162-66.
- Beilby, J. O., Cade, I. S., Jelliffe, A. M., Parkin, D. M., and Stewart, J. M. 1960. Prolonged survival of a bone marrow graft resulting in a blood group chimera. *British Medical Journal* i: 96-9.
- Beschorner, W. E., Saral, R., Hutchins, G. M., Tutschka, P. J., and Santos, G. W. 1978. Lymphocytic bronchitis associated with graft-versus-host disease in recipients of bone-marrow transplants. *New England Journal of Medicine* 9: 1030-36.
- Bevan, M. J. 1975. The major histocompatibility complex determined susceptibility to cytotoxic T cells directed against minor histocompatibility antigens. *Journal of Experimental Medicine* 142: 1349-64.
- Billett, E. E., Gunn, B., and Mayer, R.J. 1984. Characterization of two monoclonal antibodies obtained after immunization with human liver mitochondrial membrane preparations. *Journal of Biochemistry* 221: 765-76.
- Billingham, R. E. 1966-67. The biology of graft-versus-host reactions. *Harvey Lectures* 62: 21-78.
- Billingham, R. E., and W. K. Silvers. 1962. Some factors that determine the ability of cellular inocula to induce tolerance of tissue homografts. *Journal of Cellular and Comparative Physiology* 60: 183-200.
- Billingham, R. E., and L. A. Brent. 1959. Quantitative studies on tissue transplantation immunity. IV. Induction of tolerance in newborn mice and studies on the phenomenon of runt disease. *Philosophical Transactions of the Royal Society of London* 242: 439-77.
- Billingham, R. E., and L. A. Brent. 1957. A simple method for inducing tolerance of skin homografts in mice. *Transplantation Bulletin* 4: 67-71.

- Binz, H., and H. Wigzell. 1975. Shared idiotypic determination on B and T lymphocytes reactive against the same antigenic determinants. II. Determination of frequency and characteristics of idiotypic T and B lymphocytes in normal rats using direct visualization. *Journal of Experimental Medicine* 142: 1218-30.
- Bortin, M. M., Kay, H. E. M., Gale, R. P., and Rimm, A. A. 1982. Factors associated with interstitial pneumonitis after bone-marrow transplantation for acute leukemia. *Lancet* i: 437-39.
- Bradstock, K. F., Coles, R., Despas, P., Tivver, K., Koutts, J., and Hughes, W. G. 1984. Fatal obstructive airways disease after bone marrow transplantation. *Transplantation Proceedings* 16: 1034-36.
- Breathnach, S. M., and S. I. Katz. 1983. Keratinocytes synthesize Ia antigen in acute cutaneous graft-versus-host disease. *Journal of Immunology* 131: 2741-44.
- Breuer, R., Or, R., Lijovetzky, G., Naparstek, E., Engelhard, D., Lafair, J., Weshler, Z., and Slavin, S. 1988. Interstitial pneumonitis in T cell-depleted bone marrow transplantation. *Bone Marrow Transplantation* 3: 625-30.
- Brideau, R. J., Carter, P. B., McMaster, W. R., Mason, D. W., and Williams, A. F. 1980. Two subsets of rat lymphocytes defined with monoclonal antibodies. *European Journal of Immunology* 10: 609-15.
- Brown, W. R. A., Barclay, A. N., Sunderland, C. A., and Williams, A. F. 1981. Identification of a glycophorin-like molecule at the cell surface of rat thymocytes. *Nature* 289: 456-60.
- Burckhardt, J. J., and B. Guggenheim. 1979. Cyclosporine A: In vivo and in vitro suppression of rat T-lymphocyte function. *Immunology* 36: 753-57.
- Cantor, H. 1972. The effects of anti-theta serum upon graft vs. host activity of spleen and lymph node cells. *Cellular Immunology* 3: 461-469.
- Clancy, J. Jr, Klein, R. M., Weddle, S. L. 1981. Stimulation of cellular proliferation in the adult rat submandibular gland during acute graft-versus-host disease. *Transplantation* 31: 296-99.
- Clancy, J. Jr, and Mauser, L. 1981. The absolute level of IgG Fc and C3 receptor positive T, B, and null leukocytes within various lymphoid compartments during acute graft-versus-host disease in the adult rat. *Transplantation* 32: 401-08.
- Clancy, J. Jr, 1984. Cellular basis of graft-versus-host reactions. *American Journal of Anatomy* 170: 491-99.
- Clancy, J. Jr, Goral, J., and Kovacs, E. J. 1990. Expression of cytokine genes (TNF- $\alpha$ , TGF- $\beta$ , and IFN- $\gamma$ ) in acute lethal graft versus host disease. *The Physiological and Pathological Effects of Cytokines* 165-170.

- Cohen, J. A., Vos, O., and van Bekkum, D. W. 1957. The present status of radiation protection by chemical and biological agent in mammals. In *Advances in Radiobiology*, ed. G. C. de Hevesy, A. G. Forssberg, and J. D. Abbatt, 134-44. Edinburgh: Oliver and Boyd.
- Collart, M., Belin, D., Vassalli, J. D., de Kossodo, S., and Vassalli, P. 1986.  $\gamma$ -interferon enhances macrophage transcription of the tumor necrosis factor/cachectin, interleukin 1 and urokinase genes, which are controlled by short lived repressors. *Journal of Experimental Medicine* 164: 2113-18.
- Cordonnier, C., Bernaudin, J-F., Bierling, P., Huet, Y., and Vernant, J-P. 1986. Pulmonary complications occurring after allogeneic bone marrow transplantation: a study of 130 consecutive transplanted patients. *Cancer* 58: 1047-54.
- Crawford, S. W., and R. C. Hackman. 1993. Clinical course of idiopathic pneumonia after bone marrow transplantation. *American Review of Respiratory Diseases* 147: 1393-1400.
- Dallman, M. J., Mason, D. W., and Webb, M. 1982. The roles of host and donor cells in the rejection of skin allografts by T cell-deprived rats injected with syngeneic T cells. *European Journal of Immunology* 12: 511-18.
- Dallman, M. J., Thomas, M. L., and Green, J. R. 1984. MRC OX-19: a monoclonal antibody that labels rat T lymphocytes and augments in vitro proliferative responses. *European Journal of Immunology* 14: 260-67.
- Danchakoff, V. 1920. Equivalence of different hematopoietic anlagen (By method of stimulation of their stem cells) I. Spleen. *American Journal of Anatomy* 20: 255-328.
- Danchakoff, V. 1918. Equivalence of different hematopoietic anlagen (By method of stimulation of their stem cells) II. Grafts of adult spleen on the allantois and response of the allantoic tissues. *American Journal of Anatomy* 24: 127-89.
- Dausset, J. 1958. Iso-leuco-anticorps. *Acta Haematologica* (Basel) 20: 156-66.
- Deeg, H. J., Storb, R., Weiden, P. L., Raff, R. F., Sale, G. E., Atkinson, K., Graham, T. C., and Thomas E. D. 1982. Cyclosporine A and methotrexate in canine marrow transplantation: engraftment, graft versus host disease and induction of tolerance. *Transplantation* 34: 30-5.
- Deeg, H. J., Storb, R., Thomas, E. D., Kennedy, M. S., Flournoy, N., Buckner, C. D., Clift, R., Doney, K., Sale, G., Sanders, J., and Witherspoon, R. 1983. Marrow transplantation for acute nonlymphoblastic leukemia in first remission: preliminary results of a randomized trial comparing cyclosporine and methotrexate for the prophylaxis of graft-versus-host disease. *Transplantation Proceedings* 15: 1385-88.
- DeMeester, S. R., Rolfe, M. W., Kunkel, S. L., Swiderski, D. L., Lincoln, P. M., Deeb, G. M., and Strieter, R. M. 1993. The bimodal expression of tumor necrosis factor- $\alpha$  in association with rat lung reimplantation and allograft rejection. *Journal of Immunology* 150: 2494-2505.

- DeWitte, T., Hoogenhout, J., De Pauw, B., Holdrinet, R., Janssen, J., Wessels, J., van Daal, W., Hustinx, T., and Haanen, C. 1986. Depletion of donor lymphocytes by counterflow centrifugation successfully prevents acute graft-versus-host disease in matched allogeneic marrow transplantation. *Blood* 67: 1302-08.
- Dijkstra, C. D., Döpp, E. A., Joling, P., and Kraal, G. 1985. The heterogeneity of mononuclear phagocytes in lymphoid organs: distinct macrophage subpopulations in the rat recognized by monoclonal antibodies ED1, ED2 and ED3. *Immunology* 54: 589-99.
- Dilly, S., and J. P. Sloane. 1985. An immunohistochemical study of human hepatic graft-versus-host disease. *Clinical Experimental Immunology* 62: 545-53.
- Dilly, S. A., and J. P. Sloane. 1987. Changes in rectal leucocytes after allogeneic bone marrow transplantation. *Clinical Experimental Immunology* 67: 151-58.
- Down, J. D. 1986. The nature and relevance of late lung pathology following localized irradiation of the thorax in mice and rats. *British Journal of Cancer* 53: 330-32.
- Down, J. D., Mauch, P., Warhol, M., Neben, S., and Ferrara, J. L. M. 1992. The effect of donor T lymphocytes and total-body irradiation on hemopoietic engraftment and pulmonary toxicity following experimental allogeneic bone marrow transplantation. *Transplantation* 54: 802-8.
- Duquesnoy, R. J., Trager, J. D. K., and Zeevi, A. 1991. Propagation and characterization of lymphocytes from transplant biopsies. *Critical Reviews in Immunology* 10: 455-80.
- Dustin, M. L., Singer, K.H., Tuck, D. T., and Springer, T. A. 1988. Adhesion of T lymphoblasts to epidermal keratinocytes is regulated by interferon  $\gamma$  and is mediated by intercellular adhesion molecule 1 (ICAM-1). *Journal of Experimental Medicine* 167: 1323-40.
- Dyer, M. J. S., and S. V. Hunt. 1981. Committed T lymphocyte stem cells of rats: characterization by surface W3/13 antigen and radiosensitivity. *Journal of Experimental Medicine* 154: 1164-77.
- Elie, R., and W. S. Lapp. 1977. Graft-versus-host induced immunosuppression. Mechanism of depressed T helper cell function in vitro. *Cellular Immunology* 21: 38-48.
- Elkins, W. L., and J. Palm. 1966. Identification of a single strong histocompatibility locus in the rat by normal spleen-cell transfer. *Annals of the New York Academy of Science* 129: 573-80.
- Elliot, J. F., Lin, Y., Mizel, S. B., Bleackley, R. C., Harnish, D. G., and Paetkau, V. 1984. Induction of interleukin 2 messenger RNA inhibited by cyclosporine. *Science* 226: 1439-41.
- Elson, C. O., Reilly, R. W., and Rosenberg, I. H. 1977. Small intestinal injury in the GVHR: an innocent bystander phenomenon. *Gastroenterology* 72: 886-89.

- Epstein, R. J., McDonald, G. B., Sale, G. E., Shulman, H. M., and Thomas, E. D. 1980. The diagnostic accuracy of the rectal biopsy in acute graft-versus-host disease: a prospective study of thirteen patients. *Gastroenterology* 78: 764-71.
- Ferrara, J. L. M., and H. J. Deeg. 1991. Graft-versus-Host Disease. *New England Journal of Medicine* 324: 667-74.
- Filipovich, A. H., Valleria, D. A., Youle, R. J., Haake, R., Blazar, B. R., Arthur, D., Neville, D. M. Jr, Ramsay, N. K. C., McGlave, P., and Kersey, J. H. 1987. Graft-versus-host disease prevention in an allogeneic bone marrow transplantation from histocompatible siblings. *Transplantation* 44: 62-9.
- Filipovich, A. H., Youle, R. J., Neville, D. M. Jr, Valleria, D. A., Qnones, R. R., and Kersey, J. H. 1984. Ex-vivo treatment of donor bone marrow with anti-T-cell immunotoxins for prevention of graft-versus-host disease. *Lancet* i: 469-71.
- Ford, C. E., Hamerton, J. L., Barnes, D. W. H., and Loutit, J. F. 1956. Cytological identification of radiation chimaeras. *Nature* 177: 452-54.
- Fox, M. 1962. Cytological estimation of proliferating donor cells during graft-versus-host disease in F<sub>1</sub> hybrid mice injected with parental lymphoid cells. *Immunology* 5: 489-95.
- Gill, T. J. III, Smith, G. J., Wissler, R. W., and Kunz, H. W. 1989. The rat as an experimental animal. *Science* 245: 269-76.
- Glucksberg, H., Storb, R., Fefer, A., Buckner, C. D., Neiman, P. E., Clift, R. A., Lerner, K. G., and Thomas, E. D. 1974. Clinical manifestations of graft-versus-host disease in human recipients of marrow from HLA-matched sibling donors. *Transplantation* 18: 295-304.
- Goldfeld, A. E., McCaffery, P. G., Strominger, J. L. and Rao, A. 1993. Identification of a novel cyclosporine-sensitive element in the human tumor necrosis factor  $\alpha$  gene promoter. *Journal of Experimental Medicine* 178: 1365-79.
- Goulmy, E., Blokland, E., Gratama, J. W., Zwaan, F. E., and van Rood, J. J. 1984. Detection of minor histocompatibility antigens by MHC restricted cytotoxic T lymphocytes generated during graft versus host disease. *Experimental Hematology* 12(S15): 77-8.
- Gowans, J. L. 1962. The fate of parental strain lymphocytes in F<sub>1</sub> hybrid rats. *Annals of the New York Academy of Sciences* 99: 432-55.
- Graneli-Piperno, A., Keane, M., and Steinman, R. M. 1988. Evidence that cyclosporine inhibits cell-mediated immunity primarily at the level of the T lymphocyte rather than the accessory cell. *Transplantation* 46: 53s-60s.
- Graneli-Piperno, A., Inaba, K., and Steinman, R. M. 1984. Stimulation of lymphokine release from T lymphokines: requirements for mRNA synthesis and inhibition by cyclosporine A. *Journal of Experimental Medicine* 160: 1792-1802.

- Granelli-Piperno, A., Andrus, L., and Steinman, R. M. 1986. Lymphokine and non-lymphokine mRNA levels in stimulated human T cells: kinetics, mitogen requirements, and effects of cyclosporine A. *Journal of Experimental Medicine* 163: 922-35.
- Greve, J. M., Davis, G., Meyer, A. M., Forte, C. P., Connolly-Yost, S., Marior, C. W., Kamarck, M. E., and McClelland, A. 1989. The major human rhinovirus receptor is ICAM-1. *Cell* 56: 839-47.
- Gross, N. J. 1977. Pulmonary effects of radiation therapy. *Annals of Internal Medicine* 86: 81-92.
- Grundy, J. E., Shanley, J. D., and Shearer, G. M. 1985. Augmentation of graft-versus-host reaction by cytomegalovirus infection resulting in interstitial pneumonitis. *Transplantation* 39: 548-53.
- Guy-Grand, D., and P. Vassalli. 1986. Gut injury in mouse graft-versus-host reaction. Study of its occurrence and mechanisms. *Journal of Clinical Investigations* 77: 1584-95.
- Halle-Pannenko, O., Pritchard, L. L., Motta, R., and Mathé, G. 1978. Non-H-2 antigens can induce high GVH mortality in adult recipients of normal cells. *Biomedicine* 29: 253-55.
- Hamilton, B. L., Bevan, M. J., and Parkman, R. 1981. Anti-recipient cytotoxic T lymphocyte precursors are present in the spleens of mice with acute graft-versus-host disease due to minor histocompatibility antigens. *Journal of Immunology* 126: 621-25.
- Henslee, P. J., Thompson, J. S., Romond, E. H., Doukas, M. A., Metcalfe, M., Marshall, M. E., and MacDonald, J. S. 1987. T cell depletion of HLA and haploidentical marrow reduces graft-versus-host disease but it may impair a graft-versus-leukemia effect. *Transplantation Proceedings* 19: 2701-06.
- Heurlin, N., Lönnqvist, B., Tollemar, J., and Ehrnst, A. 1989. Fiberoptic bronchoscopy for diagnosis of opportunistic pulmonary infections after bone marrow transplantation. *Scandinavian Journal of Infectious Diseases* 21: 359-66.
- Holland, H. K., Wingard, J. R., Beschorner, W. E., Saral, R., and Santos, G. W. 1988. Bronchiolitis obliterans in bone marrow transplantation and its relationship to chronic graft-v-host disease and low serum IgG. *Blood* 72: 621-27.
- Holt, P. G., Degebrodt, A., Venaille, T., O'Leary, C., Krska, K., Flexman, J., Farrell, H., Shellam, G., Young, P., Penhale, J., Robertson, T., and Papadimitriou, J. M. 1985. Preparation of interstitial lung cells by enzymatic digestion of tissue slices: preliminary characterization by morphology and performance in functional assays. *Immunology* 54: 139-47.
- Holt, P. G. 1979. Alveolar macrophages. I. A simple technique for the preparation of high numbers of viable alveolar macrophages from small laboratory animals. *Journal of Immunological Methods* 27: 189-98.



- Holt, P. G. and M. A. Schon-Hegrad. 1987. Localization of T cells, macrophages and dendritic cells in rat respiratory tract tissue: implications for immune function studies. *Immunology* 62: 349-56.
- Howard, J. G., Michie, D., and Simonsen, M. 1961. Splenomegaly as a host response in graft-versus-host disease. *British Journal of Experimental Pathology* 42: 476-85.
- Huchet, R., Bruley-Rosset, M., Mathiot, C., Grandjon, D., and Halle-Pannenko, O. 1993. Involvement of IFN- $\gamma$  and transforming growth factor- $\beta$  in graft-vs-host reaction-associated immunosuppression. *Journal of Immunology* 150: 2517-24.
- Hunninghake, G. W., Gadek, J. E., Kawanami, O., Ferrans, V. J., and Crystal, R. G. 1979. Inflammatory and immune processes in the human lung in health and disease: evaluation by bronchoalveolar lavage. *American Journal of Pathology* 97: 149-206.
- Jones, B., Kramer, S. S., Saral, R., Beschorner, W. E., Yolken, R. H., Townsend, T. R., Yeager, A. M., Lake, A., Tutschka, P., and Santos, G. W. 1988. Gastrointestinal inflammation after bone marrow transplantation: graft-versus-host disease or opportunistic infection? *American Journal of Radiology* 150: 277-81.
- Keane, T. J., Van Dyk, J., and Rider, W. D. 1981. Idiopathic interstitial pneumonia following bone marrow transplantation: the relationship with total body irradiation. *International Journal of Radiation Oncology Biology and Physics* 7: 1365-70.
- Klein, R. M., Clancy, J. Jr, and Stuart, S. 1982. Acute lethal graft-versus-host disease stimulates cellular proliferation in the adult rat liver. *Cell and Tissue Kinetics* 15: 651-60.
- Knobloch, C., and G. Dennert. 1988. Loss of F<sub>1</sub> hybrid resistance to bone marrow grafts after injection of parental lymphocytes. *Transplantation* 45: 175-83.
- Korngold, R., and J. Sprent. 1987. Variable capacity of L3T4<sup>+</sup> T cells to cause lethal graft-versus-host disease across minor histocompatibility barriers in mice. *Journal of Experimental Medicine* 165: 1552-64.
- Korngold, R., and J. Sprent. 1983. Lethal graft-versus-host disease across minor histocompatibility barriers in mice. *Clinics in Haematology* 12: 681-93.
- Korngold, R., and J. Sprent. 1990. T-cell subsets in graft-vs.-host disease. In: *Graft-vs.-Host disease: immunology, pathology, and treatment*, eds. S. J. Burakoff, H. J. Deeg, J. Ferrara, K. Atkinson, 31-49. New York: Dekker.
- Korngold, R., and J. Sprent. 1978. Lethal graft-versus-host disease following bone marrow transplantation across minor histocompatibility barriers in mice: prevention by removing mature T cells from marrow. *Journal of Experimental Medicine* 148: 1687-98.
- Korngold, R., and J. Sprent. 1985. Surface markers of T cells causing lethal graft-versus-host disease to class I versus class II H-2 differences. *Journal of Immunology* 135: 3004-10.

- Krensky, A. M., Weiss A., Crabtree G., Davis, M. M., and Parham, P. 1990. T-lymphocyte-antigen interactions in transplant rejection. *New England Journal of Medicine* 322: 510-17.
- Kurohara, S. S., and G. W. Cassarett. 1972. Effects of single thoracic X-ray exposure in rats. *Radiation Research* 52: 263-90.
- Lampert, I. A., Janossy, G., Suitters, A. J., Bofill, M., Palmer, S., Gordon-Smith, E., Prentice, H. G. and Alero, J. 1982. Immunological analysis of the skin in graft versus host disease. *Clinical Experimental Immunology* 50: 123-31.
- Lampert, I. A., Janossy, G., Suitters, A. J., Bofill, M., Palmer, S., Gordon-Smith, E., Prentice, H. G., and Thomas, A. 1982. Immunological analysis of the skin in graft versus host disease. *Clinical Experimental Immunology* 50: 123-31.
- Larsson, E. L. 1980. Cyclosporine A and dexamethasone suppress T cell responses by selectively acting at distinct sites of the triggering process. *Journal of Immunology* 124: 2828-33.
- Law, M. P., Ahier, R. G., and Coultas, P. G. 1986. The role of vascular injury in the radiation response of mouse lung. *British Journal of Cancer* 53: 327-29.
- Lehnert, S., Rybka, W. B., and Seemayer, T. A. 1986. Amplification of the graft-versus-host reaction by partial body irradiation. *Transplantation* 41: 675-79.
- Leoni, P., Garcia, R. C., and Allison, A. C. 1978. Effects of cyclosporine A on human lymphocytes in culture. *Journal of Clinical and Laboratory Immunology* 1: 67-72.
- Leskinen, R., Taskinen, E., Volin, L., Tukiainen, P., Ruutu, T., and Häyry, P. 1990. Use of bronchoalveolar lavage cytology and determination of protein contents in pulmonary complications of bone marrow transplant recipients. *Bone Marrow Transplantation* 5: 241-45.
- Lever, R., Turbitt, M., Mackie, R., Hann, I., Gibson, B., Burnett, A., and Willoughby, M. 1986. A prospective study of the histological changes in the skin in patients receiving bone marrow transplants. *British Journal of Dermatology* 114: 161-70.
- Lindsley, D. L., Odell, T. T. Jr, and Tausche, F. G. 1955. Implantation of functional erythropoietic elements following total-body irradiation. *Proceedings of the Society for Experimental Biology and Medicine* 90: 512-15.
- Lorenz, E., Congdon, C. C., and Uphoff, D. E. 1952. Modification of acute irradiation injury in mice and guinea pigs by bone marrow injection. *Radiology* 58: 863-77.
- Lorenz, E., Uphoff, D. E., Reid, T. R., and Shelton, E. 1951. Modification of irradiation injury in mice and guinea pigs by bone marrow infections. *Journal of the National Cancer Institute* 12: 197-201.

- Lorenz, E., and C. C. Congdon. 1954. Modification of lethal irradiation injury in mice by injection of homologous and heterologous bone marrow. *Journal of the National Cancer Institute* 14: 955-61.
- Lowenberg, B., Wagemaker, E., van Bekkum, D. W., Sizoo, W., Sintnicolass, K., Hendriks, W., and Hagenbeen, A. 1986. Graft-versus-host disease following transplantation of "one log" versus "two log" T lymphocyte depleted bone marrow from HLA-identical donors. *Bone Marrow Transplantation* 1: 133-40.
- Maraninchi, D., Blaise, D., Rio, B., Leblond, V., Dreyfus, F., Gluckman, E., Guyotat, D., Pico, J. L., Michallet, M., and Ifrah, N. 1987. Impact of T-cell depletion on outcome of allogeneic bone-marrow transplantation for standard-risk leukaemias. *Lancet* i: 175-78.
- Marshak, A., Doherty, P. C., and Wilson, D. B. 1977. The control of specificity of cytotoxic T lymphocytes by the major histocompatibility complex (Ag-B) in rats and identification of a new alloantigen system showing no Ag-B restriction. *Journal of Experimental Medicine* 146: 1773-90.
- Martin, S. D., Staunton, D. E., Springer, T. A., Stratowa, C., Sommergruber, W., and Merluzzi, V. J. 1990. A soluble form of intercellular adhesion molecule-1 inhibits rhinovirus infection. *Nature* 344: 70-2.
- Martin, P. J., Hansen, J. A., Torok-Storb, B., Moretti, L., Press, O., Storb, R. Thomas, E. D., Weiden, P. L., and Vietta, E. S. 1988. Effects of treating with a CD3-specific immunotoxin for prevention of acute graft-versus-host disease. *Bone Marrow Transplantation* 3: 437-44.
- Martin, P. J., Hansen, J. A., Buckner, C. D., Sanders, J. E., Deeg, H. J., Stewart, P., Applebaum, F. R., Clift, R., Fefer, A., Witherspoon, R. P., Kennedy, M. S., Sullivan, K. M., Flournoy, N., Storb, R., and Thomas E. D. 1985. Effects of in vitro depletion of T cells in HLA-identical allogeneic marrow grafts. *Blood* 66: 664-72.
- Mason, D. W., Dallman, M., and Barclay, A. N. 1981. Graft-versus-host disease induces expression of Ia antigens in rat epidermal cells and gut epithelium. *Nature* 293: 150-51.
- Mason, D. W., Arthur, R. P., Dallman, M. J., Green, J. R., Spickett, G. P., and Thomas, M. L. 1983. Functions of rat T-lymphocyte subsets isolated by means of monoclonal antibodies. *Immunological Review* 74: 57-82.
- Mason, D. W. 1981. Subsets of T cells in the rat mediating lethal graft-versus-host disease. *Transplantation* 32: 222-26.
- Mathé, G., Jammet, H., Pendic, B., Schwarzenberg, L., Duplan, J. F., Maupin, B., Latarjet, R., Larrieu, M. J., Kalic, D., and Djukic, Z. 1959. Transfusions et greffes de moelle osseuse homologue chez des humains irradiés a haute dose accidentellement. *Revue Française Études Cliniques et Biologiques* 4: 226-38.

- Mathé, G., Amiel, J. L., Schwarzenberg, L., Cattani, A., and Schneider M. 1963. Haematopoietic chimera in man after allogeneic (homologous) bone-marrow transplantation. *British Medical Journal* ii: 1633-35.
- McDonald, G. B. 1988. Graft-versus-host disease of the intestine and liver. *Immunology and Allergy Clinics of North America* 8: 543-57.
- McDonald, G. B., Shulman, H. M., Wolford, J. L., and Spencer, G. D. 1987. Liver disease after human marrow transplantation. *Seminars in Liver Disease* 7: 210-29.
- McGregor, D. D. 1968. Bone marrow origin of immunologically competent lymphocytes in the rat. *Journal of Experimental Medicine* 127: 953-66.
- McMaster, R. W., and A. F. Williams. 1979. Identification of Ia glycoproteins in rat thymus and purification from rat spleen. *European Journal of Immunology* 9: 426-33.
- Medawar, P. B. 1963. Introduction: definition of the immunologically competent cell. *Ciba Foundation Study Group* 16: 1-5.
- Meyers, J. D., Flournoy, N., and Thomas, E. D. 1982. Nonbacterial pneumonia after allogeneic marrow transplantation: a review of ten year's experience. *Reviews of Infectious Disease* 4: 1119-32.
- Meyers, J. D., Spencer, H. C., Jr, Watts, J. C., Gregg, M. B., Stewart, J. A., Troupin, R. H. and Thomas, E. D. 1975. Cytomegalovirus pneumonia after human marrow transplantation. *Annals of Internal Medicine* 82: 181-88.
- Meyers, J. D., Flournoy, N., and Thomas, E. D. 1980. Cytomegalovirus infection and specific cell-mediated immunity after marrow transplant. *Journal of Infectious Diseases* 142: 816-24.
- Migdalska, K. Z. 1958. Special section - transplantation of bone marrow. *Blood* 13: 300-01.
- Milburn, H. J., Grundy, J. E., Du Bois, R. M., Prentice, H. G., and Griffiths, P. D. 1988. Humoral immune responses within the lung of bone marrow transplant recipients studied by bronchoalveolar lavage. *Clinical and Experimental Immunology* 72: 309-14.
- Miller, W., Flynn, P., McCullough, J., Balfour, H. H. Jr, Goldman, A., Haake, R., McGlave, P., Ramsay, N., and Kersey, J. 1986. Cytomegalovirus infection after bone marrow transplantation: an association with acute graft-v-host disease. *Blood* 67: 1162-67.
- Mitchison, N. A. 1956. The colonization of irradiated tissue by transplanted spleen cells. *British Journal of Experimental Pathology* 37: 239-47.
- Mitsuyasu, R. T., Champlin, R. E., Gale, R. P., Ho, W. G., Lenarsky, C., Winston, D., Selch, M., Elashoff, R., Giorgi, J. V., Wells, J., Terasaki, P., Billing, R., and Feig, S. 1986. Treatment of donor bone marrow with monoclonal anti-T-cell antibody and complement for the prevention of graft-versus-host disease: a prospective, randomized, double-blind trial. *Annals of Internal Medicine* 105: 20-26.

- Morrison, M., and A. A. Samwick. 1940. Intramedullary (sternal) transfusion of human bone marrow. *Journal of the American Medical Association* 115: 1708-11.
- Moser, M., Mizuochi, T., Sharrow, S. O., Singer, A., and Shearer, G. M. 1987. Graft-vs-host reaction limited to a class II MHC difference results in a selective deficiency in L3T4<sup>+</sup> but not in Lyt-2<sup>+</sup> T helper cell function. *Journal of Immunology* 138: 1355-62.
- Moser, M., Sharrow, S. O., and Shearer, G. M. 1988. Role of L3T4<sup>+</sup> and Lyt-2<sup>+</sup> donor cells in graft-versus-host immune deficiency induced across a class I, class II, or whole H-2 difference. *Journal of Immunology* 140: 2600-08.
- Mowat, A. Mcl., and A. Ferguson. 1982. Intraepithelial lymphocyte count and crypt hyperplasia measure the mucosal component of the graft-versus-host reaction in mouse small intestine. *Gastroenterology* 83: 417-23.
- Mowat, A. 1989. Antibodies to IFN- $\gamma$  prevent immunologically mediated intestinal damage in murine graft-versus-host reaction. *Immunology* 68: 18-23.
- Muller-Ruchholtz, W., Wottge, H-U., and Muller-Hermelink, H. K. 1976. Bone marrow transplantation in rats across strong histocompatibility barriers by selective elimination of lymphoid cells in donor marrow. *Transplantation Proceedings* 8: 537-41.
- Murphy, J. B. 1916. The effect of adult chicken organ graft on the chick embryo. *Journal of Experimental Medicine* 24: 1-6.
- Neiman, P. E., Thomas, E. D., Reeves, W. C., Sale, G., Lerner, K. G., Buckner, C. D., Clift, R. A., Storb, R., Weiden, P. L., and Fefer, A. 1976. Opportunistic infection and interstitial pneumonia following marrow transplantation for aplastic anemia and hematologic malignancy. *Transplantation Proceedings* 8: 663-66.
- Neiman, P., Wasserman, P. B., Wentworth, B. B., Kao, G. F., Lerner, K. G., Storb, R., Buckner, C. D., Clift, R. A., Fefer, A., Fass, L., Glucksberg, H., and Thomas, E. D. 1973. Interstitial pneumonia and cytomegalovirus infection as complications of human marrow transplantation. *Transplantation* 15: 478-85.
- Neiman, P. E., Reeves, W., Ray, G., Flournoy, N., Lerner, K. G., Sale, G. E., and Thomas, E. D. 1977. A prospective analysis of interstitial pneumonia and opportunistic viral infection among recipients of allogeneic bone marrow grafts. *Journal of Infectious Diseases* 136: 754-67.
- Niederwieser, D., Auböck, F., Troppmair, J., Herold, M., Schuler, G., Boeck, G., Lotz, J., Fritsch, P., and Huber, C. 1988. IFN-mediated induction of MHC antigen expression of human keratinocytes and its influence on in vitro alloimmune responses. *Journal of Immunology* 140: 2556-64.
- Niedobitek, G., Finn, T., Herbst, H., Gerges, J., Grillner, I., Landqvist, M., Würgart, Z. B., and Stein, H. 1988. Detection of cytomegalovirus by in situ hybridization and immunohistochemistry using the new monoclonal antibody CCH2: a comparison of methods. *Journal of Clinical Pathology* 41: 1005-9.

- Norton, J., and J. P. Sloane. 1991. ICAM-1 expression on epidermal keratinocytes in cutaneous graft-versus-host disease. *Transplantation* 51: 1203-6.
- Norton, J., Sloane, J. P., Al-Saffar, N., and Haskard, D. O. 1991. Vessel associated adhesion molecules in normal skin and acute graft-versus-host disease. *Journal of Clinical Pathology* 44: 586-91.
- Norton, J., Al-Saffar, N., and Sloane, J. P. 1992. Adhesion molecule expression in human hepatic graft-versus-host disease. *Bone Marrow Transplantation* 10: 153-56.
- Norton, J., Sloane, J. P., Al-Saffar, N., and Haskard, D. O. 1992. Expression of adhesion molecules in human intestinal graft-versus-host disease. *Clinical Experimental Immunology* 87: 231-36.
- Nowell, P. C., Cole, L. J., Habermeyer, J. G., and Roan, P. L. 1956. Growth and continued function of rat marrow cells in x-irradiated mice. *Cancer Research* 16: 258-61.
- O'Kunewick, J. P., Meredith, R. F., Raikow, R. B., Buffo, M. J., and Jones, D. L. 1982. Possibility of three distinct and separable components to fatal graft-versus-host reaction. *Experimental Hematology* 10: 277-291.
- O'Reilly, R. J., Collins, N. H., Kernan, N. A., Brochstein, J., Dinsmore, R., Kirkpatrick, D., Siena, S., Keever, C., Jordan, B., Shank, B., Wolf, L., Dupont, B., and Reisner, Y. 1985. Transplantation of marrow depleted T cells by soybean lectin agglutination and E-rosette depletion: major histocompatibility complex-related graft resistance in leukemic transplant patients. *Transplantation Proceedings* 17: 455-59.
- Onoe, K., Fernandes, G., and Good, R. A. 1980. Humor and cell-mediated immune responses in fully allogeneic bone marrow chimera in mice. *Journal of Experimental Medicine* 151: 115-132.
- Osgood, E. E., Riddle, M. C. and Mathews, T. J. 1939. Aplastic anemia treated with daily transfusions and intravenous marrow. *Annals of Internal Medicine* 13: 357-67.
- Owens, A. H. Jr, and G. W. Santos. 1968. The induction of graft-versus-host disease in mice treated with cyclophosphamide. *Journal of Experimental Medicine* 128: 277-91.
- Paterson, D. J., Jefferies, W. A., Green, J. R., Brandon, M. R., Cortesy, P., Puklavec, M., and Williams, A. F. 1987. Antigens of activated rat T lymphocytes including a molecule of 50,000 M detected only on CD4 positive T blasts. *Molecular Immunology* 24: 1281-90.
- Paulin, T., Ringdén, O., Lönnqvist, B., Wahren, B., and Nilsson, B. 1986. The importance of pre-bone marrow transplantation serology in determining subsequent cytomegalovirus infection: an analysis of risk factors. *Scandinavian Journal of Infectious Diseases* 18: 199-209.
- Perreault, C., Cousineau, S., D'Angelo, G., Gyger, M., Nepveu, F., Boileau, J., Bonny, Y., Lacombe, M., and Laval, R. 1985. Lymphoid interstitial pneumonia after allogeneic bone marrow transplantation: a possible manifestation of chronic graft-versus-host disease. *Cancer* 55: 1-9.

- Phillips, T. L. 1966. An ultrastructural study of the development of radiation injury in the lung. *Radiology* 87: 49-54.
- Piguet, P. F., Grau, G. E., Collart, M. A., Vassalli, P., and Kapanci, Y. 1989. Pneumopathies of the graft-versus-host reaction: alveolitis associated with an increased level of tumor necrosis factor mRNA and chronic interstitial pneumonitis. *Laboratory Investigations* 61: 37-45.
- Piguet, P-F., Janin-Mercier, A., Vassalli, P., and Saurat, J. H. 1987a. Epidermal lesions of the GVHR: evaluation of the role of different MHC and non MHC loci and of the Ly-2<sup>+</sup> and L3T4<sup>+</sup> T lymphocytes. *Journal of Immunology* 139: 406-10.
- Piguet, P-F., Grau, G. E., Allet, B., and Vassalli, P. 1987b. Tumor necrosis factor/cachectin is an effector of skin and gut lesions of the acute phase of graft-vs.-host disease. *Journal of Experimental Medicine* 166: 1280-89.
- Pober, J. S., Gimbrone, M. A. Jr, Lapierre, L. A., Mendrick, D. L., Fiers, W., Rothlein, R., and Springer, T. A. 1986. Overlapping patterns of activation of human endothelial cells by interleukin 1, tumor necrosis factor, and immune interferon. *Journal of Immunology* 137: 1893-96.
- Powles, R. L., Clink, H. M., Spence, D., Morgenstern, G., Watson, J. G., Selby, P. J., Woods, M., Barrett, A., Jameson, B., Sloane, J., Lawler, S. D., Kay, H. E. M., Lawson, D., McElwain, T. J., and Alexander, P. 1980. Cyclosporine A to prevent graft-versus-host disease in man after allogeneic bone-marrow transplantation. *Lancet* i: 327-29.
- Prentice, H. G., Blacklock, H. A., Janossy, G., Bradstock, K. F., Skeggs, D., Goldstein, G., and Hoffbrand, A. V. 1982. Use of anti-T cell monoclonal antibody OKT3 to prevent acute graft-versus-host disease in allogeneic bone-marrow transplantation for acute leukemia. *Lancet* i: 700-03.
- Prentice, H. G., Janossy, G., Price-Jones, L., Trejdosiewicz, L. K., Panjwani, D., Graphakos, S., Ivory, K., Blacklock, H. A., Gilmore, M. J. M. L., Tidman, N., Skeggs, D. B. L., Ball, S., Patterson, J., and Hoffbrand, A. V. 1984. Depletion of T lymphocytes in donor marrow prevents significant graft-versus-host disease in matched allogeneic leukaemic marrow transplant recipients. *Lancet* i: 472-75.
- Quine, W. E. 1896. The remedial application of bone marrow. *Journal of the American Medical Association* 26: 1012-13.
- Rabinovitch, M. and M. J. DeStefano. 1976. Cell shape changes induced by cationic anesthetics. *Journal of Experimental Medicine* 143: 290-304.
- Ralph, D. D., Springmeyer, S. C., Sullivan, K. M., Hackman, R. C., Storb, R., Thomas, E. D. 1984. Rapidly progressive air-flow obstruction in marrow transplant recipients: possible association between obliterative bronchiolitis and chronic graft-versus-host disease. *American Review of Respiratory Diseases* 129: 641-44.

- Rappaport, H., Khalil, A., Halle-Pannenko, O., Pritchard, L., Dantchev, D., and Mathé, G. 1979. Histopathologic sequence of events in adult mice undergoing lethal graft-versus-host reaction developed across H-2 and/or non-H-2 histocompatibility barriers. *American Journal of Pathology* 96: 121-42.
- Raschko, J. W., Cottler-Fox, M., Abbondanzo, S. L., Torrisi, J. R., and Spitzer, T. R. 1989. Pulmonary fibrosis after bone marrow transplantation responsive to treatment with prednisone and cyclosporine. *Bone Marrow Transplantation* 4: 201-05.
- Reisner, Y., Kapoor, N., Kirkpatrick, D., Pollack, M. S., Dupont, B., Good, R. A., and O'Reilly, R. J. 1981. Transplantation for acute leukaemia with HLA-A and B nonidentical parental marrow cells fractionated with soybean agglutinin and sheep red blood cells. *Lancet* ii: 327-31.
- Reynolds, H. Y. 1987. Bronchoalveolar lavage. *American Review of Respiratory Diseases* 135: 250-63.
- Ringden, O., Baryd, I., Johansson, B., Gahrton, G., Groth, C. G., Lundgren, G., and Lonnqvist, B. 1983. Increased mortality by septicemia, interstitial pneumonitis and pulmonary fibrosis among bone marrow transplant recipients receiving an increased mean dose rate of total irradiation. *Acta Radiologica Oncology* 22: 423-28.
- Robinson, A. P., Puklavec, M., and Mason, D. W. 1986. MRC OX-52: a rat T-cell antigen. *Immunology* 57: 527-31.
- Robinson, A. P., White, T. M., and Mason, D. W. 1986. Macrophage heterogeneity in the rat as delineated by two monoclonal antibodies MRC OX-41 and MRC OX-42, the latter recognizing complement receptor type 3. *Immunology* 57: 239-47.
- Roca, J., Grañeña, A., Roderiquez-Roisin, R., Alvarez, P., Augusti-Vidal, A., and Rozman, C. 1982. Fatal airway disease in an adult with chronic graft-versus-host disease. *Thorax* 37: 77-78.
- Rodt, H., Thierfelder, S., and Eulitz, E. 1974. Anti-lymphocytic antibodies and marrow transplantation III. Effect of heterologous anti-brain antibodies on acute secondary disease in mice. *European Journal of Immunology* 4: 25-29.
- Rolink, A. G., Pals, S. T., and Gleichmann E. 1983. Allosuppressor and allohelper T cells in acute and chronic graft-vs.-host disease. II. F<sub>1</sub> recipients carrying mutations at H-2K and/or I-A. *Journal of Experimental Medicine* 157: 755-71.
- Rolink, A. G., Radaszkiewicz, T., Pals, S. T., van der Meer, W. G., and Gleichmann E. 1982. Allosuppressor and allohelper T cells in acute and chronic graft-vs-host disease. I. Alloreactive suppressor cells rather than killer T cells appear to be the decisive effector cells in lethal graft-vs.-host disease. *Journal of Experimental Medicine* 155: 1501-22.
- Romaniuk, A., Prop, J., Petersen, A. H., Wildevuur, C. R. H., and Nieuwenhuis, P. 1987. Expression of class II major histocompatibility complex antigens by bronchial epithelium in rat lung allografts. *Transplantation* 44: 209-14.



- Rubin, P., Shapiro, D. L., Finklestein, J. N., and Penney, D. P. 1980. The early release of surfactant following lung irradiation of alveolar type II cells. *International Journal of Radiation Oncology Biology and Physics* 6: 75-77.
- Sale, G. E., Lerner, K. G., Barker, E. A., Shulman, H. M., and Thomas, E. D. 1977. The skin biopsy in the diagnosis of acute graft-versus-host disease in man. *American Journal of Pathology* 89: 621-36.
- Sale, G. E., Lerner, K. G., Barker, E. A., Shulman, H. M., and Thomas, E. D. 1977. The skin biopsy in the diagnosis of acute graft-versus-host disease in man. *American Journal of Pathology* 89: 621-25.
- Santos, G. W., and P. J. Tutschka. 1974a. The effect of busulfan on antibody production and skin allograft survival in the rat. *Journal of the National Cancer Institute* 53: 1775-80.
- Santos, G. W. 1966b. The effect of syngeneic and allogeneic marrow transfusion on cyclophosphamide-induced lethality in the rat. *Experimental Hematology* 10: 8.
- Santos, G. W. 1966a. Adoptive transfer of immunologically competent cells. III. Comparative ability of allogeneic and syngeneic spleen cells to produce a primary antibody response in the cyclophosphamide pretreated mouse. *Journal of Immunology* 97: 587-93.
- Santos, G. W., Burke, P. J., Sensenbrenner, L. L., and Owens, A. H. Jr. 1970. Rationale for the use of cyclophosphamide as an immunosuppressant for marrow transplants in man. Proceedings of the International Symposium on Pharmacological Treatment in Organ and Tissue Transplantation ed. A. Bertelli and A. P. Monaco, 24-31. Amsterdam: Excerpta Medica.
- Santos, G. W., Owens, A. H. Jr, and Sensenbrenner, L. L. 1964. Effects of selected cytotoxic agents on antibody production in man-a preliminary report. *Annals of the New York Academy of Sciences (USA)* 114: 402-22.
- Santos, G. W., and L. J. Cole. 1958. Effect of donor and host lymphoid and myeloid tissue injections in lethally x-irradiated mice treated with rat bone marrow. *Journal of the National Cancer Institute* 21: 279-293.
- Santos, G. W. 1974. Immunosuppression for clinical marrow transplantation. *Seminars in Hematology* 11: 341-51.
- Santos, G. W., and M. Hagshenass. 1968. Cloning of syngeneic hematopoietic cells in the spleens of mice and rats pretreated with cytotoxic drugs. *Blood* 32: 629-37.
- Santos, G. W., and P. J. Tutschka. 1974b. Marrow transplantation in the busulfan treated rat-preclinical model of aplastic anemia. *Journal of the National Cancer Institute* 53: 1781-85.
- Schretzenmayr, A. 1937. Anämiebehandlung mit knochenmarksinjektionen. *Klinische Wochenschrift* 16: 1010-12.

- Sensenbrenner, L. L., Santos, G. W., and Owens, A. H. 1968. Cloning isologous, allogeneic and xenogeneic cells in the spleens of drug-treated mice. *Federation Proceedings* 27: 441.
- Shanley, J. D., Via, C. S., Sharrow, S. O., and Shearer, G. M. 1987. Interstitial pneumonitis during murine cytomegalovirus infection and graft-versus-host reaction: characterization of bronchoalveolar lavage cells. *Transplantation* 44: 658-62.
- Shearer, G. M., and R. P. Pollisson. 1980. Suppression of immune potential of F<sub>1</sub> hybrid mice by parental T-lymphocytes: I. Genetic and mechanistic parameters associated with abrogation of T cell mediated cytotoxicity. *Journal of Experimental Medicine* 151: 20-31.
- Shearer, G. M., and R. B. Levy. 1983. Graft-vs.-Host associated immune suppression is activated by recognition of allogeneic murine I-A antigens. *Journal of Experimental Medicine* 157: 936-46.
- Shennib, H. and D. Nguyen. 1991. Bronchoalveolar lavage in lung transplantation. *Annals of Thoracic Surgery* 51: 335-40.
- Shulman, H. M., Sharma, P., Amos, D., Fenster, L. F., and McDonald, G. B. 1988. A coded histologic study of hepatic graft-versus-host disease after human bone marrow transplantation. *Hepatology* 8: 463-70.
- Simonsen, M. 1962. Graft-versus-host reactions: their natural history and applicability as tools of research. *Progress in Allergy* 6: 349-467.
- Skoskiewicz, M. J., Colvin, R. B., Schneeberger, E. E., and Russell, P. S. 1985. Widespread and selective induction of major histocompatibility complex-determined antigens in vivo by  $\gamma$ -interferon. *Journal of Experimental Medicine* 162: 1645-64.
- Sloane, J. P. and J. Norton. 1993. The pathology of bone marrow transplantation. *Histopathology* 22: 201-09.
- Sloane, J. P., Depledge, M. H., Powles, R. L., Morgenstern, G. R., Trickey, B. S., and Dady, P. J. 1983. Histopathology of the lung after bone marrow transplantation. *Journal of Clinical Pathology* 36: 546-54.
- Snover, D. C., Weisdorf, S. A., Vercellotti, G. M., Rank, B., Hutton, S., and McGlave, P. 1985. A histopathologic study of gastric and small intestinal graft-versus-host disease following allogeneic bone marrow transplantation. *Human Pathology* 16: 387-92.
- Snover, D. C., Weisdorf, S. A., Ramsay, N. K. C., McGlave, P., and Kersey, J. H. 1984. Hepatic graft-versus-host disease: a study of the predictive value of liver biopsy in diagnosis. *Hepatology* 4: 123-30.
- Snover, D. C., Weisdorf, S. A., Vercellotti, G. M., Rank, B., Hutton, S., and McGlave, P. 1985. A histopathologic study of gastric and small intestinal graft-versus-host disease following allogeneic bone marrow transplantation. *Human Pathology* 16: 387-92.

- Spatz, C., and J. O. Johnston. 1984. Analysis of variance: one-way classification. In: Basic statistics: tales of distributions, ed. R. E. Kirk, 205. Monterey: Brooks/Cole.
- Sprent, J., Schaefer, M., Lo, D., and Korngold, R. 1986. Properties of purified T cell subsets: II. In vivo responses to class I vs. class II H-2 differences. *Journal of Experimental Medicine* 163: 998-1011.
- Sprent, J., von Boehmer, H., and Nabholz, M. 1975. Association of immunity and tolerance of host H-2 determinants in irradiated F<sub>1</sub> hybrid mice reconstituted with bone marrow cells from one parental strain. *Journal of Experimental Medicine* 142: 321-331.
- Sprent, J. and M. Schaefer. 1985. Properties of purified T cell subsets: I. In vitro responses to class I vs. class II H-2 alloantigens. *Journal of Experimental Medicine* 162: 2068-88.
- Springer, T. A. 1990. Adhesion receptors of the immune system. *Nature* 346: 425-34.
- Staunton, D. E., Merluzzi, V. J., Rothlein, R., Barton, R., Marlin, S. D., and Springer, T. A. 1989. A cell adhesion molecule, ICAM-1, is the major surface receptor for rhinovirus. *Cell* 56: 849-53.
- Staunton, D. E., Dustin, M. L., Erickson, H. P., and Springer, T. A. 1990. The arrangement of the immunoglobulin-like domain of ICAM-1 and the binding sites for LFA-1 and rhinovirus. *Cell* 61: 243-54.
- Stein-Streilein, J., Lipscomb, M. F., Hart, D. A., and Dare, A. 1981. Graft-versus-host reaction in the lung. *Transplantation* 32: 38-44.
- Storb, R., Deeg, H. J., Farewell, V., Done, K., Applebaum, F., Beatty, P., Bensinger, W., Buckner, C. D., Clift, R., Hansen, J., Hill, R., Longton, G., Lum, L., Martin, P., McGuffin, R., Sanders, J., Singer J., Stewart, P., Sullivan, K., Witherspoon, R., and Thomas E. D. 1986a. Marrow transplantation for severe aplastic anemia: Methotrexate and cyclosporine for prevention of acute graft versus host disease. *Blood* 68: 119-25.
- Storb, R., Deeg, H. J., Fisher, L., Applebaum, F., Buckner, C. D., Bensinger, W., Clift, R., Doney, K., Irle, C., McGuffin, R., Martin, P., Sanders, J., Schoch, G., Singer, J., Stewart, P., Sullivan, K., Witherspoon, R., and Thomas E. D. 1988. Cyclosporine v methotrexate for graft-v-host disease prevention in patients given marrow grafts for leukemia: long term follow-up of three controlled trials. *Blood* 71: 293-98.
- Storb, R., Epstein, R. B., Graham, T. C., and Thomas, E. D. 1970. Methotrexate regimens for control of graft versus host disease in dogs with allogeneic marrow grafts. *Transplantation* 9: 240-46.

- Storb, R., Deeg, H. J., Pepe, M., Applebaum, F., Anasetti, C., Beatty, P., Bensinger, W., Berenson, R., Buckner, C. D., Clift, R., Doney, K., Longton, G., Hansen, J., Hill, R., Loughran, T. Jr, Martin, P., Singer, J., Sanders, J., Stewart, P., Sullivan, K., Witherspoon, R., and Thomas E. D. 1989. Methotrexate and cyclosporine versus cyclosporine alone for prophylaxis of graft-versus-host disease in patients given HLA-identical marrow grafts for leukemia: long-term follow-up of a controlled trial. *Blood* 73: 1729-34.
- Storb, R., Deeg, H. J., Whitehead, J., Applebaum, F., Beatty, P., Bensinger, W., Buckner, C. D., Clift, R., Doney, K., Farewell, V., Hansen, J., Hill, R., Lum, L., Martin, P., McGuffin, R., Sanders, J., Stewart, P., Sullivan, K., Witherspoon, R., Yee, G., and Thomas E. D. 1986b. Methotrexate and cyclosporine compared with cyclosporine alone for prophylaxis of acute graft versus host disease after marrow transplantation for leukemia. *New England Journal of Medicine* 314: 729-35.
- Sullivan, K. M., Meyers, J. D., Flournoy, N., Storb, R., and Thomas, E. D. 1986. Early and late interstitial pneumonia following human bone marrow transplantation. *International Journal of Cell Cloning* 4: 107-21.
- Sullivan, K. M., Shulman, H. M., and Storb, R. 1981. Chronic graft-versus-host disease in 52 patients: adverse natural course and successful treatment with combination immunosuppression. *Blood* 57: 267-76.
- Sullivan, K. M., Deeg, H. J., Sanders, J., Klosterman, A., Amos, D., Shulman, H., Sale, G., Martin, P., Witherspoon, R., Appelbaum, F., Doney, K., Stewart, P., Meyers, J., McDonald, G. B., Weiden, P., Fefer, A., Buckner, C. D., Storb, R., and Thomas, E. D. 1986. Hyperacute graft vs host disease in patients not given immunosuppression after allogeneic marrow transplantation. *Blood* 67: 1172-75.
- Thomas, E. D., Lochte, H. L. Jr, Wu, W. C., and Ferrebee, J. W. 1957. Intravenous infusion of bone marrow in patients receiving radiation and chemotherapy. *New England Journal of Medicine* 257: 491-96.
- Thornhill, M. H., Wellicome, S. M., Mahiouz, D. L., Lanchbury, J. S. S., Kyan-Aung, U., and Haskard, D. O. 1991. Tumor necrosis factor combines with IL-4 or IFN- $\gamma$  to selectively enhance endothelial cell adhesiveness for T cells: The contribution of vascular cell adhesion molecule-1-dependent and independent binding mechanisms. *Journal of Immunology* 146: 592-98.
- Travis, E. L. 1980. The sequence of histological changes in mouse lungs after single doses of X-rays. *International Journal of Radiation Oncology Biology and Physics* 6: 345-47.
- Trentin, J. J., and K. P. Judd. 1973. Prevention of acute graft-versus-host (GVH) mortality with spleen-absorbed antithymocyte globulin (ATG). *Transplantation Proceedings* 5: 865-68.
- Trentin, J. J. 1956. Mortality and skin transplantability in X-irradiated mice receiving isologous, homologous and heterologous bone marrow. *Proceedings of the Society for Experimental Biology and Medicine* 93: 98-100.

- Trigg, M. E., Billing, R., Sondel, P. M., Exten, R., Hong, R., Bozdech, M. J., Horowitz, S. D., Finlay, J. L., Moen, R., Longo, W., Erickson, C., and Peterson, A. 1985. Clinical trial depleting T lymphocytes from donor marrow for matched and mismatched allogeneic bone marrow transplants. *Cancer Treatment Reports* 4: 377-86.
- Tutschka, P. J., and G. W. Santos. 1975b. Bone marrow transplantation in the busulfan-treated rat. II. Effect of cyclophosphamide and anti-thymic serum on the presensitized state. *Transplantation* 20: 116-22.
- Tutschka, P. J., and G. W. Santos. 1977. Bone marrow transplantation in the busulfan-treated rat. III. Relationship between myelosuppression and immunosuppression for conditioning bone marrow recipients. *Transplantation* 24: 52-62.
- Tutschka, P. J., Beschoner, W. E., Allison, A. C., Burns, W. H., and Santos, G. W. 1979. Use of cyclosporine A in allogeneic bone marrow transplantation in the rat. *Nature* 280: 148-51.
- Tutschka, P. J., and G. W. Santos. 1975a. Marrow transplantation in the busulfan-treated rat. I. Effect of cyclophosphamide and rabbit anti-rat thymocyte serum as immunosuppression. *Transplantation* 20: 101-6.
- Tutschka, P. J., Berkowitz, S. D., Tuttle, S., and Klein, J. 1987. Graft-versus-leukemia in the rat-the antileukemic efficacy of syngeneic and allogeneic graft-versus-host disease. *Transplantation Proceedings* 19: 2668-73.
- Tutschka, P. J., Beschoner, W. E., Hess, A. D., and Santos, G. W. 1983. Cyclosporine-A to prevent graft-versus-host disease: a pilot study in 22 patients receiving allogeneic marrow transplants. *Blood* 61: 318-25.
- Tyan, M. L. 1973. Modification of severe graft-versus-host disease with antisera to the theta antigen or to whole serum. *Transplantation* 15: 601-04.
- Vallera, D. A., Soderling, C. C. B., Carlson, G. J., and Kersey, J. H. 1981. Bone marrow transplantation across major histocompatibility barriers in mice. *Transplantation* 31: 218-22.
- Vallera, D. A., Soderling, C. C. B., Carlson, G. J., and Kersey, J. H. 1981. Bone marrow transplantation across major histocompatibility barriers in mice. *Transplantation* 31: 218-22.
- van Bekkum, D. W., and J. J. de Vries. 1967. Radiation Chimaeras. London: Logos pp. 277.
- van Eleven, E. H., Rolink, A. G., Van der veen, F., and Gleichmann, E. 1981. Capacity of genetically different T lymphocytes to induce lethal graft-versus-host disease correlates with their capacity to generate suppression but not with their capacity to generate anti-F<sub>1</sub> killer cells. A non H-2 locus determines the inability to induce lethal graft-versus-host disease. *Journal of Experimental Medicine* 153: 1474-88.

- van Bekkum, D. W., and O. Vos. 1957. Immunological aspects of homo- and heterologous bone marrow transplantation in irradiated animals. *Journal of Cellular and Comparative Physiology* 50: 139-56.
- van Rappard-van der Veen, F. M., Rolink, A. G., and Gleichmann, E. 1982. Diseases caused by reactions of T lymphocytes towards incompatible structures of the major histocompatibility complex. VI. Autoantibodies characteristic of systemic lupus erythematosus induced by abnormal T-B cooperation across I-E. *Journal of Experimental Medicine* 155: 1555-60.
- Van Den Brenk, H. A. S. 1971. Radiation effects of the pulmonary system. In *Pathology of Irradiation*, ed. C. C. Berdjis, 569-91. Baltimore: Williams and Wilkins.
- Vartdal, F., Albrechtsen, D., Ringden, O., Kvalheim, G., Lea, T., Bosnes, V., Gaudernack, G., Brinchmann, J., and Ugelstad, J. 1987. Immunomagnetic treatment of bone marrow allografts. *Bone Marrow Transplantation* 2: 94-8.
- Via, C. S., Sharrow, S. O., and Shearer, G. M. 1987. Role of cytotoxic T lymphocytes in the prevention of lupus-like disease occurring in a murine model of graft-vs-host disease. *Journal of Immunology* 139: 1840-49.
- Via, C. S., Shanley, J. D., Weatherly, B. R., Lang, P., and Shearer, G. M. 1988. Altered threshold for the induction of graft-versus-host immunodeficiency following murine cytomegalovirus infection. *Transplantation* 46: 298-302.
- Volc-Platzer, B., Rappersberger, K., Mosberger, I., Hinterberger, W., Emminger-Schmidmeier, W., Radaszkiewicz, T., and Wolff, K. 1988. Sequential immunohistologic analysis of the skin following allogeneic bone marrow transplantation. *Journal of Investigative Dermatology* 91: 162-68.
- Wagner, J. E., Donnenberg, A. D., Noga, S. J., Cremo, C. A., Gao, I. K., Yin, H. J., Volelsang, G. B., Rowley, S., Saral, R., and Santos, G. W. 1988. Lymphocyte depletion of donor bone marrow by counterflow centrifugal elutriation: results of a phase I clinical trial. *Blood* 72: 1168-76.
- Wall, A. J., Rosenberg, J. L., and Reilly, R. W. 1971. Small intestinal injury in the immunologically runted mouse: morphologic and autoradiographic studies. *Journal of Laboratory and Clinical Medicine* 78: 833-34A.
- Weiden, P. L., Flournoy, N., Sanders, J. E., Sullivan, K. M., and Thomas, E. D. 1981. Antileukemic effect of graft-versus-host disease contributes to improved survival after allogeneic marrow transplantation. *Transplantation* 13: 248-51.
- Weiner, R. S., and K. A. Dicke. 1987. Risk factors for interstitial pneumonitis following allogeneic bone marrow transplantation for severe aplastic anemia: a preliminary report. *Transplantation Proceedings* 19: 2639-42.
- Weiner, R. S., Bortin, M. M., Gale, R. P., Gluckman, E., Kay, H. E. M., Kolb, H. J., Hartz, A. J., and Rimm, A. A. 1986. Interstitial pneumonitis after bone marrow transplantation: assessment of risk factors. *Annals of Internal Medicine* 104: 168-75.

- Weisdorf, S. A., Salati, L. M., Longsdorf, J. A., Ramsay, N. K. C., and Sharp, H. L. 1983. Graft-versus-host disease of the intestine: a protein losing enteropathy characterized by fecal alpha<sub>1</sub>-antitrypsin. *Gastroenterology* 85: 1076-81.
- White, D. J. G., Plumb, A. M., Pawlec, G., and Brons, G. 1979. Cyclosporine A: an immunosuppressive agent preferentially active against proliferating T cells. *Transplantation* 27: 55-8.
- Wingard, J. R., Mellitis, E. D., Sostrin, M. B., Chen, Dy-H, Burns, W. H., Santos, G. W., Vriesendorp, H. M., Beschoner, W. E., and Saral, R. 1988. Interstitial pneumonia after allogeneic bone marrow transplantation. *Medicine* 67: 175-86.
- Wingard, J. R., Santos, G. W., and Saral, R. 1985. Late-onset interstitial pneumonitis following allogeneic bone marrow transplantation. *Transplantation* 39: 21-23.
- Wirgart, B. Z., Landqvist, M., Hökeberg, I., Eriksson, B. M., Olding-Stenkvis, E., Grillner, L. 1990. Early detection of cytomegalovirus in cell culture by a new monoclonal antibody. *Journal of Virological Methods* 27: 211-20.
- Wojno, K. J., Volgelsang, G. B., Beschoner, W. E., and Santos, G. W. 1994. Pulmonary hemorrhage of death in allogeneic bone marrow recipients with severe acute graft-versus-host disease. *Transplantation* 57: 88-92.
- Workman, D. L., and J. Clancy, Jr. 1994. Interstitial pneumonitis and lymphocytic bronchiolitis/bronchitis as a direct result of acute lethal graft-versus-host disease duplicate the histopathology of lung allograft rejection. *Transplantation* 58: 207-13.
- Wyatt, E., Nunn, P., Hows, J. M., Yin, J., Hayes, M. C., Catovsky, D., Gordon-Smith, C., Hughes, J. M. B., Goldman, J. M., and Galton, D. A. G. 1984. Airways obstruction associated with graft versus host disease after bone marrow transplantation. *Thorax* 39: 887-94.
- Yousem, S. A., Duncan, S. R., Otori, N. P., and Sonmez-Alpan, E. 1992. Architectural remodeling of lung allografts in acute and chronic rejection. *Archives of Pathology and Laboratory Medicine* 116: 1175-80.
- Yousem, S. A., Berry, G. J., Brunt, E. M., Chamberlain, D., Hruban, R. H., Sibley, R. K., Stewart, S., and Tazelaar, H. D. 1990. A working formulation for the standardization of nomenclature in the diagnosis of heart and lung rejection: lung rejection study group. *Journal of Heart Transplantation* 9: 593-601.
- Zinkernagel, R. M., and P. C. Doherty. 1974. Restriction of in vitro T cell-mediated cytotoxicity in lymphocytic choriomeningitis within a syngeneic or semiallogeneic system. *Nature* 248: 701-2.

## VITA

Diane has been affiliated with Loyola University for over 20 years. In 1977, Diane completed 3 years of Emergency Medical Technician/Paramedic training at Loyola, graduated at the top of her class, and participated in an elite 6-member paramedic team requested to establish new Paramedic/Advanced Life Support programs in other states. In 1979, she became Senior Paramedic/Personnel manager for Town & Country Ambulance Corporation. While at Town & Country, Diane was featured in Loyola World magazine, and appeared in the Chicago Sun Times as well as numerous local newspapers.

While off-duty, Diane was credited with saving the life of a man involved in a car/train collision in Des Plaines. As a result, Chief Charles Gedroic of the Des Plaines Fire Department (DPFD) requested that Diane be the first female paramedic to join a full-time fire department in the State of Illinois. As Senior Paramedic/Paramedic Coordinator of DPFD, Diane carried out the department-wide update and re-organization of trauma equipment used on advanced life support vehicles. She led a full team of paramedics on the ambulance and an engine company of firefighter emergency medical technicians (FFEMT's) during emergency calls. Diane also directed the certification and re-certification of paramedics and FFEMT's within the Northwest Community Hospital and Loyola, Foster G. McGaw emergency medical systems.

While at DPFD, Diane was selected as a member of the search and rescue team employed in the Rosemont Stadium collapse disaster and was in the first responding



emergency unit to the United Airlines Flight 191 air disaster. Diane also designed, developed and produced the "Respiratory Roll-up", a compartmentalized, easy-access carrying case for the management of emergency respiratory equipment by advanced life support personnel that is used nationwide. Throughout her paramedic career Diane received numerous commendations for outstanding performance from local fire departments, public officials, and patients.

In 1980, Diane began her undergraduate education at the Lake Shore Campus while working at the medical center as a surgical technician for the Department of Anesthesiology. Diane matriculated from Loyola with bachelors degrees in English and Fine Arts (Medical Illustration/Advertising). While completing her undergraduate education, Diane received a Carnegie Mellon award for achievement in black & white photography, and a monetary award from Loyola for outstanding work displayed in the 1986 Spring Senior Art Exhibit.

Diane was admitted to the graduate program in the Department of Cell Biology, Neurobiology and Anatomy in August 1986. She was the recipient of the University Basic Science Fellowship Award from 1986-1990. She taught in the medical anatomy, histology and neuroscience courses, and participated as Graduate Student Representative to the Faculty as well as Graduate Student Representative for Graduate Admissions from 1988-1990. Since 1993, while completing her research, Diane has worked 32 hours a week for Loyola's Division of Information Technologies as Computing Center Coordinator for the Department of Client Services.

Diane's dissertation work was conducted in the laboratory of Dr. John Clancy, Jr., Chairman of the Department of Cell Biology, Neurobiology and Anatomy. In addition to

developing new photographic and histologic techniques, her first manuscript is considered to be a landmark publication in the field of Graft-vs.-Host Disease.

## DISSERTATION APPROVAL SHEET

The dissertation submitted by Diane L. Workman has been read and approved by the following committee:

John Clancy Jr., Ph.D., Director  
Chairman, Cell Biology, Neurobiology and Anatomy  
Loyola University Chicago

John A. Robinson, M.D.  
Professor, Medicine  
Associate Dean of Research  
Medical School Administration  
Loyola University Chicago

John A. McNulty, Ph.D.  
Professor, Cell Biology, Neurobiology and Anatomy  
Loyola University Chicago

Herbert L. Mathews, Ph.D.  
Associate Professor, Microbiology and Immunology  
Loyola University Chicago

Linda Piccinini, Ph.D.  
Assistant Professor, Medicine and Pathology, Rheumatology  
Loyola University Chicago

Aliya Husain, M.D.  
Assistant Professor, Surgical Pathology  
Loyola University Chicago

The final copies have been examined by the director of the dissertation and the signature which appears below verifies the fact that any necessary changes have been incorporated and that the dissertation is now given final approval by the committee with reference to content and form.

The dissertation is, therefore, accepted in partial fulfillment of the requirements for the degree of Ph.D.

April 5, 1995  
Date

  
Director's Signature