



Faculty Scholarship

2018

Remote Cerebellar Haemorrhage: A Potential Iatrogenic Complication of Spinal Surgery

Muhammad Atif Naveed

Rajiv Mangla

Hajra Idrees

Rashi I. Mehta

Follow this and additional works at: https://researchrepository.wvu.edu/faculty_publications



Part of the [Radiology Commons](#)

Case Report

Remote Cerebellar Haemorrhage: A Potential Iatrogenic Complication of Spinal Surgery

Muhammad Atif Naveed ¹, Rajiv Mangla ², Hajra Idrees,¹ and Rashi I. Mehta ³

¹Department of Radiology, Shaukat Khanum Memorial Cancer Hospital, Lahore, Pakistan

²Department of Radiology, SUNY Upstate Medical University, Syracuse, NY, USA

³Department of Radiology, West Virginia University, Morgantown, WV, USA

Correspondence should be addressed to Rashi I. Mehta; rashi.mehta@hsc.wvu.edu

Received 3 June 2018; Revised 26 July 2018; Accepted 27 August 2018; Published 16 September 2018

Academic Editor: Mehmet Turgut

Copyright © 2018 Muhammad Atif Naveed et al. This is an open access article distributed under the Creative Commons Attribution License, which permits unrestricted use, distribution, and reproduction in any medium, provided the original work is properly cited.

We report the case of a 51-year-old man with no significant past medical history, who underwent elective revision spinal surgery and subsequently developed intracranial hypotension, remote cerebellar haemorrhage (RCH), and mild hydrocephalus on the fourth postoperative day. Remote cerebellar haemorrhage is a known complication of supratentorial surgery. This iatrogenic phenomenon may also occur following spinal surgery, due to dural tearing and rapid cerebral spinal fluid (CSF) leakage, resulting in intracranial hypotension and cerebellar haemorrhage. This complication may result in severe permanent neurologic sequelae; hence, it is of pertinence to diagnose and manage it rapidly in order to optimise patient outcome.

1. Case Report

A 51-year-old male, with a remote previous history of L4-L5 spinal decompression and fusion, presented in our outpatient clinic with worsening lower back pain. Physical examination showed lumbar radiculopathy and neurogenic claudication, while a magnetic resonance imaging (MRI) scan of the lumbar spine revealed disc protrusions and high-grade spinal canal stenosis at the L2-L3 and L3-L4 levels. Consequently, he underwent elective spinal decompression revision surgery, with an extension of instrumented fusion from L2-L5.

On experiencing new onset persistent headaches on the second postoperative day, a computerized tomography (CT) myelogram was performed, and showed CSF leakage from a dural tear at the L3-L4 level (Figure 1). Soon after the CT myelogram, image-guided lumbar drain placement was performed, and 8cc of fibrin glue was injected at the site of the leak.

On the fourth postoperative day, an urgent unenhanced CT scan of the head was performed after the patient developed altered mental status, confusion, disorientation, and slurred speech. The CT scan revealed areas of acute haemorrhage in both cerebellar hemispheres, with mass

effect on the fourth ventricle and the brainstem and mild obstructive hydrocephalus (Figure 2). Subsequent review of nursing charts revealed excess CSF drainage over the previous night; thus, immediate clamping of the lumbar drain was performed, and an external ventricular drain (EVD) was placed by the neurosurgery team. MRI scanning of the brain, with and without contrast, revealed evidence of intracranial hypotension (Figure 3).

On the fourteenth postoperative day, the patient had an open surgical dural repair using direct suture closure, along with DuraGen® (a synthetic dural allograft), and fibrin glue. Additionally, the lumbar drain was successfully removed.

The patient's subsequent hospital course was complicated by deep venous thrombosis and respiratory failure, and he was ultimately discharged to the rehabilitation unit after EVD removal, ten days after the open dural repair surgery. No residual neurological deficits were present at the time of discharge.

2. Discussion

Remote cerebellar haemorrhage (RCH) refers to a postoperative parenchymal cerebellar haemorrhage, remote from the

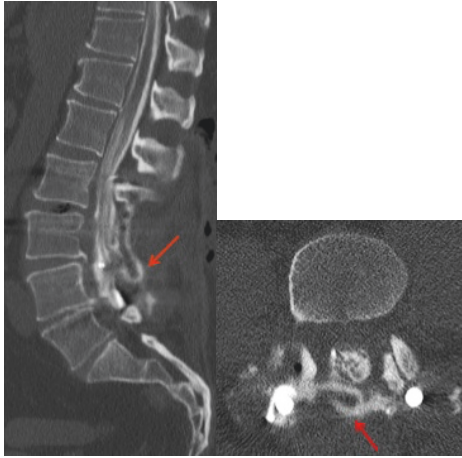

FIGURE 1: Sagittal and axial CT lumbar myelogram images show a focal CSF leak from the posterolateral aspect of the thecal sac at L3-L4 level, with iodinated contrast accumulating posterior to the thecal sac (red arrows).



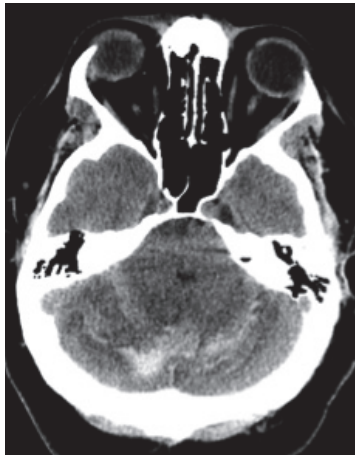

FIGURE 2: Nonenhanced CT head image at the level of the cerebellum demonstrates acute haemorrhages in both cerebellar hemispheres (arrow) with edema, causing mass effect on the fourth ventricle.

site of surgery. It may result as a consequence of cranial or spinal surgery, due to the opening of CSF cisterns, drainage of the ventricular system, or inadvertent tearing of the dura (dural tears having been reported in up-to 0.3% to 5.9% patients undergoing spinal surgery) [1]. Of note, while RCH is more commonly seen after supratentorial procedures, it may also occur following infratentorial or spinal surgeries.

Statistically, in 46% of cases, patients developed RCH within 10 hours of surgery; in 17% of cases, within 10 to 20 hours; in another 17% of cases, within 20 to 30 hours; and in 3% of cases, within 30-40 hours; and in the remaining 17% of cases, RCH developed more than 40 hours after surgery [2]. *In our case, RCH was diagnosed four days after spinal surgery.*

Patients with RCH usually present predominantly with cerebellar signs ranging from mild nonspecific symptoms, such as headaches (with postural headaches being more

specific for this disorder), dizziness, peduncular tremors, and vomiting. More aggressive signs such as motor deficits, gait ataxia, prolonged awakening from anesthesia, decreased levels of consciousness (with possible anxiety, agitation, or coma), neurological deterioration, or even death may occur, depending on the extent of the haemorrhage, and the severity of secondary effects [3–7]. But, of note, most cases are found incidentally on postoperative CT or MRI imaging.

While the precise mechanism of RCH is largely unknown, several theories have been proposed in recent years.

Sinking brain syndrome [8]: excess peri- or postoperative CSF drainage displaces the cerebellum inferiorly. Resultant stretching, occlusion, and tearing of the superior vermician vein and the superior cerebellar vein, which drain into the deep venous system, causes a venous infarct, whereas the overall increase in venous pressure ruptures the venous circulation, triggering a haemorrhage [9]. Bilateral cerebellar haemorrhage, as in our case, supports a venous etiology of the parenchymal haemorrhage.

Transient traction, tearing, kinking, or spasm of the superior cerebellar arteries [1, 3, 6, 7, 10–12]: a study by Mokri et al. demonstrated that brain sagging occurred in patients with spinal, but not cranial, CSF leaks [13]. Bloch et al. also reported similar results, as considerable clinical improvement occurred with external ventricular drainage and Trendelenburg or head-down positioning, via reversal of CSF flow dynamics between the cranial and spinal compartments [14].

High blood pressure increases the gradient between intravascular and CSF pressure: the resulting cerebellar sag transiently occludes the superior bridging veins within the posterior fossa, thus inducing haemorrhagic venous infarction of the cerebellar parenchyma [14–17].

Arterial origin of RCH: intermittent compression of the superior cerebellar artery results in a cerebellar infarct, with resultant haemorrhagic transformation [12, 17–20].

Removal of a supratentorial space occupying mass: supratentorial mass resection reduces the intracranial pressure, hence increasing the transmural pressure of veins or venules, developing an RCH [21].

Imaging of an RCH may reveal the ‘Zebra sign’, a horizontal curvilinear configuration of haemorrhage between the cerebellar folia [3] (along the superior cerebellum, [19] where most draining veins are located) [3, 16]. This pattern of alternating curvilinear hyperdense (blood) and hypodense (cerebellar parenchyma) stripes resembles a zebra’s coat, hence giving the zebra sign its name [19]. Slight variations in the distribution of blood may be observed; for instance, RCH may cause unilateral or bilateral (as in our case) parenchymal haemorrhage. [2]

The prognosis for RCH is good in the vast majority of cases, with more than half of the patients showing only mild residual neurological symptoms or complete recovery, while death occurs in approximately 10-15% [2]. According to one study, 15% of patients died as a result of complications due to RCH [2]. Poor outcome was correlated with an increase in severity of the RCH, higher patient age, longer time interval between the onset of symptoms and diagnosis [2], infarction secondary to the RCH [2], and extensive postoperative loss of CSF due to suction drainage [12, 17–20].

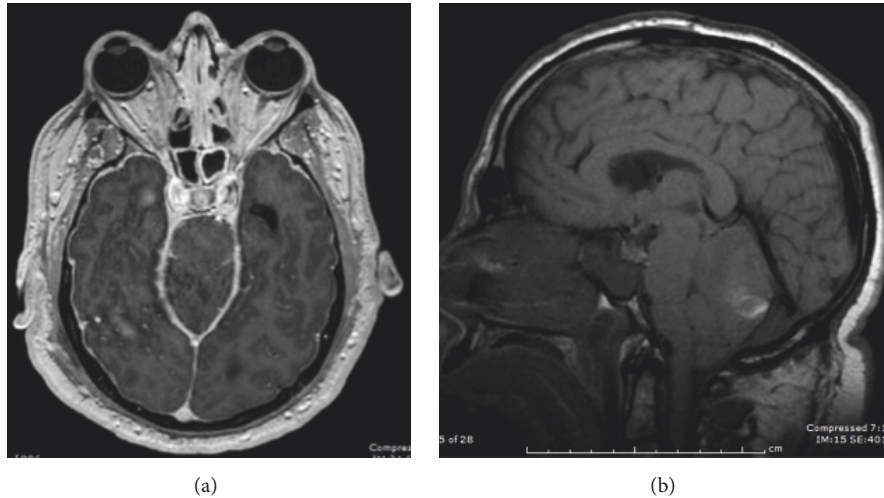

FIGURE 3: MRI brain was performed on the same date of the CT head. It confirmed cerebellar haemorrhage and mass effect on the 4th ventricle and brainstem. (a) Axial T1 SPGR postgadolinium MR image shows diffuse dural enhancement. (b) Sagittal T1 MR image of the brain shows “sagging” midbrain, flattening of the pons against the clivus, and mild cerebellar tonsillar descent. The findings in (a) and (b) are consistent with intracranial hypotension.

Management of RCH largely depends on the neurological status of the patient and the nature of the etiologic lesion. Usually, smaller haemorrhages without focal neurological deficits display milder symptoms. In these cases, conservative management is advised with bed rest, analgesics, and antiedema drugs (e.g., corticosteroids, such as dexamethasone). Follow-up monitoring is usually performed with serial imaging. [4]

On the other hand, larger haemorrhages with rapidly deteriorating neurological status result in an increased intracranial pressure with potential compression of the brainstem and hydrocephalus; hence, immediate surgery to evacuate the hematoma and to decompress the posterior fossa via expanded suboccipital craniotomy, duraplasty, and CSF diversion procedures is of essence [3–5]. In addition, there should be continuous blood pressure monitoring of these patients [2].

Health care personnel should remain vigilant about the predisposing factors which may contribute to RCH, such as previous brain atrophy (causing enlarged perivascular spaces, as blood vessel support is lost) [3], patient positioning during surgery (supine, prone or sitting) [6] possibly impairing venous drainage due to intraoperative head rotation which results in obstruction of the jugular vein at the first cervical vertebral transverse process, arterial hypertension, anticoagulation therapy (peri and preoperative) [5], coagulopathy, aneurysm, arteriovenous malformation, older age, preoperative aspirin administration [16], male sex, intraoperative use of esmolol [16], preoperative seizures [16], preoperative antibiotic use [16, 19], and tumors [3, 21–24]. In such cases, avoiding suction on the draining tube is key to decrease the risk for developing an RCH [20]. Subgaleal drains may also contribute to the phenomenon by causing stretching of the cerebellar veins (due to the negative upward pressure). Of note, rapid loss of CSF may occur during, and especially after the surgery, when the CSF drains have been placed. [2]

Patients with unexplained neurological symptoms or deterioration after spinal surgery complicated by CSF leakage should be evaluated carefully, and cranial imaging with CT or MRI should be promptly performed [3]. If no drain has been inserted, a CSF leak should be ruled out (or sealed, if detected), under the guidance of imaging (CT or MRI myelogram may also be useful to identify the site of the CSF leakage) [2]. If RCH is suspected, all drains (with suction or open to gravity) should be checked for increased drainage volumes, and, if necessary, should be clamped, until RCH is excluded using a CT or an MRI scan of the brain [2].

3. Conclusion

Dural tears acquired during surgery and postoperative CSF hypovolemia are the major factors contributing to the development of a RCH [2, 6, 10, 25] in spinal surgery. Etiologically, RCH is most likely venous in origin, demonstrated by the rapid intraoperative and/or postoperative CSF loss [4, 18–20, 26–30] causing mechanical (shearing of cerebellar bridging veins) or hemodynamic (increase in venous blood pressure) effects [2]. RCH should be considered as a potential source of unexplained neurological decline in patients after spinal surgery. Postural headache, a sign of intracranial hypotension, may be a harbinger of this phenomenon. Due to the possible serious sequelae associated with this condition, prompt diagnosis is required to optimise patient outcome [4]. Hence, in patients with this complication, further loss of CSF should be prevented by clamping or removing the CSF drainage tubes [31].

Conflicts of Interest

The authors declare that they have no conflicts of interest.

References

- [1] R. T. Andrews and T. M. Koci, "Cerebellar herniation and infarction as a complication of an occult postoperative lumbar dural defect," *American Journal of Neuroradiology*, vol. 16, no. 6, pp. 1312–1315, 1995.
- [2] M. Brockmann and C. Groden, "Remote cerebellar hemorrhage: A review," *The Cerebellum*, vol. 5, no. 1, pp. 64–68, 2006.
- [3] T. Calisaneller, C. Yilmaz, O. Ozger, H. Caner, and N. Altinors, "Remote cerebellar haemorrhage after spinal surgery," *Canadian Journal of Neurological Sciences*, vol. 34, no. 4, pp. 483–484, 2007.
- [4] D. Konya, S. Ozgen, and M. N. Pamir, "Cerebellar hemorrhage after spinal surgery: case report and review of the literature," *European Spine Journal*, vol. 15, no. 1, pp. 95–99, 2006.
- [5] A. Amini, A. G. Osborn, T. D. McCall, and W. T. Couldwell, "Remote Cerebellar Haemorrhage," *AJNR Am J Neuroradiol*, pp. 27–387, 2006.
- [6] J. A. Friedman, R. D. Ecker, D. G. Piepgras, and D. A. Duke, "Cerebellar Hemorrhage after Spinal Surgery: Report of Two Cases and Literature Review," *Neurosurgery*, vol. 50, no. 6, pp. 1361–1364, 2002.
- [7] J. A. Chalela, T. Monroe, M. Kelley et al., "Cerebellar hemorrhage caused by remote neurological surgery," *Neurocritical Care*, vol. 5, no. 1, pp. 30–34, 2006.
- [8] G. R. Kelley and P. L. Johnson, "Sinking brain syndrome: Craniotomy can precipitate brainstem herniation in CSF hypovolemia," *Neurology*, vol. 62, no. 1, p. 157, 2004.
- [9] J. Haller, G. Calvert, W. Spiker, D. Brodke, and B. Lawrence, "Remote cerebellar hemorrhage after revision lumbar spine surgery," *Global Spine Journal*, vol. 5, no. 6, pp. 535–537, 2015.
- [10] F. Göbel, V. Heidecke, R. Hube, H. Reichel, A. Held, and W. Hein, "Kleinhirnblutung als Frühkomplikation von Wirbelsäulenoperationen," *Zeitschrift für Orthopädie und Ihre Grenzgebiete*, vol. 137, no. 04, pp. 371–375, 2008.
- [11] G. Thomas, H. Jayaram, S. Cudlip, and M. Powell, "Supratentorial and infratentorial intraparenchymal hemorrhage secondary to intracranial CSF hypotension following spinal surgery," *The Spine Journal*, vol. 27, no. 18, pp. E410–E412, 2002.
- [12] S. Yoshida, Y. Yonekawa, K. Yamashita, I. Ihara, and Y. Morooka, "Cerebellar Hemorrhage After Supratentorial Craniotomy," *Neurologia medico-chirurgica*, vol. 30, no. 10, pp. 738–743, 1990.
- [13] B. Mokri, "Spontaneous cerebrospinal fluid leaks: from intracranial hypotension to cerebrospinal fluid hypovolemia—evolution of a concept," *Mayo Clinic Proceedings*, vol. 74, no. 11, pp. 1113–1123, 1999.
- [14] J. Bloch and L. Regli, "Brain stem and cerebellar dysfunction after lumbar spinal fluid drainage: Case report," *Journal of Neurology, Neurosurgery & Psychiatry*, vol. 74, no. 7, pp. 992–994, 2003.
- [15] W. M. Chaddock, "Cerebellar hemorrhage complicating cervical laminectomy," *Neurosurgery*, vol. 9, no. 2, pp. 185–189, 1981.
- [16] J. A. Friedman, D. G. Piepgras, D. A. Duke et al., "Remote cerebellar hemorrhage after supratentorial surgery," *Neurosurgery*, vol. 49, no. 6, pp. 1327–1340, 2001.
- [17] M. T. Toczek, M. J. Morrell, G. A. Silverberg, and G. M. Lowe, "Cerebellar hemorrhage complicating temporal lobectomy: report of four cases," *Journal of Neurosurgery*, vol. 85, no. 4, pp. 718–722, 1996.
- [18] E. M. Yacubian, M. M. De Andrade, C. L. Jorge, and R. M. Valério, "Cerebellar hemorrhage after supratentorial surgery for treatment of epilepsy: Report of three cases," *Neurosurgery*, vol. 45, no. 1, pp. 159–162, 1999.
- [19] M. A. Brockmann, G. Nowak, E. Reusche, M. Russlies, and D. Petersen, "Zebra sign: cerebellar bleeding pattern characteristic of cerebrospinal fluid loss. Case report," *Journal of Neurosurgery*, vol. 102, no. 6, pp. 1159–1162, 2005.
- [20] J. Honegger, J. Zentner, J. Spreer, H. Carmona, and A. Schulze-Bonhage, "Cerebellar hemorrhage arising postoperatively as a complication of supratentorial surgery: A retrospective study," *Journal of Neurosurgery*, vol. 96, no. 2, pp. 248–254, 2002.
- [21] A. König, R. Laas, and H.-D. Herrmann, "Cerebellar haemorrhage as a complication after supratentorial craniotomy," *Acta Neurochirurgica*, vol. 88, no. 3–4, pp. 104–108, 1987.
- [22] V. Papanastassiou, R. Kerr, and C. Adams, "Contralateral cerebellar hemorrhagic infarction after pterional craniotomy: Report of five cases and review of the literature," *Neurosurgery*, vol. 39, no. 4, pp. 841–852, 1996.
- [23] S. Waga, S. Shimosaka, and M. Sakakura, "Intracerebral hemorrhage remote from the site of the initial neurosurgical procedure," *Neurosurgery*, vol. 13, no. 6, pp. 622–665, 1983.
- [24] E. Seoane and A. L. Rhoton Jr., "Compression of the internal jugular vein by the transverse process of the atlas as the cause of cerebellar hemorrhage after supratentorial craniotomy," *World Neurosurgery*, vol. 51, no. 5, pp. 500–505, 1999.
- [25] Y. Mikawa, R. Watanabe, Y. Hino, R. Ishii, and K. Hirano, "Cerebellar hemorrhage complicating cervical durotomy and revision c1-c2 fusion," *The Spine Journal*, vol. 19, no. 10, pp. 1169–1171, 1994.
- [26] E. Farag, A. Abdou, I. Riad, S. R. Borsellino, and A. Schubert, "Cerebellar hemorrhage caused by cerebrospinal fluid leak after spine surgery," *Anesthesia & Analgesia*, vol. 100, no. 2, pp. 545–546, 2005.
- [27] K. Nakazawa, M. Yamamoto, K. Murai, S. Ishikawa, T. Uchida, and K. Makita, "Delayed emergence from anesthesia resulting from cerebellar hemorrhage during cervical spine surgery," *Anesthesia & Analgesia*, vol. 100, no. 5, pp. 1470–1471, 2005.
- [28] M. Koller, M. Ortler, J. Langmayr, and K. Twerdy, "Posterior-fossa haemorrhage after supratentorial surgery - Report of three cases and review of the literature," *Acta Neurochirurgica*, vol. 141, no. 6, pp. 587–592, 1999.
- [29] M. Gelfenbeyn, S. Vasil'ev, and V. Krylov, "Cerebellar haemorrhage after supratentorial aneurysm surgery with lumbar drainage," *Neurosurgical Review*, vol. 24, no. 4, pp. 214–219, 2001.
- [30] A. Tabibkhouei, M. Taheri, A. Fattahi, F. Ebrahimniya, and M. Benam, "Remote cerebellar hemorrhage: Report of two different cases," *Surgical Neurology International*, vol. 8, no. 1, p. 54, 2017.
- [31] M. Suzuki, T. Kobayashi, N. Miyakoshi, E. Abe, T. Abe, and Y. Shimada, "Remote cerebellar hemorrhage following thoracic spinal surgery of an intradural extramedullary tumor: a case report," *Journal of Medical Case Reports*, vol. 9, article no. 68, 2015.



Hindawi

Submit your manuscripts at
www.hindawi.com

