# COMPARISON OF EXTRA CRANIAL WITH INTRA CRANIAL CAROTID ARTERY DISEASE IN ISCHEMIC STROKE

Dissertation Submitted to

### THE TAMILNADU DR. M.G.R. MEDICAL UNIVERISTY

CHENNAI

In partial fulfillment of the regulations

For the Award of the Degree of

**D.M (NEUROLOGY)** 

# BRANCH -1

INSTITUTE OF NEUROLOGY



# MADRAS MEDICAL COLLEGE RAJIV GANDHI GOVERNMENT GENERAL HOSPITAL CHENNAI- 600 003 AUGUST 2013

# CERTIFICATE

This is to certify that the dissertation entitled "**Comparison of extra cranial with intra cranial carotid artery disease in ischemic stroke**" is a bonafide original work of **DR.A.VENI**, in partial fulfillment of the requirements for D.M. Branch– I (NEUROLOGY) Examination of the Tamil Nadu Dr. M.G.R Medical University to be held in AUGUST 2013, under our guidance and supervision.

DR.K. BHANU D.N.B.DM., PROFESSOR OF NEUROLOGY INSTITUTE OF NEUROLOGY MADRAS MEDICAL COLLEGE CHENNAI – 3 DR.C.MUTHARASU.M.D.DM., PROFESSOR OF NEUROLOGY INSTITUTE OF NEUROLOGY MADRAS MEDICAL COLLEGE CHENNAI - 3

**DR. K. DEIVEEGAN M.ch.,** PROFESSOR AND HEAD INSTITUTE OF NEUROLOGY MADRAS MEDICAL COLLEGE CHENNAI – 3 **DR. V. KANAGASABAI** DEAN MADRAS MEDICAL COLLEGE CHENNAI - 3

# DECLARATION

I hereby solemnly declare that this dissertation titled "**Comparison of extra cranial with intra cranial carotid artery disease in ischemic stroke**" was done by me in Institute of Neurology, Madras Medical college and Rajiv Gandhi Government General Hospital, Chennai -3, under the guidance and supervision of Prof. **K. BHANU, D.N.B., D.M,** Professor of Neurology, Institute of Neurology, Madras Medical College & Rajiv Gandhi Government General Hospital, Chennai. This dissertation is submitted to the Tamil Nadu Dr. M.G.R. Medical University towards the partial fulfillment of requirement for the award of D.M Degree Branch I (NEUROLOGY).

Place: Chennai Date: 25.03.13 Dr. A. Veni DM, Post Graduate Institute of Neurology Madras Medical College Chennai - 3

# ACKNOWLEDGEMENT

It gives me great pleasure to acknowledge all those who guided, encouraged and supported me in the successful completion of my dissertation.

Firstand foremost, I express my gratitude to, the **Dean Dr.V.Kanagasabai M.D.**for having permitted me to carry out this dissertation work at Rajiv Gandhi Government General Hospital, Madras Medical College, Chennai.

I am extremely thankful to **Prof. Dr. K.Deiveegan M.ch.,**Professor of Neurosurgery, Head of the department, Institute of Neurology,Rajiv Gandhi Government General Hospital Chennai for his constant encouragement,valuable guidance and support.

I express my deep sense of gratitude and sincere thanks to our respected and beloved **Prof.Dr.K.Bhanu.D.N.B, D.M., Prof.R.M. Bhoopathy, M.D., D.M., Professorof Neurology,** Institute of Neurology,Rajiv Gandhi Government General Hospital, Chennai for his valuable suggestions, constant motivation, kind guidance and moral support without which this study would not have been possible. I express my sincere thanks and gratitude to our Professors **Dr.C.Mutharasu.D.M., Dr.R.Lakshmi Narasimhan.D.M., Dr.S.Balasubramanian. D.M.,** and **Dr.V.Kamaraj.D.M.,** for their valuable suggestions and support.

I am extremely thankful to our Assistant Professors Dr.S.Arunan., D.M., Dr.Ramakrishnan.D.M., Dr.S. Shanmuga sundaram.DM., Dr.P.Muthukumar.D.M. andDr. V.Kannan.D.M., for their valuable guidance and support.

I owe my sincere thanks to all the patients and the technical staff who participated in the study for their cooperation which made this study possible.

# CONTENTS

Sl.no	Title	Page No
1	INTRODUCTION	1
2	AIM OF THE STUDY	4
3	REVIEW OF LITERATURE	5
4	MATERIALS AND METHODS	38
5	RESULTS	42
6	DISCUSSION	53
7	CONCLUSION	60
8	BIBLIOGRAPHY	
9	ANNEXURES	
	MASTER CHART/ PROFORMA	
	CERTIFICATES	

# **INTRODUCTION**

Stroke is defined as developing symptoms or and signs of global or focal, loss of cerebral function with symptoms lasting for more than 24 hours or leading to death with no apparent cause other than vascular origin.<sup>(1)</sup>

Globally, the rate of occurrence of stroke is estimated as 400 -800 per lakh of population. Around 57 lakh deaths occur due to stroke in a year. Approximately, 1.6 crore new acute strokes are reported yearly.<sup>(3)</sup>

Worldwide, stroke mortality is high in Eastern Europe and Asia. In India, the rate of occurrence of stroke is estimated as 90 - 222 per lakh of population. Approximately, 14 - 16 lakhs new acute strokes are reported yearly. 12% of them occur in the age group of less than 40 years.In fact, it is estimated that the incidence of stroke will reach one million annually by the year 2050.<sup>(6)</sup>

Stroke is a leading cause of long term disability in our society. As the longevity of the population increase, the incidence is on the rise. Adoption of western diet may further increase the prevalence and incidence of cardiovascular disease and stroke. Of the hundreds and thousands of stroke survivors each year, approximately 30% need support for day- to-day activities 20% need assistance with ambulation and 16% require institutional care. Hence the need for identifying stroke risk factors to the reduce morbidity and mortality due to stroke.<sup>(4)</sup>

Atherosclerotic intracranial large artery stenosis accounts for 20% of ischemic stroke. Embolism from major arteries is a common source of stroke. The incidence and prevalence of the condition vary accordingly to the population studied. It is less common in Americans of African descent, Northern Europeans and more common in Asians of China, Japan and Korea.

In the last two decades, theadvances in diagnostic tools have helped us to identify the responsible mechanism in patients with ischemic stroke and has crucial implication in relation to targeted treatment and prevention. At the same time, extraordinary imaging technology has been introduced that allows the physician to make physiologic distinctions between normal, ischemic, and infarcted brain tissue so as to institute appropriate therapy.

Asian studies show, intracranial stenosis is estimated to be 30 to 54% of all strokes in Chinese patients, 46% in Japanese, 48% in Singapore patients, 10-25% in Korean patients, but only 6-10% in whites<sup>. (8,9)</sup>As Hispanics, Asians and blacks constitute the majority of

the world's population, it may be inferred that intracranial stenosis is the most common stroke mechanism worldwide.<sup>(5)</sup>

Studies regarding combined intracranial & extracranial stenoocclusive disease is comparitively less. Most of the studies which compared the intracranial and extracranial atherosclerotic disease are invasive. This study compares the concordance and discordance of extracranial and intracranial carotid artery disease in patients with anterior circulation ischemic stroke or carotid transient ischemic attack by using doppler ultra sound study which is a noninvasive method

# AIM OF THE STUDY

To assess the following in patients with anterior circulation ischemic stroke:

- 1. Risk factors involved in carotid artery stroke.
- 2. Clinical profile, pattern of vascular involvement in carotid artery stroke
- 3. Extra cranial internal carotid artery disease by carotid doppler.
- 4. Intracranial carotid artery disease by transcranial doppler in patients who showed extracranial internal carotid artery disease.
- 5. Comparing the concordance and discordance of carotid artery disease in extracranial and intracranial part of internal carotid artery.

# **<u>Review of literature</u>**

Stroke is a major cause of mortality, disability, and depression in the world. Stroke is no longer a disease of the developed world. Low and middle-income countries account for 85.5% of total stroke deaths worldwide and the number of disability adjusted life years in these countries was approximately seven times that in high income countries

## *Global Stroke estimates*<sup>(6,7)</sup>

- 400-800 strokes per 100,000
- 5.7 million Deaths
- 16 million new acute strokes every year
- 28-30 day case fatality ranges from 17%-35%

#### Stroke Morbidity and Mortality in India

- Prevalence 90-222 per 100,000
- 102, 620 million deaths
- 1.44-1.64 million cases of new acute strokes every year
- 12% of strokes occur in the population aged <40 years

Carotid atherosclerosis is recognized as an important cause of stroke and a modifiable factor for the risk reduction of subsequent stroke. Recently, it has been proposed that cognitive impairment may result due to carotid stenosis.<sup>(2)</sup> In clinical trials, carotid endarterectomy can now have been replaced with carotid stenting since it is less invasive. Remarkable successes in stroke risk reduction have been achieved by continuous advances in medical therapy.

# **Risk Factors for Stroke (39-42)**

Non modifiable	Modifiable	
Age	Arterial hypertension	
Gender	Transient ischemic attacks	
Race/ethnicity	Prior stroke	
Family history	Asymptomatic carotid	
Genetics	stenosis	
	Cardiac disease	
	Aortic arch atheromatosis	
	Diabetes mellitus	
	Dyslipidemia	
	Cigarette smoking	
	Alcohol consumption	
	Increased fibrinogen	
	Elevated homocysteine	
	Low serum folate	
	Oral contraceptives	
	Obesity	

It can be divided into modifiable and non modifiable factors

## Non Modifiable Risk factors

## 1) Heredity and Risk of Stroke<sup>(19-38)</sup>

Genetic factors have been linked with the pathogenesis of ischemic stroke, but specific genetic variants remain largely unknown, and some purported genetic associations have not been replicated (Chinnery et al, 2010). One of the complex polyfactorial diseases of large and medium sized arteries, which also have interaction with multiple genetic and environmental factors, is atherosclerosis. Endothelial dysfunction, accumulation of lipids, calcium, cellular debris and cholesterol within the intima of the vessel is characteristic of atherosclerosis. This results in plaque formation on inner walls of the arteries and narrowing of blood vessels which results in ischemia and tissue hypoxia. <sup>(22-23)</sup>

Many genetic disorders significantly influence susceptibility of atherosclerotic cardio vascular risk. Genetics also influences the arterial wall property.<sup>(24-28)</sup>.

A number of inherited diseases are associated with non atherosclerotic vasculopathies, including type IV Ehlers-Danlos syndrome, Marfan syndrome, Rendu-Osler-Weber disease, and Sturge-Weber syndrome. Familial atrial myxomas, hereditary cardiomyopathies, and hereditary cardiac conduction disorders etc, Protein C deficiency and Protein S deficiency or antithrombin (AT), and homocystinuria are associated with stroke. The presence of the apolipoprotein epsilon-2 allele in elderly individuals and deletion of the gene for the angiotensin-converting enzyme may increase the risk for stroke, but the association with stroke subtype is unclear <sup>(17, 18)</sup>

# 2) Racial difference and Atherosclerotic disease involving cerebral arteries <sup>(9-18)</sup>

In Caucasian, carotid bifurcation the neck is known to be among the favored sites for atherosclerosis. On the contrary, primary intracranial atherosclerotic thrombosis was believed to be a rare cause of stroke <sup>(8)</sup>. Nonetheless, in the past decade, it was established that intracranial atherosclerosis accounted for a large percentage of ischemic stroke, especially among the Asian and the African American population. <sup>(9–12)</sup>

A pathological study of the Chinese population revealed a high prevalence of intracranial disease, particularly in the middle cerebral arterial territory <sup>(13)</sup>. Racial differences might, thus, condition the development of atherosclerosis at various sites. However, extracranial atherosclerosis is increasingly observed among Asian populations. Some investigators propose that the changed lifestyle, particularly the eating habit, might determine the modification of the site of vascular pathology. <sup>(14-16)</sup>

### 3) Age.

The incidence of stroke doubles each decade after 55 years of age. Half of all strokes occur in people older than 70 to 75 years. Overall, stroke incidence rate is 1.25 times greater in men than women. Men develop ischemic strokes at higher rates than women up to the age of 75 years.<sup>(43)</sup>

The prevalence of intracranial atherosclerosis was demonstrated to increase with each decade of age. It was found in 23% of those 50-59 years of age, 43% of those 60-69 years of age, 65% of those 70-79 years of age and 80% of those > 80 years of age. A study conducted in the South Korean population observed that for every 10 years of age, the odds of intracranial disease increased by 1.2 (44,45)

## 4) Sex:

Risk of stroke 25 to 30% greater in males. Intracranial stenosis is more common among men, particularly in younger age groups and in particular locations, such as the basilar artery.

### Modifiable risk factors.

#### 1) Hypertension:

It is the major independent modifiable risk factor for intracranial stenosis. Based on epidemiological studies, hypertension is associated with increased odds for the development of intracranial stenosis that ranged from 5 to 9.7 <sup>(46, 47)</sup>. In fact, the impact of hypertension as a risk factor for intracranial atherosclerosis was already established from autopsy studies <sup>(46)</sup>. Moreover, the risk further increased when hypertension was associated with other risk factors.<sup>48</sup>.

### 2) Disorders of Lipid Metabolism.

Intracranial stenosis has been associated with dyslipidemia, especially elevated total cholesterol but also its various components. High lipoprotein is an independent marker for a greater extent of disease. There is actually a synergic effect between lipoprotein "a" and diabetes mellitus and resultant intracranial occlusive disease <sup>(40,49)</sup>. Elevated Low Density Lipoprotein and high total cholesterol has been shown to be a risk factor for atherosclerosis and the development of intracranial stenosis.<sup>[49]</sup> Lipid lowering agents definitely slow the progression of atherosclerosis and the development of large artery stenosis.

### **3) Diabetes Mellitus**

Diabetes is an independent risk factor for intracranial stenosis. It promotes the accelerated formation of atherosclerotic stenosis through a decrease in fibrinolytic activity <sup>(49, 50)</sup>. Based on epidemiological studies, the odds ratio associated with diabetes ranges from 4 to 5.9 <sup>[47, 49, 50]</sup>. In fact, data from the Northern Manhattan Stroke study revealed that patients with intracranial atherosclerosis had a higher prevalence of diabetes (67%) when compared to those with extracranial atherosclerosis (60%).<sup>(51)</sup> The impact of diabetes was also established in autopsy study done in Hong Kong <sup>[50]</sup>. These studies, suggest Diabetes Mellitusas the strongest risk factor for intracranial stenosis.

#### 4)Metabolic Syndrome

Results from the Northern Manhattan Stroke Study <sup>[51]</sup> also demonstrated a higher prevalence of metabolic syndrome in patient with intracranial atherosclerosis when compared to those with extra cranial atherosclerosis, nonatherosclerotic stroke, and controls (62%, 40%, and 35% respectively). Other potential though less well-studied factors include sickle cell disease, meningitis, cranial radiation therapy, tobacco exposure, family history, and presence of extra cranial carotid atherosclerosis and aortic plaques <sup>[52]</sup>.

# Carotid disease and stroke

### Anatomy of carotid system:

The common carotid arteries differ in length and in their mode of origin. The left arises from arch of the aorta and has thoracic and cervical portion. The right begins just behind the sterno clavicular joint at bifurcation of the innominate artery and has only cervical portion.

Two carotid arteries arises from common carotid artery are,

External carotid artery, supplying the face, and the greater part of the neck and cranial vault

**Internal carotid artery,** supplying brain and orbital cavities. It has extra cranial and intra cranial part. No branches for extra cranial portion of internal carotid artery.<sup>(53,54)</sup>

Intracranial portion has several important branches

- a. Opthalmic artery
- b. Posterior communicating artery
- c. Anterior choroidal artery

- d. Anterior cerebral artery
- e. Middle cerebral artery

The ophthalmic artery is the first major branch arises from supra clinoid portion of the internal carotid artery (ICA). Occlusion can lead to visual symptoms, including visual loss called amaurosis fugax. Next branch is posterior communicating artery, supplying the anterior and medial portions of the thalamus. The anterior choroidal artery supplies portions of the basal ganglia, hippocampus, and posterior limb of the internal capsule. The ICA then divides into anterior cerebral and middle cerebral arteries. These arteries supplies frontal, parietal, temporal cortical and subcortical regions. (55-60) The carotid sinus, or carotid bulb, is a widening of a carotid artery at its main branch point. The carotid sinus contains sensors that help regulate blood pressure. The carotid artery pulse can normally be felt in the neck by pressing the fingertips against the side of the trachea against C4 spinous process.

### **Clinical presentation:**

### **Transient Ischemic attack:**

Defined as brief episode of neurological dysfunction caused by a focal brain or retinal ischemia, with clinical symptoms typically lasting less than 1 hour and without evidence of infarction. Transient Ischemic attack is an indicator of future stroke risk with 25% to 30% of patients having a stroke over the ensuing 5 years. The risk of stroke is maximum during the first week nearly 11%.

### **Visual symptoms:**

Signs of carotid occlusion include transient monocular blindness or visual loss or dimness of vision with exercise, after exposure to bright light, or on assuming an upright position. The cardinal clinical signs of stenosis, ulcerations, and dissections of the internal carotid artery are TIAs. <sup>(80)</sup>It is a subject of debate whether these are the result of fibrin platelet emboli or a reduction in blood flow.

In carotid stroke the duration of vision loss is usually 1 to 5 minutes and rarely lasts more than 30 minutes. After an episode of amaurosis fugax, the vision is usually fully restored, although some patients may have permanent vision loss caused by a retinal infarction.<sup>[61]</sup>.The internal carotid artery nourishes the optic nerve and retina as well as the brain. For this reason, transient monocular blindness occurs prior to the onset of stroke in 10 to 25 percent of cases of symptomatic carotid occlusion. Yet central retinal artery

ischemia is a relatively rare manifestation of carotid artery occlusion, presumably because of efficient collateral supply in the globe.

### **Symptoms of Stroke:**

- Unilateral paralysis (opposite side)
- Numbness (opposite side)
- Language disturbance

Aphasia

Dysarthria

- Visual disturbance (*opposite side*)
- Monocular blindness (same side)

In case of occlusion distal perfusion is highly dependent on the configuration of the circle of Willis. For example, when the anterior communicating artery is very small, the ipsilateral anterior cerebral territory is affected as well. In extreme instances where the circle of Willis provides no communication to the side of an occluded carotid artery, thus isolating the hemisphere from other blood flow, massive infarction involving the anterior two-thirds or all of the cerebral hemisphere results. If the two anterior cerebral arteries arise from a common stem on one side, infarction may occur in the territories of both vessels. The territory supplied by the posterior cerebral artery

will also be included if this vessel is supplied by the internal carotid rather than the basilar artery.<sup>[66-72]</sup> When the circulation of one carotid artery has been incompletely compromised, reducing blood flow in both the middle and anterior cerebral territories on that side, the zone of maximal ischemia lies between the two vascular territories ("cortical or external watershed") or, alternatively, in the deep portions of the hemisphere between the territories of the lenticulo striate branches and the penetrating vessels from the convexity ("internal" or "deep watershed").

The infarction in the first instance occupies a region in the high parietal and frontal cortex and the adjacent subcortical white matter. Its size depends upon the adequacy of collateral vessels. Weakness tends to involve the shoulder and hip more than the hand and face. With long-standing carotid stenosis, the cortical watershed zone shifts downward toward the perisylvian portions of the middle cerebral artery territory, even to the extent that a stroke may weaken facial movement or cause a nonfluent aphasia. With impaired perfusion of the deep watershed, infarctions of varying size are situated in the subfrontal and subparietal portions of the centrum semiovale<sup>[73-76]</sup>

# Clinical and Radiological presentation:<sup>[62-67]</sup>

The radiological presentation of carotid strokes include

- 1. Cortically based territorial infarctions,
- 2. Watershed zone infarct (internal or external)
- 3. Subcortical infarct,
- 4. Cortical and subcortical infarcts
- 5. Multiple fragmented infarct

The mechanism of stroke due to intracranial stenosis is often studied by the pattern of infarction on brain imaging in magnetic resonance imaging. Deep infarcts suggest local thrombosis at the origin of perforators. Complete occlusion distal to the site of stenosis suggests complete segmental occlusion. Single or multiple distal cortical infarct patterns suggest embolism from the site of proximal stenosis. Lastly, a border zone pattern with impaired washout is appears like "rosary bead" or "string of pearls" in the deep white matter territory of the middle cerebral artery. Often, a combined pattern is noted which makes a definitive determination of stroke mechanism a challenge. In the Asian, African and Hispanic populations, White matter lesions (WML), micro bleeds, and lacunes which are observed in magnetic resonance imaging (MRI) are assumed to be symptoms of cerebral small vessel disease (SVD). Initially these lesions were considered as "silent," but recent longitudinal studies show that presence of these lesions significantly increases future risks of dementia, stroke, and mortality. Hence it was recommended that preventive trials should target SVD, preferably in its "subclinical" stage. However, conducting a MRI to screen for "subclinical" lesions on recruited subjects in trials is not costeffective. Till date, there are no simple screening methods for SVD. Hence the pulsatility index (PI), derived from Transcranial Doppler ultrasound, has been proposed to reflect vascular resistance of small vessel for a long time.

A recent case study emphasized how these may interact and provided in vivo evidence of the impaired washout hypothesis <sup>[60-65]</sup>.

### Mechanism of Carotid disease:

Carotid arteries like other arteries are made up of three layers of tissue:

- Intima, the smooth innermost layer
- Media, the muscular middle layer
- Adventitia, the outer layer

Intracranial arteries are composed of endothelium, smooth muscle cells and an extracellular matrix consisting of collagen and elastin fibers.<sup>(39)</sup> The luminal tunica intima includes a single layer of endothelial cells overlying delicate connective tissue which is supported by a dense elastic band, the internal elastic lamina. The middle layer, or intima media, consists of smooth muscle cells. The outermost tunica adventitia is mainly composed of collagen and is predominantly surrounded by only cerebrospinal fluid. A cascade of events including macrophage recruitment and low-density lipoprotein accumulation results in atherosclerotic plaque formation.<sup>(41-46)</sup>

The several mechanisms of ischemic stroke related to intracranial atherosclerosis include hemodynamic failure, in situ thrombosis from plaque disruption, distal thromboembolism, and perforator artery occlusion by plaque within the parent artery. Perforator artery occlusion seems to be the least frequent mechanism as most subsequent strokes. (91%)<sup>[53]</sup>. An impaired washout concept has also been a proposed mechanism that results from a combination of hypoperfusion and distal thromboembolism <sup>[54]</sup>. Thus, progressive arterial narrowing, plaque instability and thromboembolism, and/or exhausted collateral flow with impaired vasomotor reactivity are inter-woven mechanisms that may contribute to ischemic stroke due to

intracranial stenosis. The carotid stenosis causes local reduction in cerebral blood flow. Then the alteration of cellular chemistry that are caused by ischemia and which lead necrosis of neuron, glia and other brain cells

growing evidence for these specific individual There is mechanisms and their potential synergism <sup>[55-59]</sup>. Thromboembolic mechanisms include in-situ thrombosis with resultant large artery occlusion, perforator (small artery) occlusion, and/or distal embolism. In one study, among 63 patients with middle cerebral artery stenosis and acute ischemic stroke, 32 showed multiple lesions in the MCA territory<sup>[57]</sup>. The majority had perforating artery infarcts, alone or in combination with distal territory infarcts while a minority had border zone infarcts suggesting flow failure. Yet another study noted that 60% of patients with multiple-infarction on diffusion-weighted imaging had micro embolic signals on TCD monitoring of the middle cerebral artery compared to only 6% in patients with a single perforator or single infarction pattern<sup>[60]</sup>. Hemodynamic impairment is likely in patients with intracranial occlusive disease. With progressive stenosis, the tissue distal to the lesion may depend on collateral blood flow. In one study, 30% of patients with middle cerebral artery occlusion had impaired cerebral hemodynamics on vasomotor reactivity testing <sup>[58]</sup>. In a small positron emission tomography study, 25% of those with symptomatic middle cerebral artery stenosis had abnormal hemodynamics <sup>[55]</sup>. Using quantitative Magnetic Resonance Angiography to estimate vessel-specific flow among patients with symptomatic vertebra basilar stenosis, 16 of 50 patients had impaired flow <sup>[56]</sup>.

Fisher suggested that atherosclerosis was the likely pathological cause of occlusive carotid artery thrombosis, and he confirmed Chari's earlier observation that thrombosis at this site is mostly preceded by plaque ulceration. This concept has subsequently been confirmed by other studies and carotid sinus plaque rupture has been associated with sites at which a thin, fibrous cap formation, as in the coronary circulation.<sup>(68-72)</sup>

## **Diagnosis of Carotid disease :**<sup>(77-80)</sup>

Imaging modalities used to diagnose carotid disease are,

- i. Magnetic resonance angiography (MRA),
- ii. Computerized tomographic angiography (CTA)
- iii. Digital Subtraction Angiography (DSA)
- iv. Carotid doppler
- v. Trans Cranial Doppler (TCD)

The diagnosis of intracranial stenosis has upgraded with the advent and availability of non-invasive vascular imaging tests.

**Magnetic resonance angiography** (MRA) is a noninvasive imaging modality which can identifies vessel anatomy, intracranial stenosis, and also plaque character. Contrast MRA can provide anatomy in a better way.

MRA measures flow signal intensity as a function of proton spin, as utilized in time-of flight (TOF) MRA to visualize blood flow changes <sup>[101]</sup>. The advantages of MRA are radiation exposure or radio contrast risks. MRA has sensitivity of 70% in detecting intracranial stenosis of >50% and 81% sensitivity in detecting intracranial complete occlusion. <sup>[101]</sup>.

Major disadvantages are

1) Vulnerability to motion artifacts,

2) Inability to distinguish between high-grade stenosis and occlusion

3) It has limited role in obese, claustrophobic, or have implanted foreign metallic objects (i.e. pacemakers).

Expanding the role of MRA in detecting intracranial stenosis is Contrast-enhanced MRA which uses gadolinium dye for better visualization of changing blood flow directions.

Quantitative MRA, utilizing phase-contrast techniques, has been used as a diagnostic tool of intravascular blood flow to diagnosis hemodynamic failure in posterior circulation stenosis <sup>[102, 103]</sup> and screen for post-procedural stenosis at sites of stents or coils. QMRA can also assess regional blood flow which can indicate the overall cerebral hemodynamic and collateral flow status. Another emerging MR technique is high resonance imaging (HR-MRI), capable of visualizing and characterizing plaque morphology and behavior, and discriminating from other non-atherosclerotic etiologies. Further study using these novel modalities may increase the diagnostic utility of MRA and provide valuable prognostic data.

### CT angiography (CTA):

It gives better anatomical delineation of vessels. CTA focuses on relative penetrance of contrast material within the vessels. It overcomes the slow flow artifact produced by MRI. It has 98% sensitivity and 99% specificity. Major disadvantage is risk of radio contrast and anaphylaxis.<sup>(101)</sup>

#### **Digital Subtraction Angiography (DSA)**

Conventional catheter-based angiography remains the gold standard but has possibly serious risks and limited availability. Each has its own attributes and limitations. Besides their usefulness in the anatomic diagnosis of intracranial stenosis, non-invasive imaging can also offer critical physiologic information (such as blood flow characteristics) which can support in prognostication and recurrent stroke risk stratification<sup>[81]</sup>. In comparing the efficacy of non-invasive imaging techniques, Digital Subtraction Angiography (DSA) is considered the reference standard. It provides tremendous overall visualization of vessel contour, anatomic localization, measurement of degree and length of stenosis, and assessment of collateral circulation. Modern DSA also includes three-dimensional reconstructed images from the raw data to provide even greater detail. Due to its invasive nature, there is a small but real risk (approximately 0.7%) of periprocedural neurologic injury associated with DSA [82]. The most serious complications like ischemic and hemorrhagic stroke, are noted within 24-72 hours of the procedure. Further DSA carries the nephrotoxic risk associated with iodinated contrast injection and the potential for access-related injury (i.e. groin hematoma and limb ischemia). Even now, for analyzing the cerebro vascular system and its branches, the gold standard is Cerebral angiography.

### **Carotid Doppler:**

Noninvasive ultra sound device used to evaluate blood flow velocity in major cerebral vessels on beat to beat basis and is know as stethoscope of brain. Extra cranial carotid artery studied with carotid Doppler by using 8 MHz probe. It acquire images by transverse and longitudinal plane.<sup>(98-100)</sup>

Components of ultra sound examination includes,

Continuous wave doppler

B Mode to study the anatomy

Colour flow imaging

Power Doppler Imaging

The colour velocity image

Doppler velocity spectral display

Parameters assessed,

PSV- Peak systolic velocity

EDV- End diastolic velocity

Intima media thickness

Plaque character, size, echogenicity

Carotid Index

Degree of stenosis

### Vessels studied:

Internal carotid artery	Sharp systolic peak with gradual slope in late systole and good forward in entire diastole. Diastolic waveform does not touch the baseline. Clear "window" in both systole and diastole. Peak systolic velocity less than 125 cms/sec or 4 K Hz.
External carotid artery	Sharp systolic peak with minimal or absent flow in diastole
Common carotid artery	Spectrum is a combination of internal and external carotid artery waveform.

### **Duplex Assessment of Carotid Stenosis**

The severity of luminal narrowing is determined with color Doppler image through careful measurement of the diameter, or area of the residual lumen, as seen on transverse images. Measurement at peak systole is suggested, because diastolic measurements may overestimate luminal reduction. Accurate measurement also depends on satisfactory image quality, proper instrument settings, and the depiction of a true cross section of the vessel. For measurement of percent diameter reduction, the margins of the original arterial lumen also must be precisely defined. The identification of the media of the vessel is the best means for defining the original lumen size.<sup>(98)</sup>

# Trans Cranial Doppler ultrasound: (TCD) (83-100)

TCD is noninvasive and is commercially available. TCD ultrasonography instruments use a low-frequency 2-MHz probe to allow insonation through the cranium. These pulsed-wave Doppler instruments have an effective insonation depth range of 3.0 to 12.0 cm or more that can be evaluated by increments of 2 or 5 mm. At an insonation depth of 50 mm, the sample volume is usually 8 to 10 mm axially and 5 mm laterally.

TCD probes also differ from the 4- to 10-MHz transducers used to monitor the progress of intraoperative neurosurgical procedures (Unsgaard et al., 2002).

Four natural acoustic windows used:

#### 1). Trans temporal bone window:

Segments that can be recorded in this window

- MCA (Prox, Mid, Distal)
- ACA
- PCA (P1 and P2)
- tICA (Terminal ICA)

Normal blood flow direction is toward the probe in the MCA and away from it in the anterior cerebral artery. Depending on the position of the window, the probe usually has to be tilted frontally to detect these vessels. A posterior (or occipital) tilt of the probe enables insonation of the PCAs.

#### 2).Trans occipital window:

Flow in the distal vertebral artery and proximal to mid-portions of the basilar artery can be detected in this window. Its direction is away from the probe in these arterial segments.

- Vertebral arteries 40-95 mm
  - Aim right and left for the vertebral arteries
- Basilar artery 70-115 mm

#### **3). Trans orbital Window:**

Ophthalmic artery and carotid siphon can be recorded in this window. Flow is towards the signal in these arteries.

- Ophthalmic artery
- Carotid siphon

#### 4).Sub mandibular Window:

Distal ICA (Internal Carotid Artery) Segment recorded in this window. Useful for the detection of ICA dissection and Chronic ICA occlusion

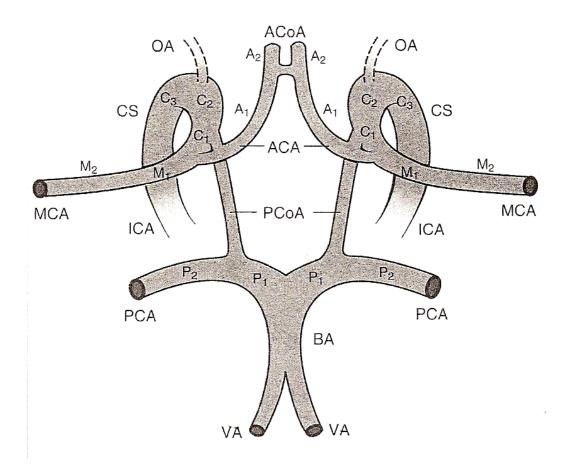

# Vessels studied,

- Distal Internal Carotid Artery
- Middle Cerebral Artery
- Anterior Cerebral Artery
- Posterior Cerebral Artery
- Vertebral Artery
- Basilar Artery
- Posterior & Anterior Communicating Arteries

Vessel	Depth-mm	Velocity-cm/s	Direction
MCA	30-60 (50)	43-67 (55)	+
ACA(A1)	60-75 (65)	39-61 (50)	_
PCA(P1)	60-75 (70)	29-49 (39)	+
TICA	55-65	30-48 (39)	+
VA	60-90 (70)	28-48 (38)	-
ВА	80-120 (95)	31-51 (41)	-
OA	40-60 (45)	16-26 (21)	+

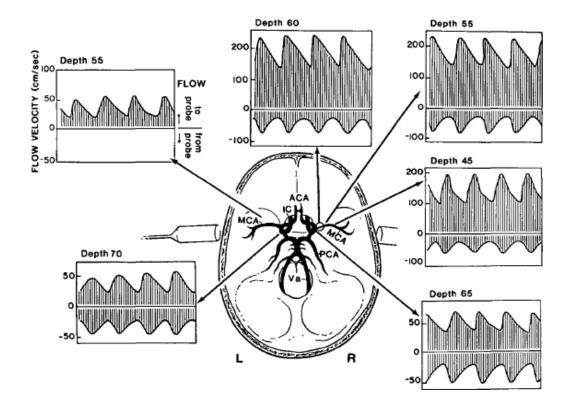

#### TCD wave form:

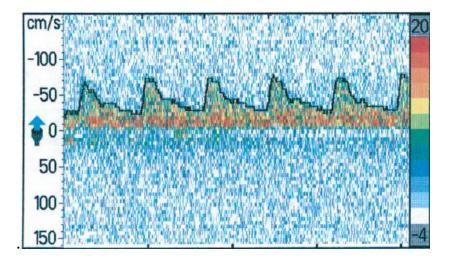

Parameters calculated:

. The pulsatility index (PI):

PI = (Peak systolic velocity - end diastolic velocity)/mean velocity.

PSV- Peak systolic velocity

EDV- End diastolic velocity

MFV- Mean flow velocity

## Physical factors affecting cerebral blood flow

- Age
- Gender
- Hematocrit
- Fever
- Hypoglycemia
- Carbon Dioxide

- Heart Rate/Cardiac Output/Blood Pressure
- Brain Activity

#### **Diagnostic Criteria – Stenosis**

- Increased flow velocity generally focal
- Disturbed flow

Turbulence; spectral broadening

• Covibration phenomena

Vibration of the vessel wall & surrounding soft tissue

- Drop in post-stenotic velocity
- Changes in post-stenotic waveform morphology

Prolonged systolic upstroke

Decreased pulsatility

• Comparison of PSV with contralateral vessel PSV

Increased PSV >30% - suspicious

Increased PSV >50% - definite

- Sensitivity 100%
- Specificity 97.9%
- Positive Predictive Volume 88.8%
- Negative Predictive Volume 94.9%

## **Diagnostic Criteria – Occlusion**

- Absence of arterial signal at expected depth
- Presence of signals in vessels which communicate with the occluded artery
- Altered flow in communicating vessels, indicating collateralization

## **Pitfalls & Diagnostic Accuracy**

- Lack of flow signal due to an inadequate temporal window
- Misinterpretation of hyper dynamic collateral channels or AVM feeders as stenosis
- Displacement of arteries because of a space-occupying lesion
- Misinterpretation of physiologic variables in the circle of Willis
- Misdiagnosis of vasospasm as stenosis
- Misinterpretation of reactive hyperemia following spontaneous recanalization as stenosis

# **Applications of Transcranial Color Doppler Imaging**<sup>(106)</sup>

- 1. Diagnosis of intracranial vascular disease
- 2. Evaluation of the hemodynamic effects of extra cranial occlusive disease on intracranial blood flow
- 3. Detection of cerebral emboli
- 4. Assessment of intracranial collateral pathways
- 5. Monitoring vasospasm in subarachnoid hemorrhage
- 6. Intraoperative monitoring
- 7. Documentation of subclavian steal
- 8. Monitoring evolution of cerebral circulatory arrest
- 9. Screening of children with sickle cell disease
- 10. Evaluation of the vertebrobasilar system
- 11. Detection of feeders of arteriovenous malformations (AVMs)
- 12. Monitoring anticoagulation regimens or thrombolytic therapy
- 13. Monitoring during neuroradiologic interventions
- 14. Testing of functional reserve
- 15. Monitoring after head trauma

# TCD in the management of Carotid disease (104-106)

- Carotid ultrasound has high sensitivity and specificity in the reliable assessment of the carotid bifurcation, in patients with Transient ischemic attacks and in those with moderate to severe extra- or intracranial carotid stenosis compared to patients with no such findings. Trans cranial Doppler performed within 24 hours of symptoms revealed a threefold greater risk for stroke in the next 90 days in patients with micro embolic signals.
- Micro embolic signals (MES) on Trans cranial Doppler is considered as a marker of risk in patients with emboli of carotid origin. This prompted research into optimal strategies for medical treatment and the timing of endarterectomy in those with an extracranial carotid disease.

## Advantages of TCD:

- TCD is relatively in expensive, noninvasive, portable and fairly easy to use.
- It allows frequent repeated measurements and continuous monitoring.
- Immediate, real time detection of changes in cerebrovascular hemodynamics is possible.
- It can be utilized by any medical specialty to evaluate several neurovascular disorders.
- In-expensive
- Portable

## Limitation of TCD

- Waveforms can be obtained only in 75-80% of the patient population
- Inter individual variation (observer Bias)
- Needs skill to study all arteries and its flow pattern and anastomosis
- Obesity and thick skull may increase the impedance

## Treatment of carotid stroke (106)

## **Medical treatment:**

- Aspirin
- In long term secondary prevention of ischemic strokes, the most effective anti-platelet agents are
- Clopidogrel,
- Combination of aspirin and extended release dipyridamole,
- Ticlopidine and Triflusal.

## **Surgical Management:**

Carotid endarterectomy as the treatment of choice for moderate and severe carotid artery stenosis as a secondary stroke prevention measure.

 Carotid endarterectomy reduced the 5-year absolute risk of any stroke or death in patients with 50–69% stenosis, according to angiographic NASCET, and was highly beneficial in patients with 70–99% stenosis, but showed no benefit in patients with a near occlusion.

2) Carotid stenting: In case of recurrent stenosis and in patients who are unfit for Carotidendarterectomy.

## **MATERIALS AND METHODS**

This cross sectional study was conducted during Jan 2011 to Oct 2012 at Madras Institute of Neurology, Rajiv Gandhi Government General Hospital, and Chennai.

Patients with clinical features suggestive of stroke were enrolled in this study; all were subjected to CT Brain, MRI Brain and Carotid Doppler.

#### **Inclusion Criteria:**

- 1. All the patients with clinical feature suggestive of stroke.
- 2. Imaging showing ischemic infarct in the anterior circulation.
- 3. Carotid Doppler showing atherosclerotic carotid artery disease
- 4. Patients with anterior circulation TIA.

#### **Exclusion Criteria:**

- 1. All hemorrhagic strokes.
- 2. Posterior circulation stroke
- 3. Patients without carotid artery disease on carotid doppler
- 4. Patients with cardiac disease

Detailed history regarding age , sex , address, occupation, complaints, evolution of symptoms, previous history of Transient ischemic attacks, amaurosis fugax, Diabetes mellitus, systemic hypertension, coronary artery disease, peripheral vascular disease, drug intake, family history of vascular event, history of vascular risk factors like smoking, alcohol consumption, other form of tobacco use, high risk behavior, other addictions, were obtained.

All the patients were examined according to proform that included general and systemic examination. All the patients underwent a basic investigation protocol that included

- Complete blood count.
- Renal function test.
- Blood sugar
- Fasting lipid profile
- Electrolytes
- HIV serology(as applicable)
- Urine analysis
- CT Brain- Plain
- Chest X-ray, Electrocardiogram, Echocardiography
- Carotid Doppler

Trans cranial doppler was done through trans orbital window to assess carotid siphon, ophthalmic artery. MRI brain with MRA and DWI, CT angiogram of cerebral vessels had been done wherever indicated. Other laboratory tests such as serum homocysteine, fibrinogen, prothrombin time, partial activated thromboplastintime, anti nuclear antibodies, anticardiolipin antibody, Lupus anticoagulant were done in selected patients wherever needed.

#### SUMMARY AND STUDY PROCEDURE

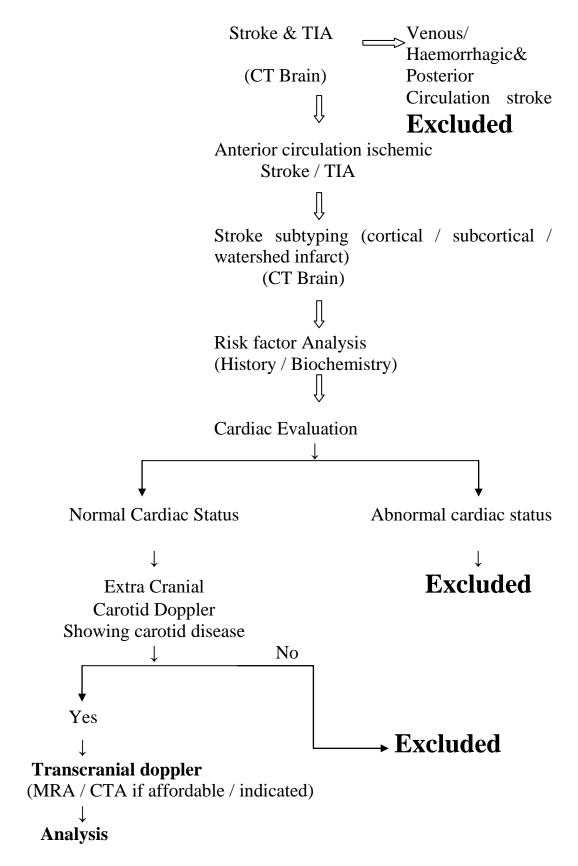

# **OBSERVATION AND RESULTS**

Among the total 485 patients, 150 patients (30.9%) with posterior circulation stroke or venous infarcts, intra cerebral hemorrhage were excluded from the study. Remaining 335 patients were subjected to cardiac evaluation, of them 23 patients (6.8%) who showed cardiac abnormalities were excluded from the study. Out of the 312 patients only 70 patients who showed carotid artery disease in carotid doppler were enrolled in this study and subjected to transcranial doppler to study the intra cranial part of internal carotid artery involvement.

#### **1. Sex Distribution:** n=70

Male : 58 (83%) Female : 12 (17%)

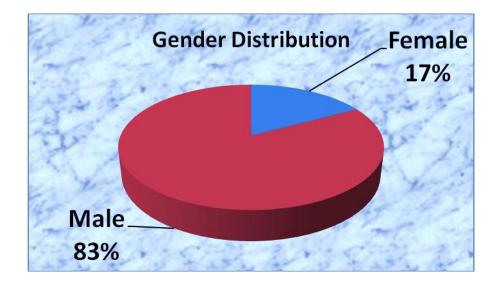

Chart 1. Gender distribution in carotid stroke.

### **2. Age Distribution:**

The study showed mean age of male is 58 years and female is 62 years. The eldest among males is 86years and that in female is 71years. The youngest in male is 35 years and in female is 30 years.

Age (Years)	Percentage (%)
<40	4
41-50	15
51-60	41
61-70	33
>70	7
Total	100

Table 1. Age distribution

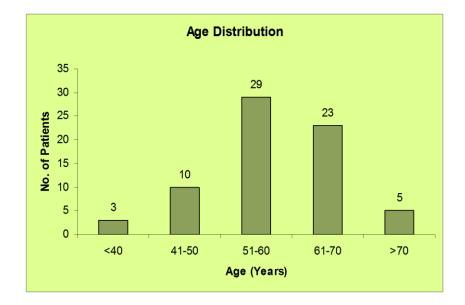

Chart 2. Age Distribution

#### **3. Stroke Risk Factors**

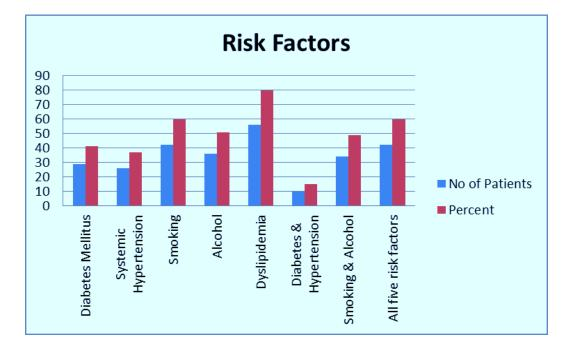

Chart 3. Risk Factors for Carotid stroke.

Most common risk factor seen among 70 patients is dyslipidemia which was present in 56 (80%) patients. 4 patients had only systemic hypertension, 2 patients had only diabetes , and 3 patients had only dyslipidemia. The study also showed that 44patients had double risk factors. Among 44 patients 10 (15%) had Diabetes Mellitus and systemic hypertension, 34 patients (49%) had the habit of both smoking and drinking alcohol. 5 patients(7%) had all the 5 risk factors.

#### 4. Clinical Presentations

Among the Clinical Presentation of 70 patients, ischemic stroke is seen in 63 patients (90%), 6 patients (9%) had transient ischemic attack and one patient (1%) had ocular stroke.

	No of	
<b>Clinical Presentation</b>	patients	Percent
Ischemic Stroke	63	90%
Transient Ischemic Attack	6	9%
Ocular Stroke	1	1%

Table 2. Various Clinical Presentation of carotid disease.

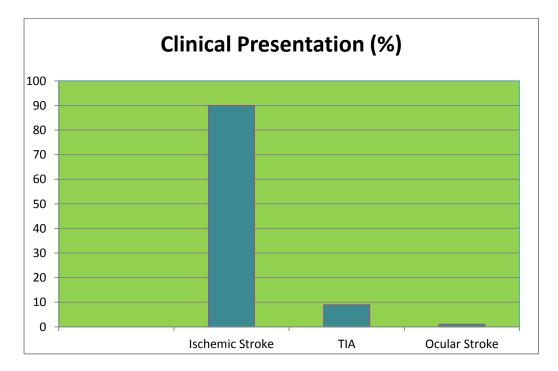

Chart 4. Clinical presentation

#### 5. Incidence of Transient Ischemic attack in Carotid Stenosis:

Study showed total number of 17 patients (24%) with transient ischemic attack, out of which 11 patients later reported with stroke and remaining 6 patients were normal without developing stroke. The remaining 53 out of 70 patients had experienced stroke without preceeding transient ischemic attack.

Transient ischemic	Intracranialstenosis	Intracranialstenosis
attack	( <b>n-45</b> )	( <b>n-15</b> )
Yes	12	5
No	33	10

Table 3. Incidence of TIA

#### 6. Vascular Territory involved in Carotid Stroke:

In Carotid Stroke, most commonly involved territory is middle cerebral artery territory which accounted for 45patients (64%) and the least affected territory is Ophthalmic Artery which accounted for one patient (1%)

Vascular Territory	Total	Percent
Anterior cerebral artery	6	9%
Middle cerebral artery	45	64%
Normal (TIA)	6	9%
Ophthalmic artery	1	1%
Watershed infarct	12	17%

Table 4. Vascular territory involved in carotid disease

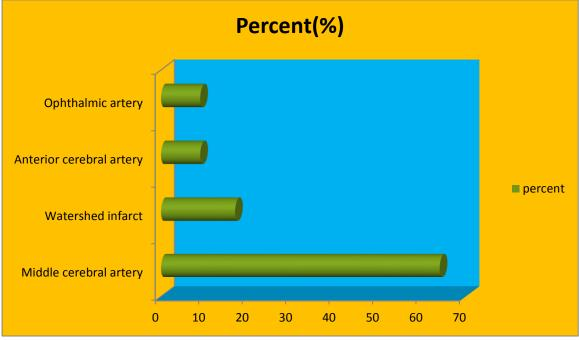

Chart 5. Vascular territories

#### 7. Stroke subtype involved in Carotid Stenosis:

Out of 70 patients, 27 patients (39%) were affected with territorial infarcts, 21 (30%) patients were affected with subcortical infarcts and cortical and subcortical together accounted for 4 patients (6%). Under watershed infarct subtype external and internal ones accounted for 8 patients (11%) and 4 patients (6%) respectively.

Subtype	Total	Percentage
Territorial Infarct	27	39%
Subcortical Infarct	21	30%
Watershed Infract - External	8	11%
No Infarct	6	9%
Cortical + Subcortical Infarct	4	6%
Watershed Infarct - Internal	4	6%

Table 5. Stroke subtypes

#### 8. Extracranial Carotid Stenosis and Stroke:

The study evaluated under percentage of stenosis which showed left unilateral stenosis in 28 patients (39%) closely followed by unilateral right stenosis in 23 patients (34%), and the remaining 27% affected bilaterally.

Percentage of Stenosis	Unilateral		
	Right	Left	Bilateral
No Stenosis (IMT > 1)	2 (3%)	0 (0%)	
< 50%	10 (15%)	8 (11%)	
50 - 69%	4 (6%)	12 (17%)	19 (27%)
70 - 99%	2 (3%)	3 (4%)	
100%	5 (7%)	5 (7%)	

Table 6. Distribution of Extra cranial Stenosis

Less than 50% stenosis were found in 18 patients (26%).Of which 8 (11%) had left sided stenosis and 10 (15%) had right sided stenosis, 50-99% stenosis were found in 21 patients (30%) of which 6 (9%) had left sided stenosis and 15 (21%) had right sided stenosis. 10 patients (14%) had complete (100%) occlusion Among the 70 patients, 19 showed extracranial stenosis. Out of which, 10 had 100% stenosis for whom intracranial stenosis dectection is not possible. In remaining 60 patients, intracranial stenosis was detected in 35. Among them, 5 had bilateral intracranial stenosis. The remaining 25 did not show intracranial stenosis.

Extracranial Stenosis		Intracranial Stenosis	
Percentage	Number of Patients	Yes	No
0 - 99%	60	35	25
100%	10	No	ot Applicable

Table 7. Split up of Extra and Intra cranial carotid stenosis

#### 10. Unilateral Stenosis and stroke:

Among the 60 patients, 41 (68%) had unilateral extracranial stenosis of which 19 (31%) showed unilateral intracranial stenosis, one (2%) showed bilateral intracranial stenosis, 21 (35%) did not show stenosis in the intracranial part of internal carotid artery.

#### 11. Bilateral Stenosis and stroke:

Among the 60 patients, 19 (27%) had bilateral extracranial stenosis. Of which, 5 (8%) had bilateral intracranial stenosis, 10 (19%) had unilatral intracranial stenosis of whom, 8 patients showed right sided stenosis and remaining 2 had left sided stenosis.

Patients with Bilateral Stenosis		
Extra Cranial Portion (n - 70)	Intra Cranial Portion (n - 60)	
19 (27%)	5 (8%)	

Table 8. Bilateral carotid disease

#### 12. Stroke subtype in bilateral Stenosis:

Among the 70 patients, 19 (27%) had bilateral extracranial carotid stenosis of which 6 (8%) had external watershed infarct, 5 (7%) had middle cerebral artery territorial infarcts, 4 (6%) had subcortical infarcts. 4 patients (6%) did not show infarct of whom, 2 presented with monoparesis and 2 had only Transient Ischemic Attack.

# **13.** Stroke subtype in unilateral extra cranial carotid stenosis without Intra cranial stenosis:

Among the 70 patients, 25 (27%) had unilateral extracranial carotid stenosis without intracranial internal carotid artery stenosis of which 11 patients (18%) showed territorial infarct involving middle cerebral artery, 9 (15%) had subcortical infarcts. 5 (8%) had watershed infarcts of whom, 3 (5%) had external watershed infarct and 2 showed Internal watershed infarct.

# **Discussion**

Stroke is the leading cause of mortality and long term disability in adults. Incidence and prevalence of stroke varies according to the racial and ethnic group studied. Various risk factors dyslipidemia, diabetes mellitus, hypertension are responsible for the development of stroke. Carotid artery atherosclerotic disease has been recognized as a major cause of stroke and is responsible for 20 to 50% of ischemic stroke. Several studies have demonstrated that certain subgroups of the general population, such as blacks, Hispanics, and Asians have significantly higher incidence rates of Carotid artery occlusive disease compared to whites. <sup>(9,10,12)</sup>

Among the 70 patients who were included in the study, 83% of cases were males and remaining 17% were females. This is in line with another study done by Chin Sang Chun et al, from South Korea who had also showed 87.3% of male predominance.

The mean age of males and females are 58 years and 62 years respectively with the age ranging from 35-86 years in males and 30-71 years in females. 74% of patients are in the age group of 50 to 70 years which is similar to that reported by Chin Sang Chun et al with mean age of 65.5 years and age range of 43-81 years. The autopsy study by Baker et al reported 66% of patients are in the age group of 50 to 70 years<sup>(50)</sup>

On analysing the risk factors in 70 patients, dyslipidemia has topped the list with 56 patients (80%), followed by smoking in 42 patients (60%), alcohol in 36 patients (51%), Diabetes Mellitus in 29 patients (41%), and finally systemic hypertension in 26 patients (37%). Many of them had more than one risk factors . Single risk factor was present in only 9 patients. Out of which , 2 had diabetes mellitus, 4 had systemic hypertension and 3 had dyslipidemia.

The study also showed that 44 patients had two risk factors. Among 44 patients 10 (15%) had Diabetes Mellitus and systemic hypertension, 34 (49%) had the habit of both smoking and alcohol consumption. 5 (7%) had all the five risk factors.

Our study results are comparable with other studies. Arenillas, et al <sup>(49)</sup> has reported intracranial internal carotid stenosis has been associated with dyslipidemia especially with increased total cholesterol and it also revealed that elevated low density lipoprotein also a risk factor for internal carotid stenosis.

The North Manhattan stroke study demonstrated that higher prevalence of Diabetes Mellitus in 67% and dyslipidemia in 62% of

patients with intracranial carotid stenosis when compared with extra cranial carotid stenosis in the study group of 714 patients.<sup>(51)</sup>

Impact of Diabetes Mellitus in the development of intracranial carotid stenosis also established in Wai Hong Chen et al who studied in chinese patients in the study group of 153, which showed 50% association.<sup>(13).</sup>

The varied clinical presentations are, (90%) 63 patients developed ischemic stroke, followed by transient ischemic attack in 6 patients (9%) and the least being ocular stroke which occured in 1 patient (1%).

On the basis of vascular territory involved, 45 patients (64%) had middle cerebral artery occlusion in which 12 showed multiple lesions in middle cerebral artery territory, which is followed by watershed infarct in 12 patients (17%) and transient ischemic attack in 6 patients (9%). Another 6 patients (9%) had anterior cerebral artery infarct and the least being ophthalmic artery occlusion that was seen in 1 patient (1%). This pattern of involvement comparable with study by Lee et al, lesion patterns and stroke mechanism in atherosclerotic middle cerebral artery disease and early diffusion-weighted imaging study among 63patients (62%) with middle cerebral

artery stenosis,32 patients showed fragmented infarct in the middle cerebral artery territory.<sup>(57)</sup>

In the overall 70 patients, 17 (24%) experienced transient ischemic attack out of which 11patients (15%) developed stroke and the remaining 6 (9%) did not develop stroke. In this study among 45 patients who had intra cranial stenosis, 12 experienced transient ischemic attack. 5 out of 15 patients without intracranial stenosis experienced transient ischemic attack. This shows that incidence of transient ischemic attack is higher in patients with intracranial stenosis stenosis compared to extracranial stenosis.

When categorised as sub types, the study revealed that the territorial infarct was the highest, accounting for 27 patients (39%), and subcortical infarct in 21 (30%), followed by external watershed infarcts in 8 patients (11%), internal watershed infarcts in 4 (6%), Normal imaging (transient ischemic attack) in 6 patients (9%), and finally combined cortical and subcortical involvement in 4 (6%).

Among the 70 patients, 19 (27%) had bilateral extracranial carotid stenosis of which 6 (8%) had external watershed infarct, 5 (7%) had territorial infarcts involving middle cerebral artery, 4 (6%) had subcortical infarcts. 4 patients (6%) did not show any infarct. Of

which, 2 patients presented with monoparesis and 2 patients presented with only transient ischemic attack.

25 patients (27%) had unilateral extracranial carotid stenosis without intracranial internal carotid artery stenosis. Of which 11 (18%) showed territorial infarct involving middle cerebral artery, 9 (15%) showed subcortical infarcts. 5 (8%) showed watershed infarcts of which 3 (5%) had external watershed infarct and 2 had internal watershed infarct.

In this study an attempt was made to analyse the concordance and discordance of carotid artery disease between extracranial and intracranial part of internal carotid artery. 19 patients (27%) had bilateral stenosis as compared to the study conducted in Korea which showed 33%. Less than 50% stenosis were found in 18 patients (26%), 50-99% stenosis were found in 21 patients (30%) of which 6 patients (9%) had left sided stenosis and 15 (21%) had right sided stenosis. 10 patients (14%) had complete occlusion. Only 3% had increased intima media thickness ratio of more than one, without stenosis in the extracranial internal carotid artery.

Out of total 70 patients with extracranial Internal carotid artery disease examined, 10 patients showed complete (100%) occlusion of extra cranial vessels, who cannot be further assessed for intra cranial stenosis. In the remaining 60 patients, 35 (58%) showed associated intracranial stenosis and in remaining 25 (42%), no intra cranial stenosis was detected.

In a similar but invasive study (CT angiogram) performed by Chin Sang Chun et al at South Korea, discordance was observed in 56.3% of patients with extracranial stenosis. Out of 121 patients studied, concordance in 58 patients (47.9%) also revealed intracranial stenosis.

Among the 60 patients, 41 (68%) had unilateral extracranial stenosis of which 19 (31%) showed unilateral intracranial stenosis, 1(2%) showed bilateral intracranial stenosis and had middle cerebral artery territorial stroke on the side of intracranial internal carotid stenosis . 21 patients (35%) did not show stenosis in the intracranial part of internal carotid artery. Remaining 19 patients (27%) had bilateral extracranial stenosis of which 5 (8%) had bilateral intracranial stenosis. In them, 8 patients showed right sided stenosis and remaining 2 had left sided stenosis.

Studies regarding combined intracranial & extracranial stenoocclusive disease is comparitively less. In a study on Taiwan chinese population by Lui et al, 42.2% of patients had intra cranial and extra cranial carotid artery disease. But Feldmann et al, reported that only 9% in chinese population.<sup>(9)</sup>

Solberg et al, studied Cerebral atherosclerosis in Negroes and Caucasians from New Orleans, Jamaica and Norway. They performed 2166 autopsies in blacks and whites which showed the increased occurrence of intracranial stenosisis in blacks 43% compared to 8.5% in whites.<sup>(46)</sup>

Risk of stroke occurrence increases with increasing degree of stenosis in carotid artery. It is estimated that the annual risk of stroke occurrence increases by less than 1% in patients with <80% stenosis and 4.8% in patients with >90% stenosis. Early intervention in patients with lesser degree of carotid artery stenosis will decrease the risk of future stroke.

Transcranial doppler and carotid doppler are the best noninvasive and widely available screening tool for carotid stenosis. But the disadvantages of trans cranial doppler is that it is operator dependent technique and it is hampered by the 10-15% rate of inadequate temporal windows especially in older individuals. trans cranial doppler can be used as an initial imaging modality to exclude intracranial internal carotid artery stenosis.

# **Conclusion**

- The common risk factors for carotid artery disease in our study are dyslipidemia, systemic hypertension, diabetes mellitus, smoking and alcohol consumption, in the order of occurrence.
- 2. Incidence of transient ischemic attack was high in patients with intracranial carotid artery disease indicating the need for intensive management of these patients to prevent morbidity and mortality
- The most common radiological presentation is the territorial infarct involving the middle cerebral artery territory followed by watershed infarcts.
- 4. Most of the patients with extracranial internal carotid artery disease also had co-existing intracranial internal carotid artery disease which in turn may further lead to stroke. This emphasizes the need to search for intracranial disease in patients with extra cranial carotid artery disease.
- 5. Transcranial doppler can be used as a noninvasive initial screening tool for detecting intracranial internal carotid artery stenosis before considering any invasive investigation.

# **Bibliography**

1. G. W. Petty, R. D. Brown Jr., J. P. Whisnant, J. D. Sicks, W. M. O'Fallon, and D. O.Wiebers, "Ischemic stroke subtypes: a population-based study of incidence and risk factors," Stroke, vol. 30, no. 12, pp. 2513–2516, 1999.

2.I.Martinic-Popovic, A.Lovrencic-Huzjan, and V.Demarin, "Assessment of subtle cognitive impairment in stroke-free patients with carotid disease," Acta Clinica Croatica, vol. 48, no. 3, pp. 231–240, 2009.

3. Petty GW, Brown RD Jr, Whisnant JP, Sicks JD, O'Fallon WM, Wiebers DO: Ischemic stroke subtypes: a population-based study of functional outcome, survival, and recurrence. Stroke 2000, 31(5):1062-1068.

4. Sacco RL, Kargman DE, Gu Q, Zamanillo MC: Race-ethnicity and determinants of intracranial atherosclerotic cerebral infarction. The Northern Manhattan Stroke Study. Stroke 1995, 26(1):14-20.

5. Sacco RL, Boden-Albala B, Gan R, Chen X, Kargman DE, Shea S, Paik MC, Hauser WA: Stroke incidence among white, black, and Hispanic residents of an urban community: the Northern Manhattan Stroke Study. Am J Epidemiol 1998, 147(3):259-268.

6.Stroke India fact sheat (updated 2012) public health foundation of India.

7. Abhay Mudey, Shrikant Ambekar, Ramchandra C. Goyal, Sushil Agarekar and Vasant V Wagh. Assessment of Quality of Life among Rural and Urban Elderly Population of Wardha District, Maharashtra, India. Ethno Med, 5(2): 89-93. 2011

8. Fisher CM, Gore I, Okabe N, White PD: Atherosclerosis of the carotid and vertebral arteries – extracranial and intracranial. J Neuropathol Exp Neurol 1965;24:455–476.

Feldmann E, Daneault N, Kwan E, Ho KJ, Pessin MS, Langenberg
P, Caplan LR: Chinese white differences in the distribution of occlusive cerebrovascular disease. Neurology 1990; 40:1541–1545.

10. Wityk RJ, Lehman D, Klag M, Coresh J, Ahn H, Litt B: Race and sex differences in the distribution of cerebral atherosclerosis. Stroke 1996; 27:1974–1980.

11. Yasaka M, Tamaguchi T, Shichiri M: Distribution of atherosclerosis and risk factors in atherothrombotic occlusion. Stroke 1993;24:206–211.

12. Wong KS, Huang YN, Gao S, Lam WWM, Chan YL, Kay R: Intracranial stenosis in Chinese patients with acute stroke. Neurology 1998;50:812–813.

13. Wai Hong Chen, David Sai Wah Ho : Prevalence of Extracranial Carotid and Vertebral Artery Disease in Chinese. Stroke 1998;29:631– 634.

14. R. L. Sacco, D. Kargman, Q. Gu, and M. C. Zamanillo, "Raceethnicity and determinants of intracranial atherosclerotic cerebral infarction: the Northern Manhattan Stroke Study," Stroke, vol. 26, no. 1, pp. 14–20, 1995. 15. Y. D. Kim, H. Y. Choi, H. J. Cho et al., "Increasing frequency and burden of cerebral artery atherosclerosis in Korean stroke patients," Yonsei Medical Journal, vol. 51, no. 3, pp. 318–325, 2010.

16. N. C. Suwanwela and A. Chutinetr, "Risk factors for atherosclerosis of cervicocerebral arteries: intracranial versus extracranial," Neuroepidemiology, vol. 22, no. 1, pp. 37–40,2003.

17. Chin –sang chung et al ,combined extracranial and intracranial atherosclerosis in korean patients arch neurology vol. 60, pp 1561 – 1564 .

18. J. B. Rubin and W. B. Borden, "Coronary heartdisease in young adults," Current Atherosclerosis Reports.

19. D.M.Milewicz and C. E. Seidman, "Genetics of cardiovascular disease," Circulation, vol. 102, no. 20, pp. IV103–111, 2000.

20. J. L. Goldstein, H. H. Hobbs, and M. S. Brown, "Familial hypercholesterolemia," in TheMetabolic &Molecular Bases of Inherited Disease, C. R. Scriver, A. L. Beaudet, W. S. Sly, and D. Valle, Eds., vol. 2, pp. 2863–22913, McGraw-Hill, New York, NY, USA, 8th edition, 2001.

21. M. Bourbon, M. A. Duarte, A. C. Alves, A. M. Medeiros, L. Marques, and A. K. Soutar, "Genetic diagnosis of familial hypercholesterolaemia: the importance of functional analysis of potential splice-site mutations," Journal ofMedical Genetics, vol. 46, no. 5, pp. 352–357, 2009.

22. M. Abifadel, M.Varret, J. P. Rab'es et al., "Mutations in PCSK9 cause autosomal dominant hypercholesterolemia," Nature Genetics, vol. 34, no. 2, pp. 154–156, 2003.

23. M. Bodzioch, E. Ors' o, J. Klucken et al., "The gene encoding ATP-binding cassette transporter I is mutated in Tangier disease," Nature Genetics, vol. 22, no. 4, pp. 347–351, 1999.

24. A. Brooks-Wilson, M. Marcil, S. M. Clee et al., "Mutations in ABC1 in Tangier disease and familial high-density lipoprotein deficiency," Nature Genetics, vol. 22, no. 4, pp. 336–345, 1999.

25. S. Rust, M. Rosier, H. Funke et al., "Tangier disease is caused by mutations in the gene encoding ATP-binding cassette transporter 1," Nature Genetics, vol. 22, no. 4, pp. 352–355, 1999.

26. S. Soumian, C. Albrecht, A. H. Davies, and R. G. J. Gibbs, "ABCA1 and atherosclerosis," Vascular Medicine, vol. 10, no. 2, pp. 109–119, 2005.

27. M. H. Lee, K. Lu, S. Hazard et al., "Identification of a gene, ABCG5, important in the regulation of dietary cholesterol absorption," Nature Genetics, vol. 27, no. 1, pp. 79–83, 2001.

28. J. Rios, E. Stein, J. Shendure, H. H. Hobbs, and J. C. Cohen, "Identification by whole-genome resequencing of gene defect responsible for severe hypercholesterolemia," Human Molecular Genetics, vol. 19, no. 22, pp. 4313–4318, 2010. 29. Y. Chen, J. Rollins, B. Paigen, and X. Wang, "Genetic and Genomic Insights into the Molecular Basis of Atherosclerosis," Cell Metabolism, vol. 6, no. 3, pp. 164–179, 2007.

30. G. Utermann, N. Pruin, and A. Steinmetz, "Polymorphism of apolipoprotein E. III. Effect of a single polymorphic gene locus on plasma lipid levels in man," Clinical Genetics, vol. 15, no. 1, pp. 63–72, 1979.

31. J. Davignon, R. E. Gregg, and C. F. Sing, "Apolipoprotein E polymorphism and atherosclerosis," Arteriosclerosis, vol. 8, no. 1, pp. 1–21, 1988.

32. G. J. McKay, G. Silvestri, U. Chakravarthy et al., "Variations in apolipoprotein e frequency with age in a pooled analysis of a large group of older people," American Journal of Epidemiology, vol. 173, no. 12, pp. 1357–1364, 2011.

33.J.Versmissen, D. M. Oosterveer, M. Hoekstra et al., "Apolipoprotein isoformE4 does not increase coronary heart disease risk in carriers of low-density lipoprotein receptormutations," Circulation, vol. 4, no. 6, pp. 655–660, 2011.

34. J. E. Eichner, S. T. Dunn, G. Perveen, D. M. Thompson, K. E.Stewart, and B. C. Stroehla, "Apolipoprotein E polymorphism and cardiovascular disease: a HuGE review," American Journal of Epidemiology, vol. 155, no. 6, pp. 487–495, 2002.

35. R.W.Mahley, "Apolipoprotein E: cholesterol transport protein with expanding role in cell biology," Science, vol. 240, no. 4852, pp. 622–630, 1988.

36. T. J. Guzik, N. E. J. West, E. Black et al., "Functional effect of the C242T polymorphism in the NAD(P)H oxidase p22phox gene on vascular superoxide production in atherosclerosis," Circulation, vol. 102, no. 15, pp. 1744–1747, 2000.

37. M. U. Moreno, G. San Jos'e, J. Orbe et al., "Preliminary characterization of the promoter of the human p22phox gene: identification of a new polymorphism associated with hypertension," FEBS Letters, vol. 542, no. 1–3, pp. 27–31, 2003.

38. L. A. Calo, E. Pagnin, M. Sartori et al., "P-199: lack of C242T polymorphism of p22phox in Bartter's and Gitelman's syndromes. Implications for redox state and vascular tone regulation," American Journal of Hypertension, vol. 15, article 100A, 2000.

39. M. Fan, O. T. Raitakari, M. K"ah" onen et al., "The association between cigarette smoking and carotid intima-media thickness is influenced by the -930A/GCYBA gene polymorphism: the Cardiovascular Risk in Young Finns Study," American Journal of Hypertension, vol. 22, no. 3, pp. 281–287, 2009.

40. P. Niemiec, I. Zak, and K. Wita, "The 242T variant of the CYBA gene polymorphism increases the risk of coronary artery disease associated with cigarette smoking and hypercholesterolemia," Coronary Artery Disease, vol. 18, no. 5, pp. 339–346, 2007.

41. R. Yang, L. Li, S. B. Seidelmann et al., "A genome-wide linkage scan identifies multiple quantitative trait loci for HDLcholesterol levels in families with premature CAD and MI," Journal of Lipid Research, vol. 51, no. 6, pp. 1442–1451, 2010.

42. M. Mehrabian and H. Allayee, "5-Lipoxygenase and atherosclerosis," Current Opinion in Lipidology, vol. 14, no. 5, pp. 447–457, 2003.

43. Baker AB, Flora GC, Resch JA, et al. The geographic pathology of atherosclerosis: a review of the literature with some personal observations on cerebral atherosclerosis. J Chron Dis 1967;20:685-706.

44. Bae HJ, Lee J, Park JM, et al. Risk factors of intracranial cerebral atherosclerosis among asymptomatics. Cerebrovasc Dis 2007; 24: 355-60.

45. Wong KS, Ng PW, Tang A, Liu R, Yeung V, Tomlinson B. Prevalence of asymptomatic intracranial atherosclerosis in high risk patients. Neurology 2007; 68: 2035- 8.

46. Solberg LA, McGarry PA. Cerebral atherosclerosis in Negroes and Caucasians. Atherosclerosis 1972; 16(2): 141-54.

47. Uehara T, Tabuchi M, Hayashi T, Kurogane H, Yamadori A. Asymptomatic occlusive lesions of carotid and intracranial arteries in Japanese patients with ischemic heart disease. Stroke 1996; 27: 293-7.

48. Wong KS, Ng PW, Tang A, Liu R, Yeung V, Tomlinson B. Prevalence of asymptomatic intracranial atherosclerosis in highrisk patients. Neurology 2007; 68: 2035- 8.

49. Arenillas JF, Molina CA, Chacon P, et al. High lipoprotein (a), diabetes, and the extent of symptomatic intracranial atherosclerosis. Neurology 2004; 63: 27-32.

50. Baker AB, Flora GC, Resch JA, et al. The geographic pathology of atherosclerosis: a review of the literature with some personal observations on cerebral atherosclerosis. J Chron Dis 1967; 20: 685-706.

51. Rincon F, Sacco RL, Kranwinkel G, et al. Incidence and risk factors of intracranial atherosclerotic Stroke: The Northern Manhattan Stroke Study. Cerebrovascular Dis 2009; 28: 65-71.

52. Suri MK, Johnston SC. Epidemiology of intracranial stenosis. J Neuroimaging 2009; 19: 11S-6S.

53. Famakin BM, Chimowitz MI, Lynn MJ, Stern BJ, George MG. WASID Trial Investigators. Causes and severity of ischemic stroke in patients with symptomatic intracranial arterial stenosis. Stroke 2009; 40(6): 1999-2003.

54. Caplan LR, Hennerici M. Impaired clearance of emboli (washout) is an important link between hypoperfusion, embolism, and ischemic stroke. Arch Neurol 1998; 55(11): 1475-82.

55. Derdeyn CP, Powers WJ, Grubb RL Jr. Hemodynamic effects of middle cerebral artery stenosis and occlusion. AJNR Am J Neuroradiol 1998; 19: 1463-9.

56. Amin-Hanjani S, Du X, Zhao M, Walsh K, Malisch TW, Charbel FT. Use of quantitative magnetic resonance angiography to stratify stroke risk in symptomatic vertebrobasilar disease. Stroke 2005; 36: 1140-45.

57. Lee D, Kim J, Kwon S, Yoo S, Kang D. Lesion patterns and stroke mechanism in atherosclerotic middle cerebral artery disease: Early diffusion-weighted imaging study. Stroke 2005; 36: 2583-8.

58. Ogasawara K, Ogawa A, Yoshimoto T. Cerebrovascular reactivity to acetazolamide and outcome in patients with symptomatic internal carotid or middle cerebral artery occlusion: A xenon-133 single-photon emission computed tomography study. Stroke 2002; 33: 1857-62.

59. Wong KS, Gao S, Chan YL, et al. Mechanisms of acute cerebral infarctions in patients with middle cerebral artery stenosis: a diffusion-weighted imaging and microemboli monitoring study. Ann Neurol 2002; 52(1): 74-81.

60. Schreiber S, Serdaroglu M, Schreiber F, Skalej M, Heinze HJ, Goertler M. Simultaneous occurrence and interaction of hypoperfusion and embolism in a patient with severe middle cerebral artery stenosis. Stroke 2009; 40(7): e478-80.

61. K. S. Wong, S. Gao, Y. L. Chan et al., "Mechanisms of acute cerebral infarctions in patients with middle cerebral artery stenosis: a diffusion-weighted imaging and microemboli monitoring study," Annals of Neurology, vol. 52, no. 1, pp. 74–81, 2002.

62. A. E. Baird, K. O. L<sup>\*</sup>ovblad, G. Schlaug, R. R. Edelman, and S. Warach, "Multiple acute stroke syndrome: marker of embolic disease?" Neurology, vol. 54, no. 3, pp. 674–678, 2000.

63. J. Bogousslavsky and F. Regli, "Borderzone infarctions distal to internal carotid artery occlusion: prognostic implications," Annals of Neurology, vol. 20, no. 3, pp. 346–350, 1986.

64. M. del Sette, M. Eliasziw, J. Y. Streifler, V. C. Hachinski, A. J. Fox, and H. J. Barnett, "Internal borderzone infarction: a marker for severe stenosis in patients with symptomatic internal carotid artery disease," Stroke, vol. 31, no. 3, pp. 631–636, 2000.

65. L. R. Caplan, "Intracranial branch atheromatous disease: a neglected, understudied, and underused concept," Neurology, vol. 39, no. 9, pp. 1246–1250, 1989.

66. H. P. Adams, H. C. Damasio, S. F. Putman, and A. R. Damasio, "Middle cerebral artery occlusion as a cause of isolated subcortical infarction," Stroke, vol. 14, no. 6, pp. 948–952, 1983.

67. C. M. Fisher, "Capsular infarcts. the underlying vascular lesions," Archives of Neurology, vol. 36, no. 2, pp. 65–73, 1979.

68. D. K. Lee, J. S. Kim, S. U. Kwon, S.-H. Yoo, and D.-W. Kang, "Lesion patterns and stroke mechanism in atherosclerotic middle cerebral artery disease: early diffusion-weighted imaging study," Stroke, vol. 36, no. 12, pp. 2583–2588, 2005.

69. L. C. Turtzo, R. F. Gottesman, and R. H. Llinas, "Diffusionweighted imaging showing "Pearls" predicts large-vessel disease as stroke etiology," Cerebrovascular Diseases, vol. 28, no. 1, pp. 49–54, 2009.

70. H. Yamauchi, R. Nish, T. Higashi, S. Kagawa, and H. Fukuyama, "Hemodynamic compromise as a cause of internal border-zone infarction and cortical neuronal damage in atherosclerotic middle cerebral artery disease," Stroke, vol. 40, no. 12, pp. 3730–3735, 2009. 71. C. P. Derdeyn, W. J. Powers, and R. L. Grubb Jr., "Hemodynamic effects of middle cerebral artery stenosis and occlusion," American Journal of Neuroradiology, vol. 19, no. 8, pp. 1463–1469, 1998.

72. D. W. Kang, J. A. Chalela, M. A. Ezzeddine, and S. Warach, "Association of ischemic lesion patterns on early diffusionweighted imaging with TOAST stroke subtypes," Archives of Neurology, vol. 60, no. 12, pp. 1730–1734, 2003.

73. J. Bogousslavsky, "Double infarction in one cerebral hemisphere," Annals of Neurology, vol. 30, no. 1, pp. 12–18, 1991.

74. S. U. Kwon, Y. J. Cho, J. S. Koo et al., "Cilostazol prevents the progression of the symptomatic intracranial arterial stenosis: the multicenter double-blind placebo-controlled trial of cilostazol symptomatic intracranial arterial stenosis," Stroke, vol. 36, no. 4, pp. 782–786, 2005.

75. S. U. Kwon, D. W. Kang, J. M. Park et al., "Trial of efficacy and safety of cilostazol on the progression of symptomatic intracranial stenosis comparing clopidogrel: trial of cilostazol in symptomatic intracranial stenosis-2 (TOSS-2)," Cerebrovascular Diseases, vol. 27, supplement 6, pp. 10–11, 2009.

76. M. I. Chimowitz, M. J. Lynn, H. Howlett-Smith et al., "Comparison of warfarin and aspirin for symptomatic intracranial arterial stenosis," The New England Journal of Medicine, vol. 352, no. 13, pp. 1305–1316, 2005. 77. S. E. Kasner, M. I. Chimowitz, M. J. Lynn et al., "Predictors of ischemic stroke in the territory of a symptomatic intracranial arterial stenosis," Circulation, vol. 113, no. 4, pp. 555–563, 2006.

78. M. Mazighi, R. Tanasescu, X. Ducrocq et al., "Prospective study of symptomatic atherothrombotic intracranial stenoses: the GESICA study," Neurology, vol. 66, no. 8, pp. 1187–1191, 2006.

79. D. S. Liebeskind, G. A. Cotsonis, J. L. Saver et al., "Collateral dramatically alter stroke risk in intracranial atherosclerosis," Annals of Neurology, vol. 69, no. 6, pp. 963–974, 2011.

80. P. T. Akins, T. K. Pilgram, D. T. Cross III, and C. J. Moran, "Natural history of stenosis from intracranial atherosclerosis by serial angiography," Stroke, vol. 29, no. 2, pp. 433–438, 1998.

81. Bash S, Villablanca JP, Jahan R, et al. Intracranial vascular stenosis and occlusive disease: evaluation with CT angiography, MR angiography, and digital subtraction angiography. AJNR Am J Neuroradiol 2005; 26(5): 1012-21.

82. Cloft HJ, Joseph GJ, Dion JE. Risk of cerebral angiography in patients with subarachnoid hemorrhage, cerebral aneurysm, and arteriovenous malformation: a meta-analysis. Stroke 1999; 30(2): 317-20.

83. Martinelli O, Benedetti-Valentini F. Trancranial Doppler: value in clinical practice. Int Angiol 2009; 28(4): 249-53.

84. Tsivgoulis G, Alexandrov AV, Sloan MA. Advances in transcranial Doppler ultrasonography. Curr Neurol Neurosci Rep 2009; 9(1): 46-54.

85. Feldmann E, Wilterdink JL, Kosinski A, et al. The Stroke Outcomes and Neuroimaging of Intracranial Atherosclerosis (SONIA) trial. Neurology 2007; 68(24): 2099-106.

86. Kelley RE, Namon RA, Mantelle LL, Chang JY. Sensitivity and specificity of transcranial Doppler ultrasonography in the detection of high-grade carotid stenosis. Neurology 1993; 43(6): 1187-91.

87. Wong KS, Gao S, Chan YL, et al. Mechanisms of acute cerebral infarctions in patients with middle cerebral artery stenosis: a diffusion-weighted imaging and microemboli monitoring study. Ann Neurol 2002; 52(1): 74-81.

88. Wong KS, Li H, Lam WW, Chan YL, Kay R. Progression of middle cerebral artery occlusive disease and its relationship with further vascular events after stroke. Stroke 2002; 33(2): 532-6.

89. Forteza AM, Koch S, Romano JG, Babikian VL. Detection of microembolus with transcranial doppler. Rev Neurol 2000; 31(11): 1046-53.

90. Russell D, Madden KP, Clark WM, Sandset PM, Zivin JA. Detection of arterial emboli using Doppler ultrasound in rabbits. Stroke 1991; 22(2): 253-8.

91. Diehl RR, Samii C, Diehl A. Dynamics and embolic activity of symptomatic intra-cranial cerebral artery stenoses. Acta Neurol Scand 2002; 106(3): 173-81.

92. Dittrich R, Ritter MA, Kaps M, et al. The use of embolic signal detection in multicenter trials to evaluate antiplatelet efficacy: signal

analysis and quality control mechanisms in the CARESS (Clopidogrel and Aspirin for Reduction of Emboli in Symptomatic carotid Stenosis) trial. Stroke 2006; 37(4): 1065-9.

93. Markus HS, Ackerstaff R, Babikian V, et al. Intercenter agreement in reading Doppler embolic signals. A multicenter international study. Stroke 1997; 28(7): 1307-10.

94. Segura T, Serena J, Castellanos M, Teruel J, Vilar C, Dávalos A. Embolism in acute middle cerebral artery stenosis. Neurology 2001; 56(4): 497-501.

95. Gao S, Wong KS, Hansberg T, Lam WW, Droste DW, Ringelstein EB. Microembolic signal predicts recurrent cerebral ischemic events in acute stroke patients with middle cerebral artery stenosis. Stroke 2004; 35(12): 2832-6.

96. Gao S, Lam WW, Chan YL, Liu JY, Wong KS. Optimal values of flow velocity on transcranial doppler in grading middle cerebral artery stenosis in comparison with magnetic resonance angiography. J Neuroimaging 2002; 12: 213-218.

97. Russell GB, Graybeal JM. Detection of venous air embolism: comparison of oxygenation and ventilation monitoring methods in dogs. J Neurosurg Anesthesiol 1992; 4(1): 36-40.

98. Markus HS, Droste DW, Brown MM. Detection of asymptomatic cerebral embolic signals with Doppler ultrasound. Lancet 1994; 343(8904): 1011-2.

99. Georgiadis D, Wenzel A, Lehmann D, et al. Influence of oxygen ventilation on Doppler microemboli signals in patients with artificial heart valves. Stroke 1997; 28(11): 2189-94.

100. Droste DW, Lakemeier S, Wichter T, et al. Optimizing the technique of contrast transcranial Doppler ultrasound in the detection of right-to-left shunts. Stroke 2002;33(9):2211-6

101. Bash S, Villablanca JP, Jahan R, et al. Intracranial vascular stenosis and occlusive disease: evaluation with CT angiography, MR angiography, and digital subtraction angiography. AJNR Am J Neuroradiol 2005; 26(5): 1012-21.

102. Amin-Hanjani S, Du X, Zhao M, Walsh K, Malisch TW, Charbel FT. Use of quantitative magnetic resonance angiography to stratify stroke risk in symptomatic vertebrobasilar disease. Stroke 2005; 36(6): 1140-5.

103. Zhao M, Amin-Hanjani S, Ruland S, Curcio AP, Ostergren L, Charbel FT. Regional cerebral blood flow using quantitative MR angiography. AJNR Am J Neuroradiol 2007; 28(8): 1470-3.

104. Aaslid R, Markwalder TM, Nornes H. Noninvasive transcranial Doppler ultrasound recording of flow velocity in basal cerebral arteries. J Neurosurg 1982; 57:769–74.

105. Padayachee TS, Kirkham FJ, Lewis RR, Gillard J, Hutchinson MC, Gosling RG. Transcranial measurement of blood velocities in the basal cerebral arteries using pulsed Doppler ultrasound: a method of assessing the Circle of Willis. Ultrasound Med Biol 1986;12:5–14.

106. Sloan MA, Alexandrov AV, Tegeler CH, et al. Assessment: transcranial Doppler ultrasonography: report of the Therapeutics and Technology Assessment Subcommittee of the American Academy of Neurology. Neurology 2004;62:1468–81.

# Comparison of extracranial with intra cranial carotid artery disease in ischemic stroke

Name	:	IP no	:
Age/sex	:	MIN no	:
DOA	:	DOD	:
Phone no	:	Address	:
Occupation	:		

#### **Complaint :**

#### **Present history**:

- a) Time of onset of stroke :
- b) What were his preceding symptoms ?
- c) How did the associated symptoms appear in chronology ?
  - i st symptom
  - ii nd symptom
  - iii rd symptom
  - ivth symptom
  - v th sympom
  - others
- d) Sensorium at onset LOC/FULLY CONSCIOUS/DROWSY

E ) Was speech disturbance noted at the time of stroke ?

When ?

What type- Expressive / Sensory

Global

Dysarthria

Mutism

#### **F)PAST HISTORY**

H/O TIA No. Of episodes of TIA:

G) RISK FACTORS. SINCE WHEN ON TREATMENT HTN DM CARDIAC DISEASE Oral Pills CLAUDICATION DRUG ABUSE /OTHERS H) TYPE NUMBER DURATION CIGARETTES ALCOHOL TOBACCO I) DIET

#### VEG/NONVEG/EGG+VEG

J) What is the nature of work? Sedentary/moderate/heavy exertion

k) What are the associated diseases and systems involved?

CVS	SEIZURES
P/A	MOOD DISORDER
R/S	MIGRAINE/OTHER HEADACHES
PERIPHERAL VASCUI	LAR DISEASE:

#### L) TREATMENT/DRUG HISTORY:

What drugs? Is he regular?

Any side effects?

#### **CLINICAL EXAMINATION**

1) Markers of atherosclerosis: Skin xanthomas /arcus/ xanthomata

2) Carotid bruit-

PULSE

Right Left

Carotids Brachial Radial Dorsalis pedis

B.P	SUPINE	mmHg
	STANDING	mmHg

- 3) Waist/hip ratio
- 4) Ocular fundus- HTN/DM RETINOPATHY
- 5) Consciousness- NORMAL/ DROWSY/STUPOR/COMA
- 6) Lobar functions
  - Frontal :Attention<br/>Apathy<br/>Story recall<br/>JudgementParietal :Cortical sensation<br/>Apraxia/Finger body gnosis/Neglect

Occipital: Vision

Temporal : Memory: verbal/ Visual **7)Cranial nerves:** 

8) Motor system									
		RT	LT						
BULK UI	4								
LI									
TONE UI									
LI	_								
POWER U	L PROXIMAL								
DI	STAL								
LI	L PROXIMAL								
DI	STAL								
SUPERFICIA	AL REFLEXES								
Pla	antar								
Co	orneal								
Al	odominal								

DTR	BJ	TJ	SJ	KJ	AJ	
R						
L						

GAIT:

- 9) Sensory
- 10) Cerebellar Signs
- 11) EP Signs
- 12) Bladder /Bowel Symptoms

13) Signs of meningeal irritation: Neck Rigidity/Kernig's sign

14) Other systems

CARDIO VASCULAR SYSTEM:

**RESPIRATORY SYSTEM:** 

ABDOMEN:

#### 15)CLINICAL DIAGNOSIS:

### **INVESTIGATIONS**

#### Complete haemogram:

TC :	Cells/c mm	Urea :	mg/dl	URINE R/E
DC : P	%L %E %	Creatinine :	mg/dl	
HB :	gms%	SODIUM:	Meq/L	HIV:
PCV :	%	potassium:	meq/l	
Platelet:	lakhs/ mm <sup>3</sup>	cholesterol:	mg/dl	VDRL:
ESR :	mm/hr	HDL:	mg/dl	
SUGAR :	mgs/dl	TGL:	mg/dl	OTHERS

Cardiac evaluation:

ECG C X R PA VIEW Echocardiography: Ejection fraction: Wall motion abnormality: Clot:

Other investigations:

## **CAROTID DOPPLER STUDY**

The intima medial thickness in common carotid artery and internal carotid artery RT- mm, LT- mm

ARTERY	RT PSV	RTEDV	LT PSV	LT EDV	PLAQUE
CCA					
(PROXIMAL)					
CCA(DISTA)					
ICA					
ECA					
CAROTID					
INDEX					

PLAQUE Location: Ulceration: Yes/No Calcification: Yes/No Measures: mm % Stenosis:

#### **IMPRESSION**:

PARAMETERS	RT CS	LT CS	RT OA	LT OA
PEAK				
MEAN				
DIAS				
PI				
RI				
HR				

#### TRANS CRANIAL DOPPLER

#### **IMPRESSION:**

CT ANGIOGRAM:

### **CT BRAIN**

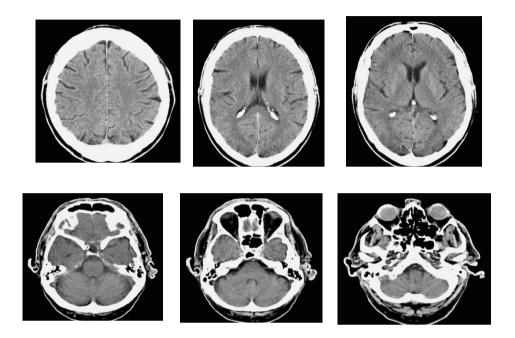

FINDINGS:

#### MRI BRAIN

<b>T1</b>	T2	T2 FLAIR	DIFFUSION

#### MRA :

**IMPRESSION:** 

#### NIHSS SCALE

ITEM	NAME	RESPONSE	SCORE	
IA	LOC	Alert	0	
		Not alert, obtunded	2	
		Unresponsive	3	
IB	LOC	Answers both correctly	0	
	QUESTIONS	Answers one correctly	1	
	<b>C</b> ~~	Answers neither correctly	2	
IC	LOC	Performs both facts correctly	0	
10	COMMANDS	Performs one fact correctly	1	
		Performs neither facts correctly	2	
2	GAZE	Normal	0	
-		Partial gaze palsy	1	
		Total gaze palsy	2	
3	VISUAL FIELDS	No visual loss	0	
5	VISONETILLDS	Partial hemianopia	1	
		Complete hemianopia	2	
		Complete nennanopia	2	
4	FACIAL PALSY	Normal	0	
-		Minor paralysis	1	
		Partial paralysis	2	
		Complete paralysis	3	
5	MOTOR ARM	No drift	0	
5	A.LEFT	Drift before 10 sec	1	
	B.RIGHT	Fall before 10 sec	2	
	D.RIGITI	No effort against gravity	3	
		No drift movements	4	
6	MOTOR LEG	No drift	0	
0	A.LEFT	Drift before 5 sec	1	
	B.RIGHT	Fall before 5 sec	2	
	D.RIGITI	No effort against gravity	3	
		No movement	4	
7	ATAXIA	Absent	0	
1	ΑΙΑΛΙΑ	One limb	1	
		Two limbs	2	
8	SENSORY	Normal	0	
0	SENSORI	Mild loss	0	
		Severe	2	
9	LANGUAGE	Normal	0	
フ	LANGUAGE			
		Mild aphasia		
		Severe aphasia	23	
10		Mute or global aphasia		
10	DYSARTHRIA	Normal	0	
		Mild	1	
11		Severe	2	_
11	EXTINCTION /	Normal	0	
	INATTENTION	Mild	1	
		Severe	2	
	+	TOTAL	42	
		IUIAL	42	

						MAS	TEF	R CH	IART				
S.No	Age	Sex	Presentation	vascular territory	subtype	TIA	DM	SHT	Smoking	Alcohol	Dyslipidemia	Extracranial Carotid Stenosis	Intracranial Carotid Stenosis
1	65	Μ	R HP,GA	MCA	TI	Yes	Yes	Yes	Yes	Yes	Yes	E and F	Yes R
2	60	Μ	R HP,WA	MCA	TI	No	No	No	No	No	Yes	D	Yes L
3	55	Μ	R HP,GA	WS	EWS	No	No	No	Yes	Yes	Yes	В	Yes L
4	30	F	R HP	WS	IWS	No	No	No	No	No	No	D	No
5	36	Μ	L HP	MCA	TI	No	No	No	No	Yes	Yes	A	No
6	60	Μ	R HP	MCA	TI	No	No	Yes	Yes	Yes	Yes	D	No
7	55	Μ	L HP HS HA	MCA	TI	No	No	No	Yes	Yes	Yes	A	No
8	55	М	R HP GA	MCA	TI	No	No	No	Yes	Yes	Yes	Н	NA
9	52	М	L HP HS	MCA	SC	No	No	No	Yes	Yes	Yes	A	No
10	75	Μ	L HP	MCA	SC	No	Yes	Yes	Yes	Yes	Yes	С	Yes R
11	50	Μ	R HP	MCA	SC	No	Yes	No	Yes	Yes	Yes	B and C	Yes both
12	57	Μ	BA	MCA	TI	No	No	No	Yes	Yes	No	С	No
13	65	Μ	R HP GA	MCA	TI	Yes	Yes	No	No	No	Yes	A and B	Yes L
14	63	М	R HA	MCA	SC	No	Yes	No	No	No	Yes	F	Yes L
15	45	М	L BMP	NORMAL	NI	No	Yes	No	Yes	Yes	Yes	E and F	Yes R
16	60	Μ	R HP	WS	EWS	No	No	No	Yes	No	Yes	B and C	No
17	46	Μ	R HP VL	MCA	SC	No	Yes	No	Yes	Yes	Yes	В	No
18	56	Μ	R HA	MCA	SC	No	Yes	Yes	Yes	Yes	Yes	D	No
19	56	Μ	TIA	NORMAL	NI	Yes	Yes	No	No	No	No	E and F	Yes R
20	61	Μ	L HP HS HA	MCA	TI	No	No	No	Yes	No	No	В	No
21	68	F	R HP SEIZURE	WS	EWS	Yes	No	Yes	No	No	Yes	D and E	No
22	58	F	R HP	ACA	SC	No	No	Yes	No	No	No	A and D	No
23	45	Μ	L HP	MCA	TI	No	No	No	Yes	No	Yes	A	Yes R
24	86	Μ	R HP GA	MCA	TI	Yes	Yes	Yes	Yes	Yes	Yes	D	No
25	60	Μ	R HP	MCA	TI	No	No	No	Yes	Yes	Yes	Н	NA
26	65	Μ	TIA	NORMAL	NI	Yes	No	Yes	No	No	No	G	NA
27	52	Μ	L VL WA	WS	EWS	Yes	Yes	No	Yes	No	No	E and H	Yes Both
28	65	F	R HP HS	WS	IWS	No	Yes	Yes	No	No	Yes	В	Yes L
29	54	Μ	L BMP	ACA	SC	No	No	No	Yes	Yes	Yes	A	No
30	58	Μ	R HA	MCA	SC	No	No	Yes	Yes	Yes	Yes	D	No
31	70	F	R CMP	ACA	TI	No	Yes	Yes	No	No	Yes	1	Yes R
32	42	М	L HP	MCA	TI SC	Yes	Yes	No	Yes	Yes	Yes	G	NA
33	50	Μ	L HP	MCA	TI SC	No	Yes	No	No	No	Yes	G	NA
34	65	Μ	R HP	MCA	SC	No	No	Yes	No	No	Yes	E	Yes both
35	60	М	R HP	MCA	SC	No	No	Yes	No	No	Yes	E	Yes R
36	35	Μ	L VL	OA	TI	Yes	Yes	No	Yes	Yes	Yes	C and H	Yes R L-NA
37	55	F	R HP	MCA	SC	No	No	Yes	No	No	Yes	F	No
38	65	F	R HP,GA	MCA	TI	Yes	Yes	Yes	No	No	Yes	E and D	Yes both
39	60	Μ	R HP,WA	MCA	TI	No	Yes	No	No	No	Yes	D	Yes L
40	65	Μ	R HP,GA	WS	EWS	No	Yes	No	Yes	Yes	Yes	В	Yes L
41	65	F	R HP	WS	IWS	No	Yes	No	No	No	No	D	No
42	56	Μ	L HP	MCA	TI	No	Yes	No	No	Yes	Yes	Α	No
43	66	Μ	R HP	MCA	TI	No	No	Yes	Yes	Yes	Yes	D	No
44	66	Μ	L HP HS HA	MCA	TI	No	No	No	Yes	Yes	Yes	A	No

45	55	М	R HP GA	MCA	TI	No	Yes	No	Yes	Yes	Yes	н	NA
46	57	М	L HP HS	MCA	SC	No	No	No	Yes	Yes	Yes	A	No
47	76	Μ	L HP	MCA	SC	No	No	Yes	Yes	Yes	Yes	С	No
48	54	Μ	R HP	MCA	SC	No	No	No	Yes	Yes	Yes	B and C	Yes both
49	62	Μ	BA	MCA	TI	No	No	No	Yes	Yes	No	С	No
50	66	Μ	R HP GA	MCA	TI	Yes	No	No	No	No	Yes	A and B	Yes L
51	65	Μ	R HA	MCA	SC	No	No	No	No	No	Yes	F	Yes L
52	47	Μ	L BMP	NORMAL	NI	No	Yes	No	Yes	Yes	Yes	E and F	Yes R
53	62	Μ	R HP	WS	EWS	No	Yes	No	Yes	No	Yes	B and C	No
54	47	Μ	R HP VL	MCA	SC	No	No	No	Yes	Yes	Yes	В	Yes L
55	58	Μ	R HA	MCA	SC	No	Yes	Yes	Yes	Yes	Yes	D	Yes L
56	59	Μ	TIA	NORMAL	NI	Yes	No	No	No	No	No	E and F	Yes R
57	62	Μ	L HP HS HA	MCA	TI	No	No	No	Yes	No	No	В	No
58	67	F	R HP	WS	EWS	Yes	Yes	Yes	No	No	Yes	D and E	Yes R
59	58	F	R HP	ACA	SC	No	No	Yes	No	No	No	A and D	Yes R
60	48	Μ	L HP	MCA	TI	No	No	No	Yes	No	Yes	A	Yes R
61	84	Μ	R HP GA	MCA	TI	Yes	No	Yes	Yes	Yes	Yes	D	Yes L
62	61	Μ	R HP	MCA	TI	No	Yes	No	Yes	Yes	Yes	Н	NA
63	66	Μ	TIA	NORMAL	NI	Yes	Yes	Yes	No	No	No	G	NA
64	53	Μ	L VL WA	WS	EWS	Yes	No	No	Yes	No	No	E and H	Yes Both
65	66	F	R HP HS	WS	IWS	No	No	Yes	No	No	Yes	В	Yes L
66	55	М	L BMP	ACA	SC	No	Yes	No	Yes	Yes	Yes	A	Yes R
67	57	М	R HA	MCA	SC	No	No	Yes	Yes	Yes	Yes	D	Yes L
68	71	F	R CMP	ACA	TI	No	No	Yes	No	No	Yes	I	Yes R
69	44	Μ	L HP	MCA	TI SC	Yes	No	No	Yes	Yes	Yes	G	NA
70	55	Μ	R HP	MCA	TI SC	No	No	Yes	No	No	Yes	Н	NA

A- Right less than 50% stenosis B- Left less than 50% stenosis C- Right 50%-69% stenosis D- Left 50%-69% stenosis E- Right 70%-99% stenosis F- Left 70%-99% stenosis G-100% stenosis H- 100% stenosis I - IMT Ratio more than 1 R- Right L-Left HP-Hemi Paresis HS-Hemi Sensory Impairment VL-Visual Loss CMP-Crural Mono Paresis BMP\_Brachial monoparesis HA-Hemi Ataxia BA-Brocas Aphsis WA\_Wernickes aphasia TIA-Transient Isheamic Attack DM\_Diabetes Mellitus SHT-Systemic Hypertension GA-Global aphasia ACA-Anterior Cerebral Artery MCA-Middle Cerebral Artery OA -Ophthalmic Artery TI -Territorial Infarct WS-Water Shed Infarct IWS-Internal -Water Shed Infarct EWS-External -Water Shed Infarct SC -Sub Cortical Infarct NA-Not Applicable NI - Negative Imaging

# turnitin

# Your digital receipt

This receipt acknowledges that Turnitin received your paper. Below you will find the receipt information regarding your submission.

Paper ID	288574042
Paper title	dissertation
Assignment title	Medical
Author	Veni Alagamuthu 16101011 D.M. Neurology
E-mail	lakshaelango@gmail.com
Submission time	22-Mar-2013 02:00PM
Total words	7943

#### First 100 words of your submission

1 INTRODUCTION Stroke is defined as developing symptoms or and signs of global or focal, loss of cerebral function with symptoms lasting for more than 24 hours or leading to death with no apparent cause other than vascular origin.(1) Globally, the rate of occurrence of stroke is estimated as 400 - 800 per lakh of population. Around 57 lakh deaths occur due to stroke in a year. Approximately, 1.6 crore new acute strokes are reported yearly.(3) Worldwide, stroke mortality is high in Eastern Europe and Asia. In India, the rate of occurrence of stroke is estimated as 90 - 222 per lakh of population. Approximately, 14 – 16 lakhs new acute strokes are reported yearly. 12% of them occur in the age...

Copyright 2012 Turnitin. All rights reserved.

M A Turnitin account has been 🗙 🥑 Turnitin	×			ð	X
← → C 🔒 https://www.turnitin.com/s_	_class_portfolio.asp?r=39.17	29004110932&svr=3⟨=en_us&aid=80345	&cid=5807035	ß	Ξ
Veni Alagamuthu 16	\$101011 D.M. Neurology   Us	er Info   Messages   Student ▼   English ▼	What's New   ⑦ Help   Log	jout	^
Class Portfolio Peer Review My	/ Grades Discussion	Calendar			_
NOW VIEWING: HOME > TNMGRMU APRIL 2013 F	EXAMINATIONS				
wercome to your new class nomepage: information, submit your work, and access fe Hover on any item in the class homepage for	eedback for your papers.	ı can see all your assignments for your class, view	auditional assignment	×	
	CI	ass Homepage		Ì	
submissions can be made to the assignment. I	If resubmissions are allowed th	nit" button to the right of the assignment name. If t ne submit button will read "Resubmit" after you mal Dnce the assignment's post date has passed, you	e your first submission to the		
	Assignment Inbox: TNM	IGRMU APRIL 2013 EXAMINATIONS			
	Info Dates	Similarity			
Medical	Start 21-Nov-20 Due 31-Mar-20 Post 01-Apr-20	13 11:59PM 12% 🔜 Res	ubmit View 👤		

Start 27-Nov-2012 12:43PM

Due 31-Dec-2012 11:59PM Post 07-Jan-2013 12:00AM

()

🧔 Turnitin - Google Chr...

Dental

🐉 start

5 🙆 🙆

View 上

¥

🔇 🔣 6:11 PM