



THE UNIVERSITY *of* EDINBURGH

Edinburgh Research Explorer

Localized connectivity in obsessive-compulsive disorder: An investigation combining univariate and multivariate pattern analyses

Citation for published version:

Hu, X, Zhang, L, Bu, X, Li, H, Li, B, Tang, W, Lu, L, Hu, X, Tang, S, Gao, Y, Yang, Y, Roberts, N, Gong, Q & Huang, X 2019, 'Localized connectivity in obsessive-compulsive disorder: An investigation combining univariate and multivariate pattern analyses', *Frontiers in Behavioral Neuroscience*, vol. 13, 122.
<https://doi.org/10.3389/fnbeh.2019.00122>

Digital Object Identifier (DOI):

[10.3389/fnbeh.2019.00122](https://doi.org/10.3389/fnbeh.2019.00122)

Link:

[Link to publication record in Edinburgh Research Explorer](#)

Document Version:

Peer reviewed version

Published In:

Frontiers in Behavioral Neuroscience

General rights

Copyright for the publications made accessible via the Edinburgh Research Explorer is retained by the author(s) and / or other copyright owners and it is a condition of accessing these publications that users recognise and abide by the legal requirements associated with these rights.

Take down policy

The University of Edinburgh has made every reasonable effort to ensure that Edinburgh Research Explorer content complies with UK legislation. If you believe that the public display of this file breaches copyright please contact openaccess@ed.ac.uk providing details, and we will remove access to the work immediately and investigate your claim.



Localized connectivity in obsessive-compulsive disorder: An investigation combining univariate and multivariate pattern analyses

Xinyu Hu¹, Lianqing Zhang¹, Xuan Bu¹, Hailong Li¹, Bin Li¹, Wanjie Tang¹, Lu Lu¹, Xiaoxiao Hu¹, Shi Tang¹, Yingxue Gao¹, Yanchun Yang¹, Neil Roberts², Qiyong Gong^{1*}, Xiaoqi Huang^{1*}

¹Huaxi MR Research Center (HMRRC), West China Hospital, Sichuan University, China, ²Clinical Research Imaging Centre (CRIC), the Queen's Medical Research Institute (QMRI), University of Edinburgh, United Kingdom

Submitted to Journal:
Frontiers in Behavioral Neuroscience

Article type:
Original Research Article

Manuscript ID:
421486

Received on:
28 Aug 2018

Revised on:
06 May 2019

Frontiers website link:
www.frontiersin.org

Conflict of interest statement

The authors declare that the research was conducted in the absence of any commercial or financial relationships that could be construed as a potential conflict of interest

Author contribution statement

X.Q.H., Q.Y.G. and Y.C.Y., designed the study; X.Y.H., B.L. and W.J.T. acquired the data; X.Y.H., L.Q.Z., X.B. and H.L.L. analyzed the data; X.Y.H., N.R., X.Q.H. and Q.Y.G. wrote the article, which B.L., W.J.T., L.Q.Z., X.B., H.L.L., L.L., X.X.H., S.T., Y.X.G. and Y.C.Y. reviewed. All authors approved the final version for publication.

Keywords

Obsessive-Compulsive Disorder, resting-state functional magnetic resonance imaging, Localized connectivity, regional homogeneity, Univariate analysis, multivariate pattern analysis, Support vector machine

Abstract

Word count: 310

Recent advances in functional magnetic resonance imaging (fMRI) have facilitated the pathophysiology model of obsessive-compulsive disorder (OCD) that encompass a specific network of cortico-striato-thalamo-cortical regions. However, the alterations of localized connectivity in OCD remains to be fully characterized. In the current study, we aimed to apply both univariate analysis and multivariate pattern analysis (MVPA) approach to evaluate the abnormalities of localized connectivity in a relatively large sample of medication-free patients with OCD. A total of 88 OCD patients and 88 healthy control subjects (HCS) underwent resting-state fMRI scans in a 3.0 T scanner. Firstly, we adopted a voxel-wise approach known as Regional Homogeneity (ReHo) analysis, which measures the localized connectivity to characterize regional brain dysfunction. Subsequently, we utilized MVPA technique known as support vector machine (SVM) to examine whether ReHo could be further used to distinguish OCD patients from HCS at the individual level. Relative to HCS, OCD patients showed lower ReHo in bilateral cerebellum and higher ReHo in bilateral superior frontal gyri (SFG), right inferior parietal gyrus and precuneus ($P < 0.05$, family wise error correction). ReHo value in the left SFG positively correlated with Yale-Brown Obsessive Compulsive Scale total score ($r = 0.241$, $P = 0.024$) and obsessive subscale ($r = 0.224$, $P = 0.036$). The SVM classification regarding ReHo yielded an accuracy of 78.98% (sensitivity = 78.41%, specificity = 79.55%) with $P < 0.001$ after permutation testing. The most discriminative regions contributing to the SVM classification were mainly located in frontal, temporal, parietal regions as well as cerebellum while the right orbital frontal cortex was identified with the highest discriminative power. Our findings not only suggested the activation disequilibrium between the prefrontal cortex and the cerebellum appeared to be associated with the pathophysiology of OCD but also indicated the translational role of the localized connectivity as a potential discriminative pattern to detect OCD at the individual level.

Funding statement

This study was supported by the National Natural Science Foundation (Grant No. 81671669, 81621003, 81761128023 and 81820108018) and Programme for Changjiang Scholars and Innovative Research Team in University (PCSIRT, Grant No. IRT16R52) of China. Dr. Qiyong Gong would like to acknowledge his Visiting Adjunct Professor appointment in the Department of Psychiatry at the Yale School of Medicine, Yale University, USA.

Ethics statements

(Authors are required to state the ethical considerations of their study in the manuscript, including for cases where the study was exempt from ethical approval procedures)

Does the study presented in the manuscript involve human or animal subjects: Yes

Please provide the complete ethics statement for your manuscript. Note that the statement will be directly added to the manuscript file for peer-review, and should include the following information:

- Full name of the ethics committee that approved the study
- Consent procedure used for human participants or for animal owners
- Any additional considerations of the study in cases where vulnerable populations were involved, for example minors, persons with disabilities or endangered animal species

As per the Frontiers authors guidelines, you are required to use the following format for statements involving human subjects: This study was carried out in accordance with the recommendations of [name of guidelines], [name of committee]. The protocol was approved by the [name of committee]. All subjects gave written informed consent in accordance with the Declaration of Helsinki.

For statements involving animal subjects, please use:

This study was carried out in accordance with the recommendations of 'name of guidelines, name of committee'. The protocol was approved by the 'name of committee'.

If the study was exempt from one or more of the above requirements, please provide a statement with the reason for the exemption(s).

Ensure that your statement is phrased in a complete way, with clear and concise sentences.

The study was approved by the Research Ethics Committee of the West China Hospital, Sichuan University, and written informed consent was obtained from each participant.

In review

Title Page

Title:

Localized connectivity in obsessive-compulsive disorder: An investigation combining univariate and multivariate pattern analyses

Author names:

Xinyu Hu^a, Lianqing Zhang^a, Xuan Bu^a, Hailong Li^a, Bin Li^b, Wanjie Tang^b, Lu Lu^a, Xiaoxiao Hu^a, Shi Tang^a, Yingxue Gao^a, Yanchun Yang^b, Neil Roberts^c, Qiyong Gong^{a*} and Xiaoqi Huang^{a*}

Affiliations:

^aHuaxi MR Research Center (HMRRC), West China Hospital of Sichuan University, Chengdu, Sichuan Province, China

^bMental Health Center, West China Hospital of Sichuan University, Chengdu, Sichuan Province, China

^cClinical Research Imaging Centre (CRIC), the Queen's Medical Research Institute (QMRI), University of Edinburgh, United Kingdom.

*Corresponding authors:

Xiaoqi Huang or Qiyong Gong, Huaxi MR Research Center (HMRRC), Department of Radiology, West China Hospital of Sichuan University, No. 37 Guo Xue Xiang, Chengdu 610041, Sichuan Province, China. Tel: 86-28-85423255, Fax: 86-28-85423503. Email: julianahuang@163.com or qiyonggong@hmrrc.org.cn

Abstract

Recent developments in psychoradiological researches have highlighted the disrupted organization of large-scale functional brain networks in obsessive-compulsive disorder (OCD). However, whether abnormal activation of localized brain areas would affect network dysfunction remains to be fully characterized. We applied both univariate analysis and multivariate pattern analysis (MVPA) approach to investigate the abnormalities of regional homogeneity (ReHo), an index to measure the localized connectivity, in 88 medication-free patients with OCD and 88 healthy control subjects (HCS). Resting-state fMRI data of all the participants was acquired in a 3.0 T scanner. Firstly, we adopted a traditional univariate analysis to explore ReHo alterations between patient group and control group. Subsequently, we utilized support vector machine (SVM) to examine whether ReHo could be further used to differentiate patients with OCD from HCS at the individual level. Relative to HCS, OCD patients showed lower ReHo in bilateral cerebellum and higher ReHo in bilateral superior frontal gyri (SFG), right inferior parietal gyrus and precuneus ($P < 0.05$, family wise error correction). ReHo value in the left SFG positively correlated with Yale-Brown Obsessive Compulsive Scale total score ($r = 0.241$, $P = 0.024$) and obsessive subscale ($r = 0.224$, $P = 0.036$). The SVM classification regarding ReHo yielded an accuracy of 78.98% (sensitivity = 78.41%, specificity = 79.55%) with $P < 0.001$ after permutation testing. The most discriminative regions contributing to the SVM classification were mainly located in frontal, temporal, parietal regions as well as cerebellum while the right orbital frontal cortex was identified with the highest discriminative power. Our

findings not only suggested the localized activation disequilibrium between the prefrontal cortex and the cerebellum appeared to be associated with the pathophysiology of OCD but also indicated the translational role of the localized connectivity as a potential discriminative pattern to detect OCD at the individual level.

In review

Keywords:

Obsessive-compulsive disorder

Resting-state functional magnetic resonance imaging

Psychoradiology

Localized connectivity

Regional homogeneity

Univariate analysis

Multivariate pattern analysis

Support vector machine

In review

1. Introduction

Obsessive-compulsive disorder (OCD) is among the most debilitating mental illnesses that influences nearly 2.3% of the general population. (Abramowitz et al., 2009). In spite of the high morbidity as well as high levels of social burden (Ruscio et al., 2010), the pathological mechanisms of OCD still remain elusive. The investigation of the neurobiological substrates of OCD is a fundamental point to shed light upon the underlying mechanisms, which may be of great value in gaining insights about improving the specificity of diagnosis and efficacy of treatment for OCD.

Over the past decade, advanced MRI techniques have dramatically facilitated the comprehension of the neural correlates in OCD (Nakao et al., 2014). [Previous review of voxel-based morphometry studies reported gray matter alterations of both “affective” and “executive” circuits in OCD patients \(Piras et al, 2015\). Meta-analysis of diffusion MRI literature consistently showed microstructural alterations of the fronto-basal pathways and intra-hemispheric bundles in OCD \(Piras et al, 2013\). Meanwhile, aberrant structural connectivity of left superior longitudinal fasciculus and the body of corpus callosum has been identified in patients with OCD, which was associated with executive control function \(Spalletta et al, 2013\). For functional MRI researches in OCD, patients show abnormal activation in several brain regions, which are essential for some domains of neuropsychological function such as decision making \(ventromedial orbitofrontal cortex \(OFC\)\) \(Norman et al., 2018\), error monitoring \(amygdala, presupplementary motor area \(preSMA\) and subgenual](#)

anterior cingulate cortex) (Grutzmann et al., 2016), response inhibition (inferior parietal gyrus (IPG), inferior frontal gyrus and preSMA) (de Wit et al., 2012), reward-based learning (hippocampus, putamen and amygdala) (Marsh et al., 2015), fear conditioning (caudate and hippocampus) and extinction recall (cerebellum, posterior cingulate cortex, and putamen) (Milad et al., 2013), cognitive flexibility (caudate and ventrolateral prefrontal cortex (PFC)) as well as goal-directed planning (putamen and dorsolateral PFC) (Vaghi et al., 2017). Results obtained from these functional neuroimaging researches appear to be highly inconsistent, which might be attributed to clinical heterogeneity (e.g. symptom severity, onset age, illness duration, medication exposure and comorbidity profiles) of OCD participants. More importantly, findings from task-based neuroimaging studies varied remarkably as different paradigms or analytic methods were adopted.

Resting-state functional magnetic resonance imaging (RS-fMRI) is a popular psychoradiological approach to assess the brain function at rest without performing a task (Lui et al., 2016). Two derived RS-fMRI parameters including the amplitude low-frequency fluctuation (ALFF) and functional connectivity (FC) are widely adopted to explore the cerebral dysfunction in mental disorders. ALFF reflects the intensity of spontaneous neural activity while the FC reflects the level of integration of local activity across brain regions (Biswal et al., 1995; Gusnard and Raichle, 2001). Besides applying these two methods to explore the regional and network-level neural function of the brain, we can alternatively characterize the local synchronization of spontaneous blood oxygen level dependent (BOLD) signal fluctuation among

neighboring voxels within a given cluster, using an index named as regional homogeneity (ReHo) (Zang et al., 2004). Given the hypothesis that similar temporal patterns are shared by spatially neighboring voxels, the Kendall's coefficient of concordance (KCC) between the time series of a single voxel and those of its neighbors was calculated in the ReHo analysis using a voxel-wise manner. Considering the computational basis of this parameter, ReHo could be best described as a index of 'localized connectivity', which gives the researchers a chance to discover the disruptions of localized activation in disease states without a priori constraints and makes it possible to investigate the previously unconsidered regional alterations (Iwabuchi et al., 2015).

Previous RS-fMRI studies using conventional mass-univariate analytical techniques for investigating the alterations of ReHo in OCD have suggested that there may be anomalies of localized connectivity in cortico-striato-limbic regions (Chen et al., 2016; Niu et al., 2017; Ping et al., 2013; Yang et al., 2010; Yang et al., 2015). One important limitation of these studies is the small sample sizes, which reduce sensitivity and presumably result in the lack of reliability of findings. Additionally, all these published mass-univariate researches investigating ReHo alterations between OCD participants and healthy control subjects (HCS) aim to test whether there are any effects in one or more brain regions, rather than to test whether the effects are large enough to have the translational importance for clinical utility.

Recently, the researchers have developed a growing interest in applying multivariate pattern analysis (MVPA) to develop brain signatures for clinical

diagnoses in relevant mental disorders (Woo et al., 2017). Relative to traditional univariate analysis, the MVPA bears two strengths. First, MVPA takes the inter-correlation between voxels into consideration and thus might be more sensitive in detecting subtle and spatially distributed alterations. Second, MVPA allows statistical inferences at single subject level and thus could be used to make diagnostic decisions of individual patients (Vieira et al., 2017). Meanwhile, MVPA methods have been successfully used to differentiate OCD participants from control subjects based on diffusion MRI (Li et al., 2014), structural MRI (Hu et al., 2016) as well as task-based fMRI (Weygandt et al., 2012). However, no MVPA studies have investigated the utility of ReHo maps for distinguishing OCD subjects from HCS.

Therefore, we aimed to apply both univariate analysis and support vector machine (SVM) method to evaluate the alterations of ReHo in a relatively large sample of medication-free patients with OCD. The SVM discrimination algorithm is a widely used MVPA approach. In the SVM analysis, the data points are firstly projected into the high-dimensional space and subsequently classified based on the principle of maximizing the margin between categories (Ortu et al., 2012). The SVM classification process is constituted of two procedures: training and testing. In the training stage, a decision boundary is identified by the SVM classifier to separate the examples into the input space according to their class labels (i.e. OCD versus HCS). In the testing phase, as soon as the optimized hyperplane is established from the training dataset, it can be utilized to make predictions for the class label of a new testing example to determine its generalizability (Noble, 2006). [We hypothesized that](#)

the SVM analysis of the ReHo maps (1) would potentially be able to discriminate individual patients with OCD from healthy controls and (2) provided information on neurobiological changes that will potentially help to elucidate the mechanisms which cause OCD.

In review

2. Materials and Methods

2.1. Participants

All the subjects were right-handed individuals with the age between 18 and 60 years. Patients with OCD got enrolled from the West China Hospital of Sichuan University. The Diagnosis of OCD was determined by three experienced clinical psychiatrists (Y.C.Y., B.L. and W.J.T. with 32, 18, and 11 years of experience in clinical psychiatry, respectively) by using the Structured Clinical Interview for DSM-IV (Patient Edition) to exclude anxiety disorder, Tourette syndrome, major depressive disorder, schizophrenia, bipolar disorder or any other axis I psychiatric comorbid disorders. The symptom severity of OCD was rated according to the Yale-Brown Obsessive Compulsive Scale (Y-BOCS). The anxiety symptom severity was assessed by 14-item Hamilton Anxiety Scale (HAMA). The depressive symptom severity was evaluated based on the 17-item Hamilton Depression Scale (HAMD). All the patients with OCD experienced a washout period of 4 weeks from any treatment before the image data acquisition. Healthy controls were recruited by a poster and were screened using the SCID (non-patient edition) in order to ensure the absence of neurological and mental diseases. All the HCS reported that their first-degree relatives did not have history of mental illness or neurological diseases. The exclusion criteria applied to both OCD patients and HCS were listed as follows: (1) the existence of neurological diseases or other mental disorders; (2) any history of cardiovascular diseases, metabolic disorders or major physical illness; (3) alcohol or drug dependence and (4) pregnancy. The above assessments were evaluated by two

experienced psychiatrists. Written informed agreement was obtained from each participant before the research procedure was initiated. The Ethics Committee of West China Hospital approved the present study.

2.2. RS-fMRI Data Acquisition

All participants got the MRI scanning using a 3.0 T GE Signa EXCITE scanner with an 8 channel phase array head coil. The RS-fMRI sensitized to alterations in BOLD signal levels of the whole brain were obtained via a echo-planar imaging (EPI) sequence. The parameters of scanning were listed as follows: TR = 2000 msec, echo time = 30 msec, flip angle = 90 °, slice thickness = 5 mm with no slice gap, field of view (FOV) = 240 × 240 mm², 30 axial slices, 200 time points in each run. In the MRI examination, participants were informed to be relaxed and keep their eyes closed without falling asleep. Foam padding was used to reduce head motion while earplugs were used for reducing the scanner noise.

2.3. Image Preprocessing

The image preprocessing procedures including slice timing, head-motion correction and normalization (voxel size 3 × 3 × 3 mm³) to Montreal Neurological Institute (MNI) space were performed using the DPABI software (Yan et al., 2016). For the purposes of removing head motion artifacts, we applied the Friston 24-parameter model in the current study as a regressor, which has been shown to be advantageous to the 6-parameter model (Yan et al., 2013). All the image data used in the present study met the criteria of spatial movement in any direction <1.5 mm or 1.5 degree and the mean framewise displacement (FD) value < 0.2. Signal from the

cerebrospinal fluid, white matter and global mean signal intensity were used as covariates for decreasing the effects of non-neuronal BOLD fluctuations. Afterwards, we removed the linear trend of the fMRI images, and band-pass filtering (0.01–0.08Hz) was performed in order to reduce the effect of physiological noise with high frequency as well as the extreme low-frequency drift. After that, we adopted the REST software (Song et al., 2011) for the calculation of the ReHo maps.

2.4. ReHo Calculation

ReHo map of each subject was created by the calculation of KCC regarding the time series between a single voxel with adjacent 26 voxels of its neighbors in a voxel-wise manner (Zang et al., 2004). Subsequently, the REST software used a whole-brain mask to eliminate the non-brain tissues for the aims of standardization. Afterwards, individual ReHo maps were divided using the average global KCC and this procedure was achieved in the whole-brain mask. Finally, a Gaussian kernel with full width at half maximum of 8-mm was adopted to spatial smoothing for all the individual standardized ReHo maps.

2.5. Univariate Analysis

we performed an univariate analysis for exploring alterations of localized connectivity by comparing ReHo maps between patients with OCD and HCS using the two-sample *t*-test in SPM8. [Meanwhile, we conducted subgroup analysis in medication-naive OCD patients compared with matched HCS to test the reliability of the main effects.](#) The voxel level statistical threshold was set at $P < 0.001$ with a minimum cluster extent of 100 voxels without correction. Meanwhile, The statistical

threshold of cluster level was set at $P < 0.05$ with family-wise error (FWE) correction. Regions with significant ReHo alterations between groups were extracted as region-of-interest for Pearson correlation analyses with clinical variables including illness duration, [HAMA scores](#), [HAMD scores](#) and symptom severity evaluated by Y-BOCS and subscale scores in the SPSS software (SPSS 16.0; Chicago, III).

2.6. MVPA approach

The SVM classifier was adopted to evaluate the classification accuracy of local connectivity in distinguishing individuals with OCD from HCS and this step was conducted by the PROBID package running in the Matlab. The SVM approaches have been described in detail elsewhere (Hu et al., 2016; Li et al., 2014) and are briefly summarized here. Individual RS-fMRI images were regarded as points situated in a high dimensional interspace defined by the ReHo maps in the preprocessed images. The SVM classifier identified a linear decision boundary to separate individual brain maps in a high dimensional space based on the category label. The optimized hyperplane was computed on the basis of the whole multivariate pattern of ReHo map across each RS-fMRI scans. For the purposes of lowering the risk of data overfitting and allowing direct extraction of the weight vector, the linear kernel SVM was applied. Additionally, we utilized a leave-one-out cross-validation (LOOCV) strategy to evaluate the performance of the SVM classifier. This LOOCV approach excluded a independent individual from each group and used the rest of the participants to train the SVM classifier. Then, the excluded subject pair was applied to test the differentiating ability of SVM to reliably discriminate between two sorts. We used a

nonparametric test to determine the statistical significance of the general accuracy of discrimination. Specifically, the nonparametric test repeated the classification step 1,000 times using permutation test of the labels in the training group and computed the specificity and sensitivity in respect to the true labels. Ultimately, the PROBID software generated the discriminative maps to display the relative contributions of each voxel to the SVM classification decision. We overlaid the voxels with top 30% of the maximum weighted value onto the brain template with high resolution (Mourao-Miranda et al., 2005).

In review

3. Results

A total of 88 participants with OCD and 88 gender and age matched control subjects were employed in the current study. Among them, 54 OCD patients and 54 control subjects were included in a previous analysis (Bu et al., 2013). Table 1 displayed the clinical characteristics and demographic information of all the subjects. No significant differences were identified with respect to gender ($P = 1.000$) and age ($P=0.381$) between OCD patients and HCS. The mean (standard deviation) scores of Y-BOCS, HAMD, and HAMA were 21.47 (± 5.38), 8.74 (± 4.92), and 8.78 (± 4.46), separately. The illness duration of OCD patient group was 7.32 ± 5.58 years.

Relative to HCS, OCD patients showed lower ReHo in bilateral cerebellum and higher ReHo in bilateral superior frontal gyri (SFG), right IPG and precuneus. ($P < 0.05$, with FWE correction at the cluster level) (Table 2, Figure 1 & Figure 2). [The results regarding subgroup analysis of medication-naive OCD patients remained reproducible with the main effect \(Figure S1\).](#) ReHo value in the left SFG positively correlated with Y-BOCS total score ($r = 0.241$, $P = 0.024$) and obsessive subscale ($r = 0.224$, $P = 0.036$) (Figure 3). [No significant correlations were identified between altered ReHo and any other clinical characteristics in OCD patients.](#)

The plotting for SVM classification using ReHo maps are presented in the Figure 4 (left). The receiver operating characteristic (ROC) curve assessing the performance of SVM classifier based on ReHo maps are displayed in Figure 4 (right).

Based on the SVM classification approach, the diagnostic accuracy of ReHo maps for the contrast between OCD and HCS was 78.98% (sensitivity = 78.41% and

specificity = 79.55%, $P < 0.001$). The most discriminative regions contributing to the SVM classification regarding ReHo were mainly located in frontal, temporal, parietal regions as well as cerebellum while the right OFC was identified with the highest discriminative power. The details concerning the brain areas that contributed to distinguishing OCD participants from controls are displayed in Table 3 and Figure 5.

In review

4. Discussion

The current study applied both univariate analysis and MVPA approach to explore the alterations of ReHo in a relatively large cohort of medication-free patients with OCD. Our study revealed that OCD patients showed lower ReHo in bilateral cerebellum and higher ReHo in the frontoparietal regions compared with HCS. ReHo value in the left SFG positively correlated with symptom severity. Additionally, OCD patients could be differentiated from HCS using SVM based on ReHo maps with high classification accuracy (78.98%, $P < 0.001$). Brain regions including the frontolimbic circuit, the temporo-parietal areas and the cerebellum were identified to have high differentiating power. Meanwhile, both univariate analysis and MVPA approach detected abnormalities of frontoparietal regions and cerebellum in OCD based on ReHo maps.

The PFC has been long recognized to be a paramount part in the mediation of clinical manifestations including executive disturbance, low behavioral flexibility and inability for decision making that are commonly observed in OCD patients (Chamberlain et al., 2008; Menzies et al., 2008; Samara et al., 2017). Furthermore, Ahmari et al. used optogenetics to prove that repeated stimulation of the OFC in mice would lead to persistent OCD-like behaviours (Ahmari et al., 2013). In agreement with findings from previous ReHo studies of OCD (Chen et al., 2016; Ping et al., 2013; Yang et al., 2015), the current study revealed higher ReHo in bilateral SFG in OCD patients compared with HCS. Meanwhile, the right OFC was identified as the brain region that provided the greatest potential to discriminate OCD from HCS based

on the MVPA approach. Thus, an abnormal hyperactivation in PFC might be related to the pathophysiological process of OCD. Additionally, the increased ReHo value in the left SFG was positively correlated with the Y-BOCS and obsession subscale scores. This finding indicated that ReHo might be an optimal measure for capturing the disease severity.

Neither univariate analysis nor MVPA revealed ReHo alterations of the striatum in OCD patients, which is inconsistent with evidence from Meta- and Mega-analyses of structural and functional neuroimaging studies (Boedhoe et al., 2017; Menzies et al., 2008; Radua and Mataix-Cols, 2009; Rotge et al., 2010). The striatum has long been regarded as a key hub for symptom mediation in OCD (Pauls et al., 2014) and recent evidence has suggested the striatum as a promising site for deep brain stimulation treatment of OCD (Pinhal et al., 2018). Two previous studies identified that OCD patients showed decreased ReHo in the caudate nucleus (Ping et al., 2013; Yang et al., 2015), which seemed to be inconsistent with the present finding. Several reasons might account for the discrepancies. Firstly, there were more OCD participants enrolled in the present study than in the previous ReHo studies (Ping et al., 2013; Yang et al., 2015). The large sample size of the current study increased the power to detect potential localized functional disruptions in OCD and minimized the risk of false positive findings. Secondly, clinical cohorts in previous ReHo studies included OCD patients who were being treated using serotonin reuptake inhibitors while all the subjects with OCD of our research were medication-free. This is especially relevant, given the report by Beucke et al. that antidepressant medication

may reduce network-level neural function of cortico-striato-thalamo-cortical (CSTC) circuits in OCD (Beucke et al., 2013). Thirdly, two recent multicentre studies of 780 brain scans reported no structural alterations of striatum in OCD patients (de Wit et al., 2014; Fouche et al., 2017). Therefore, striatum may not directly relate to the pathophysiology of OCD, but be secondary to current medication use. Further longitudinal studies would be needed to clarify this hypothesis.

Both univariate analysis and MVPA demonstrated cerebellar dysfunction of OCD patients compared with healthy controls. The cerebellum has been identified to integrate the information flow of prefrontal-basal ganglia pathway as it is functionally and anatomically connected to the CSTC network (Middleton and Strick, 2000). Furthermore, an increasing number of evidence has reported that, besides the traditional role of motor control, the primate cerebellum is involved in the cognitive control and emotional regulation (Ramnani, 2006). For example, the cerebellar hypoactivation in OCD patients was observed when fear conditioning tasks were performed (Milad et al., 2013), which was consistent with our current finding. Interestingly, a recent multicenter VBM mega-analysis reported smaller volumes of PFC and greater cerebellar gray matter volume bilaterally (de Wit et al., 2014) but our study found higher ReHo in bilateral SFG and lower ReHo in bilateral cerebellum. The opposite findings might suggest a functional compensatory response to regional anatomical alterations in OCD. Given all the OCD participants were treatment-free in the current study, we proposed the activation disequilibrium between the PFC and the cerebellum might directly be associated with the psychopathology of OCD.

In addition to the significant cerebellar dysfunction, it is of special interest to find the involvement of parietal (including IPG and precuneus) and temporal regions with disrupted localized connectivity in patients with OCD compared to healthy volunteers, which is consistent with the reports of the engagement of the extended OCD anatomical model (Gursel et al., 2018). Previous systematic review of structural neuroimaging studies had emphasized that the neural mechanism of OCD might involve a more widespread regions such as parietal and temporal cortices, which may help explain the heterogeneity in clinical manifestations of OCD (Piras et al, 2013). By integrating evidence from functional neuroimaging and neuropsychological tests, Menzies et al. suggested the parietal cortex as a fundamental area outside the classical orbitofronto-striatal circuit in the psychopathology of OCD (Menzies et al., 2008). Moreover, altered anatomical connectivity between lateral frontal and parietal regions are consistently indentified in the meta-analysis of diffusion tensor imaging studies (Piras et al, 2015). The parietal activation may be related to emotion processing (Margulies et al., 2009) and decision making (Huk et al., 2017), which are also reported to be impaired in OCD patients. Meanwhile, de Vries et al. suggested that the compensatory activity of frontoparietal network (FPN) during working memory might constitute a neurocognitive endophenotype for OCD (de Vries et al., 2014). The precuneus and temporal cortices are major components of the default mode network (DMN) (Raichle, 2015). A recent task-based fMRI meta-analysis has demonstrated that OCD symptom severity was related to increased activation in the precuneus (Thorsen et al., 2018). Evidence from cognitive studies has demonstrated that

temporal regions are involved in impairment of inhibitory control (Penades et al., 2007) and executive planning (van den Heuvel et al., 2005) in OCD. Research using graph theory analysis revealed decreased local efficiency and reduced intra-connectivity of DMN in OCD patients relative to HCS (Peng et al., 2014). Since the IPG is reported as an important node in both the FPN and the DMN (Boedhoe et al., 2018) while our present study identified higher ReHo in the IPG, we speculated that the parietal hyperactivation might contribute to the underlying mechanism of OCD.

The current research had some limitations. Firstly, although the our results were encouraging, multicenter research is still needed for testing the generalizability of the current findings. Secondly, we recruited drug-free OCD patients who had went through 4-week medication washout period before the MRI data acquisition. Therefore, we could not rule out the longer-term effects of treatment on the localized functional disruptions. Thirdly, we only compared patients with OCD and HCS in the current investigation, Thus, it remained unknown whether the SVM classification of ReHo maps would distinguish OCD subjects from participants with different psychiatric disorders. Future investigations could address this issue by evaluating the discrimination accuracy of SVM classifier in differentiating OCD from other anxiety disorder (i.e. Tourette syndrome). Fourthly, we did not recruit pediatric OCD patients in this study. Recent studies have identified distinct cortical and subcortical alterations in pediatric and adult OCD (Boedhoe et al., 2017; Boedhoe et al., 2018; Hu et al., 2017). Future studies should involve pediatric OCD patients in order to provide an

insight into the neurodevelopmental alterations in this disorder. Fifthly, we did not evaluate the possible effect of comorbid apathy in the current study. Previous evidence indicated that apathy could modulate the microstructure of bundles related to OCD (Spalletta et al, 2013). Future investigations should adopt Apathy Rating Scale to assess the apathetic conditions in OCD patients. Finally, we failed to perform separate analyses for childhood onset OCD and adulthood onset OCD since there were much fewer childhood onset OCD patients (N = 18) than adulthood onset OCD patients (N = 70). A recent world-wide mega analysis reinforced the effects of onset age in the neural mechanism of OCD (Boedhoe et al., 2017). Thus, illustrating the differences of ReHo alterations between childhood onset OCD patients and adulthood onset OCD patients is still warranted.

In summary, our univariate analysis provided evidence that localized activation disequilibrium between the PFC and the cerebellum appeared to be associated with the pathophysiology of OCD. Additionally, positive correlations between ReHo in left SFG and symptom severity were identified, which suggested that ReHo might be a paramount measure for studying the underlying cause of OCD. Furthermore, the SVM analysis of ReHo achieved modest accuracy (79.0%, $p < 0.001$) in classifying OCD patients and HCS at the individual level, which indicated the translational role of the localized connectivity as a potential psychoradiological biomarker for OCD diagnosis.

Acknowledgements

This study was supported by the National Natural Science Foundation (Grant No. 81671669, 81621003, 81761128023 and 81820108018) and Programme for Changjiang Scholars and Innovative Research Team in University (PCSIRT, Grant No. IRT16R52) of China. Dr. Qiyong Gong would like to acknowledge his Visiting Adjunct Professor appointment in the Department of Psychiatry at the Yale School of Medicine, Yale University, USA.

The authors reported no biomedical financial interests or potential conflicts of interest.

In review

Contributors

X.Q.H., Q.Y.G. and Y.C.Y., designed the study; X.Y.H., B.L. and W.J.T. acquired the data; X.Y.H., L.Q.Z., X.B. and H.L.L. analyzed the data; X.Y.H., N.R., X.Q.H. and Q.Y.G. wrote the article, which B.L., W.J.T., L.Q.Z., X.B., H.L.L., L.L., X.X.H., S.T., Y.X.G. and Y.C.Y. reviewed. All authors approved the final version for publication.

,

In review

References

- Abramowitz JS, Taylor S, McKay D. (2009): Obsessive-compulsive disorder. *Lancet* 374(9688):491-499.
- Ahmari SE, Spellman T, Douglass NL, Kheirbek MA, Simpson HB, Deisseroth K, Gordon JA, Hen R. (2013): Repeated cortico-striatal stimulation generates persistent OCD-like behavior. *Science* 340(6137):1234-1239.
- Beucke JC, Sepulcre J, Talukdar T, Linnman C, Zschenderlein K, Endrass T, Kaufmann C, Kathmann N. (2013): Abnormally high degree connectivity of the orbitofrontal cortex in obsessive-compulsive disorder. *JAMA Psychiatry* 70(6):619-629.
- Biswal B, Yetkin FZ, Haughton VM, Hyde JS. (1995): Functional connectivity in the motor cortex of resting human brain using echo-planar MRI. *Magn Reson Med* 34(4):537-541.
- Boedhoe PS, Schmaal L, Abe Y, Ameis SH, Arnold PD, Batistuzzo MC, Benedetti F, Beucke JC, Bollettini I, Bose A and others. (2017): Distinct Subcortical Volume Alterations in Pediatric and Adult OCD: A Worldwide Meta- and Mega-Analysis. *Am J Psychiatry* 174(1):60-69.
- Boedhoe PSW, Schmaal L, Abe Y, Alonso P, Ameis SH, Anticevic A, Arnold PD, Batistuzzo MC, Benedetti F, Beucke JC and others. (2018): Cortical Abnormalities Associated With Pediatric and Adult Obsessive-Compulsive Disorder: Findings From the ENIGMA Obsessive-Compulsive Disorder Working Group. *Am J Psychiatry* 175(5):453-462.

Bu, X., Hu, X., Zhang, L., Li, B., Zhou, M., Lu, L., Li, H., Yang, Y., Tang, W., Gong, Q., Huang, X. (2019): Investigating the predictive value of different resting-state functional MRI parameters in obsessive-compulsive disorder. *Transl psychiatry* 9(1):17.

Chamberlain SR, Menzies L, Hampshire A, Suckling J, Fineberg NA, del Campo N, Aitken M, Craig K, Owen AM, Bullmore ET and others. (2008): Orbitofrontal dysfunction in patients with obsessive-compulsive disorder and their unaffected relatives. *Science* 321(5887):421-422.

Chen Y, Meng X, Hu Q, Cui H, Ding Y, Kang L, Juhas M, Greenshaw AJ, Zhao A, Wang Y and others. (2016): Altered resting-state functional organization within the central executive network in obsessive-compulsive disorder. *Psychiatry Clin Neurosci* 70(10):448-456.

de Vries FE, de Wit SJ, Cath DC, van der Werf YD, van der Borden V, van Rossum TB, van Balkom AJ, van der Wee NJ, Veltman DJ, van den Heuvel OA. (2014): Compensatory frontoparietal activity during working memory: an endophenotype of obsessive-compulsive disorder. *Biol Psychiatry* 76(11):878-887.

de Wit SJ, Alonso P, Schweren L, Mataix-Cols D, Lochner C, Menchon JM, Stein DJ, Fouche JP, Soriano-Mas C, Sato JR and others. (2014): Multicenter voxel-based morphometry mega-analysis of structural brain scans in obsessive-compulsive disorder. *Am J Psychiatry* 171(3):340-349.

de Wit SJ, de Vries FE, van der Werf YD, Cath DC, Heslenfeld DJ, Veltman EM, van

- Balkom AJ, Veltman DJ, van den Heuvel OA. (2012): Presupplementary motor area hyperactivity during response inhibition: a candidate endophenotype of obsessive-compulsive disorder. *Am J Psychiatry* 169(10):1100-1108.
- Fouche JP, du Plessis S, Hattingh C, Roos A, Lochner C, Soriano-Mas C, Sato JR, Nakamae T, Nishida S, Kwon JS and others. (2017): Cortical thickness in obsessive-compulsive disorder: multisite mega-analysis of 780 brain scans from six centres. *Br J Psychiatry* 210(1):67-74.
- Grutzmann R, Endrass T, Kaufmann C, Allen E, Eichele T, Kathmann N. (2016): Presupplementary Motor Area Contributes to Altered Error Monitoring in Obsessive-Compulsive Disorder. *Biol Psychiatry* 80(7):562-571.
- Gursel DA, Avram M, Sorg C, Brandl F, Koch K. (2018): Frontoparietal areas link impairments of large-scale intrinsic brain networks with aberrant fronto-striatal interactions in OCD: a meta-analysis of resting-state functional connectivity. *Neurosci Biobehav Rev* 87:151-160.
- Gusnard DA, Raichle ME. (2001): Searching for a baseline: functional imaging and the resting human brain. *Nat Rev Neurosci* 2(10):685-694.
- Hu X, Du M, Chen L, Li L, Zhou M, Zhang L, Liu Q, Lu L, Mreedha K, Huang X and others. (2017): Meta-analytic investigations of common and distinct grey matter alterations in youths and adults with obsessive-compulsive disorder. *Neurosci Biobehav Rev* 78:91-103.
- Hu X, Liu Q, Li B, Tang W, Sun H, Li F, Yang Y, Gong Q, Huang X. (2016):

- Multivariate pattern analysis of obsessive-compulsive disorder using structural neuroanatomy. *Eur Neuropsychopharmacol* 26(2):246-254.
- Huk AC, Katz LN, Yates JL. (2017): The Role of the Lateral Intraparietal Area in (the Study of) Decision Making. *Annu Rev Neurosci* 40:349-372.
- Iwabuchi SJ, Krishnadas R, Li C, Auer DP, Radua J, Palaniyappan L. (2015): Localized connectivity in depression: a meta-analysis of resting state functional imaging studies. *Neurosci Biobehav Rev* 51:77-86.
- Li F, Huang X, Tang W, Yang Y, Li B, Kemp GJ, Mechelli A, Gong Q. (2014): Multivariate pattern analysis of DTI reveals differential white matter in individuals with obsessive-compulsive disorder. *Hum Brain Mapp* 35(6):2643-2651.
- Lui S, Zhou XJ, Sweeney JA, Gong Q. (2016): Psychoradiology: The Frontier of Neuroimaging in Psychiatry. *Radiology* 281(2):357-372.
- Margulies DS, Vincent JL, Kelly C, Lohmann G, Uddin LQ, Biswal BB, Villringer A, Castellanos FX, Milham MP, Petrides M. (2009): Precuneus shares intrinsic functional architecture in humans and monkeys. *Proc Natl Acad Sci U S A* 106(47):20069-20074.
- Marsh R, Tau GZ, Wang Z, Huo Y, Liu G, Hao X, Packard MG, Peterson BS, Simpson HB. (2015): Reward-based spatial learning in unmedicated adults with obsessive-compulsive disorder. *Am J Psychiatry* 172(4):383-392.
- Menzies L, Chamberlain SR, Laird AR, Thelen SM, Sahakian BJ, Bullmore ET. (2008): Integrating evidence from neuroimaging and neuropsychological

- studies of obsessive-compulsive disorder: the orbitofronto-striatal model revisited. *Neurosci Biobehav Rev* 32(3):525-549.
- Middleton FA, Strick PL. (2000): Basal ganglia output and cognition: evidence from anatomical, behavioral, and clinical studies. *Brain Cogn* 42(2):183-200.
- Milad MR, Furtak SC, Greenberg JL, Keshaviah A, Im JJ, Falkenstein MJ, Jenike M, Rauch SL, Wilhelm S. (2013): Deficits in conditioned fear extinction in obsessive-compulsive disorder and neurobiological changes in the fear circuit. *JAMA Psychiatry* 70(6):608-618; quiz 554.
- Mourao-Miranda J, Bokde AL, Born C, Hampel H, Stetter M. (2005): Classifying brain states and determining the discriminating activation patterns: Support Vector Machine on functional MRI data. *Neuroimage* 28(4):980-995.
- Nakao T, Okada K, Kanba S. (2014): Neurobiological model of obsessive-compulsive disorder: evidence from recent neuropsychological and neuroimaging findings. *Psychiatry Clin Neurosci* 68(8):587-605.
- Niu Q, Yang L, Song X, Chu C, Liu H, Zhang L, Li Y, Zhang X, Cheng J. (2017): Abnormal resting-state brain activities in patients with first-episode obsessive-compulsive disorder. *Neuropsychiatr Dis Treat* 13:507-513.
- Noble WS. (2006): What is a support vector machine? *Nat Biotechnol* 24(12):1565-1567.
- Norman LJ, Carlisi CO, Christakou A, Murphy CM, Chantiluke K, Giampietro V, Simmons A, Brammer M, Mataix-Cols D, Rubia K. (2018): Frontostriatal Dysfunction During Decision Making in Attention-Deficit/Hyperactivity

- Disorder and Obsessive-Compulsive Disorder. *Biol Psychiatry Cogn Neurosci Neuroimaging* 2018 3(8):694-703.
- Orru G, Pettersson-Yeo W, Marquand AF, Sartori G, Mechelli A. (2012): Using Support Vector Machine to identify imaging biomarkers of neurological and psychiatric disease: a critical review. *Neurosci Biobehav Rev* 36(4):1140-1152.
- Pauls DL, Abramovitch A, Rauch SL, Geller DA. (2014): Obsessive-compulsive disorder: an integrative genetic and neurobiological perspective. *Nat Rev Neurosci* 15(6):410-424.
- Penades R, Catalan R, Rubia K, Andres S, Salamero M, Gasto C. (2007): Impaired response inhibition in obsessive compulsive disorder. *Eur Psychiatry* 22(6):404-410.
- Peng Z, Shi F, Shi C, Yang Q, Chan RC, Shen D. (2014): Disrupted cortical network as a vulnerability marker for obsessive-compulsive disorder. *Brain Struct Funct* 219(5):1801-1812.
- Ping L, Su-Fang L, Hai-Ying H, Zhang-Ye D, Jia L, Zhi-Hua G, Hong-Fang X, Yu-Feng Z, Zhan-Jiang L. (2013): Abnormal Spontaneous Neural Activity in Obsessive-Compulsive Disorder: A Resting-State Functional Magnetic Resonance Imaging Study. *PLoS One* 8(6):e67262.
- Pinhal CM, van den Boom BJG, Santana-Kragelund F, Fellingner L, Bech P, Hamelink R, Feng G, Willuhn I, Feenstra MGP, Denys D. (2018): Differential Effects of Deep Brain Stimulation of the Internal Capsule and the Striatum on Excessive

- Grooming in Sapap3 Mutant Mice. *Biol Psychiatry* 84(12):917-925.
- Piras, F., Caltagirone, C., Spalletta, G. (2013): Brain circuitries of obsessive compulsive disorder: a systematic review and meta-analysis of diffusion tensor imaging studies. *Neurosci Biobehav Rev* 37:2856-2877.
- Piras, F., Chiapponi, C., Girardi, P., Caltagirone, C., Spalletta, G. (2015): Widespread structural brain changes in OCD: a systematic review of voxel-based morphometry studies. *Cortex* 62:89-108.
- Radua J, Mataix-Cols D. (2009): Voxel-wise meta-analysis of grey matter changes in obsessive-compulsive disorder. *Br J Psychiatry* 195(5):393-402.
- Raichle ME. (2015): The brain's default mode network. *Annu Rev Neurosci* 38:433-447.
- Ramnani N. (2006): The primate cortico-cerebellar system: anatomy and function. *Nat Rev Neurosci* 7(7):511-522.
- Rotge JY, Langbour N, Guehl D, Bioulac B, Jaafari N, Allard M, Aouizerate B, Burbaud P. (2010): Gray matter alterations in obsessive-compulsive disorder: an anatomic likelihood estimation meta-analysis. *Neuropsychopharmacology* 35(3):686-691.
- Ruscio AM, Stein DJ, Chiu WT, Kessler RC. (2010): The epidemiology of obsessive-compulsive disorder in the National Comorbidity Survey Replication. *Mol Psychiatry* 15(1):53-63.
- Samara Z, Evers EAT, Goulas A, Uylings HBM, Rajkowska G, Ramaekers JG, Stiers P. (2017): Human orbital and anterior medial prefrontal cortex: Intrinsic

connectivity parcellation and functional organization. *Brain Struct Funct* 222(7):2941-2960.

Song XW, Dong ZY, Long XY, Li SF, Zuo XN, Zhu CZ, He Y, Yan CG, Zang YF. (2011): REST: a toolkit for resting-state functional magnetic resonance imaging data processing. *PLoS One* 6(9):e25031.

Spalletta, G., Fagioli, S., Caltagirone, C., Piras, F. (2013): Brain microstructure of subclinical apathy phenomenology in healthy individuals. *Hum Brain Mapp* 34(12):3193-3203.

Spalletta, G., Piras, F., Fagioli, S., Caltagirone, C. (2014): Brain microstructural changes and cognitive correlates in patients with pure obsessive compulsive disorder. *Brain Behav* 4(2):261-277.

Thorsen AL, Hagland P, Radua J, Mataix-Cols D, Kvale G, Hansen B, van den Heuvel OA. (2018): Emotional Processing in Obsessive-Compulsive Disorder: A Systematic Review and Meta-analysis of 25 Functional Neuroimaging Studies. *Biol Psychiatry Cogn Neurosci Neuroimaging* 3(6):563-571.

Vaghi MM, Vertes PE, Kitzbichler MG, Apergis-Schoute AM, van der Flier FE, Fineberg NA, Sule A, Zaman R, Voon V, Kundu P and others. (2017): Specific Frontostriatal Circuits for Impaired Cognitive Flexibility and Goal-Directed Planning in Obsessive-Compulsive Disorder: Evidence From Resting-State Functional Connectivity. *Biol Psychiatry* 81(8):708-717.

van den Heuvel OA, Veltman DJ, Groenewegen HJ, Cath DC, van Balkom AJ, van Hartkamp J, Barkhof F, van Dyck R. (2005): Frontal-striatal dysfunction

- during planning in obsessive-compulsive disorder. *Arch Gen Psychiatry* 62(3):301-309.
- Vieira S, Pinaya WH, Mechelli A. (2017): Using deep learning to investigate the neuroimaging correlates of psychiatric and neurological disorders: Methods and applications. *Neurosci Biobehav Rev* 74(Pt A):58-75.
- Weygandt M, Blecker CR, Schafer A, Hackmack K, Haynes JD, Vaitl D, Stark R, Schienle A. (2012): fMRI pattern recognition in obsessive-compulsive disorder. *Neuroimage* 60(2):1186-1193.
- Woo CW, Chang LJ, Lindquist MA, Wager TD. (2017): Building better biomarkers: brain models in translational neuroimaging. *Nat Neurosci* 20(3):365-377.
- Yan CG, Cheung B, Kelly C, Colcombe S, Craddock RC, Di Martino A, Li Q, Zuo XN, Castellanos FX, Milham MP. (2013): A comprehensive assessment of regional variation in the impact of head micromovements on functional connectomics. *Neuroimage* 76:183-201.
- Yan CG, Wang XD, Zuo XN, Zang YF. (2016): DPABI: Data Processing & Analysis for (Resting-State) Brain Imaging. *Neuroinformatics* 14(3):339-351.
- Yang T, Cheng Y, Li H, Jiang H, Luo C, Shan B, Xu L, Xu X. (2010): Abnormal regional homogeneity of drug-naive obsessive-compulsive patients. *Neuroreport* 21(11):786-790.
- Yang XY, Sun J, Luo J, Zhong ZX, Li P, Yao SM, Xiong HF, Huang FF, Li ZJ. (2015): Regional homogeneity of spontaneous brain activity in adult patients with obsessive-compulsive disorder before and after cognitive behavioural therapy.

J Affect Disord 188:243-251.

Zang Y, Jiang T, Lu Y, He Y, Tian L. (2004): Regional homogeneity approach to fMRI data analysis. Neuroimage 22(1):394-400.

In review

Figure Legends:

Figure 1. The distributions of ReHo eigenvalue in six brain areas with altered ReHo in OCD patients relative to HCS.

Abbreviations: HCS, healthy control subjects; IPG, inferior parietal gyrus; OCD, obsessive-compulsive disorder; ReHo, regional homogeneity; SFG, superior frontal gyrus.

Figure 2. Altered ReHo in OCD patients compared with HCS. ReHo increases are indicated in warm colors while ReHo reductions are indicated in cool colors.

Abbreviations: HCS, healthy control subjects; OCD, obsessive-compulsive disorder; ReHo, regional homogeneity.

Figure 3. Pearson correlation exhibiting positive association between ReHo in the left SFG and YBOCS as well as obsessive subscale scores in the OCD group.

Abbreviations: OCD, obsessive-compulsive disorder; ReHo, regional homogeneity; SFG, superior frontal gyrus; YBOCS, Yale-Brown Obsessive Compulsive Scale.

Figure 4. Classification plot (left) and receiver operating characteristic (ROC) curve (right) for differentiating patients with OCD from HCS based on ReHo maps, yielding an accuracy of 78.98% (sensitivity = 78.41%, specificity = 79.55%, $P < 0.001$).

Abbreviations: HCS, healthy control subjects; OCD, obsessive-compulsive disorder; ReHo, regional homogeneity.

Figure 5. The discrimination maps for ReHo. These areas were identified by setting the threshold to the top 30% of weight vector scores. Warm colors indicated higher discriminated values for OCD subjects than HCS. Cool colors indicates lower discriminated values for OCD participants than HCS.

Abbreviations: HCS, healthy control subjects; OCD, obsessive-compulsive disorder; ReHo, regional homogeneity.

Table 1.

Clinical characteristics and demographic information for patients with OCD and HCS.

Characteristic	OCD (n = 88)		HCS (n = 88)		Significance	
	Mean	SD	Mean	SD	t/ χ^2	P
Gender (male : female)	56:32	—	56:32	—	0.000	1.000
Age (yrs)	29.16	8.71	27.88	10.58	0.879	0.381
Duration of illness (yrs)	7.32	5.58	—	—	—	—
Age of onset	21.84	7.09	—	—	—	—
Y-BOCS total	21.47	5.38	—	—	—	—
Obsessions	13.15	5.07	—	—	—	—
Compulsions	8.32	5.35	—	—	—	—
HAMD 17	8.74	4.92	—	—	—	—
HAMA 14	8.78	4.46	—	—	—	—
Current treatment status	N	%				
Drug-free (> 4 wks)	88	100	—	—	—	—
Medication-naive	74	88.09	—	—	—	—
Previous treatment history	N	%				
Clomipramine	4	4.55	—	—	—	—
Paroxetine	3	3.41	—	—	—	—
Fluoxetine	3	3.41	—	—	—	—
Sertraline	3	3.41	—	—	—	—
Quetiapine	1	1.14	—	—	—	—

Abbreviations: HAMA, Hamilton Anxiety Rating Scale; HAMD, Hamilton Depression Rating Scale; HCS, healthy control subjects; OCD, obsessive-compulsive disorder; SD, standard deviation; Y-BOCS, Yale-Brown Obsessive Compulsive Scale.

Table 2.

Significant differences of regional ReHo alterations in OCD patients compared with HCS.

Region	Side	Voxel size	MNI coordinate			T	P*
			x	y	z		
<i>OCD patients > HCS</i>							
Superior frontal gyrus	R	274	15	15	66	6.35	0.001
			15	27	60	5.55	
			9	9	69	5.37	
Inferior parietal gyrus	R	407	57	-60	39	6.25	<0.001
			63	-54	33	5.46	
			63	-54	24	5.39	
Precuneus	L/R	139	9	-69	57	5.13	0.018
			-9	-78	48	3.33	
			-6	-78	39	3.20	
Superior frontal gyrus	L	591	-12	0	72	5.10	<0.001
			-42	6	54	5.07	
			-48	36	12	5.06	
<i>OCD patients < HCS</i>							
Cerebellum	R	357	15	-51	-27	-5.20	<0.001
			6	-27	-15	-3.86	
Cerebellum	L	117	-18	-48	-27	-4.55	0.031
			-9	-60	-21	-4.04	

* $P < 0.05$ set at cluster level with whole-brain family wise error correction.

Abbreviations: HCS, healthy control subjects; MNI, Montreal Neurological Institute; OCD, obsessive-compulsive disorder; ReHo, regional homogeneity

Table 3.

Brain areas that differentiated OCD patients from HCS based on ReHo maps. These areas were identified by setting the threshold to the top 30% of the weight vector scores.

Brain areas (SVM)	Coordinates (MNI)			wi
	x	y	z	
<i>OCD patients > HCS</i>				
R orbit frontal	5	53	-19	17.18
<i>OCD patients < HCS</i>				
R cerebellum	50	-67	-46	-12.88
vermis	5	-73	-37	-11.39
R inferior temporal	38	2	-40	-11.01
R middle temporal	23	2	-40	-10.88
R middle temporal	71	-34	-4	-12.69
R transverse temporal	62	-13	8	-12.28
L middle temporal	-45	-64	23	-13.26
dorsal anterior cingulate	1	-13	38	-11.42
R inferior parietal	50	-46	54	-10.57

Abbreviations: HCS, healthy control subjects; MNI, Montreal Neurological Institute; OCD, obsessive-compulsive disorder; ReHo, regional homogeneity; SVM, support vector machine; wi, weight of each cluster centroid i.

Figure 1.JPEG

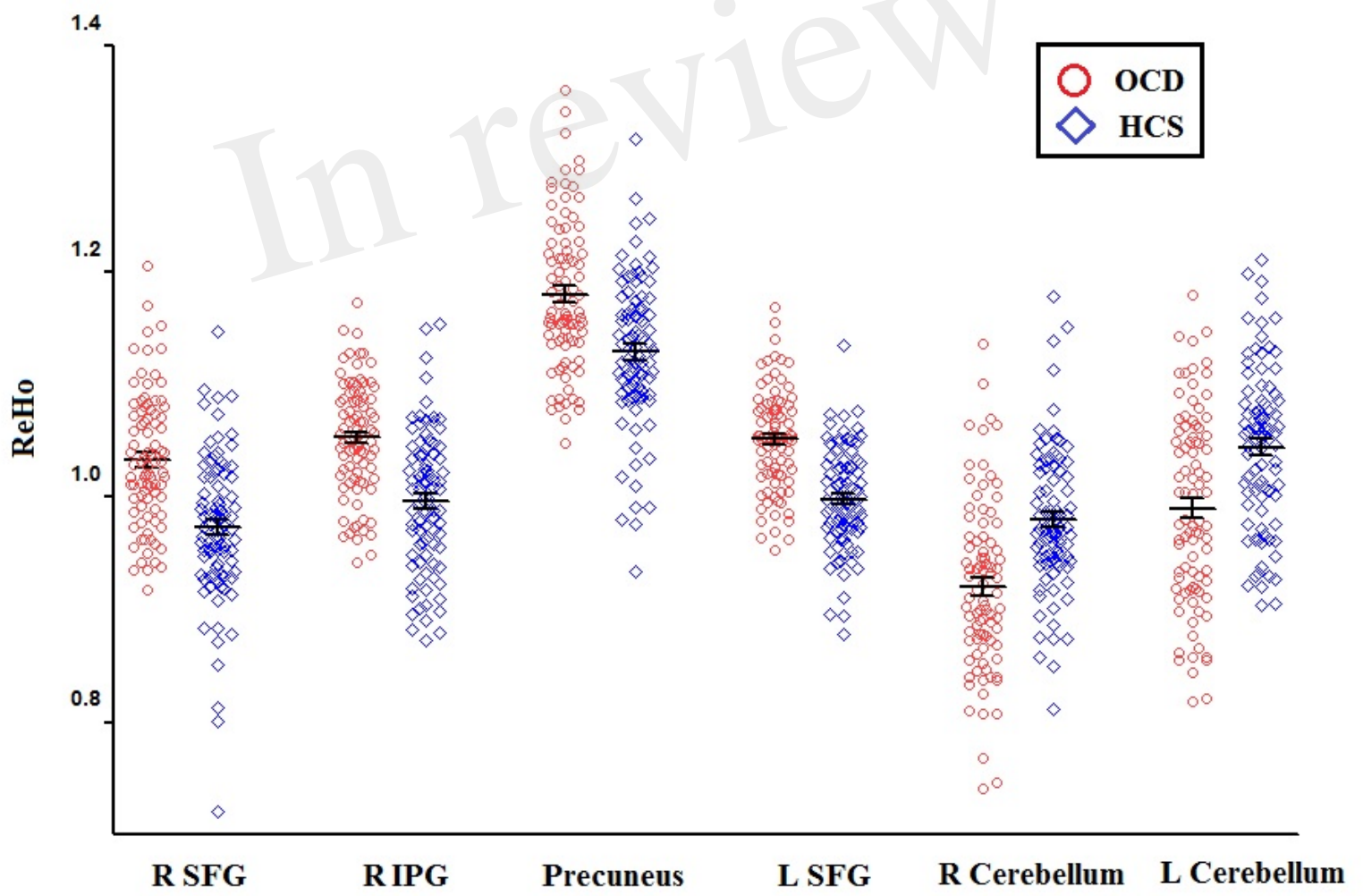

Figure 2.JPEG

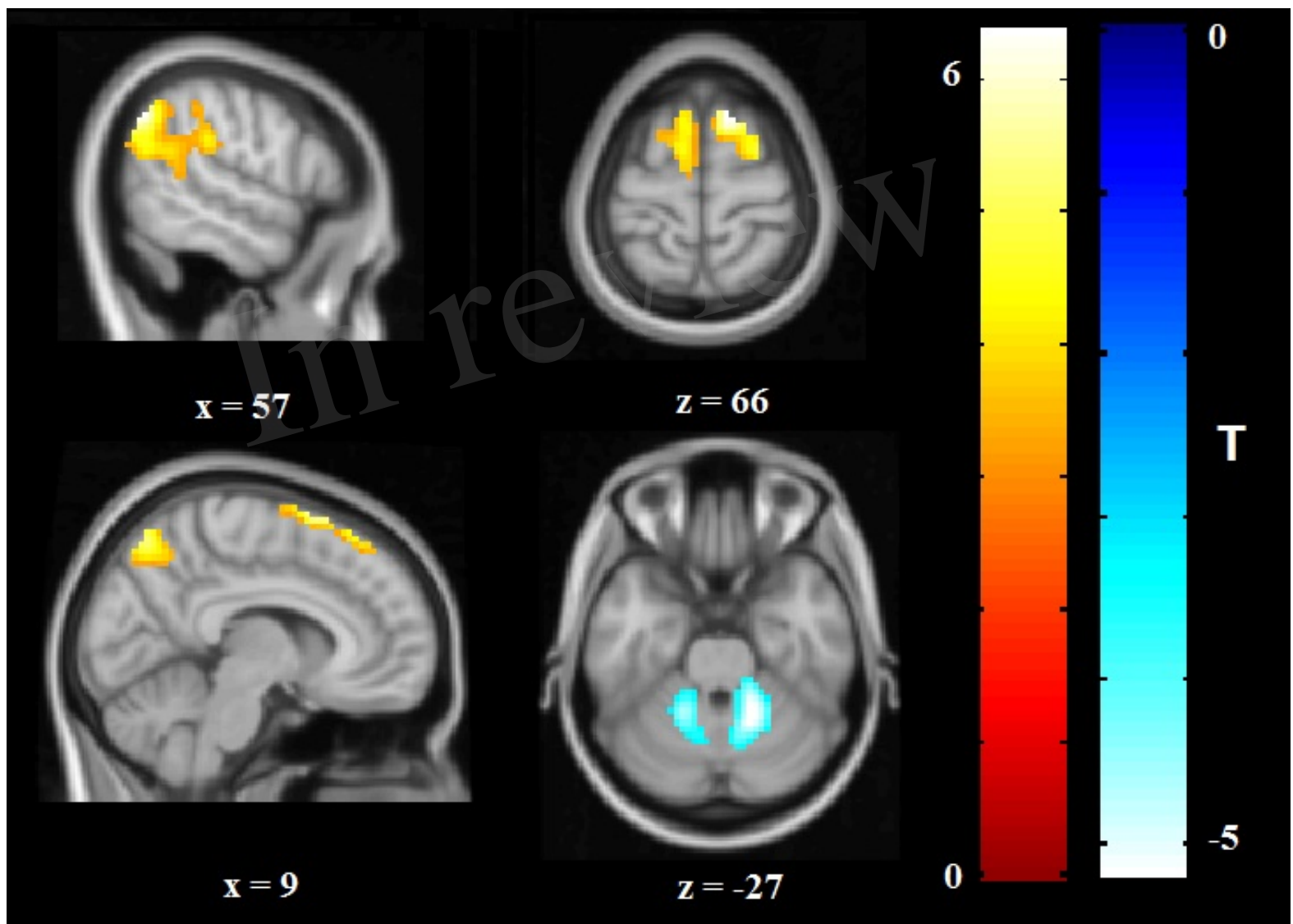

Figure 3.JPEG

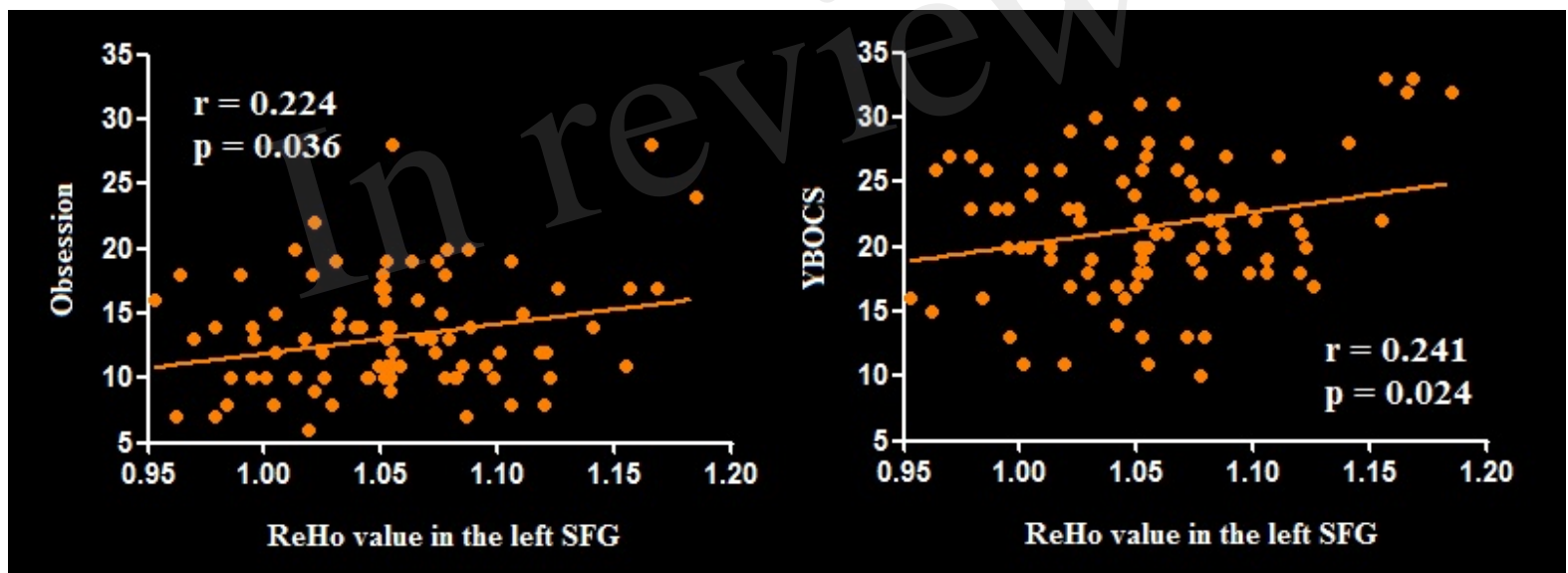

Figure 4.JPEG

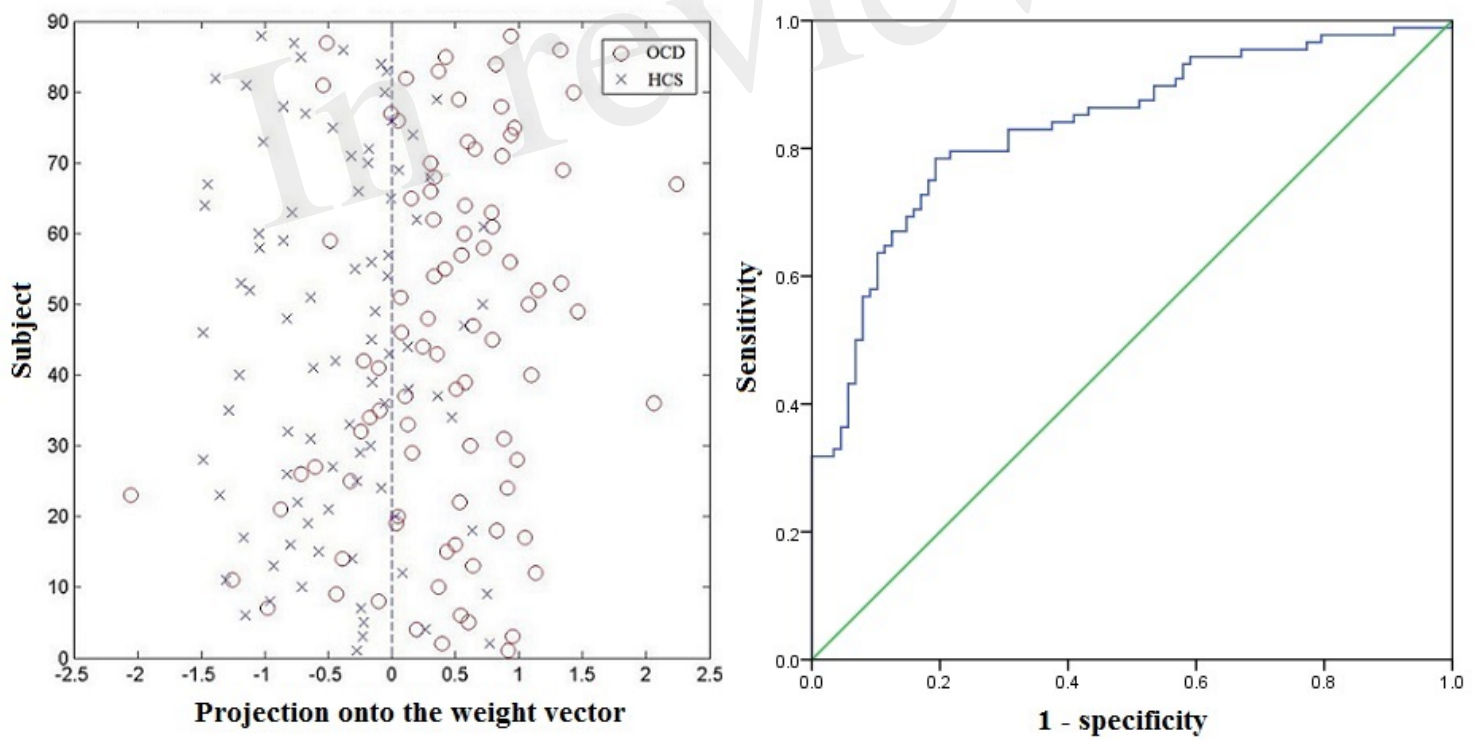

Figure 5.JPEG

