the world's leading publisher of Open Access books Built by scientists, for scientists

4,800

Open access books available

122,000

International authors and editors

135M

Downloads

154

TOD 10/

Our authors are among the

most cited scientists

12.2%

Contributors from top 500 universities



WEB OF SCIENCE™

Selection of our books indexed in the Book Citation Index in Web of Science™ Core Collection (BKCI)

Interested in publishing with us? Contact book.department@intechopen.com

Numbers displayed above are based on latest data collected.

For more information visit www.intechopen.com



Autologous Stem Cell Infusion for Treatment of Pulmonary Disease

Neal M. Patel and Charles D. Burger

Mayo Clinic Florida

USA

1. Introduction

Over the past several decades stem cell therapy has been characterized as having the potential to dramatically change the treatment of human disease. Impact of such therapy on pulmonary disorders remains unknown. A lack of evidence for a function of exogenous cells in lung repair limits our ability to proceed into clinical trials. Therefore we must rely on personal experience and case series to better understand the clinical effects of stem cell therapy in pulmonary disease. In this report, we discuss four patients with common pulmonary diseases who were treated with the direct infusion of peripherally harvested autologous stem cells into the pulmonary arteries. Although these four patients were followed by Mayo Clinic, the procedure was performed by Regenocyte Therapeutic, a privately owned and operated Florida-based enterprise. The procedure is not approved by the United States Food and Drug Administration. In addition, it was not performed in the context of an approved clinical trial. Each of the patients in this series independently pursued and personally paid for this experimental and controversial treatment. Since the practice is not approved in the United States, the stem cell infusion was performed at the Centro Otorrino Laringologia Hospital in Santo Domingo, Dominican Republic. This report summarizes the clinical experience of these patients based on unrelated clinical assessments at the Mayo Clinic performed both before and after the procedure..

2. Case 1

2.1 Clinical history and course

A 44 year-old Caucasian man and former smoker (38 pack years, quit 2004) presented for evaluation in December 2006 for symptoms of progressive dyspnea (World Health Organization (WHO) functional class III), fatigue, and presyncopal spells. His past medical history was significant for mild chronic obstructive pulmonary disease (COPD) and pulmonary hypertension (PH) diagnosed in 2004, with right heart catheterization (RHC) revealing a mean pulmonary artery pressure (MPAP) of 37 mmHg. Additional PH risk factors included obesity (BMI 33.2), and mild obstructive sleep apnea. The patient had recently started sildenafil (25mg dose) on an as needed basis and reported some reduction in dyspnea after each use.

His laboratory evaluation at Mayo Clinic was normal except for an elevated hemoglobin (17.7 mg/dL). He was hypoxic on room air (pH 7.4, PaO2 49, PaCO2 33, SaO2 90%), and his

pulmonary function test (PFT) revealed mild obstruction with a reduction in diffusing capacity for carbon monoxide (DLCO) (Table 1). High-resolution computed tomography scan of the chest showed diffuse emphysema. The electrocardiogram was normal and the contrast echocardiogram (ECHO) demonstrated mild PH with a right ventricular systolic pressure (RVSP) of 49 mmHg and MPAP 31 mmHg. There was mild left-ventricular hypertrophy but right-ventricular (RV) size and function were normal with an estimated right atrial pressure (RAP) of 5 mmHg. There was no shunt identified (Table 2). A ventilation-perfusion (V/Q) lung scan excluded chronic thromboembolic disease (CTED). The patient achieved 519 meters in the six-minute walk test (6MWT) performed on 2 liters per minute (lpm) oxygen with a nadir saturation of 84%. Overnight oximetry on room air demonstrated a low baseline saturation (mean of 87%) and no significant sleep-disordered breathing.

The patient underwent a repeat RHC with cardiopulmonary exercise testing (CPX). The RHC revealed mild PH at rest that worsened significantly with exercise (MPAP increased from 30 to 58 mmHg) (Table 3). The maximal oxygen consumption was 15.7 mlO2/kg/min with an inadequate increase in stroke volume with exercise. Pulmonary arterial vasodilator trial revealed no significant response to intravenous epoprostenol.

His PH was classified as WHO diagnostic group 3 (Simmoneau 2009); therefore, regular use of adequate oxygen was recommended. He also started tiotropium inhaler. In addition he was instructed to take sildenafil regularly at 20mg three times daily (Alp 2006). Over the next 9 months the patient reported some improvement; however, he remained dyspneic with minimal exertion. Objective measures of his PH remained stable (Table 2). Sildenafil use had ceased and he remained non-compliant with oxygen, using it only at night or when significantly dyspneic. He was evaluated for possible lung transplantation but was not felt to be a good candidate due to noncompliance and his body mass index. The recommendations were for weight loss and improved compliance with his medical regimen.

In November 2007, he was seen in follow-up and was again counseled to be more compliant with oxygen and to restart sildenafil at 20mg three times daily. The patient had been seen by a cardiologist outside our institution for intermittent chest pain and palpitations and had been initiated on diltiazem 180mg daily.

After exploring alternative therapies at a private facility, the patient had blood collected for possible stem cell therapy. On March 4, 2008 he traveled to the Dominican Republic where he received multiple infusions, of what was reported to be the harvested stem cells, directly into the pulmonary arteries.

Shortly after the infusion, he reported feeling like "Superman," running 1 to 2 hours in the first few days. By his report, his room air saturations rose to 99% at 2 weeks, but deteriorated subsequently. Other perceived benefits included decreased fatigue, chest pain, palpitations, and leg pain and even improved vision and mental acuity. His symptomatic improvements persisted at subsequent visits despite becoming more sedentary and gaining 4.5 kg. Notably, he had become more compliant with the use of oxygen to about 3 lpm by nasal cannula at rest.

Objectively, there were also improvements noted in his 6MWT and in the echocardiographic estimates of his pulmonary pressures. (Table 2) These improvements were sustained at repeated follow-ups. However, the oxygen requirement remained 8 to 15 lpm with exertion.

During his evaluation in March 2010, the patient reported that many of the initial subjective improvements had waned. Overall his objective measures remained relatively stable. (Table 2) He had a repeat RHC demonstrating mild resting but severe exercise induced PH (Table 3).

3. Case 2

3.1 Clinical history and course

A 78 year-old Caucasian man presented with dyspnea on exertion (WHO functional class II). He had smoked cigars for 19 years and quit 20 years ago. He was diagnosed with moderate COPD and was treated with inhaled bronchodilators. A few months prior to his presentation at Mayo Clinic, an extensive evaluation including a RHC, a V/Q scan and a pulmonary arteriogram demonstrated PH due to CTED. Those studies were reviewed and felt to be conclusive. His medications included hydrochlorothiazide, furosemide, and warfarin. A PFT demonstrated moderate obstruction, air trapping, a reduced DLCO, and oxygen desaturation with exercise (Table 1). The 6MWT and ECHO results are reported in Table 2. Arterial blood gas on room air was: pH 7.47, PaO2 67, PaCO2 37; and the BNP was 178 pg/mL. Cardiac MRI revealed RV enlargement and hypertrophy with a reduced RV ejection fraction to 27%. A repeat RHC was performed, and it was felt the PH was multifactorial secondary to COPD, CTED, and mild pulmonary venous hypertension (Table 3). Given the patient's age, minimal symptoms, multiple mechanisms for his PH, and his comorbidities, he was considered a high risk for pulmonary endarterectomy, and the patient elected for conservative therapy. An inferior vena cava filter was placed and life-long anticoagulation was recommended. In addition, supplemental oxygen with exercise and sildenafil 20 mg three times daily (Reichenberger 2007) were initiated.

Six-months later, there was a slight improvement in the 6MWT (Table 2). He was now requiring increasing oxygen to maintain saturations at rest (1.5 lpm) and during exertion. Given persistently elevated right-heart pressures and RV enlargement and hypokinesis, bosentan was added to his regimen. Eight months after adding bosentan, he continued to show improvement in the 6MWT but the ECHO was unchanged. Oxygen needs continued to increase, now requiring 2 lpm at rest and 15 lpm for the 6MWT (Table 2).

Three months later, he underwent adult stem infusion. This date corresponded to 18 months on sildenafil 20 mg three times daily and 12 months on bosentan at full dose. One week after the harvest, he traveled to Santo Domingo for the infusion into his pulmonary arteries via a pulmonary artery catheter at Centro Otorrino Laringologia Hospital. Repeat ECHO one month later showed a RVSP of 55 mmHg which was exactly the same as his baseline value one month prior to the infusion. Another ECHO performed by Regenocyte Therapeutics three months after the stem cell infusion demonstrated a RVSP 41 mmHg. A PFT four months after stem cell infusion was essentially unchanged (Table 1).

The patient was seen in follow up at Mayo Clinic approximately 5 and 12 months after his stem cell infusion. He stated that he felt neither better nor worse after his stem cell treatment and was on 3 lpm oxygen to maintain an adequate resting saturation. His objective assessment showed some benefit at 5 months. That benefit had waned one year after stem cell infusion. His treatment regimen included diuretics, warfarin, sildenafil 20 mg three times daily, bosentan 125 mg twice daily (Jais 2008) and oxygen. He has also been regularly participating in a formal pulmonary rehabilitation program. No changes were made in his medical regimen.

IIk																		
Six-Minute Walk	meters		530		536		***		***	/	N/A	N/A		N/A		255**		341**
Pulse Oximetry Rest/Exercise	0/0		98/86		94/87		94/87		**16		76/96	95/92		97/94		98		92
	ODTC0	m/min/mmHg (%)	16.3 (49)		16.3 (50)		11.8 (64)		11.3 (62)		17.2 (62)	17.2 (62)		17.7 (65)		11.1 (33)		10.7 (32)
	RV	(%))	2.06(119)		2.26(127)		3.60 (138)		3.40 (132)		1.55 (70)	1.98(89)		2.19 (98)		5.40(369)		5.06 (346)
	CLC	(_* %)	(68) 89.9	INFUSION	(26) 86.9		6.50 (111)	INFUSION	6.8 (115)		5.03 (71)	5.29 (73)	INFUSION	5.39 (75)		6.91 (116)	INFUSION	6.72 (113)
	FEV1/FVC	%	22	CETT	7.1		44	TTEO	39		26	89	TTEO	29		18	CETT	33
PFT Results	FEV1	Γ (%)	3.31 (73)	STEM	3.13 (71)	7	1.32 (54)	STEM	1.33 (55)		1.81 (49)	1.84(49)	STEM	1.74 (46)		0.45(12)	STEM	0.45 (12)
Date		Case 1	Dec-06	Mar-08	Sep-08	Case 2	Oct-07	Mar-09	Jul-09	Case 3	Jan 09	60-un(Jan-10	Jun-10	Case 4	Jun-10	Jul-10	Aug-10

Legend: Pulmonary function test results, oxygenation and modified Borg dyspnea score data on four patients who had pulmonary artery stem cell infusion. Key: FEV1 – Forced Expiratory Volume in One Second, FVC – Forced Vital Capacity, TLC – Total Lung Capacity, RV – Residual Volume, DLCO – Diffusing Capacity of Carbon Monoxide

Table 1. Pulmonary Function and Six-Minute Walk Testing- Pre and Post Stem Cell Infusion

^{*} Percent Predicted. **Test performed on oxygen. ***See Table 2. N/A – Not Available

DATE Pg/ml CASE 1 Dec-06 20 Apr-07 25 Oct-07 17	WHO WP Functi ml onal Class 0 3									
		Distance (meters)	Sa02(%)/ FIO ₂ (L)	Borg Score	RAP	TR Jet Velocity	RVSP	MPAP	RV Size	RV Function
		530	84/8	1	5	3.3	49	31	Normal	Normal
}{		220	9/88	3	2	3.5	24	45	Mild	Normal
		470	91/10	3	10	3.5	69	43	Normal	Normal
Nov-07		296	88/10	3	2	3.6	2 9		Mild	Normal
Feb-08 54	4 3	512	91/10	2	2	3.6	25	41	Normal	Normal
Mar-08 STEM	EM CELL									
May-08 26	6 2	929	8/16	1	5	3.1	43	28	Normal	Normal
Nov-08 16	6 3	280	8/98	3	5	3.2	46	33	Normal	Normal
Feb-09 39	9 3	009	93/15	7	2	3.3	67	56	Mild	Normal
May-09 57	7	619	90/10	3	2	3.2	95	N/A*	Mild	Normal
Mar-10 19	9 3	286	92/15	5	5	3.3	67	98	Normal	Normal
CASE 2										
Aug-07 178	78 2	291	91/4	5	2	4.3	62	47	Moderate	Moderate
Apr-08 119	9 2	339	89/15	2	2	4.3	62	47	Moderate	Moderate
Dec-08 38	8 2	384	90/15	4	15	4.0	62	28	Moderate	Moderate
Mar-09 STEM	EM CELL									
04 do-gnV	0 2	401	94/15	3	$_{*}V/N$	$^{*}V/N$	$^{*}V/N$	N/A*	Mild	Normal
May-10 87	7 3	373	96/15	4	16	4.0	08	58	Moderate Severe	Moderate Severe

Legend: Brain natriuretic peptide levels, WHO functional class (1 to 4 scale), six-minute walk distances with modified Borg dyspnea score and echocardiography results on Cases 1 and 2 who had pulmonary artery stem cell infusion. Key: BNP – Brain Natriuretic Peptide, WHO – World Health Organization, Borg Score – Modified Borg Dyspnea Score on a scale of 0 to 10, Sa02 – Oxygen Saturation, FIO2 – Fraction of Inspired Oxygen, RAP – Right Atrial Pressure, TR – Tricuspid Regurgitant (peak), RVSP – Right Ventricular Systolic Pressure, MPAP – Mean Pulmonary Artery Pressure, RV – Right Ventricle, Normal and Mild describe degree of enlargement and ventricular dysfunction * Unable to estimate due to incomplete tricuspid regurgitant jet

Table 2. Cardiopulmonary Data for Cases 1 and 2

		RAP (mmHG)	PAP (mmHG)	MPAP (mmHg)	PAOP (mmHg)	CO/CI (L/min, L/min/m²)	PVR (dyne sec cm ⁻⁵)		MPAP During Exercise (mmHg)
Case	Baseline								
1	1/2007	4	45/25	30	12	5.1/2.1	282	No	58
	Follow-up 3/2010	6	44/20	28	14	8.3/3.3	135	No	70
Case 2	Baseline 10/2007	11	85/34	51	16	5.8/3.2	478	No	N/A*
	Follow-up	NOT	DONE						

Legend: Hemodynamic data from right heart catheterization on Cases 1 and 2. Key: RAP – Right Atrial Pressure, PAP – Pulmonary Artery Pressure, MPAP – Mean Pulmonary Artery Pressure, PAOP – Pulmonary Artery Occlusion Pressure, CO – Cardiac Output, CI – Cardiac Index, PVR – Pulmonary Vascular Resistance

Table 3. Baseline and Post Stem Cell Transfusion Right Heart Catheter Data

4. Case 3

4.1 Clinical history and course

A 66-year-old Caucasian man presented in January of 2009 with symptoms of worsening dyspnea on exertion. Patient had a past medical history of hypertension and transient ischemic attacks. His pulmonary history dates back to 2002 at which time he was told to have scarring of his lungs. He had been followed by outside pulmonologist who had reported stable "scarring" of his lungs. The patient endorses a history of asbestos exposure, as well as a history of being in industrial chemical salesman. He had a less than 5 pack year history of smoking and denied any exposure to pets, birds, hot tubs, or other antigens suggestive for hypersensitivity pneumonitis.

Patient underwent extensive testing including high resolution CT scan, which revealed extensive upper and lower lobe fibrosis, focal atelectasis and pleural thickening at the left base, and extensive linear calcifications in both lungs associated with fibrosis. Comparing this study to a previous scan performed in 2002 the findings had progressed slightly. Pulmonary function testing was performed with spirometry showing a mixed pattern of obstruction and restriction, lung volumes consistent with mild restriction, and a mildly reduced DLCO (Table 1). Echocardiogram revealed normal left ventricular function, normal diastolic function, normal RV size and function, and indeterminate pulmonary pressures secondary to incomplete tricuspid regurgitant jet. Laboratory work was notable for negative hypersensitivity panel, fungal serologies, and normal blood counts. Patient underwent bronchoscopy for bronchoalveolar lavage and transbronchial biopsies. Cultures were negative and pathology of transbronchial biopsy revealed elastic fibrous tissue. Referral to cardiothoracic surgery was made for possible open lung biopsy however it was decided that the yield would be low given the extensive fibrotic changes and outweigh potential benefits. Patient was given a diagnosis of idiopathic pulmonary fibrosis and obstructive lung disease. Follow-up chest imaging and pulmonary function testing was planned. Bronchodilator therapy was offered, but refused by patient.

In June of 2009 patient returned with no significant change in his symptoms. A repeat CT scan showed stable diffuse fibrotic changes. Pulmonary function testing was

^{*} Exercise study not performed

performed and found to be essentially unchanged (Table 1). Given the relative stability of patient's symptoms and pulmonary function testing further follow-up was recommended. At this time, the patient inquired about treatment of his pulmonary fibrosis with stem cell therapy. Given the lack of safety and efficacy data in the use of stem cell therapy for the patient's disease, treatment with this modality was discouraged.

In January 2010, under the oversight of Regenocyte Therapeutic, the patient underwent a bone marrow derived autologous stem cell infusion in the Dominican Republic. He reported that stem cells were infused into three different areas of each lung via a pulmonary artery catheter. Patient returned to Mayo Clinic in June 2010 for follow-up at which time he reported a significant subjective improvement in his symptoms of dyspnea on exertion. More specifically he states that immediately after the infusion he noted no change in Approximately 3 months after stem cell infusion, he professed to less dyspnea with exercise. For example, in the past it would take him approximately one hour to walk 2 miles and several months following stem cell therapy he was able to do so in one half hour. The patient's subjective improvements were unfortunately not correlated with any improvement in his pulmonary function testing (Table 1). CT imaging also remained unchanged showing stable diffuse fibrotic lung disease.

5. Case 4

5.1 Clinical history and course

A 30-year-old man, originally from Albania who has lived in the United States for the past 25 years, presented in June 2010 with a primary complaint of recurrent pneumonias. Patient had a history of repeated pneumonias since the age of 2. He had been hospitalized numerous times throughout his life secondary to pneumonia. He described outside evaluation as including bronchoscopy and nasal endoscopy with biopsy. Suspected diagnosis at time of consultation was primary ciliary dyskinesia. Medications at time of evaluation included fluticasone/salmeterol 250/50, tiotropium, and oxygen use nightly. Past medical history was otherwise negative. The patient has been a lifelong nonsmoker and denied any pulmonary family history.

At Mayo Clinic, he underwent testing to further evaluate his history and suspected diagnosis of primary ciliary dyskinesia. CT Scan showed widespread hyperinflation with mosaic attenuation, bronchial wall thickening, and bronchiectasis. The distribution of this was diffuse and not lobar predominant. Pulmonary function testing revealed severe obstruction, hyperinflation, reduction in DLCO, and resting saturation of 86%. The patient was able to ambulate 255 meters on 6 minute walk with end-of-walk oxygen saturation 97% on 2 L nasal cannula (Table 1). Echocardiogram performed at time of evaluation revealed preserved left ventricular systolic and diastolic function, moderate to severe RV enlargement as well as decrease in RV systolic function. Right ventricular systolic pressure was estimated at 63 mmHg, with a Doppler derived MPAP of 45 mmHg. The patient was diagnosed with severe obstructive lung disease secondary to bronchiectasis, with secondary PH (WHO group 3). Primary ciliary dyskinesia was suspected to be the underlying cause. Given the severity of patient's disease he was referred to lung transplantation for evaluation. In August of 2010 the patient returned for follow-up evaluation. About one month prior to this visit he underwent harvesting of stem cells from bone marrow and subsequent infusion

into his pulmonary arteries for treatment of pulmonary hypertension under the direction of Regenocyte Therapeutic. Further details of the procedure were not available at the time of visit. He did report subjective improvements in cough, improved energy level, and decreased utilization of oxygen. He also denied any exacerbations of his bronchiectasis in the interim. Repeat pulmonary function testing showed unchanged lung volumes, persistent severe obstruction and reduction in DLCO. Interestingly the patient had an improvement in his resting oxygen saturation to 92% from previous measure of 86%. 6 minute walk also showed an improvement, with patient walking of 341 meters compared to 255 meters, with an end-of-walk oxygen saturation of 90% on 2 L nasal cannula (Table 1). Echocardiography continued to show preserved left ventricular function with slight improvement in patient's RV enlargement as well as right ventricular systolic function. Estimated RVSP was reduced to 49 mmHg with a Doppler derived MPAP of 35 mmHg.

The patient was evaluated by the lung transplantation service; however, he was not interested in proceeding given the subjective improvement he had experienced with his initial stem cell therapy.

6. Discussion

Use of stem cell therapy for the treatment of pulmonary diseases is gaining increasing attention. In the past decade, circulating bone marrow-derived cells similar to embryonal angioblasts have been identified (Asahara 1997) termed "endothelial progenitor cells (EPC)." These cells have the potential to proliferate and differentiate into mature endothelial cells. Two major types of these cells in human peripheral blood have been termed "early EPC's" and "late outgrowth EPC's," both of which appear to have potential in lung microvascular repair and restoring vascular structures of the lung. (Yoon 2005)

A number of trials are currently underway to evaluate the safety and effectiveness of the infusion of stem cells in pulmonary disease. A recently published report out of Brazil suggested both safety and improvement in quality of life in patients with severe COPD/emphysema (Ribeiro-Paes 2011). An ongoing multi-center trial is currently looking at the efficacy of PROCHYMAL™ (ex Vivo Cultured Adult Human Mesenchymal Stem Cells) intravenous infusion for treatment of moderate to severe COPD. A pilot trial of autologous EPC administration for idiopathic pulmonary arterial hypertension was conducted at Zhejiang University, Hangzhou, China. The trial was a 12 week follow-up of patients after systemic administration of autologous EPC's plus conventional therapy compared with patients receiving conventional therapy alone. (Wang 2007) The results included increased six-minute-walk capacity and improved hemodynamic variables, including MPAP, pulmonary vascular resistance, and cardiac output. No concerns with the safety of the administration of EPC's were encountered. The Pulmonary Hypertension and Cell Therapy (PHACeT) trial by the University of Toronto reported on the administration of autologous EPCs transduced to express exogenous nitric oxide synthase. Three patients in their initial panel showed a remarkable (nearly 50%) reduction in total pulmonary vascular resistance over the course of the 3-day delivery period. Subsequent study in additional patients is currently underway. (Weiss 2008)

In our report, we present four patients who had peripherally harvested autologous stem cells infused into the pulmonary arteries. The procedure was not endorsed by or performed by Mayo Clinic. In addition, it was not performed in the context of an approved clinical trial.

The procedures were performed by Regenocyte Therapeutic. The reported infusion occurred at the Centro Otorrino Laringologia Hospital in Santo Domingo, Dominican Republic, as the procedure is not approved by the United States Food and Drug Administration.

A variety of unusual challenges are illustrated by the care and interaction of these four patients at Mayo Clinic (Table 4). The inability to control for concomitant therapy complicates the interpretation of these patients' clincial course both pre and post stem cell infusion. The first patient (Case 1) reported significant subjective improvement. At the time of follow-up many of these improvements had waned; however, there may have been mild improvement in both his resting pulmonary pressures by ECHO and 6MWT. (Table 2) These reductions in MPAP appeared to be sustained up to 24 months post infusion. Unfortunately, these functional and hemodynamic improvements did not translate into any significant change in the severe hypoxemia. Case 2 did not have any change in his symptoms or WHO functional class. He continued to have increasing supplemental oxygen requirements. His six-minute walk distance had slightly improved, and his ECHO demonstrated improved RV function. Case 3 reported significant subjective improvement in exercise capacity. Objectively this did not translate into any improvement in PFT. Case 4 perhaps seemed to have the most significant improvement in objective measures including improvement in resting saturation, six minute walk distance and reduction in MPAP as estimated by ECHO.

Are any of the changes due to the stem cell infusion? It is impossible to determine in an uncontrolled setting. The role of multiple ongoing therapies and the limitations of the clinical assessments are particularly challenging to evaluate. Three of the four patients were on multiple therapies for treatment of PH and/or COPD at the time they received the stem cell infusion. Variations in oxygen requirements and supplementation may be particularly confounding since three of the four patients had obstructive lung disease with associated PH. Although validated surrogate endpoints in assessing response to therapy remain a source of ongoing discussion, measurements such as spirometry, ECHO, six minute walk distance, WHO functional class have been validated to monitor disease course, but remain imperfect. (Hoeper 2005; Snow 2007; Aduen 2009)

If there were some benefit, it is unfortunate that it will remain inconclusive. Cases 1 and 3 had subjective improvement; however, there clinical scenario was complex as outlined above. Case 4's objective improvements are interesting but may represent concomitant therapies not disclosed in this uncontrolled setting. These cases present several challenging dilemmas for the clinician in this evolving area of science. Short of lung transplantation, there are generally no cures for the underlying pulmonary disease. In Cases 1, 3, and 4, we informed the patients that the only proven therapy for COPD/IPF in the setting of hypoxia was oxygen therapy. (Nocturnal Oxygen Therapy Trial Group 1980; Medical Research Council 1981) Nonetheless, these patients had a difficult time accepting more conventional treatment and instead sought experimental therapies.

The stem cell therapy raised the issue of unproven therapies to a new level as the patients personally paid approximately \$50,000 for the therapy that was administered outside the context of either a clinical or research setting. In addition, the therapy was pursued independently of our clinical recommendation or oversight. Also of interest in these particular cases, was the potential impact on the relationship between the physician and patient since the patients had pursued an unendorsed experimental therapy outside the

country. Although our stance on the experimental nature of stem cell therapy for pulmonary disease has always been clear, all of these patients researched, pursued and financed the therapy on their own accord. The clinician must be prepared for any potential conflict that may ensue if the patient seeks an experimental, unapproved therapy. In our practice, we maintain that such therapy should only be administered in the context of an approved research protocol. Nonetheless, we felt committed to the ongoing management of these patients regardless of their decision to seek unapproved stem cell infusion therapy.

Patient-Centered	Provider-Centered	Knowledge-Centered
End-stage disease generates desperate interest in unproven therapies	Limited time to discuss and counsel patients regarding unproven therapies	Conventional therapies are often of limited value in severe pulmonary disease
Patients may have strong desire to receive unproven therapies regardless of consequences	Brief, simplistic cautionary advice may be insufficient to dissuade the patient from seeking unproven therapy	Knowledge gap exists by definition with unproven therapies
Inability to distinguish between for-profit endeavors and academically-based clinical trials	Assessment of ethical, legal and professional nature of extra-mural practices often complex	Provision of unproven therapy in uncontrolled (non-research) manner precludes firm conclusions from results
Patient desires to maintain relationship with primary physician and to seek unconventional and/or unproven therapies	Physician must maintain objectivity as well as primary role as patient advocate and caregiver	Cooperative interaction and research between academic centers required to advance the science

Legend: Important challenges and limitations encountered in this series of 4 patients receiving stem cell infusion independent of your care.

Table 4. Illustrative Lessons

7. Conclusion

Stem cell therapy has emerged as an experimental therapy to potentially treat a number of diseases, including pulmonary disorders. Current ongoing safety and efficacy trials will likely add significantly to our current understanding of the field, with hopes of aiding in

future patient care. In a parallel fashion, patients are pursuing this form of therapy outside of controlled research trials. Such practices create significant challenges in evaluating efficacy and potentially stress the provider-patient relationship in unique ways (Table 4).

8. References

- Aduen JF, Castello R, Lazano MM, et al. An alternative echocardiographic method to estimate mean pulmonary artery pressure: diagnostic and clinical implications. J Am Soc Echocardiography 2009; 22:814-19.
- Alp S, Skrygan M, Schmidt WE, et al. Sildenafil improves hemodynamic parameters in COPD—an investigation of six patients. Pulm Pharmacol Ther 2006; 19:386–390
- Asahara T, Murohara T, Sullivan A, et al. Isolation of putative progenitor endothelial cells for angiogenesis. Science 1997;275:964–967.
- Hoeper MM, Markevych I, Spiekerkoetter E, et al. Goal-oriented treatment and combination therapy for pulmonary arterial hypertension. Eur Respir J. 2005; 26:858-863.
- Jais X, D'Armini AM, Jansa P, et al. Bosentan for treatment of inoperable chronic thromboembolic pulmonary hypertension: BENEFiT (Bosentan Effects in iNopErable Forms of chronic Thromboembolic pulmonary hypertension), a randomized, placebo-controlled trial. J Am Coll Cardiol 2008;52:2127-34.
- Nocturnal Oxygen Therapy Trial Group. Continuous or nocturnal oxygen therapy in hypoxemic chronic obstructive lung disease: a clinical trial. Annals of Internal Medicine 1980;93(3):391-8.
- Reichenberger F, Voswinckel R, Enke B, et al. Long-term treatment with sildenafil in chronic thromboembolic pulmonary hypertension. Eur Respir J 2007;30: 922-7
- Report of the Medical Research Council Working Party. Long-term domiciliary oxygen therapy in chronic hypoxic cor pulmonale complicating chronic bronchitis and emphysema. Lancet 1981;1:681-5.
- Ribeiro-Paes JT, Bilaqui A, et al. Unicentric study of cell therapy in COPD/Pulmonary Emphysema. International Journal of COPD. 2011;6:63-71.
- Simmoneau G, Robbins IM, Beghetti M, et al. Updated clinical classification of pulmonary hypertension. J Am Coll Cardiol 2009; 54:S43-54.
- Snow JL and Kawut SM. Surrogate end points in pulmonary arterial hypertension: assessing the response to therapy. Clin Chest Med 2007; 28:75-89.
- Wang XX, Zhang FR, Shang YP, et al. Transplantation of autologous endothelial progenitor cells may be beneficial in patients with idiopathic pulmonary arterial hypertension: a pilot randomized controlled trial. J Am Coll Cardiol. 2007;49:1566–1571.
- Weiss DJ, Kolls JK, Ortiz LA, Panoskaltsis-Mortari A, Prockop DJ. Stem cells and cell therapies in lung biology and lung diseases. Proc Am Thorac Soc. 2008 Jul 15;5(5):637-67.
- Yoon CH, Hur J, Park KW, et al. Synergistic neovascularization by mixed transplantation of early endothelial progenitor cells and late outgrowth endothelial cells: the role of

angiogenic cytokines and matrix metalloproteinases. Circulation 2005;112:1618–1627.





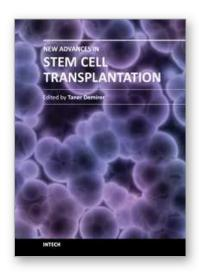

New Advances in Stem Cell Transplantation

Edited by Prof. Taner Demirer

ISBN 978-953-51-0013-3
Hard cover, 582 pages
Publisher InTech
Published online 24, February, 2012
Published in print edition February, 2012

This book documents the increased number of stem cell-related research, clinical applications, and views for the future. The book covers a wide range of issues in cell-based therapy and regenerative medicine, and includes clinical and preclinical chapters from the respected authors involved with stem cell studies and research from around the world. It complements and extends the basics of stem cell physiology, hematopoietic stem cells, issues related to clinical problems, tissue typing, cryopreservation, dendritic cells, mesenchymal cells, neuroscience, endovascular cells and other tissues. In addition, tissue engineering that employs novel methods with stem cells is explored. Clearly, the continued use of biomedical engineering will depend heavily on stem cells, and this book is well positioned to provide comprehensive coverage of these developments.

How to reference

In order to correctly reference this scholarly work, feel free to copy and paste the following:

Neal M. Patel and Charles D. Burger (2012). Autologous Stem Cell Infusion for Treatment of Pulmonary Disease, New Advances in Stem Cell Transplantation, Prof. Taner Demirer (Ed.), ISBN: 978-953-51-0013-3, InTech, Available from: http://www.intechopen.com/books/new-advances-in-stem-cell-transplantation/five-cases-of-autologous-stem-cell-infusion-for-treatment-of-pulmonary-disease



InTech Europe

University Campus STeP Ri Slavka Krautzeka 83/A 51000 Rijeka, Croatia Phone: +385 (51) 770 447

Fax: +385 (51) 686 166 www.intechopen.com

InTech China

Unit 405, Office Block, Hotel Equatorial Shanghai No.65, Yan An Road (West), Shanghai, 200040, China 中国上海市延安西路65号上海国际贵都大饭店办公楼405单元

Phone: +86-21-62489820 Fax: +86-21-62489821 © 2012 The Author(s). Licensee IntechOpen. This is an open access article distributed under the terms of the <u>Creative Commons Attribution 3.0</u> <u>License</u>, which permits unrestricted use, distribution, and reproduction in any medium, provided the original work is properly cited.



