

We are IntechOpen, the world's leading publisher of Open Access books Built by scientists, for scientists

4,800

Open access books available

122,000

International authors and editors

135M

Downloads

Our authors are among the

154

Countries delivered to

TOP 1%

most cited scientists

12.2%

Contributors from top 500 universities



WEB OF SCIENCE™

Selection of our books indexed in the Book Citation Index
in Web of Science™ Core Collection (BKCI)

Interested in publishing with us?
Contact book.department@intechopen.com

Numbers displayed above are based on latest data collected.

For more information visit www.intechopen.com



Oncological Considerations for Breast Reconstruction

Grant W. Carlson
Emory University School of Medicine, Winship Cancer Institute, Atlanta, GA,
USA

1. Introduction

Fifteen percent of women treated for breast cancer with total mastectomy receive immediate or early breast reconstruction [1, 2]. The percentage is higher in young women and those treated in tertiary care medical centers. Immediate breast reconstruction (IBR) has several advantages [3, 4]. It can prevent some of the negative psychological and emotional sequelae seen with mastectomy. The aesthetic results of immediate reconstruction are superior to those seen after delayed reconstruction. IBR also reduces hospital costs by reducing the number of procedures and length of hospitalization. Immediate breast reconstruction has the potential to impact the treatment of breast cancer. It could affect the delivery of adjuvant therapy and the detection and treatment of recurrent disease. Chemotherapy and radiation therapy could also impact the complication rates of reconstruction. The oncological considerations of breast reconstruction are outlined in this chapter.

2. Local recurrence after skin sparing and nipple sparing mastectomy

Women with breast cancer who undergo immediate breast reconstruction do not have a worse survival than those not undergoing breast reconstructions. A review of a large National Cancer Institute database of 51,702 breast cancer patients identified 8,645 (16.7%) who underwent immediate breast reconstruction [5]. Patients treated by mastectomy and IBR had a lower hazard of death (HR 0.62) compared to those treated by mastectomy alone ($p < 0.001$). The study was controlled for age, race, income, and tumor stage. Potential compounding factors like obesity, smoking, and underlying chronic disease were not accounted for.

Skin sparing mastectomy (SSM) has markedly improved the aesthetic results of immediate breast reconstruction (Figure 1). Preservation of the native skin envelope and the inframammary fold reduces the amount of tissue necessary for reconstruction [6]. Breast symmetry can often be achieved without operating on the contralateral breast and the periareolar incisions are inconspicuous in clothes.

There have been concerns that the skin, nipple and inframammary fold preservation reduce the effectiveness of total mastectomy. There is a large body of evidence that the local recurrences (LRs) after SSM are comparable to non-skin sparing mastectomy (Table 1) [7-9]. Care must be taken however, in patients with superficial cancers or diffuse DCIS to assure adequate surgical margins.



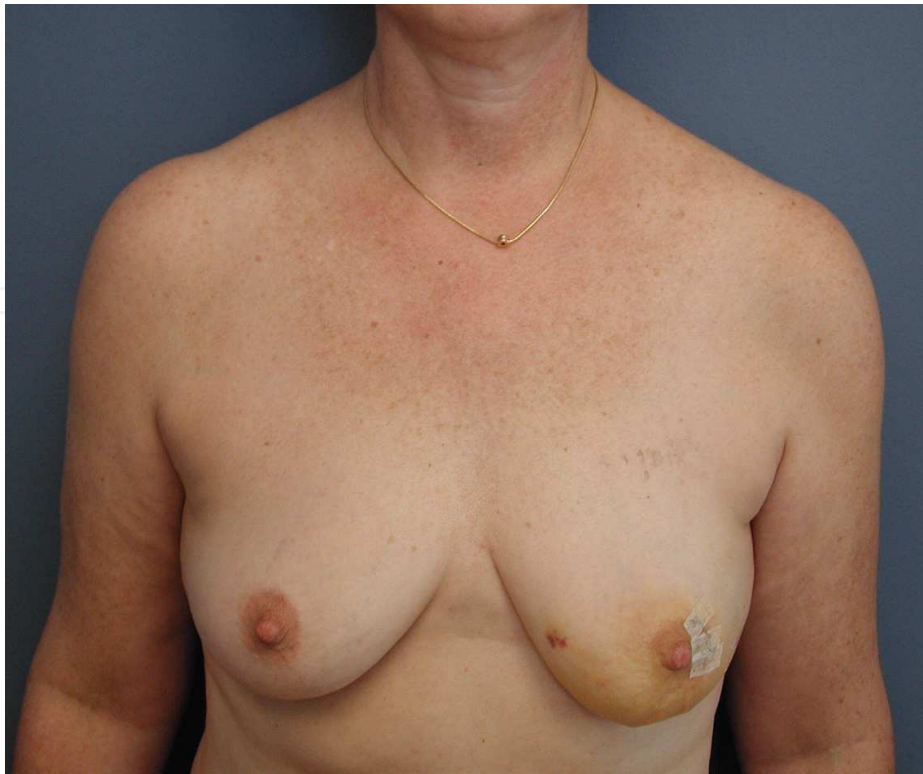

(a)



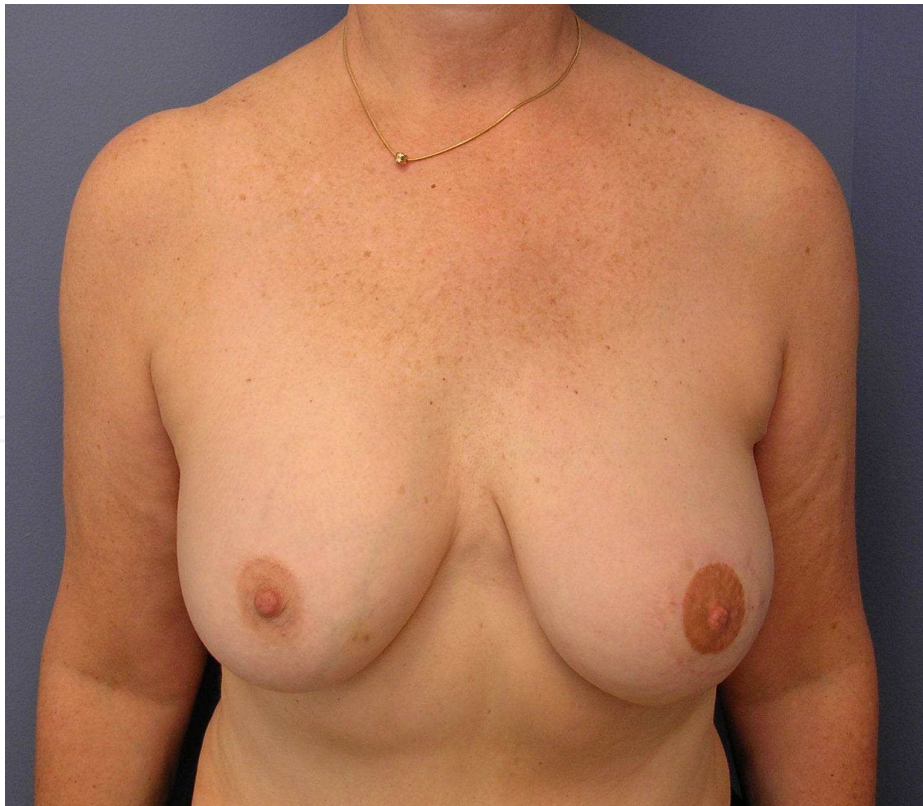

(b)

Fig. 1. (a) Preoperative photograph (b) Postoperative photograph after skin sparing mastectomy and TRAM flap reconstruction

<i>Author</i>	<i>Followup (Months)</i>	<i>SSM (N)</i>	<i>LR in SSM (%)</i>	<i>Non-SSM (N)</i>	<i>LR in Non-SSM (N)</i>
Newman [81]	50	437	6.2	437	7.4
Carlson [7]	41.3	187	4.8	84	9.5
Kroll [8]	72	114	7.0	40	7
Simmons [9]	15.6-32.4	77	3.9	154	3.2
Rivadeneira [82]	49	71	5.6	127	3.9
Medina-Franco [83]	73	176	4.5	-	-
Carlson [84]	64.6	565	5.5	-	-
Slavin [85]	44.8	51	3.9	-	-
Toth [86]	51.5	50	0	-	-
Spiegel [87]	117.6	221	4.5	-	-
Foster [88]	49.2	25	4.0	-	-

SSM skin sparing mastectomy

LR local recurrence

Non-SSM non skin sparing mastectomy

Table 1. Published series of local recurrence of breast cancer after skin sparing and non-skin sparing mastectomy

Nipple sparing mastectomy (NSM) is growing in popularity because of its perceived aesthetic benefits (Figure 2). Patient satisfaction with nipple-areolar reconstruction following SSM can be disappointing [10]. Data regarding the oncological safety of NSM is hampered by small sample size, varying indications and surgical techniques, and short follow-up (Table 2). There are limited oncological and reconstructive indications to perform NSM. Large tumors and those located in the central breast have an increased incidence of nipple involvement. Larger, more ptotic breasts are not good candidates for the procedure. Nipple elevation cannot be achieved without preservation of a dermoglandular pedicle which impacts the completeness of mastectomy. The ideal candidate for a NSM has small to moderate sized breasts with minimal ptosis.

3. Detection of local recurrence after breast reconstruction

The role of postreconstruction imaging after the treatment of breast cancer remains controversial. There is a paucity of data that addresses the issue and there no established guidelines [11]. The incidence of local recurrence of breast cancer is related to tumor stage. Most LRs after total mastectomy are in the skin and subcutaneous tissue and are readily detected by physical examination [12]. A flap or implant could potentially delay the discovery of chest wall recurrences.

Systemic relapse is not inevitable following local recurrence, especially after the treatment of DCIS [13, 14]. This argues that early detection of local recurrences may have a potential survival impact. All forms of mastectomy leave residual breast tissue. The differences are in terms of the microscopic breast tissue left behind in the skin and inframammary fold which are largely preserved after SSM. Torresan et al evaluated residual glandular tissue in the

skin flaps that would have been preserved after SSM [15]. They found that 60% contained residual glandular tissue and it correlated with skin flap thickness.



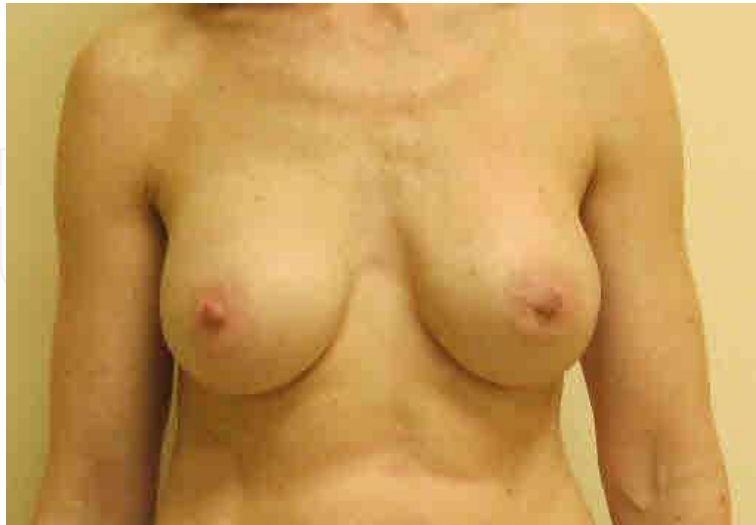

(a)



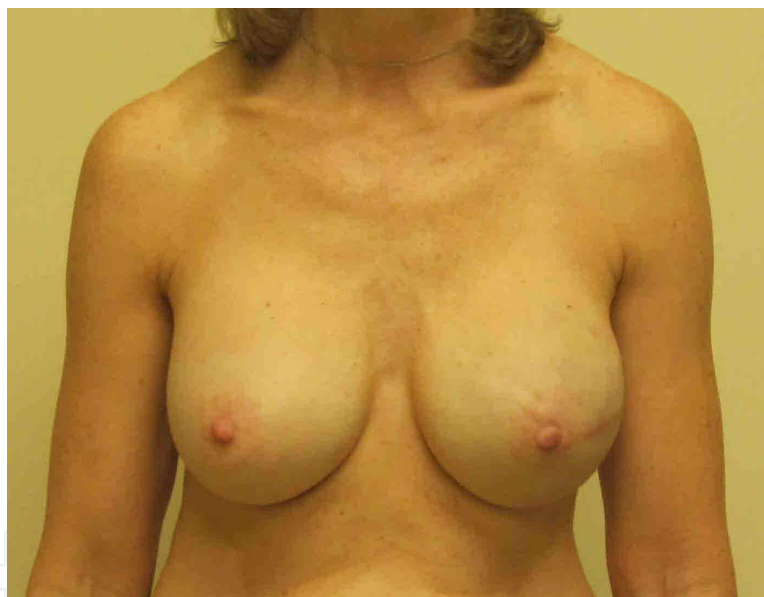

(b)

Fig. 2. (a) Preoperative photograph (b) Postoperative photograph after nipple sparing mastectomy and implant reconstruction

The completeness of mastectomy is important in the treatment of DCIS because most cases of recurrence represent unexcised residual disease. Several authors have reported LR of DCIS treated by SSM and IBR [13, 16, 17]. They found that the majority of LRs were invasive carcinomas. This suggests that postreconstruction mammography can have a role in the early detection of recurrences prior to the development of invasive carcinoma.

Physical examination of implant reconstruction is relatively easy. There is minimal soft tissue covering the implant except along the inframammary fold and in the axillary tail. Deep chest wall recurrences are extremely unlikely because the implants are placed in the

submuscular plane. Conventional mammographic evaluation has limited utility because the implants obscure soft tissue visualization. MRI, which has been used extensively to evaluate the integrity of silicone gel implants, may have a role in the selective surveillance after implant reconstruction [18-21].

Study	N	LR (%)	NAC Recurrence (%)	Follow-up (months)
Gerber [89]	60	6 (10)	1 (1)	101
Caruso [90]	50	6 (12)	1 (2)	66
Sacchini [91]	68	2 (2.9)	0 (0)	26.4
Voltura [92]	32	2 (6.3)	0 (0)	18
Benediktsson [93]	169	48 (28.4)	0 (0)	156
Kim [94]	152	3 (9.1)	2 (1.3)	60

Table 2. Local recurrences after nipple sparing mastectomy

The sensitivity of physical examination of autologous reconstruction is lower than that seen with implant reconstruction. Deep chest wall recurrences often avoid detection until symptoms develop. Autologous reconstruction causes less impairment of mammographic tissue visualization [22]. Benign mammographic findings after TRAM flap reconstruction include fat necrosis, lipid cysts, calcifications, lymph nodes, and epidermal inclusion cysts (Figure 3) [23]. Breast cancer recurrences in autologous tissue reconstruction are mammographically similar to that of primary tumors (Figure 4) [24, 25]. Proponents of surveillance mammography feel that screening breast cancer patients with autologous reconstructions can detect nonpalpable recurrences before clinical examination.

Helvie et al evaluated surveillance mammography in 113 patients after TRAM flap reconstruction [26]. Six patients underwent biopsy for suspicious mammographic findings and two local recurrences were detected. Two patients in the study group went on to develop recurrences that were detected by physical examination. There was one false-negative mammogram resulting in a sensitivity of 67% and specificity of 98% for surveillance mammography after TRAM flap reconstruction.

There is a paucity of data regarding the efficacy of MRI of the breast following autogenous breast reconstruction [27, 28]. Breast MRI has been shown to clearly delineate autogenous flaps from residual mammary adipose tissue. The absence of contrast medium uptake during breast MRI precludes recurrent carcinoma to a high probability. Fat necrosis in a TRAM flap will show early postoperative contrast enhancement but this resolves within six to twelve months. Rieber et al evaluated MRI of the breast in the follow-up of forty-one patients who had undergone autogenous tissue breast reconstruction [29]. MRI was able to distinguish flaps from surrounding residual breast tissue in all cases. It excluded disease recurrence in 4 patients with suspicious mammographic or sonographic findings. It returned false-positive findings in three cases.

The potential indications for postreconstruction imaging include patients with close surgical margins and patients with diffuse DCIS treated by SSM. Its routine use after autologous reconstruction after SSM for invasive carcinoma warrants further study. The low detection rate and specificity does not justify the routine use of MRI in the follow-up of patients

postreconstruction. MRI is most useful in patients with abnormal findings on physical examination or mammography and ultrasound. It is also helpful to delineate the extent of local disease recurrence.



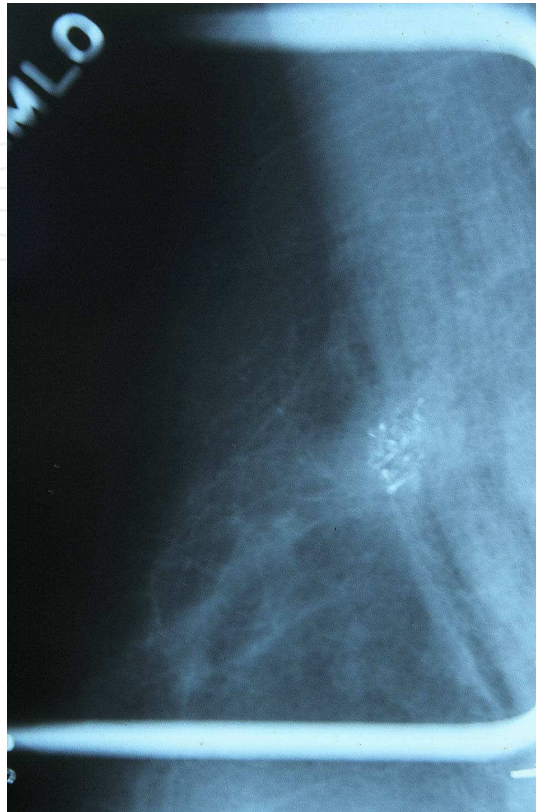

Fig. 3. Mammographic appearance of fat necrosis in a TRAM flap reconstruction

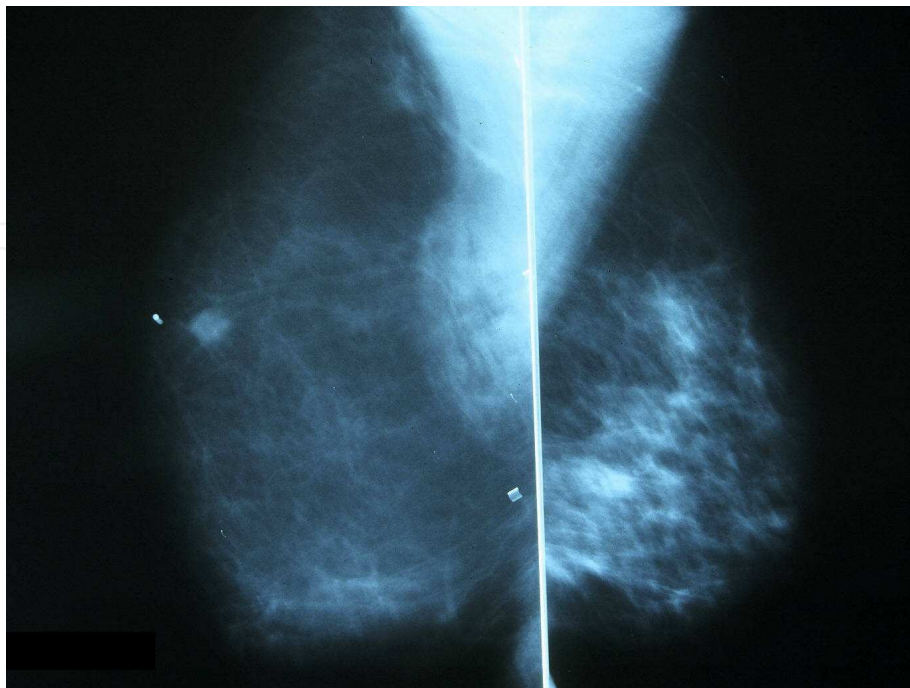

Fig. 4. Mammographic appearance of local recurrence in TRAM flap (L), opposite breast (R)

4. Breast reconstruction and adjuvant therapy

4.1 Chemotherapy

There are concerns that immediate breast reconstruction may delay the administration of adjuvant chemotherapy. A survey of 376 consultant breast surgeons in the United Kingdom and Ireland found that the majority (57%) preferred delayed reconstruction because of these concerns [30]. Breast reconstruction does have a high complication rate especially in patients who are obese, smoke tobacco, or have a history of chest wall irradiation. Alderman et al performed a multi-institutional study of complication rates after tissue expander or TRAM flap reconstruction [31]. They reported a 52% complication rate, with major complications occurring in 30% of patients.

It seems logical that the high complication rate of IBR could potentially delay the administration of adjuvant therapy. Studies comparing onset of chemotherapy after IBR and control group treated with mastectomy alone have failed to show significant differences [32-35]. Alderman et al performed a multi-institutional cohort study of 3643 breast cancer patients [35]. They found that IBR did not lead to an omission of adjuvant chemotherapy but was associated with a modest delay in initiating treatment. Wound complications after IBR must be treated aggressively to remove necrotic, potentially infected tissue. Patients with clean, open wounds can receive chemotherapy with minimal compromise in wound healing. These patients must be followed closely detect early signs of infection.

Patients with locally advanced, Stage III breast cancer are generally treated with chemotherapy followed by total mastectomy and adjuvant radiation. The five-year survival is 50%-80%, and patients with a poor response to chemotherapy have an especially bad prognosis. It may be preferable to delay reconstruction until after mastectomy and adjuvant radiation in these patients. This avoids the potential problems with radiation delivery and the adverse effects of postmastectomy radiation therapy on immediate reconstruction. These issues will be discussed in detail later in the chapter.

Neo-adjuvant chemotherapy may impact the complication rate of immediate breast reconstruction and delay adjuvant radiation. Mitchem et al evaluated the impact of neo-adjuvant chemotherapy on tissue expander reconstruction [36]. Eleven (32%) of 34 expanders required removal with infection accounting for 82% of implant losses. Deutsch et al reported a 55% complication rate in 31 patients after immediate TRAM flap reconstruction who received neo-adjuvant chemotherapy [37]. Six percent had a delay in resumption of chemotherapy because of complications. Sultan et al found a 14% complication rate in 21 patients who received neo-adjuvant chemotherapy and underwent IBR [38]. The mean interval between surgery and resumption of chemotherapy was 19 days and there was no delay in any patients. Mehrara et al found that neo-adjuvant chemotherapy was an independent predictor of overall complications in free flap breast reconstruction [39]. Zweifel-Schlatter et al compared 47 patients undergoing immediate free flap breast reconstruction after neo-adjuvant chemotherapy with 52 patients who did not receive preoperative therapy and found no delay in beginning adjuvant therapy [40].

4.2 Radiation therapy

Postmastectomy radiotherapy (PMRT) is increasing utilized in the adjuvant treatment of breast cancer. The current recommendations for PMRT include patients with 4 or more

positive axillary lymph nodes, locally advanced cancer, tumors 5 cm. or larger and positive margins. It is considered for medial quadrant tumors, tumors with lymphovascular invasion, and in patients with 1-3 metastatic lymph nodes. Two randomized trials have shown a survival benefit for post-mastectomy radiotherapy in patients with 1-3 metastatic lymph nodes [41, 42]. These studies were criticized because of high rate of regional failure in the non-irradiated group which was felt the result of inadequate axillary surgery and the use of non-anthracycline based chemotherapy. A survey of radiation oncologists found that only 58% would use PMRT in patients with 1-3 metastatic lymph nodes but 95% would recommend it for patients with 4 or more metastatic nodes [43].

There are technical problems related to irradiation of the reconstructed breast. Distortion of the chest wall anatomy means that radiotherapy portals need to be modified. The treatment is more difficult, particularly irradiating the internal mammary lymph nodes. This may result changing the depth of tangential fields resulting in increased volume of irradiated lung or heart. Motwani et al examined the effect of immediate autologous breast reconstruction on the technical delivery of PMRT [44]. Two radiation oncologists reviewed radiotherapy plans in 110 patients. These were compared to matched controls that had mastectomy alone. A scoring system was used that evaluated chest wall coverage, treatment of the internal mammary lymph node chain, minimization of lung exposure, and avoidance of the heart. They found that 52% of the immediate reconstruction patients had compromise of their radiotherapy plans compared to 7% of controls. If coverage of the internal mammary lymph nodes was eliminated, 23% of the IBR group had compromised plans. M.D. Anderson Cancer Center recommends deflating tissue expanders prior to the administration of PMRT to overcome potential dosimetry compromise [45]. Most institutions feel that the potential interference of breast implants with can overcome with alteration in treatment planning.

Radiation therapy has a negative impact on all forms of breast reconstruction. A meta-analysis of over 1,000 patients showed that patients undergoing PMRT and breast reconstruction were more likely to suffer morbidity compared to patients not receiving PMRT [46]. It also showed that autologous reconstruction was associated with less morbidity than implant reconstruction when PMRT was administered. There are three clinical scenarios that are encountered: immediate reconstruction in patients, who have received preoperative radiation, delayed reconstruction after PMRT, and immediate reconstruction in patients who will receive PMRT. Berry et al, reviewed 1037 cases of immediate breast reconstruction (expander 559 and autologous 478) [47]. Radiation whether administered preoperatively or postoperatively significantly increased the complication rate in expander reconstruction but had no significant impact on autologous reconstruction.

Chest wall irradiation after expander / implant reconstructions results in an increase incidence of capsular contraction and implant exposure. Because of this, many authors feel that implant reconstruction is contraindicated when postmastectomy radiation is planned. Krueger et al performed a prospective evaluation of tissue expander reconstruction in 81 patients, including 19 patients who received radiation [48]. Patients receiving radiation had a two fold increase in complications ($p=0.006$) and a four fold increase in reconstruction failure ($p=0.005$). The addition of autologous tissue such as the latissimus flap may reduce the risk of complications seen with the use of implants in the setting of radiation [49].

Radiation also has a deleterious effect on TRAM flap reconstruction as evidenced by increased incidence of fibrosis, fat necrosis, and revisional surgery [50-52]. There is an unpredictable volume, contour, and symmetry loss that is seen with pedicled TRAM flaps, free TRAM flaps, and DIEP flaps. Tran et al reviewed the M.D. Anderson Cancer Center experience of TRAM flap irradiation [52]. The review included 41 TRAM flaps (free TRAM 32, pedicled TRAM 9). Ten patients (24%) required an additional flap to correct radiation induced contracture. Nine patients (22%) maintained normal breast volume and palpable fat necrosis was noted in 34% of flaps. The paper by Rogers and Allen has demonstrated similar deleterious effects of radiation on DIEP flap reconstruction [51]. They reported a 23.3% incidence of fat necrosis in the radiated group vs. 0% incidence in the control group. Radiation fibrosis was seen in 56.7% of cases with 5 (16.7%) requiring surgical revision.

5. The treatment of local recurrence after breast reconstruction

Surgical options following LR after breast reconstruction depend on the location and number of metastatic deposits and previous treatment. Imaging of the reconstructed breast and body scans are necessary to delineate the extent of tumor involvement (Figure 4). Isolated local recurrences can be treated with removal of as much reconstructed tissue as necessary to achieve negative margins. Adjuvant chest wall radiation is usually administered (Figure 5).

In cases of implant reconstruction, it may be necessary to remove a portion of the implant capsule necessitating implant removal in some cases [53]. Howard et al reviewed 16 cases of LR after TRAM flap reconstruction [54]. Eight recurrences occurred in the skin and were detected on physical examination. Eight recurrences occurred in the chest wall and were symptomatic, being detected on physical examination or diagnostic imaging. Twelve were felt amenable to surgical resection and three required removal of the entire TRAM flap.

6. Oncological considerations in partial mastectomy reconstruction

Oncoplastic surgery combines the principles of oncologic surgery (breast conserving therapy) and plastic surgery (breast reconstruction). It has the potential for better tumor free margins and enhancement of the cosmetic outcome [55]. Reconstruction can be performed via parenchymal rearrangement or volume replacement with local or distant flaps [56, 57].

Studies suggest these techniques are associated with low local recurrence but the long term oncological safety of these procedures is not clearly defined [58]. Young patients, especially those with diffuse high grade DCIS; do not appear to be good candidates because of the increase in margin involvement and LR. Follow-up mammographic evaluation does not appear to be significantly impacted by onco-plastic reconstruction.

6.1 Sentinel lymph node biopsy and breast reconstruction

Sentinel lymph node biopsy has replaced axillary dissection as the standard of care for axillary node sampling. The sensitivity of intraoperative pathological SLN analysis is 68%-91% [59-61]. It is related to the size of the metastatic deposits which is related to tumor size. False negative intraoperative diagnoses of sentinel lymph node metastases present unique problems in breast cancer patients after immediate breast reconstruction. The standard of

care for patients with tumor positive SLNs is a completion axillary lymph node dissection. This procedure can be technically demanding if a latissimus dorsi flap reconstruction has been performed or the thoracodorsal vessels have been used for microvascular reconstruction [62]. Fortunately, the internal mammary vessels have become the vessels of choice for microsurgical breast reconstruction. They are easier to access and permit early postoperative arm mobilization without risk of injury to the flap vascular pedicle. Vessel location facilitates placement and the latissimus dorsi muscle blood supply is preserved if salvage surgery is necessary. Internal mammary lymph nodes can sometimes be encountered at the time of vessel dissection [63]. Involvement of these lymph nodes has prognostic significance and should be biopsied when they are discovered.



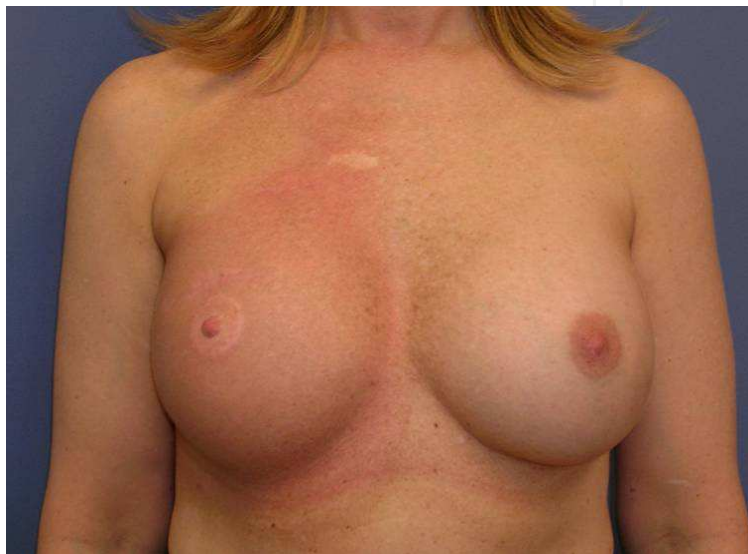

(a)



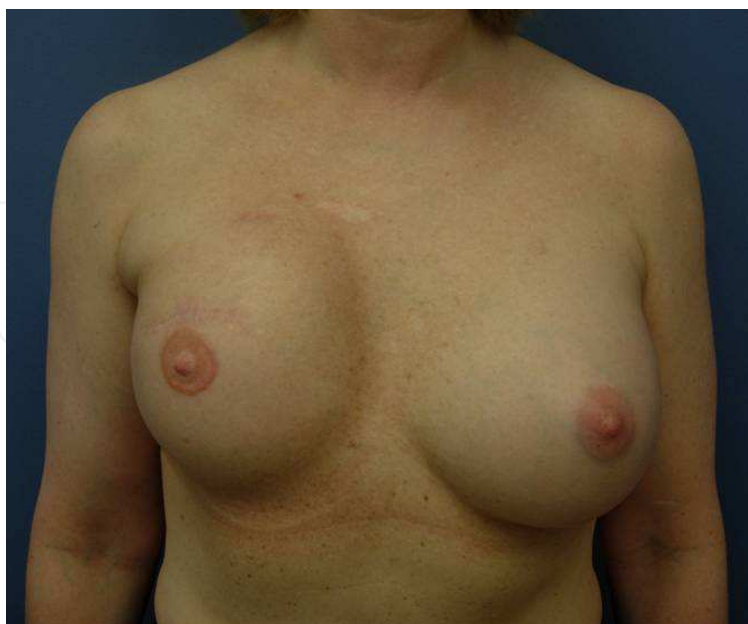

(b)

Fig. 5. (a) Photograph tissue expander reconstruction of the right breast immediately after completing radiation (b) Appearance 12 months after completing radiation

A few studies have suggested SLN biopsy prior to mastectomy and IBR to avoid potential complications seen with PMRT [64-66]. This could facilitate decision making regarding immediate breast reconstruction and avoid a second operation in cases of FNG SLN biopsies. McGuire et al found that SLN biopsy before mastectomy and IBR changed the operative strategy in 62% of patients [67].

7. Contralateral prophylactic mastectomy

More women are choosing to have a contralateral prophylactic mastectomy (CPM) at the time of treatment of their unilateral breast cancer. Tuttle et al used SEER data to evaluate the treatment of unilateral breast cancer from 1998-2003 [68]. They found the rate of CPM in women undergoing total mastectomy more than doubled in the six year period. The use of CPM is associated with younger patient age, a family history of breast cancer, the use of immediate breast reconstruction, the use of breast MRI at the time of diagnosis, non-invasive histology, and prior attempts at breast conservation [68-73].

Contralateral prophylactic mastectomy at the time of total mastectomy and IBR has two main advantages: it reduces the risk of developing a new cancer and it facilitates breast reconstruction. Women with unilateral breast cancer have an increased risk of developing a second cancer in the contralateral breast. The annual incidence of new breast cancer has been reported to be 0.7% - 1.8% [74-76]. Adjuvant hormonal therapy has been shown to reduce this risk. Despite the high incidence of cancer development, most patients will not experience a survival benefit from a CPM. The risk of systemic metastases from the index cancer exceeds the risk of contralateral cancers, which tend to be lower in stage. Younger women with stage I and II estrogen receptor negative cancer have been shown to benefit from CPM [70].

The Society of Surgical Oncology updated their position statement on prophylactic mastectomy in 2007 [77]. It detailed potential indications in patients with current or previous diagnosis of breast cancer to include:

- Patients at high risk of contralateral breast cancer (BRCA mutation, strong family history)
- Patients with mammographically dense breasts or those with diffuse indeterminate microcalcifications
- Patients with unilateral breast cancer treated by total mastectomy and IBR who desire improved symmetry or have a desire for bilateral reconstruction

A CPM and bilateral reconstruction is especially useful in cases of implant based reconstruction (Figure 6). The contralateral breast frequently requires remedial surgery to achieve symmetry with an implant reconstructed breast. Clough et al found that the cosmetic outcome of unilateral implant reconstruction deteriorated with time [78]. They attributed this asymmetry largely to ptosis of the native breast seen with aging. Bilateral reconstruction would prevent this asymmetry development.

The majority of women are satisfied with their decision to undergo CPM [79]. The most common reasons for regret appear to be poor cosmetic outcome and a diminished sense of sexuality [80].



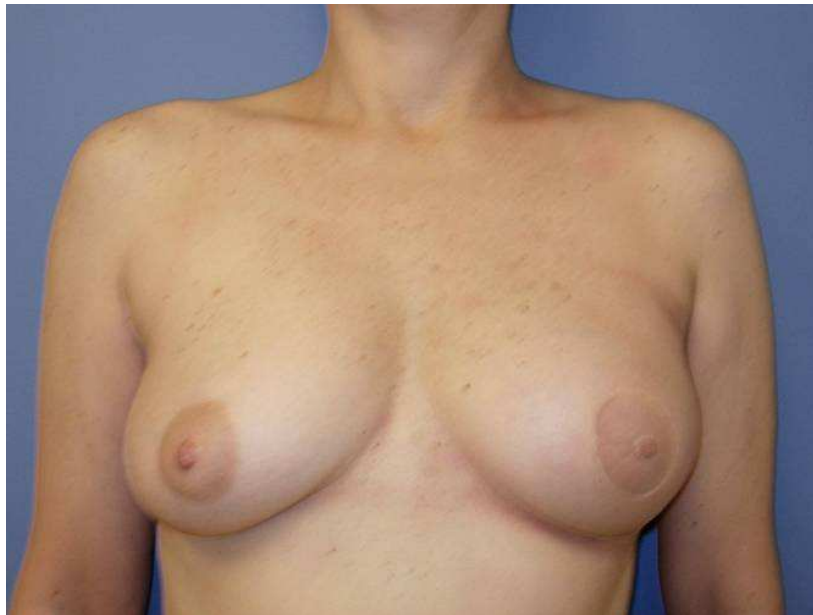

(a)



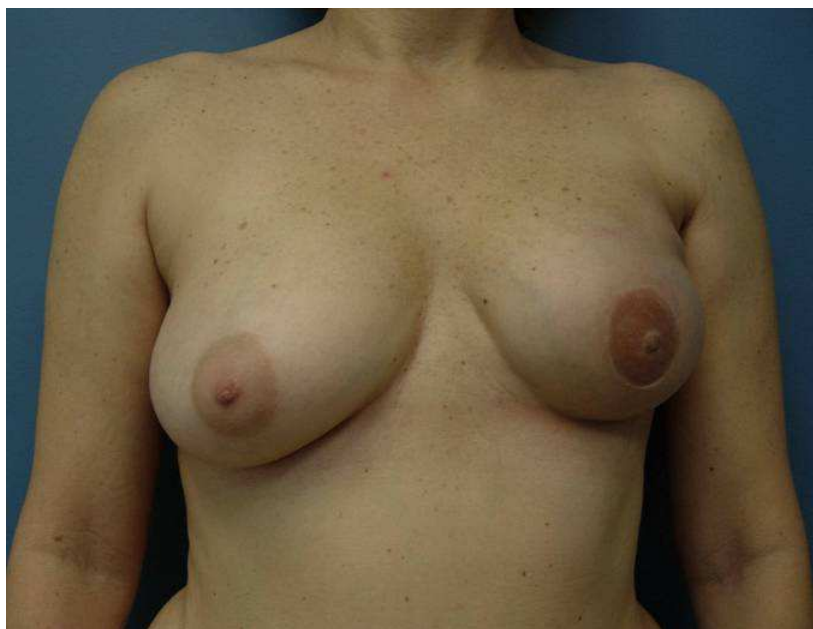

(b)

Fig. 6. (a) Photograph after left TRAM flap reconstruction (b) Appearance 12 months after completing radiation.

8. References

- [1] Alderman, AK, McMahon, L, Jr., and Wilkins, EG, *The national utilization of immediate and early delayed breast reconstruction and the effect of sociodemographic factors. Plast Reconstr Surg*, 2003. 111(2): p. 695-703; discussion 704-5.
- [2] Polednak, AP, *How frequent is postmastectomy breast reconstructive surgery? A study linking two statewide databases. Plast Reconstr Surg*, 2001. 108(1): p. 73-7.

- [3] DeBono, R, Thompson, A, and Stevenson, JH, *Immediate versus delayed free TRAM breast reconstruction: an analysis of perioperative factors and complications*. *Br J Plast Surg*, 2002. 55(2): p. 111-6.
- [4] Schain, WS, Wellisch, DK, Pasnau, RO, et al., *The sooner the better: a study of psychological factors in women undergoing immediate versus delayed breast reconstruction*. *Am J Psychiatry*, 1985. 142(1): p. 40-6.
- [5] Agarwal, S, Liu, JH, Crisera, CA, et al., *Survival in breast cancer patients undergoing immediate breast reconstruction*. *Breast J*, 2010. 16(5): p. 503-9.
- [6] Carlson, GW, *Skin sparing mastectomy: anatomic and technical considerations*. *Am Surg*, 1996. 62(2): p. 151-5.
- [7] Carlson, GW, Bostwick, J, 3rd, Styblo, TM, et al., *Skin-sparing mastectomy. Oncologic and reconstructive considerations*. *Ann Surg*, 1997. 225(5): p. 570-5; discussion 575-8.
- [8] Kroll, SS, Khoo, A, Singletary, SE, et al., *Local recurrence risk after skin-sparing and conventional mastectomy: a 6-year follow-up*. *Plast Reconstr Surg*, 1999. 104(2): p. 421-5.
- [9] Simmons, RM, Fish, SK, Gayle, L, et al., *Local and distant recurrence rates in skin-sparing mastectomies compared with non-skin-sparing mastectomies*. *Ann Surg Oncol*, 1999. 6(7): p. 676-81.
- [10] Zhong, T, Antony, A, and Cordeiro, P, *Surgical outcomes and nipple projection using the modified skate flap for nipple-areolar reconstruction in a series of 422 implant reconstructions*. *Ann Plast Surg*, 2009. 62(5): p. 591-5.
- [11] Barnsley, GP, Grunfeld, E, Coyle, D, et al., *Surveillance mammography following the treatment of primary breast cancer with breast reconstruction: a systematic review*. *Plast Reconstr Surg*, 2007. 120(5): p. 1125-32.
- [12] Langstein, HN, Cheng, MH, Singletary, SE, et al., *Breast cancer recurrence after immediate reconstruction: patterns and significance*. *Plast Reconstr Surg*, 2003. 111(2): p. 712-20; discussion 721-2.
- [13] Carlson, GW, Page, A, Johnson, E, et al., *Local recurrence of ductal carcinoma in situ after skin-sparing mastectomy*. *J Am Coll Surg*, 2007. 204(5): p. 1074-8; discussion 1078-80.
- [14] Carlson, GW, Styblo, TM, Lyles, RH, et al., *Local recurrence after skin-sparing mastectomy: tumor biology or surgical conservatism?* *Ann Surg Oncol*, 2003. 10(2): p. 108-12.
- [15] Torresan, RZ, dos Santos, CC, Okamura, H, et al., *Evaluation of residual glandular tissue after skin-sparing mastectomies*. *Ann Surg Oncol*, 2005. 12(12): p. 1037-44.
- [16] Rubio, IT, Mirza, N, Sahin, AA, et al., *Role of specimen radiography in patients treated with skin-sparing mastectomy for ductal carcinoma in situ of the breast*. *Ann Surg Oncol*, 2000. 7(7): p. 544-8.
- [17] Slavin, SA, Love, SM, and Goldwyn, RM, *Recurrent breast cancer following immediate reconstruction with myocutaneous flaps*. *Plast Reconstr Surg*, 1994. 93(6): p. 1191-204; discussion 1205-7.
- [18] Bone, B, Aspelin, P, Isberg, B, et al., *Contrast-enhanced MR imaging of the breast in patients with breast implants after cancer surgery*. *Acta Radiol*, 1995. 36(2): p. 111-6.
- [19] Gorczyca, DP, Sinha, S, Ahn, CY, et al., *Silicone breast implants in vivo: MR imaging*. *Radiology*, 1992. 185(2): p. 407-10.
- [20] Harms, SE, Flamig, DP, Evans, WP, et al., *MR imaging of the breast: current status and future potential*. *AJR Am J Roentgenol*, 1994. 163(5): p. 1039-47.

- [21] Heywang, SH, Hilbertz, T, Beck, R, et al., *Gd-DTPA enhanced MR imaging of the breast in patients with postoperative scarring and silicon implants*. *J Comput Assist Tomogr*, 1990. 14(3): p. 348-56.
- [22] Lindbichler, F, Hoflehner, H, Schmidt, F, et al., *Comparison of mammographic image quality in various methods of reconstructive breast surgery*. *Eur Radiol*, 1996. 6(6): p. 925-8.
- [23] Hogge, JP, Robinson, RE, Magnant, CM, et al., *The mammographic spectrum of fat necrosis of the breast*. *Radiographics*, 1995. 15(6): p. 1347-56.
- [24] Eidelman, Y, Liebling, RW, Buchbinder, S, et al., *Mammography in the evaluation of masses in breasts reconstructed with TRAM flaps*. *Ann Plast Surg*, 1998. 41(3): p. 229-33.
- [25] Helvie, MA, Wilson, TE, Roubidoux, MA, et al., *Mammographic appearance of recurrent breast carcinoma in six patients with TRAM flap breast reconstructions*. *Radiology*, 1998. 209(3): p. 711-5.
- [26] Helvie, MA, Bailey, JE, Roubidoux, MA, et al., *Mammographic screening of TRAM flap breast reconstructions for detection of nonpalpable recurrent cancer*. *Radiology*, 2002. 224(1): p. 211-6.
- [27] Ahn, CY, Narayanan, K, Gorczyca, DP, et al., *Evaluation of autogenous tissue breast reconstruction using MRI*. *Plast Reconstr Surg*, 1995. 95(1): p. 70-6.
- [28] Kurtz, B, Audretsch, W, Rezai, M, et al., *[Initial experiences with MR-mammography in after-care following surgical flap treatment of breast carcinoma]*. *Rofo Fortschr Geb Rontgenstr Neuen Bildgeb Verfah*, 1996. 164(4): p. 295- 300.
- [29] Rieber, A, Schramm, K, Helms, G, et al., *Breast-conserving surgery and autogenous tissue reconstruction in patients with breast cancer: efficacy of MRI of the breast in the detection of recurrent disease*. *Eur Radiol*, 2003. 13(4): p. 780-7.
- [30] Callaghan, CJ, Couto, E, Kerin, MJ, et al., *Breast reconstruction in the United Kingdom and Ireland*. *Br J Surg*, 2002. 89(3): p. 335-40.
- [31] Alderman, AK, Wilkins, EG, Kim, HM, et al., *Complications in postmastectomy breast reconstruction: two-year results of the Michigan Breast Reconstruction Outcome Study*. *Plast Reconstr Surg*, 2002. 109(7): p. 2265-74.
- [32] Allweis, TM, Boisvert, ME, Otero, SE, et al., *Immediate reconstruction after mastectomy for breast cancer does not prolong the time to starting adjuvant chemotherapy*. *Am J Surg*, 2002. 183(3): p. 218-21.
- [33] Caffo, O, Cazzolli, D, Scalet, A, et al., *Concurrent adjuvant chemotherapy and immediate breast reconstruction with skin expanders after mastectomy for breast cancer*. *Breast Cancer Res Treat*, 2000. 60(3): p. 267-75.
- [34] Taylor, CW, Horgan, K, and Dodwell, D, *Oncological aspects of breast reconstruction*. *Breast*, 2005. 14(2): p. 118-30.
- [35] Alderman, AK, Collins, ED, Schott, A, et al., *The impact of breast reconstruction on the delivery of chemotherapy*. *Cancer*, 2010. 116(7): p. 1791-800.
- [36] Mitchem, J, Herrmann, D, Margenthaler, JA, et al., *Impact of neoadjuvant chemotherapy on rate of tissue expander/implant loss and progression to successful breast reconstruction following mastectomy*. *Am J Surg*, 2008. 196(4): p. 519-22.
- [37] Deutsch, MF, Smith, M, Wang, B, et al., *Immediate breast reconstruction with the TRAM flap after neoadjuvant therapy*. *Ann Plast Surg*, 1999. 42(3): p. 240-4.
- [38] Sultan, MR, Smith, ML, Estabrook, A, et al., *Immediate breast reconstruction in patients with locally advanced disease*. *Ann Plast Surg*, 1997. 38(4): p. 345-9; discussion 350-1.

- [39] Mehrara, BJ, Santoro, TD, Arcilla, E, et al., *Complications after microvascular breast reconstruction: experience with 1195 flaps*. *Plast Reconstr Surg*, 2006. 118(5): p. 1100-9; discussion 1110-1.
- [40] Zweifel-Schlatter, M, Darhouse, N, Roblin, P, et al., *Immediate microvascular breast reconstruction after neoadjuvant chemotherapy: complication rates and effect on start of adjuvant treatment*. *Ann Surg Oncol*, 2010. 17(11): p. 2945-50.
- [41] Ragaz, J, Jackson, SM, Le, N, et al., *Adjuvant radiotherapy and chemotherapy in node-positive premenopausal women with breast cancer [see comments]*. *N Engl J Med*, 1997. 337(14): p. 956-62.
- [42] Overgaard, M, Hansen, PS, Overgaard, J, et al., *Postoperative radiotherapy in high-risk premenopausal women with breast cancer who receive adjuvant chemotherapy. Danish Breast Cancer Cooperative Group 82b Trial [see comments]*. *N Engl J Med*, 1997. 337(14): p. 949-55.
- [43] Ceilley, E, Jagsi, R, Goldberg, S, et al., *Radiotherapy for invasive breast cancer in North America and Europe: results of a survey*. *Int J Radiat Oncol Biol Phys*, 2005. 61(2): p. 365-73.
- [44] Motwani, SB, Strom, EA, Schechter, NR, et al., *The impact of immediate breast reconstruction on the technical delivery of postmastectomy radiotherapy*. *Int J Radiat Oncol Biol Phys*, 2006. 66(1): p. 76-82.
- [45] Kronowitz, SJ, Hunt, KK, Kuerer, HM, et al., *Delayed-immediate breast reconstruction*. *Plast Reconstr Surg*, 2004. 113(6): p. 1617-28.
- [46] Barry, M and Kell, MR, *Radiotherapy and breast reconstruction: a meta-analysis*. *Breast Cancer Res Treat*, 2011. 127(1): p. 15-22.
- [47] Berry, T, Brooks, S, Sydow, N, et al., *Complication rates of radiation on tissue expander and autologous tissue breast reconstruction*. *Ann Surg Oncol*. 17 Suppl 3: p. 202-10.
- [48] Krueger, EA, Wilkins, EG, Strawderman, M, et al., *Complications and patient satisfaction following expander/implant breast reconstruction with and without radiotherapy*. *Int J Radiat Oncol Biol Phys*, 2001. 49(3): p. 713-21.
- [49] Chang, DW, Barnea, Y, and Robb, GL, *Effects of an autologous flap combined with an implant for breast reconstruction: an evaluation of 1000 consecutive reconstructions of previously irradiated breasts*. *Plast Reconstr Surg*, 2008. 122(2): p. 356-62.
- [50] Carlson, GW, Page, AL, Peters, K, et al., *Effects of radiation therapy on pedicled transverse rectus abdominis myocutaneous flap breast reconstruction*. *Ann Plast Surg*, 2008. 60(5): p. 568-72.
- [51] Rogers, NE and Allen, RJ, *Radiation effects on breast reconstruction with the deep inferior epigastric perforator flap*. *Plast Reconstr Surg*, 2002. 109(6): p. 1919-24; discussion 1925-6.
- [52] Tran, NV, Evans, GR, Kroll, SS, et al., *Postoperative adjuvant irradiation: effects on transverse rectus abdominis muscle flap breast reconstruction*. *Plast Reconstr Surg*, 2000. 106(2): p. 313-7; discussion 318-20.
- [53] McCarthy, CM, Pusic, AL, Sclafani, L, et al., *Breast cancer recurrence following prosthetic, postmastectomy reconstruction: incidence, detection, and treatment*. *Plast Reconstr Surg*, 2008. 121(2): p. 381-8.
- [54] Howard, MA, Polo, K, Pusic, AL, et al., *Breast cancer local recurrence after mastectomy and TRAM flap reconstruction: incidence and treatment options*. *Plast Reconstr Surg*, 2006. 117(5): p. 1381-6.

- [55] Clough, KB, Thomas, SS, Fitoussi, AD, et al., *Reconstruction after conservative treatment for breast cancer: cosmetic sequelae classification revisited*. *Plast Reconstr Surg*, 2004. 114(7): p. 1743-53.
- [56] Clough, KB, Kroll, SS, and Audretsch, W, *An approach to the repair of partial mastectomy defects*. *Plast Reconstr Surg*, 1999. 104(2): p. 409-20.
- [57] Kat, CC, Darcy, CM, O'Donoghue, JM, et al., *The use of the latissimus dorsi musculocutaneous flap for immediate correction of the deformity resulting from breast conservation surgery*. *Br J Plast Surg*, 1999. 52(2): p. 99-103.
- [58] Asgeirsson, KS, Rasheed, T, McCulley, SJ, et al., *Oncological and cosmetic outcomes of oncoplastic breast conserving surgery*. *Eur J Surg Oncol*, 2005. 31(8): p. 817-23.
- [59] Chao, C, Wong, SL, Ackermann, D, et al., *Utility of intraoperative frozen section analysis of sentinel lymph nodes in breast cancer*. *Am J Surg*, 2001. 182(6): p. 609-15.
- [60] Dupont, EL, Kuhn, MA, McCann, C, et al., *The role of sentinel lymph node biopsy in women undergoing prophylactic mastectomy*. *Am J Surg*, 2000. 180(4): p. 274-7.
- [61] Khalifa, K, Pereira, B, Thomas, VA, et al., *The accuracy of intraoperative frozen section analysis of the sentinel lymph nodes during breast cancer surgery*. *Int J Fertil Womens Med*, 2004. 49(5): p. 208-11.
- [62] Kronowitz, SJ, Chang, DW, Robb, GL, et al., *Implications of axillary sentinel lymph node biopsy in immediate autologous breast reconstruction*. *Plast Reconstr Surg*, 2002. 109(6): p. 1888-96.
- [63] Hofer, SO, Rakhorst, HA, Mureau, MA, et al., *Pathological internal mammary lymph nodes in secondary and tertiary deep inferior epigastric perforator flap breast reconstructions*. *Ann Plast Surg*, 2005. 55(6): p. 583-6.
- [64] Brady, B, Fant, J, Jones, R, et al., *Sentinel lymph node biopsy followed by delayed mastectomy and reconstruction*. *Am J Surg*, 2003. 185(2): p. 114-7.
- [65] Klauber-Demore, N, Calvo, BF, Hultman, CS, et al., *Staged sentinel lymph node biopsy before mastectomy facilitates surgical planning for breast cancer patients*. *Am J Surg*, 2005. 190(4): p. 595-7.
- [66] Schrenk, P, Woelfl, S, Bogner, S, et al., *The use of sentinel node biopsy in breast cancer patients undergoing skin sparing mastectomy and immediate autologous reconstruction*. *Plast Reconstr Surg*, 2005. 116(5): p. 1278-86.
- [67] McGuire, K, Rosenberg, AL, Showalter, S, et al., *Timing of sentinel lymph node biopsy and reconstruction for patients undergoing mastectomy*. *Ann Plast Surg*, 2007. 59(4): p. 359-63.
- [68] Tuttle, TM, Habermann, EB, Grund, EH, et al., *Increasing use of contralateral prophylactic mastectomy for breast cancer patients: a trend toward more aggressive surgical treatment*. *J Clin Oncol*, 2007. 25(33): p. 5203-9.
- [69] Arrington, AK, Jarosek, SL, Virnig, BA, et al., *Patient and surgeon characteristics associated with increased use of contralateral prophylactic mastectomy in patients with breast cancer*. *Ann Surg Oncol*, 2009. 16(10): p. 2697-704.
- [70] Bedrosian, I, Hu, CY, and Chang, GJ, *Population-based study of contralateral prophylactic mastectomy and survival outcomes of breast cancer patients*. *J Natl Cancer Inst*. 102(6): p. 401-9.
- [71] Jones, NB, Wilson, J, Kotur, L, et al., *Contralateral prophylactic mastectomy for unilateral breast cancer: an increasing trend at a single institution*. *Ann Surg Oncol*, 2009. 16(10): p. 2691-6.

- [72] King, TA, Sakr, R, Patil, S, et al., *Clinical management factors contribute to the decision for contralateral prophylactic mastectomy*. *J Clin Oncol*, 2011. 29(16): p. 2158-64.
- [73] Tuttle, TM, Jarosek, S, Habermann, EB, et al., *Increasing rates of contralateral prophylactic mastectomy among patients with ductal carcinoma in situ*. *J Clin Oncol*, 2009. 27(9): p. 1362-7.
- [74] Hankey, BF, Curtis, RE, Naughton, MD, et al., *A retrospective cohort analysis of second breast cancer risk for primary breast cancer patients with an assessment of the effect of radiation therapy*. *J Natl Cancer Inst*, 1983. 70(5): p. 797-804.
- [75] Peralta, EA, Ellenhorn, JD, Wagman, LD, et al., *Contralateral prophylactic mastectomy improves the outcome of selected patients undergoing mastectomy for breast cancer*. *Am J Surg*, 2000. 180(6): p. 439-45.
- [76] Rosen, PP, Groshen, S, Kinne, DW, et al., *Contralateral breast carcinoma: an assessment of risk and prognosis in stage I (T1N0M0) and stage II (T1N1M0) patients with 20-year follow-up*. *Surgery*, 1989. 106(5): p. 904-10.
- [77] Giuliano, AE, Boalbol, S, Degnim, A, et al., *Society of Surgical Oncology: position statement on prophylactic mastectomy. Approved by the Society of Surgical Oncology Executive Council, March 2007*. *Ann Surg Oncol*, 2007. 14(9): p. 2425-7.
- [78] Clough, KB, O'Donoghue, JM, Fitoussi, AD, et al., *Prospective evaluation of late cosmetic results following breast reconstruction: I. Implant reconstruction*. *Plast Reconstr Surg*, 2001. 107(7): p. 1702-9.
- [79] Frost, MH, Slezak, JM, Tran, NV, et al., *Satisfaction after contralateral prophylactic mastectomy: the significance of mastectomy type, reconstructive complications, and body appearance*. *J Clin Oncol*, 2005. 23(31): p. 7849-56.
- [80] Montgomery, LL, Tran, KN, Heelan, MC, et al., *Issues of regret in women with contralateral prophylactic mastectomies*. *Ann Surg Oncol*, 1999. 6(6): p. 546-52.
- [81] Newman, LA, Kuerer, HM, Hunt, KK, et al., *Presentation, treatment, and outcome of local recurrence after skin-sparing mastectomy and immediate breast reconstruction*. *Ann Surg Oncol*, 1998. 5(7): p. 620-6.
- [82] Rivadeneira, DE, Simmons, RM, Fish, SK, et al., *Skin-sparing mastectomy with immediate breast reconstruction: a critical analysis of local recurrence*. *Cancer J*, 2000. 6(5): p. 331-5.
- [83] Medina-Franco, H, Vasconez, LO, Fix, RJ, et al., *Factors associated with local recurrence after skin-sparing mastectomy and immediate breast reconstruction for invasive breast cancer*. *Ann Surg*, 2002. 235(6): p. 814-9.
- [84] Carlson, GW, Styblo, TM, Lyles, RH, et al., *Local recurrence after skin-sparing mastectomy: tumor biology or surgical conservatism?* *Ann Surg Oncol*, 2003. 10(2): p. 108-12.
- [85] Slavin, SA, Schnitt, SJ, Duda, RB, et al., *Skin-sparing mastectomy and immediate reconstruction: oncologic risks and aesthetic results in patients with early-stage breast cancer*. *Plast Reconstr Surg*, 1998. 102(1): p. 49-62.
- [86] Toth, BA, Forley, BG, and Calabria, R, *Retrospective study of the skin-sparing mastectomy in breast reconstruction*. *Plast Reconstr Surg*, 1999. 104(1): p. 77-84.
- [87] Spiegel, AJ and Butler, CE, *Recurrence following treatment of ductal carcinoma in situ with skin-sparing mastectomy and immediate breast reconstruction*. *Plast Reconstr Surg*, 2003. 111(2): p. 706-11.
- [88] Foster, RD, Esserman, LJ, Anthony, JP, et al., *Skin-sparing mastectomy and immediate breast reconstruction: a prospective cohort study for the treatment of advanced stages of breast carcinoma*. *Ann Surg Oncol*, 2002. 9(5): p. 462-6.

- [89] Gerber, B, Krause, A, Dieterich, M, et al., *The Oncological Safety of Skin Sparing Mastectomy With Conservation of the Nipple-Areola Complex and Autologous Reconstruction: An Extended Follow-Up Study*. *Ann Surg*, 2009.
- [90] Caruso, F, Ferrara, M, Castiglione, G, et al., *Nipple sparing subcutaneous mastectomy: sixty-six months follow-up*. *Eur J Surg Oncol*, 2006. 32(9): p. 937-40.
- [91] Sacchini, V, Pinotti, JA, Barros, AC, et al., *Nipple-sparing mastectomy for breast cancer and risk reduction: oncologic or technical problem?* *J Am Coll Surg*, 2006. 203(5): p. 704-14.
- [92] Voltura, AM, Tsangaris, TN, Rosson, GD, et al., *Nipple-sparing mastectomy: critical assessment of 51 procedures and implications for selection criteria*. *Ann Surg Oncol*, 2008. 15(12): p. 3396-401.
- [93] Benediktsson, KP and Perbeck, L, *Survival in breast cancer after nipple-sparing subcutaneous mastectomy and immediate reconstruction with implants: a prospective trial with 13 years median follow-up in 216 patients*. *Eur J Surg Oncol*, 2008. 34(2): p. 143-8.
- [94] Kim, HJ, Park, EH, Lim, WS, et al., *Nipple areola skin-sparing mastectomy with immediate transverse rectus abdominis musculocutaneous flap reconstruction is an oncologically safe procedure: a single center study*. *Ann Surg*, 2010. 251(3): p. 493-8.

IntechOpen



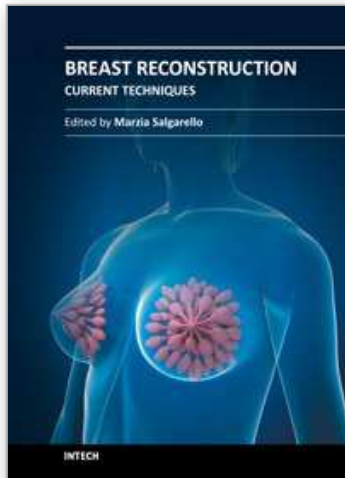

Breast Reconstruction - Current Techniques

Edited by Prof. Marzia Salgarello

ISBN 978-953-307-982-0

Hard cover, 276 pages

Publisher InTech

Published online 03, February, 2012

Published in print edition February, 2012

Breast reconstruction is a fascinating and complex field which combines reconstructive and aesthetic principles in the search for the best results possible. The goal of breast reconstruction is to restore the appearance of the breast and to improve a woman's psychological health after cancer treatment. Successful breast reconstruction requires a clear understanding of reconstructive operative techniques and a thorough knowledge of breast aesthetic principles. Edited by Marzia Salgarello, and including contributions from respected reconstructive breast plastic surgeons from around the world, this book focuses on the main current techniques in breast reconstruction and also gives some insight into specific topics. The text consists of five sections, of which the first focuses on the oncologic aspect of breast reconstruction. Section two covers prosthetic breast reconstruction, section three is dedicated to autogenous breast reconstruction, and section four analyzes breast reconstruction with a fat graft. Finally, section five covers the current approaches to breast reshaping after conservative treatment.

How to reference

In order to correctly reference this scholarly work, feel free to copy and paste the following:

Grant W. Carlson (2012). Oncological Considerations for Breast Reconstruction, Breast Reconstruction - Current Techniques, Prof. Marzia Salgarello (Ed.), ISBN: 978-953-307-982-0, InTech, Available from: <http://www.intechopen.com/books/breast-reconstruction-current-techniques/oncological-aspects-of-breast-reconstruction>

INTECH
open science | open minds

InTech Europe

University Campus STeP Ri
Slavka Krautzeka 83/A
51000 Rijeka, Croatia
Phone: +385 (51) 770 447
Fax: +385 (51) 686 166
www.intechopen.com

InTech China

Unit 405, Office Block, Hotel Equatorial Shanghai
No.65, Yan An Road (West), Shanghai, 200040, China
中国上海市延安西路65号上海国际贵都大饭店办公楼405单元
Phone: +86-21-62489820
Fax: +86-21-62489821

© 2012 The Author(s). Licensee IntechOpen. This is an open access article distributed under the terms of the [Creative Commons Attribution 3.0 License](#), which permits unrestricted use, distribution, and reproduction in any medium, provided the original work is properly cited.

IntechOpen

IntechOpen