

# We are IntechOpen, the world's leading publisher of Open Access books Built by scientists, for scientists

**4,800**

Open access books available

**122,000**

International authors and editors

**135M**

Downloads

Our authors are among the

**154**

Countries delivered to

**TOP 1%**

most cited scientists

**12.2%**

Contributors from top 500 universities



**WEB OF SCIENCE™**

Selection of our books indexed in the Book Citation Index  
in Web of Science™ Core Collection (BKCI)

Interested in publishing with us?  
Contact [book.department@intechopen.com](mailto:book.department@intechopen.com)

Numbers displayed above are based on latest data collected.

For more information visit [www.intechopen.com](http://www.intechopen.com)



## Takotsubo Cardiomyopathy

Abdul Moiz Hafiz<sup>1</sup>, M. Fuad Jan<sup>2</sup>, Timothy E. Paterick<sup>2</sup>,  
Suhail Allaqaband<sup>2</sup> and A. Jamil Tajik<sup>2</sup>

<sup>1</sup>Winthrop-University Hospital, Mineola, New York,

<sup>2</sup>Aurora Cardiovascular Services, Aurora Sinai/Aurora St. Luke's Medical Centers,  
University of Wisconsin School of Medicine and Public Health, Milwaukee, Wisconsin,  
USA

### 1. Introduction

Since the first report in 1990, takotsubo cardiomyopathy (TTC) has been increasingly recognized as a novel form of nonischemic acute cardiomyopathy. It is an important differential in diagnosis of acute coronary syndrome (ACS) due to its similar presentation. However, it distinguishes itself from an ACS in the fact that regional wall motion abnormalities extend beyond a single coronary vascular bed and are reversible, and epicardial coronary occlusion is absent (1).

In TTC, left ventricular (LV) dysfunction can be remarkably depressed but recovers within a few weeks (2) in the vast majority of patients. This syndrome has been described by more than 75 individual descriptive names in the literature, emphasizing those disease features that were most impressive to individual investigators (3) (Table 1).

Increased awareness about this syndrome has led to its incorporation into the American Heart Association classification of reversible cardiomyopathies (4,5). Pathogenesis of this syndrome is still not well understood, although physical and emotional stressors and mediation by pathologic sympathetic myocardial stunning are believed to play key roles. However, in an important minority of patients, a detailed personal history does not elicit an antecedent event (3).

---

#### Apical ballooning

Apical ballooning syndrome  
Acute left ventricular apical ballooning syndrome  
Left ventricular apical ballooning syndrome  
Transient left ventricular apical ballooning syndrome  
Primary apical ballooning  
Transient apical ballooning  
Transient apical ballooning syndrome  
Transient cardiac apical ballooning syndrome  
Transient left apical ballooning syndrome  
Transient cardiac ballooning  
Left apical ballooning syndrome  
Acute apical ballooning syndrome

---

---

Cardiac apical ballooning syndrome  
 Apical ballooning  
 Apical ballooning without apical ballooning  
 Apical ballooning cardiomyopathy  
 Reversible apical ballooning of left ventricle  
 Left ventricular ballooning syndrome  
 Midventricular variant of transient apical ballooning  
 Midventricular ballooning syndrome  
 Transient left ventricular mid-portion ballooning  
 Transient midventricular ballooning  
 Transient midventricular ballooning cardiomyopathy  
 Transient left ventricular nonapical ballooning  
 Reverse or inverted left ventricular apical ballooning syndrome  
 Inverted left ventricular apical ballooning syndrome  
 Transient basal ballooning

---

#### Tako-tsubo

Takotsubo cardiomyopathy  
 Takotsubo-like cardiomyopathy  
 Takotsubo syndrome  
 Takotsubo disease  
 Takotsubo left ventricular dysfunction  
 Takotsubo-like left ventricular dysfunction  
 Takotsubo-like transient biventricular dysfunction  
 Takotsubo-like transient left ventricular ballooning  
 Takotsubo-shaped cardiomyopathy  
 Takotsubo-shaped hypokinesia of left ventricle  
 Takotsubo-type cardiomyopathy  
 Takotsubo transient left ventricular apical ballooning  
 Midventricular takotsubo cardiomyopathy  
 Midventricular form of takotsubo cardiomyopathy  
 Inverted takotsubo contractile pattern  
 Inverted takotsubo cardiomyopathy  
 Inverted takotsubo pattern  
 Atypical takotsubo cardiomyopathy  
 Reverse takotsubo syndrome  
 Atypical basal type takotsubo cardiomyopathy

#### Stress cardiomyopathy

Acute stress cardiomyopathy  
 Human stress cardiomyopathy  
 Acute and reversible cardiomyopathy provoked by stress  
 Stress-induced cardiomyopathy  
 Stress-induced takotsubo cardiomyopathy  
 Stress-induced apical ballooning syndrome  
 Stress-related left ventricular dysfunction  
 Stress-related cardiomyopathy  
 Stress-related cardiomyopathy syndrome

---

---

Stress takotsubo cardiomyopathy
Emotional stress-induced ampulla cardiomyopathy
Midventricular stress cardiomyopathy
Atypical transient stress-induced cardiomyopathy
Stress-induced myocardial stunning
Emotional stress-induced takotsubo cardiomyopathy
Stress-associated catecholamine-induced cardiomyopathy
Neurogenic stress syndrome
Other
Neurogenic stunned myocardium
Adrenergic cardiomyopathy
Broken heart syndrome
Ampulla cardiomyopathy
Ampulla-shaped cardiomyopathy
“Chestnut-shaped” transient regional left ventricular hypokinesia
Ball-shaped spherical dilation of left ventricular apex
The artichoke heart
Transient midventricular akinesia
Transient antero-apical dyskinesia

---

Reproduced from Sharkey et al. Why not just call it tako-tsubo cardiomyopathy: a discussion of nomenclature. *J Am Coll Cardiol* 2011;57:1496-1497, with permission from Elsevier.

Table 1. Names Tabulated From Published Reports

## 2. History

In 1990, Sato and colleagues (6) first described a reversible cardiomyopathy as “takotsubo-like left ventricular dysfunction.” One year later, Dote and colleagues (7) reported 5 patients with a novel, acute cardiac condition characterized by distinctive regional left ventricular LV systolic dysfunction and transient LV apical ballooning in the absence of significant coronary artery disease. Other Japanese investigators were intrigued by the unusual end-systolic shape of the LV, which resembled the “tako-tsubo,” (a fisherman’s pot with a round bottom and narrow neck used for trapping octopuses) (2,8,9) (Figure 1). Consequently, the term takotsubo was introduced to describe a new cardiomyopathic syndrome characterized by reversible LV systolic dysfunction (3). Many reports were published from different countries afterwards, and it was first reported in the United States in 2004 (5). A search for the term “takotsubo cardiomyopathy” in MEDLINE returned 1,090 articles (Figure 2).

## 3. Epidemiology

A few case reports were published prior to 2000, but the recognition of takotsubo cardiomyopathy has increased gradually since 2001, and this condition probably accounts for 1% to 2% of all cases of suspected acute myocardial infarction (MI) (10,11). Given the relatively recent recognition of TTC, epidemiology of this condition is still emerging. TTC is reported to occur predominantly in postmenopausal women (82-100%) (12) soon after exposure to sudden, unexpected emotional or physical stress. Kushiro and colleagues

reported CD36 deficiency in a patient with stress-induced cardiomyopathy (13), suggesting an association between this entity and certain genetic profiles. This observation has led to the speculation that TTC might have a genetic component as described in a report by Cherian and colleagues (14).

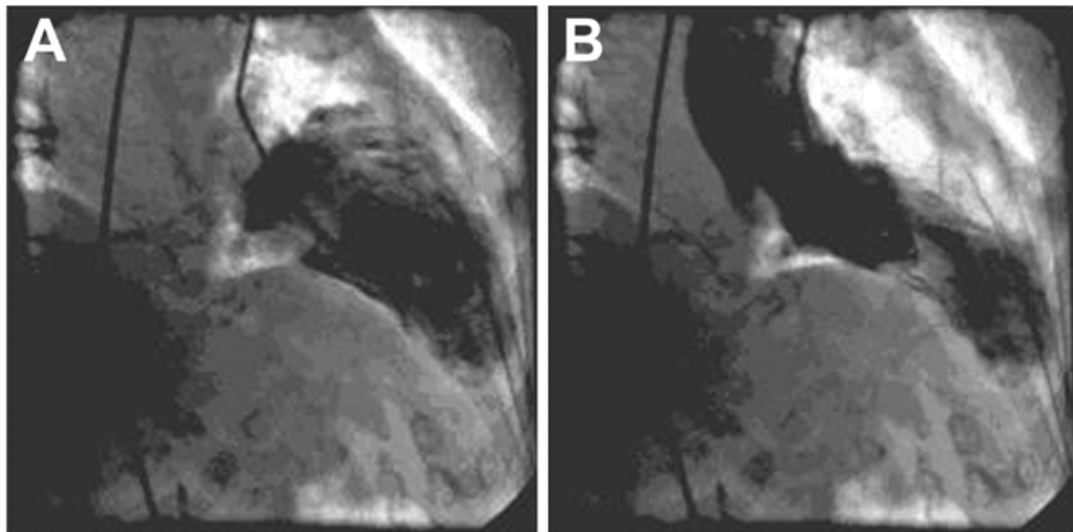

Fig. 1. Left ventriculograms obtained in a 65-year-old female who presented with acute shortness of breath. Panel A is a right anterior oblique (RAO) view of the left ventricle in the diastolic frame. Panel B is the RAO view of the left ventricle in the systolic frame. Note the dilated apical and akinetic outpouching of the left ventricle in Panel B. The coronaries in this patient were normal, consistent with the diagnosis of takotsubo cardiomyopathy.

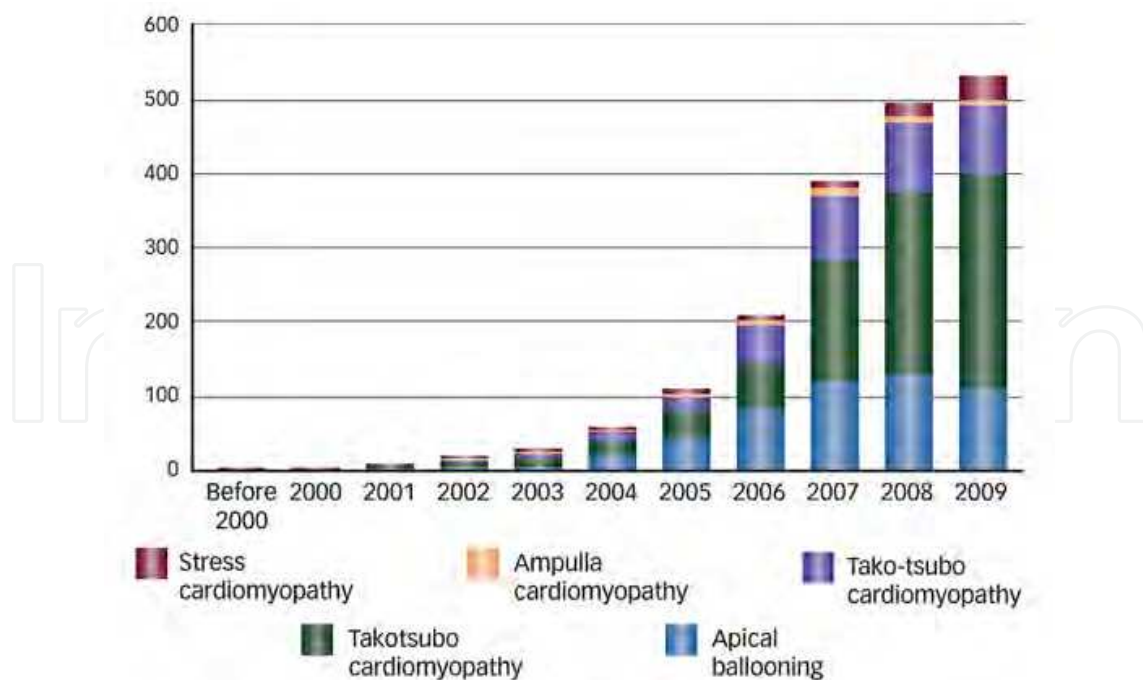

Fig. 2. Increase in the number of publications on MEDLINE® concerning takotsubo cardiomyopathy. (Originally published in *Asia-Pacific Cardiology* 2011;3:60-3. ©Touch Briefings. Reprinted with permission.)

## 4. Clinical presentation

### 4.1 The patient

TTC has characteristically been reported in women, with a median age varying from 61 to 76 years in prior case series (2,9,11,15-21). All large-cohort reports of TTC have shown that most patients presenting with the syndrome are postmenopausal women (5). However, it has also been reported in men and patients <50 years (1,3,15,16) and even in a 2-year-old girl (22). In the first large Japanese series describing TTC, 76 patients were women, 12 were men, and the median age was  $67 \pm 13$  years (2).

### 4.2 The triggering event

Different stresses prior to presentation have been reported to trigger TTC, but the common theme is a sudden physical or emotional stress. The numerous events precipitating TTC are depicted in Table 2. Recurrence of TTC has also been rarely reported with similar or different triggering events (recurrence range, 0 to 8%) (23). TTC has been reported to be associated with pheochromocytoma (24-27) and subarachnoid hemorrhage (28-31) in some published reports.

---

#### Emotional stress

- Death or severe illness or injury of a family member, friend, or pet
- Receiving bad news – diagnosis of a major illness, daughter's divorce, spouse leaving for war
- Severe argument
- Public speaking
- Involvement with legal proceedings
- Financial loss – business, gambling
- Car accident
- Surprise party
- Move to a new residence

#### Physical stress

- Non-cardiac surgery or procedure – cholecystectomy, hysterectomy
  - Severe illness – asthma or chronic obstructive airway exacerbation, connective tissue disorders, acute cholecystitis, pseudomembranous colitis
  - Severe pain – fracture, renal colic, pneumothorax, pulmonary embolism
  - Recovering from general anesthesia
  - Cocaine use
  - Opiate withdrawal
  - Stress test – dobutamine stress echo, exercise sestamibi
  - Thyrotoxicosis
- 

Reproduced from Prasad et al. Apical ballooning syndrome (Tako-Tsubo or stress cardiomyopathy): A mimic of acute myocardial infarction. *Am Heart J* 2008;155:408-17, with permission from Elsevier.

Table 2. Stressors Reported to Trigger Takotsubo Cardiomyopathy

### 4.3 The syndrome

The characteristic clinical syndrome is acute LV dysfunction (10). Patients usually present with typical chest pain (70-90%) and dyspnea (20%) (10); other less common presentations include syncope (12), pulmonary edema and cardiac arrest. Dynamic electrocardiographic changes and elevated cardiac biomarkers (reflecting acute myocardial injury) are usually present. Coronary angiography, however, does not reveal any evidence of epicardial coronary obstruction. Left ventriculography (Figure 1) reveals LV dysfunction and wall motion abnormalities affecting apical and, frequently, midventricular myocardium but sparing the basal myocardium, changes which resemble a flask with a narrow neck and a round bottom shaped like the Japanese octopus trap “*tako-tsubo*” (32). Symptoms can be severe and lead to death in 2% of patients (3). Song and colleagues reported 32% (n=16) of their patients with TTC (n=50) presented with cardiogenic shock as initial presentation (33). Table 3 shows clinical features in a prior published series (10).

### 4.4 Electrocardiography

Most common electrocardiographic changes reported in TTC are ST-segment elevations in precordial leads (10) on admission (range, 46-100% of patients) (12). Subsequent deep symmetrical T-wave inversion in multiple leads and Q-wave formation (range, 6-31% of patients) (12) also are frequently found (10). Also present may be QT interval prolongation (5) (range, 450-501 ms) (12). The combination of clinical symptoms and electrocardiographic changes at patient’s initial presentation makes differentiation of TTC from ACS very difficult. A typical electrocardiogram obtained in one of our patients at presentation and 48 hours later is shown in Figure 3.

### 4.5 Cardiac biomarkers

Most patients present with elevated cardiac biomarkers and have a modest peak in levels within 24 hours (15,19,34), but levels are markedly lower than would be anticipated on the basis of the extent of wall motion abnormalities and electrocardiogram findings (1).

### 4.6 Left ventriculography

Diagnosis of TTC is frequently made in the cardiac catheterization laboratory during left ventriculography as the patients are initially triaged as an ACS and are referred for urgent or emergency coronary angiography (35). Left ventriculography (Figure 4) reveals the classic appearance of left ventricle with dilated apex and akinetic apical or midventricular walls (or both) and a hypercontractile basal segment. However, more variants of TTC have been reported with diversity in patterns of regional LV systolic dyssynergy. Singh and colleagues (36) reported a series of 107 patients (age=66 ± 14 years, n=99 females) and observed the regional contractility phenotypes shown in Table 4. A study by Kurowski and colleagues (n=35 patients) identified 60% of patients to be typical (apical) and 40% to be atypical (midventricular) variants (11). Subclassifying TTC variants with different names should be avoided as it can lead to more confusion (3). The proposed alternate names – “transient ballooning syndrome” (37) or “transient stress-induced left ventricular dysfunction syndrome” – seem to capture the essential features of the disease, though takotsubo cardiomyopathy remains the most widely used.

	Tsuchihashi et al	Kurowski et al	Kurisu et al	Sharkey et al	Wittstein et al	Inoue et al	Sato et al	Bybee et al	Yoshida et al	Akashi et al
Subjects, n	88	35	30	22	19	18	16	16	15	13
Country	Japan	Germany	Japan	U.S.	U.S.	Japan	Japan	U.S.	Japan	Japan
Series, type	Retro	Pro	Retro	Pro	Pro	Retro	Retro	Pro	Pro	Pro
Age, y	67 ± 13	72 ± 9	70 ± 8	65 ± 13	61 ± 15	76 ± 8	71 ± 9	71 ± 12	72 ± 7	73 ± 10
Women, %	86	94	93	91	95	94	94	100	80	85
Preceding emotional stressor, %	20	42	17	86	100	11	...	38	40	31
Preceding stressor, %	43	42	17	14	...	39	100	4	40	69
Chest pain, %	67	...	67	91	95	72	100	69	87	54
ST-segment elevation, %	90	69	100	59	11	100	56	81	87	92
ST-segment elevation in precordial leads, %	85	...	97	59	...	100	...	81	...	92
Q waves, %	27	...	...	45	37	56†	...	31	7	...
Mean QTc, ms	...	...	...	...	542*	...	...	501 ± 55	508*	...
Elevation in cardiac enzyme leads, %	56	...	...	...	...	...	56	100	...	85
Initial average LVEF	0.41 ± 0.11	0.5 ± 0.13	0.49 ± 0.12	0.29 ± 0.09	0.20*	...	0.49 ± 0.04	0.4	0.43 ± 0.08	0.42 ± 0.10
Follow-up LVEF	0.64 ± 0.10	0.68 ± 0.12	0.69 ± 0.12	0.63 ± 0.06	0.60*	...	0.66 ± 0.03	0.6	0.76 ± 0.01	0.65 ± 0.08
Time of recovery, d	...	...	11.3 ± 4.3	24 ± 29	21*	...	17.7	8	11 ± 4	17 ± 7
Initial Forrester subset	...	...	...	...	...	...	...	...	...	1.9 ± 0.3
Pulmonary edema, %	22	...	3	0	16	28	6	44	...	0
Coronary stenosis >50%, %	0	0	0	0	5	0	0	0	...	0
Angiographically normal coronary arteries, %	...	0	83	100	95	100	100	25	100	100
Spontaneous multivessel spasm, %	0	0	10	...	0	0	0	0	0	0
Provocable multivessel spasm, n/ n (%)	5/ 48 (10)	...	6/ 14 (43)	...	...	...	0/ 6 (0)	...	1/ 6 (17)	0/ 11 (0)
Transient intraventricular pressure gradient, %	18	...	...	23	...	...	...	13	14	...
In-hospital mortality, %	1	3 (9)	0	0	0	6	0	0	0	8
Documented recurrence, n/ n (%)	2/ 72 (3)	2 (6)	0	2/ 22 (9)	0	...	...	1/ 16 (6)	...	0

LVEF indicates left ventricular ejection fraction; Retro, retrospective; Pro, prospective. Values are expressed as mean ± SD when appropriate.

\*Median.

†In precordial leads.

Adapted from Gianni et al. Apical ballooning syndrome or takotsubo cardiomyopathy: a systematic review. *Eur Heart J* 2006;27:1523–1529, with permission from Oxford University Press.

Table 3. Patient Clinical and Laboratory Characteristics



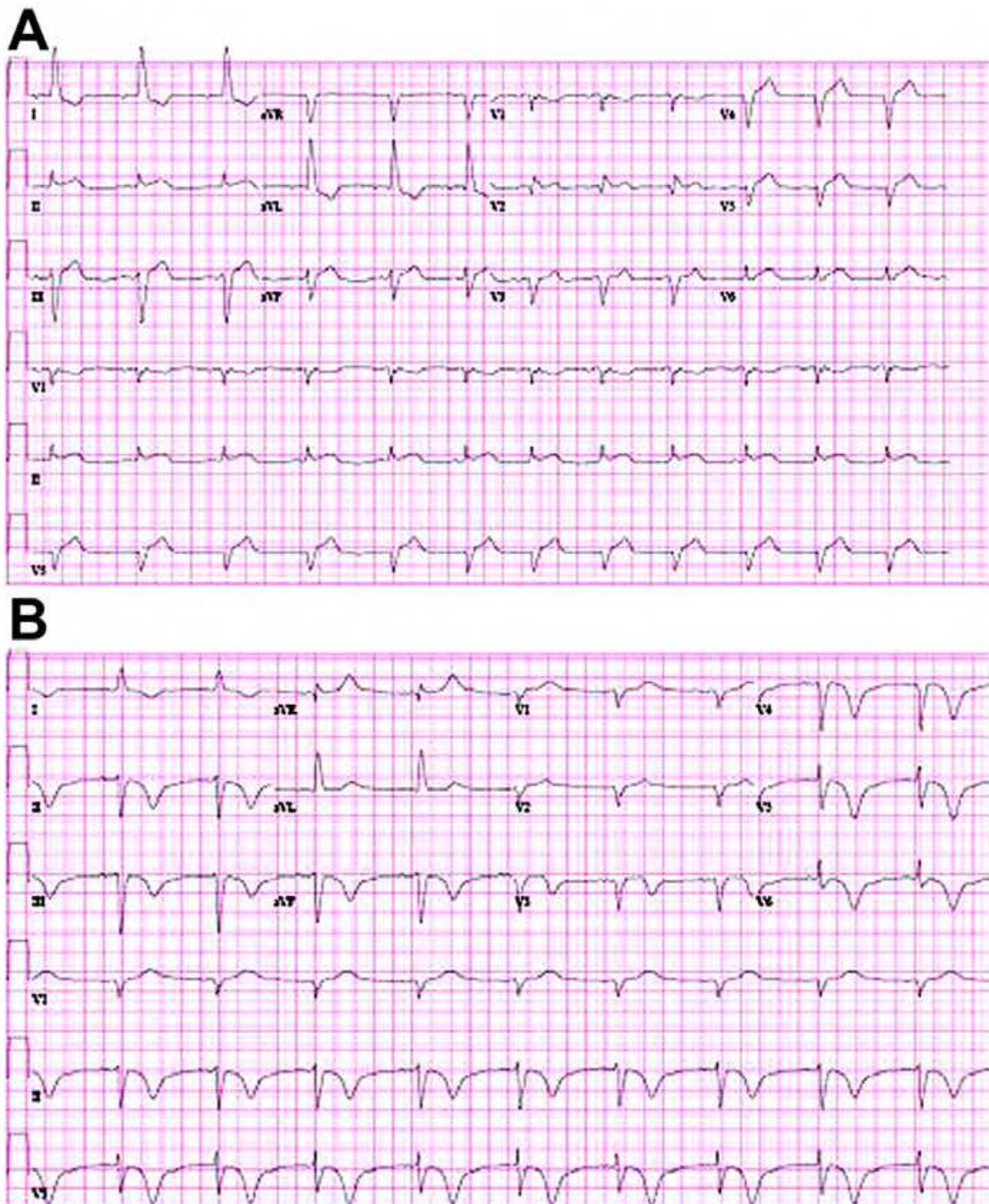

Fig. 3. Electrocardiogram (ECG) changes in one of our patients with takotsubo cardiomyopathy. Panel A: ECG at presentation revealed a 1-mm elevation in V3 and V4 and a new-onset left bundle branch block. Panel B: ECG at 48 hours after presentation revealed T-wave abnormalities in multiple leads.

Posterobasal	1%
Basal + midventricular	1%
Diaphragmatic	2%
Localized apical	2%
Anterolateral	11%
Complete midventricular	29%
Classical takotsubo cardiomyopathy	54%

Data compiled from Singh et al.<sup>36</sup>

Table 4. Variants of Takotsubo Cardiomyopathy<sup>36</sup>

#### 4.7 Coronary angiography

Coronary angiography on presentation fails to reveal any coronary obstruction or acute plaque rupture. However, patients with coronary artery disease can develop TTC. Kurisu and colleagues (38) reported 10% of patients in their series of takotsubo patients (total patients=97) had >75% coronary artery obstruction in a major coronary vessel, though coronary stenosis is uncommon in patients presenting with TTC (1), and absence of an acute coronary artery syndrome is a diagnostic criterion for diagnosis of TTC.

#### 4.8 Echocardiography

Echocardiography also plays a pivotal role in the diagnosis of TTC. This is particularly so given the ability to rapidly perform bedside echocardiography with echo-Doppler imaging. Accurate evaluation by echocardiography, particularly after coronary evaluation by catheterization, can assist in further defining the diagnosis, particularly, when echocardiography repeated after few days to weeks shows complete normalization of regional wall motion abnormalities and LV ejection fraction. Typically, TTC appears like an evolving acute anterior wall myocardial infarction (MI) with akinesia of the apex, apical anterior wall and septum (Figure 5). Left ventricular outflow tract obstruction, a transient phenomenon in TTC, can also be recognized by echocardiography.

In contemporary clinical practice, three-dimensional speckle tracking echocardiography (3D-STE) can be used to assess myocardial mechanical function. It permits the calculation of complex myocardial mechanical parameters such as strain and strain rate, rotation, torsion, as well as LV volume and ejection fraction in three dimensions within minutes. It has been validated against sonomicrometry, magnetic resonance imaging (MRI) tagging, and found to be more accurate and reproducible than two-dimensional speckle tracking echocardiography (2D-STE). We have observed that the global longitudinal, circumferential and radial strains are all decreased significantly in acute anterior wall myocardial infarction and TTC in the acute phase. However, regional circumferential and radial strains at mid and apical LV are significantly lower in TTC patients than in acute anterior wall MI.

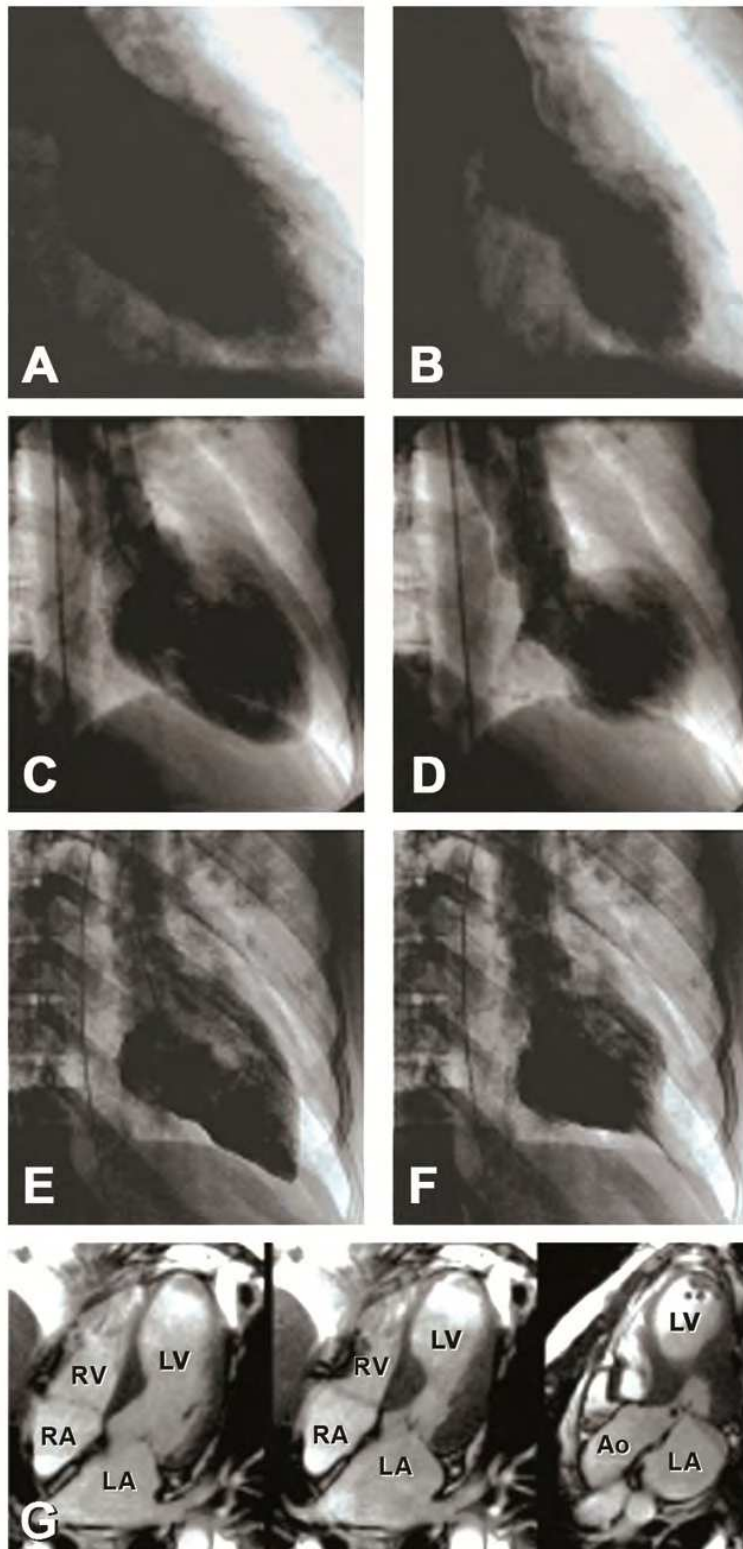

Fig. 4. Radiograph of the left ventricle. (A) Left ventriculogram in diastole. (B) Left ventriculogram in systole shows preserved contraction of the base of the ventricle and apical ballooning. (C) Right anterior oblique view in diastole. (D) Right anterior oblique view in systole. Note the hypercontractility of the basal and apical segments and ballooning of the midventricular segments. (E) After methamphetamine use in end-diastole. (F) After

methamphetamine use in end-systole. Basal segments are akinetic, the papillary level shows normal contractility, and the apex is hypercontractile. (G) Cardiac magnetic resonance image. Hypotension may be due to dynamic outflow tract obstruction caused by hyperkinesis of the basal left ventricle segments and systolic anterior motion of the mitral valve. Four-chamber, steady-state, free-precession image: end-diastole (left) and end-systole (center) show left and right ventricular apical akinesis. (Right) Three-chamber image in systole shows systolic anterior motion of the mitral leaflets (\*) with dynamic left ventricular outflow tract obstruction; left ventricular apical mass consistent with thrombus (\*\*). Ao = aorta; LA = left atrium; LV = left ventricle; RA = right atrium; RV = right ventricle. (Panels A and B are adapted from Hurst et al. Takotsubo cardiomyopathy: A unique cardiomyopathy with variable ventricular morphology. *JACC: Cardiovascular Imaging* 2010;3:641-9, with permission from Elsevier. Panels C and D are adapted from Hurst et al. Transient midventricular ballooning syndrome: a new variant. *J Am Coll Cardiol* 2006;48:579-83, with permission from Elsevier. Panels E and F are adapted from Reuss et al. Isolated left ventricular basal ballooning phenotype of transient cardiomyopathy in young women. *Am J Cardiol* 2007;99:1451-3, with permission from Elsevier. Panel G is adapted from Syed et al. Apical ballooning syndrome or aborted acute myocardial infarction? Insights from cardiovascular magnetic resonance imaging. *Int J Cardiovasc Imaging* 2008;24:875-82, with permission from Springer.)

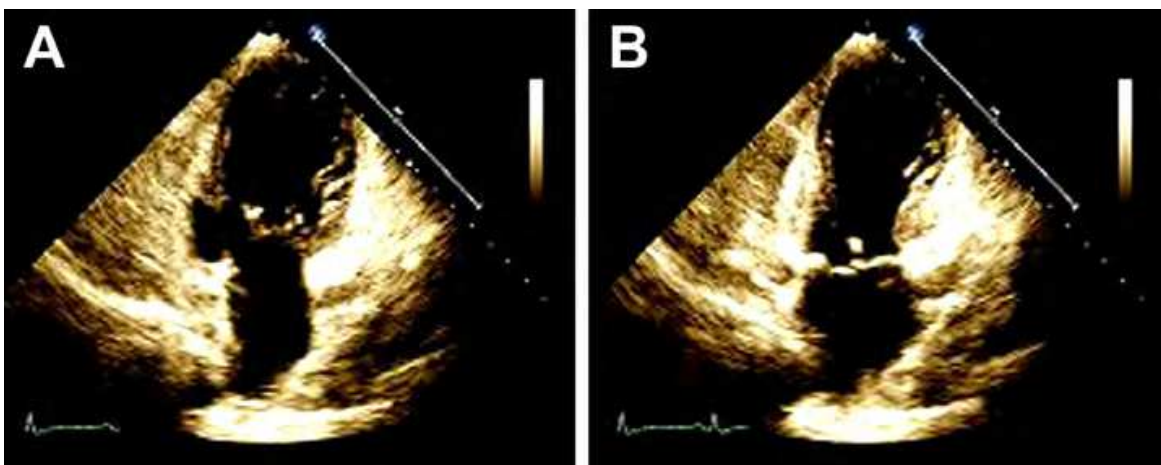

Fig. 5. Two-chamber view of the left ventricle, obtained in diastole (Panel A) and systole (Panel B), in a 56-year-old female who presented to the hospital in florid pulmonary edema after witnessing a car accident. Panel B demonstrates the akinetic and balloon apex in systole with a hypercontractile base, a classic variant of takotsubo cardiomyopathy.

#### 4.9 Cardiac magnetic resonance imaging

Cardiac magnetic resonance imaging may be helpful in differentiating TTC from MI and myocarditis. TTC is characterized by the absence of delayed gadolinium enhancement, whereas MI is characterized by subendocardial delayed hyperenhancement and myocarditis is characterized by patchy delayed hyperenhancement (39-41). Cardiac magnetic resonance can also demonstrate the typical bulging of the LV apex and hypercontractile function of the base with accurate rendering of the LV stroke volume. It can also demonstrate the presence of LV thrombus in akinetic apex (Figure 6).

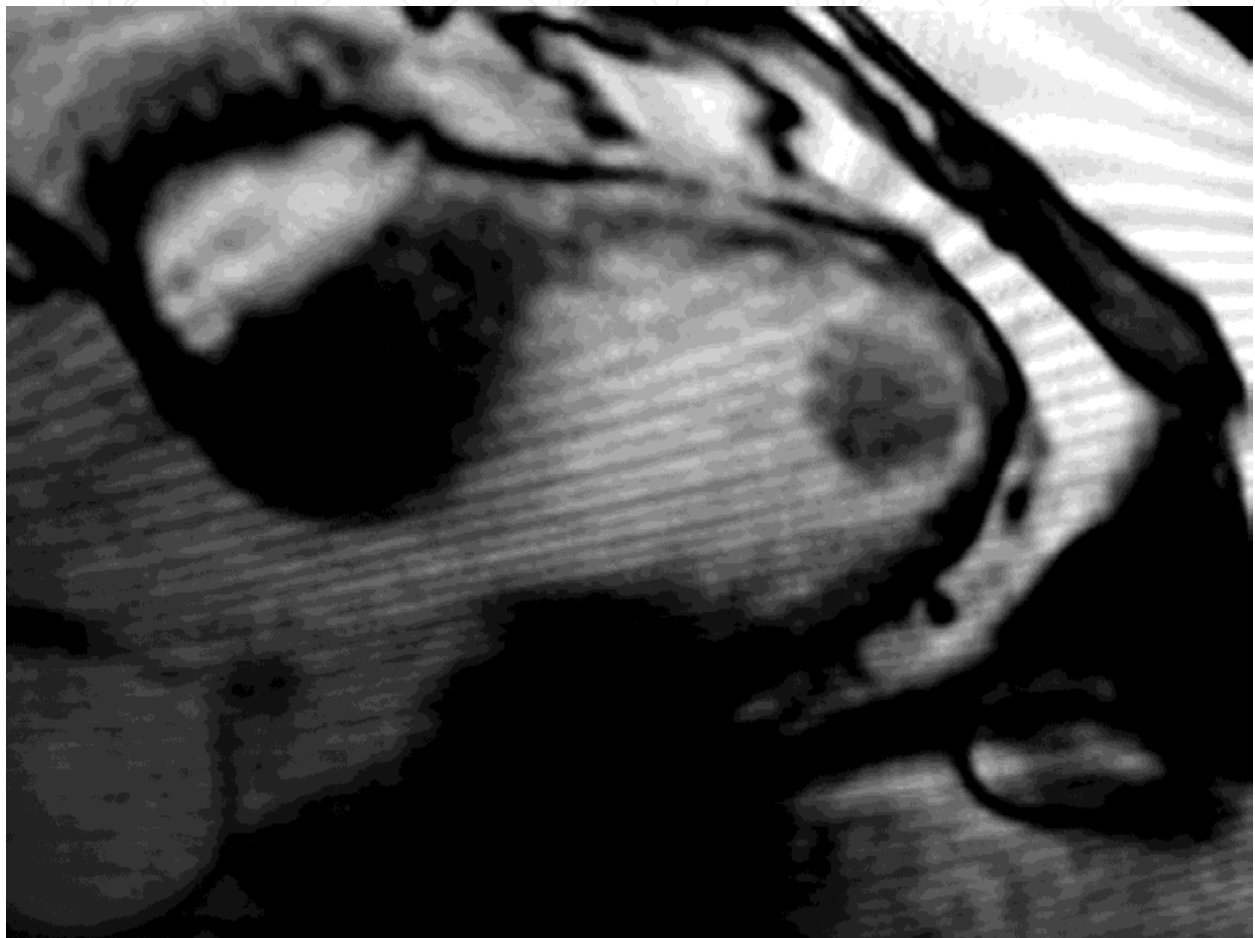

Fig. 6. Two-chamber Fast Imaging Employing Steady-State Acquisition (FIESTA) motion sensing in a 76-year-old female who presented to the hospital with chest pain and shortness of breath after witnessing an acute asthma attack in her grandchild. The figure demonstrates left ventricular apical bulging and a hypercontractile base with a  $1.5 \times 1.5$ -cm thrombus within the left ventricular apex.

#### 4.10 Clinical outcome and prognosis

A complete recovery of LV wall motion abnormalities is a hallmark of this syndrome in virtually all patients (2,15,16,35). Recovery time varies, from as short as several days to as long as 4-8 weeks, and is a requirement for the diagnosis (15). The diagnostic criteria are summarized in Table 5.

- 
1. Transient hypokinesis, akinesis, or dyskinesis of the left ventricular mid-segments with or without apical involvement; the regional wall motion abnormalities extend beyond a single epicardial vascular distribution; a stressful trigger is often, but not always, present.\*
  2. Absence of obstructive coronary disease or angiographic evidence of acute plaque rupture. †
  3. New electrocardiographic abnormalities (either ST-segment elevation and/or T-wave inversion) or modest elevation in cardiac troponin.
  4. Absence of:
    - Pheochromocytoma
    - Myocarditis
- 

In both of the above circumstances, the diagnosis of takotsubo cardiomyopathy should be made with caution, and a clear stressful precipitating trigger must be sought.

\*There are rare exceptions to these criteria such as those patients in whom the regional wall motion abnormality is limited to a single coronary territory.

†It is possible that a patient with obstructive coronary atherosclerosis may also develop takotsubo cardiomyopathy. However, this is very rare in our experience and in the published literature, perhaps because such cases are misdiagnosed as an acute coronary syndrome.

Reproduced from Prasad et al. Apical ballooning syndrome (Tako-Tsubo or stress cardiomyopathy): A mimic of acute myocardial infarction. *Am Heart J* 2008;155:408-17, with permission from Elsevier.

Table 5. Proposed Mayo Clinic Criteria for Takotsubo Cardiomyopathy

The overall prognosis of TTC appears to be favorable in patients who survive the initial acute phase of heart failure. In-hospital mortality has been reported between 0 and 8% (12). Reported complications associated with TTC are left heart failure with and without pulmonary edema, cardiogenic shock, dynamic intraventricular obstruction with left ventricular intracavitary pressure gradient generation, mitral regurgitation resulting from chordal tethering as well as systolic anterior motion of the mitral valve apparatus, ventricular arrhythmias, LV mural thrombus formation, left ventricular free-wall rupture and death (12). Cardiogenic shock (6.5%), congestive heart failure (3.8%) and ventricular tachycardia (1.6%) are other known complications, while ventricular fibrillation, LV mural thrombus formation, ventricular septal defect, LV free wall rupture and pneumothorax have infrequently been reported (12,37).

Recently, Madhavan and colleagues (42) have proposed the "Mayo Clinic Risk Score" system for acute heart failure in TTC (Table 6). The scoring system was developed to predict which patients with TTC are at risk of developing systolic heart failure. Presence of 1, 2 and 3 points was associated with 28%, 58% and 85% risk of acute heart failure.

Risk Factor	Score
Age > 70 years	1
Presence of physical stressor	1
Ejection fraction < 40%	1

Table 6. Proposed Mayo Clinic Risk Scoring System of Acute Heart Failure in Takotsubo Cardiomyopathy

## 5. Pathogenesis

The aphorism “a broken heart” is well known to be associated with emotional stress by the lay person. Association of TTC with acute emotional and physical stress lends a scientific basis for this observation. But the exact underlying mechanism still proves elusive. Due to the recent recognition of TTC and its low incidence of diagnosis, as mentioned earlier, only a relatively small number of patients have been studied in a few published series. No large studies have confirmed the etiology of TTC (43). A rapidly accumulating body of evidence has led to very interesting insights into the possible pathophysiology of TTC. Most current hypotheses are based on catecholamine surges in the setting of acute emotional or physical stress leading to catecholamine-related cardiac toxic effects (32,44-49) and was first suggested by Wittstein and colleagues (16). In this section we examine various advancements in understanding TTC pathophysiology.

### 5.1 Obstruction of the left ventricular outflow tract

Early investigators observed left ventricular outflow tract (LVOT) obstruction in some patients presenting with TTC. Villarreal and colleagues hypothesized that patients with a sigmoid interventricular septum, small LVOT, reduced LV volume (primarily elderly women) and an abnormal orientation of a slack mitral apparatus have a geometric predisposition to dynamic LVOT obstruction, which may manifest in the setting of intense adrenergic stimulation or hypovolemia (50,51). Elderly females seem to have a higher incidence of basal septal thickening (52), and this could become a substrate for LVOT obstruction leading to severe, transient midcavity obstruction in the setting of a catecholamine surge (53). LVOT obstruction may cause or worsen hypotension due to LV systolic dysfunction by contributing to significant mitral regurgitation secondary to systolic anterior motion of mitral valve and dynamic LVOT obstruction (54). Presence of LVOT may change the management of TTC patients and is detailed in the treatment section of this chapter. However, incidence of LVOT obstruction in patients presenting with TTC in various studies has varied from 11-25% of patients (12,52,55) and is not observed in all patients. Its role in the pathogenesis of TTC is unclear, and it remains uncertain if LVOT obstruction is a cause or a consequence of TTC (49).

### 5.2 Vasospasm of epicardial coronary arteries hypothesis

Clinical presentation of TTC bears close resemblance to an acute MI. Therefore, early hypotheses speculated that an ischemic event triggered by transient coronary plaque rupture (56) or reversible coronary vessel spasm (7) was responsible for “stunning” the ventricle. A few authors reported finding a long left anterior descending artery (LAD) that

wrapped around the apex in their patients presenting with TTC, and it was hypothesized that transient obstruction of epicardial blood flow to the left ventricle in a given coronary bed may lead to the regional akinesis or “ballooning” typically observed in TTC. However, there are multiple problems with such an explanation. For one, the aforementioned coronary artery anatomy is not found on coronary angiography in all patients presenting with TTC. Secondly, spontaneous coronary vasospasm has been reported in only 2% of patients with TTC (12). Furthermore, an acute coronary vessel-obstructing lesion has not been described in patients with TTC immediately after presentation (57) and has been proposed as an exclusion criterion (35) for TTC diagnosis. Thirdly, as mentioned earlier, there are reports of numerous phenotypes of TTC that present with regional hypokinesis that encompasses territories of the left ventricle not supplied by a single vessel (35). Fourthly, histological examination of cardiac tissue in patients with acute MI reveals polymorphonuclear inflammation, whereas TTC is associated with an interstitial mononuclear inflammatory response and considerable increase in extracellular matrix protein and contraction band necrosis—a unique form of myocyte injury characterized by hypercontracted sarcomeres and dense eosinophilic transverse bands associated with catecholamine-excess states like pheochromocytoma and subarachnoid hemorrhage (16,49). Finally, provocative tests with infusion of ergometrine or acetylcholine for inducible coronary vasospasm in patients with TTC were only positive in 28.6% of patients (55) and 27.6% of patients (58) in two published series, respectively. These equivocal results combined with the factors mentioned above make obstruction of blood flow in epicardial coronary vessels seem less likely to explain the pathophysiology of TTC.

### 5.3 Coronary microvascular blood flow abnormalities

Several investigators (11,19,59) have suggested microvascular dysfunction to be a potential pathophysiologic mechanism in TTC. Kume and colleagues demonstrated microcirculation disturbances in patients with TTC by use of Doppler flow-wire assessment (60). Other investigators have used TIMI (Thrombolysis in Myocardial Infarction) frame counts to assess coronary blood flow. Using this technique, Kurisu (59) and colleagues found significantly higher frame counts in TTC compared to a control group. Bybee and colleagues (19) also found abnormal TIMI frame counts in one or more major epicardial vessels in patients with TTC in their published series. These findings suggest that microvascular integrity in TTC is impaired in all coronary arteries in many patients, and the microvascular dysfunction in LAD is comparable to that of patients with acute anterior ST-segment elevation myocardial infarction after recanalization of the infarct-related artery.

Nuclear studies with single-photon emission tomography (SPET) and fluorodeoxyglucose positron emission tomography (FDG-PET) were performed by Kurowski (11) in their patients with TTC and revealed that myocardial glucose metabolism was more affected than perfusion. The authors concluded that this “inverse mismatch” pattern is similar to that seen in postischemic “stunned” myocardium (61).

These findings indicate that diffuse coronary microvascular dysfunction is present in patients with TTC. However, whether this is an effect or cause of this syndrome is unclear (10). This type of microvascular dysfunction, however, can be a result of a surge in catecholamine secretion, which is described in detail later in this chapter.



## 5.4 Catecholamine-induced acute myocardial stunning hypothesis

### 5.4.1 Alterations in calcium handling

Akashi and colleagues were the first to report elevated serum catecholamine levels in patients with TTC (62). Wittstein and colleagues (16) later reported supraphysiologic levels of plasma catecholamines in their series (n=19 patients), which reported plasma levels of epinephrine, norepinephrine and dopamine in patients with TTC to be 2-3 times higher than those of patients with Killip class III MI and 7-32 times higher than the published normal values (63). They also noted higher levels of both neuronal (dihydroxyphenylglycol, dihydroxyphenylglycol and dihydroxyphenylacetic acid) and extraneuronal catecholamines (metanephrine, normetanephrine and neuropeptide Y). In Wittstein's series, the plasma catecholamine levels trended downward by day 7-9 but still remained elevated. They concluded that TTC was associated with activation of adrenomedullary hormonal system and enhanced sympathoneural activity. Similarly, administration of epinephrine at suprapharmacological doses led to induction of stress cardiomyopathy in two cases (64,65). Several investigators (16,32,66) have suggested direct myocardial stunning as a result of the catecholamine surges. Such a stunning could possibly explain the findings in TTC. Catecholamine-overload state is associated with the following histologic changes: 1.) increased production of extracellular matrix leading to a rapid increase in fibrosis; 2.) contraction band necrosis; and 3.) mild neutrophil infiltration (44). There is increased production of oxygen-derived free radicals (67) that interfere with sodium and calcium transporters, resulting in myocyte dysfunction through increased transsarcolemmal calcium influx and cellular calcium overload (68). Mori and colleagues (69) demonstrated that apical myocardium has a higher concentration of beta-adrenoceptors with a concentration gradient decreasing from apex to base. This could explain the enhanced responsiveness to sympathetic stimulation potentially making the apex more vulnerable to sudden surges in circulating catecholamine levels and, thus, could explain the typical phenotype most commonly found in TTC patients (16).

Investigators have noted disturbance of the calcium regulatory system in stress-induced cardiomyopathy. Some animal models have been shown to describe altered expression of the calcium regulatory system protein genes by supraphysiological levels of catecholamines (70,71) (Figure 7).

Sarcolipin regulates sarcoplasmic/endoplasmic reticulum calcium ATPase2 (SERCA) by lowering its affinity for calcium. Elevated catecholamines in TTC cause increased expression of sarcolipin in the acute phase, leading to reduced affinity of SERCA2 for calcium (49,72,73). Elevated levels of catecholamines also lead to reduced expression of SERCA2 messenger RNA levels through intense G-protein-stimulated  $\beta_1$  and  $\beta_2$  adrenergic receptor signaling in animal models (74). The G-protein-stimulated  $\beta_1$ -adrenergic receptor and  $\alpha_1$ -adrenergic receptor can directly modulate SERCA2 gene expression (via cyclic AMP-responsive element binding protein 1 and calcineurin-nuclear factor of activated T cells signaling pathways) (75). Excessive adrenergic signaling could thus explain the cardiotoxicity observed in patients with stress cardiomyopathy from cardiomyocytes calcium overload, mitochondrial calcium overload, reactive oxygen species production and oxidative stress (32,49). However, there is no evidence to suggest that alterations in expression of calcium-handling proteins are responsible for the acute deleterious effects of TTC (49).

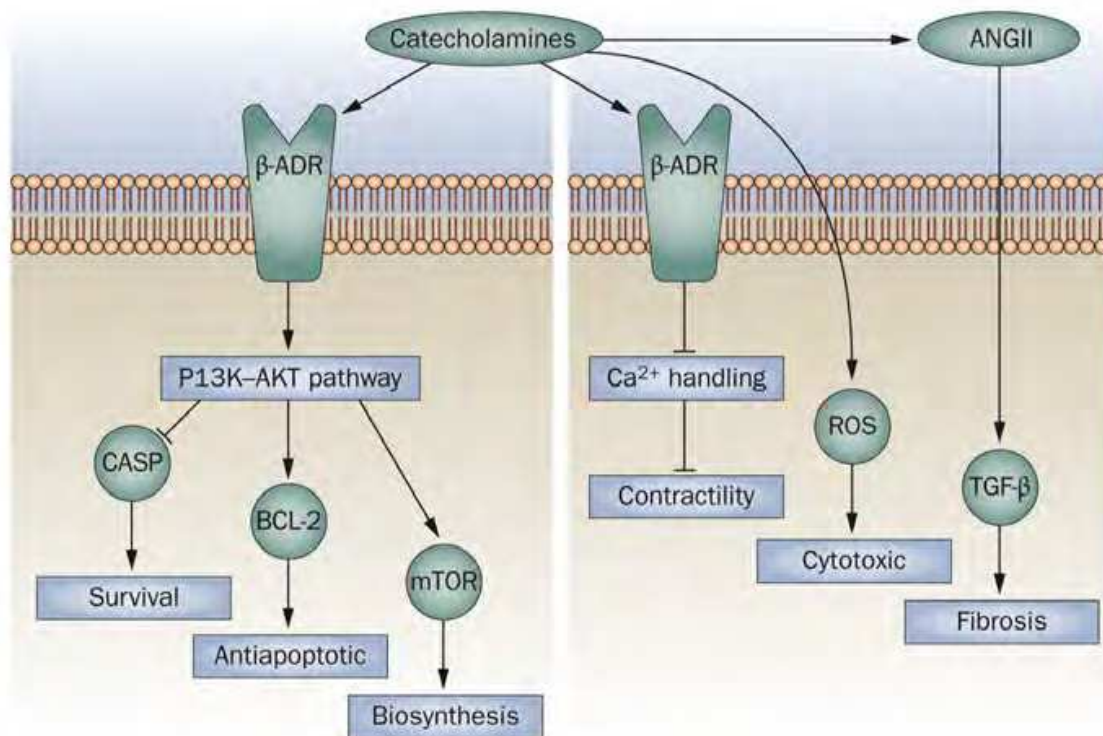

Fig. 7. The pathomechanistic concept of stress cardiomyopathy. Overexpression of catecholamines following a stress event leads to a number of changes that can have either protective or adverse effects. Abbreviations:  $\beta$ -ADR,  $\beta$ -adrenergic receptor; ANGII, angiotensin II; CASP, caspase; mTOR, mammalian target of rapamycin; PI3K-AKT, phosphatidylinositol 3 kinase-AKT; ROS, reactive oxygen species; TGF- $\beta$ , transforming growth factor  $\beta$ . Reproduced from Nef et al. Mechanisms of stress (Takotsubo) cardiomyopathy. *Nat Rev Cardiol* 2010;7:187-193, with permission from Nature Publishing Group.

## 5.4.2 Stimulus trafficking

### 5.4.2.1 Stimulus trafficking causes negative inotropism

Human ventricular cardiomyocytes have two types of  $\beta$ -adrenergic receptors (AR),  $\beta_1$  and  $\beta_2$ , but the concentration of  $\beta_2$  is higher than  $\beta_1$  (4:1) (76). At physiological and elevated concentrations, norepinephrine and epinephrine act via  $\beta_1$ -AR exerting positive inotropic and lusitropic responses through coupling with the Gs protein family. Epinephrine has higher affinity for  $\beta_2$ -AR and activates the Gs protein family, causing positive inotropic response. However, at supraphysiological levels, epinephrine stimulates a negative inotropic effect (77) by causing a switch from  $\beta_2$ -AR Gs protein signaling to  $\beta_2$ -AR Gi protein signaling (78), a process called stimulus trafficking (32). Intense activation of the  $\beta_1$ -AR Gs protein and  $\beta_2$ -AR Gs protein pathways is thought to initiate the switch in signal trafficking from  $\beta_2$ -AR Gs protein to  $\beta_2$ -AR Gi protein coupling (79). The Gi protein pathway exerts a negative inotropic effect through multiple pathways (32).

After the surge in epinephrine levels has cleared from the circulation, negative inotropy-causing  $\beta_2$ -ARs that are coupled to Gi proteins either switch back to Gs protein coupling or are internalized and degraded, enabling cardiomyocytes to recover their inotropic function.

This sequence of events would explain the reported recovery of ventricular function in individuals with stress cardiomyopathy (32).

#### **5.4.2.2 Typical TTC phenotype explained by stimulus trafficking**

In human hearts, the density of the sympathetic nerve endings is approximately 40% greater at the base compared to the apex (80), whereas the concentration of  $\beta$ -ARs is higher in the apical myocardium (69). It has been proposed that the concentration of  $\beta$ -ARs in the apical myocardium is increased to compensate for the decrease in the direct sympathetic innervation, thereby maintaining a balanced responsiveness of the ventricle-to-sympathetic drive (32). Thus, the apex might be more sensitive and responsive to circulating catecholamines. An increasing density of  $\beta$ 2-ARs from the base to the apex could explain the regional difference in response to high catecholamine levels, with circulating epinephrine having a greater influence on apical function, relative to basal function.

### **5.5 Atypical phenotype**

Certain factors can influence the local epinephrine concentration in the myocardium. A study in rabbits demonstrated conversion of norepinephrine to epinephrine by phenylethanolamine N-methyltransferase in the ventricular myocardium (81). Thus, regional differences in epinephrine concentrations can play a role in responsiveness of the myocardium to catecholamines and could explain atypical phenotypes observed in some TTC patients (32).

### **5.6 Female predominance related to hormones**

Some investigators have suggested reduction of estrogen levels in postmenopausal females to be one of the underlying factors of TTC.

Estrogen receptors are expressed on cardiomyocytes (82), thus cardiomyocyte function could be directly affected by estrogen levels. Estrogen has also been shown to significantly suppress SERCA2 expression in ovariectomized rats compared to controls, thus altering cardiac myocyte sarcoplasmic reticulum calcium uptake (83). In the latter study, investigators noted that estrogen and progesterone supplementations were equally effective in preventing changes in ovariectomized hearts.

Men rarely develop stress cardiomyopathy yet are physiologically estrogen-deficient, which suggests that this syndrome is not due to ovarian hormone deficiency. However, effects of hormone deficiency on contractility in the presence of excessive catecholamine levels need further clarification (49).

### **5.7 Possible familial link**

Burgdorf and colleagues (84) recently reported a series of 144 patients with TTC (107 typical cases and 34 atypical cases) in which 26 patients were known to have cancer, while 7 patients were newly diagnosed with cancer. On basis of this observation, they proposed that an association between cancer and TTC cannot be excluded and that patients diagnosed with TTC should undergo screening for cancer. While there might be an association, one possible confounder could be the neurally mediated hypothesis of stress associated with learning about the diagnosis of cancer.

## 6. Treatment

TTC is a self-limiting syndrome; cardiac function returns to pre-TTC levels within a few weeks and patients carry a favorable prognosis (2). However, patients require standard supportive treatment during the acute phase. This treatment is similar to a congestive heart failure treatment regimen with diuretics and vasodilators (16). Vasopressors and beta-agonists should be avoided due to catecholamine-surplus state. Also, epinephrine administered may drive further  $\beta$ 2-AR, Gi protein-mediated negative inotropism (32). Use of  $\beta$ -blockers should be carefully considered as some  $\beta$ -blockers can also cause stimulus trafficking of  $\beta$ 2-ARs to Gi protein coupling (85), which, in the acute phase of TTC, can lead to further suppression of LV function. However, in the long term,  $\beta$ 2-AR/Gi coupling may enhance the ability of  $\beta$ -blockers to protect and improve the function of the failing heart (85). Mechanical circulatory support in patients with intraaortic balloon counter pulsation (IABP) is appropriate to avoid vasopressor support in these patients (16). Administration of intravenous calcium or levosimendan (a calcium-sensitizing agent) has also been suggested as the inotrope of choice in TTC patients (86,87), but has not been clinically validated in any major study. Some investigators have used it to avoid IABP in TTC patients (88). In patients with moderate to severe hemodynamic compromise and echocardiographic evidence of significant LVOT obstruction (with a dynamic gradient possibly accompanied by systolic anterior motion of mitral valve), both IABP counter pulsation and inotropes are relatively contraindicated because they could worsen the dynamic gradient and thereby further jeopardize cardiac function (54,89); treatment should instead be more conservative with careful fluid management to avoid excessive preload reduction,  $\beta$ -blockers if tolerated (to increase diastolic filling time and thus end-diastolic volume) and occasionally peripheral vasoconstrictors (54,90,91). Finally, in patients with life-threatening acute left ventricular failure, temporary use of a LV assist device may be required (32).

## 7. Conclusion

Takotsubo cardiomyopathy is a unique form of transient nonischemic stress-induced cardiomyopathy. A well-recognized syndrome now, two decades after its first reported case, it is also being reported in populations other than postmenopausal women. Even though apical ballooning phenotype is the most common and typical presentation, much confusion has resulted from various nomenclatures being used for different presentations of this syndrome. The underlying mechanism is not fully understood but could be common and explained by changes in molecular pathways like *stimulus trafficking* under supraphysiological levels of catecholamines, and influenced by hormonal status. Clinical history, electrocardiogram and diagnostic imaging with coronary angiography and/or cardiac magnetic resonance imaging that establishes typical phenotypic features of the disease in absence of significant obstructive coronary artery disease are essential for diagnosis and to differentiate it from an acute myocardial infarction. Management focuses on supportive care in the acute phase, while avoiding vasopressor medications. Mortality is low if patients survive the initial critical period and, by definition, they go on to have a full recovery. Recurrence has been reported but is rare. More studies are needed to fully understand the underlying mechanisms.

## 8. References

- [1] Hurst RT, Prasad A, Askew JW 3rd, Sengupta PP, Tajik AJ. Takotsubo cardiomyopathy: a unique cardiomyopathy with variable ventricular morphology. *JACC Cardiovasc Imaging* 2010;3:641-9.
- [2] Tsuchihashi K, Ueshima K, Uchida T, Oh-mura N, Kimura K, Owa M, Yoshiyama M, Miyazaki S, Haze K, Ogawa H, Honda T, Hase M, Kai R, Morii I; Angina Pectoris-Myocardial Infarction Investigations in Japan. Transient left ventricular apical ballooning without coronary artery stenosis: a novel heart syndrome mimicking acute myocardial infarction. Angina Pectoris-Myocardial Infarction Investigations in Japan. *J Am Coll Cardiol* 2001;38:11-8.
- [3] Sharkey SW, Lesser JR, Maron MS, Maron BJ. Why not just call it tako-tsubo cardiomyopathy: a discussion of nomenclature. *J Am Coll Cardiol* 2011;57:1496-7.
- [4] Maron BJ, Towbin JA, Thiene G, Antzelevitch C, Corrado D, Arnett D, Moss AJ, Seidman CE, Young JB; American Heart Association; Council on Clinical Cardiology, Heart Failure and Transplantation Committee; Quality of Care and Outcomes Research and Functional Genomics and Translational Biology Interdisciplinary Working Groups; Council on Epidemiology and Prevention. Contemporary definitions and classification of the cardiomyopathies: an American Heart Association Scientific Statement from the Council on Clinical Cardiology, Heart Failure and Transplantation Committee; Quality of Care and Outcomes Research and Functional Genomics and Translational Biology Interdisciplinary Working Groups; and Council on Epidemiology and Prevention. *Circulation* 2006;113:1807-16.
- [5] Kapoor D, Bybee KA. Stress cardiomyopathy syndrome: a contemporary review. *Curr Heart Fail Rep* 2009;6:265-71.
- [6] Sato H, Tateishi H, Uchida T. Takotsubo-type cardiomyopathy due to multivessel spasm. In: Kodama K, Haze K, Hon M, editors. *Clinical Aspect of Myocardial Injury: From Ischemia to Heart Failure*. Tokyo, Japan: Kagakuhyouronsha; 1990. p. 56-64.
- [7] Dote K, Sato H, Tateishi H, Uchida T, Ishihara M. Myocardial stunning due to simultaneous multivessel coronary spasms: a review of 5 cases. *J Cardiol* 1991;21:203-14.
- [8] Kawai S, Suzuki H, Yamaguchi H, Tanaka K, Sawada H, Aizawa T, Watanabe M, Tamura T, Umawatari K, Kawata M, Nakamura T, Yamanaka O, Okada R. Ampulla cardiomyopathy ('Takotsubo' cardiomyopathy)--reversible left ventricular dysfunction: with ST segment elevation. *Jpn Circ J* 2000;64:156-9.
- [9] Kurisu S, Sato H, Kawagoe T, Ishihara M, Shimatani Y, Nishioka K, Kono Y, Umemura T, Nakamura S. Tako-tsubo-like left ventricular dysfunction with ST-segment elevation: a novel cardiac syndrome mimicking acute myocardial infarction. *Am Heart J* 2002;143:448-55.
- [10] Akashi YJ, Goldstein DS, Barbaro G, Ueyama T. Takotsubo cardiomyopathy: a new form of acute, reversible heart failure. *Circulation* 2008;118:2754-62.
- [11] Kurowski V, Kaiser A, von Hof K, Killermann DP, Mayer B, Hartmann F, Schunkert H, Radke PW. Apical and midventricular transient left ventricular dysfunction syndrome (tako-tsubo cardiomyopathy): frequency, mechanisms, and prognosis. *Chest* 2007;132:809-16.

- [12] Bybee KA, Kara T, Prasad A, Lerman A, Barsness GW, Wright RS, Rihal CS. Systematic review: transient left ventricular apical ballooning: a syndrome that mimics ST-segment elevation myocardial infarction. *Ann Intern Med* 2004;141:858-65.
- [13] Kushiro T, Saito F, Kusama J, Takahashi H, Imazeki T, Tani S, Kikuchi S, Imai S, Matsudaira K, Watanabe I, Hino T, Sato Y, Nakayama T, Nagao K, Kanmatsuse K. Takotsubo-shaped cardiomyopathy with type I CD36 deficiency. *Heart Vessels* 2005;20:123-5.
- [14] Cherian J, Angelis D, Filiberti A, Saperia G. Can takotsubo cardiomyopathy be familial? *Int J Cardiol* 2007;121:74-5.
- [15] Sharkey SW, Lesser JR, Zenovich AG, Maron MS, Lindberg J, Longe TF, Maron BJ. Acute and reversible cardiomyopathy provoked by stress in women from the United States. *Circulation* 2005;111:472-9.
- [16] Wittstein IS, Thiemann DR, Lima JA, Baughman KL, Schulman SP, Gerstenblith G, Wu KC, Rade JJ, Bivalacqua TJ, Champion HC. Neurohumoral features of myocardial stunning due to sudden emotional stress. *N Engl J Med* 2005;352:539-48.
- [17] Inoue M, Shimizu M, Ino H, Yamaguchi M, Terai H, Fujino N, Sakata K, Funada A, Tatami R, Ishise S, Kanaya H, Mabuchi H. Differentiation between patients with takotsubo cardiomyopathy and those with anterior acute myocardial infarction. *Circ J* 2005;69:89-94.
- [18] Sato M, Fujita S, Saito A, Ikeda Y, Kitazawa H, Takahashi M, Ishiguro J, Okabe M, Nakamura Y, Nagai T, Watanabe H, Kodama M, Aizawa Y. Increased incidence of transient left ventricular apical ballooning (so-called 'Takotsubo' cardiomyopathy) after the mid-Niigata Prefecture earthquake. *Circ J* 2006;70:947-53.
- [19] Bybee KA, Prasad A, Barsness GW, Lerman A, Jaffe AS, Murphy JG, Wright RS, Rihal CS. Clinical characteristics and thrombolysis in myocardial infarction frame counts in women with transient left ventricular apical ballooning syndrome. *Am J Cardiol* 2004;94:343-6.
- [20] Yoshida T, Hibino T, Kako N, Murai S, Oguri M, Kato K, Yajima K, Ohte N, Yokoi K, Kimura G. A pathophysiologic study of tako-tsubo cardiomyopathy with F-18 fluorodeoxyglucose positron emission tomography. *Eur Heart J* 2007;28:2598-604.
- [21] Akashi YJ, Musha H, Kida K, Itoh K, Inoue K, Kawasaki K, Hashimoto N, Miyake F. Reversible ventricular dysfunction takotsubo cardiomyopathy. *Eur J Heart Fail* 2005;7:1171-6.
- [22] Schoof S, Bertram H, Hohmann D, Jack T, Wessel A, Yelbuz TM. Takotsubo cardiomyopathy in a 2-year-old girl: 3-dimensional visualization of reversible left ventricular dysfunction. *J Am Coll Cardiol* 2010;55:e5.
- [23] Hafiz AM, Jan F, Allaqaband S. The near fatal crossing: a rare recurrence of takotsubo cardiomyopathy in a 66-year-old woman. *Internet Journal of Cardiology* 2009;7.
- [24] Takizawa M, Kobayakawa N, Uozumi H, Yonemura S, Kodama T, Fukusima K, Takeuchi H, Kaneko Y, Kaneko T, Fujita K, Honma Y, Aoyagi T. A case of transient left ventricular ballooning with pheochromocytoma, supporting pathogenetic role of catecholamines in stress-induced cardiomyopathy or takotsubo cardiomyopathy. *Int J Cardiol* 2007;114:e15-7.

- [25] Gujja KR, Aslam AF, Privman V, Tejani F, Vasavada B. Initial presentation of pheochromocytoma with Takotsubo cardiomyopathy: a brief review of literature. *J Cardiovasc Med (Hagerstown)* 2010;11:49-52.
- [26] Rossi AP, Bing-You RG, Thomas LR. Recurrent takotsubo cardiomyopathy associated with pheochromocytoma. *Endocr Pract* 2009;15:560-2.
- [27] Sanchez-Recalde A, Costero O, Oliver JM, Iborra C, Ruiz E, Sobrino JA. Images in cardiovascular medicine. Pheochromocytoma-related cardiomyopathy: inverted Takotsubo contractile pattern. *Circulation* 2006;113:e738-9.
- [28] Santana-Cabrera L, Escot CR, Medina Gil JM, Ortiz CP. Takotsubo Cardiomyopathy Associated with Acute Subarachnoid Hemorrhage. *J Emerg Med* 2010 Oct 6. [Epub ahead of print]
- [29] Kittisupamongkol W. Takotsubo cardiomyopathy in subarachnoid hemorrhage. *Int J Cardiol* 2010;144:324; author reply 325.
- [30] Das M, Gonsalves S, Saha A, Ross S, Williams G. Acute subarachnoid haemorrhage as a precipitant for takotsubo cardiomyopathy: a case report and discussion. *Int J Cardiol* 2009;132:283-5.
- [31] Ono Y, Kawamura T, Ito J, Kanayama S, Miura T, Kikuchi F. Ampulla (takotsubo) cardiomyopathy associated with subarachnoid hemorrhage worsening in the late phase of vasospasm--case report. *Neurol Med Chir (Tokyo)* 2004;44:72-4.
- [32] Lyon AR, Rees PS, Prasad S, Poole-Wilson PA, Harding SE. Stress (Takotsubo) cardiomyopathy--a novel pathophysiological hypothesis to explain catecholamine-induced acute myocardial stunning. *Nat Clin Pract Cardiovasc Med* 2008;5:22-9.
- [33] Song BG, Park SJ, Noh HJ, Jo HC, Choi JO, Lee SC, Park SW, Jeon ES, Kim DK, Oh JK. Clinical characteristics, and laboratory and echocardiographic findings in takotsubo cardiomyopathy presenting as cardiogenic shock. *J Crit Care* 2010;25:329-35.
- [34] Desmet WJ, Adriaenssens BF, Dens JA. Apical ballooning of the left ventricle: first series in white patients. *Heart* 2003;89:1027-31.
- [35] Prasad A, Lerman A, Rihal CS. Apical ballooning syndrome (Tako-Tsubo or stress cardiomyopathy): a mimic of acute myocardial infarction. *Am Heart J* 2008;155:408-17.
- [36] Singh NK, Rumman S, Mikell FL, Nallamotheu N, Rangaswamy C. Stress cardiomyopathy: clinical and ventriculographic characteristics in 107 North American subjects. *Int J Cardiol* 2010;141:297-303.
- [37] Bielecka-Dabrowa A, Mikhailidis DP, Hannam S, Rysz J, Michalska M, Akashi YJ, Banach M. Takotsubo cardiomyopathy--the current state of knowledge. *Int J Cardiol* 2010;142:120-5.
- [38] Kurisu S, Inoue I, Kawagoe T, Ishihara M, Shimatani Y, Nakama Y, Maruhashi T, Kagawa E, Dai K, Matsushita J, Ikenaga H. Prevalence of incidental coronary artery disease in tako-tsubo cardiomyopathy. *Coron Artery Dis* 2009;20:214-8.
- [39] Madhavan M, Prasad A. Proposed Mayo Clinic criteria for the diagnosis of Tako-Tsubo cardiomyopathy and long-term prognosis. *Herz* 2010 Jun 3. [Epub ahead of print]
- [40] Mitchell JH, Hadden TB, Wilson JM, Achari A, Muthupillai R, Flamm SD. Clinical features and usefulness of cardiac magnetic resonance imaging in assessing

- myocardial viability and prognosis in Takotsubo cardiomyopathy (transient left ventricular apical ballooning syndrome). *Am J Cardiol* 2007;100:296-301.
- [41] Deetjen AG, Conradi G, Mollmann S, Rad A, Hamm CW, Dill T. Value of gadolinium-enhanced magnetic resonance imaging in patients with Tako-Tsubo-like left ventricular dysfunction. *J Cardiovasc Magn Reson* 2006;8:367-72.
- [42] Madhavan M, Rihal CS, Lerman A, Prasad A. Acute heart failure in apical ballooning syndrome (Tako-Tsubo/stress cardiomyopathy): clinical correlates and Mayo Clinic risk score. *J Am Coll Cardiol* 2011;57:1400-1.
- [43] Tarkin JM, Khetyar M, Kaski JC. Management of Tako-tsubo syndrome. *Cardiovasc Drugs Ther* 2008;22:71-7.
- [44] Nef HM, Möllmann H, Kostin S, Troidl C, Voss S, Weber M, Dill T, Rolf A, Brandt R, Hamm CW, Elsässer A. Tako-Tsubo cardiomyopathy: intraindividual structural analysis in the acute phase and after functional recovery. *Eur Heart J* 2007;28:2456-64.
- [45] Nef HM, Möllmann H, Elsässer A. Tako-tsubo cardiomyopathy (apical ballooning). *Heart* 2007;93:1309-15.
- [46] Nef HM, Möllmann H, Troidl C, Kostin S, Voss S, Hilpert P, Behrens CB, Rolf A, Rixe J, Weber M, Hamm CW, Elsässer A. Abnormalities in intracellular Ca<sup>2+</sup> regulation contribute to the pathomechanism of Tako-Tsubo cardiomyopathy. *Eur Heart J* 2009;30:2155-64.
- [47] Nef HM, Möllmann H, Hilpert P, Troidl C, Voss S, Rolf A, Behrens CB, Weber M, Hamm CW, Elsässer A. Activated cell survival cascade protects cardiomyocytes from cell death in Tako-Tsubo cardiomyopathy. *Eur J Heart Fail* 2009;11:758-64.
- [48] Akashi YJ, Nef HM, Möllmann H, Ueyama T. Stress cardiomyopathy. *Annu Rev Med* 2010;61:271-86.
- [49] Nef HM, Möllmann H, Akashi YJ, Hamm CW. Mechanisms of stress (Takotsubo) cardiomyopathy. *Nat Rev Cardiol* 2010;7:187-93.
- [50] Villareal RP, Achari A, Wilansky S, Wilson JM. Anteroapical stunning and left ventricular outflow tract obstruction. *Mayo Clin Proc* 2001;76:79-83.
- [51] Fefer P, Chelvanathan A, Dick AJ, Teitelbaum EJ, Strauss BH, Cohen EA. Takotsubo cardiomyopathy and left ventricular outflow tract obstruction. *J Interv Cardiol* 2009;22:444-52.
- [52] El Mahmoud R, Mansencal N, Pillière R, Leyer F, Abbou N, Michaud P, Nallet O, Digne F, Lacombe P, Cattan S, Dubourg O. Prevalence and characteristics of left ventricular outflow tract obstruction in Tako-Tsubo syndrome. *Am Heart J* 2008;156:543-8.
- [53] Merli E, Sutcliffe S, Gori M, Sutherland GG. Tako-Tsubo cardiomyopathy: new insights into the possible underlying pathophysiology. *Eur J Echocardiogr* 2006;7:53-61.
- [54] Shah BN, Curzen NP. Dynamic left ventricular outflow tract obstruction and acute heart failure in tako-tsubo cardiomyopathy. *J Am Coll Cardiol* 2011;58:1195-6.
- [55] Gianni M, Dentali F, Grandi AM, Sumner G, Hiralal R, Lonn E. Apical ballooning syndrome or takotsubo cardiomyopathy: a systematic review. *Eur Heart J* 2006;27:1523-9.
- [56] Ibanez B, Choi BG, Navarro F, Farre J. Tako-tsubo syndrome: a form of spontaneous aborted myocardial infarction? *Eur Heart J* 2006;27:1509-10.

- [57] Desmet W. Dynamic LV obstruction in apical ballooning syndrome: the chicken or the egg. *Eur J Echocardiogr* 2006;7:1-4.
- [58] Pilgrim TM, Wyss TR. Takotsubo cardiomyopathy or transient left ventricular apical ballooning syndrome: A systematic review. *Int J Cardiol* 2008;124:283-92.
- [59] Kurisu S, Inoue I, Kawagoe T, Ishihara M, Shimatani Y, Nishioka K, Umemura T, Nakamura S, Yoshida M, Sato H. Myocardial perfusion and fatty acid metabolism in patients with tako-tsubo-like left ventricular dysfunction. *J Am Coll Cardiol* 2003;41:743-8.
- [60] Kume T, Akasaka T, Kawamoto T, Watanabe N, Yoshitani H, Akiyama M, Koyama Y, Neishi Y, Tsukiji M, Yoshida K. [Relationship between coronary flow reserve and recovery of regional left ventricular function in patients with tako-tsubo-like transient left ventricular dysfunction]. *J Cardiol* 2004;43:123-9.
- [61] Trevisi GP, Sheiban I. Chronic ischaemic ('hibernating') and postischaemic ('stunned') dysfunctional but viable myocardium. *Eur Heart J* 1991;12 Suppl G:20-6.
- [62] Akashi YJ, Nakazawa K, Sakakibara M, Miyake F, Koike H, Sasaka K. The clinical features of takotsubo cardiomyopathy. *QJM* 2003;96:563-73.
- [63] Goldstein DS, Eisenhofer G, Kopin IJ. Sources and significance of plasma levels of catechols and their metabolites in humans. *J Pharmacol Exp Ther* 2003;305:800-11.
- [64] Volz HC, Erbel C, Berentelg J, Katus HA, Frey N. Reversible left ventricular dysfunction resembling Takotsubo syndrome after self-injection of adrenaline. *Can J Cardiol* 2009;25:e261-2.
- [65] Litvinov IV, Kotowycz MA, Wassmann S. Iatrogenic epinephrine-induced reverse Takotsubo cardiomyopathy: direct evidence supporting the role of catecholamines in the pathophysiology of the "broken heart syndrome." *Clin Res Cardiol* 2009;98:457-62.
- [66] Khullar M, Datta BN, Wahi PL, Chakravarti RN. Catecholamine-induced experimental cardiomyopathy--a histopathological, histochemical and ultrastructural study. *Indian Heart J* 1989;41:307-13.
- [67] Singal PK, Kapur N, Dhillon KS, Beamish RE, Dhalla NS. Role of free radicals in catecholamine-induced cardiomyopathy. *Can J Physiol Pharmacol* 1982;60:1390-7.
- [68] Bolli R, Marbán E. Molecular and cellular mechanisms of myocardial stunning. *Physiol Rev* 1999;79:609-34.
- [69] Mori H, Ishikawa S, Kojima S, Hayashi J, Watanabe Y, Hoffman JI, Okino H. Increased responsiveness of left ventricular apical myocardium to adrenergic stimuli. *Cardiovasc Res* 1993;27:192-8.
- [70] Stein B, Bartel S, Kirchhefer U, Kokott S, Krause EG, Neumann J, Schmitz W, Scholz H. Relation between contractile function and regulatory cardiac proteins in hypertrophied hearts. *Am J Physiol* 1996;270(6 Pt 2):H2021-8.
- [71] Boluyt MO, Long X, Eschenhagen T, Mende U, Schmitz W, Crow MT, Lakatta EG. Isoproterenol infusion induces alterations in expression of hypertrophy-associated genes in rat heart. *Am J Physiol* 1995;269(2 Pt 2):H638-47.
- [72] Babu GJ, Bhupathy P, Petrashevskaya NN, Wang H, Raman S, Wheeler D, Jagatheesan G, Wiczorek D, Schwartz A, Janssen PM, Ziolo MT, Periasamy M. Targeted overexpression of sarcolipin in the mouse heart decreases sarcoplasmic reticulum calcium transport and cardiac contractility. *J Biol Chem* 2006;281:3972-9.

- [73] Asahi M, Otsu K, Nakayama H, Hikoso S, Takeda T, Gramolini AO, Trivieri MG, Oudit GY, Morita T, Kusakari Y, Hirano S, Hongo K, Hirotani S, Yamaguchi O, Peterson A, Backx PH, Kurihara S, Horii M, MacLennan DH. Cardiac-specific overexpression of sarcolipin inhibits sarco(endo)plasmic reticulum Ca<sup>2+</sup> ATPase (SERCA2a) activity and impairs cardiac function in mice. *Proc Natl Acad Sci U S A* 2004;101:9199-204.
- [74] Linck B, Bokník P, Baba HA, Eschenhagen T, Haverkamp U, Jäckel E, Jones LR, Kirchhefer U, Knapp J, Läter S, Müller FU, Schmitz W, Scholz H, Syska A, Vahlensieck U, Neumann J. Long-term beta adrenoceptor-mediated alteration in contractility and expression of phospholamban and sarcoplasmic reticulum Ca(++)-ATPase in mammalian ventricle. *J Pharmacol Exp Ther* 1998;286:531-8.
- [75] Lipskaia L, Lompré AM. Alteration in temporal kinetics of Ca<sup>2+</sup> signaling and control of growth and proliferation. *Biol Cell* 2004;96:55-68.
- [76] Port JD, Bristow MR. Altered beta-adrenergic receptor gene regulation and signaling in chronic heart failure. *J Mol Cell Cardiol* 2001;33:887-905.
- [77] Heubach JF, Ravens U, Kaumann AJ. Epinephrine activates both Gs and Gi pathways, but norepinephrine activates only the Gs pathway through human beta2-adrenoceptors overexpressed in mouse heart. *Mol Pharmacol* 2004;65:1313-22.
- [78] Heubach JF, Blaschke M, Harding SE, Ravens U, Kaumann AJ. Cardiostimulant and cardiodepressant effects through overexpressed human beta2-adrenoceptors in murine heart: regional differences and functional role of beta1-adrenoceptors. *Naunyn Schmiedebergs Arch Pharmacol* 2003;367:380-90.
- [79] Zamah AM, Delahunty M, Luttrell LM, Lefkowitz RJ. Protein kinase A-mediated phosphorylation of the beta 2-adrenergic receptor regulates its coupling to Gs and Gi. Demonstration in a reconstituted system. *J Biol Chem* 2002;277:31249-56.
- [80] Kawano H, Okada R, Yano K. Histological study on the distribution of autonomic nerves in the human heart. *Heart Vessels* 2003;18:32-9.
- [81] Kuroko Y, Yamazaki T, Tokunaga N, Akiyama T, Kitagawa H, Ishino K, Sano S, Mori H. Cardiac epinephrine synthesis and ischemia-induced myocardial epinephrine release. *Cardiovasc Res* 2007;74:438-44.
- [82] Grohé C, Kahlert S, Löbbert K, Stimpel M, Karas RH, Vetter H, Neyses L. Cardiac myocytes and fibroblasts contain functional estrogen receptors. *FEBS Lett* 1997;416:107-12.
- [83] Bupha-Intr T, Wattanapermpool J. Regulatory role of ovarian sex hormones in calcium uptake activity of cardiac sarcoplasmic reticulum. *Am J Physiol Heart Circ Physiol* 2006;291:H1101-8.
- [84] Burgdorf C, Nef HM, Haghi D, Kurowski V, Radke PW. Tako-tsubo (stress-induced) cardiomyopathy and cancer. *Ann Intern Med* 2010;152:830-1.
- [85] Harding SE, Gong H. beta-adrenoceptor blockers as agonists: coupling of beta2-adrenoceptors to multiple G-proteins in the failing human heart. *Congest Heart Fail* 2004;10:181-5; quiz 186-7.
- [86] Padayachee L. Levosimendan: the inotrope of choice in cardiogenic shock secondary to takotsubo cardiomyopathy? *Heart Lung Circ* 2007;16 Suppl 3:S65-70.

- [87] De Santis V, Vitale D, Tritapepe L, Greco C, Pietropaoli P. Use of levosimendan for cardiogenic shock in a patient with the apical ballooning syndrome. *Ann Intern Med* 2008;149:365-7.
- [88] Antonini M, Stazi GV, Cirasa MT, Garotto G, Frustaci A. Efficacy of levosimendan in Takotsubo-related cardiogenic shock. *Acta Anaesthesiol Scand* 2010;54:119-20.
- [89] Brown ML, Abel MD, Click RL, Morford RG, Dearani JA, Sundt TM, Orszulak TA, Schaff HV. Systolic anterior motion after mitral valve repair: is surgical intervention necessary? *J Thor Cardiovasc Surg* 2007;133:136-43.
- [90] Madhavan M, Pislaru SV, Prasad A. Reply. *J Am Coll Cardiol* 2011;58:1196.
- [91] Kyuma M, Tsuchihashi K, Shinshi Y, Hase M, Nakata T, Ooiwa H, Abiru M, Hikita N, Adachi T, Shoji T, Fujise Y, Shimamoto K. Effect of intravenous propranolol on left ventricular apical ballooning without coronary artery stenosis (ampulla cardiomyopathy): three cases. *Circ J* 2002;66:1181-4.

IntechOpen



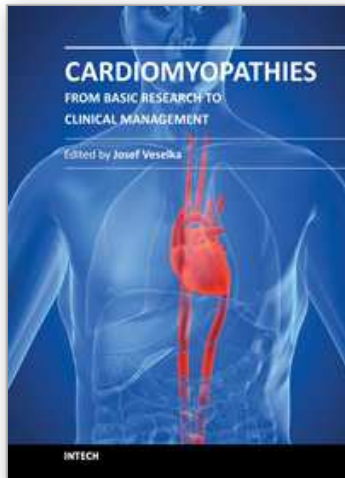

## **Cardiomyopathies - From Basic Research to Clinical Management**

Edited by Prof. Josef Veselka

ISBN 978-953-307-834-2

Hard cover, 800 pages

**Publisher** InTech

**Published online** 15, February, 2012

**Published in print edition** February, 2012

Cardiomyopathy means "heart (cardio) muscle (myo) disease (pathy)". Currently, cardiomyopathies are defined as myocardial disorders in which the heart muscle is structurally and/or functionally abnormal in the absence of a coronary artery disease, hypertension, valvular heart disease or congenital heart disease sufficient to cause the observed myocardial abnormalities. This book provides a comprehensive, state-of-the-art review of the current knowledge of cardiomyopathies. Instead of following the classic interdisciplinary division, the entire cardiovascular system is presented as a functional unity, and the contributors explore pathophysiological mechanisms from different perspectives, including genetics, molecular biology, electrophysiology, invasive and non-invasive cardiology, imaging methods and surgery. In order to provide a balanced medical view, this book was edited by a clinical cardiologist.

### **How to reference**

In order to correctly reference this scholarly work, feel free to copy and paste the following:

Abdul Moiz Hafiz, M. Fuad Jan, Timothy E. Paterick, Suhail Allaqaband and A. Jamil Tajik (2012). Takotsubo Cardiomyopathy, *Cardiomyopathies - From Basic Research to Clinical Management*, Prof. Josef Veselka (Ed.), ISBN: 978-953-307-834-2, InTech, Available from: <http://www.intechopen.com/books/cardiomyopathies-from-basic-research-to-clinical-management/takotsubo-cardiomyopathy>

**INTECH**  
open science | open minds

### **InTech Europe**

University Campus STeP Ri  
Slavka Krautzeka 83/A  
51000 Rijeka, Croatia  
Phone: +385 (51) 770 447  
Fax: +385 (51) 686 166  
[www.intechopen.com](http://www.intechopen.com)

### **InTech China**

Unit 405, Office Block, Hotel Equatorial Shanghai  
No.65, Yan An Road (West), Shanghai, 200040, China  
中国上海市延安西路65号上海国际贵都大饭店办公楼405单元  
Phone: +86-21-62489820  
Fax: +86-21-62489821

© 2012 The Author(s). Licensee IntechOpen. This is an open access article distributed under the terms of the [Creative Commons Attribution 3.0 License](#), which permits unrestricted use, distribution, and reproduction in any medium, provided the original work is properly cited.

IntechOpen

IntechOpen