

We are IntechOpen, the world's leading publisher of Open Access books Built by scientists, for scientists

4,800

Open access books available

122,000

International authors and editors

135M

Downloads

Our authors are among the

154

Countries delivered to

TOP 1%

most cited scientists

12.2%

Contributors from top 500 universities



WEB OF SCIENCE™

Selection of our books indexed in the Book Citation Index
in Web of Science™ Core Collection (BKCI)

Interested in publishing with us?
Contact book.department@intechopen.com

Numbers displayed above are based on latest data collected.
For more information visit www.intechopen.com



Management of Hypertrophic Obstructive Cardiomyopathy with a Focus on Alcohol Septal Ablation

Josef Veselka

*Department of Cardiology, 2nd Medical School, Charles University,
University Hospital Motol, Prague
Czech Republic*

1. Introduction

Hypertrophic cardiomyopathy (HCM) is a complex cardiac disease with unique pathophysiological characteristics and a great diversity of morphological, functional, and clinical features. HCM is defined as primary myocardial hypertrophy in the absence of aortic valve disease or significant hypertension (Elliott, 2008)

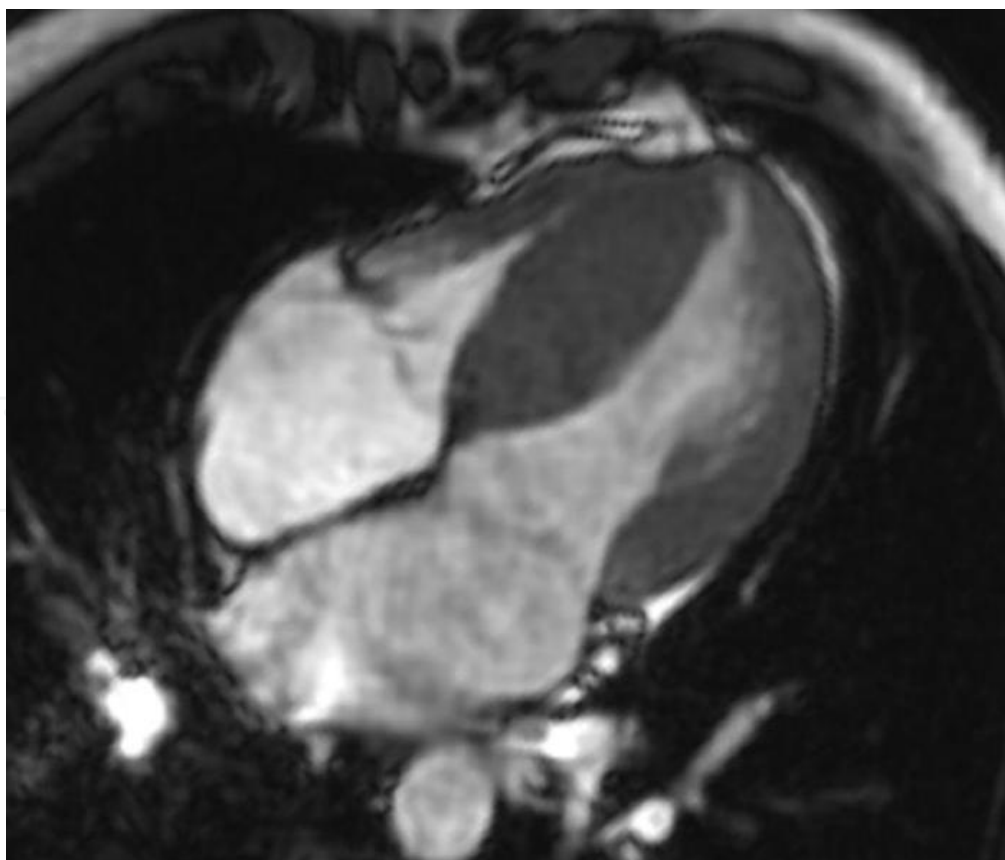

Fig. 1. Magnetic resonance imaging; hypertrophic left and right ventricle.

Several observations suggest that the prevalence of HCM is globally 1 in 500 (Maron, 1994). The condition therefore seems to be a common genetic malformation of the heart. The clinical course varies markedly. Some patients remain asymptomatic throughout their whole lives, some have severe symptomatology of heart failure or angina pectoris, while others die suddenly even in the absence of previous symptoms. The annual mortality rate varies in different studies. In unselected populations, it has been reported to be about 1% (Elliott, 2008). These observations suggest that a substantial proportion of patients with HCM has a more favourable course than previously believed. Two thirds of patients with HCM display evidence of obstruction in the left ventricular outflow tract (hypertrophic obstructive cardiomyopathy, HOCM), that is negatively associated with prognosis of the patients.

During the last decade, technological developments in non-surgical treatment have provided new therapeutic options for patients with this disease. Recent changes have also generated considerable questions about the optimal management of HOCM and the role of percutaneous alcohol septal ablation (ASA) (Veselka, 2007).

With respect to various clinical courses, it seems to be impossible to define precise guidelines for management. As in many diseases, it is often necessary to individualise therapy.

2. Drug therapy of patients with hypertrophic obstructive cardiomyopathy

Drug therapy is used as the initial measure for controlling cardiac symptoms that has resulted in functional limitation. Beta-blockers and verapamil have traditionally been administered on an empirical basis, relying on the patient's subjective perception of benefit. Drug selection is based on preferences of individual physicians. Most favour beta-blockers over verapamil for use in initial treatment, although it is not of critical importance which drug is used first.

There is no evidence that beta-blockers or verapamil protect patients with HOCM from sudden death. On the other hand, they are able to relieve symptoms in the majority of patients. Whether these drugs should be used prophylactically to delay disease progression and improve prognosis in asymptomatic patients has been a subject of debate for many years. The effectiveness of a prophylactic treatment has not been tested prospectively because study populations are small and traditional endpoints are infrequent (death, clinical deterioration). Accordingly, we reserve medical therapy only for symptomatic patients.

3. Surgery to relieve the left ventricular obstruction

The group of patients who have both a large outflow gradient and severe symptoms and also do not respond to medical treatment are the best candidates for surgery. Based on outstanding experience of several surgical centres worldwide, myectomy has become the primary therapeutic option for patients with severe symptoms and marked functional disability (McCully, 1996). Surgical reduction of the outflow gradient is achieved by removing a small amount of muscle (5 to 10 g) from the basal septum. Recently, some surgeons have performed more extended myectomies and reconstruction of the subvalvular mitral apparatus. In these cases, the septal myectomy deeply extends into the left ventricular cavity. Subsequently, both papillary muscles are mobilised and all hypertrophied muscular trabeculae are also resected. Mitral valve replacement has also been used as an alternative therapy in selected patients, but the role of this operation remains unsettled.

Surgery substantially reduces the basal outflow gradient in more than 90% of patients and provides large improvements in objective measures of symptoms and functional status.

However, the procedure requires extracorporeal circulation and great surgical experience. Mortality rates less than 2% are achieved only in heart centres with extensive surgical experience and numerous performed procedures. The effect of surgery on survival is not known. Accordingly, surgery is not performed in asymptomatic or mildly symptomatic patients.

4. Cardiac pacing to relieve the left ventricular obstruction

The role of cardiac pacing in reducing the left ventricular outflow gradient in HOCM was first reported more than 40 years ago (Gilgenkrantz, 1968). At the same time, it had been noticed that patients who developed left bundle branch block after septal myectomy had a better functional outcome. Sporadic reports over the years have culminated in the interest of cardiac pacing in the 1990s.

In the early 1990s, several observational studies reported that dual-chamber pacing with shortened A-V delay was associated with both substantial decrease in the outflow gradient and symptomatic improvement of patients unresponsive to drug treatment. However, the mechanisms by which pacing might reduce outflow gradient was not understood. Later, three more carefully controlled and randomised studies found the effects of cardiac pacing to be less favourable (Linde, 1999; Maron, 1999; Nishimura, 1997). These studies were randomised, double-blind and crossover. Subjective symptomatic improvement was reported with similar frequency by patients after three months pacing and after the same period without pacing. Objective measurements of exercise capacity (for example maximal oxygen consumption) with and without pacing did not differ significantly. These findings suggested that a placebo effect might play an important role in the symptomatic improvement reported by the paced patients. Currently, cardiac pacing cannot be regarded as a primary treatment for patients with HOCM, although a modest reduction in outflow gradient is achieved in a number of paced patients. Probably a small subset of patients could profit from pacing, but this effect is inconsistent and usually only modest. Therefore, further randomized, controlled trials should be undertaken to resolve the uncertainties surrounding the utility and efficacy of cardiac pacing in patients with HOCM.

5. Alcohol septal ablation to relieve the left ventricular obstruction

The idea of inducing a septal infarction by catheter techniques was suggested by the observation that myocardial function of selected areas of the left ventricle can be suppressed by balloon occlusion of the supplying artery during angioplasty. The outflow pressure gradient in HOCM decreased significantly when the first septal artery was temporarily occluded by an angioplasty balloon catheter (Sigwart, 1982). This concept was also supported by observations that the outflow pressure gradient decreased after anterior myocardial infarction in HOCM patients.

Sigwart published his experience with “non-surgical myocardial reduction” of three patients with HOCM in 1995 (Sigwart, 1995). However, at the same time, other centres in Germany also started with the same interventional procedure (Kuhn, 2010). Since then, several modifications of the original technique have been described. The majority of authors prefer an echocardiography-guided anatomical approach for identifying the target septal branch (Veselka, 2007), where the target septal branch is detected using myocardial contrast echocardiography (MCE). Estimation of the size of the septal vascular territory with MCE is accurate and safe. Using MCE, it is possible to delineate the perfusion bed of the septal perforators and predict the infarct size that follows the alcohol injection.

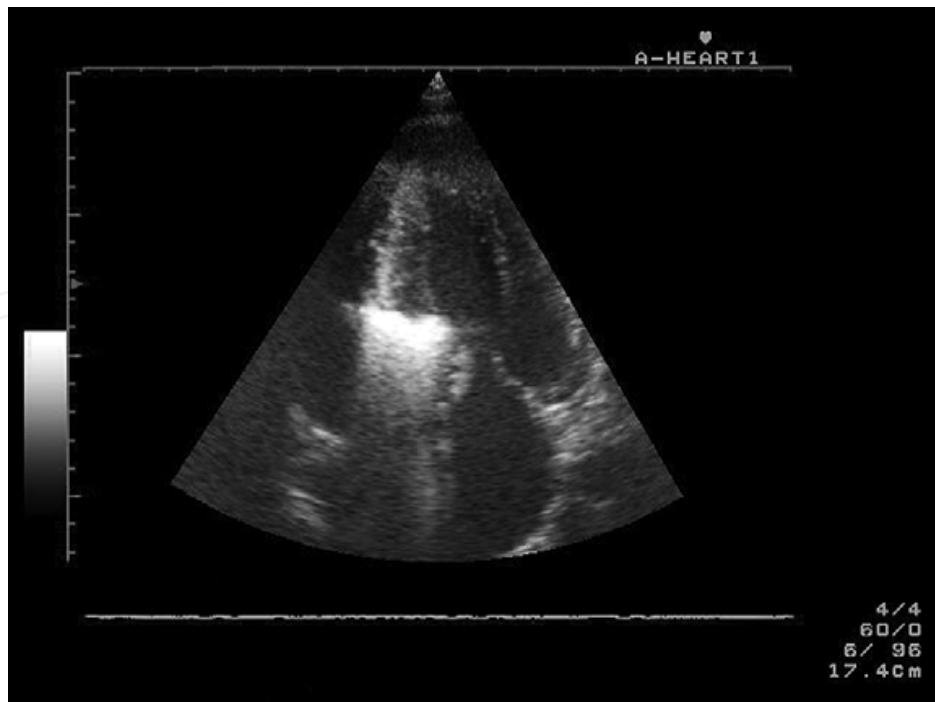

Fig. 2. Transthoracic echocardiography, apical 4-chamber view with optimal opacification of the basal interventricular septum by echocontrast medium.

Recently, we have proposed the use of real-time myocardial contrast echocardiography with very low mechanical index that allows better delineation of the target area than conventional contrast echocardiography (Veselka, 2009).



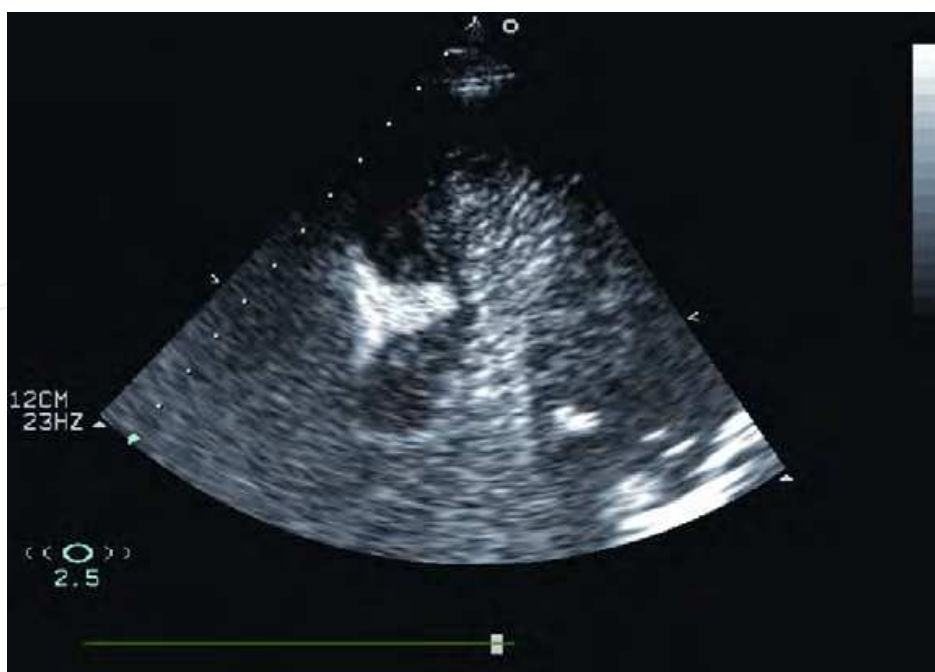

Fig. 3. Transthoracic echocardiography, apical 4-chamber view with real time myocardial contrast echocardiography utilizing power modulation and intracoronary injection of small amount of echocontrast agent.

There is a significant correlation between MCE septal area and reduction of outflow gradient. In general, a higher biomarker level (extent of necrosis) was detected with larger sections of the infarcted septum. However, since alcohol injection is directed mainly to the portion of the septum causing the obstruction, many patients have a small defect with a large reduction of outflow gradient. Additionally, it has been found that MCE in 5 to 10% of cases shows contrast within myocardium away from the septal target area, indicating threatening misplacement of the myocardial necrosis. Accordingly, necrotisation of myocardium distant from the septal target area as a source of potentially fatal complications can be avoided by this approach. The introduction of echocardiographic guidance of ASA led to an improvement in haemodynamic results, despite a decrease in the infarcted septal area estimated by the maximal creatine kinase rise.

5.1 Indication

Accepted patient selection criteria for ASA were as follows: (1) anatomical findings of marked septal hypertrophy that projects from the LVOT; (2) dynamic obstruction of LVOT; (3) unresponsiveness to the medical therapy. There were no sufficient data available to confirm exact haemodynamic (pressure gradient > 50 mmHg), anatomical (septum thickness > 18 mm) or clinical (dyspnoea with NYHA class III or IV) criteria that resulted in a certain relaxation of indications in clinical practice. Patients with moderate symptoms were treated if they had high gradients and additional findings, such as recurrent exercise-induced syncope, markedly abnormal blood pressure response at exercise, paroxysmal atrial fibrillation or extremely high pressure gradient after provocative manoeuvres (Valsalva manoeuvre or use of nitrates). It is a very important question in clinical practice whether the increased risk of sudden cardiac death associated with LVOT obstruction justifies the use of ASA in slightly symptomatic or completely asymptomatic patients. At present, there are no sufficient data to answer this question. However, a relatively low risk of sudden death in asymptomatic patients with obstruction and none of the recognised risk factors for sudden death (1. ventricular tachycardia, 2. abnormal exercise blood pressure response, 3. family history of premature death, 4. unexplained syncope, 5. severe left ventricular hypertrophy in any myocardial segment > 30 mm) suggests that aggressive interventions are unjustified in this group. The situation in asymptomatic patients with obstruction and additional risk factors is less clear. The approach must be individualised. It seems to be reasonable to implant an AV-sequential implantable cardioverter-defibrillator (ICD) to try atrio-ventricular sequential pacing to reduce obstruction for 6 months, and then to perform ASA if needed. Nevertheless, ASA as the primary treatment is still unjustified in this group of patients, given potential mortality and morbidity associated with this procedure. Patient preference should, of course, be considered in such discussion and surgical myectomy should be mentioned as the gold standard in most western countries.

5.2 Alcohol septal ablation procedure

We usually recommend the following course of ASA procedure. A temporary pacemaker is placed in the apex of the right ventricle in everyone except patients who already have a permanent dual-chamber pacemaker in place. However, fluctuation of the pacing threshold has to be anticipated if the lead is directed towards the septum, i.e., with the tip in proximity to the ablation lesion. A multipurpose catheter is advanced through the aortic valve into the

apex of the left ventricle and intraventricular gradient is measured by a pull-back technique. A 6 or 7F guiding catheter is then engaged into the ostium of the left coronary artery. Initial angiography is performed to localise the origin of septal arteries. Over-the-wire balloon catheter is introduced over a coronary wire into one of the major and proximal septal perforators and inflated. Contrast medium is injected through the central balloon lumen to delineate the area supplied by the septal branch and to ensure that balloon inflation prevents spillage into the left anterior descending artery. Contrast myocardial echocardiography is performed to delineate the area to be infarcted (Figures 1 and 2) and to exclude contrast (and subsequently alcohol) deposition in remote myocardial regions like the left ventricular posterior wall or papillary muscles. The optimal septal branch is identified by opacification of the area in the basal septum that is adjacent to the zone of maximal acceleration of the outflow jet and includes the point of coaptation between the septum and anterior mitral leaflet. Usually, the target septal branch originates from the proximal segment of the left anterior descending artery. However, in exceptional cases, it originates from diagonal or intermediate branches of the left coronary artery. Depending on the septal artery size and septal thickness, 1 to 2 ml of absolute ethanol are very slowly (2 to 3 minutes) instilled through the lumen of the inflated balloon catheter and left in place for 5 minutes. After balloon deflation and removal, angiography is done to confirm the patency of the left anterior descending artery and occlusion of the target septal branch. Measurement of intraventricular gradient is usually performed by a multipurpose catheter and guiding catheter and/or Doppler echocardiography. The gradient should decrease at least to one half.

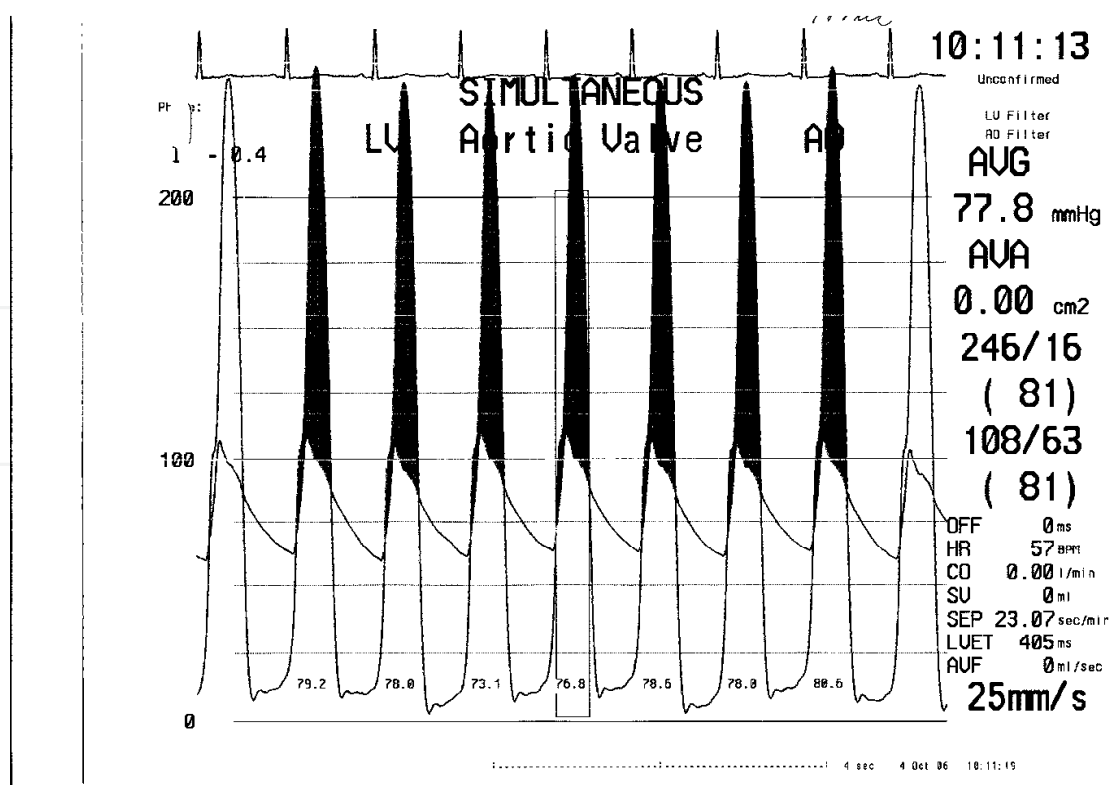

Fig. 4. Pressure gradient between left ventricle and aorta before ASA.

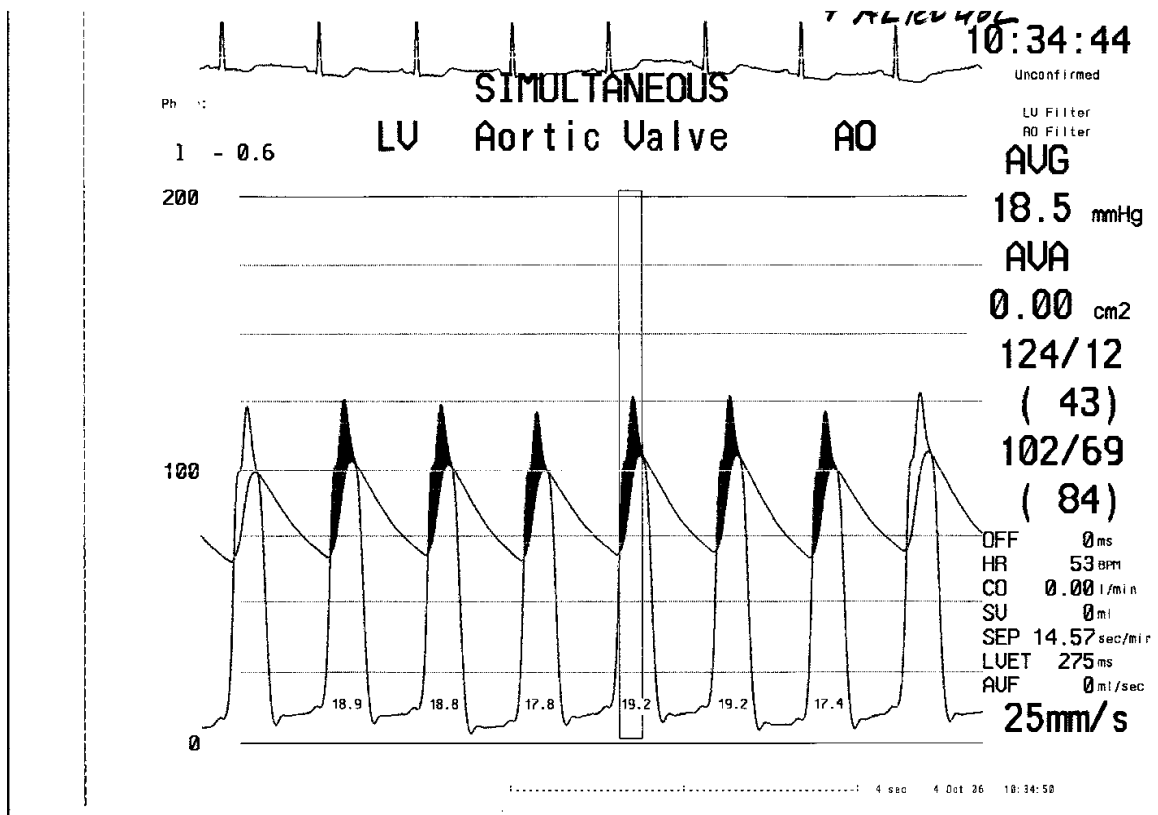

Fig. 5. Hemodynamic finding after ASA with nearly elimination of pressure gradient after procedure.

A temporary pacemaker is sutured in place. The patient is observed in the coronary care unit for at least 48 hours. If there is no high-degree atrioventricular block, the pacemaker lead is then removed.

5.3 Complications

In-hospital death, the most significant complication of ASA, is rare. Nevertheless, it ranges in the literature from 1 to 4%. However, some observations suggest that in skilled hands, the mortality rate is close to zero.

Historically, the incidence of complete heart block following ASA has ranged from 0 to 40% with a mean value of 8 to 18% (Veselka, 2007). However, the original technique of ASA has undergone several modifications and lower occurrence of post-procedural complete heart block has been reported (Veselka, 2010). The most important trend in the continuously developing ASA technique involves the lowering of the alcohol dose (1 to 2 ml) injected in very small fractions (0.1 to 0.3 ml) (Veselka, 2005). Subsequent small infarctions are sufficient in reducing obstruction to a similar extent as larger infarctions induced by a higher dose of alcohol. Moreover, it seems to be likely that a low dose of alcohol is

associated with lower incidence of major post-procedural conduction disturbances and improved prognosis (Kuhn, 2008).

The selection of appropriate patients for this procedure appears to be as important as the procedural ASA technique itself. Only highly symptomatic patients without the left bundle branch block should be treated by ASA because of high incidence of right bundle branch block following ASA. Unfortunately, the resulting complete heart block can occur with no previous symptoms within hours or days after the procedure. Therefore, based on our clinical experience, patients after uncomplicated ASA should be observed in the coronary care unit for at least 2 or 3 days and consequent telemetric monitoring should be considered for at least 1 week.

To improve the risk stratification of complete heart block occurrence, Faber et al. proposed a scoring system based on baseline ECG, heart rate profile, severity of obstruction, peri-interventional enzyme kinetics, and peri-interventional conduction problems that might discriminate patients with a high risk for permanent pacemaker dependency from those with a stable atrioventricular conduction after ASA (Faber, 2007).

Sustained ventricular tachycardia has been rarely reported following ASA and only few reports have described it as an early post-procedural complication (Veselka, 2010). There is the hypothesis that the early post-procedural period can be compared to the same period after acute myocardial infarction, and the development of sustained ventricular arrhythmias after the ASA is not as rare as was thought before. It seems to be likely that a lower dose of alcohol with the minimising of the resulting necrosis (scar) is unable to entirely eliminate either occurrence of ventricular arrhythmias that are dependent on disorganised cellular architecture of myocardium or serious conduction abnormalities.

Still, some uncertainty persists regarding the ICD indication for the prevention of sudden death in patients with post-procedural sustained ventricular arrhythmias, and no data are available regarding their predictive power. Nevertheless, based on both our clinical experience (and lack of scientific evidence), we do not consider early post-procedural ventricular arrhythmias to be a sufficient justification per se for an ICD implantation.

A serious complication of ASA is a leakage of ethanol from the target septal branch into the left anterior descending artery. This potentially fatal complication is avoided by the use of a slightly over-sized angioplasty balloon catheter and a very careful septal branch angiography that precedes alcohol ablation. Additionally, the slow administration of alcohol per fractions and septal branch occlusion for 5 minutes after the last alcohol injection ensure the safe course of the procedure.

Theoretically, the potential risk of ventricular septal rupture following ASA should be considered. Surprisingly, this serious complication is probably very rare, although it is possible that it is underreported in the literature.

5.4 Results

ASA has not been subjected to many randomised clinical trials. However, observational data from European and US centres over a 16-year follow-up are consistent, attributing a number of favourable effects to ASA that generally parallel that of surgery, including gradual and progressive reduction in outflow gradient over 3 to 12 months and alleviation of symptoms. The most important finding after ASA is an impressive symptomatic improvement during both short- and long-term follow-up that is consistently reported by all groups dealing with

ASA. The mean functional class improved very significantly from NYHA 2.5-3 to 1.2-1.6. Similarly, objective measurements showed an increase in exercise capacity and peak oxygen consumption.

During ASA, an acute LVOT gradient reduction is followed by a significant LVOT gradient increase during the early post-procedural period and a continuous LVOT gradient decrease during the follow-up. The rapid post-procedural LVOT gradient decrease is probably associated mainly with stunning, myocardial necrosis and the change in the left ventricular ejection dynamics. The later pressure gradient decrease is caused by scarring and thinning of the basal septum, resulting in left ventricular remodelling (Veselka, 2004).

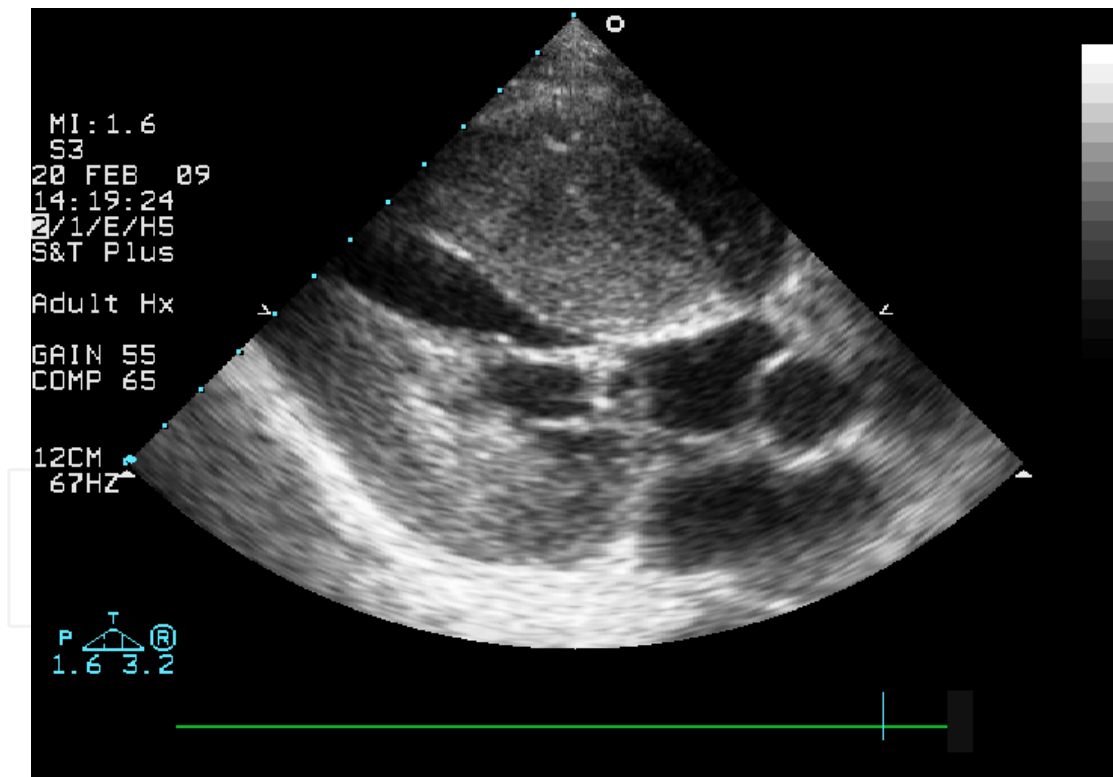

Fig. 6. Transthoracic echocardiography, parasternal long axis view with impressive finding of subaortic obstruction.

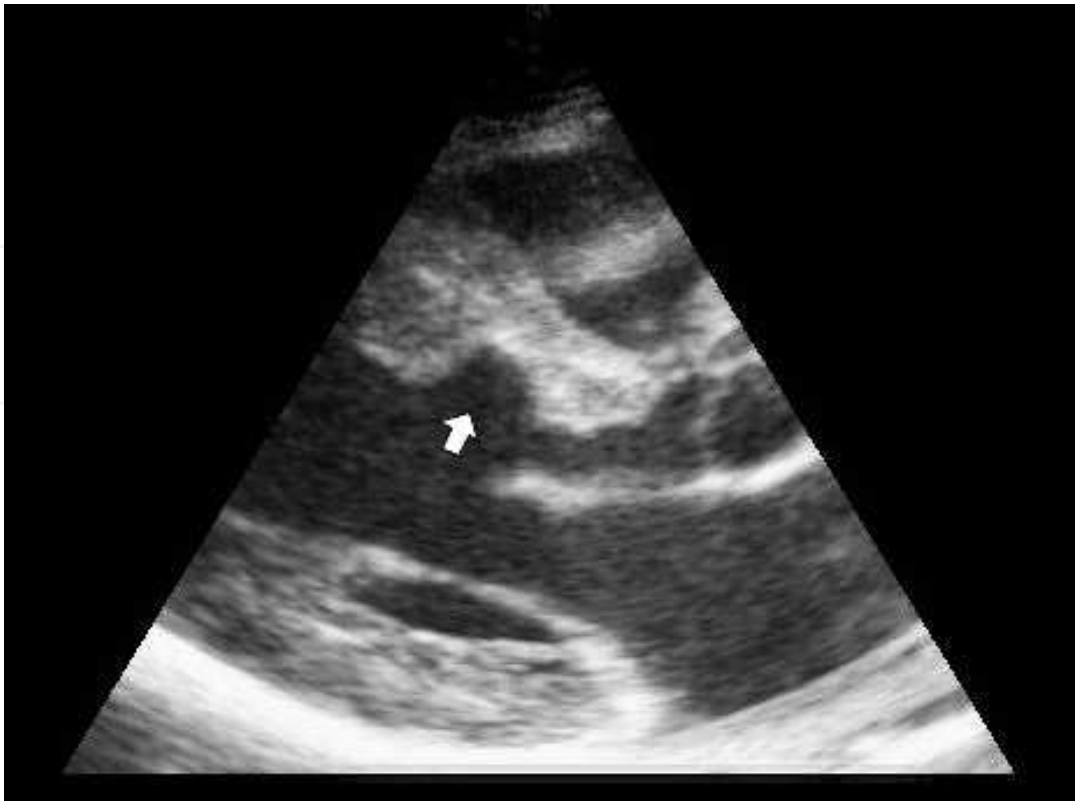

Fig. 7. Transthoracic echocardiography, parasternal long axis view with thinning of the basal interventricular septum (arrow) three months following ASA.

This haemodynamic course characterised by “down-up-down” changes in pressure gradient occurs in the majority of patients and is called the “biphasic” response. In most trials, the resting LVOT pressure gradient is reduced from 60 to 70 mmHg at baseline to 10 to 20 mmHg at mid- or long-term follow-up.

6. Conclusion

At present, there is not a single therapy that should be applied to all patients with severely symptomatic HOCM unresponsive to medical management. There are benefits and disadvantages of both surgical myectomy and ASA. Septal myectomy requires specialised tertiary referral centres and is a more complex procedure than ASA. Furthermore, there is no cardio-thoracic surgical centre in our country that would be able to perform this procedure routinely. On the other hand, there are no sufficient data concerning the long-term follow-up of patients after ASA.

Further investigation is required to be able to identify the best responders for cardiac pacing, ASA and surgical myectomy and compare the results for the available methods. Mainly, a randomised study comparing myectomy and ASA would be needed. However, low incidence of end points would require extremely high number of participants and, therefore, such a study will probably not be performed.

Currently, a decision concerning the best therapy of patients with HOCM must be individualised to each patient depending on their wishes and expectations, way of life, age and haemodynamics. Centres of excellence are able to perform both ASA and myectomy

very safely and effectively. Therefore, choice of the final therapy should be tailored for the individual patient treated in a particular centre.

7. References

- Elliott P, Anderson B, Arbustini E, et al. *Classification of the cardiomyopathies: a position statement from the European Society of Cardiology working group on myocardial and pericardial diseases*. Eur Heart J 2008;29:270–6.
- Faber L, Welge D, Fassbender D, Schmidt HK, Horstkotte D, Seggewiss H. *One-year follow-up of percutaneous septal ablation for symptomatic hypertrophic obstructive cardiomyopathy in 312 patients: predictors of hemodynamic and clinical response*. Clin Res Cardiol 2007;96:864–873.
- Gilgenkrantz J, Cherrier F, Petitier H, Dodinot B, Houplon M, Legoux J. *Cardiomyopathie obstructive du ventricule gauche avec block auriculo-ventriculaire complet. Considerations therapeutiques*. Arch Mal Coeur 1968;61:439–53.
- Kuhn H, Lawrenz T, Lieder F, Leuner C, Strunk-Mueller C, Obergassel L, Bartelsmeier M, Stellbrink C. *Survival after transcatheter ablation of septal hypertrophy in hypertrophic obstructive cardiomyopathy (TASH): a 10-year experience*. Clin Res Cardiol 2008;97:243–34.
- Kuhn HJ. *The history of alcohol septal ablation*. Cardiovasc Revasc Med 2010;11:260–261.
- Linde C, Gadler F, Kappenberger L, et al. *Placebo effect of pacemaker implantation in obstructive hypertrophic cardiomyopathy*. Am J Cardiol 1999;83:903–7.
- Maron BJ, Gardin JM, Flack JM, Kurosaki TT, Bild TE. *Prevalence of hypertrophic cardiomyopathy in general population of young adults: echocardiographic analysis of 4111 subjects in the CARDIA study*. Circulation 1995;92:785–9.
- Maron BJ, Nishimura RA, McKenna WJ, et al. *Assessment of permanent dual-chamber pacing as a treatment for drug-refractory symptomatic patients with obstructive hypertrophic cardiomyopathy. A randomized, double-blind, crossover study (M-PATHY)*. Circulation 1999;99:2927–2933.
- McCully RB, Nishimura RA, Tajik AJ, et al. *Extent of clinical improvement after surgical treatment of hypertrophic obstructive cardiomyopathy*. Circulation 1996;94:467–71.
- Nishimura RA, Trusty J, Hayes DL, et al. *Dual-chamber pacing for hypertrophic cardiomyopathy: a randomised, double-blind, crossover trial*. J Am Coll Cardiol 1997;435–441.
- Sigwart U, Grbie M, Essinger A, Rivier JL. *L'effet aigu d'une occlusion coronarienne par ballonnet de la dilatation transluminale*. Schweiz Med Wochenschr 1982;45:1631.
- Sigwart U. *Non-surgical myocardial reduction of hypertrophic obstructive cardiomyopathy*. Lancet 1995;346:211–4.
- Veselka J, Duchoňová R, Procházková Š, Homolová I, Páleníčková J, Zemánek D, Pernišová Z, Tesař D. *The biphasic course of changes of left ventricular outflow gradient after alcohol septal ablation for hypertrophic obstructive cardiomyopathy*. Kardiol Pol 2004;60:133–5.
- Veselka J, Duchoňová R, Procházková Š, Páleníčková J, Sorajja P, Tesař D. *Effects of varying ethanol dosing in percutaneous septal ablation for obstructive hypertrophic cardiomyopathy on early hemodynamic changes*. Am J Cardiol 2005;95:675–8.
- Veselka J. *Alcohol septal ablation for hypertrophic obstructive cardiomyopathy: a review of the literature*. Med Sci Monit 2007;13:RA62–8.

Veselka J, Zemánek D, Fiedler J, Šváb P. *Real-time myocardial contrast echocardiography for echo-guided alcohol septal ablation*. Arch Med Sci 2009;5:271-272.

Veselka J, Zemánek D, Tomašov P, Homolová S, Adlová R, Tesař D. *Complications of low-dose echo-guided alcohol septal ablation*. Catheter Cardiovasc Interv 2010;75:546-550.

IntechOpen

IntechOpen



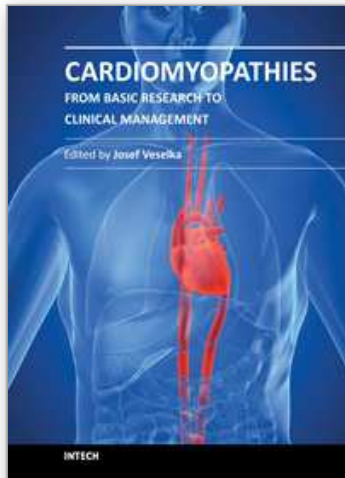

Cardiomyopathies - From Basic Research to Clinical Management

Edited by Prof. Josef Veselka

ISBN 978-953-307-834-2

Hard cover, 800 pages

Publisher InTech

Published online 15, February, 2012

Published in print edition February, 2012

Cardiomyopathy means "heart (cardio) muscle (myo) disease (pathy)". Currently, cardiomyopathies are defined as myocardial disorders in which the heart muscle is structurally and/or functionally abnormal in the absence of a coronary artery disease, hypertension, valvular heart disease or congenital heart disease sufficient to cause the observed myocardial abnormalities. This book provides a comprehensive, state-of-the-art review of the current knowledge of cardiomyopathies. Instead of following the classic interdisciplinary division, the entire cardiovascular system is presented as a functional unity, and the contributors explore pathophysiological mechanisms from different perspectives, including genetics, molecular biology, electrophysiology, invasive and non-invasive cardiology, imaging methods and surgery. In order to provide a balanced medical view, this book was edited by a clinical cardiologist.

How to reference

In order to correctly reference this scholarly work, feel free to copy and paste the following:

Josef Veselka (2012). Management of Hypertrophic Obstructive Cardiomyopathy with a Focus on Alcohol Septal Ablation, *Cardiomyopathies - From Basic Research to Clinical Management*, Prof. Josef Veselka (Ed.), ISBN: 978-953-307-834-2, InTech, Available from: <http://www.intechopen.com/books/cardiomyopathies-from-basic-research-to-clinical-management/management-of-hypertrophic-obstructive-cardiomyopathy-with-a-focus-on-alcohol-septal-ablation>

INTECH
open science | open minds

InTech Europe

University Campus STeP Ri
Slavka Krautzeka 83/A
51000 Rijeka, Croatia
Phone: +385 (51) 770 447
Fax: +385 (51) 686 166
www.intechopen.com

InTech China

Unit 405, Office Block, Hotel Equatorial Shanghai
No.65, Yan An Road (West), Shanghai, 200040, China
中国上海市延安西路65号上海国际贵都大饭店办公楼405单元
Phone: +86-21-62489820
Fax: +86-21-62489821

© 2012 The Author(s). Licensee IntechOpen. This is an open access article distributed under the terms of the [Creative Commons Attribution 3.0 License](#), which permits unrestricted use, distribution, and reproduction in any medium, provided the original work is properly cited.

IntechOpen

IntechOpen