

We are IntechOpen, the world's leading publisher of Open Access books Built by scientists, for scientists

4,800

Open access books available

122,000

International authors and editors

135M

Downloads

Our authors are among the

154

Countries delivered to

TOP 1%

most cited scientists

12.2%

Contributors from top 500 universities



WEB OF SCIENCE™

Selection of our books indexed in the Book Citation Index
in Web of Science™ Core Collection (BKCI)

Interested in publishing with us?
Contact book.department@intechopen.com

Numbers displayed above are based on latest data collected.
For more information visit www.intechopen.com



Endoscopic Ultrasound for Solid and Cystic Neoplasms of the Pancreas

Karim M. Eltawil¹ and Michele Molinari²

¹*Dalhousie University, Department of Surgery, Queen Elizabeth II Health Sciences Centre, Rm 6-302 Victoria Building, Halifax, Nova Scotia*

²*Associate Professor of Surgery, Rm 6-302 Victoria Building, Halifax, Nova Scotia Canada*

1. Introduction

Endoscopic ultrasound (EUS) was introduced in clinical practice in 1980¹ and during the last few decades the quality of instrumentation has improved significantly. The first commercially available radial echoendoscope was introduced in Japan ² and then in Europe ³ in the mid to late 1980s. At that time, radial probes were used for fine needle aspiration (FNA). Only in the early 1990s EUS-FNA become technologically practical with the introduction of linear echoendoscopes that generated ultrasonic images parallel to the shaft of the instrument. With this modification, needles could be guided into areas of interest. Soon after this improvement, the first report of EUS-FNA of the pancreas was published ⁴ and numerous other publications have followed ⁵⁻⁸. Later on, mechanical probes have been replaced by electrical probes that allowed expansion of the diagnostic capacity of EUS. More recently, the addition of color Doppler ultrasonography, injection of contrasts for ultrasound and the application of elastography has further extended the clinical use of EUS for hepatobiliary and pancreatic diseases. The fact that EUS is able to provide direct visualization of the walls of the gastrointestinal tract and direct the placement of needles for cytology or histology specimens ^{5,9}, makes this technique very useful for the diagnosis of benign and malignant diseases of these organs that are difficult to reach percutaneously. In recent years diagnostic modalities such as multidetector-multiphasic CT with pancreatic protocols, magnetic resonance imaging (MRI) and positron emission tomography (PET) scans have improved significantly the pre-operative tumor staging of pancreatic malignancies. Nevertheless, a significant proportion of patients will benefit from EUS-FNA for confirmation of pancreatic neoplasm and assessment of the planes along the vascular superior mesenteric trunk¹⁰.

2. Epidemiology of pancreatic neoplasms

Pancreatic adenocarcinoma is the fourth leading cause of cancer related mortality in the United States with estimated 42,500 new cases and 35,000 deaths from the disease each year ¹¹. In industrialized countries, the incidence of pancreatic adenocarcinoma (11 per 100,000 individuals) ranks second after colorectal cancer among all gastrointestinal malignancies¹². More than 80% of PCs are diagnosed in patients older than 60 and almost 50% have distant metastases at the time of presentation^{13,14}. Men are more frequently affected than women

(Relative Risk (RR) = 1.3) and individuals of African American descent in comparison to Caucasians (RR= 1.5) ¹⁵. Analysis of overall survival shows that the prognosis of PC is still quite poor despite the fact that 1-year survival has increased from 15.2% (period between 1977-1981) to 21.6% (period between 1997-2001) and 5-year survival has increased from 3% (period between 1977-1986) to 5% (period between 1996-2004)¹⁶.

3. Classification of pancreatic neoplasms

The vast majority (90%) of pancreatic cancers (PC) are malignant tumors originating from pancreatic ductal cells ¹⁷. Anatomically, 78% of PCs are located in the head, and the remaining 22% are equally distributed in the body and in the tail¹⁸. The most common

EPITHELIAL TUMORS	NON-EPITHELIAL TUMORS
Benign Pancreatic Tumors Serous Cystoadenoma Mucinous Cystoadenoma Intraductal Papillary Mucinous Neoplasm (IPMN) Mature Teratoma Borderline Pancreatic Tumors Mucinous Cystic Neoplasm with Moderate Dysplasia Intraductal Papillary Mucinous Neoplasm with Moderate Dysplasia Solid-pseudopapillary Neoplasm (SPPN) Malignant Ductal Adenocarcinoma Mucinous non-cystic carcinoma Signet ring cell carcinoma Undifferentiated (anaplastic) carcinoma Undifferentiated carcinoma with osteoclast-like giant cells Mixed ductal-endocrine carcinoma Serous Cystadenocarcinoma Mucinous Cystadenocarcinoma Intraductal Papillary-Mucinous Carcinoma Acinar Cell Carcinoma Medullary Carcinoma Acinar Cell Cystadenocarcinoma Pancreatoblastoma Solid-pseudopapillary Carcinoma Others Secondary Tumors	Endocrine Tumors Insulinoma (Incidence: 70-80%) Gastrinoma (Incidence: 20-25%) VIPoma (Incidence: 4%) Glucagonoma (Incidence: 4%) Somastatinoma (Incidence: <5%) Carcinoid (Incidence: <1%) ACTHoma (Incidence: <1%) GRFoma (Incidence: <1%) PTH-like-oma (Incidence: <1%) Neurotensinoma (Incidence: <1%) Non-functional tumors (Incidence 30-50%) Mesenchymal Neoplasms Leiomyoma Lipoma Neurofibroma - Ganglioneuromas Hemangyoma - Lymphangioma Granular Cell Tumors Schwann Cell Tumors Gastrointestinal Stroma Tumors (GIST) B-cell Lymphomas Metastatic Tumors Renal Cell Carcinoma Melanoma Breast Cancer Squamous Cell Carcinoma Endometrioid Adenocarcinoma Osteosarcoma

Table 1. Tumor Classification

clinical presentations are progressive weight loss and anorexia, mid abdominal pain and jaundice. Pancreatic neoplasms are classified in benign or malignant according to the cytological characteristics. These can be further divided into endocrine or exocrine tumors according to the function of their cells and into cystic or solid according to the macroscopic features of the lesion. Recent advances in surgical pathology techniques integrated with molecular biology have allowed advances in the modern classification of pancreatic neoplasms. A summary of the clinico-pathological features of the different categories of pancreatic lesions is shown in **Table 1**.

4. Conventional diagnostic modalities for pancreatic cancer

4.1 Abdominal ultrasound

Trans-abdominal ultrasound (US) is often used as a screening test ¹⁹. Its sensitivity ranges between 48% ⁸ and 89% ²⁰ with accuracy between 46% ⁸ and 64%²¹. Small tumors measuring less than 1cm are detected by US in only 50% of cases while the sensitivity increases to 95.8% for tumors larger than 3 cm²⁰. US has a relatively low performance profile for staging of pancreatic tumors as its sensitivity for lymph nodes involvement ranges only between 8 ¹⁷ to 57 % ²⁰. Color Doppler US has been used to assess possible involvement of the portal vein and superior mesenteric vessels with a sensitivity ranging between 50% ²² and 94% ²³ specificity between 80% and 100% ²² and accuracy between 81% and 95% ¹⁹.

4.2 Computed Tomography

On contrast CT, pancreatic adenocarcinoma appears as an ill-defined, hypo attenuating focal mass with dilatation of the upstream pancreatic and or biliary duct ²⁴. The optimum visualization of the pancreas requires imaging acquisition obtained during both arterial and portal phases ²⁵ with sensitivity and specificity of 77% and 100% respectively for lesions less than 2 cm ²⁶. In a multicentric trial, the diagnostic accuracy of contrast CT for resectability was 73% with 90% PPV for non resectability ²⁷. With the advent of multi detector CT scanners (MDCT) the pancreas can be imaged at a very high spacial and temporal resolution^{28,29}. Recent studies have shown that NPV for respectability was 87% for MDCT compared to 79% for conventional helical CT ³⁰ and with accuracy between 85% and 95% ^{31,32}.

4.3 Magnetic Resonance Imaging (MRI-MRCP)

In most institutions, MRI is performed when other imaging modalities provide insufficient data for the clinical staging of the tumor or when treatment planning can not be based on the images obtained by other techniques. Several studies have shown that MRI is superior to CT scan for the detection and staging of pancreatic adenocarcinoma (100% vs. 94% respectively)³³⁻³⁶. The use of MRI-MRCP for pancreatic malignancies is supported by a prospective analysis showing that MRI-MRCP was superior to CT in differentiating malignant from benign lesions and MRI-MRCP had better sensitivity (92% vs. 76%), specificity (85% vs. 69%), accuracy (90% vs. 75%), PPV (95% vs. 88%) and NPV (79% vs. 50%) compared to CT ³⁷.

4.4 Positron Emission Tomography

¹⁸F-2fluoro-2-deoxy-D-glucose (FDG) accumulated by tumor cells provides PET the advantage of combining metabolic activity and imaging characteristics. Newly developed PET scanners can detect small PC up to 7mm in diameter and diagnose metastatic disease in

about 40% of cases^{38,39}. A Japanese study found that the overall sensitivity of PET-CT was superior to contrast CT (92% vs. 88%) and that PET was better at detecting bone metastases (100% vs. 12%). However, CT scan was superior for the evaluation of vascular invasion (100% vs. 22%), involvement of para-aortic regional lymph nodes (78% vs. 57%), identification of peritoneal dissemination (57% vs. 42%) and hepatic metastases (73% vs. 52%)⁴⁰.

4.5 Treatment of pancreatic neoplasms

Solid tumors of the pancreas are typically associated with malignancy, whereas cystic tumors more often tend to be benign⁴¹. Due to the difficulties in differentiating benign from malignant lesions, resection is often indicated when patient's conditions and tumor stage allows it⁴². Surgical resection with negative margins is the only potential curative treatment for pancreatic malignancies but unfortunately, even when surgery is performed successfully, recurrent disease is frequent and long term survival is expected only for 5-15% of patients¹⁷. According to the United States Surveillance and Epidemiology End Results registries, the 5-year relative survival for the period between 1999 and 2006 was 22.5% for localized and 1.9% for metastatic tumors⁴³. The majority of tumors are diagnosed when locally advanced or with early metastases, and only 20% are suitable for resection at the time of diagnosis. Despite the improvements in surgical techniques and advances in perioperative supportive care that have reduced the mortality rates to less than 5% in high volume centers, pancreatic surgery remains challenging⁴⁴⁻⁴⁶. Therefore, pre-operative accurate staging is fundamental in identifying patients who would benefit from surgery. EUS has been shown to play an important role in preoperative diagnosis and tumor staging as it provides high resolution images of the pancreas without interference of bowel gas⁴⁷.

4.6 EUS equipment and techniques

EUS is usually performed with patients positioned in the left dcubitus and under conscious sedation. The transducer located in the tip of the oblique-viewing fiberscope is inserted as far as the second portion of the duodenum, and scanning is done with a de-aerated water filled balloon applied to the tip of the echoendoscope. After examination of the pancreatic head, the ecoendoscope is drawn backward to the stomach, and EUS of the body and tail of the pancreas is performed. The frequency usually used to assess the pancreas and surrounding organs during EUS ranges between 5 and 12 MHz⁴⁸. During the last decade, intraductal US (IDUS) has been possible by the introduction of miniprobe measuring 1.7-2.4 mm in outer diameter that can be advanced in the common bile and pancreatic ducts utilizing scanning frequencies ranging between 10-30MHz and obtaining a maximum tissue view penetration of approximately 2 cm^{1,48}. The miniprobe is initially introduced into the papilla of Vater and advanced into the pancreatic or bile duct beyond the area of interest and then it is slowly pulled back. The location of the miniprobe can be confirmed by using fluoroscopy as it is usually done during regular endoscopic retrograde cholangio-pancreatography (ERCP). IDUS is able to visualize only limited parts of the pancreas and surrounding structure such as the splenic vessels, portal vein, superior mesenteric artery and vein and extrahepatic duct.

4.7 Indications for Endoscopic Ultrasound and Fine Needle Aspiration (EUS-FNA)

The most common indication for EUS-FNA of the pancreas is for evaluation of pancreatic masses with atypical characteristics on cross sectional images or for optimal pre-operative

staging (**Table 2**). Differential diagnosis of pancreatic masses includes malignant and benign neoplasms, chronic pancreatitis, lymphoma and metastases. Approximately 90% of pancreatic neoplasms are adenocarcinomas, 5% are cystic lesions, and 2-5% are neuroendocrine tumors. Metastatic lesions to the pancreas, primarily from renal cancer, lung cancer, and lymphomas represent a small percentage. Because cystadenocarcinomas⁴⁹ and neuroendocrine tumors⁵⁰ have a significantly better prognoses than pancreatic adenocarcinoma, accurate cytologic preoperative identification can significantly alter the subsequent management of these patients⁵¹. In general, EUS has been shown to be superior to CT, MRI, and ERCP ⁵² in the diagnosis of pancreatic diseases as an imaging modality ^{2,5,53,54}. The current sensitivity of EUS is in the range of 95-100%. During the last decades, the diagnostic advantages of EUS for pancreatic pathology have been challenged by the advances of other cross sectional modalities such as CT, MRI and PET scans ^{55 56}. When combined with FNA capabilities, EUS has the advantage of being able to sample suspicious lesions. The one area where malignancies can be still easily missed by EUS, even with EUS-FNA, is in the setting of underlying chronic pancreatitis^{4,53,57-59}. No single or combination of imaging modalities has yet proven accurate in definitively determining when a patient with chronic pancreatitis has developed pancreatic cancer. The technique of EUS-guided FNA involves passing an 18 to 22 gauge metal needle through the biopsy port of a linear echoendoscope under real-time guidance into an endosonographically visualized pancreatic mass. The needle is then moved back and forth several times (5-10 passes) with varying degrees of negative pressure to collect cells or small tissue samples that are then deposited on cytology slides for immediate fixation and staining ⁶⁰. EUS-FNA of primary pancreatic malignancies is able to provide a definitive diagnosis in 80-93% of cases ^{8,54,57,61-63}. The ability to have a cytopathologist on site who can provide immediate feedback on the quality and adequacy of the specimens obtained by FNA is extremely important for the accurate diagnosis^{62,63}. Choosing what part of a pancreatic mass to aspirate is something of an art and comes with experience. The most difficult pancreatic masses to aspirate are the ones located near the uncinate process as it can be very hard to direct the needle to enter the lesion around the second and third portion of the duodenum. The best yield of diagnostic cells usually seems to come from 1 cm to 2 cm deep to the margin of the tumor. Color flow Doppler can be used prior to EUS-FNA to help avoid vessels overlying the proposed path of the aspiration needle such as are seen when there is underlying portal vein or splenic vein obstruction. Similarly to CT and ultrasound-guided FNA or biopsy, the overall complication rate secondary to EUS-FNA of the pancreas is about 1-2% ^{6,8,58,61,64}. The major complications reported with EUS-FNA are bleeding, pancreatitis, and infection but mortality is very rare

Indications for EUS
Acute onset of diabetes in elderly patients
Involuntary weight loss
Presence of epigastric or back pain
Acute or chronic pancreatitis
Suspected pancreatic cancer on other cross sectional imaging modalities
Family history of pancreatic cancer or presence of genetic predisposition to pancreatic cancer

Table 2. Common Indications for Endoscopic Ultrasound

and usually caused by uncontrollable hemorrhage⁶⁵ that is more likely when the patient has portal hypertension. Pancreatitis after EUS-FNA is most likely to occur in patients already being evaluated for recurrent pancreatitis and when the FNA needle is passed through more than 2 cm to 3 cm of normal pancreas to obtain a specimen. Bacteremia following EUS-FNA for solid tumors is quite uncommon while EUS-FNA of cystic pancreatic lesions has a higher risk of infectious complications and broad-spectrum intravenous antibiotics are routinely recommended. The risk of cancer seeding by EUS-FNA appears to be significantly lower when compared to percutaneous FNA⁶⁶.

4.8 EUS-FNA for benign pancreatic lesions

Indications and impact of EUS-FNA for benign disease other than pancreatic cystic lesions is still in evolution as it appears to be safe but does not add significantly to the diagnostic accuracy of EUS or other cross sectional imaging tests⁶⁷.

4.9 Ultrasonographic characteristics

Pancreatic adenocarcinoma often appears as a mass with irregular echogenicity due to the irregularly arranged carcinomatous canaliculi or coagulative necrosis of the neoplastic cells superimposed on a hypoechoic background⁶⁸. Small pancreatic cancers instead, can often have homogeneous and hypoechoic echogenicity that can mimic benign diseases such as focal pancreatitis, pseudotumors or islet cell neoplasms that have clear margins, smooth contour and regular central echogenicity⁴⁸. When compared to CT scan and ERCP, EUS performs better for the detection of small pancreatic cancers (less than 2 cm in diameter) and it is currently indicated when patients are suspected to have early stage tumors or when undergoing screening for familial pancreatic cancer as it is the most sensitive diagnostic test for lesions measuring less than 1 cm in diameter^{69,70}.

5. Differential diagnosis of pancreatic lesions

Differentiation between pancreatic malignancies from inflammatory masses has been very challenging with the use of cross sectional imaging modalities such as US, CT scans, MRI and ERCP. EUS-FNA appears to be the best diagnostic strategy as it combines the ability of ultrasound imaging of the pancreatic lesions and the ability of obtaining samples for cytological or histological evaluation. Recent studies have reported that adequate specimen acquisition is possible in 97% of cases with accurate differential diagnosis in 87% of patients⁴⁸. Sensitivity, specificity, positive predictive value and negative predictive value for EUS-FNA were: 85%, 100%, 100% and 53% respectively⁴⁸ (**Table 3**). One of the major pitfalls is over interpretation of a lesion as positive for malignancy as a result of contamination of dysplastic cells when the needle traverses an area of high-grade dysplasia of the gastrointestinal tract mucosa. It is equally important that benign mucosal glandular cells in the aspirate of the lymph node not be over interpreted as metastasis. Although EUS-FNA is a very useful diagnostic technique for the differential diagnosis of patients with pancreatic lesions, it has to be kept in mind that even if the results of the test are negative for malignancy, pancreatic cancer can not be completely excluded. Currently, EUS-FNA should be still used in conjunction with other imaging modalities and repeated when clinical suspicion is suggestive for the possibility of malignancy (**Table 4**).

Diagnostic Performance	CT	EUS	EUS-FNA
Sensitivity	63-84%	95-100%	79-95%
Specificity	35-93%	19-81%	69-100%
Negative Predictive Value	12-49%	48-100%	31-78%
Positive Predictive Value	89-99%	85-98%	94-100%
Accuracy	70-88%	97-98%	81-96%

Table 3. Diagnositic Performance of Endoscopic Ultrasound and Computerized Tomography for Solid Pancreatic Cancers

		CT	EUS	EUS-FNA
General Performance	Sensitivity	63-84%	95-100%	79-95%
	Negative Predictive Value	12-49%	48-100%	31-78%
	Positive Predictive Value	89-99%	85-98%	94-100%
	Accuracy	70-88%	97-98%	81-96%
Obstructive Jaundice	Sensitivity	51-80%	92-100%	71-94%
	Specificity	16-100%	1-99%	16-100%
	Negative Predictive Value	1-36%	25-100%	3-60%
	Positive Predictive Value	88-100%	88-100%	91-100%
	Accuracy	53-81%	89-100%	72-94%
Absence of Obstructive Jaundice	Sensitivity	70-98%	87-100%	80-100%
	Specificity	24-91%	16-84%	63-100%
	Negative Predictive Value	24-91%	40-100%	52-100%
	Positive Predictive Value	70-98%	69-96%	86-100%
	Accuracy	65-93%	73-97%	85-100%

Table 4. Diagnostic Performance of Endoscopic Ultrasound with and without Fine Needle Aspiration in Comparison to Computerized Tomography for Pancreatic Cancers in the Presence and Absence of Obstructive Jaundice

5.1 Cancer staging

The accuracy of EUS for the stage of patients with pancreatic cancer is superior to US and CT scans with values ranging between 85 and 100% in comparison to 64-66% for CT and 61-64% for US ^{55,71}. The EUS accuracy in staging pancreatic cancer does not depend on the use of radial or linear scanners ⁶⁵. Radial scanners offer a better overview of surrounding structures, whereas linear scanners allow the safe execution of tissue sampling. Initial studies showed excellent accuracy up to 94%, but later publication reported lower values ranging between 63% and 78% ^{55,72-76}. Overall, EUS-FNA is highly sensitive (84%), specific (97%), accurate (84%) and has a high positive predictive value (99%), but relatively low negative predictive value (64%)⁷⁷ (**Table 5**). A major problem in staging pancreatic cancer is the prediction of resectability as the best chance for long-term survival occurs in patients with localized disease undergoing resection. The primary goal of surgical therapy is to achieve a margin-negative R0 resection with minimal postoperative complications and a secondary important goal is to avoid unnecessary laparotomies for unresectable tumors⁷⁸.

Combining the pre-operative utilization of CT and EUS proved to be the method with the highest accuracy compared to each single technique to predict tumor resectability⁷⁹. In this context, a preoperative assessment of R0 resectability becomes critically important. Radiologic staging with EUS and CT or MRI is currently used to identify patients who may be resectable. The criteria of unresectability of pancreatic cancer include evidence of distant metastasis, tumor encroachment (defined as tumor surrounding the vessel more than 180 degrees) of arteries such as the celiac artery, hepatic artery, superior mesenteric artery (SMA) or massive venous invasion with thrombosis. Portal or superior mesenteric venous invasion without thrombosis or obliteration of vessels can still be classified as resectable tumors. A recent study comparing the roles of EUS, CT, MRI and angiography in the assessment of pancreatic cancer staging and respectability, has shown that CT scan was the most accurate in assessing the stage of the tumor (73%), locoregional invasion (74%), vascular involvement (83%), distant metastases (88%), final TNM stage (46%) and overall tumor resectability (83%) ⁷⁶. Although EUS appeared to be superior to detect smaller tumors not visualized by CT scan it is important to recognize that most surgeons would probably not rely on EUS alone before making important therapeutic decisions about surgical resections⁸⁰.

	No Discrete Mass on CT		Discrete Mass on CT Scan	
	EUS	EUS-FNA	EUS	EUS-FNA
Sensitivity	82-100%	65-99%	93-100%	77-96%
Specificity	29-96%	59-100%	0-71%	29-100%
Negative Predictive Value	48-100%	40-97%	na	7-70%
Positive Predictive Value	68-99%	79-100%	85-99%	92-100%
Accuracy	63-99%	74-99%	85-99%	78-96%

Table 5. Diagnostic Value of Performing EUS-FNA Along with Spiral CT in Patients with Suspected Pancreatic Cancer

5.2 Conclusions

EUS-FNA has greatly impacted the diagnostic management of patients affected by pancreatic masses in conjunction with other cross sectional imaging tests. EUS is the best

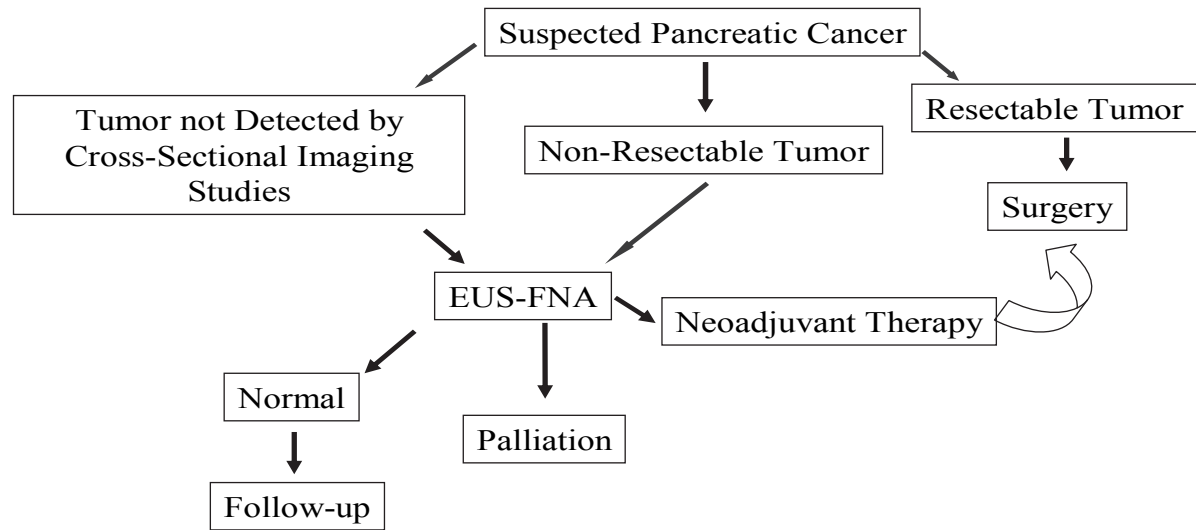

Fig. 1. Flow Chart for the Evaluation and Management of Patients with Suspected Pancreatic Malignancies

method for tissue diagnosis and it is extremely useful for the management of patients who are not surgical candidates and who require neo-adjuvant or palliative chemoradiation therapy. Conversely, pre-operative tissue diagnosis is not indispensable for resectable tumors and therefore EUS plays a lesser role in this group of patients. In recent years, EUS has assumed an important interventional role in the management of patients who are affected by debilitating pancreatic cancer pain as it is extremely useful in obtaining celiac plexus block for long term analgesic effects. Current role of EUS and EUS-FNA is summarized in **Figure 1**.

6. Pancreatic cystic lesions

Pancreatic cystic lesions (PCLs) are commonly identified due to increased use of cross-sectional imaging in patients with non-specific abdominal complaints. Although their exact prevalence is unknown, it is estimated to range from 1% to 2.6% of the general population based on large scale observational imaging studies using MDCT^{81,82}. Pancreatic cystic lesions are strongly associated with increasing age and Asian race⁸². Their relative frequency varies substantially geographically and by institution (primary vs. secondary) due to different practices and patient populations⁸³. In addition, the prevalence of PCLs including intraductal papillary mucinous neoplasms (IPMNs) was found to be higher among patients on hemodialysis compared to the normal population⁸⁴.

Inflammatory pseudocysts represent about 75% of pancreatic cysts; however they are not classified as true PCLs since they are non-epithelial inflammatory fluid collections associated with acute or chronic pancreatitis⁸⁵. Based on surgical pathology, PCLs are classified according to the characteristics of the cells lining the cyst in benign, premalignant and malignant⁸⁶ (**Table 6**).

Serous cystadenomas (SCAs), mucinous cystadenocarcinomas (MCAs) and IPMNs represent 90% of PCLs and only the mucin producing neoplasms have been described to have risk of malignancy⁸⁷. In a small percentage of patients, solid malignant tumors such as adenocarcinoma, neuroendocrine tumors and other less common causes can present with cystic degeneration⁸⁸.

6.1 Limitations of radiological imaging modalities for the diagnosis of PCLs

Trans-abdominal ultrasound (US) is a safe and cheap diagnostic modality that can be used to diagnose PCLs, however, its sensitivity and specificity are often affected by the operator's experience and the technical characteristics of the machine⁸⁹. In addition, the deep position of the pancreas and the interposition of other organs such as the stomach and the transverse colon limit the capacity of US to identify small PCLs. The overall sensitivity of US in detecting pancreatic lesions ranges from 48%⁸ to 89%²⁰.

The majority of studies describing the role of CT and MRI in the diagnosis of PCLs have been small and retrospective. Relying on radiological characteristics alone can be misleading, with up to 40% of serous and mucinous lesions being misdiagnosed as pseudocysts^{85,90}. Reported overall diagnostic accuracy for these lesions has been highly variable ranging between 20% and 83%⁹¹⁻⁹³. (**Table 7**)

In a large group of patients, accurate preoperative diagnosis of PCLs was reported in 20% for serous cystadenoma, 30% for mucinous cystadenoma and 29% for mucinous cystadenocarcinoma, as the majority of these lesions were misdiagnosed as pseudocysts⁹². MRI is equal or slightly superior to CT in diagnosing PCLs except in its limited ability to demonstrate calcifications in the tumor wall or septa⁹⁴.

<i>Pseudocysts (no epithelial lining)</i>
Conventional pseudocysts
Paraduodenal wall cyst (cystic dystrophy)
Infection-related pseudocysts
 <i>Cysts with mucinous epithelium</i>
Intraductal papillary mucinous neoplasms
Intraductal oncocytic papillary neoplasms
Mucinous cystic adenoma
Mucinous cystic adenocarcinoma
Mucocele
Retention cysts
 <i>Serous (clear-cell) cystic tumors</i>
Serous cystadenoma
VHL-associated pancreatic cysts
Serous cystadenocarcinomas (Extremely rare, case reports)
 <i>Squamous-lined cysts</i>
Lymphoepithelial cysts
Epidermoid cysts within intrapancreatic accessory spleen
Dermoid cysts
Squamoid cyst of pancreatic ducts
 <i>Cysts lined by acinar cells</i>
Acinar cell cystadenocarcinomas
Acinar cell cystadenomas (cystic acinar transformation)
 <i>Endothelial-lined cysts</i>
Lymphangiomas
 <i>Degenerative or necrotic changes in solid tumors</i>
Solid-pseudopapillary tumor
Cystic change in ordinary ductal adenocarcinoma
Cystic pancreatic endocrine neoplasia (islet cell tumors)
Cystic mesenchymal neoplasms
 <i>Other rare cystic lesions</i>
Cystic hamartomas
Endometriotic cyst
Metastatic cystic neoplasms
Congenital or developmental cysts
Others

VHL= Von Hippel-Lindau

Table 6. Pancreatic cystic lesions classified by cells lining the cavity

For IPMN, magnetic resonance cholangiopancreatography (MRCP) seems to be superior to endoscopic retrograde cholangiopancreatography (ERCP) in detecting cysts communicating with the main pancreatic duct ⁹⁵.

6.2 Endoscopic ultrasonography

Endoscopic ultrasound (EUS) allows high resolution imaging of the pancreas with the ability to provide fine morphological details. The combination of fine-needle aspiration (FNA) cytology with the other recently available diagnostic markers has further increased its diagnostic accuracy⁹⁶. Indications for EUS-FNA should be considered based on diagnostic accuracy of alternative modalities, costs, patient comfort and safety ⁹⁷ and should be performed only when the information obtained has the potential to alter patient's management ⁹⁸. EUS-FNA should not be performed when there is inability to clearly visualize the target lesion, presence of large vessels interposed in the path between the needle and the lesion, bleeding diathesis and for patients at high risk of tumor seeding ⁹⁸ such as those with cholangiocarcinoma who are considered for liver transplantation ⁹⁹. Once a cystic lesion is identified, the main clinical issue is the characterization and eventual therapeutic approach. Diagnostic accuracy of EUS imaging alone for differentiating malignant versus premalignant or benign lesions is ranging between 82% and 96% ¹⁰⁰⁻¹⁰³.

The endosonographic features suggestive of malignancy are: wall thickness of 3 mm or greater, macroseptations with cystic compartments greater than 10 mm, presence of a mass or intramural growth or cystic dilation of the main pancreatic duct. These features have a sensitivity of 91%, a specificity of 60% and an accuracy of 72% in predicting malignant or potentially malignant PCLs ¹⁰⁴. The sensitivity, specificity, positive predictive value (PPV), negative predictive value (NPV) and accuracy of EUS in comparison to other imaging modalities is summarized in **Table 7**

Despite EUS alone is a very sensitive test, EUS-guided fine needle aspiration (FNA) provides additional information for the characterization of PCLs. In a study by Frossard et al., the results of EUS and EUS guided FNA were compared with the final surgical pathology report. The sensitivity, specificity, PPV and NPV of EUS-guided FNA in this study were 97%, 100%, 100% and 95% respectively¹⁰². On the other hand, corresponding values for EUS imaging alone were 71%, 30%, 49% and 40% respectively¹⁰². Yet, the overall sensitivity and accuracy of EUS-FNA cytology remains widely variable with average sensitivity and accuracy around 50% ^{62,103,112,113}.

6.3 Cytology

The aspirated cyst fluid is generally analyzed for tumor markers, chemical and molecular analysis. Solid component associated with PCLs or regional lymph nodes can be aspirated for cytology or histology. EUS guided FNA is safe and rare complications include pancreatitis (2-3%), intracystic hemorrhage (<1%) and infection (<1%). The administration of antibiotic during the procedure is a common practice even if there are no data to support it ¹¹⁴. Tumor cell seeding has been a significant concern; there is limited evidence on the actual rise of tumor spread by EUS-FNA ¹¹⁵. Recent study has shown that EUS-FNA has a decreased risk of peritoneal tumor spread as compared with computed tomography-guided FNA (2.2% vs. 16.3%) ⁶⁶. During EUS-FNA, the operator should always avoid to insert the needle through malignant tissue to reach a suspicious lesion. An example of this may be a patient with gastric or esophageal cancer and a suspicious lymph node adjacent to the primary tumor as the needle would have tumor entrapped into the channel that could contaminate the final results.

Diagnostic modality	Author	Year	Sensitivity (%)	Specificity (%)	PPV (%)	NPV (%)	Accuracy (%)
US	<i>Giovanni et al</i> ⁸	1994	48-95	40-91	92	100	46-64
	<i>Bottger et al</i> ²⁰	1998					
	<i>Rosch et al</i> ³	1991					
	<i>Niederau et al</i> ¹⁰⁵	1992					
	<i>Palazzo et al</i> ²¹	1993					
	<i>Tanaka et al</i> ¹⁰⁶	1996					
Doppler US	<i>Candiani et al</i> ¹⁰⁷	1998	50-94	80-100	79	88	81-95
	<i>Casadei et al</i> ²³	1998					
	<i>calculi et al</i> ¹⁰⁸	2002					
EUS	<i>Akahoshi et al</i> ⁷²	1998	98	97	94	100	90
	<i>Sedlack et al</i> ¹⁰⁴	2002					
	<i>Legmann et al</i> ⁵⁵	1998					
Contrast enhanced US	<i>Dietrich et al</i> ¹⁰⁹	2008	90	100	100	86	93
CT	<i>Bronstein et al</i> ²⁶	2004	77	100	na	na	73
	<i>Megibow et al</i> ²⁷	1995					
MDCT	<i>Park et al</i> ¹¹⁰	2009	83-91	63-75	80	87	85-95
	<i>Vargas et al</i> ³⁰	2004					
	<i>Diehl et al</i> ³¹	1998					
	<i>Schima et al</i> ³³	2002					
MRI-MRCP	<i>Andersson et al</i> ³⁷	2005	83-92	63-85	95	79	89
PET	<i>Maemura et al</i> ³⁸	2006	87-100	67-77	94	100	85-95
	<i>Delbeke et al</i> ¹¹¹	1999					

Abbreviations: Ultrasound (US), Endoscopic ultrasound (EUS), Computed tomography (CT), Multi detector computed tomography (MDCT), Positron emission tomography (PET)

Table 7. Summary of the performance characteristics of imaging tests for the diagnosis of pancreatic cancer

6.4 Cystic fluid markers

Several markers can be measured in the fluid aspirated from the pancreatic lesions during EUS to differentiate mucinous from non mucinous cysts. The most commonly used are; CEA, carbohydrate antigen (CA) 19-9, CA 72-4, and CA 15-3 ¹¹⁶. CEA appears be the most useful as levels higher than 192 ng/ml had an accuracy of 79% for mucinous lesion characterization and was superior to cytology and EUS morphology ¹⁰³. Other markers such as amylase and lipase are important in the evaluation of cystic pancreatic lesions. Amylase is usually elevated in inflammatory cysts like pseudocysts but also in IPMN due to communication between the cystic lesion and the pancreatic duct. Amylase level less than 250 U/L favors the diagnosis of benign or malignant cystic neoplasms versus pancreatic pseudocysts (sensitivity 44%, specificity 98%) ¹¹⁷.

Molecular markers are recently considered a more reliable alternative. A multicenter study on pancreatic cyst fluid DNA analysis demonstrated a strong association of mucinous cystic neoplasms with K-ras mutations occurring with other loss of heterozygosity (LOH) mutations¹¹⁸. Shen et al ¹¹⁹ assessed the correlation between this molecular diagnosis with a clinical consensus diagnosis for PCLs defined by histology, malignant cytology, or two concordant tests (such as EUS, cytology, or CEA>192 ng/ml for mucinous cysts). The study showed that the two diagnostic methods correlated well and molecular analysis of pancreatic cyst fluid added diagnostic value to the preoperative diagnosis.

7. Conclusion

Pancreatic cystic lesions are detected more frequently than in the past due to more sensitive imaging modalities. The differentiation between benign and malignant cystic lesions is often challenging. EUS and EUS-FNA have become a leading modality for the differential diagnosis of these lesions as it provides imaging characteristics and the possibility of obtaining cytology or fluid samples with high sensitivity and specificity. Characterization of cystic morphology by other imaging studies should be supplemented by EUS-FNA as cytology, tumor markers and DNA analysis can further characterize these lesions and increase the diagnostic accuracy of premalignant and malignant cysts.

8. Summary

Despite the advancement of other cross sectional imaging tests, EUS appears to have a higher sensitivity in detecting small pancreatic neoplasms in comparison to CT. On the other hand EUS does not appear to be accurate enough in assessing the invasion of SMA and SMV and respectability of locally advanced tumors. Recent studies have shown improved diagnostic performance of EUS with the use of parenteral contrast agents and EUS-FNA plays a key role when tissue diagnosis is needed.

9. References

- [1] DiMagno EP, Buxton JL, Regan PT, et al. Ultrasonic endoscope. *Lancet* 1980;1:629-31.
- [2] Yasuda K, Mukai H, Cho E, Nakajima M, Kawai K. The use of endoscopic ultrasonography in the diagnosis and staging of carcinoma of the papilla of Vater. *Endoscopy* 1988;20 Suppl 1:218-22.
- [3] Rosch T, Lorenz R, Braig C, et al. Endoscopic ultrasound in pancreatic tumor diagnosis. *Gastrointest Endosc* 1991;37:347-52.
- [4] Vilmann P, Hancke S. [Endoscopic ultrasound scanning of the upper gastrointestinal tract. Preliminary results]. *Ugeskr Laeger* 1991;153:422-5.
- [5] Bhutani MS, Hawes RH, Baron PL, et al. Endoscopic ultrasound guided fine needle aspiration of malignant pancreatic lesions. *Endoscopy* 1997;29:854-8.
- [6] Chang KJ, Katz KD, Durbin TE, et al. Endoscopic ultrasound-guided fine-needle aspiration. *Gastrointest Endosc* 1994;40:694-9.
- [7] Gress FG, Savides TJ, Sandler A, et al. Endoscopic ultrasonography, fine-needle aspiration biopsy guided by endoscopic ultrasonography, and computed tomography in the preoperative staging of non-small-cell lung cancer: a comparison study. *Ann Intern Med* 1997;127:604-12.

- [8] Giovannini M, Seitz JF. Endoscopic ultrasonography with a linear-type echoendoscope in the evaluation of 94 patients with pancreatobiliary disease. *Endoscopy* 1994;26:579-85.
- [9] Chang KJ, Nguyen P, Erickson RA, Durbin TE, Katz KD. The clinical utility of endoscopic ultrasound-guided fine-needle aspiration in the diagnosis and staging of pancreatic carcinoma. *Gastrointest Endosc* 1997;45:387-93.
- [10] Santo E. Pancreatic cancer imaging: which method? *JOP* 2004;5:253-7.
- [11] Jemal A, Siegel R, Ward E, Hao Y, Xu J, Thun MJ. Cancer statistics, 2009. *CA Cancer J Clin* 2009;59:225-49.
- [12] Lynch SM, Vrieling A, Lubin JH, et al. Cigarette smoking and pancreatic cancer: a pooled analysis from the pancreatic cancer cohort consortium. *Am J Epidemiol* 2009;170:403-13.
- [13] Hassan MM, Bondy ML, Wolff RA, et al. Risk factors for pancreatic cancer: case-control study. *Am J Gastroenterol* 2007;102:2696-707.
- [14] Iodice S, Gandini S, Maisonneuve P, Lowenfels AB. Tobacco and the risk of pancreatic cancer: a review and meta-analysis. *Langenbecks Arch Surg* 2008;393:535-45.
- [15] Permert J, Ihse I, Jorfeldt L, von Schenck H, Arnqvist HJ, Larsson J. Pancreatic cancer is associated with impaired glucose metabolism. *Eur J Surg* 1993;159:101-7.
- [16] Shaib YH, Davila JA, El-Serag HB. The epidemiology of pancreatic cancer in the United States: changes below the surface. *Aliment Pharmacol Ther* 2006;24:87-94.
- [17] Sharma C, Eltawil KM, Renfrew PD, Walsh MJ, Molinari M. Advances in diagnosis, treatment and palliation of pancreatic carcinoma: 1990-2010. *World J Gastroenterol* 2011;17:867-97.
- [18] Sener SF, Fremgen A, Menck HR, Winchester DP. Pancreatic cancer: a report of treatment and survival trends for 100,313 patients diagnosed from 1985-1995, using the National Cancer Database. *J Am Coll Surg* 1999;189:1-7.
- [19] Gandolfi L, Torresan F, Solmi L, Puccetti A. The role of ultrasound in biliary and pancreatic diseases. *Eur J Ultrasound* 2003;16:141-59.
- [20] Bottger TC, Boddin J, Duber C, Heintz A, Kuchle R, Junginger T. Diagnosing and staging of pancreatic carcinoma-what is necessary? *Oncology* 1998;55:122-9.
- [21] Palazzo L, Roseau G, Gayet B, et al. Endoscopic ultrasonography in the diagnosis and staging of pancreatic adenocarcinoma. Results of a prospective study with comparison to ultrasonography and CT scan. *Endoscopy* 1993;25:143-50.
- [22] Baair N, Amouyal G, Faintuch JM, Houry S, Huguier M. [Comparison of color Doppler ultrasonography and endoscopic ultrasonography for preoperative evaluation of the mesenteric-portal axis in pancreatic lesions]. *Chirurgie* 1998;123:445-9.
- [23] Casadei R, Ghigi G, Gullo L, et al. Role of color Doppler ultrasonography in the preoperative staging of pancreatic cancer. *Pancreas* 1998;16:26-30.
- [24] Tamm EP, Silverman PM, Charnsangavej C, Evans DB. Diagnosis, staging, and surveillance of pancreatic cancer. *AJR Am J Roentgenol* 2003;180:1311-23.
- [25] Choi BI, Chung MJ, Han JK, Han MC, Yoon YB. Detection of pancreatic adenocarcinoma: relative value of arterial and late phases of spiral CT. *Abdom Imaging* 1997;22:199-203.
- [26] Bronstein YL, Loyer EM, Kaur H, et al. Detection of small pancreatic tumors with multiphasic helical CT. *AJR Am J Roentgenol* 2004;182:619-23.

- [27] Megibow AJ, Zhou XH, Rotterdam H, et al. Pancreatic adenocarcinoma: CT versus MR imaging in the evaluation of resectability--report of the Radiology Diagnostic Oncology Group. *Radiology* 1995;195:327-32.
- [28] Gangi S, Fletcher JG, Nathan MA, et al. Time interval between abnormalities seen on CT and the clinical diagnosis of pancreatic cancer: retrospective review of CT scans obtained before diagnosis. *AJR Am J Roentgenol* 2004;182:897-903.
- [29] Ohwada S, Ogawa T, Tanahashi Y, et al. Fibrin glue sandwich prevents pancreatic fistula following distal pancreatectomy. *World J Surg* 1998;22:494-8.
- [30] Vargas R, Nino-Murcia M, Trueblood W, Jeffrey RB, Jr. MDCT in Pancreatic adenocarcinoma: prediction of vascular invasion and resectability using a multiphasic technique with curved planar reformations. *AJR Am J Roentgenol* 2004;182:419-25.
- [31] Diehl SJ, Lehmann KJ, Sadick M, Lachmann R, Georgi M. Pancreatic cancer: value of dual-phase helical CT in assessing resectability. *Radiology* 1998;206:373-8.
- [32] Lu DS, Reber HA, Krasny RM, Kadell BM, Sayre J. Local staging of pancreatic cancer: criteria for unresectability of major vessels as revealed by pancreatic-phase, thin-section helical CT. *AJR Am J Roentgenol* 1997;168:1439-43.
- [33] Schima W, Fugger R, Schober E, et al. Diagnosis and staging of pancreatic cancer: comparison of mangafodipir trisodium-enhanced MR imaging and contrast-enhanced helical hydro-CT. *AJR Am J Roentgenol* 2002;179:717-24.
- [34] Ichikawa T, Haradome H, Hachiya J, et al. Pancreatic ductal adenocarcinoma: preoperative assessment with helical CT versus dynamic MR imaging. *Radiology* 1997;202:655-62.
- [35] Irie H, Honda H, Kaneko K, Kuroiwa T, Yoshimitsu K, Masuda K. Comparison of helical CT and MR imaging in detecting and staging small pancreatic adenocarcinoma. *Abdom Imaging* 1997;22:429-33.
- [36] Romijn MG, Stoker J, van Eijck CH, van Muiswinkel JM, Torres CG, Lameris JS. MRI with mangafodipir trisodium in the detection and staging of pancreatic cancer. *J Magn Reson Imaging* 2000;12:261-8.
- [37] Andersson M, Kostic S, Johansson M, Lundell L, Asztely M, Hellstrom M. MRI combined with MR cholangiopancreatography versus helical CT in the evaluation of patients with suspected periampullary tumors: a prospective comparative study. *Acta Radiol* 2005;46:16-27.
- [38] Maemura K, Takao S, Shinchu H, et al. Role of positron emission tomography in decisions on treatment strategies for pancreatic cancer. *J Hepatobiliary Pancreat Surg* 2006;13:435-41.
- [39] Higashi T, Saga T, Nakamoto Y, et al. Diagnosis of pancreatic cancer using fluorine-18 fluorodeoxyglucose positron emission tomography (FDG PET) --usefulness and limitations in "clinical reality". *Ann Nucl Med* 2003;17:261-79.
- [40] Wakabayashi H, Nishiyama Y, Otani T, et al. Role of 18F-fluorodeoxyglucose positron emission tomography imaging in surgery for pancreatic cancer. *World J Gastroenterol* 2008;14:64-9.
- [41] Reese SA, Traverso LW, Jacobs TW, Longnecker DS. Solid serous adenoma of the pancreas: a rare variant within the family of pancreatic serous cystic neoplasms. *Pancreas* 2006;33:96-9.

- [42] Stern JR, Frankel WL, Ellison EC, Bloomston M. Solid serous microcystic adenoma of the pancreas. *World J Surg Oncol* 2007;5:26.
- [43] Institute TUNC. Surveillance Epidemiology and End Results (SEER) database. 2007. Available from: URL:<http://seer.cancer.gov/>. 2007.
- [44] Buchler MW, Wagner M, Schmied BM, Uhl W, Friess H, Z'Graggen K. Changes in morbidity after pancreatic resection: toward the end of completion pancreatectomy. *Arch Surg* 2003;138:1310-4; discussion 5.
- [45] Birkmeyer JD, Siewers AE, Finlayson EV, et al. Hospital volume and surgical mortality in the United States. *N Engl J Med* 2002;346:1128-37.
- [46] Cameron JL, Riall TS, Coleman J, Belcher KA. One thousand consecutive pancreaticoduodenectomies. *Ann Surg* 2006;244:10-5.
- [47] Sahani DV, Shah ZK, Catalano OA, Boland GW, Brugge WR. Radiology of pancreatic adenocarcinoma: current status of imaging. *J Gastroenterol Hepatol* 2008;23:23-33.
- [48] Yamao K, Okubo K, Sawaka A, et al. Endolumenal ultrasonography in the diagnosis of pancreatic diseases. *Abdom Imaging* 2003;28:545-55.
- [49] Moesinger RC, Talamini MA, Hruban RH, Cameron JL, Pitt HA. Large cystic pancreatic neoplasms: pathology, resectability, and outcome. *Ann Surg Oncol* 1999;6:682-90.
- [50] Oberg K. Neuroendocrine gastrointestinal tumours. *Ann Oncol* 1996;7:453-63.
- [51] Fritscher-Ravens A, Izbicki JR, Sriram PV, et al. Endosonography-guided, fine-needle aspiration cytology extending the indication for organ-preserving pancreatic surgery. *Am J Gastroenterol* 2000;95:2255-60.
- [52] Baron PL, Kay C, Hoffman B. Pancreatic imaging. *Surg Oncol Clin N Am* 1999;8:35-58.
- [53] Muller MF, Meyenberger C, Bertschinger P, Schaer R, Marincek B. Pancreatic tumors: evaluation with endoscopic US, CT, and MR imaging. *Radiology* 1994;190:745-51.
- [54] Chang KJ. Endoscopic ultrasound-guided fine needle aspiration in the diagnosis and staging of pancreatic tumors. *Gastrointest Endosc Clin N Am* 1995;5:723-34.
- [55] Legmann P, Vignaux O, Dousset B, et al. Pancreatic tumors: comparison of dual-phase helical CT and endoscopic sonography. *AJR Am J Roentgenol* 1998;170:1315-22.
- [56] Mertz HR, Sechopoulos P, Delbeke D, Leach SD. EUS, PET, and CT scanning for evaluation of pancreatic adenocarcinoma. *Gastrointest Endosc* 2000;52:367-71.
- [57] Bhutani MS, Gress FG, Giovannini M, et al. The No Endosonographic Detection of Tumor (NEST) Study: a case series of pancreatic cancers missed on endoscopic ultrasonography. *Endoscopy* 2004;36:385-9.
- [58] Erickson RA, Sayage-Rabie L, Avots-Avotins A. Clinical utility of endoscopic ultrasound-guided fine needle aspiration. *Acta Cytol* 1997;41:1647-53.
- [59] Barthet M, Portal I, Boujaoude J, Bernard JP, Sahel J. Endoscopic ultrasonographic diagnosis of pancreatic cancer complicating chronic pancreatitis. *Endoscopy* 1996;28:487-91.
- [60] Binmoeller KF, Thul R, Rathod V, et al. Endoscopic ultrasound-guided, 18-gauge, fine needle aspiration biopsy of the pancreas using a 2.8 mm channel convex array echoendoscope. *Gastrointest Endosc* 1998;47:121-7.
- [61] Gress F, Gottlieb K, Sherman S, Lehman G. Endoscopic ultrasonography-guided fine-needle aspiration biopsy of suspected pancreatic cancer. *Ann Intern Med* 2001;134:459-64.

- [62] Wiersema MJ, Vilmann P, Giovannini M, Chang KJ, Wiersema LM. Endosonography-guided fine-needle aspiration biopsy: diagnostic accuracy and complication assessment. *Gastroenterology* 1997;112:1087-95.
- [63] Erickson RA, Garza AA. Impact of endoscopic ultrasound on the management and outcome of pancreatic carcinoma. *Am J Gastroenterol* 2000;95:2248-54.
- [64] Bhutani MS. Endoscopic ultrasonography in pancreatic disease. *Semin Gastrointest Dis* 1998;9:51-60.
- [65] Gress F, Savides T, Cummings O, et al. Radial scanning and linear array endosonography for staging pancreatic cancer: a prospective randomized comparison. *Gastrointest Endosc* 1997;45:138-42.
- [66] Micames C, Jowell PS, White R, et al. Lower frequency of peritoneal carcinomatosis in patients with pancreatic cancer diagnosed by EUS-guided FNA vs. percutaneous FNA. *Gastrointest Endosc* 2003;58:690-5.
- [67] Hollerbach S, Klamann A, Topalidis T, Schmiegell WH. Endoscopic ultrasonography (EUS) and fine-needle aspiration (FNA) cytology for diagnosis of chronic pancreatitis. *Endoscopy* 2001;33:824-31.
- [68] Hayashi Y, Nakazawa S, Kimoto E, Naito Y, Morita K. Clinicopathologic analysis of endoscopic ultrasonograms in pancreatic mass lesions. *Endoscopy* 1989;21:121-5.
- [69] Canto MI, Goggins M, Hruban RH, et al. Screening for early pancreatic neoplasia in high-risk individuals: a prospective controlled study. *Clin Gastroenterol Hepatol* 2006;4:766-81; quiz 665.
- [70] Canto MI, Goggins M, Yeo CJ, et al. Screening for pancreatic neoplasia in high-risk individuals: an EUS-based approach. *Clin Gastroenterol Hepatol* 2004;2:606-21.
- [71] Rosch T, Braig C, Gain T, et al. Staging of pancreatic and ampullary carcinoma by endoscopic ultrasonography. Comparison with conventional sonography, computed tomography, and angiography. *Gastroenterology* 1992;102:188-99.
- [72] Akahoshi K, Chijiwa Y, Nakano I, et al. Diagnosis and staging of pancreatic cancer by endoscopic ultrasound. *Br J Radiol* 1998;71:492-6.
- [73] Cannon ME, Carpenter SL, Elta GH, et al. EUS compared with CT, magnetic resonance imaging, and angiography and the influence of biliary stenting on staging accuracy of ampullary neoplasms. *Gastrointest Endosc* 1999;50:27-33.
- [74] Ahmad NA, Lewis JD, Ginsberg GG, Rosato EF, Morris JB, Kochman ML. EUS in preoperative staging of pancreatic cancer. *Gastrointest Endosc* 2000;52:463-8.
- [75] Meining A, Dittler HJ, Wolf A, et al. You get what you expect? A critical appraisal of imaging methodology in endosonographic cancer staging. *Gut* 2002;50:599-603.
- [76] Soriano A, Castells A, Ayuso C, et al. Preoperative staging and tumor resectability assessment of pancreatic cancer: prospective study comparing endoscopic ultrasonography, helical computed tomography, magnetic resonance imaging, and angiography. *Am J Gastroenterol* 2004;99:492-501.
- [77] Eloubeidi MA, Chen VK, Eltoun IA, et al. Endoscopic ultrasound-guided fine needle aspiration biopsy of patients with suspected pancreatic cancer: diagnostic accuracy and acute and 30-day complications. *Am J Gastroenterol* 2003;98:2663-8.
- [78] Bao PQ, Johnson JC, Lindsey EH, et al. Endoscopic ultrasound and computed tomography predictors of pancreatic cancer resectability. *J Gastrointest Surg* 2008;12:10-6; discussion 6.

- [79] Helmstaedter L, Riemann JF. Pancreatic cancer--EUS and early diagnosis. *Langenbecks Arch Surg* 2008;393:923-7.
- [80] Hartwig W, Schneider L, Diener MK, Bergmann F, Buchler MW, Werner J. Preoperative tissue diagnosis for tumours of the pancreas. *Br J Surg* 2009;96:5-20.
- [81] Spinelli KS, Fromwiller TE, Daniel RA, et al. Cystic pancreatic neoplasms: observe or operate. *Ann Surg* 2004;239:651-7; discussion 7-9.
- [82] Laffan TA, Horton KM, Klein AP, et al. Prevalence of unsuspected pancreatic cysts on MDCT. *AJR Am J Roentgenol* 2008;191:802-7.
- [83] Volkan Adsay N. Cystic lesions of the pancreas. *Mod Pathol* 2007;20 Suppl 1:S71-93.
- [84] Ishikawa T, Takeda K, Itoh M, et al. Prevalence of pancreatic cystic lesions including intraductal papillary mucinous neoplasms in patients with end-stage renal disease on hemodialysis. *Pancreas* 2009;38:175-9.
- [85] Warshaw AL, Rutledge PL. Cystic tumors mistaken for pancreatic pseudocysts. *Ann Surg* 1987;205:393-8.
- [86] Kloppel G, Luttges J. WHO-classification 2000: exocrine pancreatic tumors. *Verh Dtsch Ges Pathol* 2001;85:219-28.
- [87] Friedel DM, Abraham B, Georgiou N, Stavropoulos SN, Grendell JH, Katz DS. Pancreatic cystic neoplasms. *South Med J*;103:51-7.
- [88] Bose D, Tamm E, Liu J, et al. Multidisciplinary management strategy for incidental cystic lesions of the pancreas. *J Am Coll Surg*;211:205-15.
- [89] Karlson BM, Ekblom A, Lindgren PG, Kallskog V, Rastad J. Abdominal US for diagnosis of pancreatic tumor: prospective cohort analysis. *Radiology* 1999;213:107-11.
- [90] Mathieu D, Guigui B, Valette PJ, et al. Pancreatic cystic neoplasms. *Radiol Clin North Am* 1989;27:163-76.
- [91] Le Borgne J, de Calan L, Partensky C. Cystadenomas and cystadenocarcinomas of the pancreas: a multiinstitutional retrospective study of 398 cases. French Surgical Association. *Ann Surg* 1999;230:152-61.
- [92] Procacci C, Biasiutti C, Carbognin G, et al. Characterization of cystic tumors of the pancreas: CT accuracy. *J Comput Assist Tomogr* 1999;23:906-12.
- [93] Bassi C, Salvia R, Molinari E, Biasutti C, Falconi M, Pederzoli P. Management of 100 consecutive cases of pancreatic serous cystadenoma: wait for symptoms and see at imaging or vice versa? *World J Surg* 2003;27:319-23.
- [94] Minami M, Itai Y, Ohtomo K, Yoshida H, Yoshikawa K, Iio M. Cystic neoplasms of the pancreas: comparison of MR imaging with CT. *Radiology* 1989;171:53-6.
- [95] Koito K, Namieno T, Ichimura T, et al. Mucin-producing pancreatic tumors: comparison of MR cholangiopancreatography with endoscopic retrograde cholangiopancreatography. *Radiology* 1998;208:231-7.
- [96] Adler DG, Jacobson BC, Davila RE, et al. ASGE guideline: complications of EUS. *Gastrointest Endosc* 2005;61:8-12.
- [97] Mizuno N, Bhatia V, Hosoda W, et al. Histological diagnosis of autoimmune pancreatitis using EUS-guided trucut biopsy: a comparison study with EUS-FNA. *J Gastroenterol* 2009;44:742-50.
- [98] Hawes RH. Indications for EUS-directed FNA. *Endoscopy* 1998;30 Suppl 1:A155-7.
- [99] Rosen CB, Heimbach JK, Gores GJ. Liver transplantation for cholangiocarcinoma. *Transpl Int*;23:692-7.

- [100] Ahmad NA, Kochman ML, Lewis JD, Ginsberg GG. Can EUS alone differentiate between malignant and benign cystic lesions of the pancreas? *Am J Gastroenterol* 2001;96:3295-300.
- [101] Ahmad NA, Kochman ML, Brensinger C, et al. Interobserver agreement among endosonographers for the diagnosis of neoplastic versus non-neoplastic pancreatic cystic lesions. *Gastrointest Endosc* 2003;58:59-64.
- [102] Frossard JL, Amouyal P, Amouyal G, et al. Performance of endosonography-guided fine needle aspiration and biopsy in the diagnosis of pancreatic cystic lesions. *Am J Gastroenterol* 2003;98:1516-24.
- [103] Brugge WR, Lewandrowski K, Lee-Lewandrowski E, et al. Diagnosis of pancreatic cystic neoplasms: a report of the cooperative pancreatic cyst study. *Gastroenterology* 2004;126:1330-6.
- [104] Sedlack R, Affi A, Vazquez-Sequeiros E, Norton ID, Clain JE, Wiersema MJ. Utility of EUS in the evaluation of cystic pancreatic lesions. *Gastrointest Endosc* 2002;56:543-7.
- [105] Niederau C, Grendell JH. Diagnosis of pancreatic carcinoma. Imaging techniques and tumor markers. *Pancreas* 1992;7:66-86.
- [106] Tanaka S, Kitamra T, Yamamoto K, et al. Evaluation of routine sonography for early detection of pancreatic cancer. *Jpn J Clin Oncol* 1996;26:422-7.
- [107] Candiani F, Meduri F, Norberto L, Calderone M. [Contrast media in ultrasonography. Venous involvement in tumors of the head of the pancreas]. *Radiol Med* 1998;95:29-33.
- [108] Calculli L, Casadei R, Amore B, et al. The usefulness of spiral Computed Tomography and colour-Doppler ultrasonography to predict portal-mesenteric trunk involvement in pancreatic cancer. *Radiol Med* 2002;104:307-15.
- [109] Dietrich CF, Braden B, Hocke M, Ott M, Ignee A. Improved characterisation of solitary solid pancreatic tumours using contrast enhanced transabdominal ultrasound. *J Cancer Res Clin Oncol* 2008;134:635-43.
- [110] Park HS, Lee JM, Choi HK, Hong SH, Han JK, Choi BI. Preoperative evaluation of pancreatic cancer: comparison of gadolinium-enhanced dynamic MRI with MR cholangiopancreatography versus MDCT. *J Magn Reson Imaging* 2009;30:586-95.
- [111] Delbeke D, Rose DM, Chapman WC, et al. Optimal interpretation of FDG PET in the diagnosis, staging and management of pancreatic carcinoma. *J Nucl Med* 1999;40:1784-91.
- [112] Bruno M, Bosco M, Carucci P, et al. Preliminary experience with a new cytology brush in EUS-guided FNA. *Gastrointest Endosc* 2009;70:1220-4.
- [113] Al-Haddad M, Gill KR, Raimondo M, et al. Safety and efficacy of cytology brushings versus standard fine-needle aspiration in evaluating cystic pancreatic lesions: a controlled study. *Endoscopy*;42:127-32.
- [114] Jacobson BC, Baron TH, Adler DG, et al. ASGE guideline: The role of endoscopy in the diagnosis and the management of cystic lesions and inflammatory fluid collections of the pancreas. *Gastrointest Endosc* 2005;61:363-70.
- [115] Shah JN, Fraker D, Guerry D, Feldman M, Kochman ML. Melanoma seeding of an EUS-guided fine needle track. *Gastrointest Endosc* 2004;59:923-4.

- [116] Repak R, Rejchrt S, Bartova J, Malirova E, Tycova V, Bures J. Endoscopic ultrasonography (EUS) and EUS-guided fine-needle aspiration with cyst fluid analysis in pancreatic cystic neoplasms. *Hepatogastroenterology* 2009;56:629-35.
- [117] van der Waaij LA, van Dullemen HM, Porte RJ. Cyst fluid analysis in the differential diagnosis of pancreatic cystic lesions: a pooled analysis. *Gastrointest Endosc* 2005;62:383-9.
- [118] Khalid A, Zahid M, Finkelstein SD, et al. Pancreatic cyst fluid DNA analysis in evaluating pancreatic cysts: a report of the PANDA study. *Gastrointest Endosc* 2009;69:1095-102.
- [119] Shen J, Brugge WR, Dimaio CJ, Pitman MB. Molecular analysis of pancreatic cyst fluid: a comparative analysis with current practice of diagnosis. *Cancer* 2009;117:217-27.

IntechOpen



Advances in Endoscopic Surgery

Edited by Prof. Cornel Iancu

ISBN 978-953-307-717-8

Hard cover, 444 pages

Publisher InTech

Published online 25, November, 2011

Published in print edition November, 2011

Surgeons from various domains have become fascinated by endoscopy with its very low complications rates, high diagnostic yields and the possibility to perform a large variety of therapeutic procedures. Therefore during the last 30 years, the number and diversity of surgical endoscopic procedures has advanced with many new methods for both diagnoses and treatment, and these achievements are presented in this book. Contributing to the development of endoscopic surgery from all over the world, this is a modern, educational, and engrossing publication precisely presenting the most recent development in the field. New technologies are described in detail and all aspects of both standard and advanced endoscopic maneuvers applied in gastroenterology, urogynecology, otorhinolaryngology, pediatrics and neurology are presented. The intended audience for this book includes surgeons from various specialities, radiologists, internists, and subspecialists.

How to reference

In order to correctly reference this scholarly work, feel free to copy and paste the following:

Karim M. Eltawil and Michele Molinari (2011). Endoscopic Ultrasound for Solid and Cystic Neoplasms of the Pancreas, *Advances in Endoscopic Surgery*, Prof. Cornel Iancu (Ed.), ISBN: 978-953-307-717-8, InTech, Available from: <http://www.intechopen.com/books/advances-in-endoscopic-surgery/endoscopic-ultrasound-for-solid-and-cystic-neoplasms-of-the-pancreas>

INTECH
open science | open minds

InTech Europe

University Campus STeP Ri
Slavka Krautzeka 83/A
51000 Rijeka, Croatia
Phone: +385 (51) 770 447
Fax: +385 (51) 686 166
www.intechopen.com

InTech China

Unit 405, Office Block, Hotel Equatorial Shanghai
No.65, Yan An Road (West), Shanghai, 200040, China
中国上海市延安西路65号上海国际贵都大饭店办公楼405单元
Phone: +86-21-62489820
Fax: +86-21-62489821

© 2011 The Author(s). Licensee IntechOpen. This is an open access article distributed under the terms of the [Creative Commons Attribution 3.0 License](https://creativecommons.org/licenses/by/3.0/), which permits unrestricted use, distribution, and reproduction in any medium, provided the original work is properly cited.

IntechOpen

IntechOpen