

We are IntechOpen, the world's leading publisher of Open Access books Built by scientists, for scientists

4,800

Open access books available

122,000

International authors and editors

135M

Downloads

Our authors are among the

154

Countries delivered to

TOP 1%

most cited scientists

12.2%

Contributors from top 500 universities



WEB OF SCIENCE™

Selection of our books indexed in the Book Citation Index
in Web of Science™ Core Collection (BKCI)

Interested in publishing with us?
Contact book.department@intechopen.com

Numbers displayed above are based on latest data collected.

For more information visit www.intechopen.com



Syphilis in Men Infected with the Human Immunodeficiency Virus

Francisco Rodríguez-Gómez¹, Hortencia Cachay¹,
David Chinchón², Enrique Jorquera³ and Emilio Pujol¹

¹Internal's Medicine Department, Hospital Juan Ramón Jiménez, Huelva,

²Department of Clinical Pathology

³Department of Dermatology/Hospital Juan Ramón Jiménez

Spain

"He who knows syphilis, knows medicine"
Sir William Osler

1. Introduction

1.1 Historical perspectives

The origins of syphilis have been discussed for many centuries. Two main theories have been proposed: The new World or Columbian theory and the world or pre-Columbian theory. The Pre-Columbian theory purports that syphilis originated in central Africa and was introduced to Europe prior to the voyage by Columbus (Hudson, 1956). The former holds that syphilis was endemic in the part of the world now know as Haiti and was then acquired and carried to Europe by Columbus in the 1400s (Rothschild,2005). Bacteriological studies efforts the theory than the syphilis was introduced by Columbus to the Europe (Harper, 2008). In 1495 there was the first syphilis's epidemic in Europe (Knell, 2004). John Hunter in 1767 inoculated matter from a patient whom believed to have gonorrhoea onto into the prepuce and glans of a recipient, who traditionally is believed to be himself. Ten days after the inoculation, a chancre appeared, followed by signs of secondary syphilis. (Oriel, 1994).

It is now believed that the donor had both syphilis and gonorrhoea, but Hunter was convinced that he had induced syphilis by inoculation of gonorrhoeal pus. In 1838 Philippe Ricord demonstrated conclusively that syphilis and gonorrhoea were separate diseases on over 2500 human inoculations and he was the first to propose a scheme for the categorization of syphilis into primary, secondary, and tertiary stages, which is still used today. In 1905 Schaudinn y Hoffman demonstrated spirochetes in Giemsa-stained smears (Schaudinn, 1905), August von Wassermann devised a serum reaction test for syphilis (Wassermann, 1906). The treatments for syphilis included mercury, organic arsenical compounds (Sartin, 1995). In 1943 Mahoney (Mahoney, 1943) successfully treated the first four cases with penicillin (table 1).

1.2 Etiology

Treponema Pallidum is a member of the order *Spirochaetales*, family *Spirochaetaceae*, and genus *Treponema*. The pathogenic species are *T.pallidum* subsp. *pallidum* which causes venereal

1495	A widespread syphilis epidemic had Spreads throught Europe (Knell, 2004).
1767	John Hunter considered that the disease to <i>Neisseria gonorrhoeae</i> and <i>T. pallidum</i> were the same (Oriel, 1994).
1838	Philippe Ricord: first to propose a scheme of syphilis into primary, secondary, and tertiary stages.
1859	Bazin: the term lues maligna was first used.
1896	Third International Congress of Dermatology: lues maligna was classified as the ulcerative form of secondary syphilis.
1897	Neisser and Haslund: clasic descriptions of lues maligna.
1905	Schaudinn y Hoffman: demostrated spirochetes in Giemsa-stained smears. (Schaudinn, 1905)
1906	Wassermann: first serologic test for syphilis. (Wassermann, 1906)
1943	Mahoney: first who successfully treated four cases of syphilis with penicillin. (Mahoney, 1943)
1988	Shulkin: first report HIV infected patient with lues maligna.

Table 1. Historical aspects of syphilis.

syphilis. *T.pallidum* subsp. *endemicum*, which causes endemic syphilis (bejel), *T.subsp.pertenuae* which causes yaws, and *T.carateum*, which is the etiologic agent of pinta (Tramont,2010). The *T.pallidum* is a spirochete varying from 0.10 to 0.18 μm in diameter and from 6-20 μm in length, making it invisible by light microscopy, for the visualization the Dark-field microscopy is generally used (Creighton, 1990).

T. pallidum, cannot be cultivated in vitro, although limited multiplication can be obtained in tissue cultures (rabbits are the laboratory animals most commonly used for maintaining virulent organism), for this reason is difficult to study and determine its metabolic, physical, and pathogenic features. There were few physiologic studies have previously shown that the organism has limited biosynthetic capabilities, requiring multiple nutrients from the host (Fraser, 1998). However, genomic sequencing has provided some insights by suggesting functional activities. This consists of a single circular chromosome of approximately 1,138,006 bases pairs, which places it close to the lowest end for the range of the bacteria. Unlike most pathogenic, its genome lacks apparent transposable elements, suggesting that the genome is extremely conserved and stable. This is the likely explanation of why *T.pallidum* has remained exquisitely sensitive to penicillin for more than 70 year (Tramont, 2010).

1.3 Epidemiology

1.3.1 Transmission of disease

The primary mode of transmission is by sexual contact and the next common is transfer across the placenta (Singh, 1999). Kissing, blood transfusion, and accidental inoculation have also been reported as routes of transmission but are of minor importance today. The majority of infants with congenital syphilis are in uterus, but the newborn can also be infected by contact with an active genital lesion at the time of delivery (Fiumara, 1975).

Today, the acquisition of syphilis through transfused blood or blood products is now rare, at least in the developed world, because of the low incidence of disease, the requirement that all blood donors have a nonreactive non-treponemal blood test, and because *T.pallidum* cannot survive longer than 24 to 48 hours under the current conditions of blood bank storage (Tramond,2010).

Accidental direct inoculation can occur by needlestick or during handling of infected clinical material. Syphilis of the fingers is most common in medical personnel (Palfi, 2008).

1.3.2 Occurrence of the disease

In USA, prior to the penicillin age, the incidence in 1947 of primary and secondary syphilis was reported at 66.4 cases per 100,000 persons. Rates declined in 1956 to 3.9 cases per 100,000 persons due to availability of penicillin, changes in sexual behaviour, and public health measures (Nakashima, 1996). The most recent epidemic was noted in 1990, with reported rates for primary and secondary syphilis at 20 per 100 000 persons, although no simple factor can explain this trend, and important contributing factor is crack cocaine use and the exchange of illegal drugs for sex (Rolf, 1990) (Fig.1). In USA, the rates fell to 2.1 cases per 100 000 in 2000, rising to 3 cases per 100 000 in 2005 (86% men). Actually the syphilis is a health problem with a prevalence of 12 million cases per year in worldwide (Hook, 2004).

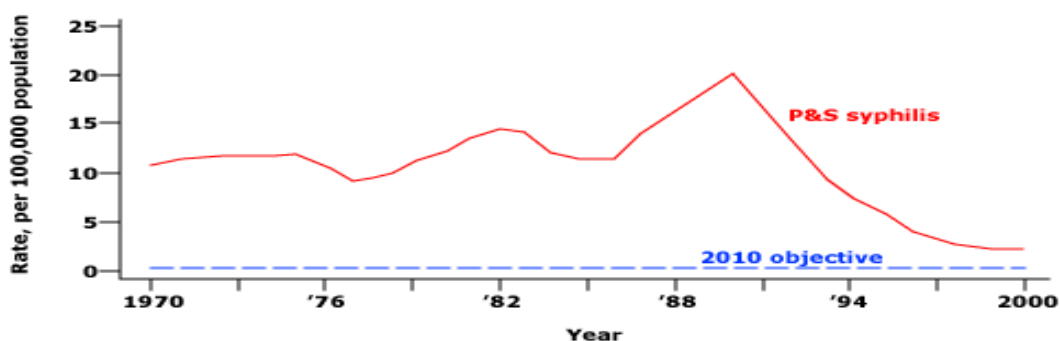

Fig. 1. Primary and Secondary Syphilis - Reported Rates: United States, 1970-2000 and the Healthy People Year 2010 Objective

Australia & New Zealand	10 000
North America	100 000
Eastern Europe & Central Asia	100 000
Western Europe	140 000
East Asia & Pacific	240 000
North Africa & the Middle East	370 000
Latin America & the Caribbean	3 million
sub-saharan Africa	4 million
South & Southeast Asia	4 million

Table 2. WHO estimates of number of new cases of Syphilis per year

1.3.3 Syphilis, HIV, and men who have sex with men (MSM)

Co-infection with syphilis and HIV is common due shared risk factors related to sexual behavior. In the USA, MSM have consistently represented the greatest single at risk group for HIV acquisition (Zetola, 2007). In Germany the rate is 75% (Ditzen, 2005). In Africa the prevalence of infection for HIV is 21% between MSM in comparison the 1-2% of general population (Wade, 2005). Some researchers have postulated that oral sex may now be more

common among MSM since it is associated with a reduced frequency of HIV transmission; however, syphilitic transmission from oral lesions is highly probably.

1.4 Natural course of untreated syphilis

Descriptions of the natural history of untreated syphilis originate primarily from two large prospective studies and one study retrospective study. Boeck performed a prospective natural history of 1978 patients with early syphilis in 1891. His observations 20 years were then continued by Brusgaars, and this information was later termed the Oslo Study. Between 1949 and 1951, Gjestland undertook a follow up of 1404 of the original 1978 patients. The data were reviewed in 1955 and then reanalyzed in 1964 by Clark and Danbolt (Clark, 1964), the diagnoses were made clinically since neither serologic testing nor microscopy was available when the study began. The results indicate that approximately one-third of the patients developed tertiary manifestations of neurologic, cardiovascular, and gummatous (late benign) syphilis and that the probability of dying due to untreated syphilis was 17% and 8% in females (Table 3).

	%
Secondary syphilis	100
Cured after secondary syphilis	60%
Tertiary syphilis	28%
Tertiary syphilis; Late benign syphilis	15% males 17% females
Tertiary syphilis; Cardiovascular syphilis	13,6% males, 7,6% females
Tertiary syphilis; Neurosyphilis	9,4% males, 5,0% females.
Mortality	17% males, 8% females.

Table 3. Clinical Manifestations of Untreated Syphilis

Rosahn retrospectively reviewed all autopsies at the Yale University School of Medicine from 1917 to 1941. Of 4000 autopsies of persons, 9.7% had evidence of syphilis, of them 77 patients with untreated syphilis and late anatomic lesions at autopsy (83% had cardiovascular complications, 9% had late benign lesions, and 8% had neurosyphilis (Rosahn, 1947). There was an increased overall mortality in syphilitic compared with nonsyphilitic populations.

1.5 Clinical manifestation

T.pallidum penetrates the intact mucous membrane or gains access through abraded skin, it enters the lymphatics and bloodstream and disseminates throughout the body. Clinical lesions appear when a concentration of approximately 10^7 organisms/mg of tissue is reached (Magnuson, 1956). The incubation period is directly proportional to the size of the inoculum (3-90 days approximately). In untreated cases, syphilis has traditionally been divided into the following stages: incubating, primary, secondary, early latent, late latent and late tertiary syphilis.

1.5.1 Primary syphilis

The classic primary chancre begins at the site of inoculations as a single, occasionally multiple, painless papule. The base is usually smooth; the borders are raised and firm and have a characteristic cartilaginous consistency (Stokes, 1944). The size of the

chancre varies from 0.3 to 3.0 cm, multiples chancres can occur especially in persons who are immunosuppressed as those coinfecting with HIV (Chapel,1978&Rompalo,2001).

The localization, in men is the penis, more specifically the coronal sulcus and glans. Anorectal chancres are common in homosexual men (Horihan,2004). In women, the commonest locations of the lesions, in order of decreasing frequency, are the labia majora, labia minora, fourchette, and perineum. Regional lymphadenopathy consisting of moderately enlarged, firm, nonsuppurative, painless lymph nodes or satellite buboes usually accompanies the primary lesion (DiCarlo,1997).

1.5.2 Secondary syphilis

A rash of varying severity is the most common initial presenting symptom. This rash appears on the palms, soles, flanks, and arms and can range from macular to follicular and occasionally to pustular. Additionally up to 7% of patients may experience alopecia characterized by patchy hair loss of the scalp, beard, and lateral eyebrows, with is referred to as a moth-eaten appearance. Patients may also experience sore throats due to inflammatory involvement of the pharynx or the tonsils. Condiloma lata are found 5-22% of patients. Although the incidence of these effects is rare, syphilis can cause renal, ophthalmologic, hepatic, bone, and joint disease.

1.5.3 Latent (early and late) syphilis

Latent syphilis is a stage in which patients are seroreactive but asymptomatic. It occurs between the disappearance of secondary syphilis symptoms and the appearance of tertiary syphilis manifestations or therapeutic cure. About 90% of first relapses occur within 1 year, its defined early latent syphilis, and late latent syphilis is defined as occurring after 1 year (Gjestland, 1955).

1.5.4 Tertiary syphilis

Tertiary syphilis describes a broad range of manifestations but most commonly includes cardiovascular, gummatous, and/or neurological effects. Together, approximately 15% to 40% of individuals who are not treated will develop tertiary manifestations, with men at increased risk compared with women. Cardiovascular complications are the most common of the effects and typically present within 10 to 30 years of infection. They often involve the aortic arch and can lead to angina from coronary ostitis, aortic regurgitation, or aortic aneurysm. Gummas can present in any organ and can lead to complications, including ulcers of the skin, collapse of the palate or nasal septum, or organomegaly. It can develop any time after a year of infection, but incidence peaks at approximately 15 years.

1.6 Syphilis and HIV

The coinfection have shown no distinctive or unique clinical presentation or pathologic manifestations from those without concurrent HIV infection, they are at an increased risk to manifest a more protracted and malignant course, more constitutional symptoms, greater organ involvement, atypical and florid skin rashes, multiple genital ulcers in the 70% of patients (Rompalo,2010), 25% presented concomitant chancre during the secondary stage (Hutchinson, 1994), and a significant predisposition to develop symptomatic neurosyphilis (Tramont, 2010).

Stage of syphilis	Clinical manifestations	Percentage of cases	Incubation period
Primary	Chancre, regional lymphadenopathy		3 wk (3-90)
Secondary	Rash, condiloma latum, lymphadenopathy	90%	2-12 wk (2wk-6 mos)
	Constitutional symptoms(fever, malaise, weight loss)	70%	
	Mouth and throat (mucous patches, erosions, ulcer)	35%	
	Genital lesions (chancre, condyloma latum, mucous patch)	20%	
	Central nervous system	8-40%	
	Asymptomatic		
	Symptomatic		
Latent	Asymptomatic		Early,<1 yr; late,>1yr
Tertiary. Cardiovascular Syphilis	Aortic aneurisma, aortic regurgitation, coronary artery ostial stenosis		10-30 yr
Tertiary. Late neurosyphilis. Asymptomatic	Asymptomatic	31%	<2 yr
Tertiary. Late neurosyphilis. Acute syphilitic meningitis	Headache, meningeal irritation, confusion	1-2%	<2 yr
Tertiary. Late neurosyphilis. Meningovascular	Hemiplejia, seizures, aphasia.	10%	5-7 yr
Tertiary. Late neurosyphilis. General paresis	Changes in personality, affect, sensorium, intellect, insight, and judgment. Hiperactive reflexes, speech disturbances, Argyll Robertson pupils.		10-20 yr
Tertiary. Late neurosyphilis. Tabes dorsalis	Shooting or lightning pains into lower back or lower legs. Ataxia. Argyll Robertson pupils. Impotence. Blader disturbances. Fecal incontinence. Peripheral neuropathy. Romber sign. Cranial nerve involvement		15-20 yr
Tertiary. Gummatous Syphilis.	Monocytic infiltrates with tissue destruction of any organ	15%	1-46 yr (most cases 15 yr)

Table 4. Clinical phases of syphilis

1.6.1 Syphilis and HIV transmission

The two diseases can affect each other in a number ways. Studies epidemiologist showed that the syphilis increasing the likelihood of acquisition of HIV (Buchacz, 2004, Reynolds, 2006, Fleming 1999).

The acquisition and transmission of each other but syphilis also upregulates CCR5 coreceptor expression (Sellati, 2000) and causes local immune activation, thereby further increasing likelihood of acquisition of HIV, the stimulation of syphilis infected patient immune system might induce replication of the virus (Quinn TC, 2000), decrease CD4 T cell counts and induce lymphocyte and CD4 apoptosis (Buchacz, 2004).

The pathogenic interaction between HIV and *T. pallidum* leading both to an immunodeficiency state may reduce the immunologic response to treponemal infection through a decrease in CMI, macrophage functional defects, and possibly immunomodulation of the humoral immunity response. Functional immunologic abnormalities may impair the host defense against syphilis, leading to more aggressive forms.

The serologic tests for syphilis may be modified, often resulting in extremely high titers (11% HIV-infected persons have a biologic false-positive serologic test result) and a failure to decrease in response to adequate treatment unless successfully treated with HAART.

	References
Genital ulcers can increase HIV transmission	Telzac, 1993.
<i>T.pallidum</i> induce the expression of CCR5 on macrophages in syphilitic lesions	Setalli, 2000
<i>T.pallidum</i> decreased CD4 T-cell counts and increased HIV viral load	Buchacz, 2004
Syphilis increased HIV transmission 2-to9-fold	Chesson, 2003
First six months after exposure of syphilis, represent the of greatest risk for HIV infection	Reynolds, 2006

Table 5. Syphilis and HIV transmission.

1.6.1 Clinical features of syphilis in HIV-infected patients

The majority of patients coinfecting with HIV and syphilis have a primary syphilis similar to the population without HIV. However sometimes can show multiples chancres, larger and deeper and that heals more slowly (Hutchinson, 1994). The primary and secondary period overlap in 75% of cases (Rompalo, 2001). The signs of secondary syphilis can develop and succeed while chancres are still present. The rash may be more widespread and condylomata lata lesions more common than in patients without HIV.

Unusual cutaneous manifestations, particularly the malignant lues are not uncommon in HIV patients. Acute syphilitic meningitis, ocular manifestations and losing hearing are more common in HIV patients (Tramont, 2005). The progression of tertiary syphilis is faster in HIV patients (Hutchinson, 1994)

1.6.2 Diagnosis of syphilis in HIV-infected patients

1.6.2.1 Identification of *T.pallidum* (Lesion-Based Testing)

Direct fluorescent antibody test (DFA): A direct fluorescent antibody test can be performed on lesion exudate or tissue specimen. There are no differences in test performance characteristics among HIV-infected and non-infected patients.

Primary stage	<ul style="list-style-type: none"> • Multiple chancres • Chancres larger, deeper, and resolve more slowly • Atypical chancres appearing as abrasions or fissures
Secondary stage	<ul style="list-style-type: none"> • Coincident chancres with signs of secondary syphilis • Duration of rash may be slightly longer, and rash may be widespread • Atypical skin rashes, including papular, nodular, ulceronodular (lues maligna) • Reports of ocular syphilis, mainly uveitis. • Retinitis, papillitis, and cranial nerve abnormalities II, III, or V in association with syphilitic meningitis.
Tertiary syphilis; Late benign syphilis	<ul style="list-style-type: none"> • Several reports of gummas • One case of rapid progression to gumma within several months of a chancre • Located in multiple organ systems including the brain
Tertiary syphilis; Cardiovascular syphilis	<ul style="list-style-type: none"> • Rare cases of rapidly developing aortitis reported
Tertiary syphilis; Neurosyphilis	<ul style="list-style-type: none"> • Progression to neurologic syphilis despite treatment of early syphilis • Reports of rapid progression to neurologic syphilis without long latency • Cases in patients with both normal and low CD4 counts • Clinical features include asymptomatic disease, meningitis, cranial nerve deficits, optic neuritis, myelitis, stroke, cerebral gummas

Table 6. Syphilis and HIV by stages. (Adapted from Syphilis. New York Department of Health AIDS Institute).

Darkfield microscopy: Examination of exudate from an ulcer base or a mucocutaneous lesion under darkfield microscopy can identify the spirochete (*T. pallidum*). This test is invalid for oral samples. There are no differences in test performance characteristics among HIV-infected and non-infected patients.

Silver stain: Spirochetes may be seen in biopsy specimens of suspicious lesions such as palmar macular rash or gummatous lesions. There are no differences in test performance characteristics among HIV-infected and non-infected patients.

1.6.2.2 Serology

The serology in patients co-infected syphilis and HIV are similar; however there are least different in the serology but very important in the diagnostic (Table 7).

2. Case report and discussion

2.1 Case report

A 42-year-old homeosexual man with chronic infection for HIV from 2003, in stadium A2 without antiretroviral therapy consulted at the outpatient infection department at Juan Ramon Jimenez Hospital for fever of 38,5 ° C of three weeks of evolution, which the patient

	Reference
False positive non-treponemal antibody test (RPR/VDRL). In one study, 4% of HIV-infected patients tested had false-positive RPR results	Rompalo, 1992
Seroreactivity may be delayed or absent in HIV-infected patients. Rare cases have been reported of biopsy-proven secondary syphilis in HIV-infected patients with negative serology.	Tikjob, 1991
Higher mean serologic serum non-treponemal antibody levels than non-HIV-infected	Rolfs, 1997
Serum non-treponemal antibody levels may decline more slowly after treatment in HIV-infected patients than non-infected patients	Rolfs, 1997, Yinnon 1996.
Pro-zone reaction more commonly in HIV-infected persons	Schöfer, 1996

Table 7. Considerations for serology in HIV-infected patients.

relates to a "boil" perianal weeks before the beginning of the fever. On examination lymph nodes were palpable in the cervical, axillary and inguinal regions and skins lesions consisted of multiple erythematous present in his face, neck, trunk and extremities.

One week after came back by persistence of the fever and pain of the throat. The laboratory studies revealed the following: Hemogramme, glucose, urea, creatinine and ions were normal, GPT 71 U/l, GOT 50U/l, GGT 212 U/l, phosphatase alkaline 149 U/l. His CD4 cell count was 315/mm³ and his HIV viral load of 102.718 copies/ml. The Acid-fast bacilli stains, bacterial, fungal cultures and Lowenstein's culture in urine were all negative. The abdominal ultrasound scan was normal. Before the persistence of the clinic in absence of diagnosis the hospitable for continue the study.

On examination, the patient was fever of 39 ° C with stable vital signs. In mucous oral was presented whitish plates, didn't show ulcerative lesions or thrush (fig.1), skins lesions in different stages in trunk (fig. 2, panel A,B), face and neck, consisting of stains, papules, pustules with center necrotic and ulcerative scabs. He had and inguinal lymph node of 1-2 cm, and cardiac, lung and abdominal examinations are benign. Neurologically, the patient was grossly intact without focal deficits.

The C reactive-protein was 3,9 mg/dl and the erythrocyte sedimentation rate was 99 mm/hour. There were realized bacterial, fungal, mycobacterial culture and the blood detection of the antigen criptococo were normal. The Chest x-ray film was normal and the tomography thorax-abdominal didn't observe lesions in lung and in abdomen showed moderate enlargement hepatoesplenomegaly and lymphadenopathy in retroperitoneo, chains external ilíacas and inguinal approximately of 1,5 cm.

The histological examination of the ganglionar biopsy showed reaction granulomatous giants cells without necrotic debris (fig. 3, panel A), didn't observe acid-fast bacilli fast and the fungal culture was negative. The skin biopsy punch revealed infiltrated lymphocytes, histiocytes with extensive areas of necrosis and debris, (fig. 3, panel B), the culture of this one (conventional, fungi and mycobacterial) was negative. Warthin-Starry's stain was negative in both samples.



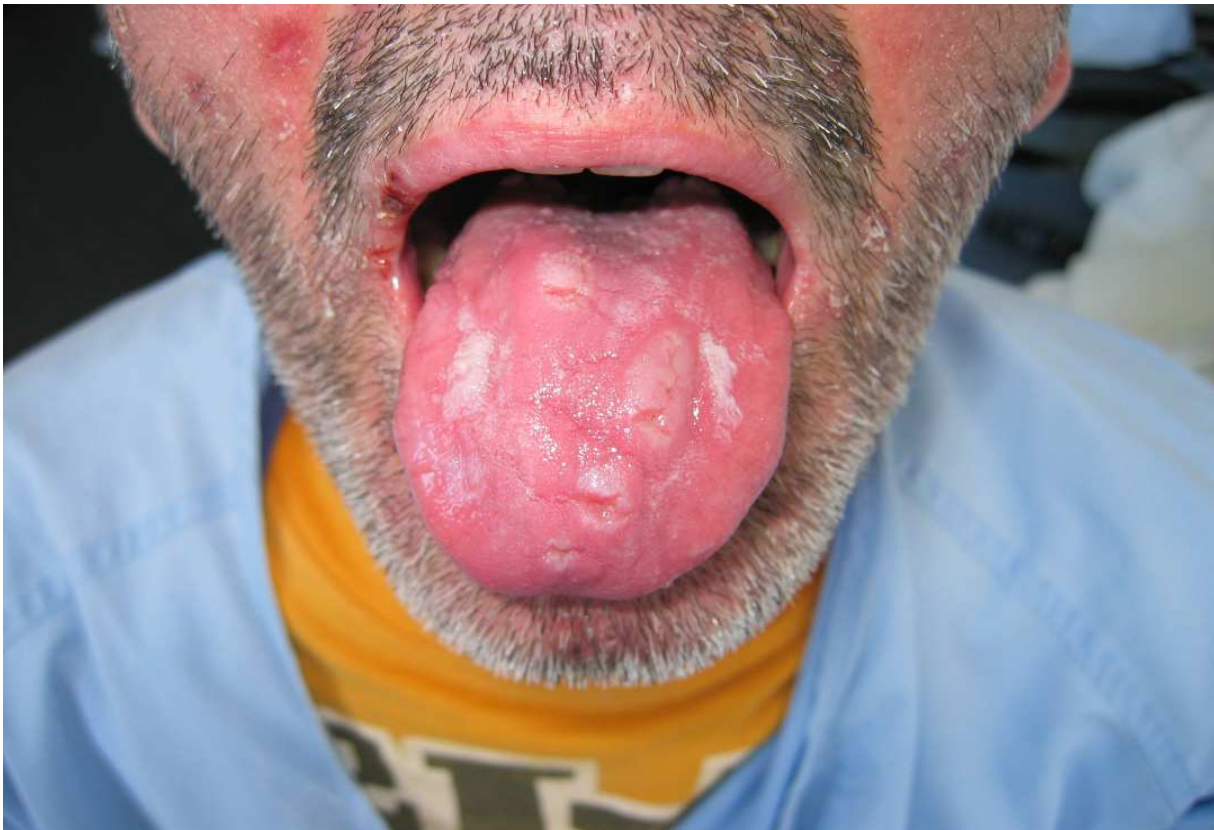

Fig. 2. Mucous patches confused with oral candidiasis.



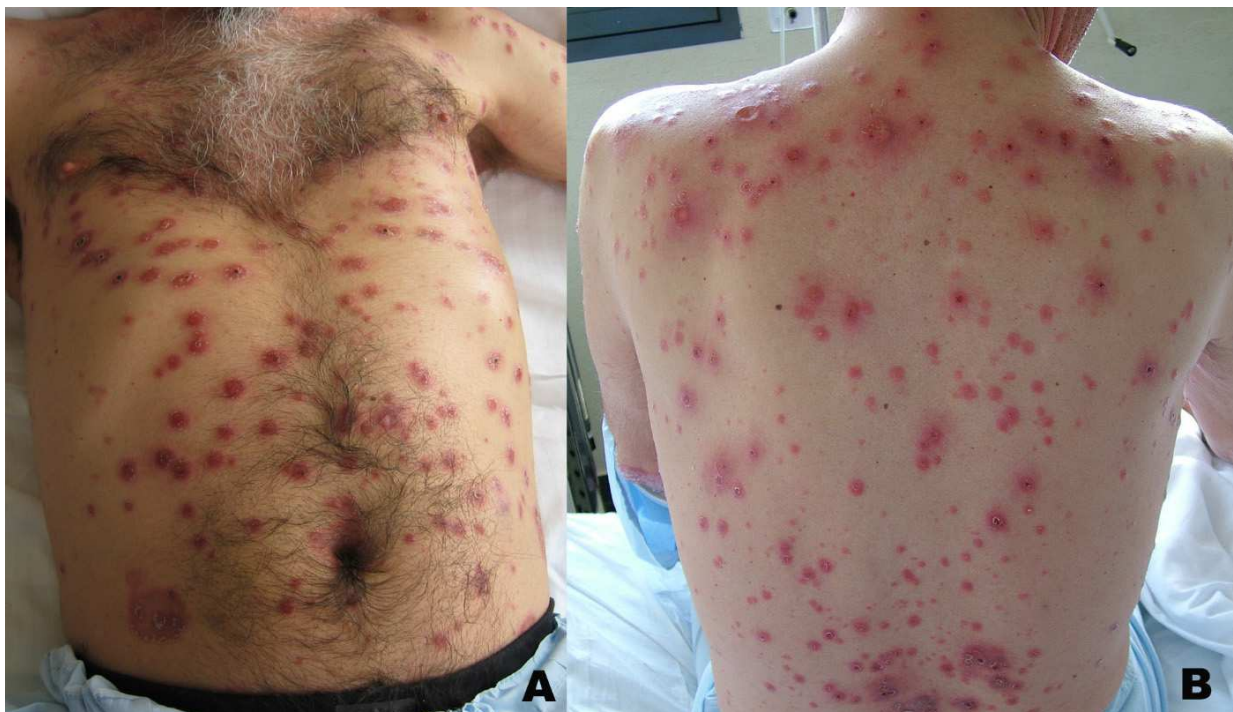

Fig. 3. Noduloulcerative lesions of the trunk. Disseminated ulceronodular rash is affecting the trunk and abdomen (A) and back (B). The lesions are papules, pustules, pustules with necrosis central and ulcerated.

Treatment began with nistatine for the muguet. The presence of long fever, skin lesions, hepatosplenomegaly and ganglionic affection with noncaseating granuloma, suspected infection for Bartonella beginning treatment with azitromicina (500 mg c/ 24 hours) with fever and decrease of the size of the inguinal lymphadenopathy. The serology's bartonella was negative <math><1/256</math> (IFI). The information together with the persistence of the fever and the skins lesions in a patient HIV forced us to reject the diagnosis of malignant Syphilis. The cerebrospinal fluid was without cell (VDRL negative).

Empirical treatment began with injection of intramuscular benzathine penicillin (2,4 million UI) in only dose, the fever defervesced over the next 24 hours, receiving in ambulatory regime two additional doses weekly. He didn't present Jarish-Herxheimer's reaction. There began antiretroviral treatment of high efficiency based on tenofovir 300mg with 200 mg of emtricitabina and efavirenz 600mg every 24 hours. He was discharged from the hospital with this therapy.

It was checked 10 days later in consultation being afebril and asymptomatic. The oral lesion had disappeared and the skins lesions ones were showing clear improvement. The syphilis serology showed a positive RPR titer 1/32, the immunoglobulin G was positive and the immunoglobulin M negative. The liver function test was normal three months after of the beginning the therapy. To six months RPR titer had descended to 1/4.

The rash approximately coincided months before with inconsistent condom use and several new sexual relationships.

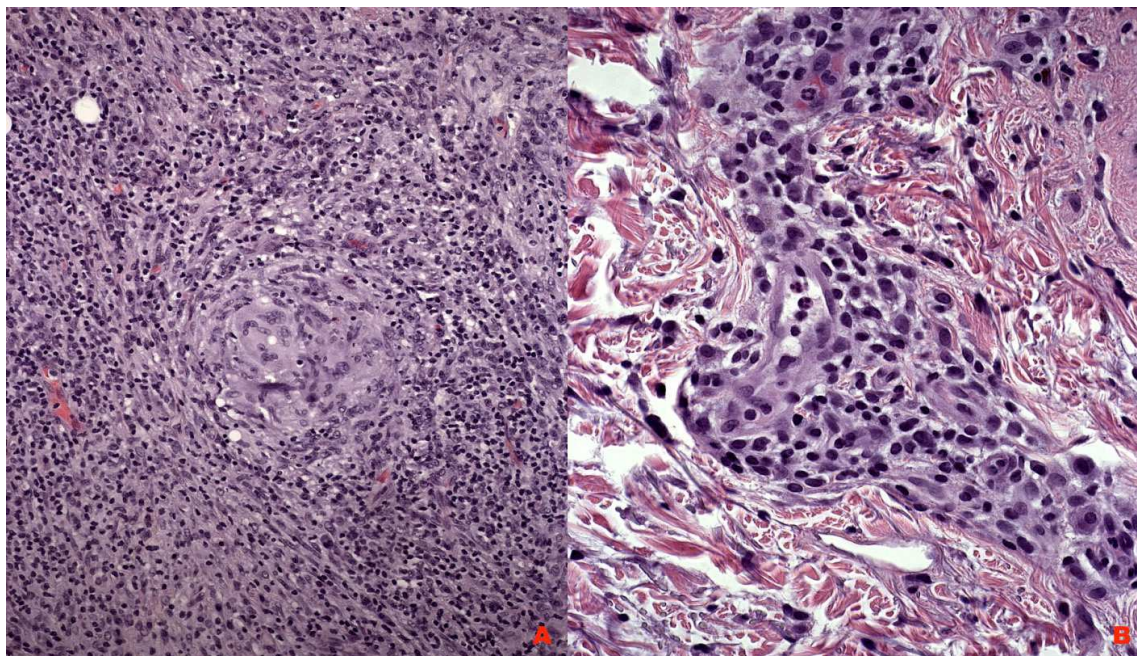

Fig. 4. A) Biopsy lymph node: Nodular growth without central necrosis with lymphoid and plasma cell, (H/E, original $\times 126$). B) Biopsy skin: small base with moderately dense perivascular lymphocytic infiltrate and deep dermis (H&E, original $\times 252$).

2.2 Discussion

2.2.1 Definition

Lues maligna was first described by Bazin (1859) and Dubuc (1864), who applied this term based on the bizarre clinical features and progressive course of this variant of syphilis.

During some decades, there was controversy about whether lues maligna was a severe variant of secondary syphilis or an early manifestation of tertiary syphilis; a question clarified by Haslund and Neisser in 1896-1897. In contrast to tertiary syphilis, the lesions of lues maligna are multiple, have a round or oval configuration, with no tendency to central healing, and exhibit a lamellated, brown-black rupioid crust. Moreover, the early onset of necrotic ulcers in the disease is in contrast to the later occurring gummas of tertiary syphilis. Neisser identified five clinical features of malignant syphilis:

- Short incubation period
- Constitutional symptoms are pronounced
- The skin and frequently the mucous membranes of the mouth and nose present multiple irregularly distributed lesions consisting of large pustules, ulcers, and rupioid ecthymatous lesions
- The patient may have characteristics of the milder forms of the disease such as mucous membrane buccal patches, etc.

The skin lesions:

- Pleomorphic
- Papulopustules, beginning ulceration, deep ulceration, ulcers covered with crusts, healing lesions
- Typically round or oval with a granulating base, and a lamellated, brown-black rupioid crust
- The surrounding skin is little affected, showing only minimal erythema.

Table 8. Criteria required for malign lues diagnosis (Neisser, 1896).

Compatible gross and microscopic morphology
A high titer serologic test for syphilis
Herxheimer reaction
Dramatic response to antibiotic therapy

Table 9. Criteria required for malign lues diagnosis (Fisher, 1969).

2.2.2 Risks factors for malignant lues

The risks factors for malignant lues are: constitutional symptoms. MSM, sex, syphilis previous. Shulkin proposed the HIV and the presence of opportunistic infections (Shulkin, 1988).

2.2.3 Incidence

The incidence of malignant lues in the cases of series were 0.36% (Haslund, 1987) in the age pre-HIV and 7.3% after of the co-infection (Schofer,1996).

2.2.4 Cases of ulceronodular syphilis in HIV patients

Shulkin published in 1988 the first case of malignant lues in British language. We checked the characteristics epidemiologist, diagnostic, evolutions and treatments in patients with co-infection ulceronodular syphilis-HIV from 1988 until 2010 (British and Spanish languages) including our case.

The total cases were 28 patients with mean age 33 years (R:18-61). There were twenty men and eight women. The risk factor most important was MSM in 45% of cases. The followed features are described in the next table.

2.2.5 Serology

The serology in patients with malignant syphilis is similar that the patients co-infected with syphilis-HIV presented high titles of non-treponemal antibody.

2.2.6 Treatment

The penicillin is the treatment of election. In the secondary syphilis (ulceronodular syphilis) the recommendation is only one dosis of Benzathine PCN 2.4 million UI, however there are other authors than recommended to additional two dosis of penicillin every one week to the initial treatment.

3. Conclusion

In the last years there was an increseased of cases of syphilis malign in relation with co-infection HIV. Early and targeted recognition and treatment of both diseases is essential to deterring continued trends in incidence and prevalence of this disease.

4. References

- Baugh, R. & Musher, D. (2005). Secondary syphilitic lesions. *Clin. Microbiology Rev*, Vol x, N° 18:205-216.
- Bazin, A. *Lecon theorique et cliniques sur les syphilides: redigess par le fournier*. Paris : Adrian Delahyare, 1859 :27,191.
- Buchacz K, Petal P, Taylor M, Kerndt PR, Byers RH, Holmber SD, et al. Syphilis increases HIV viral load and decreased CD4 cell counts in HIV infected patients with new syphilis infections. *AIDS* 2004;18:2075-9.
- Creighton, E.T. Darfield microscopy for teh detection and identification of *Treponema Pallidum*. *Clinical Microbiology Reviews*. 1999;vol12;2:188.
- Chapel, T.A. 1978. The variability of syphilitic chancres. *Sex. Trans. Infect.* 5:68-70.
- Chapel, T.A. 1980. The signs and symptoms of secondary syphilis. *Sex. Transm. Dis.* 7:161-164.
- Clark EG, Danbolt N. The Oslo study of the natural course of untreated syphilis. *Med Clin North Am.* 1964;48:613-621.
- Chesson HW, Pinkerton SD, Voight R, Counts GW. HIV infections and associated costs attributable to syphilis coinfection among African Americans. *Am J Public Health.* 2003;93(6):943-948.
- de Carvalho NS, Mello GR, Castro GR, Telles FQ, Reggiani C, Piazza MJ. Malignant syphilis in an HIV seropositive woman. *Int J Gynaecol Obstet.* 2008 Sep;102(3):297-8.
- DiCarlo RP, Martin DH. The clinical diagnosis of genital ulcer disease in men. *Clin Infect Dis* 1997;25:292-8.
- Don PC, Rubinstein R, Christie S. Malignant syphilis (lues maligna) and concurrent infection with HIV. *Int J Dermatol.* 1995;34:403-7.

- Fernández-Guarino M, Aldanondo Fernández de la Mora I, González García C, Harto Castaño A, Moreno Izquierdo R, Jaén Olasolo P. Malignant syphilis in patients with human immunodeficiency virus (HIV). *Actas Dermosifiliogr.* 2006 Jul-Aug;97(6):400-3.
- Fiumara NJ. Syphilis in newborn children. *Clin Obstet Gynecol* 1975;18:183-9.
- Fraser CM, Norris SJ, Weinstock GM, et al. Complete genome sequence of *Treponema pallidum*, the syphilis spirochete. *Science* 1998;281:375-88.
- Fisher DA, Chang LW, Tuffanelli DL. Lues Maligna. *Arch Dermatol* 1969 ;99 :70-73.
- Gjestland, T. 1955. The Oslo Study of untreated syphilis: an epidemiologic investigation of the natural course of syphilis infection based upon a restudy of the Boeck-Bruusgaard material. *Acta Derm. Venereol.* 35(Suppl.34):1-368.
- Hall C, Klausner J, Bolan G. Managing syphilis in the HIV-infected patient. *Curr Infect Dis Rep.* 2004;6:72-81.
- Haslund A. Syphilis maligna. *Archiv für Dermatologie und Syphilis.* 1897;38:345-92.
- Harper KN, Ocampo PS, Steiner BM, et al. On the origin of the treponematoses: a phylogenetic approach. *PloS Negl Trop Dis* 2008;2:e148.
- Hook EW, Peeling RW. Syphilis control—a continuing challenge. *N Eng J Med* 2004;351(2):122-4.
- Hourihan, M., H. Wheeler, R. Houghton, and B.T. Goh. 2004. Lessons from the syphilis outbreak in homosexual men in east London. *Sex. Transm. Infect.* 80:509-512.
- Hudson, E. H. 1956. Treponematoses. *Current Lit. Vener. Dis.,Spec. Issue*,p.56.
- Hutchinson CM, Hook EW III, Shepherd M , Verley J, Rompalo AM. Altered clinical presentation of early syphilis in patients with human immunodeficiency virus infection. *Ann Intern Med.* 1994;121(2):94-100.
- Jepsen, O.B., K.H. Hougen, and A. Birch-Andersen. 1968. Electron microscopy of *Treponema pallidum* Nichols. *Acta Pathol. Microbiol. Scand.*74:241-258.
- Karp G, Schlaeffer F, Jotkowitz A, Riesenberk K. Syphilis and HIV co-infection. *Eur J Intern Med.* 2009 Jan;20(1):9-13.
- Knell RJ. Syphilis in renaissance Europe: rapid evolution of an introduced sexually transmitted disease? *Proc Biol Sci* 2004;271(suppl4):S174-6.
- Lynn W, Lightman S. Syphilis and HIV: a dangerous combination. *Lancet Infect Dis.* 2004;4:456-466.
- Magnuson HJ, Thomas EW, Olansky S, et al. Inoculation syphilis in human volunteers. *Medicine (Baltimore).* 1956;35:33-42.
- Mahoney, J.F., R. C. Arnold, and A. D. Harris. 1943. Penicillin treatment of early syphilis. *Am. J. Public Health* 33:1387-1391.
- Nakashima, A. K., R. T. Rolfs, M. L. Flock, P. Kilmarx, and J.R. Greenspan. 1996. Epidemiology of syphilis in the United States, 1941-1993. *Sex. Transm. Dis.* 23:16-23.
- Neisser A. Malignant syphilis. *Br J Dermatol.* 1897;9:11-26.
- Oriel, J.D. 1994. *The scars of venus.* Springer-Verlag, London, England.
- Palfi Z, Ponyai K, Varkanyo V, et al. Primary syphilis of the finger. *Dermatology.* 2008;217:252-253.
- Passoni LF, de Menezes JA, Ribeiro SR, Sampaio EC. Lues maligna in an HIV-infected patient. *Rev Soc Bras Med Trop.* 2005 Mar-Apr;38(2):181-4.

- Pleimes M, Hartschuh W, Kutzner H, Enk AH, Hartmann M. Malignant syphilis with ocular involvement and organism-depleted lesions. *Clin Infect Dis*. 2009 Jan 1;48(1):83-5.
- Pérez-Pérez L, Cabanillas M, Ginarte M, Sánchez-Aguilar D, Toribio J. Malignant syphilis in an HIV-infected patient. *Actas Dermosifiliogr*. 2007 Jun;98(5):351-4.
- Prasad PV, Paari T, Chokkalingam K, Vijaybushanam V. Malignant syphilis (leus maligna) in a HIV infected patient. *Indian J Dermatol Venereol Leprol*. 2001 Jul-Aug;67(4):192-4.
- Reynolds SJ, Risbud AR, Shepar ME, Romapalo AM, Ghate MV, Godbole SV, et al. High rates of syphilis among STI patients are contributing to the spread of HIV-1 in India. *Sex Transm Inf* 2006;82:121-6.
- Romero-Jiménez MJ, Suárez Lozano I, Fajardo Picó JM, Barón Franco B. Malignant syphilis in patient with human immunodeficiency virus (HIV): case report and literature review. *An Med Interna*. 2003 Jul;20(7):373-6.
- Rompalo AM, Cannon RO, Quinn TC, et al. Association of biologic false-positive reactions for syphilis with human immunodeficiency virus infection. *J Infect Dis* 1992;165:1124-1126.
- Rompalo AM, Lawlor J, Seaman P, et al. Modification of syphilitic genital ulcers manifestations by coexistent HIV infection. *Sex Transm Dis*. 2001;28:448-454.
- Rosahn, P. D. 1947. Autopsy studies in syphilis. *J. Vener. Dis. Infect.* 21 (Suppl.)
- Rolfs RT, Joesoef MR, Hendershot EF, et al. A randomized trial of enhanced therapy for early syphilis in patients with and without human immunodeficiency virus infection. The syphilis and HIV Study Group. *N Engl J Med* 1997;337:307-314
- Rolfs, R. T., M. Goldberg, and R.G. Sharrar. 1990. Risk factors for syphilis: cocaine use and prostitution. *Am. J. Public Health*. 80:853-857.
- Rothschild BM. History of Syphilis. *Clinical Infectious Diseases* 2005;40:1454-63.
- Sartin, J.S., and H. O. Perry. 1995. From mercury to malaria to penicillin: the history of the treatment of syphilis at the Mayo Clinic. *J. Am. Acad. Dermatol*. 32:255.
- Schaudinn, F.N., and E. Hoffman. 1905. Vorläufiger Bericht über das Vorkommen von Spirochaeten in syphilitischen Krankheitsprodukten und bei Papillomen. *Arbeiten K Gesundheits.* 22:527-534.
- Sharma VK, Kumar B. Malignant syphilis or syphilis simulating malignancy. *Int J Dermatol*. 1991 Sep;30(9):676.
- Sellati TJ, Wilkinson DA, Sheffield JS, Koup RA, Radolf JD, Norgard MV. Virulent *Treponema pallidum*, lipoprotein, and synthetic lipopeptides induce CCR5 on human monocytes and enhance their susceptibility to infection by human immunodeficiency virus type 1. *J Infect Dis* 2000;181:283-293.
- Singh AE, Romanowski B. Syphilis: review with emphasis on clinical, epidemiologic, and some biologic features. *Clin Microbiol Rev* 1999;12:187-209.
- Stokes, J. H., H. Beerman, and N.R. Ingraham. 1944. Modern clinical syphilology. The W. B. Saunders Co., Philadelphia, Pa.
- Syphilis. New York Department of Health AIDS Institute: www.hivguidelines.org
- Schöfer H, Imhof M, Thoma-Greber E, et al. Active syphilis in HIV infection: A multicentre retrospective survey-The German AIDS Study Group. *Genitourin Med* 1996;72:176-181.
- Telzac EE, Cahisson MA, Bevier PJ, et al. HIV-1 seroconversion in patients with and without genital ulcer disease. *Ann Intern Med* 1993;119:1181-1186.

- Tosca A, Stavropoulos PG, Hatziolou E, Arvanitis A, Stavrianeas N, Hatzivassiliou Stratigos JD. Malignant syphilis in HIV-infected patients. *Int J Dermatol*. 1990 Oct;29(8):575-8.
- Tramont EC. *Treponema pallidum* (syphilis). In : Mandell GL, Bennett JE, Dolin R, ed. Principles and practice of infectious diseases. 7th ed. Orlando. FL: Churchill Livingstone, 2010:3035-3053.
- Tikjob G, Russel M, Petersen CS, et al. Seronegative secondary syphilis in a patient with AIDS: Identification of *Treponema pallidum* in biopsy specimen. *J Am Acad Dermatol* 1991;24:506-508.
- Tucker JD, Shah S, Jarell AD, Tsai KY, Zembowicz A, Kroshinsky D. Lues maligna in early HIV infection case report and review of the literature. 2-4. *Sex Transm Dis*. 2009 Aug;36(8):51
- Wassermann, A., A. Neisser, and C. Bruck. 1906. Eine serodiagnostische Reaktion bei Syphilis. *Dtsch. Med. Wochenschr*.32:745-746.
- WHO. World Health Organization - Trends in sexually transmitted infections and HIV in the European Region 1980-2005;2006.
- Witkowski JA, Parish LC. The great imitator: malignant syphilis with hepatitis. *Clin Dermatol*. 2002 Mar-Apr;20(2):156-63.
- Yinnon AM, CouryDoniger P, Polito R, et al. Serologic response to treatment of syphilis in patients with HIV infections. *Arch Intern Med* 1996;156:321-325.
- Zetola NM, Klausner JD, Kerndt PR, et al. Syphilis and HIV infection: An update. *Clin Infect Dis*. 2007;44:1222-1228.

IntechOpen



Recent Translational Research in HIV/AIDS

Edited by Prof. Yi-Wei Tang

ISBN 978-953-307-719-2

Hard cover, 564 pages

Publisher InTech

Published online 02, November, 2011

Published in print edition November, 2011

The collective efforts of HIV/AIDS research scientists from over 16 countries in the world are included in the book. This 27-chapter Open Access book well covers HIV/AIDS translational researches on pathogenesis, diagnosis, treatment, prevention, and also those beyond conventional fields. These are by no means inclusive, but they do offer a good foundation for the development of clinical patient care. The translational model forms the basis for progressing HIV/AIDS clinical research. When linked to the care of the patients, translational researches should result in a direct benefit for HIV/AIDS patients.

How to reference

In order to correctly reference this scholarly work, feel free to copy and paste the following:

Francisco Rodríguez-Gómez, Hortencia Cachay, David Chinchón, Enrique Jorquera and Emilio Pujol (2011). Syphilis in Men Infected with the Human Immunodeficiency Virus, Recent Translational Research in HIV/AIDS, Prof. Yi-Wei Tang (Ed.), ISBN: 978-953-307-719-2, InTech, Available from: <http://www.intechopen.com/books/recent-translational-research-in-hiv-aids/syphilis-in-men-infected-with-the-human-immunodeficiency-virus>

INTECH
open science | open minds

InTech Europe

University Campus STeP Ri
Slavka Krautzeka 83/A
51000 Rijeka, Croatia
Phone: +385 (51) 770 447
Fax: +385 (51) 686 166
www.intechopen.com

InTech China

Unit 405, Office Block, Hotel Equatorial Shanghai
No.65, Yan An Road (West), Shanghai, 200040, China
中国上海市延安西路65号上海国际贵都大饭店办公楼405单元
Phone: +86-21-62489820
Fax: +86-21-62489821

© 2011 The Author(s). Licensee IntechOpen. This is an open access article distributed under the terms of the [Creative Commons Attribution 3.0 License](#), which permits unrestricted use, distribution, and reproduction in any medium, provided the original work is properly cited.

IntechOpen

IntechOpen