

# Using the Endoscopic Endonasal Transclival Approach to Access Aneurysms Arising from AICA, PICA, and Vertebral Artery: An Anatomical Study

Vivian Doan<sup>1</sup> Ana M. Lemos-Rodriguez<sup>2</sup> Satyan B. Sreenath<sup>2</sup> Ajay Unnithan<sup>1</sup> Pablo F. Recinos<sup>3</sup>  
Adam M. Zanation<sup>2</sup> Deanna M. Sasaki-Adams<sup>1</sup>

<sup>1</sup> Department of Neurosurgery, University of North Carolina at Chapel Hill, Chapel Hill, North Carolina, United States

<sup>2</sup> Department of Ear, Nose, and Throat Surgery, University of North Carolina at Chapel Hill, Chapel Hill, North Carolina, United States

<sup>3</sup> Brain Tumor and Neuro-Oncology Center, Cleveland Clinic, Cleveland, Ohio, United States

Address for correspondence Deanna Sasaki-Adams, MD, Department of Neurosurgery, University of North Carolina at Chapel Hill, 170 Manning Drive, CB #7060, Chapel Hill, NC, 27599, United States (e-mail: deanna\_sasaki-adams@med.unc.edu).

J Neurol Surg B 2016;77:207–211.

## Abstract

**Objective** To explore the use of the endoscopic endonasal transclival approach (EEA) for clipping anterior inferior cerebellar artery (AICA), posterior inferior cerebellar artery (PICA), and vertebral artery (VA) aneurysms.

**Design** Anatomical study.

**Participants** Fifteen adult cadavers.

**Main Outcome Measures** Length of artery exposed and distance from the nasal ala to the arteries.

**Results** The length of the right and left VA exposed were  $1.7 \pm 0.6$  cm and  $1.6 \pm 0.6$  cm, respectively. The distance to the right VA was  $11.1 \pm 0.9$  cm and to the left was  $11.1 \pm 0.8$  cm. Right and left AICA were exposed for an average length of  $1.1 \pm 0.3$  cm and  $0.8 \pm 0.3$  cm, respectively. The distance to the right AICA was  $10.3 \pm 0.8$  cm and to the left was  $10.3 \pm 0.8$  cm. The right PICA was exposed for a length of  $0.5 \pm 0.2$  cm at a distance of  $10.9 \pm 0.5$  cm. The left PICA was exposed for a length of  $0.5 \pm 0.2$  cm at a distance of  $11.1 \pm 0.9$  cm.

**Conclusion** The EEA can provide direct access to AICA, PICA, and VA, making it a potential alternative to the traditional approaches for the clipping of aneurysms arising from those arteries.

## Keywords

- aneurysms
- endoscopic endonasal
- surgical clipping
- transclival

## Introduction

The endoscopic endonasal transclival approach (EEA) is a minimally invasive approach that has been adopted by neurosurgeons in recent years for the resection of pituitary tumors, skull base tumors, and other pathologies arising from the anterior skull base. EEA provides direct access to the ventral

skull base while obviating the need for brain retraction. In addition, it involves minimal manipulation of the neurovasculature and thus carries a lower risk of potential cranial nerve injury often incurred during lateral approaches to these arteries when compared with traditional craniotomies. EEA has been extended beyond the standard transsphenoidal approach to include the transcribriform, transclival, and

received

March 13, 2015

accepted after revision

July 22, 2015

published online

October 8, 2015

© 2016 Georg Thieme Verlag KG  
Stuttgart · New York

DOI <http://dx.doi.org/10.1055/s-0035-1564055>.  
ISSN 2193-6331.

transodontoid approach, allowing for the expansion of its application to other pathologies.<sup>1</sup> Most recently, the use of EEA has been expanded to surgical clipping of cerebral aneurysms in both cadaveric and clinical studies.<sup>2-6</sup>

Approximately 35% of cerebral aneurysms involve the posterior cerebral circulation. When they rupture they carry a significantly higher mortality rate than ruptured aneurysms of the anterior cerebral circulation.<sup>7</sup> The treatment of these aneurysms is also associated with much higher morbidity and mortality rates when compared with the anterior circulation.<sup>8</sup> The location of these aneurysms make them very challenging to treat, particularly those arising from the anterior inferior cerebellar artery (AICA), posterior inferior cerebellar artery (PICA), and vertebral artery (VA). AICA is located in close proximity to cranial nerves VI to VIII and the pons; PICA is located in close proximity to cranial nerves IX to XII and the medulla oblongata. The VA lies on top of the medullary-pontine junction, pons, and spinal cord and is located in close relation to the origin of cranial nerves VI and XII. AICA and PICA aneurysms are rare, accounting for ~1.3% and 3%, respectively, of cerebral aneurysms, and most of these aneurysms arise proximally near the origin of these arteries, often requiring surgical exposure of the ventral brainstem necessitating a more invasive lateral approach.<sup>9,10</sup> Endovascular treatment of these aneurysms is challenging as well because the parent vessel cannot be easily separated from the aneurysm, resulting in the potential risk of sacrificing the parent vessel, leading to potential AICA or PICA territory infarcts.<sup>11</sup> Aneurysms of the vertebral artery make up < 5% of cerebral aneurysms, and most of them are located near the origin of PICA.<sup>12,13</sup> The purpose of this study is to explore the feasibility of using the EEA specifically the trans-clival approach for the surgical clipping of aneurysms arising from AICA, PICA, and VA by assessing the visualization afforded by this approach as well as the maneuverability of the surgical instruments.

## Materials and Methods

### Materials

Fifteen fresh adult cadaver heads injected with dyed latex were used for the dissections. A rigid 0-degree endoscope (Stryker, Kalamazoo, Michigan, United States), attached to a light source and a high-definition camera (Stryker) was used for the visualization and obtaining images.

### Surgical Dissection

The EEA was performed as outlined by Cavallo et al.<sup>1</sup> The middle turbinate is first fractured and removed on one side. The posterior portion of the nasal septum is then removed to allow a binarial approach. Part of the sphenoid floor and vomer is drilled out, using the pterygoid canals as the lateral boundary.<sup>6</sup> This exposes the superior third of the clivus and creates a wide surgical corridor. The rhinopharyngeal mucosa is removed to expose the inferior part of the clivus and C1. The entire clivus is drilled out, with the auditory tubes marking the lateral limits in the inferior third, the paraclival internal carotid arteries marking the lateral limits in the superior and middle

thirds, the sella floor marking the superior limit, and C1 marking the inferior limit.<sup>6</sup> The dura mater is removed with Kerrison forceps, exposing the basilar artery, posterior cerebral arteries, superior cerebellar arteries, VA, AICA, and PICA.

### Measurements

The lengths of the exposed basilar artery, VA, AICA, and PICA were measured. The distance from the bottom of the nares to those arteries was also measured.

### Clipping

AICA, PICA, and VA were clipped using extended vascular clip applicators (Aesculap AG, Tuttlingen, Germany).

## Results

The EEA allowed visualization of both left and right VA and AICA in all 15 of the specimens (→Figs. 1 and 2). The right PICA was exposed in 11 of the specimens (73%); the left PICA was exposed in 12 (80%) (→Fig. 3). →Table 1 summarizes the



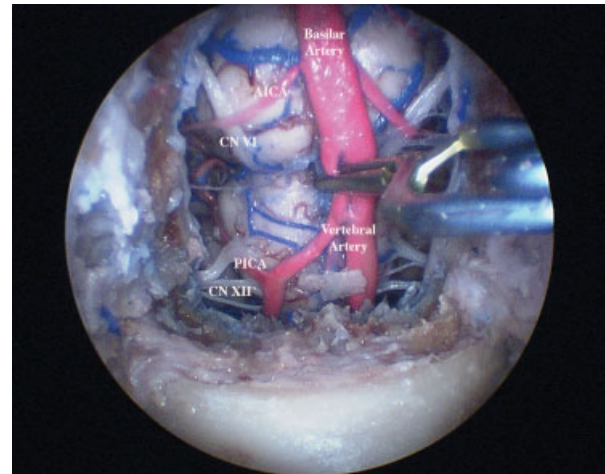

**Fig. 1** Endoscopic view with a clip placed on the proximal right vertebral artery.



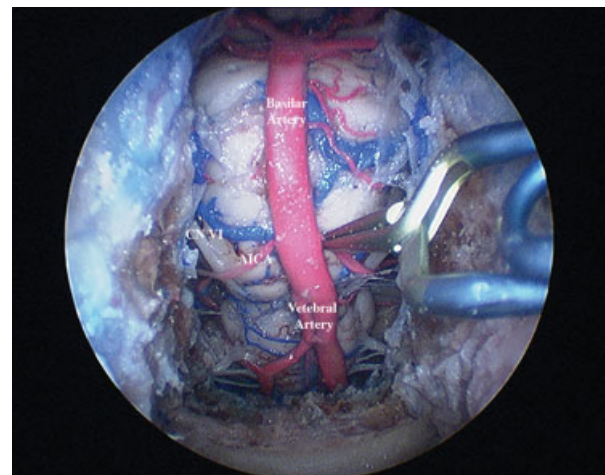

**Fig. 2** Endoscopic view with a clip placed on the proximal left anterior inferior cerebellar artery.



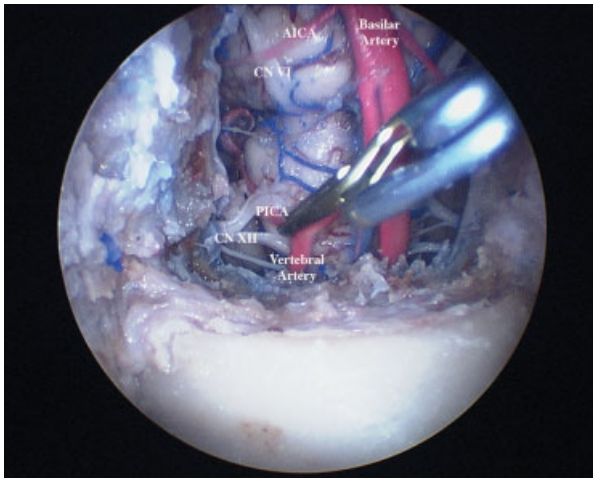

**Fig. 3** Endoscopic view with a clip placed on the proximal right posterior inferior cerebellar artery.

**Table 1** Length of the artery exposed

Average length $\pm$ SD, cm (range)	
Basilar artery	$2.6 \pm 0.3$ (2.0–3.2)
Right VA	$1.7 \pm 0.6$ (0.8–2.8)
Left VA	$1.6 \pm 0.6$ (0.8–2.5) <sup>a</sup>
Right AICA	$1.1 \pm 0.3$ (0.6–1.7) <sup>a</sup>
Left AICA	$0.8 \pm 0.3$ (0.4–1.5) <sup>a</sup>
Right PICA	$0.5 \pm 0.2$ (0.2–1.4) <sup>a</sup>
Left PICA	$0.5 \pm 0.2$ (0.1–1.0) <sup>a</sup>

Abbreviations: AICA, anterior inferior cerebellar artery; PICA, posterior inferior cerebellar artery; SD, standard deviation; VA, vertebral artery.  
<sup>a</sup>Indicates samples where there were outliers, defined as  $> 2 \pm$  SDs. The mean and standard deviations do not include the outliers.

length of the artery exposed; ► **Table 2** summarizes the distance from the bottom of the nares to the arteries.

## Discussion

AICA, PICA, and VA aneurysms can be treated with either surgical clipping or endovascular treatment. Traditionally, a variety of surgical approaches including, but not limited to, retrosigmoid, lateral suboccipital, and far lateral are used for clipping these aneurysms.<sup>9,14–17</sup> For the treatment of PICA and VA aneurysms, these approaches have a success rate, as defined by having a favorable outcome,  $> 85\%$ .<sup>15,18</sup> These data are not available for AICA aneurysms. Although these procedures are very successful, they are highly invasive and require navigating through important neurovascular structures, leading to high morbidity rates. The most common morbidities are lower cranial nerve palsies, with incidence ranging from 10% to 56%.<sup>9,18,19</sup> Other complications include cerebrospinal fluid (CSF) leakage, meningitis, and hydroceph-

**Table 2** Distance from bottom of the nares to arterial landmarks

Average distance from nares $\pm$ SD, cm (range)	
VBJ	$10.3 \pm 0.7$ (9.5–11.5)
Lowest level of the right VA	$11.1 \pm 0.9$ (10.0–13.0)
Lowest level of the left VA	$11.1 \pm 0.8$ (10.0–12.8)
Origin of right AICA	$10.3 \pm 0.8$ (9.3–11.8)
Origin of left AICA	$10.3 \pm 0.8$ (9.5–11.8)
Origin of right PICA	$10.9 \pm 0.5$ (10.0–12.0) <sup>a</sup>
Origin of left PICA	$11.1 \pm 0.9$ (9.5–12.5)

Abbreviations: AICA, anterior inferior cerebellar artery; PICA, posterior inferior cerebellar artery; SD, standard deviation; VA, vertebral artery; VBJ, vertebrobasilar junction.

<sup>a</sup>Indicates samples where there were outliers, defined as  $> 2 \pm$  SDs. The mean and SDs do not include the outliers.

alus.<sup>20</sup> Although endovascular treatment has lower morbidity rates than clipping, it has higher failure rates, an increased probability of recurrence, and lower rates of achieving complete occlusion.<sup>11</sup> In addition, coiling is not feasible in all situations, so the parent artery often has to be embolized and sacrificed, risking strokes. In the International Subarachnoid Aneurysm Trial, the authors were able to obtain complete occlusion in only 66% of cases with endovascular treatment, compared with the 82% they achieved with surgical clipping for ruptured cerebral aneurysms.<sup>13</sup> In a 2010 report by Suh et al, good clinical outcomes were achieved in only seven of nine AICA aneurysm cases (78%).<sup>21</sup> Chalouhi et al performed endovascular treatment on PICA aneurysms in 76 patients and reported failure in 6.6% of cases, recurrence in 22.9% of cases, infarction due to PICA occlusion in 36.4% of cases, and only 63.4% achievement of complete occlusion of proximal and distal PICA aneurysms.<sup>11</sup> Pandey and colleagues were able to achieve complete occlusion in 82.9% of their 41 PICA/VA aneurysm cases, but they concluded that endovascular coiling is more effective as a short-term treatment because of the high rate of recurrence that requires close monitoring.<sup>22</sup>

Because the EEA carries a lower risk of lower cranial nerve palsies compared with the retrosigmoid, lateral suboccipital, far lateral approaches, and so on, it is an appealing alternative approach for surgical clipping of certain cerebral aneurysms. Several articles have demonstrated the use of EEA for this purpose. Kassam et al published a report in 2006 about using the extended EEA for clipping a large vertebral aneurysm in conjunction with endovascular techniques.<sup>5</sup> In 2011, Germanwala et al used solely EEA to clip a ruptured ophthalmic artery aneurysm and an unruptured paraclinoid aneurysm.<sup>4</sup> In a 2012 report, Drazin et al clipped a ruptured basilar aneurysm and an associated artery feeding into an arteriovenous malformation using the extended EEA.<sup>2</sup> Clipping of aneurysms arising from anterior communicating artery complexes have been demonstrated using the transtuberulum-transplanum approach in cadaveric studies by Di Somma and Lai.<sup>23,24</sup> The only report to date of using EEA for clipping PICA aneurysms is from 2011 in a case report by Enseñat et al.<sup>3</sup> The

authors were able to clip a saccular VA-PICA aneurysm successfully, demonstrating that EEA provides sufficient exposure of the proximal PICA and provides enough space to maneuver and place distal and proximal surgical clips. No report has been published on the use of EEA for clipping AICA aneurysms to date.

Although EEA remains a promising alternative for the treatment of different pathologies, its use is confined to pathologies located toward the midline. Furthermore, the exposure afforded by EEA is limited compared with traditional approaches, and endoscopy, which has a steep learning curve, is relatively new to neurosurgery. Most importantly, there is more limited vascular control with EEA because of the smaller surgical corridor. This makes it especially challenging to restore hemostasis if there is bleeding, particularly from the venous plexus. Complications resulting from EEA include CSF leakage, meningitis, intracranial abscesses, neurologic deficits, and vascular injury. The high CSF leakage rates are of concern for many, especially because of the increased risk of infection. One retrospective study noted a rate of 15.8% of 800 cases.<sup>25</sup> However, with the adoption of nasoseptal flaps and secondary flaps for reconstruction, the incidence has decreased to as low as 3%.<sup>26,27</sup>

In this article, we have demonstrated the use of the EEA to reach AICA, PICA, and VA. Removing the sellar floor and the entire clivus allows us to get a visual from the basilar apex superiorly extending down to the VA inferiorly. Visualization of AICA and VA was possible in 100% of the specimens. There was more anatomical variation with PICA with regard to its origin. Some originated a few centimeters from the vertebralbasilar junction and were easily located; others originated far too inferiorly to be seen with the transclival approach. As a result, we were successful in reaching the right PICA in 73% of the 15 specimens and the left PICA in 80% of the specimens. The exposure of these arteries was more than adequate, and the superior view afforded by this approach facilitated placement of the clips.

With the endonasal approach, the nasal structures were a slight hindrance because they limit the maneuverability of the instruments; however, the fine movements necessary for drilling, removing the dura, and clipping the arteries were still possible. In addition, the binarial approach allowed greater flexibility with the movements. Although the surgical corridor was adequate, several technical barriers were encountered. The operative field was deeper than some instruments could reach, which can limit the ability to position the clips. Depth perception is sacrificed with the two-dimensional perspective of the endoscope, making it a challenge to gauge the three-dimensional spatial relationships. Lastly, the standard clips used for aneurysms are too large, with the ends sticking out beyond the dura. This can be problematic for dural closures that require a tight seal to prevent CSF leakage. Mini aneurysm clips would be better suited for this purpose; specially designed clips for endonasal surgery would be ideal.<sup>2,6</sup> It should be noted that not all aneurysms are amenable to clipping via EEA, and this approach should only be attempted by experienced skull base teams. In addition to location of the aneurysm, the location of the neck of

the aneurysm should be taken into consideration as well as what determines the orientation of the clip.<sup>28</sup>

There have been many advances made in the field of endoscopic endonasal surgery in technique and technology, but it still lacks the surgical tools designed specifically for this approach. These tools will allow us to overcome some of the technical barriers and further advance the field.

## Conclusion

The EEA allows for direct access to AICA, PICA, and VA and provides an incomparable view of these arteries. The surgical corridor created by this approach is wide enough to allow sufficient maneuverability of the surgical tools and placement of the clips. Although standard treatments should always be considered first for the treatment of aneurysms arising from AICA, PICA, and VA, the EEA should be considered by experienced skull-based teams when the standard treatments have failed or are high risk, but the possibility of CSF leak and infection must be taken into account.

## References

- 1 Cavallo LM, Messina A, Cappabianca P, et al. Endoscopic endonasal surgery of the midline skull base: anatomical study and clinical considerations. *Neurosurg Focus* 2005;19(1):E2
- 2 Drazin D, Zhuang L, Schievink WI, Mamelak AN. Expanded endonasal approach for the clipping of a ruptured basilar aneurysm and feeding artery to a cerebellar arteriovenous malformation. *J Clin Neurosci* 2012;19(1):144–148
- 3 Enseñat J, Alobid I, de Notaris M, et al. Endoscopic endonasal clipping of a ruptured vertebral-posterior inferior cerebellar artery aneurysm: technical case report. *Neurosurgery* 2011;69(1, Suppl Operative):E121–E127; discussion E127–E128
- 4 Germanwala AV, Zanation AM. Endoscopic endonasal approach for clipping of ruptured and unruptured paraclinoid cerebral aneurysms: case report. *Neurosurgery* 2011;68(1, Suppl Operative):234–239; discussion 240
- 5 Kassam AB, Mintz AH, Gardner PA, Horowitz MB, Carrau RL, Snyderman CH. The expanded endonasal approach for an endoscopic transnasal clipping and aneurysmorrhaphy of a large vertebral artery aneurysm: technical case report. *Neurosurgery* 2006;59(1, Suppl 1):E162–E165; discussion E162–E165
- 6 Lai LT, Morgan MK, Chin DCW, et al. A cadaveric study of the endoscopic endonasal transclival approach to the basilar artery. *J Clin Neurosci* 2013;20(4):587–592
- 7 Schievink WI, Wijdicks EFM, Piepgras DG, Chu CP, O'Fallon WM, Whisnant JP. The poor prognosis of ruptured intracranial aneurysms of the posterior circulation. *J Neurosurg* 1995;82(5):791–795
- 8 Ogilvy CS, Hoh BL, Singer RJ, Putman CM. Clinical and radiographic outcome in the management of posterior circulation aneurysms by use of direct surgical or endovascular techniques. *Neurosurgery* 2002;51(1):14–21; discussion 21–22
- 9 Gonzalez LF, Alexander MJ, McDougall CG, Spetzler RF. Anteroinferior cerebellar artery aneurysms: surgical approaches and outcomes—a review of 34 cases. *Neurosurgery* 2004;55(5):1025–1035
- 10 Hudgins RJ, Day AL, Quisling RG, Rhoton AL Jr, Sybert GW, Garcia-Bengochea F. Aneurysms of the posterior inferior cerebellar artery. A clinical and anatomical analysis. *J Neurosurg* 1983;58(3):381–387
- 11 Chalouhi N, Jabbour P, Starke RM, et al. Endovascular treatment of proximal and distal posterior inferior cerebellar artery aneurysms. *J Neurosurg* 2013;118(5):991–999



- 12 Drake CG. The treatment of aneurysms of the posterior circulation. *Clin Neurosurg* 1979;26:96–144
- 13 Molyneux A, Kerr R, Stratton I, et al; International Subarachnoid Aneurysm Trial (ISAT) Collaborative Group. International Subarachnoid Aneurysm Trial (ISAT) of neurosurgical clipping versus endovascular coiling in 2143 patients with ruptured intracranial aneurysms: A randomized trial. *Lancet* 2002;360(9342):1267–1274
- 14 Bambakidis NC, Manjila S, Dashti S, Tarr R, Megerian CA. Management of anterior inferior cerebellar artery aneurysms: an illustrative case and review of literature. *Neurosurg Focus* 2009;26(5):E6
- 15 D'Ambrosio AL, Kreiter KT, Bush CA, et al. Far lateral suboccipital approach for the treatment of proximal posteroinferior cerebellar artery aneurysms: surgical results and long-term outcome. *Neurosurgery* 2004;55(1):39–50; discussion 50–54
- 16 Heros RC. Lateral suboccipital approach for vertebral and verte-brobasilar artery lesions. *J Neurosurg* 1986;64(4):559–562
- 17 Krayenbühl N, Guerrero C, Krisht AF. Technical strategies to approach aneurysms of the vertebral and posterior inferior cerebellar arteries. *Neurosurg Focus* 2005;19(2):E4
- 18 Al-khayat H, Al-Khayat H, Beshay J, Manner D, White J. Vertebral artery-posteroinferior cerebellar artery aneurysms: clinical and lower cranial nerve outcomes in 52 patients. *Neurosurgery* 2005; 56(1):2–10; discussion 11
- 19 Andoh T, Shirakami S, Nakashima T, et al. Clinical analysis of a series of vertebral aneurysm cases. *Neurosurgery* 1992;31(6): 987–993; discussion 993
- 20 Horowitz M, Kopitnik T, Landreneau F, et al. Posteroinferior cerebellar artery aneurysms: surgical results for 38 patients. *Neurosurgery* 1998;43(5):1026–1032
- 21 Suh SH, Kim DJ, Kim DI, et al. Management of anterior inferior cerebellar artery aneurysms: endovascular treatment and clinical outcome. *AJNR Am J Neuroradiol* 2011;32(1):159–164
- 22 Pandey AS, Koebbe C, Rosenwasser RH, Veznedaroglu E. Endovas-cular coil embolization of ruptured and unruptured posterior circulation aneurysms: review of a 10-year experience. *Neurosurgery* 2007;60(4):626–636; discussion 636–637
- 23 Di Somma A, de Notaris M, Stagno V, et al. Extended endoscopic endonasal approaches for cerebral aneurysms: anatomical, virtual reality and morphometric study. *Biomed Res Int* 2014; 2014:703792
- 24 Lai LT, Morgan MK, Dalgorf D, et al. Cadaveric study of the endoscopic endonasal transtubercular approach to the anterior communicating artery complex. *J Clin Neurosci* 2014;21(5): 827–832
- 25 Kassam AB, Prevedello DM, Carrau RL, et al. Endoscopic endonasal skull base surgery: analysis of complications in the authors' initial 800 patients. *J Neurosurg* 2011;114(6):1544–1568
- 26 Hadad G, Bassagasteguy L, Carrau RL, et al. A novel reconstructive technique after endoscopic expanded endonasal approaches: vascular pedicle nasoseptal flap. *Laryngoscope* 2006;116(10): 1882–1886
- 27 Patel MR, Taylor RJ, Hackman TG, et al. Beyond the nasoseptal flap: outcomes and pearls with secondary flaps in endoscopic endo-nasal skull base reconstruction. *Laryngoscope* 2014;124(4): 846–852
- 28 Heiferman DM, Somasundaram A, Alvarado AJ, Zanation AM, Pittman AL, Germanwala AV. The endonasal approach for treat-ment of cerebral aneurysms: a critical review of the literature. *Clin Neurol Neurosurg* 2015;134:91–97