



UNC-Emory Infant Atlases for Macaque Brain Image Analysis: Postnatal Brain Development through 12 Months

Yundi Shi¹, Francois Budin², Eva Yapuncich¹, Ashley Rumple¹, Jeffrey T. Young^{1,3}, Christa Payne⁴, Xiaodong Zhang⁵, Xiaoping Hu⁶, Jodi Godfrey⁵, Brittany Howell⁷, Mar M. Sanchez^{5,8} and Martin A. Styner^{1,3*}

¹ Department of Psychiatry, University of North Carolina, Chapel Hill, NC, USA, ² Kitware Inc., Carrboro, NC, USA, ³ Department of Computer Science, University of North Carolina, Chapel Hill, NC, USA, ⁴ Division of Autism and Related Developmental Disabilities, Department of Pediatrics, Marcus Autism Center, Children's Healthcare of Atlanta, Emory School of Medicine, Atlanta, GA, USA, ⁵ Yerkes National Primate Research Center, Emory University, Atlanta, GA, USA, ⁶ Department of Bioengineering, University of California, Riverside, Riverside, CA, USA, ⁷ Department of Child Psychology, Institute of Child Development, University of Minnesota, Minneapolis, MN, USA, ⁸ Department of Psychiatry and Behavioral Sciences, Emory University, Atlanta, GA, USA

OPEN ACCESS

Edited by:

John Ashburner, UCL Institute of Neurology, UK

Reviewed by:

Donald G. McLaren, University of Wisconsin-Madison, Canada Susumu Mori, Johns Hopkins University, USA

> *Correspondence: Martin A. Styner styner@unc.edu

Specialty section:

This article was submitted to Brain Imaging Methods, a section of the journal Frontiers in Neuroscience

Received: 02 June 2016 Accepted: 26 December 2016 Published: 10 January 2017

Citation:

Shi Y, Budin F, Yapuncich E, Rumple A, Young JT, Payne C, Zhang X, Hu X, Godfrey J, Howell B, Sanchez MM and Styner MA (2017) UNC-Emory Infant Atlases for Macaque Brain Image Analysis: Postnatal Brain Development through 12 Months. Front. Neurosci. 10:617. doi: 10.3389/fnins.2016.00617 Computational anatomical atlases have shown to be of immense value in neuroimaging as they provide age appropriate reference spaces alongside ancillary anatomical information for automated analysis such as subcortical structural definitions, cortical parcellations or white fiber tract regions. Standard workflows in neuroimaging necessitate such atlases to be appropriately selected for the subject population of interest. This is especially of importance in early postnatal brain development, where rapid changes in brain shape and appearance render neuroimaging workflows sensitive to the appropriate atlas choice. We present here a set of novel computation atlases for structural MRI and Diffusion Tensor Imaging as crucial resource for the analysis of MRI data from non-human primate rhesus monkey (Macaca mulatta) data in early postnatal brain development. Forty socially-housed infant macaques were scanned longitudinally at ages 2 weeks, 3, 6, and 12 months in order to create cross-sectional structural and DTI atlases via unbiased atlas building at each of these ages. Probabilistic spatial prior definitions for the major tissue classes were trained on each atlas with expert manual segmentations. In this article we present the development and use of these atlases with publicly available tools, as well as the atlases themselves, which are publicly disseminated to the scientific community.

Keywords: neuroimaging, non-human primate, macaque, computational atlases, white matter pathways, magnetic resonance imaging, diffusion tensor imaging, automatic segmentation

INTRODUCTION

Non-human primate models are widely used for comparative studies with human neuropathology (Lebherz et al., 2005; Lubach and Coe, 2006; Short et al., 2010; Shi et al., 2013). Advantages include the biological similarity, such as the gestation of a single offspring, a prolonged *in utero* development, and the maturational stage of the neonatal brain at birth. Among non-human primate models, the rhesus macaque (*Macaca mulatta*) has been the most widely studied monkey due to its phylogenetic closeness to humans (Rilling and Insel, 1999; Passingham, 2009) and the

1

potential to examine more complex functions and behavior associated with encephalization (Price and Coe, 2000). The use of monkeys in a socially complex but captive setting like that at the Yerkes National Primate Research Center (YNPRC) focus of this paper also facilitates species-typical experiences while ensuring genetically and environmentally controlled studies (Harlow et al., 1971). Additionally, rhesus macaques show hemispheric asymmetry and sex differences in their brains during adolescence similar to humans (Shi et al., 2013).

While there are detailed neuroanatomical, and neurochemical descriptions of early postnatal maturation in some regions of the monkey brain, such as the amygdala, hippocampus and prefrontal and visual cortices (Goldman-Rakic, 1987; Hoftman and Lewis, 2011; Chareyron et al., 2012), less information exist on global brain maturation, with the exception of early studies of cortical circuitry and synaptogenesis (Rakic et al., 1986; Goldman-Rakic, 1987).

MRI studies have significantly expanded our knowledge of brain development during childhood (Sowell et al., 2002; Shaw et al., 2008; Knickmeyer et al., 2010; Gilmore et al., 2012; Shi et al., 2013). Image-based reference atlases (templates) are crucial to provide information for automatic processing of MRI individual data. These atlases are used for aligning new images for the purpose of normalization into a common coordinate space (Mazziotta et al., 2001). In addition, regions of interest can be outlined in the template images and propagated from these to the observed data (Fonov et al., 2011; Kuklisova-Murgasova et al., 2011) for segmentation or region analysis.

Currently a number of structural and diffusion MRI-based macaque brain atlases are available, mainly from adults (Styner et al., 2007; McLaren et al., 2009; Rohlfing et al., 2012; Calabrese et al., 2015) and elderly (Adluru et al., 2012) rhesus macaque populations. There is though a notable lack of publically available macaque atlases during the early postnatal brain development. This paper fills that void providing with MRI atlases for structural and diffusion MRI analysis at postnatal ages that expand the infant and early juvenile periods (postnatal ages 2 weeks, 3, 6, and 12 months).

MATERIALS AND METHODS

In this section, we describe the methods and data used to construct the early brain development atlases and their associated maps. For that purpose, we employed a number of image analysis software tools, most of them available as open source (see Section Referenced Resources for a full list) for intensity bias correction, image alignment, group-wise registration, deformable image registration, tissue segmentations, reformatting, diffusion image processing, and general-purpose image operations.

Subjects

This study was conducted at the Yerkes National Primate Research Center (YNPRC) Field Station, Emory University (Lawrenceville, GA). A total of 40 infant rhesus monkeys (*M. mulatta*) were used for the generation of the atlases as part of

a larger study where animals were scanned longitudinally during infancy and the early juvenile period (from 2 weeks through 18 months of age) to examine the role of maternal care on brain and biobehavioral development (see Hoftman and Lewis, 2011; McCormack et al., 2015; Howell et al., 2017). Subject age and gender distribution at each age is shown in Table 1. The infants lived with their mothers for the entire duration of the study and families in large social groups consisting of 75-150 adult females, their sub-adult and juvenile offspring and 2-3 males. The groups were housed in outdoor compounds $(\sim 100 \times 100 \text{ ft})$ with adjacent climate-controlled indoor housing area. Standard high fiber, low fat monkey chow (Purina Mills Int., Lab Diets, St. Louis, MO) and seasonal fruits and vegetables were provided twice daily, in parallel to enrichment items. Water was available ad libitum. All studies were performed in accordance with the Animal Welfare Act and the U.S. Department of Health and Human Services "Guide for the Care and Use of Laboratory Animals," and approved by the Emory University Institutional Animal Care and Use Committee (IACUC).

In this work, we present atlases that represent typically developing, socially housed rhesus monkeys with a broad range of maternal care experiences and also spanning all social hierarchy strata (high, medium, and low ranking families). Atlases were generated at ages 2 weeks, 3, 6, and 12 months. In our experiments, 18 month old structural datasets were well-represented by the 12 month atlas and thus no additional 18 month structural atlas was generated.

Imaging

T1 weighted (T1w), T2 weighted (T2w), and diffusion weighted images (DWI) were acquired longitudinally at ages 2 weeks, 3, 6, 12, and 18 months (see Figure 1 for an example subject scanset). Thirty-one subjects had a full set of five longitudinal scans; eight subjects had four successful scan sessions, and one subject had three successful scan sessions. Images were acquired on a 3T Siemens Trio scanner (Malvern, PA) at the Yerkes National Primate Research Center's (YNPRC) Imaging Center using an eight-channel array, transmit and receive knee volume coil. The subjects were scanned supine under isoflurane anesthesia (0.8-1% isoflurane, inhalation). A custom-made head holder with ear bars and a mouth piece was used to secure and prevent movement of the head in order to avoid motion artifacts. A vitamin E capsule was placed to the right temple to identify the right brain hemisphere. Animals were intubated, administered dextrose/NaCl (I.V.) for hydration, placed over an MRI-compatible heating pad to maintain temperature and physiological measures monitored during the scans. After

TABLE 1 | Subject table.

	2 weeks	3 months	6 months	12 months	18 months
Age (days)	15 ± 4	84 ± 4	171 ± 6	368 ± 7	535 ± 6
Number of scans	34	36	37	40	35
Sex (m/f)	16/18	19/17	20/17	21/19	18/17

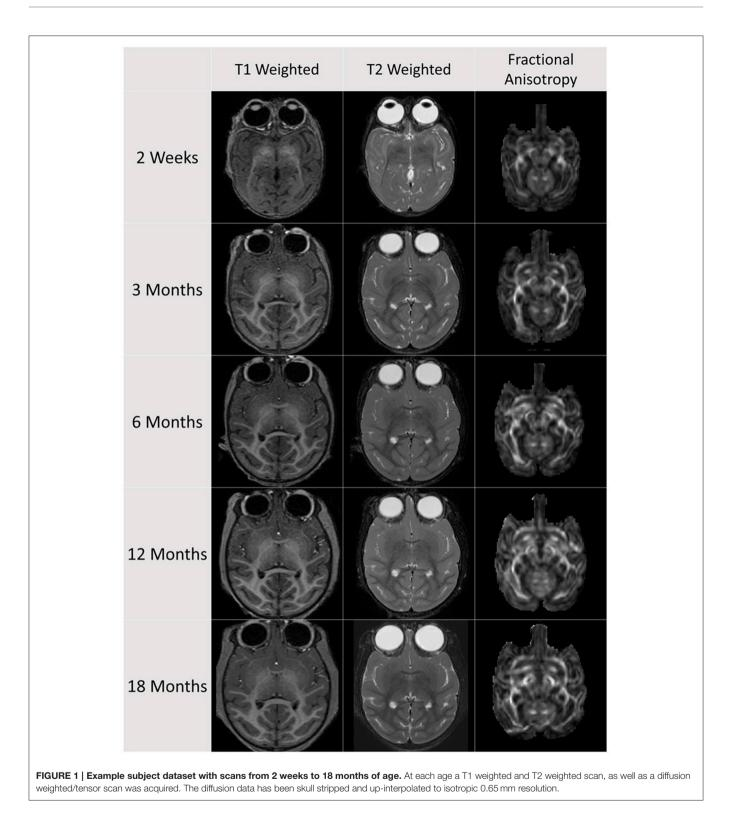

each subject was scanned and had completely recovered from anesthesia, it was returned to its mother, and mother-infant dyad returned to their social group.

T1w data were acquired with a magnetization prepared rapid gradient echo (MPRAGE) sequence with the following

parameters: TI/TR/TE = 950/3000/3.3 ms; four averages; flip angle 8, voxel size: 0.6 mm^3 isotropic resolution, FOV 115.2 × 115.2 mm, matrix 192 × 192). T2w images were collected in the same direction as the T1 (TR/TE = 7900/125 ms, voxel size = $0.5 \times 0.5 \times 1.0 \text{ mm}^3$, 10 averages, FOV 96 × 96 mm,

matrix 192 × 192) to help with an atomical identification of white matter (WM), gray matter (GM) and cerebro spinal fluid (CSF) borders, and delineation of ROIs (Knick meyer et al., 2010). DWI data were collected with a single-shot dual spin-echo EPI sequence with GRAPPA (R = 3), voxel size: 1.3 × 1.3 × 1.3 mm³ with zero gap, 60 directions, TR/TE = 5000/86 ms, 40 slices, FOV: 83 × 83 mm, matrix 64 × 64, b:0, 1000 s/mm², and 12 averages, acquisition time: 75 min.

Structural MRI Atlas Building

Pre-processing

Before the atlas generation process, we pre-processed all datasets in the following way, using the AutoSeg version 3.3.2, segmentation package (Wang et al., 2014): First, all MRI datasets were converted from DICOM into the volumetric NRRD format (Fedorov et al., 2012), followed by intensity inhomogeneity correction using the N4 (Tustison et al., 2010) tool and rigid body registration to a prior external atlas space, the UNC-Wisconsin juvenile macaque atlas, created from 18 cases of rhesus macaques aged 16-34 months (Styner et al., 2007)¹, via AutoSeg (v3.3.2). Rigid registration to the prior atlas is computed for the T1w images, whereas each T2w image is registered to is corresponding atlas-aligned T1w image. Due to this initial registration, the resulting atlases are approximately rigidly aligned with the UNC-Wisconsin juvenile macaque atlas space. Both individual T1w and T2w were subsequently resampled to the juvenile atlas resolution at isotropic 0.273 mm. For the generation of the initial brain mask (for the purpose of skull stripping), we employed the UNC-Wisconsin juvenile macaque atlas via ABC (Prastawa et al., 2005). All these initial, automatically generated brain masks were manually corrected by human expert raters via InsightSNAP (Yushkevich et al., 2006).

Cross-Sectional Atlas Building

Cross-sectional structural population average atlas images were generated at ages 2 weeks, 3, 6, and 12 months (see **Figures 2, 3**), independently, employing the following steps starting with the pre-processed, brain masked images (see **Figure 4** for a schematic of the atlas building workflow and **Figure 5** for the resulting structural atlases):

- 1. A subject *S_t* was randomly chosen as a template for intensity normalization (step 2) and initial affine alignment (step 3).
- 2. All T1w and T2w images were intensity normalized via histogram-quantile based intensity calibration to the T1w and T2w images of S_t .
- 3. Initial affine alignment of all T1w images to S_t 's T1w image was performed next via the general registration module in 3D Slicer (Fedorov et al., 2012). All aligned T1w images were averaged to generate the structural affine atlas A_{affine} . A final affine alignment was then computed for all T1w images to A_{affine} . The resulting affine transforms were applied to the corresponding T2w images.
- 4. An initial unbiased T1w atlas image was constructed from the affinely aligned T1w images (Joshi et al., 2004) using unbiased diffeomorphic fluid-model based deformable registration with

AtlasWerks yielding deformation fields that warp individual T1w images into the atlas space A_{def} . These deformation fields were then applied to the T2w images and an unbiased T2w atlas image in the same atlas space A_{def} was computed.

- 5. Building upon this initial deformable atlas images, we constructed a more refined final atlas A_{final} by registering all individual images to A_{def} using a multi-channel (equally weighted), symmetric deformable registration via ANTS (Avants et al., 2011; metric: cross-correlation at kernel radius of 1 mm), followed by averaging the registered images. A final deformable alignment for all images was performed by applying the same ANTS based registration to A_{final} .
- 6. The final deformation fields that warp subjects to the atlas space A_{final} were applied to non-skull-stripped data to compute non-skull-stripped atlas images.

All registration steps in this atlas building were assessed for appropriate mapping of the individual MR images into the atlas space via MriWatcher (See Supplemental Figure 1).

Tissue Segmentation Priors on the Atlas

We computed prior probability maps for a standard tissue segmentation of white matter (WM), gray matter (GM), and CSF. These prior maps can be used with most tissue segmentation tools as part of AutoSeg (Wang et al., 2014), ANTS (Avants et al., 2011), and FSL (Jenkinson et al., 2012). The prior maps were determined in two phases, first iteratively for the 12 month old data, which were then propagated to the younger ages. These prior probability maps were based on manually corrected tissue segmentations from four subjects only and not the whole atlas population. Consequently, while the atlas grayscale images are of unbiased nature, the prior probability maps are biased to the (random) selection of these four subjects.

12 month atlas and tissue class priors

- 1. We first propagated manually corrected tissue type label segmentation from an existing adolescent-age structural atlas (Knickmeyer et al., 2010) to the 12 month cross-sectional atlas space via symmetric deformable registration via ANTS (Avants et al., 2011). This was performed using the T1w images only. The propagated tissue segmentation was then manually corrected by experienced raters. In addition, new tissue types for thalamus, globus pallidus (GP), and large vessels were manually outlined in atlas space to improve the segmentation results, as vessels appears of similar intensity to WM on the T1w scans. We then performed dilation of one voxel followed by a Gaussian smoothing (sigma.1, iteration 5) separately for each tissue class. Finally, all the segmentation probability maps were normalized and a background-rejection class prior was computed. We will refer to this atlas and priors as atlas A_{12-1} .
- 2. Automatic segmentation was performed via ABC, a deformable registration based atlas moderated Expectation Maximization (EM) classification approach provided within AutoSeg (version 3.3.2), with atlas A_{12-1} on all the subjects. We then manually corrected all segmentation tissue labels on four randomly chosen subjects.

¹https://www.nitrc.org/projects/primate_atlas

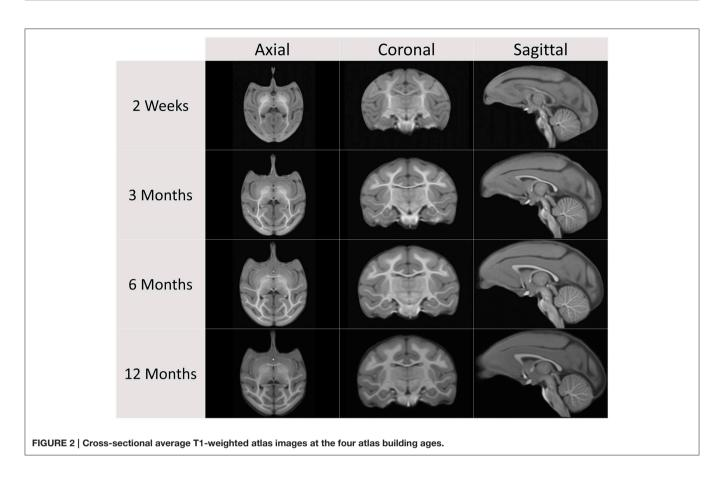

- 3. The A_{12-1} tissue probability maps were then updated with the four manually segmented cases by mapping the segmentations back into atlas space, where they were averaged, Gaussian smoothed (sigma.1), and re-normalized to generate priors we will refer to as A_{12-2} .
- 4. The A_{12-2} tissue probability maps were iteratively optimized. In each optimization loop, we first computed the automatic tissue segmentation via ABC (as in step 2) of the four cases, then determined difference/error maps of the automatic segmentation vs. the manual segmentation, ranging from -1 to 1 for each tissue type. Next, this error map was propagated back to the atlas space and the probability map for each tissue class were corrected by subtracting the corresponding average error map multiplied by 0.25. The corrected probability maps were then renormalized. This procedure was iteratively performed until convergence of the error maps, yielding the final tissue class probability maps A_{12} .

3 and 6 month atlas and tissue class priors

We selected the same four subjects as for generation of A_{12} and applied automatic tissue segmentation via ABC to the scans at 3 and 6 months of age with A_{12} as the prior atlas. Tissue segmentation was performed The segmentation results of these four subjects were then manually corrected and the same optimization steps (3) and (4) as for A_{12} were applied to yield age specific priors atlases A_3 and A_6 .

2 week atlas and tissue class priors

Similar to above, we selected the same four subjects and applied automatic tissue segmentation to the scans at 2 weeks of age with A_3 as the prior atlas. The segmentation results of these four subjects were then manually corrected and the same optimization steps (3) and (4) as for A_{12} were applied to yield age specific priors atlases A_{2w} .

Subcortical region definition

Subcortical region label maps were propagated from the existing UNC-Wisconsin adolescent atlas (Styner et al., 2007) to the 12 month atlas image by deformable registration via ANTS (Avants et al., 2011). The subcortical label maps were then manually edited and propagated to 6, 3 month and 2 week atlas via deformable co-registration.

Parcellations

Lobar regional parcellation maps were propagated in the same fashion as the subcortical regions from the existing UNC-Wisconsin adolescent atlas first to the 12 month atlas and then to other ages.

Histological regions

We also co-registered the high resolution post-mortem atlas with regional definitions according to the Paxinos histological atlas (Calabrese et al., 2015) using a multi-modality (equally weighted), symmetric deformable registration via ANTS (Avants

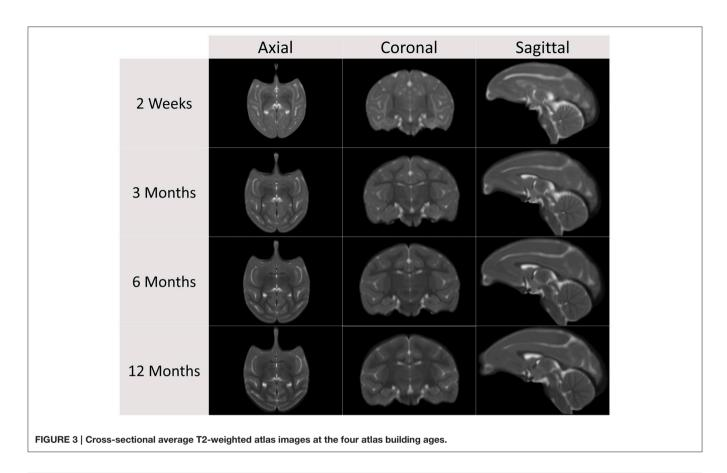

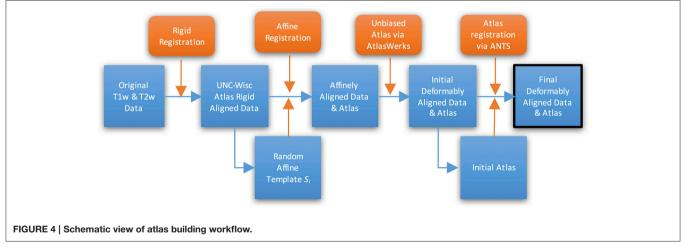

et al., 2011). Those regional definitions were propagated to the 12 month atlas.

DWI and DTI Quality Control DWI Quality Control – DTIPrep

Diffusion-weighted images were up-interpolated to an isotropic 0.65 mm resolution using windowed sinc interpolation. Removal of artifact rich diffusion weighted images, as well as correction of motion and eddy current artifacts were performed with the in-house tool DTIPrep (Oguz et al., 2014; Liu et al.,

2015) via affine registration of diffusion-weighted images to the baseline B0 image. Diffusion tensors were computed using weighted least squares fitting (Goodlett et al., 2007). The tensor Eigenvalues were calculated to obtain diffusion property maps, including fractional anisotropy (FA), mean diffusivity (MD), axial diffusivity (AD), and radial diffusivity (RD). Skull stripping was performed after propagation of the manual structural mask via deformable registration of the structural T2 weighted image to the corresponding B0 images.

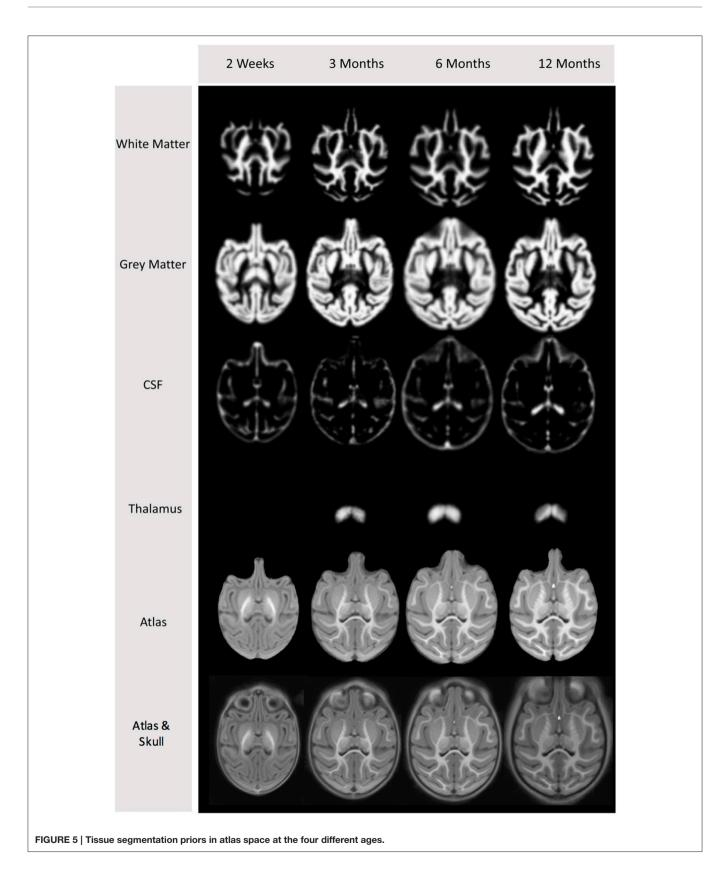

DTI Atlas Building

The diffusion atlas generated by the atlas building described below is defined approximately in the general space as the structural atlases, the juvenile UNC-Wisconsin atlas space. It is noteworthy though that the diffusion atlases and the structural atlases are not voxel-wise corresponding.

Cross-Sectional DTI Atlas

A preliminary FA atlas was created first at 12 months. The same basic algorithm used for the structural atlas computation was used after applying histogram normalization to all FA maps yielding diffeomorphic field maps that warp each individual subject to the atlas.

This FA map was then used as the affine template for creating cross-sectional atlases at 2 weeks, 3, 6, 12, and 18 months of age. In-house tool DTIAtlasBuilder was used for atlas creation in this step. In detail, at each age, all the FA maps were first affine registered to a prior FA template. For 12 months, that template was a randomly selected case, rigidly realigned to the juvenile UNC-Wisconsin T2w atlas. All other ages employed the 12 month DTI atlas as a prior template for the affine registration. Then similar to the structural atlas building process, an unbiased diffeomorphic atlas was created using AtlasWerks. Subsequently, all the FA images were registered to this diffeomorphic atlas with ANTS. The final ANTS atlas was generated by averaging the deformed individuals. The result field maps were then applied to each corresponding tensor image and a finite-strain algorithm was adopted to reorient the tensors (Alexander et al., 2001). The final DTI atlas was computed as the average over all the warped tensor images (Goodlett et al., 2009). The DTI atlases at all ages are visualized in Figure 6.

Longitudinal DTI Atlas

A longitudinal DTI atlas was also created with all the subjects at all ages (from 2 weeks through 18 months). First, a subjectspecific DTI atlas was created with images at all the time points for each subject, respectively via DTIAtlasBuilder. The initial affine template was chosen the same for all subject, specifically the same template image as for the cross-sectional 12 month atlas building, which had been rigidly aligned to the juvenile UNC-Wisconsin atlas space. The resulting subjectspecific DTI atlases were then used as input for DTIAtlasBuilder to generate a longitudinal DTI atlas and displacement fields that map the subject-specific atlas to the final longitudinal space. Displacement fields from the two steps were concatenated to generate the final displacement field maps that warp the individual DTI maps to the final longitudinal atlas apace. The final displacement field maps were then applied to the original individual DTI to avoid repeated interpolation from both steps. The deformed DTI were then averaged to generate the final DTI atlas to avoid interpolation from both steps.

Fiber Tracking

We performed fiber tracking of major rhesus monkey tracts in the DTI atlas space with 3D Slicer (Verde et al., 2014). Whole brain tractography (see **Figure 9**) was performed to visually confirm the presence of all major fiber tracts in the atlas DTI images. ROI seeding voxels were manually determined and standard streamline tractography was used to obtain the major fiber tracts, including the uncinate fasciculus, cingulum bundle, inferior longitudinal fasciculus, middle longitudinal fasciculus, different subdivisions of the internal capsule and genu and splenium of the corpus callosum. Tracts were identified using anatomical landmarks for the rhesus monkey brain as previously defined (Schmahmann et al., 2007; Schmahmann and Pandya, 2009).

APPLICATIONS

Structural Analysis

The structural atlases developed here (**Figure 5**) with their tissue type priors can be used to generate automatic tissue segmentation with any major software platform, though these have been specifically trained for use with AutoSeg.

Figures 7, 8 show an example subject at 3 and 12 months of age segmented via AutoSeg using the structural atlas at corresponding ages. Tissue segmentation, lobar parcellation, and subcortical segmentation results can thus be automatically generated for volumetric analysis in developmental macaque studies.

DTI Analysis

The generated longitudinal DTI atlases can be used as a reference space for analysis of developmental macaque data, as well as the provided fiber tracts in atlas space can be used for fiber based analysis, such as in Shi et al. (2013) and Verde et al. (2014). In our own studies, we employ these atlases both as reference spaces as well as fiber definitions.

CONCLUSION

In this manuscript, we present a novel resource for the analysis of macaque MRI datasets in early postnatal brain development. Both structural and diffusion based atlases were generated from at ages 2 weeks to 12 months (and additionally at age 18 months for the DTI atlases). These atlas images alongside the supporting information of tissue class priors and fiber tracts are being disseminated publically as a general resource for the field.

For the use of our atlases in diffusion analyses, we recommend the use of the age-appropriate cross-sectional atlas for crosssectional studies and the longitudinal atlas for longitudinal studies in this early postnatal phase.

All generated atlases described in this paper are available at the following Neuro Imaging Toolkit and Resource Clearinghouse (NITRC) webpage: https://www.nitrc.org/projects/macaque_atlas/ (Note: Atlases will be publically released upon publication of this manuscript).

REFERENCED RESOURCES

3D Slicer: http://www.slicer.org **DTIPrep**: http://www.nitrc.org/projects/dtiprep/

	Axial Diffusivity	Mean Diffusivity	Radial Diffusivity	Fractional Anisotropy	Color by Orientation
2 Weeks				A	
3 Months				S.	
6 Months				S.	
12 Months				De la	
18 Months				SC	

FIGURE 6 | Cross-sectional average DTI atlas images at the five atlas building ages on the same axial slice for AD, MD, RD, FA, and orientation-colored FA.

AutoSeg: http://www.nitrc.org/projects/autoseg/ itk-SNAP: http://www.itksnap.org/pmwiki/pmwiki.php DTIAtlasBuilder: http://www.nitrc.org/projects/dtiatlasbuilder/ MriWatcher: http://www.nitrc.org/projects/mriwatcher/ AtlasWerks: http://www.sci.utah.edu/software/13/370-atlaswerks. html

DTI-Reg: http://www.nitrc.org/projects/dtireg/

BRAINS: http://www.nitrc.org/projects/brains/ ANTS: http://www.picsl.upenn.edu/ANTS/ FiberViewerLight: http://www.nitrc.org/projects/fvlight/ DTIAtlasFiberAnalyzer: http://www.nitrc.org/projects/dti_ tract_stat

FADTTS: http://www.nitrc.org/projects/fadtts/ Matlab: http://www.mathworks.com/products/matlab/

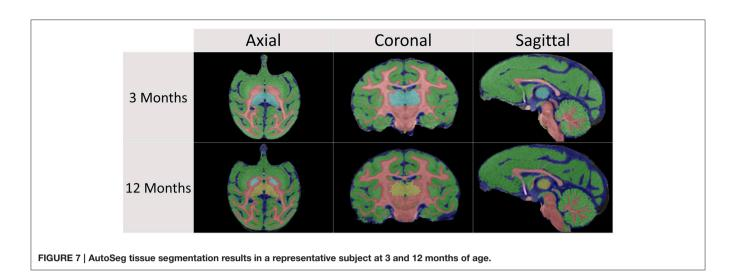

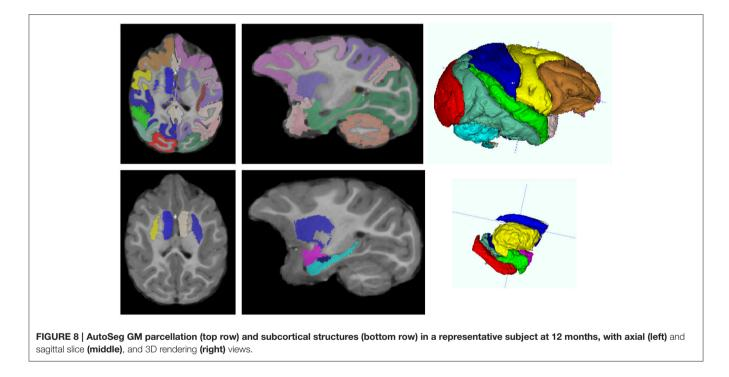

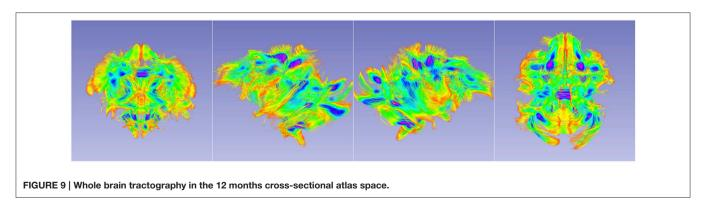

AUTHOR CONTRIBUTIONS

Study Design: MMS. Methods: MAS, YS. Project oversight: MAS, MMS. MR protocol design and acquisition: XZ, XH. Animal handling: CP, JG, BH. Initial data processing, quality control: YS, BH. Manual edits of brain masks and tissue segmentations: EY, AR, CP, JG. Atlas generation: YS, FB. Writing: YS, JY, MAS, MMS. Figure generation: YS, JY, MAS.

ACKNOWLEDGMENTS

We would like to thank Anne Glenn, Christine Marsteller, Dora Guzman, Caroline Fu, and the staff at the YNRC Field Station and Imaging Center. This research was supported by

REFERENCES

- Adluru, N., Zhang, H., Fox, A. S., Shelton, S. E., Ennis, C. M., Bartosic, A. M., et al. (2012). A diffusion tensor brain template for Rhesus Macaques. *NeuroImage* 59, 306–318. doi: 10.1016/j.neuroimage.2011.07.029
- Alexander, D. C., Pierpaoli, C., Basser, P. J., and Gee, J. C. (2001). Spatial transformations of diffusion tensor magnetic resonance images. *IEEE Trans. Med. Imaging* 20, 1131–1139. doi: 10.1109/42.963816
- Avants, B. B., Tustison, N. J., Song, G., Cook, P. A., Klein, A., and Gee, J. C. (2011). A reproducible evaluation of ANTs similarity metric performance in brain image registration. *NeuroImage* 54, 2033–2044. doi: 10.1016/j.neuroimage.2010.09.025
- Calabrese, E., Badea, A., Coe, C. L., Lubach, G. R., Shi, Y., Styner, M., et al. (2015). A diffusion tensor MRI atlas of the postmortem rhesus macaque brain. *NeuroImage* 117, 408–416. doi: 10.1016/j.neuroimage.2015.05.072
- Chareyron, L. J., Lavenex, P. B., and Lavenex, P. (2012). Postnatal development of the amygdala: a stereological study in rats. J. Comp. Neurol. 520, 3745–3763. doi: 10.1002/cne.23132
- Fedorov, A., Beichel, R., Kalpathy-Cramer, J., Finet, J., Fillion-Robin, J. C., Pujol, S., et al. (2012). 3D Slicer as an image computing platform for the Quantitative Imaging Network. *Magn. Reson. Imaging* 30, 1323–1341. doi: 10.1016/j.mri.2012.05.001
- Fonov, V., Evans, A. C., Botteron, K., Almli, C. R., McKinstry, R. C., Collins, D. L., et al. (2011). Unbiased average age-appropriate atlases for pediatric studies. *NeuroImage* 54, 313–327. doi: 10.1016/j.neuroimage.2010.07.033
- Gilmore, J. H., Shi, F., Woolson, S. L., Knickmeyer, R. C., Short, S. J., Lin, W., et al. (2012). Longitudinal development of cortical and subcortical gray matter from birth to 2 years. *Cereb. Cortex* 22, 2478–2485. doi: 10.1093/cercor/bhr327
- Goldman-Rakic, P. S. (1987). Development of cortical circuitry and cognitive function. *Child Dev.* 58, 601–622. doi: 10.2307/1130201
- Goodlett, C. B., Fletcher, P. T., Gilmore, J. H., and Gerig, G. (2009). Group analysis of DTI fiber tract statistics with application to neurodevelopment. *NeuroImage* 45, S133–S142. doi: 10.1016/j.neuroimage.2008.10.060
- Goodlett, C. B., Fletcher, P. T., Lin, W., and Gerig, G. (2007). Quantification of measurement error in DTI: theoretical predictions and validation. *Med. Image Comput. Comput. Assist. Interv.* 10, 10–17. doi: 10.1007/978-3-540-75757-3_2
- Harlow, H. F., Harlow, M. K., and Suomi, S. J. (1971). From thought to therapy: lessons from a primate laboratory. *Am. Sci.* 59, 538–549.
- Hoftman, G. D., and Lewis, D. A. (2011). Postnatal developmental trajectories of neural circuits in the primate prefrontal cortex: identifying sensitive periods for vulnerability to schizophrenia. *Schizophr. Bull.* 37, 493–503. doi: 10.1093/schbul/sbr029
- Howell, B. R., McMurray, M. S., Guzman, D. B., Nair, G., Shi, Y., McCormack, K. M., et al. (2017). Maternal buffering beyond glucocorticoids: impact of early life stress on corticolimbic circuits that control infant responses to novelty. *Soc. Neurosci.* 12, 50–64. doi: 10.1080/17470919.2016.1200481
- Jenkinson, M., Beckmann, C. F., Behrens, T. E., Woolrich, M. W., and Smith, S. M. (2012). FSL. NeuroImage 62, 782–790. doi: 10.1016/j.neuroimage.2011.09.015

the following funding sources MH086633, P50 MH064065, MH070890, HD053000, Roadmap Grant U54 EB005149-01, P50 MH078105 and MH078105-S1, HD055255. NIH grants: UNC Intellectual and Developmental Disabilities Research Center P30 HD03110, MH091645, and Office of Research Infrastructure Programs/OD grant OD11132 (YNPRC Base grant). The YNPRC is fully accredited by the Association for the Assessment and Accreditation of Laboratory Care, International.

SUPPLEMENTARY MATERIAL

The Supplementary Material for this article can be found online at: http://journal.frontiersin.org/article/10.3389/fnins. 2016.00617/full#supplementary-material

- Joshi, S., Davis, B., Jomier, M., and Gerig, G. (2004). Unbiased diffeomorphic atlas construction for computational anatomy. *NeuroImage* 23, S151–S160. doi: 10.1016/j.neuroimage.2004.07.068
- Knickmeyer, R. C., Styner, M., Short, S. J., Lubach, G. R., Kang, C., Hamer, R., et al. (2010). Maturational trajectories of cortical brain development through the pubertal transition: unique species and sex differences in the monkey revealed through structural magnetic resonance imaging. *Cereb. Cortex* 20, 1053–1063. doi: 10.1093/cercor/bhp166
- Kuklisova-Murgasova, M., Aljabar, P., Srinivasan, L., Counsell, S. J., Doria, V., Serag, A., et al. (2011). A dynamic 4D probabilistic atlas of the developing brain. *NeuroImage* 54, 2750–2763. doi: 10.1016/j.neuroimage.2010.10.019
- Lebherz, C., Maguire, A. M., Auricchio, A., Tang, W., Aleman, T. S., Wei, Z., et al. (2005). Nonhuman primate models for diabetic ocular neovascularization using AAV2-mediated overexpression of vascular endothelial growth factor. *Diabetes* 54, 1141–1149. doi: 10.2337/diabetes.54.4.1141
- Liu, B., Zhu, T., and Zhong, J. (2015). Comparison of quality control software tools for diffusion tensor imaging. *Magn. Reson. Imaging* 33, 276–285. doi: 10.1016/j.mri.2014.10.011
- Lubach, G. R., and Coe, C. L. (2006). Preconception maternal iron status is a risk factor for iron deficiency in infant rhesus monkeys (*Macaca mulatta*). J. Nutr. 136, 2345–2349.
- Mazziotta, J., Toga, A. W., Evans, A., Fox, P., Lancaster, J., Zilles, K., et al. (2001), A probabilistic atlas and reference system for the human brain: International Consortium for Brain Mapping (ICBM). *Philos. Trans. R Soc. Lond. B Biol Sci.* 356, 1293–1322. doi: 10.1098/rstb.2001.0915
- McCormack, K., Howell, B. R., Guzman, D., Villongco, C., Pears, K., Kim, H., et al. (2015). The development of an instrument to measure global dimensions of maternal care in rhesus macaques (*Macaca mulatta*). *Am. J. Primatol.* 77, 20–33. doi: 10.1002/ajp.22307
- McLaren, D. G., Kosmatka, K. J., Oakes, T. R., Kroenke, C. D., Kohama, S. G., Matochik, J. A., et al. (2009). A population-average MRIbased atlas collection of the rhesus macaque. *NeuroImage* 45, 52–59. doi: 10.1016/j.neuroimage.2008.10.058
- Oguz, I., Farzinfar, M., Matsui, J., Budin, F., Liu, Z., Gerig, G., et al. (2014). DTIPrep: quality control of diffusion-weighted images. *Front. Neuroinform.* 8:4. doi: 10.3389/fninf.2014.00004
- Passingham, R. (2009). How good is the macaque monkey model of the human brain? *Curr. Opin. Neurobiol.* 19, 6–11. doi: 10.1016/j.conb.2009.01.002
- Prastawa, M., Gilmore, J. H., Lin, W., and Gerig, G. (2005). Automatic segmentation of MR images of the developing newborn brain. *Med. Image Anal.* 9, 457–466. doi: 10.1016/j.media.2005.05.007
- Price, K. C., and Coe, C. L. (2000). Maternal constraint on fetal growth patterns in the rhesus monkey (*Macaca mulatta*): the intergenerational link between mothers and daughters. *Hum. Reprod.* 15, 452–457. doi: 10.1093/humrep/15.2.452
- Rakic, P., Bourgeois, J. P., Eckenhoff, M. F., Zecevic, N., and Goldman-Rakic, P. S. (1986). Concurrent overproduction of synapses in diverse regions of the primate cerebral cortex. *Science* 232, 232–235. doi: 10.1126/science.3952506

- Rilling, J. K., and Insel, T. R. (1999). The primate neocortex in comparative perspective using magnetic resonance imaging. J. Hum. Evol. 37, 191–223. doi: 10.1006/jhev.1999.0313
- Rohlfing, T., Kroenke, C. D., Sullivan, E. V., Dubach, M. F., Bowden, D. M., Grant, K. A., et al. (2012). The INIA19 template and neuromaps atlas for primate brain image parcellation and spatial normalization. *Front. Neuroinform.* 6:27. doi: 10.3389/fninf.2012.00027
- Schmahmann, J. D., and Pandya, D. (2009). *Fiber Pathways of the Brain*. Oxford: OUP.
- Schmahmann, J. D., Pandya, D. N., Wang, R., Dai, G., D'Arceuil, H. E., de Crespigny, A. J., et al. (2007). Association fibre pathways of the brain: parallel observations from diffusion spectrum imaging and autoradiography. *Brain* 130, 630–653. doi: 10.1093/brain/awl359
- Shaw, P., Kabani, N. J., Lerch, J. P., Eckstrand, K., Lenroot, R., Gogtay, N., et al. (2008). Neurodevelopmental trajectories of the human cerebral cortex. *J. Neurosci.* 28, 3586–3594. doi: 10.1523/JNEUROSCI.5309-07.2008
- Shi, Y., Short, S. J., Knickmeyer, R. C., Wang, J., Coe, C. L., Niethammer, M., et al. (2013). Diffusion tensor imaging-based characterization of brain neurodevelopment in primates. *Cereb. Cortex* 23, 36–48. doi: 10.1093/cercor/ bhr372
- Short, S. J., Lubach, G. R., Karasin, A. I., Olsen, C. W., Styner, M., Knickmeyer, R. C., et al. (2010). Maternal influenza infection during pregnancy impacts postnatal brain development in the rhesus monkey. *Biol. Psychiatry* 67, 965–973. doi: 10.1016/j.biopsych.2009.11.026
- Styner, M., Knickmeyer, R., Joshi, S., Coe, C., Short, S. J., and Gilmore, J. (2007). "Automatic brain segmentation in rhesus monkeys," in SPIE Medical Imaging 2007: Image Processing (San Diego, CA), 65122L-8. doi: 10.1117/12.710027
- Sowell, E. R., Trauner, D. A., Gamst, A., and Jernigan, T. L. (2002). Development of cortical and subcortical brain structures in childhood and

adolescence: a structural MRI study. Dev. Med. Child Neurol. 44, 4–16. doi: 10.1017/S0012162201001591

- Tustison, N. J., Avants, B. B., Cook, P. A., Zheng, Y., Egan, A., Yushkevich, P. A., et al. (2010). N4ITK: improved N3 bias correction. *IEEE Trans. Med. Imaging* 29, 1310–1320. doi: 10.1109/TMI.2010.20 46908
- Verde, A. R., Budin, F., Berger, J. B., Gupta, A., Farzinfar, M., Kaiser, A., et al. (2014). UNC-Utah NA-MIC framework for DTI fiber tract analysis. *Front. Neuroinform.* 7:51. doi: 10.3389/fninf.2013.00051
- Wang, J., Vachet, C., Rumple, A., Gouttard, S., Ouziel, C., Perrot, E., et al. (2014). Multi-atlas segmentation of subcortical brain structures via the AutoSeg software pipeline. *Front. Neuroinform.* 8:7. doi: 10.3389/fninf.2014. 00007
- Yushkevich, P. A., Piven, J., Hazlett, H. C., Smith, R. G., Ho, S., Gee, J. C., et al. (2006). User-guided 3D active contour segmentation of anatomical structures: significantly improved efficiency and reliability. *NeuroImage* 31, 1116–1128. doi: 10.1016/j.neuroimage.2006.01.015

Conflict of Interest Statement: The authors declare that the research was conducted in the absence of any commercial or financial relationships that could be construed as a potential conflict of interest.

Copyright © 2017 Shi, Budin, Yapuncich, Rumple, Young, Payne, Zhang, Hu, Godfrey, Howell, Sanchez and Styner. This is an open-access article distributed under the terms of the Creative Commons Attribution License (CC BY). The use, distribution or reproduction in other forums is permitted, provided the original author(s) or licensor are credited and that the original publication in this journal is cited, in accordance with accepted academic practice. No use, distribution or reproduction is permitted which does not comply with these terms.