

6-21-2013

Efficiency of Piezotome-Corticision Assisted Orthodontics in Alleviating Mandibular Anterior Crowding - A Randomized Controlled Clinical trial

Rana Mehr

University of Connecticut School of Medicine and Dentistry, ranamehr83@gmail.com

Recommended Citation

Mehr, Rana, "Efficiency of Piezotome-Corticision Assisted Orthodontics in Alleviating Mandibular Anterior Crowding - A Randomized Controlled Clinical trial" (2013). *Master's Theses*. 506.
https://opencommons.uconn.edu/gs_theses/506

This work is brought to you for free and open access by the University of Connecticut Graduate School at OpenCommons@UConn. It has been accepted for inclusion in Master's Theses by an authorized administrator of OpenCommons@UConn. For more information, please contact opencommons@uconn.edu.

Efficiency of Piezotome-Corticision Assisted Orthodontics
in Alleviating Mandibular Anterior Crowding - A
Randomized Controlled Clinical trial

Rana Mehr

DDS, University of California Los Angeles, 2010

A Thesis

Submitted in Partial Fulfillment of the

Requirements for the Degree of

Master of Science

at the

University of Connecticut

2013

APPROVAL PAGE

Master of Dental Sciences Thesis

Efficiency of Piezotome-Corticision Assisted Orthodontics in
Alleviating Mandibular Anterior Crowding - A Randomized
Controlled Clinical trial

Presented by

Rana Mehr, B.S., D.D.S.

Major Advisor:

Flavio A. Uribe, D.D.S, M.D.S.

Associate Advisor:

Ravindra Nanda, B.D.S., M.D.S., Ph.D.

Associate Advisor:

Khalid Almas, B.D.S., M.Sc.

University of Connecticut

2013

TABLE OF CONTENTS

TITLE PAGE	i
APPROVAL PAGE	ii
TABLE OF CONTENTS	iii, iv
CHAPTER I - INTRODUCTION	1
BACKGROUND	1
Factors Affecting Orthodontic Tooth Movement	1
History of Corticotomy	2
Rapid Acceleatory Phenomenon	4
Effect of Corticotomy on Tooth Movement	5
Minimally-invasive Corticotomies	8
Tooth Movement Model	10
Questionnaire	11
RATIONALE	12
HYPOTHESIS	13
SPECIFIC AIMS	14
MATERIALS AND METHOD	14
Sample size calculation	14
Screening process	15
Randomization	16
Treatment sequence	17

Piezotome-corticision procedure	18
Questionnaire	19
Methods of data collection	20
CHAPTER II- MANUSCRIPT	21
ABSTRACT	22
INTRODUCTION	23
MATERIALS AND METHODS	29
STATISTICAL ANALYSIS	33
RESULTS	33
DISCUSSION	34
CONCLUSIONS	38
CHAPTER III- DISCUSSION	39
CHAPTER IV - CONCLUSIONS	42
SIGNIFICANCE OF RESULTS	43
FUTURE DIRECTIONS	43
REFERENCES	44
FIGURES	54
TABLES	56
APPENDICES	58

CHAPTER I – INTRODUCTION

BACKGROUND

Factors Affecting Orthodontic Tooth Movement

According to the American Association of Orthodontists (AAO), the length of comprehensive orthodontic treatment ranges between 18–30 months, depending on treatment options and individual characteristics [1]. In addition, orthodontic treatment time ranges between 21-27 and 25-35 months for nonextraction and extraction therapies, respectively [2]. An increased risk of problems due to caries, periodontal disease and root resorption are associated with prolonged treatment time. Reducing orthodontic treatment time is one of the primary goals for orthodontists as it leads to increased patient satisfaction. Since orthodontic tooth movement (OTM) is caused by a gradual remodeling (apposition and resorption cycle) of supporting alveolar bone, factors affecting this cycle could modulate the rate of tooth movement [3].

Attempts to shorten the treatment time can be divided into different categories. One category is the local or systemic administration of biologic factors [4, 5] such as parathyroid hormone (PTH) [6], thyroxine [7], Vitamin D3 [1,25 (OH)₂D₃] [8], and prostaglandins [9]. The pharmacological approaches that have been shown to increase tooth movement have also resulted in numerous adverse reactions, such as, local pain [10], severe root resorption [11], and drug-induced side effects. For this reason, the trend has turned towards finding a physical or mechanical approach that can accelerate tooth movement without the side effects. These physical approaches include, but are not limited to: electrical currents [12, 13] magnets [14], laser beams [15], mechanical vibration [16], and ultrasound [17]. The treatment designs which have recently received most attention

involve the surgical manipulation of bone using either dental distraction [18], alveolar surgery to undermine interseptal bone [19], corticotomies [20], osteotomies [21] and the most recent approach corticision [22, 23]. All these approaches are focused on controlling the microenvironment of alveolar bone in an attempt to reduce tissue resistance.

History of Corticotomy

The use of corticotomy to correct malocclusion was first described in 1892 by L.C. Brian and G. Cunningham in 1893 [24, 25]. The former proposed making linear corticotomies surrounding the teeth as a means of mobilizing teeth for immediate movement and presented some cases at the American Dental Society of Europe. The latter proposed the idea that immediate correction of irregular teeth is possible at the Dental Conference in Chicago. In 1931, Bichlmayr applied corticotomy-osteotomy for patients older than 16 years to correct maxillary protrusion after extraction of first premolars with palatal osteotomies and removal of alveolar bone distal to the canines using removable orthodontic appliances [26]. In 1959, Heinrich Koe introduced a surgical procedure involving the reflection of full-thickness flaps followed by removal of the interdental alveolar cortical bone, leaving the medullary bone intact with a through-and-through subapical osteotomy [27-29]. He believed that this procedure allowed for blocks of bone to move rather than the individual teeth, minimizing root resorption and retention time. Later in 1978, Generson treated open-bite malocclusion using selective alveolar decortication in conjunction with orthodontics and eliminated the subapical osteotomy [30]. In 1990, Gantes used a surgical technique that involved circumscribing corticotomies buccally and lingually around the six maxillary anterior teeth including buccal and lingual corticotomies over the first premolar extraction socket [31]. In 1991, Suya reported

treating 395 adult Japanese patients by means of a refinement of the abovementioned methods which substituted the subapical horizontal osteotomy by horizontal corticotomy and termed it Corticotomy-Facilitated Orthodontics (CFO) [32]. Suya believed that teeth are handles by which the bands of less dense medullary bone are moved block by block and CFO allows for moving blocks of bone rather than only individual teeth. In 2001, Wilcko and Wilcko [33] patented and trademarked their technique as “Periodontally Accelerated Osteogenic Orthodontics” procedure. Upon raising labial and lingual full-thickness flaps, interdental decortication is performed slightly into the medullary bone using a surgical bur. Flaps are sutured following application of demineralized freeze-dried bone (DFDBA) and bovine bone infused with Clindamycin phosphate solution. Orthodontic tooth movement is initiated during the week prior to the surgery and orthodontic appliances are activated every 2 weeks. The authors attributed the enhanced tooth movement to a regional acceleratory phenomenon (RAP). More specifically, a redirection of this normal physiologic bone response to insult is exploited to mobilize and accelerate tooth movement [33]. In 2009, Lee, Chung, and Kim introduced “speedy surgical orthodontics” in order to treat maxillary protrusion in adults using a perisegmental corticotomy, a C-palatal miniplate, and a C-palatal retractor. It differs from the techniques described above in that it involves moving a corticotomized bone block of 6 maxillary anterior teeth instead blocks of a single tooth [34].

Rapid Acceleratory Phenomenon

It was believed that corticotomy makes tooth movement faster because the bone block moves with the tooth [32]. However, tooth movement after corticotomy should be considered a combination of classical orthodontic tooth movement and the movement of

bone blocks containing a tooth, because the force applied to a tooth is transmitted into the osteotomy gap through the periodontal ligament (PDL). The velocity of orthodontic tooth movement is influenced by bone turnover [7, 35-37], bone density [36, 37], and hyalinization of the PDL [38]. Bone turnover is accelerated after bone fracture, osteotomy, or bone grafting [39-41]. This could be explained by a regional acceleratory phenomenon (RAP), which was first described by Frost in 1983 [39-41]. RAP occurs in bone following a noxious stimulus and accelerates regional hard and soft tissue processes above normal levels [39-41]. This localized process includes perfusion, growth of bone and cartilage, accelerated bone turnover and modeling. RAP begins within a few days of the insult, peaks at 1 to 2 months with its effect prolonged 6 to more than 24 months [41]. RAP starts in alveolar bone with initial burst of osteoclast activity which decreases bone density followed by enhanced osteoblast activity which increases bone density [42]. It has been shown that osteoclast activity is important in tooth movement. Factors that can decrease this activity like bisphosphonates can decrease the rate of tooth movement [43]. On the other hand, factors that can increase this activity and decrease bone density can be expected to result in faster tooth movement. Baloul et al. analyzed bone mineral content (BMC) and bone mineral density (BMD) associated with alveolar decortication combined with tooth movement [44]. In the tooth movement and selective alveolar decortication group, BMC demonstrated a decrease starting at 7 days with statistically significant decrease by 14 days, and was restored to levels greater than baseline at 42 days with no statistically significant changes in BMD. On a molecular level, Baloul et al. showed that selective alveolar decortication increases osteoclastogenesis as evidenced by the increased expression of RNA markers of osteoclasts and their key regulators such as RANKL, M-

CSF (macrophage colony stimulating factor), osteoprotegerin, CTR (calcitonin receptor), TRACP-5b (tartrate-resistant acid phosphatase 5b) and cathepsin K. Some of these values reached their maximum level during the first week and declined to the original level after two weeks. In another study by Teixeira et al. [45], 92 cytokines were studied during orthodontic tooth movement and 37 of them were increased significantly during OTM. They also showed that adding small perforations in the cortical bone increases most of those cytokines to a higher level. Considering all the cellular processes present, a major benefit of surgically assisted orthodontics is that the main effects of RAP seem to be restricted to the site of stimuli with areas of close proximity being unaffected [46-48].

Effect of Corticotomy on Tooth Movement

Orthodontic forces in conjunction with corticotomy procedures produce faster tooth movement than orthodontic forces alone [2, 49, 50, 51]. According to Hajji, the active orthodontic treatment time in patients with corticotomies was 3 to 4 times more rapid compared with patients without corticotomies [51]. Additionally, case reports by Suya and Wilcko [32, 33], have indicated that orthodontic treatment can be completed in 4-9 months with corticotomies as opposed to conventional orthodontics that takes 18-30 months [1]. Wilcko and Wilcko concluded that their technique provides efficient and stable orthodontic tooth movement and teeth can be moved further in one third to one fourth the time required for traditional orthodontics alone [52].

Numerous animal studies have evaluated the effect of corticotomies on tooth movement. Lino et al. performed corticotomies around the mandibular left third premolar region of 12 male adult beagles and showed approximately twice as much tooth movement as the control side. The rate of tooth movement was faster for the first 2 weeks after the

corticotomies with no significant difference thereafter. Hyalinization was present on the corticotomy side at week 1 only and throughout week 4 in experimental and control groups, respectively [53]. Mostafa et al. performed corticotomies on 6 dogs to distalize the first maxillary premolars after extraction of the second premolars. The first premolars were distalized against the miniscrews with nickel-titanium coil springs on both sides. The corticotomy side had double the amount of tooth movement than the control side (2.3 vs 4.7 mm) [54]. Sanjideh et al. performed a split-mouth study in foxhounds to determine whether alveolar corticotomies and a second corticotomy after 4 weeks increased rate of tooth movement [55]. There was twice as much total mandibular tooth movement on the experimental (2.4mm) than on the control (1.3mm) side after ten days. At the peak velocity, the rate of tooth movement was 85 per cent faster compared to the control side. It was observed that this acceleratory effect was transient; it peaked between 22 and 25 days, and decreased with no significant difference after 7-8 weeks. This is due to a transition from the catabolic to the anabolic phase of RAP, when density of bone is minimum and the resistance to tooth movement is the least. In addition, performing a second corticotomy helped to maintain higher rates of tooth movement for a longer period. However, the differences in tooth movement between one and two corticotomy procedures were small. The authors concluded that the cost benefit of a second corticotomy procedure was not justified since flap reflection can cause crestal bone resorption and bone dehiscence. Not to mention, patient acceptance can be challenging due to the invasive nature of the procedure [55]. In order to determine the effects of increased surgical trauma on the rates of tooth movement and apical root resorption, Cohen et al. [56] in a canine model compared two surgical techniques in an increasing level of invasiveness, periodontal

ligament distraction (RAP) and dentoalveolar distraction (RAP+), in a split-mouth fashion. Maxillary first premolars were extracted. On the RAP side, interseptal bone mesial to the second premolars was undermined, by grooving vertically inside the extraction socket along the buccal and lingual sides. On the RAP + side, a horizontal incision was made from canine to the third premolar, and a full thickness flap was raised, the buccal plate between the second premolar and canine was removed, and a vertical osteotomy was made to the lingual surface connecting to the extraction space. It was concluded that the increased surgical trauma increased the rate and amount of tooth movement, however, apical root resorption was not clinically significant.

According to a recent systematic review by Long et al. [49], only two studies on corticotomies were considered of medium and high quality. Fischer [57] studied a sample of 6 patients with bilateral palatally impacted canines in a split-mouth fashion. A series of circular holes were made along the bone mesial and distal to impacted canines following their surgical uncovering. These holes were made with a 1.5mm round bur approximately 2mm apart and extended into the edentulous space of canines. The treatment time was reduced in the corticotomy-assisted canine impactions by 28% to 33% compared to the non-corticotomy teeth [57]. Aboul-Ela evaluated mini-implant-supported maxillary canine retraction with and without corticotomy-facilitated orthodontics (CFO) in a split-mouth fashion. CFO was performed following the submarginal Luebke-Ochsenbein flap design. The flap was extended 4 mm apical to the free gingival margin from the mesial surface of the maxillary lateral incisor to the mesial surface of the maxillary second premolar. Corticotomy perforations were made extending from the lateral incisor to the first premolar area with a number 2 round bur. The depth of the holes approximated the width

of the buccal cortical bone. However, the exact location and number of the holes were not specified in the study. The rate of canine retraction was two times faster on the corticotomy side than on the control side during the first and second months. This monthly rate declined to 1.6 times higher in the third month and 1.06 times higher by the end of the fourth month [58]. In a recent study, 20 adult patients with moderate crowding (3-5mm) of lower anterior teeth were treated by non-extraction with either orthodontics alone or a modified technique of corticotomy in conjunction with orthodontics. The corticotomy technique involved flap reflection and interradicular alveolar decortication from the distal of right to the distal of the left mandibular canine using a bur with no bone graft. The specific end point of the study was not specified. Treatment duration for the orthodontics only group was 49 weeks as opposed to 17.5 weeks for corticotomy-facilitated orthodontics group [59]. There was no statistical difference in the probing depth, bone density, and root resorption from baseline to six months post-treatment between the two groups.

Minimally-invasive Corticotomies

Although quite effective, due to the invasive nature of conventional corticotomies following the necessity to raise large flaps, they have met with some resistance from patients and the dental community. An alternative approach was introduced by Park and Kim et al. [60] and was called “corticision”. It consists of transmucosal cortical incisions, using a combination of blades and a surgical mallet, without the need for flap reflection. The authors demonstrated that performing corticision in a feline model causes extensive direct resorption of bundle bone with faster removal of hyalinized tissue, which is the

initial obstacle to orthodontic tooth movement, compared to the control group. They also showed that corticision accelerates the anabolic as well as catabolic remodeling. At the injury site, new bone with new lamellation developed after 21 days. Histological analysis showed neither pathologic changes nor root resorption following this technique.

The initial corticotomies were performed using burs that could potentially damage both the teeth and the bone, due its close proximity to root apices and excessive heat generation. As a result of this heat generation, marginal osteonecrosis and impaired bony regeneration ensue [61]. Piezoelectric incisions have been reported to be safe and effective in osseous surgeries, such as preprosthetic surgery, alveolar crest expansion, and sinus grafting [62, 63]. In a histological study by Vercellotti on four adult female hounds, the rates of postoperative bone healing were investigated as a means to compare the effectiveness of a piezosurgery knife compared with a standard diamond or carbide bur. Their results indicated that the piezosurgery knife provided a more favorable osseous response than traditional carbide and diamond burs [64]. Moreover, due to its micrometric and selective cut, the piezoelectric knife is said to lead to safe and precise osteotomies without any osteonecrotic damage [63]. Furthermore, it works only on mineralized tissues, sparing soft tissues and their blood supply [64]. Vercellotti later used a piezoelectric knife to make corticotomies along with a luxation maneuver on eight patients, which he termed Monocortical Tooth Dislocation Ligament Distraction (MTDLD) [65]. In 2009, Dibart [66] described a new minimally invasive procedure called Piezocision, which was limited to buccal piezoelectric microincisions interproximally combined with bone augmentation via tunneling. In both cases presented in this article, the active orthodontic treatment was completed in 8 months. Healing was uneventful; no swelling, bruising, or major

discomfort was associated with this procedure [66, 67]. In the most recent article by Kesser and Dibart [68], Invisalign treatment was combined with piezocision. Since there was no need for grafting, the procedure was performed in 20 minutes with no use of sutures and the active orthodontic treatment was completed in 18 weeks [67]. In a recent preliminary study, an endoscopically assisted tunnel approach was used for piezosurgical corticotomies in nine consecutive patients. After a labial full-thickness (5 to 10 mm) vertical incision at the upper or lower midline and/or distal to maxillary canines, subperiosteum was dissected over the roots of the involved teeth. The interproximal corticotomies were extended through the entire thickness of the cortical layer without penetrating the medullary bone. An augmentation procedure was performed in four patients with thin cortical bone [69]. The authors revealed no loss of tooth vitality, no changes in periodontal probing depth, good preservation of the papillae, and no gingival recession. No evidence of crestal bone height reduction or apical root resorption was detected [69].

Tooth Movement Model

Mandibular crowding has been used as a model for investigating the rate of mandibular anterior alignment in non-extraction treatment with conventional orthodontics [70, 71, 73, 74]. Pandis et al. [70] and Fleming et al. [71] reported duration of alignment but used different end points: irregularity index of less than 1mm versus 8 weeks after placement of 0.019 X 0.025-in stainless steel archwire, respectively. The self-ligating group in the Pandis et al. study used Damon 2 0.022-in slot bracket (Ormco, Glendora, CA) and a 0.014-in Cu-NiTi Damon (Ormco) wire followed by a 0.014 X 0.025-in Cu-NiTi Damon (Ormco) wire [70]. Pandis and Fleming used the irregularity index defined by Little [72]

to assess the amount of crowding of the mandibular anterior and the entire mandibular dentition, respectively [70, 73]. According to Pandis et al., the mean time to align the mandibular anterior teeth in the self-ligating bracket group was 91.03 days and in the severe crowding group with irregularity index of more than 5mm it was 117 days [70]. Pandis and Miles et al. reported reduction of irregularity at various times of alignment. Miles showed that the irregularity index went from 5.7mm to 1.4mm in twenty weeks upon using 0.014-in Cu-NiTi Damon (Ormco, Glendora, CA) followed by 0.016 X 0.025-inch Cu-NiTi Damon (Ormco, Glendora, CA) [74].

Questionnaire

As corticotomy-assisted orthodontics is becoming popular, it might be avoided due patient's fear of undergoing surgery. In a study by Tseng that assessed the pain perception following mini-implant assisted orthodontics using a Visual Analogue Scale (VAS), pain perception peaked 24 hours following the procedure [75]. In another study by Chen et al. that assessed changes in the level of pain in patients undergoing microimplants, no significant difference was seen in the pain generated in comparison to other orthodontic procedures [76]. Pain during orthodontic treatment is a major concern; it is common after a simple procedure such as placement of molar separators. The pain perception from the orthodontic procedure peaks 1 day after the start of the treatment and is reduced to normal levels 7 days later [77-78]. The highest intensity of pain was 40 mm or more in mean VAS score the day after placement of an elastic separator, appliance, or archwire, and fell to less than 10 mm 7 days later. However, the experience of pain varies substantially among subjects [76-83]. In a recent study, Cassetta studied the impact of corticotomy-assisted orthodontics on oral health-related quality of life (OHRQoL) in

piezoelectric surgery and conventional rotary groups. Functional limitation, physical pain, psychological discomfort, physical disability, psychological disability, social disability, and handicap were recorded from the questionnaire at baseline, 3 and 7 days after surgery. Although the OHRQoL deteriorated from baseline to 3 days after surgery in both groups, it was completely recovered to baseline after 7 days. These values were not statistically different between the two surgical groups [84].

RATIONALE

Despite the encouraging results obtained from the animal studies, the evidence to support the surgical dentoalveolar procedures has been primarily limited to case reports [32, 33, 36, 37]. The conventional corticotomies involve raising extensive flaps and removing a considerable amount of bone. In order to achieve rapid orthodontic tooth movement without the downside of an extensive and traumatic surgical approach, one can use a less invasive piezocision procedure to decrease orthodontic treatment time [66-68]. This procedure is ideal for adult patients with time limitations. So far, there has been no study other than anecdotal reports [66-68] stating the efficiency of this technique. A systematic clinical evaluation of the merit of this approach to enhance tooth movement is needed. Hence, this randomized controlled clinical trial was designed to assess the efficiency of piezotome-corticision in alleviating mandibular anterior teeth crowding.

As corticotomy has gained orthodontists' attention as a means of accelerating treatment time, it might be faced with patient avoidance due to anxiety and fear of pain [81]. Most patients report pain and discomfort during orthodontic treatment [75-83]. Therefore, patients might be concerned about pain after the piezotome-corticision procedure.

However, there is lack of evidence in patient perception of pain, comfort, and satisfaction after corticotomy procedures. Therefore, the level of pain, ease, and satisfaction with the piezotome-corticision procedure was investigated in this study.

HYPOTHESIS

We hypothesized that the piezotome-corticision procedure will have a transient acceleratory effect on the rate of tooth alignment and the overall treatment time. In addition, the subjects in the piezotome-corticision orthodontics group will experience a different level of pain, comfort, and satisfaction as opposed to the conventional orthodontics group.

SPECIFIC HYPOTHESIS

1. There will be a decrease in the overall treatment duration in the piezotome-corticision assisted orthodontics compared to the conventional orthodontics group.
2. There will be an increase in the rate of alignment of mandibular anterior teeth in the piezotome-corticision assisted orthodontics compared to the conventional orthodontics group.
3. There will be an increase in pain score, discomfort, and dissatisfaction experienced by the subjects in the piezotome-corticision assisted orthodontics compared to the conventional orthodontics group.

SPECIFIC AIMS

1. To compare the time required to achieve complete alignment of crowded mandibular anterior teeth (canine to canine) between piezotome-corticision assisted and conventional orthodontics.

2. To investigate the rate of alignment of mandibular anterior teeth at different time points until complete alignment is achieved using dental casts taken at every visit.
3. To compare subject's perception of pain, comfort and satisfaction between the piezotome-corticision assisted and conventional orthodontics using two questionnaires.

MATERIALS AND METHOD

Sample Size Calculation

The primary outcome in this study was the total treatment time for complete alignment of mandibular anterior teeth from serial dental casts using Little's irregularity index [72], which was used to calculate the sample size. Alleviation of crowding of the mandibular anterior teeth in severely crowded non-extraction cases takes 117 ± 46 (SD) days [70]. We hypothesized that 40% reduction in treatment time in the piezotome-corticision group would produce a clinically significant difference. According to the power analysis and assuming a large effect size difference between groups with 40% of improvement in treatment (i.e., Cohen's d of 0.75), the power analysis yields a total sample size estimate of 30 participants at a conventional alpha-level ($p = 0.05$) and desired power ($1 - \beta$) of 0.80, yielding 15 patients per group. Assuming an overall attrition rate of 15%, initial recruitment should target a total of 36 patients with 18 patients per group. All calculations were performed with the computer application G-Power [85], which is based on the formulas of Cohen [86].

Screening Process

The study design was approved by the institutional review board at the University of Connecticut Health Center, Farmington, CT. The CONSORT 2010 statement [87] was used as a guide for this randomized controlled clinical trial. The subjects, presenting to the Orthodontic clinic at the University of Connecticut Health Center, were assessed for eligibility according to the following inclusion and exclusion criteria. The radiographs are taken as part of initial orthodontic records appointment and standard of care. Written consent was received from all subjects prior to starting this research study.

Inclusion Criteria:

1. Adult patients 18 or older
2. Single arch or double arch treatment
3. Non-extraction treatment in the mandibular arch
4. Presence of full complement dentition from first molar to first molar
5. No spaces in the mandibular arch
6. Mandibular anterior irregularity index greater than 5
7. Patient with healthy periodontium and attachment loss of up to 2mm
8. The amount of crowding should allow for bracket placement
9. No therapeutic intervention planned involving intermaxillary or other intraoral or extraoral appliances including elastics, lip bumpers, maxillary expansion appliances, or headgear prior to the complete alignment of mandibular anterior teeth.

Exclusion criteria:

1. Failure to provide oral and written consent to participation
2. Medical problems that affect tooth movement (Refer to Appendix I)
3. Presence of primary teeth in the mandibular anterior area
4. Missing permanent mandibular anterior teeth
5. Inability to place brackets in the anterior mandibular teeth
6. Breakage of any of the mandibular anterior brackets that have not been replaced within a week

Randomization

Of the 67 patients screened, 53 did not meet the inclusion criteria or declined to participate, leaving a sample size of 14 patients (Figure 1). Patients who met the inclusion criteria (Figure 1), were randomly assigned to the control and experimental groups using block randomization. Randomization sequences were generated using random block sizes of six and eight and allocation ratio of 1:1 with the “Random Allocation Software” program to ensure balanced numbers in each group at any time during the study. The allocation sequences were sealed around aluminum foil in envelopes with identical appearance, and were stored in a box. Once patients were enrolled in the study, the study coordinator (RM) picked and opened the envelopes sequentially. Delivering the allocation sequences in envelopes protected the assignment schedule and eliminated selection bias.

Treatment Sequence

Mandibular teeth first molar to first molar were bonded with 0.022-inch self-ligating Carriere brackets (Ortho Organizer, Carlsbad, CA). The orthodontic wires were placed during the piezotome-corticision procedure appointment for the experimental group [54] and during the bonding appointment for the control group. All subjects were followed 1 week after the first wire placement to collect the first questionnaire. Subjects were followed monthly (every 4-5 weeks) after the first wire placement during which alginate impressions were taken. The second questionnaire is administered and collected at the first appointment after the first wire placement. The archwire sequence for both groups was a 0.014-in Cu-NiTi wire for the first two visits followed by a 0.014 X 0.025-in Cu-NiTi wire [70]. The time (T₀) the subjects receive their first archwire was recorded. The alignment of the mandibular anterior teeth was clinically checked using a periodontal probe at every appointment and confirmed on dental casts to determine the end point of the study. When the irregularity index of 0-1mm was achieved between the mandibular anterior teeth and an improvement in alignment did not exceed 0.5mm between two consecutive appointments, the subjects were considered complete. The time taken to reach complete alignment (T_f – T₁) for each patient and the rate of tooth alignment were calculated. Subjects refrained from using analgesics containing ibuprofen, as the rate of tooth movement could be affected [88].

Piezotome-corticision Procedure

Subjects underwent the piezotome-corticision procedure at the University of Connecticut Orthodontic Clinic. This procedure was performed by one of the authors (KA) according to the technique explained by Dibart et al. [66-68]. Panoramic radiographs were utilized to

assess the long axes of the teeth and root proximity prior to the procedure. Local anesthetic was administered using 2% Lidocaine with 1:100,000 Epinephrine. The depth of gingival tissue was determined by bone sounding using a Williams periodontal probe. A #15C Bard-Parker scalpel was used to make three incisions through the gingiva, 4mm below the interdental papilla to preserve the coronal attached gingiva. These three vertical incisions were made interproximally between mandibular canines and lateral incisors, and central incisors on the labial aspect of the mandible through the gingiva and the underlying bone. The incisions were 4mm in length. After the incisions were made, the gingiva was slightly elevated laterally to visualize the bone and roots. A piezosurgery knife (BS1 insert, Satelec Acteon Group), which is an ultrasonic microsaw, was used to create the cortical alveolar incisions to a depth of 1mm within the cortical bone. In a study by Farnsworth et al. using cone beam computed tomography, the cortical bone thickness between mandibular lateral incisor and canine in an axial slice taken from the thinnest portion of the cortical bone was measured. The vertical level of the measurement was established 4mm apical to the crest of the alveolar bone by using a coronal slice. The mean cortical thickness was reported to be 1.2 mm in adults ranging 20 to 45 years old [89]. The depth of the cortical incision was limited to 1mm for a safety margin in these severely crowded cases, by ensuring that the BS1 insert penetration does not exceed the measured depth of the gingiva plus 1mm of cortical incision. Postoperatively, subjects were advised to rinse with chlorhexidine mouthwash twice a day for one week and take acetaminophen as needed. All experimental subjects were contacted the day after the procedure to ensure no complications with surgery and were followed up one week post-surgery to assess for signs of infection.

Questionnaires

All subjects were asked to fill out two questionnaires [76, 82] during the first week and one month after placement of the first wire using a VAS.

The first questionnaire was comprised of the following questions:

How much pain/discomfort did you have at the following time points?

1. Immediately after your first wire placement
2. 1 hour after your first wire placement
3. 12 hours after your first wire placement
4. 7 days after your first wire placement

The second questionnaire was comprised of the following questions:

1. Did you take any type of pain medication after your treatment? If yes, when?

Indicate which one of the following pain killers?

- ☐ Salicylate NSAIDs (Example: Aspirin, Diflunisal, etc.)
- ☐ Propionic NSAIDs (Example: Ibuprofen/Motrin/Advil, Naproxen, etc.)
- ☐ Aniline analgesic (Example: Acetaminophen/Tylenol)
- ☐ Opioids (Example: Codeine, Hydrocodone, Morphine, etc.)
- ☐ Combination drugs (Example: Vicodin/Acetaminophen and Hydrocodone)
- ☐ Other

If other, please write the name of the medication below:

-
2. Are you satisfied with your treatment?
 3. How easy was the procedure to you?
 4. Would you undergo this procedure again?
 5. Would you recommend this procedure to a friend?

Methods of Data Collection

Little's irregularity index [72] was used to measure the amount of crowding on the dental models at every appointment. The proposed scoring method involved measuring the linear displacement of the anatomic contact points (as distinguished from the clinical contact points) of each mandibular incisor from the adjacent tooth anatomic point. The sum of these five displacements represents the irregularity index. Perfect alignment from the mesial aspect of the left canine to the mesial aspect of the right canine would theoretically have a score of 0, with increased crowding represented by greater displacement and, therefore, a higher index score [72]. Patient codes were assigned to the models prior to measurement to ensure blinding. Two outcome assessors were calibrated in the assessment of the Little's irregularity index. The irregularity index was measured twice by two blinded outcome assessors using a fine-tip digital caliper (Mitutoyo Corp, Japan). The subjects were instructed to record their level of pain: immediately, 1 hour, 12 hours, and 7 days after the first wire placement [76, 82]. They were also asked to report if they had taken any pain medications, their level of ease and satisfaction with the procedure, if they would undergo this procedure again, and if they would recommend it to a friend. A 100 mm Visual Analog Scale (VAS) was used to evaluate the level of pain, ease, and satisfaction of all the subjects, with anchors at each end of the line that read "no pain (easy, satisfied)" (0 mm) and "most pain (complicated, not satisfied)" (100 mm). One of the authors (RM) measured the VAS data. The irregularity index measurements were made by two blinded outcome assessors. The reliability of the dental cast measurements was assessed using Cronbach's alpha [90] for 9 dental models made 2 weeks apart. Cronbach's alpha was 0.99 for intra- and inter-examiner measurements.

CHAPTER II – MANUSCRIPT

(for submission to a peer-reviewed journal)

Efficiency of Piezotome-Corticision Assisted Orthodontics in Alleviating Mandibular Anterior Crowding - A Randomized Controlled Clinical trial

Rana Mehr,^a Khalid Almas,^b Ravindra Nanda,^c Flavio A. Uribe^d

Farmington, CT

^a Resident, Division of Orthodontics, Department of Craniofacial Sciences, Health Center, University of Connecticut, Farmington.

^b Professor and Director, International Fellowship in Advanced Periodontics Director Predoctoral periodontics, Division of Periodontology, Health Center, University of Connecticut, Farmington.

^c Professor and Head, Department of Craniofacial Sciences, Division of Orthodontics, Health Center, University of Connecticut, Farmington.

^d Associate Professor and Program Director, Department of Craniofacial Sciences, Division of Orthodontics, Health Center, University of Connecticut, Farmington.

The authors report no commercial, proprietary, or financial interest in the products or companies described in this article.

Reprint requests to:

Dr. Flavio Uribe

Department of Craniofacial Sciences

Division of Orthodontics

University of Connecticut Health Center

263 Farmington Ave

Farmington, CT 06030-1725

Phone: (860) 679-3656

Fax: (860) 679-1920

e-mail: FUribe@uchc.edu

Efficiency of Piezotome-Corticision Assisted Orthodontics in Alleviating Mandibular Anterior Crowding - A Randomized Controlled Clinical trial

ABSTRACT

Objective: The aim of this study was to investigate the duration of mandibular-crowding alleviation with piezotome-corticision orthodontics compared with conventional orthodontics and the accompanying effects on patient's pain and satisfaction.

Materials and Methods: 14 subjects were selected based on the following inclusion criteria: adult patients 18 or older, single arch or double arch treatment, non-extraction treatment in the mandibular arch, presence of a full complement of dentition from mandibular first molar to first molar, no spaces in the mandibular arch, mandibular anterior irregularity index greater than 5, patient with healthy periodontium and attachment loss of up to 2mm, the amount of crowding should allow for bracket placement in the every tooth mesial to the mandibular second molar, and no therapeutic intervention planned with any intraoral or extraoral appliance. The patients were

randomly assigned to 2 groups: 1 group received piezotome-corticision procedure in conjunction with orthodontics and the other conventional orthodontics. Irregularity index was measured every 4-5 weeks in both groups. The time to alignment was calculated in days. Visual Analogue Scale (VAS) was used to measure the level of pain, ease, and satisfaction with the procedures.

Results: Overall, no difference in the time required to correct mandibular crowding with piezotome-corticision assisted and conventional orthodontics was observed. The experimental group had 1.6 times faster correction in only the first 4-5 weeks compared to the control group. There was no significant difference in pain levels immediately, 1 hour, 12 hours, and 7 days after the start of treatment between the two groups. The level of patient satisfaction and ease with the procedures were similar between the two groups.

Conclusion: Piezotome-corticision assisted orthodontics seems not to be more efficient in alleviating mandibular anterior crowding than conventional orthodontics. Slight increase in the rate of tooth movement was observed only during the first 4-5 weeks. The level of pain, ease and satisfaction with both procedures were not significantly different. There are additional aspects of treatment with corticision that need to be considered which include the necessity of the clinician's familiarity with the technique and indications, the dictates of the patient's malocclusion, and finally the cost of a procedure that appears to have limited effect in enhancing the rate of tooth movement.

INTRODUCTION

The length of comprehensive orthodontic treatment ranges between 18–30 months with 21-27 and 25-35 months for nonextraction and extraction therapies, respectively [1, 2]. An

increased risk of problems due to caries, periodontal disease and root resorption are associated with prolonged treatment time. Reducing orthodontic treatment time is one of the primary goals for orthodontists as it leads to increased patient satisfaction. Since orthodontic tooth movement (OTM) is caused by a gradual remodeling (apposition and resorption cycle) of supporting alveolar bone, factors affecting this cycle could modulate the rate of tooth movement [3].

The attempt to shorten the treatment time can be divided into different categories, including local or systemic administration of biologic and pharmacological factors [4-9]. Due to the adverse reactions witnessed with these approaches [10,11], the trend has turned towards finding a physical or surgical approach that can accelerate tooth movement. Such approaches include electrical currents [12, 13], magnets [14], laser beams [15], mechanical vibration [16], ultrasound [17], dental distraction [18], alveolar surgery to undermine interseptal bone [19], corticotomies [20], osteotomies [21] and corticision [22, 23].

The use of corticotomy to correct malocclusion was first described in 1892 by L.C. Brian and G. Cunningham in 1893 [24, 25]. In 1931, Bichlmayr applied corticotomy-osteotomy to correct maxillary protrusion [26]. In 1959, Heinrich Kote introduced a surgical procedure involving the reflection of full-thickness flaps followed by removal of the interdental alveolar cortical bone, leaving the medullary bone intact with a through-and-through subapical osteotomy [27-29]. Later, Generson, Gantes, and Suyu modified Kote's technique [30, 31, 32]. It was believed that corticotomy makes tooth movement faster because the bone blocks move with the tooth [27-29, 32]. In 2001, Wilcko and Wilcko [33] patented and trademarked their technique as "Periodontally Accelerated Osteogenic

Orthodontics” procedure. The procedure involves raising labial and lingual full-thickness flaps, interdental decortication slightly into the medullary bone using a surgical bur and applying a bone graft. The authors attributed the enhanced tooth movement to a regional acceleratory phenomenon (RAP).

Orthodontic tooth movement is influenced by bone turnover [7, 35-37], bone density [36, 37], and hyalinization of the periodontal ligament (PDL) [38]. Bone turnover is accelerated after bone fracture, osteotomy, or bone grafting [39-41] which could be explained by a regional acceleratory phenomenon (RAP), first described by Frost in 1983 [39-41]. RAP occurs in bone following a noxious stimulus and accelerates regional hard and soft tissue processes above normal levels [39-41]. It begins within a few days of the insult, peaks at 1 to 2 months with its effect prolonged 6 to more than 24 months [41]. RAP starts in alveolar bone with an initial burst of osteoclast activity which decreases bone density followed by enhanced osteoblast activity which increases bone density [42, 43]. Baloul et al. [44] in a recent study demonstrated a decrease in bone mineral content (BMC) starting at 7 days with a statistically significant decrease by 14 days, and restored to levels greater than baseline at 42 days and no significant difference in bone mineral density (BMD) comparing the selective alveolar decortication to control group. The authors also showed an increase in the expression of osteoclast RNA markers and their key regulators, with their levels reaching a maximum level during the first week and declining to the original level after two weeks [44]. In another study, Teixeira et al. [45] showed adding small perforations in the cortical bone increases most of the 92 cytokines studied to a higher level.

Orthodontic forces in conjunction with corticotomy procedures produce faster tooth movement than orthodontic forces alone [2, 49, 50, 51]. Suya and Wilcko [32, 33] have indicated that orthodontic treatment can be completed in 4-9 months with corticotomies. According to Hajji, the active orthodontic treatment time in patients with corticotomies was 3 to 4 times more rapid compared with patients without corticotomies [51, 52]. In addition, numerous animal studies have evaluated the effect of corticotomies on tooth movement. Lino, Mostafa, and Sanjideh showed approximately twice as much tooth movement in the corticotomy than the control side with a transient acceleratory effect [53-55]. Sanjideh et al., by performing a second corticotomy, showed that higher rates of tooth movement could be maintained for a longer period, however, the difference between one and two corticotomies was small. The authors concluded that the cost benefit of a second corticotomy procedure was not justified [55]. It has been shown that the rate and amount of tooth movement increases with increased severity of surgical trauma [56]. According to a recent systematic review by Long et al. [49], the two following studies were considered of medium and high quality. Fischer [57] showed that the treatment time was reduced in the corticotomy-assisted canine impactions by 28% to 33% compared to the control side. Aboul-Ela concluded that the rate of maxillary canine retraction was two times faster on the corticotomy than the control side during the first and second months and declined to 1.6 times higher in the third month and 1.06 times higher by the fourth month [58]. In a recent study, 20 adult patients with moderate crowding of lower anterior teeth were treated by non-extraction with either orthodontics alone or corticotomy-facilitated orthodontics. It was observed that treatment duration for corticotomy-facilitated orthodontics and orthodontics alone was 17.5 and 49 weeks, respectively [59].

In an attempt to make the conventional corticotomies less invasive, Park and Kim et al. [60] introduced “corticision”, which involves transmucosal cortical incisions without the need for flap reflection. The authors showed acceleration in the anabolic as well as catabolic remodeling in the feline model with no pathologic changes or root resorption following this technique. In addition, a piezotome has been utilized in osseous surgeries due to potential damage to teeth and bone with burs as a result of heat generation and marginal osteonecrosis [61]. There is some evidence that piezoelectric incisions provide a more favorable osseous response than traditional carbide and diamond burs [62-64]. It works only on mineralized tissues, sparing soft tissues and their blood supply [64, 65]. In 2009, Dibart [66] described a new minimally invasive procedure using a piezotome called Piezocision, entailing interproximal piezoelectric microincisions buccally combined with bone augmentation via tunneling. The authors reported completing orthodontic treatment in 8 months in two cases [66] and 18 weeks in an Invisalign case [68]. Healing was uneventful; no swelling, bruising, or major discomfort was associated with this procedure [66-68]. In a recent preliminary study, an endoscopically assisted tunnel approach was used in conjunction with piezosurgical corticotomies in nine consecutive patients with focus on the associated side effects [69]. The authors revealed no adverse effects associated with the procedure.

Mandibular crowding has been used as a model for investigating the rate of mandibular anterior alignment in non-extraction treatment with conventional orthodontics [70-74]. Pandis et al. [70] and Fleming et al. [71] reported duration of alignment but used different end points: irregularity index of less than 1mm versus 8 weeks after placement of 0.019 X 0.025-in stainless steel archwire, respectively. The self-ligating group in the Pandis et al.

study used a 0.014-in Cu-NiTi Damon (Ormco) wire followed by a 0.014 X 0.025-in Cu-NiTi Damon (Ormco) wire [70]. Pandis and Fleming used the irregularity index defined by Little [72] to assess the amount of crowding of the mandibular anterior and the entire mandibular dentition, respectively [70, 73]. The mean time to align the mandibular anterior teeth in the self-ligating bracket group was 91.03 days and in the severe crowding group (irregularity index > 5mm) was 117 days [70]. Pandis and Miles et al. reported reduction of irregularity at various times of alignment. Miles showed that the irregularity index went from 5.7mm to 1.4mm in twenty weeks upon using 0.014-in Cu-NiTi Damon (Ormco, Glendora, CA) followed by 0.016 X 0.025-inch Cu-NiTi Damon (Ormco, Glendora, CA) [74].

As corticotomy-assisted orthodontics is becoming popular, it might be avoided due patient's reluctance to undergo the procedure. In a study by Tseng that assessed the pain perception following mini-implant assisted orthodontics using a Visual Analogue Scale (VAS), pain perception peaked 24 hours following the procedure [75]. In another study by Chen et al. that assessed changes in the level of pain in patients undergoing microimplants, no significant difference was seen in the pain generated in comparison to other orthodontic procedures [76]. Pain during orthodontic treatment is a major concern; it is common after a simple procedure such as placement of molar separators. However, the experience of pain varies substantially among subjects [76-83]. In a recent study, Cassetta studied the impact of corticotomy-assisted orthodontics on oral health-related quality of life (OHRQoL) in piezoelectric surgery and conventional rotary groups. Although the OHRQoL deteriorated from baseline to 3 days after surgery in both groups,

it was completely recovered to baseline after 7 days with no statistical difference between the two surgical groups [84].

The purpose of this study was to compare the time required to achieve complete alignment of crowded mandibular anterior teeth (canine to canine) between piezotome-corticision assisted and conventional orthodontics. Additionally, the subjects' perception of pain, ease and satisfaction were investigated between the piezotome-corticision assisted and conventional orthodontics using two questionnaires.

MATERIALS AND METHODS

It takes 117 ± 46 (SD) days for complete alignment of the mandibular anterior teeth with severe crowding in non-extraction cases when serial dental casts were analyzed using Little's irregularity index [70]. For a clinically significant 40% faster alignment in the piezotome-corticision group compared to the control group at an alpha-level ($p = 0.05$) and desired power of 80%, a sample size of 30 would be required [85, 86]. Assuming an overall attrition rate of 15%, initial recruitment should target a total of 36 patients with 18 patients per group. Fourteen patients were included in this preliminary study.

Subjects were selected from a large pool of patients presenting to the orthodontic clinic at the University of Connecticut Health Center based on the following inclusion criteria: (1) adult patients 18 or older, (2) single arch or double arch treatment, (3) non-extraction treatment in the mandibular arch, (4) presence of full complement dentition from mandibular first molar to first molar, (5) no spaces in the mandibular arch, (6) mandibular anterior irregularity index greater than 5, (7) patients with healthy periodontium and attachment loss of up to 2mm, (8) the amount of crowding should allow for bracket

placement in all teeth anterior to the mandibular second molar, (9) no therapeutic intervention planned involving intermaxillary or other intraoral or extraoral appliances including elastics, lip bumpers, maxillary expansion appliances, or headgear prior to the complete alignment of mandibular anterior teeth. The exclusion criteria were: (1) failure to provide oral and written consent to participation, (2) medical problems that affect tooth movement (Appendix I), (3) presence of primary teeth in the mandibular anterior area, (4) missing permanent mandibular anterior teeth, (5) inability to place brackets in any of the teeth anterior to the second mandibular molar, (6) breakage of any of the mandibular anterior brackets that have not been replaced within a week. The demographics and sample characteristics are listed in Table I. Ethical approval was obtained from the institutional review board at the University of Connecticut Health Center, Farmington, Connecticut, USA. The CONSORT 2010 statement [87] was used as a guide for this clinical trial. Written consent was received from all subjects prior to starting this research study.

Of the 67 patients screened, 53 did not meet the inclusion criteria or declined to participate, leaving a sample size of 14 patients (Figure 1). Patients who met the inclusion criteria (Figure 1), were randomly assigned to the control and experimental groups using block randomization. Randomization sequences were generated using random block sizes of six and eight and allocation ratio of 1:1 with the “Random Allocation Software” program to ensure balanced numbers in each group. The allocation sequences were sealed around aluminum foil in envelopes with identical appearance, and were stored in a box.

Once patients were enrolled in the study, the study coordinator (RM) picked and opened the envelopes sequentially. Subjects were assigned to a particular group based on the

allocation sequence in the envelopes. Mandibular teeth first molar to first molar were bonded with 0.022-inch self-ligating Carriere brackets (Ortho Organizer, Carlsbad, CA). The orthodontic wires were placed during the piezotome-corticision procedure appointment for the experimental group [51] and during the bonding appointment for the control group. All subjects were followed 1 week after the first wire placement to collect the first questionnaire (see table IV). Subjects were followed monthly (every 4-5 weeks) after the first wire placement during which alginate impressions were taken. The second questionnaire (see table V) was administered and collected at the first 4-5 week appointment after the first wire placement. The archwire sequence for both groups was a 0.014-in Cu-NiTi wire for the first two visits followed by a 0.014 X 0.025-in Cu-NiTi wire [70]. The time (T_0) the subjects receive their first archwire was recorded. The alignment of the mandibular anterior teeth was clinically checked using a periodontal probe at every appointment and confirmed on dental casts to determine the end point of the study. When the irregularity index of 0-1mm was achieved between the mandibular anterior teeth and an improvement in alignment did not exceed 0.5mm between two consecutive appointments, the subjects were considered complete. The time taken to reach complete alignment ($T_f - T_1$) for each patient and the rate of tooth alignment were calculated. Subjects refrained from using analgesics containing ibuprofen, as the rate of tooth movement can be affected [88]. All subjects were asked to fill out two questionnaires [76, 82] during the first week and one month after placement of the first wire using a VAS (Appendix II).

Experimental subjects underwent the piezotome-corticision procedure at the University of Connecticut Orthodontic Clinic. This procedure was performed by one of the authors

(KA) according to the technique explained by Dibart et al. [66-68]. Panoramic radiographs were utilized to assess the long axes of the teeth and root proximity prior to the procedure. Local anesthetic was administered using 2% Lidocaine with 1:100,000 Epinephrine. The depth of gingival tissue was determined by bone sounding using a Williams periodontal probe. A #15C Bard-Parker scalpel was used to make three incisions through the gingiva, 4mm below the interdental papilla to preserve the coronal attached gingiva. These three vertical incisions were made interproximally between mandibular canines and lateral incisors, and central incisors on the labial aspect of the mandible through the gingiva and the underlying bone. The soft tissue incisions were 4mm in length. After the incisions were made, the gingiva was slightly elevated laterally to visualize the bone and roots. A piezosurgery knife (BS1 insert, Satelec Acteon Group), which is an ultrasonic microsaw, was used to create the cortical alveolar incisions to a depth of 1mm within the cortical bone. According to a study by Farnsworth et al. using cone beam computed tomography, the cortical bone thickness between mandibular lateral incisor and canine 4mm apical to the crest of the alveolar bone was reported to be 1.2 mm in adults ranging 20 to 45 years old [86]. The depth of the cortical incision was limited to 1mm by ensuring that the BS1 insert penetration did not exceed the measured depth of the gingiva plus 1mm of cortical incision. Postoperatively, subjects were advised to rinse with chlorhexidine mouthwash twice a day for one week and take acetaminophen as needed. All experimental subjects were contacted the day after the procedure to ensure no complications with surgery and were followed up one week post-surgery to assess for signs of infection.

Little's irregularity index [72] was used to measure the amount of crowding on the dental models at every appointment. Patient codes were assigned to the models prior to

measurement to ensure blinding of the evaluators. Two outcome assessors were calibrated in the assessment of the Little's irregularity index. The irregularity index was measured twice by two blinded outcome assessors using a fine-tip digital caliper (Mitutoyo Corp, Japan). The subjects were instructed to record their level of pain: immediately, 1 hour, 12 hours, and 7 days after the first wire placement [76, 82]. They were also asked to report if they had taken any pain medications, their level of ease and satisfaction with the procedure, if they would undergo this procedure again, and if they would recommend it to a friend. A 100 mm Visual Analog Scale (VAS) was used to evaluate the level of pain, ease, and satisfaction of all the subjects, with anchors at each end of the line that read "no pain (easy, satisfied)" (0 mm) and "most pain (complicated, not satisfied)" (100 mm). One of authors (RM) measured the VAS data. The reliability of the dental cast measurements was assessed using Cronbach's alpha [90] on 9 dental models made 2 weeks apart. Cronbach's alpha was 0.99 for intra- and inter-examiner measurements.

Statistical analysis:

The data were tabulated and analyzed by statistical software (Version 20.0; SPSS software). Demographics and clinical characteristics of the sample were investigated with conventional descriptive statistics. The comparison of treatment duration and alignment rate at every time point between the experimental and control groups were analyzed with the Mann-Whitney U test. The Mann-Whitney U test was used to compare the VAS scores from the first questionnaire and questions 2 and 3 from the second questionnaire. A chi-square test was used to analyze the categorical data from questions 1, 4 and 5 in the second questionnaire.

RESULTS

Of the 67 patients screened, 53 did not meet the inclusion criteria or declined to participate, leaving a sample size of 14 patients (Figure 1). Out of the 14 patients enrolled in the study, 1 control patient did not receive any intervention due to a change of the treatment plan and 1 experimental patient was lost to follow-up. Of the remaining 12 subjects, 9 completed the study and 3 are in active treatment.

Table I shows the demographics of both groups. The treated sample consisted of 5 males (38%) and 8 females (62%). The mean initial age for the whole sample was 28.72 years; mean ages were 29.12 (SD, 12.15) and 26.35 (SD, 7.73) years for the experimental and control groups, respectively. The initial irregularity means for the control and experimental groups were 8.26 (SD, 1.54) and 8.32 (SD, 1.63) mm, respectively.

Table II shows the mean treatment time to alignment for both groups. There was no significant difference between the experimental and control groups in terms of total treatment time to alignment. This prompted further data analysis, shown in Table III, comparing the alignment rates between the two groups at every time point. The rate of alignment was significantly higher in the experimental compared to control group from T0 to T1 with no significant difference thereafter.

In Table IV, VAS scores from the first questionnaire gathered from 13 patients are shown. There was no significant difference in the level of pain between the two groups immediately, 1 hour, 12 hours, and 7 days after the first wire placement ($P>0.05$). The pain peaked 12 hours after the first wire placement and subsided after 7 days. Table V lists the results of the second questionnaire. Subjects in both groups showed similar levels

of ease and satisfaction with their treatment ($P>0.05$). Seventy-one percent of the experimental and 66% of the control groups took medication for pain management. Both groups showed similar levels of interest (84-86%) to undergo treatment again and recommend their treatment to a friend.

DISCUSSION

The subjects selected for this study all had non-extraction treatment in the mandibular arch. We recruited 14 patients, however 2 patients were excluded from the study because of relocation and a change in the treatment plan that involved extraction of teeth. A substantial amount of patient cooperation was necessary; the patients were expected to comply with the instructions and keep their follow-up visits.

Corticotomy has been claimed to reduce the treatment time [33, 36, 37] because the resistance of the dense cortical bone to orthodontic tooth movement is removed. In this study, three cortical incisions were made in the labial cortical plate between the mandibular central incisors, and lateral incisors and canines without the use of a flap and bone graft, a modification of the technique described by Dibart [66]. The more invasive conventional corticotomies entail a full-thickness flap, corticotomies into the trabecular bone using burs, followed by bone grafts [33, 36, 37]. We did not find a statistically significant difference in the mean time to correct mandibular crowding between the experimental and control groups, which could be attributed to the less aggressive nature of our surgical technique. There is more RAP effect associated with more extensive surgical techniques [56]. Interestingly, our results are very similar to the findings from Shoreibah [59] that used a more aggressive technique than we did, involving flap reflection and interradicular alveolar decortication from the distal of mandibular canine to

canine with a bur and no bone graft. The discrepancy between these studies and ours might also be due to the complexity of the malocclusion being treated and lack of specific outcome measures and a final outcome.

In our study, mandibular crowding was selected as a model for investigating the efficiency of piezotome-corticision in mandibular anterior tooth movement [70]. The results of this study suggest that the overall treatment time needed to alleviate crowding in piezotome-corticision assisted and conventional orthodontics groups was not significantly different which is inconsistent with previous anecdotal studies that reported a drastic decrease in orthodontic treatment time [33, 36, 37, 51]. These studies have failed to compare the speed of tooth movement to a control sample. In a recent study by Shoreibah [59], the comparison was made between corticotomy facilitated and conventional orthodontics in 20 adult subjects with class I malocclusion and 3-5mm of lower anterior crowding treated by non-extraction. The treatment duration in the corticotomy facilitated and conventional orthodontics was 17 and 49 weeks, respectively. Our inclusion criteria were similar to the above-mentioned study, with the exception that we recruited subjects with mandibular anterior irregularity index of more than 5mm. The total treatment duration for our study with more severely crowded cases was 118.4 and 98.5 days for the control and experimental groups respectively; similar to the treatment duration of 17 weeks with moderate crowding in the corticotomy group by Shoreibah et al. The mean treatment time to alignment for mandibular anterior teeth in conventional orthodontics with moderate crowding (irregularity index <5mm) takes 89.5 days and 117.1 days for severely crowded cases [70], which is consistent with our results.

We further analyzed the rate of tooth movement at every time point. The effect of

corticotomies are limited to a maximum of 1-2 months in the canine model, suggesting that these effects in humans may be limited to 2-3 months, during which 4-6 mm of tooth movement might be expected to occur [2]. In a clinical investigation by Aboul-Ela, the rate of canine retraction was two times faster on the corticotomy side than on the control side during the first and second months and declined to 1.6 and 1.06 times in the third and fourth months, respectively [58]. The rate of tooth movement and duration of the RAP effect was less in our study compared to other studies. In our study, the rate of tooth movement was significantly increased, by 1.6 times higher in the experimental vs the control group, in the first 4 to 5 weeks after surgery. This rate peaked in the first 4-5 weeks and subsided thereafter to a rate similar to the control group. Perhaps, in instances where further orthodontic tooth movement is desired, an additional corticision procedure could be performed to maintain the higher rates of tooth movement for a longer period before the decline of the RAP level. However, this difference in tooth movement was reported to be small between one and two corticotomy procedures in a canine model [55]. Pain during orthodontic treatment is a major concern. In most orthodontic treatments, pain generally increases with time, according to measurements at 4 and 24 hours, and then decreases to normal levels of sensation 7 days after treatment. A pain assessment of 40 to 50 on the 100-point VAS scale was shown 1 day after orthodontic treatment [77]. In a study by Kuroda et al. [83], VAS scores for screw placement with or without flap reflection peaked 1 hour after surgery when the average pain intensity reached 65.7 and 19.5, respectively. After 7 days, none of the screw only group reported pain, whereas approximately 10% of the patients with a screw after flap reported pain. In our study, the pain score in both groups peaked 12 hours after the first wire placement. However, the

difference in the VAS score immediately, 1 hour, 12 hours, and 7 days after the first wire placement was not statistically significant between the two groups.

A direct comparison between this study and previous studies was limited by several factors, such as difference in study design, technique, and method used for measuring movement. In addition, there is lack of moderate to high quality clinical trials on the subject [49]. This randomized clinical trial was designed based on a study by Pandis, investigating the efficiency of mandibular anterior crowding resolution in conventional orthodontics [70]. We followed the same wire sequence as Pandis' study to have a reference of comparison to a pre-existing one. In addition, close attention was given to minimize bias by diligent inclusion and exclusion criteria. However, in order to examine the true effect of the corticotomy procedure, more prospective clinical studies with increased sample size are required.

According to this study, combining a surgical procedure with routine orthodontics can be properly planned to take advantage of the RAP effect when a significant tooth movement is desired within one month after the surgical procedure. However, this window of opportunity seems to be very short and supposedly clinically insignificant. Although no major adverse effects, discomfort, pain, and dissatisfaction were seen in our study or other studies [66-68, 59], it does not seem justified to increase the likelihood of infection, bleeding, and swelling for a short period of enhanced tooth movement. Furthermore, there are additional aspects of treatment with corticision that need to be considered which include the necessity of the clinician's familiarity with the technique and indications, the dictates of the patient's malocclusion, and finally the cost of a procedure that appears to have limited effect in enhancing the rate of tooth movement.

CONCLUSION

1. There was no difference in the time required to correct mandibular anterior crowding between the piezotome-corticision assisted and conventional orthodontics.
2. The piezotome-corticision technique accelerated the rate of alignment of mandibular anterior teeth the first 4 to 5 weeks after the procedure.
3. The difference in the level of pain, ease, and satisfaction with the procedure seems insignificant between the piezotome-corticision assisted and conventional orthodontics.

CHAPTER III

DISCUSSION

The subjects selected for this study all had non-extraction treatment in the mandibular arch. We recruited 14 patients, however 2 patients were excluded from the study because of relocation and a change in the treatment plan to extraction. A substantial amount of patient cooperation was necessary; the patients were expected to comply with the instructions and keep their follow-up visits.

Corticotomy has been claimed to reduce the treatment time (33, 36, 37) because the resistance of the dense cortical bone to orthodontic tooth movement is removed. In this study, three cortical incisions were made in the labial cortical plate between the mandibular central incisors, and lateral incisors and canines without the use of a flap and bone graft, a modification of the technique described by Dibart [66]. The more invasive conventional corticotomies entail a full-thickness flap, corticotomies into the trabecular

bone using burs, followed by bone grafts [33, 36, 37]. We did not find a statistically significant difference in the mean time to correct mandibular crowding between the experimental and control groups, which could be attributed to the less aggressive nature of our surgical technique. There is more RAP effect associated with more extensive surgical techniques [56]. Interestingly, our results are very similar to the findings from Shoreibah [59] that used a more aggressive technique than we did, involving flap reflection and interradicular alveolar decortication from the distal of mandibular canine to canine with a bur and no bone graft. The discrepancy between these studies and ours might also be due to the complexity of the malocclusion being treated and lack of specific outcome measures and a final outcome.

In our study, mandibular crowding was selected as a model for investigating the efficiency of piezotome-corticision in resolution of mandibular anterior teeth crowding [70]. The results of this study suggest that the overall treatment time needed to alleviate crowding in piezotome-corticision assisted and conventional orthodontics groups was not significantly different which is inconsistent with previous anecdotal studies that reported a drastic decrease in orthodontic treatment time [33, 36, 37, 51]. These studies have failed to compare the speed of tooth movement to a control sample. In a recent study by Shoreibah [59], the comparison was made between corticotomy facilitated and conventional orthodontics in 20 adult subjects with class I malocclusion and 3-5mm of lower anterior crowding treated by non-extraction. The treatment duration in the corticotomy facilitated and conventional orthodontics was 17 and 49 weeks, respectively. Our inclusion criteria were similar to the above mentioned study with the exception that we recruited subjects with mandibular anterior irregularity index of more than 5mm. The

total treatment duration for our study with more severely crowded cases was 118.4 and 98.5 days for the control and experimental groups respectively; similar to the treatment duration of 17 weeks with moderate crowding in the corticotomy group by Shoreibah et al. The mean treatment time to alignment for mandibular anterior teeth with moderate crowding (irregularity index <5mm) takes 89.5 days and 117.1 days for severely crowded cases in conventional orthodontics [70], which is consistent with our results.

We further analyzed the rate of tooth movement at every time point. The effect of corticotomies are limited to a maximum of 1-2 months in the canine model, suggesting that these effects in humans may be limited to 2-3 months, during which 4-6 mm of tooth movement might be expected to occur [2]. In a clinical investigation by Aboul-Ela, the rate of canine retraction was two times faster on the corticotomy side than on the control side during the first and second months and declined to 1.6 and 1.06 times in the third and fourth month, respectively [58]. The rate of tooth movement and duration of the RAP effect was less in our study compared to other studies. In our study, the rate of tooth movement was significantly increased, by 1.6 times higher in the experimental vs the control group, in the first 4 to 5 weeks after surgery. This rate peaked in the first 4-5 weeks and subsided thereafter to a rate similar to the control group. Perhaps, in instances where further orthodontic tooth movement is desired, an additional corticision procedure could be performed to maintain the higher rates of tooth movement for a longer period before the decline of RAP level. However, this difference in tooth movement was reported to be small between one and two corticotomy procedures [55].

Pain during orthodontic treatment is a major concern. In most orthodontic treatments, pain generally increases with time, according to measurements at 4 and 24 hours, and

then decreases to normal levels of sensation 7 days after treatment. A pain assessment of 40 to 50 on the 100-point VAS scale was shown 1 day after orthodontic treatment [77]. In a study by Kuroda et al. [83], VAS scores for screw placement with or without flap reflection peaked 1 hour after surgery when the average pain intensity reached 65.7 and 19.5, respectively. After 7 days, none of the screw only group reported pain, whereas approximately 10% of the patients with a screw after flap reported pain. In our study, the pain score in both groups peaked 12 hours after the first wire placement. However, the difference in the VAS score immediately, 1 hour, 12 hours, and 7 days after the first wire placement was not statistically significant between the two groups.

A direct comparison between this study and previous studies was limited by several factors, such as difference in study design, technique, and method used for measuring movement. In addition, there is a lack of moderate to high quality clinical trials on the subject [49]. This randomized clinical trial was designed based on a study by Pandis, investigating the efficiency of mandibular anterior crowding resolution in conventional orthodontics [70]. We followed the same wire sequence as Pandis' study to have a reference of comparison to a pre-existing one. In addition, close attention was given to minimize bias by diligent inclusion and exclusion criteria. However, in order to examine the true effect of the corticotomy procedure, more prospective clinical studies with increased sample size are required.

According to this study, combining a surgical procedure with routine orthodontics can be properly planned to take advantage of the RAP effect when a significant tooth movement is desired within one month after the surgical procedure. However, this window of opportunity seems to be very short and supposedly clinically insignificant. Although no

major adverse effects, discomfort, pain, and dissatisfaction were seen in our study or other studies [66-68, 59], it does not seem justified to increase the likelihood of the patient's infection, bleeding, and swelling for a short period of enhanced tooth movement. Furthermore, there are additional aspects of treatment with corticision that need to be considered which include the necessity of the clinician's familiarity with the technique and indications, the dictates of the patient's malocclusion, and finally the cost of a procedure that appears to have limited effect in enhancing the rate of tooth movement.

CHAPTER IV

CONCLUSION

1. There was no difference in the time required to correct mandibular anterior crowding between the piezotome-corticision assisted and conventional orthodontics.
2. The piezotome-corticision technique accelerated the rate of alignment of mandibular anterior teeth the first 4 to 5 weeks after the procedure.
3. The difference in the level of pain, ease, and satisfaction with the procedure seems insignificant between the piezotome-corticision assisted and conventional orthodontics.

SIGNIFICANCE OF RESULTS

The data from this study will not only help clinicians choose the appropriate modality of treatment for their patient but also provide a platform for future investigations in similar areas.

FUTURE DIRECTIONS

This research has significant implications in the fields of periodontics and orthodontics, and will serve as the groundwork for future innovations related to acceleration of orthodontic tooth movement.

REFERENCES

1. American Association of Orthodontists, 2007. How long will my treatment take? (<http://www.aaomembers.org>).
2. Buschang PH, Campbell PM, Ruso S. Accelerating tooth movement with corticotomies: is it possible and desirable? *Semin Orthod* 2012;18:286-294.
3. Norevall L.I, Forsgren S, Matsson L. Expression of neuropeptides (CGRP, substance P) during and after orthodontic tooth movement in the rat. *Eur J Orthod*, 1995. 17(4): 311-25.
4. Gameiro, G.H., et al. The influence of drugs and systemic factors on orthodontic tooth movement. *J Clin Orthod*, 2007. 41(2): 73-8.
5. Tyrovola J.B, Spyropoulos M.N. Effects of drugs and systemic factors on orthodontic treatment. *Quintessence Int*, 2001. 32(5): 365-71.
6. Lee, W.C. Experimental study of the effect of prostaglandin administration on tooth movement--with particular emphasis on the relationship to the method of PGE1 administration. *Am J Orthod Dentofacial Orthop*, 1990. 98(3): 231-41.
7. Verna C. Dalstra M, Melsen B. The rate and the type of orthodontic tooth movement is influenced by bone turnover in a rat model. *Eur J Orthod*, 2000. 22(4): 343-52.
8. Collins M.K. Sinclair P.M. The local use of vitamin D to increase the rate of orthodontic tooth movement. *Am J Orthod Dentofacial Orthop*, 1988. 94(4): 278-84.
9. Yamasaki K, Shibata Y, Fukuhara T. The effect of prostaglandins on experimental tooth movement in monkeys (*Macaca fuscata*). *J Dent Res*, 1982. 61(12): 1444-6.
10. Sekhavat A.R., et al. Effect of misoprostol, a prostaglandin E1 analog, on orthodontic tooth movement in rats. *Am J Orthod Dentofacial Orthop*, 2002. 122(5): 542-7.

11. Brudvik P, Rygh P. Root resorption after local injection of prostaglandin E2 during experimental tooth movement. *Eur J Orthod*, 1991. 13(4): 255-63.
12. Davidovitch Z, et al. Electric currents, bone remodeling, and orthodontic tooth movement. II. Increase in rate of tooth movement and periodontal cyclic nucleotide levels by combined force and electric current. *Am J Orthod*, 1980. 77(1): 33-47.
13. Davidovitch Z, et al. Electric currents, bone remodeling, and orthodontic tooth movement. I. The effect of electric currents on periodontal cyclic nucleotides. *Am J Orthod*, 1980. 77(1): 14-32.
14. Darendeliler M.A, Sinclair P.M, Kusy R.P. The effects of samarium-cobalt magnets and pulsed electromagnetic fields on tooth movement. *Am J Orthod Dentofacial Orthop*, 1995. 107(6): 578-88.
15. Kawasaki K, Shimizu N. Effects of low-energy laser irradiation on bone remodeling during experimental tooth movement in rats. *Lasers Surg Med*, 2000. 26(3): 282-91.
16. Nishimura M, Chiba M, Ohashi T, et al. Periodontal tissue activation by vibration: intermittent stimulation by resonance vibration accelerates experimental tooth movement in rats. *Am J Orthod Dentofacial Orthop*. 2008;133:572–583.
17. El-Bialy T, Lam B, Aldaghreer S, Sloan A. The effect of low intensity pulsed ultrasound in a 3D Ex-vivo Orthodontic Model. *J Dent*. 2011 Oct;39(10):693-9.
18. Liou E.J, Huang C.S. Rapid canine retraction through distraction of the periodontal ligament. *Am J Orthod Dentofacial Orthop*, 1998. 114(4): 372-82.
19. Ren A, Lv T, Kang N, Zhao B, Chen Y, Bai D. Rapid orthodontic tooth movement aided by alveolar surgery in beagles. *Am J Orthod Dentofacial Orthop*, 2007. 131(2): 160 e1-10.

20. Moon C.H, Wee J.U, Lee H.S, Intrusion of overerupted molars by corticotomy and orthodontic skeletal anchorage. *Angle Orthod*, 2007. 77(6): 1119-25.
21. Sebaoun J.D, et al. Alveolar osteotomy and rapid orthodontic treatments. *Orthod Fr*, 2007. 78(3): 217-25.
22. Kim S.J, et al. Effects of low-level laser therapy after Corticision on tooth movement and paradental remodeling. *Lasers Surg Med*, 2009. 41(7): 524-33.
23. Kim S.J, Park Y.G, Kang S.G. Effects of Corticision on paradental remodeling in orthodontic tooth movement. *Angle Orthod*, 2009. 79(2): 284-91.
24. Bell WH, Guerrero CA. Distraction Osteogenesis of the Facial Skeleton. DJ Ferguson, WM Wilcko, MT Wilcko. BC Decker 2007;199.
25. Fitzpatrick BN. Corticotomy. *Aust Dent J* 1980;25:255-58.
26. Bichlmayr A. Chirurgische Kieferorthopaedie und das Verhalten des Knochens und der Wurselspitzen nach derselben. *Dtsch Zahnaerztl Wschr* 1931; 34:835-42.
27. Generson RM, Porter JM, Zell A. Combined surgical and orthodontic management of anterior open bite using corticotomy. *J Oral Surg* 1978;36:216-9.
28. Gantes B, Rathbun E, Anholm M. Effects on the periodontium following corticotomy-facilitated orthodontics. Case reports. *J Periodontol* 1990;61:234-8.
29. Kole H. Surgical operations on the alveolar ridge to correct occlusal abnormalities. *Oral Surg Oral Med Oral Pathol*, 1959. 12(5): 515-29.
30. Kole H. Surgical operations on the alveolar ridge to correct occlusal abnormalities. *Oral Surg Oral Med Oral Pathol*, 1959. 12(4): 413-20.
31. Kole H. Surgical operations on the alveolar ridge to correct occlusal abnormalities. *Oral Surg Oral Med Oral Pathol*, 1959. 12(3): 277-88.

32. Suya H. Corticotomy in Orthodontics. In: Hosl E, Baldauf A, eds. Mechanical and Biological Basics in Orthodontic Therapy. Huthig Buch Verlag, 1991: 207-226.
33. Wilcko W.M, et al. Rapid orthodontics with alveolar reshaping: two case reports of decrowding. *Int J Periodontics Restorative Dent*, 2001. 21(1): 9-19.
34. Chung KR, Kim SH, Lee BS. Speedy surgical orthodontic treatment using temporary anchorage devices as an alternative to orthognathic surgery. *Am J Orthod Dentofacial Orthop* 2009;135:787-98.
35. Verna C, Melsen B. Tissue reaction to orthodontic tooth movement in different bone turnover conditions. *Orthod Craniofac Res* 2003;6:155-63.
36. Wilcko W, Wilcko T, Bouquot E, Ferguson DJ. Rapid orthodontics with alveolar reshaping: two case reports of decrowding. *Int J Periodontics Restorative Dent* 2001;21:9-19.
37. Wilcko WM, Ferguson DJ, Bouquot JE, Wilcko MT. Rapid orthodontic decrowding with alveolar augmentation: case report. *World J Orthod* 2003;4:197-205.
38. Bohl MV, Maltha JC, Von den Hoff JW, Kuijpers-Jagtman AM. Focal hyalinization during experimental tooth movement in beagle dogs. *Am J Orthod Dentofacial Orthop* 2004;125:615-23.
39. Frost H.M. The biology of fracture healing. An overview for clinicians. Part II. *Clin Orthop Relat Res*, 1989(248): 294-309.
40. Frost H.M. The biology of fracture healing. An overview for clinicians. Part I. *Clin Orthop Relat Res*, 1989(248): 283-93.
41. Frost H.M. The regional acceleratory phenomenon: a review. *Henry Ford Hosp Med J*, 1983. 31(1): 3-9.

42. Ferguson DJ, Wilcko W, Wilcko MT. Accelerating orthodontics by altering alveolar bone density. *Good Practice*, 2001. 2: p. 2-4.
43. Igarashi K, et al. Anchorage and retentive effects of a bisphosphonate (AHBuBP) on tooth movements in rats. *Am J Orthod Dentofacial Orthop*, 1994. 106(3): 279-89.
44. Baloul, S.S., et al., Mechanism of action and morphologic changes in the alveolar bone in response to selective alveolar decortication-facilitated tooth movement. *Am J Orthod Dentofacial Orthop* 2011;139(4): S83-101.
45. Teixeira, C.C., et al., Cytokine expression and accelerated tooth movement. *Journal of dental research* 2010;89(10): 1135-41.
46. Wang L, et al. Tissue responses in corticotomy- and osteotomy-assisted tooth movements in rats: histology and immunostaining. *Am J Orthod Dentofacial Orthop*, 2009. 136(6): 770 e1-11..
47. Bogoch E, et al. Healing of cancellous bone osteotomy in rabbits--Part I: Regulation of bone volume and the regional acceleratory phenomenon in normal bone. *J Orthop Res*, 1993. 11(2): 285-91.
48. Bogoch E, et al. Healing of cancellous bone osteotomy in rabbits--Part II: Local reversal of arthritis-induced osteopenia after osteotomy. *J Orthop Res*, 1993. 11(2): 292-8.
49. Long H, pyakurel U, Wang Y, Liao L, Zhou Y, Lai W. Interventions for accelerating orthodontic tooth movement A systematic review. *Angle Orthod*. 2013;83:164-171.
50. Converse JM, Horwitz SL. The surgical orthodontic approach to the treatment of dentofacial deformities. *Am J Orthod* 1969;55: 217-43.

51. Hajji SS. The influence of accelerated osteogenic response on mandibular decrowding (thesis). St Louis: St Louis University; 2000.
52. Wilcko T, Wilcko M. Accelerated Osteogenic Orthodontics Technique: A 1-Stage Surgically Facilitated Rapid Orthodontic Technique With Alveolar Augmentation. *J Oral Maxillofac Surg* 67:2149-2159, 2009.
53. Lino S, Sakoda S, Ito G. Acceleration of orthodontic tooth movement by alveolar corticotomy in the dog. *Am J Orthod Dentofacial Orthop* 2007;131: 448.e1-448.
54. Mostafa AY, Fayed MMS, Mehanni S. Comparison of corticotomy-facilitated vs standard tooth-movement techniques in dogs with miniscrews as anchor units. *Am J orthod Dentofacial Orthop* 2009;136,4:570-577.
55. Sanjideh P.A, et al. Tooth movements in foxhounds after one or two alveolar corticotomies. *Eur J Orthod*, 2010. 32(1): p. 106-13.
56. Cohen G, Campbell PM, Rossow PE, Buschang PH. Effects of increased surgical trauma on rates of tooth movement and apical root resorption in foxhound dogs. *Orthod Craniofac Res* 2010;13:179-190.
57. Fischer TJ. Orthodontic treatment acceleration with corticotomy-assisted exposure of palatally impacted canines. *Angle Orthod*. 2007;77:417–420.
58. Aboul-Ela SM, El-Beialy AR, El-Sayed KM, Selim EM, El- Mangoury NH, Mostafa YA. Miniscrew implant-supported maxillary canine retraction with and without corticotomy-facilitated orthodontics. *Am J Orthod Dentofacial Orthop*. 2011;139:252–259.

59. Shoreibah EA, Salama AE, Attia MS, Abu-Seida SMA. Corticotomy-facilitated Orthodontics in Adults Using a Further Modified Technique. *J Int Acad Periodontol* 2012 Oct;14(4): 97-104.
60. Park YG, Kang SG, Kim SJ. Accelerated tooth movement by Corticision as an osseous orthodontic paradigm. *Kinki Tokai Kyosei Shika Gakkai Gakujiyutsu Taikai, Sokai*. 2006;48:6.
61. Kerauola CJ, Martin IC, Allan W, et al. The effects of operator technique and bur design on temperature during osseous preparation for osteosynthesis self-tapping screws. *Oral Surg Oral Med Oral Pathol Oral Radiol Endod* 1999;88(2): 145-150.
62. Vercellotti T. Piezoelectric surgery in implantology: a case report—a new piezoelectric ridge expansion technique. *Int J Periodontics Restorative Dent*. 2000;20(4):358-365.
63. Robiony M, Polini F, Costa F, et al. Piezoelectric bone cutting in multipiece maxillary osteotomies. *J Oral Maxillofac Surg* 2004;62(6):759-761.
64. Vercellotti T, Nevins ML, Kim DM, et al. Osseous response following respective therapy with piezosurgery. *Int J Periodontics Restorative Dent* 2005;25(6):543-549.
65. Vercellotti T, Podesta A. Orthodontic microsurgery: a new surgically guided technique for dental movement. *Int J Periodontics Restorative Dent*. 2007;27(4):325-331.
66. Dibart S, Sebaoun JD, Surmenian J. Piezocision: A Minimally Invasive, Periodontally Accelerated Orthodontic Tooth Movement Procedure. *Compend Contin Educ Dent*. 2009 Jul-Aug;30(6):342-4, 346, 348-50.

67. Dibart S, Surmenian J, Sebaoun JD, Montesani L. Rapid Treatment of Class II Malocclusion with Piezocision: Two Case Reports. *Int J Perio Rest Dent*. 2010 Nov;30:486- 493.
68. Kesser EI, Dibart S. Piezocision-Assisted Invisalign Treatment. *Compend Contin Educ Dent*. 2011 Mar; 32(2): 46-8, 50-1.
69. Hernandez-Alfaro F, Guijarro-Martinez R. Endoscopically assisted tunnel approach for minimally invasive corticotomies: a preliminary report. *J Periodontol* 2012; 83:574-580.
70. Pandis N, Polychronopoulou A, Eliades T. Self-ligating vs conventional brackets in the treatment of mandibular crowding: A prospective clinical trial of treatment duration and dental effects. *Am J Orthod Dentofacial Orthop* 2007;132:208-15.
71. Fleming P, DiBiase AT, Sarri G, et al: A comparison of the efficiency of mandibular arch alignment with two preadjusted edgewise appliances. *Am J Orthod Dentofac Orthop* 135:597-602, 2009.
72. Little RM. The irregularity index: a quantitative score of mandibular anterior alignment. *Am J Orthod* 1975;68:554-63.
73. Fleming PS, DiBiase AT, Sarri G, Lee RT. Efficiency of mandibular arch alignment with 2 preadjusted edgewise appliances. *Am J Orthod Dentofacial Orthop* 2009;135:597-602.
74. Miles PG. SmartClip versus conventional twin brackets for initial alignment: is there a difference? *Aust Orthod J* 2005;21:123-7.

75. Tseng YC, Chen CM, Wang HC, Wang CH, Lee HE, Lee KT. Pain perception during miniplate-assisted orthodontic therapy. *Kaohsiung J Med Sci.* 2010 Nov;26(11):603-8.
76. Chen CM, Chang CS, Tseng YC, Hsu KR, Lee KT, Lee HE. The perception of pain following interdental microimplant treatment for skeletal anchorage: a retrospective study. *Odontology* 2011; 99:88–91.
77. Giannopoulou C, Dudic A, Kiliaridis S. Pain discomfort and crevicular fluid changes induced by orthodontic elastic separators in children. *J Pain* 2006;7:367–76.
78. Ngan P, Kess B, Wilson S. Perception of discomfort by patients undergoing orthodontic treatment. *Am J Orthod Dentofacial Orthop* 1989;96:47–53.
79. Scheurer PA, Firestone AR, Bürgin WB. Perception of pain as a result of orthodontic treatment with fixed appliances. *Eur J Orthod* 1996;18:349–57.
80. Oliver RG, Knapman YM. Attitudes to orthodontic treatment. *Br J Orthod* 1985;12:179- 88.
81. Bergius M, Berggren U, Kiliaridis S. Experience of pain during an orthodontic procedure. *Eur J Oral Sci* 2002;110:92-8.
82. Erdinc AM, Dincer B. Perception of pain during orthodontic treatment with fixed appliances. *Eur J Orthod* 2004;26:79-85.
83. Kuroda S, Sugawara Y, Deguchi T, Kyung HM, Takano-Yamamoto T. Clinical use of miniscrew implants as orthodontic anchorage: Success rates and postoperative discomfort . *Am J Orthod Dentofacial Orthop* 2007; 131:9-15.

84. Cassetta M, Di Carlo S, Giansanti M, Pompa V, Pompa G, Barbato E. The impact of osteotomy technique for corticotomy-assisted orthodontic treatment (CAOT) on oral health-related quality of life. *Eur Rev Med Pharmacol Sci* 2012;16:1735-1740.
85. Erdfelder E, Faul F, Buchner A. GPower: A general power analysis program. *Behavior Research Methods, Instruments, & Computers* 1996; 28:1-11.
86. Cohen J (1988). *Statistical power analysis for the behavioral sciences* (2nd edition). Hillsdale, NJ: Erlbaum.
87. Moher D, Hopewell S, Schulz KF, Montori V, Gøtzsche PC, Devereaux PJ, Elbourne D, Egger M, Altman DG. CONSORT 2010 Explanation and Elaboration: updated guidelines for reporting parallel group randomised trials. *Journal of Clinical Epidemiology* 63 (2010) e1-37.
88. Kehoe MJ, Cohen SM, Zarrinnia K, Cowan A. The effect of acetaminophen, ibuprofen, and misoprostol on prostaglandin E2 synthesis and the degree and rate of orthodontic tooth movement. *Angle Orthod* 1996; 66: 339-49.
89. Farnsworth D, Rossouw PE, Ceen RF, Buschang PH. Cortical bone thickness at common miniscrew implant placement sites. *Am J Orthod Dentofacial Orthop* 2011;139:495-503.
90. Bland J.M., Altman D.G. Statistics notes: Cronbach's alpha. *BMJ* 1997;314:572.

FIGURES

Figure 1. Consort flow diagram for patient participation.

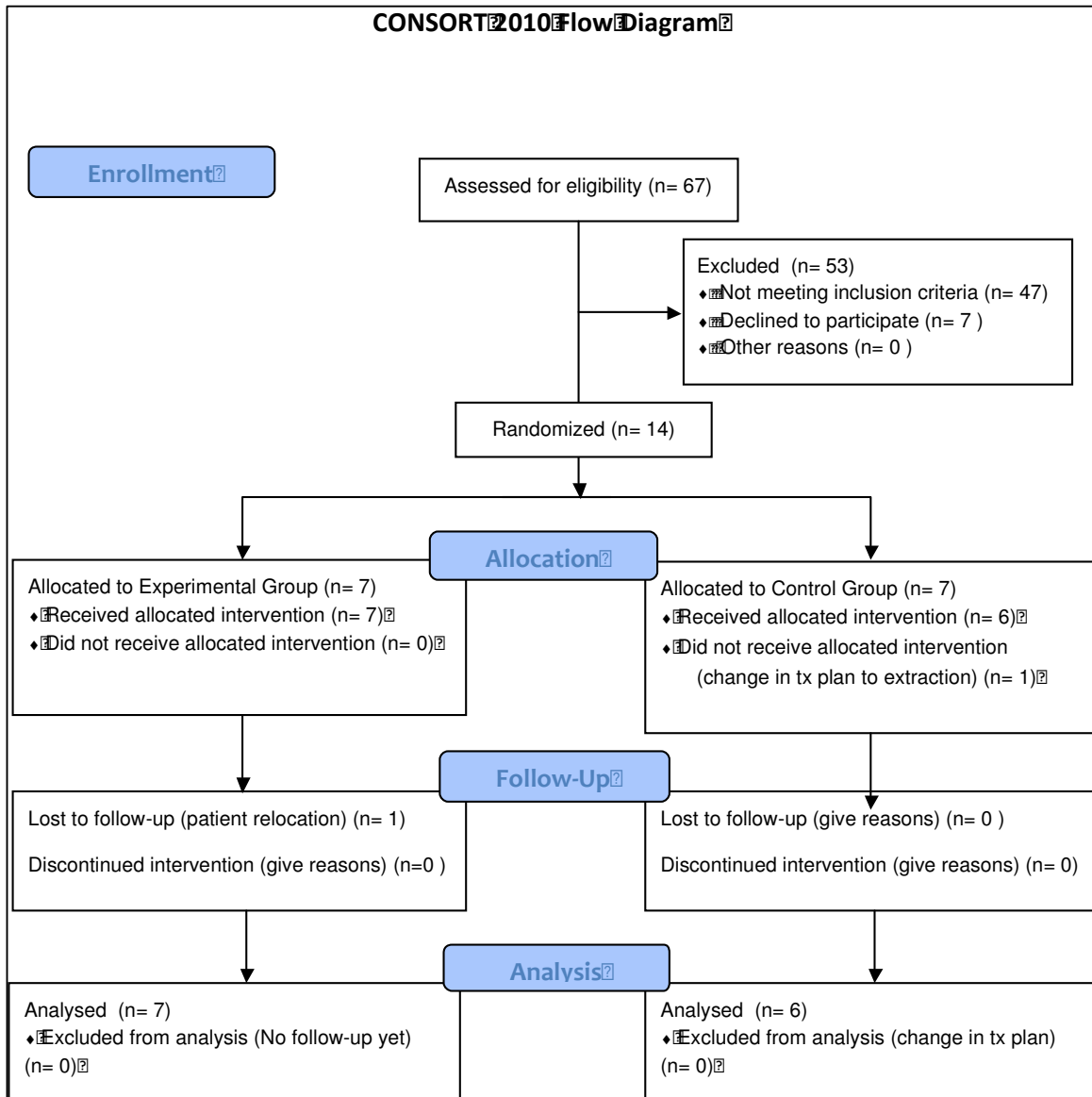

Figure 2. Occlusal views of mandibular arches of representative subjects in the experimental (top) and control (bottom) groups, before (left) and at the conclusion (right) of treatment.



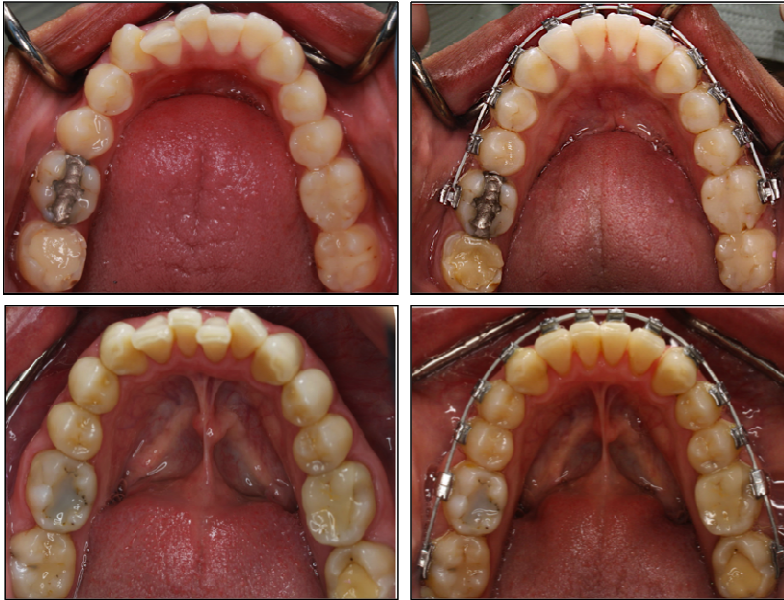

Figure 3. Graph of variation in treatment time and rate of the experimental and control groups

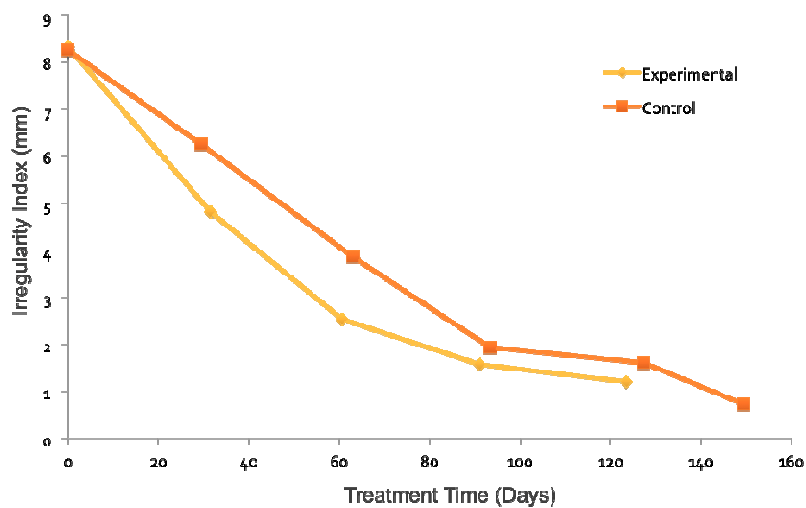

Figure 4. Pain scores in the control and experimental groups.



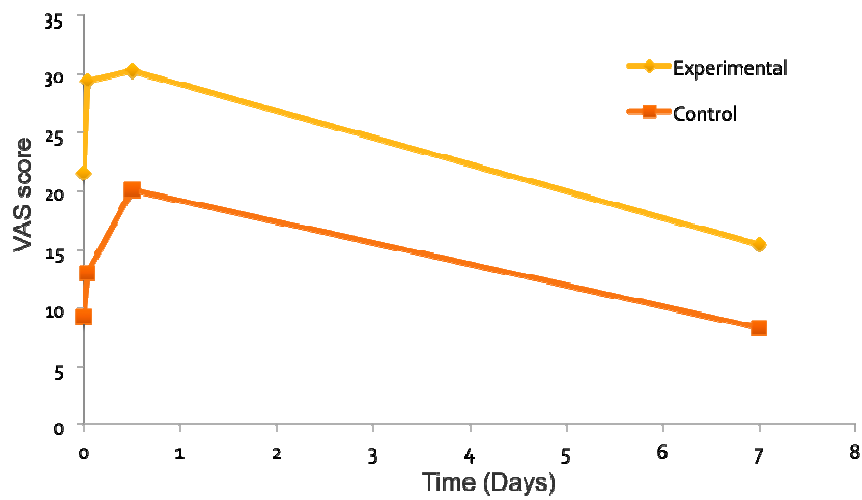

TABLES

Table I. Demographics and clinical characteristics of sample

Variable	Total (n=13) Mean	Control (n=6) Mean	SD	Experimental (n=7) Mean	SD
Age (mean)	28.72	26.35	7.73	29.12	12.15
Gender (mean)					
Male	5	3		2	
Female	8	3		5	
Crowding (irregularity index) (mm)	8.38	8.26	1.54	8.32	1.63

Table II. Mean treatment time to alignment by the experimental and control groups

	n	Mean time to alignment (days)	SD	P value*
Groups				NS (0.43)
Control	5	118.4	40.77	
Piezotome-corticision	4	98.5	30.38	

NS, Not Significant.

Table III. Alignment rate in the experimental and control groups.

Time points	T1-T0		T2-T1		T3-T2		T4-T3	
	Mean	SD	Mean	SD	Mean	SD	Mean	SD
Groups								
Control (6)	-0.068	0.025	-0.073	0.061	-0.068	0.059	-0.037	0.004
Piezotome-corticision (7)	-0.109	0.033	-0.061	0.032	-0.023	0.022	-0.025	0.002
P value	0.035*		0.537		0.057		0.8	

*P<0.05, significant.

NS, P>0.05, Not Significant.

Table IV. Pain scores in the experimental and control groups.

Pain Perception	VAS Score				P value
	Experimental (7)		Control (6)		
	Mean	SD	Mean	SD	
Immediately	21.53	25.68	9.23	13.14	NS (0.39)
1 hour	29.45	22.68	12.92	18.55	NS (0.11)
12 hours	30.28	23.26	20.11	24.25	NS (0.53)
7 days	15.38	19.02	8.31	11.82	NS (0.46)

NS, Not Significant.

Table V. Data from the second questionnaire.

Questions	Experimental(7)		Control (6)		VAS Score				P value
	Yes	No	Yes	No	Experimental (7) Mean	SD	Control (6) Mean	SD	
1. Did you take any pain medication?	5 71%	2 29%	4 66%	2 33%					
2. Are you satisfied with your treatment?					18.60	26.36	3.70	9.07	NS (0.23)
3. How easy was the procedure to you?					11.17	12.42	4.50	9.90	NS (0.23)
4. Would you undergo this procedure again?	6 86%	1 14%	5 84%	1 16%					
5. Would you recommend this procedure to a friend?	6 86%	1 14%	6 86%	1 14%					

NS, Not Significant.

APPENDICES

Appendix I. Medical Conditions that exclude subjects from the study:

1. Hyperparathyroidism
2. Osteoporosis
3. Hypoparathyroidism
4. Vitamin D deficiency
5. Osteomalacia
6. Subjects taking NSAID's
7. Subjects taking Bisphosphonates
8. Subjects taking Corticosteroids
9. Fibrous dysplasia
10. Paget's disease
11. Multiple Myeloma
12. Osteogenesis Imperfecta

13. Bone metastasis
14. Hyperthyroidism (Graves Disease)
15. Hypothyroidism (Hashimoto Thyroiditis)
16. Uncontrolled diabetes
17. Smoking
18. Subjects using Nicotine patch
19. Subjects taking Opioids
20. Subjects taking Estrogen supplements
21. Subjects taking growth hormone
22. Subjects taking Relaxin
23. Subjects taking Tacrolimus after organ transplant or for treating Ulcerative Colitis
24. Asthmatic controlled with corticosteroids
25. Autoimmune diseases treated with NSAID's or Corticosteroids
26. Subjects taking anti-coagulants
27. Subjects with compromised immune system

Appendix II. The first questionnaire

How much pain/discomfort did you have at the following time points?

1. Immediately after your first wire placement
2. 1 hour after your first wire placement
3. 12 hours after your first wire placement
4. 7 days after your first wire placement

Appendix III. The second questionnaire

1. Did you take any type of pain medication after your treatment? If yes, when?

Indicate which one of the following pain killers?

- ☐ Salicylate NSAIDs (Example: Aspirin, Diflunisal, etc.)
- ☐ Propionic NSAIDs (Example: Ibuprofen/Motrin/Advil, Naproxen, etc.)
- ☐ Aniline analgesic (Example: Acetaminophen/Tylenol)
- ☐ Opioids (Example: Codeine, Hydrocodone, Morphine, etc.)
- ☐ Combination drugs (Example: Vicodin/ Acetaminophen and Hydrocodone)
- ☐ Other

If other, please write the name of the medication below:

2. Are you satisfied with your treatment?

3. How easy was the procedure to you?

4. Would you undergo this procedure again?

5. Would you recommend this procedure to a friend?