

Targeted therapies for gastric cancer: failures and hopes from clinical trials

Maria Apicella^{1,*}, Simona Corso^{1,*} and Silvia Giordano¹

¹ Department of Oncology, University of Torino, Candiolo Cancer Institute-FPO, IRCCS, Candiolo, Torino, Italy

* These authors have contributed equally to the work

Correspondence to: Silvia Giordano, email: silvia.giordano@unito.it

Simona Corso, email: simona.corso@unito.it

Keywords: gastric cancer clinical trials, targeted therapies, HER2, tyrosine kinase receptors, immunotherapy

Received: November 16, 2016

Accepted: January 17, 2017

Published: January 26, 2017

ABSTRACT

Gastric cancer is the third leading cause of cancer mortality worldwide. As surgery is the only curative treatment strategy and conventional chemotherapy has shown limited efficacy -with a median overall survival of 10 months- new treatments are urgently needed. Trastuzumab and Ramucirumab (targeting HER2 and VEGFR2, respectively) are the only targeted therapies approved so far. Indeed, most Phase III clinical trials evaluating molecular drugs in gastric cancer failed. This review will retrace the relevant clinical trials with molecular therapies performed in gastric cancer patients, discussing the possible reasons for their failure and indicating new perspective for a real improvement of the treatment of this disease.

INTRODUCTION

Gastric cancer is the third leading cause of global cancer-related deaths worldwide [1], with approximately one million new cases diagnosed each year. In spite of the significant advances in surgical techniques, improvements in diagnosis and development of new chemotherapy protocols, the overall clinical outcome for patients with advanced gastric cancer is poor, with 5-20% 5-year survival and 10 months median overall survival (OS) [2]. Incidence is strongly influenced by ethnical and geographical factors, and it is higher in Eastern Asia, Eastern Europe, and South America, while North America and Africa show the lowest recorded rates [3]. About 80-90% of gastric carcinomas develop in a sporadic setting, the remaining 10% to 20% show familial cluster, and approximately 1-3% have a clear inherited genetic susceptibility [4].

Two main classifications are in use to define gastric adenocarcinomas. The WHO (World Health Organization) classification describes four histological subtypes (papillary, tubular, mucinous and poorly cohesive) while Lauren's classification identifies intestinal, diffuse, or mixed subtypes [5]. However, these two classifications do not have a prognostic value and cannot help guide the therapeutic approach. Very recently, two wide molecular classifications have been published (Table 1).

The Cancer Genome Atlas Group identified four major molecular subtypes [6]: i) the most frequent (around 50% of tumors) is characterized by chromosomal instability (CIN) and amplification of genes, mainly encoding tyrosine kinase receptors; ii) tumors with Microsatellite Instability (MSI, 22%), presenting a very high mutation rate and DNA methylation; iii) genomically stable (20%) tumors and iv) Epstein Barr Virus positive tumors (9%), characterized by DNA hypermethylation, high frequency of PIK3CA mutations and PDL1/PDL2 overexpression. Even if this classification has no prognostic value, as no survival difference was found among the four subgroups, it represents a milestone for the identification of new molecular targets and the design of new therapeutic approaches.

A new gastric cancer classification based on molecular characteristics was provided also by the Asian Cancer Research Group [7]. They also identified a MSI group, while the MSS (Microsatellite Stable) tumors were subdivided on the basis of evidence of epithelial-mesenchymal transition (EMT), presence of wild type TP53 or TP53 inactivation. Interestingly, these molecular subtypes were associated with clinical parameters. The MSS/EMT was characterized by the worst prognosis and a higher chance of recurrence, while the MSI subtype showed the best prognosis.

Altogether, these two classifications represent a critical forward step in our understanding of the

Table 1: Molecular Classifications of Gastric Cancer proposed by The Cancer Genome Atlas and the Asian Cancer Research Group.

TCGA (The Cancer Genome Atlas)		ACRG (Asian Cancer Research Group)	
SUBTYPES	MOLECULAR FEATURES	SUBTYPES	MOLECULAR FEATURES
EBV (9%)	-DNA hypermethylation -high frequency of PIK3CA mutations -PDL1/PDL2 overexpression	MSS/TP53+ (26%)	-frequent EBV positivity -intermediate mutation rate
MSI (22%)	-high mutation rate -DNA methylation	MSI (23%)	-high mutation rate
GS (20%)	-molecular alterations in cell adhesion/ cell migration pathways -ARID1 and BCOR mutations	EMT (15%)	-low mutation rate -loss of epithelial markers
CIN (50%)	- chromosomal instability (CIN) -amplification of genes (most encoding tyrosine kinase receptors)	MSS/TP53- (36%)	-TP53 mutations -genomic instability

EBV = Epstein Barr Virus; MSI = Micro Satellite Instable; MSS = Micro Satellite Stable; EMT = Epithelial Mesenchymal Transition; GS = Genomically Stable; CIN = Chromosomal Instability.

molecular basis of gastric cancer and can be crucial to develop rational molecular therapies to improve the outcome of these patients. For the moment, in fact, the main therapeutic options rely on surgery and the use of cytotoxic drugs such as platinum-based agents, irinotecan and taxanes. Differently from other tumors where many therapeutic options are available on the

basis of the molecular characteristics of the tumor, only two target therapies have been approved by FDA (*Food and Drug Administration, USA*) and European Union for advanced gastric cancer (Trastuzumab -October 2010- and Ramucirumab -December 2014) but most of the patients, at the moment, do not get a benefit from them.

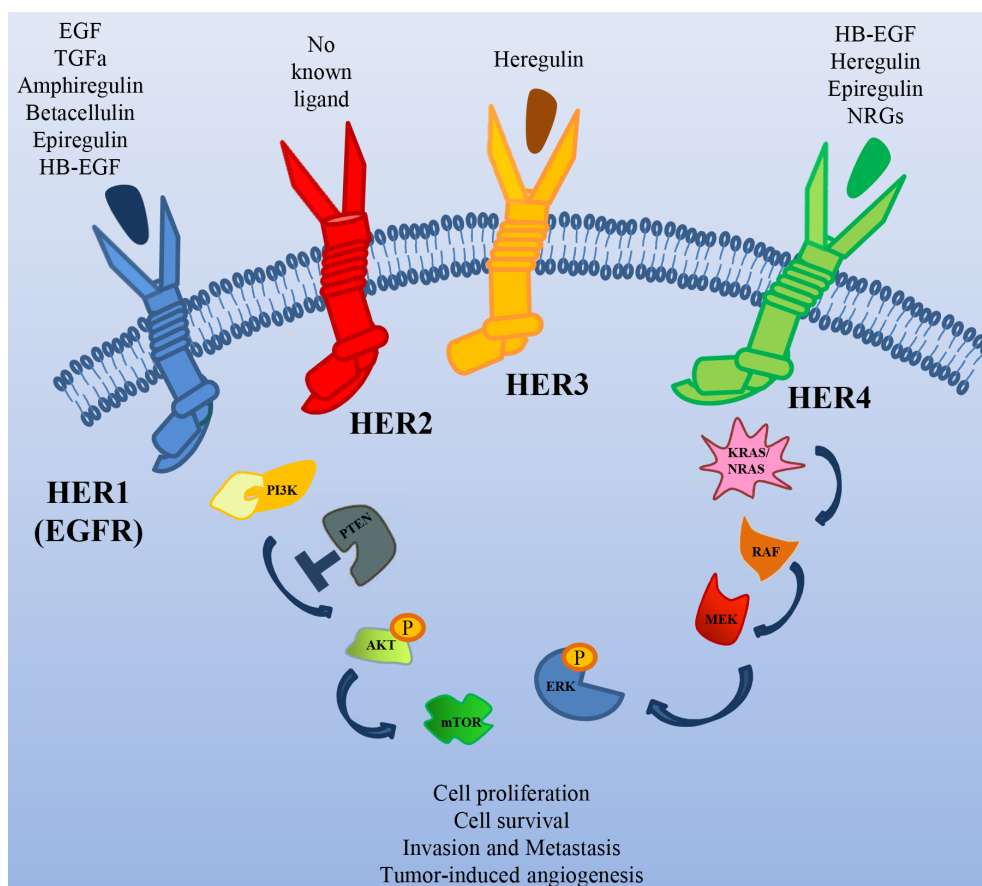

Figure 1: The HER family of Receptor Tyrosine Kinases. Schematic illustration of the receptors of this family, their ligands and their major downstream signal transducers.

HER2 IN GASTRIC CANCER

The HER2 receptor is a member of the Epidermal Growth Factor Receptor (EGFR) family, with the unique property of lacking a high affinity specific ligand (Figure 1). Its activation is due to its spontaneous homo/heterodimerization with the other EGFR family receptors, of which it is the preferred dimerization partner [8]. HER2 is amplified in different tumors, such as breast, pancreatic, colorectal and gastric cancer [9]. In particular, in breast and colon cancer, HER2 amplification correlates with response to anti-HER2 drugs [10].

Several studies showed HER2 overexpression and amplification in gastric cancer, but due to difference in the examination methods, the frequency of positivity is considerably different in the diverse studies, ranging from 6% to 30% [11-19]. Notably, gastric cancer frequently shows heterogeneity of the HER2 genotype and phenotype that can be partially responsible for testing inaccuracy [20]. *HER2* testing in gastric cancer reveals important differences compared to breast cancer: i) in breast, full membrane staining is mandatory for 2+/3+ evaluation, while in gastric cancer lateral or basal staining

is sufficient; ii) differently from breast cancer, gastric cancer often stains heterogeneously; thereof, a threshold of 10% positive cells was considered appropriate to assess HER2 status (30% for breast tumors). Despite this consensus, discordances are still present concerning the best criteria to determine HER2 positivity. In fact, while EMEA (European Medicines Agency) has recommended IHC (immunohistochemistry) as initial screening, with 3+ samples considered positive and 2+ positive if confirmed by FISH (Fluorescence in situ hybridization) analysis (Annex I. Summary of product characteristics. European Medicines Agency; 2010), FDA recommended selection of either 3+ or FISH+ patients. In light of the relatively high frequency of overexpression/amplification of HER2 in gastric cancer, preclinical and early phase clinical studies have been performed to evaluate the therapeutic potential of its targeting in this context [10, 21, 22]. Phase II trials [23, 24] provided the rationale for the ToGA study, evaluating Trastuzumab plus chemotherapy (capecitabine, cisplatin) versus chemotherapy alone in HER2+ advanced gastric/gastroesophageal patients [25] (Figure 2). The investigators analyzed patients through both IHC and FISH and randomized 594 HER2+ cases; less than

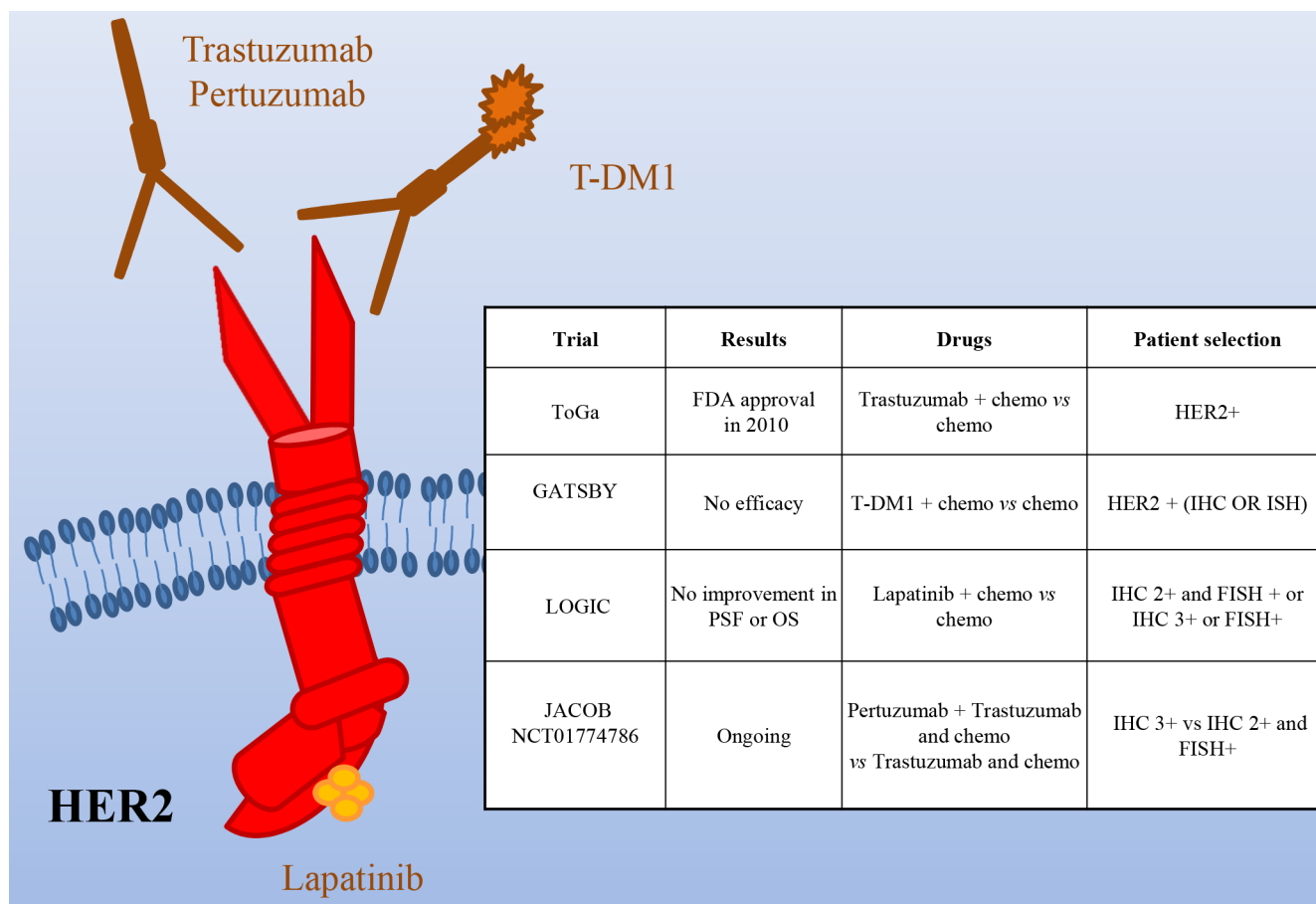

Figure 2: HER2 as a target in gastric cancer. Schematic illustration of the HER2 receptor and of the targeted drugs tested in clinical trials (the mAbs Pertuzumab and Trastuzumab -and its emtansine conjugated, T-DM1- and the dual HER1/HER2 small kinase inhibitor Lapatinib). The insert table shows the major trials targeting HER2. PFS = Progression Free Survival; OS = Overall Survival.

half of them were classified as FISH positive, IHC 3+. Overall survival, the primary endpoint of the study, was significantly longer in patients receiving Trastuzumab plus chemotherapy (13.8 months vs 11.1; HR: 0.74; 95% CI 0.60-0.91). Progression free survival (6.7 vs 5.5 months), overall response rate (47% vs 35%) and the duration of response (6.9 vs 4.8 months) were increased as well in patients receiving Trastuzumab. Subgroup analysis showed that OS was significantly extended in patients with higher HER2 expression (IHC 3+ or IHC 2+/FISH positive) treated with Trastuzumab (16 vs 11.8 months). Conversely, in 131 patients with low HER2 expression, the addition of Trastuzumab did not improve survival. Altogether these results suggest that Trastuzumab provides the best therapeutic benefit to strongly HER2+ patients. Similar results have been recently obtained in the non-interventional study HERMES [26].

Although the results of the ToGA trial led to the approval of Trastuzumab in HER2+ metastatic gastric patients, there are still open questions. It is not clear if the addition of Trastuzumab to standard chemotherapy is effective in the adjuvant setting after previous gastrectomy as the 133 patients falling in this category did not show statistical improvement when treated with Trastuzumab. It is not clear as well if patients with locally advanced disease could benefit from this therapy, as only 20 of them were analyzed and no improvement was observed upon Trastuzumab. Finally, no stratification was done according to the site of gastric origin or the pathology of the disease, so it is unclear if these factors have predictive value. In light of the new knowledge, it will be interesting to evaluate if patients with HER2 amplification of the EBV subtype behave as those of the CIN subtype and if patients with HER2 mutations, found mainly in the MSI subtype, are also responsive to the treatment.

Another open question is the opportunity to continue Trastuzumab in second line therapy beyond progression. To evaluate this point in gastric cancer patients a study was retrospectively performed in patients progressed after first-line Trastuzumab-based chemotherapy [27]. Thirty two HER2+ gastric cancer patients (IHC 3+ or IHC 2+/FISH+) received fluoropyrimidine-, platinum- and Trastuzumab-containing regimens as first-line therapy and irinotecan or taxanes with or without Trastuzumab as second-line therapy. No significant difference in PFS (median, 3.6 vs. 2.8 months) and OS (median, 9.5 vs. 7.6 months) was observed between the two cohorts, while marginal improvements in PFS (median, 4.4 vs. 2.1 months) and OS (median, 7.8 vs. 6.7 months) were observed when confined to the IHC 3+ subgroup. Larger prospective trials are required to definitely prove that continuing Trastuzumab monotherapy until disease progression could extend overall survival in these patients.

Recently, T-DM1, which combines Trastuzumab with the anti-microtubule agent emtansine, has been approved for HER2+ breast cancer. Preclinical works

have shown that T-DM1 is active in gastric cancer models [28, 29]. Unfortunately, a randomized, open-label, phase II/III study of T-DM1 versus a taxane in patients with previously treated HER2+ locally advanced or metastatic gastroesophageal tumors (GATSBY) did not show efficacy benefit over taxanes [30]. The reasons of this negative result are not clear. As expected, T-DM1 performed better in HER2 IHC3+ patients than in negative ones. However, almost no difference in outcome was observed in patients previously treated with HER2-targeted therapies vs. naïve patients. Thus, it is unlikely that a problem of resistance due to previous treatments can justify the negative results. A possible explanation is that systemic chemotherapy plus Trastuzumab performs better than T-DM1 because the former can take care also of low-level/HER2- clones. Alternatively, or in addition, as it up to 35% of gastric tumors lost their HER2+ status after I line therapy, a decreased level of HER2 could impair the activity of T-DM1 but not that of taxanes. Lapatinib is a dual EGFR/HER2 small kinase inhibitor approved for treatment of HER2+, locally advanced or metastatic breast cancer [31]. The Southwest Oncology Group performed a phase II trial of Lapatinib as first line therapy in patients with advanced or metastatic gastric cancer [32]. The study (47 patients not selected for HER2 amplification) showed only a modest single-agent activity. The LOGIC trial, a double-blinded study, investigated Lapatinib in combination with capecitabine plus oxaliplatin in HER2+ advanced or metastatic first line gastroesophageal carcinoma patients [33]. The addition of Lapatinib did not significantly increase OS. A phase III study (TyTAN) was performed in HER2 amplified advanced gastric cancer Asian patients, treated with paclitaxel alone or in association with Lapatinib in second line [34]. Median OS was 11.0 months with Lapatinib plus paclitaxel versus 8.9 months with paclitaxel alone ($P = 0.1044$), with no significant difference in median PFS (5.4 vs 4.4 months) or TTP (5.5 vs 4.4 months). Better efficacy with Lapatinib plus paclitaxel was demonstrated in IHC 3+ patients. Overall, Lapatinib plus paclitaxel demonstrated activity in second-line treatment but did not significantly improve OS. Very recently, Lorenzen et al. conducted a phase II trial in which 37 pts were randomized to Lapatinib plus capecitabine or capecitabine alone but the study was closed prematurely for futility [35]. Overall, these studies suggest that Lapatinib, as single targeted therapy, is poorly active in gastric cancer. One possible explanation for the different effect of Trastuzumab and Lapatinib in gastric cancer patients might rely on the contribution of antibody-dependent cell-mediated cytotoxicity (ADCC), lacking in the small molecule therapeutic approach. Further studies are needed to evaluate if, as shown in preclinical setting [36], it synergizes with Trastuzumab.

Pertuzumab is a HER2 monoclonal antibody that interferes with HER2 heterodimerization with other EGFR family members. As it is effective in HER2+ breast

cancer patients in combination with Trastuzumab [37], a phase III trial (JACOB) is ongoing, in which HER2+ metastatic gastric cancer patients will receive Pertuzumab or placebo, in combination with Trastuzumab and chemotherapy. Randomization will be stratified by region, prior gastrectomy, and HER2-positivity (IHC 3+ vs IHC 2+ and ISH+ [in situ hybridization]).

Altogether, these results suggest that HER2 is a good target in gastric cancer even though the criteria to select patients that could benefit from therapy should be better defined. As suggested by Gomez-Martin and colleagues, it is likely that a real “addiction” of cancer cells to HER2 and response to anti-HER2 therapies require a level of amplification of around 10 copies, with a better response in patients showing higher levels of amplification [38]. Moreover, it has yet to be defined which is the best therapeutic strategy as the response to anti-HER2 drugs is somehow “organ specific”; in fact, while Trastuzumab is effective in monotherapy in breast cancer, this is not true in HER2-amplified colon cancer, as demonstrated in Patient-Derived Xenografts (PDXs) preclinical models [39]. However, treatment against HER2 proved to be effective in colorectal cancer patients by using the combination of Trastuzumab and Lapatinib [40]. It will thus be important

to determine the best therapeutic approach in gastric patients.

EPIDERMAL GROWTH FACTOR RECEPTOR

The Epidermal Growth Factor Receptor is amplified in around 5% of gastric cancers, characterized by poor prognosis [6]. Two phase III studies have investigated the efficacy of Cetuximab in association with chemotherapy (Figure 3). The EXPAND trial, evaluating capecitabine and cisplatin with or without Cetuximab in patients with previously untreated tumors, did not observe any benefit with the addition of Cetuximab [41]. The REAL3 trial, studying epirubicin, oxaliplatin and capecitabine with or without Panitumumab in first line reached similar results [42]. The major problem of these two studies is that no patient selection was done on the basis of EGFR amplification/overexpression. This renders the results quite questionable. In fact, while in colon cancer the EGFR status is not usually analyzed as the wild type receptor activity is considered critical for tumor growth, no such data are available in gastric cancer. Experimental data, indeed, have shown a positive correlation between

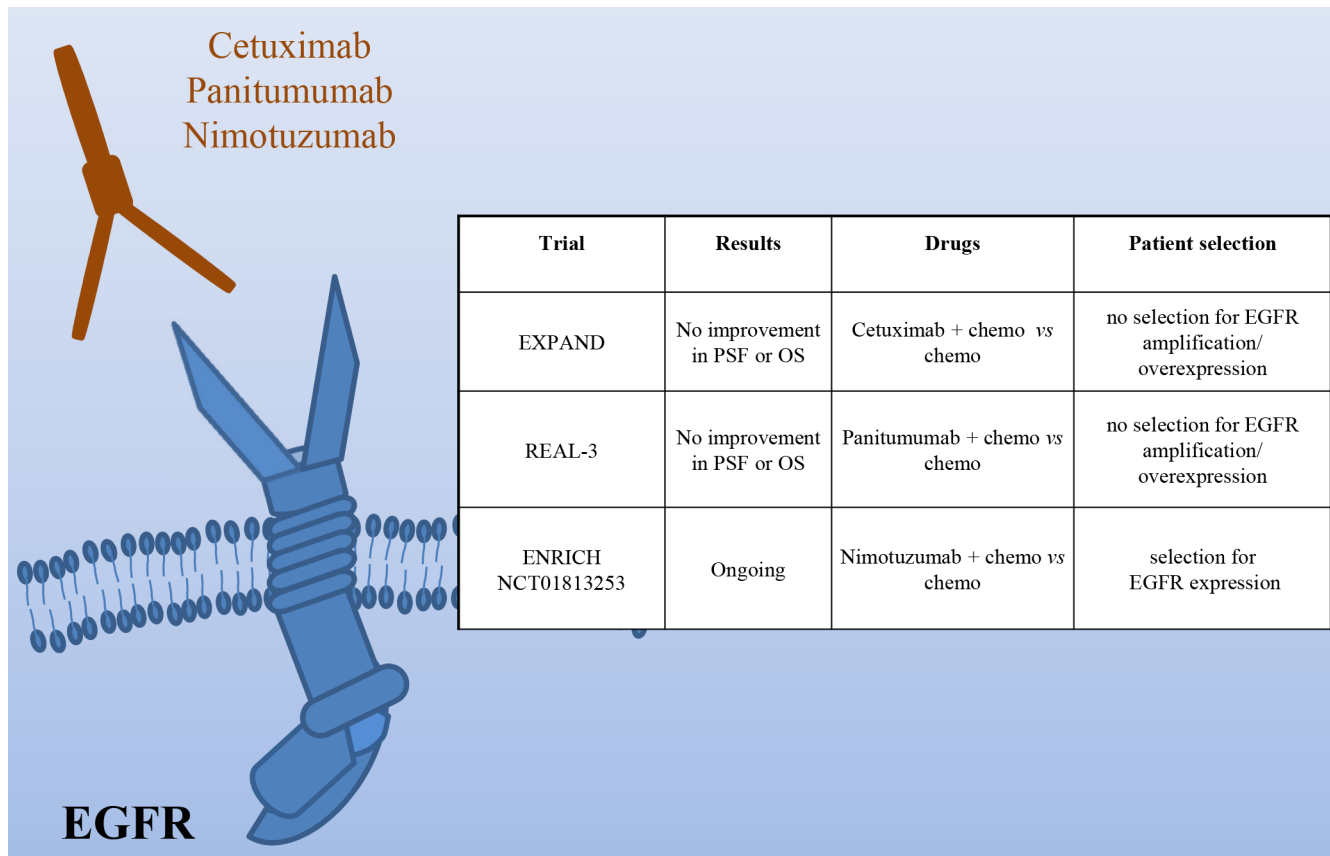

Figure 3: HER1 (EGFR) as a target in gastric cancer. Schematic illustration of the EGFR receptor and of the targeted drugs tested in clinical trials (the mAbs Cetuximab, Panitumumab and Nimotuzumab). The insert table shows the major trials targeting EGFR. PFS = Progression Free Survival; OS = Overall Survival.

Cetuximab response and EGFR high expression/amplification [43]. On this line are the results of a phase II trial assessing Cetuximab plus oxaliplatin/leucovorin/5-fluorouracil, showing an association between higher EGFR copy number (≥ 4) and OS [44]. In addition, trials of novel EGFR agents are ongoing. Of note, the phase III ENRICH trial of irinotecan with or without Nimotuzumab in preselected patients with high EGFR expression.

Overall, before disregarding EGFR as a possible target in gastric cancer, we should carefully identify patients with EGFR pathway activation and evaluate the effect of inhibition of this receptor in this context.

HEPATOCTE GROWTH FACTOR/HEPATOCTE GROWTH FACTOR RECEPTOR

The most frequent genetic alteration of the Hepatocyte Growth Factor Receptor (encoded by the MET gene) is gene amplification, which is associated with shorter survival [45, 46].

In the last years, several drugs targeting the MET/HGF axis have been developed, including monoclonal

antibodies (directed against either HGF or MET) and MET small kinase inhibitors (Figure 4). On the basis of a Phase II trial showing a survival advantage from the addition of the anti-HGF antibody Rilotumumab to chemotherapy, two phase III clinical trials were started (RILOMET-1 and RILOMET-2). Unfortunately, both the studies have been prematurely closed, due to an increase in the number of deaths in the Rilotumumab arms [47, 48]. Onartuzumab, a MET antibody, was evaluated in the phase III METGastric trial, in combination with mFOLFOX6 (modified Folinic Acid (Leucovorin)-Fluorouracil-Oxaliplatin 6), in HER2-/MET+ gastric cancer patients. As preliminary results revealed a higher rate of serious toxicities in the experimental arm, in particular in high MET patients, the trial was stopped [49]. Negative results were obtained also in a phase II trial with the multikinase MET inhibitor Foretinib, in molecularly unselected metastatic patients [50]. In spite of the encouraging pre-clinical data, the results of most of the trials targeting MET in gastric cancer are very disappointing, raising doubts about the utility of targeting this oncogene in gastric cancer. It is actually possible that MET is not a good target in this context. However, there were scattered reports of complete and exceptionally durable responses

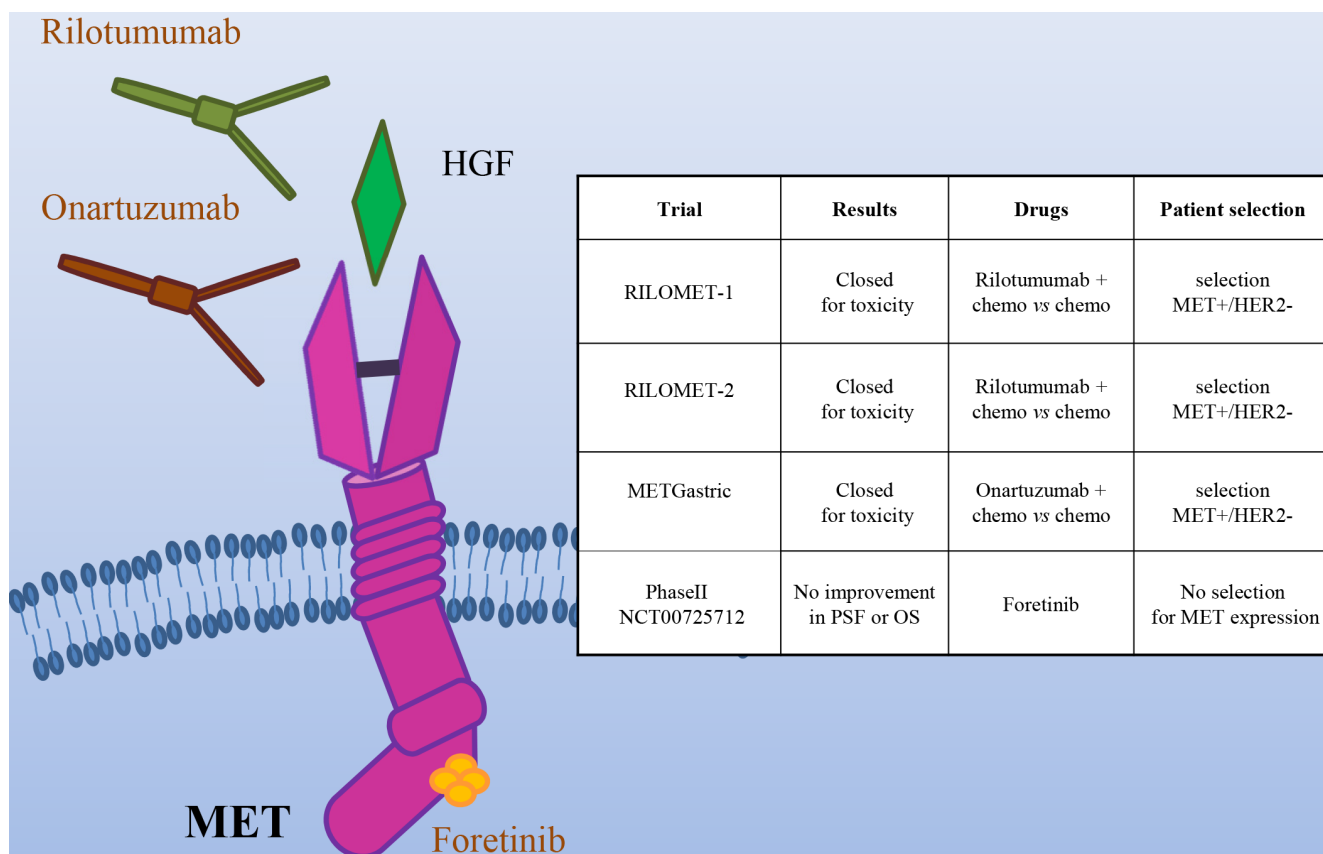

Figure 4: The MET/HGF pathway as a target in gastric cancer. Schematic illustration of the MET tyrosine kinase receptor, its ligand HGF and the targeted drugs tested in clinical trials (the HGF mAb Rilotumumab, the MET mAb Onartuzumab and the multikinase small kinase inhibitor Foretinib). The insert table shows the major trials targeting the MET/HGF pathway. PFS = Progression Free Survival; OS = Overall Survival.

in gastric cancer patients treated with anti-MET antibodies [51] or small molecules [52]. In particular, positive results were reported from a Phase I Trial with the MET specific small molecule AMG 337 (NCT01253707). Among 10 patients bearing MET-amplified gastric and esophageal cancers, one experienced a durable complete response (100 weeks), and four displayed a partial response [52]. One possible explanation for the trial failures so far could be that these trials have not appropriately selected the patients that could benefit from the therapy. The MET gene is amplified in not more than 4% of gastric cancer [6]; moreover, experimental data have shown that tumor cells become “addicted” to MET (and thus responsive to its inhibition) when they have at least 8 gene copies [53]. However, in the studies performed in MET+ patients, the selection has usually been conducted on the basis of immunohistochemistry, that does not discriminate between overexpression and amplification. Notably, MET overexpression in the absence of amplification (e.g. as a consequence of hypoxia [54]) is extremely frequent in cancers. Other possible causes of primary resistance to

anti MET drugs in gastric cancer are i) coamplification of different driver oncogenes, a phenomenon that was recently reported to frequently occur in gastro-esophageal cancer and ii) the extensive heterogeneity in MET gene amplification among distinct tumor lesions within the same patient [55]. If this is true, the success of a clinical trial with anti-MET compounds would require a much stringent selection of the patients, based on genomic data on the levels of MET amplification, possibly integrated by comprehensive molecular analysis; moreover, since the molecular profiling of a single-lesion biopsy may be insufficient to guide targeted therapy selection, liquid biopsy strategies might help to better select patients that could really benefit from MET targeted therapies. Finally, very recently, exon 14 skip mutations of MET have been found to confer high sensitivity to MET inhibitors [56, 57]. As such mutations have been identified also in gastric cancer patients [58], it will be very important to evaluate their sensitivity to MET inhibitors. More work is thus required to better identify potentially responsive patients and to evaluate the most effective inhibitors.

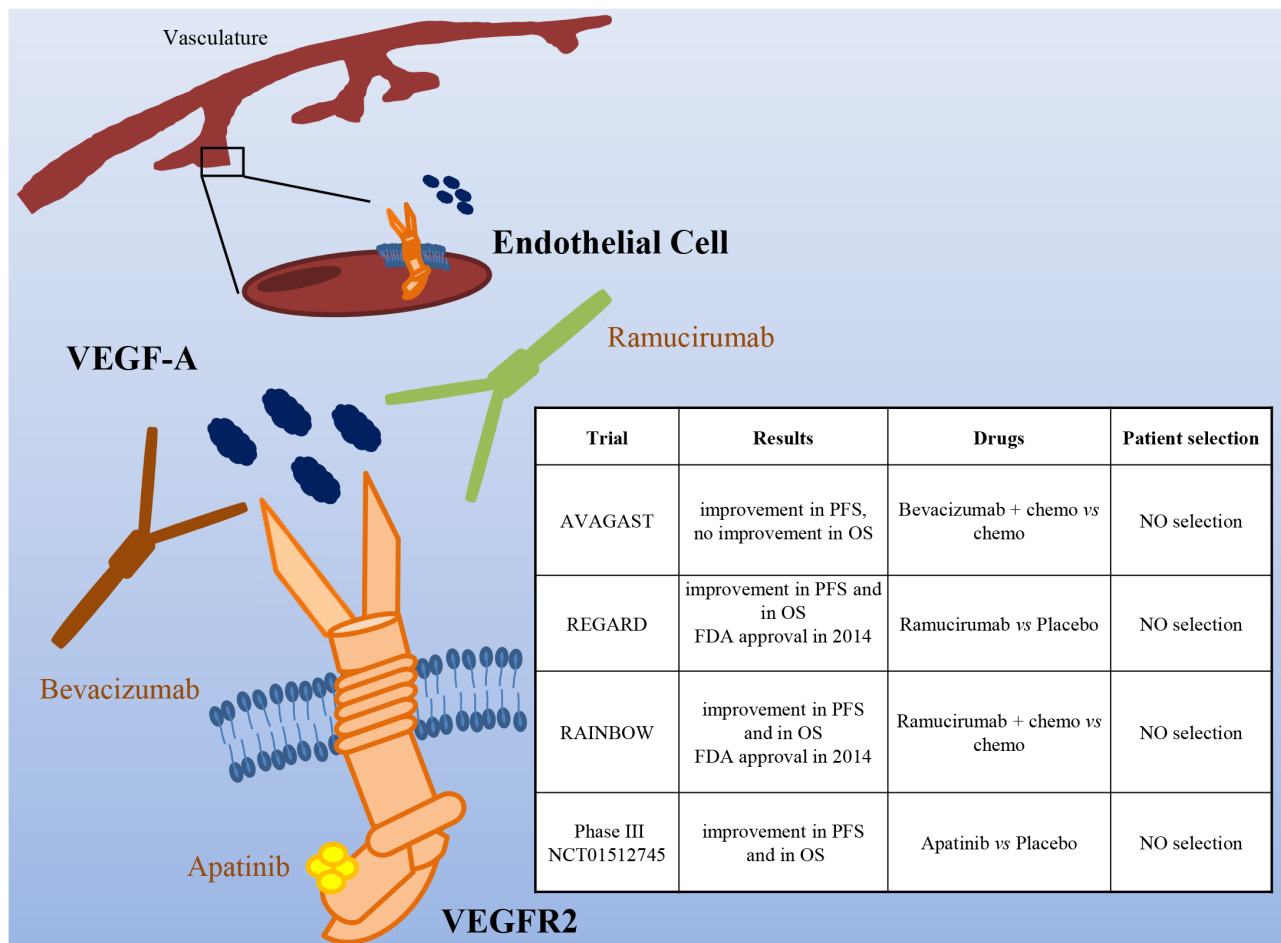

Figure 5: The VEGF/VEGFR pathway as a target in gastric cancer. Schematic illustration of VEGFR2 (expressed mainly on endothelial cells), its ligand VEGF-A, and targeted drugs tested in clinical trials (the VEGF-A mAb Bevacizumab, the VEGFR2 mAb Ramucirumab and the VEGFR2 small kinase inhibitor Apatinib). The insert table shows the major trials targeting the VEGF/VEGFR pathway. PFS = Progression Free Survival; OS = Overall Survival.

VASCULAR ENDOTHELIAL GROWTH FACTOR/VASCULAR ENDOTHELIAL GROWTH FACTOR RECEPTOR

VEGF/VEGFR2-dependent signaling plays an important role in tumor angiogenesis. Even though at the moment there is no predictive factor for selection of patients that could benefit from this therapy, it has been reported that in gastric cancer VEGF expression and serum levels correlate with more advanced stage disease and poor outcome [59]. Moreover, preclinical data have shown that VEGFR2 inhibition impaired tumor growth and angiogenesis in gastric cancer animal models [60].

Based on promising results of two phase II studies [61, 62], a phase III trial comparing chemotherapy with or without Bevacizumab (a VEGF-A mAb) in first line gastric cancer patients was conducted [63] (Figure 5). The results showed a significant improvement in PFS (6.7 vs 5.3 months) and overall RR (46 vs 37.4%), even though the primary endpoint (OS) was not reached. Moreover, the study showed important differences between Western and Asian patients, the formers benefitting most from the anti-angiogenic therapy.

Very recently, two Phase III studies evaluated the role of Ramucirumab, a VEGFR-2 mAb interfering with VEGFs binding to their receptor. The REGARD study evaluated Ramucirumab as second line therapy after disease progression on a first line chemotherapy regimen, in patients with advanced, unresectable gastroesophageal tumors [64]. Median overall survival was 5.2 months in the Ramucirumab group and 3.8 months in the placebo group ($P = 0.047$). A longer PFS (2.1 months for Ramucirumab vs. 1.3 for placebo) was also reported. Overall, this study identified Ramucirumab as the first biological treatment given as a single drug showing survival benefits in patients with advanced gastro-esophageal adenocarcinomas progressed after first-line chemotherapy. A second phase III study (RAINBOW) investigated the same antibody in association with paclitaxel, as second line treatment in patients with metastatic gastric cancer who progressed after a first line chemotherapy [65]. Overall survival was significantly longer in the Ramucirumab plus paclitaxel group than in the placebo group (9.6 vs. 7.4 months). Furthermore, Ramucirumab plus paclitaxel significantly delayed disease progression (PFS 4.4 vs. 2.9 months) and increased response rate (28% vs. 16%). Based on these results, Ramucirumab has been approved by FDA and the European Commission either as a single agent or in association with paclitaxel in patients with advanced or metastatic gastric and gastroesophageal junction cancer after progression on fluoropyrimidine or platinum containing regimens.

In contrast to the refractory setting, the addition of Ramucirumab was not superior to chemotherapy alone in the first-line setting. Yoon and colleagues, in fact, performed a phase II trial, where 168 patients

were randomized to mFOLFOX6 plus Ramucirumab or placebo [66]. Although patients in the investigational arm experienced a higher disease control rate (85% vs. 67%), no difference was observed in PFS (6.4 vs. 6.7 months) and OS (11.7 vs. 11.5 months).

Among the antiangiogenic agents under investigation in gastric cancer is Apatinib, an oral VEGFR-2 inhibitor. In a phase III trial, patients progressed on second line therapy were randomized to Apatinib or placebo. Median OS (140 days with placebo vs. 195 days with Apatinib) and PFS (53 vs. 78 days) were significantly improved [67].

Although anti-angiogenic therapies have obtained successful results in big trials such as REGARD and RAINBOW, at the moment, for this kind of therapy, there are no biomarker predictors of response. It is thus impossible to select patients with higher probability of response to treatment. The TCGA classification showed that the CIN and Genomically Stable subtypes were associated with VEGF-A gene amplification and elevated expression of angiogenesis-related pathways, respectively. Even though these data are now not sufficient to influence the therapeutic strategies, they can give hints to select patients.

Another consideration stemming from the performed studies is that drugs directed against VEGFR-2 seem to be more effective than those targeting VEGF-A. The reason of this behavior is not clear but it is possible that during tumor evolution neoplastic cells change the expression of the VEGF ligands, thus decreasing the response to VEGF-A targeting drugs.

OTHER TARGETS

The Fibroblast Growth Factor 2 receptor tyrosine kinase (FGFR-2) is amplified in around 10% of gastric tumors, mainly of the CIN subtype [6] and its amplification is associated with lymphatic invasion and worse prognosis [68]. As preclinical data suggest that FGFR2-amplified gastric cancers respond to targeted inhibitors [69], clinical trials where patients selected for FGFR2 amplification or polysomy are treated with inhibitors such as Dovitinib (NCT01719549) or AZD4547 (NCT01457846) are ongoing.

The PI3K/AKT/mTOR pathway is very frequently altered in human tumors and its activation often sustains resistance to targeted therapies. Mutations of PIK3CA (the PI3K encoding gene) are present in 24% of gastric cancers, being particularly frequent in the EBV and the MSI subtypes (72% and 42%, respectively [6]). Moreover, mutations of PTEN, a negative controller of the PI3K/AKT pathway, are present in 11% of the tumors, more frequently in the MSI subtype. Even though the activation of this pathway is frequent in gastric tumors, a phase III study evaluating the mTOR (a downstream effector of the pathway) inhibitor Everolimus on patients with advanced



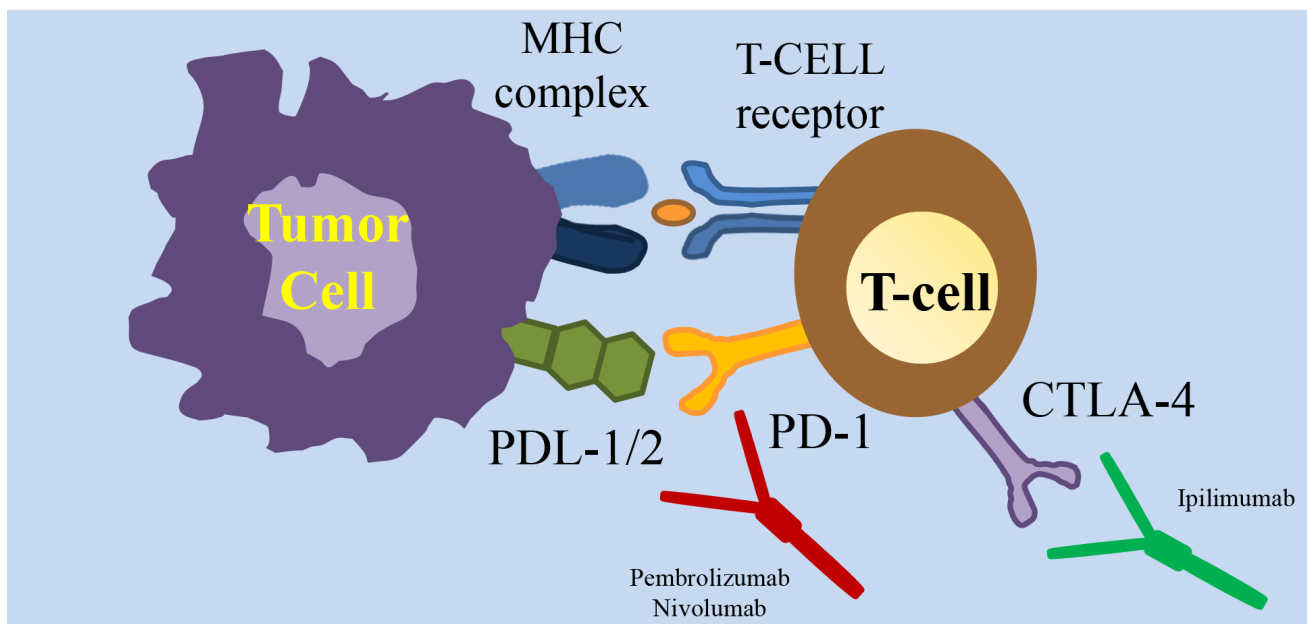

Trial	Results	Drugs	Patient selection
Phase I KEYNOTE-012 NCT01848834	Ongoing	Pembrolizumab	Selection for PD-L1 status
Phase II MK-3475-059/KEYNOTE-059 NCT02335411	Ongoing	Pembrolizumab as monotherapy or in combination with chemo	Selection for PD-L1 status in one cohort
Phase III MK-3475-059/KEYNOTE-061 NCT02370498	Ongoing	Pembrolizumab Versus Paclitaxel	NO selection for PD-L1 status
Phase III MK-3475-059/KEYNOTE-062 NCT02494583	Ongoing	Pembrolizumab versus Pembrolizumab plus dual chemo, or versus placebo plus dual chemo	Selection for PD-L1 status
Phase IB/II NTC02901301/ NTC02689284	Ongoing	Pembrolizumab plus antiHER2 agents	Selection for HER2 positivity, NO selection for PD-L1 status
Phase III NTC02267343	Ongoing	Nivolumab	NO selection for PD-L1 status
Phase III CheckMate649 NCT02872116	Ongoing	Nivolumab plus Ipilimumab versus chemo	Selection for PD-L1 status

Figure 6: Immune checkpoint inhibitory pathways as targets in gastric cancer. Schematic illustration of molecules expressed in tumor cells (left part) and T lymphocytes (right part) involved in the immune checkpoint inhibitory pathway and of the targeted drugs (the PD-1 mAbs Pembrolizumab and Nivolumab, the CTLA-4 mAb Ipilimumab). The insert table shows the major trials targeting this pathway.

gastric cancer failed to show improved survival [70]. Similarly, a phase II study of MK-2206, an allosteric inhibitor of AKT, gave negative results [71]. Notably, in neither study enrolled patients were selected for PI3K pathway activation.

Altogether, the results of these trials are not conclusive as treatment was not performed in patients selected to display mutations of target genes and activation of the pathway. More accurate studies are thus required to better understand if PI3K/AKT/mTOR are indeed “drivers” in some gastric cancer and to define the most efficient drugs.

IMMUNOTHERAPY

Several studies have shown that immunotherapy, reactivating the immune system against tumor cells, could provide a therapeutic advantage in many cancer types [72, 73]. Years ago, some studies proved that potentiating the immune system with cancer vaccines could provide a significant benefit in the adjuvant setting in gastric cancer [74]. Further studies showed the therapeutic potential of adoptive cell therapy with either tumor infiltrating lymphocytes or dendritic cells [75-77]. However, at present, the most promising strategy is immune checkpoint inhibition (Figure 6). Immune checkpoints (involving PD-1 and CTLA-4) are inhibitory pathways crucial for maintaining self-tolerance. PD-1 is a checkpoint protein on T cells that prevents them from attacking cells expressing the PDL1/2 ligands. Monoclonal antibodies that target either PD-1 or PD-L1 can abrogate this checkpoint inhibition, thus boosting the immune response against cancer cells (reviewed in [78]). CTLA-4 (Cytotoxic T-Lymphocyte-Associated protein 4, also called CD152) is constitutively expressed on Treg cells and upregulated in conventional T cells after activation. When bound to CD80 or CD86 it contributes to T lymphocyte inhibitory function [79, 80]. Inactivation of these inhibitory checkpoints helps cancer cells to maintain an immunosuppressive microenvironment. Studies performed in other tumor types have shown a remarkable efficacy of drugs targeting these pathways such as Pembrolizumab, Nivolumab (PD-1 mAbs), Avelumab (PDL-1 mAb) and Ipilimumab (CTLA-4 mAb) (reviewed in [81]). Very recently, these drugs have been explored in the context of gastric cancer as well. The phase I KEYNOTE-012 trial investigated Pembrolizumab in heavily pretreated patients with either recurrent or metastatic tumors of the stomach or the gastro-esophageal junction [82]. Only patients with PD-L1 positive tumors were enrolled; PD-L1 positivity was assessed with immunohistochemistry assays and defined as membrane staining in $\geq 1\%$ of cells, or for the presence of a distinctive PD-L1 positive pattern at the interface between neoplastic cells and adjacent stroma. Pembrolizumab elicited sustained antitumor responses in 22% of patients (8 /39 patients) by central review, with no significant difference

in antitumor activity or safety between Asian or non-Asian patients. The EBV status of the treated patients was not evaluated. Although the data were preliminary, a trend toward an association between higher PD-L1 levels and ORR, PFS and OS was observed. Currently, new trials are investigating the efficacy and safety of Pembrolizumab in patients with advanced gastric cancer. In the MK-3475-059/KEYNOTE-059 Phase II trial (NCT02335411) Pembrolizumab will be given as monotherapy to participants who have had previous treatment or who are treatment-naïve; Pembrolizumab will also be evaluated as combination therapy with chemotherapy in treatment-naïve participants. The randomized, phase III MK-3475-059/KEYNOTE-061 (NCT02370498) will evaluate Pembrolizumab versus paclitaxel in advanced gastric cancer patients with tumor progression after first-line treatment with platinum and fluoropyrimidine doublet therapy. The study hypotheses will primarily evaluate if Pembrolizumab prolongs progression free survival and overall survival and the possible correlation of response with PD-L1 expression. The randomized, phase III MK-3475-059/KEYNOTE-062 trial (NCT02494583) will compare the activity of Pembrolizumab as monotherapy, or Pembrolizumab plus dual chemotherapy, or placebo plus dual chemotherapy, in gastric cancer patients with PD-L1 positive tumors.

Another Phase III trial (NCT02267343), not limiting patient enrollment by PD-L1 biomarker status, was initiated in October 2014 to compare Nivolumab versus placebo in previously treated Japanese patients with unresectable advanced or recurrent cancer. Finally, the randomized, phase III, CheckMate649 trial (NCT02872116) will compare the efficacy of the combination Nivolumab plus Ipilimumab against the chemotherapy standard in gastric cancer patients. Overall survival will be analyzed in all randomized subjects and in subjects with PD-L1 expressing tumors. Initial results for the Phase I/II CheckMate-032 study of Nivolumab monotherapy in advanced and metastatic gastroesophageal cancer patients demonstrated encouraging antitumor activity in heavily pretreated patients (overall response rate 12%: 1 complete response and 6 partial responses; 21% stable disease), regardless from PD-L1 expression [83]. In a Phase Ib study (NCT01772004), Avelumab showed promising clinical activity in unselected patients treated as first-line maintenance or second-line therapy [84], thus supporting the opening of two randomized Phase III trials. Negative results were instead obtained in a Phase II trial (NCT01585987) with Ipilimumab that was stopped post-interim analysis as no difference in immune-related progression free survival was observed versus best supportive care [85]. Finally, with the idea to combine immunotherapy and targeted therapy, two multicenter phase IB/II studies are determining antitumor activity and safety of Pembrolizumab in combination with anti-HER2 agents in patients with HER2 positive gastric cancer

(NCT02901301 and NCT02689284).

The available data are certainly at an early stage, but the high response rates and preliminary OS data justify the excitement associated with PD-1 inhibitors and add gastric cancer to the growing list of tumors in which immunoncology may play a significant role. The molecular profiling from the TCGA identified elevated PD-L1 expression in the EBV gastric cancer subtype. Although there is no agreement that an increased expression of PD-L1/PD1 is strictly required to obtain a response with the immune checkpoint drugs, it will be interesting to investigate the efficacy of immunotherapy in this subtype of patients. Even more interestingly, will be the evaluation of immunotherapy in patients displaying microsatellite instability. Indeed, a recent work performed on colon cancer showed that the mismatch-repair deficient status predicts clinical benefit of immune checkpoint blockade [88], likely increasing the spectrum of neo-antigens able to elicit an immune response. As around 20% of gastric cancer patients display MSI, they represent a wide subpopulation which could benefit from this therapy.

CONCLUSIONS

Over the past years, many molecular drugs entered clinical trials for gastric cancer but, with the exception of Trastuzumab and Ramucirumab, all failed. Why did it happen? First of all, despite the high prevalence of gastric cancer, this tumor has been poorly studied from a molecular point of view and only recently few large and comprehensive genomic surveys have been reported. These studies highlighted several molecular alterations in possible driver genes that can thus be considered as promising therapeutic targets. Precision medicine has clearly shown that patient selection for the molecular alteration of the target is mandatory to perform clinical trials likely to define the efficacy of the inhibition of a given target. In this perspective, the study performed by TCGA [6] offers a very powerful instrument to orientate the analysis. For example, tumors of the EBV and MSI subtype are likely to present PI3K mutations while CIN tumors are those displaying the highest frequency of receptor tyrosine kinase amplification.

Another important issue is to define the optimal therapy for the identified target. It is now clear that the tumor context can modify the response to drugs. For example, HER2+ breast cancers respond to Trastuzumab monotherapy while HER2+ colon cancers do not [39, 89]. Moreover, it is not obvious that a mutated gene that behaves as a driver in a context does act similarly in a different tumor, as shown by the V600E BRAF mutants that respond to BRAF inhibitors in 80% of melanomas but only in 5% of colon cancers [90-92]. These observations strongly reinforce the need of an appropriate target validation in the context to be treated. To this purpose, the use of Patients-derived-xenografts (PDX) has been

very helpful in different tumor types [93]. Tumor surgical specimens directly transferred in mice, in fact, conserve the inter-individual diversity and the genetic heterogeneity typical of the tumors of origin. Thus, different therapeutic approaches can be tested at the same time in preclinical proof-of concepts trials on cohorts of mice. The system, thus, combines the flexibility of preclinical analysis with the informative value of population-based studies. Different groups are currently generating platforms of gastric PDXs [94, 95] and it is very likely that the data derived by the preclinical work in this system will influence future trials.

Another issue of targeted therapies in gastric cancer is represented by the high degree of intra-tumor heterogeneity frequently displayed by these tumors. This was clearly shown, for example, in HER2 [96] and MET expression [52]. Genetic and molecular heterogeneity can be observed not only inside the tumor, but also at metastatic sites [52], suggesting that an accurate molecular diagnosis should be more and more implemented with liquid biopsy strategies. Ideally, the problem of intra-tumor heterogeneity could be overcome targeting “trunk” mutations, that is somatic alterations driving tumor growth, already present in early clonal progenitors and ubiquitously present at all sites of disease [97]. However, at present, no trunk mutations have been identified in gastric cancer.

Finally, a new perspective is given by the use of immunotherapy. The interesting results recently obtained with the treatment of gastric cancer patients with anti PDL-1 antibodies suggest the therapeutic potential of this approach [82]. Nevertheless, the evaluation of the activity of these drugs in specific molecular subtypes is worthy. In particular, it will be very interesting to investigate if immunotherapies are effective in tumors of the EBV subtype, showing traits of immune system activation, or in those of the MSI subtype, characterized by a high mutational load and a wide spectrum of neo-antigens.

To conclude, we have probably reached a point where the development of targeted therapies in gastric cancer is at a turn. The possibility to combine molecular data, to perform pre-clinical trials on patient-derived material and to design “proof of concept” clinical trials can drive us to a real improvement of the treatment of gastric cancer patients.

CONFLICTS OF INTEREST

None.

FINANCIAL SUPPORT

Work was supported by the Associazione Italiana per la Ricerca sul Cancro (AIRC) IG-15464 grant (SG).

REFERENCES

1. World Health Organization (WHO) Fact sheet N°297 Updated February 2015.
2. J. Ferlay, I. Soerjomataram, R. Dikshit, S. Eser, C. Mathers, M. Rebelo, D.M. Parkin, D. Forman, F. Bray. Cancer incidence and mortality worldwide: Sources, methods and major patterns in GLOBOCAN 2012. *Int J Cancer*. 2015; 136: E359-386.
3. S. Nagini. Carcinoma of the stomach: A review of epidemiology, pathogenesis, molecular genetics and chemoprevention. *World J Gastrointest Oncol*. 2012; 4: 156-169.
4. G. Corso, F. Roncalli, D. Marrelli, F. Carneiro, F. Roviello. History, pathogenesis, and management of familial gastric cancer: original study of John XXIII's family. *Biomed Res Int*. 2013; 385132.
5. P. Lauren. The Two Histological Main Types Of Gastric Carcinoma: Diffuse And So-Called Intestinal-Type Carcinoma. An Attempt At A Histo-Clinical Classification. *Acta Pathol Microbiol Scand*. 1965; 64: 31-49.
6. C.G.A.R. Network, Comprehensive molecular characterization of gastric adenocarcinoma. *Nature*. 2014; 513: 202-209.
7. R. Cristescu, J. Lee, M. Nebozhyn, K.M. Kim, J.C. Ting, S.S. Wong, J. Liu, Y.G. Yue, J. Wang, K. Yu, X.S. Ye, I.G. Do, S. Liu, et al. Molecular analysis of gastric cancer identifies subtypes associated with distinct clinical outcomes. *Nat Med*. 2015; 21: 449-456.
8. Y. Yarden, M.X. Sliwkowski. Untangling the ErbB signalling network. *Nat Rev Mol Cell Biol*. 2001; 2: 127-137.
9. S. Ménard, S.M. Pupa, M. Campiglio, E. Tagliabue. Biologic and therapeutic role of HER2 in cancer. *Oncogene*. 2003; 22: 6570-6578.
10. M. Tanner, M. Hollmén, T.T. Junttila, A.I. Kapanen, S. Tammela, Y. Soini, H. Helin, J. Salo, H. Joensuu, E. Sihvo, K. Elenius, J. Isola. Amplification of HER-2 in gastric carcinoma: association with Topoisomerase II α gene amplification, intestinal type, poor prognosis and sensitivity to trastuzumab. *Ann Oncol*. 2005; 16: 273-278.
11. T. Takehana, K. Kunitomo, K. Kono, F. Kitahara, H. Iizuka, Y. Matsumoto, M.A. Fujino, A. Ooi. Status of c-erbB-2 in gastric adenocarcinoma: a comparative study of immunohistochemistry, fluorescence in situ hybridization and enzyme-linked immuno-sorbent assay. *Int J Cancer*. 2002; 98: 833-837.
12. T. Yano, T. Doi, A. Ohtsu, N. Boku, K. Hashizume, M. Nakanishi, A. Ochiai. Comparison of HER2 gene amplification assessed by fluorescence in situ hybridization and HER2 protein expression assessed by immunohistochemistry in gastric cancer. *Oncol Rep*. 2006; 15: 65-71.
13. M.A. Kim, E.J. Jung, H.S. Lee, H.E. Lee, Y.K. Jeon, H.K. Yang, W.H. Kim. Evaluation of HER-2 gene status in gastric carcinoma using immunohistochemistry, fluorescence in situ hybridization, and real-time quantitative polymerase chain reaction. *Hum Pathol*. 2007; 38: 1386-1393.
14. J. Matsubara, Y. Yamada, Y. Hirashima, D. Takahari, N.T. Okita, K. Kato, T. Hamaguchi, K. Shirao, Y. Shimada, T. Shimoda. Impact of insulin-like growth factor type 1 receptor, epidermal growth factor receptor, and HER2 expressions on outcomes of patients with gastric cancer. *Clin Cancer Res*. 2008; 14: 3022-3029.
15. J.D. Barros-Silva, D. Leitão, L. Afonso, J. Vieira, M. Dinis-Ribeiro, M. Frago, M.J. Bento, L. Santos, P. Ferreira, S. Rêgo, C. Brandão, F. Carneiro, C. Lopes, F. Schmitt, M.R. Teixeira. Association of ERBB2 gene status with histopathological parameters and disease-specific survival in gastric carcinoma patients. *Br J Cancer*. 2009; 100: 487-493.
16. B. Yan, E.X. Yau, S.S. Bte Omar, C.W. Ong, B. Pang, K.G. Yeoh, M. Salto-Tellez. A study of HER2 gene amplification and protein expression in gastric cancer. *J Clin Pathol*. 2010; 63: 839-842.
17. W. Liu, S. Zhong, J. Chen, Y. Yu. HER-2/neu overexpression is an independent prognostic factor for intestinal-type and early-stage gastric cancer patients. *J Clin Gastroenterol*. 2012; 46: e31-37.
18. D. Tsapralis, I. Panayiotides, G. Peros, T. Liakakos, E. Karamitopoulou. Human epidermal growth factor receptor-2 gene amplification in gastric cancer using tissue microarray technology. *World J Gastroenterol*. 2012; 18: 150-155.
19. A. Halon, P. Donizy, P. Biecek, J. Rudno-Rudzinska, W. Kielan, R. Matkowski. HER-2 expression in immunohistochemistry has no prognostic significance in gastric cancer patients. *ScientificWorldJournal*. 2012; 941259.
20. M. Hofmann, O. Stoss, D. Shi, R. Büttner, M. van de Vijver, W. Kim, A. Ochiai, J. Rüschoff, T. Henkel. Assessment of a HER2 scoring system for gastric cancer: results from a validation study. *Histopathology*. 2008; 52: 797-805.
21. P.G. Kasprzyk, S.U. Song, P.P. Di Fiore, C.R. King. Therapy of an animal model of human gastric cancer using a combination of anti-erbB-2 monoclonal antibodies. *Cancer Res*. 1992; 52: 2771-2776.
22. K. Fujimoto-Ouchi, F. Sekiguchi, H. Yasuno, Y. Moriya, K. Mori, Y. Tanaka. Antitumor activity of trastuzumab in combination with chemotherapy in human gastric cancer xenograft models. *Cancer Chemother Pharmacol*. 2007; 59: 795-805.
23. G. Nicholas, C. Cripps, H-J Au, D. Jonker, M. Salim, G. Bjarnason, G. Chiritescu, V. Gallant. Early results of a trial of trastuzumab, cisplatin and docetaxel (TCD) for the treatment of metastatic gastric cancer overexpressing HER2. *Ann Oncol*. 2006; 17(suppl.9): 1105P.

- [24. C. Grávalos, C. Gómez-Martín, F. Rivera, I. Alés, B. Queralt, A. Márquez, U. Jiménez, V. Alonso, R. García-Carbonero, J. Sastre, R. Colomer, H. Cortés-Funes, A. Jimeno. Phase II study of trastuzumab and cisplatin as first-line therapy in patients with HER2-positive advanced gastric or gastroesophageal junction cancer. *Clin Transl Oncol*. 2011; 13: 179-184.
25. Y.J. Bang, E. Van Cutsem, A. Feyereislova, H.C. Chung, L. Shen, A. Sawaki, F. Lordick, A. Ohtsu, Y. Omuro, T. Satoh, G. Aprile, E. Kulikov, J. Hill, et al. Trastuzumab in combination with chemotherapy versus chemotherapy alone for treatment of HER2-positive advanced gastric or gastro-oesophageal junction cancer (ToGA): a phase 3, open-label, randomised controlled trial. *Lancet*. 2010; 376: 687-697.
26. S. Al-Batran, H. Kroening, C.V. Hannig, T. Hamm, E. Moorahrend, V. Petersen, E. Eggers, D. Hempel, K. Zielke, T. Wohlfarth, P.C. Thuss-Patience, M. Moehler and S. Hegewisch-Becker. Trastuzumab in combination with different first-line chemotherapies for treatment of her2-positive metastatic gastric cancer: updated findings from the German non-interventional study Hermes. *Ann Oncol* 2014; 25 (suppl.4): iv210-iv253.
27. Y. Narita, S. Kadowaki, H. Taniguchi, D. Takahari, T. Ura, M. Andoh, Y. Niwa, H. Hara, K. Yamaguchi, K. Muro. Continuation of trastuzumab beyond progression for her2-positive advanced gastric cancer as second-line treatment. *Ann Oncol* 2014; 25 (Suppl.5): v44-v74, 2014.
28. M. Barok, M. Tanner, K. Köninki, J. Isola. Trastuzumab-DM1 is highly effective in preclinical models of HER2-positive gastric cancer. *Cancer Lett*. 2011; 306: 171-179.
29. Y. Yamashita-Kashima, S. Shu, N. Harada, K. Fujimoto-Ouchi. Enhanced antitumor activity of trastuzumab emtansine (T-DM1) in combination with pertuzumab in a HER2-positive gastric cancer model. *Oncol Rep*. 2013; 30: 1087-1093.
30. Y-K. Kang, M. A. Shah, A. Ohtsu, E. Van Cutsem, J.A. Ajani, T. van der Horst, M-L. Harle-Yge, Y. Piao, B. Althaus, P.C. Thuss-Patience. A randomized, open-label, multicenter, adaptive phase 2/3 study of trastuzumab emtansine (T-DM1) versus a taxane (TAX) in patients (pts) with previously treated HER2-positive locally advanced or metastatic gastric/gastroesophageal junction adenocarcinoma (LA/MGC/GEJC). *J Clin Oncol*. 2016; 34: (suppl 4S; abstr 5).
31. C.E. Geyer, J. Forster, D. Lindquist, S. Chan, C.G. Romieu, T. Pienkowski, A. Jagiello-Gruszfeld, J. Crown, A. Chan, B. Kaufman, D. Skarlos, M. Campone, N. Davidson, et al. Lapatinib plus capecitabine for HER2-positive advanced breast cancer. *N Engl J Med*. 2006; 355: 2733-2743.
32. S. Iqbal, B. Goldman, C.M. Fenoglio-Preiser, H.J. Lenz, W. Zhang, K.D. Danenberg, S.I. Shibata, C.D. Blanke. Southwest Oncology Group study S0413: a phase II trial of lapatinib (GW572016) as first-line therapy in patients with advanced or metastatic gastric cancer. *Ann Oncol*. 2011; 22: 2610-2615.
33. Hecht JR, Bang YJ, Qin SK, Chung HC, Xu JM, Park JO, Jeziorski K, Shparyk Y, Hoff PM, Sobrero A, Salman P, Li J, Protsenko SA et al. Lapatinib in Combination With Capecitabine Plus Oxaliplatin in Human Epidermal Growth Factor Receptor 2-Positive Advanced or Metastatic Gastric, Esophageal, or Gastroesophageal Adenocarcinoma: TRIO-013/LOGiC-A Randomized Phase III Trial. *J Clin Oncol* 2016; 34: 443-451
34. T. Satoh, R.H. Xu, H.C. Chung, G.P. Sun, T. Doi, J.M. Xu, A. Tsuji, Y. Omuro, J. Li, J.W. Wang, H. Miwa, S.K. Qin, I.J. Chung, et al. Lapatinib plus paclitaxel versus paclitaxel alone in the second-line treatment of HER2-amplified advanced gastric cancer in Asian populations: TyTAN—a randomized, phase III study. *J Clin Oncol*. 2014; 32: 2039-2049.
35. S. Lorenzen, J. Riera Knorrenschild, G.M. Haag, M. Pohl, P. Thuss-Patience, F. Bassermann, U. Helbig, F. Weißinger, E. Schnoy, K. Becker, G. Stocker, J. Rüschoff, A. Eisenmenger, et al. Lapatinib versus lapatinib plus capecitabine as second-line treatment in human epidermal growth factor receptor 2-amplified metastatic gastro-oesophageal cancer: a randomised phase II trial of the Arbeitsgemeinschaft Internistische Onkologie. *Eur J Cancer*. 2015; 51: 569-576.
36. Z.A. Wainberg, A. Anghel, A.J. Desai, R. Ayala, T. Luo, B. Safran, M.S. Fejzo, J.R. Hecht, D.J. Slamon, R.S. Finn. Lapatinib, a dual EGFR and HER2 kinase inhibitor, selectively inhibits HER2-amplified human gastric cancer cells and is synergistic with trastuzumab *in vitro* and *in vivo*. *Clin Cancer Res*. 2010; 16: 1509-1519.
37. J. Baselga, J. Cortés, S.B. Kim, S.A. Im, R. Hegg, Y.H. Im, L. Roman, J.L. Pedrini, T. Pienkowski, A. Knott, E. Clark, M.C. Benyunes, G. Ross, et al. Pertuzumab plus trastuzumab plus docetaxel for metastatic breast cancer. *N Engl J Med*. 2012; 366: 109-119.
38. C. Gomez-Martin, J.C. Plaza, R. Pazo-Cid, A. Salud, F. Pons, P. Fonseca, A. Leon, M. Alsina, L. Visa, F. Rivera, M.C. Galan, E. Del Valle, F. Vilardell, et al. Level of HER2 gene amplification predicts response and overall survival in HER2-positive advanced gastric cancer treated with trastuzumab. *J Clin Oncol*. 2013; 31: 4445-4452.
39. A. Bertotti, G. Migliardi, F. Galimi, F. Sassi, D. Torti, C. Isella, D. Corà, F. Di Nicolantonio, M. Buscarino, C. Petti, D. Ribero, N. Russolillo, A. Muratore. A molecularly annotated platform of patient-derived xenografts (“xenopatients”) identifies HER2 as an effective therapeutic target in cetuximab-resistant colorectal cancer. *Cancer Discov*. 2011; 1: 508-523.
40. A. Sartore-Bianchi, L. Trusolino, C. Martino, K. Bencardino, S. Lonardi, F. Bergamo, V. Zagonel, F. Leone, I. Depetris, E. Martinelli, T. Troiani, F. Ciardiello, P. Racca, et al. Dual-targeted therapy with trastuzumab and lapatinib in treatment-refractory, KRAS codon 12/13 wild-type, HER2-positive metastatic colorectal cancer (HERACLES): a proof-of-concept, multicentre, open-label, phase 2 trial.

- Lancet Oncol. 2016; 17:738-46.
41. F. Lordick, Y.K. Kang, H.C. Chung, P. Salman, S.C. Oh, G. Bodoky, G. Kurteva, C. Volovat, V.M. Moiseyenko, V. Gorbunova, J.O. Park, A. Sawaki, I. Celik, et al. Capecitabine and cisplatin with or without cetuximab for patients with previously untreated advanced gastric cancer (EXPAND): a randomised, open-label phase 3 trial. *Lancet Oncol.* 2013; 14: 490-499.
 42. T. Waddell, I. Chau, D. Cunningham, D. Gonzalez, A.F. Okines, A. Frances, C. Okines, A. Wotherspoon, C. Saffery, G. Middleton, J. Wadsley, D. Ferry, W. Mansoor, et al. Epirubicin, oxaliplatin, and capecitabine with or without panitumumab for patients with previously untreated advanced oesophagogastric cancer (REAL3): a randomised, open-label phase 3 trial. *Lancet Oncol.* 2013; 14: 481-489.
 43. L. Zhang, J. Yang, J. Cai, X. Song, J. Deng, X. Huang, D. Chen, M. Yang, J.P. Wery, S. Li, A. Wu, Z. Li, Y. Liu, et al. A subset of gastric cancers with EGFR amplification and overexpression respond to cetuximab therapy. *Sci Rep.* 2013; 3: 2992.
 44. F. Lordick, B. Luber, S. Lorenzen, S. Hegewisch-Becker, G. Folprecht, E. Wöll, T. Decker, E. Endlicher, N. Röthling, T. Schuster, G. Keller, F. Fend, C. Peschel. Cetuximab plus oxaliplatin/leucovorin/5-fluorouracil in first-line metastatic gastric cancer: a phase II study of the Arbeitsgemeinschaft Internistische Onkologie (AIO). *Br J Cancer.* 2010; 102: 500-505.
 45. M. Nakajima, H. Sawada, Y. Yamada, A. Watanabe, M. Tatsumi, J. Yamashita, M. Matsuda, T. Sakaguchi, T. Hirao, H. Nakano. The prognostic significance of amplification and overexpression of c-met and c-erb B-2 in human gastric carcinomas. *Cancer.* 1999; 85: 1894-1902.
 46. K. Tsugawa, Y. Yonemura, Y. Hirono, S. Fushida, M. Kaji, K. Miwa, I. Miyazaki, H. Yamamoto. Amplification of the c-met, c-erbB-2 and epidermal growth factor receptor gene in human gastric cancers: correlation to clinical features. *Oncology.* 1998; 55: 475-481.
 47. D. Cunningham, N.C. Tebbutt, I. Davidenko, A.M. Murad, S-E Al-Batran, D.H. Ilson, S. Tjulandin, E. Gotovkin, B. Karaszewska, I. Bondarenko, M.A. Tejani, A.A. Udrea, M.A. Tehfe. Phase III, randomized, double-blind, multicenter, placebo (P)-controlled trial of rilotumumab (R) plus epirubicin, cisplatin and capecitabine (ECX) as first-line therapy in patients (pts) with advanced MET-positive (pos) gastric or gastroesophageal junction (G/GEJ) cancer: RILOMET-1 study. *J Clin Oncol.* 2015; 33: (suppl; abstr 4000).
 48. T. Doi, Y-K Kang, K. Muro, Y. Jiang, R.K. Jain, R. Lizambri. A phase 3, multicenter, randomized, double-blind, placebo-controlled study of rilotumumab in combination with cisplatin and capecitabine (CX) as first-line therapy for Asian patients (pts) with advanced MET-positive gastric or gastroesophageal junction (G/GEJ) adenocarcinoma: The RILOMET-2 trial. *J Clin Oncol.* 2015; 33: (suppl 3; abstr TPS226).
 49. M.A. Shah, Y-J Bang, F. Lordick, J. Tabernero, M. Chen, S.P. Hack, S-C Phan, D.S. Shames, D. Cunningham. METGastric: A phase III study of onartuzumab plus mFOLFOX6 in patients with metastatic HER2-negative (HER2-) and MET-positive (MET+) adenocarcinoma of the stomach or gastroesophageal junction (GEC). *J Clin Oncol.* 2015; 33: (suppl; abstr 4012).
 50. M.A. Shah, Z.A. Wainberg, D.V. Catenacci, H.S. Hochster, J. Ford, P. Kunz, F.C. Lee, H. Kallender, F. Cecchi, D.C. Rabe, H. Keer, A.M. Martin, Y. Liu, et al. Phase II study evaluating 2 dosing schedules of oral foretinib (GSK1363089), cMET/VEGFR2 inhibitor, in patients with metastatic gastric cancer. *PLoS One.* 2013; 8: e54014.
 51. D.V. Catenacci, L. Henderson, S.Y. Xiao, P. Patel, R.L. Yauch, P. Hegde, J. Zha, A. Pandita, A. Peterson, R. Salgia. Durable complete response of metastatic gastric cancer with anti-Met therapy followed by resistance at recurrence. *Cancer Discov.* 2011; 1: 573-579.
 52. E.L. Kwak, P. LoRusso, O. Hamid, F. Janku, M. Kittaneh, D.V.T. Catenacci, E. Chan, T.S. Bekaii-Saab, B.y. Amore, Y.C. Hwang, R. Tang, G. Ngarmchamnanrith, D.S.H. Hong. Clinical activity of AMG 337, an oral MET kinase inhibitor, in adult patients (pts) with MET-amplified gastroesophageal junction (GEJ), gastric (G), or esophageal (E) cancer. *J Clin Oncol.* 2015, (suppl 3; abstr 1).
 53. K. Suda, I. Murakami, T. Katayama, K. Tomizawa, H. Osada, Y. Sekido, Y. Maehara, Y. Yatabe, T. Mitsudomi. Reciprocal and complementary role of MET amplification and EGFR T790M mutation in acquired resistance to kinase inhibitors in lung cancer. *Clin Cancer Res.* 2010; 16: 5489-5498.
 54. S. Pennacchietti, P. Michieli, M. Galluzzo, M. Mazzone, S. Giordano, P.M. Comoglio. Hypoxia promotes invasive growth by transcriptional activation of the met protooncogene. *Cancer Cell.* 2003; 3: 347-361.
 55. E.L. Kwak, L.G. Ahronian, G. Siravegna, B. Mussolin, J.T. Godfrey, J.W. Clark, L.S. Blazskowsky, D.P. Ryan, J.K. Lennerz, A.J. Iafrate, A. Bardelli, T.S. Hong, R.B. Corcoran. Molecular heterogeneity and receptor co-amplification drive resistance to targeted therapy in MET-amplified esophagogastric cancer. *Cancer Discov.* 2015; 5: 1271-81.
 56. P.K. Paik, A. Drilon, P.D. Fan, H. Yu, N. Rekhman, M.S. Ginsberg, L. Borsu, N. Schultz, M.F. Berger, C.M. Rudin, M. Ladanyi. Response to MET inhibitors in patients with stage IV lung adenocarcinomas harboring MET mutations causing exon 14 skipping. *Cancer Discov.* 2015; 5: 842-849.
 57. G.M. Frampton, S.M. Ali, M. Rosenzweig, J. Chmielecki, X. Lu, T.M. Bauer, M. Akimov, J.A. Bufill, C. Lee, D. Jentz, R. Hoover, S.H. Ou, R. Salgia, et al. Activation of MET via diverse exon 14 splicing alterations occurs in multiple tumor types and confers clinical sensitivity to MET inhibitors. *Cancer Discov.* 2015; 5: 850-859.
 58. J. Lee, S.H. Ou, J.M. Lee, H.C. Kim, M. Hong, S.Y. Kim, J.

- Jang, S. Ahn, S.Y. Kang, S. Lee, S.T. Kim, B. Kim, J. Choi, et al. Gastrointestinal malignancies harbor actionable MET exon 14 deletions. *Oncotarget*. 2015; 6: 28211-28222.
59. S. Jüttner, C. Wissmann, T. Jöns, M. Vieth, J. Hertel, S. Gretschel, P.M. Schlag, W. Kimmner, M. Höcker. Vascular endothelial growth factor-D and its receptor VEGFR-3: two novel independent prognostic markers in gastric adenocarcinoma. *J Clin Oncol*. 2006; 24: 228-240.
 60. Y.D. Jung, P.F. Mansfield, M. Akagi, A. Takeda, W. Liu, C.D. Bucana, D.J. Hicklin, L.M. Ellis. Effects of combination anti-vascular endothelial growth factor receptor and anti-epidermal growth factor receptor therapies on the growth of gastric cancer in a nude mouse model. *Eur J Cancer*. 2002; 38: 1133-1140.
 61. M.A. Shah, R.K. Ramanathan, D.H. Ilson, A. Levnor, D. D'Adamo, E. O'Reilly, A. Tse, R. Trocola, L. Schwartz, M. Capanu, G.K. Schwartz, D.P. Kelsen. Multicenter phase II study of irinotecan, cisplatin, and bevacizumab in patients with metastatic gastric or gastroesophageal junction adenocarcinoma. *J Clin Oncol*. 2006;24: 5201-5206.
 62. M.A. Shah, M. Jhaver, D.H. Ilson, R.A. Lefkowitz, E. Robinson, M. Capanu, D.P. Kelsen. Phase II study of modified docetaxel, cisplatin, and fluorouracil with bevacizumab in patients with metastatic gastroesophageal adenocarcinoma. *J Clin Oncol*. 2011; 29: 868-874.
 63. A. Ohtsu, M.A. Shah, E. Van Cutsem, S.Y. Rha, A. Sawaki, S.R. Park, H.Y. Lim, Y. Yamada, J. Wu, B. Langer, M. Starnawski, Y.K. Kang. Bevacizumab in combination with chemotherapy as first-line therapy in advanced gastric cancer: a randomized, double-blind, placebo-controlled phase III study. *J Clin Oncol*. 2011; 29: 3968-3976.
 64. C.S. Fuchs, J. Tomasek, C.J. Yong, F. Dumitru, R. Passalacqua, C. Goswami, H. Safran, L.V. dos Santos, G. Aprile, D.R. Ferry, B. Melichar, M. Tehfe, E. Topuzov, et al. Ramucirumab monotherapy for previously treated advanced gastric or gastro-oesophageal junction adenocarcinoma (REGARD): an international, randomised, multicentre, placebo-controlled, phase 3 trial. *Lancet*. 2014; 383: 31-39.
 65. H. Wilke, K. Muro, E. Van Cutsem, S.C. Oh, G. Bodoky, Y. Shimada, S. Hironaka, N. Sugimoto, O. Lipatov, T.Y. Kim, D. Cunningham, P. Rougier, Y. Komatsu. Ramucirumab plus paclitaxel versus placebo plus paclitaxel in patients with previously treated advanced gastric or gastro-oesophageal junction adenocarcinoma (RAINBOW): a double-blind, randomised phase 3 trial. *Lancet Oncol*. 2014; 15: 1224-1235.
 66. H.H. Yoon, J.C. Bendell, F.S. Braith, I. Firdaus, P.A. Philip, A.L. Cohn, N. Lewis, D.M. Anderson, E. Arrowsmith, J.D. Schwartz, Y. Xu, M. Koshiji, S.R. Alberts et al. Ramucirumab (RAM) plus FOLFOX as front-line therapy (Rx) for advanced gastric or esophageal adenocarcinoma (GE-AC): Randomized, double-blind, multicenter phase 2 trial. *J Clin Oncol*. 2014; 32: 5s(suppl; abstr 4004).
 67. Qin S. Phase III study of apatinib in advanced gastric cancer: A randomized, double-blind, placebo-controlled trial. *J Clin Oncol* 2014; 32: 5s(suppl; abstr 4003).
 68. X. Su, P. Zhan, P.R. Gavine, S. Morgan, C. Womack, X. Ni, D. Shen, Y.J. Bang, S.A. Im, W. Ho Kim, E.J. Jung, H.I. Grabsch, E. Kilgour. FGFR2 amplification has prognostic significance in gastric cancer: results from a large international multicentre study. *Br J Cancer*. 2014; 110: 967-975.
 69. L. Xie, X. Su, L. Zhang, X. Yin, L. Tang, X. Zhang, Y. Xu, Z. Gao, K. Liu, M. Zhou, B. Gao, D. Shen, J. Ji, et al. FGFR2 gene amplification in gastric cancer predicts sensitivity to the selective FGFR inhibitor AZD4547. *Clin Cancer Res*. 2013; 19: 2572-2583.
 70. A. Ohtsu, J.A. Ajani, Y.X. Bai, Y.J. Bang, H.C. Chung, H.M. Pan, T. Sahnoud, L. Shen, K.H. Yeh, K. Chin, K. Muro, Y.H. Kim, D. Ferry, et al. Everolimus for previously treated advanced gastric cancer: results of the randomized, double-blind, phase III GRANITE-1 study. *J Clin Oncol*. 2013; 31: 3935-3943.
 71. Ramanathan R.K., McDonough S.L., Kennecke H.F., Iqbal S., Baranda J.C., Seery T.E., Lim H.J., Hezel A.F., Vaccaro G.M., Blanke C.D. Phase 2 study of MK-2206, an allosteric inhibitor of AKT, as second-line therapy for advanced gastric and gastroesophageal junction cancer: A SWOG cooperative group trial (S1005). *Cancer* 2015; 121: 2193-7.
 72. E.J. Lipson, P.M. Forde, H.J. Hammers, L.A. Emens, J.M. Taube, S.L. Topalian. Antagonists of PD-1 and PD-L1 in Cancer Treatment. *Semin Oncol*. 2015; 42: 587-600.
 73. J.R. Brahmer, S.S. Tykodi, L.Q. Chow, W.J. Hwu, S.L. Topalian, P. Hwu, C.G. Drake, L.H. Camacho, J. Kauh, K. Odunsi, H.C. Pitot, O. Hamid, S. Bhatia, et al. Safety and activity of anti-PD-L1 antibody in patients with advanced cancer. *N Engl J Med*. 2012; 366: 2455-2465.
 74. T. Ochiai, H. Sato, R. Hayashi, T. Asano, Y. Yamamura. Postoperative adjuvant immunotherapy of gastric cancer with BCG-cell wall skeleton. 3- to 6-year follow up of a randomized clinical trial. *Cancer Immunol Immunother*. 1983; 14: 167-171.
 75. J. Jiang, N. Xu, C. Wu, H. Deng, M. Lu, M. Li, B. Xu, J. Wu, R. Wang, J. Xu, P. Nilsson-Ehle. Treatment of advanced gastric cancer by chemotherapy combined with autologous cytokine-induced killer cells. *Anticancer Res*. 2006; 26: 2237-2242.
 76. K. Kono, A. Takahashi, H. Sugai, H. Fujii, A.R. Choudhury, R. Kiessling, Y. Matsumoto. Dendritic cells pulsed with HER-2/neu-derived peptides can induce specific T-cell responses in patients with gastric cancer. *Clin Cancer Res*. 2002; 8: 3394-3400.
 77. L. Shi, Q. Zhou, J. Wu, M. Ji, G. Li, J. Jiang, C. Wu. Efficacy of adjuvant immunotherapy with cytokine-induced killer cells in patients with locally advanced gastric cancer. *Cancer Immunol Immunother*. 2012; 61: 2251-2259.
 78. A. Ribas, Adaptive Immune Resistance: How Cancer Protects from Immune Attack. *Cancer Discov*. 2015; 5:

915-919.

79. M.F. Krummel, J.P. Allison. CD28 and CTLA-4 have opposing effects on the response of T cells to stimulation. *J Exp Med.* 1995; 182: 459-465.
80. T.L. Walunas, D.J. Lenschow, C.Y. Bakker, P.S. Linsley, G.J. Freeman, J.M. Green, C.B. Thompson, J.A. Bluestone. CTLA-4 can function as a negative regulator of T cell activation. *Immunity.* 1994; 1: 405-413.
81. M.A. Postow, M.K. Callahan, J.D. Wolchok, Immune Checkpoint Blockade in Cancer Therapy. *J Clin Oncol.* 2015; 33: 1974-1982.
82. K. Muro, H.C. Chung, V. Shankaran, R. Geva, D. Catenacci, S. Gupta, J.P. Eder, T. Golan, D.T. Le, B. Burtness, A.J. McRee, C.C. Lin, K. Pathiraja, et al. Pembrolizumab for patients with PD-L1-positive advanced gastric cancer (KEYNOTE-012): a multicentre, open-label, phase 1b trial. *Lancet Oncol.* 2016; 17: 717-726.
83. D.T. Le, J.C. Bendell, E. Calvo, J.W. Kim, P.A. Ascierto, P. Sharma, P.A. Ott, P.t. Bono, D. Jaeger, T.R.J. Evans, F.G. De Braud, I.a. Chau, O. Christensen, et al. Safety and activity of nivolumab monotherapy in advanced and metastatic (A/M) gastric or gastroesophageal junction cancer (GC/GEC): Results from the CheckMate-032 study. *J Clin Oncol.* 2016; 34 (suppl 4S: abstr 6).
84. H.C. Chung, H.-T. Arkenau, L. Wyrwicz, D.-Y. Oh, K.-W. Lee, J.R. Infante, S.S. Lee, J. Lee, U. Keilholz, A.C. Mita, E.R. Plummer, M. Kemeny, B. Melichar, et al. Avelumab (MSB0010718C; anti-PD-L1) in patients with advanced gastric or gastroesophageal junction cancer from JAVELIN solid tumor phase Ib trial: Analysis of safety and clinical activity. *J Clin Oncol.* 2016; 34: abstr 4009.
85. M.H. Moehler, J.Y. Cho, Y.H. Kim, J.W. Kim, M. Di Bartolomeo, J.A. Ajani, K. Yamaguchi, A. Balogh, M.T. Kong-Sanchez, Y.-J. Bang. A randomized, open-label, two-arm phase II trial comparing the efficacy of sequential ipilimumab (ipi) versus best supportive care (BSC) following first-line (1L) chemotherapy in patients with unresectable, locally advanced/metastatic (A/M) gastric or gastro-esophageal junction (G/GEJ) cancer. *J Clin Oncol.* 2016; 34 (suppl; abstr 4011).
86. O. Abdel-Rahman. PD-L1 expression and outcome of advanced melanoma patients treated with anti-PD-1/PD-L1 agents: a meta-analysis, *Immunotherapy.* 2016; 8: 1081-1089.
87. S.F. Ngiew, A. Young, N. Jacquilot, T. Yamazaki, D. Enot, L. Zitvogel, M.J. Smyth. A Threshold Level of Intratumor CD8+ T-cell PD1 Expression Dictates Therapeutic Response to Anti-PD1. *Cancer Res.* 2015; 75: 3800-3811.
88. D.T. Le, J.N. Uram, H. Wang, B.R. Bartlett, H. Kemberling, A.D. Eyring, A.D. Skora, B.S. Lubner, N.S. Azad, D. Laheru, B. Biedrzycki, R.C. Donehower, A. Zaheer, et al. PD-1 Blockade in Tumors with Mismatch-Repair Deficiency. *N Engl J Med.* 2015; 372: 2509-2520.
89. A.V. Lee, N.E. Davidson. Breast cancer in 2013: Genomics, drug approval, and optimal treatment duration. *Nat Rev Clin Oncol.* 2014; 11: 71-72.
90. P.B. Chapman, A. Hauschild, C. Robert, J.B. Haanen, P. Ascierto, J. Larkin, R. Dummer, C. Garbe, A. Testori, M. Maio, D. Hogg, P. Lorigan, C. Lebbe, et al. Improved survival with vemurafenib in melanoma with BRAF V600E mutation. *N Engl J Med.* 2011; 364: 2507-2516.
91. A. Prahallad, C. Sun, S. Huang, F. Di Nicolantonio, R. Salazar, D. Zecchin, R.L. Beijersbergen, A. Bardelli, R. Bernards. Unresponsiveness of colon cancer to BRAF(V600E) inhibition through feedback activation of EGFR. *Nature.* 2012; 483: 100-103.
92. R.B. Corcoran, H. Ebi, A.B. Turke, E.M. Coffee, M. Nishino, A.P. Cogdill, R.D. Brown, P. Della Pelle, D. Dias-Santagata, K.E. Hung, K.T. Flaherty, A. Piris, J.A. Wargo, et al. EGFR-mediated re-activation of MAPK signaling contributes to insensitivity of BRAF mutant colorectal cancers to RAF inhibition with vemurafenib. *Cancer Discov.* 2012; 2: 227-235.
93. M. Hidalgo, F. Amant, A.V. Biankin, E. Budinská, A.T. Byrne, C. Caldas, R.B. Clarke, S. de Jong, J. Jonkers, G.M. Mælandsmo, S. Roman-Roman, J. Seoane, L. Trusolino, et al. Patient-derived xenograft models: an emerging platform for translational cancer research. *Cancer Discov.* 2014; 4: 998-1013.
94. Y.Y. Choi, J.E. Lee, H. Kim, M.H. Sim, K.K. Kim, G. Lee, H.I. Kim, J.Y. An, W.J. Hyung, C.B. Kim, S.H. Noh, S. Kim, J.H. Cheong. Establishment and characterisation of patient-derived xenografts as preclinical models for gastric cancer. *Sci Rep.* 2016; 6: 22172.
95. H. Gao, J.M. Korn, S. Ferretti, J.E. Monahan, Y. Wang, M. Singh, C. Zhang, C. Schnell, G. Yang, Y. Zhang, O.A. Balbin, S. Barbe, H. Cai, et al. High-throughput screening using patient-derived tumor xenografts to predict clinical trial drug response. *Nat Med.* 2015; 21: 1318-1325.
96. S. Asioli, F. Maletta, L. Verdun di Cantogno, M.A. Satolli, M. Schena, C. Pecchioni, C. Botta, L. Chiusa, L. Molinaro, L. Conti, G. Viale, G. Ingravallo, E. Maiorano, et al. Approaching heterogeneity of human epidermal growth factor receptor 2 in surgical specimens of gastric cancer. *Hum Pathol.* 2012; 43: 2070-2079.
97. M. Gerlinger, A.J. Rowan, S. Horswell, J. Larkin, D. Endesfelder, E. Gronroos, P. Martinez, N. Matthews, A. Stewart, P. Tarpey, I. Varela, B. Phillimore, S. Begum, et al. Intratumor heterogeneity and branched evolution revealed by multiregion sequencing. *N Engl J Med.* 2012; 366: 883-892.