THEMED ARTICLE I Renal Cancer

Editorial

For reprint orders, please contact reprints@expert-reviews.com

Robotic-assisted partial nephrectomy: the next gold standard for the treatment of intracapsular renal tumors

Expert Rev. Anticancer Ther. 11(12), 1779-1782 (2011)



Andrea Minervini

Author for correspondence: Clinica Urologica I, Azienda Ospedaliera Careggi, Università di Firenze, Villa Monna Tessa, Viale Pieraccini 18, Florence 50139, Italy Tel.: +39 055 417645 Fax: +39 055 4377755 andreamine@unifi.it



Giampaolo Siena

Clinica Urologica I, Azienda Ospedaliera Careggi, Università di Firenze, Villa Monna Tessa, Viale Pieraccini 18, Florence 50139, Italy



Marco Carini

Clinica Urologica I, Azienda Ospedaliera Careggi, Università di Firenze, Villa Monna Tessa, Viale Pieraccini 18, Florence 50139, Italy

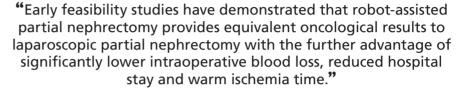

Based on the GLOBOCAN 2008 estimates, published in 2011, over 110,000 new kidney cancer cases are expected in 2011, and will account for approximately 43,000 deaths among men from developed countries [1]. Due to increased utilization of diagnostic imaging for evaluation of patients with abdominal symptoms, small renal masses are being diagnosed with greater frequency, and over the last three decades a stage migration has been observed, with an overall decreasing size of stage I renal cell carcinoma (RCC) at diagnosis [2]. Data from the National Cancer Database over the 12-year period between 1993 and 2004 showed an increase in stage I disease and a decrease in stage II, III and IV disease (p \leq 0.001). The size of stage I tumors also decreased from a mean of 4.1 cm in 1993 to 3.6 cm in 2003 [3]. In patients who have incidental detection of a renal tumor, there is, on average, a lower pathological stage and grade at diagnosis, which correlates with a significantly increased 5-year cancer-specific survival (CSS) as opposed to patients with symptomatic RCC [4]. Indeed, Jemal et al. report that the 5-year survival rate of patients diagnosed with kidney cancer has progressively increased from 51% in the mid-1970s to 69% in the past decade [5], and Kane et al. showed a 3.3% increased CSS for patients diagnosed in 1998 compared

with patients diagnosed in 1993 [3]. The increased diagnosis of small renal tumors has led to a concurrent rise in rates of surgical intervention and to an augmented interest in the various techniques of nephron-sparing surgery (NSS) [6]. In this scenario, renal preservation has been progressively prioritized, as approximately 26% of patients have impaired renal function prior to undergoing either NSS or radical nephrectomy (RN) and RN is a recognized independent risk factor in the development of chronic kidney disease postoperatively, cardiovascular events and overall mortality [7]. Weight et al. reviewed data of 1004 patients with clinical T1b renal masses undergoing NSS (n = 524) or RN (n = 480). Those patients undergoing RN lost significantly more renal function than those undergoing NSS. The average excess loss of renal function observed with RN was associated with a 25% (95% CI: 3-73) increased risk of cardiac death and 17% (95% CI: 12-27) increased risk of death from any cause on multivariate analysis [8]. Therefore, NSS is an attractive option and several studies have shown its oncological efficacy compared with RN. A dimensional cutoff is still a matter of discussion, but according to the European guidelines NSS should be performed whenever technically feasible in case of intracapsular RCCs up to 7 cm in diameter (T1a/b stage) [9]. Data

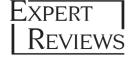

Keywords: da Vinci Surgical System • kidney • laparoscopy • outcome • partial nephrectomy • renal cell carcinoma • robotic • surgical margin • tumor enucleation • warm ischemia

www.expert-reviews.com 10.1586/ERA.11.182 © 2011 Expert Reviews Ltd ISSN 1473-7140 **1779**

on 3480 patients from the Surveillance and Treatment Update on Renal Neoplasms (SATURN) project, promoted by the Italian Society of Urology, that collected data from 16 academic centers in Italy, displayed no statistical difference in CSS and recurrence free survival between patients with clinical stage T1 RCC treated with NSS or RN, strongly supporting the use of NSS, consistent with the largest monocentric series published in the literature [10–14].

Due to its wide use and acceptance, open NSS remains the contemporary cornerstone in the management of small renal masses, performed either as partial nephrectomy (PN) or tumor enucleation (TE), which is a tumorectomy performed by a blunt dissection, using the natural cleavage plane between the tumor and normal parenchyma, with no ablation of the tumor bed [15-19]. Nevertheless, because of its major invasiveness, postoperative pain, scarring, longer hospitalization and a slower return to the ordinary activities, in the future fewer NSS procedures will be conducted using an open fashion. First described by Winfield et al. in 1993, laparoscopic NSS (LNSS) duplicates the principles of open surgery with several technical variations, as it has been standardized to a great extent [20]. Data from the largest comparative study between open PN (OPN) and laparoscopic PN (LPN) found it to be a technically feasible, safe and effective option in selected patients with RCC who are candidates for a nephronsparing procedure [21]. Moreover, in the same series comparing LPN to OPN for the treatment of a single renal tumor of 4 cm or less, an equivalent oncologic and functional outcomes is reported [21]. At 7 years, metastasis-free survival was 93 and 95% (p = 0.7) after LPN and OPN, respectively. However, when considering the subgroup pT1b/T2 (RCC with a maximum diameter of >4 cm), the 5-year metastasis free-survival was 86 and 97% for patients treated by LPN and OPN, respectively (p = 0.03), and this difference was maintained at 7 years of follow-up (82 and 95%, respectively), although it did not reach statistical significance (p = 0.17) for the relatively small number of patients in the LPN cohort who completed the 7-year follow-up [21]. The authors concluded that LPN should only be considered if extended knowledge in laparoscopic surgery is available [21,22]. Indeed, LNSS remains a challenging procedure, with a steep learning curve, due to the limited variation of the degree of incidence with the target structures, making both the extirpative and reconstructive step often more demanding and sometimes approximate in respect to the open fashion. Moreover, the laparoscopic approach has been also associated with longer warm ischemia time (WIT) when compared with OPN [22]. Indeed, in a recent single-center series evaluating the short- and long-term renal effect on 362 patients with RCC in a solitary kidney, for each 1 min of increasing of WIT there was a 5% increased in the risk of postoperative acute renal failure. Moreover, evaluating warm ischemia in 5-min increments, a cutoff point of 25 min provided the best stratification of risk of developing acute renal failure or an acute GFR <15 ml/min or a new-onset stage IV chronic kidney disease in the postoperative period [23].

First reported in 2004 by Gettman *et al.*, robot-assisted partial nephrectomy (RAPN) using the da Vinci Surgical System (Intuitive Surgical, CA, USA) represents an alternative procedure

to LNSS and open NSS for the treatment of intracapsular RCCs and has steadily gained acceptance between surgeons [24]. Early feasibility studies have demonstrated that RAPN provides equivalent oncological results to LPN with the further advantage of significantly lower intraoperative blood loss, reduced hospital stay and WIT [25]. Recent studies have also shown that RAPN can be effectively utilized for the treatment of larger renal tumors that are over 4 cm in diameter and in cases of parahilar lesions [26,27]. Indeed, the 3D vision associated with the 'endowrist' technology allows for excellent vision of the operative field and the possibility of dissecting the tissue optimally by varying the degree of incidence with the target structures. This is translated into a precise and fine renal hilum definition, with the possibility of secondary and tertiary arterial branch dissection, in order to perform selective or even superselective vascular clamping, providing a zero-ischemia partial nephrectomy [28]. After the initial dissection directed towards defining the renal hilum and once the tumor margins are clearly identified, before clamping, the excision template is marked with cautery, a few millimeters away from the lesion. More refined instruments and probes are becoming available to help surgeons in identifying the correct margins, such as near-infrared fluorescence of intravenously injected indocyanine green and Tile-Pro [29,30]. At this step of the procedure the 3D vision and the endowrist also help to decrease the positive surgical margins as they typically provide optimal dissection angles [26,31]. Therefore, a faster and precise extirpative step, without the need of repositioning the kidney to achieve an incidental angle, that is mandatory during LNSS, allows the surgeon to perform a more ergonomic and 'intuitive' tumorectomy and to approach even more difficult cases, such as large, intraparenchymal or perihilar tumors [26,27]. In these latter cases, when the depth of the lesion or the proximity to important vascular structures makes the procedure more challenging, the adoption of the TE technique can be decisive, as the blunt dissection provides a clear dissection plane identification, helping the surgeon to discriminate the natural cleavage plane existing between the tumor and the renal parenchyma. Moreover, TE provides maximal parenchymal preservation and minimizes incidental calyceal tearing or vascular injuries [32-34].

"...the 3D vision associated with the 'endowrist' technology allows for excellent vision of the operative field and the possibility of dissecting the tissue optimally by varying the degree of incidence with the target structures ... [allowing] the surgeon to perform a more ergonomic and 'intuitive' tumorectomy."

The reconstructive phase of the da Vinci system has the clear advantage of being rapid and effective, since the sutures can be placed very precisely and with a considerable reduction of time, as there is no need to place both the resection bed and the needle holder in the most convenient position. The result of this higher precision and velocity reflects on WIT and on intra- and

post-operative complication rates. Indeed, a recent multicenter analysis that examined surgical outcomes from three experienced robotic surgeons reported significantly shorter WIT for RAPN when compared with LPN (19.7 vs 28.4 min; p = 0.0001) and reported a postoperative complication rate for RAPN of 9.8%, comparing favorably with the postoperative complication rate in both LPN (18.6%) and OPN (13.7%) [25]. Furthermore, a prospective report on 86 consecutive patients who underwent LPN (n = 59) or RAPN (n = 27) showed that an early unclamping technique was used for 22 patients (82%) in the RAPN cohort and six patients (10%) in the LPN cohort (p < 0.001), with a lower WIT in the RAPN cohort (mean: 18.5 vs 28.0 min; p < 0.001) [35]. Additionally, RAPN has been shown to have a relatively shorter learning curve when compared with LPN [25]. The widespread use of single-port RAPN will require substantial changes in existing robotic instrumentation, since at present it has no proven efficacy and is of interest only for anecdotal reports [36]. In conclusion, the favorable early-intermediate outcomes of RAPN will extend the benefits of the minimally invasive NSS to a wider audience of patients and surgeons, making RAPN both the present and imminent future of the conservative treatment of kidney cancer. Moreover, the da Vinci Surgical System provides the possibility of a precise TE, allowing maximal parenchymal preservation and minimizing incidental vascular and calyceal tearing.

Financial & competing interests disclosure

The authors have no relevant affiliations or financial involvement with any organization or entity with a financial interest in or financial conflict with the subject matter or materials discussed in the manuscript. This includes employment, consultancies, honoraria, stock ownership or options, expert testimony, grants or patents received or pending, or royalties.

No writing assistance was utilized in the production of this manuscript.

References

- Jemal A, Bray F, Center MM, Ferlay J, Ward E, Forman D. Global cancer statistics. CA Cancer J. Clin. 61(2), 69–90 (2011).
- Cooperberg MR, Mallin K, Ritchey J, Villalta JD, Carroll PR, Kane CJ. Decreasing size at diagnosis of stage 1 renal cell carcinoma: analysis from the National Cancer Data Base, 1993 to 2004. J. Urol. 179(6), 2131–2135 (2008).
- 3 Kane CJ, Mallin K, Ritchey J, Cooperberg MR, Carroll PR. Renal cell cancer stage migration: analysis of the National Cancer Data Base. *Cancer* 113(1), 78–83 (2008).
- 4 Tsui KH, Shvarts O, Smith RB et al. Renal cell carcinoma: prognostic significance of incidentally detected tumors. J. Urol. 163, 426–430 (2000).
- 5 Jemal A, Siegel R, Xu J et al. Cancer statistics, 2010. CA Cancer J. Clin. 60, 277–300 (2010).
- 6 Cooperberg MR, Mallin K, Kane CJ, Carroll PR. Treatment trends for stage I renal cell carcinoma. *J. Urol.* 186(2), 394–399 (2011).
- 7 Huang WC, Levey AS, Serio AM et al. Chronic kidney disease after nephrectomy in patients with renal cortical tumours: a retrospective cohort study. Lancet Oncol. 7, 735–740 (2006).
- 8 Weight CJ, Larson BT, Fergany AF et al. Nephrectomy induced chronic renal insufficiency is associated with increased risk of cardiovascular death and death from any cause in patients with localized cT1b renal masses. J. Urol. 183(4), 1317–1323 (2010).

- Ljungberg B, Cowan N, Hanbury DC et al. EAU guidelines on renal cell carcinoma: the 2010 update. Eur. Urol. 58(3), 398–406 (2010).
- Antonelli A, Ficarra V, Bertini R; members of the SATURN Project LUNA Foundation. Elective partial nephrectomy is equivalent to radical nephrectomy in patients with clinical T1 renal cell carcinoma: results of a retrospective, comparative, multi-institutional study. BJU Int. doi:10.1111/j.1464-410X. 2011.10431.x (2011) (Epub ahead of print).
- Leibovich BC, Blute ML, Cheville JC, Lohse CM, Weaver AL, Zincke H. Nephron sparing surgery for appropriately selected renal cell carcinoma between 4 and 7 cm results in outcome similar to radical nephrectomy. *J. Urol.* 171(3), 1066–1070 (2004).
- 12 Patard JJ, Shvarts O, Lam JS et al. Safety and efficacy of partial nephrectomy for all T1 tumors based on an international multicenter experience. J. Urol. 171(6 Pt 1), 2181–2185 (2004).
- 13 Antonelli A, Cozzoli A, Nicolai M et al. Nephron-sparing surgery versus radical nephrectomy in the treatment of intracapsular renal cell carcinoma up to 7 cm. Eur. Urol. 53(4), 803–809 (2008).
- 14 Minervini A, Serni S, Tuccio A et al. Simple Enucleation Versus Radical Nephrectomy in the Treatment of pT1a and pT1b Renal Cell Carcinoma. Ann. Surg. Oncol. doi:10.1245/s10434-011-2003-x (2011) (Epub ahead of print).
- 15 Carini M, Minervini A, Masieri L, Lapini A, Serni S. Simple enucleation for the treatment of PT1a renal cell carcinoma:

- our 20-year experience. *Eur. Urol.* 50(6), 1263–1268; discussion 1269–1271 (2006).
- 16 Carini M, Minervini A, Lapini A, Masieri L, Serni S. Simple enucleation for the treatment of renal cell carcinoma between 4 and 7 cm in greatest dimension: progression and long-term survival. *J. Urol.* 175(6), 2022–2026; discussion 2026 (2006).
- 17 Minervini A, Serni S, Tuccio A et al. Local recurrence after tumour enucleation for renal cell carcinoma with no ablation of the tumour bed: results of a prospective single-centre study. BJU Int. 107(9), 1394–1399 (2011).
- 18 Laryngakis NA, Van Arsdalen KN, Guzzo TJ, Malkowicz SB. Tumor enucleation: a safe treatment alternative for renal cell carcinoma. Expert Rev. Anticancer Ther. 11(6), 893–899 (2011).
- Minervini A, Tuccio A, Lapini A et al. Review of the current status of tumor enucleation for renal cell carcinoma. Arch. Ital. Urol. Androl. 2, 65–71 (2009).
- 20 Winfield HN, Donovan JF, Godet AS, Clayman RV. Laparoscopic partial nephrectomy: initial case report for benign disease. J. Endourol. 7, 521–526 (1993).
- 21 Lane BR, Gill IS. 7-year oncological outcomes after laparoscopic and open partial nephrectomy. *J. Urol.* 183(2), 473–479 (2010).
- 22 Gill IS, Kavoussi LR, Lane BR *et al*. Comparison of 1,800 laparoscopic and open partial nephrectomies for single renal tumors. *J. Urol.* 178, 41–46 (2007).
- Thompson RH, Lane BR, Lohse CM *et al.*Every minute counts when the renal hilum is clamped during partial nephrectomy. *Eur. Urol.* 58(3), 340–345 (2010).

www.expert-reviews.com

- 24 Gettman MT, Blute ML, Chow GK, Neururer R, Bartsch G, Peschel R. Robotic-assisted laparoscopic partial nephrectomy: technique and initial clinical experience with DaVinci robotic system. *Urology* 64, 914–918 (2004).
- 25 Benway BM, Bhayani SB, Rogers CG et al. Robot assisted partial nephrectomy versus laparoscopic partial nephrectomy for renal tumors: a multi-institutional analysis of perioperative outcomes. J. Urol. 182, 866–872 (2009).
- 26 Dulabon LM, Kaouk JH, Haber GP et al. Multi-institutional analysis of robotic partial nephrectomy for hilar versus nonhilar lesons in 446 consecutive cases. Eur. Urol. 59(3), 325–330 (2011).
- 27 Patel MN, Krane LS, Bhandari A et al. Robotic partial nephrectomy for renal tumors larger than 4 cm. Eur. Urol. 57, 310–316 (2010).
- 28 Ng CK, Gill IS, Patil MB *et al.* Anatomic renal artery branch microdissection to facilitate zero-ischemia partial nephrectomy. *Eur. Urol.* doi:10.1016/j. eururo.2011.08.040 (2011) (Epub ahead of print).

- Tobis S, Knopf J, Silvers C et al. Near infrared fluorescence imaging with robotic assisted laparoscopic partial nephrectomy: initial clinical experience for renal cortical tumors. J. Urol. 186(1), 47–52 (2011).
- 30 Rogers CG, Laungani R, Bhandari A et al. Maximizing console surgeon independence during robot-assisted renal surgery by using the Fourth Arm and TilePro. J. Endourol. 23(1), 115–121 (2009).
- 31 Rogers CG, Singh A, Blatt AM, Linehan WM, Pinto PA. Robotic partial nephrectomy for complex renal tumors: surgical technique. *Eur. Urol.* 53, 514–523 (2008).
- Minervini A, Vittori G, Lapini A et al. Morbidity of tumour enucleation for renal cell carcinoma (RCC): results of a single-centre prospective study. BJU Int. doi:10.1111/j.1464-410X.2011.10360.x (2011) (Epub ahead of print).
- 33 Minervini A, di Cristofano C, Lapini A et al. Histopathologic analysis of peritumoral pseudocapsule and surgical

- margin status after tumor enucleation for renal cell carcinoma. *Eur. Urol.* 55(6), 1410–1418 (2009).
- 34 Lapini A, Serni S, Minervini A, Masieri L, Carini M. Progression and long-term survival after simple enucleation for the elective treatment of renal cell carcinoma: experience in 107 patients. J. Urol. 174(1), 57–60; discussion 60 (2005).
- 35 Williams SB, Kacker R, Alemozaffar M, Francisco IS, Mechaber J, Wagner AA. Robotic partial nephrectomy versus laparoscopic partial nephrectomy: a single laparoscopic trained surgeon's experience in the development of a robotic partial nephrectomy program. *World J. Urol.* doi:10.1007/s00345-011-0648-5 (2011) (Epub ahead of print).
- 36 Haber GP, White MA, Autorino R et al. Novel robotic da Vinci instruments for laparoendoscopic single-site surgery. Urology 76(6), 1279–1282 (2011).

Expert Rev. Anticancer Ther. 11(12), (2011)