

Hindawi Publishing Corporation
Case Reports in Medicine
Volume 2010, Article ID 489627, 3 pages
doi:10.1155/2010/489627

Case Report

Occupational Protein Contact Dermatitis: Two Case Reports

Joana Rocha, Teresa Pereira, Artur Sousa-Basto, and Celeste Brito

Department of Dermatology, Braga Hospital, Apartado 2242, 4701-965 Braga, Portugal

Correspondence should be addressed to Joana Rocha, joanacgomesrocha@hotmail.com

Received 6 June 2010; Accepted 3 August 2010

Academic Editor: Ting Fan Leung

Copyright © 2010 Joana Rocha et al. This is an open access article distributed under the Creative Commons Attribution License, which permits unrestricted use, distribution, and reproduction in any medium, provided the original work is properly cited.

Protein contact dermatitis (PCD) is a contact dermatitis caused by high-molecular-weight proteins. This entity has been reported with increasing frequency, most commonly as occupational hand dermatitis in food handlers. Clinically, it is characterized by a chronic and recurrent dermatitis with erythema, scaling, and fissures with acute exacerbations occurring a few minutes after contact with offending allergen. We report two cases in confectioners who presented with chronic hand dermatitis.

1. Case Reports

Case 1. A 27-year-old man, confectionery worker since he was 16 years old, presented with a history of chronic hand eczema, with acute exacerbations consisting of itching and erythema a few minutes after handling eggs. Some symptomatic relief was reported with glove protection. He had no respiratory, ocular, or digestive symptoms and no past history of atopy. His dermatitis improved during weekends and holidays but worsened when he returned to work. Clinical examination showed a highly pruriginous chronic eczema characterized by erythematous and scaly lesions and fissures in the back of the hands, fingers, and forearms, mainly on the right (Figure 1).

Case 2. A 43-year-old confectionery worker (for 28 years) presented with chronic hand eczema. He referred to exacerbation of the symptoms a few minutes after handling eggs. He had no respiratory, ocular, or digestive symptoms and did not regularly wear protective gloves. He had family and personal history of atopic dermatitis. Clinical examination revealed erythematous and scaly highly pruriginous lesions and fissures in hands and forearms and paronychia (Figure 2).

2. Work-Up and Treatment

In both patients, patch test was performed with the Portuguese standard and bakery series and patients' own

products. The allergens were applied to the upper back skin via an aluminium well and removed after 48 hours. There were no positive reactions after 72 hours.

Total serum IgE was high in the first case (316 UI/mL) and within normal range in the second.

RAST test was also performed (IMMULITE 2000 3gAllergy Specific IgE). Allergen-specific IgE was high for egg white, egg yolk, and wheat and rye flour in the first case (31,20 kU/L; 6,19 kU/L; 3,15 kU/L and 0,64 kU/L, resp.) and for egg white (2,26 kU/L) and egg yolk (0,391 kU/L) in the second.

Skin prick tests were performed according to the international standards using the patients' own products. After 20 minutes, both patients developed a positive reaction to egg white and egg yolk. A positive reaction to rye flour was seen in the first case.

There was no worsening of the symptoms after skin tests.

Based on the patch, prick, and RAST tests, PCD with immediate-type sensitization was diagnosed.

Oral antihistamines and topical corticosteroids were prescribed with partial improvement of lesions, but both patients maintained acute exacerbations after contact with the responsible allergen. With regular use of protective gloves, the second patient's dermatitis' flares became rare.

3. Discussion

The term PCD was introduced in 1976 by Hjorth and Peterson [1] to describe a chronic and recurrent dermatitis



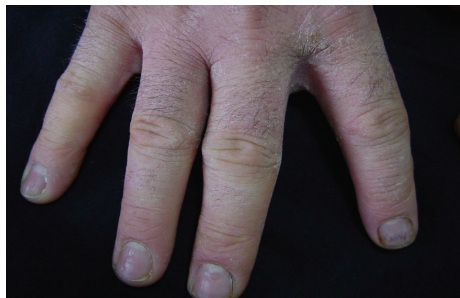

FIGURE 1: Hand eczema (Case 1).



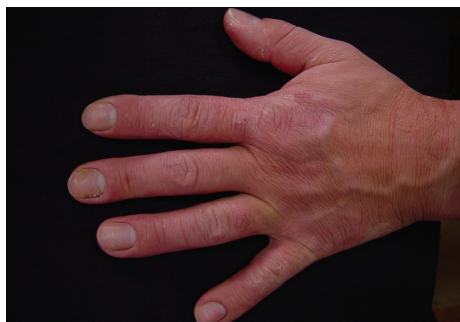

FIGURE 2: Hand eczema and paronychia (Case 2).

caused by contact with proteinaceous material observed in sandwich makers.

Its incidence is unknown, with an estimated prevalence varying from 5 to 10% [2].

It is characterized by a chronic and recurrent dermatitis with erythema, scaling, and fissures with immediate urticarial or vesiculous exacerbation occurring within few minutes after exposure to the causative protein allergen [3]. The hands are the most commonly affected site and usually in a diffuse manner. Some cases of chronic paronychia were considered a variety of PCD, with redness and swelling of the proximal nail folds [4].

It has been reported in many occupations (confectionery workers, bakers, cooks, kitchen workers, farmers, veterinarians, florists, and health workers) but mostly affects food handlers [4–9]. In 50% of the cases, an atopic history can be found [2, 10]. However, other conditions may also be responsible for the ability of high-molecular-weight substances to pass the epidermis and lead to sensitization [11]. Food can act both as irritant and allergen. Food handlers are at risk of developing dermatitis due to food sensitization or skin damage directly from their irritant effects, as well as from the wet environment that accompanies food preparation. When the allergen is volatile, respiratory and ocular symptoms (rhinitis, asthma, and conjunctivitis) can coexist [12, 13].

The pathogenesis of PCD is not entirely clear although most authors believe that it results from type I allergy to large-molecular-weight substances [10], that probably penetrate through a less effective skin barrier, either as a result of atopic eczema or irritant contact dermatitis. However, others

believe that PCD results from combined type I (immediate) and type IV (delayed) IgE hypersensitivity [14]. In our cases, as in the original cases of Hjorth and Roed-Petersen, PCD may have been caused by an IgE-mediated immediate allergy combined with irritant factors.

The clinical picture, positive work relation, and allergological tests lead to the diagnosis of PCD, but standardized diagnostic criteria are not yet available. Diagnosis requires skin tests (preferably performed with fresh material), particularly open tests, prick tests, or scratch tests [2]. Positive reactions are observed after a few minutes. In some cases, specific IgE to the substance can be detected. However, RAST tests are not as sensitive as skin tests and are not available for every suspected allergen [15]. Although PCD presents clinically as chronic eczema, patch tests are usually negative [2].

Both of our patients had the clinical picture of egg yolk and egg white PCD, associated with positive prick and RAST tests. Although the first patient had positive RAST test to wheat and rye flour and a positive prick test to rye flour, he did not report acute exacerbations after handling flour alone, and he denied respiratory and ocular symptoms.

In conclusion, the presence of PCD in food handlers with chronic eczema is not infrequent. In every case of occupation-related contact dermatitis, a careful allergologic evaluation of type I allergies should be performed. In PCD suspects, particularly food handlers with hand eczema, it is important to perform a prick test with their own food, especially in the presence of a history of immediate irritation after contact with certain foods. The detection of the causative allergen and its avoidance may lead to the resolution of the dermatitis.

Disclosure

The authors have no conflicts of interest or proprietary interest in any of the products mentioned in the text.

References

- [1] N. Hjorth and J. Roed-Petersen, "Occupational protein contact dermatitis in food handlers," *Contact Dermatitis*, vol. 2, no. 1, pp. 28–42, 1976.
- [2] M.-S. Doutre, "Occupational contact urticaria and protein contact dermatitis," *European Journal of Dermatology*, vol. 15, no. 6, pp. 419–424, 2005.
- [3] J. Roed-Petersen and B. B. Knudsen, "Protein contact dermatitis: aimed testing with foods," *Contact Dermatitis*, vol. 42, no. 5, pp. 281–282, 2000.
- [4] C. Amaro and A. Goossens, "Immunological occupational contact urticaria and contact dermatitis from proteins: a review," *Contact Dermatitis*, vol. 58, no. 2, pp. 67–75, 2008.
- [5] M. D. Anliker, S. Borelli, and B. Wüthrich, "Occupational protein contact dermatitis from spices in a butcher: a new presentation of the mugwort-spice syndrome," *Contact Dermatitis*, vol. 46, no. 2, pp. 72–74, 2002.
- [6] J. Hafner, C. E. Riess, and B. Wüthrich, "Protein contact dermatitis from paprika and curry in a cook," *Contact Dermatitis*, vol. 26, no. 1, pp. 51–52, 1992.

- [7] D. Iliev and B. Wüthrich, "Occupational protein contact dermatitis with type I allergy to different kinds of meat and vegetables," *International Archives of Occupational and Environmental Health*, vol. 71, no. 4, pp. 289–292, 1998.
- [8] L. Schäfer, J. Hafner, B. Wüthrich, and C. Bucher, "Occupational protein contact dermatitis from shrimps: a new presentation of the crustacean-mite syndrome," *Contact Dermatitis*, vol. 46, no. 3, pp. 181–182, 2002.
- [9] B. Wüthrich, "Contact urticaria and protein contact dermatitis to food," in *Clin Immunology and Allergy in Medicine*, G. Marone, Ed., chapter 23, pp. 175–182, JGC Editions, Naples, Italy, 2003.
- [10] V. Janssens, M. Morren, A. Dooms-Goossens, and H. Degreef, "Protein contact dermatitis: myth or reality?" *British Journal of Dermatology*, vol. 132, no. 1, pp. 1–6, 1995.
- [11] F. Berard, J.-P. Marty, and J.-F. Nicolas, "Allergen penetration through the skin," *European Journal of Dermatology*, vol. 13, no. 4, pp. 324–330, 2003.
- [12] J. H. Edwards, K. McConnochie, D. M. Trotman, G. Collins, M. J. Saunders, and S. M. Latham, "Allergy to inhaled egg material," *Clinical Allergy*, vol. 13, no. 5, pp. 427–432, 1983.
- [13] J. G. Blanco Carmona, S. Juste Picon, M. Garces Sotillos, and P. Rodriguez Gaston, "Occupational asthma in the confectionary industry caused by sensitivity to egg," *Allergy*, vol. 47, no. 2, pp. 190–191, 1992.
- [14] L. Kanerva and T. Estlander, "Immediate and delayed skin allergy from cow dander," *American Journal of Contact Dermatitis*, vol. 8, no. 3, pp. 167–169, 1997.
- [15] E. F. Chan and C. Mowad, "Contact dermatitis of foods and spices," *American Journal of Contact Dermatitis*, vol. 9, no. 2, pp. 71–79, 1998.