

RESEARCH ARTICLE

Open Access



A phase II trial of S-1 and oxaliplatin in patients with advanced hepatocellular carcinoma

Dae-Won Lee[†], Kyung-Hun Lee^{1†}, Hee-Jun Kim³, Tae-Yong Kim^{1,2}, Jin-Soo Kim⁴, Sae-Won Han^{1,2}, Do-Youn Oh^{1,2}, Jee Hyun Kim⁵, Seock-Ah Im^{1,2} and Tae-You Kim^{1,2*}

Abstract

Background: Oxaliplatin is a platinum derivative that has shown efficacy in advanced hepatocellular carcinoma. S-1 is an oral fluoropyrimidine that has substituted for 5-fluorouracil in many cancers. This was a multicenter, open-label, single-arm phase II trial that evaluated the efficacy of S-1 and oxaliplatin (SOX) in advanced hepatocellular carcinoma. All patients included in the present study were systemic treatment-naïve. Prior treatment with sorafenib was allowed, but other treatments were not.

Methods: Patients received S-1 (40 mg/m² twice daily from day 1–14) and oxaliplatin (130 mg/m² on day 1) every 3 weeks. The primary end point was time to progression (TTP). Secondary end points included progression-free survival, overall survival (OS), response rate, and safety profile.

Results: Thirty six patients with advanced hepatocellular carcinoma were included in this study. The median TTP was 3.0 months (95% confidence interval (CI), 0.75–5.25), and the median OS was 10.3 months (95% CI, 6.4–14.3). Bone metastasis was associated with poorer TTP and OS. The efficacy of SOX was unaffected by prior sorafenib or locoregional therapy. The objective response rate was 13.9%. No grade 4 toxicity or death from adverse events occurred. The most common grade 3 toxicities were neutropenia (13.9%), thrombocytopenia (13.9%), and diarrhea (8.3%).

Conclusions: Although this trial did not meet its primary end point, the SOX regimen showed comparable efficacy and safety to the 5-fluorouracil, leucovorin, and oxaliplatin (FOLFOX) regimen. As the SOX regimen is easier for patients, SOX may be a reasonable substitute for FOLFOX in hepatocellular carcinoma.

Trial registration: Clinicaltrials.gov [NCT01429961](https://clinicaltrials.gov/ct2/show/study/NCT01429961). Registered 7 September 2011.

Keywords: Hepatocellular carcinoma, Chemotherapy, Phase II, Oxaliplatin, S-1

Background

Liver cancer is the second and sixth most frequent cause of death from cancer in men and women, respectively [1]. Overall, 70% to 90% of liver cancers are hepatocellular carcinoma, which has poorer prognosis, as most patients are diagnosed at advanced stages and have underlying hepatic dysfunction [2]. Sorafenib, a multi-tyrosine kinase inhibitor, has shown efficacy in advanced hepatocellular

carcinoma and is the only molecular targeted agent approved for hepatocellular carcinoma based on two phase III trials [3, 4].

Hepatocellular carcinoma is highly refractory to conventional systemic chemotherapy [5]. Although doxorubicin is a palliative treatment in hepatocellular carcinoma, no studies have found strong evidence for the survival benefit of doxorubicin. However, in a phase III clinical trial performed in Asia (EACH trial) which compared the efficacy of FOLFOX (5-fluorouracil (5-FU), leucovorin, and oxaliplatin) and doxorubicin, FOLFOX showed prolonged progression free survival (PFS, 2.93 months vs. 1.77 months) and overall survival (OS, 6.40 months vs. 4.97 months) compared to doxorubicin [6]. In a study performed in a

* Correspondence: kimty@snu.ac.kr

[†]Equal contributors

¹Department of Internal Medicine, Seoul National University Hospital, 101 Daehang-ro, Jongno-gu, Seoul 110-744, South Korea

²Cancer Research Institute, Seoul National University College of Medicine, Seoul, South Korea

Full list of author information is available at the end of the article



Western population, gemcitabine combined with oxaliplatin showed efficacy (median PFS and OS of 4.5 and 11.0 months, respectively) in a multicenter retrospective study [7]. Although conventional chemotherapy has never been compared directly with sorafenib, these findings show that conventional chemotherapy may be an option for advanced hepatocellular carcinoma patients.

S-1 is an oral fluoropyrimidine agent, consisting of tegafur (a pro-drug of 5-FU), gimeracil, and oteracil. Gimeracil and oteracil decrease 5-FU anti-metabolite degradation and achieve higher concentrations of 5-FU in the plasma and tumor tissues. Recently, 5-FU has been substituted by oral fluoropyrimidines, such as capecitabine or S-1, to treat many cancers based on phase III study results showing comparable efficacy and better safety profiles with oral fluoropyrimidines [8–12]. Therefore, we performed a phase II study to evaluate the efficacy and safety of S-1 and oxaliplatin (SOX) in patients with advanced hepatocellular carcinoma.

Methods

Study design and participants

This study was a multicenter, open-label, single-arm, phase 2 trial that evaluated the efficacy of SOX in advanced hepatocellular carcinoma. Patients with hepatocellular carcinoma of Barcelona Clinic Liver Cancer stage C that was either refractory or not amenable to locoregional therapy were eligible for the present study. Hepatocellular carcinoma was diagnosed based on 2005 AASLD practice guidelines [13]. Either histopathological findings from tumor tissue or non-histological diagnosis based on triphasic CT scan and/or gadolinium enhanced MRI was required [13]. Without histological confirmation, liver mass ≥ 2 cm with characteristic vascularization (either on a triphasic CT scan or gadolinium-enhanced MRI) or AFP ≥ 200 $\mu\text{g/L}$ was required. In patients with a 1 to 2 cm liver mass, characteristic vascularization on both a triphasic CT scan and gadolinium-enhanced MRI were required with concomitant liver cirrhosis. At least one measurable extrahepatic lesion based on the Response Evaluation Criteria in Solid Tumors (RECIST) criteria 1.1 was required. Other main inclusion criteria were an age of over 18 years; Eastern Cooperative Oncology Group performance status (ECOG PS) of 0 to 2; Child-Pugh class A; adequate bone marrow, hepatic, and renal function [absolute neutrophil count (ANC) $\geq 1500/\mu\text{L}$; platelet count $\geq 100,000/\mu\text{L}$, total bilirubin ≤ 2 X upper limit of normal (ULN); serum transaminases ≤ 2.5 X ULN; alkaline phosphatase ≤ 2.5 X ULN; serum creatinine ≤ 1.5 X ULN]. Patients with serum transaminases and alkaline phosphatase ≤ 5 X ULN could be included if they had a normal total bilirubin level. Patients were excluded if they had either previous systemic chemotherapy (except prior sorafenib) or history of another malignancy within the last 5 years.

The study protocol was reviewed and approved by the institutional review board of Seoul National University Hospital, Seoul, Korea [H-1010-054-336]. This study was conducted in accordance with the recommendations of the Declaration of Helsinki for biomedical research involving human subjects and the Guidelines for Good Clinical Practice (ClinicalTrials.gov Identifier: NCT01429961). Written informed consent was obtained from each patient before enrollment.

Treatment and dose modification

S-1 was administered orally at a dose of 40 mg/m^2 twice daily for 14 days (80 $\text{mg/m}^2/\text{day}$), followed by a 7-day rest period. Oxaliplatin was given as a 120-minute infusion on day 1 of each cycle at a dose of 130 mg/m^2 . Dose reduction of S-1 (30 mg/m^2 twice daily, which is 60 $\text{mg/m}^2/\text{day}$) and Oxaliplatin (100 mg/m^2) was allowed per the discretion of the treating physician, as most patients with HCC have compensated liver cirrhosis despite a Child-Pugh class A score. Treatment was repeated every 3 weeks until disease progression, unacceptable toxicity, or withdrawal of patient consent. Drug administration was delayed until an ANC of $\geq 1500/\mu\text{L}$ and platelet counts of $\geq 100,000/\mu\text{L}$, and recovery from non-hematological toxicity to baseline or less than or equal to grade 1. S-1 was reduced to a dose of 30 mg/m^2 twice daily (60 $\text{mg/m}^2/\text{day}$) and oxaliplatin was reduced to a dose of 100 mg/m^2 on all subsequent cycles for febrile neutropenia, grade 4 neutropenia, grade 3/4 thrombocytopenia, or greater than or equal to grade 3 non-hematological toxic effects.

Assessment

Baseline assessments included medical history, physical examination, electrocardiography, chest X-rays, abdominal and pelvic CT scans (gadolinium enhanced MRI when necessary), complete blood counts, serum electrolytes and chemistry, and urine analysis. Tumor response was assessed using RECIST criteria 1.1, with contrast-enhanced triphasic CT scans at baseline and every two cycles (6 weeks). Toxicity was evaluated at each cycle per the National Cancer Institute Common Terminology Criteria for Adverse Events, version 3.0.

Statistical analysis

The primary end point of this study was time to progression (TTP), which was defined as the time from study enrollment to tumor progression. Deaths without progressive disease were censored in the TTP analysis. Secondary end points were OS, PFS, response rate, and toxicity. OS was calculated from the date of study enrollment to the date of death. PFS was defined as the interval between the date of study enrollment and first date of documented progressive disease or the date of death.

from any cause. Tumor response was assessed using RECIST criteria 1.1. TTP, PFS, and OS were estimated using the Kaplan-Meier method and comparisons were made using log-rank tests. Statistical analysis was performed using SPSS software for Windows, version 18.0 (SPSS, Chicago, IL, USA).

We hypothesized an increased TTP from 2.8 months to 4.0 months in the SOX group. With an alpha of 0.10 and a power of 80%, 34 patients were required for this study. Considering a 10% loss to follow-up rate, the target enrollment was 38 patients.

Results

Patient characteristics

Between May 27, 2011, and August 28, 2014, 36 patients were enrolled. All patients included in our cohort met the diagnostic criteria for both 2005 and 2010 AASLD guidelines [14]. Baseline characteristics of the patients are summarized in Table 1. The median patient age was 58 years (range, 21–74), and 33 patients (91.7%) were male. All patients had at least 1 extrahepatic measurable lesion and good ECOG PS. Per the inclusion criteria, all patients were classified as Child-Pugh class A and had adequate hepatic function. On the baseline CT/MRI, 94.4% (34/36) showed liver cirrhosis. Of the 36 patients, 31 patients were treated with prior sorafenib or locoregional therapy (TACE, PEIT, or RFA). One patient did not receive either prior sorafenib or locoregional therapy.

Efficacy

Response evaluation was available for all 36 patients. One patient achieved a complete response (CR, 2.8%), 4 had a partial response (PR, 11.1%), 13 had stable disease (SD, 36.1%), and 18 had progressive disease (PD, 50.0%). The overall response rate (ORR) was 13.9% and the disease control rate (DCR) was 50.0%.

With a median follow-up of 10.9 months, 35 progression events and 34 deaths occurred. PFS and TTP were the same in our cohort as no patients died without progression. The median TTP and PFS were 3.0 months (95% confidence interval (CI), 0.7–5.3) (Fig. 1), and the median OS was 10.3 months (95% CI, 6.4–14.3) (Fig. 2). The trial did not meet its primary end point of a 4-month TTP. Bone metastasis was associated with poorer survival (hazard ratio (HR) for TTP 2.31, 95% CI 1.02–5.21, $p = 0.045$) (HR for OS 2.36, 95% CI 1.05–5.30, $p = 0.037$) (Fig. 3). Gender, age, PS, AFP level, PIVKA level, prior sorafenib treatment, prior locoregional therapy, and lung or liver metastasis were unassociated with TTP and OS. In patients treated with prior sorafenib (31/36, 86.6%), median TTP and OS were 3.0 (95% CI, 1.2–4.8) months and 9.5 (95% CI, 5.4–13.7) months, respectively.

Table 1 Patient characteristics

	Number of patients (%) (N = 36)
Age	
Median (range)	58 (21–74)
≥ 65 years	10 (27.8%)
Sex	
Male	33 (91.7%)
Female	3 (8.3%)
Hepatocellular carcinoma etiology	
Hepatitis B	26 (72.2%)
Hepatitis C	1 (2.8%)
Alcoholic cirrhosis	8 (22.2%)
Other	1 (2.8%)
Metastatic sites	
Lung	22 (61.1%)
Lymph node	11 (30.6%)
Bone	9 (25.0%)
Other	11 (30.6%)
ECOG PS	
0	23 (63.9%)
1	13 (36.1%)
2	0 (0.0%)
Any prior therapy	
Sorafenib	31 (86.1%)
Locoregional therapy ^a	31 (86.1%)
AFP	
< 200 ng/mL	22 (61.1%)
≥ 200 ng/mL	14 (38.9%)
PIVKA	
< 400 mAU/mL	17 (47.2%)
≥ 400 mAU/mL	19 (52.8%)

Abbreviations: ECOG, Eastern Cooperative Oncology Group, PS performance status

^aincludes transcatheter arterial chemoembolization (TACE), percutaneous ethanol injection therapy (PEIT), and radiofrequency ablation (RFA)

Toxicity

Patients received a total of 199 treatment cycles, with a median of 3 cycles (range, 1–27) per patient. Study treatments were discontinued in 2 patients (5.5%) because of severe adverse events, including spontaneous bacterial peritonitis and hepatocellular carcinoma rupture. Nine patients (25.0%) started chemotherapy at a reduced dose and 27 (75.0%) started chemotherapy at the regular dose. Of the 27 patients who started chemotherapy at the regular dose, 11 (40.7%) had their dose reduced during the chemotherapy cycle due to toxicity. This includes four cases of grade 3 thrombocytopenia, three cases of grade 3



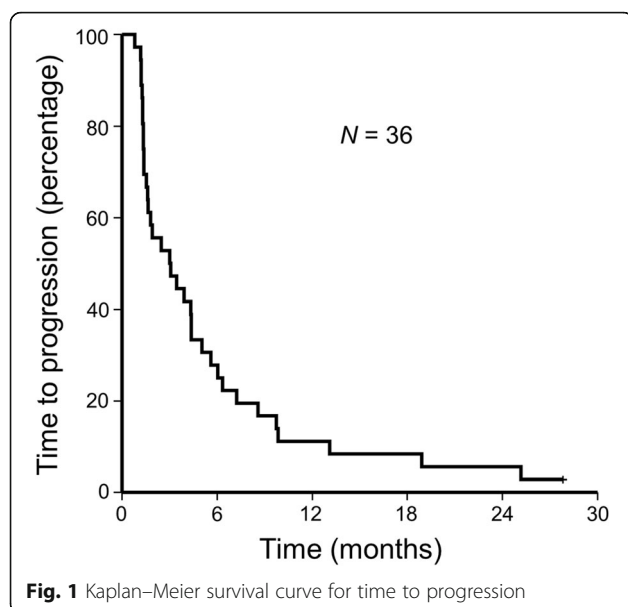

diarrhea, one case of grade 3 neutropenia, one case of grade 3 sensory neuropathy, one case of grade 2 gastrointestinal bleeding, and one case of septic shock due to pneumonia. All 11 patients recovered from the adverse event and received subsequent chemotherapy at a reduced dose. No treatment-related death or grade 4 toxicity occurred during the study. Detailed toxic events per patient are shown in Table 2. The most common adverse event of any grade was sensory neuropathy (52.8%), followed by thrombocytopenia (41.7%), diarrhea (38.9%), nausea (36.1%), anorexia (33.3%), and neutropenia (30.1%). The most common grade 3 toxicities were neutropenia (13.9%), thrombocytopenia (13.9%), and diarrhea (8.3%).



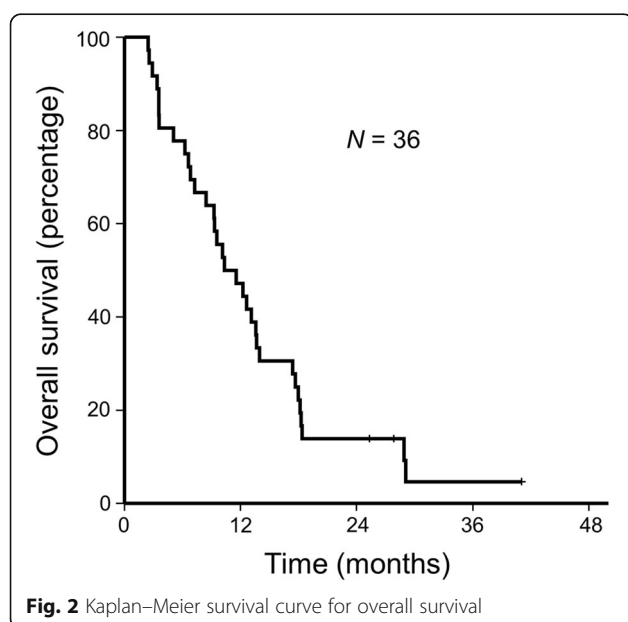

Discussion

The results of our phase 2 study show that the SOX regimen may be an option for managing patients with advanced hepatocellular carcinoma. The median TTP/PFS was 3.0 months (95% CI, 0.7–5.3), median OS was 10.3 months (95% CI, 6.4–14.3), ORR was 13.9%, and DCR was 50.0%. Although the study did not meet its primary end point (TTP of 4.0 months), SOX showed comparable efficacy with FOLFOX in the EACH trial (PFS: 2.93 months, OS: 6.40 months, ORR: 8.15%, DCR: 52.17%) [6].

In this study, no grade 4 toxicity resulted from the SOX regimen. Most adverse events were grade 1/2 and common grade 3 toxicities were neutropenia and thrombocytopenia. However, most patients with grade 3 toxicity were easily managed and tolerated after a dose reduction. Although 2 patients stopped chemotherapy due to severe adverse events, these events (spontaneous bacterial peritonitis and hepatocellular carcinoma rupture) were not directly associated with chemotherapy toxicity. Although we cannot directly compare our results to the EACH trial, the SOX regimen showed a better safety profile than the FOLFOX regimen [6]. Fifty-five percent of patients treated with FOLFOX had an adverse event over grade 3, and 6% died from the severe adverse event. In addition, 23% of patients discontinued FOLFOX chemotherapy due to adverse events.

Sorafenib is the current standard of care in managing advanced hepatocellular carcinoma. Several studies have investigated the efficacy of novel molecular-targeted agents (sunitinib, everolimus, brivanib, linifanib, and ramucirumab) in first-line or second-line settings [15–20]. However, all studies were negative except for regorafenib which showed efficacy in sorafenib-resistant hepatocellular carcinoma [21]. Currently, few options exist to manage patients with advanced hepatocellular carcinoma. In addition, sorafenib efficacy is modest in Asian patients compared to Western patients [3, 4]. Although FOLFOX has not been compared directly with sorafenib, previous results support FOLFOX as a reasonable option for managing advanced hepatocellular carcinoma. In this study we evaluated the efficacy of SOX in advanced hepatocellular carcinoma. S-1 is an oral fluoropyrimidine which can substitute 5-FU in many cancers. Our results show that SOX is comparable to FOLFOX and may be an alternative to FOLFOX. Moreover, TTP and OS were unaffected by whether the patients received prior sorafenib or locoregional therapy. In a single center retrospective study, the SOX regimen showed efficacy comparable to that of sorafenib in advanced hepatocellular carcinoma [22]. Thus, the SOX regimen may be an effective option in pre-treated or treatment-naïve advanced hepatocellular carcinoma patients.

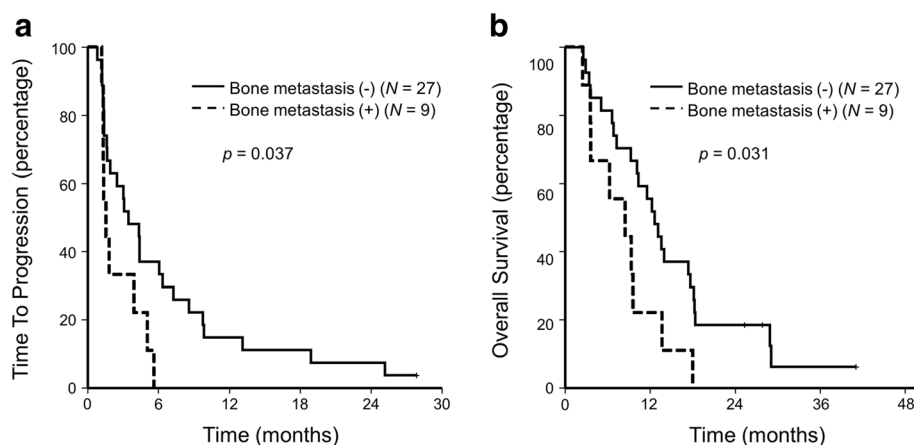

Fig. 3 Kaplan–Meier curves of TTP and OS according to the presence of bone metastasis. Abbreviations: TTP, time to progression; OS, overall survival

In this study, bone metastasis was associated with poorer survival in patients treated with the SOX regimen. As this study was a single-arm study, we cannot determine whether this poorer survival was due to its innate aggressive biology of the metastasis or its resistance to chemotherapy. Although bone is a frequent extrahepatic metastatic site, its prognostic role is unknown [23]. Evidence shows that hepatocellular carcinoma patients with bone metastasis may derive survival benefit from locoregional and/or systemic chemotherapy compared to the best supportive care (OS, 9.7 vs. 2.9 months, log-rank test $p = 0.081$) [24]. Prognostic and predictive roles of bone metastasis in

patients with hepatocellular carcinoma should be assessed in larger studies.

Conclusion

This phase II study indicates that combination therapy with S-1 and oxaliplatin may be effective in patients with advanced hepatocellular carcinoma. Toxicity was moderate, but manageable. Patients with bone metastasis showed poorer survival following SOX treatment. As the SOX regimen shows comparable efficacy with FOLFOX and is easier for patients, SOX may be a reasonable substitute for FOLFOX in patients with advanced hepatocellular carcinoma.

Table 2 Toxicity profile

	All courses (total N = 36)			
	Grade 1	Grade 2	Grade 3	Total
Neutropenia ^a	N/A	6 (16.7%)	5 (13.9%)	11 (30.1%)
Thrombocytopenia ^a	N/A	10 (27.8%)	5 (13.9%)	15 (41.7%)
Bilirubin ^a	N/A	2 (5.6%)	0 (0.0%)	2 (5.6%)
AST/ALT ^a	N/A	1 (2.8%)	1 (2.8%)	2 (5.6%)
Asthenia	4 (11.1%)	3 (8.3%)	1 (2.8%)	8 (22.2%)
Anorexia	10 (27.8%)	2 (5.6%)	0 (0.0%)	12 (33.3%)
Nausea	13 (36.1%)	0 (0.0%)	0 (0.0%)	13 (36.1%)
Vomit	5 (13.9%)	0 (0.0%)	0 (0.0%)	5 (13.9%)
Abdominal pain	7 (19.4%)	1 (2.8%)	0 (0.0%)	8 (22.2%)
Stomatitis	8 (22.2%)	1 (2.8%)	0 (0.0%)	9 (25%)
Diarrhea	8 (22.2%)	3 (8.3%)	3 (8.3%)	14 (38.9%)
Constipation	5 (13.9%)	2 (5.6%)	0 (0.0%)	7 (19.4%)
Sensory neuropathy	14 (38.9%)	4 (11.1%)	1 (2.8%)	19 (52.8%)
Motor neuropathy	0 (0.0%)	1 (2.8%)	0 (0.0%)	1 (2.8%)
Skin rash	2 (5.6%)	1 (2.8%)	0 (0.0%)	3 (8.3%)

Abbreviations: AST Aspartate aminotransferase, ALT Alanine aminotransferase, N/A not assessed

^aToxicities with Grade 2 or more were counted for these items

Abbreviations

5-FU: 5-fluorouracil; ANC: Absolute neutrophil count; CI: Confidence interval; CR: Complete response; DCR: Disease control rate; ECOG PS: Eastern Cooperative Oncology Group performance status; FOLFOX: 5-fluorouracil, leucovorin, and oxaliplatin; HR: Hazard ratio; ORR: Overall response rate; OS: Overall survival; PD: Progressive disease; PFS: Progression free survival; PR: Partial response; RECIST: Response Evaluation Criteria in Solid Tumors; SD: Stable disease; SOX: S-1 and oxaliplatin; TTP: Time to progression; ULN: Upper limit of normal

Acknowledgements

We would like to thank all study participants and medical assistants from cooperating hospitals

Funding

There was no funding for the present study.

Availability of data and materials

Any request for data and materials should be made in writing to the corresponding author, and these will be considered.

Authors' contributions

KHL, DWL, and TYK were involved in study concept and design. KHL, HJK, TYK, JSK, SWH, DYO, JHK, SAI, and TYK involved in data acquisition. Analysis and interpretation of data was done by DWL and KHL. Manuscript writing was made by DWL, KHL, and TYK. Manuscript review and final approval was done by DWL, KHL, HJK, TYK, JSK, SWH, DYO, JHK, SAI, and TYK. All authors read and approved the final manuscript.

Ethics approval and consent to participate

The study protocol was reviewed and approved by the institutional review board of Seoul National University Hospital, Seoul, Korea [H-1010-054-336]. This study was carried out in accordance with the recommendations of the Declaration of Helsinki for biomedical research involving human subjects and the Guidelines for Good Clinical Practice (ClinicalTrials.gov Identifier: NCT01429961). Written informed consent was obtained from each patient before enrollment.

Consent for publication

Not applicable.

Competing interests

The authors declare that they have no competing interest.

Publisher's Note

Springer Nature remains neutral with regard to jurisdictional claims in published maps and institutional affiliations.

Author details

¹Department of Internal Medicine, Seoul National University Hospital, 101 Daehang-ro, Jongno-gu, Seoul 110-744, South Korea. ²Cancer Research Institute, Seoul National University College of Medicine, Seoul, South Korea. ³Department of Internal Medicine, Chung-Ang University College of Medicine, Seoul, South Korea. ⁴Department of Internal Medicine, Seoul Metropolitan Government Seoul National University Boramae Medical Center, Seoul, South Korea. ⁵Department of Internal Medicine, Seoul National University Bundang Hospital, Seongnam, South Korea.

Received: 17 October 2017 Accepted: 23 January 2018

Published online: 05 March 2018

References

- Torre LA, Bray F, Siegel RL, Ferlay J, Lortet-Tieulent J, Jemal A. Global cancer statistics, 2012. *CA Cancer J Clin*. 2015;65:87–108.
- Thomas MB, Jaffe D, Choti MM, Belghiti J, Curley S, Fong Y, Gores G, Kerlan R, Merle P, O'Neil B, et al. Hepatocellular carcinoma: consensus recommendations of the National Cancer Institute clinical trials planning meeting. *J Clin Oncol*. 2010;28:3994–4005.
- Llovet JM, Ricci S, Mazzaferro V, Hilgard P, Gane E, Blanc JF, de Oliveira AC, Santoro A, Raoul JL, Forner A, et al. Sorafenib in advanced hepatocellular carcinoma. *N Engl J Med*. 2008;359:378–90.
- Cheng AL, Kang YK, Chen Z, Tsao CJ, Qin S, Kim JS, Luo R, Feng J, Ye S, Yang TS, et al. Efficacy and safety of sorafenib in patients in the Asia-Pacific region with advanced hepatocellular carcinoma: a phase III randomised, double-blind, placebo-controlled trial. *Lancet Oncol*. 2009;10:25–34.
- Zhu AX. Systemic therapy of advanced hepatocellular carcinoma: how hopeful should we be? *Oncologist*. 2006;11:790–800.
- Qin S, Bai Y, Lim HY, Thongprasert S, Chao Y, Fan J, Yang T-S, Bhudhisawasdi V, Kang WK, Zhou Y, et al. Randomized, multicenter, open-label study of Oxaliplatin plus fluorouracil/Leucovorin versus doxorubicin as palliative chemotherapy in patients with advanced Hepatocellular carcinoma from Asia. *J Clin Oncol*. 2013;31:3501–8.
- Zaanan A, Williet N, Hebban M, Dabakuyo TS, Fartoux L, Mansourbakht T, Dubreuil O, Rosmorduc O, Cattan S, Bonnetain F, et al. Gemcitabine plus oxaliplatin in advanced hepatocellular carcinoma: a large multicenter AGEO study. *J Hepatol*. 2013;58:81–8.
- Cunningham D, Starling N, Rao S, Iveson T, Nicolson M, Coxon F, Middleton G, Daniel F, Oates J, Norman AR, et al. Capecitabine and oxaliplatin for advanced esophagogastric cancer. *N Engl J Med*. 2008;358:36–46.
- Ajani JA, Rodriguez W, Bodoky G, Moiseyenko V, Lichinitser M, Gorbunova V, Vynnychenko I, Garin A, Lang I, Falcon S. Multicenter phase III comparison of cisplatin/S-1 with cisplatin/infusional fluorouracil in advanced gastric or gastroesophageal adenocarcinoma study: the FLAGS trial. *J Clin Oncol*. 2010;28:1547–53.
- Cassidy J, Clarke S, Diaz-Rubio E, Scheithauer W, Figer A, Wong R, Koski S, Lichinitser M, Yang TS, Rivera F, et al. Randomized phase III study of capecitabine plus oxaliplatin compared with fluorouracil/folinic acid plus oxaliplatin as first-line therapy for metastatic colorectal cancer. *J Clin Oncol*. 2008;26:2006–12.
- Porschen R, Arkenau HT, Kubicka S, Greil R, Seufferlein T, Freier W, Kretzschmar A, Graeven U, Grothey A, Hinke A, et al. Phase III study of capecitabine plus oxaliplatin compared with fluorouracil and leucovorin plus oxaliplatin in metastatic colorectal cancer: a final report of the AIO colorectal study group. *J Clin Oncol*. 2007;25:4217–23.
- Muro K, Boku N, Shimada Y, Tsuji A, Sameshima S, Baba H, Satoh T, Denda T, Ina K, Nishina T, et al. Irinotecan plus S-1 (IRIS) versus fluorouracil and folinic acid plus irinotecan (FOLFIRI) as second-line chemotherapy for metastatic colorectal cancer: a randomised phase 2/3 non-inferiority study (FIRIS study). *Lancet Oncol*. 2010;11:853–60.
- Bruix J, Sherman M. Practice guidelines committee AASLD: management of hepatocellular carcinoma. *Hepatology*. 2005;42:1208–36.
- Bruix J, Sherman M. American Association for the Study of liver D: management of hepatocellular carcinoma: an update. *Hepatology*. 2011;53:1020–2.
- Cainap C, Qin S, Huang WT, Chung JJ, Pan H, Cheng Y, Kudo M, Kang YK, Chen PJ, Toh HC, et al. Linifanib versus Sorafenib in patients with advanced hepatocellular carcinoma: results of a randomized phase III trial. *J Clin Oncol*. 2015;33:172–9.
- Cheng AL, Kang YK, Lin DY, Park JW, Kudo M, Qin S, Chung HC, Song X, Xu J, Poggi G, et al. Sunitinib versus sorafenib in advanced hepatocellular cancer: results of a randomized phase III trial. *J Clin Oncol*. 2013;31:4067–75.
- Johnson PJ, Qin S, Park JW, Poon RT, Raoul JL, Philip PA, Hsu CH, Hu TH, Heo J, Xu J, et al. Brivanib versus sorafenib as first-line therapy in patients with unresectable, advanced hepatocellular carcinoma: results from the randomized phase III BRISK-FL study. *J Clin Oncol*. 2013;31:3517–24.
- Llovet JM, Decaens T, Raoul JL, Boucher E, Kudo M, Chang C, Kang YK, Assenat E, Lim HY, Boige V, et al. Brivanib in patients with advanced hepatocellular carcinoma who were intolerant to sorafenib or for whom sorafenib failed: results from the randomized phase III BRISK-PS study. *J Clin Oncol*. 2013;31:3509–16.
- Zhu AX, Kudo M, Assenat E, Cattan S, Kang YK, Lim HY, Poon RT, Blanc JF, Vogel A, Chen CL, et al. Effect of everolimus on survival in advanced hepatocellular carcinoma after failure of sorafenib: the EVOLVE-1 randomized clinical trial. *JAMA*. 2014;312:57–67.
- Zhu AX, Park JO, Ryoo BY, Yen CJ, Poon R, Pastorelli D, Blanc JF, Chung HC, Baron AD, Pfiffer TE, et al. Ramucirumab versus placebo as second-line treatment in patients with advanced hepatocellular carcinoma following first-line therapy with sorafenib (REACH): a randomised, double-blind, multicentre, phase 3 trial. *Lancet Oncol*. 2015;16:859–70.
- Bruix J, Merle P, Granito A, Huang Y-H, Bodoky G, Yokosuka O, Rosmorduc O, Breder V, Gerolami R, Masi G, et al. LBA-03Efficacy and safety of regorafenib versus placebo in patients with hepatocellular carcinoma (HCC)

progressing on sorafenib: results of the international, randomized phase 3 RESORCE trial. *Ann Oncol.* 2016;27:ii140–1.

22. Lv Y, Liang R, Hu X, Liu Z, Liao X, Lin Y, Yuan C, Liao S, Li Q, Zhang J, et al. Combination of oxaliplatin and S-1 versus sorafenib alone in patients with advanced hepatocellular carcinoma. *Pharmazie.* 2014;69:759–63.
23. Natsuizaka M, Omura T, Akaike T, Kuwata Y, Yamazaki K, Sato T, Karino Y, Toyota J, Suga T, Asaka M. Clinical features of hepatocellular carcinoma with extrahepatic metastases. *J Gastroenterol Hepatol.* 2005;20:1781–7.
24. Kim SU, Kim DY, Park JY, Ahn SH, Nah HJ, Chon CY, Han KH. Hepatocellular carcinoma presenting with bone metastasis: clinical characteristics and prognostic factors. *J Cancer Res Clin Oncol.* 2008;134:1377–84.

Submit your next manuscript to BioMed Central
and we will help you at every step:

- We accept pre-submission inquiries
- Our selector tool helps you to find the most relevant journal
- We provide round the clock customer support
- Convenient online submission
- Thorough peer review
- Inclusion in PubMed and all major indexing services
- Maximum visibility for your research

Submit your manuscript at
www.biomedcentral.com/submit

