

## Efficacy of Azithromycin and Miltefosine in Experimental Systemic Pythiosis in Immunosuppressed Mice

Erico S. Loreto,<sup>a,b</sup> Juliana S. M. Tondolo,<sup>b,c</sup> Francielli P. K. de Jesus,<sup>c</sup> Camila M. Verdi,<sup>a</sup> Carla Weiblen,<sup>d</sup> Maria I. de Azevedo,<sup>e</sup> Glaucia D. Kommers,<sup>f</sup> Janio M. Santurio,<sup>c</sup> Régis A. Zanette,<sup>g</sup> Sydney H. Alves<sup>a</sup>

<sup>a</sup>Programa de Pós-Graduação em Ciências Farmacêuticas, Universidade Federal de Santa Maria, Santa Maria, RS, Brazil

<sup>b</sup>Sobresp Faculdade de Ciências da Saúde, Santa Maria, RS, Brazil

Antimicrobial Agents

MICROBIOLOGY and Chemotherapy®

AMERICAN SOCIETY FOR

«Programa de Pós-Graduação em Farmacologia, Universidade Federal de Santa Maria, Santa Maria, RS, Brazil

<sup>d</sup>Programa de Pós-graduação em Medicina Veterinária, Universidade Federal de Santa Maria, Santa Maria, RS, Brazil

e Departamento de Medicina Veterinária Preventiva, Escola de Veterinária, Universidade Federal de Minas Gerais, Belo Horizonte, MG, Brazil

fLaboratório de Patologia Veterinária, Departamento de Patologia, Universidade Federal de Santa Maria, Santa Maria, RS, Brazil

Programa de Pós-Graduação em Ciências Biológicas: Farmacologia e Terapêutica, Universidade Federal do Rio Grande do Sul, Porto Alegre, RS, Brazil

**ABSTRACT** We evaluated the efficacy of azithromycin (50 mg/kg, every 12 h [q12h] orally) and miltefosine (25 mg/kg, q24h orally) treatments in an experimental model of vascular/disseminated pythiosis in immunosuppressed mice. Azithromycin was the only treatment able to reduce mortality. The histopathological findings showed acute vascular inflammation, pathogen dissemination, necrotizing myositis, neuritis, and arteritis. The results suggest that azithromycin, but not miltefosine, may have clinical relevance in the treatment of vascular/disseminated pythiosis.

KEYWORDS Pythium insidiosum, azithromycin, miltefosine, treatment

Pythiosis is a life-threatening infectious disease in humans and other mammals for which there is no proven standard treatment (1, 2). Subcutaneous and gastrointestinal pythiosis are the clinical forms most commonly observed in animals, while in humans, ocular and vascular pythiosis account for approximately 90% of cases (1, 2) and have high rates of morbidity and mortality (2–6).

Although *Pythium insidiosum* has a similar morphology to filamentous fungi, monotherapy with antifungal drugs without aggressive surgical interventions has proved to be ineffective (1, 2, 6) in most of the cases evaluated, which can be explained by the incomplete ergosterol biosynthetic pathway (7) observed in this microorganism. In this context, the development of new therapeutic strategies is necessary to improve the treatment of pythiosis.

It is interesting to note that several classes of antibacterial drugs that are inhibitors of protein synthesis have *in vitro* (8, 9) and *in vivo* (10) antimicrobial activity against *P. insidiosum*. Indeed, two cases of presumptive *P. insidiosum* keratitis were successfully treated with a combination of azithromycin and linezolid (11) or voriconazole (12). However, favorable (9) and failure (13) responses to azithromycin-linezolid therapy in a series of cases of patients with *P. insidiosum* keratitis have been reported. Another drug we highlight is miltefosine. Although this drug is recognized for its antileishmanial activity, this compound has demonstrated antimicrobial activity *in vitro* and *in vivo* against pathogenic fungi (14) and *in vitro* against *P. insidiosum* (15).

Considering the difficulty of treating pythiosis (2-4), the cases of favorable responses to azithromycin treatment (9-12), and the potential cidal effect of miltefosine *in vitro* against *P. insidiosum* (15), the treatment of vascular pythiosis with these drugs should be explored. In this context, this study aimed to investigate the utility of a murine immunosuppressive model of systemic/vascular pythiosis in the evaluation of

**Citation** Loreto ES, Tondolo JSM, de Jesus FPK, Verdi CM, Weiblen C, de Azevedo MI, Kommers GD, Santurio JM, Zanette RA, Alves SH. 2019. Efficacy of azithromycin and miltefosine in experimental systemic pythiosis in immunosuppressed mice. Antimicrob Agents Chemother 63:e01385-18. https://doi.org/10 .1128/AAC.01385-18.

**Copyright** © 2018 American Society for Microbiology. All Rights Reserved.

Address correspondence to Erico S. Loreto, erico.loreto@gmail.com.

Received 30 June 2018 Returned for modification 30 July 2018 Accepted 15 October 2018

Accepted manuscript posted online 29 October 2018 Published 21 December 2018

Published 21 December 2018

therapeutic approaches and to determine the efficacy of azithromycin and miltefosine against *P. insidiosum in vivo*.

Azithromycin (EMS Pharma, Brazil) in an oral suspension and miltefosine (Milteforan; Virbac, Brazil) in an oral liquid veterinary pharmaceutical composition were commercially acquired. *Pythium insidiosum* isolate LAPEMI 0290 (GenBank accession number KJ176713), with azithromycin and miltefosine MIC values of 2  $\mu$ g/ml (10, 15), was used in this study. Thirty female Swiss mice (34.13 g ± 2.86 g, 6 to 8 weeks old) purchased from the bioterium of the Federal University of Santa Maria, Brazil, were utilized. The mice were housed at a temperature of 22°C with 12-h light/dark cycles and with food and sterile water *ad libitum*. All mice were rendered neutropenic by the intraperitoneal administration of cyclophosphamide (CYP, 100 mg/kg of body weight; Genuxal, Baxter Hospitalar Ltd., Brazil) on days -4 and -1 preinfection (16). On day 0, the mice were anesthetized by an intraperitoneal injection of ketamine-xylazine (Syntec Brasil Ltd., Brazil) administered at doses of 50 and 10 mg/kg, respectively, and were infected by subcutaneous injections of  $2 \times 10^4$  zoospores/mouse (17).

The inoculated mice were randomly divided into three groups of 10 animals each and received one of the following treatments from day 0 (treatment was initiated 3 h after zoospores inoculation) to day 14 after infection: (i) sterile saline (PI group), (ii) azithromycin (50 mg/kg of body weight every 12 h; PI+AZI group), or (iii) miltefosine (25 mg/kg of body weight every 24 h; PI+MILT group). Throughout the study, the animals were monitored 3 to 4 times daily during the treatment and up to the 30th day after the end of treatment for clinical signs such as rapid or very slow shallow or labored breathing, weight changes, ruffled fur, hunched posture, impaired ambulation, or lethargy/drowsiness. Other signs taken into consideration to decide whether to euthanize the animals during the study included physical and mental alertness, chronic diarrhea, and bleeding.

Half of each organ (kidney, liver, lung, and spleen) was sliced and subjected to microbiological culture in corn meal agar at  $37^{\circ}$ C for 1 week or to direct detection of *P. insidiosum* DNA by a nested PCR (nPCR) (10, 18). All positive cultures were identified through the induction of zoosporogenesis and nPCR (17, 18). The other organ halves and representative tissues from adipose tissue, skeletal muscle, and spine were fixed in 10% buffered formalin for 24 h for the histopathological analysis (17).

The statistical evaluation of survival was performed by the Kaplan-Meier method and the log-rank test using SigmaPlot software version 12.5. Significant differences were considered at *P* values of <0.05. All animal experiments were performed with the approval of the Institutional Animal Care and Use Committee at the Federal University of Santa Maria, Brazil (protocol number 7882240317), according to the National Council for Animal Experimentation Control.

The survival curves for treated and untreated pythiosis groups are shown in Fig. 1. The survival probability for untreated mice (PI group) was 30%, and the mean of survival and standard error (MS  $\pm$  SE) was 13.7  $\pm$  5.89 days (95% confidence interval [CI], 2.15 to 25.24). We observed that azithromycin treatment (PI+AZI group) markedly reduced mortality compared with that of the PI group (P = 0.028). In the PI+AZI group, the survival probability was 80% with MS of 32.4  $\pm$  6.79 days (95% CI, 19.07 to 45.72). Treatment with miltefosine (PI+MILT group) did not reduce the mortality significantly compared to that of the PI group (P = 0.48), showing 40% survival probability with MS of 18.1  $\pm$  6.23 days (95% CI, 5.88 to 30.31).

All mice that died or were euthanized before the end of the experiment presented with unilateral or bilateral paralysis of the hind limbs (Fig. 2A and B and Table 1). One mouse in the PI+AZI group presented hind limb claudication, which did not progress to paralysis. The surviving mice developed ulcerated lesions at the pathogen inoculation site that progressed to complete resolution (Fig. 2C to F). Microbiological organ cultures demonstrated that *P. insidiosum* established infection in the liver, lung, spleen, and/or kidney tissues from all dead or euthanized mice. The nPCR analysis of organs was in line with the culture results. Histological examination showed marked neutrophilic periarteritis with thrombosis, perivascular

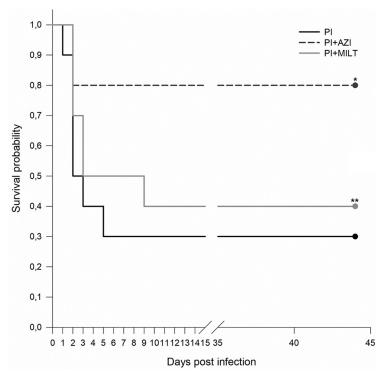

**FIG 1** Survival of immunosuppressed mice experimentally infected via the subcutaneous route with  $2 \times 10^4$  *Pythium insidiosum* zoospores. Mice were rendered susceptible with two doses of cyclophosphamide (100 mg/kg at 96 h and 24 h before infection). Mice were treated with azithromycin (PI+AZI; 50 mg/kg every 12 h [q12h] orally), miltefosine (PI+MILT; 25 mg/kg q24h orally), or sterile saline (PI, control group); n = 10 mice per group. Therapy was continued for 2 weeks, and survival was monitored up to 30 days after the end of treatment. \*, P = 0.028; \*\*, P = 0.48 by log-rank test compared with untreated mice (PI).

inflammatory infiltrate, neural and perineural neutrophilic inflammation, and vascular thrombus. Immunolabeled hyphae of *P. insidiosum* were observed in the walls of the vessels, in the perivascular inflammatory infiltrates, among peripheral nerve fibers and myocytes, in the red pulp of the spleen, and entering the renal interstitium.

In this study, we established a new protocol to model systemic pythiosis in Swiss mice immunosuppressed with CYP, and we provided the first evidence of the applicability of this model to test therapeutic approaches. Azithromycin treatment markedly reduced the mortality (from 70% to 20%), while miltefosine did not alter the outcome of the disease significantly compared to that of the control group. Recently, BALB/c mice were postulated as a feasible animal model to study pythiosis, and the authors highlighted the need for immunosuppression for the development of the disease (17). They used a combination of CYP and hydrocortisone acetate (HCA) and reported a mortality rate of 60% (17). Our study demonstrated that two intraperitoneal injections of CYP before infection rendered the mice susceptible to pythiosis with mortality rate of 70% if untreated.

Loreto et al. (19) were the first to describe the *in vitro* antimicrobial activity of azithromycin against *P. insidiosum*, and then Jesus et al. (10) confirmed its potential use in a rabbit model of pythiosis. After that, azithromycin was used in human cases of ocular pythiosis with favorable (9, 11, 12) and unfavorable (9, 13) clinical outcomes. The likely mechanism of action of azithromycin against *P. insidiosum* is the inhibition of protein synthesis, similar to that described for erythromycin against *Pythium ultimum* (20). Moreover, azithromycin has a rapid and extensive distribution from serum into intracellular compartments and to the tissues (21), a notable intraphagocytic uptake and retention in both polymorphonuclear leucocytes and macrophages (22) associated

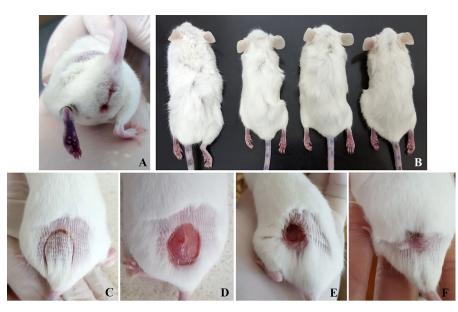

**FIG 2** Signs of *Pythium insidiosum* infection in mice immunosuppressed with cyclophosphamide. (A) Ischemic aspect of a hind limb observed 2 days after the subcutaneous inoculation of the pathogen. (B) Hind limb paralysis. (C to F) Resolution of the ulcerative process with the healing of the subcutaneous lesions in the surviving mice. The inoculation area was trichotomized, and the figure sequences were taken on days 6, 8, 15, and 22 after the subcutaneous inoculation of the pathogen.

with delivery and release at the sites of infections (23), and immunomodulatory effects that are associated with macrophage phenotype alteration and a profile of antiinflammatory cytokines (24, 25). Interestingly, azithromycin-induced M2 macrophage polarization was associated with reparative properties in spinal cord injury (26) and with protection against ischemic stroke (27).

Miltefosine previously demonstrated both efficacy (28) and limited activity (29) in murine models of cryptococcosis. However, it has been described as salvage therapy in *Lomentospora (Scedosporium) prolificans* bone and joint infections (30, 31). It is possible that the inefficacy of miltefosine in the treatment of experimental pythiosis is related to the rapid and aggressive progression of the disease, since although this drug shows good bioavailability after oral administration (82% to 94% in rats and dogs, respectively), it is absorbed slowly with a delay of up to 48 h to reach the maximum plasma concentration (32).

The histological findings were similar to those reported by Tondolo et al. (17). The systemic/vascular dissemination of the pathogen was evidenced by acute vascular inflammation associated with the observation of hyphae and hyphal fragments in the liver, kidney, lung, and spleen tissues. The data from the spine and surrounding skeletal muscles showed signs of necrotizing myositis, neuritis, and arteritis that explain the hind limb paralysis of mice.

The data from the present study provide support for future investigations on the treatment of pythiosis. However, it is important to note that (i) mice are not naturally occurring hosts of the disease, and only one treatment regimen was used for each drug analyzed; (ii) the treatments were started on the same day of *P. insidiosum* inoculation, and azithromycin is likely to have a favorable potential in preventing the spread of the disease. Therefore, further research is needed to determine the effectiveness of this treatment in cases where the pythiosis is advanced. (iii) Previous data on the *in vitro* susceptibility of *P. insidiosum* to azithromycin have shown that clinical isolates from animal and human origin have MICs ranging from 0.03 to 16  $\mu$ g/ml (8) and 0.02 to 32  $\mu$ g/ml (9), respectively. Considering there are no defined breakpoints for *P. insidiosum*, future studies should correlate the therapeutic response of pythiosis cases with the susceptibility profile of the recovered clinical isolates.

	۹Id			PI+AZI <sup>c</sup>	۸ZI⊂		H H	PI+MILT <sup>d</sup>	
		Mean no. of			Mean no. of			Mean no. of	
Cause of D/E <sup>a</sup>	и	days to D/E	Hd <sup>e</sup> ( <i>n</i> )	и	days to D/E	Н	и	days to D/E	Hd ( <i>n</i> )
Spontaneous death, without obvious	-	-	Liver, kidney, spleen	-	2	Kidney, liver			
signs of morbidity									
Spontaneous death, appearance of animals	-	2	Liver, kidney, spine, spleen				S	3.8 (range, 2–9)	Kidney (3), liver (3),
indicated hind limb paralysis									spine (2), spleen (2)
Euthanized due to bilateral hind	-	2	Kidney, liver, spine	-	2	Kidney, liver, spine	-	2	Kidney, spine, spleen
limb paralysis									
Euthanized due to unilateral hind	4	3 (range, 2–5)	Kidney (3), liver (1),						
limb paralysis			spine (3), spleen (1)						
Euthanized at the end of the experimental	m	44	NDŕ	89	44	ND	4	44	ND
period without obvious signs of morbidity									
<sup>a</sup> D/E, death/euthanasia.									
<sup>b</sup> Pl group, disease control, sterile saline.									
<sup>c</sup> PI+AZI group, azithromycin, 50 mg/kg of body weight every 12 h.	ight eve	ery 12 h.							
<sup>d</sup> PI+MILT group, miltefosine, 25 mg/kg of body weight every 24 h.	ight eve	ry 24 h.							
"Hd, hyphae or hyphal elements detected by histopathological analysis, nPCR from organs, and microbiological culture.	batholog	gical analysis, nPCR fi	om organs, and microbiological cu	ulture.					
fND, not detected.									
		-							

90ne animal showed signs of claudication, which did not progress to paralysis.

TABLE 1 Morbidity and mortality in experimental pythiosis in immunosuppressed mice

In this study, azithromycin, but not miltefosine, showed efficacy in the treatment of vascular/disseminated pythiosis. The results should be carefully interpreted, and although further studies are needed to ascertain its clinical relevance, we suggest that azithromycin must be considered in future *in vivo* experimental studies that evaluate the treatment of pythiosis.

## REFERENCES

- Gaastra W, Lipman LJA, De Cock AWAM, Exel TK, Pegge RBG, Scheurwater J, Vilela R, Mendoza L. 2010. *Pythium insidiosum*: an overview. Vet Microbiol 146:1–16. https://doi.org/10.1016/j.vetmic.2010.07.019.
- Krajaejun T, Sathapatayavongs B, Pracharktam R, Nitiyanant P, Leelachaikul P, Wanachiwanawin W, Chaiprasert A, Assanasen P, Saipetch M, Mootsikapun P, Chetchotisakd P, Lekhakula A, Mitarnun W, Kalnauwakul S, Supparatpinyo K, Chaiwarith R, Chiewchanvit S, Tananuvat N, Srisiri S, Suankratay C, Kulwichit W, Wongsaisuwan M, Somkaew S. 2006. Clinical and epidemiological analyses of human pythiosis in Thailand. Clin Infect Dis 43:569–576. https://doi.org/10.1086/506353.
- Permpalung N, Worasilchai N, Plongla R, Upala S, Sanguankeo A, Paitoonpong L, Mendoza L, Chindamporn A. 2015. Treatment outcomes of surgery, antifungal therapy and immunotherapy in ocular and vascular human pythiosis: a retrospective study of 18 patients. J Antimicrob Chemother 70:1885–1892. https://doi.org/10.1093/jac/dkv008.
- Sermsathanasawadi N, Praditsuktavorn B, Hongku K, Wongwanit C, Chinsakchai K, Ruangsetakit C, Hahtapornsawan S, Mutirangura P. 2016. Outcomes and factors influencing prognosis in patients with vascular pythiosis. J Vasc Surg 64:411–417. https://doi.org/10.1016/j.jvs.2015.12 .024.
- Chitasombat MN, Larbcharoensub N, Chindamporn A, Krajaejun T. 2018. Clinicopathological features and outcomes of pythiosis. Int J Infect Dis 71:33–41. https://doi.org/10.1016/j.ijid.2018.03.021.
- Reanpang T, Orrapin S, Orrapin S, Arworn S, Kattipatanapong T, Srisuwan T, Vanittanakom N, Lekawanvijit SP, Rerkasem K. 2015. Vascular pythiosis of the lower extremity in northern Thailand: ten years' experience. Int J Low Extrem Wounds 14:245–250. https://doi.org/10.1177/1534734615599652.
- Lerksuthirat T, Sangcakul A, Lohnoo T, Yingyong W, Rujirawat T, Krajaejun T. 2017. Evolution of the sterol biosynthetic pathway of *Pythium insidiosum* and related oomycetes contributes to antifungal drug resistance. Antimicrob Agents Chemother 61:e02352-16. https://doi.org/10 .1128/AAC.02352-16.
- Loreto ES, Tondolo JS, Pilotto MB, Alves SH, Santurio JM. 2014. New insights into the *in vitro* susceptibility of *Pythium insidiosum*. Antimicrob Agents Chemother 58:7534–7537. https://doi.org/10.1128/AAC .02680-13.
- Bagga B, Sharma S, Madhuri Guda SJ, Nagpal R, Joseph J, Manjulatha K, Mohamed A, Garg P. 15 March 2018. Leap forward in the treatment of *Pythium insidiosum* keratitis. Br J Ophthalmol https://doi.org/10.1136/ bjophthalmol-2017-311360.
- Jesus FP, Loreto ES, Ferreiro L, Alves SH, Driemeier D, Souza SO, Franca RT, Lopes ST, Pilotto MB, Ludwig A, Azevedo MI, Ribeiro TC, Tondolo JS, Santurio JM. 2016. *In vitro* and *in vivo* antimicrobial activities of minocycline in combination with azithromycin, clarithromycin, or tigecycline against *Pythium insidiosum*. Antimicrob Agents Chemother 60:87–91. https://doi.org/10.1128/AAC.01480-15.
- Ramappa M, Nagpal R, Sharma S, Chaurasia S. 2017. Successful medical management of presumptive *Pythium insidiosum* keratitis. Cornea 36: 511–514. https://doi.org/10.1097/ICO.000000000001162.
- 12. Chatterjee S, Agrawal D. 2018. Azithromycin in the management of *Pythium insidiosum* keratitis. Cornea 37:e8–e9. https://doi.org/10.1097/ ICO.000000000001419.
- Agarwal S, Iyer G, Srinivasan B, Benurwar S, Agarwal M, Narayanan N, Lakshmipathy M, Radhika N, Rajagopal R, Krishnakumar S, Therese KL.
  September 2018. Clinical profile, risk factors and outcome of medical, surgical and adjunct interventions in patients with *Pythium insidiosum* keratitis. Br J Ophthalmol https://doi.org/10.1136/ bjophthalmol-2017-311804.
- Dorlo TP, Balasegaram M, Beijnen JH, de Vries PJ. 2012. Miltefosine: a review of its pharmacology and therapeutic efficacy in the treatment of leishmaniasis. J Antimicrob Chemother 67:2576–2597. https://doi.org/ 10.1093/jac/dks275.
- 15. Loreto ES, Tondolo JSM, Oliveira DC, Santurio JM, Alves SH. 2018. In vitro

activities of miltefosine and antibacterial agents from the macrolide, oxazolidinone, and pleuromutilin classes against *Pythium insidiosum* and *Pythium aphanidermatum*. Antimicrob Agents Chemother 62:e01678-17. https://doi.org/10.1128/AAC.01678-17.

- Huyan XH, Lin YP, Gao T, Chen RY, Fan YM. 2011. Immunosuppressive effect of cyclophosphamide on white blood cells and lymphocyte subpopulations from peripheral blood of BALB/c mice. Int Immunopharmacol 11:1293–1297. https://doi.org/10.1016/j.intimp.2011.04.011.
- Tondolo JSM, Loreto ES, Ledur PC, Jesus FPK, Silva TM, Kommers GD, Alves SH, Santurio JM. 2017. Chemically induced disseminated pythiosis in BALB/c mice: a new experimental model for *Pythium insidiosum* infection. PLoS One 12:e0177868. https://doi.org/10.1371/journal.pone .0177868.
- Botton SA, Pereira DIB, Costa MM, Azevedo MI, Argenta JS, Jesus FPK, Alves SH, Santurio JM. 2011. Identification of *Pythium insidiosum* by nested PCR in cutaneous lesions of Brazilian horses and rabbits. Curr Microbiol 62:1225–1229. https://doi.org/10.1007/s00284-010-9781-4.
- Loreto ES, Mario DA, Denardi LB, Alves SH, Santurio JM. 2011. In vitro susceptibility of Pythium insidiosum to macrolides and tetracycline antibiotics. Antimicrob Agents Chemother 55:3588–3590. https://doi.org/10 .1128/AAC.01586-10.
- Rawn CD, Vanetten JL. 1978. Mechanism of antibacterial antibiotic sensitivity in *Pythium ultimum*. J Gen Microbiol 108:133–139. https://doi.org/ 10.1099/00221287-108-1-133.
- 21. Lalak NJ, Morris DL. 1993. Azithromycin clinical pharmacokinetics. Clin Pharmacokinet 25:370–374. https://doi.org/10.2165/00003088 -199325050-00003.
- Panteix G, Guillaumond B, Harf R, Desbos A, Sapin V, Leclercq M, Perrin-Fayolle M. 1993. *In-vitro* concentration of azithromycin in human phagocytic cells. J Antimicrob Chemother 31:1–4. https://doi.org/10 .1093/jac/31.suppl\_E.1.
- Gladue RP, Bright GM, Isaacson RE, Newborg MF. 1989. *In vitro* and *in vivo* uptake of azithromycin (CP-62,993) by phagocytic cells: possible mechanism of delivery and release at sites of infection. Antimicrob Agents Chemother 33:277–282. https://doi.org/10.1128/AAC.33.3.277.
- Murphy BS, Sundareshan V, Cory TJ, Hayes D, Jr, Anstead MI, Feola DJ. 2008. Azithromycin alters macrophage phenotype. J Antimicrob Chemother 61:554–560. https://doi.org/10.1093/jac/dkn007.
- Feola DJ, Garvy BA, Cory TJ, Birket SE, Hoy H, Hayes D, Jr, Murphy BS. 2010. Azithromycin alters macrophage phenotype and pulmonary compartmentalization during lung infection with *Pseudomonas*. Antimicrob Agents Chemother 54:2437–2447. https://doi.org/10.1128/ AAC.01424-09.
- Gensel JC, Kopper TJ, Zhang B, Orr MB, Bailey WM. 2017. Predictive screening of M1 and M2 macrophages reveals the immunomodulatory effectiveness of post spinal cord injury azithromycin treatment. Sci Rep 7:40144. https://doi.org/10.1038/srep40144.
- Amantea D, Certo M, Petrelli F, Tassorelli C, Micieli G, Corasaniti MT, Puccetti P, Fallarino F, Bagetta G. 2016. Azithromycin protects mice against ischemic stroke injury by promoting macrophage transition towards M2 phenotype. Exp Neurol 275:116–125. https://doi.org/10 .1016/j.expneurol.2015.10.012.
- Widmer F, Wright LC, Obando D, Handke R, Ganendren R, Ellis DH, Sorrell TC. 2006. Hexadecylphosphocholine (miltefosine) has broadspectrum fungicidal activity and is efficacious in a mouse model of cryptococcosis. Antimicrob Agents Chemother 50:414–421. https:// doi.org/10.1128/AAC.50.2.414-421.2006.
- Wiederhold NP, Najvar LK, Bocanegra R, Kirkpatrick WR, Sorrell TC, Patterson TF. 2013. Limited activity of miltefosine in murine models of cryptococcal meningoencephalitis and disseminated cryptococcosis. Antimicrob Agents Chemother 57:745–750. https://doi.org/10.1128/AAC .01624-12.
- 30. Quaesaet L, Stindel E, Lanternier F, Williams T, Jaffuel S, Moalic E,

Garcia Hermoso D, Lortholary O, Ansart S. 2018. Miltefosine-based regimen as salvage therapy in *Lomentospora prolificans* bone and joint infection. Med Mal Infect 48:63–65. https://doi.org/10.1016/j.medmal.2017.10.005.

31. Kesson AM, Bellemore MC, O'Mara TJ, Ellis DH, Sorrell TC. 2009. Scedosporium prolificans osteomyelitis in an immunocompetent child treated with a novel agent, hexadecylphospocholine (miltefosine), in combination with terbinafine and voriconazole: a case report. Clin Infect Dis 48:1257–1261. https://doi.org/10.1086/597772.

32. Sindermann H, Engel J. 2006. Development of miltefosine as an oral treatment for leishmaniasis. Trans R Soc Trop Med Hyg 100:S17–S20. https://doi.org/10.1016/j.trstmh.2006.02.010.