

Reproductive disorders in male rats induced by high-fructose consumption from juvenile age to puberty

Oleksandr Y. Tkachenko, Ganna M. Shayakhmetova, Anatoliy V. Matvienko, and Valentina M. Kovalenko

Toxicology Department, Institute of Pharmacology and Toxicology of NAMS of Ukraine, Kyiv, Ukraine

[Received in June 2019; Similarity Check in June 2019; Accepted in February 2020]

There is compelling evidence that a hypercaloric, high-fructose diet can cause metabolic syndrome (MetS) and a whole range of other metabolic changes. In the context of androgen deficiency, MetS in boys merits special attention, but the effects of fructose-rich diet in youth on future male reproductive function are still poorly evidenced. The aim of this study was to address this issue and analyse the effects of high-fructose intake starting from weaning to puberty (postnatal day 23 up to 83) on the reproductive function of male rats. For this purpose juvenile male Wistar rats were divided in two groups: control and the group receiving 10 % fructose solution instead of drinking water. Reproductive function was evaluated in terms of fertility, sperm count, testes/epididymis morphology, and serum sex hormones. The fructose-treated group showed a decrease in testosterone and twofold increase in luteinising and follicle-stimulating hormone levels in the serum. This was accompanied with lower testis/epididymis weights, sperm count, and changed testis/epididymis morphology. Their fertility remained unchanged, but the fertility of females mating with these males diminished. In addition, pre-implantation and post-implantation embryonic death rate rose in these females. Our results have confirmed that high fructose consumption from early age until puberty can impair the reproductive function of male rats, and call for further animal and epidemiological investigation.

KEY WORDS: epididymis; fertility; FSH; LH; male reproductive function; metabolic syndrome; MetS; sperm count; testes; testosterone

Today, there is no doubt that the roots of metabolic disorders lie in childhood and adolescence (1, 2). The high prevalence of obesity, especially in developed countries, leads to a significant increase in the number of children and adolescents diagnosed with metabolic syndrome (MetS) (3). MetS has also been associated with high fructose corn syrup consumption by both children and adults (4) and is one of the greatest healthcare challenges worldwide (5).

There is also compelling evidence that diets high in fructose have implications beyond excess caloric consumption (6). High-fructose diet has been shown to induce a whole range of metabolic changes not only in animal models but also in humans. Bettaieb et al. (7) reported typical pathogenic features of MetS (insulin resistance, obesity, dyslipidaemia, and hypertension) in experimental animals. In humans, hypercaloric fructose intake has been associated with increased plasma uric acid as a byproduct of uncontrolled fructose metabolism and a potential cause of MetS (8). Other reports (9, 10) implicate advanced glycation end products because of their direct protein modifications and indirect effects on inflammation and oxidative stress with subsequent impairment of several

tissues and organ functions. According to DiNicolantonio et al. (11), fructose-induced inflammation activates cortisol and causes visceral adiposity. Other authors propose other mechanisms and effects, such as high plasma triacylglycerol and intrahepatic fat deposition (12), ATP depletion and dysfunctional energy metabolism (13), and ectopic fat accumulation, particularly in the liver (14). In addition, recent reports of significantly higher total sugar and fructose intakes seem to coincide with the current epidemics of obesity and related metabolic disorders (15–17).

A critical period for the development of MetS is adolescence (from the onset of puberty to its completion), as manifested by increased insulin resistance both in healthy adolescents and those with diabetes mellitus (18, 19). At the same time, MetS is three times more common in teen boys than girls (20) and deserves special attention.

MetS and obesity in childhood are believed to result in poor hormonal or metabolic “programming” that persists throughout life (21), including androgen deficiency (reduced testosterone levels) and hypogonadism, whose frequency and severity seems to reflect obesity and carbohydrate metabolism disorders (22). However, this association is far from clear, and the evidence of long-term effects of MetS in adolescence on male reproductive function in adulthood is still scarce.

Taking into account all of the reports referred to above and a recent animal study (23) showing the adverse effects

Corresponding author: Ganna M. Shayakhmetova, Toxicology Department, SI Institute of Pharmacology and Toxicology of NAMS of Ukraine, Anton Tsedik Str.14, Kyiv, 03680, Ukraine
E-mail: anna_shayakhmetova@yahoo.com

of high fructose corn syrup intake on the antioxidant state of testes and sperm counts in 12–16 weeks old rats, we focused on the effects of fructose-rich diet from the weaning age on future male reproductive function, including fertility, sperm count, germ cell morphology, and serum hormones [testosterone (TS), luteinizing hormone (LH), follicle-stimulating hormone (FSH)].

MATERIALS AND METHODS

Study design

For the study we used male Wistar rats aged 23 postnatal days and weighing 50–70 g at entry. They were kept under controlled conditions (temperature 22–24 °C, relative humidity 40–70 %, and 12 h light/dark cycle) and fed on a standard pellet feed (Research Limited Liability Company “F.U.D”, Tetiiv, Ukraine).

High-fructose intake protocol was reproduced from Beltaieb et al. (12). Animals from different litters were divided in two groups of 42. The control group was receiving drinking water in addition to standard feed, whereas the high-fructose (HF) group was receiving a 10 % fructose solution (100 g/L) instead of drinking water. The physiological outcomes associated with supraphysiological concentrations of fructose cannot be used to extrapolate the effects to human health. We have therefore opted for a lower fructose concentration that reflects those found in sugar-sweetened beverages (~10 % w/v) (24).

The solutions were prepared by mixing crystalline fructose (Shandong Xiwang Sugar Industry Co., Ltd., Binzhou, China) with drinking water on a daily basis and given to the HF group ad libitum for 60 days.

On the morning of day 61, the rats were anaesthetised with mild ether (80 µL/L) for about 5 min and then decapitated. Testes and epididymis were removed for immediate histological examination.

The procedure followed the 1986 UK Animals (Scientific Procedures) Act (25) and the EU Directive 2010/63/EU (26) and was approved by the Institute’s Animal Care and Use Committee (approval number 01/07/15).

Fertility evaluation

On day 47 of the experiment, the males from both groups were separated from each other and paired with healthy, unexposed females at the 1:1 ratio for 14 nights (three oestrous cycles), during which the HF group males were receiving water instead of fructose solution. On the first day of pregnancy, the females were placed in individual cages, and the males returned to their initial cages, in which the HF group continued receiving the 10 % fructose solution. The first day of pregnancy was established in the morning by vaginal cytology (sperm detection in the vagina) according to the generally accepted guidelines for fertility

studies in laboratory rats (27). Most males impregnated females within the first five days of cohabitation (i.e. at the first oestrus), but some demonstrated infertility. This was taken into account when we evaluated male fertilising capacity using the following formula:

Male fertilising capacity (%) = number of pregnant females/number of females paired with individual male x 100 [1]

Embryonal/foetal loss determination

Pregnancy was confirmed by laparotomy at necropsy after having sacrificed female rats under mild ether anaesthesia by cervical dislocation on day 20 of pregnancy.

We immediately counted the number of *corpora lutea* in the ovaries, implantation sites, and live and dead foetuses in each uterine horn and calculated the percentages embryonic/foetal loss before and after implantation according to standard procedure (27) using the following formulas:

- Preimplantational loss (%) = (number of *corpora lutea* – number of implantation sites) / number of *corpora lutea* x 100 [2]
- Postimplantational loss (%) = number of lost foetuses / number of implantation sites x 100 [3]

Serum testosterone, LH, and FSH

Immediately before the male rats were sacrificed, we took their blood from the femoral vein. Serum was separated and samples kept frozen at -70 °C. Testosterone (T), luteinising hormone (LH), and follicle-stimulating hormone (FSH) levels were measured using testosterone, LH, and FSH ELISA kits (DRG Instruments GmbH, Marburg, Germany) according to the manufacturer’s instructions.

Spermatogenesis parameter evaluation

For all morphological and morphometric parameters we used the right testicle and epididymis. The tissues were fixed in Bouin’s solution (BS) for 6–8 h. Picric acid from BS was first removed by washing the fixed tissues in 70 % ethanol and then by transferring the specimen to a saturated lithium carbonate solution in 70 % ethanol, which was changed at least three times before the tissue was rid of the yellow colour of BS. The tissues were then dehydrated with graded ethyl alcohol and embedded in paraffin. Tissue sections (6 µm) were stained with haematoxylin and eosin and histologically examined under a light microscope Olympus BX41 (Tokyo, Japan).

Testicle spermatogenesis was evaluated based on the estimated number of cell layers, types of cells, and the presence of late spermatids in the seminiferous tubules. The evaluation grades (corresponding to spermatogenesis stages) were as follows: 1 – only spermatogonia present; 2 – spermatogonia and spermatocytes present; 3 – spermatogonia, spermatocytes, and round (early) spermatids present with <5 late spermatids per tubule; and 4 –

spermatogonia, spermatocytes, and round spermatids present with <25 late spermatids per tubule (26). Spermatogenesis index was calculated as the ratio of the sum of grades to the number of examined seminiferous tubules (200 per testis of each animal).

We also observed cell exfoliation (shedding of the epithelial elements), epithelium desquamation (detachment) from the tubule basal membrane, and the presence of cell-free regions (vacuoles) as indicators of disrupted spermatogenesis.

Sperm count in *cauda epididymis* was estimated as described by Chitra et al. (28) using Goryaev's counting chamber and a light microscope (200x).

Statistical analysis

The obtained numerical data were recorded and processed with STATISTICA v. 10 (StatSoft, Inc., Tulsa, OK, US). The normality of distribution of continuous variables was tested with one-sample Kolmogorov-Smirnov test. Continuous variables with normal distribution are presented as mean (\pm standard deviation [SD]), geometric mean, and 95 % confidence intervals and compared with independent samples Student's *t*-test. Variables without normal distribution are reported as median (and interquartile range [IQR]) and compared with the Mann-Whitney U test.

The frequencies of categorical variables were compared with either Pearson's chi-squared or Fisher's exact test, as appropriate. Differences were considered statistically significant at $p < 0.05$.

RESULTS

Serum sex hormone levels and gonad findings

The HF group showed a significant drop in serum testosterone levels (28 % compared to control), accompanied by a two-fold increase in LH and FSH levels (Table 1).

It also showed significantly lower absolute weight and volume of the testicles, lower absolute weight of epididymis and 26 % lower sperm count than controls (Table 2).

Histopathological findings

High fructose intake was accompanied by destructive changes in the seminiferous epithelium. Table 3 shows a moderate yet statistically significant drop in spermatogenesis index in comparison with the control group. The spermatogenic cell population was also affected through inhibited mitotic activity and a 17 % drop in the number of spermatogonia in seminiferous tubules compared to control.

Table 1 Comparison of serum sex hormone levels between the high-fructose-treated and control group

Parameters	Groups		P value
	Control	High-fructose	
T (nmol/L)	14.96 \pm 3.10 14.69 (12.09–17.82)	9.34 (10.25; 12.25)	0.024*
LH (ng/mL)	0.301 \pm 0.231 0.174 (0.124–0.478)	0.691 \pm 0.189 0.622 (0.505–0.797)	0.003*
FSH (ng/mL)	0.10 \pm 0.06 0.077 (0.044–0.157)	0.218 (0.171; 0.235)	0.021*

* significantly different; T – testosterone; LH – luteinising hormone; FSH – follicle-stimulating hormone. Normally distributed data are presented as means \pm standard deviations and geometric mean (95th confidence intervals); Data not distributed normally are reported as medians and interquartile ranges (IQR)

Table 2 Comparison of gonad weight, volume, and sperm counts between the high-fructose-treated and control group

Parameters	Groups		P value
	Control	High-fructose	
Testes absolute weight (g)	3.49 \pm 0.24 3.48 (3.31–3.68)	3.21 \pm 0.19 3.20 (3.06–3.36)	0.014*
Testes relative weight (% of body weight)	1.17 \pm 0.08 1.16 (1.10–1.23)	1.28 \pm 0.17 1.27 (1.15–1.41)	0.09
Testes volume (cm ³)	3.81 \pm 0.39 3.79 (3.53–4.10)	3.37 \pm 0.45 3.34 (3.05–3.69)	0.029*
Epididymis absolute weight (g)	0.96 (0.95; 0.98)	0.88 \pm 0.11 0.88 (0.81–0.95)	0.047*
Epididymis relative weight (% of body weight)	0.33 \pm 0.04 0.32 (0.30–0.35)	0.35 \pm 0.02 0.35 (0.32–0.38)	0.217
Sperm count (million/mL)	70.26 \pm 6.96 68.43 (53.23–87.28)	52.57 \pm 3.19 52.01 (46.31–58.82)	0.046*

* significantly different. Normally distributed data are presented as means \pm standard deviations and geometric mean (95th confidence intervals); Data not distributed normally are reported as medians and interquartile ranges (IQR)

In addition, the number of cells in the 12th stage of spermatogenesis (characterised by meiosis of the primary spermatocytes) was 1.4 times lower than in the control group.

We also observed degenerative changes in the testes of the HF group, such as epithelium exfoliation into the lumen of seminiferous tubules (Table 3).

Figure 1 (A through D) shows the photomicrographs of rat testes. In the control group, seminiferous tubules and layers of seminiferous epithelium had normal structure. In the HF group we found both normal tubules and those undergoing pathological changes. In the former, all layers of the seminiferous epithelium were represented, and dystrophic changes in the germ cells were absent. In the latter, we observed dissolution of the seminiferous epithelium, indicated by wide gaps between neighbouring cells and enlarged intercellular spaces, and a drop in the number of spermatogonia and spermatocytes (Figure 1D). Some tubules had dystrophic spermatocytes without clear boundaries and nuclear membranes. Some primary spermatocytes also showed margination of large chromatin granules. These structures were strongly stained with haematoxylin, which could indicate apoptotic cell death.

The lumens of some tubules showed exfoliated germ cells, including dystrophic spermatids, primary spermatocytes, and a small number of spermatozooids.

Figure 2 (A through D) shows the photomicrographs of rat epididymis. The control rats had normal spermatozoon density and intact basement membrane. Epididymis tubules of HF rats did not differ significantly from control. Some, however, did show dystrophic epithelial cells. In control animals, the epididymis tubules were covered by a two-layered pseudostratified high epithelium with round nuclei, but the tubules of HF rats showed hyperplasia of epithelial clear cells accompanied by increased debris in the lumen. Their epithelial cells also showed vacuolation of the

cytoplasm and pyknotic nuclei. We also observed luminal sperm stasis.

Male rat fertility and embryonic/foetal development of offspring

The fertilising capacity of male rats receiving high-fructose did not differ from control (Table 4).

Nevertheless, the fertility rate of females not exposed to high-fructose treatment and mated with these males had a tendency to decrease (Table 5).

High-fructose treatment significantly increased preimplantational loss of embryos/foetuses (Table 6). The level of postimplantational embryonic and foetal death was also higher.

Total embryonic/foetal loss in the HF group was 12 % higher than in controls.

DISCUSSION

Between juvenile age and puberty, male rats and mice fully develop the hypothalamic-pituitary-gonadal (HPG) axis and reproductive capacity (29) and critically rely on the androgen-oestrogen balance for normal pubertal development (30). Spermatogenesis and steroidogenesis are not fully established until puberty, which makes the male genital system more susceptible to external adverse effects early in life (31). Our findings clearly show that high-fructose intake caused primary hypogonadism in rats. This was confirmed by lower serum testosterone counts and higher LH and FSH levels compared to controls, as described elsewhere (32).

A decrease in the relative and absolute testis weight in the HF group indicates reproductive impairment. Reduced testis weight generally reflects germ cell loss and decreased tubule fluid production (33), but in our experiment it may

Table 3 Spermatogenesis epithelium findings

Parameters	Groups		P value
	Control	High-fructose	
Spermatogenesis index (stages of spermatogenesis total / number of examined tubules)	3.44±0.21 3.43 (3.42–3.45)	3.34±0.05 3.34 (3.31–3.38)	<0.001*
Number of spermatogonia (per tubular cross section)	71.83±5.43 71.64 (68.38–75.28)	59.80±4.24 59.64 (56.99–62.61)	<0.001*
Cells at the 12 th stage of spermatogenesis (%)	4.00 (3.0; 4.5)	2.83±1.21 2.53 (2.03–3.64)	0.008*
Exfoliation of epithelium (%)	1.0 (1.0; 2.0)	2.5 (1.5; 3.0)	1.000

* significantly different. Normally distributed data are presented as means ± standard deviations and geometric mean (95th confidence intervals); Data not distributed normally are reported as medians and interquartile ranges (IQR)

Table 4 Fertilising capacity of male rats

Groups	Number of mated females	Number of pregnant females	Fertilising capacity
Control	42	38	91 %
High-fructose group	42	41	98 %
P value	-	-	0.809

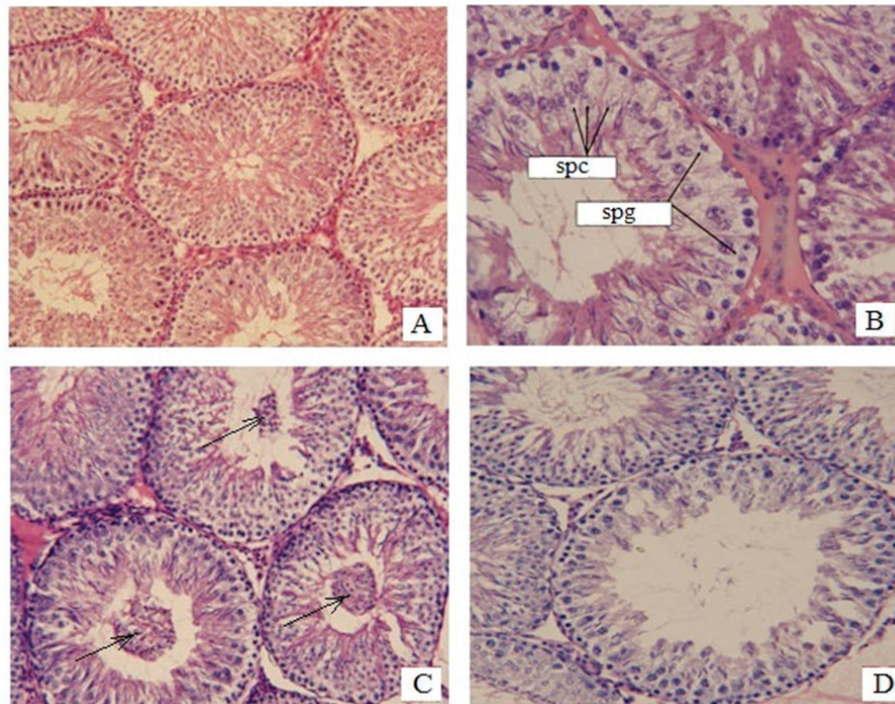

Figure 1 Photomicrographs of rat testes stained with haematoxylin and eosin; (A) normal structure of seminiferous tubules in control rats (200x magnification); (B) focal dystrophic changes in spermatogonia (spg) and primary spermatocytes (spc) in HF rats (400x magnification); (C) spermatogenic epithelium exfoliation into the lumens of seminiferous tubules in HF rats (200x magnification); (D) decrease in the number of spermatogenic epithelium layers and expansion of the seminiferous tubules in HF rats (400x magnification)

have also been related to delayed puberty onset (34). Similarly, epididymis weight was also lower in the HF group. Taking into account our results on serum testosterone decrease, changes in testicular weight and volume and in epididymis weight can be attributed to altered testicular endocrine function. In the testes, increased or decreased testosterone secretion usually provokes morphological changes.

Our morphometric findings and testosterone, LH and FSH levels are in good accordance with the lower sperm count and destructive changes in the spermatogenic epithelium in the HF group of rats. High fructose intake led to lower spermatogenesis compared to control males. This is strong evidence of germ cell death, which is also evidenced by the presence of pyknotic nuclei and lower pachytene spermatocyte count at stage 12. The death is

Table 5 Fertility rate of unexposed females mated with HF males

Groups	Parameters	
	Total number of foetuses	Number of foetuses per female
Control	319	9.5 (7.5; 10.5)
High-fructose group	300	9 (6; 9)
<i>P</i> value	-	0.092

Data are reported as medians and interquartile ranges (IQR)

Table 6 Effects of paternal high-fructose treatment on embryogenesis/foetogenesis in unexposed females on day 20 of gestation

Parameters	Groups		<i>P</i> value
	Control	High-fructose	
Number of pregnant females (N)	38	41	-
Total number of corpora lutea (N)	362	394	-
Number of corpora lutea per female (N)	10.5 (8.5; 11)	10 (9; 11)	1.000
Preimplantational loss (N /%)	25 / 10	60 / 15	0.012*
Preimplantational loss per female (N)	0 (0; 1)	1 (0; 2)	0.028*
Postimplantational loss (N /%)	6 / 2	19 / 6	0.013*
Postimplantational loss per female (N)	0 (0; 0)	0 (0; 1)	0.041*
Total embryonal/foetal death (%)	11.88	23.86	<0.001*

* significantly different. Data are reported as medians and interquartile ranges (IQR)

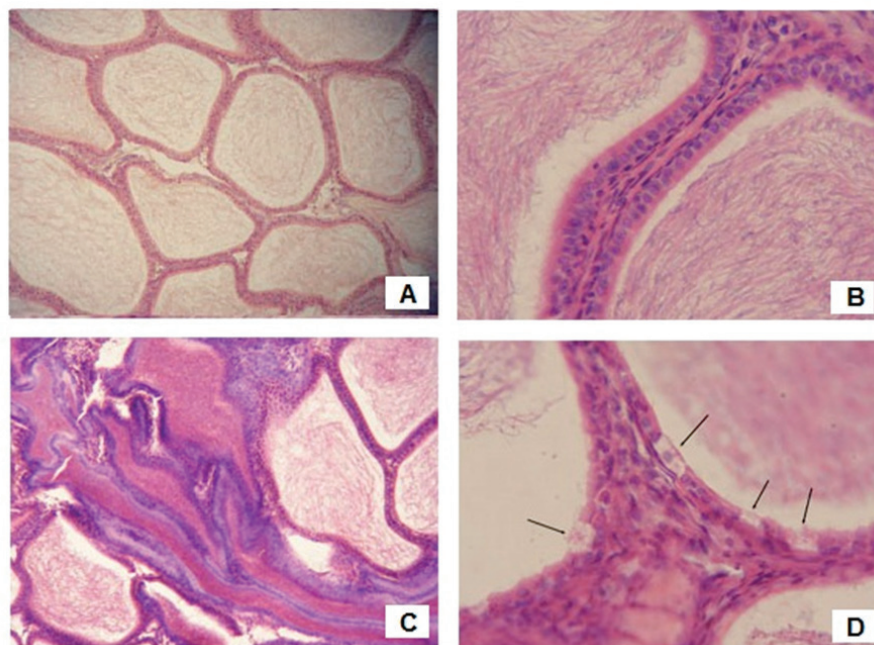

Figure 2 Photomicrographs of rats epididymis stained with haematoxylin and eosin; (A and B) normal epididymis tubule structure in control rats (100x and 400x magnification, respectively); (C) focal luminal sperm stasis in HF rats (100x magnification); (D) epithelial clear cell hyperplasia in HF rats (400x magnification)

usually apoptotic, and dying spermatocytes generally develop cytoplasmic eosinophilia and nuclear pyknosis, while round spermatids show chromatin margination (33). This is the pattern we observed when evaluating histopathological changes in the testes of rats with high fructose intake.

The germ cell depletion in HF rats can also be due to epithelium exfoliation into the lumens of seminiferous tubules. It evidences the loss of adhesion between Sertoli and germ cells and abnormal transport of these cells to the rete testis and epididymis (33). Collectively, the morphological changes in HF rat testes can be associated with lower intratesticular testosterone levels, which in healthy animals are about 50 times higher than serum testosterone levels (33). Our morphological findings in HF rats are in good accordance with the recent data published by Meydanli et al. (35).

In the group of rats with high fructose intake, we have also detected hyperplasia/hypertrophy of clear cells in the cauda epididymis (including cells with signs of degeneration) accompanied by increased debris in the lumens. The presence of debris, in turn, points to activated spermophagy (36).

Some efferent ducts of the HF rats showed sperm stasis. It could be a result of increased fluid resorption or blockage in blind-ending ducts. Considering our results, however, this was probably due to lower sperm production by the testes (36). Sperm stasis can also occur because of disrupted fluid dynamic and smooth muscle contraction in the epididymis and vas deferens (36).

Changes in spermatogenesis and normal sperm production following long-term fructose consumption seem

to occur through various mechanisms. One is a decrease in testosterone, observed in our HF rats, and testosterone plays a key role in insulin regulation (37). It is known that insulin resistance disturbs normal sperm morphology and function (38). Another mechanism is dyslipidaemia, which affects normal sperm development and function on molecular level and increases the levels of reactive oxygen species (ROS), inducing thus intracellular oxidation and inflammation on the metabolic level (37, 39, 40). Several studies have reported significant correlations between changes in semen and high levels of ROS, indicating that oxidative stress adversely affects male fertility (41). Spermatozoa seem to be highly susceptible to oxidative stress because of their inadequate cell repair system, insufficient antioxidant defences, and high content of polyunsaturated fatty acids in their plasma membrane (42). If we accept that prolonged consumption of fructose leads to the development of MetS, it is also necessary to take into account the deregulation of glucose homeostasis, which is extremely important for the control of the testicular microenvironment and may be one of the causes of disturbed spermatogenesis (43, 44).

Surprisingly, in spite of the changes in spermatogenesis, cellular content of the epididymis, and lower sperm count, we observed no decline in the fertilising capacity of the HF group. However, unexposed females mating with the HF males still demonstrated lower fertility rate than females mating with controls. They had a higher preimplantational embryonic/foetal loss, which usually points to lethal mutations in the germ cells of males (45). Considering our assumption that prolonged high fructose intake can increase ROS generation in germ cells, it is important to note that ROS adversely affects sperm nuclear DNA, including DNA

fragmentation, chromatin cross-linking, base-pair modifications, and chromosomal microdeletions (46). In turn, sperm DNA damage is known to be associated with lower embryo quality, implantation rates, and, possibly, early onset of some childhood diseases (46).

CONCLUSIONS

Our findings confirm that high fructose intake starting at juvenile age can impair the reproductive function of male rats. High fructose intake leads to hypogonadism (confirmed by lower serum testosterone and higher LH and FSH levels), smaller sexual organ weight, disturbed spermatogenesis, changed cellular content in the epididymis, and lower sperm count. In addition, embryonic loss in females mating with males exposed to high fructose intake suggests lethal mutations in male germ cells. Our findings call for further investigation of the links between high fructose consumption and male reproductive disorders in animal models and epidemiology.

Conflict of interests

None to declare.

REFERENCES

- Väistö J, Eloranta AM, Viitasalo A, Tompuri T, Lintu N, Karjalainen P, Lampinen EK, Ågren J, Laaksonen DE, Lakka HM, Lindi V, Lakka TA. Physical activity and sedentary behaviour in relation to cardiometabolic risk in children: cross-sectional findings from the Physical Activity and Nutrition in Children (PANIC) Study. *Int J Behav Nutr Phys Act* 2014;11:55. doi: 10.1186/1479-5868-11-55
- He F, Rodriguez-Colon S, Fernandez-Mendoza J, Vgontzas AN, Bixler EO, Berg A, Imamura Kawasawa Y, Sawyer MD, Liao D. Abdominal obesity and metabolic syndrome burden in adolescents - Penn State Children Cohort study. *J Clin Densitom* 2015;18:30-6. doi: 10.1016/j.jocd.2014.07.009
- Landgraf K, Rockstroh D, Wagner IV, Weise S, Tauscher R, Schwartze JT, Löffler D, Bühligen U, Wojan M, Till H, Kratzsch J, Kiess W, Blüher M, Körner A. Evidence of early alterations in adipose tissue biology and function and its association with obesity-related inflammation and insulin resistance in children. *Diabetes* 2015;64:1249-61. doi: 10.2337/db14-0744
- Khitan Z, Kim DH. Fructose: a key factor in the development of metabolic syndrome and hypertension. *J Nutr Metab* 2013;2013:682673. doi: 10.1155/2013/682673
- Graf C, Ferrari N. Metabolic syndrome in children and adolescents. *Visc Med* 2016;32:357-62. doi: 10.1159/000449268
- Harrell CS, Burgado J, Kelly SD, Johnson ZP, Neigh GN. High-fructose diet during periadolescent development increases depressive-like behavior and remodels the hypothalamic transcriptome in male rats. *Psychoneuroendocrinology* 2015;62:252-64. doi: 10.1016/j.psychneuen
- Bettaieb A, Vazquez Prieto MA, Rodriguez Lanzi C, Miatello RM, Haj FG, Fraga CG, Oteiza PI. (-)-Epicatechin mitigates high fructose-associated insulin resistance by modulating redox signaling and endoplasmic reticulum stress. *Free Radic Biol Med* 2014;72:247-56. doi: 10.1016/j.freeradbiomed.2014.04.011
- Wang DD, Sievenpiper JL, de Souza RJ, Chiavaroli L, Ha V, Cozma AI, Mirrahimi A, Yu ME, Carleton AJ, Di Buono M, Jenkins AL, Leiter LA, Wolever TMS, Beyene J, Kendall CWC, Jenkins DJA. The effects of fructose intake on serum uric acid vary among controlled dietary trials. *J Nutr* 2012;142:916-23. doi: 10.3945/jn.111.1519519
- Miller A, Adeli K. Dietary fructose and the metabolic syndrome. *Curr Opin Gastroenterol* 2008;24:204-9. doi: 10.1097/MOG.0b013e3282f3f4c4
- Porto ML, Lirio LM, Dias AT, Batista AT, Campagnaro BP, Mill JG, Meyrelles SS, Baldo MP. Increased oxidative stress and apoptosis in peripheral blood mononuclear cells of fructose-fed rats. *Toxicol in Vitro* 2015;29:1977-81. doi: 10.1016/j.tiv.2015.08.006
- DiNicolantonio JJ, Mehta V, Onkaramurthy N, O'Keefe JH. Fructose-induced inflammation and increased cortisol: A new mechanism for how sugar induces visceral adiposity. *Prog Cardiovasc Dis* 2018;61:3-9. doi: 10.1016/j.pcad.2017.12.001
- Ngo Sock ET, Lê KA, Ith M, Kreis R, Boesch C, Tappy L. Effects of a short-term overfeeding with fructose or glucose in healthy young males. *Br J Nutr* 2010;103:939-43. doi: 10.1017/S0007114509992819
- Hara H, Kitamura Y, Takayanagi K, Nakamura Y, Ogawa K, Iwashita T, Shimizu T, Ogawa T, Kanozawa K, Hasegawa H. High fructose diet induces the dysfunction of energy metabolism (ATP depletion) and hypertension. *Nephrol Dial Transpl* 2018;33(Suppl 1):i368.
- Taskinen MR, Packard CJ, Borén J. Dietary fructose and the metabolic syndrome. *Nutrients* 2019;11(9):pii: E1987. doi: 10.3390/nu11091987
- Tappy L, Lê KA, Tran C, Paquot N. Fructose and metabolic diseases: New findings, new questions. *Nutrition* 2010;26:1044-9. doi: 10.1016/j.nut.2010.02.014
- Yamazaki M, Munetsuna E, Yamada H, Ando Y, Mizuno G, Murase Y, Kondo K, Ishikawa H, Teradaira R, Suzuki K, Ohashi K. Fructose consumption induces hypomethylation of hepatic mitochondrial DNA in rats. *Life Sci* 2016;149:146-52. doi: 10.1016/j.lfs.2016.02.020
- Salem HR. The negative impact of fructose overconsumption on health. *World Nutr* 2018;9:284-91. doi: 10.26596/wn.201893284-291
- Moran A, Jacobs DR Jr, Steinberger J, Hong CP, Prineas R, Luepker R, Sinaiko AR. Insulin resistance during puberty: results from clamp studies in 357 children. *Diabetes* 1999;48:2039-44. doi: 10.2337/diabetes.48.10.2039
- Goran MI, Gower BA. Longitudinal study on pubertal insulin resistance. *Diabetes* 2001;50:2444-50. doi: 10.2337/diabetes.50.11.2444
- Lee JM, Okumura MJ, Davis MM, Herman WH, Gurney JG. Prevalence and determinants of insulin resistance among U.S. adolescents: a population-based study. *Diabetes Care* 2006;29:2427-32. doi: 10.2337/dc06-0709
- Walvoord EC. The timing of puberty: is it changing? Does it matter? *J Adolesc Health* 2010;47:433-9. doi: 10.1016/j.jadohealth.2010.05.018

22. Rastrelli G, Filippi S, Sforza A, Maggi M, Corona G. Metabolic syndrome in male hypogonadism. *Front Horm Res* 2018;49:131-55. doi: 10.1159/000485999
23. Aslankoc R, Ozmen O. The effects of high-fructose corn syrup consumption on testis physiopathology - The ameliorative role of melatonin. *Andrologia* 2019;51(8):e13327. doi: 10.1111/and.13327
24. Toop CR, Gentili S. Fructose beverage consumption induces a metabolic syndrome phenotype in the rat: a systematic review and meta-analysis. *Nutrients* 2016;8(9):577. doi: 10.3390/nu8090577
25. UK Home Office. Guidance on the Operation of the Animals (Scientific Procedures) Act 1986 [displayed 17 February 2020]. Available at: https://assets.publishing.service.gov.uk/government/uploads/system/uploads/attachment_data/file/662364/Guidance_on_the_Operation_of_ASAPA.pdf
26. Directive 2010/63/EU of the European Parliament and of the Council of 22 September 2010 on the protection of animals used for scientific purposes [displayed 17 February 2020]. Available at: <https://eur-lex.europa.eu/LexUriServ/LexUriServ.do?uri=OJ:L:2010:276:0033:0079:EN:PDF>
27. Boekelheide K, Chapin R. Male reproductive toxicology. In: Costa LG, Hodgson E, Lawrence DA, Ozolins TR, Reed DJ, Greenlee WF, editors. *Current protocols in toxicology*. Chapter 16. New York: John Wiley & Sons Inc.; 2005. p. 16.0.1-16.0.2
28. Chitra KC, Rao KR, Mathur PP. Effect of bisphenol A and co-administration of bisphenol A and vitamin C on epididymis of adult rats: A histological and biochemical study. *Asian J Androl* 2003;5:203-8. PMID: 12937802
29. Prevot V. Puberty in mice and rat. In: Plant TM, Zeleznik AJ, editors. *Knobil and Neill's physiology of reproduction*. London: Elsevier Inc.; 2006. p. 1395-40.
30. Zawatski W, Lee MM. Male pubertal development: are endocrine-disrupting compounds shifting the norms? *J Endocrinol* 2013;218(2):R1-12. doi: 10.1530/JOE-12-0449
31. Favareto AP, Fernandez CD, da Silva DA, Anselmo-Franci JA, Kempinas Wde G. Persistent impairment of testicular histology and sperm motility in adult rats treated with Cisplatin at peri-puberty. *Basic Clin Pharmacol Toxicol* 2011;109:85-96. doi: 10.1111/j.1742-7843.2011.00688
32. Carnegie C. Diagnosis of hypogonadism: Clinical assessments and laboratory tests. *Rev Urol* 2004;6(Suppl 6):S3-8. PMID: PMC1472884
33. Creasy DM. Histopathology of the male reproductive system II: interpretation. *Curr Protoc Toxicol* 2002;13:16.4.1-14. doi: 10.1002/0471140856.tx1604s13
34. Palmert MR, Dunkel L. Clinical practice. Delayed puberty. *N Engl J Med* 2012;366:443-53. doi: 10.1056/NEJMcp1109290
35. Meydanli EG, Gumusel A, Ozkan S, Tanriverdi G, Balci MBC, Develi Is S, Hazar AI, Uysal M, Bekpınar S. Effects of resveratrol on high-fructose-induced testis injury in rats. *Ultrastruct Pathol* 2018;42:65-73. doi: 10.1080/01913123.2017.1397075
36. De Grava Kempinas W, Klinefelter GR. Interpreting histopathology in the epididymis. *Spermatogenesis* 2015;4(2):e979114. doi: 10.4161/21565562.2014.979114
37. Jones TH. Testosterone deficiency: a risk factor for cardiovascular disease? *Trends Endocrinol Metab* 2010;21:496-503. doi: 10.1016/j.tem.2010.03.002
38. Morrison CD, Brannigan RE. Metabolic syndrome and infertility in men. *Best Pract Res Clin Obstet Gynaecol* 2015;29:507-15. doi: 10.1016/j.bpobgyn.2014.10.006
39. Caliceti C, Calabria D, Roda A, Cicero AFG. Fructose intake, serum uric acid, and cardiometabolic disorders: A critical review. *Nutrients* 2017;9(4):pii: E395. doi: 10.3390/nu9040395
40. Lanaspá MA, Sanchez-Lozada LG, Choi YJ, Cicerchi C, Kanbay M, Roncal-Jimenez CA, Ishimoto T, Li N, Marek G, Duranay M, Schreiner G, Rodriguez-Iturbe B, Nakagawa T, Kang D-H, Sautin YY, Johnson RJ. Uric acid induces hepatic steatosis by generation of mitochondrial oxidative stress: potential role in fructose-dependent and -independent fatty liver. *J Biol Chem* 2012;287:40732-44. doi: 10.1074/jbc.M112.399899
41. Wagner H, Cheng JW, Ko EY. Role of reactive oxygen species in male infertility: An updated review of literature. *Arab J Urol* 2017;16:35-43. doi: 10.1016/j.aju.2017.11.001
42. Dutta S, Majzoub A, Agarwal A. Oxidative stress and sperm function: A systematic review on evaluation and management. *Arab J Urol* 2019;17:87-97. doi: 10.1080/2090598X.2019.1599624
43. Martins AD, Majzoub A, Agawal A. Metabolic syndrome and male fertility. *World J Mens Health* 2019;37:113-27. doi: 10.5534/wjmh.180055
44. Vona R, Gambardella L, Cittadini C, Straface E, Pietraforte D. Biomarkers of oxidative stress in metabolic syndrome and associated diseases. *Oxid Med Cell Longev* 2019;2019:8267234. doi: 10.1155/2019/8267234
45. Tyl RW. *In vivo* models for male reproductive toxicology. *Curr Protoc Toxicol* 2002;11:16.1.1-15. doi: 10.1002/0471140856.tx1601s11
46. Ding GL, Liu Y, Liu ME, Pan JX, Guo MX, Sheng JZ, Huang HF. The effects of diabetes on male fertility and epigenetic regulation during spermatogenesis. *Asian J Androl* 2015;17:948-53. doi: 10.4103/1008-682X.150844

Poremećaji reproduktivske funkcije u mužjaka štakora uzrokovani unosom tekućine bogate fruktozom od 23 dana starosti do puberteta

Postoje snažni dokazi da hiperkalorična prehrana bogata fruktozom može uzrokovati metabolički sindrom (MetS) i cijeli niz drugih promjena u metabolizmu. U smislu androgene deficijencije, MetS u dječaka izaziva posebnu pažnju, ali nema mnogo spoznaja o učincima prehrane bogate fruktozom u ranoj mladosti na buduću reproduktivsku funkciju u muškaraca. Stoga je cilj ovoga istraživanja bio analizirati učinke unosa tekućine bogate fruktozom u mladih mužjaka štakora od trenutka kad su prestali sisati (23 dana starosti) do puberteta (83 dana starosti) na njihovu reproduktivsku funkciju. U tu su svrhu muški Wistar štakori podijeljeni u dvije skupine: kontrolnu i onu koja je primala 10 %-tnu otopinu fruktoze umjesto vode za piće. Parametri procjene reproduktivske funkcije obuhvatili su plodnost, broj spermija, morfologiju testisa (sjemenika) i epididimisa (pasjemenika) te razine spolnih hormona u serumu. U skupini koja je primala fruktozu zamijećeno je smanjenje razine testosterona i dvostruko povećanje razina luteinizirajućega i folikulostimulirajućega hormona u serumu u odnosu na kontrolnu skupinu. Te su promjene popraćene padom težine testisa i epididimisa, broja spermija te promjenama u morfologiji testisa i epididimisa. Plodnost im se nije promijenila, ali je zato plodnost ženki koje su se parile s mužjacima izloženima fruktozi bila smanjena. Osim toga, u tih se ženki povećala smrtnost embrija prije i nakon implantacije u odnosu na ženke koje su se parile s kontrolnim mužjacima. Naši rezultati potvrđuju pretpostavku da konzumacija hrane i pića bogatih fruktozom od rane dobi do puberteta može oštetiti reproduktivsku funkciju u štakora. Stoga je potrebno provesti daljnja istraživanja u životinja te epidemiološka istraživanja u ljudi.

KLJUČNE RIJEČI: epididimis; FSH; LH; metabolički sindrom; MetS; plodnost; spermiji; testis; testosteron