



International Journal of Research In Pharmacovigilance and Pharmacotherapeutics



A rare case report on primary sjogren's syndrome complicating as osteomalacia with renal tubular acidosis in a tertiary care teaching hospital Tirupathi, Andhra Pradesh, India

T. Saranya*¹, K. Charitha Reddy¹, A. Heena Kauser¹, Robin George², E. Sunil Kumar²

¹Pharm D, Department of Pharmacy Practice, Seven Hills College of Pharmacy, Tirupati, Andhra Pradesh, India.

²Department of Pharmacy Practice, Seven Hills College of Pharmacy, Tirupati, Andhra Pradesh, India.

ABSTRACT



Renal involvement in Sjogren's syndrome (SS) is not uncommon and may precede other complaints. Tubulointerstitial nephritis is the most common renal disease in SS and may lead to , renal tubular acidosis (RTA), which in turn may cause osteomalacia. Nevertheless, osteomalacia rarely occurs as the first manifestation of a renal tubule connective tissue disorder due to SS. Here we are presenting a female patient of age 41 yrs was admitted in out hospital with chief complaints of bilateral thigh pain which restrict her walking with weakness. x-ray of long bone show that extensive demineralization of the bone. Laboratory investigations revealed hypokalemia (3.2 mmol/L), hypophosphatemia (0.4 mmol/L), hypocalcemia (2.14 mmol/L) and hyperchloremic metabolic acidosis (chlorine: 214 mmol/L; alkaline reserve: 14 mmol/L). The serum alkaline phosphatase levels were elevated. The serum levels of 25-hydroxyvitamin D and 1,25-dihydroxy vitamin D were low and borderline low, respectively, and the parathyroid hormone level was 90 pg/L. Urinalysis showed inappropriate alkaline urine (urinary PH: 7), glycosuria. These values indicated the presence of both distal and proximal RTA. Our patient reported dryness of the mouth and eyes and Schirmer's test showed xerophthalmia.

Keywords: Sjogren's syndrome; osteomalacia; renal tubular acidosis.

ISSN: 2582-0672

Research Article

Corresponding Author

Name: Dr. Robin George

Email: robin.george793@gmail.com

Article Info

Received on: 15-11-2019

Revised on: 08-12-2019

Accepted on: 24-12-2019

DOI: <https://doi.org/10.33974/ijrpp.v1i1.157>



Copyright © 2019, T. Saranya, et al., A rare case report on primary sjogren's syndrome complicating as osteomalacia with renal tubular acidosis in a tertiary care teaching hospital Tirupathi, Andhra Pradesh, India, Production and hosting by Rubatosis Publications. All rights reserved.

INTRODUCTION

Sjogren's syndrome (SS) is a chronic disorder of the exocrine glands with associated lymphocytic

infiltrates of the affected glands.^[1] The most common renal disease in SS is tubulointerstitial nephritis, responsible for renal tubular acidosis (RTA) in 20% of the patients.^[2] Type-I distal RTA (RTA type-I) is characterized by non-anion gap hyperchloremic acidosis and hypokalemia. Type-II proximal RTA (RTA type-II) may occur secondary to generalized dysfunction of the proximal tubules and is associated with increased urinary excretion of glucose, uric acid, phosphate, amino acids and protein.^[3] Osteomalacia rarely occurs as the first manifestation of renal tubule disorder due to SS. Herein, we report a patient with RTA-induced osteomalacia caused primarily by SS. ^[4]

CASE REPORT

A female patient of age 41 yrs with chief complaints of bilateral thigh pain which restrict her walking, weakness and She had no extra-articular complaint. The neurological exam found a motor deficit of the pelvic belt. There was no joint pain or evidence of arthritis. Musculoskeletal radiography X-ray of the long bones showed bone demineralization. An isotope bone scan showed increased uptake at the seventh and eight right ribs, on the left femoral neck and in the pubic rami. She had a waddling gait and reported

Table 1: Laboratory investigation

| Investigation | Observed value | Normal value |
|----------------------------|----------------|----------------|
| Sodium | 140mEq/L | 135-145mEq/L |
| Potassium | 3.2mEq/L | 3.6-5.0 mEq/L |
| Phosphate | 0.4mmol/L | 0.8-1.4 mmol/L |
| Chlorine | 214mEq/L | 98-109mEq/L |
| Serum alkaline phosphatase | 370IU/L | 30-120IU/L |
| Serum 25 hydroxy vitamin D | < 9µg/L | 30-80 µg/L |
| Parathyroid level | 90pg/mL | 7-65pg/mL |
| T ₄ | 0.83ng/dL | 0.7-1.5ng/dL |
| TSH | 1.88µIU/mL | 0.1-4.5 µIU/mL |
| Urine protein | 0.42g/day | 0.6-1.5g/day |
| Urine phosphate | 93mg/day | 400-1300mg/day |
| Urine calcium | 84mg/day | 93-248mg/day |

pain upon palpation of the bones. The MRI showed a fissure on the left femoral neck. Urinary strip examination showed glycosuria without proteinuria or hematuria and inappropriate alkaline urine (urinary pH: 7, serum pH: 7.37).

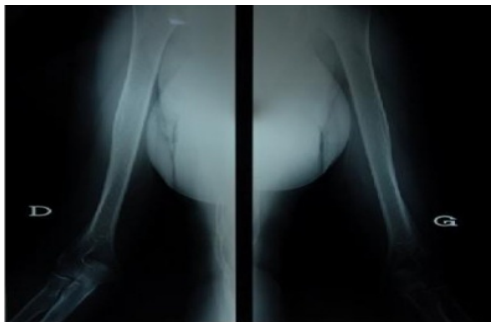

Figure 1: X- ray of long bone showing demineralization

The kidney biopsy showed diffuse and severe tubulointerstitial nephritis with dense lymphoplasmacyte infiltrates. Thus, our patient had both distal and proximal renal tubular disorder and osteomalacia, which may be attributed to diffuse tubulointerstitial nephritis related to primary SS. The patient received alkalinizing agent (NODOSIS), vitamin D (Shelcal-d), calcium supplements and steroids at 1 mg/kg/day, tapered to 10 mg daily. Her muscle weakness improved rapidly and the inability to walk disappeared gradually.

DISCUSSION

Renal involvement is not rare in patients with SS, although rates of involvement vary widely across studies. Chronic tubulointerstitial nephritis is the usual pattern of kidney disease^[5] In this case, the pathophysiological mechanisms remain unclear and cell apoptosis may play a part^[6]. Studies have also suggested a key role for the Fas/Fas ligand system in the gland destruction that characterizes SS^[7]. Overt or latent RTA, caused by the autoimmune tubulointerstitial nephropathy, is a common extra glandular manifestation occurring in ss patients. The underlying mechanism is related to deficient H⁺-ATPase pump function. RTA is characterized by the presence of hyperchloremic metabolic acidosis with normal anion gap.^[8] The serum potassium may be normal, low or

high, depending on the type of RTA. Urinary excretion of phosphate with low levels of serum phosphate^[9], urinary excretion of protein and glucosuria associated with normal glucose are suggestive of proximal tubular involvement characterized by an alteration of bone mineralization, frequently related to alterations in vitamin D or phosphate metabolism. Low levels of serum calcium, low serum phosphate except in cases of renal osteodystrophy, low urinary calcium, low vitamin D concentration in blood and high alkaline phosphatase. In proximal RTA, renal phosphate loss is the principal contributing factor to osteomalacia, while in distal RTA, a combination of acidosis and hypophosphatemia are implicated, and coexisting vitamin D deficiency may be an aggravating factor. The mechanisms leading to osteomalacia may include bone buffer release in response to metabolic acidosis and acidosis-induced dampening of osteoblast alkaline phosphatase activity. Furthermore, the pathogenesis of osteomalacia induced by RTA in SS is related to an autoimmune tubulointerstitial nephropathy. The diagnosis of SS was made by the subjective ocular and oral symptoms positive Schirmer's test. Glucocorticoid treatment has been used successfully in patients with osteomalacia related to RTA^[10]. Correcting the acidosis by giving alkalinizing agents with supplemental vitamin D may be sufficient. Our case report is a valuable reminder that osteomalacia can reveal SS and that high-dose corticosteroid therapy may improve renal involvement by SS as well as osteomalacia related.

CONCLUSION

Latent renal tubular disease is common in SS, but is rarely complicated by osteomalacia. Primary SS could be a differential diagnosis in women with acute weakness, mild hypokalemia and osteomalacia. In spite of the rarity of osteomalacia revealing SS, this complication should be taken into consideration in the diagnosis of SS with RTA.

REFERENCE

1. Bardana EJ Jr, Montanaro A. Sjogren's syndrome: A rheumatic disorder with prominent respiratory manifestations. *Ann Allergy* 1990;64:3-10.

2. Jallouli M, Frigui M, Marzouk S, et al. Osteomalacia revealing Sjögren's syndrome: A case report. *Rev Med Intern* 2008;29:311-4.
3. Quigley R. Proximal renal tubular acidosis. *J Nephrol* 2006;19 Suppl 9:S41-5.
4. Hajjaj-Hassouni N, Guedira N, Lazrak N, et al. Osteomalacia as a presenting manifestation of Sjögren's syndrome. *Rev Rhum Engl Ed* 1995; 62:529-32.
5. Basak RC, Sharkawi KM, Rahman MM, Swar MM. Distal renal tubular acidosis, hypokalemic paralysis, nephrocalcinosis, primary hypothyroidism, growth retardation, osteomalacia and osteoporosis leading to pathological fracture: A case report. *Oman Med J* 2011;26:271-4
6. Matsumura R, Umemiya K, Kagami M, et al. Glandular and extra glandular expression of the Fas-Fas ligand and apoptosis in patients with Sjogren's syndrome. *Clin Exp Rheumatol* 1998;16:561-8.
7. Siamopoulos KC, Elisaf M, Drosos AA, Mavridis AA, Moutsopoulos HM. Renal tubular acidosis in primary Sjögren's syndrome. *Clin Rheumatol* 1992;11:226-30.
8. Aerts J, Vigouroux C, Fournier P, Cariou D, Pasquier P. Osteomalacia of renal origin disclosing Gougerot-Sjogren syndrome. *Rev Med Interne* 1994;15:43-7.
9. Fulop M, Mackay M. Renal tubular acidosis, Sjögren Syndrome, and bone disease. *Arch Intern Med* 2004;164:905-9.
10. El-Mallakh RS, Bryan RK, Masi AT, Kelly CE, Rakowski KJ. Long term low-dose glucocorticoid therapy associated with remission of overt renal tubular acidosis in Sjögren's syndrome. *Am J Med* 1985;79:509-14.