



THE AGA KHAN UNIVERSITY

eCommons@AKU

Section of Neurosurgery

Department of Surgery

7-2019

Effect of pregnancy on growth of intracranial meningiomas

Ayesha Quddusi

Aga Khan University, ayeshaquddusi@hotmail.com

Muhammad Shahzad Shamim

Aga Khan University, shahzad.shamim@aku.edu

Quratulain Merchant

Aga Khan University, quratulain.farhan@aku.edu

Follow this and additional works at: https://ecommons.aku.edu/pakistan_fhs_mc_surg_neurosurg

Recommended Citation

Quddusi, A., Shamim, M., Merchant, Q. (2019). Effect of pregnancy on growth of intracranial meningiomas. *Journal of Pakistan Medical Association*, 59(7), 1057-1058.

Available at: https://ecommons.aku.edu/pakistan_fhs_mc_surg_neurosurg/201

Effect of pregnancy on growth of intracranial meningiomas

Ayesha Quddusi, Muhammad Shahzad Shamim Quratulain Virani

Abstract

Meningiomas are the most common benign primary intracranial tumours in adults. Their rapid growth during pregnancy has been well reported. Moreover, the relationship of increased progesterone expression during pregnancy and extensive tumour growth has been debated. In this review, we discuss not only the effect of progesterone on meningioma growth but also other mechanisms involved in gestational meningiomas.

Keywords: Meningioma, Pregnancy, progesterone, prolactin, estrogen

Introduction

Meningiomas are the most common primary intracranial tumours, representing one-third of all intracranial tumours in adults.¹ A higher incidence is observed in women as compared to men.² According to a recent review article, the incidence of meningiomas in pregnancy is 5.6 in 100,000 pregnant women.³ This low incidence is noted because the range of fertility is approximately 15-45 years of age whereas meningiomas more frequently present in in 6-7th decade of life. Although meningiomas are usually slow-growing, they can exhibit aggressive characteristics during pregnancy.⁴ A possible explanation for aggressive growth during gestation can be the changes in female sex hormones. In this review, the authors summarize the evidence exploring the association between pregnancy and meningioma growth.

Review of evidence

We reviewed articles on Pubmed describing the effect of pregnancy on meningioma growth and the pathogenesis by which this occurs. The earliest literature on tumours in pregnancy was published by Barnard in 1898.⁵ One of the initial papers discussing meningiomas in pregnancy was a case report, published in 1929 by Cushing and Eisenhardt, on a pregnant woman with parasellar meningioma. They reported rapid progression of visual impairment which was reversible post-partum and recurred in the next pregnancy.⁶ Smith et al., in 2005

Aga Khan University, Karachi, Pakistan.

Correspondence: M. Shahzad Shamim. e-mail :shahzad.shamim@aku.edu

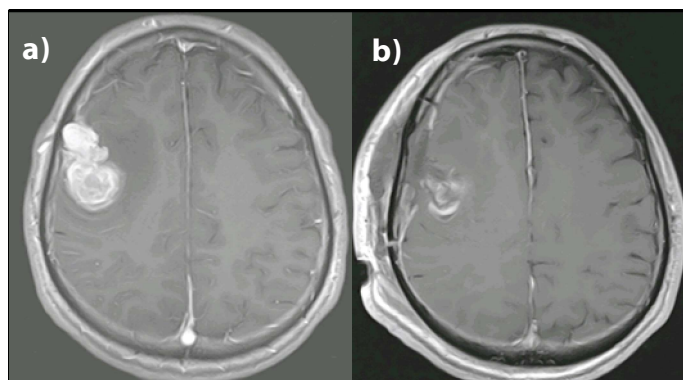

Figure 1a,b: MRI Brain T1WI with gadolinium enhancement, showing a homogeneously enhancing mass in right frontal region, histologically proven to be a meningioma. Corresponding post-operative section shows complete tumour resection.

published a sex steroid and growth factor profile of a meningioma associated with pregnancy, and showed significant expression of progesterone receptor (PR), platelet-derived growth factor receptor B (PDGFRB), fibroblastic growth factor receptor 2 (FGFR-2), whereas, no significant expression of estrogen receptor (ER), epidermal growth factor receptor (EGFR) and human placental lactogen (hPL) was seen.⁷ Hatibogluet al., in 2008 described three patients with meningioma who presented in their post-partum period. Immunohistochemistry of their resected tumours showed increased expression of not only PR, but also EGFR expression.⁸ Kerschbaumer et al., in a recent case report showed regression of a gestational meningioma in the post-partum period, that also supports the idea of the hormone-sensitive nature of these tumours. Interestingly, histopathology of the resected tumour also showed more than 90% PR expression, thereby showing the effect of increasing levels of progesterone in pregnancy on the rapid growth of meningiomas.⁹

In contrast to this, an article in 2012 studied 17 clinico-pathological cases of meningiomas in pregnancy. They reported that all but two tumours had extensive PR expression whereas only one had minimal estrogen expression. However, PR expression was also similar in

the specimen from the control group. Hence, it was unlikely that progesterone alone explained meningioma growth during pregnancy. Their case series also provided evidence against cellular proliferation as a factor in accelerated tumour growth. Furthermore, they found five cases in which there was tumoural hypervascularity, edema, and haemorrhage/necrosis, which suggested that haemodynamic changes could also potentially explain the rapid tumour growth during pregnancy and its post-partum regression.¹⁰

An article in 2017 also reviewed these two cardinal mechanisms behind the pathogenesis of meningioma growth in pregnancies, which are: endocrine and vascular. According to them, high level of progesterone and the presence of increased vascularity and intra- or extracellular oedema are responsible for the aggressive nature of gestational meningiomas. However, progesterone receptor is expressed not only in meningiomas of females but also in those of males and children. Moreover, the peak incidence of meningiomas is far beyond the fertile age when the serum level of progesterone is relatively low. Furthermore, the reversible nature of haemodynamic changes i.e. the regression of the tumour after childbirth, suggests that it plays a role in tumour growth. However, these changes are not always present in gestational meningiomas. Hence, they concluded that endocrine and vascular mechanisms do not act independently. Rather, both are responsible for the unusual behaviour of gestational meningiomas.⁴

Laviv et al., published a comprehensive review of clinical cases of intracranial meningiomas and looked at the potential factors involved in the pathogenesis of meningioma growth during pregnancy. They theorized that the pathogenesis involved a pituitary-related hormone, and that is responsible for the rapid growth of meningiomas in pregnancy.¹¹ This was based on the observation that most cases had meningiomas in the parasellar location and there was a significant association with the internal carotid artery for vascular supply.¹¹ They proposed prolactin as the hormone that acts as the key contributor for the rapid growth (and shrinkage) of meningiomas during pregnancy because it not only fits the above description but it also composes

osmoregulation capabilities that influence the tumour size in a reversible manner.¹¹

Conclusion

We conclude that pregnancy impacts meningioma growth. Possible pathogenesis has been associated with changes in the level of progesterone during gestation. However, evidence also exists to the contrary hence the role of progesterone in gestational meningioma growth remains debatable. The role of progesterone and estrogen receptors in meningiomas has been previously studied extensively. More recent articles have theorized changes in vascularity during gestation, and prolactin levels as possible mechanisms of aggressive meningioma growth. These mechanisms, particularly the role of prolactin should be further investigated to obtain more conclusive evidence.

References

1. Quddusi A, Shamim MS. Simpson grading as predictor of meningioma recurrence. *J Pak Med Assoc* 2018;68:819-821.
2. Wiemels J, Wrensch M, Claus E.B. Epidemiology and etiology of meningioma. *J Neurooncol* 2010; 99: 307-314.
3. Dumitrescu BC, Tataranu LG, and Gorgan MR. Pregnant woman with an intracranial meningioma: case report and review of the literature. *Rom J Neurosurg* 2014; 21: 489-496
4. Hortobágyi T, Bencze J, Murányi B, Kouhsari MC, Bognár L, Marko-Varga G. Pathophysiology of meningioma growth in pregnancy. *Open Med (Wars)*. 2017;12:195-200.
5. Bernard MH. Sarcome cerebral à evolution rapide au cours de la grossesse et pendant les suites des couches. *Bull la Socd'Obstetrique Paris*. 1898; 1:296-298. (In French)
6. Cushing H, Eisenhardt L. Meningiomas arising from the tuberculum sellae. *Arch Ophth*. 1929;1:168-205.
7. Smith JS, Quinones-Hinojosa A, Harmon-Smith M, Bollen AW, McDermott MW. Sex steroid and growth factor profile of a meningioma associated with pregnancy. *Can J Neurol Sci*. 2005;32:122-7.
8. Hatiboglu MA, Cosar M, Iplikcioglu AC, Ozcan D. Sex steroid and epidermal growth factor profile of giant meningiomas associated with pregnancy. *Surg Neurol*. 2008;69:356-62.
9. Kerschbaumer J, Freyschlag CF, Stockhammer G, Taucher S, Maier H, Thome C, et al. Hormone-dependent shrinkage of a sphenoid wing meningioma after pregnancy: case report. *J. Neurosurg*. 2016;124:137-40.
10. Lusi EA, Scheithauer BW, Yachnis AT, Fischer BR, Chicoine MR, Paulus W, et al. Meningiomas in pregnancy: a clinicopathologic study of 17 cases. *Neurosurgery*. 2012;71:951-61.
11. Laviv Y, Ohla V, Kasper EM. Unique features of pregnancy-related meningiomas: lessons learned from 148 reported cases and theoretical implications of a prolactin modulated pathogenesis. *Neurosurg Rev*. 2018;41:95-108.