

Liver Transplantation for Adenomatosis: European Experience

Laurence Chiche,¹ Anaëlle David,¹ René Adam,^{3,5} M. Martin Oliverius,^{2,3} Jürgen Klempnauer,⁴ Eric Vibert,⁵ Michele Colledan,⁶ Jan Lerut,⁷ V. Vincenzo Mazzafero,⁸ Stefano Di-sandro,⁹ Christophe Laurent,¹ Vincenzo Scuderi,¹⁰ Bertrand Suc,¹¹ Roberto Troisi,¹⁰ Phillippe Bachelier,¹² Jérôme Dumortier,¹³ Jean Gugenheim,¹⁵ Jean-Yves Mabrut,¹⁴ Ignacio Gonzalez-Pinto,¹⁶ François-René Pruvot,¹⁷ Yves Patrice Le-Treut,¹⁸ Francis Navarro,¹⁹ Jorge Ortiz-de-Urbina,²⁰ Ephrem Salamé,²¹ Marco Spada,²² and Paulette Bioulac-Sage²³

¹Chirurgie Hépatobiliaire et Pancréatique, Centre Hospitalier Universitaire Bordeaux, Maison du Haut Lévêque, Bordeaux, France; ²Transplant Surgery Department, Institute for Clinical and Experimental Medicine, Prague, Czech Republic; ³ELTR and ELITA Board. www.eltr.org; ⁴Department of General, Visceral and Transplant Surgery, Hannover Medical School, Hanover, Germany; ⁵Centre Hépatobiliaire, INSERM U785, Hôpital Paul Brousse, Villejuif, France; ⁶Department of Surgery, Ospedale Papa Giovanni XXIII, Bergamo, Italy; ⁷Cliniques Universitaires Saint-Luc, Brussels, Belgium; ⁸Hepato-Pancreato-Biliary Surgery and Liver Transplantation Unit, Istituto Nazionale Tumori IRCCS Foundation, Milan, Italy; ⁹Department of General Surgery and Transplantation, Niguarda Ca'Granda Hospital, Milan, Italy; ¹⁰Department of General and Hepato-Biliary Surgery, Liver Transplantation Service, Ghent University Hospital, Ghent, Belgium; ¹¹Chirurgie Générale et Digestive, Hôpital de Rangueil, Centre Hospitalier Universitaire Toulouse, Toulouse, France; ¹²Hôpital de Haute Pierre, Service de Chirurgie Hépatique et Transplantation, Centre Hospitalier Universitaire Strasbourg, Strasbourg, France; ¹³Service d'Hépatogastro-Entérologie, Hôpital Edouard Herriot and ¹⁴Chirurgie Générale et Digestive et de la Transplantation Hépatique et Intestinale, Hôpital de la Croix-Rousse, Centre Hospitalier Universitaire Lyon, Lyon, France; ¹⁵Service de Chirurgie Digestive et Centre de Transplantation Hépatique de l'Hôpital de l'Archet, Centre Hospitalier Universitaire Nice, Nice, France; ¹⁶General and Digestive Surgery Department, Hospital Universitario Central de Asturias, Oviedo, Spain; ¹⁷Centre Hospitalier Régional Universitaire de Lille, Lille, France; ¹⁸Chirurgie Générale et digestive, Hôpital de la Conception, Centre Hospitalier Universitaire Marseille, Marseille, France; ¹⁹Chirurgie Digestive, Hôpital Saint Eloi, Centre Hospitalier Universitaire Montpellier, Montpellier, France; ²⁰Hepato-Biliary Surgery and Liver Transplantation Unit, Hospital Universitario de Cruces, Bilbao, Spain; ²¹Chirurgie Hépatobiliaire et Digestive, Centre Hospitalier Universitaire Tours; ²²Instituto Mediterraneo Trapianti e Terapie ad Alta Specializzazione, University of Pittsburgh Medical Center in Italy, Palermo, Italy; ²³Service de Pathologie, INSERM U1053, Université Bordeaux Segalen, Hôpital Pellegrin, Bordeaux, France

The aim of this study was to collect data from patients who underwent liver transplantation (LT) for adenomatosis; to analyze the symptoms, the characteristics of the disease, and the recipient outcomes; and to better define the role of LT in this rare indication. This retrospective multicenter study, based on data from the European Liver Transplant Registry, encompassed patients who underwent LT for adenomatosis between January 1, 1986, and July 15, 2013, in Europe. Patients with glycogen storage disease (GSD) type IA were not excluded. This study included 49 patients. Sixteen patients

Abbreviations: β -CAT, β -catenin; ELTR, European Liver Transplant Registry; GSD, glycogen storage disease; HCA, hepatocellular adenoma; HCC, hepatocellular carcinoma; HNF, hepatocyte nuclear factor; IHCA, inflammatory hepatocellular adenoma; LA, liver adenomatosis; LT, liver transplantation; MA, multiple adenoma; MELD, Model for End-Stage Liver Disease; MODY, maturity onset diabetes of the young; MT, malignant transformation; VASC, liver vascular abnormality.

Address reprint requests to Laurence Chiche, M.D., Ph.D., Chirurgie Hépatobiliaire et Pancréatique, Centre Hospitalier Universitaire Bordeaux, Maison du Haut Lévêque, 33604 Pessac cedex, Bordeaux, France. Telephone: (33) 5 57 65 60 04; FAX: (33) 5 57 65 60 28; E-mail: laurence.chiche@chu-bordeaux.fr

Grants and financial support: Nothing to report.

Copyright © 2016 by the American Association for the Study of Liver Diseases.

View this article online at wileyonlinelibrary.com.

DOI 10.1002/lt.24417

had GSD, and 7 had liver vascular abnormalities. The main indications for transplantation were either a suspicion of hepatocellular carcinoma (HCC; 15 patients) or a histologically proven HCC (16 patients), but only 17 had actual malignant transformation (MT) of adenomas. GSD status was similar for the 2 groups, except for age and the presence of HCC on explants ($P = 0.030$). Three patients with HCC on explant developed recurrence after transplantation. We obtained and studied the pathomolecular characteristics for 23 patients. In conclusion, LT should remain an extremely rare treatment for adenomatosis. Indications for transplantation primarily concern the MT of adenomas. The decision should rely on morphological data and histological evidence of MT. Additional indications should be discussed on a case-by-case basis. In this report, we propose a simplified approach to this decision-making process.

Liver Transplantation 22 516-526 2016 AASLD

Received September 23, 2015; accepted December 16, 2015.

Multiple adenomas (MAs) occur either in normal livers or in cases of underlying liver pathology, such as glycogen storage disease (GSD) or congenital or acquired vascular anomalies. Initially, Flejou et al.⁽¹⁾ described a special entity, liver adenomatosis (LA), in cases with more than 10 adenomas in a normal liver in the absence of GSD or vascular disease. Great progress has been made in the diagnosis, imaging, and pathogenicity of adenomas. In particular, the quality of nontumoral parenchyma is important in the management of MAs. So, considering the recent advances in this field, the term of adenomatosis has been extended and refers today to a high number of these tumors in the liver.⁽²⁾ LA is a heterogeneous disease, and imaging often underestimates the number of lesions present. Chiche et al.⁽³⁾ described 2 forms of LA: a massive form with an enlarged liver and typically large and necrotic tumors, and a multifocal form with a normal-sized liver in which 1 or 2 adenomas may predominate over the smallest lesions.

The risks of hemorrhage and malignant transformation (MT) justify tumor resection in many cases of solitary hepatocellular adenoma (HCA).⁽⁴⁻¹⁰⁾ However, this surgical approach can be difficult or impossible in cases of LA due to the large number of adenomas. Therefore, liver transplantations (LTs) have been reported in the literature.⁽¹¹⁻¹⁷⁾ Nevertheless, the management of LA remains controversial despite some progress in the prediction of the potential risk of complications (which is likely related to the size and biomolecular subtypes of the adenomas), and LA management ranges from simple follow-up to partial or total liver resection.⁽¹⁸⁻²¹⁾

This report describes a large retrospective European cohort of LT patients treated for adenomatosis and examines the main factors leading to transplantation and the transplantation results, with the goal of identifying the optimal role for LT in LA. This study also provides recommendations for LT decision-making in LA.

Patients and Methods

Prospectively collected data from the European Liver Transplant Registry (ELTR)⁽²²⁾ were reviewed after obtaining approval from the board of the European Liver and Intestine Transplant Association. Patients undergoing LT for LA between January 1, 1986, and July 15, 2013, were selected. Patients with GSD type IA who underwent LT for LA were included.

The ELTR has collected prospective data on LT in 145 centers all over Europe since 1968. We selected cases with the diagnostic code "adenomatosis" in the ELTR database. A standard computerized file was provided to the contributing centers with detailed instructions for the collection of accurate and uniform information. However, participation in the ELTR is voluntary and may contain coding errors. Therefore, we directly contacted the centers and, notably, all of the French and Belgium centers to check the validity of the ELTR list. Patients were included only if the primary indication was LA (exclusion of hepatocellular insufficiency).

DATA COLLECTION

Each transplant center received the project summary and was contacted to obtain detailed medical files after patient identification. All of the centers were asked to send the medical files (main preoperative consultation; radiological, surgical, histopathological reports; and date of last news or death). The files were processed at the coordinating center at Bordeaux, France. Processing included record review to confirm the diagnosis and exclude possible errors.

Histological and primarily pathomolecular data were very laborious to obtain. Twelve centers sent us pathologic tissue blocs for secondary examination by our pathologic expert in Bordeaux (Paulette Bioulac-Sage).

DISEASE

The clinical manifestations that led to the adenomatosis diagnosis were reported as follows: “abdominal pain and hepatomegaly”; “hemorrhage,” which included patients who had severe bleeding episodes; or “others,” which included rare signs, such as pruritus. When diagnosis of LA was done fortuitously by imaging or in the follow-up of different pathologies, the patient was classified in “no symptoms.”

We identified 2 forms of adenomatosis as defined by Chiche et al.,⁽³⁾ ie, massive or multifocal forms.

After careful review of all the clinical reports, indications for LT were reclassified into 5 main groups: “hepatocellular carcinoma (HCC) confirmed,” which included patients who had the diagnosis of MT by a biopsy or on a surgical specimen; “suspicion of HCC” as noted in the files as indications for LT; “evolution,” which included patients who had LA with progression in size or number of adenomas; “hemorrhage,” for patients who had iterative or life-threatening hemorrhagic manifestations; and “symptoms” if patients presented with severe pain or disability associated with liver enlargement.

The populations with and without GSD were studied separately to identify whether this underlying disease should be considered a separate entity, and the risk factors of MT were investigated.

STATISTICAL ANALYSIS

Patient and follow-up data were obtained from the electronic medical record we created. Proportions were compared using the chi-square test or Fisher’s exact test as indicated. *P* values < 0.05 were considered significant in all analyses. Statistical analyses were performed using the R program, version 2.15.1 (R Foundation for Statistical Computing, Vienna, Austria) and the statistical software STATA (Statacorp, College Station, TX).

There were missing data regarding, for instance, oral contraception or the number of HCAs. We included missing data in the statistical analyses when these data represented more than 10% of the value.

Results

According to the ELTR, 64 patients were identified as having a LT for LA in 22 centers in 5 European countries during the study period. Several centers did not provide data, others reported more or less cases than

the registered number in the ELTR database, and several coding errors were identified.

Additional cases were collected after direct calls to the French centers. Thirteen French centers reported 24 patients, but only 5 of these patients were listed in the ELTR database. Two Belgium centers reported 6 patients; 4 Italian centers reported 7 patients; 2 Spanish centers reported 3 patients; and 1 German center reported 9 patients.

Eventually, a total of 49 patients underwent a LT for histologically confirmed adenomatosis throughout this long period, quite consistently, because 30 underwent transplantation before 2006 and 19 underwent transplantation after (Fig. 1). Table 1 shows the patient characteristics. Thirty-one of the 49 (63%) patients were women, and 18 (37%) patients were men. Information on estrogen intake was not available in 12/31 women, even after advanced research. In the other 19 female patients, only 6 had a history by oral contraceptive intake. The following initial clinical manifestations of the disease were noted: 22 follow-up cases (14 for glycogenosis); 6 cases of abdominal pain with hemorrhagic manifestations; 6 cases of accidental discovery, including trauma in most cases; and 4 cases of hepatomegaly. Twenty-seven of the 49 (55%) patients were younger than 30 years. We obtained information for maturity onset diabetes of the young (MODY) 3 diabetes⁽²³⁻²⁵⁾ for 2 patients, and 2 patients had a family history of adenomatosis, including 2 sisters in this study. Sixteen (33%) patients had GSD type IA in this study.

DISEASE

Twenty-eight (57%) patients had the massive form of adenomatosis, and 21 (43%) patients had the multifocal form. Table 1 shows the characteristics of the cases. Thirty (61%) patients had more than 10 HCA on the final hepatectomy, and 4 (8%) patients had exactly 10 or fewer. Forty (82) patients had LA >4 cm, as compared to 9 (18%) patients who exhibited LA ≤4 cm (patients with GSD or with a history of previous hepatectomies for larger adenomas).

We identified 7 (14%) patients with underlying vascular disease, which is a well-known factor⁽²⁶⁻²⁹⁾ in the pathogenesis of benign liver tumors and pseudotumors. The histology was confirmed in those cases by 2 pathologists. One patient had a history of Tetralogy of Fallot that was treated with surgery and a splenorenal shunt. Four patients had portocaval shunts in childhood (including one for agenesis of portal vein) one had a portocaval congenital shunt and one Osler

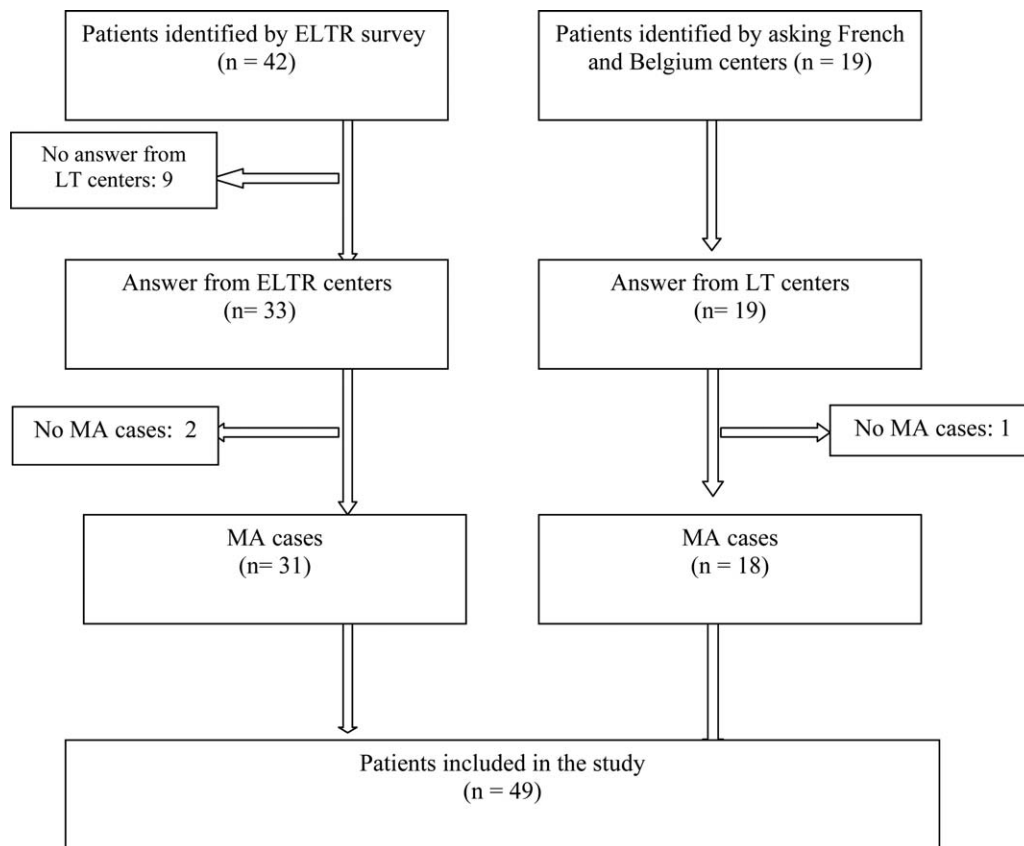

FIG. 1. Selection of patients for this study from the ELTR and French and Belgium centers.

Weber Rendu disease. One patient had GSD with vascular abnormalities.

INDICATION FOR LT AND TRANSPLANTATION MANAGEMENT

Table 1 shows the following indications for LT: 15 (31%) patients received LT for suspicion of MT; 16 (33%) patients underwent transplantation for HCC that was histologically proven before LT (by biopsy [$n = 4$] or on a surgical specimen of a previous hepatectomy [$n = 12$]). Patients who had biopsy underwent transplantation for HCC; and in patients who had HCC on a surgical specimen, LT was decided either as a preventive procedure, considering the risk of malignancy in the remaining adenomas or as a curative after recurrence. Eight (16%) patients underwent LT due to disease progression (size and number of adenomas); 5 (10%) patients underwent LT for hemorrhagic manifestations—1 life-threatening cataclysmic hemor-

rhagic justified the indication of LT in an emergency, and 4 patients received emergency surgery with liver resection for intraperitoneal bleeding; and 5 (10%) patients received LT for symptomatic adenomas without the possibility of simple hepatic resection. Twenty-one of the 49 (43%) patients had a history of 1 or several hepatic resections, and 2 (4%) patients had received embolization for hemorrhage before LT. Five (10%) patients received more than 1 LT; 2 (4%) patients underwent simultaneous kidney transplantation (patients with GSD); and 3 (6%) patients received a LT from a living donor.

PATHOLOGICAL CHARACTERISTICS

We obtained 23 pathomolecular characteristics. The results (hepatocyte nuclear factor [HNF] 1α , inflammatory [IHCA], β -catenin [β -CAT], or mixed subtypes) are reported in Table 2. In patients without GSD, HNF1 α mutation was observed in 10/16 patients; in

TABLE 1. Patient and LT Characteristics

	Value (n = 49)
Patients characteristics	
Sex	
Female	31 (63)
Male	18 (37)
Age	
≤30 years	27 (55)
>30 years	22 (45)
GSD	16 (33)
MODY 3	2 (4)
Clinical manifestation	
No	33 (67)
Pain and hepatomegaly	10 (20)
Hemorrhage	6 (12)
Liver and adenomatosis characteristics	
Underlying liver pathology	
GSD	15 (31)
Vascular abnormalities	6 (12)
GSD and vascular abnormalities	1 (2)
Form	
Massive	28 (57)
Multifocal	21 (43)
Number of HCAs	
Missing data	15 (31)
≤10	4 (8)
>10	30 (61)
Biggest size (cm)	
≤4	9 (18)
>4	40 (82)
Bleeding history	11 (22)
Transplant history	
Liver surgery before LT	21 (43)
Embolization before LT	2 (4)
Transplantation type	
≥ 2 LT	5 (10)
Kidney and LT	2 (4)
Living donor	3 (6)
Indication of LT	
HCC confirmed	16 (33)
HCC suspected	15 (31)
Disease progression	8 (16)
Hemorrhage	5 (10)
Symptoms	5 (10)

NOTE: Data are given as n (%).

patients with GSD and available data, the inflammatory subtype was predominant with or without β -CAT mutation. This study identified 17 (35%) patients with MT (Table 3). Sixteen (33%) patients had HCC that was confirmed before LT and diagnosed by biopsy or hepatic surgery. Only 1 patient was transplanted for the suspicion of HCC and showed MT on the liver explant. Table 3 shows the clinical and molecular characteristics of patients with HCC: 8 of the 17 patients had multifocal MT and each pathomolecular type has been observed. Only 1 of the patients transplanted for suspicion of MT (including the 10 GSD patients) showed actual HCC.

GSD STATUS

Table 4 compares the patients with GSD type IA and without. Patients in the GSD group were significantly younger ($P = 0.034$) and had larger livers than the group without GSD ($P = 0.002$) at the time of LT. The patients without GSD more often (10/17) had the diagnosis of HCC confirmed before LT ($P = 0.030$). There was no significant difference in the global risk of HCC (confirmed before or after LT) between GSD and non-GSD patients.

LONGTERM OUTCOMES

No patient was lost during follow-up. The median duration of survival was 108 months (24–168 months), with a range of 0–316 months. Three patients died within 90 days after LT because of severe pulmonary edema, sepsis (biliary duct necrosis), and hemorrhagic shock after his second transplantation. These 2 last operative deaths occurred before 2000 and concerned patients with vascular abnormalities or previous liver surgery. Two patients died after 3 years of follow-up; of these, 1 patient died of lymphoma, and the other patient died in unknown circumstances. Three of the 17 patients with HCC in liver explants experienced recurrence after LT and died of the disease. So, in 2014, 41/49 patients were alive and well.

The median duration of GSD was 74 months (13–141 months), with a range of 0 to 316 months. The indications for retransplantation: hemorrhagic shock in 1 patient and severe biliary complications (ischemic cholangiopathy in 2 patients and chronic rejection in 2 patients).

Analyses of the factors associated with MT revealed that only age > 30 years and history of partial hepatectomies were statistically significant (Table 5). The characteristics of the LA and the underlying disease were not significantly associated with MT.

Discussion

LA is a benign disease, although 2 potential lethal risks may justify aggressive management: cases of the massive form with complications, such as iterative and/or severe bleeding, and cases showing MT.

This ELTR study is the largest cohort of LT in LA reported in the literature. Although we only identified 21 patients who received LT for adenomatosis without GSD in the English language literature, our series of

TABLE 2. Biomolecular Characterization of HCA Developed in Patients Who Had LT for MAs

Number	Liver	HCC	Form	Biomolecular Group	Number of HCA	Size
1	GSD		Multiple	IHCA	20	6
2	GSD	+	Massive	β -CAT + β -IHCA	>10	15
3	GSD	+	Multiple	IHCA	22	4
4	GSD		Multiple	β -CAT+ β -IHCA + IHCA	>10	2
5	GSD		Multiple	β -CAT+ β -IHCA + IHCA	>10	3
6	GSD		Multiple	IHCA	>10	5
7	GSD	+	Massive	IHCA	>10	11
8	VASC	+	Massive	HNF1 α	>10	4
9	VASC	+	Multiple	HNF1 α	NR	8
10	VASC	+	Massive	β -CAT	50	13
11	VASC		Massive	HNF1 α	2	17
12	VASC		Multiple	Unclassified	>10	4
13			Massive	HNF1 α	>10	10
14			Massive	HNF1 α	>10	8
15			Multiple	IHCA	8	8
16			Multiple	HNF1 α	>10	5
17		+	Massive	IHCA	39	8
18		+	Massive	β -CAT + β -IHCA	50	9
19			Massive	HNF1 α	>10	8
20			Massive	HNF1 α	>10	10
21			Multiple	HNF1 α	>10	6
22			Massive	HNF1 α	22	18
23			Massive	IHCA	>10	8

TABLE 3. Clinical and Pathologic Characteristics of MTs Developed in Patients Who Had LT

Number	Age, years	Sex	Liver	Form	HCC Before TH	Explant HCC	Number of HCC on Liver Explant	Number of HCC Total	Biomolecular Group
1	64	Female		Multiple	Yes	Yes	Multifocal	Multiple	IHCA
2	34	Female		Massive	Yes	Yes	Multifocal	Multiple	
3	43	Male		Multiple	Yes	Yes	Multifocal	Multiple	
4	47	Female		Massive	Yes	Yes	Multifocal	Multiple	
5	38	Female		Multiple	Yes	ND		Single	β -CAT/CAT/ IHCA and IHCA
6	41	Female		Multiple	Yes	Yes	Unifocal	Single	
7	51	Female		Multiple	Yes	Yes	Unifocal	Multiple	
8	47	Female		Massive	Yes	Yes	Unifocal	Single	
9	43	Female		Multiple	Yes	No	No	Single	
10	31	Male	VASC	Massive	Yes	Yes	Multifocal	Multiple	
11	26	Male	VASC	Massive	Yes	Yes	Multifocal	Multiple	
12	27	Male	VASC	Multiple	Yes	Yes	Unifocal	Single	
13	39	Female	GSD+VASC	Massive	Yes	Yes	Multifocal	Multiple	
14	32	Male	GSD	Multiple	Yes	No	No	Single	
15	21	Female	GSD	Massive	No	Yes	Unifocal	Single	
16	25	Female	GSD	Massive	Yes (B)	No	No	Single	
17	23	Female	GSD	Multiple	Yes (B) (Borderline)	No	No	Single	

33 patients without GSD is the largest reported to date (Table 6).

This study first described a population of transplanted patients to analyze the primary factors that lead to transplantation in current practice. Several interesting findings from the data emerged from our analyses. First, we observed a predominance of women (63%) but a lower incidence compared to the

usual HCA population. The median age was 28 years (23-41), and more than half of the patients were younger than 30 years old. Notably, we expected to find a large number of massive and highly symptomatic forms, but we found that 75% of the transplanted patients were asymptomatic. Specifically, 43% of the patients presented multifocal disease, and the maximal size of the adenomas in 9 (18%) patients

TABLE 4. Clinical and Pathological Characteristics According to the GSD Status

	No GSD (n = 33)	GSD (n = 16)	P Value
Sex			0.35
Female	23 (70)	8 (50)	
Male	10 (30)	8 (50)	
Age			0.034
≤30 years	14 (42)	13 (81)	
>30 years	19 (58)	3 (19)	
Patient weight (kg)			0.015
≤60	11 (33)	11 (69)	
>60	22 (67)	5 (31)	
LA form			0.45
Massive	19 (58)	8 (50)	
Multifocal	14 (42)	8 (50)	
Number of HAs			0.49
Missing data	8 (24)	7 (44)	
≤10	3 (9)	1 (6)	
>10	22 (67)	8 (50)	
Biggest size (cm)			0.07
≤4	3 (9)	6 (38)	
>4	30 (91)	10 (63)	
Liver weight (kg)			0.002
Missing data	5 (15)	1 (6)	
≤2.5	19 (58)	3 (19)	
>2.5	9 (27)	12 (75)	
Vascular liver abnormalities	6 (18)	1 (6)	0.96
Hemorrhagic intratumoral	10 (30)	1 (6)	0.11
Indication of LT			
HCC confirmed	12 (36)	4 (25)	
Suspicion of HCC	5 (15)	10 (63)	
Disease progression	6 (18)	2 (13)	
Hemorrhagic	5 (15)	0 (0)	
Symptomatic without possibility of liver resection	5 (15)	0 (0)	
HCC confirmed on the liver explant	10 (59)	2 (13)	0.030
HCC confirmed before or after LT	12 (36)	5 (31)	0.62

NOTE: Data are given as n (%).

was ≤4 cm in liver explants, but this concerned patients who had undergone previous hepatectomies or patients with liver disease hampering the possibility of partial hepatectomies.

Concerning the indication of LT, because hemorrhage appeared to be the main indication in this disease in the case reports of the literature we expected to collect a higher percentage of patients transplanted for hemorrhage in this study. However, only 5 patients underwent transplantation for this complication: 1 patient had dramatic hemorrhage with a history of several previous partial resections, and 4 patients presented with underlying liver disease that contraindicated resection. Iterative severe or life-threatening hemorrhages are rare in LA. Moreover, we have an expanding armamentarium and experience in controlling bleeding angiographically, so this indication of LT should remain exceptional. It should be restricted to hemorrhages in case of failure or

TABLE 5. Patient and Adenomatosis Characteristics for Patients With HCC

	No HCC (n = 32)	HCC (n = 17)	P Value
Sex			0.54
Female	19 (59)	12 (71)	
Male	13 (41)	5 (29)	
Age			0.016
≤30 years	22 (69)	5 (29)	
>30 years	10 (31)	12 (71)	
GSD			0.75
Yes	11 (34)	5 (29)	
No	21 (66)	12 (71)	
Vascular abnormalities			0.23
Yes	3 (9)	4 (24)	
No	29 (91)	13 (76)	
LA form			0.38
Massive	20 (62)	8 (47)	
Multifocal	12 (38)	9 (53)	
Surgical history			0.013
Yes	10 (31)	11 (65)	
No	22 (69)	6 (35)	
Hemorrhagic form			0.46
Yes	9 (28)	2 (12)	
No	23 (72)	15 (88)	

NOTE: Data are given as n (%).

impossibility of embolization and/or partial hepatectomy, because of the location of the bleeding tumor, the number of hemorrhages, or the underlying liver disease.

The concern of malignancy happens to be, in this series, the major indication. Two situations were observed before transplantation: (1) a proven diagnosis of MT of 1 adenoma or (2) the fear of malignancy. In the first case, the transformation of 1 or more HCAs among lots of other nodules was a major concern, which explains the decision to perform LT. In 1 patient, this decision was likely too late because the disease was obviously progressive and HCC in the liver explant was very advanced.

The second situation, the fear of malignancy, is more debatable. Notably, we observed that 14 (75%) patients with GSD underwent transplantation for HCC suspicion or disease progression, although only 4 (25%) patients with GSD had HCC that was histologically confirmed before LT. Twelve (36%) patients without GSD underwent transplantation with histological proof of HCC, and 11 (33%) patients underwent transplantation for HCC suspicion or disease progression without histological proof. The risk of malignancy was clearly overestimated in the group with GSD because the literature considers this underlying disease as a risk factor for the MT of adenomas.⁽⁸⁾ These data are supported by a high frequency of β-CAT–mutated adenomas^(5,7) in this pathology.

TABLE 6. Literature Review: LT for Adenomatosis Without and With GSD

Reference	n	HCC explant transformation
Patients without GSD		
Leese et al. ⁽³⁰⁾ (1988)	1	HCC
Marino et al. ⁽³¹⁾ (1992)	4	No
Yoshidome et al. ⁽³²⁾ (1999)	6	ND
Chiche et al. ⁽³⁾ (2000)	2	HCC
Yunta et al. ⁽³³⁾ (2001)	1	HCC
Fujita et al. ⁽²⁷⁾ (2006)	1	No
Wellen et al. ⁽¹⁷⁾ (2010)	1	No
Dokmak et al. ⁽¹⁸⁾ (2009)	1	ND
Di Sandro et al. ⁽³⁴⁾ (2009)	1	HCC
Vennarecci et al. ⁽²¹⁾ (2013)	1	HCC
Gordon-Burroughs et al. ⁽³⁵⁾ (2014)	1	HCC
Fernández-Vega et al. ⁽³⁶⁾ (2014)	1	No
Patients with GSD IA		
Matern et al. ⁽¹⁴⁾ (1999)	14	No
Labrune ⁽¹⁵⁾ (2002)	1	HCC
Lerut et al. ⁽¹³⁾ (2003)	1	HCC
Franco et al. ⁽³⁷⁾ (2005)	1	HCC
Arikan et al. ⁽³⁸⁾ (2006)	13	No
Davis and Weinstein ⁽³⁹⁾ (2008)	4	No
Reddy et al. ⁽¹⁶⁾ (2009)	1	HCC
Manzia et al. ⁽⁴⁰⁾ (2011)	2	HCC

We identified nearly 37 patients transplanted for MAs and GSD in the literature, but only 6 patients showed evidence of HCC in liver explants. Therefore, 85% of the patients who underwent transplantation for adenoma exhibited no HCC on liver explants, both in our study and in the literature. However, patients with GSD underwent transplantation earlier than other patients (median age was statistically lower), perhaps before MT.

MT was a frequent feature in patients with vascular disease associated with adenomas, as this presentation occurred in 4 of the 7 patients. However, it was not statistically relevant in our analyses of risk factors, likely because of the low number of these cases.

In the 9 patients with normal livers, (1) the median age was higher; (2) the form of LA, either massive or multifocal, was usually evolutive; and (3) the MT was multifocal in liver explants in 5 of the 9 patients.

These data demonstrate that follow-up must be recommended in LA to diagnose this lethal complication. However, implementation of this follow-up approach is not clearly established. Magnetic resonance imaging may be the best method to study increases in adenoma size or intratumoral modifications with apparitions of a portal washout, and biopsy or surgical exploration should also be discussed. The means and timing of follow-up in LA should likely be adaptable in this heterogeneous disease. Follow-up must be frequent and accurate in evolutive forms of adenomas and in patients

with vascular disease or a β -CAT mutation, whereas follow-up can be less frequent in nonevolutive forms of the disease and in patients with small adenomas, particularly young patients, using ultrasonography for basic routine examinations. In addition, patient age >30 years was statistically associated with malignancy.

Analyses of biomolecular pathways revealed another interesting finding of this study. Biomolecular studies are not performed in all centers, which is why we did not obtain complete data for our 49 patients. Nevertheless, even when incomplete, these data are informative. The HNF1 α subgroup was the most frequent feature in LA without liver disease or GSD, as reported in the literature; however, we also observed that different biomolecular subgroups of adenomas could be present in the same patient⁽⁴¹⁾ and that MT was possible across biomolecular subtypes, even in the HNF1 α group (2 HCCs with underlying vascular disease of the liver). Therefore, more data are mandatory to better understand the link between HCC and biomolecular subtype, and it is clear that the risk of malignancy, in the case of adenomatosis, should not be stated only on the biopsy of 1 sole adenoma and does not exclusively concern β -CAT-mutated adenomas.

The clinical results of LT in this series were relatively good (41 patients alive and well), although 43% of the patients had undergone previous liver surgery and some had vascular abnormalities. Nevertheless, we must take into account the 3 operative deaths and 5 retransplantations, which is not negligible. Transplantation teams have to assess the potential technical difficulties of LT related to prior vascular or hepatic surgery. This past history may be a factor of operative bleeding and/or morbimortality. So, the performance of preventive LT is debatable, although the opposite risk is delayed transplantation after the MT of several tumors. The patients with MT who recurred after LT died of the disease. These 3 patients had massive LA with multifocal HCC identified on liver explants. One of these 3 patients had vascular abnormalities; 1 patient had GSD and vascular abnormalities; and 1 patient had no underlying liver disease (no GSD, no vascular abnormalities). However, all 3 patients had advanced HCC in liver explants with vascular involvement (obvious for 2 patients on preoperative imaging), which is a well-known very poor prognostic factor. Like in transplantation for HCC, diagnosis of vascular invasion on imaging should indeed be an absolute contraindication to transplantation. In conclusion, MT seems to be a good indication if it is not too advanced. This implies that in the case of suspicion of MT,

TABLE 7. Criteria Leading to LT in Adenomatosis in Our Center

	Criterion	Number of Criteria Required
Major criteria	Histological proof of MT in 1 (or more) adenoma	1
Minor criteria	More than 2 life-threatening hemorrhages	3 or more
	More than 2 previous hepatectomies	
	Beta-mutated or inflammatory adenomas	
	Underlying liver disease	
	Age > 30 years	

diagnosis has to be rapidly confirmed in order to discuss LT without delay.

Even with this study, it is difficult or impossible to provide evidence-based recommendations for the indication of LT in LA. It should be discussed with caution because of the benign nature of this disease, the mortality of LT, and liver graft shortage. Some authors have stated that there is no indication for transplantation in LA,⁽¹⁸⁾ and this series demonstrates the opposite. Nevertheless, 1 major problem is the access to LT for these patients without cirrhosis and therefore with low Model for End-Stage Liver Disease (MELD) score. Several years ago (approximately before 2006-2007 in Europe), before MELD score was adopted for organ allocation, patients with LA had access to transplant quite easily. Today, with the European allocation's rules based on MELD score, those patients can be transplanted only as MELD exceptions or with living donors (3 in this series). That is why it is important to define the good candidates for transplantation. In most patients, it seems that the indication for LT will not depend on a single factor.

We identified a list of data correlated with a life-threatening form of LA. The proof of MT is serious enough by itself to justify LT: this represents the so-called major criterion. Other clinical or pathological factors (minor criteria) have been noted as risk factors of malignancy or hemorrhage in the literature and in our series (such as β -CAT-mutated adenomas or (IHCA) age >30 years) or reasons for not performing partial resections (liver vascular anomalies or a history of iterative hepatectomies). These factors may constitute cumulative arguments for aggressive treatment, but they should not be a justification for transplantation in isolation. Using those different criteria, in order to aid the decision-making process, we recommend a

discussion of LT when the patient has either the major criterion or at least 3 minor criteria (Table 7):

1. Major criteria: HCC (biopsy or surgical specimen).
2. Minor criteria:
 - a. More than 2 serious (life-threatening) hemorrhages.
 - b. More than 2 previous hepatectomies.
 - c. Beta-mutated or inflammatory adenomas.
 - d. Underlying liver disease (major steatosis or vascular abnormalities).
 - e. Age > 30 years.

Our results highlight the crucial necessity of precise histological study of several adenomas (pathomolecular characteristics and mandatory proof of MT) and non-tumoral livers before any discussion of LT. This study also supports that the restrictive definition of LA that excludes GSD or vascular disease is not justified even if these underlying pathologies influence the management of these patients.

In conclusion, this study demonstrates that LA is an extremely rare indication for LT, representing approximately 0.03% of LTs in Europe, which should be validated in cases of exceptionally aggressive types of this disease. Considering the characteristics of this population (previous liver surgery, liver underlying disease, vascular abnormalities), LT is associated with a significant rate of morbimortality. On the other hand, many complications of this benign disease can be handled by modern radiological or surgical approaches. If not, mostly in case of MT, and after assessment of the risk-benefit ratio, this European experience shows that LT can be justified. However, the access to LT depends on an expert decision because the system of graft allocation is based on the MELD score, and LA has no impact on liver function. Therefore, the identification of several criteria is mandatory to aid the decision-making process.

The strength of this multicenter series was the collection of information on extremely rare diseases. These results should serve as a catalyst to initiate prospective multicenter studies to address the many remaining issues of this rare disease, such as the identification of high-risk patients, prediction of malignancy, and the timing of LT. A prospective worldwide registry of patients transplanted for LA, with extensive study of history, pretransplant modern imaging, and precise pathological examination of the explanted liver with biomolecular characterization would be the best way to progress in that heterogeneous and complex rare disease.

REFERENCES

- 1) Flejou JF, Barge J, Menu Y, Degott C, Bismuth H, Potet F, Benhamou JP. Liver adenomatosis. An entity distinct from liver adenoma? *Gastroenterology* 1985;89:1132-1138.
- 2) Frulio N, Chiche L, Bioulac-Sage P, Balabaud C. Hepatocellular adenomatosis: what should the term stand for! *Clin Res Hepatol Gastroenterol* 2014;38:132-136.
- 3) Chiche L, Dao T, Salamé E, Galais MP, Bouvard N, Schmutz G, et al. Liver adenomatosis: reappraisal, diagnosis, and surgical management: eight new cases and review of the literature. *Ann Surg* 2000;231:74-81.
- 4) Blanc JF, Frulio N, Chiche L, Sempoux C, Annet L, Hubert C, et al. Hepatocellular adenoma management: Call for shared guidelines and multidisciplinary approach. *Clin Res Hepatol Gastroenterol* 2015;39:180-187.
- 5) Nault JC, Bioulac-Sage P, Zucman-Rossi J. Hepatocellular benign tumors—from molecular classification to personalized clinical care. *Gastroenterology* 2013;144:888-902.
- 6) Bioulac-Sage P, Sempoux C, Balabaud C. Immunohistochemical pitfalls in the diagnosis of focal nodular hyperplasia and inflammatory hepatocellular adenoma. *Clin Res Hepatol Gastroenterol* 2014;38:245-249.
- 7) Bioulac-Sage P, Balabaud C, Zucman-Rossi J. Subtype classification of hepatocellular adenoma. *Dig Surg* 2010;27:39-45.
- 8) Calderaro J, Labrune P, Morcrette G, Rebouissou S, Franco D, Prévot S, et al. Molecular characterization of hepatocellular adenomas developed in patients with glycogen storage disease type I. *J Hepatol* 2013;58:350-357.
- 9) de'Angelis N, Memeo R, Calderaro J, Felli E, Salloum C, Compagnon P, et al. Open and laparoscopic resection of hepatocellular adenoma: trends over 23 years at a specialist hepatobiliary unit. *HPB* 2014;16:783-788.
- 10) Deneve JL, Pawlik TM, Cunningham S, Clary B, Reddy S, Scoggins CR, et al. Liver cell adenoma: a multicenter analysis of risk factors for rupture and malignancy. *Ann Surg Oncol* 2009;16:640-648.
- 11) Boers SJ, Visser G, Smit PG, Fuchs SA. Liver transplantation in glycogen storage disease type I. *Orphanet J Rare Dis* 2014;9:47.
- 12) Moya Herráiz A, Torres-Quevedo R, Mir Pallardó J. [Liver transplantation in patients with benign hepatic lesions; in Spanish]. *Cir Esp* 2008;84:60-66.
- 13) Lerut JP, Ciccarelli O, Sempoux C, Danse E, deFlandre J, Horsmans Y, et al. Glycogenosis storage type I diseases and evolutive adenomatosis: an indication for liver transplantation. *Transpl Int* 2003;16:879-884.
- 14) Matern D, Starzl TE, Arnaout W, Barnard J, Bynon JS, Dhawan A, et al. Liver transplantation for glycogen storage disease types I, III, and IV. *Eur J Pediatr* 1999;158(suppl 2):S43-S48.
- 15) Labrune P. Glycogen storage disease type I: indications for liver and/or kidney transplantation. *Eur J Pediatr* 2002;161(suppl 1):S53-S55.
- 16) Reddy SK, Austin SL, Spencer-Manzon M, Koeberl DD, Clary BM, Desai DM, et al. Liver transplantation for glycogen storage disease type Ia. *J Hepatol* 2009;51:483-490.
- 17) Wellen JR, Anderson CD, Doyle M, Shenoy S, Nadler M, Turmelle Y, et al. The role of liver transplantation for hepatic adenomatosis in the pediatric population: case report and review of the literature. *Pediatr Transplant* 2010;14:E16-E19.
- 18) Dokmak S, Paradis V, Vilgrain V, Sauvanet A, Farges O, Valla D, et al. A single-center surgical experience of 122 patients with single and multiple hepatocellular adenomas. *Gastroenterology* 2009;137:1698-1705.
- 19) Bioulac-Sage P, Laumonier H, Couchy G, Le Bail B, Sa Cunha A, Rullier A, et al. Hepatocellular adenoma management and phenotypic classification: the Bordeaux experience. *Hepatology* 2009;50:481-489.
- 20) Veteläinen R, Erdogan D, de Graaf W, ten Kate F, Jansen PL, Gouma DJ, van Gulik TM, et al. Liver adenomatosis: re-evaluation of aetiology and management. *Liver Int* 2008;28:499-508.
- 21) Vennarecci G, Santoro R, Antonini M, Ceribelli C, Laurenzi A, Moroni E, et al. Liver transplantation for recurrent hepatic adenoma. *World J Hepatol* 2013;5:145-148.
- 22) European Liver Transplant Registry. <http://www.eltr.org/>. Accessed June 2013.
- 23) Jeannot E, Lacape G, Gin H, Couchy G, Saric J, Laumonier H, et al. Double heterozygous germline HNF1A mutations in a patient with liver adenomatosis. *Diabetes Care* 2012;35:e35.
- 24) Bacq Y, Jacquemin E, Balabaud C, Jeannot E, Scotto B, Branchereau S, et al. Familial liver adenomatosis associated with hepatocyte nuclear factor 1alpha inactivation. *Gastroenterology* 2003;125:1470-1475.
- 25) Reznik Y, Dao T, Coutant R, Chiche L, Jeannot E, Clauin S, et al. Hepatocyte nuclear factor-1 alpha gene inactivation: cosegregation between liver adenomatosis and diabetes phenotypes in two maturity-onset diabetes of the young (MODY)3 families. *J Clin Endocrinol Metab* 2004;89:1476-1480.
- 26) Asran MK, Loyer EM, Kaur H, Choi H. Case 177: Congenital absence of the portal vein with hepatic adenomatosis. *Radiology* 2012;262:364-367.
- 27) Fujita S, Mekeel KL, Fujikawa T, Kim RD, Foley DP, Hemming AW, et al. Liver-occupying focal nodular hyperplasia and adenomatosis associated with intrahepatic portal vein agenesis requiring orthotopic liver transplantation. *Transplantation* 2006;81:490-492.
- 28) Oberti F, Rifflet H, Fléjou JF, Leclech C, Belghiti J, Rousselet MC, Calès P. [Association of hepatic adenomatosis and hepatoportal sclerosis in a woman with incontinentia pigmenti; in French]. *Gastroentérol Clin Biol* 1997;21:147-151.
- 29) Ghaferi AA, Hutchins GM. Progression of liver pathology in patients undergoing the Fontan procedure: chronic passive congestion, cardiac cirrhosis, hepatic adenoma, and hepatocellular carcinoma. *J Thorac Cardiovasc Surg* 2005;129:1348-1352.
- 30) Leese T, Farges O, Bismuth H. Liver cell adenomas. A 12-year surgical experience from a specialist hepato-biliary unit. *Ann Surg* 1988;208:558-564.
- 31) Marino IR, Scantlebury VP, Bronsther O, Iwatsuki S, Starzl TE. Total hepatectomy and liver transplant for hepatocellular adenomatosis and focal nodular hyperplasia. *Transpl Int* 1992;5(suppl 1):S201-S205.
- 32) Yoshidome H, McMasters KM, Edwards MJ. Management issues regarding hepatic adenomatosis. *Ann Surg* 1999;65:1070-1076.
- 33) Yunta PJ, Moya A, San-Juan F, López-Andújar R, De Juan M, Orbis F, Mir J. [A new case of hepatic adenomatosis treated with orthotopic liver transplantation; in French]. *Ann Chir* 2001;126:672-674.
- 34) Di Sandro S, Slim AO, Lauterio A, Giacomoni A, Mangoni I, Aseni P, et al. Liver adenomatosis: a rare indication for living donor liver transplantation. *Transplant Proc* 2009;41:1375-1377.
- 35) Gordon-Burroughs S, Balogh J, Weiner MA, Monsour HP Jr, Schwartz MR, Gaber AO, Ghobrial RM. Liver transplantation in an adult with adenomatosis and congenital absence of the portal vein: a case report. *Transplant Proc* 2014;46:2418-2421.
- 36) Fernández-Vega I, Santos-Juanes J, García-Pravia C, Fresno-Forcelledo MF, Rodrigo L. Hepatic adenomatosis: A rare cause of liver transplant. *Rev Esp Enferm Dig* 2014;106:494-496.

- 37) Franco LM, Krishnamurthy V, Bali D, Weinstein DA, Arn P, Clary B, et al. Hepatocellular carcinoma in glycogen storage disease type Ia: a case series. *J Inherit Metab Dis* 2005;28:153-162.
- 38) Arikan C, Kilic M, Nart D, Ozgenc F, Ozkan T, Tokat Y, et al. Hepatocellular carcinoma in children and effect of living-donor liver transplantation on outcome. *Pediatr Transplant* 2006;10:42-47.
- 39) Davis MK, Weinstein DA. Liver transplantation in children with glycogen storage disease: controversies and evaluation of the risk/benefit of this procedure. *Pediatr Transplant* 2008;12:137-145.
- 40) Manzia TM, Angelico R, Toti L, Cillis A, Ciano P, Orlando G, et al. Glycogen storage disease type Ia and VI associated with hepatocellular carcinoma: two case reports. *Transplant Proc* 2011;43:1181-1183.
- 41) Castain C, Sempoux C, Brunt EM, Causse O, Heitzmann A, Hernandez-Prera JC, et al. Coexistence of inflammatory hepatocellular adenomas with HNF1 α -inactivated adenomas: is there an association? *Histopathology* 2014;64:890-895.