

Molloy College

DigitalCommons@Molloy

Faculty Works: Allied Health Sciences

11-13-2019

Diseases of the Aorta

Maria Mazalkova

Molloy College, mmazalkova@molloy.edu

Follow this and additional works at: https://digitalcommons.molloy.edu/ahs_fac



Part of the [Cardiology Commons](#), and the [Diseases Commons](#)

[DigitalCommons@Molloy Feedback](#)

Recommended Citation

Mazalkova, Maria, "Diseases of the Aorta" (2019). *Faculty Works: Allied Health Sciences*. 1.
https://digitalcommons.molloy.edu/ahs_fac/1

This Presentation is brought to you for free and open access by DigitalCommons@Molloy. It has been accepted for inclusion in Faculty Works: Allied Health Sciences by an authorized administrator of DigitalCommons@Molloy. For more information, please contact tochter@molloy.edu, thasin@molloy.edu.



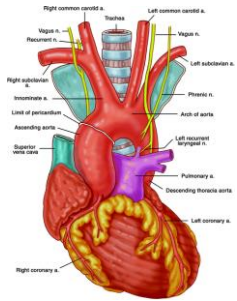

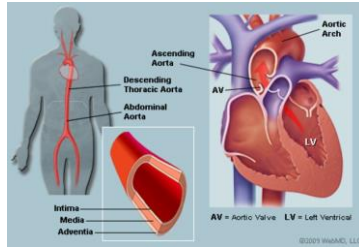

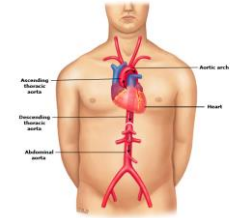

DISEASES OF THE AORTA

Aortic aneurysms can present unilaterally or circumferentially and in both the thorax and abdomen.

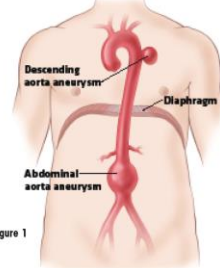

Figure 1



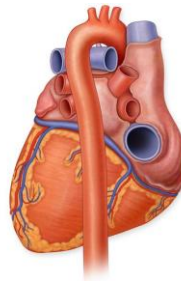

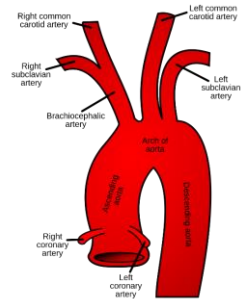

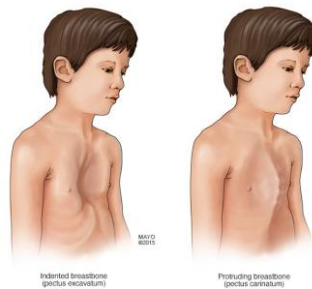

IMAGES COURTESY OF MEDICAL EDUCATION AND RESEARCH. ALL RIGHTS RESERVED.



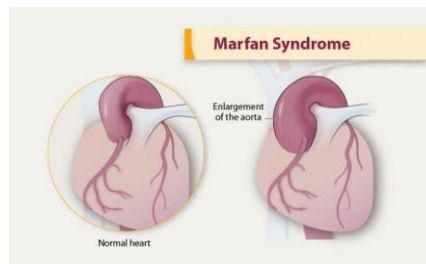

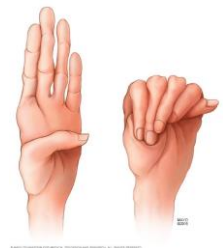

MARFAN SYNDROME



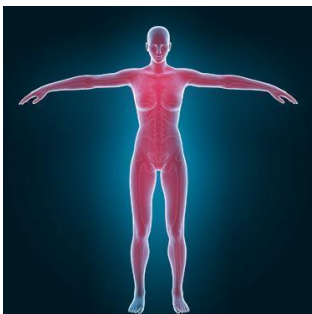

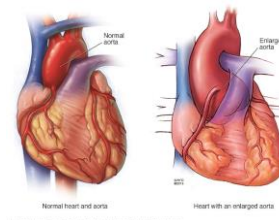

IMAGES COURTESY OF MEDICAL EDUCATION AND RESEARCH. ALL RIGHTS RESERVED.



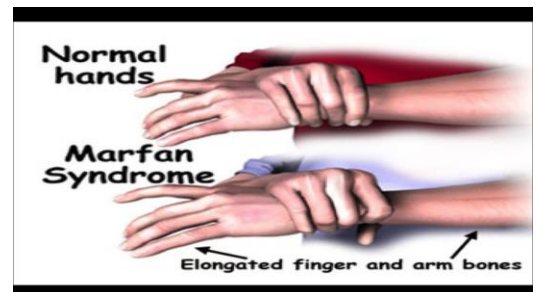

Definition

- **Connective tissue disease** (connective tissue is made of protein and provides a framework for the organs, essential for growth and development); involves skeleton, eyes, nervous system, skin, lungs, heart, and blood vessels
- **Genetic disorder**, heritable – 75% of the patients inherit it from the parent
- **Marfan syndrome** cause **increased elasticity of the aortic wall** because of the deficiency of connective tissue and ineffective cross-linking of collagen, that can result in aortic dilatation, dissection, and rupture

Physical appearance



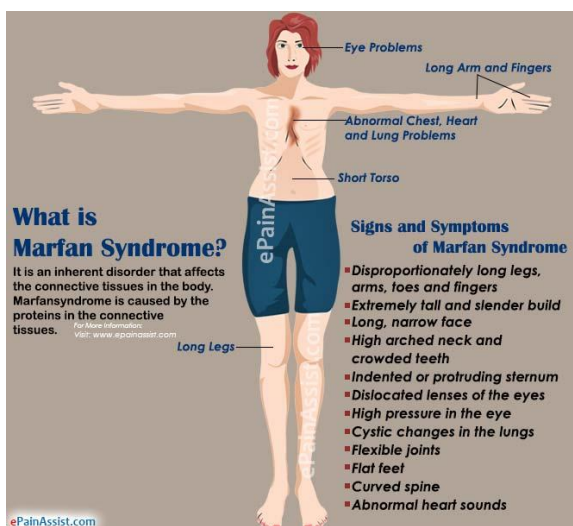

Tall and slender habitus, pectus excavatum (hollow shape), very long and flexible extremities



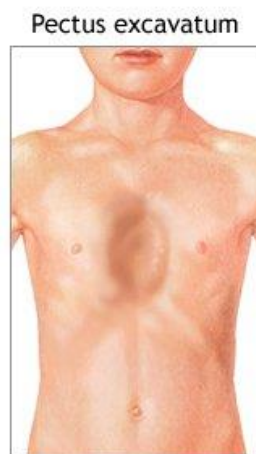

arachnodactyly



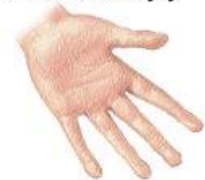

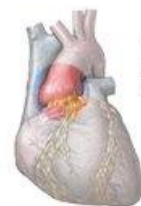

Dilation of aorta

ADAM.

Abraham Lincoln ?

Echo findings

- Dilatation of the proximal ascending aorta (possible dissection)
- Aortic regurgitation
- Mitral valve prolapse (holosystolic)
- Mitral regurgitation
- Tricuspid valve prolapse
- Tricuspid regurgitation



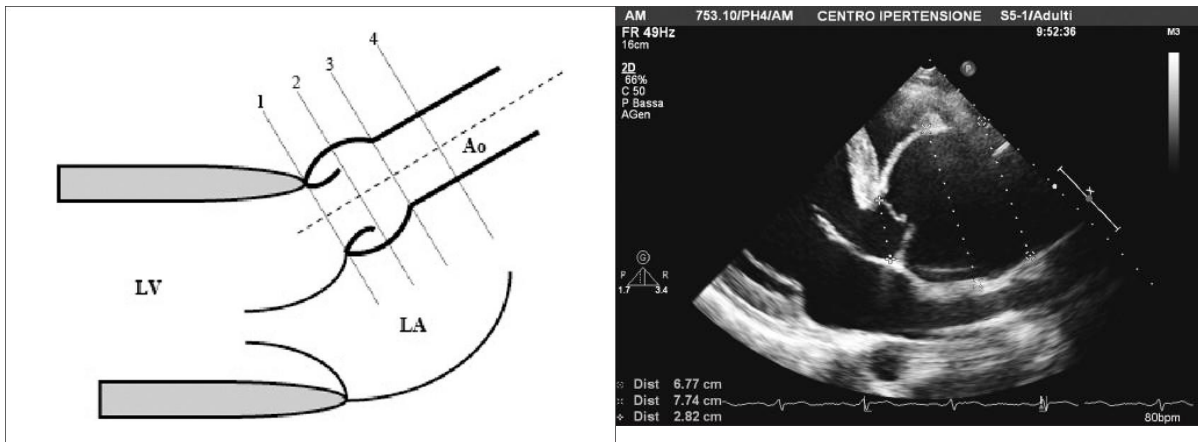

- 1- LVOT level
- 2- Sinuses of Valsalva level
- 3- Sinotubular junction level
- 4- Ascending aorta level



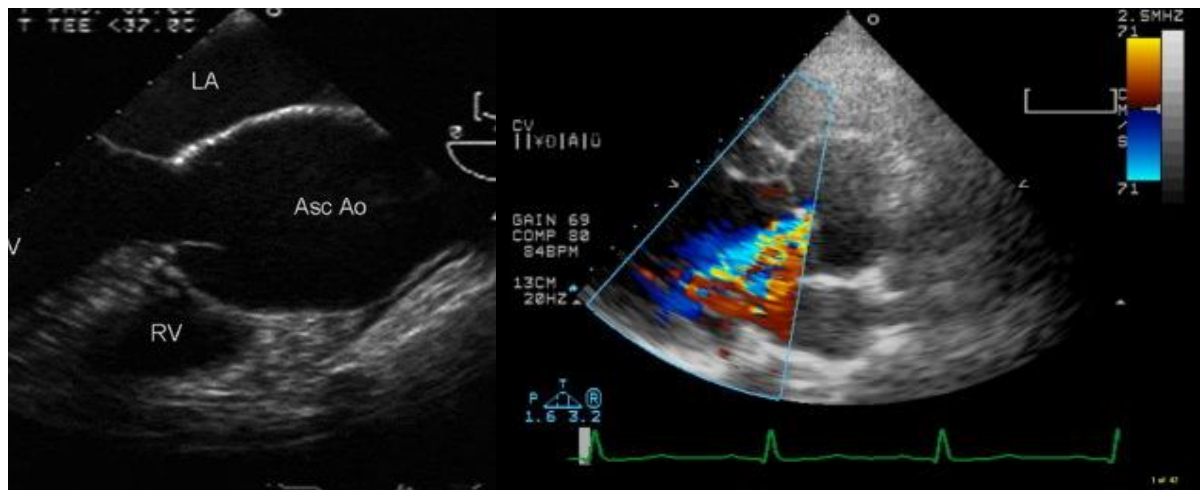

AORTIC DISSECTION

- **Definition:** a life threatening condition, when a tear occurs in the intimal lining of the aorta – separation of the layers of the aorta. The tear creates a false lumen or intimal flap. Blood enters the false lumen, destroys the media

The Three Layers of the Aorta



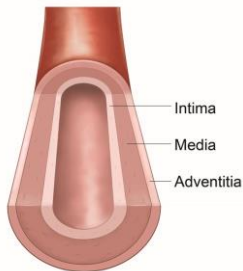

Aortic Dissection



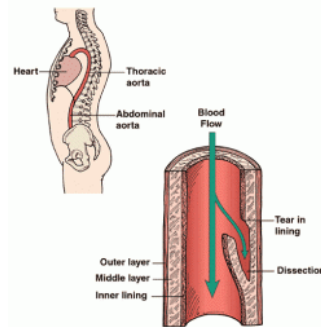

Copyright © 2002 Medison Health Solutions LLC. All rights reserved.


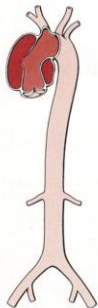



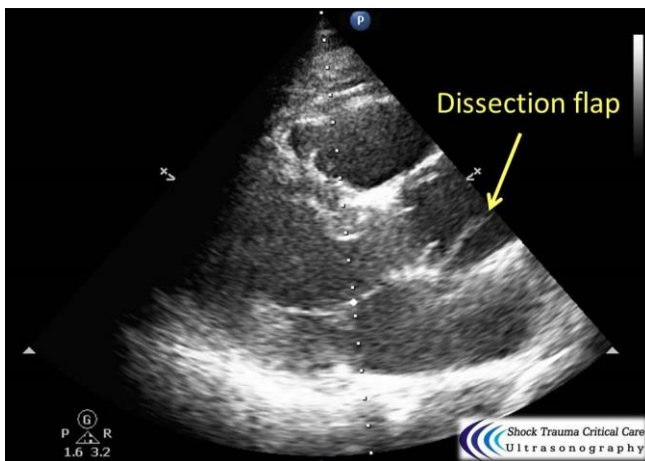

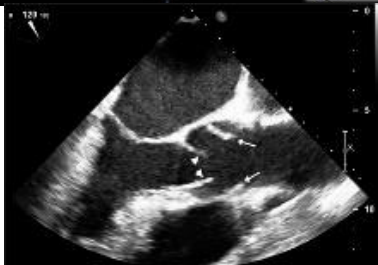

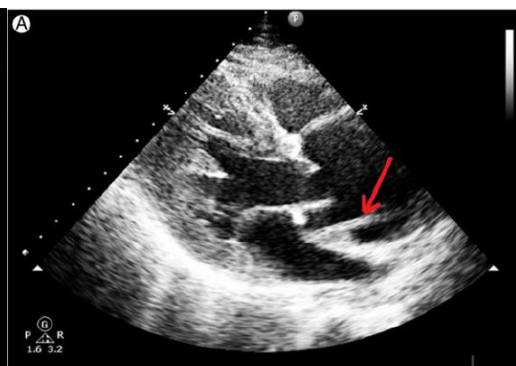

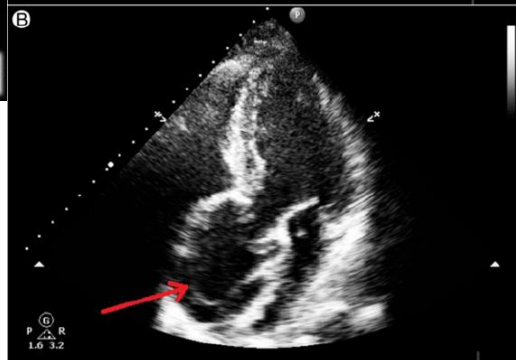

ETIOLOGY

- HTN
- Atherosclerosis
- Trauma
- Hereditary connective tissue disease(Marfan syndrome)
- Pregnancy
- Preexisting aortic aneurysm – dilatation of the aorta
- Men experience aortic dissection more than women

CLASSIFICATION

- **Stanford system:** based on the site of the intimal tear
 - - Type A(proximal): tear is in the ascending aorta – surgical treatment
 - - Type B(distal): tear is in the descending aorta – medical treatment
- **DeBaakey system:** based on the anatomic location
 - - Type I: involves the ascending aorta, aortic arch and the descending aorta
 - - Type II: involves ascending aorta
 - - Type III: involves descending aorta

De Bakey Type I	Type II	Type III
		
Stanford	Type A	Type B
De Bakey Type I Originates in the ascending aorta, propagates at least to the aortic arch and often beyond it distally Type II Originates in and is confined to the ascending aorta Type III Originates in the descending aorta and extends distally down the aorta or, rarely, retrograde into the aortic arch and ascending aorta		
Stanford Type A All dissections involving the ascending aorta, regardless of the site of origin Type B All dissections not involving the ascending aorta		

SYMPTOMS

- Sharp pain in the chest or abdomen, or in the back (differential diagnosis with CAD)
- The point of pain usually correlates with the location of the tear
- The pain tends to move with the worsening of the dissection
- The most common complication – rupture of the aorta

ECHO

- Utilize as many views as possible: PLAX, PSAX, Suprasternal, Subcostal, 5ch, 3 ch Apical
- Dilated aortic root, dilated ascending aorta, dilated aortic arch
- Presence of the intimal flap and false lumen
- Aortic insufficiency (at least moderate to severe)





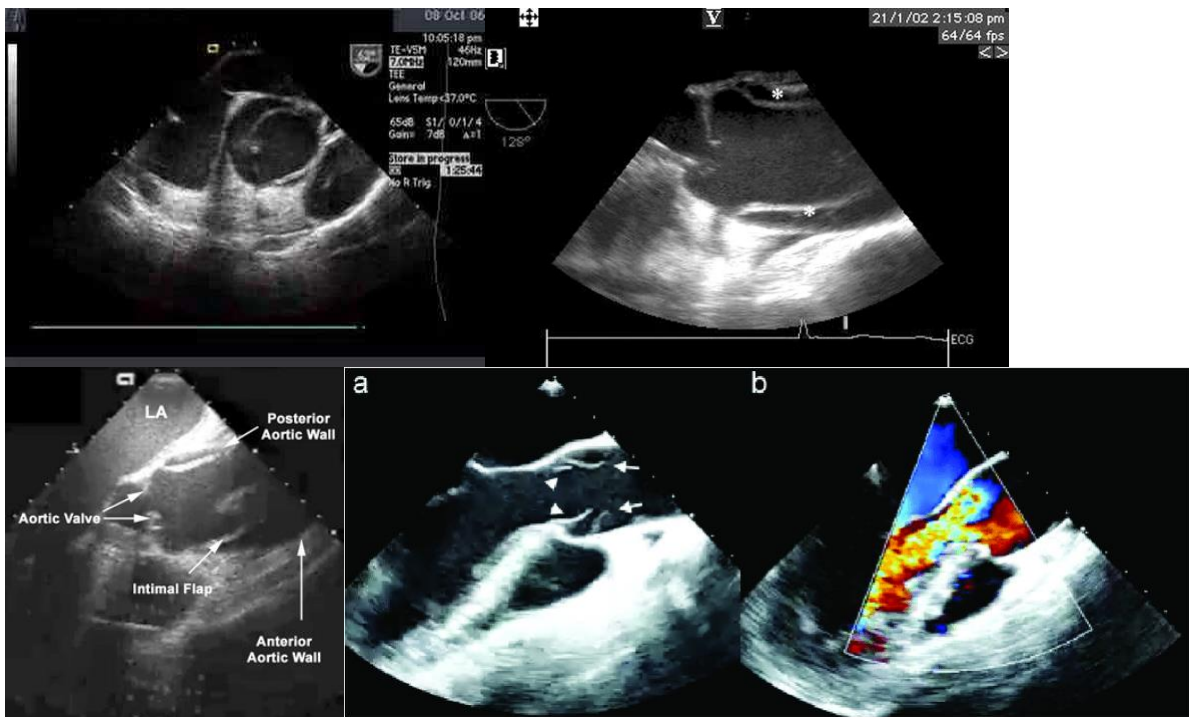

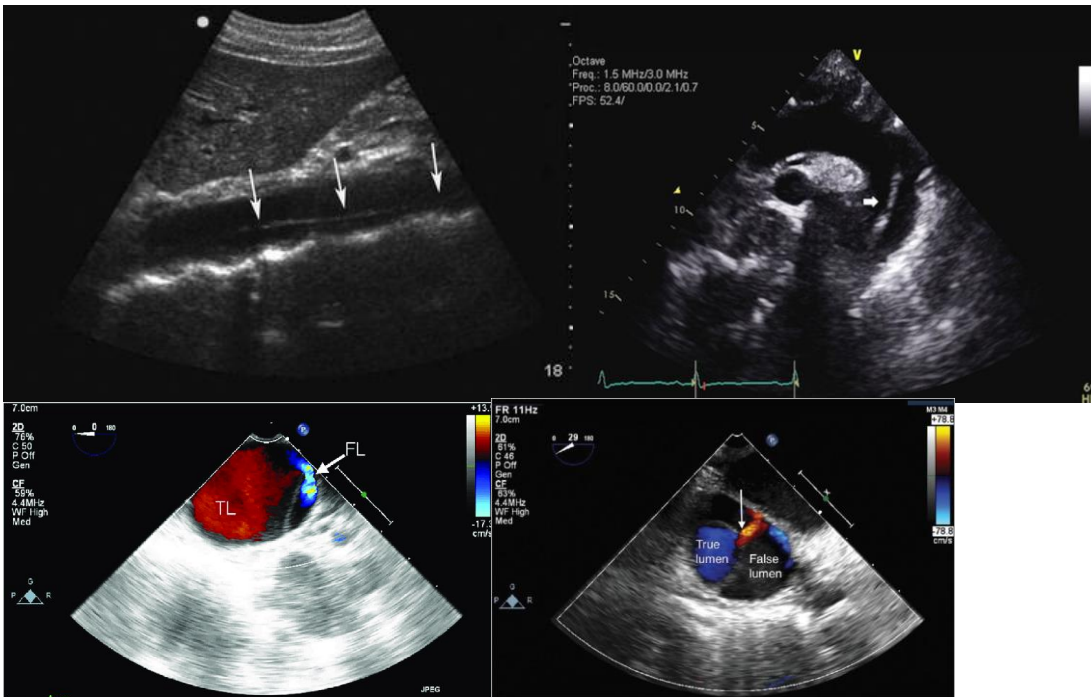

AORTIC ANEURYSM

- An abnormal dilatation of the aorta
- 2 types: **saccular** ("pouch") and **fusiform** (uniform dilatation of the entire circumference of the aorta)
- **Congenital** or **acquired**: systemic HTN, atherosclerosis, smoking, trauma

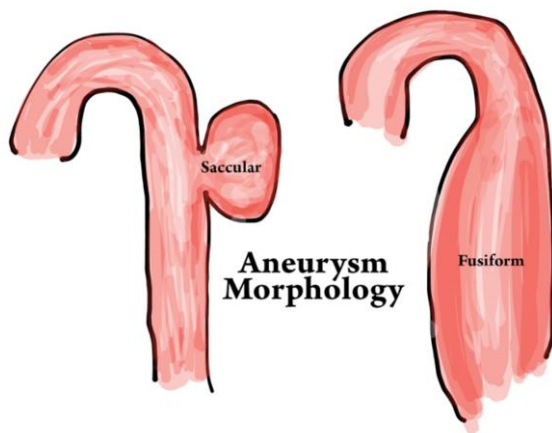

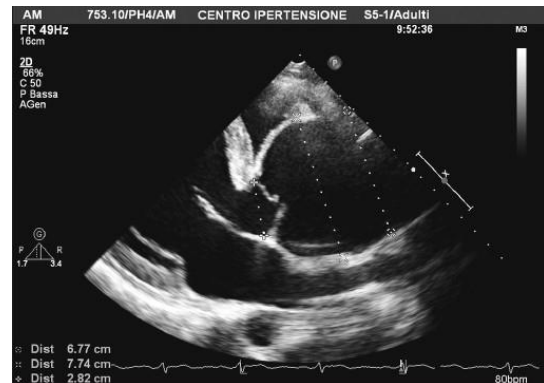

SINUS OF VALSALVA ANEURYSM

- There are 3 sinuses of Valsalva located right above the level of AV
- It's a saccular type of aneurysm
- Most likely only one sinus is affected, and most likely the right coronary sinus



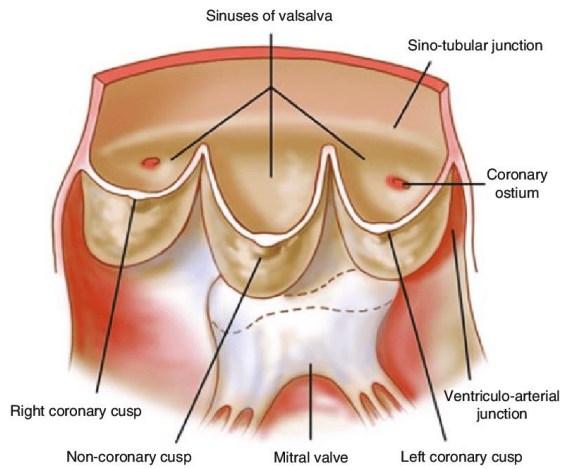

- Aortic root Dilation?
- 18-40 yrs:
 $0.97 + (1.12 \text{ BSA})$
 >40yrs:
 $1.92 + (0.74 \text{ BSA})$
 Always abnormal
 If > 5 cm





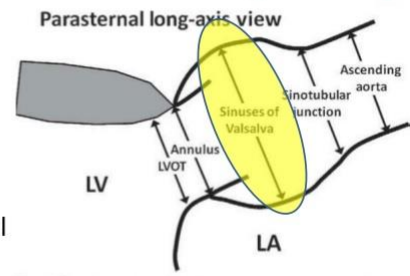

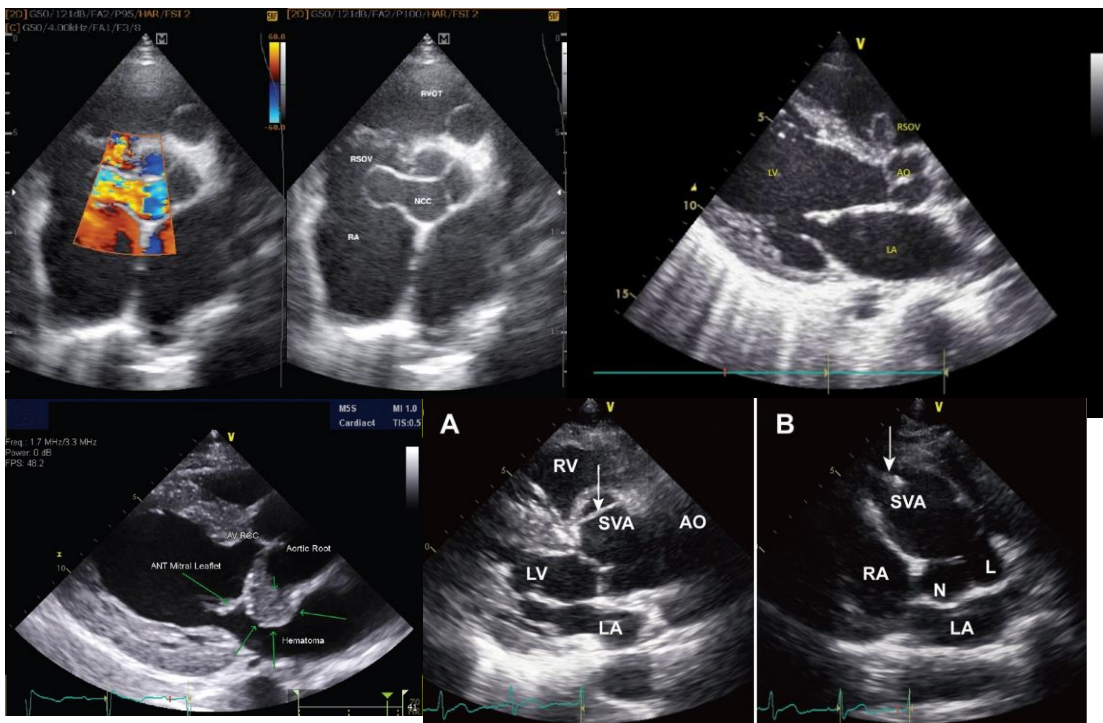

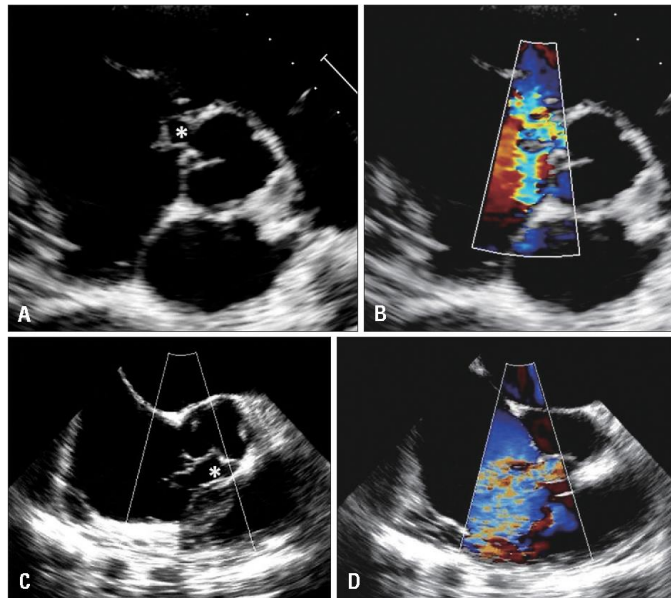

Parasternal short axis view at level of great vessels, revealed rupture of right sinus of Valsalva.