

ARTICLE

Multisystem proteinopathy due to a homozygous p.Arg159His *VCP* mutation

A tale of the unexpected

Willem De Ridder, MD, Abdelkrim Azmi, PhD, Christoph S. Clemen, MD, Ludwig Eichinger, PhD, Andreas Hofmann, PhD, Rolf Schröder, MD, Katherine Johnson, PhD, Ana Töpf, PhD, Volker Straub, MD, PhD, Peter De Jonghe, MD, PhD, Stuart Maudsley, PhD, Jan L. De Bleecker, MD, PhD, and Jonathan Baets, MD, PhD

Neurology® 2019;00:1-12. doi:10.1212/WNL.00000000000008763

Correspondence

Dr. Baets
jonathan.baets@uantwerpen.be

Abstract

Objective

To assess the clinical, radiologic, myopathologic, and proteomic findings in a patient manifesting a multisystem proteinopathy due to a homozygous valosin-containing protein gene (*VCP*) mutation previously reported to be pathogenic in the heterozygous state.

Methods

We studied a 36-year-old male index patient and his father, both presenting with progressive limb-girdle weakness. Muscle involvement was assessed by MRI and muscle biopsies. We performed whole-exome sequencing and Sanger sequencing for segregation analysis of the identified p.Arg159His *VCP* mutation. To dissect biological disease signatures, we applied state-of-the-art quantitative proteomics on muscle tissue of the index case, his father, 3 additional patients with *VCP*-related myopathy, and 3 control individuals.

Results

The index patient, homozygous for the known p.Arg159His mutation in *VCP*, manifested a typical *VCP*-related myopathy phenotype, although with a markedly high creatine kinase value and a relatively early disease onset, and Paget disease of bone. The father exhibited a myopathy phenotype and discrete parkinsonism, and multiple deceased family members on the maternal side of the pedigree displayed a dementia, parkinsonism, or myopathy phenotype. Bioinformatic analysis of quantitative proteomic data revealed the degenerative nature of the disease, with evidence suggesting selective failure of muscle regeneration and stress granule dyshomeostasis.

Conclusion

We report a patient showing a multisystem proteinopathy due to a homozygous *VCP* mutation. The patient manifests a severe phenotype, yet fundamental disease characteristics are preserved. Proteomic findings provide further insights into *VCP*-related pathomechanisms.

From the Neurogenetics Group (W.D.R., P.D.J., J.B.), Laboratory of Neuromuscular Pathology (W.D.R., P.D.J., J.B.), Institute Born-Bunge, Neuromics Support Facility (A.A.), VIB-UAntwerp Center for Molecular Neurology, and Receptor Biology Lab (S.M.), Department of Biomedical Sciences, University of Antwerp; Neuromuscular Reference Centre (W.D.R., P.D.J., J.B.), Department of Neurology, Antwerp University Hospital, Belgium; Institute of Neuropathology (C.S.C., R.S.), University Hospital Erlangen, Friedrich-Alexander University Erlangen-Nürnberg, Erlangen; Centre for Biochemistry (C.S.C., L.E.), Institute of Biochemistry I, and Center for Physiology and Pathophysiology (C.S.C.), Institute of Vegetative Physiology, Medical Faculty, University of Cologne, Germany; Griffith Institute for Drug Discovery (A.H.), Griffith University, Nathan, Brisbane, Queensland; Department of Veterinary Biosciences (A.H.), Melbourne Veterinary School, Faculty of Veterinary and Agricultural Sciences, University of Melbourne, Parkville, Victoria, Australia; John Walton Muscular Dystrophy Research Centre (K.J., A.T., V.S.), Institute of Genetic Medicine, Newcastle University and Newcastle Hospitals NHS Foundation Trust, Newcastle-Upon-Tyne, UK; and Laboratory for Neuropathology (J.L.D.B.), Division of Neurology, Ghent University Hospital, Belgium.

Go to Neurology.org/N for full disclosures. Funding information and disclosures deemed relevant by the authors, if any, are provided at the end of the article.

Glossary

CK = creatine kinase; **DDR** = DNA damage response; **FDR** = false discovery rate; **FDT** = frontotemporal dementia; **IBM** = inclusion body myopathy; **MHC-I** = major histocompatibility complex I; **MS** = mass spectrometer; **MSP1** = multisystem proteinopathy 1; **PDB** = Paget disease of bone; **sIBM** = sporadic inclusion body myopathy; **VCP** = valosin-containing protein gene.

Mutations in the valosin-containing protein gene (*VCP*) are associated with a rare, dominantly inherited multisystem proteinopathy (*MSP1*), which presents with a high diversity of combinations of phenotypes, including inclusion body myopathy (*IBM*), early-onset Paget disease of bone (*PDB*), frontotemporal dementia (*FTD*), amyotrophic lateral sclerosis, and parkinsonism.¹ At present, >40 different heterozygous missense mutations have been reported in *VCP*. Important intrafamilial and interfamilial phenotypic variability has been noted.^{1,2} Penetrance of the myopathy phenotype, *PDB*, and *FTD* is estimated at 90%, 50%, and 30%, respectively.³ Onset of muscle weakness occurs during adulthood at a mean age of ≈40 to 45 years.^{3,4}

Mutations cluster in the N and D1 domains of the *VCP* protein, which is involved in multiple cellular processes and has a critical role in proteostasis, at the intersection of the ubiquitin-proteasome system and autophagy.^{1,5} *VCP* belongs to the AAA + ATPase family (ATPases associated with diverse cellular activities) and uses energy from ATP hydrolysis to segregate molecules from immobile cellular structures such as protein complexes or aggregates, membranes, and chromatin, in conjunction with a collection of cofactors and adaptors.^{6,7} The exact molecular mechanisms of *VCP*-related disease remain unknown,⁵ particularly with regard to the tissue-specific nature of the disorder and genotype-phenotype correlations.

Here, we present a patient with *MSP1* harboring in homozygosity the *VCP* p.Arg159His mutation, previously reported to be only pathogenic in the heterozygous state.^{8–13} Detailed study of this patient demonstrates that the key *MSP1* phenotypic characteristics are preserved in case of homozygosity of this *VCP* mutation.

Methods

Standard protocol approvals, registrations, and patient consents

Ethics approval was granted by the relevant local ethics committees of the participating centers. All participants provided written informed consent before participation in the study.

Patients and clinical evaluation

The index patient (patient A) and his father (patient B) presented with unexplained limb-girdle muscular weakness and an elevated serum creatine kinase (*CK*) level. No other family members agreed to be clinically evaluated except for the mother of patient A. Nerve conduction studies and an EMG were performed. Muscle MRI was performed on a 1.5T MRI

platform at the Antwerp University Hospital. Cross sections at the shoulder, abdominal, pelvic, thigh, and calf levels were assessed on T1-weighted images to evaluate patterns of muscle involvement. Fatty replacement of muscle was graded according to the Mercuri scale.¹⁴ Pulmonary function was assessed by spirometry testing (forced vital capacity) and cardiac function by ECG and echocardiography. Bone scintigraphy was carried out, and bone turnover markers in blood (alkaline phosphatase) and urine (collagen crosslinks) were evaluated.

Analysis of exome sequencing data

A DNA sample of patient A was submitted to the MRC Centre for Neuromuscular Diseases Biobank (Newcastle University, UK). Samples were processed, and whole-exome sequencing was performed and analyzed by a targeted approach, as described previously.¹⁵ A candidate variant in *VCP* (reference sequence NM_007126) was validated by Sanger sequencing, and segregation analysis was performed with DNA samples of patient A, his father (patient B), and his mother.

Muscle biopsies

Muscle biopsies of quadriceps muscle were obtained from patients A and B, 3 additional patients with a *VCP*-related myopathy phenotype, and 3 control individuals (patients C–E and controls 1–3, clinical details in table 1) and analyzed following standard histologic and immunohistochemical light microscopy and electron microscopy protocols.

Patients D and E harboring the p.Gly125Asp mutation are siblings. Segregation studies confirmed that the mutation was inherited from the affected father, who also showed a *VCP*-related myopathy phenotype. For all of the patients, the choice to biopsy the quadriceps muscle was similarly based on clinical and radiologic selective but not yet end-stage involvement of the muscle. Control individuals, biopsied for subjective myalgia but for whom no clinical, morphologic, or electrodiagnostic abnormalities had been identified, were selected on the basis of biopsied muscle, sex, and age.

Sample preparation for iTRAQ labeling and MS analysis

Proteins were extracted from muscle biopsy specimens of patients A through E and 3 control individuals in a buffer containing 4% sodium dodecyl sulfate, 100 mmol/L tris-2-carboxyethyl phosphine, and 50 mmol/L Tris, pH 7.8. Lysates were heated at 95°C for 5 minutes. The extracted proteins were precipitated with trichloroacetic acid and resolubilized in 8 mol/L urea, 2 mol/L thiourea, and 0.1% sodium dodecyl sulfate in 50 mmol/L triethylammonium bicarbonate. After measurement of protein concentrations with the RCDC kit (Bio-

Table 1 Characteristics of 5 patients with a VCP-related myopathy phenotype and 3 control individuals

	Patient A	Patient B	Patient C	Patient D	Patient E
Sex	Male	Male	Male	Male	Female
AAO, y	29	58	53	58	58
VCP mutation	p.Arg159His (homozygous)	p.Arg159His	p.Arg159His	p.Gly125Asp	p.Gly125Asp
Presenting symptoms	Proximal weakness LL	Proximal weakness LL	Proximal weakness LL	Proximal weakness LL	Proximal weakness LL
Biopsy (age, y)	Myopathic, rimmed vacuoles, endomysial infiltrates (31)	Myopathic, rimmed vacuoles (64)	Myopathic, rimmed vacuoles, endomysial infiltrates (57)	Myopathic, endomysial infiltrates, with invasion of nonnecrotic muscle fibers (58)	Myopathic, endomysial infiltrates, with invasion of nonnecrotic muscle fibers (59)
Biopsied muscle	Quadriceps	Quadriceps	Quadriceps	Quadriceps	Quadriceps
	Control 1		Control 2		Control 3
Sex	Male		Male		Male
Age at present, y	58		66		63
Age at biopsy, y	53		58		59
Biopsied muscle	Quadriceps		Quadriceps		Quadriceps

Abbreviations: AAO = age at onset; LL = lower limbs; VCP = valosin-containing protein gene.

Rad, Hercules, CA), equal amounts of proteins from each lysate were reduced and alkylated with tris-2-carboxyethyl phosphine and 5-methyl-methanoethiosulphate, respectively, followed by trypsin digestion. Peptides from each sample were labeled with iTRAQ reagents 8plex (Sciex, Concord, Ontario, Canada) according to the manufacturer's instructions. The mixed peptides were separated on an offline 2D liquid chromatography system (Dionex, ULTIMATE 3000; ThermoScientific, Waltham, MA), consisting of a 15-cm strong cationic exchange column and a 25-cm nano-RP C18 column. The nanoliquid chromatography was coupled online to a QExactive-Plus Orbitrap (ThermoScientific) mass spectrometer (MS).

Bioinformatic analysis of MS data

The generated raw data from the MS were processed with the Proteome Discoverer 2.1 (PD2.1) software (ThermoScientific). For protein identification, the search engine Sequest HT was used against the human UniProt/SwissProt database with a false discovery rate (FDR) of <1%. The quantitative proteomics data were then further statistically analyzed with the Perseus software (version 1.6.1.1).¹⁶ Log₂-transformed scaled abundance values generated by the PD2.1 software were normalized by subtraction of the median value of the respective column. The complete list of identified proteins with the original scaled abundance values is available from Dryad (table e-1, doi.org/10.5061/dryad.60fn581). Hierarchical clustering analyses were performed with euclidean algorithms. Volcano plot analyses assessing statistical significance (*t* test) together with fold change (FDR = 0.05, S0 = 0.1) were performed to identify significantly dysregulated proteins between patients and controls.

The downstream canonical pathways analysis (filtering based on *p* value of overlap) and the upstream regulator analysis (filtering based on $|z \text{ score}| \geq 2$) as a causal analysis approach were applied on this set of dysregulated proteins, using the Ingenuity Pathway Analysis software (Qiagen, Venlo, the Netherlands).¹⁷ To identify significant outlier values in the data of the index patient compared to the other patients, a Significance A analysis in Perseus was performed,¹⁸ correcting for multiple hypothesis testing with the Benjamini-Hochberg FDR (FDR = 0.05).

Immunoblotting

Protein extractions of muscle tissue specimens from patients A through C and a pooled extract of the control individuals used for MS analysis were subjected to Western blotting to validate the MS dataset. Equal amounts of protein were loaded and separated on 4% to 12% NuPAGE Bis-Tris gels (Life Technologies, Carlsbad, CA) and transferred onto a polyvinylidene difluoride membrane (Hybond P; Amersham Biosciences, Little Chalfont, UK). Membranes were probed with the following selective primary antibodies: anti-PGAM2 (ab97800; Abcam, Cambridge, UK), anti-LMNB1 (LS-B11184; LSBio, Seattle, WA), anti-MFF (ab81127; Abcam), anti-GAPDH (GTX100118; GeneTex, Irvine, CA), and anti-VCP (ab11433, Abcam and No. 2648; Cell Signaling Technology, Danvers, MA). Immunodetection was performed using host-specific secondary antibodies conjugated with horseradish peroxidase and the ECL-plus chemiluminescent detection system (ThermoScientific). Western blot results were visualized with the Amersham Imager 600 digital imaging system and quantified with ImageQuant TL software (GE Healthcare Life Sciences,

Marlborough, MA). Quantitative data were normalized to GAPDH expression levels. Expression data were visualized as ratios of the respective sample relative to the pooled controls and compared to log₂ iTRAQ expression ratios.

Data availability

Anonymized data not published within the article will be shared on request by any qualified investigator.

Results

Genetic findings

A rare variant in *VCP* was identified in the exome of patient A. He appeared to harbor the previously reported heterozygous pathogenic p.Arg159His (c.476 G>A) mutation in homozygosity.^{8–13} DNA of the parents was available for segregation analysis; both were confirmed to be heterozygous carriers of the mutation (figure 1).

Clinical aspects

Patient A, a 36-year-old man of Belgian ancestry, presented with complaints related to progressive proximal weakness in the lower limbs that started at the age of 29 years. Clinically, marked atrophy of lower limb muscles was noted. Nerve conduction studies yielded normal results; an EMG showed a mixed pattern of neurogenic or myogenic discharges. Similarly, a diagnostic muscle biopsy performed at that time appeared to show a mixed pattern of myopathic and apparently neurogenic abnormalities. Weakness in the limbs progressed to distal weakness in the lower limbs with a marked foot drop

bilaterally and upper limb, periscapular, and paraspinal weakness. The patient was re-evaluated in our center at the age of 31 years. DNA was sent for whole-exome sequencing, and the muscle biopsy was reassessed. MRI revealed an asymmetric pattern of patchy muscle involvement with preferential involvement of paraspinal and lower limb muscles (figure 2).

At the age of 63 years, patient B (the father) presented with complaints related to proximal weakness in the lower limbs, with symptoms slowly progressing since the age of 58 years. MRI studies revealed a patchy pattern of muscle involvement similar to that observed in patient A (figure 2). During follow-up, the patient noticed an impairment of his right hand function, which could clinically be attributed to an asymmetric extrapyramidal syndrome.

The serum CK level for patient B was only mildly elevated (192 U/L), contrasting with the high CK level for patient A (1138 U/L). Clinical details for patient A and B are summarized in table 2, and a detailed description of the pattern of muscle weakness is available from Dryad (table e-2, doi.org/10.5061/dryad.60fn581).

On the maternal side of the family tree (figure 1), the maternal grandfather had exhibited a myopathy phenotype, and many individuals had been diagnosed with a dementia phenotype or parkinsonism in the past. Clinical examination of the mother at the age of 60 years showed no signs of a neuromuscular disorder, parkinsonism, dementia, or PDB. She refused additional technical investigations. In a detailed study of the

Figure 1 Segregation analysis of the *VCP* p.Arg159His (c.476 G>A) mutation



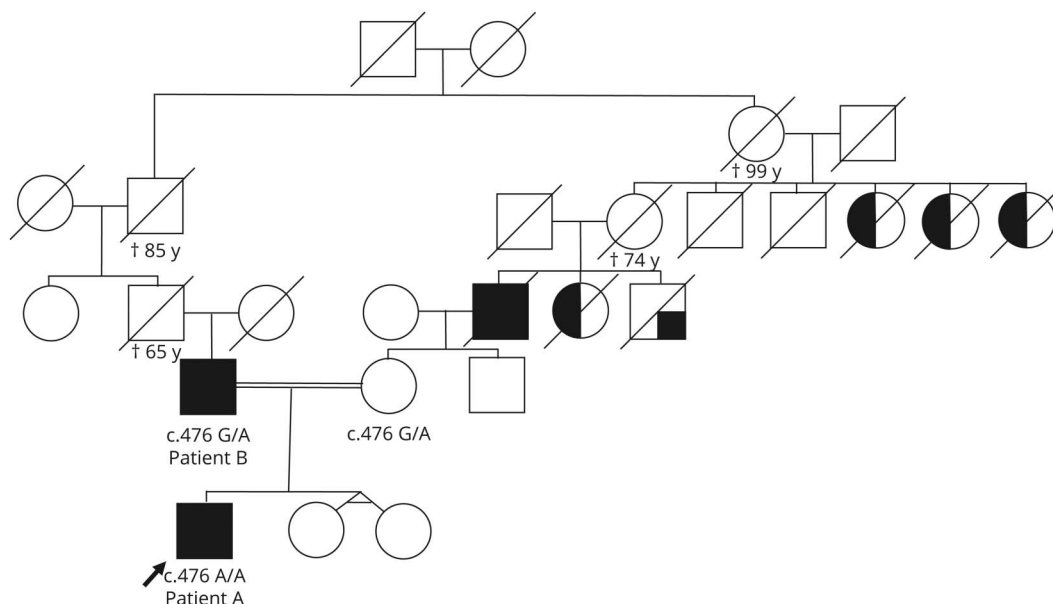

Only patient A and his parents were clinically examined. Segregation analysis confirmed that both parents were heterozygous carriers of the mutation. The maternal grandfather of patient A would have shown a myopathy phenotype and died at the age of 72 years. Arrow indicates index patient. Half-filled symbols represent individuals diagnosed with a dementia phenotype in the past; quarter-filled symbol represents an individual diagnosed with parkinsonism. *VCP* = valosin-containing protein gene. †For the presumably asymptomatic obligatory carriers, the age at death (years) is mentioned.

Figure 2 Muscle MRI findings for patients A and B



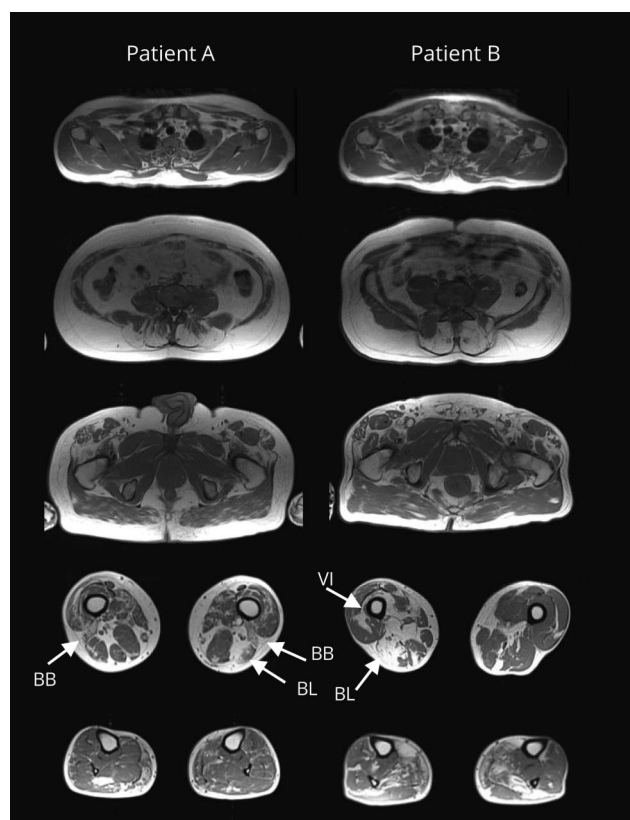

Axial T1-weighted images are shown for patients A and B (from top down: shoulder, abdominal, pelvic, thigh, and calf levels). Muscle groups at shoulder and pelvic levels were relatively spared on imaging. At thigh level, a patchy, asymmetric pattern of muscle involvement was noted of both quadriceps and muscle groups of the posterior compartment. Note the end-stage involvement of biceps femoris caput brevis muscles (BB) in patient A and asymmetric involvement of biceps femoris caput longus muscles (BL) in patients A and B. At calf level, selective involvement was observed of gastrocnemius and soleus muscles. VI = vastus intermedius muscle.

family history, there appeared to be distant consanguinity between the parents of the index patient (figure 1).

After identification of the VCP p.Arg159His mutation, bone scintigraphy and baseline studies of bone metabolism led to the diagnosis of an asymptomatic PDB lesion of vertebra L2 and the ilium on the right side for patient A. For patient B, the urinary pyridoline/creatinine ratio was borderline increased; a bone scintigraphy yielded normal results (table 2).

Muscle biopsies

Muscle biopsy of patient A (figure 3, A–D) showed myopathic features, with increased fiber size variation and multiple internalized nuclei but also apparently neurogenic features demonstrated by the presence of angular atrophic fibers. There was no evident fiber-type grouping or grouped atrophy. Scattered necrotic and regenerating fibers and fibers with rimmed vacuoles and endomysial inflammatory infiltrates were present. Immunostainings demonstrated that inflammatory infiltrates consisted mainly of CD68+ macrophages (figure 3C). Major histocompatibility complex I

(MHC-I) was regionally upregulated at the sarcolemma (figure 3D). Electron microscopy analysis revealed 15- to 18-nm tubulofilamentous inclusions and rimmed vacuoles.

On the muscle biopsy of patient B, myopathic features consisting of an increased percentage of internalized nuclei and an increased fiber size variation were also noted. A few rimmed vacuoles were visualized; however, no striking signs of necrosis or regeneration were noted. Ultrastructural analysis confirmed nonspecific myopathic features.

Muscle biopsies of patients C through E similarly revealed mainly myopathic features (table 1), with some scattered angular atrophic fibers and endomysial inflammatory infiltrates with focal invasion of nonnecrotic muscle fibers (figure e-1 available from Dryad, doi.org/10.5061/dryad.60fn581). Muscle biopsy studies of the control individuals yielded strictly normal results (table 1).

Proteomic investigation and bioinformatic interpretation of VCP-related disease signatures in skeletal muscle

To investigate VCP-related myopathy pathomechanisms in more detail, an exploratory comparative proteomic study was performed on skeletal muscle tissue lysates of patients A and B, 3 additional patients (patients C–E) with a VCP-related myopathy phenotype, and 3 control individuals. In total, 1,656 iTRAQ-labeled proteins were detected across the 8 samples. When the dataset was visualized by means of hierarchic clustering, patient A appeared to cluster most closely with patient E (figure 4A). To create a general appreciation of VCP-related disease signatures in VCP-related myopathy muscle first, a volcano plot was generated to compare protein expression data of the 4 patients harboring a heterozygous mutation in VCP and the 3 control individuals, followed by functional annotation of significantly dysregulated proteins. According to the volcano plot analysis, 390 proteins were significantly dysregulated, of which 207 were downregulated, in patients compared to control individuals (figure 4B). A full list of these proteins is available from Dryad (table e-3, doi.org/10.5061/dryad.60fn581). On the basis of the *p* value of overlap, the top 10 enriched pathways identified in the canonical pathway analysis reflected mainly downstream consequences of disease mechanisms, as evident by changes in metabolic pathways in muscle tissue of patients with a VCP-related myopathy (table 3, top). The pathway with the lowest (negative) *z* score (predicted to be inhibited) was oxidative phosphorylation, and the one with the highest *z* score (predicted to be activated) was sirtuin signaling pathway. The set of predicted potential key regulators, generated with the Ingenuity Pathway Analysis upstream regulator analysis, yielded additional pathomechanistic insights (full list available from Dryad, table e-4, doi.org/10.5061/dryad.60fn581). Here, the predicted activation or inhibition of multiple upstream regulators (e.g., TWIST1, mir-1, MEF2C) reflected inhibition of myogenesis. Furthermore, inflammatory signatures were evident from the analysis, with multiple cytokines being predicted to be activated, as well as

Table 2 Clinical characteristics of patients A and B

	Patient A	Patient B
Sex	Male	Male
Age at present, y	36	66
AAO, y	29	58
Presenting symptoms	Proximal weakness LL	Proximal weakness LL
Maximal motor capability	Walking 300 m	Walking 25 m
Walking aids	None	None
Stairs	Cannot climb stairs since age 33 y	Cannot climb stairs since age 65 y
Marked muscle cramping	Yes	No
Cardiac symptoms	No	No
Age at last examination, y	35	64
Weakness		
Proximal		
UL	Yes	No
LL	Yes	Yes
Distal		
UL	Yes	No
LL	Yes	Yes
Other	Periscapular, paraspinal, abdominal muscles	Paraspinal
Skeletal muscle atrophy	LL, distal and proximal muscle groups	Quadriceps, forearms
Scapular winging	Yes, marked	No
Fasciculations	No	No
Reflexes	Absent in UL, normal PTR, absent ATR	Absent in LL and UL
Pyramidal tract signs	No	No
Extrapyramidal signs	No	Mild bradykinesia, rigidity, and tremor of the right arm
MoCA score	28/30	27/30
Serum CK, U/L	1,138	192
EMG (age, y)	Mixed myopathic/neurogenic features; spontaneous activity with positive sharp waves (30)	Myopathic features; no spontaneous activity (63)
Resting ECG	Normal	Normal
Echocardiography	Normal	Mild left ventricular hypertrophy
Holter monitoring	Normal	Normal
FVC, % predicted	81	74
Bone scintigraphy	Paget lesion of L2 and right ileum	Normal
Urinary pyridoline/creatinine (normal values 5.5–69.4 pmol/μmol), pmol/μmol	170	51
Urinary deoxypyridoline/creatinine (normal values 1.0–16.9 pmol/μmol), pmol/μmol	33.2	11.5

Abbreviations: AAO = age at onset; ATR = Achilles tendon reflex; CK = creatine kinase; FVC = forced vital capacity; LL = lower limbs; MoCA = Montreal Cognitive Assessment; PTR = patellar tendon reflex; UL = upper limbs.

Figure 3 Histopathologic findings in the muscle biopsy of patient A



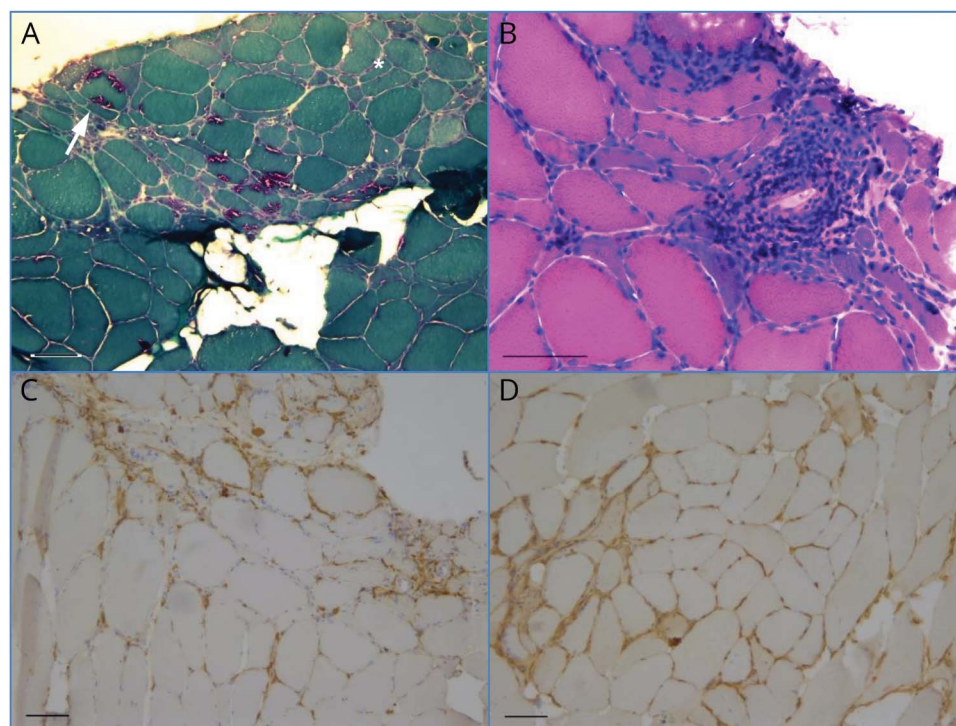

(A) Gomori trichrome staining showing rimmed vacuoles (arrow) in multiple fibers and a marked fiber size variation with atrophic fibers frequently being angularly shaped (asterisk). (B) Hematoxylin & eosin staining showing (C) an endomysial inflammatory infiltrate consisting mainly of CD68+ macrophages. (D) Regional upregulation of major histocompatibility complex I (MHC-I) immunoreactivity at the sarcolemma, also with histologically normal-appearing muscle fibers showing MHC-I upregulation. Scale bar = 100 μ m.

dysregulation of a key metabolic regulator, PPARGC1A. The occurrence of oxidative stress in patient tissue was suggested by the predicted activation of NFE2L2, the key mediator the Nrf2-mediated oxidative stress response, occurrence of endoplasmic reticulum stress, and the unfolded protein response by the predicted activation of XBP1. The upstream regulator with the highest positive z score was KDM5A, a histone demethylase involved in the DNA damage response (DDR).¹⁹

Subsequently, a Significance A outlier analysis was performed in Perseus to search for differences between the proteomes of patient A and the heterozygous patients with VCP. This yielded a short list of 19 proteins that appeared to show significant outlier values (table 3, bottom) for patient A. The top hit was ZFAND1, a protein involved in the regulation of cytoplasmic stress granule turnover. Notably, RAD17 is a protein involved in the DDR, and WDR33 is an RNA-processing protein linked to mRNA homeostasis. Most of the other proteins, showing a less significant outlier value for the homozygous patient, represent proteins of the contractile apparatus in skeletal muscle.

Finally, we validated MS data of a discrete set of proteins, PGAM2, LMNB, and MMF, via Western blot analysis, with protein expression ratios between patients and pooled controls corroborating the data (figure 4, C and D). According to the MS dataset, protein expression levels of VCP were similar across patients and controls, which was also confirmed by Western blotting (figure e-2 available from Dryad, doi.org/10.5061/dryad.60fn581).

Discussion

We report a patient with MSP1 harboring the p.Arg159His VCP mutation in homozygosity, previously reported to be pathogenic in heterozygous state. The index patient presented with young adult-onset proximal weakness in the lower limbs resulting after 6 years of evolution in walking distance restriction to 300 m and inability to climb stairs. In addition, distal weakness in upper and lower limbs, a marked bilateral foot drop, and scapular winging are typical clinical features of a VCP-related myopathy.² Furthermore, an asymptomatic PDB lesion was diagnosed. The father of the index patient, heterozygous for the p.Arg159His mutation, exhibited a myopathy phenotype with onset at 58 years of age and discrete asymmetric parkinsonism. The notion of a dementia or parkinsonism phenotype in multiple deceased family members and the observation that multiple obligatory carriers died presumably asymptomatic at an old age further illustrate the characteristic intrafamilial phenotypic variability of MSP1, even for the otherwise rather penetrant myopathy part of the disease spectrum.³

The p.Arg159His mutation has previously been reported to be pathogenic in the heterozygous state in multiple unrelated families showing intrafamilial and interfamilial phenotypic variability, encompassing IBM, PDB, FTD, and amyotrophic lateral sclerosis, which is typical for MSP1, without complete penetrance.^{8–13}

Muscle MRI revealed an asymmetric and patchy pattern of muscle involvement in patients A and B, with paraspinal and

Figure 4 Visualization and validation of the quantitative proteomics data



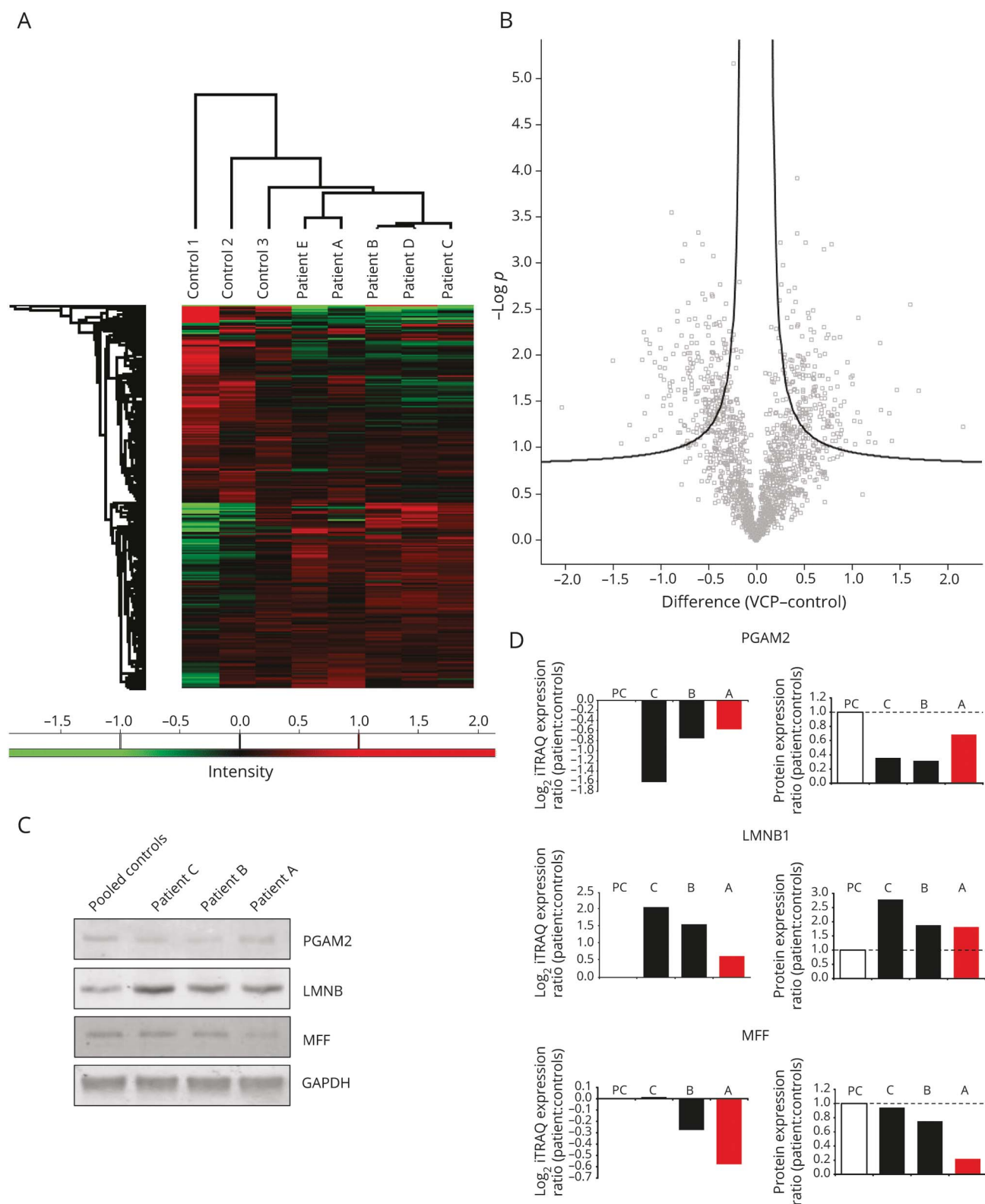

(A) Hierarchic clustering analysis (euclidean algorithms) based on the proteomic data of patients A through E and the 3 control individuals. Color codes of the intensities corresponding to the values that were normalized to the median across the complete dataset are shown below the heat maps. (B) Volcano plot analysis showing significantly dysregulated proteins (false discovery rate = 0.05, $S_0 = 0.1$) between patients B through E and the 3 control individuals. Vertical axis corresponds to statistical significance ($-\log p$); horizontal axis shows the average fold change between patients and control individuals (difference in \log_2 values). (C) Among upregulated or downregulated proteins, PGAM2, LMNB1, and MFF were validated with Western blot analysis. (D) Figures showing iTRAQ ratios on the left and protein expression data according to Western blot analysis on the right for PGAM2, LMNB1, and MFF. PC = pooled controls; VCP = valosin-containing protein gene.

Table 3 Bioinformatic interpretation of the proteomics data

Canonical pathways			p Value of overlap	z Score
Oxidative phosphorylation			3.981E-20	-4.491
Mitochondrial dysfunction			1.259E-19	NaN
Sirtuin signaling pathway			6.310E-17	3
Glycolysis I			3.981E-15	-3.464
Gluconeogenesis I			1.995E-13	-3.317
Epithelial adherens junction signaling			7.586E-10	NaN
Calcium signaling			1.778E-08	0
Actin cytoskeleton signaling			1.905E-08	0.243
Remodeling of epithelial adherens junctions			2.344E-08	NaN
Trichloroacetic acid cycle II (eukaryotic)			1.072E-07	-2.646
Significance A outlier analysis	p Value	UniProt identifier	Protein name	
ZFAND1	1.520E-14	Q8TCF1	AN1-type zinc finger protein 1	
AK7	3.220E-10	Q96M32	Adenylate kinase 7	
RAD17	3.220E-10	O75943	DNA damage checkpoint control protein RAD17	
MYH4	6.220E-07	Q9Y623	Myosin-4	
WDR33	1.310E-06	Q9C0J8	Pre-mRNA 3' end processing protein WDR33	
IGHV3-72	5.240E-06	A0A087WW89	Immunoglobulin heavy variable 3-72	
PLN	6.800E-06	P26678	Cardiac phospholamban	
LRMP	1.350E-05	Q12912	Lymphoid-restricted membrane protein	
MYLK	5.960E-05	Q15746	Myosin light chain kinase, smooth muscle	
TNNC1	8.140E-05	P63316	Troponin C, slow skeletal and cardiac muscles	
HBB	9.530E-05	P68871	Hemoglobin subunit β	
ILF3	1.274E-04	Q12906	Interleukin enhancer-binding factor 2	
HBA1	1.997E-04	P69905	Hemoglobin subunit α	
CRKL	2.411E-04	P46109	Crk-like protein	
MYH1	2.769E-04	P12882	Myosin-1	
STK10	2.899E-04	O94804	Serine/threonine-protein kinase 10	
MYL2	3.432E-04	P10916	MYL2 protein	
TNNT1	4.847E-04	P13805	Troponin T, slow skeletal muscle	
NDST1	5.615E-04	P52848	Bifunctional heparan sulfate N-deacetylase/N-sulfotransferase 1	

Abbreviation: NaN = no activity pattern available.

Top: results of the Ingenuity Pathway Analysis canonical pathway analysis of proteins significantly dysregulated between the 4 patients harboring a heterozygous mutation in valosin-containing protein gene (*VCP*) (patients B-E) and 3 control individuals. Filtering based on *p* value of overlap. Bottom: results of the Significance A outlier analysis in Perseus comparing protein expression data of patient A and patients harboring a heterozygous mutation in *VCP* (patients B-E).

lower limb muscles being preferentially involved. This patchy involvement has been described previously and seems to contrast with the selective patterns of muscle involvement in muscular dystrophies and sporadic IBM (sIBM).^{2,20,21}

The muscle biopsy of patient A revealed myopathic features and the presence of atrophic angulated fibers, which are

generally considered a neurogenic feature. However, no diagnosis of a lower motor neuron disease (disease of the anterior horn cell) or motor neuropathy (axonopathy) could be made from the clinical and electrophysiologic investigations. This mixture of myopathic and neurogenic features on muscle biopsy or on EMG appears to be frequent in *VCP*-related myopathies. This observation might suggest the occurrence of a subclinical

mild motor axonopathy.^{13,22} Rimmed vacuoles, as observed in $\approx 35\%$ to 0% of patients exhibiting a VCP-related myopathy phenotype, have an appearance similar to that of other rimmed vacuolar myopathies such as sIBM.² The 15- to 18-nm tubulofilamentous inclusions, which were observed in muscle of patient A, have previously been observed in muscle of patients with VCP and are typically also observed in sIBM.^{13,23} The appearance of inflammatory infiltrates and MHC-I upregulation, as observed for patient A, might further complicate the histopathologic differential diagnosis with sIBM.²³ On muscle biopsies of patients C through E, some endomysial inflammatory infiltrates were also observed, with focal invasion of nonnecrotic fibers on muscle biopsies of patients D and E, but a systematic immunohistochemical study of inflammatory features could not be performed within the scope of this study. According to the literature, the appearance of inflammatory changes on muscle biopsies of patients manifesting a VCP-related myopathy seems to be rare or at least not conspicuous, although it has previously been mentioned briefly that some biopsies may show MHC-I upregulation or small inflammatory infiltrates.² Focal invasion of nonnecrotic muscle fibers is typically observed in sIBM and appears to be a very rare phenomenon in inherited muscle disorders.²⁴

Homozygous mutations in hereditary autosomal-dominant disorders are uncommon events. Generally, phenotypes are expected to be more pronounced, but systematic literature is evidently scarce.²⁵ In case of a direct loss-of-function mechanism of the mutation leading to haploinsufficiency in the heterozygous state, a much more severe phenotype is anticipated. Dominant-negative mutations, however, are not expected to cause a much more severe phenotype, and for mutations exhibiting a gain of function, consequences seem to be variable.²⁵ In the present case, the index patient exhibited a typical pattern of muscle weakness. Yet, the onset age of the myopathy phenotype is rather early for this age-related disorder compared to patients harboring the same p.Arg159His mutation and indeed the complete group of patients with MSP1; the mean age at onset is ≈ 40 to 45 years, with few patients being in their 20s.^{2,3,8–12,26} Notably, CK levels for the index patient are markedly elevated (1138 U/L), contrasting with CK levels generally reported to be normal or mildly elevated in VCP-related myopathies.^{3,4} Besides these anomalies, the 2 key features of VCP-related disease are preserved, i.e., the slowly progressive, age-related nature of the disorder and the tissue-specific phenotype.¹ An example of another autosomal-dominant age-related disorder for which homozygosity of a known variant appeared to be viable and moderately accelerate the age at onset is familial Alzheimer disease linked to the E280A mutation in *PSEN1*.²⁷ Other similar examples have been described in other protein aggregate myopathies, i.e., myotilinopathies and desminopathies.^{28,29}

Because of the singularity of the observation of a human patient with a homozygous VCP mutation, we decided to dissect biological disease signatures by means of quantitative proteomic analyses. First of all, hierarchic clustering analyses did not yield arguments for globally different patterns of protein dysregulation

at the level of the proteome between patient A and 4 other patients with a VCP-related myopathy or between patients harboring the p.Arg159His mutation or the p.Gly125Asp mutation. Functional annotation of proteins significantly dysregulated between heterozygous patients and control individuals yielded a general appreciation of VCP-related disease signatures in muscle. Whereas the downstream pathway analysis pointed mainly toward metabolic failure of skeletal muscle, the upstream regulator analysis reflected a broader landscape of potential pathomechanisms, including failure of muscle regeneration, oxidative stress, endoplasmic reticulum stress, and the unfolded protein response. Furthermore, the appearance of KDM5A as a predicted upstream regulator with the highest positive z score also hinted at involvement of DDR signaling.¹⁹ Changes in cellular energy metabolism most likely represent a nonspecific downstream consequence of disease mechanisms in degenerative muscle disorders, as, for example, also described in a proteomic study of muscle tissue of patients manifesting a *GNE*-related myopathy.³⁰ The focused outlier analysis conducted in the present study identified ZFAND1 as the top-scoring differentially regulated protein when the homozygous patient was compared with the heterozygous patients. This protein was recently identified as an evolutionarily conserved regulator of stress granule turnover that recruits VCP and the 26S proteasome to organize degradation of stress granules.³¹ That ZFAND1 appears to be upregulated in muscle tissue of the homozygous patient compared to the heterozygous patients most likely indicates a compensatory mechanism, e.g., because of a more pronounced loss of interaction with VCP or a marked aggregation of stress granules. The relevance of stress granules for pathomechanisms of VCP-related disease had been suggested by the finding that C2C12 myoblast cell lines transfected with mutant VCP showed delayed stress granule resolution on oxidative stress.³² Clinico-pathologically, there are important similarities between VCP-related disease and the multisystem proteinopathies related to mutations in stress granule components such as *HNRNPA1* and *HNRNPA2B1*, further implicating a strong interconnection of proteostasis and stress granule homeostasis in disease.^{31,33}

Structural appraisal of the p.Arg159His mutations using VCP 3D models³⁴ supports the hypothesis that this mutation affects the interactor binding behavior of VCP only subtly. VCP is assembled as a homohexamer, with each monomer comprising an N-terminal domain and 2 ATPase domains (D1 and D2). The D1 and D2 domains are arranged in coaxially stacked rings, and the N-terminal domains are located at the periphery of the ring formed by the D1 domains.¹ Arg159 locates to the β -barrel moiety of the N-terminal domain of VCP, and its side chain is situated in the interface of the N-terminal domain and the D1 domain (residues 155–159, 386, 387). Of >40 reported disease mutations, 16 map to this interface.² In general, amino acid residues located at domain interfaces of complex multidomain proteins are poised to engage in interdomain communications either through direct van der Waals or polar interactions or, more subtly, through allosteric mechanisms. Indeed, recent NMR-based studies investigating the conformational equilibrium of the N-terminal domain of VCP between the “up” (VCP:

ATP) and “down” (VCP:ADP) states found that residues in this interface can cause subtle changes to the “up” or “down” equilibrium, which probably affects the binding behavior of VCP to its partner proteins.^{35,36} Visual inspection of the VCP hexamer from Protein Data Bank entry 1s3second³⁴ indicates that the side chain of Arg159 possibly engages in 2 interactions of importance, one with a residue in the same structural moiety (Glu124, β -barrel moiety of the N-terminal domain) and one with a residue in the D1 domain (Ala232, RecA-like moiety). Replacing the side chain of 159 with an imidazolyl (histidine side chain) group would disrupt both interactions.

The clinical findings in this homozygous patient, together with the results of the proteomic analysis and a structural appraisal of the p.Arg159His mutation, suggest subtle changes of VCP dynamics and, as a result, altered binding behavior of VCP with respect to specific interactors as a likely (dominant-negative) molecular mechanism for the observed disease pathology. In particular, the present constellation allows the comparison of the proteomic consequences of the unique in vivo situation of having VCP hexamers constituting only mutant VCP monomers rather than a situation of having variable combinations of wild-type or mutant proteins in different VCP hexamers. Thus, the availability of homozygous and heterozygous patients presents a highly valuable resource because functional analysis of mutant VCP protein in vitro is always biased toward full mutant hexamers.⁷ However, with our current data, we cannot experimentally disprove the gain-of-function hypothesis that has recently been put forward⁵ based on the observation that the regulation of ATPase activity may be altered in VCP mutants.⁷ The ultimate set of upstream key regulators and key pathways that are specifically affected by the VCP p.Arg159His (or indeed any pathogenic) mutation remains to be unraveled.

Preservation of the age-related nature of the disorder in case of homozygosity of the VCP p.Arg159His mutation contrasts with findings in the VCP p.Arg155His homozygous missense mouse model, which exhibits growth retardation and early lethality (survival <21 days).³⁷ Other animal models have been used for preclinical studies of compounds and to study the pathogenesis of VCP-related disease, of which the heterozygous VCP p.Arg155His+/- knock-in mouse model seems to mimic the MSP1 phenotype.³⁸ However, because different missense mutations are being compared, these mouse models should be used with caution in the study of the molecular mechanisms of VCP mutations especially considering the striking early-onset phenotype in the homozygous mice. Directly studying pathomechanisms in diseased tissue of patients is therefore highly relevant. This present study reports a proteomic dataset on muscle tissue of patients with VCP. Although this study focused on a relatively small yet relevant set of samples, it serves as a proof of concept for further investigations of molecular mechanisms of VCP pathologies.

Clearly, homozygosity of the p.Arg159His mutation in VCP appears to be viable, and key features of VCP-related disease are preserved. Notably, the observed phenotype appears to be

slightly more severe than in patients harboring a heterozygous mutation in VCP. The findings in this study hint at the complex molecular mechanisms of VCP-related disease and illustrate the phenotypic variability and diagnostic pitfalls in MSP1.

Acknowledgment

The authors thank the patients and families for their cooperation and contributions.

Study funding

The study received financial support from Sanofi Genzyme, Ultragenyx, LGMD2I Research Fund, Samantha J Brazzo Foundation, LGMD2D Foundation, Kurt + Peter Foundation, Muscular Dystrophy UK, Coalition to Cure Calpain 3, and the “Association Belge contre les Maladies Neuromusculaires.” S.M. is supported by the FWO-OP/Odysseus program (42/FA010100/32/6,484). J.B. is supported by a Senior Clinical Researcher mandate of the Research Fund–Flanders (FWO).

Disclosure

W. De Ridder, A. Azmi, C. Clemen, L. Eichinger, A. Hofmann, R. Schröder, K. Johnson, A. Töpf, V. Straub, P. De Jonghe, and S. Maudsley report no disclosures relevant to the manuscript. J. De Bleecker has served on the advisory boards of Sanofi Genzyme, Pfizer, and CSL Behring and has received travel funding or speaker honoraria of these companies. J. Baets reports no disclosures relevant to the manuscript. Go to Neurology.org/N for full disclosures.

Publication history

Received by *Neurology* June 3, 2019. Accepted in final form August 28, 2019.

Appendix Authors

Name	Location	Role	Contribution
Willem De Ridder, MD	University of Antwerp, Belgium	Author	Acquisition and interpretation of patient, imaging, histopathology, and proteomic data, analysis of genetic data, manuscript writing
Abdelkrim Azmi, PhD	University of Antwerp, Belgium	Author	Acquisition and interpretation of proteomic data, critical revision of the manuscript for important intellectual content
Christoph S. Clemen, MD	University Hospital Cologne, Germany	Author	Critical revision of the manuscript for important intellectual content
Ludwig Eichinger, PhD	University Hospital Cologne, Germany	Author	Critical revision of the manuscript for important intellectual content

Continued

Appendix (continued)

Name	Location	Role	Contribution
Andreas Hofmann, PhD	Griffith University, Nathan, Brisbane, Queensland, Australia	Author	Structural appraisal and analyses, critical revision of the manuscript for important intellectual content
Rolf Schröder, MD	University Hospital Erlangen, Germany	Author	Critical revision of the manuscript for important intellectual content
Katherine Johnson, PhD	Newcastle University, Newcastle Upon Tyne, UK	Author	Analysis of genetic data
Ana Töpf, PhD	Newcastle University, Newcastle Upon Tyne, UK	Author	Analysis of genetic data, critical revision of the manuscript for important intellectual content
Volker Straub, MD, PhD	Newcastle University, Newcastle Upon Tyne, UK	Author	Critical revision of the manuscript for important intellectual content
Peter De Jonghe, MD, PhD	University of Antwerp, Belgium	Author	Acquisition of patient data, critical revision of the manuscript for important intellectual content
Stuart Maudsley, PhD	University of Antwerp, Belgium	Author	Acquisition and interpretation of proteomic data
Jan L. De Bleecker, MD, PhD	Ghent University Hospital, Belgium	Author	Acquisition and interpretation of patient and histopathology data, critical revision of the manuscript for important intellectual content
Jonathan Baets, MD, PhD	University of Antwerp, Belgium	Author	Acquisition and interpretation of patient, imaging and histopathology data, study supervision, study concept and design, critical revision of the manuscript for important intellectual content

References

- Meyer H, Wehl CC. The VCP/p97 system at a glance: connecting cellular function to disease pathogenesis. *J Cell Sci* 2014;127:3877–3883.
- Evangelista T, Wehl CC, Kimonis V, Lochmuller H. 21st ENMC international workshop VCP-related multi-system proteinopathy (IBMPFD) 13-15 November 2015, Heemskerk, the Netherlands. *Neuromuscul Disord* 2016;26:535–547.
- Mehta SG, Khare M, Ramani R, et al. Genotype-phenotype studies of VCP-associated inclusion body myopathy with Paget disease of bone and/or frontotemporal dementia. *Clin Genet* 2013;83:422–431.
- Figueroa-Bonaparte S, Hudson J, Barresi R, et al. Mutational spectrum and phenotypic variability of VCP-related neurological disease in the UK. *J Neurol Neurosurg Psychiatry* 2016;87:680–681.
- van den Boom J, Meyer H. VCP/p97-mediated unfolding as a principle in protein homeostasis and signaling. *Mol Cell* 2018;69:182–194.
- Xia D, Tang WK, Ye Y. Structure and function of the AAA+ ATPase p97/Cdc48p. *Gene* 2016;583:64–77.
- Ye Y, Tang WK, Zhang T, Xia D. A mighty “protein extractor” of the cell: structure and function of the p97/CDC48 ATPase. *Front Mol Biosci* 2017;4:39.
- Haubenberger D, Bittner RE, Rauch-Shorny S, et al. Inclusion body myopathy and Paget disease is linked to a novel mutation in the VCP gene. *Neurology* 2005;65:1304–1305.
- van der Zee J, Pirici D, Van Langenhove T, et al. Clinical heterogeneity in 3 unrelated families linked to VCP p Arg159His. *Neurology* 2009;73:626–632.
- Koppers M, van Blitterswijk MM, Vlam L, et al. VCP mutations in familial and sporadic amyotrophic lateral sclerosis. *Neurobiol Aging* 2012;33:837.e837–813.
- Papadimas GK, Paraskevas GP, Zambelis T, et al. The multifaceted clinical presentation of VCP-proteinopathy in a Greek family. *Acta Myol* 2017;36:203–206.
- Segers K, Glibert G, Callebaut J, Kevers L, Alcan I, Dachy B. Involvement of peripheral and central nervous systems in a valosin-containing protein mutation. *J Clin Neurol* 2014;10:166–170.
- Stojkovic T, Hammouda el H, Richard P, et al. Clinical outcome in 19 French and Spanish patients with valosin-containing protein myopathy associated with Paget's disease of bone and frontotemporal dementia. *Neuromuscul Disord* 2009;19:316–323.
- Mercuri E, Pichiecchio A, Allsop J, Messina S, Pane M, Muntoni F. Muscle MRI in inherited neuromuscular disorders: past, present, and future. *J Magn Reson Imaging* 2007;25:433–440.
- Johnson K, Topf A, Bertoli M, et al. Identification of GAA variants through whole exome sequencing targeted to a cohort of 606 patients with unexplained limb-girdle muscle weakness. *Orphanet J Rare Dis* 2017;12:173.
- Tyanova S, Temu T, Sinitcyn P, et al. The Perseus computational platform for comprehensive analysis of (prote)omics data. *Nat Methods* 2016;13:731–740.
- Kramer A, Green J, Pollard J Jr, Tugendreich S. Causal analysis approaches in ingenuity pathway analysis. *Bioinformatics* 2014;30:523–530.
- Cox J, Mann M. MaxQuant enables high peptide identification rates, individualized p.p.b.-range mass accuracies and proteome-wide protein quantification. *Nat Biotechnol* 2008;26:1367–1372.
- Gong F, Clouaire T, Aguirrebengoa M, Legube G, Miller KM. Histone demethylase KDMA regulates the ZMYND8-NuRD chromatin remodeler to promote DNA repair. *J Cell Biol* 2017;216:1959–1974.
- Straub V, Carlier PG, Mercuri E. TREAT-NMD workshop: pattern recognition in genetic muscle diseases using muscle MRI: 25-26 February 2011, Rome, Italy. *Neuromuscul Disord* 2012;22(suppl 2):S42–S53.
- Tasca G, Monforte M, De Fino C, Kley RA, Ricci E, Mirabella M. Magnetic resonance imaging pattern recognition in sporadic inclusion-body myositis. *Muscle Nerve* 2015;52:956–962.
- Kazamel M, Sorenson EJ, McEvoy KM, et al. Clinical spectrum of valosin containing protein (VCP)-opathy. *Muscle Nerve* 2016;54:94–99.
- Rose MR. ENMC international workshop: inclusion body myositis, 2-4 December 2011, Naarden, the Netherlands. *Neuromuscul Disord* 2013;23:1044–1055.
- Ikenaga C, Kubota A, Kadoya M, et al. Clinicopathologic features of myositis patients with CD8-MHC-1 complex pathology. *Neurology* 2017;89:1060–1068.
- Zlotogora J. Dominance and homozygosity. *Am J Med Genet* 1997;68:412–416.
- Al-Obeidi E, Al-Tahan S, Surampalli A, et al. Genotype-phenotype study in patients with valosin-containing protein mutations associated with multisystem proteinopathy. *Clin Genet* 2018;93:119–125.
- Kosik KS, Munoz C, Lopez L, et al. Homozygosity of the autosomal dominant Alzheimer disease presenilin 1 E280A mutation. *Neurology* 2015;84:206–208.
- Rudolf G, Suominen T, Penttilä S, et al. Homozygosity of the dominant myotilin c.179C>T (p.Ser60Phe) mutation causes a more severe and proximal muscular dystrophy. *J Neuromuscul Dis* 2016;3:275–281.
- Durmus H, Ayhan O, Cirak S, et al. Neuromuscular endplate pathology in recessive desminopathies: lessons from man and mice. *Neurology* 2016;87:799–805.
- Sela I, Milman Krentsis I, Shlomai Z, et al. The proteomic profile of hereditary inclusion body myopathy. *PLoS One* 2011;6:e16334.
- Turakhia A, Meyer SR, Marincola G, et al. ZFAND1 recruits p97 and the 26S proteasome to promote the clearance of arsenite-induced stress granules. *Mol Cell* 2018;70:906–919.e907.
- Rodriguez-Ortiz CJ, Flores JC, Valenzuela JA, et al. The myoblast C2C12 transfected with mutant valosin-containing protein exhibits delayed stress granule resolution on oxidative stress. *Am J Pathol* 2016;186:1623–1634.
- Kim HJ, Kim NC, Wang YD, et al. Mutations in prion-like domains in hnRNP2B1 and hnRNP1 cause multisystem proteinopathy and ALS. *Nature* 2013;495:467–473.
- Dreveny I, Kondo H, Uchiyama K, Shaw A, Zhang X, Freemont PS. Structural basis of the interaction between the AAA ATPase p97/VCP and its adaptor protein p47. *EMBO J* 2004;23:1030–1039.
- Schutz AK, Rennella E, Kay LE. Exploiting conformational plasticity in the AAA+ protein VCP/p97 to modify function. *Proc Natl Acad Sci USA* 2017;114:E6822–E6829.
- Schuetz AK, Kay LE. A dynamic molecular basis for malfunction in disease mutants of p97/VCP. *Elife* 2016;5:e20143.
- Nalbandian A, Llewellyn KJ, Kitazawa M, et al. The homozygote VCP(R(1)(S)(S)H/R(1)(S)(S)H) mouse model exhibits accelerated human VCP-associated disease pathology. *PLoS One* 2012;7:e46308.
- Nalbandian A, Donkervoort S, Dec E, et al. The multiple faces of valosin-containing protein-associated diseases: inclusion body myopathy with Paget's disease of bone, frontotemporal dementia, and amyotrophic lateral sclerosis. *J Mol Neurosci* 2011;45:522–531.

Neurology®

Multisystem proteinopathy due to a homozygous p.Arg159His VCP mutation: A tale of the unexpected

Willem De Ridder, Abdelkrim Azmi, Christoph S. Clemen, et al.

Neurology published online December 17, 2019

DOI 10.1212/WNL.00000000000008763

This information is current as of December 17, 2019

Updated Information & Services	including high resolution figures, can be found at: http://n.neurology.org/content/early/2019/12/17/WNL.00000000000008763.full
Subspecialty Collections	This article, along with others on similar topics, appears in the following collection(s): All Genetics http://n.neurology.org/cgi/collection/all_genetics All Medical/Systemic disease http://n.neurology.org/cgi/collection/all_medical_systemic_disease Muscle disease http://n.neurology.org/cgi/collection/muscle_disease Parkinson's disease/Parkinsonism http://n.neurology.org/cgi/collection/parkinsons_disease_parkinsonism
Permissions & Licensing	Information about reproducing this article in parts (figures, tables) or in its entirety can be found online at: http://www.neurology.org/about/about_the_journal#permissions
Reprints	Information about ordering reprints can be found online: http://n.neurology.org/subscribers/advertise

Neurology® is the official journal of the American Academy of Neurology. Published continuously since 1951, it is now a weekly with 48 issues per year. Copyright © 2019 American Academy of Neurology. All rights reserved. Print ISSN: 0028-3878. Online ISSN: 1526-632X.

