



## University of Dundee

### What are the most important teeth in the field of Forensic Odontology?

Manica, Scheila; Murad Shah Syed, Falak; Shoro, Suman; Venkatesh, Apoorva ; Qaq, Rawad

*Published in:*  
Bulletin of the International Association for Paleodontology

*Publication date:*  
2019

*Document Version*  
Publisher's PDF, also known as Version of record

[Link to publication in Discovery Research Portal](#)

*Citation for published version (APA):*  
Manica, S., Murad Shah Syed, F., Shoro, S., Venkatesh, A., & Qaq, R. (2019). What are the most important teeth in the field of Forensic Odontology? *Bulletin of the International Association for Paleodontology*, 13(2), 41-47. <https://hrcak.srce.hr/231477>

#### General rights

Copyright and moral rights for the publications made accessible in Discovery Research Portal are retained by the authors and/or other copyright owners and it is a condition of accessing publications that users recognise and abide by the legal requirements associated with these rights.

- Users may download and print one copy of any publication from Discovery Research Portal for the purpose of private study or research.
- You may not further distribute the material or use it for any profit-making activity or commercial gain.
- You may freely distribute the URL identifying the publication in the public portal.

#### Take down policy

If you believe that this document breaches copyright please contact us providing details, and we will remove access to the work immediately and investigate your claim.

# What are the Most Important Teeth in the Field of Forensic Odontology? \*

- Scheila Mânica, Falak Murad Shah Syed, Suman shoro, Apoorva Venkatesh, Rawad Qaq •

Centre for Forensic and Legal Medicine and Dentistry, University of Dundee, Scotland, UK

## Address for correspondence:

Scheila Mânica

Centre for Forensic and Legal Medicine and Dentistry, 2 Park Place

Dundee, DD1 4HR, University of Dundee, Scotland, UK

Email: [s.manica@dundee.ac.uk](mailto:s.manica@dundee.ac.uk)

**Bull Int Assoc Paleodont. 2019;13(2):41-47.**

## Abstract

The society has been aided by Forensic Odontology for centuries. The aim of this review article is to briefly present the role of the human teeth in the different aspects of forensic odontology and highlight the most important teeth, if any. Recent increase in vanity culture and drastic improvements in the field of aesthetic dentistry and orthodontics resulted in a decrease of dental treatment and an increase of standard well-aligned teeth, causing reduction on dental distinctiveness of individuals. As reflection, a transitional phase of the history of Forensic Odontology will make the forensic dentist less dependent on an intermediate dentist's work in order to carry out a comparative dental analysis. Other factors such as dental anatomy and surrounding areas will be more explored. Forensic dentists of this century are more likely to carry out more demanding comparative dental analysis. In summary, the assessment of all teeth is important combined with further information from the oral cavity.

**Keywords:** forensic odontology; dental profiling; dental identification; bite mark; age estimation

*\* Author is responsible for language correctness and content.*



## Introduction

In the 70s, Forensic Odontology was considered as ...“that branch of dentistry which – in the interests of justice – deals with the proper handling and examination of dental evidence and with the proper evaluation and presentation of dental findings” (1). Needless to argue that teeth are the main evidence to be investigated, but “What are the most important teeth in the field of Forensic Odontology”? Comparative dental analysis is one of the three primary human identifiers by the INTERPOL (2) and it is usually established through a reconciliation process between ante-mortem (AM) and post-mortem (PM) data. However, AM records can be insufficient, inconsistent or nonexistent which makes the comparative analysis impossible; yet, forensic dentists can perform a reconstructive analysis in order to create a profile for the body by estimating age, determining ancestry and sex through dental characteristics (morphology and metrics), habits and nutritional deficiencies.

Teeth have a pivotal role in age estimation because they are highly resistant to mechanical, chemical impacts and time (3) and less affected by diet. Human bite mark can be analysed through dental characteristics, particularly the arrangement of the front teeth (4). DNA is extracted from the hard structures, but the risk of contamination is lower in teeth than in bone due to the reduced porosity of teeth (5). Moreover, enamel has a highly resistant nature to environmental assaults (6) and the location of teeth in the jaws provides additional protection to DNA (7). In this article, the authors aimed to briefly present the role of the human teeth in the mentioned aspects of forensic odontology and highlight the most important teeth, if any.

## Sex

Pelvis and skull are the most important tools in sex determination (8) and teeth would play a minor role (9). Regardless of the extreme variability of the sexual dimorphism in human dentition, dental sex assessment is explored in several studies. The maxillary teeth are more dimorphic than the mandibular ones (8) but the mandibular canines have the highest degree of sexual dimorphism (10). Whereas, the lower incisors are the teeth with the lowest degree of sexual dimorphism (8). The presence of canine distal accessory ridge can also be used for sex discrimination (11). Crown diameters have been assessed such as the mesiodistal and buccolingual cervical and diagonal diameters of incisors, canines, premolars and molars (12)

along with cusp dimensions of the upper molars and root length (13). The conclusion of most studies is that a combination of those measurements give more accurate results in dental sex assessment (14).

In the 20th century, the incisor and canine index were created by Aitchison and Rao et. Al respectively. The incisor index  $[MD12/MD11] \times 100$ , is higher in males than females (15) because the lateral incisor is more likely to be smaller than the central incisor in females (16). On the other hand, canine index used dimensions of the mandibular canines and the results showed an accuracy of 84.3% in the male and 87.5% in the female of that sample (17).

It should also be emphasized that the pulp tissue could be used for sex determination. The Y-chromosome-specific repeat sequences could be tested once the DNA from the pulp tissue is extracted (18). In addition, the major protein amelogenin (AMEL) in the human enamel differs between males and females, having two different AMEL genes and two identical AMEL genes, respectively (19). There is also a difference in the dental tissue proportions between males and females. The Y chromosome is largely responsible for size of teeth by controlling the thickness of dentine and, generally, males have larger teeth than females. (20)

Sex determination can also be carried out based on the dental development and eruption because females might be more advanced than male by 1-4 months (21).

## Ancestry

Based on the genetic heritage, the homo sapiens have been subdivided into three major geographic races named Caucasoids, Negroids and Mongoloids (22). In today's world, determining one's race can become a challenge when evaluating intermixing populations. Racial variations can be seen in the hard palate shapes. For instance, the palate is triangular in Caucasians and parabolic or horseshoe shaped in mongoloids; in negroids the palate shape may be rectangular, or narrow and pointed. Arch size can also be used for profiling; for instance, Negroids have alveolar prognathism, whereas it is usually absent in Caucasians (23). It is important to assess the overall skeleton for determination of race and not only dental characteristics (24).

Some dental traits can be assessed for race determination but environmental factors such as calculus, attrition or wear, decay and filling may destroy those. Moreover, not all of them are

exclusive to a single population. According to some studies, Asians and native Americans show shovel-shaped upper incisors (25). In Mongoloids, the upper third molars are congenitally missing, premolars have enamel pearls and especially the maxillary molars show taurodontism (26). The Cusp of Carabelli, a small additional cusp at the mesiopalatal line angle of maxillary first molars, is commonly found in the Caucasoids (22) as seen in figure 1. Moreover, it is more common to find shorter and less spread roots and enamel extensions in Caucasoids (27). Tooth size can be used as a dental determinant of race but one should be careful about its limitations (18). The races can be large toothed or small toothed. The former involves the Australians, Melanesians and American Indians. Whereas the latter involves the Lapps and the Bushmen (26).

Also, Flower has created a dental index which is the relation of the dental length to the basinal length ( $d \times 100/BN$ ). The results classified the Caucasian or white races (microdont; below 42), the Mongolian or yellow races (mesodont; between 42 and 44) and the black races, including the Australians (megadont; above 44) (28).



**Figure 1** Dental cast showing a Cusp of Carabelli (Centre for Forensic and Legal Medicine and Dentistry private archive). **Figure 1** Dental cast showing a Cusp of Carabelli (Centre for Forensic and Legal Medicine and Dentistry private archive).

### Age estimation

Assessment of dental age can be performed either by non-invasive methods including the assessment of tooth eruption and dental development or by invasive methods such as the assessment of the root dentine transparency and the incremental line analysis (25) as seen in figure 2. However, the application of these methods varies according to the categories such as fetus (prenatal and neonatal), children, adolescents and adults (29).

The methods of age assessment can further be divided into (1) techniques which rely on a diagrammatic representation of stages of development and eruption of teeth or (2) techniques that require incremental staging of developing teeth (29, 30). These methods do not rely on a single tooth but on a set of specific teeth. For instance, the diagrammatic representations evaluate either the right or the left side of the jaw, whereas methodologies such as Moorrees and Demirjian score a set of permanent teeth (10 and 7 teeth respectively) according to the developmental stage of each tooth (29, 31) as seen in figure 3. However, the overall assessment of tooth development is effective till ages 14-16 years (average of 13) (31, 32). After that age range, only third molars can be assessed till the age of 21 to 23 years (32, 33). After the completion of third molar development, only regressive changes can be assessed, for instance: secondary dentine formation, periodontal recession, attrition, apical translucency, cementum apposition and external root resorption (34). Techniques created by Gustafson, Lamendin, Maples and Johanson are based on these changes (29, 33, 34) but are invasive. Radiographic non-invasive methods such as Kvaal and Cameriere's are more popular currently (33). Kvaal's tested linear measurements of pulp, tooth and root of different single-rooted teeth producing acceptable results. Cameriere's explored the measurements of the pulp and tooth area and most studies have been conducted on canines (33). A recent study investigated the relationship between canine pulp volumes and chronological age by assessing Cone Beam Computed Tomography (CBCT) images (35). Canines have a large pulp/tooth area ratio and they survive for longer duration than other teeth. Also, they have lesser chances of wear and have a large pulp chamber. Notably, numerous studies have been conducted on the upper canines (33).

### Bite mark

The science behind the bite mark analysis is rooted in the association of the polemic individuality of human dentition, the belief that no two humans have identical dentition regarding the shape, size, position and the alignment of teeth (4). Usually only the six anterior teeth in the upper and the lower arch (canine to canine) are commonly seen in a bite mark injury. Occasionally the involvement of premolar is seen and very rarely the molars are present. (36) A maxillary central incisor would cause a



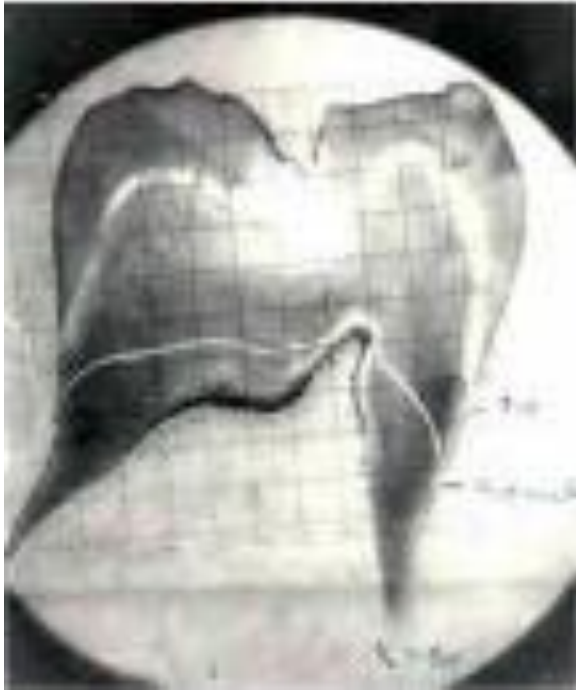

Figure 2 Analysis of tooth layers (Centre for Forensic and Legal Medicine and Dentistry private archive).

rectangular imprint with rounded edges, a maxillary lateral incisor would produce a similar imprint of a smaller size. On the other hand, mandibular central and lateral incisors would produce a smaller rectangular imprint. Maxillary and mandibular canines would produce a triangular or a pinpoint impression. The intercanine distance can also be appraised as an important element of analysis (37) All of which could vary under circumstances of distortion caused by the movement of victim or suspect or both. Classical features of a human bite mark comprise two opposing U-shaped arches separated by open spaces as seen in figure 4. Mention should be made that the admissibility of bite mark evidence is at risk because innocent people were wrongly convicted and imprisoned due to failures in bite marks analysis poorly supported by the science (38).

### DNA

Teeth are source of DNA for the purpose of identification. The pulp, due to its high cellularity, is the richest source followed by dentin and cementum (6). On the one hand, dentine is densely perforated by parallel tubules which consist of odontoblastic cell processes and nerve fibres, both of which have mitochondrial DNA (mtDNA). On the other hand, cementocytes

within the extracellular matrix of cellular cementum, vessels crossing in accessory canals, adherent periodontal tissues and fragments of bone trapped between the roots of molar teeth, can also be another valuable source of DNA (7). Sound teeth with the largest pulp volume will therefore be the best source of DNA (39). Multi-rooted teeth have the largest pulp volumes (more pulp cells) and a larger root surface area, providing more cementum (7). The INTERPOL protocols for Disaster Victim Identification (DVI) Guide 2009 (2) and the DNA Commission of the International Society of Forensic Genetics (ISFG) (40) prefer the molars as a selection of sample for DNA extraction. When molars are absent, premolars should be used. Canines have also been suggested to be optimal for DNA extraction due to their wide and long pulp canals (41). However, the anterior teeth are not preferred as they can compromise superimposition of photos for human identification.

### Teeth that last longer

Specific methodologies require specific teeth, but tooth loss would prevent their applications. Pattern of tooth loss can be caused by periodontal problems, caries (42), presence of abutments and single crowns (43). Prevalence of tooth loss have been explored in different countries and the most common ones are as follows: incisor teeth in Nigerians (44), first molars in Greeks (42), molars in elderly Japanese and Israelis (43, 45) and maxillary teeth in South Africans (46). Findings of different



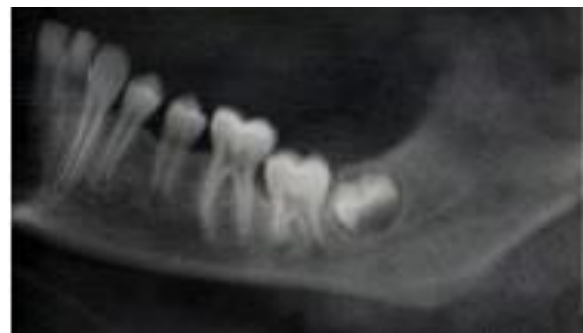

Figure 3 Radiographic image of lower left mandible and respective teeth in development (Centre for Forensic and Legal Medicine and Dentistry private archive).

studies also pointed out to a definite persistence of canines, mainly the lower ones, in the mouth (42, 45). Would lower canines be the long-lasting dental evidence? Even though, tooth loss is declining in some European countries (47), findings from 'The Global Burden of Disease

2015 study' proved that oral diseases are highly prevalent in the globe (48).



Figure 4 Possible human bite mark with insufficient forensic value for comparison (Centre for Forensic and Legal Medicine and Dentistry private archive).

### Identification beyond teeth

Studies claim that a reduction in caries, and consequent dental treatment, along with the increase in orthodontic treatment will make dental identification more challenging. (49) Consequently, the process of comparison of dental treatment patterns would eventually be substituted to the process of dental features comparison, including surrounding areas. A recent study suggested an elaborated oral charting system to document oral jewellery and tooth modifications (50). The analysis of dental anatomy including crown or root and specific features such as shape, size, dilacerations and bifurcations will demand a sharp knowledge in basic/supporting sciences. A recent radiographic study proved that examiners compared the root morphology of the first molars and the shape of the maxillary sinus in radiographs of individuals with unrestored teeth (51). This transitional phase will make the forensic dentist less dependent on an intermediate dentist's work to establish a dental identity.

Moreover, a minimum number of concordant points was required to achieve a positive identification in the past. Those points would be a combination of restorative procedures,

developmental or acquired defects, or abnormalities of teeth; however, a single feature may be so extraordinary or unique that it alone can be sufficient to make a positive identification (52).

Teeth may be dislodged during death and/or recovery or manipulation of skeletal remains. Thus, the remaining sockets and surrounding bone can be assessed (53) by using the dental radiography and computed tomography (CT) (53). Furthermore, the trabecular pattern of the bone, including the mandible, is an excellent radiographic marker since its presence on a radiograph doesn't depend on a previous pathology or traumatic event (54).

The palatal rugae patterns which are unique to every individual and remain unchanged throughout life, can be a resourceful AM record when dental casts are available. Similarly, if lip prints are left at crime scenes, then they can be compared to link the suspect and can also be used for gender differentiation. The patterns and grooves of the labial mucosa are stable and unique to each individual and their study is known as "cheiloscopy" (39).

Anatomic variations of the frontal sinus are unique to each individual, permanent and immutable and can be accurately used for human identification as well as juvenile age estimation (55). It can be helpful sex determination because studies show that its volume and dimensions are significantly higher in males than in females except in children until six years of age (56).

Saliva, which consists of several nucleated epithelial cells and a substantial amount of amylase, can be found in the bitemark and should be carefully collected handled and stored. Further laboratory analysis would provide DNA profile which could be used for comparison (57).

### Conclusion

Recent increase in vanity culture and drastic improvements in the field of aesthetic dentistry and orthodontics has diminished the dental distinctiveness of individuals. There is a decrease of dental treatment and an increase of standard well-aligned teeth. As reflection, a transitional phase of the history of Forensic Odontology will make the forensic dentist less dependent on an intermediate dentist's work in order to establish an identification by dental means. Other factors such as dental anatomy and surrounding areas will be more explored. Forensic dentists of this century are more likely to carry out more demanding comparative dental analysis. In summary, the assessment of all teeth is important

combined with further information from the oral cavity.

### Conflicts of interest

The authors declare no conflict of interest.

### References

- Pretty IA, Sweet D. A look at forensic dentistry – Part 1: The role of teeth in the determination of human identity. *British Dental Journal*. 2001;190:359.
- Disaster victim identification guide [database on the Internet]. 2018. Available from: [https://scholar.google.com/scholar\\_lookup?title=Disaster%20Victim%20Identification%20Guide&author=INTERPOL&publication\\_year=2009](https://scholar.google.com/scholar_lookup?title=Disaster%20Victim%20Identification%20Guide&author=INTERPOL&publication_year=2009).
- Tan PH, Wee KP, Sahelangi P. Remembering the Musi - SilkAir Flight MI 185 crash victim identification. *Ann Acad Med Singapore*. 2007 Oct;36(10):861-6.
- Levine LJ. Bite mark evidence. *Dent Clin North Am*. 1977 Jan;21(1):145-58.
- Adler CJ, Haak W, Donlon D, Cooper A. Survival and recovery of DNA from ancient teeth and bones. *Journal of Archaeological Science*. 2011;38(5):956-64.
- Malaver PC, Yunis JJ. Different dental tissues as source of DNA for human identification in forensic cases. *Croat Med J*. 2003 Jun;44(3):306-9.
- Higgins D, Austin JJ. Teeth as a source of DNA for forensic identification of human remains: a review. *Sci Justice*. 2013 Dec;53(4):433-41.
- Zorba E, Moraitis K, Manolis SK. Sexual dimorphism in permanent teeth of modern Greeks. *Forensic Sci Int*. 2011 Jul 15;210(1-3):74-81.
- Rai B KJ. *Forensic odontology: BR group study*. Germany: LAP Lambert academic publishing GmbH & Co. KG; 2010.
- Bakkannavar SM, Manjunath S, Nayak VC, Pradeep Kumar G. Canine index – A tool for sex determination. *Egyptian Journal of Forensic Sciences*. 2015;5(4):157-61.
- Scott GR. Classification, sex dimorphism, association, and population variation of the canine distal accessory ridge. *Hum Biol*. 1977 Sep;49(3):453-69.
- Hillson S, Fitzgerald C, Flinn H. Alternative dental measurements: proposals and relationships with other measurements. *Am J Phys Anthropol*. 2005 Apr;126(4):413-26.
- Kondo S, Townsend GC, Yamada H. Sexual dimorphism of cusp dimensions in human maxillary molars. *Am J Phys Anthropol*. 2005 Dec;128(4):870-7.
- Acharya AB, Mainali S. Sex discrimination potential of buccolingual and mesiodistal tooth dimensions. *J Forensic Sci*. 2008 Jul;53(4):790-2.
- Aitchison J. Sex differences in teeth, jaws and skulls. *Dent Pract* 1964;14:52-7.
- Schranz D, Bartha M. [Determination of sex by teeth]. *Dtsch Z Gesamte Gerichtl Med*. 1963;54:10-5.
- Rao NG, Rao NN, Pai ML, Kotian MS. Mandibular canine index--a clue for establishing sex identity. *Forensic Sci Int*. 1989 Aug;42(3):249-54.
- Gunn A. *Essential Forensic Biology*. 2nd ed ed: John Wiley & Sons; 2011. 424 p. p.
- Whittaker DK, Llewelyn DR, Jones RW. Sex determination from necrotic pulpal tissue. *Br Dent J*. 1975 Nov 18;139(10):403-5.
- Manica S, Liversidge H, M H. Can human maxillary premolar crown dimensions discriminate between males and females? *Bull Int Assoc Paleodent*. 2018;12(2):41-6.
- Singh K, Kaur Bhullar R, S. K. Forensic dentistry-teeth and their secrets. . *J Forensic Res* 3:141 2012.
- Cottone JA, SM. S. *Outline of forensic dentistry*. Chicago: Year Book Medical Publishers; 1982.
- El-Najjar M, McWilliams K. *Forensic anthropology: The structure, morphology, and variation of human bone and dentition*. . Springfield, Illinois: Charles C Thomas; 1978.
- Sopher I. *Forensic Dentistry*. : Thomas; 1976.
- Adams C, Carabott R, Evans S. *Forensic odontology: an essential guide*: Chichester, West Sussex : John Wiley & Sons Inc.; 2013.
- Stimson PG MC. *Forensic Dentistry*: CRC Press; 2002.
- Blenkin M. *Forensic Odontology and Age Estimation: An introduction to concepts and methods*. Saarbrücken: VDM Verlag; 2009.
- Flower W. On the Size of the Teeth as a Character of Race. *The Journal of the Anthropological Institute of Great Britain and Ireland*. 1885;14:183-7.
- Senn DR WR. *Manual of Forensic Odontology*. 5th ed. ed. Boca Raton, FL: CRC Press; 2013.
- Clark D. *Practical forensic odontology*. Oxford: Wright; 1992.
- Khorate MM, Dinkar AD, Ahmed J. Accuracy of age estimation methods from orthopantomograph in forensic odontology: a comparative study. *Forensic Sci Int*. 2014 Jan;234:184 e1-8.
- Galic I, Lauc T, Brkic H, Vodanovic M, Galic E, Biasevic MG, et al. Cameriere's third molar maturity index in assessing age of majority. *Forensic Sci Int*. 2015 Jul;252:191 e1-5.
- Marroquin TY, Karkhanis S, Kvaal SI, Vasudavan S, Kruger E, Tennant M. Age estimation in adults by dental imaging assessment systematic review. *Forensic Sci Int*. 2017 Jun;275:203-11.



34. Koh KK, Tan JS, Nambiar P, Ibrahim N, Mutalik S, Khan Asif M. Age estimation from structural changes of teeth and buccal alveolar bone level. *J Forensic Leg Med.* 2017 May;48:15-21.
35. Kazmi S, Manica S, Revie G, Shepherd S, Hector M. Age estimation using canine pulp volumes in adults: a CBCT image analysis. *Int J Legal Med.* 2019 Aug 30.
36. Dorion RBJ. *Bitemark Evidence. A Colour Atlas and Text.* 2nd ed: CRC Press; 2011.
37. Reinprecht S, van Staden PJ, Jordaan J, Bernitz H. An analysis of dental intercanine distance for use in court cases involving bite marks. *International Journal of Legal Medicine.* 2017;131(2):459-64.
38. Mânica S. Difficulties and limitations of using bite mark analysis in Forensic Dentistry - a lack of science. *Revista Brasileira de Odontologia Legal.* 2016;3(2):83-91
39. Senn D, Weems R. *Manual of Forensic Odontology.* Fifth Edition ed. Boca Ranton: FL: CRC Press; 2013.
40. Prinz M, Carracedo A, Mayr WR, Morling N, Parsons TJ, Sajantila A, et al. DNA Commission of the International Society for Forensic Genetics (ISFG): recommendations regarding the role of forensic genetics for disaster victim identification (DVI). *Forensic Sci Int Genet.* 2007 Mar;1(1):3-12.
41. Hervella M, Iniguez MG, Izagirre N, Anta A, de-la-Rua C. Nondestructive methods for recovery of biological material from human teeth for DNA extraction. *J Forensic Sci.* 2015 Jan;60(1):136-41.
42. Anagnou-Varelzides A, Komboli M, Tsami A, Mitsis F. Pattern of tooth loss in a selected population in Greece. *Community Dent Oral Epidemiol.* 1986 Dec;14(6):349-52.
43. Hirotohi T, Yoshihara A, Ogawa H, Miyazaki H. Tooth-related risk factors for tooth loss in community-dwelling elderly people. *Community Dent Oral Epidemiol.* 2012 Apr;40(2):154-63.
44. Macgregor ID. The pattern of tooth loss in a selected population of Nigerians. *Arch Oral Biol.* 1972;17(11):1573-82.
45. Langer A, Michman J, Librach G. Tooth survival in a multicultural group of aged in Israel. *Community Dent Oral Epidemiol.* 1975 May;3(3):93-9.
46. van Wyk CW, Farman AG, Staz J. Tooth survival in institutionalized elderly Cape Coloreds from the Cape Peninsula of South Africa. *Community Dent Oral Epidemiol.* 1977 Jul;5(4):185-9.
47. Muller F, Naharro M, Carlsson GE. What are the prevalence and incidence of tooth loss in the adult and elderly population in Europe? *Clin Oral Implants Res.* 2007 Jun;18 Suppl 3:2-14.
48. Kassebaum NJ, Smith AGC, Bernabe E, Fleming TD, Reynolds AE, Vos T, et al. Global, Regional, and National Prevalence, Incidence, and Disability-Adjusted Life Years for Oral Conditions for 195 Countries, 1990-2015: A Systematic Analysis for the Global Burden of Diseases, Injuries, and Risk Factors. *J Dent Res.* 2017 Apr;96(4):380-7.
49. Manica S, Forgie AH. Forensic dentistry now and in the future. *Dental Update.* 2017;44(6):522-30.
50. Farrukh F, Manica S. Fashion for a reason: Oral jewellery to aid forensic odontology. *J Forensic Leg Med.* 2019 Aug;66:38-43.
51. Gorza L, Manica S. Accuracy of dental identification of individuals with unrestored permanent teeth by visual comparison with radiographs of mixed dentition. *Forensic Sci Int.* 2018 Aug;289:337-43.
52. de Villiers CJ, Phillips VM. Person identification by means of a single unique dental feature. *J Forensic Odontostomatol.* 1998 Jun;16(1):17-9.
53. Capeletti LR, Franco A, Reges RV, Silva RF. Technical note: Intra-alveolar morphology assessed in empty dental sockets of teeth missing post-mortem. *Forensic Sci Int.* 2017 Aug;277:161-5.
54. Kahana T, Hiss J, Smith P. Quantitative assessment of trabecular bone pattern identification. *J Forensic Sci.* 1998 Nov;43(6):1144-7.
55. Moore K, Ross A. Frontal Sinus Development and Juvenile Age Estimation. *Anatomical record (Hoboken, NJ : 2007).* 2017 Sep;300(9):1609-17.
56. Xavier TA, Dias Terada ASS, da Silva RHA. Forensic application of the frontal and maxillary sinuses: A literature review. *Journal of Forensic Radiology and Imaging.* 2015 2015/06/01;3(2):105-10.
57. Dorion RBJ. *Bitemark Evidence: A Color Atlas and Text.* 2nd ed. New York: CRC Press 2011.