

ORTHODONTIC AND SURGICAL TREATMENT OF A PATIENT WITH AN IMPACTED UPPER CENTRAL INCISOR WITH DILACERATIONS – SYSTEMATIC REVIEW OF THE LITERATURE WITH PRESENTATION OF A CASE

Magdalena Rudnik¹, Tomasz Kaczmarzyk², Anna Bednarczyk², Bartłomiej W. Loster¹

¹Department of Orthodontics, Dental Institute, Faculty of Medicine, Jagiellonian University Medical College, Cracow, Poland

²Department of Oral Surgery, Dental Institute, Faculty of Medicine, Jagiellonian University Medical College, Cracow, Poland

ABSTRACT

INTRODUCTION: Impacted upper central incisors are a big aesthetic, developmental and social problem for patients. One of the causes of tooth eruption is dilaceration, which is the angulation of the tooth root in relation to its crown. The prognosis regarding the possibility of introducing teeth with dilaceration to the dental arch is uncertain and is characterized by a large number of failures. The aim of the study was to conduct a systematic review of the literature discussing the subject of impacted upper central incisors with confirmed dilaceration and illustrate this problem with the presentation of our own clinical case.

OBJECTIVES: The aim of the study was to conduct a systematic review of the literature discussing the subject of impacted maxillary central incisors with confirmed dilaceration and to illustrate this problem with the presentation of a clinical case.

MATERIAL AND METHODS: A systematic review of the literature was conducted by searching the medical databases of PubMed and Scopus. The search was carried out by entering the following keywords: dilaceration, impacted tooth, impacted maxillary central incisors. Non-systematic reviews of the literature were excluded from the analysis.

RESULTS: The result of searching the databases was a total of 706 articles. Twenty-nine articles corresponding to the objectives of the study were included in the analysis. Among them were original papers, meta-analyses and case reports. The problem of impacted upper central incisors with the diagnosed dilaceration is illustrated by the description of the orthodontic and surgical treatment of the case.

CONCLUSIONS: Patients with diagnosed impacted tooth with dilaceration require detailed diagnostics to plan orthodontic treatment. The implementation of a comprehensive orthodontic and surgical treatment at an early stage of tooth development gives the best prognosis to introduce a tooth with dilaceration to the dental arch.

KEY WORDS: dilaceration, impacted tooth, impacted maxillary central incisors.

J Stoma 2018; 71, 3: 288-301

DOI: <https://doi.org/10.5114/jos.2018.80642>

**JOURNAL OF
STOMATOLOGY**
CZASOPISMO STOMATOLOGICZNE
OFFICIAL JOURNAL OF THE POLISH DENTAL SOCIETY | ORGAN PUBLIKACJI TOWARZYSTWA STOMATOLOGICZNEGO



ADDRESS FOR CORRESPONDENCE: Bartłomiej W. Loster,
Department of Orthodontics, Dental Institute, Faculty of Medicine,
Jagiellonian University Medical College, 4 Montelupich St., 31-155 Kraków,
Poland, phone/fax: +48 12 424 54 02, e-mail: bw.loster@uj.edu.pl

INTRODUCTION

Impacted upper central incisors, manifested by their lack in the dental arch or the presence of a deciduous predecessor, constitute a big aesthetic, developmental and psychological problem. For this reason, they are diagnosed early, which allows for rapid intervention. In the study conducted by Tan [1] among children and adolescents, the incidence of impacted incisors was 2.0%, of which 70.6% of cases concerned the upper medial permanent incisors. Reasons for retention of permanent teeth include lack of space in the arch [2], the presence of supernumerary teeth [2-5], odontogenic tumor or cyst [2, 5], impacted deciduous teeth, tissue scar created as a result of early tooth extraction, trauma to the deciduous anterior teeth [6] and tooth development disorders such as dilacerations [1, 2, 4].

Dilaceration is the phenomenon of bending the root of the tooth in relation to its crown, which is usually observed among the third molars of the mandible [7-10]. Studies on the prevalence of dilaceration in individual dental groups showed the occurrence of this disorder within the central upper incisors within the range of 0.2-1.2% [7, 9, 11, 12]. In studies on the prevalence of dental anomalies, apart from taurodontism, impacted teeth, hypodontia and supernumerary teeth, dilaceration was one of the most common dental defects and constituted between 1.4% and 46.71% of all dental anomalies [13-22]. Dilaceration was more frequently observed in maxillary teeth than in mandibular teeth [9, 11, 23]. In two studies, dilaceration occurred to the same extent in maxilla and in the mandible [10, 12]. The root curvature may be antero-lingual or mesial-distal [24]. Silva [11] defines dilaceration as more than 20 degrees crown-root curvature. Hamasha [7], Malčić [9], Udoye [23] and Nabavizadeh [12] in their studies referred to dilaceration when the crown-root angulation exceeded 90% in the mesial or distal direction. The dilaceration in the vestibular or palatal direction was determined on the basis of the “bull’s-eye” symptom – the deviating root portion forms a round radiopaque area with a dark central area permeable to X-rays, which is the root canal [24]. Dilaceration usually occurs unilaterally. Clinically, the dilaceration of a tooth may result in the retention of a permanent tooth [2, 4], presence of a persistent deciduous tooth in the mouth, or fenestration of the cortical atrium plate [25-27] or cortical palatal plate [6, 24]. It is formed at the stage of forming tooth buds [28]. The position of the permanent teeth buds near to and at a very short distance from the tips of the deciduous teeth causes that the injuries of the deciduous teeth are transferred to the developing permanent teeth. Depending on the stage of forming a permanent tooth bud, the trauma to the deciduous tooth causes various developmental disorders from mineralization disorders to completely abnormal development of the germ – odon-

toma-like malformation. If the injury takes place during the formation of the crown, the formation of the enamel will be disturbed, which results in the incorrect shape of the permanent tooth. If the injury occurs after forming the crown of a permanent tooth, it may lead to inhibition of the process of tooth root formation or its formation at a certain angle to the traumatic dislocated crown and as a result of the formation of the crown-root angulation [26]. The mechanism of post-traumatic dilaceration is the rotation of the tooth’s bud due to the trauma of the deciduous tooth. The crown and root portion of the permanent tooth formed at the time of the injury will be rotated according to the direction of force given by the intruded deciduous tooth. The subsequent development of the root follows the direction from before the injury, causing a deviation from the long axis of the tooth. The root growth potential of a retained tooth with dilaceration is smaller than that of a tooth that is properly exfoliated, which leads to shortening of its length [29]. Dilaceration of the tooth can occur on each of its sections, within the crown, the cemento-enamel junction and the root [6, 24, 30]. Studies conducted by Stewart [5] on dilacerated teeth showed that in only some patients it was formed as a result of trauma to the deciduous teeth. According to Stewart, dilaceration in 22% of cases arises as a result of injury, 71% arise due to the ectopic location of tooth buds and 7% are associated with the presence of supernumerary teeth and cysts [5]. There is no agreement among researchers regarding the correlation of the occurrence of dilaceration with trauma within the incisors. Udoye [23] does not correlate trauma with dilaceration, whereas Tan [1] found a statistically significant relationship between these two variables. One of the arguments excluding only the traumatic etiology of dilaceration is the fact that it usually concerns a single tooth, while the injury of the deciduous teeth should also disturb the development of neighboring permanent tooth buds [6]. These observations have led to the conclusion that dilaceration is not only a derivative of deciduous teeth injuries and the creation of a theory about idiopathic tooth development disorder leading to dilaceration. Other possible causes of dilaceration are lack of space for the developing tooth, presence of tumors, ankylosis of the deciduous teeth, lack of resorption of the roots of the deciduous teeth [24], and advanced inflammation of pulp of the deciduous teeth [6].

OBJECTIVES

The aim of the study was to conduct a systematic review of the literature discussing the subject of impacted maxillary central incisors with confirmed dilaceration and to illustrate this problem with the presentation of a clinical case.

TABLE 1. List of publications included in the review

Authors	Aim of the work	Research group	Short description of the study	Results
Stewart [7]	Etiology of occurrence of dilaceration.	41 patients aged between 7 and 14 years with diagnosed incisor with dilaceration. Teeth had been qualified for extraction.	An interview was conducted with each patient for the occurrence of a trauma to the deciduous teeth. In the clinical trial, possible anomalies that could disturb the development of permanent tooth buds were sought. Removed retained teeth were examined macroscopically and microscopically for structural abnormalities.	The examined patients were assigned to three groups according to the cause of the impacted incisor with dilaceration. Group I: cysts, tumors and additional teeth – 3 cases. Group II: injury – 9 cases. Group III: no apparent cause – 29 cases.
Betts <i>et al.</i> [4]	Evaluation of etiological factors associated with unerupted maxilla incisors.	47 patients with 53 unerupted maxillary incisors.	The relative frequency of various etiological factors leading to the impaction of the maxilla incisors was established.	The most common reason for the lack of eruptions was the presence of supernumerary teeth (47% of patients). The other aetiological factors were: odontomes (9%), dilaceration (9%), tooth germ malposition (12%), crowding (4%), odontogenic cysts (2%), trauma to the preceding deciduous tooth (2%). The etiology of 15% of cases could not be ascertained.
Tan <i>et al.</i> [2]	Evaluation of prevalence, characteristics and complications associated with the presence of unerupted permanent incisors.	266 patients with 320 unerupted permanent incisors.	After obtaining the list of patients included in the study, clinical information and radiographs were collected to obtain the necessary information. A personalized data entry form was used to record all relevant information about each patient. The binomial test was used to determine the difference between the correlation of the presence or absence of complications associated with the occurrence of retained permanent incisors.	The prevalence of unerupted permanent incisors among children and adolescents was 2.0%. Permanent maxillary central incisors (70.6%) were the most commonly affected teeth. The most common reason for unerupted incisors was dilacerations (36.7%) for maxillary central incisors. A majority of unerupted incisors presented with complications, the most common being ectopic/displacement/rotation of the unerupted incisors (46.6%), loss of space (36.9%) and midline shift (27.5%). Of all the causes of retention of permanent incisors, dilaceration, the ectopic position of the tooth bud and ankylosis of the deciduous tooth had a significant association with the injury.
Silva <i>et al.</i> [13]	Evaluation of the incidence of dilaceration of permanent incisors among patients of oral radiology clinic at João Pessoa, Paraíba (Brazil)	548 patients (238 women and 310 men); 3948 teeth were evaluated.	Patients had radiographs taken to assess the incidence of dilaceration of the incisors. A root coronal curvature of more than 20 degrees was considered dilaceration.	The incidence of dilaceration in the study population was 1.03% (41 cases); more frequent in men (65.8%); most often occurred in the lateral maxillary incisors (78%). Dilaceration was more frequently seen in maxilla (82.9%). Upper central incisor dilaceration occurred in 0.2% of patients.
Hamasha <i>et al.</i> [9]	Evaluation of the frequency of occurrence of dilaceration among patients of the Faculty of Dentistry at Ibrid in Jordan.	4655 teeth from 814 radiographs were assessed.	Radiographs of patients were evaluated. Dilaceration was determined when the crown-root angulation exceeded 90° in the mesial or distal direction. Dilatation in the vestibular or palatal direction was determined on the basis of the "bull's-eye" appearance.	Dilaceration was observed in 3.78% of the examined teeth. Most often, the change involved third molars of the mandible (19.2%). In the front teeth of the maxilla and mandibular incisors, dilaceration was the least frequent, affecting about 1% of the teeth. Dilaceration in the maxillary central incisors was 0.4%.

TABLE 1. Cont.

Authors	Aim of the work	Research group	Short description of the study	Results
Nabavizadeh <i>et al.</i> [14]	Assessment of the incidence of dilaceration in adult patients of the Shiraz dental school in Iran (2005-2010).	Radiological images of 250 patients (6146 teeth) between 12 and 75 years of age were evaluated.	Buccal and lingual dilaceration was determined by its known "bull's eye" appearance in the radiographs or if the deviation was in the mesial or distal directions; the angle of 90 degrees or greater between the deviation and the axis of root was the inclusion criterion.	Root dilation was found in 0.3% of teeth and in 7.2% of patients. Dilaceration occurred to the same extent in the maxilla and in the mandible. Of the 486 central upper incisors examined, only one tooth had dilaceration, which was 0.2%.
Colak <i>et al.</i> [10]	Evaluation of the prevalence of dilaceration among Central Anatolian Turkish population.	6912 patients between 15 and 50 years old.	The pantomographic pictures of all patients were evaluated for the presence of dilaceration. Correlations between the occurrence of dilaceration and gender were assessed.	Dilaceration was found in 1108 cases, which constituted 16.0% of the patients: 466 (15.2%) men and 642 (16.6%) women. Statistical analysis showed a significant difference in the incidence of dilaceration in male and female patients. Dilaceration occurred most often in the lower third molars (3.76%).
Malčić <i>et al.</i> [11]	Evaluation of the frequency of occurrence of dilaceration in individual dental groups among Caucasians.	The study included 953 intraoral X-rays and 488 panoramic images. The patients' age was 18-65 years.	X-rays of patients were evaluated. Dilaceration of the root was determined by measuring the degree of deviation from the long axis (deviation above 90 degrees) and assessing the "bull's eye" appearance. The incidence of root dilaceration for each group of tooth is expressed as a percentage.	The highest prevalence of root dilaceration was found in third mandibular molars (21.1%). In the mandible dilaceration was less frequent than in the maxilla. The incidence of dilaceration for the central incisors of the maxilla was 1.2% or 0.53%, respectively based on periapical and panoramic images.
Miloglu <i>et al.</i> [12]	Assessment of the frequency of occurrence of dilaceration in individual dental groups and the relationship between dilaceration and gender in a Turkish dental patients group.	2251 patients between 15 and 65 years old.	Intraoral dental images were evaluated. All data (age, gender, systemic diseases or syndromes) were obtained from patient files and analyzed for the coexistence of dilaceration. The relationship between dilaceration and the sex of patients and the location of the teeth was described.	Dilaceration was demonstrated in 214 (9.5%) cases. Root dilation was determined in 276 (4.3%) patients. Anomalies were found in 9.8% of men, compared with 9.3% of women; this difference was not statistically significant ($p > 0.05$). Dilacerations were distributed fairly evenly between the maxilla and mandible. The most frequent dilaceration was found in third molars (12.8%). Dilaceration was not detected in the central upper incisors, central and lateral mandibular incisors.
Udoye <i>et al.</i> [25]	Evaluation of the frequency of occurrence of dilaceration, distribution in individual dental groups and relationship to trauma in the Nigerian population.	465 adult patients (706 teeth and 256 X-rays).	Clinical information and radiographs were collected to obtain the necessary information. Teeth dilation was evaluated using Hamash <i>et al.</i> [30] criteria based on X-ray images.	Dilaceration occurred more often in the maxilla, posterior teeth and in women. There was no relationship between the trauma and the occurrence of dilaceration. The incidence of dilaceration in the population was 4.5%.
Goncalves-Filho <i>et al.</i> [17]	To assess the prevalence of dental anomalies in the Pará population in Brazil.	487 patients.	Pantographs were evaluated. Dental anomalies were divided into 4 categories: shape abnormalities (including dilaceration), disturbances in the number of teeth, disturbances in size, disturbances in tooth structure.	Dental anomalies were found in 56.9% of patients. The most common anomaly was taurodontism (27.19%) followed by root dilaceration (14.01%).

TABLE 1. Cont.

Authors	Aim of the work	Research group	Short description of the study	Results
Bilge <i>et al.</i> [19]	Evaluation of the prevalence of dental anomalies.	1200 patients aged 6-40.	Dental anomalies were examined under 5 types and 16 subtypes. Dental anomalies were divided into 5 types: number (including hypodontia, oligodontia and hyperdontia); size (including microdontia and macrodontia); structure (including amelogenesis imperfecta, dentinogenesis imperfecta and dentin dys-plasia); position (including transposition, ectopia, displacement, impaction and inversion); shape (including fusion-gemination, dilaceration and taurodontism).	The prevalence of dental anomalies diagnosed by panoramic radiographs was 39.2%. Anomalies of position (60.8%) and shape (27.8%) were the most common types of abnormalities and anomalies of size (8.2%), structure (0.2%) and number (17.0%) were the least common in both genders. Anomalies of impaction (45.5%), dilacerations (16.3%), hypodontia (13.8%) and taurodontism (11.2%) were the most common subtypes of dental anomalies. The incidence of dilaceration in the entire study group was determined to be 6.4%.
Ledesma-Montes <i>et al.</i> [16]	Evaluation of the prevalence of dental anomalies among dental clinic patients in the city of Mexico.	3522 patients. The age of patients ranged from 9 to 52 years; the average age was 16.7.	Documentation of all patients included in the study for dental anomalies was assessed. The evaluation was based on the diagnosis, age, gender, location and number of teeth with developmental pathological changes.	179 (5.1%) of patients had 394 developmental dental changes. The most common changes were supernumerary teeth, hypodontia and dilaceration. Dilaceration occurred in 0.5% of the total population studied, and teeth with dilaceration accounted for 7.4% of changes in the development of the examined teeth.
Ezoddini <i>et al.</i> [18]	Evaluation of the prevalence of dental anomalies among patients of the Dental Department of the Medical University of Yazd in Iran.	480 patients.	Pantomographic images of each patient were evaluated for dental anomalies.	40.8% of patients had dental anomalies. The most common anomalies were dilaceration (15.0%), impacted teeth (8.3%), taurodontism (7.5%) and supernumerary teeth (3.5%). It was observed that dilaceration, taurodontism and supernumerary teeth were more common in men than in women.
Afiy <i>et al.</i> [20]	Evaluation of the prevalence of dental anomalies among patients treated at the Faculty of Dentistry, King Abdulaziz University, Jeddah, Saudi Arabia in 2002-2011.	878 pantomographic images of patients from 12 to 30 years of age.	X-ray images of patients were analyzed for dental abnormalities that can be assessed using OPG.	At least one anomaly was found in 396 (45.1%) patients. The incidence of dental aplasia was 226 (25.7%), unerupted teeth 186 (21.1%), teeth with dilaceration 10 (1.1%).
Patil <i>et al.</i> [21]	Evaluation of the prevalence of dental anomalies among patients of the Department of Oral and Radiological Medicine of Jodhpur Dental College General Hospital in the years 2008-2012.	4133 panoramic X-ray images.	OPG photos were evaluated for the appearance of dental abnormalities.	1519 (36.7%) patients had at least one dental anomaly. The incidence of dilaceration in the entire study group was 0.5%.

TABLE 1. Cont.

Authors	Aim of the work	Research group	Short description of the study	Results
Saberi <i>et al.</i> [23]	Evaluation of the incidence of dental anomalies among patients referred to the Zahedan medical center in the south-east of Iran.	1172 panoramic X-ray pictures (581 men and 586 women) of patients over the age of 16.	Radiographs of patients for occurrence of a dental anomalies were evaluated.	The incidence of dental anomalies was 213 (18.17%). Dilaceration was found in 62 cases from the whole group (5.29%).
Shokri <i>et al.</i> [24]	Evaluation of the prevalence of dental anomalies among patients in the city of Hamadan in Iran.	1649 patients between 7 and 35 years old.	The incidence of dental anomalies was assessed by two observers separately by means of panoramic radiography.	The incidence of dental anomalies was 29%. The most common subtypes of dental anomalies were: impacted teeth (44.76%), dilaceration (21.11%), hypodontia (15.88%), taurodontism (9.29%) and hyperdontia (6.76%).
Guttal <i>et al.</i> [15]	Evaluation of the prevalence of dental anomalies in the Indian population.	20182 patients.	Radiological documentation was analyzed to determine the occurrence of dental anomalies. Patients with syndromes were not included in the study.	Dental abnormalities were detected in 350 patients. In the study, root dilaceration comprised 22.5% of anomalies.
Goutham <i>et al.</i> [22]	Frequency assessment of dental anomalies in the Odisha population.	1080 panoramic X-ray images (540 men and 540 women between the ages of 18 and 62).	X-rays were evaluated for the appearance of dental anomalies related to shape, size, tooth position and number of roots (supernumerary roots).	The incidence of dental anomalies was 35.27%. The most widespread was dilaceration, which was observed in 46.71% of cases of anomalies.
Sun <i>et al.</i> [33]	Three-dimensional analysis of morphology and development of retained incisors of the maxilla in mixed dentition.	41 patients with an impacted upper central incisor. Patients were divided into two groups depending on the dental age.	CBCT was performed in all patients to assess the impacted tooth. The inverse angle, the dilaceration angle, and the length of both impacted and homonym teeth were evaluated.	The length of the impacted teeth was smaller than the length of the homonym teeth. The length of dilacerated teeth was smaller in the younger age group than in the older group. The development of the root in the impacted teeth is preserved but its potential is smaller than in properly erupted teeth.
Farronato <i>et al.</i> [36]	5-year evaluation of survival rate and periodontal parameters of extruded central incisors with dilaceration.	10 patients (4 men and 6 women) aged 25-35 years who underwent orthodontic extrusion of impacted central upper incisor with dilaceration.	Patients were divided into two groups in relation to the surgical method of tooth exposure. Closed method - 5 patients; open method - 5 patients. Patients were examined immediately after treatment, after 1 year and after 5 years of retention. The compared measurements were: clinical attachment level (CAL), probing depth (PD) and gingival recession (REC).	There were no statistically significant differences in periodontal status depending on the surgical method of tooth exposure. The CAL, PD and REC measurements were comparable to the homonym teeth with the correct eruption and were stable after 1 and 5 years of observation.
Pinho <i>et al.</i> [5]	Treatment of an impacted upper incisor with a dilaceration. A case report.	1 patient – an 8-year-old girl. Impacted tooth 11, no space for a tooth, history of trauma to the preceding deciduous teeth.	Treatment included reconstruction of the space in the arch, surgical exposure of tooth by the open method, orthodontic extrusion with a fixed appliance. The active treatment time was 30 months.	Due to the open surgical gingival procedure, periodontal reconstruction of soft tissues of the periodontal extruded tooth was necessary.

TABLE 1. Cont.

Authors	Aim of the work	Research group	Short description of the study	Results
Uematsu <i>et al.</i> [29]	Treatment of an impacted upper incisor with a dilaceration. A case report.	1 patient – an 11-year-old girl. Impacted tooth 11, no space for a tooth, no history of trauma to the preceding deciduous teeth.	Treatment included reconstruction of the space in the arch, surgical exposure of tooth by the open method, orthodontic extrusion with a fixed appliance. The active treatment lasted 26 months. In the vestibule side of the alveolar process there was a perceptible top of the root of the extruded tooth. X-ray image revealed perforation of the cortical plate of the alveolar ridge caused by the root apex of the impacted tooth. The patient complained of spontaneous pain in the area. The tooth was referred for endodontic treatment and apicoectomy was performed.	During orthodontic extrusion perforation of the labial surface of the alveolar process may occur. This is due to the apex of the dilacerated root. At the same time, tooth pulp necrosis may occur. In such cases, it is advisable to carry out endodontic treatment and apicoectomy of the extruded tooth.
Wei <i>et al.</i> [27]	Periodontal surgery in the case of impacted maxillary incisors with dilaceration. Description of 2 cases.	2 patients with retained upper central incisor with dilaceration. Patient I – 8-year-old patient with a impacted tooth 21 without history of trauma. Patient II – an 8-year-old girl with impacted tooth 21 with a history of trauma.	Treatment included reconstruction of the space in the arch, surgical exposure of tooth by the closed method, orthodontic extrusion with a fixed appliance. Patient I – the total duration of treatment was 19 months. Due to the lack of keratinized gingiva periodontological surgery was performed during the process of tooth extrusion. Periodontal surgery led to the creation of 3 mm of keratinized gingiva and good periodontal aesthetics. The extruded tooth lost its vitality and endodontic treatment and apicoectomy were necessary. Patient II – duration of orthodontic extrusion was 12 months, total duration of treatment 3 years. Periodontal surgery was performed during the tooth extrusion to increase the width of the keratinized gingiva.	Periodontal surgery on the periodontium of the extruded tooth may contribute to increasing the width of keratinized gingiva and good gum aesthetics.
Tsai [37]	Surgical reposition of an impacted upper central incisor with dilaceration, in mixed dentition.	1 patient – 9-year-old girl with impacted tooth 11 with dilaceration.	Treatment included restoration of the space in the arch for an impacted tooth with a fixed appliance. Then, the surgical reposition of the impacted tooth was performed. A stabilizing splint was established for a period of 10 days. Periodic follow-up images showed progressive, distal development of the tooth root.	The advantages of surgical reposition of an impacted tooth include immediate improvement of tooth aesthetics, shortened period of orthodontic treatment, possibility to adapt the developing tooth root to a new location.
Chang <i>et al.</i> [28]	Treatment of retained teeth with severe dilaceration.	2 patients: 7-year-old girl with impacted tooth 11 with dilaceration, 8-year-old girl with impacted tooth 11 with dilaceration.	Both patients underwent orthodontic and surgical treatment to extrude the retained incisor. In the first patient, there was perforation of the alveolar bone through the root apex of the extruded tooth; no root resorption was observed. In the second case, the root of the retained tooth was resorbed.	During orthodontic extrusion of retained incisors with dilaceration, the cortical lamina of the alveolar ridge may be perforated by the bent root.
Pavlidis <i>et al.</i> [35]	Treatment of detached incisors with dilaceration with a two-stage surgical procedure for tooth exposure.	2 patients with horizontal retained tooth with dilaceration.	Due to the severe disorder of the position of the impacted tooth, in both cases it was decided to perform a two-stage surgical procedure to uncover the extruded tooth. In the first stage, the lingual surface of the impacted tooth was surgically exposed. After tooth splitting as a result of orthodontic extrusion, a second surgical procedure was performed to bond the bracket to the vestibule side of the crown to improve the path of tooth extrusion.	In the horizontally placed impacted upper central incisors, in some cases, it is necessary to perform two surgical procedures to uncover the tooth with changing of the position of the orthodontic bracket to improve the path of tooth extrusion.
Xue <i>et al.</i> [31]	Treatment of an impacted tooth with a dilaceration.	1 patient – an 8-year-old boy with a diagnosed impacted upper central incisor with dilaceration. In the interview, there was a trauma to the preceding deciduous teeth at the age of 4 years.	Treatment included reconstruction of the space in the arch, surgical exposure of tooth by the closed method, orthodontic extrusion with a fixed appliance. Second surgical exposure of the impacted tooth with changing the position of the orthodontic bracket from the lingual surface to the vestibular surface was performed. The tooth was treated endodontically; apicoectomy was performed. The total duration of orthodontic treatment was 24 months.	The orthodontic and surgical treatment of the impacted tooth required two surgical procedures to expose the tooth in order to debond the orthodontic bracket after the tooth was raised. The tooth required endodontic treatment and apicoectomy.



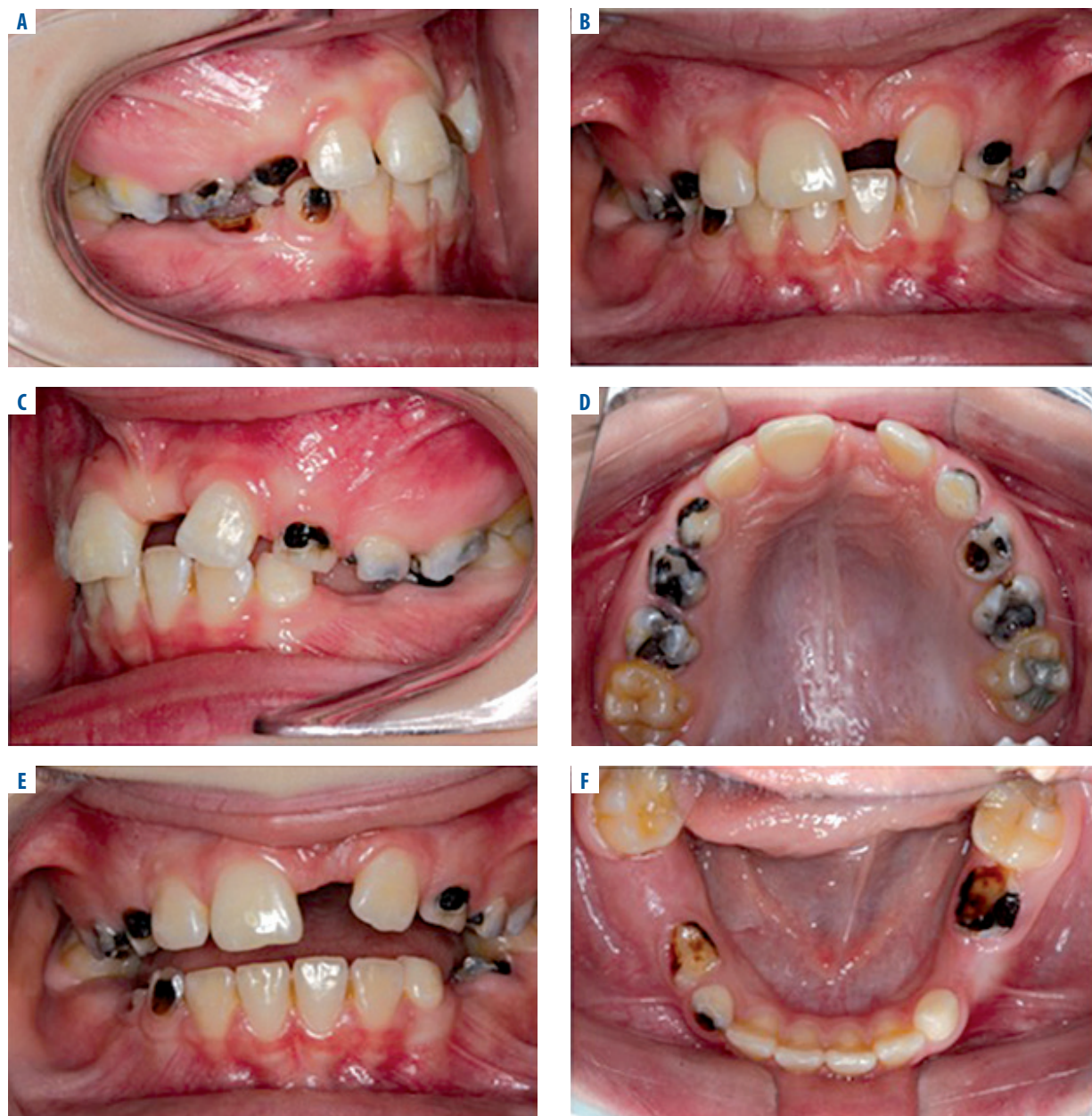

FIGURE 1. Intraoral photographs prior to treatment

MATERIAL AND METHODS

The literature review was carried out using the medical databases PubMed and Scopus. The search was carried out by entering the following keywords: dilaceration, impacted tooth, impacted maxillary central incisors. Non-systematic reviews of the literature were excluded from the analysis. Works describing the problem of impacted teeth with dilaceration in terms of etiology, frequency of occurrence, diagnostics and methods of treatment were included in order to systematize modern knowledge about the subject of impacted upper central incisors with dilaceration.

RESULTS

A total of 706 results published until 2018 were obtained, mainly in English. Twenty-nine articles corresponding to the objectives of the study were included in the review. Among them were original papers, meta-analyses and case reports. Table 1 lists found publications.

The factors influencing the prognosis of orthodontic extrusion of the impacted tooth with dilaceration include patient's age, the position of the impacted tooth in the bone, the degree of development of the root, degree of crown-root curvature, the amount of available space in the arch and the length of the tooth [31]. A better prognosis is shown by teeth with a more obtuse angle of crown-root

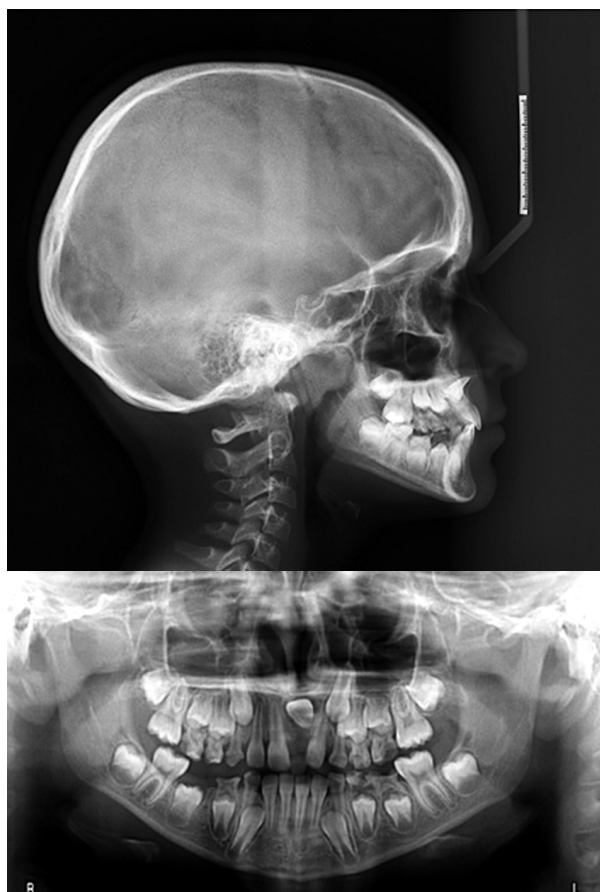

FIGURE 2. Radiological documentation prior to treatment

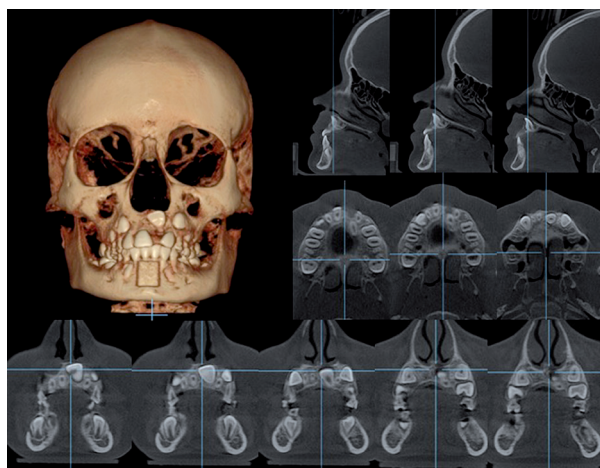

FIGURE 3. CBCT image prior to treatment

angulation, a low position in relation to the alveolar process and with uncompleted root development [24, 26, 27].

The treatment of an impacted tooth with dilaceration involves the surgical unveiling of a tooth with an orthodontic extrusion to the arch. The alternative procedure is the surgical removal of the tooth followed by prosthetic or implant-prosthetic restoration, orthodontic closure of the removed tooth space or replantation

of the tooth [3, 4, 30, 32]. The majority of patients reporting for an impacted incisor are children; therefore all prosthetic solutions can only be temporary until growth is completed. The extraction of an impacted tooth in such patients will result in the loss of the bone, which affects the possibility of future prosthetic or implant-prosthetic restoration [4, 32]. The method of choice is orthodontic extrusion of the tooth to the arch. The resulting benefits include, but are not limited to, the behavior of the tooth structure, the stimulation of alveolar bone formation, and the satisfactory aesthetics of the extruded tooth. Possible failure of such a procedure may be caused by ankylosis, rupture of ligaments, external resorption of the root, or puncture of the root through the alveolar ridge after tooth splitting, which may lead to tooth pulp necrosis, necessitating endodontic treatment and apicoectomy [25-28]. The natural tendency of the teeth is their migration and slope towards the gap after the removed or missing tooth, which results in a reduction or total lack of space in the arch for the missing tooth [1]. This situation enforces the implementation of orthodontic procedures aimed at restoring the space for a detained tooth before starting to bring it to the arch. Reconstruction of the space in the arch can be carried out by means of a removable appliance with springs for the distancing of teeth adjacent to the gap or by means of a fixed appliance [3, 25, 27, 28, 30, 32].

The method of surgical exposure of an impacted tooth affects the periodontal condition after the tooth has been extruded into the arch. There are two basic techniques of surgical uncovering of impacted teeth: the open method is called the window method and the closed method is called the tunnel technique. The window method consists of the radical removal of both the bone and soft tissues covering the crown of the unerupted tooth [3]. The disadvantage of an open eruption is the poor aesthetic appearance of the gum after the tooth has been inserted into the arch, manifesting itself in the unsuitable width of the attached gingiva [3, 33]. In the tunnel technique, the surgical procedure involves the surgical unveiling of an impacted tooth with intra-operative bonding of the orthodontic bracket and then covering the tooth with the mucoperiosteal flap. Many authors emphasize that this direction of extruding the tooth to the arch imitates the physiological process of tooth eruption. This technique is recognized as safe for the periodontium, providing the right amount of attached gingiva and proper formation of periodontium and meets the requirements of aesthetics [3, 25, 34, 35]. Soroka-Letkiewicz [35] showed that the surgical closed technique of uncovering impacted teeth allows one to obtain clinically unnoticeable differences, with an average size of 0.3 mm between the length of clinical crowns of imported teeth and unilateral teeth. Shi [34] obtained similar results. He investigated the influence of surgical closed technique on the incisors of the maxilla during orthodontic extrusion. After the procedure, the contour

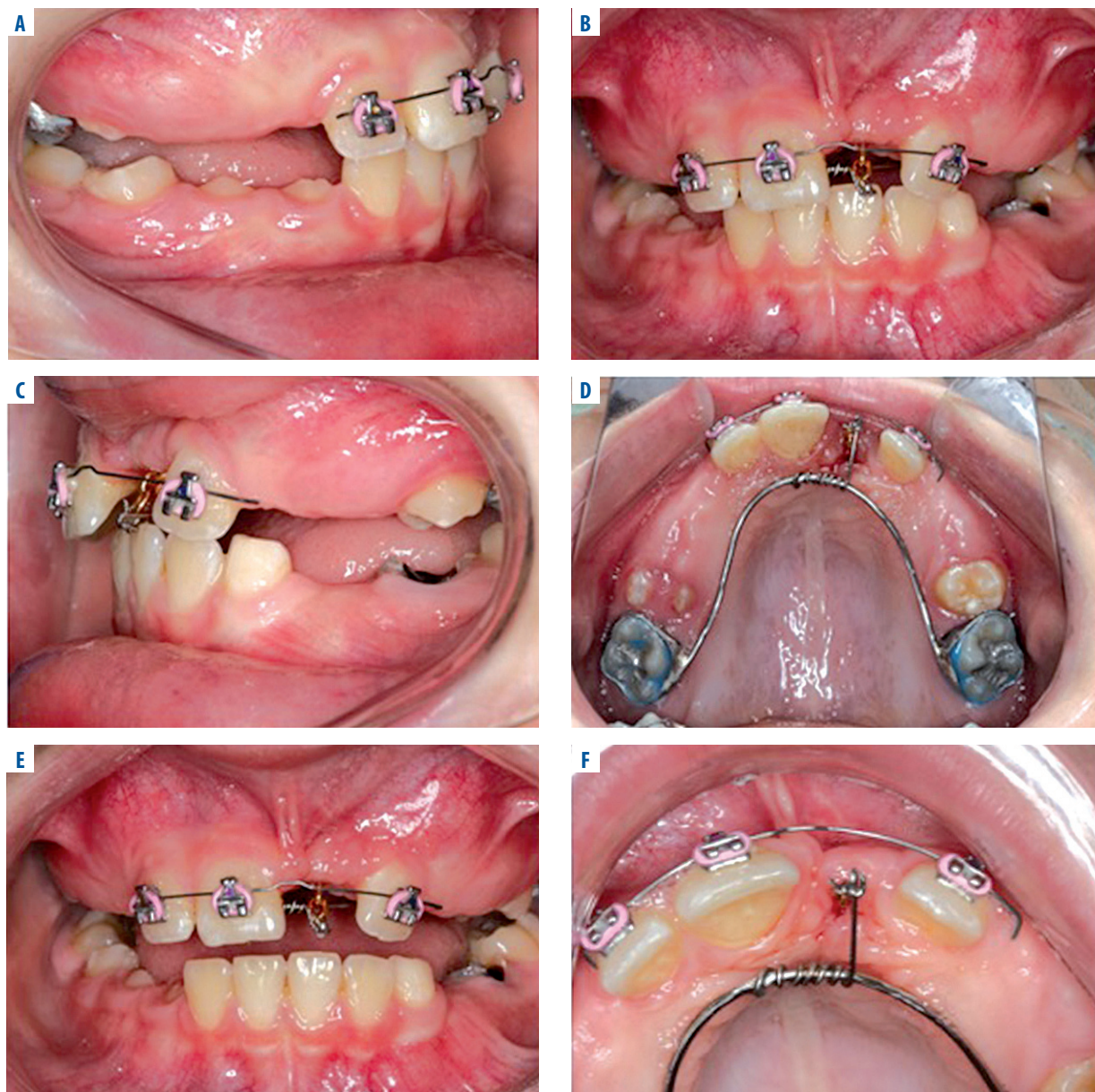

FIGURE 4. Intraoral photographs during treatment, the extrusion lever

of the gingival margin of the extruded incisor was consistent with the unilateral incisor, the position of the gum margin in 68% of extruded incisors was the same as in the case of the unilateral incisors of the opposing side, while the remaining 32% were more apical. In the 5-year follow-up of the group of 10 patients with an impacted upper central incisor, half of whom underwent the surgical closed technique procedure of tooth uncovering and the other half underwent the closed method, Faronato [36] observed no statistically significant difference in periodontal tissue measurements (probing depth, clinical level of the attachment and gingival recessions) to the teeth naturally erupted. Periodontal procedures on the periodontium of the extruded tooth may contribute to increasing the width of keratinized gingiva and

improving the aesthetics [25]. Dilaceration of the tooth complicates the process of tooth extrusion and often requires multiple surgical interventions to correct the direction of extrusion through changing the position of the orthodontic bracket [24, 26, 28, 30].

The time of tooth extrusion depends, similarly to factors affecting the prognosis of treatment success, on the position of the tooth in the bone [31], the stage of root development, and the degree of dilaceration. Studies conducted by Shi [34] on a group of 50 patients aged 6.4 to 10.4 years with an impacted maxillary central incisor with uncompleted root development, in which teeth were orthodontically extruded with surgical tooth exposure with the closed method, showed that the average time of bringing the tooth to the arch from the moment

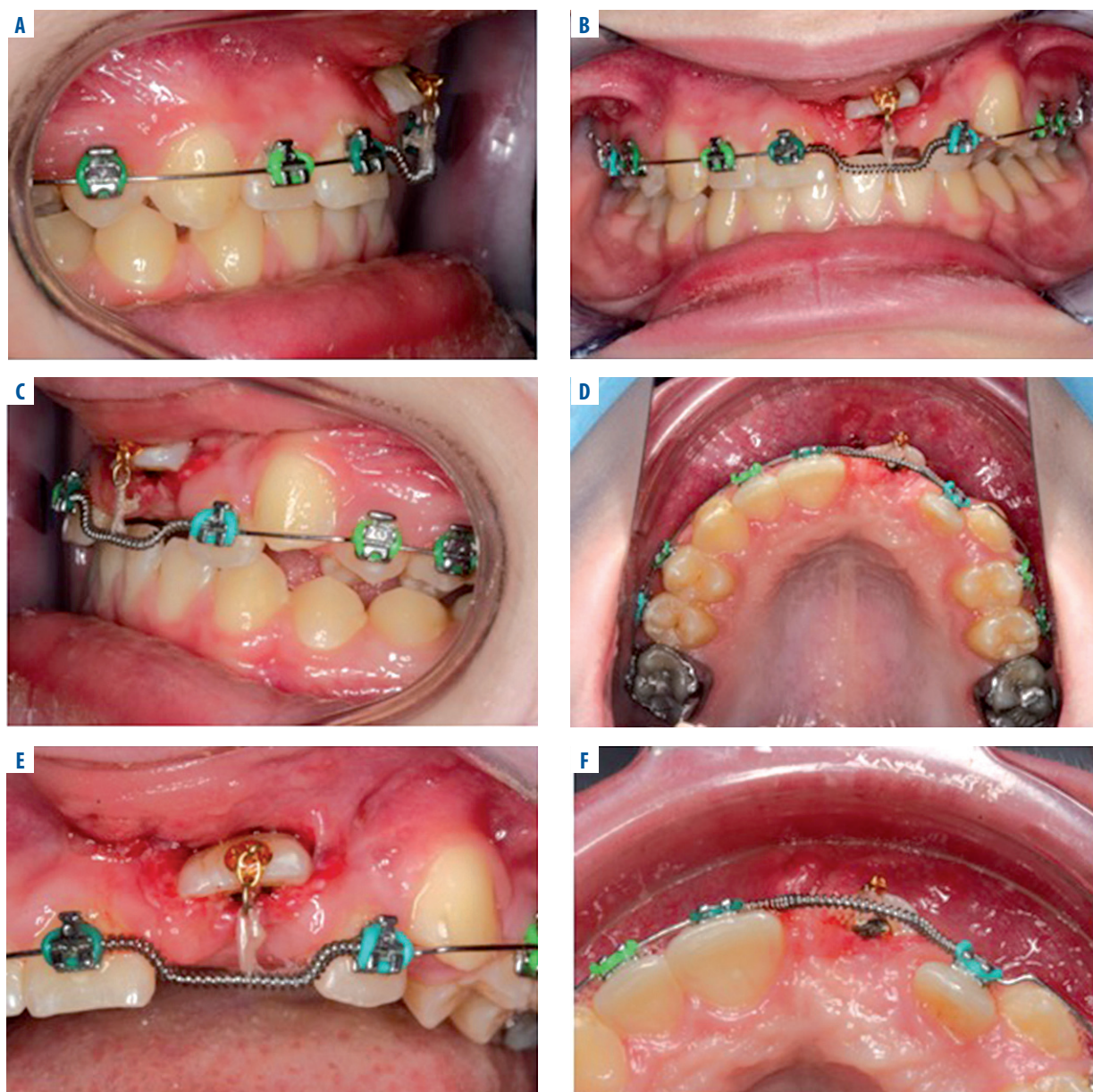

FIGURE 5. Intraoral photographs during treatment, after changing the position of the orthodontic bracket from lingual to vestibular surface of tooth 21

of bonding the hook for an impacted tooth was on average 11 months and was extended by 1 to 3 months if it was necessary to open the space in the arch for the impacted tooth. Chaushu [4] in the analysis of treatment of 60 patients with 64 impacted maxillary central incisors found an average time of orthodontic extrusion of 21.6 ± 8.7 months, with 5 of 6 treatment failures related to dilacerated teeth. Dilaceration was associated with a longer time of extrusion and in patients with late or mixed permanent teeth extended the final stage of treatment [4]. In the Lygidakis [31] study, the average duration of treatment in a group of 46 people aged 7.3-12 years (mean = 9.44 ± 1.36) with 54 impacted central maxillary incisors was 5 to 21 months (mean 9.88 ± 3.10), while without preoperative orthodontics or without remov-

ing obstacles in the way of extrusion, the time of treatment was 12 to 18 months (mean 15 ± 2.12) and 17 to 30 months (mean 23.73 ± 5.14). The time required for full eruption depended on the inclination of the tooth, the height at which the impacted tooth was located and the age of the patient. In addition, the lack of orthodontic restoration of the space before surgery significantly extended the duration of treatment. Another study, conducted by Bhikoo [37], examined 35 patients aged 8.36 ± 1.36 years with an impacted upper central incisor to assess the effect of factors such as the patient's age, tooth crown height, tooth axis rotation, tooth rotation, size of dilaceration or tooth length for the time of orthodontic tooth extraction to the arch. The average duration of treatment in this study was 11.28 ± 3.08 months and

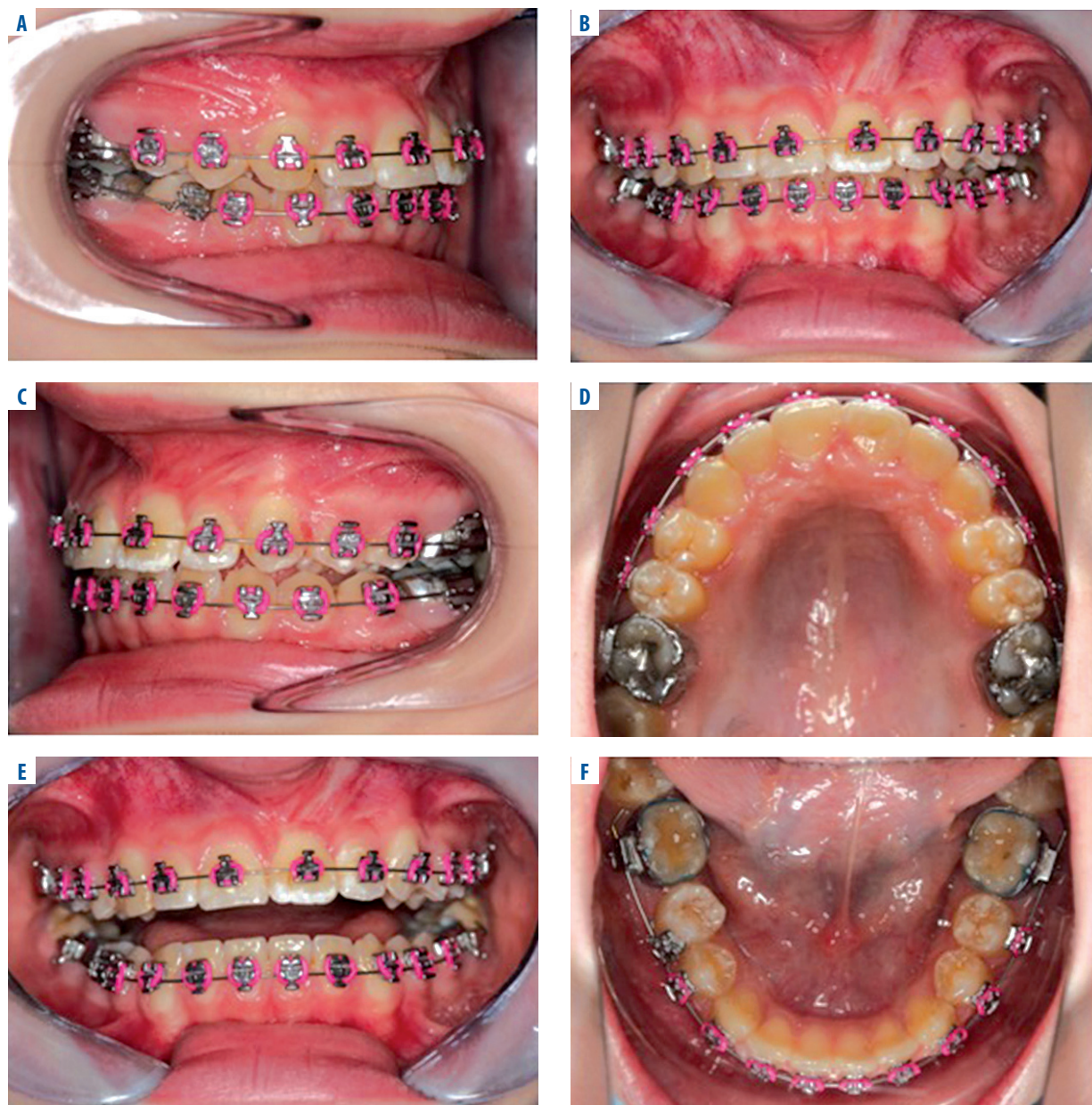

FIGURE 6. Intraoral photographs after extrusion of tooth 21

the factors with the greatest impact on the elongation of treatment time were patient age, tooth crown height, dilaceration degree and tooth length.

The problem of impacted teeth with diagnosed dilaceration is illustrated by the description of the orthodontic and surgical treatment of the case.

A patient aged 8 years and 9 months was qualified for orthodontic treatment due to malocclusion complicated by delayed tooth eruption of tooth 21. Due to inadequate oral hygiene and numerous carious cavities, the patient was referred to the general dentist prior to the implementation of orthodontic treatment (Figure 1).

In the interview, there was no injury to the anterior deciduous teeth during early childhood, or the occurrence of systemic diseases.

In the extraoral examination, the patient's profile was defined as a straight, preserved facial symmetry and the correct vertical dimension of the maxillary segment. The profile analysis determined a slight increase in facial angle and facial contour angle, correct position of the upper lip, decreased nasolabial angle and slight lower lip extension. In the intraoral examination, it was found that the center line of the teeth was displaced to the left by 1.5 mm. Analyzing the lines of measures relative to the facial symmetry line, it was found that the line in the rest position of the mandible was normal, and because tooth 21 had been impacted, the midline arch of the upper arch had been shifted by 1.5 mm towards the left. Intra-oral diagnosis was angle class I, horizontal bite of 3 mm and vertical bite 3 mm. Occlusal maturation



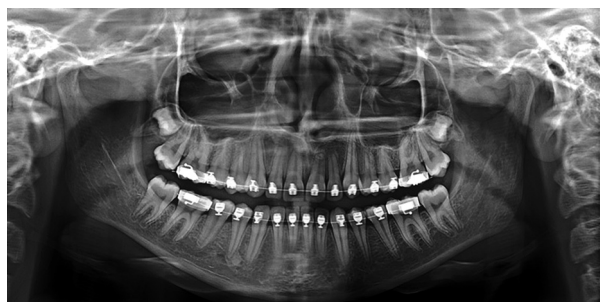

FIGURE 7. OPG after the extrusion of tooth 21

was determined at the level of DS1 M1 according to Bjork, Krebs and Solow [38].

The orthopantomogram (OPG) assessment showed the presence of impacted tooth 21 and all permanent teeth with the exception of tooth buds 18, 28, 38 and 48. The cone beam computed tomography (CBCT) image revealed the presence of a left upper impacted tooth. The tooth was located horizontally in the region of the anterior nasal spine, with a sigmoid root with a curved apex towards the base of the maxilla. The development of the root of the impacted tooth was completed (Figures 2 and 3). The cephalometric analysis was carried out according to the rationalized cephalometry of the Krakovia System [39] in the Facad computer program. On the basis of the analysis of the photograph, the presence of an anterior sagittal relation of the bone base was found with the maxilla retrognathion and mandible located orthognathically, the maxillary incisors were protruded in compensation while the mandibular teeth closed to the normal position with a reduced interincisal angle. In the vertical dimension, the angle of the jaw bases was slightly increased. Mandibular morphology, as well as the numerical analysis, indicated a posterior rotational growth pattern.

Based on the collected data, interdisciplinary orthodontic and surgical treatment was planned to introduce the impacted tooth 21 into the dental arch. The treatment plan included reconstructing the space for the impacted tooth followed by surgical exposure of the tooth and bonding the orthodontic bracket to the palatal side of the tooth crown and orthodontic extrusion. Due to numerous missing teeth, the treatment was started with the use of the upper plate, which in the next phase was replaced with a segmented fixed appliance in the Cannon Ultra System and a circular palatal arch with a soldered extrusion lever. Five months after the orthodontic preparation, a surgical exposure of the impacted tooth was performed with the attachment of the abutment on the palatal side of tooth 21, in the form of a gold chain (Figure 4). The chain on tooth 21 was initially connected to the extrusion lever of the trans-palatal arch. After changing from a segmental to a full fixed appliance, the chain was tied with a flexible thread to the arch of the Cannon US appliance. The extrusion system was

activated at each visit by cutting the mesh of the chain and re-linking to the arch with a new elastic thread. After 13 months of treatment, it was decided to bond the orthodontic bracket on the extruded tooth to the vestibular surface in order to improve the direction of its eruption to the arch and derotation (Figure 5) which was associated with the second surgery. Further activation followed the above-described pattern. After 32 months of orthodontic treatment, the impacted tooth with dilaceration was attached to the dental arch and reached the occlusal plane. After the tooth was brought to the arch, the tooth vitality test was performed with ethyl chloride and a vertical tooth test; the correct reaction was found in both tests. Palpation in the vestibule of the oral cavity revealed the presence of the root tip of tooth 21. The correct position of tooth 21 in the dental arch was obtained and acceptable aesthetics were achieved. On the orthopantomographic image, after the impacted tooth had been brought into the arch, the root shortening of tooth 21 was visible due to the bend of its apex in the peripheral direction (Figures 6 and 7).

CONCLUSIONS

Dilaceration of permanent teeth is a relatively rare phenomenon. Patients with diagnosed impacted tooth with dilaceration require detailed diagnostics supported by radiological examinations in order to plan orthodontic treatment. Implementation of comprehensive orthodontic and surgical treatment at an early stage of tooth development gives the best prognosis to introduce a tooth with dilaceration to the dental arch. Treatment of impacted upper central incisors with dilaceration requires an interdisciplinary approach based on close cooperation between the orthodontist, the surgeon and the periodontist as well as good cooperation on the part of the patient. The treatment of choice is an orthodontic attempt to bring the unerupted tooth to the arch. Extrusion of an impacted tooth in the anterior region contributes to a significant improvement in the aesthetics of the teeth, which is of particular importance for patients in adolescence and contributes to the improvement of the quality of life.

CONFLICT OF INTEREST

The authors declare no potential conflicts of interest with respect to the research, authorship, and/or publication of this article.

References

1. Tan C, Ekambaram M, Yiu CKY. Prevalence, characteristic features, and complications associated with the occurrence of unerupted permanent incisors. *PLoS One* 2018; 13: e0199501.
2. Betts A, Camilleri GE. A review of 47 cases of unerupted maxillary incisors. *Int J Paediatr Dent* 1999; 9: 285-292.

3. Pinho T, Neves M, Alves C. Impacted maxillary central incisor: surgical exposure and orthodontic treatment. *Am J Orthod Dentofacial Orthop* 2011; 140: 256-265.
4. Chaushu S, Becker T, Becker A. Impacted central incisors: factors affecting prognosis and treatment duration. *Am J Orthod Dentofacial Orthop* 2015; 147: 355-362.
5. Stewart DJ. Dilacerate unerupted maxillary central incisors. *Br Dent J* 1978; 145: 229-233.
6. Topouzelis N, Tsaousoglou P, Pisoka V, Zouloumis L. Dilaceration of maxillary central incisor: a literature review. *Dent Traumatol* 2010; 26: 427-433.
7. Hamasha AA, Al-Khateeb T, Darwazah A. Prevalence of dilaceration in Jordanian adults. *Int Endod J* 2002; 35: 910-912.
8. Colak H, Bayraktar Y, Hamidi MM, et al. Prevalence of root dilacerations in Central Anatolian Turkish dental patients. *West Indian Med J* 2012; 61: 635-639.
9. Malčić A, Jukić S, Brzović V, et al. Prevalence of root dilaceration in adult dental patients in Croatia. *Oral Surg Oral Med Oral Pathol Oral Radiol Endod* 2006; 102: 104-109.
10. Miloglu O, Cakici F, Caglayan F, et al. The prevalence of root dilacerations in a Turkish population. *Med Oral Patol Oral Cir Bucal* 2010; 15: 441-444.
11. Silva BF, Costa LED, Beltrão RV, et al. Prevalence assessment of root dilaceration in permanent incisors. *Dental Press J Orthod* 2012; 17: 97-102.
12. Nabavizadeh M, Sedigh Shamsi M, Moazami F, Abbaszadegan A. Prevalence of root dilaceration in adult patients referred to Shiraz dental school (2005-2010). *J Dent (Shiraz)* 2013; 14: 160-164.
13. Guttal KS, Naikmasur VG, Bhargava P, Bathi RJ. Frequency of developmental dental anomalies in the Indian population. *Eur J Dent* 2010; 4: 263-269.
14. Ledesma-Montes C, Garcés-Ortíz M, Salcido-García JF, Hernández-Flores F. Study on frequency of dental developmental alterations in a Mexican school-based population. *Med Oral Patol Oral Cir Bucal* 2016; 21: 316-320.
15. Goncalves-Filho AJ, Moda LB, Oliveira RP, et al. Prevalence of dental anomalies on panoramic radiographs in a population of the state of Pará, Brazil. *Indian J Dent Res* 2014; 25: 648-652.
16. Ezoddini AF, Sheikhha MH, Ahmadi H. Prevalence of dental developmental anomalies: a radiographic study. *Community Dent Health* 2007; 24: 140-144.
17. Bilge NH, Yeşiltepe S, Törenek Ağırman K, et al. Investigation of prevalence of dental anomalies by using digital panoramic radiographs. *Folia Morphol* 2018; 77: 323-328.
18. Afify AR, Zawawi KH. The prevalence of dental anomalies in the Western region of Saudi Arabia. *ISRN Dent* 2012; 2012: 837270.
19. Patil S, Doni B, Kaswan S, Rahman F. Prevalence of dental anomalies in Indian population. *J Clin Exp Dent* 2013; 5: 183-186.
20. Goutham B, Bhuyan L, Chinnannavar SN, et al. Prevalence of dental anomalies in Odisha population: a panoramic radiographic study. *J Contemp Dent Pract* 2017; 18: 549-553.
21. Saberi EA, Ebrahimipour S. Evaluation of developmental dental anomalies in digital panoramic radiographs in Southeast Iranian population. *J Int Soc Prev Community Dent* 2016; 6: 291-295.
22. Shokri A, Poorolajal J, Khajeh S, et al. Prevalence of dental anomalies among 7- to 35-year-old people in Hamadan, Iran in 2012-2013 as observed using panoramic radiographs. *Imaging Sci Dent* 2014; 44: 7-13.
23. Udoye CI, Jafarzadeh H. Dilaceration among Nigerians: prevalence, distribution, and its relationship with trauma. *Dent Traumatol* 2009; 25: 439-441.
24. Walia PS, Rohilla AK, Choudhary S, Kaur R. Review of dilaceration of maxillary central incisor: a multidisciplinary challenge. *Int J Clin Pediatr Dent* 2016; 9: 90-98.
25. Wei YJ, Lin YC, Kaung SS, et al. Esthetic periodontal surgery for impacted dilacerated maxillary central incisors. *Am J Orthod Dentofacial Orthop* 2012; 142: 546-551.
26. Chang NY, Park JH, Kim SC, et al. Forced eruption of impacted maxillary central incisors with severely dilacerated roots. *Am J Orthod Dentofacial Orthop* 2016; 150: 692-702.
27. Uematsu S, Uematsu T, Furusawa K, et al. Orthodontic treatment of an impacted dilacerated maxillary central incisor combined with surgical exposure and apicoectomy. *Angle Orthod* 2004; 74: 132-136.
28. Xue JJ, Ye NS, Li JY, Lai WL. Management of an impacted maxillary central incisor with dilacerated root. *Saudi Med J* 2013; 34: 1073-1079.
29. Sun H, Wang Y, Sun C, et al. Root morphology and development of labial inversely impacted maxillary central incisors in the mixed dentition: a retrospective cone-beam computed tomography study. *Am J Orthod Dentofacial Orthop* 2014; 146: 709-716.
30. Pavlidis D, Daratsianos N, Jäger A. Treatment of an impacted dilacerated maxillary central incisor. *Am J Orthod Dentofacial Orthop* 2011; 139: 378-387.
31. Lygidakis NN, Chatzidimitriou K, Theologie-Lygidakis N, Lygidakis NA. Evaluation of a treatment protocol for unerupted maxillary central incisors: retrospective clinical study of 46 children. *Eur Arch Paediatr Dent* 2015; 16: 153-164.
32. Tsai TP. Surgical repositioning of an impacted dilacerated incisor in mixed dentition. *J Am Dent Assoc* 2002; 133: 61-66.
33. Becker A. Early treatment for impacted maxillary incisors. *Am J Orthod Dentofacial Orthop* 2002; 121: 586-587.
34. Shi XR, Hu Z, Wang XZ, et al. Evaluation of the effect of the closed-eruption technique on impacted immature maxillary incisors. *Chin J Dent Res* 2015; 18: 111-115.
35. Soroka-Letkiewicz B, Zienkiewicz J, Djakiewicz M. Wykorzystanie metody „zamkniętego wyrzynania” w chirurgiczno-ortodontycznym leczeniu niewyrzniętych lub zatrzymanych zębów. *Ann Acad Med Gedan* 2005; 35: 97-108.
36. Farronato G, Giannini L, Galbiati G, Maspero C. A 5-year longitudinal study of survival rate and periodontal parameter changes at sites of dilacerated maxillary central incisors. *Prog Orthod* 2014; 15: 3.
37. Bhikoo C, Xu J, Sun H, et al. Factors affecting treatment duration of labial inversely impacted maxillary central incisors. *Am J Orthod Dentofacial Orthop* 2018; 153: 708-715.
38. Bjork A, Krebs A, Solow B. A method of epidemiological registration of malocclusion. *Acta Odontol Scand* 1964; 22: 27-41.
39. Williams S, Loster BW. Zracjonalizowana Cefalometria Systemu Kracovia (CSK). *J Stoma* 2012; 65: 525-542.