

Rowan University

Rowan Digital Works

Stratford Campus Research Day

23rd Annual Research Day

May 2nd, 12:00 AM

Arthroscopic Medial Meniscus Transplant Utilizing a Multi-Technique Fixation

Elizabeth Ford
Rowan University

Michael DeFrance
Rowan University

Sean McMillan D.O.
Rowan University

Follow this and additional works at: https://rdw.rowan.edu/stratford_research_day



Part of the [Musculoskeletal Diseases Commons](#), [Musculoskeletal System Commons](#), [Orthopedics Commons](#), [Surgery Commons](#), and the [Surgical Procedures, Operative Commons](#)

Let us know how access to this document benefits you - share your thoughts on our [feedback form](#).

Ford, Elizabeth; DeFrance, Michael; and McMillan, Sean D.O., "Arthroscopic Medial Meniscus Transplant Utilizing a Multi-Technique Fixation" (2019). *Stratford Campus Research Day*. 48.
https://rdw.rowan.edu/stratford_research_day/2019/may2/48

This Poster is brought to you for free and open access by the Conferences, Events, and Symposia at Rowan Digital Works. It has been accepted for inclusion in Stratford Campus Research Day by an authorized administrator of Rowan Digital Works. For more information, please contact brush@rowan.edu.

Arthroscopic Medial Meniscus Transplant Utilizing a Multi-Technique Fixation

Elizabeth Ford, OMS-III; Michael DeFrance PGY-3; Sean Mc Millan, DO, FAOAO

Rowan University School of Osteopathic Medicine

ABSTRACT

Arthroscopic medial meniscus transplantation can be a daunting procedure for even the most skilled surgeon. While all-inside suture fixation devices have improved, the ability to successfully perform this procedure via arthroscopy is reliant upon the surgeon's ability to utilize a variety of fixation techniques. Based upon the review of the literature, this paper is the first of its kind describing the methodology and algorithm for completing an arthroscopic medial meniscus transplant using four techniques.

BACKGROUND

Most medial meniscal transplants are performed in open or mini open manner. Reasons for this include: technical difficulty as well suture fixation methodology.

OSTEOPATHIC PRINCIPLE

By restoring the function of the meniscus and augmenting the repair with marrow stimulation, the body is able to restore function and allow for self-healing.

GRAFT PREPARATION

Graft preparation is paramount for arthroscopic medial meniscal transplant. In Figure A, the graft is tagged anteriorly and posteriorly at the root attachments. This aids in shuttling in through the lateral portal.



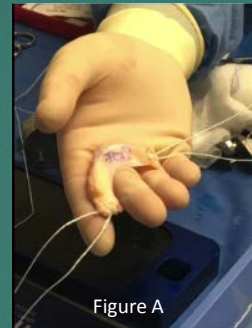

Figure A

TECHNIQUES

- First the graft is shuttled in from the lateral portal by pulling the posterior horn suture through the tunnel
- Once docked in place, the graft is pushed across to the mid portion of the capsule using a suture manipulator
- The anterior root is then docked by pulling the sutures through the tunnel
- Starting posteriorly an all inside technique is performed up to the junction of the mid-body
- At the mid-body an inside out suture technique is utilized with the stitches tied over the capsule
- The anterior horn of the meniscus is fixated using outside in technique with an 18-gauge spinal needle and suture shuttler. These stitches are again tied over the capsule

Figures B, C, and D denote the techniques used in fixation



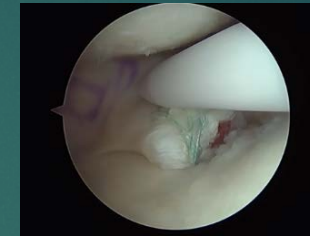

B: All inside



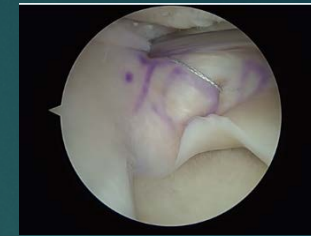

C: Inside out



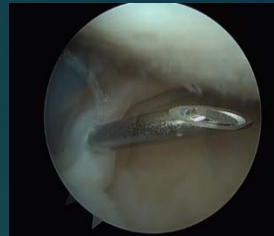

D: Outside in

RESULTS

Figure E demonstrates the final construct with an anatomic repair of the meniscus. Marrow stimulation was performed at the inter condylar notch for improved healing. The patient was non-weight bearing for 6 weeks in a hinged knee brace, allowing motion from 0-90 degrees.



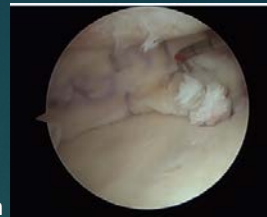

Figure E

REFERENCES

- Lee SR, Kim JG, Nam SW. The Tips and Pitfalls of Meniscus Allograft Transplantation. *Knee Surgery & Related Research*. 2012;24(3):137-145. doi:10.5792/ksrr.2012.24.3.137.
- Frank RM, Cole BJ. Meniscus transplantation. *Current Reviews in Musculoskeletal Medicine*. 2015;8(4):443-450. doi:10.1007/s12178-015-9309-4.
- Allen PR, Denham RA, Swan AV: Late degenerative changes after meniscectomy. Factors affecting the knee after operation. *J Bone Joint Surg*66B: 666-671, 1984
- Ahmed AM: The load-bearing role of the knee menisci, in Mow VC, Arnoczky SP, Jackson DW (eds): *Knee Meniscus: Basic and Clinical Foundations* New York, Raven Press, 1992, pp 59-73