

Review article

Benign epilepsy with centrotemporal spikes – Current concepts of diagnosis and treatment



P. Dryżałowski^{*}, S. Jóźwiak, M. Franckiewicz, J. Strzelecka

Pediatric Neurology and Pediatrics Clinic, Medical University of Warsaw, Warsaw, Poland

ARTICLE INFO

Article history: Received 21 June 2018 Accepted 30 August 2018 Available online 7 September 2018

Keywords: BECTS Epilepsy Genetics Diagnosis Treatment

ABSTRACT

Benign epilepsy with centrotemporal spikes (BECTS) is the most common focal epilepsy of the childhood and also one of the best known. It has a proclivity to start at a particular age and remit spontaneously before adolescence. Majority of patients may avoid long-term treatment, because of the mild course and very good outcome. Only few patients may present cognitive deficits if the proper treatment is not implied. BECTS is a part of heterogeneous group of syndromes that consists of Landau-Kleffner Syndrome (LKS), Continuous Spike-and-Wave during Sleep (CSWS) and Atypical benign partial epilepsy (ABPE). These syndromes may be also a result of various trajectories that BECTS may evolve to. Disease is suggested to have genetic origins, as some patients have relatives with different types of epilepsy. The discovery of the pathogenic mechanism of the disease and implementation of targeted therapy belong to the main challenges in the treatment of these patients.

© 2018 Polish Neurological Society. Published by Elsevier Sp. z o.o. All rights reserved.

1. Introduction

1.1. Terminology

Rolandic Epilepsy (RE) or benign epilepsy with centrotemporal Spikes (BECTS) is known to be the most common and one of the best known focal epilepsy of the childhood. Most affected children outgrow the seizures by their teen years, thus it is classified as benign syndrome. Nevertheless there is growing evidence that BECTS may functionally and structurally affect a larger portion of the brain, causing additional abnormalities significantly interfering in lives of affected children [1]. It is characterized as an idiopathic, inherited, self-limiting syndrome with focal onset seizures and subtle structural cerebral abnormalities. Other terms for RE/BECTS used in medical terminology are:

- Benign childhood epilepsy with centrotemporal spikes.
- Benign epilepsy of children with rolandic (centrotemporal) paroxysmal foci.
- Benign rolandic epilepsy (BRE).
- Benign rolandic epilepsy of childhood.
- Centrotemporal epilepsy.
- Sylvian epilepsy.

1.2. History and brief

BECTS has been known to pediatricians for over 60 years, and was first described by Gastaut in 1952 [2]. Rolandic Epilepsy is named after Luigi Rolando, an Italian anatomist known for his pioneer research into localization of function within the

^{*} Corresponding author at: Pediatric Neurology and Pediatrics Clinic, Medical University of Warsaw, Żwirki i Wigury 61 St., 02-091 Warsaw, Poland.

E-mail address: pawel.dryzalowski@spdsk.edu.pl (P. Dryżałowski).

https://doi.org/10.1016/j.pjnns.2018.08.010

^{0028-3843/© 2018} Polish Neurological Society. Published by Elsevier Sp. z o.o. All rights reserved.

brain. Seizures are sometimes referred to as sylvian seizures. Appearing at an average age of 5–7 years, when emotional and behavioral regulation is acquired; basic communication skills, number concepts and complex reading is developed [3]. Epileptogenic zone responsible for the autonomic sensory-motor symptomatology in BECTS involves neuronal networks within the lower rolandic somatosensory cortex (region of the Sylvian and Rolandic fissure), especially lower parts of the precentral and postcentral gyrus, that represents the face and the oropharynx bilaterally [1]. Anatomical structures responsible for generating seizures are displayed in Fig. 1.

1.3. Clinical symptoms

Maturational age-related instability of that region generates typical clinical manifestations including fundamental features for this syndrome:

- Unilateral facial sensorimotor symptoms (30% of patients) motor seizures are focal, brief (1–3 min), preceded by an aura that consists of somatosensory unilateral symptoms (paraesthesias) of inner cheek, tongue, lips, hand or leg ipsilateral to the affected side of the face [1,4].
 - Sensory symptoms are described as jaw numbness (sometimes only within the corner of the mouth), jerking and pulling to one side, with accompanying speaking difficulties.
 - Motor manifestations may be sudden, lasting from few seconds to a minute, sometimes concurrent with ipsilateral tonic deviation of the mouth. Bursts are low amplitude, manifested by continuous or clonic contractions often limited to lower lip that may spread to

ipsiliateral hand. Episodes are more acute in older children [5].

- Oropharyngolaryngeal symptoms (OPLS) (present in 50% of patients) it is the most common clinically observed sensorimotor manifestation.
 - Among sensory symptoms patients complain about numbness, paraesthesias (tingling, tickling, freezing) of the cheek, teeth, gums, tongue, pharynx, larynx. These can be diffuse or strictly limited – even to one tooth.
 - Motor component comprises of strange sounds such as gurgling, grunting, guttural sound, death rattle, especially these let parents know when their child has an episode during sleep.
- Speech arrest (40% of patients) anarthric speaking inability due to loss of the power of coordination of the muscles responsible for the articulation.
- Hypersalivation (30% of patients) a prominent autonomic manifestation, which might be associated with OPLS, hemifacial seizures, and speech arrest [2].

Daytime seizures are almost exclusively simple, partially involving face and tongue. Atypical absence seizures, negative myoclonus and loss of tension are rarely seen [6]. Nocturnal seizures are more frequent, though still present in a small amount. They usually start from lower lip, then spread to an ipsilateral arm, leg or become secondarily generalized. Majority of the generalized tonic–clonic seizures (GTCS) follow rolandic activation, and therefore are secondary, mainly during sleep [7]. Role of sleep in facilitating seizures and their secondary generalization is still yet to be explained. Progression to GTCS occurs in approximately half of children and may be followed by postictal Todd's hemiparesis. Children who experience postictal Todd paralysis are more likely to have

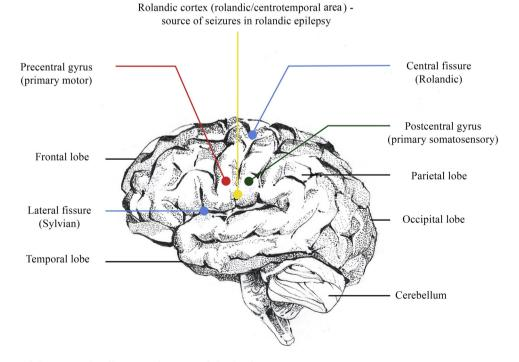

Fig. 1 – Anatomy of the BECTS' epileptogenic zone of the brain. Figure author: Agnieszka Barańska.

migraine. Migraine is strongly comorbid with BECTS. The prevalence of migraine in BECTS is 15% vs 7% in nonepilepsy probands, and in siblings of probands prevalence was 14% vs 4% in nonepilepsy siblings [8]. Consciousness and memory is fully retained in more than half of the patients, but become impaired during the ictal progress and in one-third there is no recollection of ictal events. Voluntary protrusion of tongue may stop seizures [9].

1.4. Epidemiology

Prevalence estimates for 8–25% of childhood epilepsies with overall incidence 10–20:100,000 in children aged 3–15 [1,4]. The disorder occurs more often in boys, with male to female ratio 3:2. The reason for male sex preponderance is unknown [5,10]. Onset of the disease ranges from 3 (always after 2nd year of life) to 14 years (75% within the range of 7–10) with spontaneous remission before 16th year of life in 100% cases [6,11], approximately within 2–4 years from onset [2,12].

2. Genetics

Recent studies have shown a strong correlation between genetics and BECTS development. The first study reporting association with familial incidence of seizures in BECTS was a case report published in 1964, showing that 10% of relatives may have positive family history of epilepsy [13]. Studies published from 1960s to 1990s afterwards confirmed that up to 60% of patients with BECTS have a positive family history of seizures [7]. It is believed that inheritance is autosomal dominant, age-dependent, with slight male preponderance. Genome scans imply more complex mode of inheritance, displaying abnormalities at 15q14, 16p12-11.2, 11p13. It seems that there is a strict evidence for linkage with chromosome 15q14 [5,14,15], though autosomal dominant inheritance with age dependent penetrance rather refers to centrotemporal spikes (CTS) than to BECTS in general [16]. CTS can also be found in healthy children or children with autistic spectrum disorder (ASD) without clinical seizures. The last locus (11p13) is found to be pleiotropic for speech dyspraxia and CTS in BECTS. The latest research adds newly identified risk factor to the pot - four individuals were found carrying mutation (3 duplication and 1 deletion) at Xp22.31 [17]. Typical and atypical BECTS are presumed to have a shared genetic etiology. Latest studies overview present coherent data about genes and mutated loci (Table 1). Exploring multifactorial genetic inheritance we observe genomic heterogenity, and phenotypic variability. Except for GRIN2A and ELP4, most genes were identified in other diseases first and then explored in BECTS.

3. Diagnosis

CTS and typical seizures are said to be sufficient for diagnosis, however only 10% of children fulfilling EEG criteria of CTS actually have seizures. NICE (National Institute of Health and Care Excellence) and SIGN (Scottish Intercollegiate Guidelines Network) stress significance of EEG, with ambulatory followup sleep video EEG [18,19]. The spike-waves discharges are activated as the patient enters the NREM sleep. Brain MRI is not recommended as first-line investigation because of the nonlesional nature of these epilepsies. The very low use of neuropsychological assessments (less than 10%) is striking, given the well-documented occurrence of language, literacy and attentional comorbidities in BECTS and their impact on educational achievement and quality of life [20].

3.1. EEG findings

Centrotemporal spikes arising independently in the right and/ or left hemispheres from a normal background activity without any additional neurological conditions are the hallmark of BECTS [21]. Another common feature is presence of abundant focal Interictal Epileptiform Discharges (IEDs). CTS are broad, diphasic, focal, high-voltage (100–300 microvolts) sharps, with a transverse diapole, and they are often followed by a slow waves over the centrotemporal region (Rolandic area). Ictal manifestations indicative of temporal lobe involvement do not occur in rolandic epilepsy, and the term 'centrotemporal' refers only to the spike topography.

CTS are activated by drowsiness and non-REM sleep, and are mainly high amplitude, sharp and slow wave complexes localized in the C3/C4 (high central) in 30% of patients, and C5/ C6 (low central region, midway between central and temporal) electrodes in 70% [1,2]. Number of spikes increases during stages I-IV of sleep. Ictal manifestations are more frequently observed (75%) during NREM (Non-Rapid Eye Movement) sleep, mainly at sleep or just before awakening, they can be ipsi- or contralateral to the symptomatogenic side and they are often multifocal [4]. Approximately 75% of EEG discharges are localized, affecting well-delineated brain regions [22,23]. Spike focus is unilateral in 60% and may shift from side to side over time or may be bilateral in 40%, with bilateral discharges occurring synchronously or asynchronously. Discharges occur in clusters, with a frequency of 1.5-3 Hz. Exemplary EEG records are shown in Figs. 2-7.

CTS are not specific for BECTS and may be present in 2% of healthy children, of whom less than 10% develop BECTS [24,9]. Age-dependent CTS may occur in cerebral tumors, Rett syndrome, fraX syndrome, focal cortical dysplasia, Continuous Spike Waves during Sleep (CSWS), Landau–Kleffner syndrome (LKS), atypical benign partial epilepsy, headaches, speech, behavioral and learning difficulties, ASD, and Attention Deficit Hyperactivity Disorder (ADHD) [25].

4. Evolution and the outcomes

BECTS is well known for having various paths of development. Majority of patients run a typical, mild course with very good outcomes. Nevertheless, during the active phase of the disease development of reversible, linguistic cognitive and behavioral problems may be observed. Symptoms tend to be more noticeable when the disease starts before age of 8 years, and when EEG displays high rate of multifocal EEG spikes occurrence (focal EEG spikes may impair long-term learning and memory consolidation in sleep) [20]. The prognosis remains excellent, and with less than 2% of cases developing absence seizures or generalized tonic–clonic seizures (GTCS) in

Table 1 – Summary on the genetics data in BECTS.						
Mutated molecule/ proteins	Gene location	Molecular mechanism	Disorders with this mutation	Targeted therapy		
ELP4	11p13 – one area showed strong and compelling evidence for linkage to CTS [35].	The Elongator Complex (also called PAXNEB) – especially Elp 4,5,6 maintain translational fidelity via regulation of tRNA modifications. Noncoding mutation in ELP4 gene impairs brain development, resulting in susceptibility to seizures and neurodevelopmental disorders. ELP4 is associated with the pathogenesis of BECTS and has a strong effect on risk for CTS in BECTS families [35–40].	Familial dysautonomia (FD), intellectual disability (ID), amyotrophic lateral sclerosis (ALS), BECTS [39] and other disorders followed by CTS presence, i.e. speech disorder, developmental coordination disorder, attention deficit-hyperactivity disorder [37], general developmental delay, speech and language disorders, autism spectrum disorders [40].	Currently not available.		
GRIN2A	16p13.2 [41].	Glutamate ionotropic N-methyl-D-aspartate (NMDA) receptor type subunit 2A is a known ion-channel having a strong impact on brain development and function [41]. GRIN2A encodes the GluN2A subunit of the NMDAR, that plays critical role in normal neuronal development, synaptic plasticity and memory [42]. GRIN2A mutation is higher in the severe end of the BECTS/Atypical BECTS, though it is still the most relevant gene for BECTS [43]. Mutation of receptor-coding genes or antibodies directed against receptor peptides may lead to epilepsy, developmental delay and autoimmune encephalitis [44].	Epilepsy-aphasia syndrome (EAS) [42]: BECTS and subtypes which are believed to be more severe BECTS variants i.e. LKS, ESES/ CSWS, ABPE [44,45], Atypical BECTS [40], mental retardation, speech dyspraxia, autism, families with a history of centrotemporal spikes (CTS). GRIN2A mutations among epilepsies of the EAS, are observed in frequency from 2.1% in BECTS to 20% in CSWS [38] or 4.9 to 17.6% [46].	Memantine – NMDA receptor blocker – the potential for personalized genomics and therapeutics [45]. GluN2A-selective positive allosteric modulator to rescue the phenotype of mutations with reduced glutamate potency [42]. Patients with epilepsy and GRIN2A mutation may be candidates for immunotherapy [41].		
BDNF	11p13 (its locus lays in close proximity to ELP4 gene, which enhances the possibility that BDNF and ELP4 act together in BECTS [36].	Brain-derived neurotrophic factor – involved in development, degeneration and differentiation of central nervous system. It appears to play an important role in epileptogenesis in the hippocampus specifically as an effector of recurrent epileptic seizures in the dentate gyrus [35,36]. The concentration of BDNF in serum is associated with disease severity in people with epilepsy, as decreases in serum BDNF are correlated with seizure frequency [35].	Hyperexcitability (epilepsy).	Currently not available.		

Mutated molecule/ proteins	Gene location	Molecular mechanism	Disorders with this mutation	Targeted therapy
KCNQ2, KNCQ3	20q.30.13 - KNCQ2 [47]. 8q24 - KNCQ3 [48].	Potassium voltage-gated channel subfamily Q members 2 and 3. They represent the molecular basis of the M-current (I_{KM}), with a critical role in spike frequency adaptation and control of neuronal excitability, which defects are responsible for BFNC (benign familial neonatal convulsions) BFNC type 1 is said to later develop to BECTS in some cases [47,49]. Among epileptic conditions linked to channelopathies, potassium channel subunits mutations represent the largest category, most of which were found in KCNQ2 [50].	Pathologic reduction in KCNQ2/3 channel activity is involved in different classes of seizures, including BECTS, neuropathic pain, migraine, anxiety, attention deficient- hyperactivity disorder, schizophrenia, mania, and bipolar disease [51,52]. Both loss-of-function and gain-of-function KCNQ2 variants can lead to various forms of neonatal epilepsy, majority are loss-of- function [53].	 Protein arginine methyltransferase 1 (Prmt1) opens KCNQ by methylation, preventing neuronal hyperexcitability and seizures [50]. Retigabine (RTG)/Ezogabine (EZO) – a KCNQ agonist and Flupirtine, its closely-related analog (nonopioid analgesic), the only KCNQ openers approved for human use by the U.S. Food and Drug Administration (FDA), but has recently been limited due to rising concerns regarding its adverse effects [54,55]. RL648_81 new specific KCNQ2/3 activator, mutated from RTG, 15 times more potent and also more selective than retigabine [52]. Over-expressing calmodulin protein opens KCNQ, tending to hyperpolarize neurons and decrease excitability [56].
DEPDC5	22q12.2-q12.3 – mutation in 22q12 causes familial focal epilepsy with variable foci-1 (FFEVF1) [57–59].	DEP Domain-Containing 5 gene also known as KIAA0645. Responsible for neuronal signal transduction [58]. Forms a part of the GATOR1 (GAP activity toward rags) complex, a negative regulator of the mammalian target of rapamycin (mTOR) pathway. Loss-of-function mutations in DEPDC5, an inhibitor of the mTOR pathway could conceivably contribute to hyperexcitability. DEPDC5 mutations are the most frequent cause in familial focal epilepsies, and differ from any other mutations in ion channel encoding genes by the presence of cortical malformations [60]. To date it is the most common cause of familial focal epilepsies.	Various mutations ranging from apparently nonlesional focal epilepsies to malformation- associated focal epileptic syndromes, i.e. focal cortical dysplasia (FCD) and hemimegalencephaly. Families may show patterns that are effectively subsets of FFEVF, individuals with BECTS have also been described [59,60].	Targeted mTOR therapies – DEPDC5 agonists would likely be anti-epileptogenic and more selective than currently available mTOR inhibitors [5,61].
RBFOX1/3	16p13 - RBFOX1 [62]. 17q25.3 - RBFOX3 [63].	focal epilepsies. The RNA-binding Fox (Rbfox) family of splicing factors is comprised of three members, Rbfox1 (Fox-1 or A2BP1), Rbfox2 (Fox-2 or RBM9), and Rbfox3 (Fox-3, HRNBP3 or NeuN). Deletion of the RBFOX1 gene results in heightened susceptibility to spontaneous and kainic acid-induced seizures, displayed electrophysiologically in the dentate gyrus [63–66].	BECTS (RBFOX 1 and 3), ASD, mental retardation, epilepsy, CTS without seizures, mental retardation, seizures, hypotonia, uneven gait, mild facial dysmorphism, fluctuating liver enzymes, and features of autism [62,66,67].	Currently not available.

Table 1 (Continued)	nued)			
Mutated molecule/ proteins	Gene location	Molecular mechanism	Disorders with this mutation	Targeted therapy
GABAA-R	5 q34 - GABRG2, GABRA1 [68].	Gamma-aminobutyric acid type A receptor GABA _A -R-ligand-gated Cl ⁻ channels mediating most of the fast inhibitory synaptic transmissions in the brain. GABA _A -Rs mutations are commonplace for different epileptic syndromes. GABA-A receptors are pentameric, consisting of proteins from several subunit classes: alpha, beta, gamma, delta and rho. Mutations in Gamma-aminobutyric acid type A receptor gamma2 subunit (GABRG2) gene have been associated with epilepsy and febrile seizures [37].	BECTS/Atypical BECTS (mutation in GABRG2), childhood absence epilepsy (ECA2) and febrile seizures [37,69,70].	Benzodiazepine – binding site residues in the GABRG2 protein [71]. Medial ganglionic eminence interneuron progenitors (MGE-IPs) attenuates cortical seizure propagation [72]. Grafting inhibitory interneurons into seizure foci might relieve refractory seizures.

adult life. Adults who had recovered from BECTS did not have general negative outcomes in the field of development, education, employment, and social adaptation [26].

Atypical BECTS is less common, the seizures occur only in the daytime, Todd's paralysis may be prolonged or even transform into status epilepticus. It is more prone to develop unfavorable syndromes with neuropsychological impairments, such as LKS or CSWS containing EEG pattern known as Epileptic encephalopathy with status epilepticus in sleep (ESES) [5,11]. On the other hand CSWS and LKS can evolve from typical too BECTS in 1.3-4.6% cases [1,27]. Slowing or regression of cognitive development in children with epilepsy is primarily due to neural network malfunction caused by seizures and abnormal interictal activity (cortical or subcortical or both) [2,22]. In BECTS learning difficulties can persist even after a long-lasting seizure free period. Progressive cognitive dysfunction predominates the clinical symptoms among the group called epileptic encephalopathies (BECTS, LKS, CSWS) [28]. The most crucial features were summarized in Table 2.

Rolandic area is thought to be associated with ADHD, particularly impulsivity [11,29]. Children with rolandic spikes present lower result of neuropsychological assessment and exhibit more symptoms of hyperactivity impulsivity than those without EEG discharges [30]. Seizures in ADHD are more often focal than generalized and appear in 6 to 53% cases [31].

Highly prevalent cognitive limitations in RE, present in 40% of patients during the active phase of disease, are reading disability (RD), speech sound disorder (SSD) and language impairment [3]. These symptoms may be common in families of BECTS patients and may be preceding seizures [20,32]. SSD resolves around 5–6 years of age. RD is commonly associated with BECTS and might have a pervasive impact on school outcome and merits early recognition and intervention.

Among other problems which may be seen in these patients are neurobehavioral problems, visuomotor impairments, spatial perception impairments, orientation problems, psychiatric disorders, dyscalculia and dyslexia [1]. BECTS patients perform significantly worse than controls at tasks of expressive language, verbal learning efficiency, motor and psychomotor speed and dexterity [6,21], prompting a reevaluation of the "benign" nature of this epilepsy. Implementation of the treatment should be considered in an early phase of the disease to suppress IEDs and prevent further progression of deficits.

5. Therapy management and drug selection

Seeing as the course of the disease is oftentimes benign, the need for treatment implementation has been debated for decades. Children do not need AED when seizures are infrequent, mild or nocturnal only. Treatment also seems to be unnecessary when disease onset is close to the natural range of remission, which is said to be after 2–4 years from onset and before the age of 16 years [4,19]. Most patients will not require anticonvulsant therapy except for the patients who develop daytime seizures, very frequent nocturnal seizures, as well as patients who evolve to ESES or develop

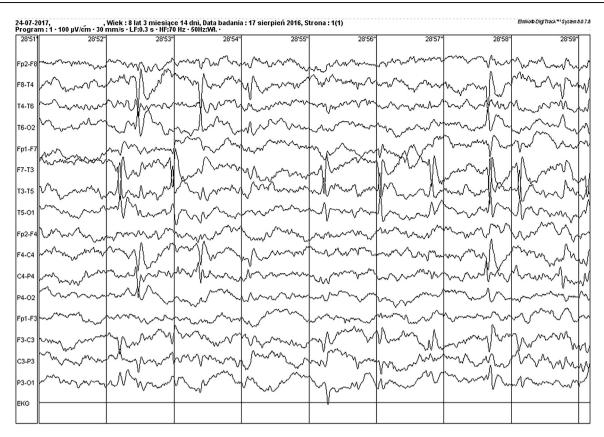

Fig. 2 - Centrotemporal spikes occurring bilaterally shifting to the left side.

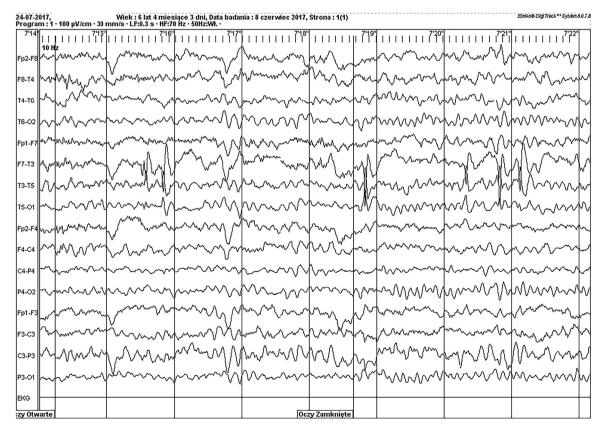

Fig. 3 – discharges occurring on the left side with the phase return over the central temporal area, single SW (spike-and-wave) complexes.

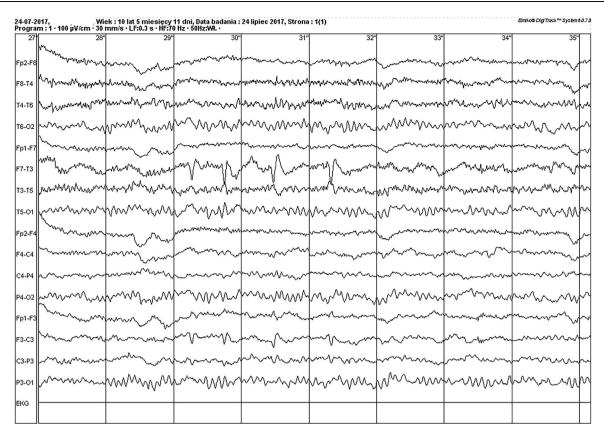

Fig. 4 - discharges in left central temporal and central area, single SW (spike-and-wave) complexes.

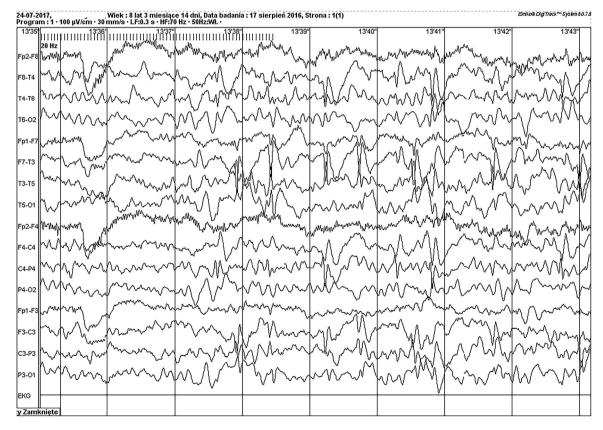

Fig. 5 – Bilaterally and independently on the left and right side, synchronically, with the phase return over the central temporal and central region, SW complexes with left side dominancy.

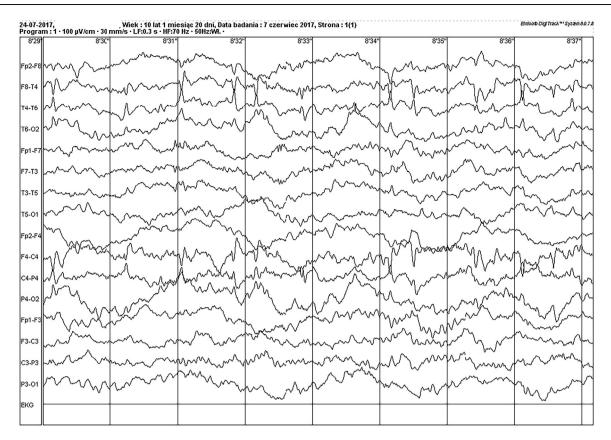

Fig. 6 - Right sided discharges with the phase return over the cantral temporal and central area, single SW complexes.

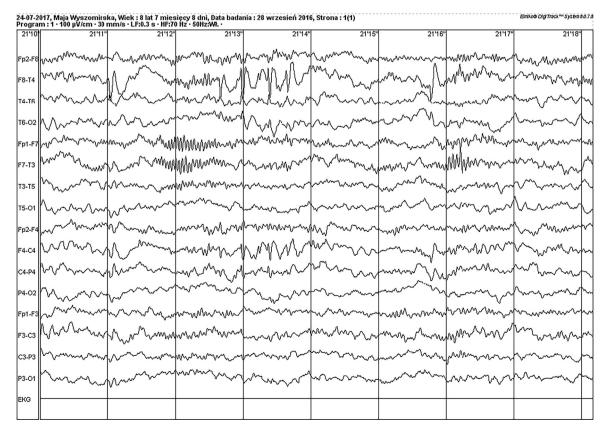

Fig. 7 – Right sided discharges with the phase return over the cantral temporal and central area.

Table 2 – Summary on epileptic encephalopathies.					
	BECTS	CSWS	LKS		
Incidence Age of onset (peak) Clinical symptoms	 8-25% of childhood epilepsies Male to female ratio 3:2 3-15 years (peak 7-10 years) Majority have mild infrequent seizures, 10-20% have only one seizure ever, 20% have frequent seizures, mostly nocturnal (parents and children often do not realize that the child is having seizures) Neuropsychological deficits are visible during the active phase of the disease (i.e. speech sound disorder, reading disorder, linguistic problems) which may affect development and bring educational problems Rarely anxiety, depression No neuroradiological abnormalities, or subtle 	 0.2-0.5% of childhood epilepsies Male to female ratio 3:2 2 months-12 years (peak 4–5 years) Seizures are initial symptoms in 80% of patients, they occur in vast majority of the patients Neuropsychological disturbances are initial symptoms in 20% Decline in intellectual performance happens during the ESES period Rarely psychotic episodes can be present Common neuroradiological abnormalities (33– 50% of the patients), mostly thalamic prenatal/ perinatal injuries (hemorrhagic/ischemic), furthermore unilateral or diffuse atrophy, porencephaly, pachygyria, cortical development 	 Rare (>300 described cases) Male to female ratio 2:1 2-10 years (peak 5-7 years) Seizures are initial symptoms in 60%, they occur in 70-80% of patients, 20-30% do not have seizures at all Aphasia is initial symptom in 40%, acquired childhood aphasia (loss of receptive and later expressive language) in previously normal children who developed age-appropriate speech. The most often is verbal agnosia. Behavioral disturbances are common (50-70%), usually are connected to the language, intellect is unimpaired Rarely acute anxiety can be present No brain lesions or very subtle, volumetric 		
Seizure characteristics	 cortical volume losses in particular areas Sensorimotor symptoms including face unilaterally oropharyngolaryngeal symptoms, speech arrest and hypersalivation. Generalized tonic-clonic seizures sometimes with consequent Todd's hemiparesis. Infrequent nocturnal seizures, and rare daytime 	 disorders, perisylvian polymicrogyria, hydrocephalus Generalized tonic-clonic, simple partial motor, absence or atypical absences, unilateral status, atonic seizures leading to falls Numerous seizures a day, often nocturnal, benign and self-limited 	changes seen in MRI - volume reduction in the temporal cortex • Generalized clonic, simple partial motor, atypical absences, unilateral status, no atonic seizures, subtle seizures (motor or sensory) • Infrequent seizures, often nocturnal, benign and self-limited		
EEG features	seizures, benign and self-limited • Usually normal background activity, rare generalized SWs, central in 30%, low central 70%, centrotemporal focal or multifocal discharges, unilateral or/and bilateral, activated by non-REM sleep	• Usually normal background activity, frequent generalized SWs (SW index >85%) – more or less unilateral or focal, ESES pattern (SW index of 85– 100%), frontotemporal and frontocentral focus of discharges, persisting on three or more recordings over a period of at least 1 month, EEG patterns occurs during night as soon as the patient falls asleep (non-REM)	• Usually normal background activity, rare generalized SWs, mainly temporal, posterotemporal and parietooccipital focus of discharges, paroxysmal EEG abnormalities that increase during sleep (REM) - increase in discharge rate and a wider spread of the paroxysmal activities, pattern may also present features of ESES		
Drug response	 Seizures are easily controlled, some patients may not need the treatment at all Rarely BECTS is resistant for medication Rarely reversible, linguistic, cognitive and behavioral problems during active phase, symptoms are more noticeable when disease starts earlier Prognosis is very good 	 Seizures are easily controlled Carbamazepine, phenytoin and phenobarbital can precipitate CSWS in some children Recovery is possible spontaneously and after treatment (drugs, steroids, IgG, subpial transection) Prognosis is poor after long duration of ESES (>3 years) 	 Seizures are easily controlled Outcome is worse if the deficits emerge earlier than seizures Carbamazepine and phenytoin may aggravate seizures, even lead to ESES Recovery is possible spontaneously and after treatment (drugs, steroids, IgG, subpial transection) After months to years aphasia stabilizes and usually improves before adulthood 		

status epilepticus. These groups of patients need special attention instead of "wait-and-see" strategy [1].

Which drug should be chosen as initial treatment is not easy to determine. According to Pediatric expert consensus survey drugs of first choice are oxcarbazepine and carbamazepine. International League Against Epilepsy (ILAE) recommend carbamazepine and valproic acid [33]. NICE recommends carbamazepine (CBZ), lamotrigine (LTG), levetiracetam (LEV), oxcarbazepine (OXC) and valproic acid (VPA) as a first-line monotherapy [18,19]. In light of the relatively few adverse effects during drug therapy with LEV, many clinicians use it as the first-line medication. International practice diverges widely: Sulthiame (which is said to be deteriorating cognitive functions) is considered as a first-line in Germany, Austria, Japan and Israel. VPA respectively in France, and LEV in USA. Polish recommendations include carbamazepine and lamotrigine as the first-line treatment, and levetiracetam and oxcarbazepine as a second line [34]. Children with bilateral findings on EEG a similar, good response to treatment with either sodium valproate or carbamazepine or oxcarbazepine. However children with unilateral findings on EEG were found to respond better to Carbamazepine or Oxcarbazepine [4].

Whether regular AED treatment overall mitigates or exacerbates the frequent cognitive and attentional comorbidities is still a matter of debates [19]. Seizure-free patients (seizures cessation for at least 12 months) have greater cortical thinning in MR imaging, exhibit higher baseline IQ scores and socioeconomic status (reflected in parental education) when compared to the nonremitted subgroup [21].

6. General conclusion

Knowledge about BECTS is growing in thanks to the efforts of clinicians to assess comorbities of the syndrome. Until recent years management was mostly wait-and-see strategy. Aside from seizures, cognitive and behavioral comorbidities cause substantial impact affecting about 2/3 children with this syndrome. BECTS children can avoid AED, because most of the abnormalities undergo long-lasting remission during adolescence with accompanying EEG improvement. Recent genetic discoveries of BECTS origins bring hope for targeted antiepileptic therapy and improvement of life quality of the patients.

Conflict of interest

None declared.

Acknowledgement and financial support

None declared.

REFERENCES

 Eom T-H, Shin J-Y, Kim Y-H, Chung S-Y, Lee I-G, Kim J-M. Distributed source localization of interictal spikes in benign childhood epilepsy with centrotemporal spikes: a standardized low-resolution brain electromagnetic tomography (sLORETA) study. J Clin Neurosci 2017;38:49–54.

- [2] Parakh M, Katewa V. A review of the not so benign benign childhood epilepsy with centrotemporal spikes. J Neurol Neurophysiol 2015;6:1–4.
- [3] Smith A, Bajomo O, Pal D. Not necessarily benign: rolandic epilepsy. Dev Med Child Neurol 2015;57:1019–26.
- [4] Pavlou E, Gkampeta A, Evangeliou A, Athanasiadou-Pieropoulou F. Benign epilepsy with centro-temporal spikes (BECTS): relationship between unilateral or bilateral localization of interictal stereotyped focal spikes on EEG and the effectiveness of anti-epileptic medication. Hippokratia 2012;16:221–4.
- [5] Liu M, Su X, Shi X, Wu G, Zhang Y, Gao L, et al. Clinical features of benign epilepsy of childhood with centrotemporal spikes in Chinese children. Medicine (Baltimore) 2017;96(4):e5623.
- [6] Luo C, Yang F, Deng J, Zhang Y, Hou C, Hyang Y, et al. Altered functional and effective connectivity in anticorrelated intrinsic networks in children with benign childhood epilepsy with centrotemporal spikes. Medicine (Baltimore) 2016;95. 24(e3831).
- [7] Xiong W, Zhou D. Progress in unraveling the genetic etiology of rolandic epilepsy. Seizure 2017;47:99–104.
- [8] Striano P, Vari M. Todd paralysis in rolandic epilepsy. Pediatric Neurol Briefs 2015;29(7):50.
- [9] Okubo Y, Matsuura M, Asai T, Asai K, Kato M. Epileptiform EEG discharges in healthy children. Prevalence, emotional and behavioral correlates, and genetic influences. Epilepsia 1994;35:832–41.
- [10] Strug L, Clarke T, Chiang T, Chien M, Baskurt Z, Dorfman R, et al. Centrotemporal sharp wave EEG trait in rolandic epilepsy maps to elongator protein complex 4 (ELP4). Eur J Hum Genet 2009;17:1171–81.
- [11] Uliel-SIbony S, Kramer U. Benign childhood epilepsy with Centro-Temporal spikes (BECTSs), electrical status epilepticus (ESES), and academic decline—How aggressive should we be? Epilepsy Behav 2015;44:117–20.
- [12] Panayioutopoulos C, Michael M, Sanders S, Valeta T, Koutroumanidis M. Benign childhood focal epilepsies: assessment of established and newly recognized syndromes. Brain 2008;131:2264–86.
- [13] Louiseau P, Beaussart M. Hereditary factors in partial epilepsy. Epilepsia 1969;10:23–31.
- [14] Neubauer B, Fiedler B, Himmelein B, Kampfer F, Lassker U, Schwabe G, et al. Centrotemporal spikes in families with rolandic epilepsy: linkage to chromosome 15q14. Neurology 1998;51:1608–12.
- [15] Różycka A, Dorszewska J, Jagodziński P. Ion channel dysfunction in pathogenesis of idiopathic epilepsies. Neurol Neurochir Pol 2011;45(1):42–56.
- [16] Bali B, Kull L, Strug L, Clarke T, Murphy P, Akman C. Autosomal dominant inheritance of centrotemporal sharp waves in rolandic epilepsy families. Epilepsia 2007;48 (12):2266–72.
- [17] Addis L, Sproviero W, Thomas S, Caraballo R, Newhouse S, Gomez K, et al. Identification of new risk factors for rolandic epilepsy: CNV at Xp22.31 and alterations at cholinergic synapses. J Med Genet 2018;0:1–10. <u>http://dx.doi.org/</u> <u>10.1136/jmedgenet-2018-105319</u>
- [18] The National Institute for Health and Clinical Excellence. The epilepsies: the diagnosis and management of epilepsies in adults and children in primary and secondary care; 2012. Retrieved from http://www.nice.org.uk/cg137 (2014).
- [19] Scottish Intercollegiate Guidelines Network. The diagnosis and management of the epilepsies in adults and children in primary and secondary care: a national clinical, guideline;

2005. Retrieved from https://www.sign.ac.uk/guideline70 (2014).

- [20] Mellish LC, Dunkley C, Ferrie CD, Pal D. Antiepileptic drug treatment of rolandic epilepsy and Panayioutopoulos syndrome: clinical practice survey and clinical feasibility. Arch Dis Child 2014;100:62–7.
- [21] Garcia-Ramos C, Jackson D, Lin J, Dabbs K, Jones J, Hsu D, et al. Cognition and brain development in children with benign epilepsy with centrotemporal spikes (BECTS). Epilepsia 2015;56(10):1615–22.
- [22] Xiao F, Lei D, An D, Li L, Chen S, Chen F, et al. Functional brain connectome and sensorimotor networks in rolandic epilepsy. Epilepsy Res 2015;113:113–25.
- [23] Casali R, Ramos do Amaral M, Boscariol M, Lorencetti Lunardi L, Mantovani Guerreiro M, Gentile Matas C, et al. Comparison of auditory event-related potentials between children with benign childhood epilepsy with centrotemporal spikes and children with temporal lobe epilepsy. Epilepsy Behav 2016;59:111–6.
- [24] Cavazzuti G, Cappella L, Nalin A. Longitudinal study of epileptiform EEG patterns in normal children. Epilepsia 1980;21:43–55.
- [25] Vegiotti P, Beccaria F, Gatti A, Papalia G, Resi C. Can protrusion of the tongue stop seizures in rolandic epilepsy? Epileptic Disord 1999;1:217–20.
- [26] Camfield C, Camfield P. Rolandic epilepsy has little effect on adult life 30 years later: a population-based study. Neurology 2014;82:1162–6.
- [27] Kramer U, Sai L, Goldberg-Stern H, Zelnik N, Nissenkorn A, Ben-Zeev B. Clinical spectrum and medical treatment of patients with electrical status epilepticus in sleep (ESES). Epilepsia 2009;50:17–24.
- [28] Nieuwenhuis L, Nicolai J. The pathophysiological mechanisms of cognitive and behavioral disturbances in children with Landau–Kleffner syndrome or epilepsy with continuous spike-and-waves during slow-wave sleep. Seizure 2006;15:249–58.
- [29] Holtmann M, Becker K, Kentner-Figura B, Schmidt M. Increased frequency of rolandic spikes in ADHD children. Epilepsia 2003;44:1241–4.
- [30] Kartal A, Aksoy E, Deda G. The effects of risk factors on EEG and seizure in children with ADHD. Acta Neurol Belg 2016;117:169–73.
- [31] Millichap J, Stack C, Millichap J. Frequency of eileptiform discharges in the sleep deprived electroencephalogram in children evaluated for attention-deficits disorders. J Child Neurol 2011;26:6–11.
- [32] Hernandez Vega Y, Smith A, Cockerill H, Tang S, Agirre-Arrizubieta Z, Goyal S, et al. Risk factors for reading disability in rolandic epilepsy families. Epilepsy Behav 2015;53:174–9.
- [33] Wheless J, Clarke D, Carpenter D. Treatment of pediatric epilepsy: expert opinion, 2005. J Child Neurol 2005;20(Suppl. 1):S1–56.
- [34] Steinborn B. Neurologia wieku rozwojowego. Warszawa; 2017.
- [35] Gkampeta A, Fidani L, Clarimón J, Kalinderi K, Katopodi T, Zafeirioud D, et al. Association of brain-derived neurotrophicfactor (BDNF) and elongator proteincomplex 4 (ELP4) polymorphisms with benign epilepsy with centrotemporal spikesin a Greek population. Epilepsy Res 2014;108:1734–9.
- [36] Gkampeta A, Pavlou E. Emerging genetic influences in benign epilepsy with centro-temporal spikes — BECTS. Epilepsy Res 2012;101:197–201.
- [37] Kojic M, Wainwright B. The many faces of elongator in neurodevelopment and disease. Front Mol Neurosci 2016;9:115.
- [38] Naim Panjwani N, Wilson M, Addis L, Crosbie J, Wirrell E, Auvin S, et al. A microRNA-328 binding site in PAX6 is

associated with centrotemporal spikes of rolandic epilepsy. Ann Clin Transl Neurol 2016;3(7):512–22. <u>http://dx.doi.org/</u> 10.1002/acn3.320

- [39] Strug L, Clarke T, Chiang T, Chien M, Baskurt Z, Li W, et al. Centrotemporal sharp wave EEG trait in rolandic epilepsy maps to elongator protein complex 4 (ELP4). Eur J Hum Genet 2009;17:1171–81.
- [40] Addis L, Ahn J, Dobson R, Dixit A, Ogilvie C, Pinto D, et al. Microdeletions of ELP4 are associated with language impairment, autism spectrum disorder, and mental retardation. Hum Mutat 2015;36:842–50.
- [41] Fainberg N, Harper A, Tchapyjnikov D, Mikati M. Response to immunotherapy in a patient with Landau–Kleffner syndrome and GRIN2A mutation. Epileptic Disord 2016;18:97–100.
- [42] Addis L, Virdee J, Vidler L, Collier D, Pal D, Ursu D. Epilepsyassociated GRIN2A mutations reduce NMDA receptor trafficking and agonist potency – molecular profiling and functional Rescue. Sci Rep 2017;7:66.
- [43] Scheffer I, Jones L, Pozzebon M, Howell R, Saling M, Berkovic S. Autosomal dominant rolandic epilepsy and speech dyspraxia: a new syndrome with anticipation. Ann Neurol 1995;38:633–42.
- [44] von Stulpnagel C, Ensslen M, Møller R, Pal D, Masnada S, Veggiotti P, et al. Epilepsy in patients with GRIN2A alterations: genetics, neurodevelopment, epileptic phenotype and response to anticonvulsive drugs. Eur J Paediatr Neurol 2017;21:530–41.
- [45] Pierson T, Yuan H, Marsh E, Fuentes-Fajardo K, Adams D, Markello T, et al. GRIN2A mutation and early-onset epileptic encephalopathy: personalized therapy with memantine. Ann Clin Transl Neurol 2014;1:190–8.
- [46] Lemke J, Lal D, Reinthaler E, Steiner I, Nothnagel M, Alber M, et al. Mutations in GRIN2A cause idiopathic focal epilepsy with rolandic spikes. Nat Genet 2013;45:1067–72.
- [47] Singh N, Charlier C, Stauffer D, DuPont B, Leach R, Melis R, et al. A novel potassium channel gene KCNQ2, is mutated in an inherited epilepsy of newborns. Nat Genet 1998;18:25– 9.
- [48] Charlier C, Singh N, Ryan S, Lewis T, Reus B, Leach R, et al. A pore mutation in a novel KQT-like potassium channel gene in an idiopathic epilepsy family. Nat Genet 1998;18: 53–55.
- [49] Borgatti R, Zucca C, Cavallini A, Ferrario M, Panzeri C, Castaldo P, et al. A novel mutation in KCNQ2 associated with BFNC, drug resistant epilepsy, and mental retardation. Neurology 2004;63:57–65.
- [50] Kim H-J, Jeong M-H, Kim K-R, Jung C-J, Lee S-Y, Kim H, et al. Protein arginine methylation facilitates KCNQ channel-PIP2 interaction leading to seizure suppression. eLife 2016;5: e17159. <u>http://dx.doi.org/10.7554/eLife.17159</u>
- [51] Ishii A, Miyajima T, Kurahashi H, Wang J-W, Yasumoto S, Kaneko S, et al. KCNQ2 abnormality in BECTS: benign childhood epilepsy with centrotemporal spikes following benign neonatal seizures resulting from a mutation of KCNQ2. Epilepsy Res 2012;102:122–5.
- [52] Kumar M, Reed N, Liu R, Aizenman E, Wipf P, Tzounopoulos T. Synthesis and evaluation of potent KCNQ2/3-specific channel activators. Mol Pharmacol 2016;89:667–77.
- [53] Niday Z, Hawkins V, Soh H, Mulkey D, Tzingounis A. Epilepsy-associated KCNQ2 channels regulate multiple intrinsic properties of layer 2/3 pyramidal neurons. J Neurosci 2017;37:576–86.
- [54] Wang A, Yang R, Kurata H. Sequence determinants of subtype-specific actions of KCNQ channel openers. J Physiol 2017;595:663–76.
- [55] Ihara Y, Tomonoh Y, Deshimaru M, Zhang B, Uchida T, Ishii A, et al. Retigabine, a Kv7.2/Kv7.3-Channel opener, attenuates drug-induced seizures in knock-in mice

harboring Kcnq2 mutations. PLoS One 2016;11:e0150095. http://dx.doi.org/10.1371/journal.pone.0150095

- [56] Zhou X, Zhuang F, Li H, Zheng K, Hong Z, Feng W, et al. Calmodulin regulates KCNQ2 function in epilepsy. Am J Transl Res 2016;8:5610–8.
- [57] Ishikawa K, Nagase T, Suyama M, Miyajima N, Tanaka A, Kotani H, et al. Prediction of the coding sequences of unidentified human genes X. The complete sequences of 100 new cDNA clones from brain which can code for large proteins in vitro. DNA Res 1998;5:169–76.
- [58] Dibbens L, de Vries B, Donatello S, Heron S, Hodgson B, Chintawar S, et al. Mutations in DEPDC5 cause familial focal epilepsy with variable foci. Nat Genet 2013;45:546–51.
- [59] Carvill G, Crompton D, Regan B, McMahon M, Saykally J, Zemel J, et al. Epileptic spasms are a feature of DEPDC5 H mTORopathy. Neurol Genet 2015;1:e17. <u>http://dx.doi.org/</u> <u>10.1212/NX.G.00000000000016</u>
- [60] Ribierre T, Baulac S. mTOR pathway in familial focal epilepsies. Oncotarget 2017;8:5674–5.
- [61] Lal D, Reinthaler E, Schubert J, Muhle H, Riesch E, Kluger G, et al. DEPDC5 mutations in genetic focal epilepsies of childhood. Ann Neurol 2014;75:788–92.
- [62] Martin C, Duvall J, Ilkin Y, Simon J, Arreaza M, Wilkes K, et al. Cytogenetic and molecular characterization of A2BP1/ FOX1 as a candidate gene for autism. Am J Med Genet 2007;144B:869–76.
- [63] Hartz P. Personal communication. Baltimore, MD. 6/22/2016.
- [64] Gehman L, Stoilov P, Maguire J, Damianov A, Lin C-H, Shiue L, et al. The splicing regulator Rbfox1 (A2BP1) controls neuronal excitation in the mammalian brain. Nat Genet 2011;43:706–11. <u>http://dx.doi.org/10.1038/ng.841</u>
- [65] Wang H-Y, Hsieh P-F, Huang D-F, Chin P-S, Chou C-H, Tung C-C, et al. RBFOX3/NeuN is required for hippocampal circuit

balance and function. Sci Rep 2015;5:17383 [Electronic article].

- [66] Lal D, Reinthaler E, Altmuller J, Toliat M, Thiele H, Nurnberg P, et al. RBFOX1 and RBFOX3 mutations in rolandic epilepsy. PLoS One 2013;8:e73323. <u>http://dx.doi.org/10.1371/journal.</u> <u>pone.0073323</u>
- [67] Bhalla K, Phillips H, Crawford J, McKenzie O, Mulley J, Eyre H, et al. The de novo chromosome 16 translocations of two patients with abnormal phenotypes (mental retardation and epilepsy) disrupt the A2BP1 gene. J Hum Genet 2004;49:308–11.
- [68] Warrington J, Bailey S, Armstrong E, Aprelikova O, Alitalo K, Dolganov G, et al. A radiation hybrid map of 18 growth factor, growth factor receptor, hormone receptor, or neurotransmitter receptor genes on the distal region of the long arm of chromosome 5. Genomics 1992;13:803–8.
- [69] Wallace R, Marini C, Petrou S, Harkin L, Bowser D, Panchal R, et al. Mutant GABA(A) receptor gamma-2-subunit in childhood absence epilepsy and febrile seizures. Nat Genet 2001;28:49–52.
- [70] Baulac S, Huberfeld G, Gourfinkel-An I, Mitropoulou G, Beranger A, Prud'homme J-F, et al. First genetic evidence of GABA(A) receptor dysfunction in epilepsy: a mutation in the gamma-2-subunit gene. Nat Genet 2001;28:46–8.
- [71] Kucken A, Wagner D, Ward P, Teissere J, Boileau A, Czajkowski C. Identification of benzodiazepine binding site residues in the gamma-2 subunit of the gammaaminobutyric acid(A) receptor. Mol Pharmol 2000;57:932–9.
- [72] Jaiswal M, Keros S, Zhao M, Inan M, Schwartz T, Anderson S, et al. Reduction in focal ictal activity following transplantation of MGE interneurons requires expression of the GABAA receptor a4 subunit. Front Cell Neurosci 2015;9:127. <u>http://dx.doi.org/10.3389/fncel.2015.00127</u>