

# Evaluation of neuroendocrine tumors with $^{99m}\text{Tc}$ -EDDA/HYNIC TOC

Vera Artiko<sup>1</sup>, Aida Afgan<sup>2</sup>, Jelena Petrović<sup>3</sup>, Branislava Radović<sup>2</sup>, Nebojša Petrović<sup>1</sup>, Marina Vlaković<sup>4</sup>, Dragana Šobić-Šaranović<sup>1</sup>, Vladimir Obradović<sup>1</sup>

<sup>1</sup>Center for Nuclear Medicine Clinical Center of Serbia, Faculty of Medicine University of Belgrade

<sup>2</sup>Center for Nuclear Medicine Clinical Center of Serbia

<sup>3</sup>Clinical Center of Serbia

<sup>4</sup>Center for Nuclear Medicine Clinical Center Niš, Faculty of Medicine University of Niš

[Received 23 VII 2016; Accepted 27 VII 2016]

## Abstract

**BACKGROUND:** This paper is the short review of our preliminary results obtained with  $^{99m}\text{Tc}$ -EDDA/HYNIC-TOC.

**MATERIAL AND METHODS:** The total of 495 patients with different neuroendocrine tumors were investigated during last few years.

**RESULTS:** There have been 334 true positive (TP), 73 true negative (TN), 6 false positive (FP) and 82 false negative findings (FN). Diagnosis was made according to SPECT findings in 122 patients (25%). The mean T/NT ratio for TP cases was significantly higher ( $p < 0.01$ ) on SPECT ( $3.12 \pm 1.13$ ) than on whole body scan ( $2.2 \pm 0.75$ ). According to our results, overall sensitivity of the method is 80%, specificity 92%, positive predictive value 98%, negative predictive value 47% and accuracy 82%. Fifteen TP patients underwent therapy with  $^{90}\text{Y}$ -DOTATATE.

**CONCLUSION:** Scintigraphy of neuroendocrine tumors with  $^{99m}\text{Tc}$ -Tektrotyd is a useful method for diagnosis, staging and follow up of the patients suspected to have neuroendocrine tumors. SPECT had important role in diagnosis. It is also helpful in the appropriate choice of the therapy, including the peptide receptor radionuclide therapy. In the absence of  $^{68}\text{Ga}$ -labeled peptides and PET/CT, the special emphasize should be given to application of SPECT/CT as well as to the radioguided surgery.

**KEY words:** scintigraphy,  $^{99m}\text{Tc}$ -EDDA/HYNIC-TOC, NET, SPECT

Nucl Med Rev 2016; 19, 2: 99–103

## Introduction

Neuroendocrine tumors (NETs) are rare tumors originating from neural crest, and can be localized in different organs. They are slowly growing and therefore not easy to detect. The first line diagnosis is made by laboratory analysis and radiological (anatomic) imaging modalities such as ultrasonography (US), computerized tomography (CT), magnetic resonance imaging (MRI) and angiography. The presence of neuroamine uptake mechanisms and/or peptide receptors at the cell membrane of these tumors allow clinical use of specific radiopharmaceuticals for imaging and therapy (theranostics) [1]. Thus, radiolabeled metaiodobenzylguanidine ( $^{131}\text{I}$ -MIBG,  $^{123}\text{I}$ -MIBG) have been used to detect catecholamine-secreting tumors, while technetium ( $^{99m}\text{Tc}$ )-labeled pentavalent dimercaptosuccinic acid (DMSA-V), sestamibi (MIBI) or

tetrofosmin are used only for diagnosis of medullary thyroid cancer. The fact that the majority of NETs express somatostatin receptors provided a possibility for development of various radiolabeled somatostatin analogs for their diagnosis and therapy.

The first in vivo studies were performed with the radioiodinated ( $^{123}\text{I}$ ) derivative of octreotide [2] but had drawbacks such as the high price, unavailability of  $^{123}\text{I}$ , time consuming and demanding preparation and predominantly biliary excretion obscuring intra-abdominal tumors. In order to overcome these disadvantages,  $^{111}\text{In}$ -DTPA-D-Phe1-octreotide was developed [3] with a high affinity for somatostatin receptors, easy labeling and predominant elimination by the kidneys. Although  $^{111}\text{In}$  pentetreotide was proved to be reliable for the detection of NETs, the potential clinical advantage of  $^{99m}\text{Tc}$  labeling in comparison to labeling with  $^{111}\text{In}$ , led to development of  $^{99m}\text{Tc}$ -labeled somatostatin analogs.  $^{99m}\text{Tc}$  is not expensive and easily available on site. Physical characteristics of  $^{99m}\text{Tc}$  are more suitable for imaging with gamma camera, leading to the lower radiation burden to the patient allowing the better image quality with lower radiation doses.  $^{99m}\text{Tc}$ -EDDA/HYNIC-TOC (Tektrotyd) is a radiopharmaceutical indicated for diagnosis of tumors with overexpression of somatostatin receptors (especially subtype 2,  $\text{sstr}_2$ ). This paper is a short review of our preliminary results obtained with this radiopharmaceutical.

Correspondence to: prof. Vera Artiko  
Faculty of Medicine University of Belgrade  
Center for Nuclear Medicine, Clinical Center of Serbia  
Visegradska 26, 11 000 Belgrade  
Tel: +381 11 3615641; Fax: +381 11 3615641  
e-mail: vera.artiko@gmail.com

## Material and methods

During last few years, in our Center, somatostatin receptor scintigraphy was performed in 495 patients (281 women and 214 men, mean age  $52.3 \pm 16.5$  years). Indications were: detection and localization of NETs, staging, determination of the sstr status of tumor lesions and follow-up. NET diagnosis were different: medullary thyroid carcinomas (48), lung (50), mediastinal (12), ovarian (6), kidney (4), hypophysis (10), brain (5), breast (7), paraganglioma (12), parathyroid (1), pheochromocytoma (7), NET of unknown origin (95), pancreatic (97), gastric (32), colorectal (21), small bowel (71), carcinoid of appendix (10), liver (7).

Scintigraphy of the whole body was performed 2h and 24h after i.v. administration of 740 MBq  $^{99m}\text{Tc}$ -Tektrotyd, Polatom. Investigation was followed by SPECT of particular region. It was performed using 360° orbit, step and shoot mode, at 30 sec per view. The acquired data were collected in a 128 x 128 computer matrix and reconstructed using filtered back-projections with a Butterworth filter (cut-off 0.6 cycles/pixel, order 5) and iterative reconstruction. If necessary, the study was supplemented with liver/spleen radiocolloid and/or bone diphosphonate scintigraphy. Before study therapy with somatostatin analogs was withdrawn, mild laxatives were introduced, patients were fasting and were well hydrated. The study was performed with ECAM gamma camera and computer (ESOFT), using high resolution collimator and one photopeak activity ( $140\text{keV} \pm 20\%$ ).

Whole body and SPECT images were first evaluated visually by two experienced nuclear medicine physicians. Visual appearance of an increased focal uptake of tracer in the suspected tumor site was considered a positive finding. Subsequent semiquantitative analysis was limited to cases with positive findings to compare the tumor uptake of radiopharmaceutical to non tumor tissue in NETs on SPECT and whole body imaging. For that purpose, tumor to non/tumor (T/NT) ratio was calculated after drawing the region of interest around the lesion and at the corresponding contralateral area on both whole body and SPECT images.

Other imaging techniques were also applied and analysed in individual cases (US, MRI, CT, scintigraphy with  $^{99m}\text{Tc}$ (V)-DMSA,  $^{131}\text{I}$ -MIBG,  $^{99m}\text{Tc}$ -MDP,  $^{111}\text{In}$ -DTPA-octreotide,  $^{99m}\text{Tc}$ -Sn colloid) as well as laboratory analysis.

## Results

There have been 334 true positive (TP), 73 true negative (TN), 6 false positive (FP) and 82 false negative findings (FN) (Table 1). Diagnosis was made according to SPECT findings in 122 patients (25%). The mean T/NT ratio for TP cases was significantly higher ( $p < 0.01$ ) on SPECT ( $3.12 \pm 1.13$ ) than on whole body scan ( $2.2 \pm 0.75$ ). According to our results, overall sensitivity of the method is 80%, specificity 92%, positive predictive value 98%, negative predictive value 47% and accuracy 82%. Some of the typical results are presented on Figures 1–4. Fifteen TP patients underwent therapy with  $^{90}\text{Y}$ -DOTATATE (Figure 5).

## Discussion

Our results proved high sensitivity, specificity, accuracy, as well as positive predictive value. The additional value of SPECT is con-



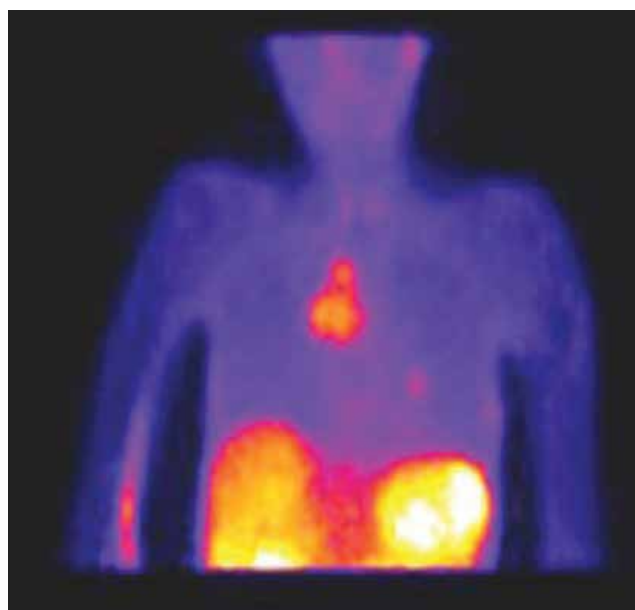

**Figure 1.** Lung carcinoid. Scintigraphy with  $^{99m}\text{Tc}$ -Tektrotyd

**Table 1.** Findings of somatostatin receptor scintigraphy in various NETs

Diagnosis	Medullary thyroid carcinoma	Lung NET	Mediastinal NET	Ovarian NET	Kidney NET	Hypophysis NET	Brain NET	Breast NET	Paraganglioma	Parathyroid NET	Pheochromocytoma	NET of unknown origin	Pancreatic NET	Gastric NET	Colorectal NET	Small bowel NET	Carcinoid of appendix	Liver NET	SUM
TP	38	37	11	1	3	6	4	5	7	1	5	80	61	6	12	45	5	7	334
TN	3	6	1	1	1	1	1	1	4	0	1	2	15	8	5	18	5	0	73
FP	0	1	0	0	0	1	0	0	0	0	0	0	0	1	2	1	0	0	6
FN	7	6	0	4	0	2	0	1	1	0	1	13	21	17	2	7	0	0	82
SUM	48	50	12	6	4	10	5	7	12	1	7	95	97	32	21	71	10	7	495

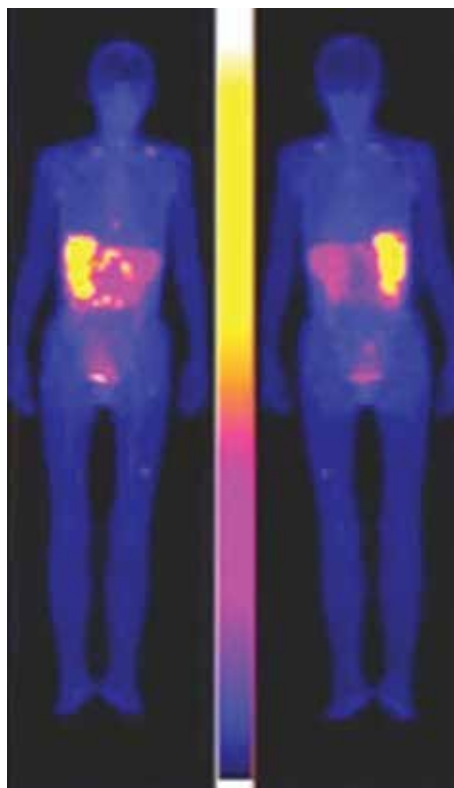

**Figure 2.** Bone, liver and lung metastases of NET of unknown origin. Scintigraphy with  $^{99m}\text{Tc}$ -Tektrotyd

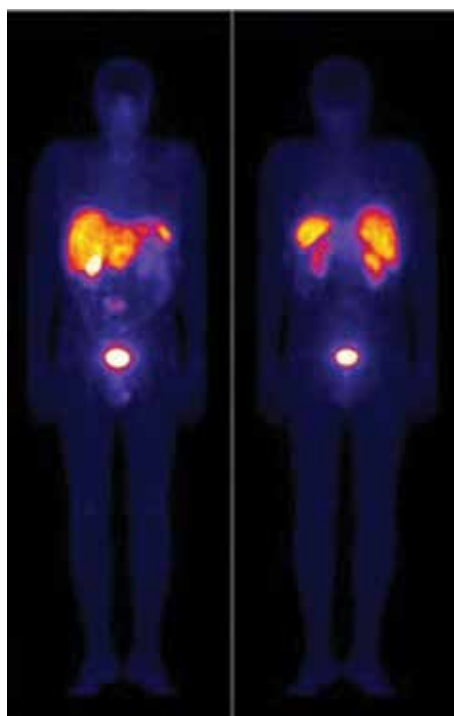

**Figure 3.** Ileal carcinoid with liver metastases. Scintigraphy with  $^{99m}\text{Tc}$ -Tektrotyd

firmed in 25% of patients as well as estimation of T/NT ratio. In FP patients, mainly inflammation was confirmed, as well as physiological uptake of radiopharmaceutical increased on particular foci because



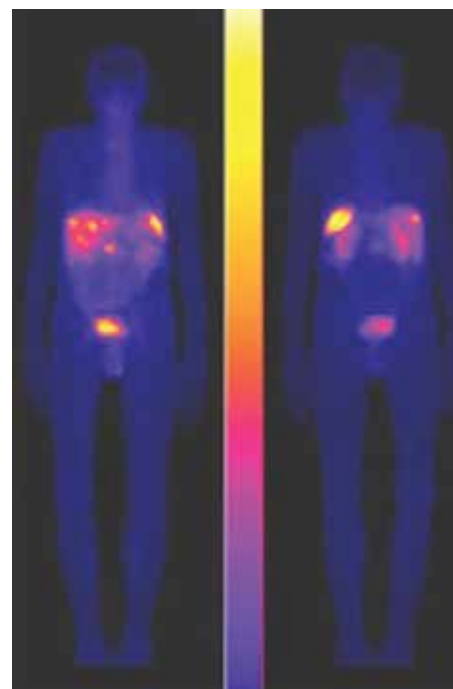

**Figure 4.** Pancreatic NET with liver metastases. Scintigraphy with  $^{99m}\text{Tc}$ -Tektrotyd



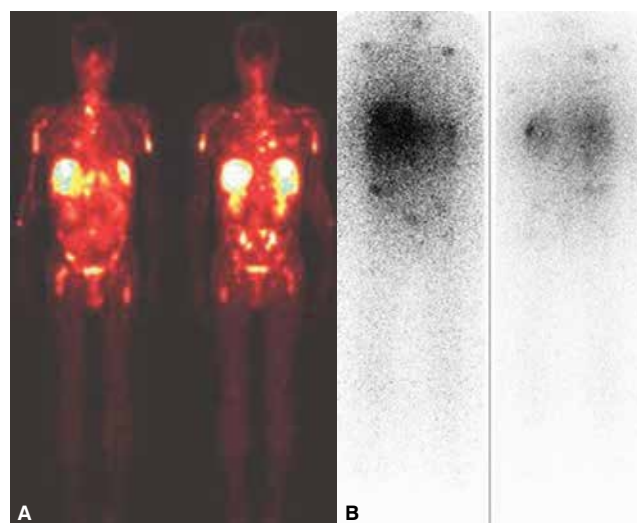

**Figure 5.** Multiple metastases in bones, lung, liver. **A.** scintigraphy with  $^{99m}\text{Tc}$ -Tektrotyd; **B.** therapy with  $^{90}\text{Y}$ -DOTA TATE

of previous surgery. In patients with FN findings, the cause were particular histological tumor characteristics (mainly low differentiated tumors, dedifferentiated tumors...) or very small lesions. They were mainly confirmed with other nuclear medicine and other (morphological) methods. Correlation of results of  $^{99m}\text{Tc}$ -EDDA/HYNIC-TOC scintigraphy with results of other imaging methods, as well as with laboratory analysis and clinical parameters will be evaluated further.

Our previous results [4] mainly in patients with NET of unknown origin or digestive NETs showed sensitivity 87%, specificity 86%, positive predictive value 95% negative predictive value 67% and accuracy 87%. Our previous results in lung lesions [5, 6] showed

87–88% sensitivity, 84–85% specificity, and 86–88% accuracy. This investigation has been reported to be useful method for the detection of NET of different origin and localization, the results were similar to those obtained with  $^{111}\text{In}$ -pentetreotide as well as reliable for the appropriate choice of therapy [7–15].

Results of other authors are similar. Thus, Gabriel et al. [16] in GEP tumors obtained sensitivity of 80%, specificity of 94.4% and accuracy of 82.9%, and recommended it as an accurate procedure. They [17] revealed a higher sensitivity of this pharmaceutical compared with  $^{111}\text{In}$ -Octreotide.

The recent investigations evaluated the potential of using this radiopharmaceutical for the imaging of a wide range of primary and metastatic tumors like hepatocellular carcinomas [20], pituitary adenomas, meningiomas [18] liposarcoma, carcinoids, breast carcinoma, and lung cancer, as well as the metastases of malignant melanomas, pheochromocytoma, prostate cancer, leiomyosarcoma, pancreatic carcinoma ectopically secreting adrenocorticotrophic hormone, carcinoid of the thymus, mesenchymal tumors, parathyroid hyperplasia etc. [19–22].

Some other somatostatin analogs, very similar to  $^{99\text{m}}\text{Tc}$ -EDDA/HYNIC TOC have been recently investigated and recommended for clinical use [23–30]. Some of them are:  $^{99\text{m}}\text{Tc}$ -EDDA-tricine-HYNIC-NATE,  $^{99\text{m}}\text{Tc}$ -EDDA/HYNIC-octreotate,  $^{99\text{m}}\text{Tc}$  (HYNIC-OC, HYNIC-TOC and HYNIC-TATE) and  $^{111}\text{In}$  (DTPA-OC and DOTA-TATE),  $^{99\text{m}}\text{Tc}$ -demotate,  $^{99\text{m}}\text{Tc}$ -P829. Introduction of hybrid systems (SPECT/CT, SPECT/MRI), additionally contributed to the accuracy and clinical validity of this method [31, 32]. A step forward was also made with [33, 34] the potential use of radio-guided surgery.

$^{18}\text{F}$ -FDG PET/CT can be used for detecting of low differentiated or heterogenous tumors [35]. However, other positron emitting radionuclides are recommended such as  $^{18}\text{F}$ -fluorodopamine, and, the most widely used,  $^{68}\text{Ga}$ -labeled peptides. In spite of superior resolution, short imaging time and imaging whole body in three dimensions, the price and availability of use of this pharmaceuticals still do not allow wide application [36, 37].

## Conclusion

Our results show that scintigraphy of neuroendocrine tumors with  $^{99\text{m}}\text{Tc}$ -Tektrotyd is a useful method for diagnosis, staging and follow up of the patients suspected to have neuroendocrine tumors. SPECT had important role in diagnosis. It is also helpful in the appropriate choice and monitoring of the therapy, including the radionuclide one. In the absence of  $^{68}\text{Ga}$ -labeled peptides and PET/CT, the special emphasize should be given to application of SPECT/CT as well as to the radioguided surgery. Correlation of results  $^{99\text{m}}\text{Tc}$ -EDDA/HYNIC-TOC scintigraphy with results of other imaging methods, as well as with laboratory analysis and clinical parameters will be evaluated further.

## Acknowledgements

The study was performed owing to grant Ministry of Science of Serbia number 175018; The majority patients were investigated in cooperation with Clinic for Endocrinology and Metabolism, Clinical Center of Serbia

## References

- Rufini V, Calcagni ML, Baum RP. Imaging of neuroendocrine tumors. *Semin Nucl Med* 2006; 36: 228–247.
- Lamberts SWJ, Reubi J-C, Krenning EP. Validation of somatostatin receptor scintigraphy in the localization of neuroendocrine tumors. *Acta Oncologica* 1993; 32: 167–170.
- Bakker WH, Albert R, Bruns C et al. [ $^{111}\text{In}$ -DTPA-D-Phe1]-octreotide, a potential radiopharmaceutical for imaging of somatostatin receptor-positive tumors: synthesis, radiolabeling and in vitro validation. *Life Sci* 1991; 49: 1583–1591.
- Artiko V, Sobic-Saranovic D, Pavlovic S et al. The clinical value of scintigraphy of neuroendocrine tumors using ( $^{99\text{m}}\text{Tc}$ )-HYNIC-TOC. *J BUON* 2012; 17: 537–542.
- Pavlovic S, Artiko V, Sobic-Saranovic D et al. The utility of  $^{99\text{m}}\text{Tc}$ -EDDA/HYNIC-TOC scintigraphy for assessment of lung lesions in patients with neuroendocrine tumors. *Neoplasma* 2010; 57: 68–73.
- Sobic-Saranovic DP, Pavlovic SV, Artiko VM et al. The utility of two somatostatin analog radiopharmaceuticals in assessment of radiologically indeterminate pulmonary lesions. *Clin Nucl Med* 2012; 37: 14–20.
- Vlajkovic MZ, Rajic MP, Stevic ML et al. The role of Tc- $^{99\text{m}}$ -Tektrotyd somatostatin receptor scintigraphy in carcinoid tumor patients management. *Eur J Nucl Med Mol Imaging* 2010; 37: S440–S440.
- Artiko V, Novosel S, Petrovic N et al. Detection of Neuroendocrine Tumors with Tc- $^{99\text{m}}$ -Tektrotyd. *Eur J Nucl Med Mol Imaging* 2009; 36: S299–S299.
- Sobic-Saranovic D, Bojic LJ, Pavlovic S et al.  $^{99\text{m}}\text{Tc}$ -EDDA/HYNIC-TOC and  $^{99\text{m}}\text{Tc}$ -Depreotide in assessment of solitary lung lesions. *Eur J Nucl Med Mol Imaging* 2009; 36: S461–S461.
- Obradovic V, Artiko V, Novosel S et al. Therapy of Neuroendocrine Tumors with Y-90-DOTA-TATE. *Eur J Nucl Med Mol Imaging* 2009; 36: S417–S418.
- Artiko V, Novosel S, Petrovic N et al. Imaging of Neuroendocrine Tumors using In-111 Pentetreotide (Meeting Abstract). *Eur J Nucl Med Mol Imaging* 2009; 36: S445–S446.
- Pavlovic S, Sobic-Saranovic D, Artiko V et al. Usefulness of  $^{99\text{m}}\text{Tc}$ -Tektrotyd in evaluation of lung lesions. *Eur J Nucl Med Mol Imaging* 2008; 35: S283–S283.
- Artiko V, Obradovic V, Petrovic N et al. Detection of Neuroendocrine Tumors in the Lungs Using Tc- $^{99\text{m}}$  Tektrotyd (Meeting Abstract). *Eur J Nucl Med Mol Imaging* 2008; 35: S361–S362.
- Obradovic V, Artiko V, Petrovic N et al. Radionuclide Detection of Neuroendocrine Tumors Using In-111 Pentetreotide. *Anticancer Res* 2008; 28: 495.
- Artiko V, Obradovic V, Petrovic N et al. Scintigraphy with Tc- $^{99\text{m}}$ -Tektrotyd In The Detection of Neuroendocrine Tumors. *Anticancer Res* 2008; 28: 30.
- Gabriel M, Muehllechner P, Decristoforo C et al.  $^{99\text{m}}\text{Tc}$ -EDDA/HYNIC-Tyr(3)-octreotide for staging and follow-up of patients with neuroendocrine gastro-entero-pancreatic tumors. *Q J Nucl Med Mol Imaging* 2005; 49: 237–244.
- Gabriel M, Decristoforo C, Donnemiller E et al. An inpatient comparison of  $^{99\text{m}}\text{Tc}$ -EDDA/HYNIC-TOC with  $^{111}\text{In}$ -DTPA-octreotide for diagnosis of somatostatin receptor-expressing tumors. *J Nucl Med* 2003; 44: 708–716.
- Li Y, Si JM, Zhang J et al. Somatostatin receptor subtype 2-mediated scintigraphy and localization using ( $^{99\text{m}}\text{Tc}$ )-HYNIC-Tyr(3)-octreotide in human hepatocellular carcinoma-bearing nude mice. *World J Gastroenterol* 2005; 11: 3953–3957.
- Wang S, Yang W, Deng J, Zhang J, Ma F, Wang J. Correlation between  $^{99\text{m}}\text{Tc}$ -HYNIC-octreotide SPECT/CT somatostatin receptor scintigraphy and pathological grading of meningioma. *J Neurooncol* 2013; 113: 519–526.
- Plachcinska A, Mikolajczak R, Maecke H et al. Clinical usefulness of  $^{99\text{m}}\text{Tc}$ -EDDA/HYNIC-TOC scintigraphy in oncological diagnostics: a pilot study. *Cancer Biother Radiopharm* 2004; 19: 261–270.

21. Plachcińska A, Mikolajczak R, Maecke HR et al. Clinical usefulness of  $^{99m}\text{Tc}$ -EDDA/HYNIC-TOC scintigraphy in oncological diagnostics: a preliminary communication. *Eur J Nucl Med Mol Imaging* 2003; 30: 1402–1406.
22. Jing H, Li F, Zhong D, Zhuang H.  $^{99m}\text{Tc}$ -HYNIC-TOC ( $^{99m}\text{Tc}$ -hydrazinonicotinyl-Tyr3-octreotide) scintigraphy identifying two separate causative tumors in a patient with tumor-induced osteomalacia (TIO). *Clin Nucl Med* 2013; 38: 664–667.
23. Niu N, Mao X, Jing H, Li F. Parathyroid hyperplasia shown on ( $^{99m}\text{Tc}$ ) Tc-HYNIC-TOC scan. *Clin Nucl Med* 2013; 38: 294–296.
24. Gabriel M, Hausler F, Bale R et al. Image fusion analysis of ( $^{99m}\text{Tc}$ )-HYNIC-Tyr(3)-octreotide SPECT and diagnostic CT using an immobilisation device with external markers in patients with endocrine tumours. *Eur J Nucl Med Mol Imaging* 2005; 32: 1440–1451.
25. Li F, Chen LB, Jing HL, Du YR, Chen F. Preliminary clinical application of  $^{99m}\text{Tc}$ -HYNIC-TOC imaging in somatostatin receptor-positive tumors. *Zhongguo Yi Xue Ke Xue Yuan Xue Bao* 2003; 25: 563–566.
26. Gandomkar M, Najafi R, Shafiei M, Mazidi M, Ebrahimi SE. Preclinical evaluation of [ $^{99m}\text{Tc}$ ]/EDDA/tricine/HYNIC0, 1-NaI3, Thr8]-octreotide as a new analogue in the detection of somatostatin-receptor-positive tumors. *Nucl Med. Biol* 2007; 34: 651–657.
27. Hubalewska-Dydejczyk A, Fröss-Baron K, Gólkowski F, Sowa-Staszczak A, Mikolajczak R, Huszno B.  $^{99m}\text{Tc}$ -EDDA/HYNIC-octreotide in detection of atypical bronchial carcinoid. *Exp Clin Endocrinol Diabetes* 2007; 115: 47–49.
28. Hubalewska-Dydejczyk A, Fröss-Baron K, Mikolajczak R et al.  $^{99m}\text{Tc}$ -EDDA/HYNIC-octreotide scintigraphy, an efficient method for the detection and staging of carcinoid tumours: results of 3 years' experience. *Eur J Nucl Med Mol Imaging* 2006; 33: 1123–1133.
29. Storch D, Béhé M, Walter MA et al. Evaluation of [ $^{99m}\text{Tc}$ ]/EDDA/HYNIC0] octreotide derivatives compared with [ $^{111}\text{In}$ ]-DOTA0, Tyr3, Thr8] octreotide and [ $^{111}\text{In}$ ]-DTPA0] octreotide: does tumor or pancreas uptake correlate with the rate of internalization? *J Nucl Med* 2005; 46: 1561–1569.
30. Gabriel M, Decristoforo C, Maina T et al.  $^{99m}\text{Tc}$ -N4-[Tyr3]Octreotate Versus  $^{99m}\text{Tc}$ -EDDA/HYNIC-[Tyr3]Octreotide: an inpatient comparison of two novel Technetium- $^{99m}$  labeled tracers for somatostatin receptor scintigraphy. *Cancer Biother Radiopharm* 2004; 19: 73–79.
31. Zandieh S, Gambini JP, Haller J, Rodrigues M.  $^{99m}\text{Tc}$ -tektrotyd SPECT/MRI in the diagnosis of a gastroenteropancreatic neuroendocrine tumor. *Clin Nucl Med* 2012; 37: e84–85.
32. Yamaga LY, Neto GC, da Cunha ML et al.  $^{99m}\text{Tc}$ -HYNIC-TOC increased uptake can mimic malignancy in the pancreas uncinate process at somatostatin receptor SPECT/CT. *Radiol Med* 2016; 121: 225–228.
33. Hodolic M, Fettich J, Rubello D. Influence of tumour size and uptake of  $^{99m}\text{Tc}$ -octreotide on radio-guided surgery for neuroendocrine tumors. *Minerva Endocrinol* 2009; 34: 89–96.
34. Hubalewska-Dydejczyk A, Kulig J, Szybinski P et al. Radio-guided surgery with the use of [ $^{99m}\text{Tc}$ -EDDA/HYNIC]octreotate in intra-operative detection of neuroendocrine tumours of the gastrointestinal tract. *Eur J Nucl Med Mol Imaging* 2007; 34: 1545–1555.
35. Basu S, Abhyankar A. The use of  $^{99m}\text{Tc}$ -HYNIC-TOC and  $^{18}\text{F}$ -FDG PET/CT in the evaluation of duodenal neuroendocrine tumor with atypical and extensive metastasis responding dramatically to a single fraction of PRRT with  $^{177}\text{Lu}$ -DOTATATE. *J Nucl Med Technol* 2014; 42: 296–298.
36. Nanni C, Fantini L, Nicolini S, Fanti S. Non FDG. PET. *Clin Radiol* 2010; 65: 536–548.
37. Kratochwil C, Giesel FL, López-Benítez R et al. Intraindividual comparison of selective arterial versus venous  $^{68}\text{Ga}$ -DOTATOC PET/CT in patients with gastroenteropancreatic neuroendocrine tumors. *Clin Cancer Res* 2010; 16: 2899–2905.