

# Regional cerebral blood flow abnormalities in an epileptic boxer dog

Piotr Lass<sup>1</sup>, Jacek Teodorczyk<sup>1</sup>, Marcin Krzemiński<sup>2</sup>

<sup>1</sup>Department of Nuclear Medicine, Medical University, Gdańsk, Poland

<sup>2</sup>Veterinary Hospital Łąkowa, Gdańsk, Poland

[Received 18 IV 2006; Accepted 17 V 2006]

A 6-year-old boxer dog was presented for rCBF SPECT scanning due to epileptic seizures. The epilepsy was presented as frequent convulsions with a total loss of consciousness. Also, episodes of epileptic state refractory to phenobarbital treatment were found.

rCBF SPECT scanning was performed using a triple-head gamma-camera Multiispect-3 (Siemens, Erlangen, Germany) 60 min. after i.v. application of <sup>99m</sup>Tc-ECD (FAM, Łódź, Poland) of activity 370 MBq shortly after an epileptic seizure. rCBF scanning showed a sharply delineated area of hypoperfusion in the left temporal and frontal area, asymmetry index 58% (arrow), and a second smaller hypoperfused area in the right temporoparietal areas (Figures 1 and 2). Anamnesis data could not exclude a head trauma in the left temporal area.

Veterinary nuclear medicine is growing in its role [1], but neurological applications are rare [2]. We previously reported a case of CNS ischaemia in a demented dachshund dog [3]. One may expect that in the future rCBF scanning may have a growing role in epileptic or demented small animals.

## References

1. Krzemiński M, Lass P, Teodorczyk J. Veterinary nuclear medicine. Nucl Med Rev 2004; 7: 187–188.
2. Peremans K, De Bondt P, Audenaert K, Van Laere K, Gielen I, Koole M et al. Regional brain perfusion in 10 normal dogs measured using Technetium-99m ethyl cysteinate dimer spect. Vet Radiol Ultrasound 2001; 42: 562–568.
3. Teodorczyk J, Krzemiński M, Masiuk M, Lass P. Interesting image. Brain ischaemia in a demented dachshund dog showed by rCBF SPECT scanning. Probl Med Nukl 2005; 19: 59–62.

Correspondence to: Piotr Lass  
Department of Nuclear Medicine, Medical University of Gdańsk  
ul. Dębinki 7, 80-211 Gdańsk, Poland  
Tel: (+48) 58 349 22 04, fax: (+48) 58 349 22 00  
e-mail: [plass@amg.gda.pl](mailto:plass@amg.gda.pl)



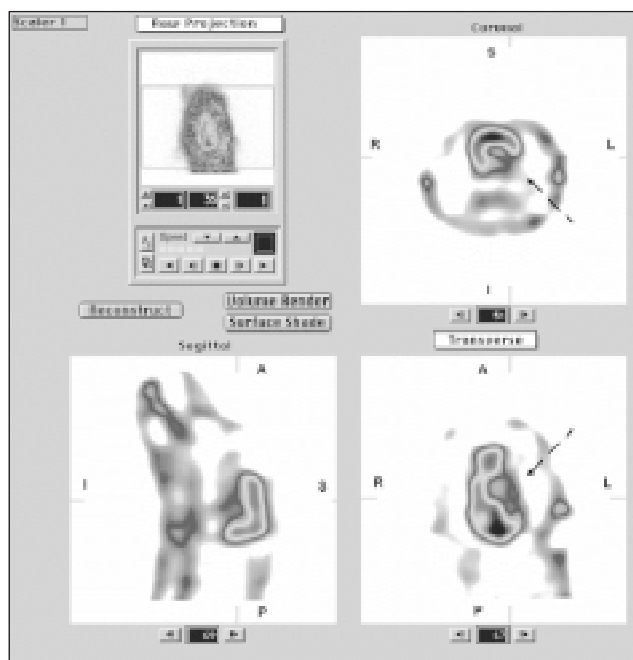

**Figure 1.** Three-projections view of dog's head. Hypoperfused area indicated with an arrow.



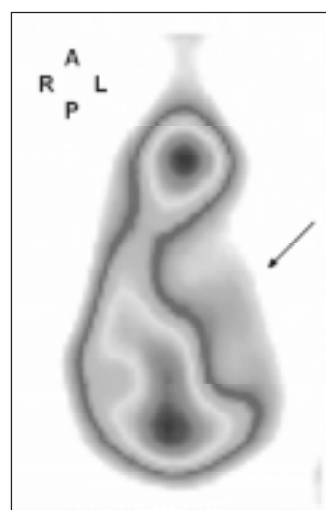

**Figure 2.** Enlargement of a transverse slide — fronto-temporal perfusion indicated with an arrow.