

Molecular markers (c-erbB-2, p53) in breast cancer

Anil Kumar Agrawal¹, Michał Jeleń², Jerzy Rudnicki¹, Zygmunt Grzebieniak¹,
Piotr Zukrowski¹, Ewa Nienartowicz³

¹2nd Department of General and Oncological Surgery, Wrocław Medical University, Poland;
Departments of: ²Pathology and ³Radiology, Wrocław Medical University, Wrocław, Poland

Abstract: The aim of our study was to evaluate the correlation between clinical characteristics, histopathologic features and c-erbB-2 as well as p53 expression in cancer tissues. Breast cancer tissue was obtained from 184 female subjects with primary breast cancer. According to hormonal status patients were divided into two groups – 64 belonged to the premenopausal group and 120 to postmenopausal group. Each patient underwent mastectomy and axillary lymphadenectomy. c-erbB-2 protooncogene was detected in 54% cases, and was correlated with infiltrating type of cancer growth, as well as larger tumor size. The presence of p53 antioncogene was observed only in 33% of cases, mainly in infiltrating duct carcinomas. The incidence of c-erbB-2 and p53 positive cases was higher among subjects, whose ultrasound and mammography revealed malignancy. There was no correlation found between of c-erbB-2 expression and axillary lymph nodes involvement. It seems probable, that c-erbB-2 and p53 status of cancer tissue may prove to be useful in assessment of the level of biological aggressiveness in breast carcinomas and hence can be used as a prognostic factor.

Key words: breast cancer, molecular markers, p53, c-erbB-2

Introduction

Breast cancer is a rather common malignancy in women [1,2]. The evaluation of the biological aggressiveness of cancer cells might be used as prognostic factor. Increasing number of surgery to treat breast cancer inspired us to undertake some investigations in order to get a deeper insight into etiology and pathology of this malignancy. Well known risk factors of breast cancer are: race, age, sex, geographical environment, marital status, age at menarche, first pregnancy, age of menopause, parity, past and present breast diseases, exposure to radiation, diet and heredity. In 1999 The College of American Pathologists divided all breast cancer prognostic factors into 3 groups. First group includes factors of well-established clinical value which are obligatory in clinical practice (tumor dimensions, lymph node status, grade, histological type, mitotic index and estrogen- and progesterone receptor status). The second group consists of factors whose significance was proved by a few authors (HER-2, p53, Ki67, PCNA). Other factors of significance not confirmed in clinical studies till now (DNA

ploidy, neoplastic angiogenesis, EGFR, TGF alpha, bcl-2, pS2 and cathepsin D) are included in the third group [3]. Some reports concerning the usefulness of some molecular markers as risk and as prognostic factors in breast cancer came out recently [4-7]. Aim of our study was to determine the correlation between the expression of molecular markers (p53, c-erbB-2) and clinical as well as histological picture in breast cancer in females.

Materials and methods

Patients. Among 184 analyzed cases 148 patients (80% of all cases) were in their 4th, 5th and 6th decade of life. In accordance to TNM classification, 40 patients were T1, 140 patients were T2, and 4 patients were classified as T3 (Table 1).

All the patients underwent ultrasound breast scan as well as mammography before surgery. Only in 40 cases (21.7%) breast cancer was detected by ultrasound, in 112 patients (60.9%) the USG picture implied malignancy, and in 32 cases (17.4%) USG revealed benign tumor. Mammography detected cancer merely in 36 cases (19.6%), but in 92 (50%) patients mammography implied cancer, and in 56 cases (30.4%) benign changes was diagnosed by mammography (Table 2).

Axillary nodes were not involved (N0) in 104 patients (56.5%), and 80 (43.5%) patients histopathology revealed axillary lymph nodes metastases (Table 1).

All clinical data, including patient charts, operation notes, histopathological data and immunohistochemical study on expression of c-erbB-2 and p53 in cancer tissue were meticulously ana-

Correspondence: A.K. Agrawal, 2nd Department of General and Oncological Surgery, Wrocław Medical University, Borowska Str. 213, Wrocław, Poland; tel.: (+48) 609289027, e-mail: dranilpreeti@hotmail.com

lyzed. Patients' charts and operation notes provided us with the required information, including local clinical status, type of surgery carried out, mammography and USG findings, clinical stage of cancer according to the TNM classification and assessment concerning histopathological type and grade of breast cancer.

Tissue samples. Breast cancer tissue was obtained from 184 female subjects with primary breast cancer (clinical stage I and II), who were treated in Department of Surgery, Wrocław, from 1992 to 2001; aged from 32 to 75 years (an average of 56.5 years). According to hormonal status patients were divided into two groups – premenopausal group (n=64) and postmenopausal group (n=120). Each patient underwent mastectomy and axillary lymphadenectomy.

Immunohistochemistry. Expression of molecular markers was evaluated semi-quantitatively on paraffin slices, by the Department of Pathological Anatomy. The material was immunohistochemically stained for c-erbB-2 (polyclonal antibody Dakopatts- Dania, Code Nr. K-353) and p53 (monoclonal antibody, Dakopatts- Dania, Code Nr. K-355) as described elsewhere and analyzed under light microscopy, Olympus BX 50, with due consideration for location, range and intensity of staining.

Statistical analysis. For statistical analysis χ^2 test was used.

Results

The results of immunohistochemistry are presented in Fig. 1 and 2. All our subjects (average age 56.5 yrs) were diagnosed with local stage of breast cancer. In accordance to the patients' age, the immunological reactivity was seen as follows: highest percentage of positive reaction against c-erbB-2 was seen in patients in 5th and 8th decade of life, whereas highest percentage of positive reaction against p53 has been detected in patients in 8th decade of life (Table 3). The highest percent expression of protein p53 was found among older patients as compared to expression of c-erbB-2 (41-70 yrs vs. 71-80 yrs). Protooncogene *c-erbB-2* was detected in 54% of cases and anti-oncogene *p53* in 33% of cases (Table 1).

As far as menopausal status of the patient is concerned, oncoprotein c-erbB-2 was detected in similar percentages in both pre- and post- menopausal patients. Considering tumor size, highest percentage of c-erbB-2 positive cancer cells was detected in T2 and T3, whereas anti-p53 in T1 tumor (Table 3).

Protooncogene *c-erbB-2* was detected in 65% of cases with no lymph nodes involvement (N0) and in 40% of cases with lymph nodes metastases (N1). Antioncogene p53 was detected in 46.6% of (N0) cases 20% of (N1) patients (Table 3).

In 156 of 184 cases (84.8%) ductal infiltrative carcinoma or lobular infiltrative carcinoma was diagnosed. Protooncogene *c-erbB-2* was detected in 66.6% of ductal cancer cases, and in 55.5% of lobular cancer, whereas anti-oncogene *p53* was detected in 44.4% of ductal cancer and in 18.9% of lobular cancer cases (Table 3).

Table 1. Clinicopathological features reported in breast cancer patients in our study.

Characteristics	No. of cases	% of total cases
Age:		
< 50	56	30
51-70	100	54
> 70	28	16
premenopausal	64	35
postmenopausal	120	65
Tumor size:		
T ₁	40	22
T ₂	140	76
T ₃	4	2
Nodal involvement:		
N(-)	104	57
N(+)	80	43
Histological structure:		
Invasive ductal carcinoma	100	54
Invasive lobular carcinoma	56	30
Medullar carcinoma	16	9
Adenoid cystic carcinoma	12	7
Molecular markers:		
c-erbB-2 (+)	100	54
p53 (+)	66	33

Protooncogene *c-erbB-2* was detected in cancer tissue, in spite of the fact that USG reported a benign tumor, but the incidence of c-erbB-2 positive cells was significantly higher in group with breast cancer diagnosed by USG ($p=0.035$). The percentage of p53 positive cancer cells in tumors of malignancy implied by USG was similar as compared with cancer diagnosed in USG ($p=0.01$ vs. $p=0.0003$) (Table 4).

Protooncogene *c-erbB-2* was detected in cancer tissue in spite of its absence in mammography picture, but was significantly higher in tumors diagnosed by mammography as cancer. Statistically significant difference was noted in c-erbB-2 reactivity between tumors diagnosed by mammography as benign as compared to tumors of implied malignancy ($p=0.02$). There was no difference between mammography implied and mammography diagnosed tumors in p53 reactivity, but statistically significant difference was revealed between tumors of benign mammography appearance as compared with those of implied malignancy ($p=0.007$). Similarly, statistically significant difference in p53 reactivity was found between mam-

Table 2. USG and mammography results in relation to histopathological findings in breast cancer patients.

Group	Diagnosis	USG	Mammography
		no. of cases (%)	no. of cases (%)
I	benign changes in breast	32 (17.4)	56 (30.4)
II	breast cancer suspected	112 (60.9)	92 (50)
III	breast cancer	40 (21.7)	36 (19.6)
TOTAL		184 (100)	184 (100)

Table 3. c-erbB-2 and p53 overexpression in relation to clinicopathological features.

Characteristics	No. of cases	Presence of c-erbB-2 No. of cases (%)	Presence of p53 No. of cases (%)
Age:			
=< 50	56	36 (64)	24 (43)
51-70	100	44 (44)	32 (32)
> 70	28	20 (71)	4 (14)
pre-menopausal	64	36 (56)	32 (50)
post-menopausal	120	64 (53)	28 (23)
Tumor size:			
T ₁	40	16 (40)	16 (40)
T ₂	140	80 (57)	40 (29)
T ₃	4	4 (100)	4 (100)
Nodal involvement:			
N0	104	60 (58)	20 (19)
N1	80	40 (50)	40 (50)
Histological structure:			
Invasive ductal carcinoma	100	68 (68)	44 (44)
Invasive lobular carcinoma	56	28 (50)	12 (21)
Medullar carcinoma	16	0 (0)	4 (25)
Adenoid cystic carcinoma	12	4 (33)	0 (0)

Table 4. Immunological reactivity of antibodies with regard to USG result.

Diagnosis in USG	No. of cases	Presence of	
		c-erbB-2 No. of cases (%)	p53 No. of cases (%)
Benign changes in breast	32	4 (12.5)	0 (0)
Breast cancer suspected	112	60 (53.6)	44 (39.3)
Breast cancer	40	36 (90)	16 (40)
Total	184	100 (54)	60 (33)

Table 5. Immunological reactivity of antibodies with regard to mammography result.

Diagnosis in mammography	No. of cases	Presence of	
		c-erbB-2 No. of cases (%)	p53 No. of cases (%)
Benign changes	56	8 (14)	0 (0)
Breast cancer implied	112	64 (69)	44 (47)
Breast cancer	36	28 (77)	16 (44)
Total	184	100 (54)	60 (33)

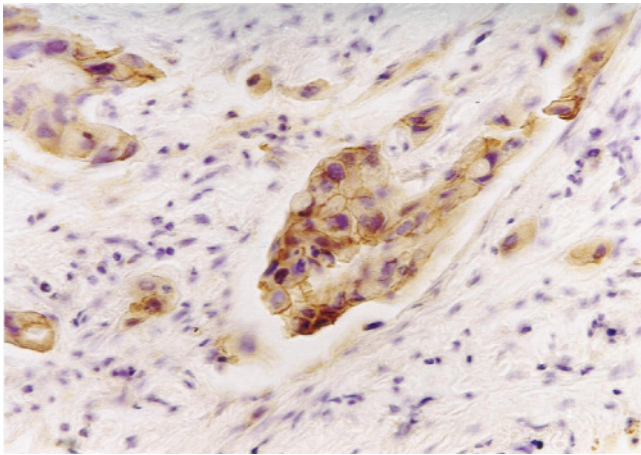

Fig. 1. Immunological staining with anti-c-erbB-2 antibody.

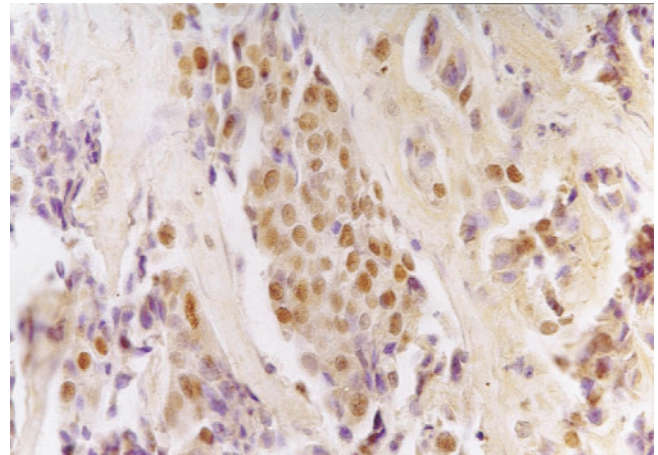

Fig. 2. Immunological staining with anti-p53 antibody.

mography benign and malignant tumors ($p=0.042$) (Table 5).

Among 184 analyzed cases histopathology revealed: invasive ductal carcinoma 100 cases (54%), lobular invasive cancer carcinoma 30% of cases ($n=56$), other types of breast cancer 16% of cases ($n=28$).

Discussion

Protooncogene *c-erb-B2* encodes glycoproteins which are similar to epidermal growth factor receptor (EGFR). It is considered that this product of *c-erb-B2* might act as a receptor for different, still unknown growth factors. Amplification or overexpression of *c-erb-B2* in female breast cancer was announced by many authors, though the percentage of *c-erbB-2* positive cells found in breast cancer tissue varies among the published reports: 9% Barnes *et al.* [21], 10% Ali *et al.* [22], 11% Znou *et al.* [23], 17%, Wright *et al.* [24], 26%, Lucroix *et al.* [25], 40%, Berger *et al.* [26], 47% Guerin *et al.* [27] and 58% Wang *et al.* [28]. In our study the overexpression of *c-erbB-2* was found in 54.3% cases of breast cancer. According to us, discrepancy in the results presented, by various authors may be due to the type of consolidation and the condition under which the material was consolidated.

Barnes *et al.* reported that consolidator change strongly affects estimation of *c-erb-B2* expression in breast cancer [21]. Immunohistochemical staining for *c-erb-B2* and p53 depended on sample preparation (paraffin embedded or snap frozen). The conformity of detection of *c-erb-B2* and p53 between paraffin-embedded and snap frozen tissues cancer (breast and gastric cancer) was confirmed in 50% cases. The outcome of immunohistochemical staining may be affected by consolidator and temperature, since both factors

destroy proteins structure. The same consolidator differently affected the outcome of immunohistochemical staining, depending on type of malignancy (breast cancer vs. gastric cancer), which may result from different localization of *c-erb-B2* and p53 and different expression of *c-erb-B2* and p53 in distinct cancers, and additionally remains under the influence of the type of immunochemistry technique employed [29,30]. Barnes *et al.* [21], Ali *et al.* [22] and Guerin *et al.* [27] described cytoplasmic and membrane type of *c-erb-B2* expression. In our study mainly the cytoplasmic type of reaction was revealed.

Protein p53 acts as a regulator of the cellular cycle and is known as a negative activator of cells growth. As DNA is destroyed the protein p53 can stop cellular cycle in G phase. After DNA reparation is initiated, p53 protein starts cellular cycle in phase S. Abnormalities of gene p53 result in dysfunction of protein p53. Beside its control function, p53 protein can also act as a transcription factor for numerous oncogenes and antioncogenes.

Ten years ago, a new gene *mdm2*, was localized on chromosome 12q. Three *mdm2* gene products are connected to normal protein p53, whereas the one without N-terminated part of protein cannot be connect with p53 [31,32].

The correlation between alteration of gene p53 and breast cancer was observed in 1982. In 9% breast cancer patients, antibodies against the cellular protein were found. Many authors described amplification or overexpression p53 in breast cancer but their results differed. Bartek *et al.* [33] and Thor *et al.* [34] and Maru *et al.* [35] detected immunohistochemically p53 in paraffin skin embedded breast cancer samples in 20%, 26% and 50% cases respectively. Bartek reported higher percentage of p53 positive breast cancers in frozen tissues as compared to paraffin samples [33]. Accumulation of p53 tumor suppressor gene protein is

generally elevated in 32% breast cancer. In our study antioncogene p53 overexpression was found in 31.4% of breast cancer cases.

Antioncogene p53 was detected more often in premenopausal period (Table 3) which is consistent with literature data [13-15]. In postmenopausal patients, antioncogene p53 was found in 50% of cases (Table 3), which was higher than it is reported in world literature (25-30%). As far as menopausal status of the patient is concerned, oncoprotein c-erbB-2 was detected in similar percentages in both pre- and post- menopausal patients, similar to the published data.

Considering tumor size, highest percentage of c-erbB-2 positive cancer cells was detected in T2 and T3 groups; whereas anti-p53 in T1 tumor group (Table 3). There is no unanimity among other authors who studied this correlation [16,17,18,19,20].

Correlation between the size of tumor and molecular findings was confirmed by some authors [36,37,38, 39]. Correlation between size of tumor and alteration of p53 protein was revealed. We found accumulation of protein p53 in 37.5% T1 tumors and in 26.9% in T2 tumors, but the increase of p53 accumulation with increase of tumor size was not observed. Our results are conformable with Thompsen's results [40]. Some studies have described a correlation between expression c-erb-B2 and tumor size. In our study expression of protooncogene c-erb-B2 increased with tumor size (37.5% of T1 tumors vs. 57.7% of T2 tumors).

Reports on correlations between USG and mammography picture of breast cancer, and molecular marker status is sparse in the literature published [41]. Among tumors diagnosed as malignant by ultrasonography, 87.5% tumors was c-erb-B2 positive and 37% was p53 positive. In cases with benign USG picture the expression of c-erb-B2 was detected in 16.6% cases and p53 was absent. Therefore our study clearly indicates that comparison of USG and mammography picture with molecular markers status may be important for early diagnosis and prognosis.

The lymph node metastases reflects systemic dissemination of cancer and plays key role in tumor host relationship. It was earlier thought that lymph nodes metastases took place earlier than systemic dissemination of cancer, but Fisher showed that cancer cells leave lymph nodes and enter the circulatory system very fast [42]. Lymph node barrier, which stops the spread of cancer cells may not be so efficient. Thus absence of metastases in lymph nodes does not exclude absence of secondary disease and distant spread. The cancer cells may also disseminate through connective tissue penetration into lymphatic vessel [43].

The necrosis of cancer tissue seemed to be related to higher histological grade of cancer and probably

with increased distant spread, but in not correlated with expression of c-erb-B2 or p53 or status of axillary lymph nodes.

In our study the incidence of p53 positive cases was higher among (N+) patients as compared to (N-) ones. Our results are consistent with Rosen's observations [44]. Status of axillary lymph nodes did not affect c-erb-B2 expression in cancer tissue. Vast majority of reports described correlations between lymph node status and molecular markers in breast cancer [45-47] and merely few publications couldn't find relationship between metastases to lymph node and p53 or c-erb-B2 [48]. Carcinoma ductale infiltrans is the most common type of breast cancer. It occurs in 45-84% cases [11,12]. In our report it was found in 51.4% patients (carcinoma ductale infiltrans in 66.6% cases and multiple form in this cancer in 33.3% cases). In patients in I and II stage of carcinoma ductale infiltrans occurs more often (83.4%) than in patients in III stage (16,6%). Clinical material included: carcinoma ductale infiltrans (51.4%), carcinoma lobulare (31.4%), carcinoma medullare (8.8%), carcinoma adenoids cysticum. Only few of authors described metastases in lymphnodes. Trojani *et al.* proved that lymphnodes metastase in carcinoma ductale infiltrans occurs in 57% cases and in carcinoma lobulare in 41.4% cases [49]. Lee and Terry described that difference in occurrence of metastases in carcinoma ductale infiltrans and carcinoma lobulare is important statistically compared with carcinoma medullare and carcinoma adenoids cysticum (rare metastases) even by size of tumour more than 4 cm [50]. A correlation between molecular markers and malignant carcinoma was found.

Conclusions

In our study, expression of protooncogene c-erb-B2 was found in 66.6% cases of invasive ductal carcinoma and in 55.5% of invasive lobular carcinomas, whereas expression of protein p53 was found in 44.4% and 18.1% of cases respectively. The percentage of c-erbB-2 positive cases increased along with tumor dimensions. These findings are consistent with literature data [5,51-55]. We observed correlation, but not statistically important, between p53 expression and lymph node involvement. Marker p53 was more often detected in breast cancer tissue from premenopausal group. Both markers were detected more frequently in cases diagnosed by USG or mammography as malignant. Among all types of breast cancer, ductal carcinomas cases were more often positive for c-erbB-2 as well as p53. Above observations strongly suggest that these molecular markers may be useful in indicating the degree of biological aggressiveness of breast cancer.

References

- [1] Parkin DM. International variation. *Oncogene*. 2004;23:6329-6340.
- [2] Stewart SL, King JB, Thompson TD, Friedman C, Wingo PA. Cancer mortality surveillance – United States 1990 – 2000. *MMWR Surveill Summ*. 2004;53:1-108.
- [3] Fitzgibbons PL, Page DL, Weaver D, Thor AD, Allred DC, Clark GM, Ruby SG, O'Malley F, Simpson JF, Connolly JL, Hayes DF, Edge SB, Lichter A, Schnitt SJ. Prognostic factors in breast cancer. College of American Pathologist Consensus Statement 1999. *Arch Pathol Lab Med*. 2000;124:966-978.
- [4] Warnberg F, Nordgren H, Bergkvist L, Holmberg L. Tumor markers in breast cancer correlate with grade rather than with invasiveness. *Br J Cancer*. 2001;85:869-874.
- [5] Zaslowski R, Surowiak P, Paluchowski P, Dziegiel P, Maciejczyk A, Pudelko M, Wojnar A, Zabel M. Differences in oestrogen and progesterone receptors, HER-2 and p53 expression and proliferation in ductal breast cancers in relation to histopathological. *Folia Morphol*. 2005;64(1):9-14.
- [6] Dimitrakakis C, Konstadoulakis M, Messaris E, Kymionis G, Karayannis M, Panoussopoulos D, Michalas S, Androulakis G. Molecular markers in breast cancer: can we use c-erbB-2, p53, bcl-2 and bax gene expression as prognostic factors? *Breast*. 2002;11(4):279-285.
- [7] Dumitrescu RG, Cotarla I. Understanding breast cancer risk – where do we stand in 2005? *J Cell Mol Med*. 2005;9(1):208-221.
- [8] Hulka BS, Moorman PG. Breast cancer: hormones and other risk factors. *Maturitas*. 2001;38:103-113.
- [9] Huang HJ, Neven P, Drijkoningen M, Paridaens R, Wildiers H, Limbergen EV, Berteloot P, Amant F, Christiaens MR, Vergote I. Association between HER-2/neu and progesterone receptor in oestrogen-dependent breast cancer. *Breast Cancer Res Treat*. 2005;91(1):81-87.
- [10] Parkin DM, Pisarini P, Ferlay J. Global cancer statistics. *CA Cancer J Clin*. 1999;49:33-64.
- [11] Simpson JF, Page DL. The role of pathology in premalignancy and as a guide for treatment and prognosis in breast cancer. *Semin Oncol*. 1996;23(4):428-435.
- [12] Zatoński J, Tyczyński N. Malignant neoplasms in Poland (Nowotwory złośliwe w Polsce w 1991 r.) Center of Oncology, Warsaw 1994.
- [13] Tsakuntakis N, Sanidas E, Stathopoulos E, Kafousi M, Angiannaki N, Georgaulias V, Tsiftsis DD. Correlation of breast cancer risk factors with HER-2/neu protein overexpression according to menopausal and estrogen receptor status. *BMC Womens Health*. 2005;5(1):1.
- [14] Ciocca DR, Fujimura FK, Tandon AK, Clark GM, Mark C, Lee-Chen GJ, Pouns GW, Vendely P, Owens MA, Pandian MR. Correlation of HER-2/neu amplification with expression and with other prognostic factors in 1103 breast cancers. *J Natl Cancer Inst*. 1992;84:1279-1282.
- [15] Yamashita H, Nishio M, Toyama T, Sugiura H, Zhang Z, Kobayashi S, Iwase H. Coexistence of HER2 over-expression and p53 protein accumulation is a strong prognostic molecular marker in breast cancer. *Breast Cancer Res*. 2004;6(1):R24-30.
- [16] Huang WY, Newman B, Millikan RC, Conway K, Hulka BS, Schell MJ, Liu ET. Risk of breast cancer according to the status of HER-2/neu oncogene amplification. *Cancer Epidemiol Biomarkers Prev*. 2000;9:65-71.
- [17] Callahan R. Genetic alterations in primary breast cancer. *Breast Cancer Res Treat*. 1989;13:191-203.
- [18] Bokinić-Dziewulska A, Żółtowska A, Roszkiewicz A, Ciesielski D, Kopacz A, Wojtacki J. Białko p53 a inne czynniki prognostyczne w raku sutka. *Nowotwory*. 1994;44:310-315.
- [19] May E, Mouriessie H, Levin-May F, Qian JF, May P, Delarue JC. Human breast cancer: identification of populations with a high risk of early relapse in selection of both oestrogen receptor status and c-erbB-2 overexpression. *Br J Cancer*. 1990;62:430-435.
- [20] Tsutsui S, Ohno S, Murakami S, Hachitanda Y, Oda S. Prognostic value of p53 protein expression in breast cancer; an immunohistochemical analysis of frozen sections in 514 Japanese women. *Breast Cancer*. 2001;8(3):194-201.
- [21] Barnes DM, Hanby AM, Gillett CE. Abnormal expression of wild type p53 protein in normal cells of a cancer family patient. *Lancet*. 1992;346:259-263.
- [22] Ali SU, Campbell G, Lidereau R, Callahan R. Amplification of c-erbB-2 and aggressive human breast tumors. *Science*. 1988;240:1795-1798.
- [23] Znou DJ, Ahuji H, Cline MT. Protooncogene abnormalities in human breast cancer. c-erbB-2 amplifications does not correlate with recurrence of disease. *Oncogene*. 1989;4:105-112.
- [24] Wright C, Angus B, Nicholson S. Expression of c-erbB-2 oncoprotein: a prognostic indicator in human breast cancer. *Cancer Res*. 1989;49:2087-2090.
- [25] Lacroix H, Iglehart JD, Skinner MA, Kraus MH. Overexpression of c-erbB-2 or FGF receptor proteins present in early stage mammary carcinoma is detected simultaneously in matched primary tumors and regional metastases. *Oncogene*. 1989;4:145-151.
- [26] Berger MS, Locher GW, Saurer S. Correlation of c-erbB-2 gene amplification and protein expression in human breast carcinoma with nodal status and nuclear grading. *Cancer Res*. 1988;48:1238-1243.
- [27] Guerin M, Gabillet M, Matthieu MC. Structure and expression of c-erbB-2 and EGF receptor gene in inflammatory and non-inflammatory breast cancer prognostic significance. *Int J Cancer*. 1989;43:201-208.
- [28] Wang XT. The significance of overexpression c-erbB-2, p53 in breast cancer patients prognosis in China. *XVI International Cancer Congress 1994, New Delhi, India, Abstract Book nr 1*, 163.
- [29] Hurlimann J, Chaubert P, Benhattar J. p53 Gene alterations and p53 protein accumulation in infiltrating ductal breast carcinomas: correlation between immunohistochemical and molecular biology techniques. *Mod Pathol*. 1994;7:423-428.
- [30] Kerns BJ, Jordan PA, Moore MB, Humphrey PA, Berchuck A, Kohler MF, Bast RC Jr, Iglehart JD, Marks JR. p53 overexpression in formalin-fixed, paraffin-embedded tissue detected by immunohistochemistry. *J Histochem Cytochem*. 1992;40:1047-1051.
- [31] Momand J, Wu HH, Gasgupta G. MDM2 – master regulator of the p53 tumor suppressor protein. *Gene*. 2000;242:15-29.
- [32] Colozza M, Cardoso F, Sotiriou C, Larsimont D, Piccart MJ. Correlations of cell cycle regulators (p53, p21, pRb and mdm2) and c-erbB-2 with biological markers of proliferation and overall survival in breast cancer. *Pathology*. 2005;37(1):45-50.
- [33] Bartek J, Bartkova J, Wojtesek B, Staskova Z, Rejthar A, Kovarik J, Lane DP. Patterns of expressions of the p53 tumor suppressor in human breast tissues and tumors in situ and in vitro. *Int J Cancer*. 1990;46:839-844.
- [34] Thor AD, Moore II DH, Edgerton SM. Accumulation of p53 tumor suppressor gene protein an independent marker of prognosis in breast cancer. *J Natl Cancer*. 1992;84:845-855.
- [35] Maru D, Middleton LP, Wang S, Valero V, Sahin A. HER-2/neu and p53 overexpression as biomarkers of breast carcinoma in women age 30 years and younger. *Cancer*. 2005;103(5):900-905.
- [36] Rosianu A, Tudose N. Correlation between p53 expression and other prognostic factors in breast cancer. *Rom J Morphol Embryol*. 1998;44(1-4):133-140.

- [37] Nakopoulou LL, Alexiadou A, Theodoropoulos GE, Lazaris AC, Tzonou A, Keramopoulos A. Prognostic significance of the co-expression of p53 and c-erbB-2 proteins in breast cancer. *J Pathol.* 1996;179:31-38.
- [38] Howard EM, Lau SK, Lyles RH, Birdsong GG, Tadros TS, Umbreit JN, Kochhar R. Correlation and expression of p53, HER-2, vascular endothelial growth factor (VEGF), and e-cadherin in a high-risk breast-cancer population. *Int J Clin Oncol.* 2004;9(3):154-160.
- [39] Korkolis DP, Tsohi E, Fouskakis D, Yiotis J, Koullias GJ, Giannopoulos D, Papalambros E, Nikiteas NI, Spiliopoulou CA, Patsouris E, Asimacopoulos P, Gorgoulis VG. Tumor histology and stage but not p53, Her2-neu or cathepsin-D expression are independent prognostic factors in breast cancer patients. *Anticancer Res.* 2004;24(3b):2061-2068.
- [40] Thompson AM, Steel CM, Chefty V. p53 gene in RNA expression and chromosome 17p allele breast cancer. *Br J Cancer.* 1990;61:39-45.
- [41] Aiello EJ, Buist DS, White E, Porter PL. Association between mammographic breast density and breast cancer tumor characteristics. *Cancer Epidemiol Biomarkers Prev.* 2005;14(3):662-668.
- [42] Fisher ER. Pathology of breast cancer. In *Breast cancer vol. I.* London – New York 1977, pp. 43-123.
- [43] Fehm T, Becker S, Pergola-Becker G, Kramer B, Gruber I, Sotlar K, Kurek R, Wallwiener D, Solomayer E. Influence of tumor biological factors on tumor cell dissemination in primary breast cancer. *Anticancer Res.* 2004;24(6):4211-4216.
- [44] Rosen PP, Lesser ML, Arroyo CD, Cranor M, Borgen P, Norton L. p53 in node-negative breast carcinoma: an immunohistochemical study of epidemiologic risk factors, histologic features, and prognosis. *J Clin Oncol.* 1995;13:821-830.
- [45] De la Haba-Rodriguez JR, Ruiz Borrego M, Gomez Espana A, Villar Pastor C, Japon MA, Travado P, Moreno Nogueira JA, Lopez Rubio F, Aranda Aguilar E. Comparative study of the immunohistochemical phenotype in breast cancer and its lymph node metastatic location. *Cancer Invest.* 2004;22(2):219-224.
- [46] Climent MA, Segui MA, Peiro G, Molina R, Lerma E, Ojeda B, Lopez-Lopez JJ, Alonso C. Prognostic value of HER-2/neu and p53 expression in node-positive breast cancer. HER-2/neu effect on adjuvant tamoxifen treatment. *Breast.* 2001;10(1):67-77.
- [47] Bull SB, Ozcelik H, Pinnaduwege D, Blackstein ME, Sutherland DA, Pritchard KI, Tzontcheva AT, Sidlofsky S, Hanna WM, Qizilbash AH, Tweeddale ME, Fine S, McCready DR, Andrulis IL. The combination of p53 mutation and neu/erbB-2 amplification is associated with poor survival in node-negative breast cancer. *J Clin Oncol.* 2004;22(1):86-96.
- [48] Reed W, Hannisdal E, Boehler PJ, Gundersen S, Host H, Marthin J. The prognostic value of p53 and c-erbB2 immunostaining is overrated for patients with lymph node negative breast carcinoma: a multivariate analysis of prognostic factors in 613 patients with a follow-up of 14 – 30 years. *Cancer.* 2000;88:804-813.
- [49] Trojani M. Types histologiques de 876 cancers du sein selon le classification de l'OMS 1981. *Bull Cancer (Paris).* 1984;71:65-69.
- [50] Lee YTN, Terry R. Surgical treatment of carcinoma of the breast. I. Pathological findings and pattern of relapse. *J Surg Oncol.* 1983;23:11-15.
- [51] Cattoretti G, Rilke F, Andreola S, D'Amato L, Delia D. p53 expression in breast cancer. *Int J Cancer.* 1988;41:178-183.
- [52] Huang WY, Newman B, Millikan RC, Conway K, Hulka BS, Schell MJ, Liu ET. Risk of breast cancer according to the status of HER-2/neu oncogene amplification. *Cancer Epidemiol Biomarkers Prev.* 2000;9:65-71.
- [53] Arpino G, Bardou VJ, Clark GM, Elledge RM. Infiltrating lobular carcinoma of the breast: tumor characteristics and clinical outcome. *Breast Cancer Res.* 2004;6(3):R149-R156.
- [54] Tsutsui S, Ohno S, Murakami S, Kataoka A, Kinoshita J, Hachitanda Y. Histological classification of invasive ductal carcinoma and the biological parameters in breast cancer. *Breast Cancer.* 2003;10(2):149-152.
- [55] Coradini D, Pellizzaro C, Veneroni S, Ventura L, Daidone MG. Infiltrating ductal and lobular breast carcinomas are characterised by different interrelationships among markers related to angiogenesis and hormone dependence. *Br J Cancer.* 2002;87(10):1105-1111.

Submitted: 5 March, 2008

Accepted after reviews: 5 May, 2008