Rev. Fac. Med. vet. Zootee, Univ. S. Paulo 10:67-70, 1973.

CARDIO DEXTROPOSITION AND PECTUS EXCAVATUM IN DOG

Benedicto Wlademir DE MARTIN * Vicente BORELLI * Alvaro ABDUCHI ** Antonio Sérgio SILVA **

RFMV-A.8

DE MARTIN, B. et al. — Cardio dextroposition and pectus excavatum in dog. Rev. Fac. Med. vet. Zootec. Univ. S. Paulo, 10: 67-70, 1973.

SUMMARY — The authors present a case of dextroposition and pectus excavatum in a female Pekingese dog, approximately 30 days old.

They document the case with radiographies, cineangiodardiography and a picture taken after the necropsy, associating than with the clinical symptoms.

UNITERMS — Roentgen diagnostic*; Cardio dextroposition *; Dogs *.

INTRODUCTION

As a consequence of traumatic processes, such as diaphagmatic hernia or tumoral compression, changes in the heart's position can occur in dogs¹. The relationship between congenital "pectus excavatum" (funnel chest) and cardiodextroposition, as far as we know from the literature consulted, has not been related.

CASE REPORTS

A female Pekingese dog, approximately 30 days old, bearing symptoms of asphysia was clinically examined. The symptoms of asphyxia appeared just after birth and increased when the dog was fed. The animal was prostrated and tried to maintana seated position. The mucosae were cyanotic and the rectal temperature was 38.2°C. The sternum was excavated and the ribs showed

an abnormal curvature with consequent dorsoventral flatenning of the torax. The shock of the heart's and was felt at the right side, where it was also auscultated.

The fluoroscopic examination showed a deviation of the heart to the right side. This fect was documented by radiographies (fig. 1 and 2) which showed an accentuated dorsal convexity of the sternum beginning at 4th sternabra. The normality of both the cardiac compartments and the large vessels was noted through the cineangiocardiography by using triiodide (Hypaque Winthrop Products Inc.) contrast injection in the right jugular.

After a few days, the animal died and the necrospsy showed the dextroposition of the heart, as well as compression of the right lung, consequence of the heart's modified position. These facts lead us to point out "pectus excavatum" as one of the causes of cardiac dextroposition in dogs.

Doctor Professor.

Department of Surgery and Obstetrics, School of Veterinary Medicine, University of São Paulo, São Paulo, Brasil.

Veterinarians.
Veterinary Clinic "Rebouças", São Paulo, Brasil.

DE MARTIN, B. et al. — Cardio destroposition and pectus excavatum in dog. Rev. Fac. Med. vet. Univ. S. Paulo, 10:67-70, 1973.

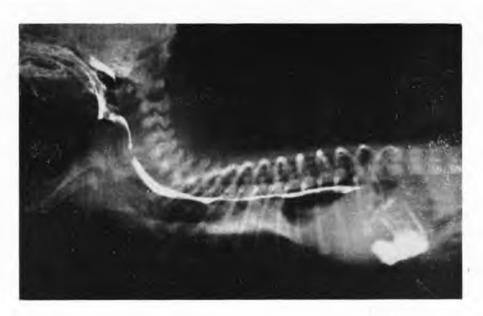

Flg. 1 — Right side. Dorsal convexit of the sternum, beginning at the 4th sternebra. "Pectus excavatum".

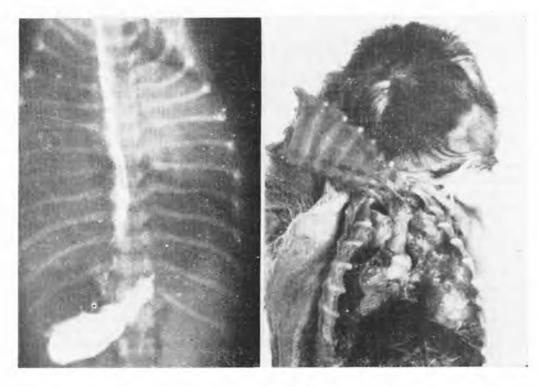

Fig. 2 — Ventro dorsal. Deviation of the heart to the right side. Cardio dextroposition.

Fig. 3 — Position of the organs during necropsy, showing the compression of the right lung by the heart.

DE MARTIN, B. et al. — Cardio dextroposition and pectus excavatum in dog. Rev. Fac. Med. vet. Univ. 8, Paulo, 10:67-70, 1973.

DISCUSSION

In spite of the frequency of "pectus excavatum" in dogs, particularly in Pekingeses, we find that the dextroposition of the heart as a consequence of this anomaly has not been registered yet, probably because it occur in new born animals, that perhaps do not survive, as in the present case.

It would be interesting that in the cases of dogs with "pectus excavatum" (funnel chest), a radiography of the torax should be included, in order to verify the precise position of the heart.

This way, we balieve that animals bearing this condition could suffer a surgical correction by means of a decompression of the pulmonar area. fémea, com aproximadamente 30 dias de idude, que se apresentava prostado, com sintomas de asfixia, mucosa cianótica e temperatura retal de 39,2°C. ..Os exames radiológicos e os dados de

Os exames radiológicos e os dados de necropsia revelaram também a presença de pectus excavatum, causa, segundo os AA.. do deslocamento cardíaco que, por sua vez, ocasionava compressão do pulmão direito, determinando o quadro clínico apresentado pelo animal.

Conforme pode ser apurado, pelo exame da literatura especializada, a relação entre a dextroposição cardíaca e o pectus excavatum não havia sido ainda assinalada,

UNITERMOS — Radiodiagnóstico *; Dextroposição cardíaca *; Cães *.

RFMV-A/8

DE MARTIN, B. et al. — Dextroposição cardiaca e pectus excavatum em cão. Rev. Fac. Med. vet, Zootec, Univ. S. Paulo, 10: 59-66, 1973.

RESUMO — Registrou-se caso de dextroposição cardíaca em 1 cão da raça pequines.

REFERENCIAS BIBLIOGRAFICAS

 CARLSON, G. W. — Veterinary radiology Philadelphia, Lea & Febiger, 1971

> Recebido para publicação em 29-6-73 Aprovado para publicação em 6-7-73