

Celiac Crisis: an unusual presentation of gluten-sensitive enteropathy

Rômulo Ribeiro do Vale^a, Nathalia da Silva Conci^a, Alexandre Pinheiro Santana^b,
Mauricio Baptista Pereira^a, Natália Yume Hissayasu Menezes^a, Vilma Takayasu^c,
Lorena Silva Laborda^c, Aloísio Souza Felipe da Silva^{d,e}

How to cite: Ribeiro-Vale R, Conci NS, Santana AP et al. Celiac Crisis: an unusual presentation of gluten-sensitive enteropathy. *Autops Case Report* [Internet]. 2018;8(3):e2018027. <https://doi.org/10.4322/acr.2018.027>

ABSTRACT

Celiac disease (CD)—also known as gluten-sensitive enteropathy—is a chronic, genetically predisposing and autoimmune entity with a wide range of clinical manifestations triggered by gluten ingestion, which affects 1% of the general population. Currently, up to 60% of the diagnosis of CD is in adults due to the atypical course of the disease. The severe acute onset of CD—also called celiac crisis—is very uncommon and is still not well documented in adults. We report the case of a 58-year-old man who presented a 45-day history of subtle-onset diarrhea followed by malabsorption syndrome with progressive weight loss, anasarca, and electrolyte disturbances. The diagnostic work-up included an upper digestive endoscopy, which showed scalloping of the duodenal mucosa with pathological features confirmed on biopsies. Specific antibodies were positive, and a satisfactory clinical response was obtained once a gluten-free diet was started. Celiac crisis is a rare initial presentation of CD characterized by severe diarrhea, dehydration, weight loss, hypoproteinemia, and metabolic and electrolyte disturbances. Although rare, it should be considered in patients with apparently unexplained chronic diarrhea.

Keywords

Celiac Disease; Malabsorption Syndrome; Diarrhea, Transglutaminases; Gliadin

INTRODUCTION

Celiac disease (CD)—also called celiac sprue or gluten-sensitive enteropathy—is a permanent dietary disorder caused by an immune response to gluten, which results in abnormal small intestinal mucosa.¹ The prevalence is estimated to be 1:70 to 1:300 in the general population and is highest in the childhood and adulthood of Caucasian Northern Europeans. Typical symptoms include chronic diarrhea, abdominal

distention, flatulence, and weight loss. However, clinical manifestations can vary from asymptomatic to life-threatening symptoms requiring hospitalization, such as a celiac crisis (CC).² Severe acute onset of CD is very uncommon and is not well documented in adults. Even though it has a bimodal incidence, this type of presentation of CD occurs mainly in children younger than 2 years old.³ Nevertheless, CC should be

^a Universidade de São Paulo (USP), Hospital das Clínicas, Department of Internal Medicine. São Paulo, SP, Brazil.

^b Instituto de Infectologia Emilio Ribas. São Paulo, SP, Brazil.

^c Universidade de São Paulo (USP), Hospital Universitário, Internal Medicine Division. São Paulo, SP, Brazil.

^d Universidade de São Paulo (USP), Hospital Universitário, Anatomic Pathology Service. São Paulo, SP, Brazil.

^e Universidade de São Paulo (USP), Faculty of Medicine, Department of Pathology. São Paulo, SP, Brazil.



considered a differential diagnosis in adult patients with profuse diarrhea and severe metabolic disturbances.⁴

CASE REPORT

A 58-year-old male sought medical care complaining of profuse, watery, non-bloody, explosive, “food-scrappy” diarrhea over the last 45 days, accompanied by weakness, progressive weight loss (15 kg) and anasarca. There was no history of fever, nausea, abdominal pain, recent travels, or dietary change—nor the use of any medications. There was no history of similar symptoms; however, the patient did have intermittent pruritic papules on the extensor surface of his elbows, which he’d had for years, and which was associated with sunscreen use. His past medical history included the diagnosis of hypertension and chronic alcohol abuse of approximately 60 g daily.

The physical examination revealed an ill-looking patient, who was emaciated (body mass index: 17.3), dehydrated, afebrile, markedly weak, and barely able to walk on his own. His blood pressure was 90/60 mmHg; his respiratory rate was 23 respiratory movements per minute; and he had marked non-inflammatory edema over his chest wall, abdomen, sacral region, and limbs. His abdomen was distended at the expense of flatulence with increased bowel movement sounds. The remaining examination was unremarkable. The laboratory work-up showed a hemoglobin of 11.6 g/dL (reference range [RR]: 12.3-15.3 g/dL); international normalized ratio 1.6 (RR: 1); albumin 1.8 g/dL (RR: 3.5-5.2 g/dL);

ionized calcium 1.15 mmol/L (RR: 1.16-1.32 mmol/L); phosphorus 2.2 mg/dL (RR: 2.5-4.5 mg/dL); amylase 25 U/L (RR: 28-100 U/L); lipase 9 U/L (RR: 13-60 U/L); folic acid 1.1 ng/mL (RR: 4.2-19.8 ng/mL); and vitamin B12 1465 pg/mL (RR: 221-946 pg/mL). Fecal fat testing by Sudam III was markedly positive, and oxaluria was present in the urinalysis. The serology for hepatitis A, B, C, and HIV were all negative. Stool research for ova, parasites, blood, leucocytes, and culture was negative.

The abdominal computed tomography (CT) showed hepatic steatosis, moderate distension of the small intestine, which was predominantly filled with liquid content, and a pancreatic cyst, but there were no signs of pancreatitis. The colonoscopy was normal, but colon biopsies evidenced mild chronic non-specific inflammation, a mild increase in intraepithelial lymphocytes (20 per 100 enterocytes), and focal crypt microabscesses. The upper digestive endoscopy showed severe distal erosive esophagitis Los Angeles C and scalloping of the duodenal mucosa (Figure 1).

The biopsies’ histological examination depicted moderate inflammatory duodenitis in activity, with crypt hyperplasia, total/subtotal villous atrophy, increased intraepithelial lymphocytes (over 40 per 100 enterocytes), focal foveolar metaplasia, and neutrophilic infiltration (Figure 2)—type 3c of the Marsh-Oberhuber classification.

The immunoglobulin-A (IgA) anti-transglutaminase (anti-tTG) antibody’s determination by ELISA was 142 U (RR: non-reactive < 20 U); the IgA anti-gliadin index

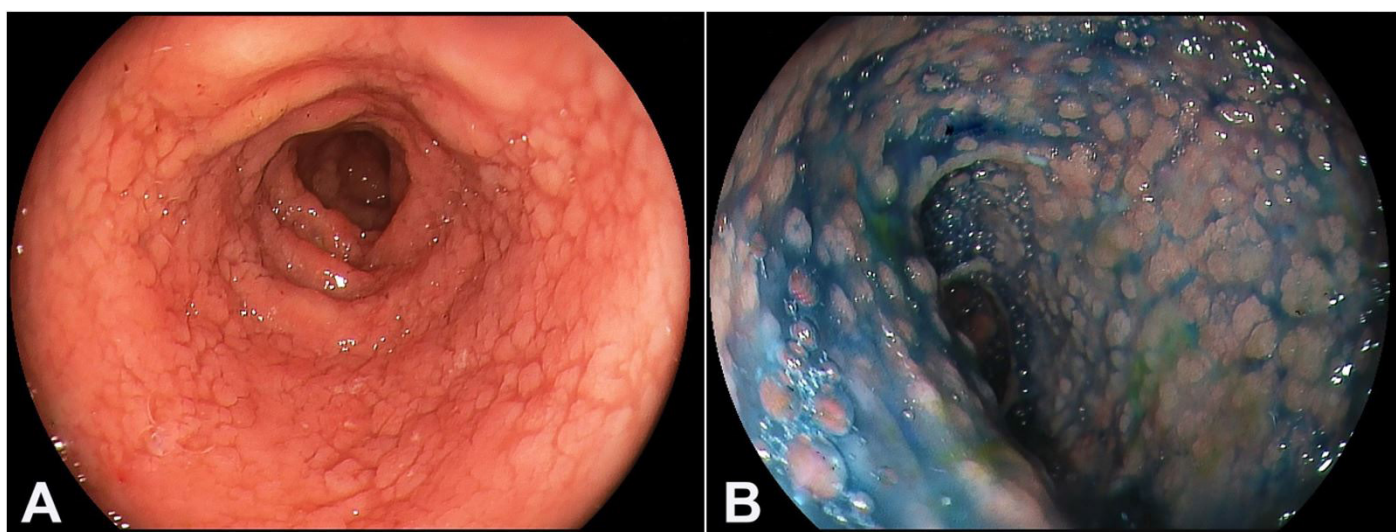

Figure 1. Upper digestive endoscopic view. **A** – Second part of the duodenum showing scalloping of the mucosa; **B** – The same appearance after instillation of indigo carmine dye (chromoendoscopy).

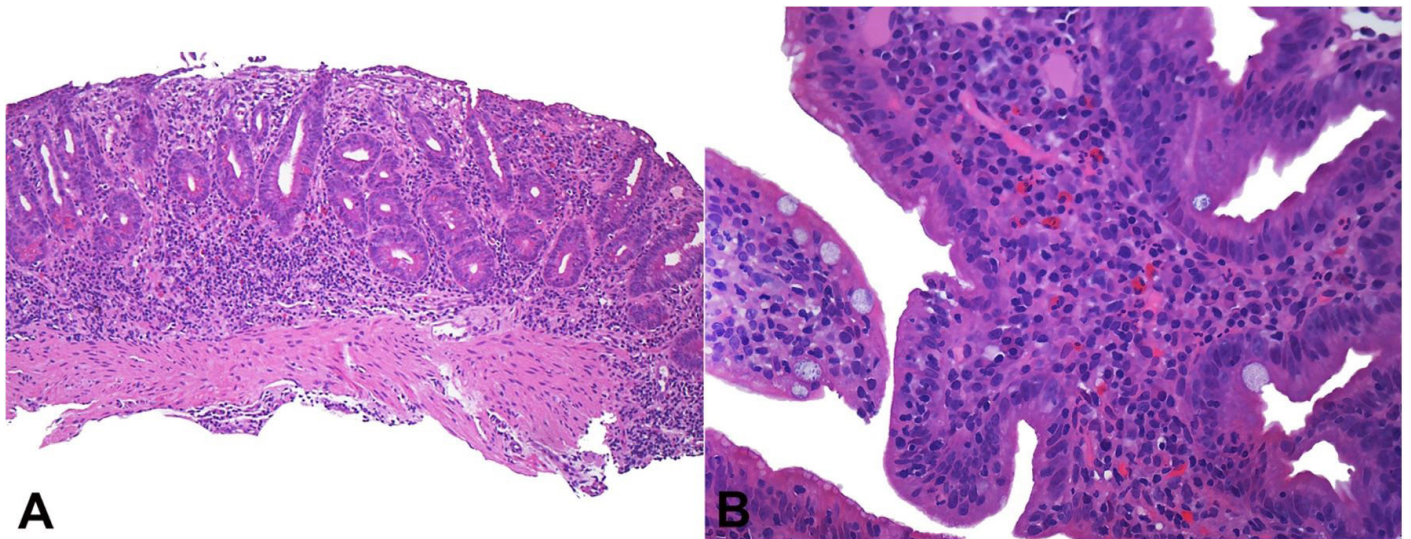

Figure 2. Photomicrography of duodenum. **A** – Total villous atrophy, crypt hyperplasia and inflammation (H&E, 100X); **B** – Detail of duodenal biopsy showing increased intraepithelial lymphocytes (H&E, 400X).

was 6.9 (RR: < 1) by immunoenzymatic assay; and the IgA anti-endomysium was 1:640 (RR: non-reactive) by indirect immunofluorescence. Our patient was diagnosed with CD presenting with CC, considering the clinical features, imaging studies, specific antibody research, and histopathological findings.

Once a gluten-free diet was started, there was a marked clinical improvement followed by complete resolution of diarrhea in 5 days. On day 11 of hospitalization, the patient was discharged on a gluten-free diet with vitamin B, folic acid, and multivitamin supplementation.

DISCUSSION

The term “celiac crisis” was first encountered in the literature in 1953 when Anderson and di Sant’Agnese’s (described in Ozaslan et al.⁵) reported a series of 35 cases of children with persistent or recurrent diarrhea, with a fatality rate of 9%. Since then, only a few cases have been described, mainly in children younger than 2 years of age.⁶

PubMed articles published between September 1990 and April 2018, were searched using the uniterm “celiac crisis” in patients older than 18 years; 31 reported cases were gathered (Table 1). The mean age was 52 years ranging from 23 to 83 years and a gender predominance was found among females (1.81:1). Interestingly, amid the 31 cases, only 3 had the diagnosis of CD before the crisis.^{4,7,8} Therefore, we dare

to assume that, in this age group, CD may first present as CC. The IgA tissue transglutaminase antibody was the most frequent serological marker, with 21 positive cases, while the IgA endomysial antibody was positive in 15 cases, and the IgA delaminated gliadin peptide in 7 cases. Two cases with IgA deficiency were recorded, requiring HLA-DQ2/DQ8 screening for diagnostic confirmation.^{4,8} The most common histopathological presentation was Marsh 3, with a predominance of subtype c.^{4,6,9,10} A total of 27 cases showed improved clinical status after the introduction of a gluten-free diet,^{4,6,9-22} nine patients required corticosteroids for symptom remission,^{4,6,12,18} and one death was recorded due to refeeding syndrome.⁷

CC presents with severe diarrhea, dehydration, weight loss, hypoproteinemia, and metabolic and electrolyte disturbances, and may require hospitalization.¹ Hemodynamic instability, metabolic acidosis, and acute kidney injury may occur in a few cases. Gutierrez et al.⁶ reported a case with severe hypocalcemia accompanied by tetany and hemorrhagic diathesis, which markedly improved after a gluten-free diet, prednisone, calcium, and vitamin D were started.⁶

CC may be precipitated by a general immune stimulus, such as surgery, infection, or pregnancy. In our case, the patient had no exposure to any previously known triggers, as well as no recent changes in his usual dietary consumption. CC represents a diagnostic challenge, especially in patients without a previous diagnosis of CD. Therefore, it should always

be considered in the differential diagnosis of all patients presenting with subtle-onset severe diarrhea with metabolic disturbances after infectious etiologies have been ruled out. In our case, the history of chronic alcohol abuse initially led us to consider the working diagnosis of chronic pancreatitis, which was deferred

due to the absence of abdominal pain and pancreatic structural abnormalities in the CT.

A definition of CC in adults was proposed in 2010 by Jamma et al.⁴ (Table 2). According to their diagnostic criteria, the patient herein presented acute onset of gastrointestinal symptoms attributable to CD requiring

Table 1. Description of the published cases retrieved from PubMed between September 1990 and April 2018 with the uniterm “celiac crisis” in adults

Case	Ref.	Sex	Age (ys)	Previous Diagnosis	Histological Report	Positive Antibodies	Use of CS	Outcome
1	10	F	26	N	Marsh 3c*	Anti-tTG	Y	I after a few days
2	6	F	26	Y	Marsh 3c	Anti-tTG IgA & Anti-Gli IgA	Y	HD after 14 days
3	11	M	31	N	Marsh 3b*	NA	N	HD after 6 days
4	12	F	64	N	Marsh 4	Anti-tTG IgA & Anti-EM IgA	N	NA
5	13	F	23	N	Marsh 3b*	Anti-tTG IgA & Anti-Gli IgG	N	I after 3 weeks
6	14	F	82	N	Marsh 3*	Anti-tTG IgG, IgA & Anti-EM	N	HD after 6 days
7	14	M	75	N	Marsh 3c*	Anti-tTG IgG, IgA & Anti-EM	N	HD after 8 days
8	15	M	75	N	Marsh 3a*	Anti-EM	N	HD after 10 days
9	15	F	55	N	Marsh 3b*	Anti-EM & Anti-Gli IgA	N	HD after 8 days
10	7	F	28	Y	Marsh 3*	Anti-tTG, Anti-EM & Anti-Gli	N	Death by RFS
11	8	M	67	N	Marsh 3a	** HLA-DR4-DQ8	N	I after 2 weeks
12	16	M	43	N	Marsh 4	Anti-tTG IgA	N	I after 5 days
13	9	M	46	N	Marsh 3c	Anti-tTG IgA & Anti-Gli	N	I after 2 days
14	17	M	83	N	Marsh 3*	Anti-EM IgA	N	I with diet
15	18	F	30	N	Marsh 3*	Anti-EM IgA	N	I with diet
16	19	F	26	N	Marsh 3b*	Anti-EM & Anti-Gli	N	I with diet
17	21	F	24	N	Marsh 3c	Anti-tTG	N	I after 8 days
18	20	F	50	N	Marsh 3*	Anti-tTG & Anti-EM	Y	I after 3 weeks
19	4	F	34	NA	Marsh 3b	Anti-tTG	Y	HD after 7 days
20	4	M	51	NA	Marsh 3c	Anti-tTG & Anti-EM	Y	HD after 11 days
21	4	F	48	NA	Marsh 3b	**	N	HD after 3-4 days
22	4	M	70	NA	Marsh 3a	Anti-tTG	N	NA
23	4	F	48	NA	Marsh 3a	NA	N	HD after 7 days
24	4	F	68	NA	Marsh 3a	Anti-tTG	Y	HD after 5 days
25	4	F	67	NA	Marsh 3c	Anti-tTG	N	HD after 8 days
26	4	F	74	NA	Marsh 3c	Anti-tTG	Y	HD after 7 days
27	4	M	65	NA	Marsh 3a	Anti-tTG & anti-EM	N	HD after 10 days
28	4	M	68	NA	Marsh 3b	Anti-tTG & anti-EM	N	HD after 11 days
29	4	F	65	NA	Marsh 3c	Anti-tTG	Y	HD after 13 days
30	4	F	49	NA	Marsh 3a	Anti-tTG & anti-EM	Y	HD after 4 days
31	22	F	52	NA	Marsh 3*	Anti-Gli & anti-EM	NA	NA

CS = corticosteroid; EM = endomysium; F = female; Gli = Gliadin; HD = hospital discharge; I = improvement; M = male; NA = not available; N = no; Ref. = reference; RFS = refeeding syndrome; tTG = transglutaminase; Y = yes; ys = years; * = Histological reports were adapted to the Marsh-Oberhuber classification by the authors according to the original article's description; ** = IgA deficiency.

Table 2. Criteria for the diagnosis of celiac crisis (Jamma et al.⁴).

Acute onset or rapid progression of gastrointestinal symptoms attributable to celiac disease requiring hospitalization and/or parenteral nutrition along with at least two of the following:

- Signs of severe dehydration, including hemodynamic instability and/or orthostatic changes
- Renal dysfunction, creatinine level, >2.0 g/dL
- Metabolic acidosis, pH <7.35
- Hypoproteinemia (albumin level, <3.0 g/dL)
- Abnormal electrolyte levels including hyponatremia/hyponatremia, hypocalcemia, hypokalemia, or hypomagnesemia
- Weight loss >5 kg

hospitalization, weight loss >10 lbs in 45 days, hypocalcemia, and hypoproteinemia. In addition, determinations of IgA anti-transglutaminase antibody (anti-tTG IgA), IgA anti-gliadin antibody (anti-Gli IgA), and IgA endomysial antibody (anti-EM IgA) were positive in high titers, in accordance with most of the described cases.⁴ The endoscopic feature of scalloping of the duodenal mucosa, and the histopathological findings of crypt hyperplasia, villous atrophy, and lymphocytic infiltration, are also characteristic of CD.

The treatment of CC in the patient herein started with a gluten-free diet, parenteral fluid replacement, and nutritional support. With such measures we observed a substantial clinical improvement very quickly, which occurs in about 50% of patients with CC.⁴ Ciacci et al.²³ have shown that the use of budesonide improves both the histology and the parameters of absorption in CD, possibly by restoring brush border epithelium enzymes and reducing mucosal inflammation. A brief course of prednisone or budesonide should be considered when standard therapy does not result in rapid improvement.⁴ However, the use of corticosteroids may aggravate electrolyte disturbances once it contributes to the depletion of potassium, magnesium, and phosphate.¹¹

Over the past decade, the prevalence of CC has increased, which is probably due to the development of diagnostic criteria, suggesting previous underdiagnosed cases.

This case report shows the importance of being aware of the diagnosis of CC for severe, chronic diarrhea in adults. A gluten-free diet is the only evidence-based intervention; nevertheless, the use of additional interventions, such as corticosteroids and parenteral nutrition, has been reported.

REFERENCES

1. Fasano A, Catassi C. Current approaches to diagnosis and treatment of celiac disease: an evolving spectrum. *Gastroenterology*. 2001;120(3):636-51. <http://dx.doi.org/10.1053/gast.2001.22123>. PMID:11179241.
2. Gujral N, Freeman HJ, Thomson AB. Celiac disease: prevalence, diagnosis, pathogenesis and treatment. *World J Gastroenterol*. 2012;18(42):6036-59. <http://dx.doi.org/10.3748/wjg.v18.i42.6036>. PMID:23155333.
3. Wolf I, Mouallem M, Farfel Z. Adult celiac disease presented with celiac crisis: severe diarrhea, hypokalemia, and acidosis. *J Clin Gastroenterol*. 2000;30(3):324-6. <http://dx.doi.org/10.1097/00004836-200004000-00026>. PMID:10777199.
4. Jamma S, Rubio-Tapia A, Kelly CP, et al. Celiac crisis is a rare but serious complication of celiac disease in adults. *Clin Gastroenterol Hepatol*. 2010;8(7):587-90. <http://dx.doi.org/10.1016/j.cgh.2010.04.009>. PMID:20417725.
5. Ozaslan E, Koseoglu T, Kayhan B. Coeliac crisis in adults: report of two cases. *Eur J Emerg Med*. 2004;11(6):363-5. <http://dx.doi.org/10.1097/00063110-200412000-00015>. PMID:15542999.
6. Gutiérrez S, Toro M, Cassar A, et al. Crisis celíaca: presentación con diátesis hemorrágica. *Acta Gastroenterol Latinoam*. 2009;39(1):53-4. PMID:19408740.
7. Hammami S, Aref HL, Khalfa M, Kochtalli I, Hammami M. Refeeding syndrome in adults with celiac crisis: a case report. *J Med Case Rep*. 2018;12(1):22. <http://dx.doi.org/10.1186/s13256-018-1566-6>. PMID:29382373.
8. Krishna K, Krishna SG, Coviello-malle JM, Yacoub A, Hutchins LF. Celiac crisis in a patient with chronic lymphocytic leukemia and hypogammaglobulinemia. *Clin Res Hepatol Gastroenterol*. 2011;35(1):70-3. <http://dx.doi.org/10.1016/j.gcb.2010.08.002>. PMID:20822871.
9. Bul V, Slesman B, Boulay B. Celiac disease presenting as profound diarrhea and weight loss—a Celiac crisis. *Am J Case Rep*. 2016;17:559-61. <http://dx.doi.org/10.12659/AJCR.898004>. PMID:27492679.

10. Tiwari A, Qamar K, Sharma H, Almadani SB. Urinary tract infection associated with a Celiac crisis: a preceding or precipitating event? *Case Rep Gastroenterol*. 2017;11(2):364-8. <http://dx.doi.org/10.1159/000475921>. PMID:28626385.
11. Almeida-Menezes M, Ribeiro-Cabral VL, Lorena SS. Celiac crisis in adults: a case report and review of the literature focusing in the prevention of refeeding syndrome. *Rev Esp Enferm Dig*. 2017;109(1):67-8. PMID:26912167.
12. Mrad RA, Ghaddara HÁ, Green PH, El-Majzoub N, Barada KA. Celiac Crisis in a 64-year-old woman: An unusual cause of severe diarrhea, acidosis, and malabsorption. *ACG Case Reports J*. 2015;2(2):95-7. PMID:26157925.
13. Kelly E, Cullen G, Aftab AR, Courtney G. Coeliac crisis presenting with cytomegalovirus hepatitis. *Eur J Gastroenterol Hepatol*. 2006;18(7):793-5. <http://dx.doi.org/10.1097/01.meg.0000224471.28626.a6>. PMID:16772840.
14. Yilmaz B, Aksoy EK, Kahraman R, et al. Atypical presentation of celiac disease in an elderly adult: Celiac crisis. *J Am Geriatr Soc*. 2015;63(8):1712-4. <http://dx.doi.org/10.1111/jgs.13583>. PMID:26289701.
15. Özaskan E, Köseoglu T, Kayhan B. Coeliac crisis in adults: report of two cases. *Eur J Emerg Med*. 2004;11(6):363-5. <http://dx.doi.org/10.1097/00063110-200412000-00015>. PMID:15542999.
16. Sbai W, Bourgain G, Luciano L, et al. Celiac crisis in a multi-trauma adult patient. *Clin Res Hepatol Gastroenterol*. 2016;40(3):e31-2. <http://dx.doi.org/10.1016/j.clinre.2015.10.003>. PMID:26547137.
17. Parry J, Acharya C. Celiac crisis in an older man. *J Am Geriatr Soc*. 2010;58(9):1818-9. <http://dx.doi.org/10.1111/j.1532-5415.2010.03052.x>. PMID:20863356.
18. Toyoshima MTK, Queiroz MS, Silva MER, Corrêa-Giannella MLC, Nery M. Celiac crisis in an adult type 1 diabetes mellitus patient: a rare manifestation of celiac disease. *Arq Bras Endocrinol Metabol*. 2013;57(8):650-2. <http://dx.doi.org/10.1590/S0004-27302013000800011>. PMID:24343635.
19. Atikou A, Rabhi M, Hidani H, El Alaoui Faris M, Toloune F. Coeliac crisis with quadriplegia due to potassium depletion as presenting feature of coeliac disease. *Rev Med Interne*. 2009;30(6):516-8. <http://dx.doi.org/10.1016/j.revmed.2008.11.012>. PMID:19249140.
20. Al Shammeri O, Duerksen DR. Celiac crisis in an adult on immunosuppressive therapy. *Can J Gastroenterol*. 2008;22(6):574-6. <http://dx.doi.org/10.1155/2008/453520>. PMID:18560637.
21. Chen A, Linz CM, Tsay JL, Jin M, El-Dika SS. Celiac crisis associated with herpes simplex virus esophagitis. *ACG Case Rep J*. 2016;3(4):e159. PMID:27921058.
22. Akbal E, Erbağ G, Binnetoğlu E, Güneş F, Bilen YG. An unusual gastric ulcer cause: celiac crisis. *Wien Klin Wochenschr*. 2014;126(19-20):661-2. <http://dx.doi.org/10.1007/s00508-014-0588-3>. PMID:25234934.
23. Ciacci C, Maiuri L, Russo I, et al. Efficacy of budesonide therapy in the early phase of treatment of adult coeliac disease patients with malabsorption: An in vivo/in vitro pilot study. *Clin Exp Pharmacol Physiol*. 2009;36(12):1170-6. <http://dx.doi.org/10.1111/j.1440-1681.2009.05211.x>. PMID:19473192.

Author contributions: All authors contributed equally for this work. Ribeiro-Vale R, Conci NS, Santana AP, Pereira MB, Menezes NYH made the literature research and wrote the manuscript under the supervision of Takayasu V and Laborda LS who also guided the patient's investigation and treatment. Felipe-Silva AS was the pathologist in charge of the histological diagnosis. All authors proofread and approved the manuscript's final version.

Informed consent was obtained for this case report and the manuscript was approved by the Institutional Ethics committee.

Conflict of interest: None

Financial support: None

Submitted on: May 3rd, 2018

Accepted on: June 5th, 2018

Correspondence

Romulo Ribeiro do Vale

Internal Medicine Department - Faculty of Medicine - University of São Paulo (USP)

Rua Dr. Ovídio Pires de Campos, 171, ap. 101 – São Paulo/SP – Brazil

CEP: 05403-908

Tel: +55 (32) 99132-3931

romulorvale@gmail.com