

Fas-ligand and caspase-3 positivity in three cases of histiocytic sarcoma: a different etiopathogenic pathway?

Cristiano Claudino Oliveira^a, Rafael Bispo Paschoalini^b,
Maria Aparecida Custódio Domingues^a

How to cite: Oliveira CC, Paschoalini RB, Domingues MAC. Fas-ligand and caspase-3 positivity in three cases of histiocytic sarcoma: a different etiopathogenic pathway? Autops Case Rep [Internet]. 2018;8(1):e2018001. <http://dx.doi.org/10.4322/acr.2018.001>

ABSTRACT

Histiocytic sarcoma (HS) is a rare malignant neoplasia of hematopoietic origin and unknown etiology. We studied three patients with histiocytic sarcoma reviewing the morphological and immunohistochemical aspects. We evaluated in particular, if apoptosis may be unbalanced in this disease. All cases have morphological and immunohistochemical features consistent with the diagnosis of histiocytic sarcoma. The markers CD163, CD68, vimentin, lysozyme, and S-100 were positive in all cases. Similarly, the three samples were positive for Fas-ligand and Caspase-3. It is well-known that neoplasms may induce increased levels of Fas-ligand with the blockade of the apoptosis process. In the context of HS, the increased Fas-ligand expression represents a new area for research. Indeed, it is linked to proinflammatory stimulus and, maybe with the association of an infection.

Keywords

Histiocytic sarcoma; Diagnosis; Immunohistochemistry.

Dear editors,

Histiocytic sarcoma (HS) is a rare hematopoietic malignancy of unknown etiology.^{1,2} The diagnosis is made after ruling out other neoplasms such as melanoma, undifferentiated carcinomas, and anaplastic lymphomas.^{2,3} The use of immunohistochemical markers such as CD163, CD68, and lysozyme is mandatory for a definitive diagnosis.² The histiocytic marker CD163 has been proposed as the most specific.^{2,3}

We present the immunohistochemical behavior of apoptotic marker pathways in three cases of HS under our service. We believe that the apoptosis' mechanisms might contribute to understanding the etiology of this disease.

The first case is a 30-year-old man with painful cutaneous lesions on the left thorax, intermittent fever, unmeasured weight loss and bilateral cervical/axillary adenomegaly. The second case is a 66-year-old woman with four months of non-painful left cervical adenomegaly, without B-symptoms. She had a melanoma 23 years ago. And, the third patient is a 42-year-old woman with abdominal pain and a palpable mass in the small intestine.

We reviewed the morphological aspects, using the criteria supported by Hornick et al.⁴ These histopathological aspects were (i) cell size; (ii) chromatin pattern; (iii) evident nucleolus; (iv) nuclear inclusion;

^a São Paulo State University (UNESP), Botucatu School of Medicine (FMB), Department of Pathology. Botucatu, SP, Brazil.

^b PhD Pathology Laboratory. São Paulo, SP, Brazil.



(v) cytoplasm aspect; (vi) presence of bizarre types of cell; (vii) the presence of giant cells; and (viii) the presence of Reed-Sternberg-like cells or rhabdoid cells or xanthomized cells. Other relevant morphological aspects, also cited by literature, are cohesivity, epithelioid features, fusiform features, inflammatory infiltrate, phagocytosis, apoptosis, mitosis, necrosis, and hemosiderin.^{2,4}

We also performed the immunohistochemistry study with cytokeratin (AE1/AE3), EMA, Vimentin, S100 protein, HMB-45, Melan-A, Myeloperoxidase (MPO), CD21, CD1a, CD35, CD45, CD15, CD30, CD20, CD3, CD68, Lysozyme, and CD163. Additionally, we used Fas Ligand, Bax and Caspase-3 to study apoptosis. For immunohistochemical characterization, the antibody-staining pattern was considered and classified as either diffuse or focal.

We confirmed the diagnosis of HS in all three cases. Twelve relevant morphological criteria were simultaneously present in all the HS cases²⁻⁴ with minimal variability. There were: medium to large cell

size, vacuolated chromatin, irregular cell membrane, intranuclear inclusion, vacuolar eosinophilic cytoplasm, the presence of bizarre cells, cohesivity, epithelioid features, phagocytosis, inflammatory background, apoptosis and hemosiderin (Table 1).

The final immunohistochemical characterization of all the HS cases is summarized in Table 2. CD163, CD68, vimentin, and lysozyme were positive in all patients. Only S-100 protein was not uniform, and its positivity was focal or irregular. Concerning apoptosis, two markers showed positive results in all three cases: Fas-ligand and caspase-3. The Bax marker was negative in all of the cases. Figure 1 and 2 show some images of the results.

Fas and Fas-ligand are transmembrane glycoproteins, whose connections can start apoptosis.^{5,6} Fas and Fas-ligand are also named CD95 and CD95L and are part of the tumor necrosis factor receptor family. Natural ligand (CD95L or Fas-ligand) or agonistic antibodies may stimulate the receptor.⁷ Fibroblasts, epithelial cells, tumor cells and hematopoietic cells have

Table 1. Morphological comparison of the three cases

Morphology	Case #1	Case #2	Case #3
cell size	Cells proportional to 4 lymphocytes	Cells proportional to 6 lymphocytes	Cells proportional to 4 lymphocytes
vacuolated chromatin	Present	Present	Present
irregular nuclear membrane	Present	Present	Present
inclusion	Present	Present	Present
vacuolated eosinophilic cytoplasm	Present	Present	Present
bizarre cells	Present (few)	Present	Present
cohesivity	Present	Present	Present
epithelioid features	Present	Present	Present
inflammatory infiltration	Present (polymorphonuclear)	Present (lymphocytic)	Present (lymphocytic and eosinophilic)
phagocytosis	Present	Present	Present
apoptosis	Present	Present	Present
hemosiderin	Present	Present	Present
nucleolus	Present (Variable)	Present	Present (Variable)
"Reed-Sternberg-like" cells	Present (low number)	Present	Present
rhabdoid cells	Present	Absent	Present
giant cells	Absent	Present	Present
xanthomatous cells	Absent	Absent	Present
fusiform appearance	Absent	Present	Present
mitotic figures	Present (low number)	Present	Present
necrosis	Present	Absent	Present (minimal)

Table 2. Comparative immunohistochemical study of the three cases

Positive (all)	Negative (all)	Variable
CD163 (diffuse)	AE1/AE3	CD45*
CD68 (diffuse)	EMA	CD30*
Vimentin (diffuse)	MELAN-A	
Lysozyme (diffuse)	CD20	
S-100 (focal)	CD3	
Caspase (focal)	CD15	
Fas-ligand (diffuse)	MPO	
	CD21	
	CD35	
	CD1a	
	HMB45	
	Bax	

*A cutaneous lesion was present only in case 01.

Fas receptors. Inflammatory, necrosis and bacterial infections may activate the Fas-ligand. In microbial infections, there is a marked proinflammatory scenario with activation of Fas-ligand and therefore Fas-ligand induced apoptosis.⁵

Fas/FasL has an important function in killing cancer cells. Cytotoxic lymphocytes recognize the tumor cells in an antigen-specific mechanism and these cells are attacked by direct systems: perforin/granzyme or the CD95/CD95L engagement. Other pathways activated an upregulation of TNF α and INF γ , which cause more expression of Fas receptors, inducing cell death. However, the Fas/Fas ligand system plays many roles in cancer. Indirect roles are the suppression of the immune response in the cancer micro-environment by either tumor-generated CD95L or by CD95L expressed by endothelial cells. The main direct effect is the promotion of tumor growth and invasiveness. Another

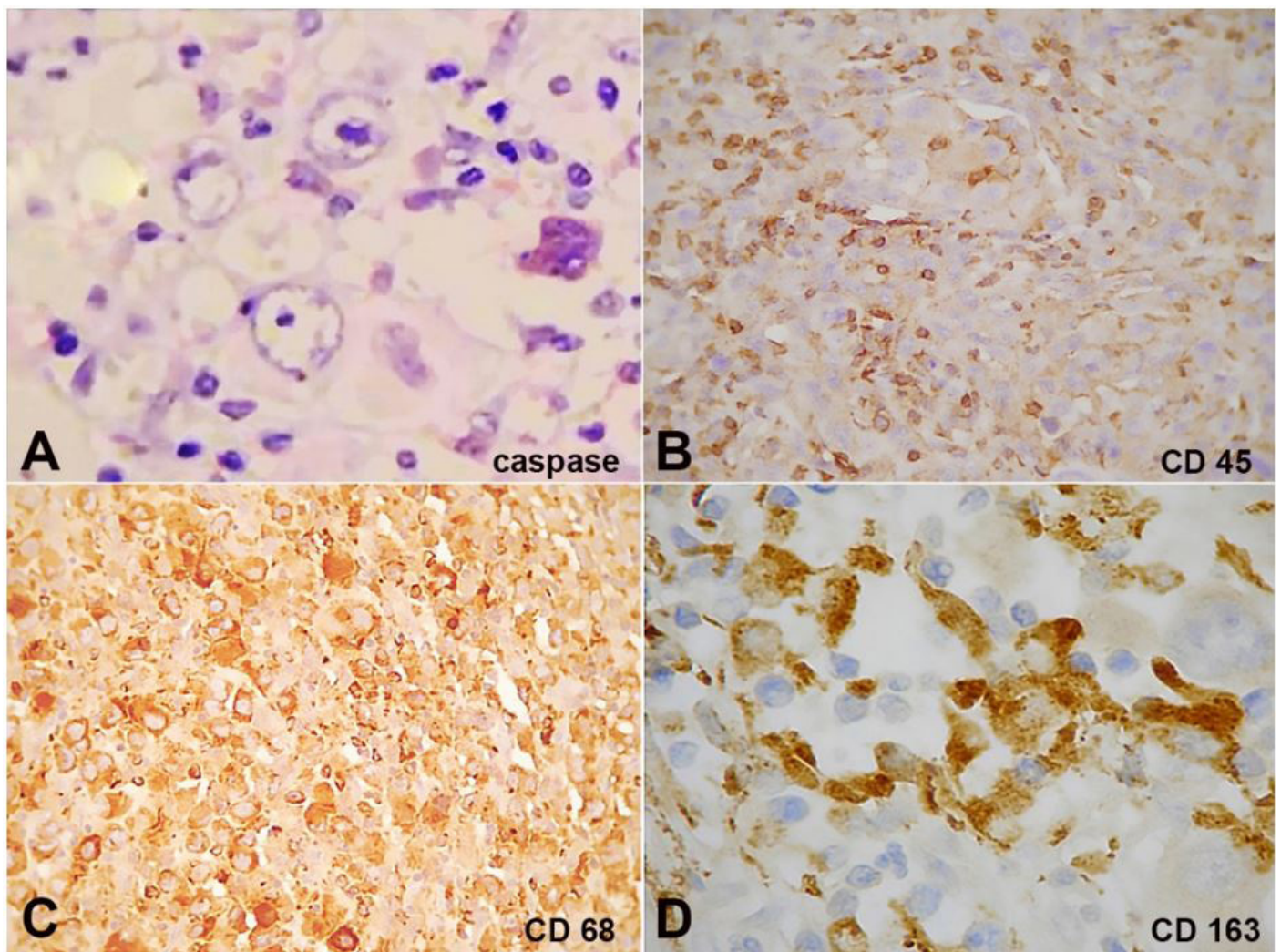

Figure 1. Immunohistochemical markers. **A** – Caspase 3, focal, 200x; **B** – CD45, in histological section of skin, 200x; **C** – CD68, diffuse, 400x; **D** – CD163, diffuse, 400x.

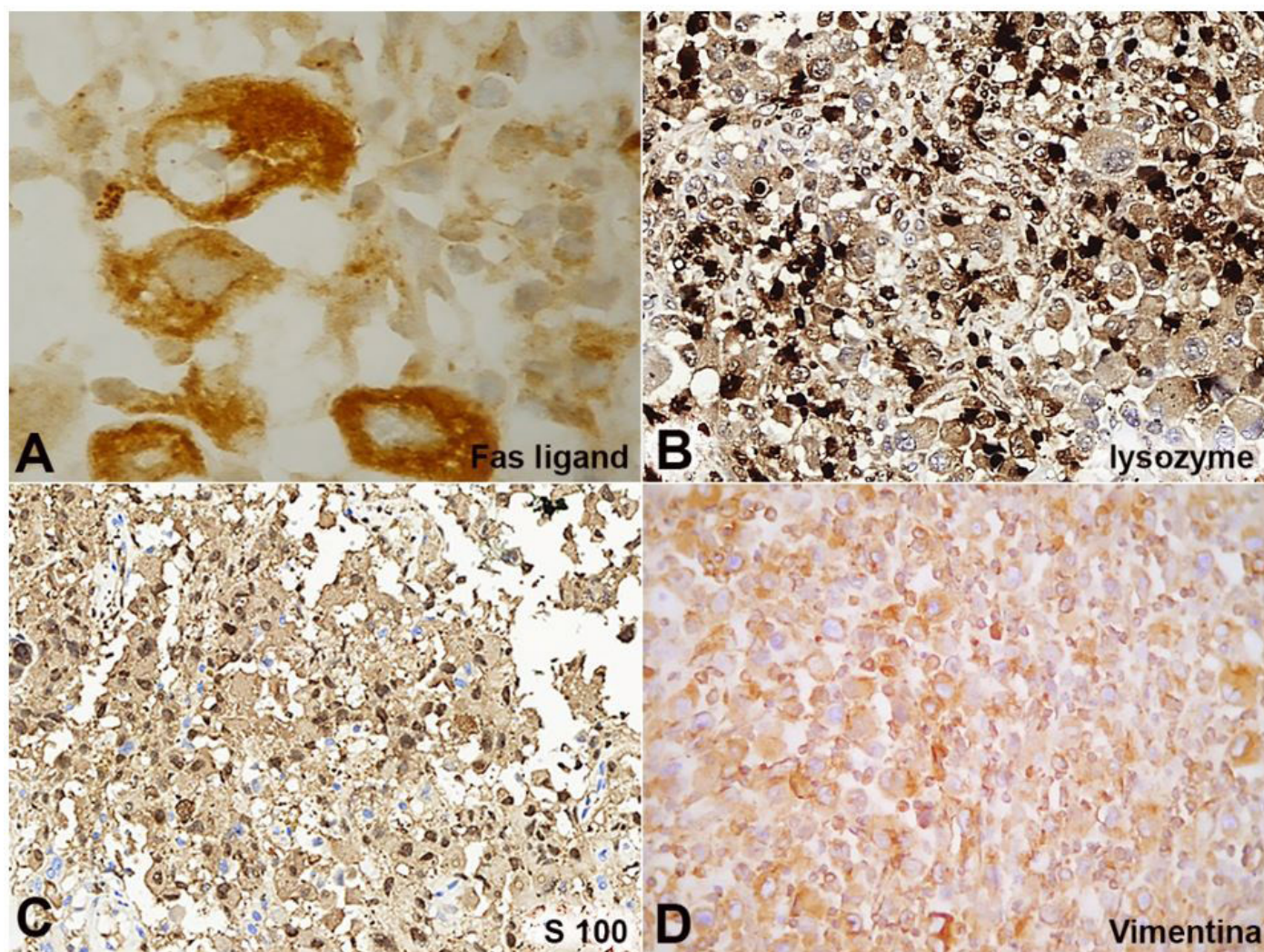

Figure 2. Immunohistochemical markers. **A** – Fas-ligand, diffuse, 1000x; **B** – Lysozym, diffuse, 200x; **C** – S-100, focal, 200x; and **D** – Vimentin, diffuse, 400x.

point is the low baseline level of CD95/CD95L signaling in cancer cells which is important for their survival.⁷

Cancers such as hepatocellular and esophageal carcinoma, lymphoma, melanoma and gastric adenocarcinoma express Fas-ligand, inducing apoptosis by the T-cell, which presents the Fas receptor. Fas-ligand was primarily recognized as associated with the remodeling tissue and deletion of potentially autoreactive cell in thymus, maintaining immune tolerance. Thus, the apoptosis process occurs, again, in a context of inflammation, in this case, due to a neoplasm.^{5,6}

The relationship of apoptosis reduction and lymphoma was first described in the follicular lymphoma due to positive Bcl-2, an anti-apoptotic protein, followed by other neoplasms with imbalances of pro-apoptotic and anti-apoptotic factors.⁶ In some

types of leukemia the Fas-ligand is expressed on the plasmatic membrane of the neoplastic cells, which bind to T-cell with Fas expression. Due to this coupling, apoptosis ensues, and the immune action against the tumor is blocked.^{5,6}

Here, we present an unusual finding of HS. Apoptosis and neoplasms have been studied for many years, but, in the context of HS, we could not find any report on this observation in humans. HS is an aggressive and a controversial disease in the literature. Therefore, supplementary knowledge about its etiology is needed.

These three cases are not conclusive due to the small series' size. However, they represent another possibility in understanding HS. In addition to the potential site for future therapies, the inquiry remains on finding out what factors may stimulate Fas-ligand.

Infection and the inflammatory response as well as the microenvironment alterations are possibilities that may contribute to neoplasm growth.

REFERENCES

1. Swerdelow SH, Campo E, Harris ES, et al. WHO Classification of tumours of haematopoietic and Lymphoid Tissues. 5th ed. Lyon: International Agency for research on Cancer; 2017.
2. Emile JF, Abia O, Fraita S, et al. Revised classification of histiocytoses and neoplasms of the macrophage-dendritic cell lineages. *Blood*. 2016;127(22):2672-81. PMID:26966089. <http://dx.doi.org/10.1182/blood-2016-01-690636>.
3. Swerdlow SH, Campo E, Pileri SA, et al. The 2016 revision of the World Health Organization classification of lymphoid neoplasms. *Blood*. 2016;127(20):2375-90. PMID:26980727. <http://dx.doi.org/10.1182/blood-2016-01-643569>.
4. Hornick JL, Jaffe ES, Fletcher CDM. Extranodal histiocytic sarcoma: clinicopathologic analysis of 14 cases of a rare epithelioid malignancy. *Am J Surg Pathol*. 2004;28(9):1133-44. PMID:15316312. <http://dx.doi.org/10.1097/01.pas.0000131541.95394.23>.
5. Caulfield AJ, Lathem WW. Disruption of Fas-Fas ligand signaling, apoptosis and innate immunity by bacterial pathogens. *PLoS Pathog*. 2014;10(8):e1004252. PMID:25101900. <http://dx.doi.org/10.1371/journal.ppat.1004252>.
6. Bergantini APF, Castro FA, Souza AM, Fett-Conte AC. Chronic myeloid leukemia and the Fas-FasL system. *Rev Bras Hematol Hemoter*. 2005;27(2):120-5.
7. Peter ME, Hadji A, Murmann AE, et al. The role of Cd95 and CD95 ligand in cancer. *Cell Death Differ*. 2015;22(4):549-59. PMID:25656654. <http://dx.doi.org/10.1038/cdd.2015.3>.

Author contributions: Paschoalini RB was responsible for the collection of cases, participating in design and development. Domingues MAC conceived the project, coordinating the activities of the pathology. Oliveira CC took part in the events of the pathology aspects of the project and elaborated the manuscript. All the authors approved the final version.

This communication was approved by the local ethical committee.

Conflict of interest: None

Submitted on: September 9th, 2017

Accepted on: December 1st, 2017

Correspondence

Cristiano Claudino Oliveira
 Department of Pathology - Botucatu School of Medicine (FMB) - São Paulo State University (UNESP)
 Distrito de Rubião Junior, s/n – Botucatu/SP – Brazil
 CEP: 18618-000
 Phone: +55 (14) 3811-6238
cristiano_c_oliveira@hotmail.com