Lehigh Valley Health Network

LVHN Scholarly Works

Department of Medicine

Abdominal TB, More to Abdominal Masses and Symptoms Than Meets the Eye

Johnathon Dallarosa MD Lehigh Valley Health Network, Johnathon.Dallarosa2@lvhn.org

Breanna S. Goldner DO Lehigh Valley Health Network, Breanna.Goldner@lvhn.org

Follow this and additional works at: https://scholarlyworks.lvhn.org/medicine



Part of the Internal Medicine Commons

Published In/Presented At

Dallarosa, J. Goldner, B. S. (2019, October 20-23). Abdominal TB, More to Abdominal Masses and Symptoms Than Meets the Eye. Poster Presented at: CHEST, New Orleans.

This Poster is brought to you for free and open access by LVHN Scholarly Works. It has been accepted for inclusion in LVHN Scholarly Works by an authorized administrator. For more information, please contact LibraryServices@lvhn.org.

Abdominal TB, More to Abdominal Masses and Symptoms Than Meets the Eye

John DallaRosa, MD, Breanna S. Goldner, DO

Department of Internal Medicine, Lehigh Valley Health Network, Allentown, Pa.

Case Presentation

79 year-old male with past medical history of achalasia treated with myotomy, TIA, seizure disorder and hyperlipidemia initially admitted 5/25-6/2 for sepsis and encephalopathy. He was found to have Clostridium subterminale bacteremia. Concern for Gl origin, CT chest abdomen pelvis was done showing an ilealcecal region mass/inflammation, with partial obstructive physiology, and significant pulmonary infiltrates. He had a colonoscopy with biopsy showing non-necrotizing granulomas. CEA was negative and metastasis was not seen on repeat imaging. An elective right hemicolectomy was done to resect the mass concerning for malignancy and cause of the bacteremia. Pathology was done on the specimen showing granulomas and mycobacterium. The patient was instructed to return to the hospital for workup and treatment. Imaging showed mediastinal lymphadenopathy. Quantiferon gold was positive. Two AFB cultures from bronchoscopy were done and were negative. The patient denied fever, chills, weight loss, being in jail, TB exposure, travel to endemic areas, or sick contacts. He was treated by ID with 4 drug therapy: isoniazide, rifampin, pyrazinamide, and ethambutol.

Conculsion

Though less common in developed countries and the US, abdominal mass is a known presentation of extrapulmonary TB, specifically involving the ileocolic region. Presentation is often nonspecific and overlaps with Crohn's and malignant symptoms. Biopsy is important as well as a thorough history for risk factors.

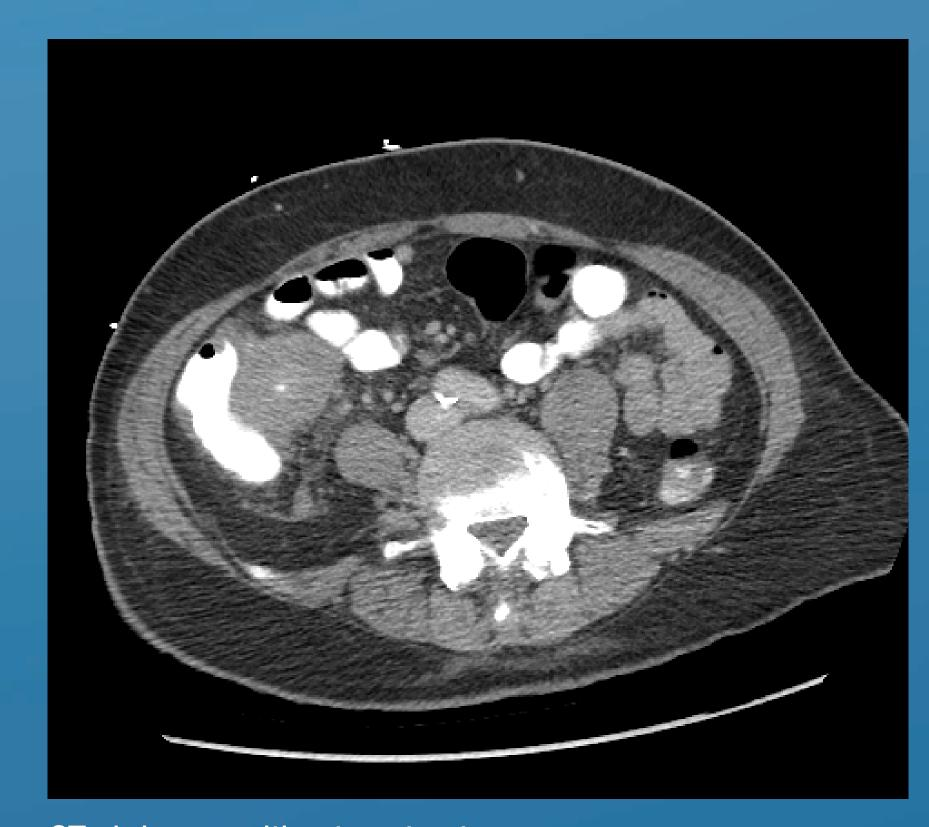

CT abdomen without contrast

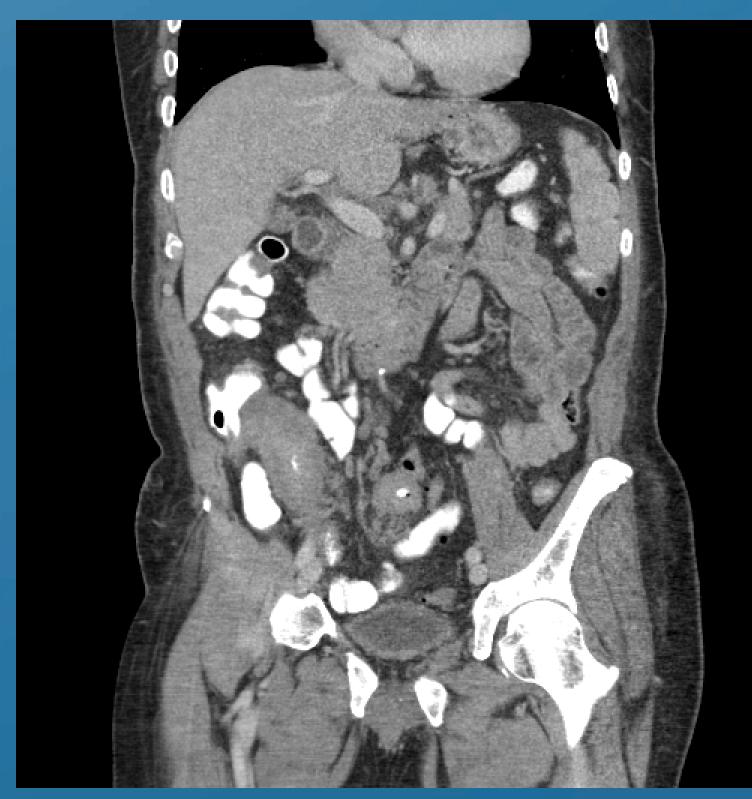

CT abdomen with contrast

REFERENCES

Rathi P, Gambhire P. Abdominal Tuberculosis. J Assoc Physicians India 2016; 64:38.

Hickey AJ, Gounder L, Moosa MY, Drain PK. A systematic review of hepatic tuberculosis with considerations in human immunodeficiency virus co-infection. BMC Infect Dis 2015; 15:209.

Edford Sinkala et al. Clinical and ultrasonographic features of abdominal tuberculosis in HIV positive adults in Zambia. BMCInfectious Diseases 2009, 9:44.

Uncommon in the developed world,
abdominal mass is a known presentation of
extra pulmonary tuberculosis with significant
overlap in presenting symptoms of common
disease such as Crohn's and cancer

Discussion/Key points

- Abdominal TB is the 4th most common extra pulmonary location
- TB has a predilection for the ileocolic region and is found there around 75 percent of cases(1)
- Diagnosis is made by testing ascetic fluid if ascites is present or from biopsy(2)
- Manifestations of abdominal TB vary: traditional TB symptoms such as fever and weight loss, abdominal pain, ascites, distension, and abdominal mass
- Intestinal TB clinical symptoms include intestinal colic, abdominal distension, chronic diarrhea, constipation, nausea, vomiting, and bleeding(3)
- Significant overlap in symptoms with Crohn's Dissease when no mass is found, and empirically treating with immunosuppression can lead to significant clinical deterioration
- The wound vacuum would then slowly remove dead tissue and passively achieve pneumonectomy





