Lehigh Valley Health Network LVHN Scholarly Works

Department of Medicine

Massive Hemoptysis in the Setting of Acute Mitral Regurgitation

Joseph Moran DO Lehigh Valley Health Network, Joseph.Moran@lvhn.org

George Prousi MD Lehigh Valley Health Network, george.prousi@lvhn.org

Ross Biggs DO Lehigh Valley Health Network, ross.biggs@lvhn.org

Nirupama Kakumanu MD, FCCP Lehigh Valley Health Network, Nirupama.Kakumanu@lvhn.org

Follow this and additional works at: https://scholarlyworks.lvhn.org/medicine Part of the <u>Cardiology Commons</u>, <u>Critical Care Commons</u>, <u>Internal Medicine Commons</u>, and the <u>Pulmonology Commons</u>

Published In/Presented At

Moran, J. Prousi, G. Biggs, R. Kakumanu, N. (2019, May). *Massive Hemoptysis in the Setting of Acute Mitral Regurgitation*. Poster Presented at: POMA 111th Annual Clinical Assembly, King of Prussia, PA.

This Poster is brought to you for free and open access by LVHN Scholarly Works. It has been accepted for inclusion in LVHN Scholarly Works by an authorized administrator. For more information, please contact LibraryServices@lvhn.org.

Massive Hemoptysis in the Setting of Acute Mitral Regurgitation

Joseph Moran, DO,¹ George Prousi, MD,¹ Ross Biggs, DO² and Nirupama Kakumanu, MD³ ¹Department of Medicine, ²Division of Cardiology and ³Division of Pulmonary and Critical Care Medicine, Lehigh Valley Health Network, Allentown, PA

INTRODUCTION

- Many pulmonary diseases can be complicated by hemoptysis, including tuberculosis, pneumonia, bronchiectasis, aspergilloma and malignancy.
- Cardiac etiologies are less common and thus, are often not initially considered in the differential diagnosis.
- An uncommon cardiac related cause of massive hemoptysis is acute mitral regurgitation (MR).
- The present case identifies clinical and imaging findings that when present, should prompt suspicion for acute MR as the cause of massive hemoptysis.

CASE PRESENTATION

- A 44 year-old male presented to the ED with shortness of breath and hemoptysis. History was non-contributory and vital signs were normal. A grade 3/6 pansystolic murmur and crackles of the right lower lung field were auscultated.
- Chest radiograph revealed patchy infiltrates predominantly of the right upper and lower lobe. A CT Scan of the chest with intravenous contrast revealed right-sided ground glass opacities and interlobular septal thickening.
- After admission, the patient developed massive hemoptysis and became hemodynamically unstable and hypoxic necessitating transfer to the ICU.
- Bronchoscopy revealed blood in the right main bronchus with therapeutic aspiration and no signs of active bleeding. Infectious studies and cytologies returned negative.
- On hospital day #2, transesophageal echocardiography was completed. The diagnosis was acute, severe, eccentric MR due to a ruptured chordae tendineae (CT) with associated flail P2 segment of the mitral valve.
- The patient underwent mitral valve repair with pathology of valvular tissue revealing significant myxoid degeneration. A post procedure transthoracic echocardiogram showed no MR and the patient had an uncomplicated recovery.

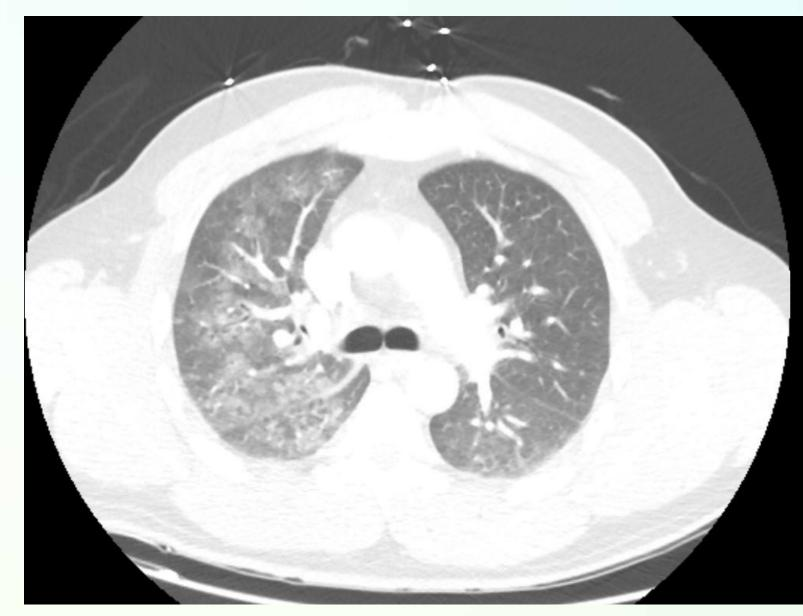

Figure 1: CT scan of the chest with intravenous contrast shows predominantly right sided ground glass opacities and interlobular septal thickening.

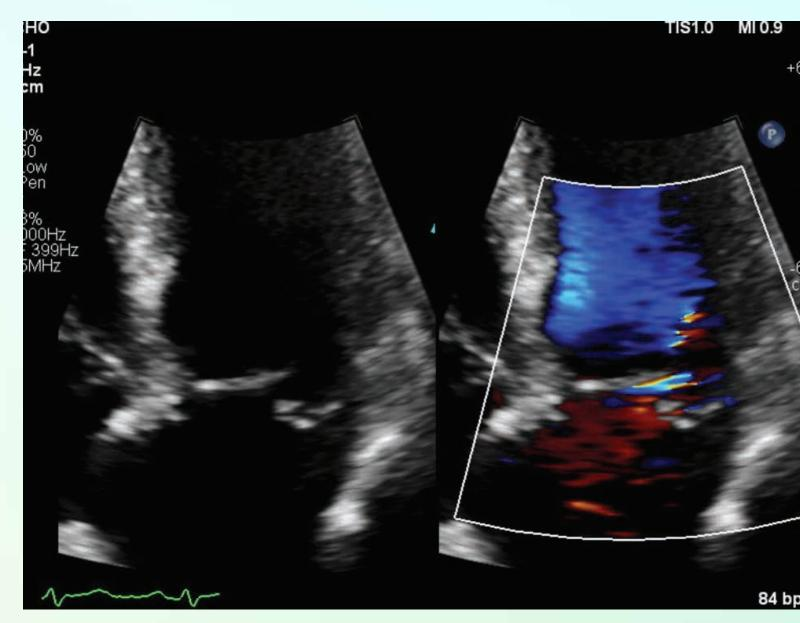

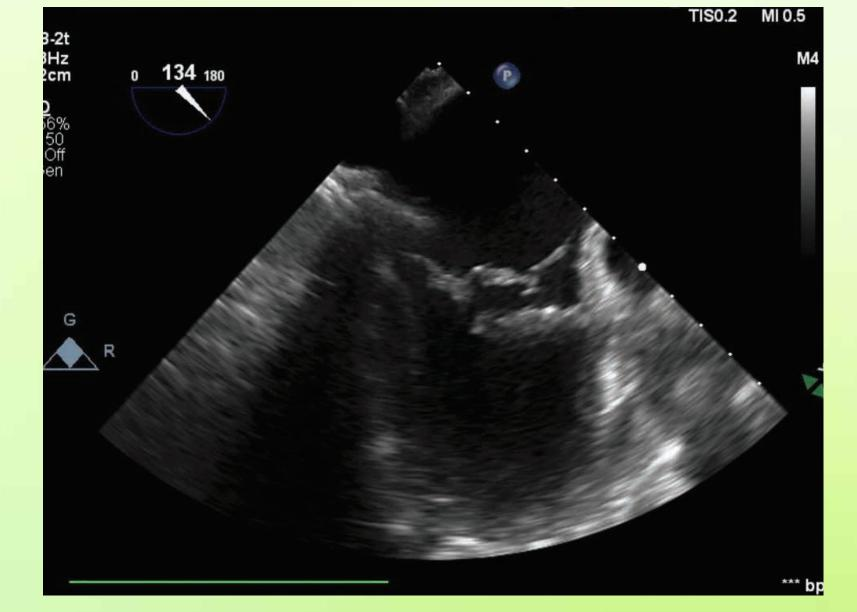

Figure 3: Transesophageal echocardiogram with mid-esophageal long axis view demonstrating mitral valve P2 segment prolapse with flail due to a ruptured chordae tendinae.

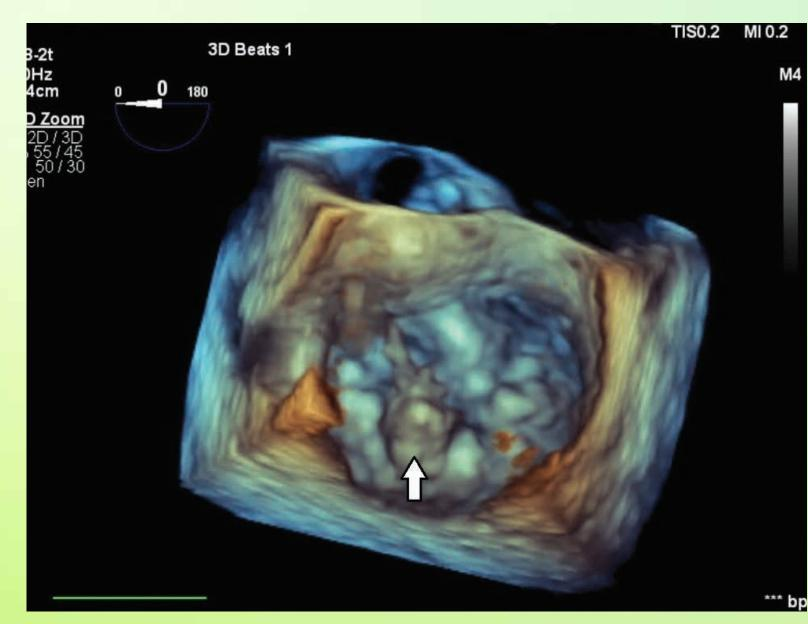

Figure 4: Transesophageal echocardiogram with 3D reconstruction – "Surgeon's View" – of the mitral valve demonstrating P2 segment prolapse with flail (white arrow) due to a ruptured chordae tendinae.

Figure 2: Transthoracic echocardiogram apical four chamber view demonstrating mitral valve posterior leaflet prolapse with associated severe eccentric mitral regurgitation.

DISCUSSION

- with acute MR.
- in case reports.

CONCLUSION

- definitive treatment.

REFERENCES

- doi:10.4266/kjccm.2015.30.3.202.
- Pulmonology. 2013; 2013: 179587.





Comparison of this case with others in literature suggests that our imaging findings of predominant right sided pulmonary edema in the setting of hemoptysis is consistent

• Additionally, the unilateral bleeding seen on bronchoscopy further suggests this etiology and has also been described

The physiologic explanation is thought to be that given the eccentric nature of the MR jet flow and abrupt onset in the setting of ruptured CT, only unilateral pulmonary vein mean capillary pressure is affected. Thus, cardiac causes of hemoptysis result from increased mechanical pressure in capillaries rather than the more typical inflammatory processes. In this case, work up for hemoptysis of pulmonary etiology was promptly initiated; however, given the exam and imaging findings, more prompt cardiac evaluation was indicated.

Acute MR is an uncommon cause of massive hemoptysis and non-traumatic cases are exceedingly rare.

The present case suggests that patients with massive hemoptysis and unilateral pulmonary edema on imaging warrant early cardiac evaluation as acute MR can be a cause of alveolar hemorrhage. Mitral valve repair is the

1. Chae WY, Park SJ, Song CW, Lee BH, Kim SH, Lee JH. Massive Hemoptysis due to Acute Mitral Regurgitation with Sporadic Primary Mitral Valve Prolapse. The Korean Journal of Critical Care Medicine. 2015; 30(3):202-206.

2. Marak CP, Joy PS, Gupta P, Bukovskaya Y, Guddati AK. Diffuse Alveolar Hemorrhage due to Acute Mitral Valve Regurgitation. Case Reports

3. Izarnotegui WV, Luna M. Diffuse Alveolar Hemorrhage Due To Severe Mitral Valve Regurgitation. Journal of the American College of Cardiology. 2015;65(10). doi:10.1016/s0735-1097(15)60721-5.

Lehigh Valley Health Network