Lehigh Valley Health Network LVHN Scholarly Works

Department of Medicine

Sudden Cardiac Death Associated with Malignant Mitral Valve Prolapse

Damon Mcenroe MD Lehigh Valley Health Network, Damon.Mcenroe@lvhn.org

Fnu Vikram MD Lehigh Valley Health Network, Fnu.Vikram@lvhn.org

Kailyn Mann DO Lehigh Valley Health Network, kailyn.mann@lvhn.org

Lohit Garg MD Lehigh Valley Health Network, lohit.garg@lvhn.org

Syed Rafay Ali Sabzwari Lehigh Valley Health Network, Rafay.Sabzwari@lvhn.org

See next page for additional authors

Follow this and additional works at: https://scholarlyworks.lvhn.org/medicine Part of the <u>Cardiology Commons</u>, and the <u>Internal Medicine Commons</u>

Published In/Presented At

McEnroe, D. Vikram, F. Mann, K. Garg, L. Sabzwari, S. R. A., Hawwa, N. (2019, March 16). Sudden Cardiac Death Associated with Malignant Mitral Valve Prolapse. Poster Presented at: The (ACC) American College of Cardiology 68th Annual Scientific meeting, New Orleans, Louisiana.

This Poster is brought to you for free and open access by LVHN Scholarly Works. It has been accepted for inclusion in LVHN Scholarly Works by an authorized administrator. For more information, please contact LibraryServices@lvhn.org.

Authors

Damon Mcenroe MD, Fnu Vikram MD, Kailyn Mann DO, Lohit Garg MD, Syed Rafay Ali Sabzwari, and Nael Hawwa MD

Sudden Cardiac Death Associated with Malignant Mitral Valve Prolapse

Damon McEnroe, MD, Fnu Vikram, MD, Kailyn Mann, DO, Lohit Garg, MD, Syed Rafay Ali Sabzwari, MD, Nael Hawwa, MD Lehigh Valley Health Network, Allentown, Pa.

BACKGROUND

Mitral Valve Prolapse (MVP) is caused by myxomatous valve leaflet changes. Malignant MVP is an understated cause of sudden cardiac death (SCD).

CASE

A 56 year old Female with history of MVP presented as a witnessed cardiac arrest while golfing. Patient received bystander CPR and was defibrillated once for Vfib with ROSC. EKG showed Non Sustained Ventricular Tachycardia (Figure 2). Patient completed therapeutic hypothermia with full neurologic recovery. Work up showed normal coronaries, Cardiac MRI with bileaflet MVP with moderate MR and mild inferobasilar scar (Figure 4), Mitral annular disjunction (Figure 5), normal ventricular size and systolic function.

EKG

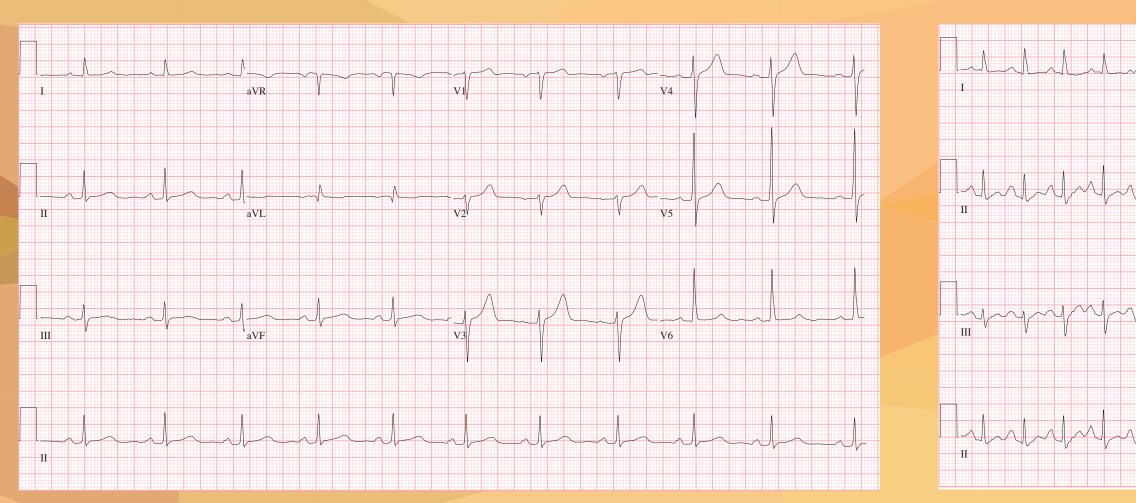

Figure 1: Baseline EKG.

Figure 2: EKG on arrival in Emergency Department.

REFERENCES

1. Sriram C.S., et.al.; J Am Coll Cardiol. (2013), July 16; 62(3) pp 222-230. 2. Kitkungvan D., et. Al.; J am Coll Cardiol. (2018), Aug., 72 (8) pp 823-834

RESULTS

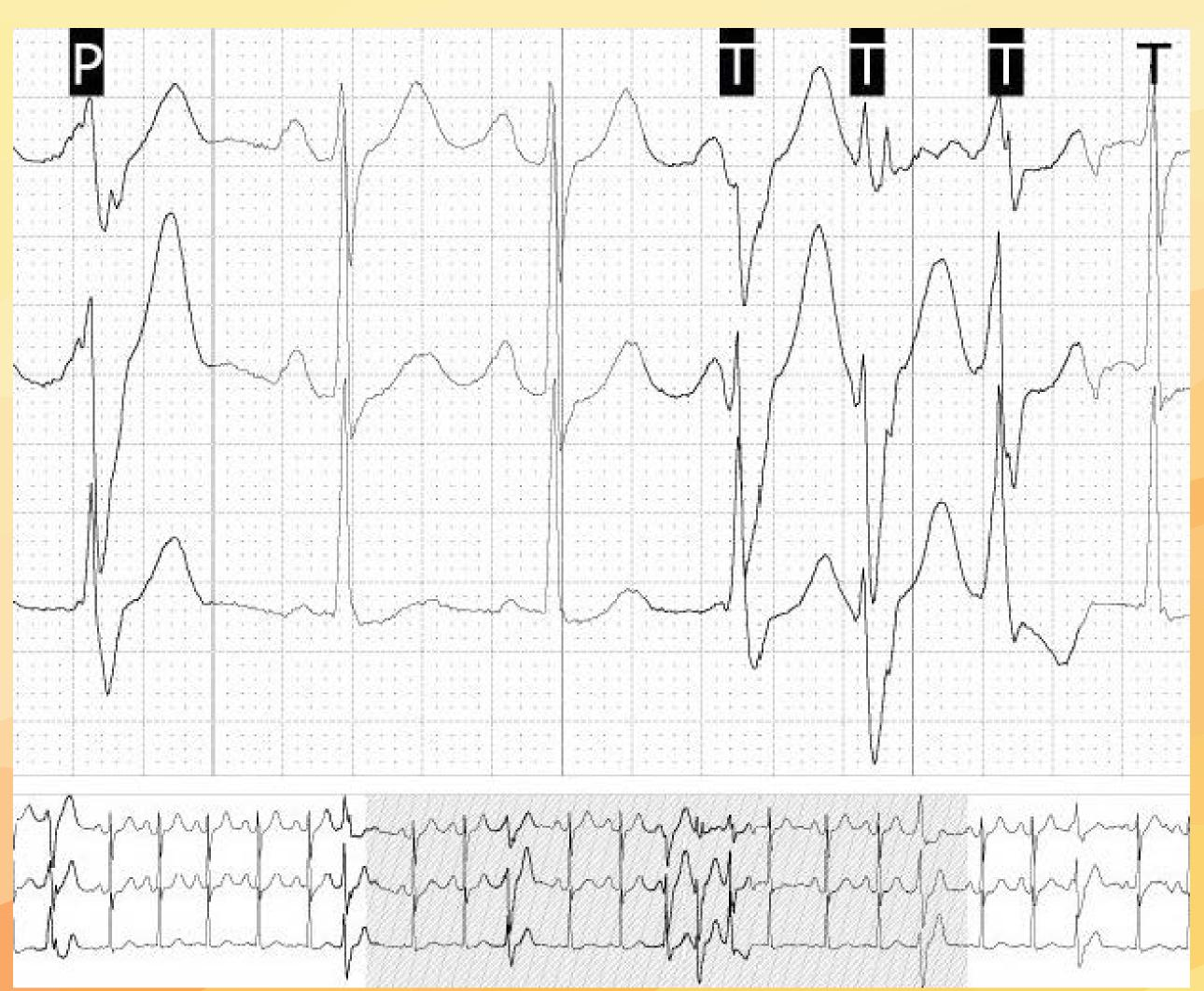

		M. VM	
hn	J	-MM-VM/	
fmlmfn			
fmlml			Anton

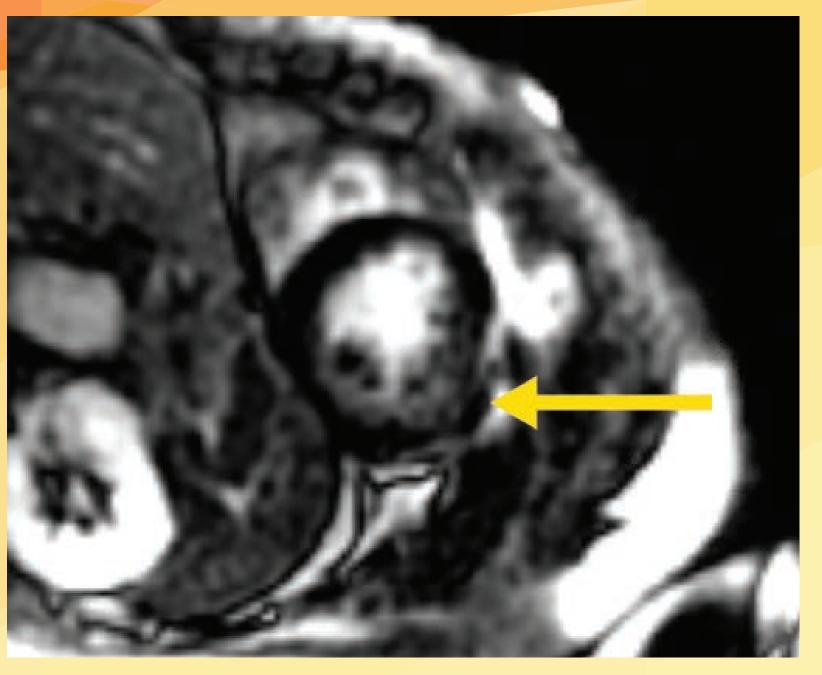

Figure 4: Cardiac MRI with late gadolinium enhancement, that is indicative of scar.

Figure 3: Ventricular triplet demonstrated on Holter Monitor months prior to the event.

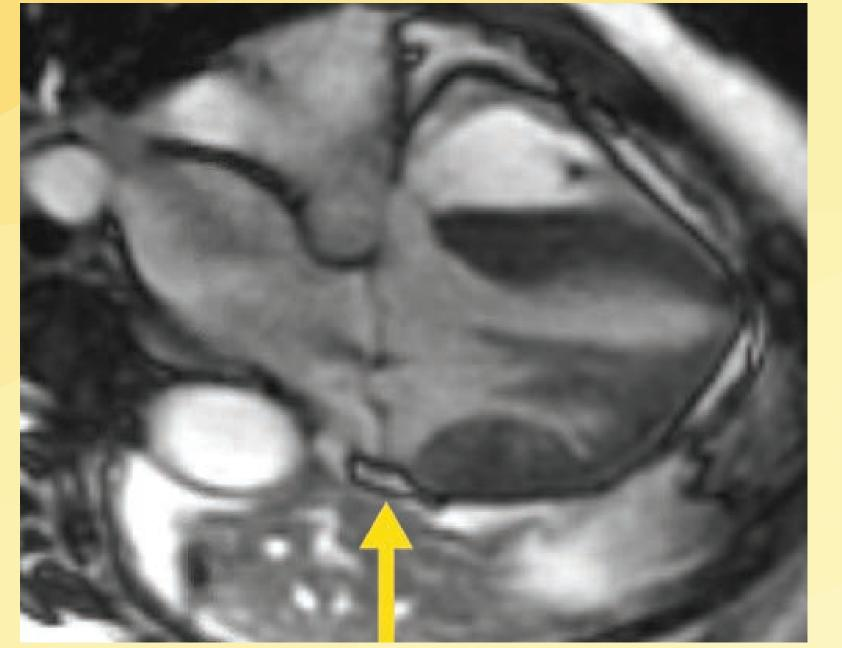

Figure 5: Mitral Annulus Disjunction on Cardiac MRI.

CONCLUSION

The patient had a previous Holter monitor with 3.7% PVC burden; with couplets and one triplet (figure 3), and was started on B blockers.

Malignant phenotype of MVP includes:

- Young women
- Bileaflet prolapse

The triad of substrate, trigger and transient excitation increase risk of SCD. MVP patients with scar have 7.7% risk of arrhythmic events compared to 2.5%.²

Overall risk for SCD has been described around 0.4%. The patient received an ICD for secondary prevention of SCD.

DISCUSSION

MVP has been associated with SCD, necessitating a formal risk stratification strategy. This includes Holter monitor, CMR for scar and more recently PET is being studied to detect stage of inflammation. Above information can be used to guide decision and timing for Mitral value intervention. Additionally, successful treatment with catheter ablation has been described.

Lehigh Valley Health Network

DISCLOSURES No financial disclosures for Damon McEnroe, Fnu Vikram



Biphasic or inverted T waves

Complex ventricular ectopy.¹