## Lehigh Valley Health Network LVHN Scholarly Works

Administration & Leadership

# CT Scanning Is Sufficient to Clear the Cervical Spine of Elderly Falls Less Than 5 Feet.

Douglas Lehman MD

Lehigh Valley Health Network, Douglas.Lehman@lvhn.org

Rovinder S. Sandhu MD

Lehigh Valley Health Network, Rovinder\_S.Sandhu@lvhn.org

Leslie Baga BSN
Lehigh Valley Health Network, Leslie.Baga@lvhn.org

Farheen Hussain MS Lehigh Valley Health Network

John J. Hong MD

Lehigh Valley Health Network, john\_j.hong@lvhn.org

Follow this and additional works at: https://scholarlyworks.lvhn.org/administration-leadership

Part of the <u>Business Administration</u>, <u>Management</u>, and <u>Operations Commons</u>, <u>Geriatrics Commons</u>, <u>Health and Medical Administration Commons</u>, <u>Management Sciences and Quantitative Methods Commons</u>, <u>Neurology Commons</u>, <u>Orthopedics Commons</u>, <u>Radiology Commons</u>, and the <u>Surgery Commons</u>

#### Published In/Presented At

Lehman, D. Sandhu, R. S., Baga, L. Hussain, F. Hong, J. J. (2011). CT Scanning Is Sufficient to Clear the Cervical Spine of Elderly Falls Less Than 5 Feet. Poster Presented at: Lehigh Valley Hospital, Allentown, PA.

This Poster is brought to you for free and open access by LVHN Scholarly Works. It has been accepted for inclusion in LVHN Scholarly Works by an authorized administrator. For more information, please contact LibraryServices@lvhn.org.

## CT Scanning Is Sufficient to Clear the Cervical Spine of Elderly Falls Less Than 5 Feet

Douglas Lehman, MD, Rovinder Sandhu, MD, Leslie Baga, BSN, Farheen Hussain, MS and John Hong, MD, Department of Surgery, Lehigh Valley Hospital and Health Network, Allentown, Pennsylvania

### Background

- In elderly patients with low mechanism of injury, such as those who fall from less than five feet, the risk of a purely ligamentous injury is low in the absence of calcified ligaments.
- Cervical spine injuries are not uncommon after elderly falls, especially fractures of the odontoid.
- Cervical spine clearance is often complicated in elderly patients.
- Elderly patients may have compromised exams secondary to dementia, drugs, and other co-morbidities.
- Obtunded patients present as a special challenge. However, a recent study evaluated obtunded trauma patients with gross movement of all extremities and found CT was sufficient to clear the cervical spine1.
- Interventions in the elderly population carry serious risks.
- Prolonged use of cervical collars can lead to pressure ulcers, increased agitation, or respiratory or swallowing difficulties.
- MRI evaluation to rule out ligamentous injury carries risks and cost.

#### **Hypothesis**

• We hypothesize in elderly patients who present with a negative neurological exam, a negative CT will safely clear the cervical spine in these patients.

#### Methods

- Retrospective review from 3/2007 to 8/2008
- Trauma registry of Level I trauma center
- All patients 75 years of age or older who fell from less than five feet
- NEXUS criteria was used to clear the cervical spine without radiographic studies in selected patients.
- Plain films, cervical CT and/or cervical MRI were performed on appropriate patients.
- · Data collected:
- Age
- Gender
- Race
- Co-morbidities

- Length of stay
- ICU/Vent days
- Discharge disposition/Mortality
- Radiologic studies performed for the cervical spine

#### Outcome measures

 Need for surgery or need to continue to wear a cervical collar at discharge

### Study population

- 1259 patients met criteria
- Average LOS 5.3 days
- Average age 84 years
- Average ISS 10.1

Como J.J. Leukhardt WH. Anderson JS. Wilczewski PA. Samia H. Claridge JA. Computed tomography alone may clear the cervical spine in obtunded blunt trauma patients; a prospective evaluation of a revised protocol J Trauma 2011 Feb:70(2):345-9: discussion 349-5

#### Radiographic studies performed

• 636 patients had studies; 623 had no studies

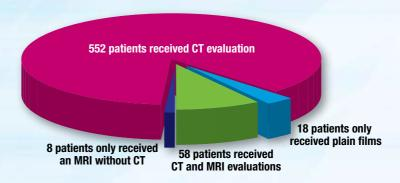

#### Conclusion

- We conclude that, since ligamentous injuries are rare in patients who fall from standing, liberal use of CT and only selective use of MRI is a safe approach to clearing the cervical spine in this group.
- By only performing MRIs on patients with persistent neck pain, neurological findings and/or positive CT/ plain films, we were able to safely reduce MRI use (and the potential associated risks) to just 66 patients.

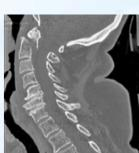

CT Scan showing C2 Fracture

#### Results

- 72 (5 %) patients were discharged with cervical collars or received surgery prior to discharge.
- 1187 patients (95% of patients) were discharged without a collar or a surgical intervention.

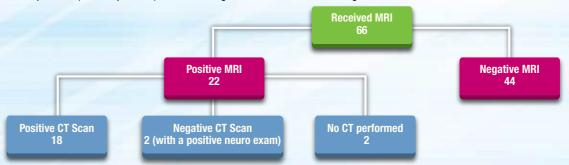

No patient with a positive MRI had a negative CT, negative plain film and/or a normal neurological exam.

