Lehigh Valley Health Network LVHN Scholarly Works

Department of Medicine

Anti-Centromere Antibody Associated Necrotizing Myopathy: A Case Report.

Camille Imbo-Nloga MS-3 USF MCOM- LVHN Campus

Carolyn Hanna MD Lehigh Valley Health Network

Matthew Sullivan DO Lehigh Valley Health Network, Matthew.Sullivan@lvhn.org

Susan Kim DO Lehigh Valley Health Network, Susan.Kim@lvhn.org

Follow this and additional works at: https://scholarlyworks.lvhn.org/medicine



Part of the Medical Sciences Commons

Published In/Presented At

Imbo-Nloga, C. Hanna, C. Sullivan, M. Kim, S. (2017, April 27). Anti-Centromere Antibody Associated Necrotizing Myopathy: A Case Report. Poster Presented at: 2017 Annual POMA Clinical Assembly/Convention, Philadelphia, PA.

This Poster is brought to you for free and open access by LVHN Scholarly Works. It has been accepted for inclusion in LVHN Scholarly Works by an authorized administrator. For more information, please contact LibraryServices@lvhn.org.

Anti-Centromere Antibody Associated Necrotizing Myopathy: A Case Report

C C Imbo-Nloga MS-3¹, C Hanna MD², R G Biggs DO², M J Sullivan DO², and S Kim MD1²

¹University of South Florida, Morsani College of Medicine, Tampa, FL; ²Lehigh Valley Health Network, Allentown, PA

INTRODUCTION

Immune-mediated necrotizing (IMNM) is a subgroup of idiopathic inflammatory myopathies (IIM), which comprise a small percentage of the 5-10 cases/million per year of IIM. Anti-centromere antibody association has not been previously reported in the literature. IMNM is characterized by absence of muscle inflammation on biopsy with proximal muscle weakness, elevated total creatine kinase level (CK), statin use, presence of anti-signal recognition particle antibody (SRP) or anti-3-hydroxy-3-methylglutarylcoenzyme A reductase antibody positivity, and resistance to conventional immunosuppressives.

CASE DESCRIPTION

A 28 year old African- American female with no significant medical history presented to our hospital with debilitating, severe proximal muscle weakness of predominately hip flexors, dysphagia along with dysarthrophonia over the last 4 months with a highly elevated CK (16540 U/L). MRI of the bilateral thighs was notable for bilateral multifocal thigh muscular edema consistent with myositis. Left vastus lateralis biopsy demonstrated a necrotizing myopathy without inflammatory cell infiltrates. Laboratory studies were notable for negative Jo-1 Antibody, weakly positive SRP antibodies and a positive antinuclear antibody, present in Anti-Centromere pattern.

TREATMENT

The patient was treated with 1mg/kg solumedrol for 5 days and placed on oral prednisone equivalent. Due to refractory symptoms and known aggressive course of IMNM, she was transitioned to monthly intravenous immunoglobulin (IVIG) infusions. Her symptoms and CK began to drastically improve after her second IVIG infusion.

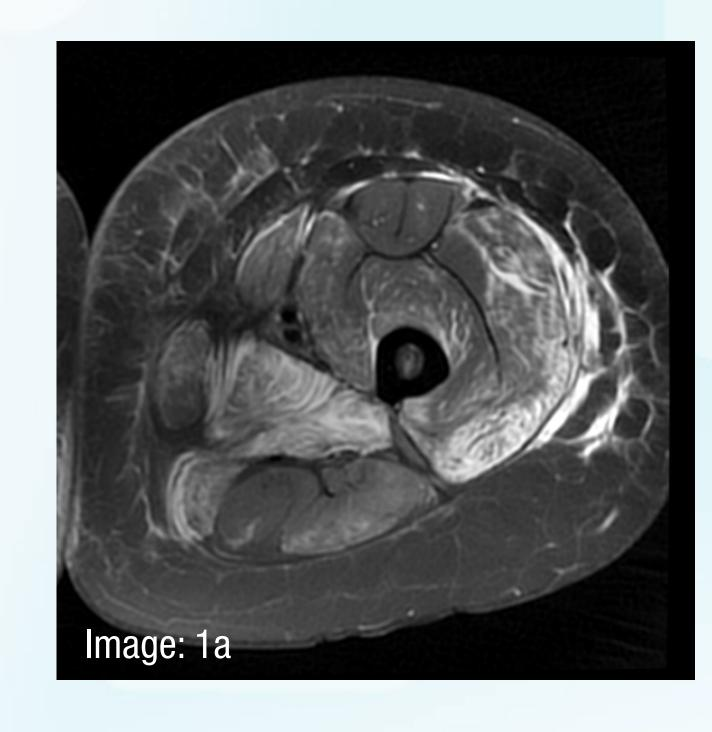

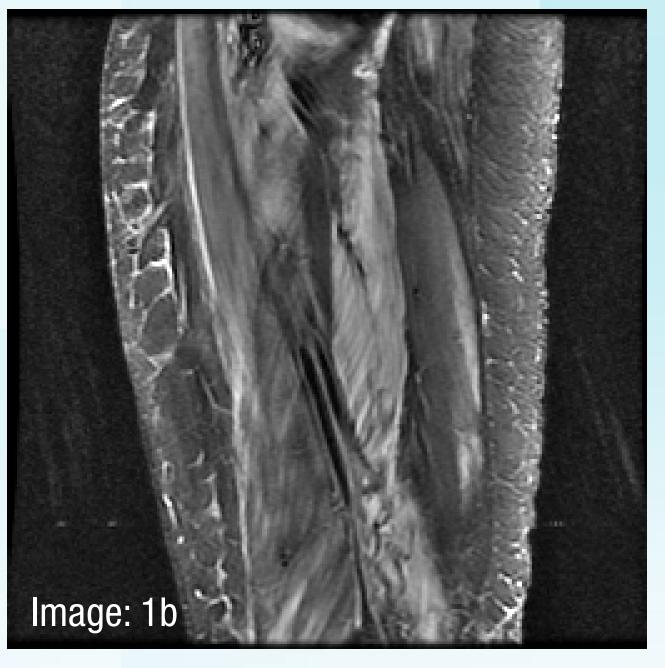

Images 1a and 1b: Coronal and sagittal left thigh MRI images demonstrating substantial edema related to the adductor magnus, vastus lateralis, distal vastus medialis, biceps femoris, and semimembranosus.

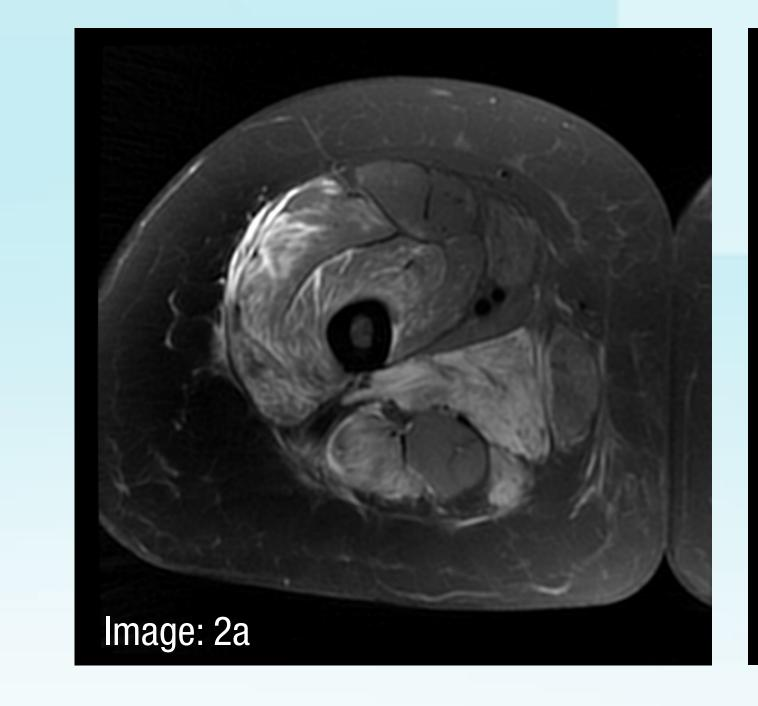

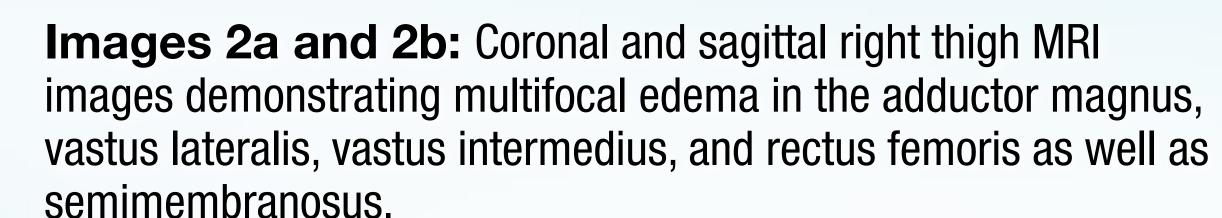

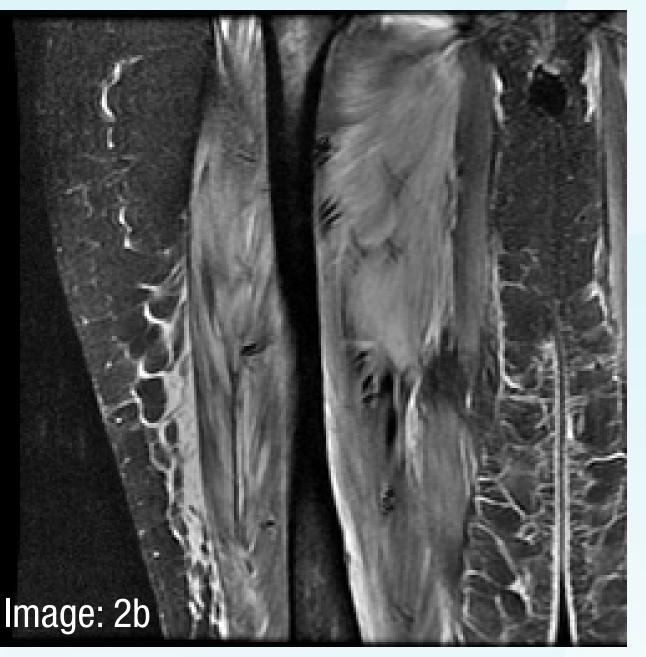

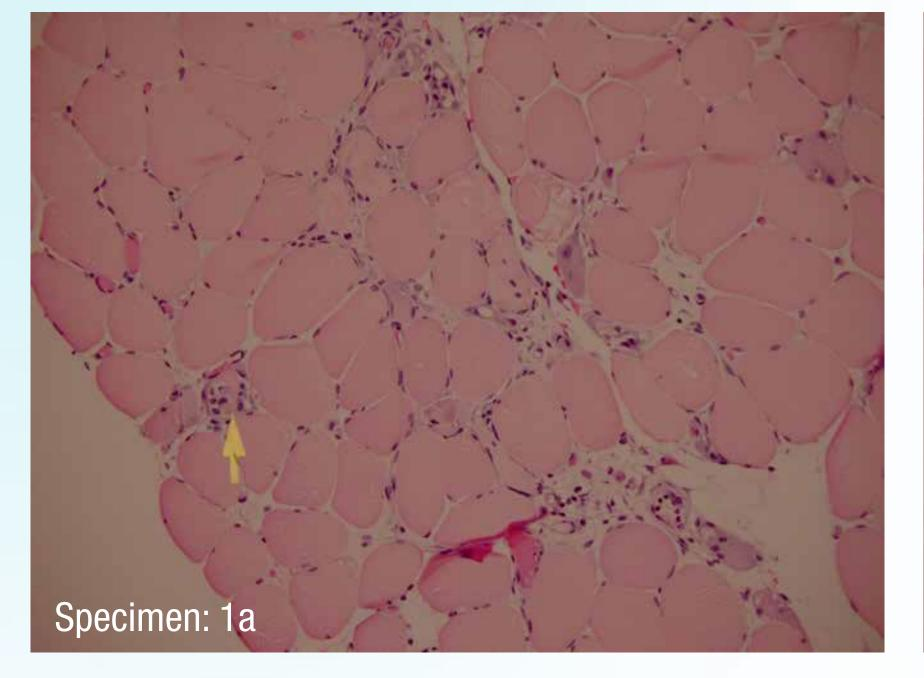

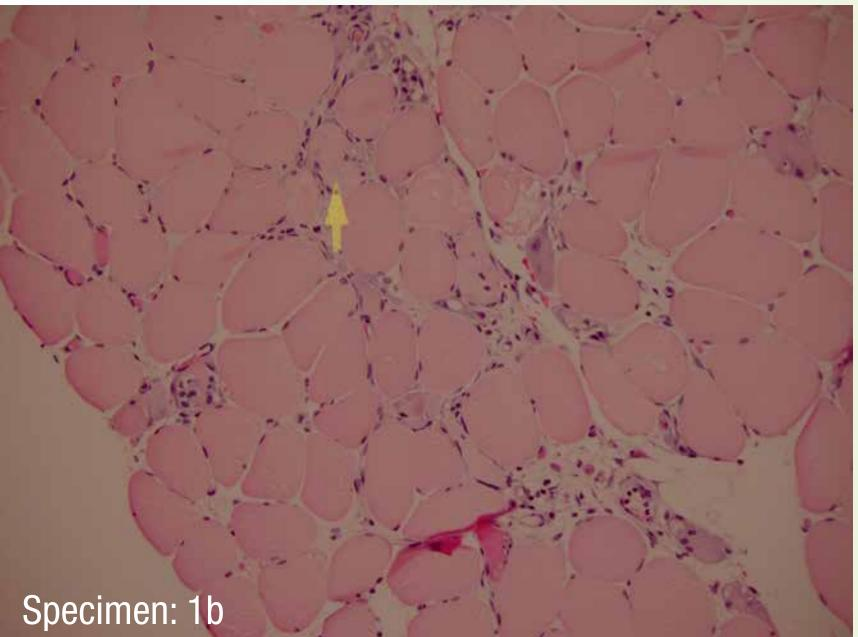

Pathological Specimen 1a and 1b: Several necrotic (1b) and degenerating myofibers are present including scattered fibers undergoing myophagocytosis with mild fibrosis (1a) and no evidence of inflammatory cell infiltrates or vasculitis. Findings all are consistent with necrotizing autoimmune myopathy.

CONCLUSION

We present the rare case of a 28 year old female with anti-centromere associated, connective tissue mediated IMNM refractory to initial systemic corticosteroids and successfully treated with IVIG.

© 2017 Lehigh Valley Health Network

610-402-CARE LVHN.org

References:

- 1. Amato, Anthony A., and Steven A. Greenberg. "Inflammatory myopathies." CONTINUUM: Lifelong Learning in Neurology 12.3, Muscle Diseases (2006): 140-168.
- 2. Basharat, Pari, and Lisa Christopher-Stine. "Immune-mediated necrotizing myopathy: update on diagnosis and management." *Current rheumatology reports* 17.12 (2015): 72.
- 3. Bergua, C., et al. "Immune-mediated necrotizing myopathy." Zeitschrift für Rheumatologie 75.2 (2016): 151-156.
- 4. Lundberg, I. E., et al. "Diagnosis and classification of idiopathic inflammatory myopathies." Journal of internal medicine 280.1 (2016): 39-51.

