Lehigh Valley Health Network LVHN Scholarly Works

Department of Medicine

Obscure Gastrointestinal Bleeding: A Case Series

Eric Nellis MD Lehigh Valley Health Network, eric.nellis@lvhn.org

Patrick Hickey DO Lehigh Valley Health Network, Patrick.Hickey@lvhn.org

Shashin Shah MD Lehigh Valley Health Network, Shashin.Shah@lvhn.org

Hiral N. Shah MD Lehigh Valley Health Network, hiral_n.shah@lvhn.org

Follow this and additional works at: http://scholarlyworks.lvhn.org/medicine Part of the <u>Gastroenterology Commons</u>, and the <u>Medical Sciences Commons</u>

Published In/Presented At

Nellis, E. Hickey, P. Shah, S. Shah, H. (Sept, 2016). *Obscure Gastrointestinal Bleeding: A Case Series*. Poster Presented at: Pennsylvania Society of Gastroenterology, Pocono Manor, PA.

This Poster is brought to you for free and open access by LVHN Scholarly Works. It has been accepted for inclusion in LVHN Scholarly Works by an authorized administrator. For more information, please contact LibraryServices@lvhn.org.



Background

Obscure gastrointestinal bleed (OGIB) is defined as occult or overt bleeding of unknown origin that persists after initial negative endoscopic evaluation. After considering repeat endoscopies other assessment options include push enteroscopy (PE), video capsule endoscopy (VCE) and double-balloon enteroscopy (DBE). We describe two patients who presented with OGIB related to malignancy.

A 43-year-old male presented with worsening fatigue and was found to have profound anemia requiring blood transfusion. No source of GIB was found on routine upper endoscopy and colonoscopy. VCE findings suggested a relatively proximal bleeding duodenal mass. A PE showed a duodenal AVM as well as a hemi-circumferential ulcerated mass in the third portion of the duodenum. Pathology was consistent with adenocarcinoma. Follow up abdominal and thoracic CT showed multifocal adenopathy with a mass in the distal duodenum. LN biopsy confirmed metastatic duodenal adenocarcinoma. Given his disease stage he was not felt to be a surgical candidate. He was started on FOLFOX therapy in an attempt to downstage his disease.

Figure 1. Hemi-circumferential ulcerated mass found to be adenocarcinoma of the small bowel on biopsy.

Obscure Gastrointestinal Bleeding: A Case Series

Eric Nellis, MD, Patrick Hickey, DO, Shashin Shah, MD and Hiral Shah, MD Lehigh Valley Health Network, Allentown, Pennsylvania

Case 1

A 60-year-old male with a prior history of localized tonsillar SCC treated with chemoradiation was deemed to have NED three years ago. He presented with six weeks of fatigue and melena. Initial laboratory evaluation confirmed iron deficiency anemia. A screening colonoscopy one month prior was normal. Inpatient EGD was unremarkable. VCE revealed bleeding in the jejunum. PE showed blood refluxing into the most distal reachable site. DBE revealed a circumferential luminal mass with denuded, ulcerated mucosa. Biopsy showed moderately differentiated SCC. Abdominal CT showed diffuse adenopathy with a focal area of small bowel thickening. Further evaluation and treatment are pending.

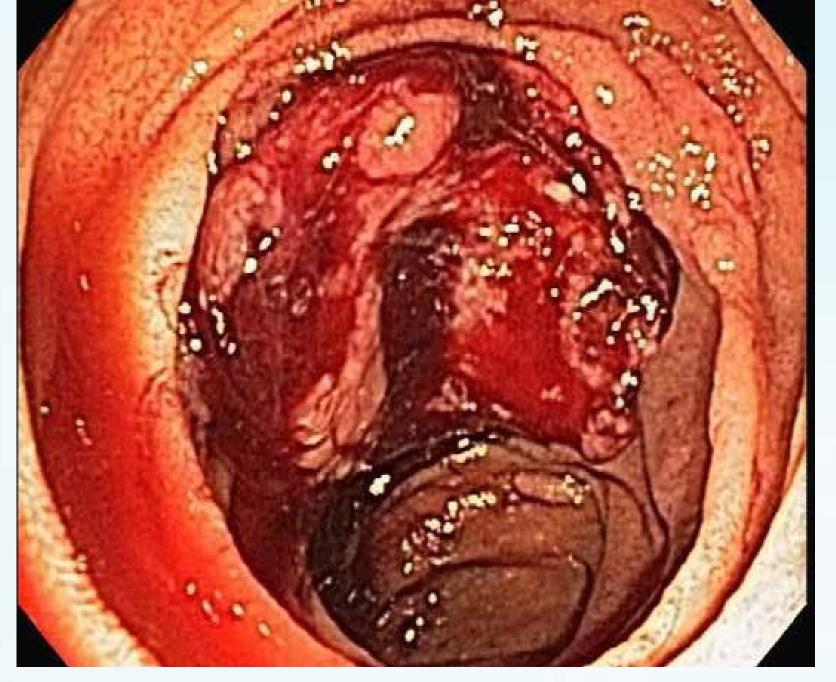

Table 1. Common Causes of Obscure Gastrointestinal Bleeding

Over Age 50

(Angioectasias (30-40%)

Tumors (carcinoid, leiomyoma, lymphoma, adenocarcinoma)

NSAID Enteropathy

Inflammatory Bowel Disease

Meckel's Diverticulum

Dieulafoy's Lesions

Case 2

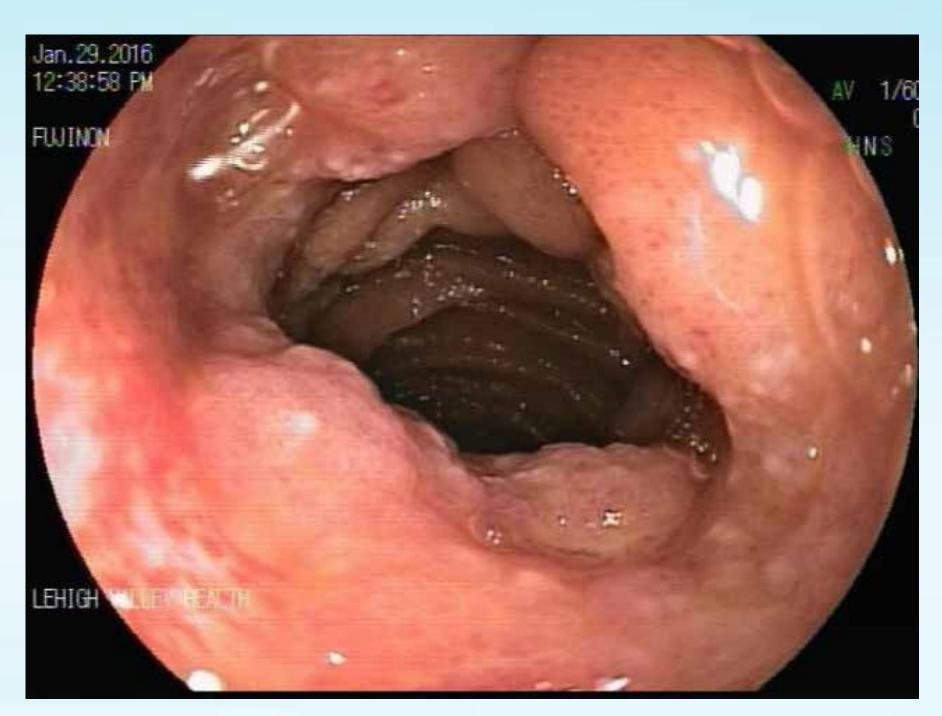

Figure 2. Circumferential jejunal mass found to be metastatic squamous cell carcinoma on biopsy.

Under Age 50

Adenocarcinoma is the second most common malignant tumor of the small bowel after carcinoid tumor. It usually located in the duodenal region with an average age of diagnosis of 67. Seven percent of cases present with overt gastrointestinal bleeding. Primary small bowel malignancy is rare, accounting for 3% of gastrointestinal tract neoplasms and 0.5% of all cancers in the United States. Metastatic lesions to the small bowel are even more rare. They can be seen in the setting of peritoneal carcinomatosis with local extension. Melanoma, sarcoma, lung, breast, cervical and colonic tumors are more likely to spread to the small bowel hematogenously. Distant metastases from head and neck cancers can be found in 7.4% of patients using PET/CT, and most commonly involve the lungs, liver and bone. Gastroenterologists need to be considerate of small bowel neoplasms in patients with OGIB.

REFERENCES:

- *Cancer.* 2004;101(3):518.
- 2015;110:1265.
- *Surg.* 2010;199(6):797.
- 1992;87(10):1418.
- Ann Oncol. 2007;18(10):1698.



Discussion

I. Bilimoria KY, Bentrem DJ, Wayne JD, Ko CY, Bennett CL, Talamonti MS. Small bowel cancer in the United States: changes in epidemiology, treatment, and survival over the last 20 years. Ann Surg. 2009 Jan;249(1):63-71.

. Dabaja BS, Suki D, Pro B, Bonnen M, Ajani J. Adenocarcinoma of the small bowel: presentation, prognostic factors, and outcome of 217 patients.

3. Gerson LB, Fidler JL, Cave DR, Leighton JA. ACG Clinical Guideline: Diagnosis and Management of Small Bowel Bleeding. Am J Gastroenterol

4. Halfdanarson TR, McWilliams RR, Donohue JH, Quevedo JF. A single-institution experience with 491 cases of small bowel adenocarcinoma. Am J

5. Kadakia SC, Parker A, Canales L. Metastatic tumors to the upper gastrointestinal tract: endoscopic experience. *Am J Gastroenterol.*

6. Kim SY, Roh JL, Yeo NK, Kim JS, Lee JH, Choi SH, Nam SY. Combined 18F-fluorodeoxyglucose-positron emission tomography and computed tomography as a primary screening method for detecting second primary cancers and distant metastases in patients with head and neck cancer.

7. Siegel RL, Miller KD, Jemal A. Cancer statistics, 2016. CA Cancer J Clin. 2016;66(1):7.

8. Troell RJ, Terris DJ. Detection of metastases from head and neck cancers. *Laryngoscope*. 1995;105(3 Pt 1):247.

© 2016 Lehigh Valley Health Network

610-402-CARE LVHN.org

