Lehigh Valley Health Network LVHN Scholarly Works

Department of Medicine

Acquired Small Bowel Mucosa-Associated Lymphoid Tissue Lymphoma in the Absence of Helicobacter pylori

Travis Magdaleno MD Lehigh Valley Health Network, travis.magdaleno@lvhn.org

Anastasia Shnitser MD Lehigh Valley Health Network, anastasia.shnitser@lvhn.org

Follow this and additional works at: http://scholarlyworks.lvhn.org/medicine



Part of the Medical Sciences Commons

Published In/Presented At

Magdaleno, T. Shnitse, A. (Oct 2016). Acquired Small Bowel Mucosa-Associated Lymphoid Tissue Lymphoma in the Absence of Helicobacter pylori. Poster Presented at: American College of Gastroenterology, Las Vegas, NV.

This Poster is brought to you for free and open access by LVHN Scholarly Works. It has been accepted for inclusion in LVHN Scholarly Works by an authorized administrator. For more information, please contact LibraryServices@lvhn.org.

Acquired Small Bowel Mucosa-Associated Lymphoid Tissue Lymphoma in the Absence of Helicobacter pylori

¹Travis Magdaleno, DO and ²Anastasia Shnitser, MD

¹Department of Medicine, ²Department of Gastroenterology, Lehigh Valley Health Network, Allentown, Pennsylvania

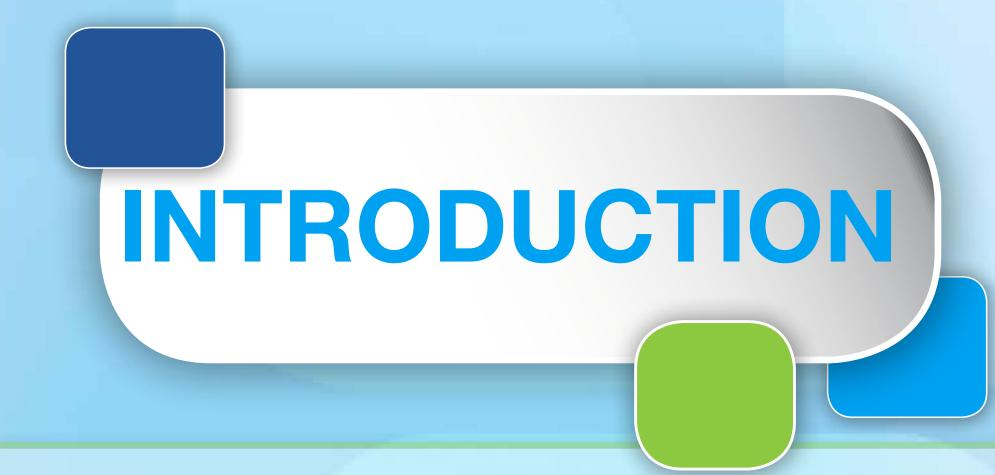

Comprising the most extensive component of the human lymphatic system, mucosaassociated lymphoid tissue (MALT) is a protective system of extra-nodal lymphoid cells distributed throughout the body. 1 Malignancies that develop within these tissues are regarded as extra-nodal marginal zone lymphoma of mucosa-associated lymphoid tissue (MALT lymphoma) and represent about 8% of all non-Hodgkin lymphomas.^{2,3} Most MALT lymphomas develop within the stomach and have been associated with chronic inflammation from infectious or autoimmune etiologies.3 Fewer than 30% are noted to arise from within the small intestine.³ Helicobacter pylori (H. pylori) has been a well described risk factor for the development of gastric MALT lymphomas, however it's role in duodenal disease is unclear as only a limited number or reports have been described.4 We present a unique case in which a MALT lymphoma, discovered within the duodenum, developed from a duodenal ulcer in the absence of autoimmune or infectious causes.

CASE REPORT

A 56-year-old male with a medical history of hypertension presented to his primary care doctor for evaluation of progressive fatigue and melena over the previous few weeks. Laboratory data revealed a microcytic anemia with a hemoglobin of 6.6 g/dL. Initial upper endoscopy revealed a large white based non-bleeding ulcer with heaped edges within the second portion of the duodenum (Figure 1). Duodenal biopsies revealed active chronic duodenitis with evidence of gastric metaplasia. Antral biopsies were performed and H.pylori staining was negative. Computed tomography of the abdomen and pelvis revealed wall-thickening of the junction of the second and third portions of the duodenum. He was started on a proton pump inhibitor. Follow up endoscopy 3 months later revealed persistence of the duodenal lesion with a new nodularity component (Figure 2). Repeat biopsy was consistent with a MALT lymphoma (Figure 3). Follow up positron emission tomography (PET) scan and bone marrow biopsy revealed stage 1E disease without evidence of lymph node involvement or metastasis. He completed 4 cycles of rituximab therapy with follow up PET scan revealing partial tumor regression.

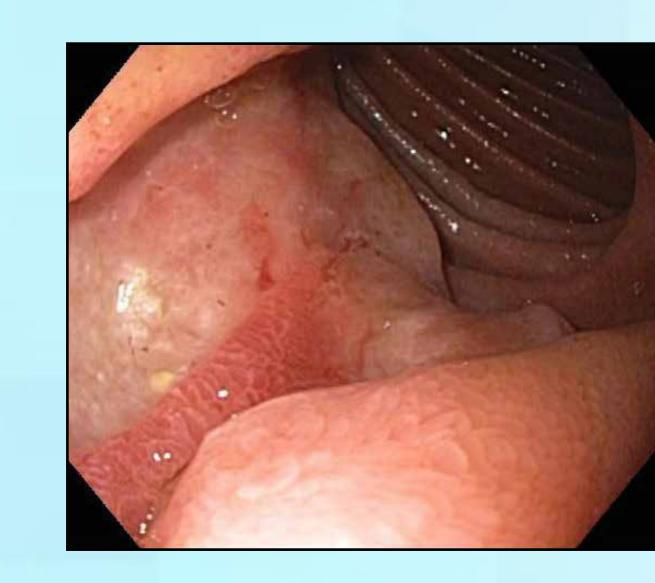

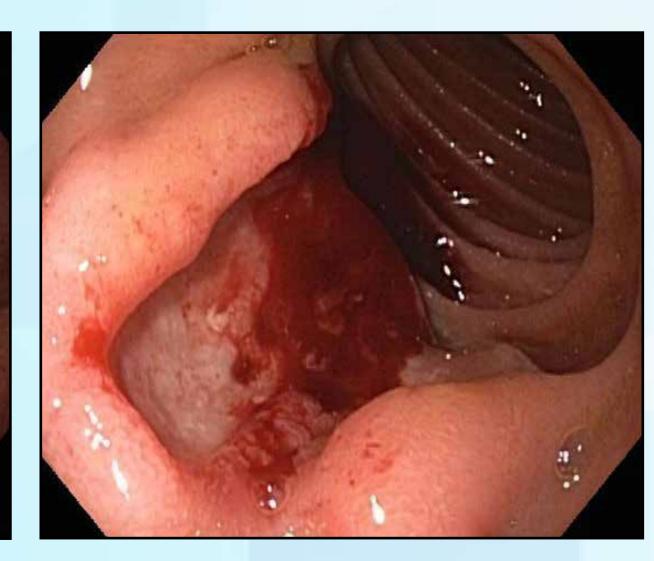

Figure 1: Initial EGD revealing a large white based ulcer with heaped edges within the second portion of the duodenun.

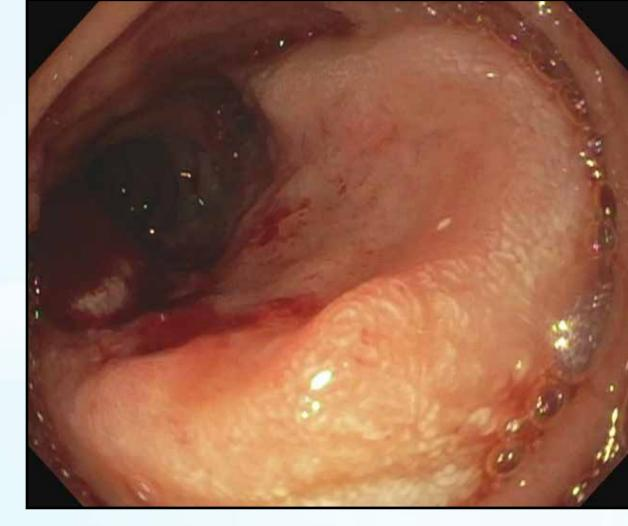

Figure 2: Repeat Endoscopy 3months later revealing development of duodenal lesion with nodularity component.

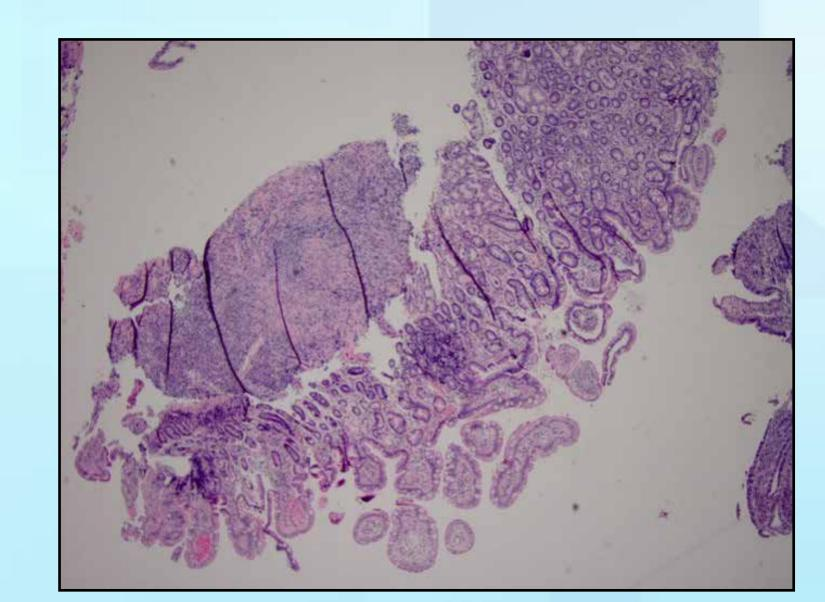

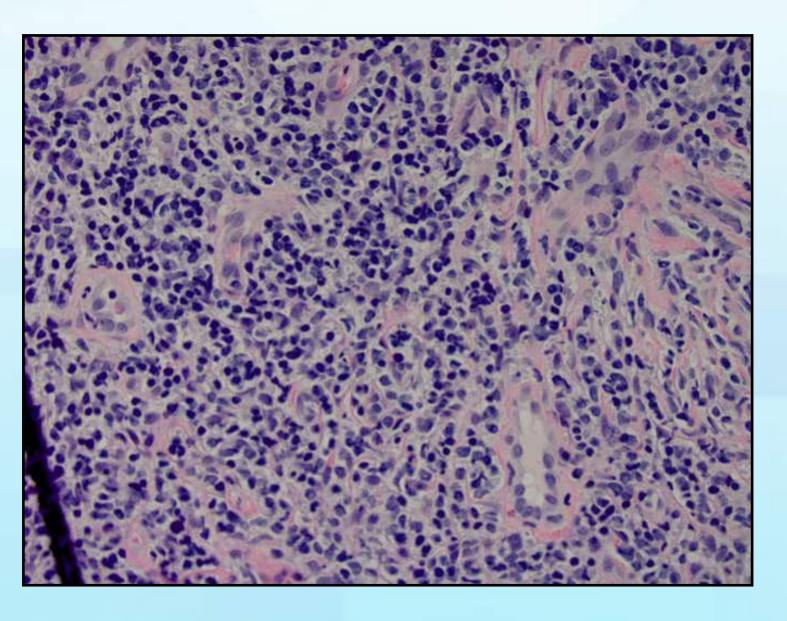

Figure 3: Endoscopic biopsy of duodenal mass revealing dense infiltration of glandular tissue by lymphoid neoplastic cells.

DISCUSSION

- Primary duodenal MALT lymphoma is exceedingly rare with a small number of case reports 1995⁴
- Symptoms of gastrointestinal MALT Lymphoma are dependent on location of growth however may include:
 - Indigestion, abdominal pain
 - Night sweats, weight loss, low grade fevers
 - Iron deficiency anemia, melena
 - Constipation and even bowel obstruction in severe cases
- Diagnosis is made endoscopically with biopsies revealing:

- Massive lymphomatous infiltration of CD20+ neoplastic cells within lymphoid follicles⁵

- The role of autoimmune diseases and H. pylori has been clearly established in gastric disease however is unclear in duodenal manifestations.
 - Few studies have reported regression following treatment in H. pylori positive cases⁶
 - Few studies have reported remission with combination chemotherapy including CVP (cyclophosphamide, vincristine, and prednisolone) and rituximab^{3,8}
- In our case report, we have presented the progression of a duodenal ulceration to a MALT lymphoma
 - Duodenal ulcerations in itself may represent a significant risk factor for MALT lymphoma development
- Clinical experience and judgment is crucial in its diagnosis. Although duodenal ulceration does not currently require follow up endoscopy, unusual or atypical appearing lesions should always be investigated with biopsy and followed clinically for resolution.

References:

- 1. Grethlein S. "Mucosa-Associated Lymphoid Tissue.": Background, Pathophysiology, Etiology. *Medscape*, 09 Dec. 2014. Web. 07 Sept. 2016.
- 2. Bacon C, Ming-Qing D, Dogan A. "Mucosa-associated Lymphoid Tissue (MALT) Lymphoma: A Practical Guide for Pathologists." Journal of Clinical Pathology 60.4 (2006): 361-72.
- 3. Tamar T, Rainis T, Bejar J, Attias D, Lavy A. "Primary Duodenal Mucosa-Associated Lymphoid Tissue (Malt) Lymphoma a Rare Presentation of Gastric Outlet Obstruction." Canadian Journal of Gastroenterology 21.6 (2007): 393-95.
- 4. Carman R, Snyder J, Davidson M. "Primary Mucosa-Associated Lymphoid Tumor Lymphoma of the Duodenum: A Rare Presentation of Non-Hodgkin's Lymphoma." Journal of Clinical Oncology 29.9 (2011): 226-29.
- 5. Katic V, Katic K, Vucic M, Gligorijevic J, Dimov D, Zlatic A. "The Histopathology and Immunohistology of Gastric MALT Lymphoma." Archive of Oncology 12 (2004): 5-6.
- 6. Nagashima R, Takeda H, Maeda K, Ohno S, Takahashi T. "Regression of Duodenal Mucosa-associated Lymphoid Tissue Lymphoma after Eradication of Helicobacter Pylori." *Gastroenterology*111.6 (1996): 1674-678.
- 7. Lepicard A, Lamarque D, Levy M, et al. Duodenal mucosa-associated lymphoid tissue lymphoma: Treatment with oral cyclophosphamide. Am J Gastroenterol. 2000;95:536–9.
- 8. Woo K, Kim J, Yoon S, Jang J, Lee D, Hong S, Baek I. "Duodenal Mucosa-Associated Lymphoid Tissue Lymphoma: A Case Report." Koren Journal of Internal Medicine 22.4 (2007): 296-99.

610-402-CARE LVHN.org

